Publication/Creation

15 July 1948

Persistent URL

https://wellcomecollection.org/works/am844t9f

License and attribution

Wellcome Library; GB.

Conditions of use: it is possible this item is protected by copyright and/or related rights. You are free to use this item in any way that is permitted by the copyright and related rights legislation that applies to your use. For other uses you need to obtain permission from the rights-holder(s).



Wellcome Collection 183 Euston Road London NW1 2BE UK T +44 (0)20 7611 8722 E library@wellcomecollection.org https://wellcomecollection.org

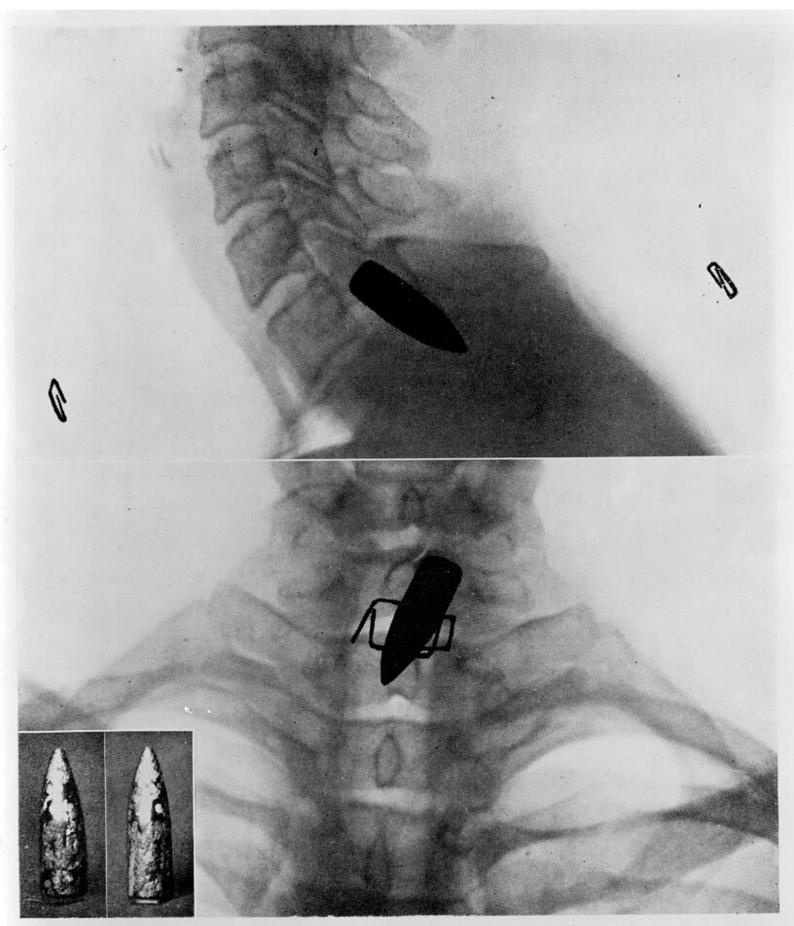

FIG. 44

Anteroposterior and lateral radiographs of a bullet in the spinal canal at the level of the 7th cervical and 1st dorsal bodies.