

**M0006065: Surgeon operating on a skull fracture, from della Croce:
Chirurgiae**

Publication/Creation

07 February 1939

Persistent URL

<https://wellcomecollection.org/works/mmkdh8db>

License and attribution

Wellcome Library; GB.

This work has been identified as being free of known restrictions under copyright law, including all related and neighbouring rights and is being made available under the Creative Commons, Public Domain Mark.

You can copy, modify, distribute and perform the work, even for commercial purposes, without asking permission.



Wellcome Collection
183 Euston Road
London NW1 2BE UK
T +44 (0)20 7611 8722
E library@wellcomecollection.org
<https://wellcomecollection.org>

20 eiusdem sumus opinionis, ob id, quia absque vlla capitis commotione citò, ac tutò operatur, nec opus est malleolo, aut Meningophylloce, ac perpetuò quid operator agat considerare, ac inspicere potest, unde errorem committere non potest.



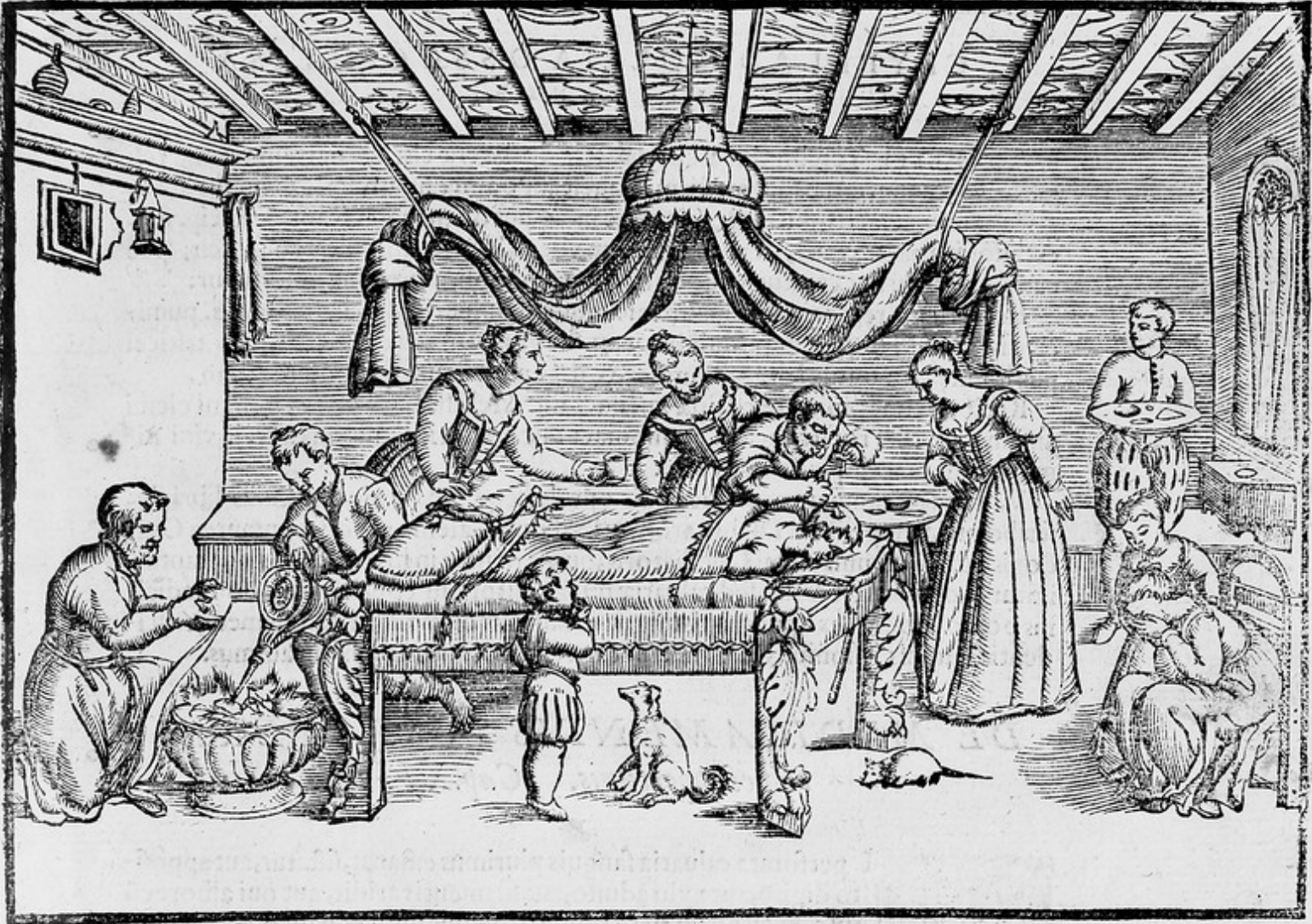

20 **S**EXTA fractura omni timore, ac suspitione plena est potissimum, quæ ab angusto, & acuto telo imprimitur, & perforatio vocatur. siquidem incognita eius perforatione ob angustiam, a qua cerebri nobiliores partes afficiuntur, prava resultant accidentia, quòd dum aduenit, si quid extranei aderit veluti sagitta, aut pugio, statim extrahatur, iis seruatis, quæ a nobis dicenda sunt de extractione sagittarum: verùm si decet, vt commodius medicamenta applicentur, lato modio os circa angustam fracturam perforetur; porrò in similibus læsionibus magis, quàm in alijs opus Modiolii approbatur.

Datur & altera fractura, quæ oppositionis fractura nuncupatur, dum percussa vna parte, aut illi opposita, aut alia magis propinqua frangitur. nam euenire solet, quod pluries compertum est, vt altera parte fuerit ictus, & os altera sit fissum, & vulneris genus miserrimum sit, si ignorant medicus qua capitis parte operationem moliri possit.