

M0001160: Ten structural stages in the evolution of the human dentition from ascending geological horizons.

Publication/Creation

15 August 1930

Persistent URL

<https://wellcomecollection.org/works/wwn2454j>

License and attribution

Conditions of use: it is possible this item is protected by copyright and/or related rights. You are free to use this item in any way that is permitted by the copyright and related rights legislation that applies to your use. For other uses you need to obtain permission from the rights-holder(s).



Wellcome Collection
183 Euston Road
London NW1 2BE UK
T +44 (0)20 7611 8722
E library@wellcomecollection.org
<https://wellcomecollection.org>

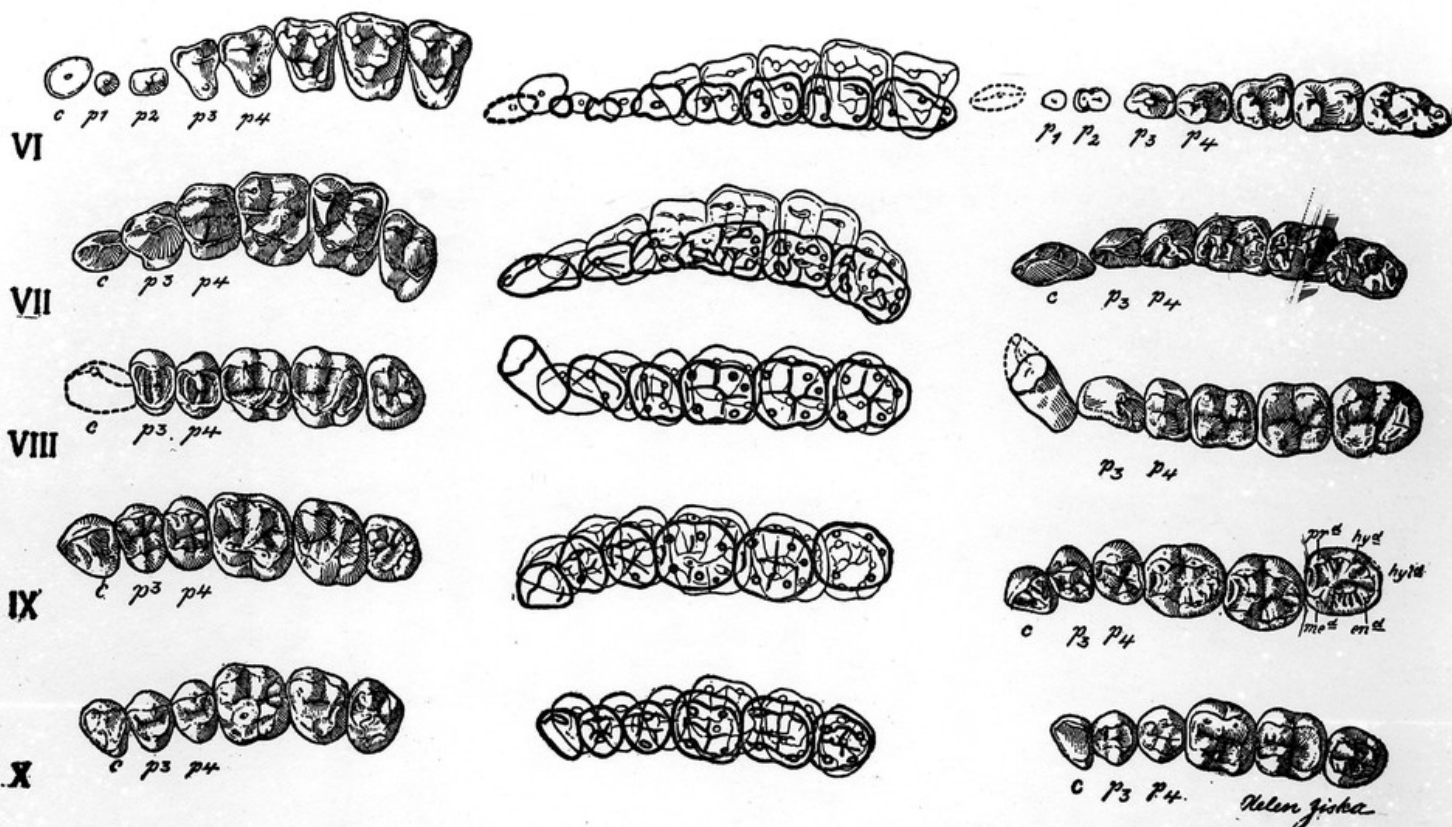

FIG. 78. TEN STRUCTURAL STAGES IN THE EVOLUTION OF THE HUMAN DENTITION (*Continued*).

VI. Primitive primate (after Grandidier). VII. Advanced tarsiod primate (after Stehlin). VIII. Primitive anthropoid primate (upper molars mainly after Pilgrim). IX. Primitive man, Mousterian (from stereoscopic photographs by McGregor and published photographs by Weinert and by Virchow). X. Modern man, white (from original specimen).

For details, see pp. xxxi, xxxii.

Helen J. Fisher