Diseases of the eye / by Edward Nettleship ; with a supplement on examinations for color-blindness and acuity of vision and hearing, by William Thomson ; with 5 colored plates and 192 engravings.

Contributors

Nettleship, Edward, 1845-1913.
Posey, William Campbell, 1866-1934.
Thomson, William, 1833-1907.
Francis A. Countway Library of Medicine

Publication/Creation

Philadelphia and New York : Lea brothers & co., 1900.

Persistent URL

https://wellcomecollection.org/works/fftzmat7

License and attribution

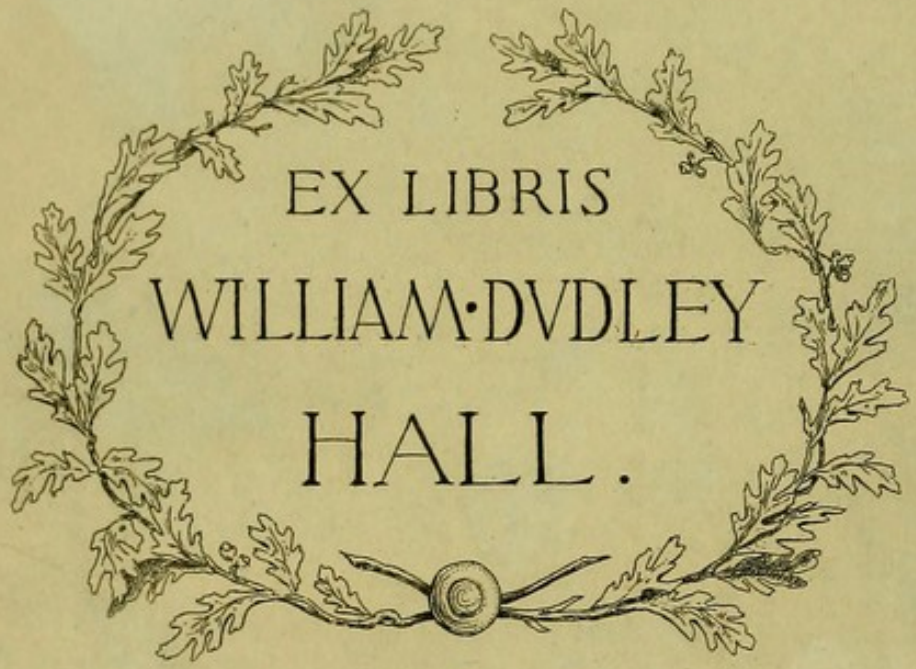
This material has been provided by This material has been provided by the Francis A. Countway Library of Medicine, through the Medical Heritage Library. The original may be consulted at the Francis A. Countway Library of Medicine, Harvard Medical School. where the originals may be consulted. This work has been identified as being free of known restrictions under copyright law, including all related and neighbouring rights and is being made available under the Creative Commons, Public Domain Mark.

You can copy, modify, distribute and perform the work, even for commercial purposes, without asking permission.

Wellcome Collection
183 Euston Road
London NW1 2BE UK
T +44 (0)20 7611 8722
E library@wellcomecollection.org
https://wellcomecollection.org



28. D. 66.



THE BOSTON

Medical and Surgical

JOURNAL.

DISEASES OF THE EYE.

BY

EDWARD NETTLESHIP, F.R.C.S.,

OPHTHALMIC SURGEON AT ST. THOMAS' HOSPITAL, LONDON; SURGEON TO THE ROYAL LONDON (MOORFIELDS) OPHTHALMIC HOSPITAL.

REVISED AND EDITED BY

WM. CAMPBELL POSEY, A. B., M. D.,

OPHTHALMIC SURGEON TO THE HOWARD AND EPILEPTIC HOSPITALS, PHILADELPHIA; ASSISTANT-SURGEON, WILLS' EYE HOSPITAL; FELLOW OF THE COLLEGE OF PHYSICIANS OF PHILADELPHIA; ASSOCIATE MEMBER OF THE AMERICAN OPHTHALMOLOGICAL SOCIETY, ETC.

SIXTH AMERICAN FROM THE SIXTH ENGLISH EDITION.

WITH A SUPPLEMENT ON EXAMINATIONS FOR COLOR-BLINDNESS AND ACUITY OF VISION AND HEARING BY

WILLIAM THOMSON, M. D.,

EMERITUS PROFESSOR OF OPHTHALMOLOGY IN THE JEFFERSON MEDICAL COLLEGE OF PHILADELPHIA.

WITH 5 COLORED PLATES AND 192 ENGRAVINGS.



LEA BROTHERS & CO.,
PHILADELPHIA AND NEW YORK.
1900.

12546

Entered according to the Act of Congress in the year 1900, by
LEA BROTHERS & CO.,
In the Office of the Librarian of Congress All rights reserved.

TO

JONATHAN HUTCHINSON, F.R.S.,

CONSULTING SURGEON TO THE MOORFIELDS OPHTHALMIC HOSPITAL AND TO THE LONDON HOSPITAL, ETC.,

THIS

BOOK IS DEDICATED

IN GRATEFUL ADMIRATION OF HIS EMINENT QUALITIES AS A CLINICAL TEACHER AND INVESTIGATOR.

PREFACE TO THE SIXTH EDITION.

A WORK which has passed through the press six times in England and six in America has proved its usefulness. In certain points the views and practice of American ophthalmologists differ from those prevailing in Great Britain, hence the publishers have taken the opportunity presented by the exhaustion of another edition to have it revised and adapted even more completely to the needs of American students and practitioners of this branch. They accordingly desired the present Editor to undertake this task, and to add whatever was necessary to make it a thoroughly up-to-date American text-book.

The book has been completely revised, therefore, particular attention being given to the methods of examination usually followed in this country, and a number of therapeutic measures have been added which have recently been largely employed by American ophthalmologists. While the text bearing upon the different diseases of the eye has been altered as little as possible, as it has been this feature of the book particularly which has led to its world-wide popularity, the Editor has introduced into the section on diseases of the conjunctiva the latest views regarding the bacteriological origin of several varieties of conjunctivitis, and has given descriptions of several new forms of ocular diseases.

A large number of illustrations have been inserted to elucidate the text and to explain the new apparatus which has been described, and the section on the visual tests for railway employés has been thoroughly revised by Dr. Thomson.

In the Appendix will be found the laws governing the visual tests for admission into the public services of the United States. These have been obtained from the authorities at Washington, and are presented for the first time in a collected form, in the hope that they may prove useful to those who conduct the examinations of candidates for the Army, Navy, and Merchant Marine. The methods employed in examining the eyes of school children in certain American cities have also been added.

In conclusion, the Editor desires to express his appreciation and thanks to Mr. Nettleship and to Mr. W. T. Holmes Spicer, the reviser of several English editions of the book, for their courtesy and kindness in granting their consent to this American edition.

W. C. P.

CONTENTS.

PART I.—MEANS OF DIAGNOSIS.

PAGE

List of Abbreviations 17

CHAPTER I.

OPTICAL OUTLINES.

Lenses and prisms; Refraction of the eye, and conditions of clear vision; Numeration of spectacle lenses; Table showing the equivalent numbers of lenses made by the inch scale and metrical scale respectively . . . 17—36

CHAPTER II.

EXTERNAL EXAMINATION OF THE EYE.

Examination of: 1. The lids; 2. The conjunctival cul-de-sac; 3. The eyeball; 4. Information derived from the blood-vessels visible on the surface of the eyeball; 5. The cornea; 6. The iris; 7. The pupils; 8. The lens; 9. The mobility of the eyeball; 10. To estimate the tension of the eyeball; 11. Testing the acuteness of sight; 12. Accommodation; 13. Balance of external eye-muscles; 14. The ophthalmometer; 15. The field of vision; 16. Color perception . . . . . 37—57

CHAPTER III.

EXAMINATION OF THE EYE BY ARTIFICIAL LIGHT.

1. Focal or "oblique" illumination.
2. Ophthalmoscopic examination: Use of the ophthalmoscope.

PAGE

Indirect method: Appearance of optic disk; scleral ring, physiological pit, *lamina cribrosa;* of choroid; of retina; vessels, yellow spot, *fovea centralis.*

Direct method: Examination of vitreous; Determination of refraction; Table of relation between refraction and length of eye; Examination of fine details by direct method.

Retinoscopy . . . . . 58—83

PART II.—CLINICAL DIVISION.

CHAPTER IV.

DISEASES OF THE EYELIDS.

Blepharitis; Stye; Meibomian cyst; Horns and warty formations; Molluscum contagiosum; Xanthelasma; Pediculus pubis. Ulcers: Rodent cancer; Tertiary syphilis; Tubercle of conjunctiva; Lupus; Chancre. Congenital ptosis; Epicanthus; Congenital trichiasis . . . . . 85—93

CHAPTER V.

DISEASES OF THE LACHRYMAL APPARATUS.

Epiphora, stillicidium lachrymarum, and lachrymation.

Epiphora from alterations of punctum and canaliculus; Dacryoliths.

Diseases of lachrymal sac and nasal duct: Mucocele and lachrymal abscess; Stricture of nasal duct; Lachrymal abscess in newborn infants . . . . . 94—101

CHAPTER VI.

DISEASES OF THE CONJUNCTIVA.

Purulent and gonorrhœal ophthalmia; Muco-purulent ophthalmia; Catarrhal and other forms of muco-purulent ophthalmia; Follicular conjunctivitis; Membranous and diphtheritic ophthalmia; Granular ophthalmia; Results of granular ophthalmia; Pannus, distichiasis and trichia-

PAGE

sis; Organic entropion; Chronic conjunctivitis; Amyloid disease; Spring catarrh; Conjunctivitis from drugs; Ophthalmia nodosa; Primary shrinking of conjunctiva; Snow-blindness . . . . . 101—124

CHAPTER VII.

DISEASES OF THE CORNEA.

A. Ulcers and non-specific inflammation.

Appearances of the cornea in disease: "Steamy" and "ground-glass" cornea; Infiltration; Swelling; Ulceration; Nebula and leucoma.

Symptoms in ulceration; Photophobia; Congestion; Pain.

Clinical types of ulcer: Simple ulcer; Facetting ulcer; Phlyctenular affections; Phlyctenular, or recurrent vascular ulcer; Marginal conjunctivitis. (Spring catarrh); Crescentic ulcer of old age; Infective ulcers; Abscess and suppurating ulcer; Hypopyon; Onyx; Keratomalacia; Herpes; Superficial punctate keratitis.

Treatment of ulcers of cornea.

B. Diffuse keratitis.

Syphilitic keratitis. Other affections of the cornea: Keratitis punctata; Corneal changes in glaucoma; Conical cornea; Buphthalmos (Hydrophthalmos); Calcareous film; Arcus senilis; Inflammatory arcus; Opacity from use of lead lotion; Staining of conjunctiva or cornea from use of nitrate of silver . . . . . 125—152

CHAPTER VIII.

DISEASES OF THE IRIS.

Iritis, symptoms: Muddiness and discoloration of iris; Synechiæ; Corneal haze; Ciliary congestion; Pain; Lymph nodules; Hypopyon.

Results of iritis.

Causes: Syphilis; Rheumatism; Gout; Sympathetic disease; Injuries and local causes; Chronic iritis.

Treatment of iritis.

Congenital irideremia; Coloboma; Persistent pupillary membrane. . . . . 153—165

CHAPTER IX.

DISEASES OF THE CILIARY REGION.

PAGE

Episcleritis (or scleritis), sclero-keratitis and allied diseases: Cyclitis (iridochoroiditis, "serous iritis"); Traumatic cyclitis (or panophthalmitis).

Sympathetic affections: Sympathetic irritation; Sympathetic inflammation; Treatment . . . . . 166—179

CHAPTER X.

INJURIES OF THE EYEBALL.

Contusion and concussion injuries: Rupture of eyeball; Intra-ocular hemorrhage; Detachment of iris; Dislocation of lens; Detachment of retina; Rupture of choroid; Paralysis of iris and ciliary muscle; Iritis; Commotio retinæ; Traumatic myopia. Treatment of blows on eye; Dislocation of lens.

Surface wounds of eyeball: Abrasion and foreign body on cornea; Foreign body on conjunctiva.

Burns and scalds; Prognosis uncertain for some days: Lime-burn; Serious results of severe burns.

Penetrating wounds of eyeball; Slight cases; Severe cases; Traumatic cataract; Cyclitis; Foreign body in eye. Treatment. Rules as to the excision of wounded eyes. Electro-magnet for removing bits of iron. . . . . 180—190

CHAPTER XI.

CATARACT.

Senile changes in lens.

Definition of cataract: General cataract: Nuclear and cortical, each may be hard (senile) or soft (juvenile); Congenital. Partial cataract; Lamellar; Pyramidal; Anterior and posterior polar. Cataract following wound or concussion of eyeball.

Primary and secondary cataract.

Symptoms and diagnosis of cataract. Prognosis before and after operation.

PAGE

Treatment: Palliative; Atropine. Radical; Extraction; Discission or solution; Suction.

Rules as to operating for cataract; Artificial ripening of cataract; Causes of failure after extraction; Hemorrhage; Suppuration of globe; Iritis; Prolapse of Iris; Influence of lachrymal disease.

Sight after removal of cataract.

Treatment of lamellar cataract.

Cataract following injury; Dislocation of lens . 191—212

CHAPTER XII.

DISEASES OF THE CHOROID.

Participation by the retina and the vitreous.

Appearance in health; Appearance in disease: Atrophy, pigment in choroid and retina; Exudations, syphilitic, tubercular; Rupture; "Colloid" change; Hemorrhages.

Clinical forms of disease: Syphilitic choroiditis disseminata; Myopic changes; Central senile choroiditis; Pseudoglioma; Other forms.

Coloboma; Albinism . . . . . 213—228

CHAPTER XIII.

DISEASES OF THE RETINA.

Appearances in health: Bloodvessels, yellow spot, and "halo" around it; "Opaque nerve-fibres."

Appearances in disease: Congestion; Retinitis, diffuse, localized, with white spots and hemorrhages, solitary patch.

Hemorrhage; Pigmentation; Atrophy; Disk in atrophy of retina; Detachment.

Clinical forms of disease: Syphilitic retinitis; Albuminuric; Hemorrhagic; Retinitis apoplectica and large single hemorrhages; Embolism and thrombosis; Retinitis pigmentosa; Retinitis from intense light . . . 229—253

CHAPTER XIV.

DISEASES OF THE OPTIC NERVE.

Relation between changes at the disk, disease of the optic nerve, and affection of sight.

Pathological changes in optic nerve.

PAGE

Appearances of optic disk in disease: Inflammation, optic neuritis, papillitis, or choked disk; Atrophy after papillitis; Papillo-retinitis.

Etiology of papillitis. Retro-ocular neuritis; Syphilis causing papillitis.

Atrophy of disk: Appearances and causes; Clinical aspects; State of sight, field of vision, and color perception; A. Double atrophy; B. Single atrophy . 254—268

CHAPTER XV.

AMBLYOPIA AND FUNCTIONAL DISORDERS OF SIGHT.

"Amblyopia" and "amaurosis:" Single amblyopia: From suppression or congenital defect; From defective images; From retro-ocular neuritis. Double amblyopia: Central amblyopia (tobacco amblyopia).

Hemianopia; Hysterical amblyopia and hyperæsthesia oculi; Asthenopia.

Functional disorders of vision; Endemic nyctalopia; Hemeralopia; Colored vision; Micropsia; Muscæ volitantes; Diplopia; Malingering; Color-blindness . . . 269—285

CHAPTER XVI.

DISEASES OF THE VITREOUS HUMOR.

Usually secondary to other disease of eye.

Examination for opacities: Cholesterine; Blood; Blood-vessels in vitreous; Cysticercus.

Conditions causing disease of vitreous: Myopia; Blows and wounds; Spontaneous hemorrhoge; Cyclitis, choroiditis, retinitis; Sympathetic disease . . . . . 286—290

CHAPTER XVII.

GLAUCOMA.

Primary and secondary.

Primary glaucoma: Premonitory stage; Chronic or Simple; Subacute; Acute; Absolute.

PAGE.

Ophthalmoscopic changes; Cupping of disk.
Symptoms explained; Mechanism.
General and diathetic causes; Treatment; Prognosis
Secondary glaucoma; Conditions causing it . . . 291—310

CHAPTER XVIII.

TUMORS AND NEW-GROWTHS.

A. Of the conjunctiva and front of the eyeball. Cauliflower wart; Lupus; Syphilitic tarsitis; Pinguecula; Pterygium; Lymphatic cysts; Dermoid tumor; Episcleritis simulating tumor; Fibro fatty growth; Cystic tumors; Fibrous and Bony tumors; Epithelioma; Sarcoma.
B. Intraocular tumors. Glioma of retina; Sarcoma of choroid; Tubercular tumor of choroid. Tumors of iris: Sarcoma; Sebaceous tumor; Cysts; Granuloma . 311—320

CHAPTER XIX.

INJURIES, DISEASES, AND TUMORS OF THE ORBIT.

Contusion and concussion injuries. Emphysema of orbit; Traumatic ptosis.
Abscess and cellulitis of orbit; Inflammation and abscess of lachrymal gland.
Wounds: Of eyelids; of orbit; Large foreign bodies in orbit.
Tumors of orbit. General symptoms: Distention of frontal sinus; Ivory exostosis; Tumors growing from parts around the orbit; Pulsating exophthalmos; Cystic tumors; Solid intraorbital tumors. Nævus. Dermoid tumor in eyebrow . . . . . 321—328

CHAPTER XX.

ERRORS OF REFRACTION AND ACCOMMODATION.

Emmetropia; Ametropia.
Myopia. Symptoms: Insufficiency of internal recti. Posterior staphyloma and crescent; Other complications; Tests for causes; Measurement of degree; Treatment; Spectacles; Tenotomy.
Hypermetropia. Symptoms: Accommodative asthenopia; Tests for hypermetropia; Treatment; Spectacles.

PAGE.

Astigmatism. Regular and irregular; Seat; Focal interval; Cylindrical lenses; Forms of regular astigmatism; Detection and measurement; Spectacles.

Unequal refraction in the two eyes (anisometropia).

Presbyopia: Rate of progress; Treatment: Range and region of accommodation in E., M., and H . . . 329—364

CHAPTER XXI.

STRABISMUS AND PARALYSIS.

Definition of strabismus; Diplopia; True and false image; Homonymous and crossed diplopia; Suppression of false image.

Causes: Strabismus from over-action; from weakness; from disuse; from weakness following tenotomy; from paralysis.

Paralysis of sixth nerve (external rectus); of fourth nerve (superior oblique); of third nerve; Ophthalmoplegia externa; Primary and secondary strabismus; Giddiness in paralytic strabismus.

Affections of internal muscle of eye: Physiology and action of drugs on the internal muscles; Affections of pupil alone; of accommodation alone; of pupil and accommodation; Ophthalmoplegia interna.

Causes of external ocular paralyses: Syphilitic growths; Meningitis; Tumors; Rheumatism; Causes of internal ocular paralyses; Treatment.

Nystagmus. . . . . 365—392

CHAPTER XXII.

OPERATIONS.

A. On the eyelids.

Epilation; Eversion of lid; Meibomian cyst; Inspection of cornea; Spasmodic entropion; Organic entropion and trichiasis; Ectropion; Blepharoplasty; Ptosis; Canthoplasty; Peritomy; Symblepharon.

B. On the lachrymal apparatus.

Lachrymal abscess; Slitting canaliculus; Stricture of nasal duct, (1) probing, (2) incising, (3) syringing.

PAGE.

C. For strabismus.
Tenotomy: Graefe's; Critchett's; Liebreich's; Readjustment and advancement.

D. Excision of the eye and alternative operations: Abscission, optico-ciliary neurotomy, evisceration.

E. On the cornea.
Foreign body; Paracentesis; Corneal section for ulcer; Conical cornea.

F. On the iris.
Iridectomy: For artificial pupil; for glaucoma. Iridodesis; Iridotomy (iritomy).
Sclerotomy.

G. For cataract.
Extraction: Linear; Graefe's "modified linear;" Short flap; Corneal section; Old flap; Complication during extraction; Treatment after extraction; Secondary operations; Discission or solution; Suction; Treatment after solution and suction.
Anæsthesia in ophthalmic surgery . . . 393—445

PART III.—DISEASES OF THE EYE IN RELATION TO GENERAL DISEASES.

CHAPTER XXIII.

A. GENERAL DISEASES.

Eye diseases caused by: Syphilis, acquired and inherited, diseases of optic nerve and oculomotor nerves in relation to syphilis; Smallpox, scarlet fever, typhus, etc.; diphtheria; Measles; Mumps; Chicken-pox and whooping-cough; Malarial fevers; Relapsing fever; Epidemic cerebro-spinal meningitis; Purpura and scurvy; Pyæmia and Septicæmia; Lead-poisoning; Alcohol; Tobacco; Bisulphide of carbon; Quinine; Kidney disease; Diabetes; Leucocythæmia; Pernicious anæmia; Heart disease; Tuberculosis; Rheumatism and gonorrhœal rheumatism; Gout, personal and inherited; Struma; Entozoa.

B. LOCAL DISEASE AT A DISTANCE FROM THE EYE.

PAGE

Eye symptoms caused by: Megrim; Neuralgia and sympathetic disease; Diseases of brain; Cerebral tumor; Syphilitic disease; Meningitis; Cerebritis; Hydrocephalus; Diseases of spinal cord; Myelitis; Locomotor ataxy; General paralysis of insane; Lateral and insular sclerosis; Motor disorders of eyes and affections of the pupils in cerebral and spinal disease.

C. THE EYE SHARING IN A LOCAL DISEASE OF THE NEIGHBORING PARTS.

Eye symptoms caused by: Herpes zoster of fifth nerve; Paralysis of fifth, of facial, and of cervical sympathetic nerves; Exophthalmic goitre; erysipelas and orbital cellulitis.

The teeth in inherited syphilis 447–478

[SUPPLEMENT.

Instructions for examination of railway employés as to vision, color-blindness, and hearing; Acuteness of vision; Range of vision; Field of vision; Color-sense; Hearing; Explanations . . . . . 479–511]

APPENDIX.

Formulæ 513
Bandages. Shades. Protective glass 526
Test types, etc. 529
Ophthalmoscopes 530
Perimeters 533
Requirements of candidates for public services . . . 536
Method of examining the eyes of scholars in the public schools 539

Index 541

PART I.

MEANS OF DIAGNOSIS.

THE following abbreviations will be used in this work:

Acc.	Accommodation.
As.	Astigmatism.
Ax.	Axis of cylindrical lenses.
B.	Base of prism.
C. or Cyl.	Cylindrical lens.
D.	Dioptre.
E.	Emmetropia.
H.	Hypermetropia.
m.	Metre; cm. centimetre; mm. millimetre.
M.	Myopia.
O. D.	Optic disc.
p.	Punctum proximum, or near point.
Pr.	Presbyopia.
r.	Punctum remotissisum, or far point.
S. or Sph.	Spherical lenses.
T.	Tension; Tn, normal tension; + T, increased, and — T, diminished tension.
V.	Visual acuity.
y. s.	Yellow spot of the retina.

CHAPTER I.

OPTICAL OUTLINES.

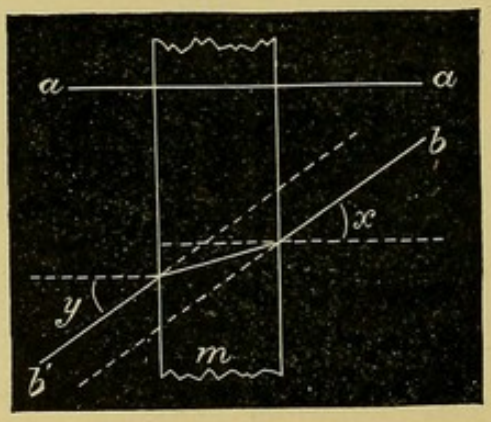
1. RAYS of light are deviated or refracted when they pass from one transparent medium, *e. g.*, air, into another of different density, *e. g.*, water or glass.

2. If the time occupied by light in passing through a given distance in air be taken as the time occupied in passing the

same distance in crown glass of which ordinary lenses are made is 1.5, and for rock crystal, "pebble" of opticians, 1.66, such a number is the "refractive index" of the substance. Every ray is refracted except the one which falls perpendicularly to the surface, Fig. 1, *a*.

3. In passing from a less into a more refractive medium the deviation is always toward the perpendicular to the refracting surface; in passing from a more into a less refracting medium it is always, and to the same extent, away from the perpendicular, Fig. 1, *b*—*i. e.*, the angle *x* in the figure = the angle *y*.

FIG. 1.



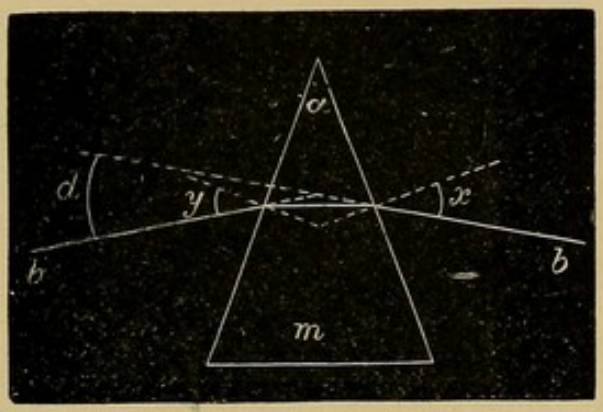
Refraction by a medium with parallel sides.

4. Hence, if the sides of the medium, Fig. 1, *m*, be parallel, the rays on emerging (*b'*) are restored to their original *direction* (*b*), and, if the medium be thin, very nearly to their original *path*.

5. But if, *as in a prism*, the sides of *m* form an angle, Fig. 2, *a*, the angles of incidence and emergence, *x* and *y*, still being equal, *b'* must also form an angle with *b*. The angle *a* is the "refracting angle" or edge of the prism; the opposite side is the "base." The figure shows that light is always deviated *toward the base*. The deviation, shown by the angle *d*, is equal to about half the refracting angle *a* if the prism be of crown glass. The *relative* direc-

tion of the rays is not changed by a prism; if parallel or divergent before incidence, they are parallel or similarly divergent after emergence, Fig. 3.

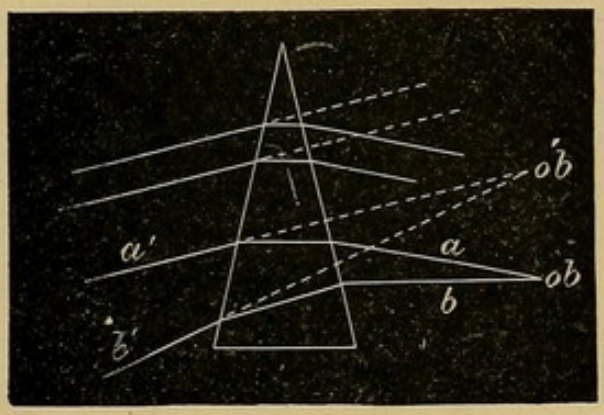
FIG. 2.



Refraction by a prism.

6. An object seems to lie, or is "projected," in the direction which the rays have *as they enter the eye; ob*, Fig. 3, seen by an eye at a' or b', seems to be at $o'b$, where it would be if the rays a' b' had undergone no deviation.

FIG. 3.

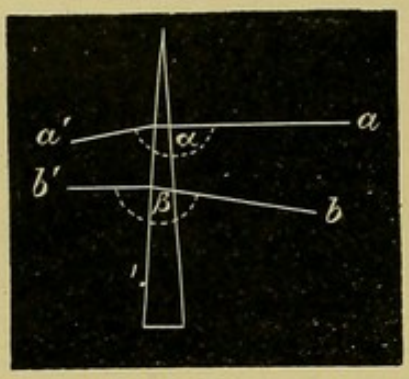


Apparent displacement of object by a prism.

7. For very thin *prisms* the deviation α and β, Fig. 4, remains the same for varying angles of incidence. For thin *lenses* this is expressed by saying that the angle d, Fig. 5, is the same for the rays at a a', b b', and c c', incident at different angles, but at the *same distance from the axis.*

8. **An ordinary lens** is a segment of a sphere, plano-convex or plano-concave, or of two spheres whose centres are joined by the axis of the lens (biconvex or biconcave).

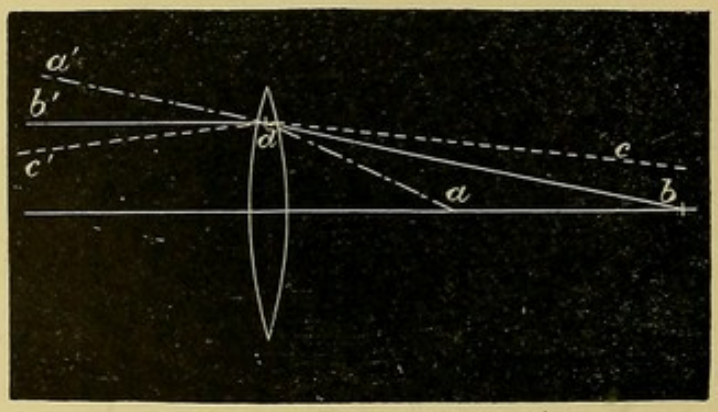
FIG. 4.



Refraction the same for different angles of incidence.

9. A lens is regarded as formed of an infinite number of minute prisms, each with a different refracting angle. Fig. 6 shows two such elements of a convex lens, the angle (α) of the prism at the edge of the lens being larger, and,

FIG. 5.



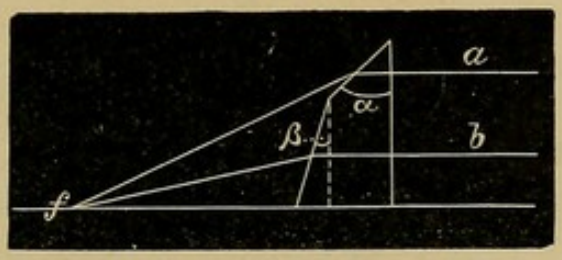
Refraction by a thin lens the same for all rays incident at the same distance from the axis.

therefore, in accordance with § 5, refracting more than β, the angle of the prism near the axis. If two parallel rays, a and b, traverse this system a will be more refracted than b, and the rays will meet at f. Fig. 7 shows the correspond-

ing facts for a concave lens by which parallel rays are made divergent.

10. The only ray not refracted by a lens is the one passing through the centre of each surface, compare § 2, which

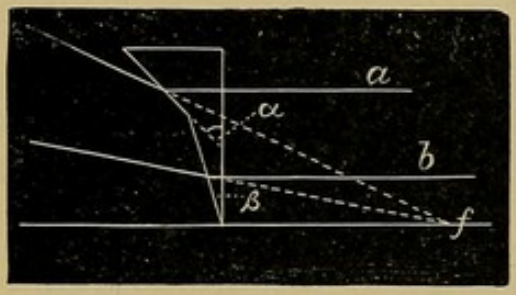
FIG. 6.



Prismatic elements of a convex lens.

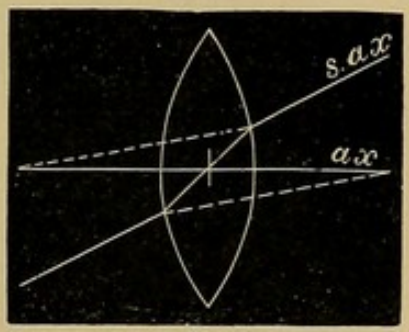
is the **principal axis**, *ax*, Fig. 8. *Secondary axes* are rays (such as *s. ax*) entering and emerging at points on the lens parallel to each other, and hence, see § 4, not altered in direction; all rays which pass through the central point of the lens are secondary axes, except the principal axis.

FIG. 7.



Prismatic elements of a concave lens.

FIG. 8.



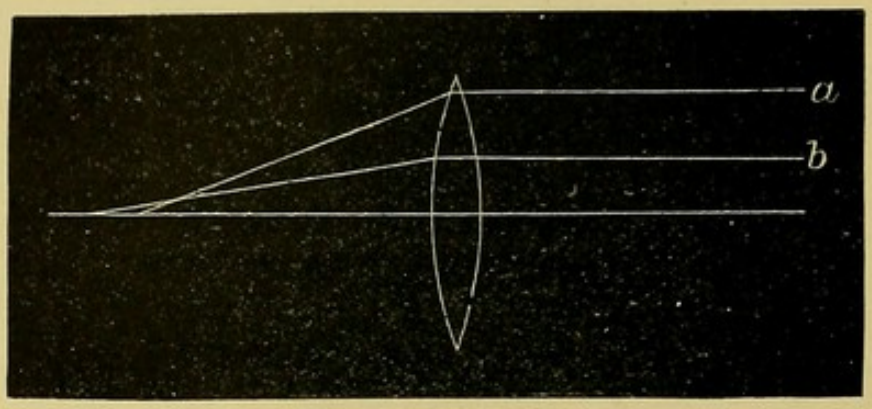
Axes of a lens.

11. The **principal focus**, *f*, Fig. 10, of a lens is the point where the rays, *a a*, that were parallel before they traversed the lens meet, after they have passed through it; the deviation of each ray varying directly with its distance from the principal axis, Fig. 6.

But this is only approximately true. In an ordinary lens the rays, *a*, Fig. 9, which traverse the margin are reflected

more, and meet sooner, than the rays (*b*) which lie nearer the axis; and the result is, not one focus, but a number of foci. "Spherical aberration" increases with the size of the lens. In the eye it is, to a great extent, prevented by the iris, which cuts off the light from the margin of the crystalline lens.

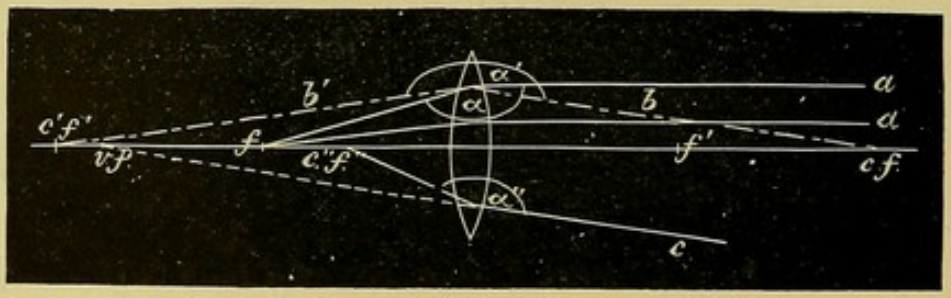
FIG. 9.



Spherical aberration.

If parallel rays are incident from the side toward *f*, Fig. 10, they will be focussed at *f'*, at the same distance from the lens as *f;* hence every lens has two principal foci—anterior and posterior.

FIG. 10.



Foci of a convex lens.

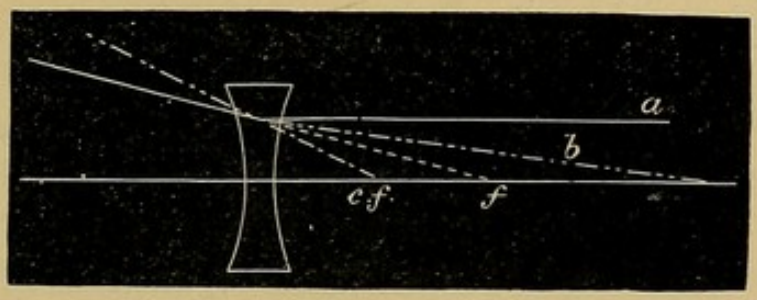
12. The *path* of a ray passing from one point to another is the same, whatever its *direction;* the path of the ray *b b'*, Fig. 10, is the same, whether it passes from *c' f'*, or in the contrary direction.

13. From § 7 it follows that in Fig. 10 the angles *a* and

a' are equal, and hence the ray b, diverging from cf, will not meet the axis at f, but at $c'f'$; cf and $c'f'$ are *conjugate points*, and each is the *conjugate focus* of the other. The angle a or a' remaining the same, then if cf be further from the lens $c'f'$ will approach it. A ray (c) directed toward the axis will be focussed at $c''f''$, because the angle $a'' = a$; no real conjugate to $c''f''$ exists; but if the ray start fron $c''f''$ it will, on taking the direction c, appear to have come from vf, which consequently is the *virtual focus* of $c''f''$, see § 6.

14. All the foci of concave lenses are virtual. In Fig. 11, a, parallel to the axis, is made divergent (see Fig. 7), its virtual focus being at f; similarly cf is the virtual conjugate focus of the point emitting the ray b.

FIG. 11



Foci of a concave lens.

15. In equally biconvex or biconcave lenses of crown glass *the principal focus* f is at the centre of curvature of either surface of the lens—*i. e.*, $f = r$, the radius; in plano-convex, or concave, lenses $f = 2r$.

16. **Images.** The image formed by a lens consists of foci, each of which corresponds to a point on the object. Given the foci of the boundary points of an object, we have the position and size of its image.

In Fig. 12 the object $a\ b$ lies beyond the focus f. From the terminal point a take two rays, a and a', the former a secondary axis, and therefore unrefracted, the latter par-

allel to the principal axis, and therefore passing after refraction through the principal focus f'. These two rays (and all others which pass through the lens from the point a) will meet at A, the conjugate focus of a. Similarly the focus of the point b is found, and the real inverted conjugate image of $a\ b$ is formed at A B. The relative sizes of $a\ b$ and A B vary as their distances from the lens.

FIG. 12.



Real inverted image formed by a convex lens.

If $a\ b$ be so far off that its rays are virtually parallel on reaching the lens, its image A B will be at f', and very small. If $a\ b$ be at f, its rays will become parallel after refraction, §§ 11 and 12, and form no image. If $a\ b$ lies between f or f' and the lens, the rays will diverge after refraction, and again will not form an image, see Fig. 10, $c''\ f''$.

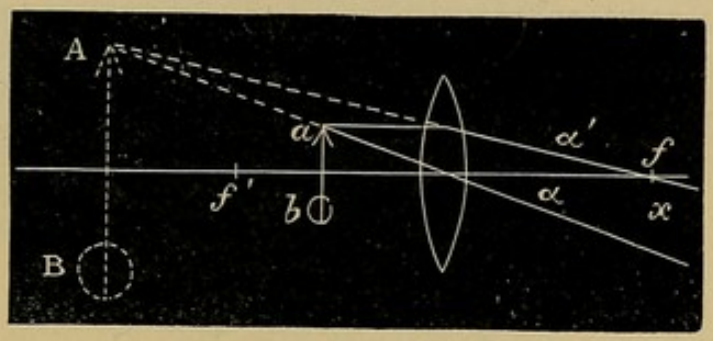
But in the last two cases a virtual image is seen by an eye so placed as to receive the rays. In Fig. 13 two rays from a take after refraction the course shown by a and a', virtually meeting at A, see Fig. 10, vf; and an observer at x will see at A B a virtual, magnified erect image of $a\ b$.

The enlargement in Fig. 13 is greater the nearer $a\ b$ is to f', and greatest when it is at f'. But as A B has no real existence, its apparent size varies with the known, or estimated, distance of the surface against which it is projected. A uniform distance of projection of about 12″ (30 cm.) is

taken in comparing the magnifying power of different lenses.

When *a b* is at *f'*, Fig. 13, we shall find on trial that the image A B can be seen well only by bringing the eye close up to the lens; at a greater distance only part of the image

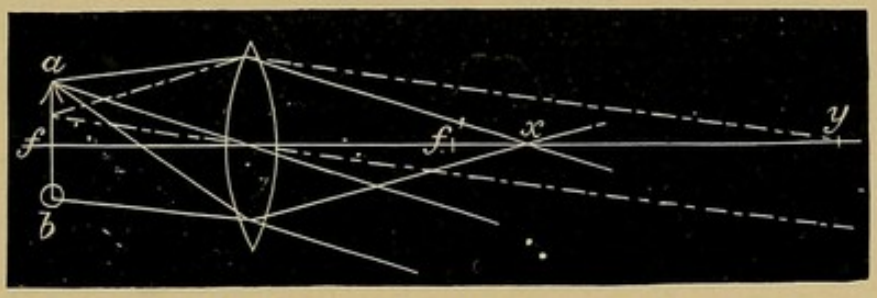
FIG. 13.



Virtual erect image formed by a convex lens.

will be seen, and this part will be less brightly lighted. This is important in direct ophthalmoscopic examination. Thus in Fig. 14 an observer placed anywhere between the lens and *x*, receiving rays from every part of *a b*, will see the whole image. But if he withdraw to *y*, his eye

FIG. 14.



Virtual image; result of observer varying distance of his eye from the lens.

will receive rays only from the central part of *a b*, and will therefore not see the ends of the object.

It is easily shown by similar constructions that the *images formed by concave lenses* are always virtual, erect, and dimin-

ished, whatever the distance of the object, Fig 15. Compare Fig. 11.

17. The size of the image (whether real or virtual) varies with (1) the focal length of the lens, and (2) the distance of the object from the principal focus.

FIG. 15.

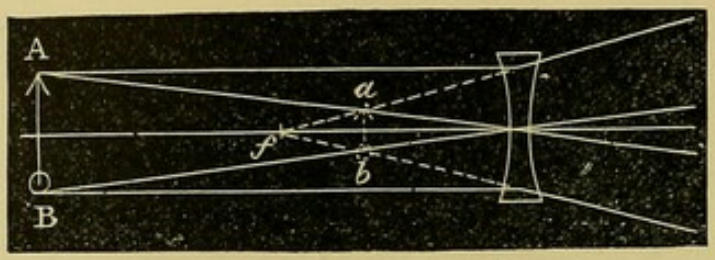


Image formed by a concave lens.

(1) The shorter the focus of the lens, the greater is its effect or the "stronger" it is; *the refractive power of a lens varies inversely as its focal length.*

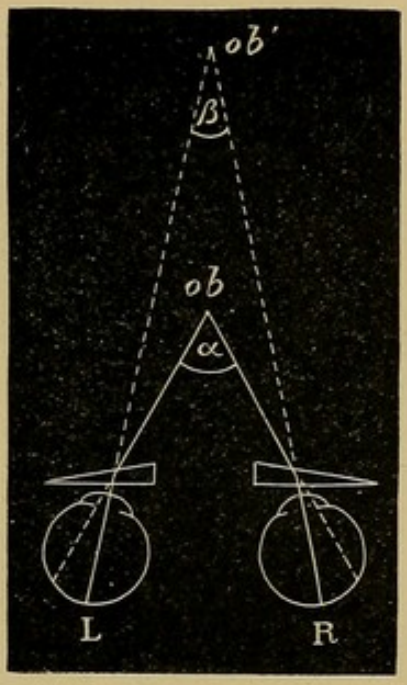
(2) For a *convex* lens, the image, whether real or virtual, is larger—*i. e.*, the effect greater—the nearer the object is to the principal focus, whether within or beyond it.

For a *concave* lens, the image is smaller—*i. e.*, the effect greater—the further the object is from the lens, whether within or beyond the focus.

18. **Prisms.** Any object viewed through a prism seems displaced toward the edge of the prism, and the amount of the displacement varies directly as the size of the refracting angle, §§ 5 and 6. The eye is directed toward the position which the object now seems to take, and this effect may be variously utilized: 1. *To lessen the convergence* of the visual lines without removing the object further from the eyes. In Fig. 16 the eyes, R and L, are looking at the object, *ob*, with a convergence of the visual lines represented by the angle α. If prisms be now added with their edges toward the temples they deflect the light, so that it enters the eyes under the smaller angle β, as if it had come

from *ob'*, and toward this point the eyes will be directed, though the object still remains at *ob*. The same effect is given by a single prism of twice the strength before one

FIG. 16.



Effect of prisms in lessening convergence.

eye, though the actual movement is then limited to the eye in question. If spectacle lenses be placed so that the visual lines do not pass through their centres they act as prisms, though the strength of the prismatic action varies with the power of the lens and the amount of this "decentration."

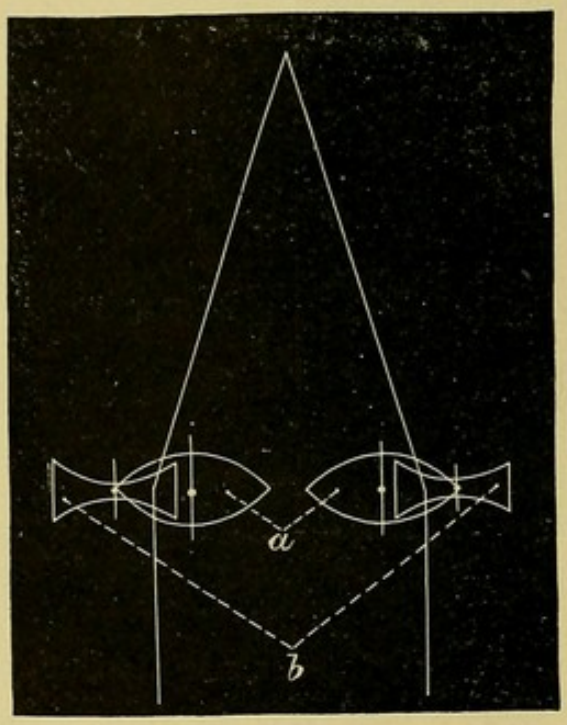
TABLE SHOWING THE PRISMATIC EFFECT OF DECENTRING LENSES (MADDOX).

Amount of Decentration in Millimetres.

Lens.	5 mm.	10 mm.	15 mm.
1 D	17′	35′	52′
2 D	35	1° 9	1° 43
3 D	52	1 43	2 34
4 D	1° 10	2 18	3 26
6 D	1 43	6 26	5 9
8 D	2 18	4 35	6 50

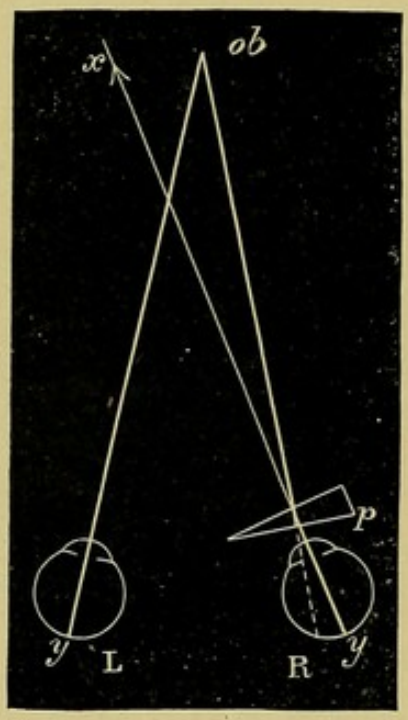
In Fig. 17 the visual lines pass outside the centres of the convex lenses, *a*, and inside those of the concave lenses, *b*. Each pair therefore acts as a prism with its edge outward. 2. To *remove double vision* caused by slight degrees of strabismus. The prism so alters the direction of the rays as to compensate for the abnormal direction of the visual line.

FIG. 17.



Lenses acting as prisms.

FIG. 18.

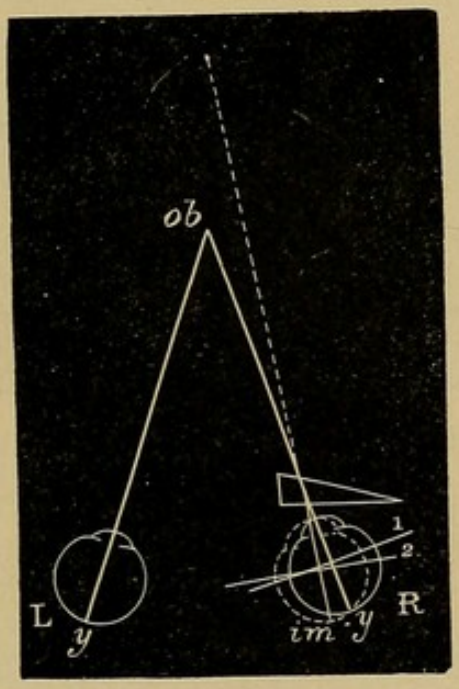


Diplopia removed by prism.

In Fig. 18 R is directed toward *x* instead of toward *ob*, and two images of *ob* are seen, see Chapter XXI. The prism, *p*, deflects the rays to *y*, the yellow spot, and single binocular vision is the result. 3. *To test the strength of the ocular muscles.* In Fig. 19 the prism at first causes diplopia by displacing the rays from the yellow spot, *y*, of the eye, R, see Chapter XXI. By a compensating rotation of the eye (cornea outward), shown in the figure by the change of the transverse axis from 1 to 2, *y* is brought inward to the situation of *im*, the images are fused and single vision restored; the effect of the prism is overcome by the action

of the external rectus. This "fusion power" of the several pairs of muscles may be expressed by the strongest prism that each pair can overcome. The fusion power of the two external recti is represented by a prism of about 8°; that of the two internals by 25° to 50° or more; that of the superior and inferior recti, acting against each other, by only about 3°. 4. *Feigned blindness of one eye* may often be exposed by means of the diplopia, unexpected by

FIG. 19.



Prism used for testing strength of muscle.

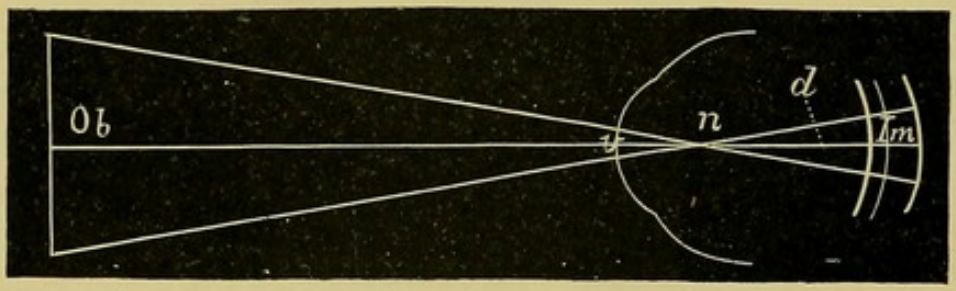
the patient, produced by a prism. The prism should be stronger than can be overcome by any effort—*e. g.*, 8° or 10°, base upward or downward. The patient is best thrown off his guard if the prism be held before the sound eye. If he now exclaims that he sees double, he must of course be seeing with both eyes.

19. **Refraction of the eye.** The eye presents three refracting surfaces—the front of the cornea,[1] the front of the lens,

[1] The posterior surface of the cornea being parallel with the anterior causes no deviation, and the aqueous has the same refractive power as the

and the front of the vitreous; and in the normally formed or emmetropic eye (E.), with the accommodation relaxed, the principal focus, § 11, of these combined dioptric media falls exactly upon the layer of rods and cones of the retina —*i. e.*, the eye in a state of accommodative rest is adapted for parallel rays. The point at which the secondary axial rays, see § 10, Fig. 8, cross, the "posterior nodal point" *n*, Fig. 20, lies, in the normally formed eye, at 15 mm. in front of the yellow spot of the retina, and very nearly coincides with the posterior pole of the crystalline lens. The

FIG. 20.



Visual angle and retinal image. *Ob*, object; *v*, visual angle; *n*, nodal point where the axial rays cross; *d*, distance from *n* to the retina. The position of the retina in different states of refraction is shown by the three curved lines to the right, H. being represented by the line nearest to, and N. by the one furthest from, *n*, while the middle thin line shows the retina in E.

angle included between the lines joining *n* with the extremities of the object, *ob*, is the *visual angle*, *v*. If the distance, *d*, from *n* to the retina remain the same, the size of any image, *Im*, on the retina will depend on the size of the angle, *v*, and this again on the size and distance of *ob*. But if the distance, *d*, alters, the size of the image, *Im*, is altered without any change in *v*. Now the length of *d* varies with the length of the posterior segment of the eye; it is greater in myopia (M.) and less in hypermetropia (H.), and hence the retinal image of an object at a given dis-

cornea. Hence the refractive effect of the cornea and aqueous together is the same as if the corneal tissue extended from the front of the cornea to the front of the lens.

tance is, as the figure shows, larger in myopia and smaller in hypermetropia than in the normally formed eye. The length of d also varies with the position of n, and this is influenced by the positions and curvatures of the several refractive surfaces. n is slightly advanced by the increased convexity of the lens during accommodation, and much more so if the same change of refraction be induced by a convex lens held in front of the cornea: hence convex lenses, by lengthening d, enlarge the retinal image. Concave lenses put n further back, and, by thus shortening d, lessen the image. If the lens which corrects any optical error of the eye be placed at the "anterior focus" of the eye,[1] 13 mm., or half an inch, in front of the cornea, n moves to its normal distance (15 mm.) from the retina, whatever the length of the eye, and the images are therefore reduced or enlarged to the same size as in the emmetropic eye. For definition of astigmatism see Chapter XX.

The length of the *visual axis*, a line drawn from the yellow spot to the cornea in the direction of the object looked at, is about 23 mm. The centre of rotation of the eye is rather behind the centre of this axis, and 6 mm. behind the back of the lens. The focal length of the cornea is 31 mm., and that of the crystalline lens varies from 43 mm. with accommodation relaxed, to 33 mm. during strong accommodation.

20. **The apparent size** of an object depends, in the first place, on the size of its *retinal image*, and this, as already shown, § 19, p. 30, depends upon (*a*) the size of the visual angle, and (*b*) the distance of the retina from the nodal point. It is clear that in Fig. 20 a smaller object placed nearer to the eye or a larger one placed further off might subtend the same angle as Ob, and therefore have a retinal image of the same size. There are, however, other factors contributing to our estimate of the size of objects, espe-

[1] The anterior focus is the point where rays, which were parallel in the vitreous, are focussed in front of the cornea.

cially contrast of light and shade, estimation of distance, and effort of accommodation.

A white object on a black ground looks larger than a black object of the same size on a white ground. The further off an object is judged to be, the larger does it look.[1] The greater the accommodative *effort* used, whatever may be the distance of the object, the smaller does it appear; thus patients whose eyes are partly under the influence of atropine, and presbyopic persons whose glasses are too weak, complain that near objects, if looked at intently for a short time, become much smaller; while when one eye is under the action of eserine, causing spasm of the accommodation, objects appear larger than if held at the same distance from the other eye. Prisms with their bases toward the temples seem to diminish objects seen through them by necessitating excessive convergence of the eyes, the converse of Fig. 16.

The **optical conditions of clear sight** are as follows:

(1) The image must be clearly focussed on the retina—*i. e.*, the retina must lie exactly at the focus of the rays which proceed from the object looked at; (2) it must be formed at the centre of the yellow spot, Chapter II., § 11; (3) it must have a certain size, and this is expressed by the size of the corresponding visual angle, *v*, Fig. 20; with good indoor light *v* must be equal to at least five minutes ($\frac{1}{12}$th of a degree) in order that the form of the image may be perceived; an object subtending any smaller angle, down to about one minute, is still visible, though only as a point of light;[2] (4) the cornea, lens, and vitreous must be clear; (5) the illumination must be sufficient. *Influence of the pupil:* Other things being equal, the larger the pupil the

[1] In bright light, as in the open air, the minimum visual angle is considerably less than 5 minutes.

[2] Apparent distance is also influenced by the color of the object. The chromatic aberration of the eye is said to afford the explanation; rays of different refrangibilities being focussed on slightly different parts of the retina.

worse is the sight, definition being lessened by the spherical aberration caused by the marginal part of the lens, Fig. 9. See "Artificial Pupil."

The smaller the pupil, the less is the spherical aberration (p. 30), and *cæt. par.*, the better the V. Also the smaller the pupil the less is the accommodation needed for near vision. If the pupil be so small as to subtend an angle, "angle of divergence," of not more than five minutes with any point on the object, the object will be clearly seen without accommodation. By calculation it appears that if the pupil had a diameter = 0.66 mm. it would subtend an angle of divergence of five minutes at about 0.5 m. (18″)—*i. e.*, with a pupil of 0.66 mm. print should, in good light, be clearly seen at 18″ without any accommodation. That this is true may be proved by looking at fine print through a hole of the above size in a thin card held as close as possible to the eye.

Numeration of spectacle lenses. Some system of numbering is required which shall indicate the refractive power of the lenses used for spectacles. Two systems are current. In the *first system*, which was till lately universal, the unit of strength is a strong lens of 1″ focal length. As all the lenses used are weaker than this, their relative strengths can be expressed only by using fractions. Thus, a lens of 2″ focus, being half as strong as the unit, § 17, 1, is expressed as $\frac{1}{2}$; a lens of 10″ focus is $\frac{1}{10}$; of 20″ focus $\frac{1}{20}$; and so on. The objections are, that fractions are inconvenient in practice; that the intervals between the successive numbers are very unequal; and that the length of the inch is not the same in all countries, so that a glass of the same *number* has not quite the same focal length when made by the Paris, English, and German inches respectively.[1] In the *second system*, which has almost displaced the old one, the metrical scale is used, the unit is a weak lens of 1 metre

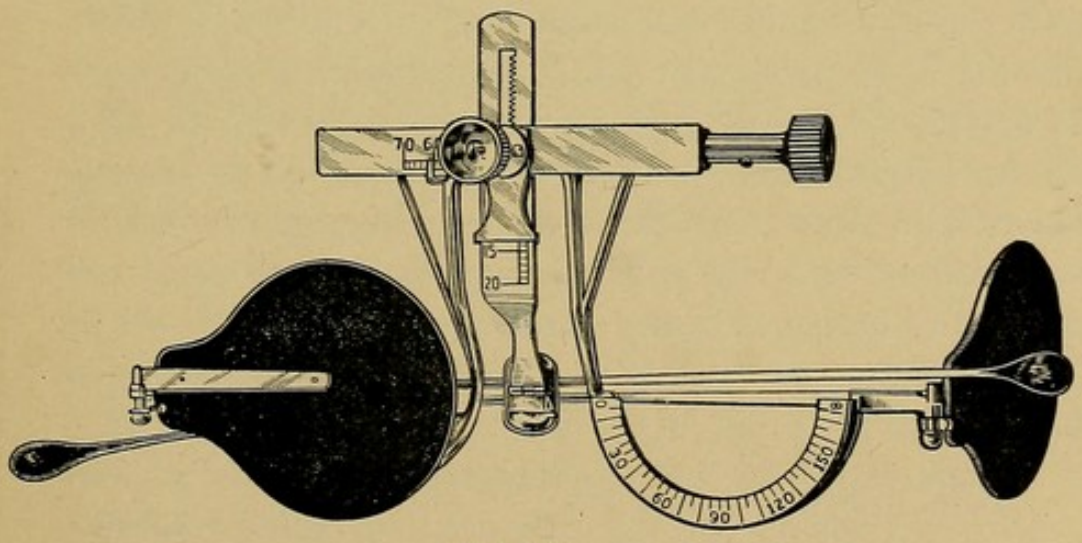
[1] 1″ English = 25.3 mm., 1″ French = 27 mm., 1″ Austrian = 26.3 mm., 1″ Prussian = 26.1 mm.

(100 cm.) focal length, known as a dioptre (D.), and the lenses differ by equal refractive intervals. A lens twice as strong as the unit, with a focal length of half a metre (50 cm.), is 2 dioptres (2 D.), a lens of ten times the strength, or one-tenth of a metre focus (10 cm.), is 10 D., and so on. The weakest lenses are 0.25, 0.5, and 0.75 D., and numbers differing by 0.5 or 0.25 D. are also introduced between the whole numbers. A slight inconvenience of the metrical dioptric system is that the number of the lens does not express its focal length. This, however, is obtained by dividing 100 by the number of the lens in D.; thus the focal length of 4 D. $= \frac{100}{4} = 25$ cm. If it be desired to convert one system into the other, this can be done, provided that we know what inch was used in making the lens whose equivalent is required in D. The metre is equal to about 37″ French and 39″ English or German; a lens of 36″ French, No. 36 or $\frac{1}{36}$ old scale, or of 40″ English or German, No. 40 or $\frac{1}{40}$, is very nearly the equivalent of 1 D. A lens of 6″ French ($\frac{1}{6} = \frac{6}{36}$) will therefore be equal to 6 D.; a lens of 18″ French ($\frac{1}{18} = \frac{2}{36}$) = 2 D., etc.; a lens of 4 D. $= \frac{4}{36} = \frac{1}{9}$—*i. e.*, a lens of 9″ French, etc.

The following lenses are used for spectacles, and are, therefore, necessary in a complete set of trial glasses. The first column gives the number in D., the second the focal length in centimetres, the third the approximate numbers on the French inch scale, the denominator of each fraction showing the focal length in French inches. It will be seen that some metrical lenses have no exact equivalents on the inch system. In the following table, and throughout the book, convex lenses are indicated, according to custom, by the + sign; concave lenses, by the — sign.

1. D. (Dioptres.)	2. Focal Length in cm.	3. No. and Focal Length in Paris inches.	1. D. (Dioptres.)	2. Focal Length in cm.	3. No. and Focal Length in Paris inches.
0.25	400		5	20	$\frac{1}{7}$
0.5	200	$\frac{1}{72}$	5.5	18	
0.75	133	$\frac{1}{50}$	6	16	$\frac{1}{6}$
1	100	$\frac{1}{36}$	7	14	$\frac{1}{5}\frac{1}{2}$
1.25	80	$\frac{1}{30}$	8	12.5	$\frac{1}{4}$
1.5	66	$\frac{1}{24}$	9	11	$\frac{1}{4}$
1.75	57	$\frac{1}{22}$	10	10	$\frac{1}{3}\frac{1}{2}$
2	50	$\frac{1}{18}$	11	9	
2.25	44	$\frac{1}{16}$	12	8.3	$\frac{1}{3}$
2.5	40	$\frac{1}{14}$	13	7.7	
2.75	36	$\frac{1}{13}$	14	7	$\frac{1}{2}\frac{3}{4}$
3	33	$\frac{1}{12}$	15	6.7	$\frac{1}{2}\frac{1}{2}$
3.5	28	$\frac{1}{10}$	16	6.2	$\frac{1}{2}\frac{1}{4}$
4	25	$\frac{1}{9}$	18	5.5	$\frac{1}{2}$
4.5	22	$\frac{1}{8}$	20	5	

FIG. 21.



Trial-frame.

To ascertain the refraction, the lenses are placed before the eye under examination in a trial-frame, Fig. 21. This

apparatus is constructed of metal, and is so arranged that the lenses are fitted into a series of grooves in a half-circle before the eye. For convenience in ascertaining the axis of the astigmatism the degrees are marked on a dial on the outer aspect of the half-circle containing the lenses.

Prisms are numbered by their angle of refraction, which is (p. 22) about double the angle of deviation; another method is to name the prism by the number of degrees of deviation which it produces; to indicate that degrees of deviation are meant the letter *d* should be used; thus prism 2° *d* indicates that the prism produces a deviation of 2° (Maddox). Prisms cannot be used as spectacles of a greater strength than about 4° *d* in each eye on account of the dispersion of light which they produce.

CHAPTER II.

EXTERNAL EXAMINATION OF THE EYE.

It is very important that a systematic observation of all parts of the eye and its adnexa should be made in every case; and that nothing should escape his attention, the student is advised to accustom himself to observe some such plan of examination as the following:

1. **The Lids.**—The appearance of the skin, the width of the palpebral fissure, and the condition of the edges of the lids and of the cilia should be carefully noted. The puncta should be examined; and if obstruction in the lachrymal passages be suspected, gentle pressure should be made over the sac with the finger, with a view to expressing any retained contents.

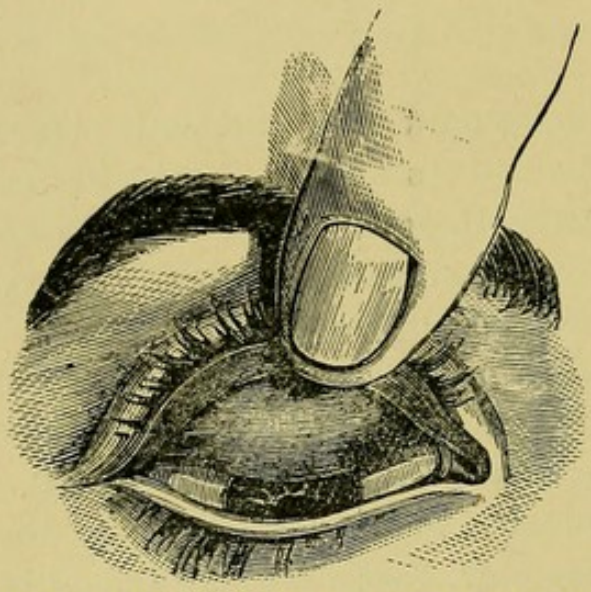
2. **The Conjunctival Cul-de-sac.**—The degree of vascularity of the tarsal as well as of the bulbar mucous membrane should be ascertained, and the presence of granulations or abnormal secretion. The upper lid should be everted by the surgeon grasping the ciliary border with the thumb and index-finger of his left hand, while he depresses the upper edge of the tarsus with a probe or the forefinger of his right hand, the patient being requested to look fixedly downward.

3. **The Eyeball.**—The position of the globe in the orbit, and its size and relationship to the fellow eye, should be carefully noted.

Exophthalmos (proptosis) or protrusion of the eyeball: enlargement of the eyeball. Unequal prominence of the two eyes is best ascertained by seating the patient in a

chair, standing behind him, and comparing the summits of the two cornea with each other, and with the bridge of the nose, or the line of the eyebrows. It can also be ascertained by placing the straight edge of a card from the

FIG. 22.



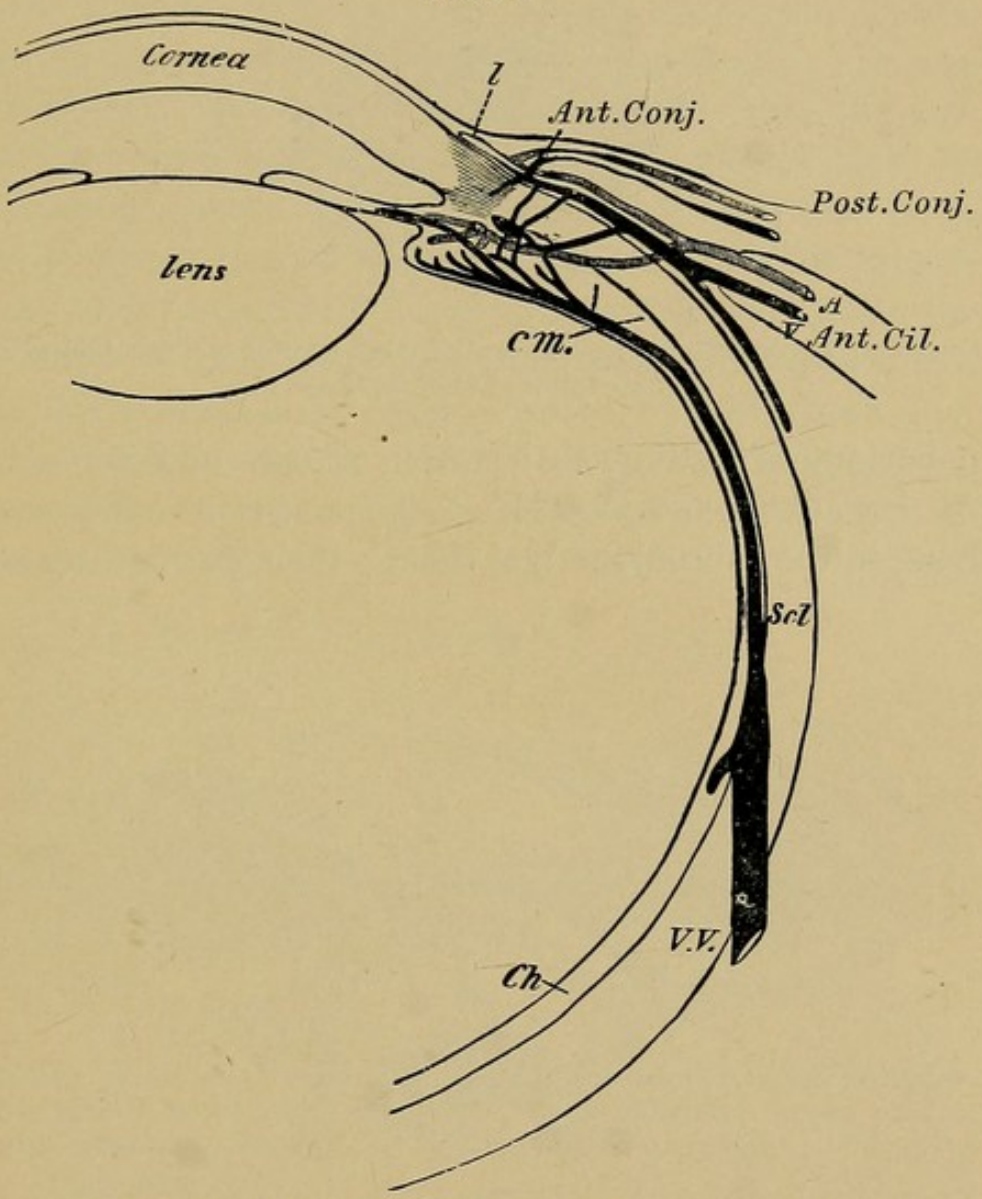
Method of holding the upper eyelid. (WELLS.)

eyebrow to the prominence of the cheek below the eye, and measuring the distance of the cornea from the card on the two sides. The appearance of prominence or recession, as seen from the front, depends very much on the quantity of sclerotic exposed; thus, slight ptosis gives a sunken appearance to the eyes, and in slight cases of Graves' disease the proptosis seems to increase when the upper lids are spasmodically raised. It is to be remembered that real prominence of the eye may depend on enlargement of the eyeball—myopia, staphyloma, intraocular tumor—as well as on its protrusion, and that if only one eye be myopic the appearance will be unsymmetrical. Decided proptosis may follow tenotomy or paralysis of one or more ocular muscles.

Enophthalmos, or *retraction of the eyeball*, sometimes follows wasting of the adipose tissue of the orbit, conse-

quent upon severe blows with much extravasation of blood (see p. 32). In hypermetropia, in which the eyeball is too short, and in the cases of paralysis of the cervical sympathetic, the eye often looks sunken.

FIG. 23.

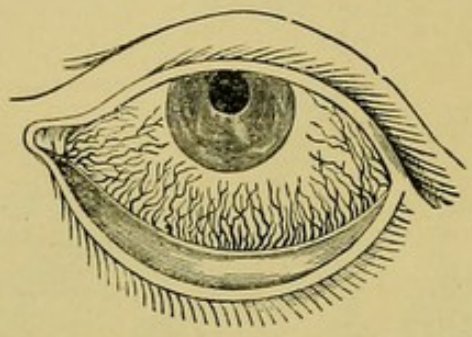


Vessels of the front of the eyeball. *c.m.* Ciliary muscle. *Ch.* Choroid. *Scl.* Sclerotic. *V.V.* Vena vorticosa, *l.* Marginal loop-plexus of cornea. *Ant.* and *Post. Conj.* Anterior and posterior conjunctival vessels. *Ant. Cil. A.* and *V.* Anterior ciliary arteries and veins. (Simplified and altered from LEBER.)

4. Information derived from the bloodvesssls visible on the surface of the eyeball. Three systems of vessels have

to be considered in disease; but most of them are too small to be easily seen in health. 1. The vessels proper to the conjunctiva, *posterior conjunctival vessels*, in which it is not

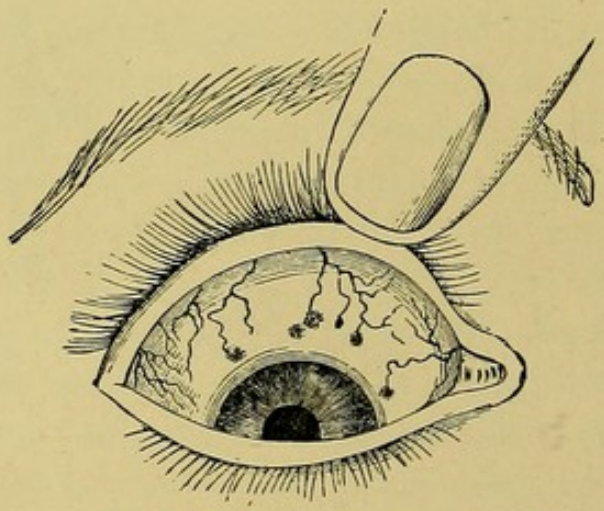
FIG. 24.



Conjunctival congestion (engorgement of the posterior conjunctival arteries and veins. (After GUTHRIE.)

important to distinguish between arteries and veins, Fig. 23, *Post. Conj.*, and Fig. 24. 2. The *anterior ciliary vessels*, lying in the subconjunctival tissue; their perforating arte-

FIG. 25.

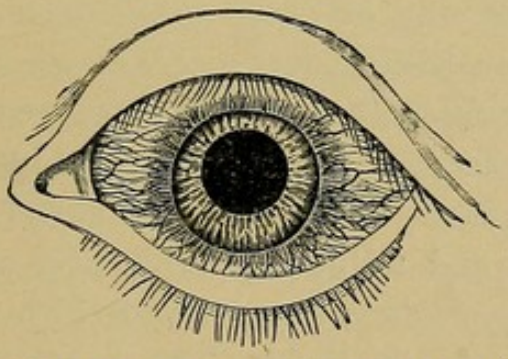


Congestion of the perforating branches of the anterior ciliary arteries. (DALRYMPLE.) The dusky spots at the seats of perforation are often seen in dark-complexioned persons.

rial branches supply the sclerotic, iris, and ciliary body, their veins receive blood from Schlemm's canal and the ciliary body. The perforating branches of the *arteries*,

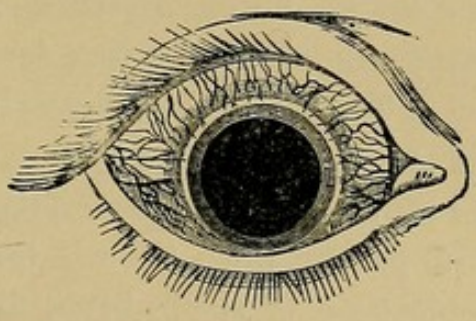
Fig. 23, A, are seen in health as several comparatively large tortuous vessels which stop short about $\frac{1}{12}''$ or $\frac{1}{8}''$ from the corneal margin, Fig. 25; their very numerous, small, non-perforating (episcleral) branches are invisible in health, but form, when distended, a pink zone of fine, nearly straight, very closely-set vessels round the cornea, Fig. 23, A, and Fig. 26, "ciliary congestion," "circum-corneal zone," see Iritis and Diseases of Cornea; the perforating *veins* are very small, but more numerous than the perforating arteries, Fig. 23, v, and their episcleral twigs form a closely-meshed network, Fig. 27. 3. The vessels proper to the margin of the cornea and immediately adjacent zone of conjunctiva, *anterior conjunctival vessels*, and their *loop-plexus on the corneal border*, Fig. 23, *l*, and Fig. 59; by these numerous minute branches, which are offshoots of the anterior ciliary vessels, Systems 1 and 2 anastomose.

FIG. 26.



"Ciliary congestion," engorgement of episcleral twigs of anterior ciliary arteries. (After DALRYMPLE.)

FIG. 27.



Congestion of anterior ciliary veins, episcleral venous plexus. (After DALRYMPLE.)

Speaking generally, congestion composed of (1) tortuous, bright brick-red vessels moving with the conjunctiva when it is slid over the globe, and least intense just around the cornea, Fig. 24, indicates a pure conjunctivitis, and is usually accompanied by muco-purulent or purulent discharge. (2) A zone of pink congestion surrounding the cornea, and

formed by small, straight, closely set, parallel vessels, radiating from the cornea, and not moving with the conjunctiva, anterior ciliary *arterial* twigs, Fig. 26, points to irritation or inflammation of the cornea or iris. A more scanty zone of dark or dusky color, Fig. 27, which, when severe, is finely reticulated, *episcleral venus plexus*, often points to glaucoma, but may accompany other diseases, especially in old people. Congestion in the same region, more deeply seated, and of a peculiar lilac tint, especially if unequal in different parts of the zone, shows cyclitis or deep scleritis. (3) Congestion in the same zone also composed of small, superficially placed, bright red vessels, often encroaching a little on the cornea, *anterior conjunctival vessels* and *loop-plexus of cornea*, Fig. 59, shows a tendency to irritable corneal inflammation, which is often superficial. Localized or fasciculated congestion generally points to phlyctenular disease, Figs. 51 and 52. Although in the severe forms of all acute diseases of the front of the eye these types of congestion are usually mixed and but imperfectly distinguishable, much information may often be derived from attention to the leading forms described.

5. **The Cornea.**—It must be ascertained whether this membrane be transparent or clouded, and whether its curvature is regular. To detect irregularity of the corneal surface, the patient faces the window and follows with his eyes an object—*e. g.*, the uplifted finger—held about 18″ from him and moved slowly in different directions. The image of the window reflected from the cornea will become distorted or broken as it passes over any irregularity, such as an abrasion or ulcer. Loss of surface of the corneal epithelium may be easily demonstrated by placing a drop of a solution of fluorescin into the eye; this stains the surface from which the epithelium is removed, but leaves the rest of the cornea clear. Finer changes in the cornea are best studied by oblique illumination or by a lens of high mag-

nifying power, such as a Hartnack, or through the binocular magnifying lens of Jackson.

The anterior chamber should be studied especially regarding its depth and the presence of any exudate in it.

6. **The Iris.**—The color of the iris should be compared with that of the fellow eye. Occasionally the two irides, although healthy, differ in color, one being blue or gray, the other brown or greenish; more frequently a large sector-shaped patch of dark color occupies part of the iris of one eye. Small pigmented spots are often seen on the iris. If the iris of an inflamed eye looks greenish, that of its fellow being blue, we should suspect iritis; and if the iris of a defective eye be different from its fellow, some morbid change should be suspected. Chapter VIII.

7. **The pupils** are to be examined as to their equality, size in ordinary light, mobility, and form. The pupils are often large and inactive, and sometimes oval, in amaurotic patients, in glaucoma, and in paralysis of the circular fibres of the iris, supplied by the third nerve. They may be too large, though active, in myopia and in conditions of defective nerve-tone. Wide, recent dilatation of one pupil or both, with dimness of sight but without ophthalmoscopic signs of disease, is usually traceable to atropine or belladonna, used by accident or design. When very small the pupil is seldom quite round.

The size of the pupil is best obtained by the pupillometer devised by Hirschberg. This consists of a glass slide, which is graduated in millimetres, and has marked upon it in addition a series of circles ranging from 1 to 10 mm. in diameter. The instrument is held close to the eye under examination, and the circle readily found which corresponds to the diameter of the pupil.

8. **The Lens.**—Opacities in the lens are often visible to the naked eye, but they are best studied by oblique illumination or by the ophthalmoscope. The observer should

not be misled and suspect the presence of cataract by the gray reflex which is frequently emitted from senile lenses.

The centre of the pupil usually lies a little to the nasal side of the corneal centre.[1] The pupils should be round, and, when equally lighted, equal in size. When one eye is shaded its pupil should dilate considerably, and on exposure contract quickly to its former size, *direct reflex action*; during this trial the other pupil will act, but to a much less extent, *indirect reflex action.* The pupils contract when the gaze is directed to a near object (say 6″ distant), *i. e.*, during accommodation and convergence, and dilate in looking at a distant object; but the range of this *associated action* is much less than that of the reflex action. The pupil dilates when painful impressions are made on the sensory nerves of the skin, *e. g.*, by the faradic brush or by pricking with a pin. The pupils may be motionless to light and shade from iritic adhesions (Chapter VIII.) or from atrophy of the iris in glaucoma or other local disease; such conditions should be carefully noted or excluded. Reflex action is lost when the eyes are blind from disease of the optic nerves or retinæ; if only one eye be blind, the direct action of the pupil is lost in that eye, but (unless there be disease of the third nerve) its indirect action is much increased. When one eye is blind the pupil is often rather larger than that of the other. Reflex action may also be lost without any affection of sight, and *without loss of associated action.* Chapters XXI. and XXIII.

Permanent inequality of the pupils without disease, either of eyes or of nervous system, is rare, but temporary dilatation of one pupil is not uncommon. When very active pupils are suddenly exposed after being shaded they often oscillate for a few seconds before settling, and finally re-

[1] This eccentricity varies in degree and exact position in different persons. Compare Irregular Astigmatism.

main a little larger than at the first moment of exposure. Considerable differences in the action of the pupils, both in *range* and *rapidity*, are compatible with health; in general, however, the pupils become smaller, and lose both in range and rapidity of action with advancing years; atropine also often causes only partial dilatation in old people. Marked inactivity, with small size, should excite suspicion of spinal or cerebral disease (Chapter XXIII.). The pupils are smaller whenever the iris is congested, whether this be a merely local condition, *e. g.*, in abrasion of cornea, or form part of a more general congestion, as in typhus fever[1] and in plethoric states, or be caused by venous obstruction, as in mitral regurgitation and bronchitis. They are large in anæmia, in conditions, such as aortic insufficiency, where the systemic arteries are badly filled, and during rigors; irritation of the sympathetic nerve in the neck is an occasional cause of mydriasis. Chapter XXI.

9. **The mobility of the eyeball** may be impaired in any or every direction, and in any degree. Commonly only one eye is affected. First, to test the lateral and vertical movements, direct the patient with both eyes open to look successively toward, or follow a pencil or finger moved in, each of the four directions, up, down, right, and left; next, to test the power of convergence, he looks at the object held vertically in the middle line, rather below the horizontal, and gradually approached from 2′ to about 6″. In each position we must notice both eyes; thus, when the patient looks to his right we have to note the outward movement of his right and the inward movement of his left. The fixed marks for the inward and outward movements are the inner and outer canthi, and as the apparent range of movement judged in this way varies a little in different

[1] The small pupil of typhus and the frequently large pupil of typhoid are ascribed by Murchison to the differences in the vascularity of the iris in these diseases. Continued Fevers, p. 541.

people, the corresponding movements of the two eyes should always be compared. In looking strongly outward the corneal margin does not in all persons quite reach the outer canthus, but it should always reach the inner canthus during inward rotation. In children and stupid people the movements are often defective from inattention. In very myopic eyes the movements are somewhat defective in all directions. The vertical movements are best shown by noting the position of the cornea in relation to the border of the lower lid; the border of the upper lid is less trustworthy, since there may be some ptosis or other cause of inequality between the two sides.

The range of movement of the eye, "field of fixation," or "field of direct vision," can be measured on the perimeter in the same way as the ordinary field of "indirect vision." The test-object, *e. g.*, a word of small print, moved along the various meridians from the centre toward the periphery, is followed by the eye under examination until it can no longer be read—*i. e.*, until the visual axis can no longer be directed to it. A coarse test-object would be recognized by parts of the retina away from the yellow spot, and must, therefore, not be used. In this way it is found that the normal range of movement of the eye extends through about 45° in each direction from the centre. The state of mobility of the eye, and the progress, in cases of ocular paralysis, may be accurately recorded in this way.[1]

10. **To estimate the tension of the eyeball** (T.), the patient looks steadily down, and gently closes the eyelids; the observer then makes light pressure on the globe through the upper lid, alternately with a finger of each hand as in trying for fluctuation, but much more delicately. The fingertips are placed very near together, and as far back over the sclerotic as possible, not over the cornea. The pressure

[1] For further details consult a paper by Landolt in Trans. Internat. Med. Congress, London, 1881, vol. iii. p. 25.

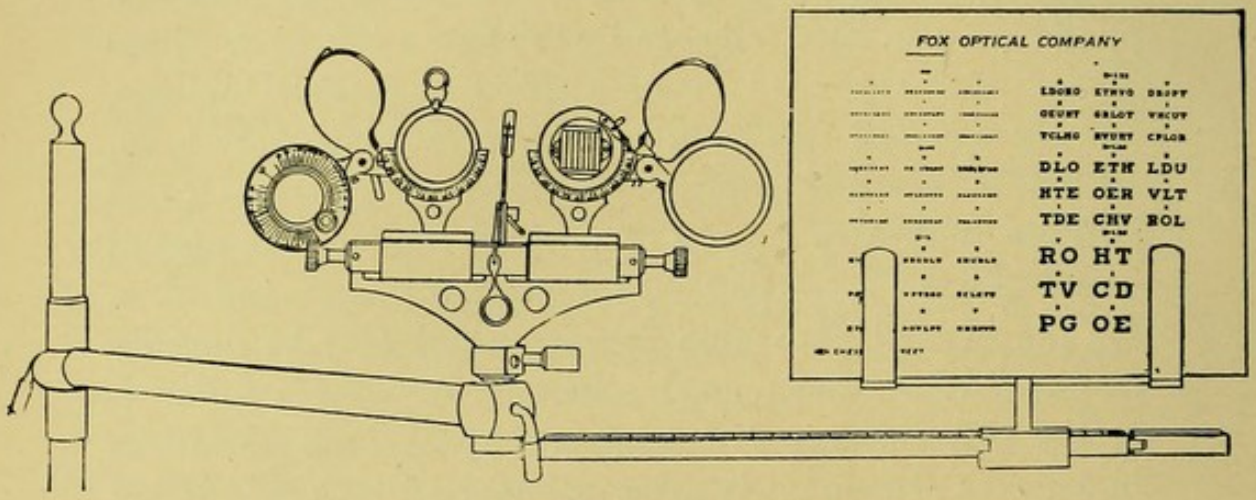
must be gentle, and be directed vertically *downward, not backward.* It is best for each observer to keep to one pair of fingers, not to use the index at one time and the middle finger at another. Patient and observer should always be in the same relative position, and it is best for both to stand and face one another. Always compare the tension of the two eyes. Be sure that the eye does not roll upward during examination, for if this occur a wrong estimate of the tension may be formed. Some test both eyes at once with two fingers of each hand. Normal tension is expressed by T. n. Recognizable increase and decrease are indicated by the + or — sign, followed by the figure 1, 2, or 3. Thus T. + 1 means decided increase; T. + 2, greater increase, but the eye can still be indented; T. + 3, eye very hard, cannot be indented by moderate pressure; T.— 1 — 2 — 3 indicate successive degrees of lowered tension. A note of interrogation (T. ? + or ? —) for doubtful cases, and T. n. for the normal, give nine degrees which may be usefully distinguished. Even good observers sometimes differ as to the minor changes of tension. Apart from variations in delicacy of touch it is to be remembered that eyes deeply set in the orbits are more difficult to test, and that T. in a few cases really does change at short intervals—*e. g.*, within half an hour. Increase in the rigidity of the sclerotic, which often occurs in old age; or in its thickness, as the result of disease, may increase the apparent tension, though the internal pressure may be normal or even too low. When an eye contains bone it feels like wood covered with wash-leather.[1]

The student has proceeded thus far without the aid of instruments other than a convex spherical lens. To complete the functional examination of the eye it is necessary

[1] Plates of bone, sometimes joined so as to form a cup, are not uncommonly found on the inner (retinal) surface of the choroid in eyes which have been long blind from iridochoroiditis.

to have recourse to more or less complicated apparatus. It has become the custom in America, at this stage of the examination, to seat the patient in front of a phorometer, Fig. 28. This is an instrument especially constructed to measure the relative strength of the ocular muscles. In addition to a Maddox rod (see page 51) and rotary prisms which are placed before each eye for this purpose, the instrument is provided with cells to carry test-lenses, so that the refraction of the eye may be determined without the employment

FIG. 28.



of the old-fashioned trial-frame. The first step in the examination is the determination of the acuteness of vision.

11. **Testing the acuteness of sight.** By acuteness of sight (V.) is meant the power of distinguishing *form*, and, as commonly used, the term refers only to the centre of the visual field, the peripheral part of the retina having a very imperfect power of distinguishing form and size. V. varies considerably in different persons whose eyes are normal. It is said to diminish somewhat in old age, without disease of the eyes (Donders). The standard taken as normal is the power of distinguishing square letters that subtend a visual angle of five minutes, Fig. 20 and p. 31, the limbs of which are of uniform thickness, each limb subtending an angle of one minute (Snellen's Test Types). The types

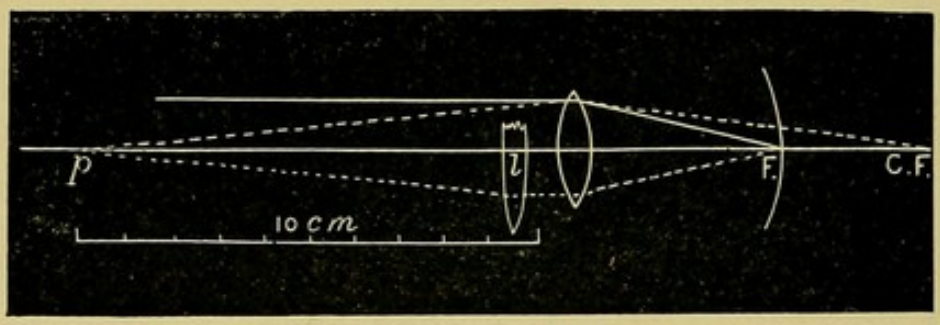
are made of various sizes, each being numbered according to the distance, in feet or metres, at which it subtends a visual angle of five minutes. Thus, No. 6 subtends this angle at 6 m., No. 3 at 3 m., No. 1 at 1 m., etc. Numerically, acuteness of vision is expressed by a fraction, of which the denominator is the number of the type D, and the numerator the greatest distance (*d*) at which it can be read, $V = \frac{d}{D}$: if No. 6 is read at 6 m. $\frac{d}{D} = \frac{6}{6}$ or 1—*i. e.*, V is normal; if only No. 18 can be read at 6 m. $\frac{d}{D} = \frac{6}{18}$; if only 60, then $\frac{d}{D} = \frac{6}{60}$. Any distance greater than about 3 m. may be selected for this test—*i. e.*, No. 3 read at 3 m., or No. 5 at 5 m., generally shows the same acuteness as No. 6 read at 6 m. But at distances less than 3 m. the accommodation comes into play, and the illumination is often brighter; hence No. 1 at 1 m. $(\frac{1}{1})$ does not necessarily show the same state of sight as No. 6 at 6 m. $(\frac{6}{6})$. It is therefore best, by recording the fractions unreduced, to indicate the distance at which the test was used. For testing near vision, Snellen's types are thought by some to be practically inferior to those of Jaeger and others, in which the letters have the form and proportions found in ordinary type. See Appendix. If V. be very bad (less than $\frac{6}{60}$ or $\frac{1}{10}$), it may be expressed accurately enough by noting the distance at which the outspread fingers can be counted when exposed to a good light and against a dark background. Below this point we can still distinguish good from bad, or uncertain, perception of light and shade (*p. l.*), by alternately exposing and shading the eye with the hand, without touching the face.

In using the test types it is necessary to insure that the illumination shall not fall below a certain level; it has been found by Snellen that if it be reduced below 20 metre candles[1] the acuteness of vision rapidly declines. Each eye should be tested separately.

[1] Strictly from a point about ½″ in front of the cornea, since the glass cannot be placed upon the eyeball.

12. **Accommodation** (Acc.) is tested clinically by measuring the nearest point (*punctum proximum*, *p.*) at which the smallest readable type (Snellen's 0.5 or Jaeger's 1) can be clearly seen. This type being carried in a bracket on an arm of the phorometer, which is graded in centimetres. The *region* of accommodation is the space in which it is available, see Presbyopia. The *amplitude*, *power*, or *range* of Acc. is expressed in terms of the convex

FIG. 29.



Accommodation represented by a convex lens.

lens, whose focal length = the distance from the cornea[1] to *p.*, this being the lens which adapts V. in an eye without Acc. from the farthest point of distinct vision (*punctum remotissimum*, *r.*) to *p.* Thus in Fig. 29 let *p.* be at 10 cm.; if Acc. be then relaxed, *i. e.*, the eye be adapted for parallel rays, the rays from *p.* will be focussed at C. F., behind the retina; but V. will again be clear at 10 cm. if a lens, *l*, of 10 cm. focus (= 10 D., see p. 42) be held close to the cornea; because the rays from *p* will be made parallel by *l* before entering the eye (Chapter I., §§ 11 and 12), and will therefore be focussed on the retina.

Convergence of the visual axes upon a point at any given distance is usually associated with accommodation for the same distance. The two functions can, however,

[1] A metre candle (m.c.) is the light given by a standard candle at one metre distance (Snellen: Bowman Lecture, 1896).

be somewhat dissociated to an extent that varies with age and in different persons; *i. e.*, Acc. can be either relaxed a little or increased a little, without changing any given degree of convergence; this independent portion is known as the *relative accommodation.*

13. **Balance of External Eye Muscles.**—The purpose of the various tests for the determination of ocular muscle balance is to destroy the desire to fuse the retinal images in both eyes by changing the image of one eye. This is best accomplished by means of the Maddox rod, Fig. 30, which consists of a series of rods of glass conveniently

FIG. 30.



The Maddox rod.

adjusted in a metallic disc, and so adjusted in the phorometer employed by the Editor that it may be rotated into the vertical and horizontal positions with great accuracy.

The patient is seated before the phorometer, and is told to regard a small point of light or a candle-flame 5 m. away. The rod is then swung into a vertical position before the eye with best vision; and if the horizontal streak of light which is projected upon the retina by means of the cylindrical action of the rod passes through the unaltered flame seen by the other eye, there is said to be vertical muscle balance, or *orthophoria;* if, on the other hand,

the streak deviates higher or lower than the light, the condition is designated as *hyperphoria*, or the tendency of one visual axis to turn above the other. The rod is now turned into the horizontal axis, and a vertical streak obtained. Should this pass through the flame, *lateral orthophoria* is said to exist. Should, however, the streak be displaced toward the same side as that before which the rod is held, convergence of the visual axes, or *esophoria*, is said to be present; *exophoria*, or divergence of the visual axis, when the streak is on the opposite side.

The degree of the *heterophoria*, the term used to express any latent ocular deviation, is measured by the prism required to bring the images into the normal relations of orthophoria.[1]

The Maddox test for the reading distance consists in placing a prism of 8° base up or down before one eye, while the gaze is directed at an arrow, printed on a card which is adjusted on the arm of the phorometer at 40 cm. from the eyes, the degree of the deviation produced by the prism being readily ascertained by rotary prisms before the eyes.

Having ascertained the latent deviations, it now becomes necessary *to measure the strength of the eye muscles in rotating the eyes.* For this purpose the eyes are directed toward the flame, which is still held at their level, 5 m. distant, and the rotary prisms swung into position before the eyes, with their bases in. They are then slowly rotated until the patient sees two flames, when the reading of the prism is noted and the power of the rectus externi—*i. e.*, the *abducting* power—elicited. The prisms are then rotated so that their bases are out, and the reading of the prisms noted when double vision is once more obtained, eliciting the

[1] Esotropia and exotropia are names which have been introduced by Stevens to designate actual deviations of the eyes, and to replace the older terms of convergent and divergent strabismus respectively.

adducting power, or that of the rectus interni. To ascertain the strength of the vertical muscles, *supra* and *infra duction*, the prisms are rotated into vertical positions.

It has been found after many observations that normally abduction ranges from 6° to 8°, adduction from 16° to 30°, and *supra* and *infra duction* from 2° to 3°. If these ratios do not obtain in any given case, heterophoria undoubtedly exists.

14. **The Ophthalmometer.**—This instrument has been

FIG. 31.



devised to obtain the measurements of the radius of curvature of the cornea, and consists of a telescope mounted

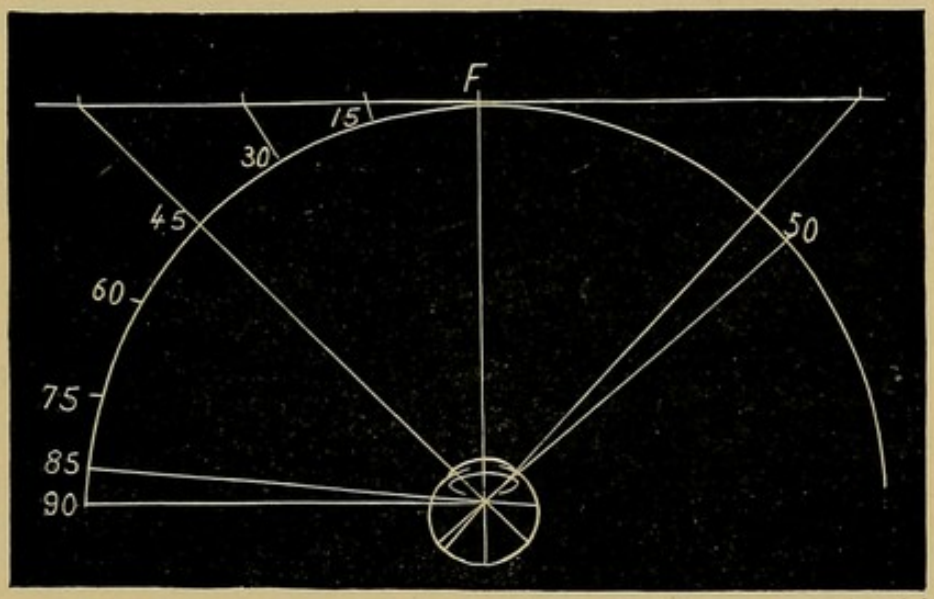
upon a tripod, which can be moved laterally, higher or lower or backward or forward, to obtain the proper focus of the observed eye. The cornea is viewed through a double refracting prism contained in the telescope, which produces a double image, and the measure of the displacement which occurs after the strength of the prism has been altered sufficiently to bring the images into contact, and correspondingly to the size of the corneal image, represents the amount of the astigmatism. The amount and axis of the corneal astigmatism may be usually accurately obtained by means of this instrument, but glasses should never be prescribed from it to the exclusion of the final test—*i. e.*, the trial-lenses.

15. **The field of vision** (F) (properly, *of indirect vision*) is the entire surface from which, at a given distance, light reaches the percipient part of the retina, the eye being stationary, Fig. 32. If each part of the field be equidistant from the part of the retina to which it corresponds, the field will be hemispherical, with its inner or concave surface toward the eye; it may, however, be projected on to a flat surface, and for many clinical purposes this is sufficient. For roughly testing the field—*e. g.*, in a case of chronic glaucoma, or of atrophy of optic nerve, or of hemianopsia—the following is generally enough. Place the patient with his back to the window; let him cover one eye, and look steadily at your eye or nose, as a centre, from a distance of 18″ or 2′. Then hold up your hands with the fingers spread out in a plane with your face, and ascertain the greatest distance from the central point at which they remain visible when moved in various directions—up, down, in, out, and diagonally. The patient must look steadily at the face, and *not allow his eye to wander* after the moving fingers.

A more exact method is to make the patient gaze, with one eye covered, at a white mark (the "fixation spot")

on a large blackboard at a distance of 12″ or 18″, and to move a piece of white chalk set in a long black handle, from various parts of the periphery toward the fixation spot, until the patient exclaims that he sees something white. If a mark be made on the board at about eight such peripheral points, a line joining them will give, with fair accuracy, the boundary of the visual field if this be not larger than 45° in any direction; but beyond that angle the object, if on a flat surface, will be much too far

FIG. 32.



Field of vision with radius of 12″, projected up to 45° on to a flat surface two feet square. F, fixation spot.

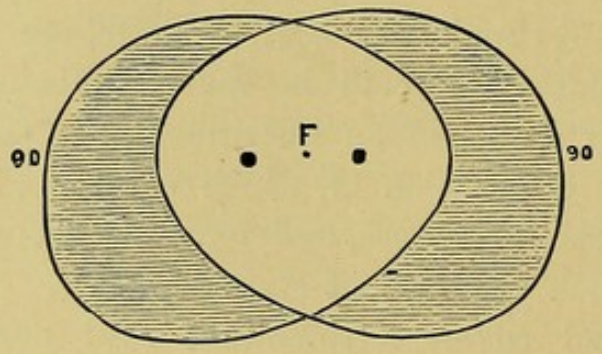
from the eye to make the test accurate, see Fig. 32. A true map, unless the field be much contracted, can be made only by means of an instrument, the perimeter, see appendix for description of, which consists essentially of an arc marked in degrees, and movable around a central pivot on which the patient fixes his gaze. Thus measured the field covers a somewhat oval portion of the hemisphere, the smaller end being upward and inward, Fig. 33. From the fixation point it extends 90° or more in the outward direction, but only about 65° or rather less

FIG. 33.



Field of vision of right eye as projected by the patient on the inner surface of a hemisphere, the pole of which forms the object of regard (half-diagrammatic). T, temporal; N, nasal side. W, boundary for white; B, for blue; R, for red; G, for green. (LANDOLT.)

FIG. 34.



Binocular field of vision. The white part is the portion common to the two eyes—*i. e.*, possessing binocular vision; the shaded (temporal) part shows the portion in which binocular vision is wanting. F. Fixation point. The two blind spots are marked by round spots. (Simplified, after FÖRSTER.)

inward, upward, and downward. The visual fields of the two eyes overlap only at their inner and central parts, so that binocular vision is impossible in the outer part of the field, Fig. 34.

16. **Color perception** is best expressed by the power of discriminating between various colors without naming them. The best test-objects are a series of skeins of colored wool, or, for pocket use, smaller strips of colored paper, or colored stuffs. A color-blind person will expose his defect by placing together, or "confusing" as similar, certain colors, usually mixed tints, which to the normal eye appear quite different. The set of wools now in common use was introduced by Prof. Holmgren, of Upsala. See Appendix. Acquired color-blindness, from atrophy of the optic nerves, may often be detected quite well by asking the names, if the patient has been well trained in colors. But for the congenitally color-blind the "confusion test," without names, is far better; first, because such persons can often distinguish ordinary colored objects from one another by differences of *shade*—*i. e.*, by differences in the quantity of white light which they reflect, and hence they escape detection unless tested with a large series of different colors in many shades, some of which shades, containing equal quantities of white, will look, to them, exactly alike; and, secondly, though such persons often use the names for colors freely, the words do not convey the same meaning to them as to those with normal color sense, and hopeless confusion results from an examination so made. For details, see Chapter XV. and Appendix.

CHAPTER III.

EXAMINATION OF THE EYE BY ARTIFICIAL LIGHT.

This includes (1) examination by focal or oblique light; (2) examination by the ophthalmoscope.

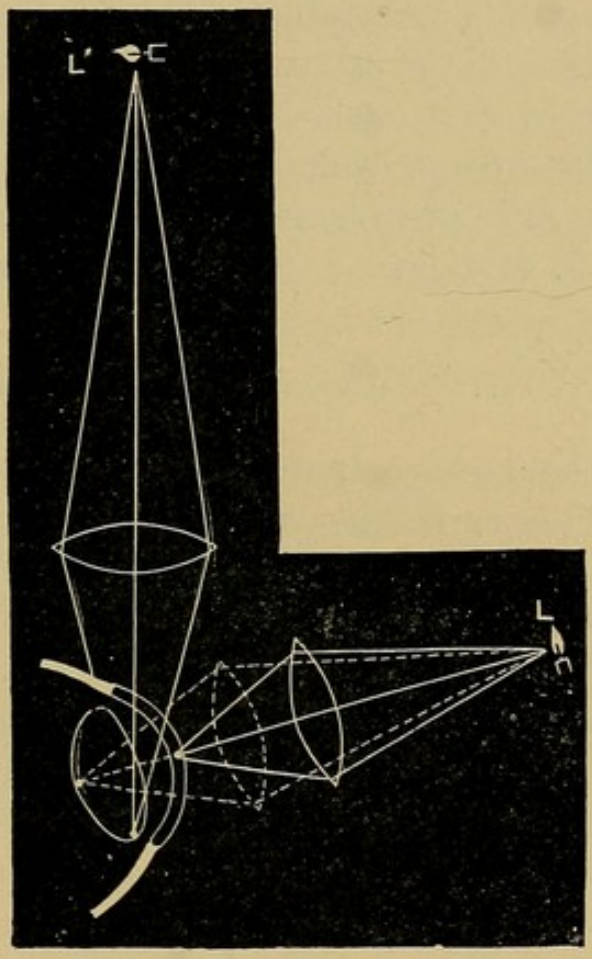
1. Examination by Focal or Oblique Light.

In using *focal, oblique,* or *lateral illumination* the anterior parts of the eye are examined with the light of a lamp concentrated by a convex lens. The method is used to detect or examine opacities of the cornea, changes in the appearance of the iris, alterations in the outline and area of the pupil from iritis, and opacities of the lens. Such an examination is to be made by routine in every case before using the ophthalmoscope. We require a somewhat darkened room, a convex lens of two or three inches focal length, one of the large ophthalmoscopic lenses, and a bright, naked lamp-flame.

The patient is seated with his face toward the light, which is at about 2′ distance. The lens, held between the finger and thumb, is used like a burning-glass, being placed at about its own focal length from the patient's cornea, and in the line of the light, so as to throw a bright pencil of light on the front of the eye at an angle with the observer's line of sight. Thus all the superficial media and structures of the eye can be successively examined under strong illumination, the distance of the lens being varied a little, according as its focus is required to fall on the cornea, the iris, or the anterior or posterior surface of the crystalline

lens, Fig. 35. By varying the position of the light and of the patient's eye, making him look up, down, and to each side, we can examine all parts of the corneal surface, of the iris, of the pupillary area—*i. e.*, the anterior capsule of the lens, and of the lens substance. If the light be thrown at a very acute angle on the cornea or lens, opacities are

FIG. 35.



Focal illumination.

much more visible than if it fall almost perpendicularly. By habitually magnifying the illuminated parts by a second lens held in the other hand, much additional information can be gained.

For complete exploration of all parts of the crystalline lens the pupil must be dilated with atropine, but careful

examination without atropine will generally enable us to detect opacities lying in or near the axis of the lens even if deeply seated. In examining the posterior pole of the lens the light must be thrown almost perpendicularly into the pupil, and the observer must place his eye as nearly in the same direction as is possible without intercepting the incident light. Opacities of the cornea and anterior layers of the lens appear whitish, deep opacities in the lens, especially in old people, look yellowish, by focal light. Tumors, large opacities in the vitreous, and retinal detachments may be seen by this method if they lie close behind the lens. Minute foreign bodies in the cornea will often be seen by focal light when invisible, because covered by hazy epithelium, in daylight.

2. Ophthalmoscopic Examination.

The ophthalmoscope enables us to see the parts of the eye behind the crystalline lens, by making the observer's eye virtually the source of illumination for the observed eye. Rays of light entering the pupil in a given direction are partly reflected back by the choroid and retina, and on emerging from the pupil take the same or very nearly the same course that they had on entering (§ 12, p. 22). Hence the eye of the observer, if so placed as to receive these returning rays, must also be so placed as to cut off the entering rays; as, therefore, no light can enter in the necessary direction, none can return to the observer's eye. This is why the pupil is usually black. Although with a large pupil, especially in a hypermetropic or myopic eye, the observer receives some of the returning rays, because he does not intercept all the entering light, and in this way sees the pupil of a fiery red instead of black, still for any useful examination the observer's eye must, as already stated, be in the central path of the entering and emerg-

ing rays. This end is gained by looking through a small hole in a mirror, by which light is reflected into the patient's pupil, and this perforated mirror is the ophthalmoscope. There are two ways of seeing the deep parts of the eyeball by this means.

1. **The indirect method** of examination, by which a clear, real, inverted image of the fundus, somewhat magnified, is formed in the air between the patient and the observer.

The fundus of the eye seen on this principle is magnified about five diameters, if the eye be normal. The image is larger in H and smaller in M. Notice that if the observer's head be moved slightly from side to side, the image will appear to move in the opposite direction.

2. **The direct method** of examination, by which, except when the eye is myopic, a virtual erect image is seen, more magnified than in the former method and situated behind the patient's eye.

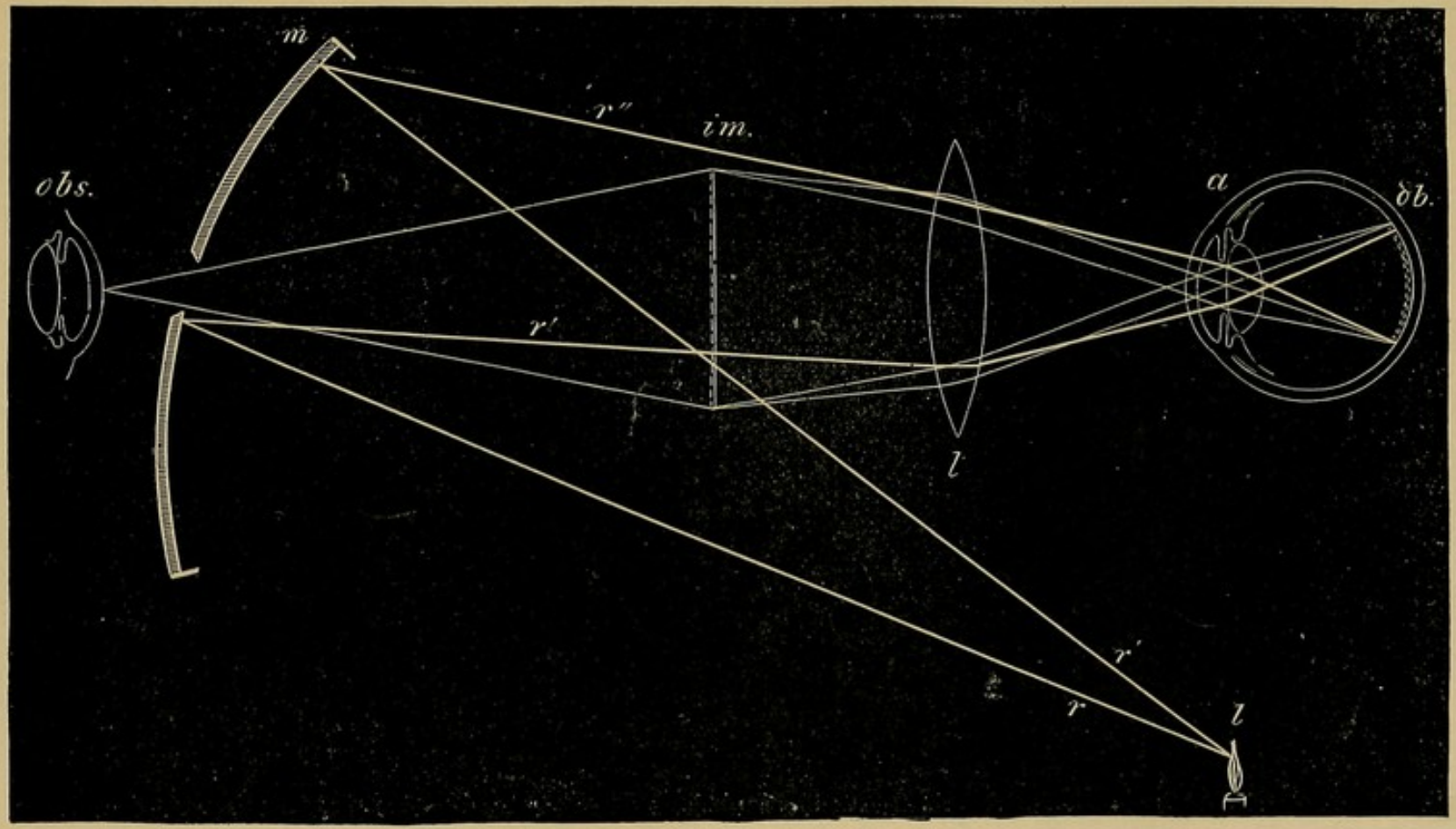
The emmetropic eye, with the accommodation fully relaxed, is adjusted for distant objects – *i. e.*, parallel rays, and receives a clear image of such objects on the layer of rods and cones of the retina (p. 30). A clear image of the *fundus of the eye*—*i. e.*, the retina, optic disk, and choroid, can be obtained in such an eye on condition that the eyes, both of patient and observer, be adjusted for infinite distance—*i. e.*, for parallel rays; in other words, that the accommodation of both be relaxed. The fundus so seen is magnified about 20 diameters.

In order to use the ophthalmoscope[1] it is first necessary to learn to manage the mirror and light. 1. Seat the patient in a darkened room and place a lamp with a large, steady, naked flame on a level with his eyes, a few inches from his head, and about in a line with his ear. The lamp may be on either side, but is usually placed on his left, and

[1] For choice of instruments see Appendix.

it is better to keep to the same side until practice has given steadiness to the various combined movements which are necessary. 2. Sit down in front of the patient with his face fronting your own, feature to feature. It is most convenient for the observer's face to be a little higher than that of the patient. 3. Take the mirror of the ophthalmoscope, without any lens behind, and without the large lens, in your left hand for examining the patient's left eye, and *vice versa* for his right eye, hold it, mirror toward the patient, close to your own eye, and with the sight-hole placed so that with your other eye closed you see the patient through it. Now rotate the mirror slightly toward the lamp until the light reflected from the flame is thrown into the patient's pupil, and open your other eye. 4. You will so far have seen nothing except the front of the patient's eye, unless atropine have been used, for he will have looked at the centre of the mirror, and his pupil, strongly contracted, will look either black or very dull red. 5. Now tell him to look steadily a little to one side, into vacancy, or at an object on the other side of the room. The pupil will now become red—bright fiery red if it be rather large; a duller red if it be small or the patient's complexion be dark. In one position, when the eye under examination looks a little inward, the red will change to a yellowish or whitish color, and this indicates the position of the optic disk. 6. Learn to keep the light steadily on the pupil, during slow movements backward and forward and from side to side, taking care that the patient keeps his eye all the time in the same position, and does not follow the movements of the mirror; the test of steadiness will be that the pupil remains of a good red color in all positions. Up to this point the examination may be made without atropine; and so far only a uniform red glare will have been seen, no details of the fundus being visible, unless the patient be either myopic or considerably hypermetropic.

FIG. 36.



Ophthalmoscopic examination by the "indirect method." The thick lines *r r'*, rays from the lamp, are reflected from the mirror *m*, in the directions *r' r''*, traverse the lens *l*, and are focussed in front of the retina *ob*, on which they therefore throw a diffused light. From the fundus thus lighted, pencils of rays, shown by thin lines, are given off, which emerge from the eye parallel and form a clear inverted image, *im*, at the focus of the lens *l*: this image is viewed through the sight-hole by the observer *obs*. The distance between *obs* and *im* is about 10″, and from *im* to *a* about 5″.

In order to see the details of the fundus it is best to begin by learning the "indirect method," Fig. 36, for, though rather less easy, it is more generally useful than the direct.

Take the mirror without any lens behind it in one hand,[1] and one of the large convex "objective" lenses corresponding to *l* in the other. Always, if possible, have the pupil dilated with atropine, for by this means you learn to see the fundus much more quickly and easily. In examining the patient's right eye, apply the mirror with your right hand to your right eye, holding the lens in your left hand; it is best to reverse everything for his left eye, but the position of the light need not be changed. The hand which carries the lens should be steadied by resting the little or ring-finger against the patient's brow or temple.

We usually begin by looking for the optic disk, which is one of the most important and easily seen parts. As the disk lies to the nasal side of the posterior pole of the eye, the cornea must be rotated a little inward—*i. e.*, the back of the eye outward, in order to bring the disk opposite the pupil, when the observer is immediately in front; the right eye, *e. g.*, must be directed to the observer's right ear, or to the uplifted little finger of his mirror hand. The patient must turn his eye, not his head, in the required direction. The lens should be held about 2″–3″, and the observer's eye be about 15″, from the patient's eye; the image of the fundus being formed in the air 2″ or 3″ in front of the lens will thus be situated about 10″ from the observer.

The bright red glare, from the *choroid*, will be obvious enough; but most beginners find some difficulty in avoid-

[1] But many learn to see the image more quickly and easily by placing a convex lens of 4 D. behind the mirror. If the observer wears glasses for reading he should wear them, or put a lens of the same strength behind the mirror, for the indirect examination.

ing the reflection of the light from the patient's cornea, and in adjusting the accommodation and the distance of the head, so as to see the image clearly. The head must be slowly moved a little further from or nearer to the patient, and at the same time an attempt made to adjust the eyes, both being kept open, for a point between the observer and the lens. As a rule, the disk and retinal vessels are seen clearly at the first sitting.

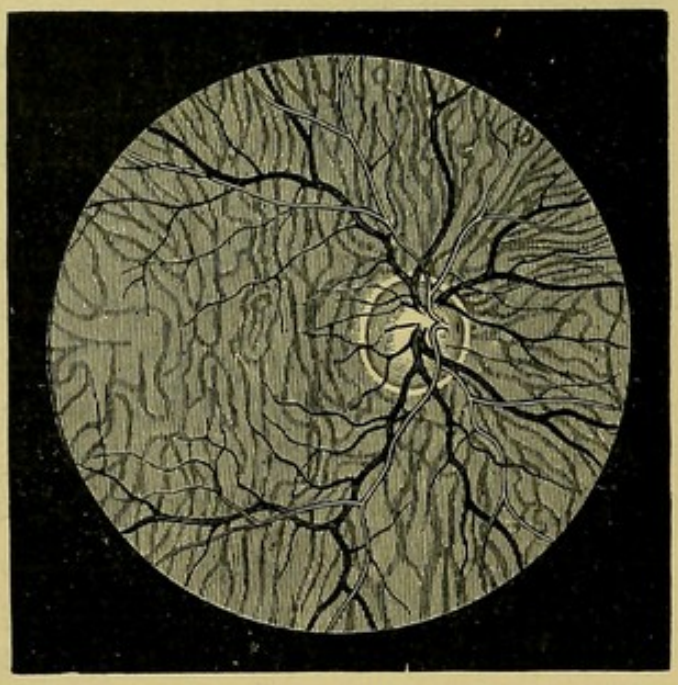
The optic disk—ending of the optic nerve in the eye above the lamina cribrosa, *optic papilla*, Figs. 37 and 39—is round, well defined, much lighter in color than the fiery red of the surrounding fundus, and numerous bloodvessels are seen to radiate from its centre, chiefly upward and downward. As soon as the disk can be easily seen the student must pass on to the study of the most important details of this part itself, and of the other parts of the fundus. Some of these will be described here and others in the chapters on Diseases of the Choroid and Retina, and on the Errors of Refraction.

The disk, as a whole, is grayish-pink in color with an admixture of yellow. It is nearly circular, but seldom perfectly so, being often apparently oval or slightly irregular. Two differently colored parts are noticeable—a central patch, whiter than the rest, into which most of the bloodvessels dip; and a surrounding part of pink or grayish-pink. In many eyes, especially in old persons, we distinguish a third part, a narrow boundary line of lighter color, which represents the border of the sclerotic, *sceleral ring*, Fig. 37. The bloodvessels consist of several large trunks and a varying number of small twigs; the large trunks emerge from the central white part of the disk, and often bifurcate once or twice on its area; the small twigs may emerge separately from various parts of the disk, or form branches of the large trunks.

Variations. The color of the disk appears paler or

darker according to the color of the surrounding choroid, the brightness of the light used, and the patient's age and state of health. A curved line of dark pigment often bounds a part of the circumference of the disk, Fig. 39, and has no pathological meaning. The central white patch varies greatly in size, position, and distinctness; it may be so small as hardly to be perceptible, or very large; may shade off gradually or be abruptly defined; may be central or eccentric; when large it generally shows a grayish stippling or mottling, Fig. 39. This central white patch represents a hollow, the *physiological cup* or *pit*, compare Figs. 39 and 40, left by the nerve-fibres as they radiate out from

FIG. 37.



Ophthalmoscopic appearances of healthy fundus in a person of very fair complexion. Scleral ring well marked. Left eye, inverted image. (WECKER and JAEGER.)

the centres of the disk toward the retina, like the tentacles of an open sea-anemone; and through it the chief blood-vessels pass on their way between the nerve and the retina. This depression is generally shaped like a funnel or a dimple,

with gradually sloping sides, Fig. 40; but sometimes the sides are steep, or even overhanging; in other eyes it is wide, shallowed and enlarged toward the outer side of the disks. The physiological pit is whiter than the rest of the disk, because the grayish-pink nerve-fibres are absent at this part, and we can therefore see down to the opaque, white, fibrous tissue which, under the name of *lamina cribrosa*, forms the floor of the whole disk, Fig. 39. The stippled appearance often noticed in the pit is caused by the holes in this lamina, through which the bundles of nerve-fibres pass on their way to the retina; the holes appear darker because filled by non-medullated nerve-fibres, which reflect but little light.

The other parts of the fundus. The groundwork is of a bright fiery red—the choroid, *not the retina;* in many eyes this color is nearly uniform, but in persons of very light or very dark complexion we see a pattern of closely set, tortuous, red bands (vessels of the choroid), separated by spaces either darker or of lighter color, Fig. 37. For details see Chapter XII.

Upon this red ground the vessels of the retina divide and subdivide dichotomously. It will be noticed that the chief trunks pass almost vertically upward and downward, and that no large branches go to the part *apparently* inward from the disk—to the left in the figure; that the visible retinal vessels are comparatively few and are widely spread; that they become progressively smaller as they recede from the optic disk; and that they never anastomose with each other. Special attention must be given to the part, apparently to the inner, nasal, side of the optic disk, really to its outer, temporal side—which is the region of most accurate vision, the yellow spot, y. s., *macula lutea*, or shortly, "macula." In this region, which comes into view when the patient looks straight at the ophthalmoscope, the choroidal red is duller and darker than elsewhere. It is skirted by

large retinal vessels which give off numerous twigs toward its centre, though none of them can be seen quite to reach that point; compare Fig. 88, Chapter XIII. In many eyes nothing but these indefinite characters mark the y. s.; but in some, especially in dark eyes and young patients, a minute bright dot occupies its centre, and is encircled by an ill-bounded dark area, around which again a peculiar, shifting, white halo is seen. The minute dot is the *fovea centralis*, the thinnest part of the retina. The neighborhood of the disk and y. s. forms the *central region* of the fundus. The *peripheral parts* are explored by telling the patient to look successively up, down, and to each side, without moving his head. To see the extreme periphery the observer must move his head as well as the patient his eye. Toward the periphery the choroidal trunk-vessels are often plainly visible even when none are distinguishable at the more central parts.

The vessels of the retina are easily distinguished from those of the choroid by their course and mode of branching; by the small size of all except the main trunks; by their sharper outline and clearer tint; but especially by the presence of a light streak along the centre of each, Fig. 37, which gives them an appearance of roundness, very different from the flat, band-like look of the choroidal vessels. They are divisible into two sets: a darker, larger, somewhat tortuous set—the veins; and a lighter, brighter red, smaller, and usually straighter set—the arteries; the diameter of corresponding branches being about as 3 to 2. The arteries and veins run pretty accurately in pairs. Pressure on the eyeball, through the upper lids, causes visible pulsation of the arteries on the disk.

The indirect method of examination is most generally useful, because it gives a large field of view under a low magnifying power, about five diameters, and thus allows us to appreciate the general character and distribution of

any morbid changes better than if we begin with the direct method, in which the field of view is smaller and the magnifying power much greater. It has also the great advantage of being equally applicable in all states of refraction, whereas if the patient be myopic his fundus cannot be examined by the direct method without the aid of a suitable concave lens, found experimentally, placed behind the mirror (p. 72). The inversion of the image seen by the indirect method is such that what appears to be upper is lower, and what appears to be R. is L.

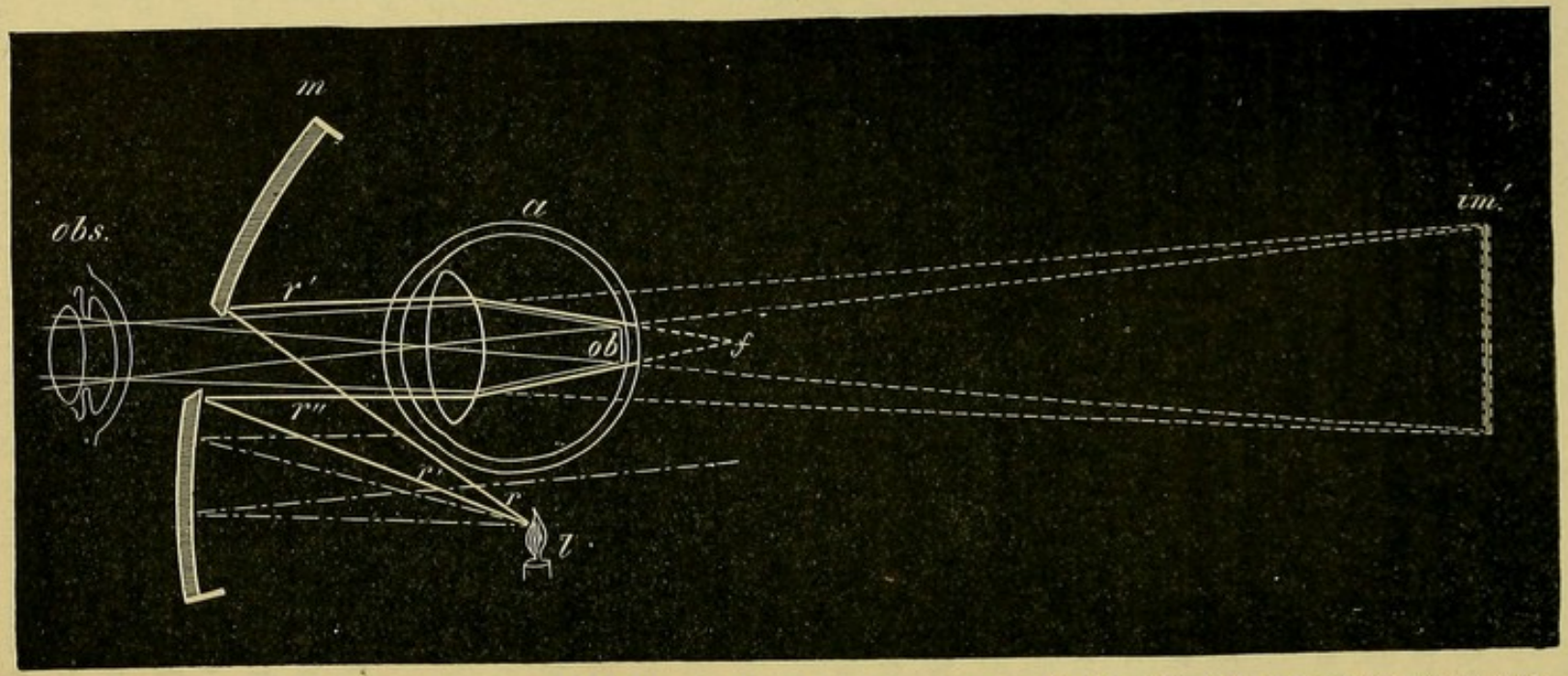
In the "direct method" the examination is made by the mirror alone, or with a lens behind it, but without the intervention of the objective lens.

By this method the parts, unless the eye be myopic, are seen in their true position, Fig. 38, the upper part of the image corresponding to the upper part of the fundus, the right to the right, etc.: it is, therefore, often called the method of the "erect" or "upright" image; though, as will be seen below, these terms are not strictly convertible with "direct examination." It is used: (1) To test the action of the pupils in direct fixation; (2) to detect opacities in the media, or detachment of the retina; (3) to determine the fixation power by observing the corneal reflex; (4) to ascertain the condition of the patient's refraction—*i. e.*, the relation of his retina to the focus of his lens-system; (5) for the minute examination of the fundus by the highly magnified, virtual, erect image (Fig. 39).

1. The patient should be directed to look at the sight-hole of the mirror, and the light should be turned alternately on and off the eye; the change in shape and size of the pupil will then be seen as the light falls on the yellow spot.

2. To examine the media, the patient should move his eyes freely in different directions while the light is thrown into the pupil from a distance of about twelve inches. Detachments of the retina may be seen, as well as opacities in the

FIG. 38.



Examination of virtual erect image by the "direct method." Lettering as in Fig. 36. The rays r' r'' entering the eye divergent would be focussed behind the retina as at f, and hence illuminate the fundus diffusely. The returning pencils (thin lines) are parallel or divergent, according as the eye is E. or H., on leaving the eye, and appear to proceed from a highly magnified erect image im', behind the eye. It is seen that only those lamp-rays which strike close to the sight-hole are available; if the hole be too large no rays will enter the pupil, and the fundus will not be illuminated.

cornea, lens, and vitreous. These latter will appear black against the red background of the eye. For more careful examination of fine opacities, a strong convex lens is placed behind the mirror, and the observer draws nearer to the patient.

3. This method, attention to which was called by Priestley Smith, is practised in the following way: The patient is told to look at the mirror; the observer turns the light on one of the patient's eyes, and notices the exact position of the light reflex from the surface of the cornea; he then quickly turns the light to the other eye, and compares the position of the corneal light reflex in the two eyes. The corneal reflex generally stands a little nearer the inner than the outer edge of the pupil, as the visual axis usually lies to the inner side of the axis of the cornea; if both eyes be properly directed, the position of the corneal reflex will be symmetrical in the two eyes. In this way imperfect fixation or strabismus will be readily detected.

4. To ascertain the refraction: If, when using the mirror alone *at a distance of* 12″–18″, *or more*, from the patient's eye, we see some of the retinal vessels clearly and easily, the eye is either myopic or hypermetropic. If, when the observer's head is moved slightly from side to side, the vessels seem to move in the same direction, the image seen is a virtual one and the eye hypermetropic. The eye is myopic if the vessels seem to move in the contrary direction; the image in M. is, indeed, formed and seen in the same way as the inverted image seen by the "indirect" method of examination (compare Figs. 36 and 117), but except in the highest degrees of M. it is too large and too far from the patient to be useful for detailed examination. In low degrees of M. this image is formed so far in front of the patient's eye as to be visible only when the observer is distant perhaps 3′ or 4′; while in E. and in the lower

degrees of H. the (erect) image will not be easily seen at a greater distance than 12″ or 18″ (Fig. 14). If, therefore, in order to get a clear image by the direct method, the observer has to go either very near to, or a long way from, the patient, no great error of refraction can be present.

The above tests only reveal qualitatively the presence of either M. or H., but by a modification of the method the quantity of any error of refraction—*e. g.*, H., can be determined with great accuracy. *Determination of the refraction by the ophthalmoscope.* In E. the erect image can be seen only if the observer be near to the patient, and also completely relax his accommodation; for when the observer's head is withdrawn from the patient's eye the field of view of illumination rapidly diminish, hence in E. no useful view can be gained by the direct method without going very near to the eye.

In H., where the retina is within the focus of the lens-system, the erect image is seen when close to the patient's eye only by an effort of accommodation in the observer, but it can also be seen at a distance as well as close to the patient.

If now the observer, instead of increasing the convexity of his crystalline, place a convex lens of equivalent power behind his ophthalmoscope mirror, this lens will be a measure of the patient's H.—*i. e.*, it will be the lens which, when the patient's accommodation is in abeyance, will be needed to bring parallel rays to a focus on his retina. If a higher lens be used, the fundus will be more or less blurred.

Hence to measure H.: (1) Acc. both in patient and observer must be fully relaxed, usually by atropine in the patient and by voluntary effort in the observer; (2) the observer must go as close as possible to the patient; (3) he must then place convex lenses behind his mirror, begin-

ning at the weakest and increasing the strength, till the highest is reached which still permits the details of the o. d., or, better, of the y. s., to be seen with perfect clearness. By practice the distance between the corneæ of patient and observer may be reduced to about 1″. The light must be on the same side as the eye under examination. The right eye must examine the right, and *vice versa*.

In the same way, though with less accuracy in the high degrees, M. can be measured by means of concave lenses; the lowest lens with which a clear, erect image is obtained being slightly more than the measure of the M.

It is sometimes useful to know how much lengthening or shortening of the eye corresponds to a given neutralizing lens. The following numbers, slightly altered from Knapp, are sufficiently near the truth. The distance between the eye of the observer and that of the patient is supposed to be not more than 1 inch.

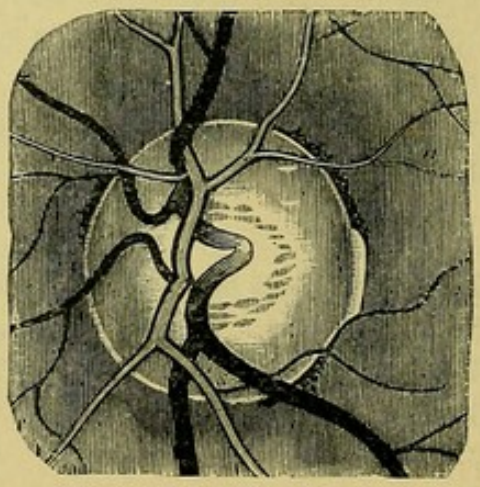
H. of	1	D. represents shortening of	0.3	mm.
"	2	"	0.5	"
"	3	"	1.0	"
"	5	"	1.5	"
"	6	"	2.0	"
"	9	"	3.0	"
"	12	"	4.0	"
"	18	"	6.0	"
M. of	1	D. represents lengthening of	0.3	mm.
"	2	"	0.5	"
"	3	"	0.9	"
"	5	"	1.3	"
"	6	"	1.75	"
"	9	"	2.6	"
"	12	"	3.5	"
"	18	"	5.0	"

Astigmatism (As.) may also be measured by this method, the refraction being estimated successively in the two chief meridians by means of appropriate retinal vessels. See

Astigmatism. Any line—*e. g.*, a horizontally running vessel—is seen by means of rays which pass through the meridian of the cornea at a right angle to its course; hence if a *vertical* vessel be clearly seen through a + 2 D. lens there is H. 2 D. in the *horizontal* meridian, etc.

This application of the direct method needs much practice. The lenses, of which there are twenty or more, are so placed that they can be revolved behind the mirror and brought in succession opposite the sight-hole. There are many forms of these "refraction ophthalmoscopes," varying in the details of their construction. See Appendix.

FIG. 39.



Ophthalmoscopic appearance of healthy disk, as seen in the erect image. Dark vessels, veins. Physiological pit stippled. × 15 diameters. (After JAEGER.)

5. The erect image is very valuable, on account of the high magnifying power, about 20 diameters in the E. eye, for the examination of the finer details of the fundus. The disk looks less sharply defined, because more magnified, than when seen by the indirect method; both the disk and the retina often show a faint radiating striation, the nerve-fibres; the *lamina cribrosa* is often more brilliantly white; and the pigment epithelium of the choroid can be recognized as a fine, uniform dark stippling.

If the refraction be E. or H. no lens is needed behind

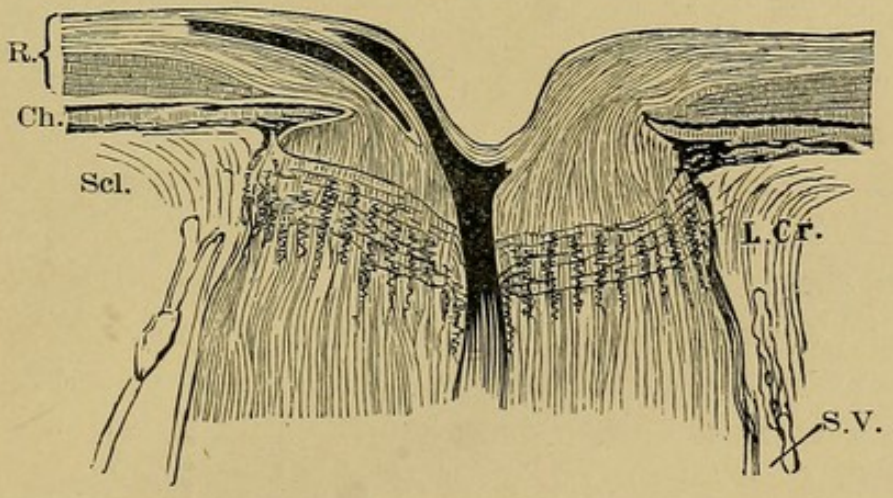
the mirror; if M., a concave lens must be placed behind the mirror, of sufficient strength to give a good, clear, erect image. The observer must come as near as possible to the patient.

By reference to Fig. 38 it will be seen that only those rays are useful which strike near the centre of the mirror, none others entering the patient's pupil; hence, if the aperture in the mirror be too large the fundus will not be well lighted. It should not be larger than 3 mm. nor smaller than 2 mm.

The Shadow Test (Retinoscopy, Skiascopy).

By this method the refraction is determined by noticing the direction of movement of the light thrown on to the

Fig. 40.



Vertical section of healthy optic disk, etc. × about 15. R. Retina, outer layers shaded vertically, nerve-fibre layer shaded longitudinally. Ch. Choroid. Scl. Sclerotic. L. Cr. Lamina cribrosa. S. V. Subvaginal space between outer and inner sheath of optic nerve. The central vein and one of the divisions of the central artery are seen in the nerve and disk.

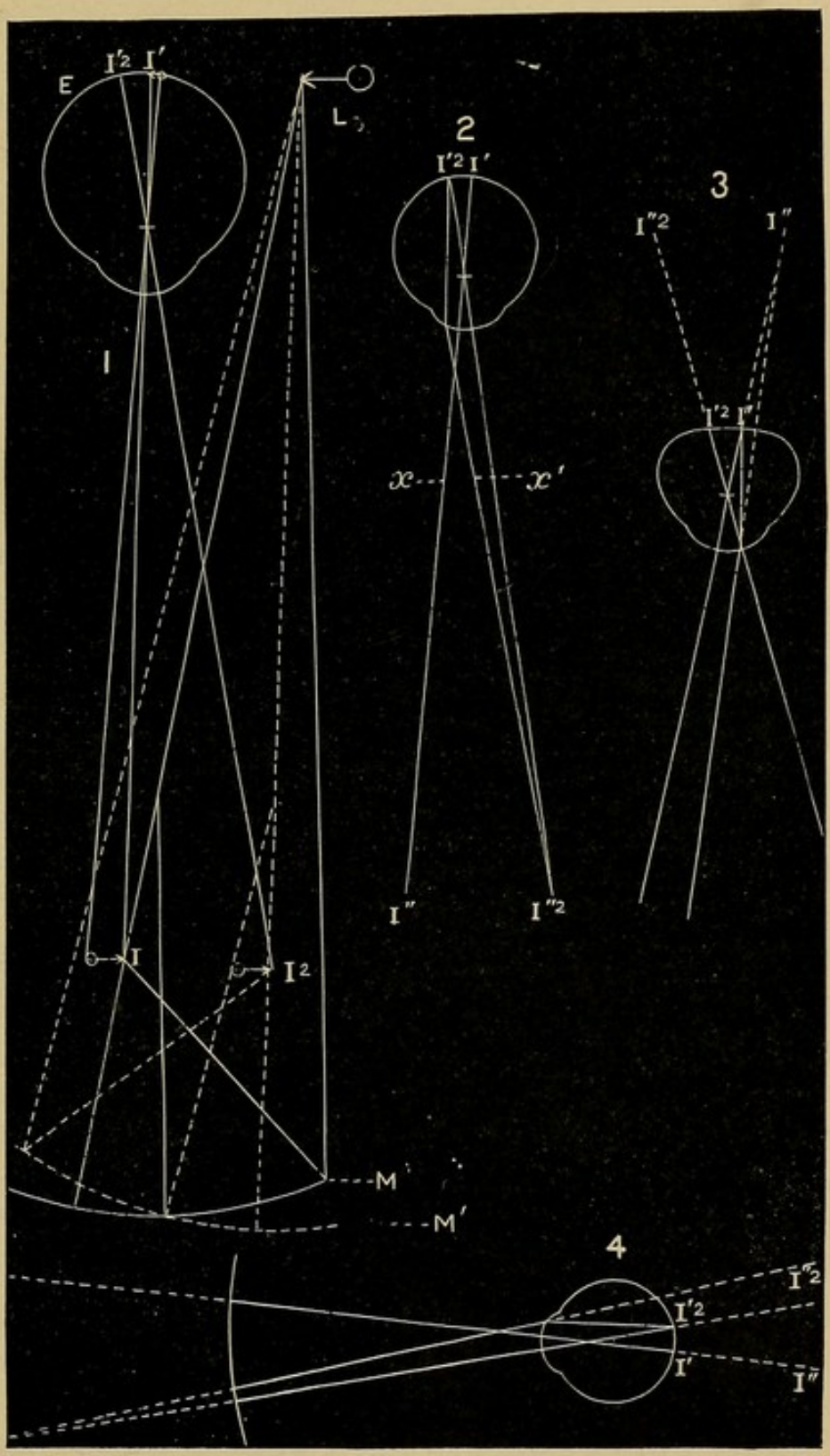
retina by the mirror, when the latter is rotated. The degree of error of refraction is measured by the lens, which, placed close to the patient's eye in a case of

ametropia, renders the movement and other characters of the illumination the same as in emmetropia.

The test is most accurate when used at a great distance from the patient; in practice a distance of about 1 m. (100–120 cm., or 3′–4′) is chosen. The observer, seated in front of his patient, throws the light from an ophthalmoscope mirror into the patient's pupil. He will then see the area of the pupil illuminated, and on slightly rotating the mirror will notice a movement in this lighted area, which movement will have a direction either the same as, or opposite to, that in which the mirror is turned, "with" or "against" the mirror. The lighted area is bordered by a dark *shadow*, and it is to the edge of this shadow that attention must be directed. This edge is parallel to the axis on which the mirror is turned, but moves in, and shows the refraction of, the meridian at right angles to it—*e. g.*, the shadow whose edge passes vertically across the pupil moves across the horizontal meridian, the refraction of which it indicates, and *vice versa*. Retinoscopy may be practised with a concave or a plane mirror. With the former the shadow moves "against" the mirror in E., H., and low M., and "with" the mirror in M. of more than 1 D. With the latter these movements are exactly reversed. The light should be thrown as nearly as possible in the direction of the visual axis, and the lamp be placed immediately over the patient's head rather than to one side.

1. With a concave mirror, of about 22 cm. focus, Fig. 41. In Fig. 41, 1, the mirror, M, forms an inverted image, I, of the light, L, at its principal focus, and I becomes the source of light for the eye, E. A second image of I, again inverted, is formed at I′ on the retina of E. If the far point of E be at I this retinal image, I′, will be clear and distinct, but in every other case it will be more or less out of focus and indistinct. On rotating M to M′, I will move to I^2 and I′ to I'^2, and these movements (of I

FIG. 41.



Retinoscopy (*with concave mirror*).

and I′) will occur, no matter what the refraction of E may be.

The observer placed behind M sees an image of I′ formed in the same way as the image of the fundus seen by the direct method, and therefore either inverted and real, or erect and virtual, according as the refraction of the eye is M. or H. (p. 72). If the observer's eye be accurately adapted for this image of I′, he will indeed see not only the light and shadow, but the retinal vessels; he neglects these, however, in attending to the movements of the shadow.

In the following description, L, I, and I^2 are disregarded, I′ or I'^2 being considered as the source of light.

If E *be myopic*, Fig. 41, 2, the image of I′ is real and inverted and formed at I″, the far point of E (compare Fig. 117). On rotating the mirror, as in Fig. 41, 1, I will move to I'^2, and I″ will move to I''^2—*i. e.*, *the image* seen by the observer *moves in the same direction as* (or "*with*") *the mirror.*

If E *be hypermetropic*, Fig. 41, 3, *or emmetropic*, rays reflected from its retina leave the eye divergent or parallel, and are not brought to a focus after emerging; the observer therefore sees a virtual image erect at I″, the virtual focus of I′, compare Fig. 13, and sees its movements actually as they occur—*i. e.*, in the same direction as the movements of the real image I′ or I'^2, and therefore "against" the movements of the mirror. Hence in H. and Em. *the shadow* moves *against* the mirror.

The above statement for myopia is true only if the observer be beyond the far point of the observed eye. See Myopia. In M. of 1 D. the rays returning from the patient's eye are focussed at a distance of 1 m., and if the observer intercept these rays before they meet (Fig. 41, 4) he will refer them toward I″ and I''^2, and obtain an erect, virtual but unfocussed image of I′. the movements of which

will be the same as those in H. or E., Fig. 41, 3—*i. e.*, *against* the mirror. Hence, at a distance of about 1 m., movement "against" the mirror may indicate M. of about 1 D., or E. or H. The lowest M. which can give the characteristic movement at this distance is slightly more than 1 D., say 1.25 D.

2. With a plane mirror, Fig. 42. Here the source of light for the observed eye is an erect and virtual image of the flame formed at the same distance behind the mirror as the lamp is in front of it. In Fig. 42, 1, this image is at *l*, the virtual focus of L. A second and inverted image of *l* is formed on the retina of E at I. The movements of these images, on rotation of the mirror, are the reverse of those of the image I (and its retinal image I′), Fig. 41, 1, obtained when the concave mirror is used. When the mirror M is rotated to M′, *l* will move in the opposite direction to *l′*, but its retinal image I will move to I′—*i. e.*, in the same direction as, or *with* the mirror. These movements of *l* and I occur in every eye, whatever its refraction. In E. and H., however, the movement of the retinal image is seen as it occurs, and therefore *with* the mirror; but in M., Fig. 42, 2, the observer sees an inverted image of I formed at the far point of E, and its movements are exactly the reverse of those of the retinal image. Therefore, when on rotating M to M′, I moves to I^2 the image I′ seen by the observer moves to I'^2—*i. e.*, *against* the mirror. If the plane mirror be used at a distance of rather more than 1 m. (3′–4′) from the patient, a movement of the shadow *with* the mirror will occur in M. of 1 D. or less, for the reasons given previously, Fig. 41, 4; but if the observer be about 2 m. (say 7′) away the characteristic movement *against* the mirror will be obtained unless the M. be less than 0.5 D.; since the far point of an eye with M. 0.5 D., and therefore the image seen, is at 2 m. As a plane mirror gives at a long distance a better illumination than a concave one,

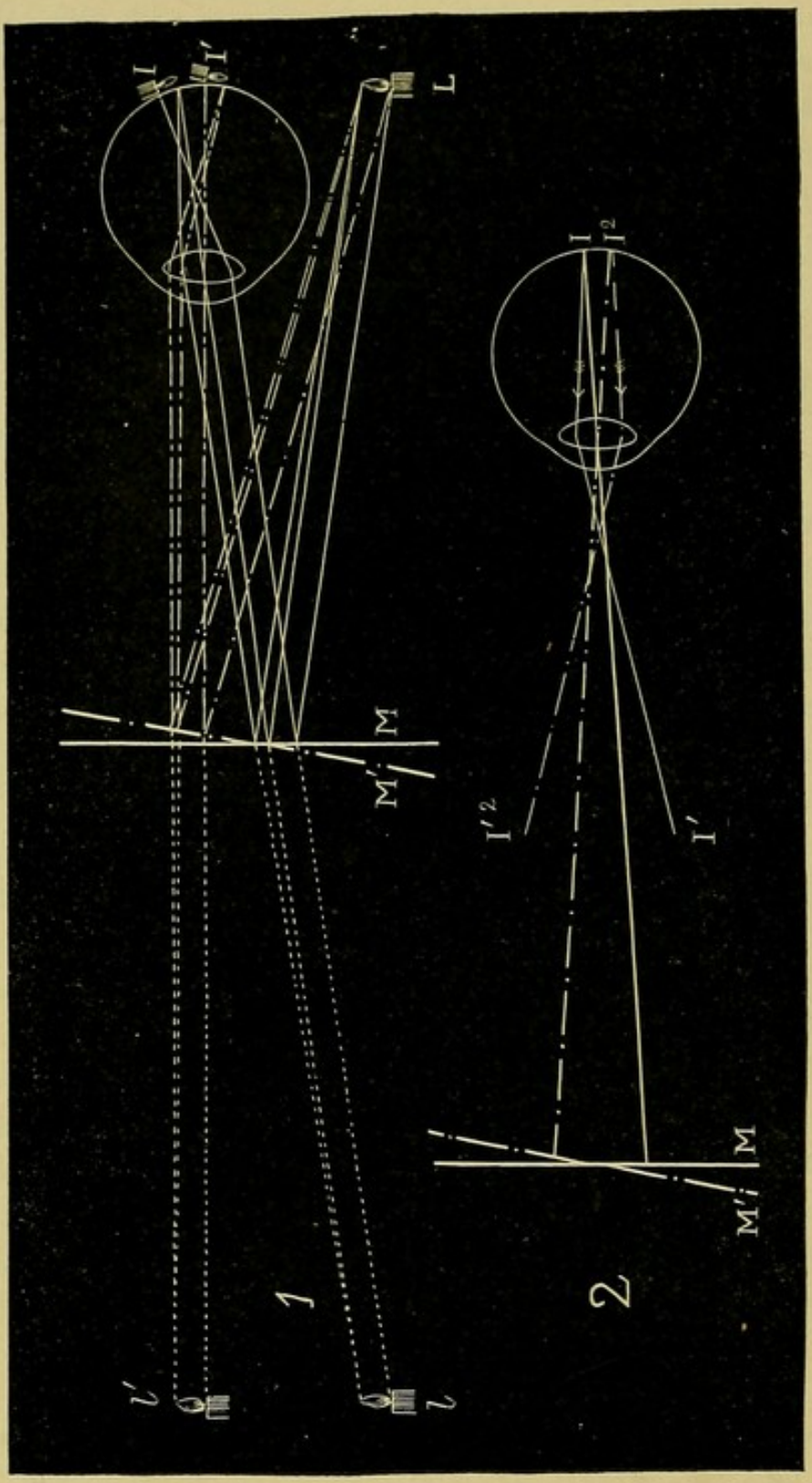


FIG. 42.

Retinoscopy (*with plane mirror*).

it can, if necessary, be used at a greater distance from the patient, and by this means low degrees of ametropia be very accurately measured. Generally, however, the distance given (3′–4′) will be found most convenient.

In employing retinoscopy the patient is armed with a trial frame into which lenses are successively put until one is reached which just reverses the movement of the shadow. This lens indicates nearly, but not quite, the refraction of the eye under observation. In H. we must subtract (about) 1 D. from the lowest + lens which reverses the shadow, because we know that this movement would not occur till a myopia of at least 1 D. had been produced. In M., for the same reason, 1 D. must be added to the lowest — lens which reverses the shadow.

Astigmatism is easily detected, and its amount measured by observing, on rotating the mirror, first from side to side, then from above downward, whether the shadow has the same movement and characters in each direction; or by noting that when the shadow in one meridian is "corrected" by a lens, the meridian at right angles to it still shows decided ametropia. The lens is then found which corrects the latter meridian, and the As. equals the difference between the two lenses.

Apart from the direction in which the image (and shadow) moves, something may be learned from variations in (1) its brightness; (2) its rate of movement; (3) the form, straight or crescentic, of its border. The image is brightest, its movement quickest and most extensive, in very low M. and in Em. The higher the ametropia, whether M. or H., the duller is the illumination, the slower and less extensive its movement, and the more crescentic and ill-defined its shadow border. The *brightness* of the image depends on how clearly 1, Fig. 41, 1, is focussed on the retina; the more accurately 1′ is an image of 1, the brighter and larger will 1″, Fig. 41, 2 or 3, be; and as the flame is

rectangular, the borders of the image will be nearly straight. These conditions occur when the eye is exactly adapted for the distance of 1—*i. e.*, in M. of 1 D. or less. If the M. be higher than 1 D., 1 will be out of focus, and therefore be spread over a larger retinal area, and being formed by the same number of rays as before, it will be less bright. The image 1″, Fig. 41, 2, will be correspondingly diffused and dull, and being formed nearer to the patient's eye, as for example at x, it will move only from x to x' in the same time as 1″ takes in moving to $1''^2$, and hence its movement is slower and less extensive. The same is true in H., Fig, 41, 3, because the higher the H., the more diffused is 1′ and the nearer is 1″ to the patient's eye. In both cases, high M. and high H., the border of the shadow is crescentic because the diffused image forms a nearly round area on the retina.

Some American retinoscopists are accustomed to perform the shadow test with the light close to the eye of the examiner, while the patient is seated precisely 1 m. distant. A small plane mirror is employed, and the light is obtained through an aperture in a cover chimney, which should not be more than 1 cm. in diameter. It is claimed for this method that a much more brilliant and smaller reflection is obtained than when the light is placed behind the patient, and that more accurate results are rendered possible.

Retinoscopy is a valuable means of objectively determining the quantity of any error of refraction, and as it is more easily learned, and on the whole more accurate in its results, than estimation by the direct method, it has, in the hands of many, almost displaced the latter method during the last four or five years as a preliminary to testing the patient with trial lenses. For the quick discovery of very slight astigmatism, and of the direction of the chief meridians in astigmatism of all degrees, retinoscopy probably excels all other methods.

Retinoscopy, however, carries with it none of the collateral advantages afforded by a thorough training in the more difficult "direct method;" for in retinoscopy we see nothing and think nothing of the condition of the fundus of the eye. Accurate retinoscopy is not quicker than measurement by this direct method; indeed, with a good instrument the latter method certainly has the advantage in rapidity.

PART II.

CLINICAL DIVISION.

CHAPTER IV.

DISEASES OF THE EYELIDS.

The border of the lid, which contains the Meibomian glands, the follicles of the eyelashes, and certain modified sweat-glands and sebaceous glands, is often the seat of troublesome disease. Being half skin and half mucous membrane, it is moist and more susceptible than the skin itself to irritation by external causes; being a free border, its circulation is terminal, and therefore especially liable to stagnation. Its numerous and deeply-reaching glandular structures, therefore, furnish an apt seat for chronic inflammatory changes.

Blepharitis (ophthalmia tarsi, tinea tarsi, sycosis tarsi) includes all cases in which the border of the eyelid is the seat of subacute or chronic inflammation. There are several types. The skin is not much altered, but chronic thickening of the conjunctiva near the border of the lid is generally observed. The disease may affect both lids or only one, and the whole length or only a part.

In the commonest and worst form the glands and eyelash-follicles are the principal seats of the disease. The symptoms are, firm thickening and dusky congestion of the border region, with exudation of sticky secretion from

its edge, gluing the lashes together into little pencils. Very mild cases present merely overgrowth of lashes and excess of Meibomian secretion. But generally the disease progresses; little excoriations, and ulcers covered by scab, form along the free border, and often minute pustules appear; the thickening and vascularity increase; the lashes are loosened, and free bleeding occurs if they are pulled out. After months or years of varying activity some or all of the hair-follicles become altered in size and direction, or quite obliterated, and the lashes stunted, misplaced, or entirely lost. As the thickening gradually disappears, little lines, or thin seams, of scar form just within the edge of the lid, and often cause slight eversion. The resulting exposure of the marginal conjunctiva, added to the scantiness of the cilia, causes the disagreeably raw and bald appearance termed *lippitudo;* and epiphora, from eversion, tumefaction, or narrowing of the puncta, often results. Often, however, the disease leads to nothing worse than the permanent loss of a certain number of the lashes.

In another type the changes are quite superficial—marginal eczema; the patient is liable, perhaps through life, to soreness and redness of the borders of the lids, and little crusts, scales, or pustules form at the roots of the lashes, the growth of the lashes not being much interfered with. In such people the eyes look weak or tender; the condition is made worse by exposure to heat, dust, and wind, and by long spells of work. See Chronic Lacrhymal Conjunctivitis, p. 121.

Ophthalmia tarsi generally begins in childhood, and an attack of measles is a common exciting cause. It seldom becomes severe or persistent except from neglect of cleanliness in a child with sluggish circulation; the patients are generally anæmic, often scrofulous, and the condition is then often the result of a previous more acute ophthalmia.

In adults severe sycosis of the eyelids may accompany sycosis of the beard, but, as a rule, no tendency to such disease of the skin is observed.

TREATMENT.—When the inflammatory symptoms are severe nothing has such a marked effect as pulling out all the lashes. Cases of a few weeks' standing may be cured and recurrences in older cases very much relieved by one or two such epilations, together with local remedies. Local applications are always needed (1) for the removal of the scabs; (2) to subdue the inflammatory symptoms. A warm alkaline and tar lotion, with which the lids are to be carefully soaked for a quarter of an hour night and morning, followed by a weak mercurial ointment applied along the edges of the lids after each bathing, is an efficient plan if the mother will take pains. In bad cases painting, or pencilling, the border of the lid with nitrate of silver, either in strong solution, or the diluted stick, or the use of weak copper drops, is very useful in addition to the ointment. In old cases with much epiphora the canaliculus is to be slit up. The patients generally need a long course of iron. (F. 1, 2, 3, 6, 18, 19, 20, 28, 29.)

A stye is the result of suppurative inflammation of the connective tissue, or of one of the glands, in the margin of the lid. Owing to the close texture of the tarsus and the vascularity of the parts, the pain and swelling are often severe, and even alarming to the patient. The matter generally points around an eyelash; but if seated in a Meibomian gland, it may point either to the border of the lid or to the conjunctiva, rarely to the skin.

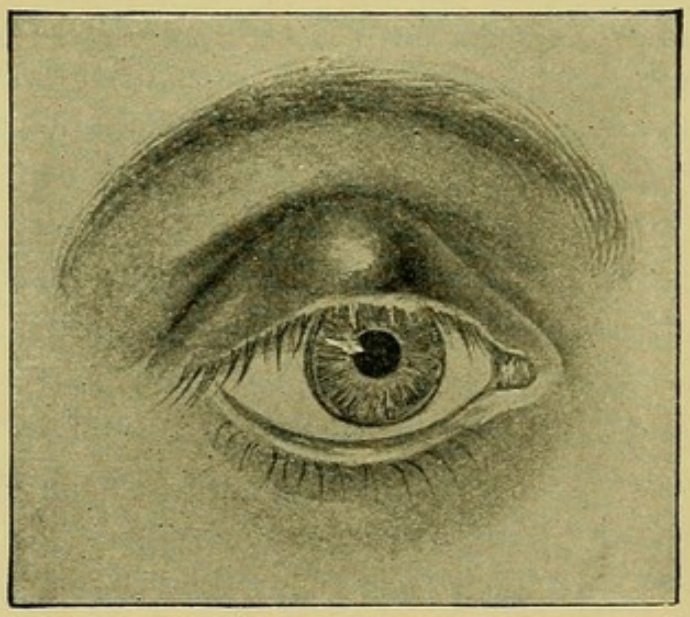
Styes almost always show some derangement of health, especially of the stomach or reproductive organs. Overuse of the eyes, especially if ametropic, is the exciting cause in some cases; exposure to cold wind in others. Styes are very apt to recur, singly or in crops, for several weeks or months.

TREATMENT.—A stye may sometimes be cut short, if seen quite early, by the vigorous use of an antiphlogistic lotion; but an incision followed by hot fomentations or a poultice is usually more efficacious; the puncture must be made parallel to the free border, and extend rather deeply; a Beer's knife or broad needle, Figs. 176 and 161, may be used. The health always needs attending to, and a purgative iron mixture often suits better than anything else.

Some persons are subject to very small pustules or styes, much more superficial than the above, and less closely associated with derangement of health.

A Meibomian gland is often the scene of chronic overgrowth, a little tumor in the substance of the lid being the

FIG. 43.



Chalazion. (DALRYMPLE.)

result—**Meibomian cyst, chalazion.** In a few weeks or months the growth becomes as large as a pea, forming a firm, hemispherical, painless swelling, over which the skin is freely movable. A dusky spot where the tarsal tissues are thinned marks the conjunctival aspect, and when spontaneous rupture has occurred, a flattened mass

of granulation is found there. The deeper part of the gland is the common seat of disease; if, as sometimes happens, the part near the edge of the lid is affected, the tumor usually remains very small. Occasionally the growth pushes forward, and adhesion to the skin occurs; even then it is easily distinguished from a sebaceous cyst by the firmness of its deep attachment. During its course the cyst may inflame and even suppurate, and in the latter case it forms one variety of "stye." The same tumor may inflame several times, and finally suppurate and shrink. Like styes, these tumors are apt to continue forming one after another. They are much commoner in young adults than earlier or later in life, but they are now and then seen in infants. Patients as often apply for the disfigurement as for any discomfort which these little growths occasion.

TREATMENT.—The cyst is to be removed from the *inner surface* of the lid; but if it points forward, the incision may be in the skin. The tumor generally consists of a soft, pinkish, gelatinous mass, or of a gruelly or puriform fluid, without a cyst wall. Sometimes the contents are very firm and adherent. See Operations.

Small yellow dots are sometimes seen on the inner surface of the lids, due to little cheesy collections in the Meibomian glands, and causing irritation by their hardness. They should be picked out with the point of a knife.

Warty formations are not very common on the border of the lid, and are of little consequence except in elderly people, in whom they should be looked upon with suspicion as possible starting-points of rodent cancer. A small, fleshy, yellowish-red, flattened growth is sometimes met with just upon the tarsal border, and apparently seated at the mouth of a Meibomian gland. It causes some irritation, and should be pared off. *Small pellucid cysts* are also not uncommon on the lid border. Cutaneous horns are occasionally seen on the skin of the eyelids.

Molluscum contagiosum is partly an ophthalmic disease, because so often seated upon the eyelids. One or more little rounded prominences, showing a small dimpled orifice at the top, plugged by dry, sebaceous matter, are seen in the skin, varying from the size of a mustard-seed to a cherry, but usually not larger than a sweat-pea; at first they are hemispherical, but afterward become constricted at the base. The skin is tightly stretched, thinned, and adherent. The larger specimens sometimes inflame, and their true nature may then, without due care, be mistaken. Each molluscum must be removed, the white, lobulated, gland-like mass which forms the growth being squeezed out through the incision made by a knife or scissors.

Xanthelasma palpebrarum appears as one or more yellow patches like pieces of wash-leather in the skin, varying from mere dots to the size of a kidney bean, quite soft in texture, and very little raised. The disease is commonest near the inner canthus, and unless symmetrical is usually on the left side. It occurs chiefly in elderly persons who have previously been subject to become very dark around the eyes when out of health. The patches are due to infiltration of the deeper parts of the skin by groups of cells loaded with yellow fat. The frequency of xanthelasma in the eyelids is, perhaps, related to the normal presence of certain peculiar granular cells, some of which contain pigment, in the skin of these parts.

The pediculus pubis (crab-louse) in very rare cases will reach the eyelashes and flourish there. The lice cling close to the border of the lid, and look like dirty scabs; the eggs are darker, and may also be mistaken for bits of dirt. The absence of inflammation and the rather peculiar appearances will lead, in doubtful cases, to the use of a magnifying glass, by which the question will be at once settled.

Ulcers on the eyelids may be malignant, tubercular,

lupous, or syphilitic; and in the last case the sore may be either a chancre or a tertiary ulcer.

Rodent cancer (rodent ulcer, flat epithelial cancer) is by far the commonest form of carcinoma affecting the eyelids; cases of eyelid cancer occasionally present both the clinical and pathological characters of ordinary epithelioma. The peculiarities of rodent cancer are that it is of very slow growth, that ulceration almost keeps pace with the new growth, and that it does not cause infection of lymphatics. It seldom begins before, generally not until considerably after, middle life, and its course often extends over many years. Beginning as a "pimple" or "wart," it slowly spreads, but years may pass before the ulcer is as large as a sixpence. When first seen we generally find a shallow ulcer, covered by a thin scab, most often involving the skin at the inner end of the lower lid. Its edge is raised, sinuous, nodular, and very hard, but neither inflamed nor tender. Slowly extending both in area and depth, it attacks all tissues alike, finally destroying the eyeball and opening into the nose. In a very few chronic cases the disease remains quite superficial, and cicatrization may occur at some parts of the ulcerated surface. Now and then a considerable nodule of growth forms in the skin before ulceration begins.

The diagnosis is generally easy. A long-standing ulcer of the eyelids in an adult is nearly certain to be rodent cancer. *Tertiary syphilitic ulcers* are much less chronic, more inflamed and punched out, and devoid of the very peculiar, hard edge of rodent ulcer; moreover they are very rare. *Lupus* seldom occurs so late in life as rodent cancer, presents more inflammation and much less hardness, and is often accompanied by lupus elsewhere on the cutaneous or mucous surfaces. Lupus is seldom difficult to distinguish on the eyelids from tertiary syphilis, the latter being more acute, more dusky, and showing more

loss of substance, with none of the little, ill-defined, soft tubercles seen in lupus.

When a *chancre* occurs on the eyelid[1] the induration and swelling are usually very marked, the surface abraded and moist, but not much ulcerated; the glands in front of the ear and behind the jaw become much enlarged.

Several cases are on record in which a hard chancre formed on the palpebral conjunctiva, so far from the border of the lid as to be quite concealed. In such cases the swelling bears considerable resemblance to a large Meibomian cyst; there are enlarged glands and well-marked constitutional symptoms.

Treatment of Rodent Cancer. Early removal is of great importance, and probably the more so in proportion to the youth of the patient. Chloride of zinc paste or the actual cautery is necessary in addition to the knife in bad cases; scraping may also be employed. The disease is very apt to return locally. Even in very advanced cases, where complete removal is impossible, the patient may be made much more comfortable, and life probably prolonged, by vigorous and repeated treatment.

Tubercle of the Conjunctiva is generally primary; it begins in the upper lid in the tarsal conjunctiva, or in the retrotarsal fold; as a rule, the upper lid is swollen, and when everted presents either a punched-out ulcer with a gray base, or a mass of small gray miliary tubercles. The pre-auricular gland is very frequently enlarged, and may suppurate. If left alone the disease may spread to the eyeball, or invade the substance of the lid, and may lead to secondary infection of other parts of the body. The diseased parts should be excised, or thoroughly scraped and cauterized, and the operation should be repeated as long as any trace of the disease remains.

[1] An interesting monograph on this subject was read by Dr. De Beck at the American Ophth. Soc., July, 1886.

Congenital ptosis is a not very rare affection. It may be double or unilateral, is present from birth, and its causation is unknown. I believe it is never complete. It sometimes seems to diminish in the first few years of life, but probably never disappears. Although the lid droops, the skin is often scanty, the lid being tight and deficient in the natural folds. Operations have been devised for producing deep cicatricial bands, by means of subcutaneous sutures passed from the brow to the tarsus (Bowman, Pagenstecher, Wecker). Panas has devised a new operation more recently. These rather tedious procedures avoid the risk of further shortening of the lid which attends the simpler operation of removing an elliptical fold of skin. I have obtained considerable improvement from Pagenstecher's operation.

Epicanthus is a rare condition, in which a fold of skin stretches across from the inner end of the brow to the side of the nose, hiding the inner canthus. If it does not disappear as the child's nose develops, an operation—removal of a piece of skin from the bridge of the nose, sometimes combined with canthoplasty—is indicated.

Congenital trichiasis. This condition is not very uncommon in children; the lashes of the lower lid, instead of having their normal direction, are turned upward and backward, and come into contact with the globe, giving rise to irritation of the conjunctiva and cornea. To restore the lashes to their proper direction, an elliptical piece of skin should be removed from the lower lid.

CHAPTER V.

DISEASES OF THE LACHRYMAL APPARATUS.[1]

THESE may be divided into the affections of the secreting parts—the lachrymal gland and its ducts; and those of the drainage apparatus—the puncta, canaliculi, lachrymal sac, and nasal duct. In the great majority of cases the fault lies entirely in the drainage system.

The flow of tears over the edge of the lid, "watery eye," is called *epiphora* or *stillicidium lacrymarum*. No useful purpose is served by keeping the two names, and only the former will be here used. *Lachrymation* indicates the increased flow which often accompanies inflammation of the eyeball.

Diseases of the Secretory Apparatus.

Dacryoadenitis.—Inflammation of the lachrymal gland is of rare occurrence, either in the acute or chronic form. It is indicated by swelling and œdema of the upper lid, and pain and tenderness on pressure of the gland and the adjacent supraorbital margin. The disease may assume a purulent form, when an abscess may open either upon the conjunctiva or through the skin.

Rheumatism, cold, syphilis, septicæmia, and mumps have all been ascribed as the cause in various cases, while the spread of inflammation from the conjunctiva and cornea has been noted in a number of instances.

TREATMENT.—Hot applications and poultices in the early stages, followed by free incision under the supraorbital region as soon as pus has formed. In the chronic

variety the local application of absorptive ointments, such as the mercurial and compound iodine, should be employed, while potassium iodide, mercury, and the salicylates should be administered internally. In acute cases an active calomel purge should be prescribed, followed by large doses of quinine.

Neoplasms, such as sarcoma and adenoma, and hypertrophy of the gland, are of rare occurrence. The latter is at times of congenital origin, but is usually an affection of later years. The gland may attain a large size, and cause serious damage to the eyeball by compression.

Diseases of the Excretory Apparatus.

The drainage system may be at fault in any part from the puncta to the lower end of the nasal duct.

The slightest change in the position of the lower punctum causes epiphora. In health the punctum is directed backward against the eye; if it look upward or forward the tears do not all reach it, and some will then flow over the lid. Thus in paralysis of the facial nerve the patient sometimes comes to us for epiphora before he notices the other symptoms; the watering is caused partly by loss of the compressing and sucking action of the punctum that is effected in winking, by those fibres of the orbicularis which lie in relation with the lachrymal sac, partly by a slight falling of the lid away from the eye and a consequent displacement of the punctum. The various chronic diseases of the border of the lids (ophthalmia tarsi), and also granular disease of the conjunctiva (granular lids), are common sources of (1) tumefaction, with narrowing, of the puncta and canaliculi; (2) cicatricial stricture of the same parts; in both cases the puncta are displaced as well as constricted. Narrowing even to complete obliteration of the puncta is sometimes seen as the result of former inflammation, of which all traces have long since passed away.

Wounds by which the canaliculi are cut across cause their obliteration, and epiphora is the result.

In all the above cases the epiphora is accompanied by a visible change in the size or position of the punctum, none of the signs of inflammation in the lachrymal sac or stricture in the nasal duct being present; and simple division of the canaliculus will cure, or much relieve, the watering. See Operations. This is, however, seldom necessary in the epiphora of facial paralysis.

The canaliculus is occasionally plugged by the growth in it of a mycelial fungus, which, mingled with pus-cells and mucus, forms a yellowish or greenish, putty-like concretion. These masess sometimes calcify, and are then called dacryoliths.[1]

Epiphora not explained by the above causes is usually due to obstruction in the nasal duct, and is accompanied by distention and disease of the lachrymal sac from the same cause. *Primary* disease of the lachrymal *sac* is rare.

Obstruction of the nasal duct is usually caused by chronic thickening of the mucous and submucous tissues lining the canal. Dense, hard thickening causes a stricture, often very tight and unyielding; but obstruction is often present though the canal be of full size or perhaps even dilated,[2] excess of mucus being apparently the chief cause. Disease of the duct occurs at all ages, and is more common in females than males.[3] In some cases the change evidently forms a part of a chronic disease of the naso-pharyngeal mucous membrane, but in many no cause can be assigned. Sometimes stricture is the result of periostitis or of necrosis, and of these conditions syphilis, either acquired or inher-

[1] The same term is applied to concretions, still more rare, in the ducts of the lachrymal gland.

[2] There can be little doubt that the healthy nasal duct varies much in size in different persons (Noyes).

[3] In a group of 113 consecutive cases I find 89 females and 24 males.

ited, scarlet fever, and smallpox are the more common causes. Injuries to, and growths in, the nose, or invading it, account for a few cases.

A stricture may be seated at any part of the duct; but the upper end, where there is often a natural narrowing, is the commonest spot.

Obstruction of the nasal duct, by preventing the escape of tears, leads to *distention of the lachrymal sac,* to chronic thickening of its lining membrane, and increased secretion of mucus. The mucus may be clear or turbid. At length a point is reached at which the distention can be seen as a little swelling under the skin at the inner canthus, *mucocele* or *chronic dacryocystitis.* This swelling can generally be dispersed by pressure with the finger, the mucus and tears either regurgitating through the canaliculi or being forced through the duct into the nose. In cases of old standing the sac is often much thickened, and may contain polypi, and the swelling cannot then be entirely dispersed by pressure.

A mucocele is always very apt to inflame and suppurate, the result being a *lachrymal abscess.* Most cases of lachrymal abscess, indeed, have been preceded by mucocele. Its formation gives rise to great pain, and to tense, brawny, dusky swelling, which, extending for a considerable distance around the sac, is sometimes mistaken for erysipelas. The matter always points a little below the tendo palpebrarum; the pus often burrows in front of the sac, forming little pouches in the cellular tissue, and if allowed to open spontaneously, a fistula, very troublesome to cure, is likely to follow. If seen early, before there is decided pointing, it is best to open the abscess by slitting the lower canaliculus freely into the sac, and passing a knife down the nasal duct; anæsthesia is usually necessary. If interference be delayed, the skin over the sac soon becomes thinned, and the abscess is then best opened through the skin by

a free puncture inclined downward and a little outward; no anæsthetic is necessary, and the resulting scar is insignificant. When the thickening has subsided, under the use of warm lead lotion dressing, the stricture of the duct is to be treated; but the mucocele will form again, and another abscess may occur at any time unless a free passage can be restored down the nasal duct.

Obstinate chronic conjunctivitis is often set up by unrelieved lachrymal obstruction (p. 121). It has long been known that severe suppurative inflammation is very likely to occur after any operation performed on the cornea when there is pus in the lachrymal sac. See Cataract. These evidences of local irritation and infection are now known to depend upon septic organisms, which, owing to the obstruction, collect in the lachrymal sac.

Treatment of Mucocele and Lachrymal Stricture. The object aimed at is the permanent dilatation of the stricture; but, whether this can be gained or not, a free opening from the canaliculus into the sac should be maintained, so that the secretions may be often and easily squeezed out.

This may be either palliative or curative. The former consists in repeatedly pressing the contents of the lachrymal sac into the nose by the finger, and by the employment of antiseptic and astringent eye washes, or by throwing a stream of boric acid solution into the sac by means of an Anel syringe. Attention must be directed toward the nasal mucous membrane, and any local irritation existing about the nasal opening of the duct must be controlled with local applications.

The curative plan of treatment resolves itself into some form of surgical procedure. These measures have been conveniently classed by Theobald under four heads: 1. Those which aim to restore the natural passages. 2. Those which have for their object the formation of a new passage

into the nose for the tears. 3. Those which aim at the obliteration of the natural passages—the lachrymal sac and duct. 4. The removal of the lachrymal gland for the purpose of arresting the secretion of tears.

Dilatation by probing, Chapter XXII., is the ordinary and best treatment for all strictures, whether there be mucocele or not, the rule being to use the largest probe that will pass readily. The probing is repeated every few days or less often, according to the duration of its effect, and often needs to be continued for weeks or months. The patient may sometimes learn to use the probe himself. When the stricture is tough and tight, it is best at once to divide it by thrusting a strong-backed, narrow knife down the duct, and afterward to use probes. In cases where the stricture is quite soft, and the obstruction due rather to general thickening of the mucous membrane and over-secretion of mucus, than to dense fibrous thickening, frequent washing out of the duct with water, or weak astringents, by means of a lachrymal syringe, is quite as beneficial as, and less painful than, probing. The diligent use of astringent lotions to the conjunctiva is also useful, particularly in soft strictures, some of the lotion reaching the sac and duct. In cases of long standing, where other treatment has failed and the sac is much thickened, or when it is necessary to perform an operation like extraction of cataract, excision of the lachrymal sac, or its complete obliteration by the actual cautery, should be resorted to; extirpation of the lachrymal gland is also occasionally practised. For refractory children, and for patients who cannot be seen often, a style of silver or lead, passed in exactly the same way as a probe, but worn constantly for many weeks, is very useful; but it may slip into the sac out of reach unless furnished with a bend or head so large as to be somewhat unsightly. As a rule, probing should not be begun until the inflammatory thickening and ten-

derness following a lachrymal abscess have subsided. If the probe be used too often, or with much violence, or if false passages be made, the case may easily be made worse instead of better. It must be confessed, indeed, that in many lachrymal cases, whether the stricture be soft or firm, treatment, however skilful, gives only partial relief to the epiphora.

Suppuration of the lachrymal sac, on one or both sides, sometimes takes place in newborn infants without apparent cause; if there be much redness, the abscess should be opened, but the suppuration is sometimes chronic, and will cease under the use of astringent lotions. The cases of epiphora with contracted punctum, which are sometimes met with in older children, may perhaps be the consequences of this infantile suppuration.

Cases in which the sac or duct is obliterated by injury can seldom be relieved.

CHAPTER VI.

DISEASES OF THE CONJUNCTIVA.

THE conjunctiva, like the urethra, is subject to purulent inflammation, and, like the respiratory mucous membrane, is liable to the muco-purulent and to the membranous or diphtheritic forms of disease. All cases in which there is yellow discharge are in greater or less degree contagious. The congestion, which forms a part of conjunctivitis, is much influenced by age; the younger the patient the less is the congestion in proportion to the discharge—a fact to be borne in mind in examining patients at both ends of the scale.

Purulent ophthalmia (O. neonatorum, Gonorrhœal O., Blennorrhœa of the conjunctiva) is generally due to contagion from the same disease, or from an acute or chronic discharge from the urethra or vagina, which may or may not be gonorrhœal. It is commonest in newborn infants whose eyes have been inoculated from the mother during birth; next in adults with gonorrhœa; it is also seen sometimes in young girls who have non-venereal discharge from the genitals.

The active cause of this form of conjunctivitis is a micro-organism, the gonococcus, first discovered by Neisser in 1879. These are found in the pus-cells of the conjunctival discharge, and also in the superficial cells of the conjunctiva itself; they are arranged in pairs, which are generally aggregated together. The gonococcus is said (1) to be absent in some of the milder forms of infantile ophthalmia; (2) when cultivated to be capable of producing purulent

ophthalmia by inoculation; (3) to be usually present in the vaginal discharge of women whose babies have purulent ophthalmia. Gonorrhœa was experimentally produced by inoculation with pus from purulent ophthalmia long before the days of bacterial pathology. Like gonorrhœa, purulent ophthalmia may occur more than once. It varies greatly in severity, but is, on the whole, much worse in adults than in infants, perhaps because there is much more adenoid tissue in the conjunctiva of adults than of babies (Widmark).

From an examination of the records of 158 cases of purulent ophthalmia in adults occurring in the wards at Moorfields[1] the disease is found to be more common in males than in females in the proportion of 126 to 32, and the right eye is more frequently attacked than the left. The influence of age on the prospect of recovery is very great; early adult life is the time when the resistance is greatest; practically every eye that was attacked when the patient was over forty was lost. The other modifying causes are the duration of the urethral discharge at the time of the inoculation and the time of beginning treatment; inoculation during the later stages of the gonorrhœa led to milder attacks in the eye, and the earlier the patient came under treatment the better the result. In many of the cases there was a history of "weak eyes" before the attack; this may have been due to a congestion of the anterior part of the eye from the circulation of the gonorrhœal poison in the blood, or to a previous condition of the eyelids produced by blepharitis or granular disease.

The disease sets in from twelve to about forty-eight hours after inoculation; in infants the third day after birth is almost invariably given as the date when discharge was first noticed. Itchiness and slight redness of conjunctiva

[1] Holmes Spicer: Ophthalmic Hospital Reports, vol. xiii. p. 211.

soon pass on to intense congestion of conjunctiva, with chemosis, tense inflammatory swelling of the lids, great pain and discharge. The discharge at first is serous, or like turbid whey, but soon becomes more profuse, creamy (purulent), and yellow, or even slightly greenish. Dark, abrupt ecchymoses are often present. The lids, always swollen, hot, and red, in bad cases become very tense and dusky. The upper lid hangs down over the lower, and is often so stiff that it cannot be completely everted. The conjunctiva is succulent and easily bleeds.

The disease if untreated declines spontaneously, and the discharge almost ceases in about six weeks, the palbebral conjunctiva being left thick, relaxed, and more or less granular. Cicatricial changes, identical with, but less severe than, those resulting from chronic granular lids, and analogous to those which occur in stricture of the urethra, sometimes follow; considerable permanent thickening of the ocular conjunctiva may also occur.

There is a great risk to the cornea in this disease, partly from strangulation of the vessels, partly from the local influence of the discharge. If within the first two or three days the cornea becomes hazy and dull, like that of a dead fish, there is great risk that total or extensive sloughing will occur. In many of the milder cases ulcers form a little below the centre, and rapidly cause perforation. In other cases clear, deep ulcers form close to the edge of the cornea. There is less risk of ulceration of the cornea in the purulent ophthalmia of infants than in that of adults. Either one or both eyes may be attacked; in adults one eye often escapes; in infants, where the inoculation occurs during birth, both eyes almost always suffer.

TREATMENT. If only one eye be affected, and the patient be old enough to obey orders, the sound eye must be covered with the shield introduced by Dr. Buller; take two pieces of India-rubber plaster, one $4\frac{1}{2}''$, the other $4''$

square, cut a round window in the middle of each, and stick them together, with a small watch-glass inserted into

FIG. 44.



Buller's shield.

the window. The plaster is fixed by its free border, and by other strips, to the nose, forehead, and cheek, and the patient looks through the glass; the lower outer angle is left open for ventilation; particular attention is to be paid to the fastening on the nose. All concerned are to be warned as to the risk of contagion and the means of conveying it. The essential curative measures are: 1. Frequent removal of the discharge by the free use of weak antiseptic or astringent lotions (F. 3, 12, 13, 16, 17, 22). Every hour, day and night, the lids are gently opened and the discharge removed with soft bits of moistened rag

or cotton wool. In adults, where the swelling is often extreme and very brawny, the cleansing must be done very gently, lest the congestion and irritability be increased. 2. Iodoform, at first extensively tried, has, I believe, not given satisfaction in this disease. Many surgeons greatly prefer weak nitrate of silver (F. 3) to all other remedies. 3. Strong solutions of nitrate of silver, or the mitigated solid nitrate (F. 1 and 2), are of great service in shortening the attack and lessening the risks, and, whatever other treatment be adopted, they should be used in all severe cases unless specially contraindicated. The above-mentioned analysis showed the very great superiority of strong nitrate of silver (grs. x or xx to ℥j) over all other kinds of treatment. A ten- or twenty-grain solution is brushed freely over the conjunctiva of the lids, everted as well as possible, and freed from discharge. If the mitigated stick is used, more care is needed; and to prevent too great an effect it is to be washed off with water, after waiting about fifteen seconds. These strong applications must be made by the surgeon. The pain caused by them is lessened, and the benefit increased, by free bathing with cold or iced water afterward. The application is not to be repeated until the discharge, which will be markedly lessened for some hours, has begun to increase again; once a day is enough in many cases. 4. Between the cleansings either warm or cold applications; warmth is often preferred by the patient. 5. In the early stage, in adults, several leeches to the temple will give relief, or, if the swelling be very tense, we may divide the outer canthus with scissors or knife, and thus both bleed and relax the parts at the same time. Removal of the ring of conjunctiva which overlaps the cornea is valuable when the chemosis is severe. 6. The lids should be often anointed with a simple ointment.

Protargol has lately been substituted for silver in the

treatment of purulent conjunctivitis, with excellent results. The drug possesses all of the bactericidal properties of the silver without causing so much pain. It should be used in the strength of from 1 to 5 per cent.

The following additional precautions are important: Strong nitrate of silver applications are unsafe in the earliest stage, before free discharge has set in, and also in cases where, even later in the disease, there is much hard, brawny swelling of the ocular conjunctiva and comparatively little discharge; cases, in fact, approaching the condition known as diphtheritic ophthalmia. In these, either very cold or very hot applications, leeches, cleanliness, and weak lotions should be chiefly relied upon. Ice and leeches are seldom advisable for infants. It is of extreme importance to begin treatment very early, for the cornea is often irreparably damaged within two or three days. The patients, if adults, are often in feeble health, and need supporting treatment. Ulceration of the cornea does not contraindicate the use of strong nitrate of silver if the discharge is abundant. Treatment must be continued so long as there is any discharge, for a relapse of purulent discharge often takes place if remedies are discontinued too soon. I once saw hemorrhage continuing for some time, without apparent cause, from the conjunctiva of the lid, in a child recovering from purulent ophthalmia. Serious conjunctival hemorrhage has been noted by Pomeroy and Schmidt-Rimpler.

The systematic *prevention of ophthalmia neonatorum* by the cleansing and disinfection of the eyes of every infant immediately after birth, sometimes preceded by disinfection of the maternal passages, has been introduced by Credé and largely carried out in many lying-in hospitals, especially on the Continent. Credé applies a few drops of a 2 per cent. solution of nitrate of silver (about 8 grs. to ℥j) to the conjunctival sac once. Various other agents or

weaker solutions of silver have been used. The general result of such measures has been to reduce the number of cases in an astonishing degree; and as it is calculated that about a third of all the blind in Europe have become so by the ravages of this disease, considerable importance is to be attached to the general adoption of Credé's principle by medical men and midwives.[1]

Catarrhal Conjunctivitis. *Simple Acute Conjunctivitis.*—This is the most common and best characterized of the acute ophthalmias. The disease attains its height very quickly, almost always attacks both eyes, and recovery is spontaneous in about a fortnight. All stages of life are liable, but childhood and early adolescence are especially prone to it. The lids are somewhat swollen and red, but never tense. Often the conjunctivæ of the lids is alone infected, but in the severer cases the bulbar conjunctiva is affected as well. The secretion is usually mucoid in character, and causes the eyelids to "stick" on awakening in the morning; but in other cases it becomes mucopurulent and is very abundant. There are often ecchymotic patches in the conjunctiva. The cornea seldom suffers.

The symptoms are often most annoying, preventing sleep, those afflicted with it complaining of a sensation of sand in the eye, of heaviness of the eyelids, and of the secretions excoriating the lids and the surrounding skin.

The causes are mechanical irritation, from either the presence of a foreign body or exposure to wind, dust, or smoke. The disease may also accompany the exanthemata, or may be found in association with constitutional disorders, like typhoid fever, or with disease of some of the surrounding structures, such as eczema of the lids and nasal catarrh.

Acute Catarrhal Conjunctivitis.—This is also known as

[1] Particulars and statistics may be found in Edinburgh Medical Journal, April, 1883 (Dr. A. R. Simpson), and in more recent papers.

acute contagious conjunctivitis, epidemic conjunctivitis, and *pink eye*. This variety is a special form of conjunctivitis, and is due to a specific bacillus. Koch isolated this bacillus when studying the acute conjunctivitis of Egypt. Weeks discovered it independently in New York, and Morax has studied its development in Paris. The pneumococcus of Fränkel, which is held by Gifford to be a frequent cause of acute conjunctivitis, according to Parinaud and Morax is found but rarely in this disease.

This form of conjunctivitis is most common in warm weather, or perhaps at the change from cold to warm. All ages are liable, and both eyes are usually affected.

In this variety acute symptoms are preceded by a short and mild period of incubation. At the end of thirty-six hours the entire conjunctiva becomes swollen and injected, and minute hemorrhagic areas appear scattered over the membrane. The swelling of the conjunctiva is most marked in the retrotarsal folds, bulbar chemosis being rare. The lids, as a rule, are greatly swollen and glued together by the thick, ropy secretion. The eyes feel hot and burn, and the sensation of their containing sand is complained of. The disease attains its height in three days, and the acute symptoms subside in about ten days; but three weeks or more elapse before the conjunctiva regains its normal appearance. The prognosis is good, as the cornea is but rarely implicated.

The disease is very contagious, and if care be not taken to isolate these already affected the other members of the family usually suffer.

Although the history of its epidemic character will suggest the diagnosis in many cases, recourse must be had to the microscope to determine its precise nature.

TREATMENT.—In *ordinary simple conjunctivitis* the removal of the cause, stopping the use of the eyes, protecting them from light and dust by dark glasses, and the employ-

ment of a mild antiseptic wash will be sufficient to attain a cure. Ice compresses applied for fifteen minutes, every two or three hours, will afford considerable relief to the subjective sensations. Careful attention to the health is necessary. The patient should not be confined to the house, but with a large shade over both eyes should take plenty of exercise in fine weather. *The eyes should not be bandaged in any form of conjunctivitis, and poultices should never be employed.* If there be not too much irritation and swelling of the conjunctiva, and if the secretion be at all marked, a weak solution of silver nitrate (gr. ij–v to f ℥j) should be brought in contact with the inflamed conjunctiva by means of a swab, the effect of this drug being immediately neutralized by salt water. The edges of the lids should be kept moist with vaseline, and after the acute stage has passed zinc sulphate and alum (gr. j to f ℥j) should be employed.

In *acute contagious conjunctivitis* isolation should be insisted upon and cold compresses maintained constantly night and day. The eyes should be flushed repeatedly and freed from all discharge with boracic acid solution, and silver nitrate applied as in simple conjunctivitis. Gifford strongly recommends the employment of zinc chloride (gr. j to f ℥j) as a collyrium, claiming for this astringent almost specific properties in this affection. Lead acetate (gr. j to f ℥j), hydrogen peroxide, and formalin (Schering's solution, 1 : 500 to 1 : 200) have also been employed.

Parinaud has described a rare form of conjunctivitis due to infection of animal origin, probably corresponding to the lymphoma of the conjunctiva of Goldzieher. In addition to swelling of the lids and mucopurulent discharge, large polypoid granulations appear upon the conjunctiva, especially in the retrotarsal folds. Usually but one eye is affected, and the lymphatic glands of the same side may suppurate. No microörganism has been isolated. The

disease usually lasts several months, but complete recovery is attained. In a case of this nature occurring in a patient with Malta fever, the Editor caused the disappearance of the granulations by the prolonged use of alum and silver nitrate. Surgical removal of the polypoid masses is not advised.

Follicular conjunctivitis. This occurs generally in children or young adults, and is characterized by the formation of small, clear elevations, consisting of adenoid tissue, in the conjunctiva of the lower lid; in some cases they are present also in the retrotarsal fold of the upper lid. These granulations often give rise to no symptoms, and are only part of a general tendency to adenoid enlargement. They occur mainly as the result of overcrowding, living in unventilated rooms, or are due to the overuse of atropine. This condition may have no significance, but it undoubtedly predisposes the patient to acute attacks of conjunctivitis of various kinds, either of the muco-purulent or granular varieties.

Some forms of acute conjunctivitis, with little or no discharge, are seen both in children and adults, which do not conform to the above types, and are of comparatively slight importance. Many such appear to depend on changes of weather or exposure to cold, and are complicated with phlyctenulæ. A few are distinctly rheumatic. The conjunctiva is involved more or less in herpes zoster of the ophthalmic division of the fifth nerve, in erysipelas of the face, in the early stage of measles, and slightly in eczema of the face. Slight degrees of chronic conjunctivitis are set up by various local irritants, dust, smoke, cold wind, etc., and by the strain attending the use of the eyes without glasses in cases of hypermetropia. Mention must be made of the cases sometimes seen in children, where an ophthalmia appears to form part of an impetiginous or herpetic eruption on the face, with which it is simulta-

neous. These again differ from the more common cases, in which the lids, cheek, and lining membrane of the nose are irritated into an eruption by tears and discharge from a pre-existing conjunctivitis.

Muco-purulent ophthalmia of any kind becomes a very important affair if it breaks out in schools or armies, etc., where granular disease of the eyelids is prevalent (p. 113).

Membranous and diphtheritic ophthalmia. In a few cases of ophthalmia, either purulent or muco-purulent, the discharge adheres to the conjunctiva in the form of a membrane, *membranous or croupous ophthalmia.* Still more rarely, in addition to membrane on the surface, the whole depth of the conjunctiva is stiffened by solid exudation, which much impairs the mobility both of the lids and eyeballs, and, by compressing the vessels, prevents the formation of free discharge, and places the nutrition of the cornea in great peril. It is to the latter cases that the term *diphtheritic* has been limited by most authors; but we find many connecting links between the two types, and between each of them and the ordinary purulent and muco-purulent cases.

It is of much consequence in practice, both for prognosis and treatment, to recognize the presence of membranous discharge and of solid infiltration in any case of ophthalmia; for the liability to severe corneal damage is much increased by either of these conditions, especially by the latter. The membrane may cover the whole inside of the lids, or it may occur in separate, or in confluent patches; it often begins at the border of the lid, and is seldom found on the ocular conjunctiva. It can be peeled off, the conjunctiva beneath bleeding freely unless infiltrated and solid; in the latter case the membrane is more adherent, the conjunctiva is of a palish color, and scarcely bleeds when exposed, and there is little or no purulent discharge. In most cases the solid products, whether membrane or deep infil-

tration, pass after some days into a stage of liquefaction, with free purulent secretion. In rare cases the membrane forms and reforms for months. As regards cause: 1. Very rarely the process creeps up to the conjunctiva from the nose in cases of primary diphtheria, or is caused by inoculation of the conjunctiva with membrane; while in a few the ophthalmia forms the first symptom of general diphtheria, or of masked or anomalous scarlet fever. 2. More commonly it is part of a diphtheritic type of inflammation following some acute illness. 3. It may be caused by the overuse of caustics in ordinary purulent ophthalmia. 4. It may be due to contagion, either from a similar case or from a purulent ophthalmia, or a gonorrhœa, the diphtheritic type depending on some peculiarity in the health or tissues of the recipient. Membranous and diphtheritic ophthalmia are seen most often in children from two to eight years old, less commonly in adults and infants. It is more common in North Germany than in other parts of Europe, but severe and even fatal cases are well known in our own country. In two cases I have seen the same condition attack the skin of the eyelids and cause sloughing patches.

The Klebs-Löffler bacillus is present in the secretion as well as other microörganisms, such as staphylococci, streptococci, and non-virulent Xerosis bacilli.

Treatment. In treatment the cardinal point is not to use nitrate of silver in any form when there is scanty discharge and much solid infiltration of the conjunctiva. The agents to be relied upon are (1) either ice or hot fomentations—ice, if it can be used continuously and well; fomentations, to encourage liquid exudation and determination to the skin if the cold treatment cannot be carried out, or fails to make any impression on the case; (2) leeches, if the patient's state will bear them; (3) great cleanliness. The presence of membrane is no bar to the use of caustics, provided that the conjunctiva is succulent, red, and bleeds

easily. Mr. Tweedy strongly advises quinine lotion used very frequently (F. 21). The constitutional treatment with antitoxin has yielded distinctly favorable results. Standish found that the injections should be repeated as often as every sixteen hours.

Granular ophthalmia (trachoma) is a very important malady, characterized by slowly progressive changes in the conjunctiva of the eyelids, in consequence of which this membrane becomes thickened, vascular, and roughened by firm hemispherical elevations, instead of being pale, thin, and smooth. The change usually begins in the conjunctiva of the lower lid, extending to the submucous tissue of both lids at a later period, and giving rise to the growth of much organized new tissue in the deep parts of the conjunctiva. This tissue is afterward partly absorbed and partly converted into dense, tendinous scar, which by very close shrinking often gives rise to much trouble. It is stated by Reid and others that trachoma follicles come to the surface, open, discharge their contents, and leave minute ulcers; but it cannot be said clinically that trachoma is an ulcerative disease, and the prominences are not "granulations" in the pathological sense.[1] There have been, and still are, extraordinary differences of opinion as to the origin and nature of the "granulations" or "trachoma bodies" in this disease. The latest researches favor the view that they are derived from natural lymphatic follicles. Fig. 45 shows a section through some recent trachoma bodies.

The disease shows itself in two forms:

(*a*) The papillæ undergo considerable enlargement without the appearance of granulations on the surface; the conjunctiva covering the tarsus of the upper lid is most affected, and appears red and velvety. This is known as the *papillary* form.

[1] I am aware that Raehlmann makes a contrary statement.

(*b*) The other variety shows itself by the presence on both lids of a number of rounded, pale, semi-transparent bodies like little grains of boiled sago; the so-called

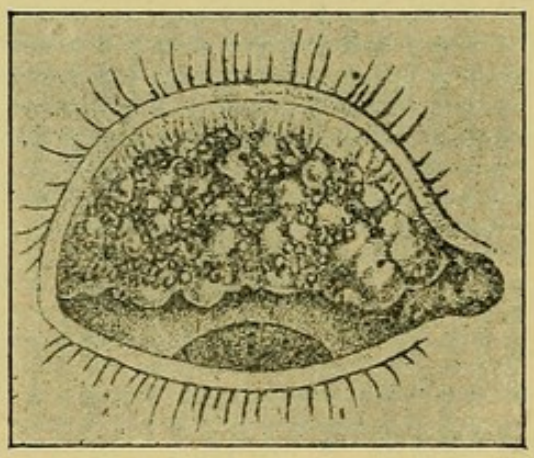
FIG. 45.



Microscopical section through four recent trachoma bodies, "sago-grain granulation," from the lower lid of a young Irish soldier whose eyes became affected in the Egyptian campaigns. The epithelial cells become almost indistinguishable from those of the growth where they cover the largest nodule. No reticulum can be made out between the cells of which the growths are composed. × 14.

"vesicular," or "sago-grain," or "follicular" granulations (Fig. 46).

FIG. 46.



Conjunctiva of upper lid in chronic granular conjunctivitis. (ARLT.)

The two forms of conjunctival affection may occur separately, but are usually combined.

In the earlier stages there may be congestion of the conjunctiva with a good deal of discharge; after a time the discharge lessens, but the granulations remain; in some cases the amount of congestion and discharge is never great, and there is little to call attention to the eyes.

Granular disease is very important because it greatly increases the susceptibility of the conjunctiva to take on acute inflammation and to produce contagious discharge; makes it less amenable to treatment, and very liable to relapses of ophthalmia for many years; and often gives rise to deformities of the lid and to serious damage of the cornea. In crowded poor-law schools we see many cases of granular lids in which there is no history of an acute attack having ever occurred, but in ordinary practice it is rare to see such.

Chronic granular disease is the result (1) of prolonged overcrowding, or rather of long residence in badly ventilated and damp rooms; it used to be very abundant in the army and navy, and is still seen in great perfection in workhouse schools; (2) a generally low state of health, no doubt, increases the susceptibility to it; (3) it is, *cæteris paribus*, more common and most quickly produced in children; (4) certain races are peculiarly liable to suffer—*e. g.*, the Irish, the Jews and some other Eastern races, and some of the German and French races. The Irish and Jews carry it with them all over the world, and transmit the liability to their descendants wherever they live. Negroes in America are said by Bennett to be immune to trachoma, but his observations have been confined to the Southern States; (5) damp and low-lying climates are more productive of it than others; thus it is rare in Switzerland. Possibly what are now race tendencies may be the expression of climatic conditions acting on the same race through many generations. It is difficult clinically to decide whether the trachoma growths, apart from the discharge, are caused by contagion or by the influence of non-vital causes, such as damp and impure air. They are probably due to an increase of normally existing adenoid tissue, which acts as a filtering agent to prevent the entrance of deleterious matters into the blood. When accompanied

by discharge the disease is contagious; and it is generally held that the discharge from a case of trachoma is specific —*i. e.*, that it will give rise by contagion not only to muco-purulent or purulent ophthalmia, but also to the true granular disease.

Sattler, in 1881–82, believed that he had discovered a specific microbe for trachoma; his results have been substantially confirmed by Michel and others, but proof is still wanting that the diplococcus of Sattler is the cause of trachoma. Most of the micro-organisms hitherto described have been found by Ridley in the normal conjunctiva.

Those who practise in the army, or who have charge of such institutions as pauper schools, will find that in practice the causes of the chronic granular condition are inextricably mixed up with all kinds of facilities for contagion, and that it will be necessary to fight against two enemies —the causes predisposing to chronic granular disease, and the sources of contagious discharge. The former is to be combated by improved hygienic conditions, especially by free ventilation, dry air, abundant open-air exercise, and improvement of the general vigor. The sources of contagion are endless, especially since, as has been stated, granular patients are liable to relapses of muco-purulent discharge from almost any slight irritation. Frequent inspection of all the eyes, rigid separation of all who show any discharge or are known as especially subject to relapses, arrangements for washing such as will prevent the use of towels and water in common, extreme care against the introduction of contagious cases from without—such are the chief preventive measures. Extra precautions will be needed in time of war or famine, or when measles or scarlet fever are prevalent, or during marches through hot, sandy, or windy districts.

Treatment. The curative treatment, when discharge is present, does not differ from that of the acute ophthal-

miæ already given. The use of strong astringents, solid sulphate of copper, or caustics, nitrate of silver in strong solution, or in the mitigated solid pencil, or perchloride of mercury (F. 11), however, is generally needed in order to make much impression on the granular state of the lids. The lids being thoroughly everted, are touched all over with one or other application, and this is repeated daily, or less often; some experience being required before we can decide how often to touch the eyelids in each case. By careful treatment on this principle most patients may be kept comfortably free from active symptoms, many relapses may be prevented, the duration of the disease shortened, and the risks of secondary damage to the cornea much lessened. Do what we will, however, granular disease, when well established, is most tedious, and fastens many risks and disabilities on its subjects for years to come.

For routine treatment on a large scale nothing is so effectual as nitrate of silver, either a ten- or twenty-grain solution or the mitigated solid point (F. 1 and 2). But silver has the disadvantage of sometimes permanently staining the conjunctiva after long use, and in very chronic cases I think either sulphate of copper or the lapis divinus (F. 5) is to be preferred, especially as the patient may sometimes be taught to evert his own lids and use it himself. The solid mitigated nitrate of silver needs washing off with water at first, but in old cases it is often better not to do so.

Various operative measures have been recommended for shortening the duration of the disease; among these are the burning of the individual granulations with the galvano-cautery, and expression or scarification of the granulations.

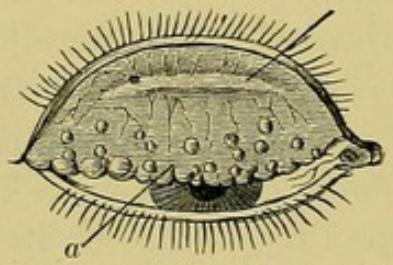
The method of expression is carried out by everting the lid, grasping it between roller forceps, and squeezing out

the contents of the granulations; it is often combined with the application of strong perchloride of mercury to the lid.

These methods undoubtedly lead to a considerable improvement in the condition of the lids, which is sometimes permanent; but with the adoption of very severe methods there is always a risk of increasing the contraction of the conjunctiva.

Results of Granular Disease. Friction by the granulations of the upper lid, Fig. 47, *a*, especially in

Fig. 47. *b*



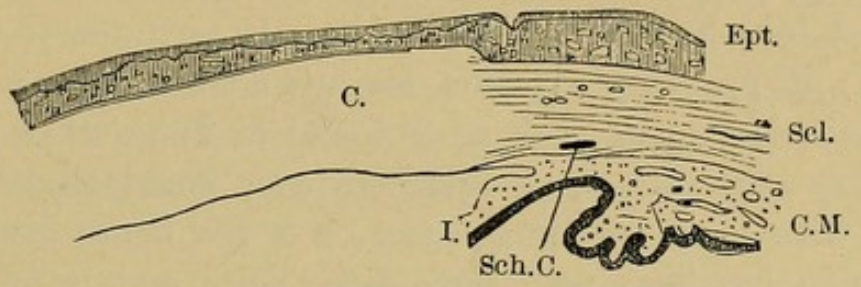
Granular upper lid. *a*. Granulations. *b*. Line of scar in typical position, parallel with border of lid.

cases of long standing where some scarring is present (*b*), often causes cloudiness of the cornea, partly from ulceration, but mainly from the growth of a layer of new and very vascular tissue in the superficial layers of the cornea—*pannus*,[1] Fig. 48. In later periods the conjunctiva and deeper tissues are shortened and puckered by the scar following absorption of the "granulations," Fig. 47, *b*. These changes, when severe, often lead to inversion of the border of the lid, *entropion;* when slighter, some or all of the lashes may be distorted so as to rub against the cornea,

[1] It is doubtful how far the development of pannus is due to friction, or to extension of the trachoma over the sclerotic to the cornea. Trachoma bodies may certainly be sometimes seen on the ocular conjunctiva. Raehlmann states that the first sign of pannus consists in a collection of lymph-cells in the cornea beneath Bowman's membrane; subsequently a layer resembling adenoid tissue is found there containing blood and lymphatic vessels. That friction may alter the epithelium is proved by certain cases in which the upper half of the cornea loses its polish during a temporary papillary roughening of the upper lid.

without actually turning inward, *distichiasis, trichiasis;* and these conditions are often combined with pannus. Pannus

FIG. 48.

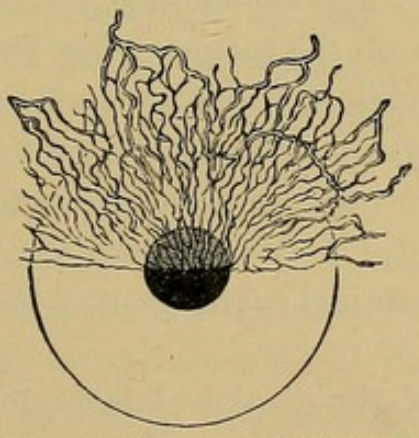


Section showing layer of new and vascular tissues (*pannus*) between epithelium (*Ept.*) and cornea (*C.*). *Scl.* Sclerotic. *C. M.* Ciliary muscle. *Sch. C.* Schlemm's canal. *I.* Iris. × about 10 diameters.

begins beneath the upper lid; its vessels are superficial and continuous with those of the conjunctiva, and are distributed in relation to the parts covered by the lid, not in reference to the structure of the cornea, Fig. 49. The proper corneal tissue suffers but little except where ulcers occur; but when the vascularity is extreme it may soften and bulge, even without ulcerating.

Pannus disappears when the granular lid or the dis-

FIG. 49.



Pannus affecting upper half of cornea.

placement of lashes is cured. Very severe and universal pannus is sometimes best treated by the induction of acute

conjunctivitis, the inflammation being followed by obliteration of vessels and clearing of the cornea; this treatment needs judgment and caution. An infusion of the seeds known in commerce as "jequirity" (F. 44), introduced into Europe by de Wecker, is used for the purpose; it probably depends for its action upon a non-organized ferment such as is found in some other seeds. A very acute attack of diphtheritic or purulent ophthalmia with much swelling comes on a few hours after the infusion has been used, lasts a few days, and is followed by a more or less shrinking of the trachoma bodies and of the vessels. It occasionally causes glandular swellings in the neck and considerable general disturbance. Repeated attacks may be induced with safety at intervals of a few weeks. Much difference of opinion exists as to the clinical value of jequirity, owing to its having been often employed too strong and in unsuitable cases; it is not safe unless there are vessels on the cornea, and, safety apart, it is of little or no use if the conjunctiva be succulent and producing pus. It should be reserved for old, dry, granular lids with more or less pannus, and in such I have repeatedly had excellent results from it. Removal of a zone of conjunctiva and subconjunctival tissue, *syndectomy*, *peritomy*, from around the cornea is free from risk and sometimes very beneficial in old cases, which, though severe, are not bad enough for inoculation. In old cases of granular disease, even where no complications have arisen, the upper lids often droop from relaxation of the loose conjunctiva above the tarsal cartilage, and the patient acquires a sleepy look.

For the cure of the displaced lashes and incurved eyelids we may: (1) repeatedly pull out the lashes with forceps; (2) extirpate all the lashes by cutting out a narrow strip of the marginal tissues of the lid; (3) attempt by operation to restore the lashes to their proper direction,

Chapter XXII.; (4) employ electrolysis; for a few lashes I now use sewing needles, inserting several at a time into the hair follicles and passing the current through all at once, by means of a broad eyelid forceps. Such operations well selected and carefully performed give very good results; but as the inner surface of the lid continues to shorten, and this shortening tends to reproduce the original state of things, some of these procedures give only temporary relief.

Chronic conjunctivitis, chiefly of the lower lid, is a common disease, especially in elderly people. There is more or less soreness and smarting, redness and papillary roughness of the inner surface of the lid or of both lids, but very little discharge and no trachoma granulations. The caruncle is red and fleshy, as it is in all forms of palpebral conjunctivitis, and there is often soreness of the lids at the canthi. Lapis divinus is one of the best applications, and yellow ointment is sometimes useful (F. 5 and 25).

Lachrymal conjunctivitis. Troublesome chronic conjunctivitis, often complicated by small pustules at the roots of the lashes, or by chronic blepharitis, is a common result of lachrymal obstruction. Micro-organisms of several kinds associated with pus-formation have been found in these little abscesses, as well as in pus from the lachrymal sac. Palpebral conjunctivitis of long standing, with watering, gummy discharge, and more or less blepharitis, should, especially if confined to one eye, always lead to the suspicion of mucocele or chronic lachrymal abscess.

The rare disease described as amyloid of the conjunctiva seems scarcely to have been noticed in this country. Detailed accounts of its clinical and pathological characters may be found in Knapp's *Archives of Ophthalmology,* vols. x. and xi., and an excellent abstract of one of these papers appeared in the *Ophthalmic Review* for August, 1882.

Spring catarrh. A peculiar and apparently specific

chronic disease, affecting the conjunctiva of the globe and upper lid. In the former situation it takes the form of confluent, broad patches of fleshy-looking thickening, of a light-brown, pink color, slightly overlapping the edge of the cornea for a considerable part of its circumference. In the latter situation it occurs as large, pale, flat-topped granulations, which are sometimes made to assume polygonal outlines by their pressure upon one another. They begin, like trachoma, at the inner and outer end of the lid; either variety may occur separately. The disease is worse in the warm part of the year, but it lasts in some cases many years, and gives but little trouble; the growths on the upper lid do not produce pannus. The thickening is said to consist chiefly of epithelium, and not to affect the deep tissues.

Unlike trachoma, it occurs commonly in all classes of society, and is probably not contagious: hence its differential diagnosis in children at school is very important. Hitherto it has not been much noticed in America, but probably it is not so rare as has been thought.

TREATMENT can be only palliative, for the disease does not yield readily to therapeutic measures. Non-irritating remedies should be applied, as caustics and the stronger astringents increase the inflammation. The Editor has had excellent results follow frequent cleansing of the conjunctival cul-de-sacs with a solution of acetic acid (gr. ij–viij to the ounce). Operative measures are contraindicated.

Conjunctivitis from drugs. The local use of atropine sometimes gives rise to a peculiar inflammation of the conjunctiva and skin of the lid—*atropine irritation.* The conjunctiva of the lids becomes vascular, thickened, and even granular, and usually the skin is reddened, slightly excoriated, and somewhat shining. This effect of atropine is common in old people. Some persons are very susceptible, and cannot bear even a drop or two with-

out suffering in some degree. Scopoline, daturine, and duboisine cause less irritation, and may be used instead; but it is better, if possible, not to use mydriatics at all for a few days. An ointment containing lead and zinc should be applied to the lids, and zinc or silver lotion to the conjunctiva; sometimes glycerine suits better than ointment. In susceptible persons I have not found this peculiar inflammation prevented, either by the use of solutions made with antiseptics or of solutions quite freshly made. Eserine sometimes causes identical symptoms. Congestion of the conjunctiva has been seen among those employed in aniline dye works; conjunctivitis was seen by Trousseau in 4 to 5 per cent. of patients treated for psoriasis by chrysophanic acid. If continued long enough arsenic will in some persons produce redness and congestion of the conjunctiva. The action of jequirity is described on page 120.

Ophthalmia nodosa (Saemisch). This singular affection is brought about by the irritation of the caterpillar hairs introduced into the conjunctival sac. The hairs set up a nodular inflammation of the conjunctiva which may extend to the iris and deeper parts of the eye. The hairs should be removed from the conjunctiva, and the inflammatory symptoms treated as they arise.[1]

Primary shrinking of the conjunctiva (Pemphigus of the Conjunctiva). A very peculiar and rather rare disease, in which, with the phenomena of chronic inflammation, the whole conjunctiva slowly atrophies and contracts, owing to the formation in it of cicatricial tissue. During the earlier stages the thickening of the tarsus and the congestion, with scarring of the palpebral conjunctiva, have sometimes led to the disease being mistaken for trachoma; the two maladies are, however, quite distinct. Finally the whole conjunctival sac disappears, and the free borders of

[1] See paper by Lawford: Ophthalmic Transactions, vol. xiv. 210.

the lids, fixed closely to the globe, are directly continuous with the cornea, which, irritated and dried by exposure and want of secretion, becomes opaque and covered by crusts—"xerosis." No treatment seems of any use.

In some of the cases there has been a history of general pemphigus, and reason to believe that the disease of the conjunctiva resulted from a modified form of pemphigus eruption.

Blindness from Exposure to Intense Light. Snow-blindness.—Chorio-retinitis localized in the macular region has been seen at times in individuals who had observed eclipses without proper protecting glasses. The inflammation originated by this cause is usually quite active and central vision is always affected. Long exposure of the eyes to the glare from snow gives rise to an acúte conjunctivitis attended with intense pain, photophobia, and occasionally conjunctival hemorrhages. Similar attacks result from temporary or even momentary exposure to the intense light of the electric arc; this is likely to occur in the operation of electric welding, when the thickness of the arc is very great.

The effect on the eye seems to be of the same nature as the scorching or blistering of the skin which is sometimes produced under the same circumstances. According to Snell,[1] spectacles made up of six layers of glass, alternately red and blue, are worn as a protection to the eyes by the workmen engaged in this occupation.

[1] British Medical Association, Bristol, 1894.

CHAPTER VII.

DISEASES OF THE CORNEA.

A. Ulcers and Non-specific Inflammatory Diseases.

Inflammation of the cornea may be circumscribed or diffuse, and, though usually affecting the proper corneal tissue, may be limited to the epithelium or either of its surfaces. It may be a local process leading to formation of pus or to ulceration; or the expression of a constitutional disease, such as inherited syphilis; or it may form part, and perhaps only a minor part, of disease involving also the deeper part of the eyeball—the iris (kerato-iritis), or sclerotic (sclero-keratitis), for example.

The different varieties of corneal ulceration and suppurative inflammation form a very large and important contingent of ophthalmic cases. The cornea, although a fibrous structure, is further removed from the bloodvessels than almost any other tissue, and its delicate surface is much exposed; it is, therefore, extremely susceptible both to external irritants and to disturbances of nutrition from defective supply, or bad quality, of blood; ulceration of the cornea always means deficient vitality. Lastly, its surface is so delicate, and its perfect transparency and regularity so important, that slight injuries and irritations are of more moment here than in any other part of the body.

When inflamed the cornea always loses its transparency. If only the anterior epithelium be involved, the surface loses its polish, and looks like clear glass which has been breathed upon—"steamy," or finely pitted—a condition

occurring in many states of disease. Thickening of the epithelium, and, still more, exudation into the corneal tissue, are shown by a white, grayish, or yellowish tint. If the corneal tissue be opalescent, while the surface is at the same time "steamy, the term "ground-glass" gives a good idea of the appearance, though to make the simile correct the glass ought to be milky throughout, as well as ground on the surface. Rapid suppurative inflammation is preceded by a stage of diffused opalescence; hence rapid opalescence is a sign of imminent danger in such diseases as purulent ophthalmia, severe burns, or paralysis of the fifth nerve. Fluorescence of the cornea has been seen as the result of the use of quinine lotions to the eye, and appears to be due to the deposit of crystals of quinine in the cornea.

Before describing the most important types of corneal ulcer, it is convenient to mention the principal *changes attendant on ulceration of the cornea* in general. An ulcer of the cornea is preceded by a stage of infiltration, and the inflamed spot is generally a little raised. After the centre of the spot has broken down into an ulcer, the extent, density, and color of the infiltration at its base and edges are important guides to its future course. The ulcer, when healed, leaves a hazy or opaque spot, *leucoma* if dense, *nebula* if faint, which is slight and may disappear entirely if superficial, but will in part be permanent if the ulcer have been deep. These opacities are likely to clear, *cæteris paribus*, in proportion to the youth of the patient; time, also, is a very important element, nebulæ often continuing to clear slowly for years; local stimulation aids in the removal of the opacities, one of the best applications being the ointment of yellow oxide of mercury (F. 25, 26). Other modes of local stimulation have been recommended, such as tattooing, massage, electrolysis, and the use of various powders, especially insufflations of calomel. If this drug be dusted into the eye, however, the internal administration of

any of the iodine salts should be discontinued, on account of the formation of iodide of mercury, which is extremely irritating to the eye. Several successful attempts have been made to transplant circular portions of the clear cornea, removed from the rabbit by a trephine, to replace portions of the human cornea rendered opaque by disease. To do this successfully it is necessary to leave behind Descemet's membrane in the diseased cornea (v. Hipple). Ulcers which have little or no infiltration often heal slowly, but leave a permanent facet or flattening; such facets destroy the regular curvature of the cornea, and thus often cause more damage to vision than a considerable degree of mere clouding. During repair bloodvessels often form and pass from the nearest part of the corneal edge to the ulcer, to disappear when healing is complete; phlyctenular ulcers, however, are vascular from the beginning. Corneal imperfections are, of course, most damaging to vision when placed over the pupil.

The chief *symptoms* of corneal ulceration are (1) *photophobia*, with its consequence, spasm of the orbicularis, *blepharospasm*; (2) *congestion*; (3) *pain*. All three symptoms vary extremely in degree in different cases. As a broad rule, with many exceptions, we may say that intolerance of light is worse in children than in adults, worse with superficial than with deep ulcers, and worse in persons who are strumous and irritable than in those with healthy tissues and good tone. Photophobia should always lead to a careful inspection of the cornea, and we shall then sometimes be surprised to find how slight a change gives rise to this symptom in its severest form. The degree of congestion varies with the seat and cause of the ulcer, and with the patient's age, being usually greatest in adults. The visible congestion is, as in iritis, due especially to distention of the subconjunctival twigs of the *ciliary zone*, Fig. 23, *Ant. Cil.*, and Fig. 26; but there is often

congestion of the conjunctival vessels as well. In some forms of marginal ulcer only those vessels which feed the diseased part are congested. Great pain in and around the eye often attends the earlier stages of corneal abscess, and is common in many acute ulcers; as a symptom, it, of course, always needs careful attention; it is generally relieved by those local measures which are best for the disease itself.

Types of Corneal Ulceration.

1. The *simple ulcer* begins as a little grayish-white spot, at first elevated and bluntly conical, afterward showing a minute, shallow crater; the congestion and photophobia vary, but are often slight. The ulcer is usually single, but it is apt to recur in the same, or the other eye. The infiltration often extends into the corneal tissue, and the residual opacity remains for a long time, if not permanently. The patients are always badly nourished. In most cases the ulcer quickly heals, but now and then the infiltration passes into an abscess or a spreading, suppurating ulcer.

Less commonly we meet with a central ulcer, or a succession of ulcers, of a much more chronic character, and attended with little or no infiltration. After lasting for months the loss of tissue is only partly repaired, and a shallow depresssion or a flat facet is left, with but little loss of transparency. Some of the best examples are seen in anæmic or strumous patients with granular lids of long standing.

2. *Phlyctenular conjunctivitis* (phlyctenular keratitis, pustular ophthalmia, marginal keratitis, strumous ophthalmia, lymphatic conjunctivitis). The formation of little papules, or pustules, on or near the corneal margin is exceedingly common, either independently, or as a complication of some existing ophthalmia. Although there are many

varieties and degrees of phlyctenular inflammation in respect to the seat, extent, and course of the disease, the following features are common to all. They show a strong tendency to recur during several years; they are seldom

FIG. 50.



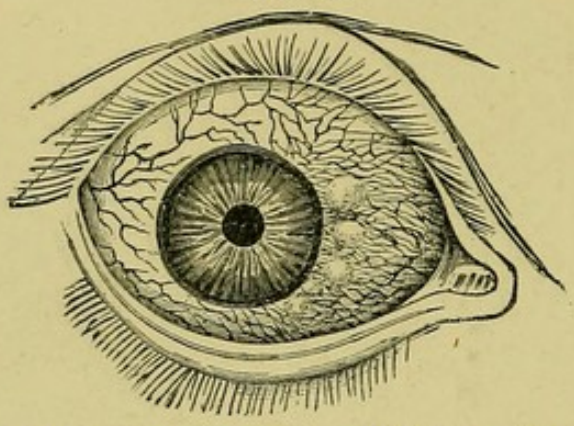
Phlyctenular conjunctivitis in a scrofulous subject. (DALRYMPLE.)

seen in very young children, and comparatively seldom after middle life; they occur often in children who have a tendency to enlargement of their lymphatic glands; blepharitis is often seen in the same patients; the first attack often follows closely after an acute exanthem, and especially after measles; the cases are much influenced

by climate and weather, and their condition often varies extremely from day to day without making either progress or regress.

An elevated spot, like a papule, commonly about the size of a small mustard-seed, is seen either on the white of the eye near the cornea, or upon, or just within, the

FIG. 51.



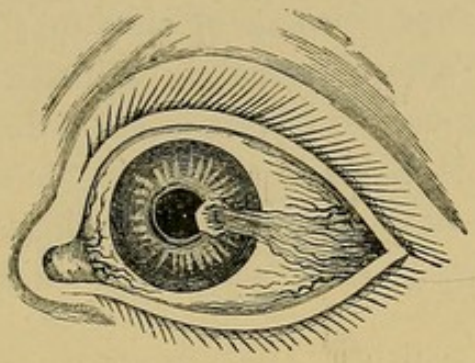
Phlyctenular ophthalmia, conjunctival form. (DALRYMPLE.)

corneal border. It is preceded and accompanied by localized congestion. Its top sometimes becomes as yellow as that of an acne pustule, but more often when seen it has become abraded, and aphthous-looking. Pustules at a little distance from the cornea, Fig, 51, although generally larger than those seated on the corneal border, occasion less photophobia, and are more easily cured. Pustules at the corneal border, though often very small, cause troublesome and even very severe photophobia; they are troublesome in proportion rather to their number than their size, and if so numerous as to form a ring around the cornea their cure is often very tedious.

A pustule is always liable, even when it has begun on the conjunctiva, to advance as a superficial ulcer on to the cornea, though it never extends in the opposite direction over the sclerotic. Such a *phlyctenular ulcer*, if it do not stop near the corneal border, will make, in an almost radial direction, for the centre, carrying with it a leash of vessels

which lie upon the track of opacity left in the wake of the ulcer, Fig. 52. Finally, the ulceration stops, the vessels dwindle and disappear, but the path of opacity seldom clears up entirely. The term *recurrent vascular ulcer* is used when such ulcers are solitary; but they are often

FIG. 52.



Phlyctenular ulcer. (TRAVERS.)

multiple as well as recurrent, and then, in the end, we find the cornea covered by a thin, irregular network of superficial vessels on a patchy, uneven, hazy surface, the so-called "*phlyctenular pannus.*"

A common variety of phlyctenular inflammation, aptly called *marginal conjunctivitis*, perhaps allied to the *spring catarrh* of Continental authors, occurs in the form of a slight, granular-looking, often vascular swelling, beginning as a crescent above or below, but often extending all round the edge of the cornea. If the process continue the cornea is invaded by a densely vascular, superficially ulcerated, and yet thickened zone. It is to be distinguished from a deeper variety of marginal keratitis alluded to at p. 141.

In another variety a single pustule just within the border of the cornea ulcerates deeply, becomes surrounded by swollen, softened, suppurating tissue, and may perforate; such cases are seen in weakly women and strumous children. In very rare cases, what appears to be an ordinary conjunctival pustule persists, grows deeply, and may even perforate

the sclerotic in the form of an ulcer; or it may infiltrate the sclerotic and the ciliary body beneath, forming a soft, semi-suppurating tumor, whence the inflammation is likely to spread to the vitreous and destroy the eye. Stopping short of these extreme results, such a case forms one type of episcleritis. Chapter IX.

Occasionally a large, sometimes solitary blister forms under the anterior corneal epithelium; it rises quickly, is attended by severe neuralgic pains, which is often relieved when the vesicle bursts, about a day after the onset. The condition is liable to relapse in the same cornea, and seems often, though not always, to have its origin in a superficial injury. It is sometimes called *relapsing bullous keratitis.*

The corneal changes produced by the friction of granular lids have been considered under that subject. The pannus of granular lids usually differs from the "phlyctenular pannus" just mentioned in being denser and more uniform beneath the upper lid, Fig. 49; any doubt is dispelled by everting the lid. But it must be borne in mind that ulceration of the cornea often occurs as a complication of trachomatous pannus.

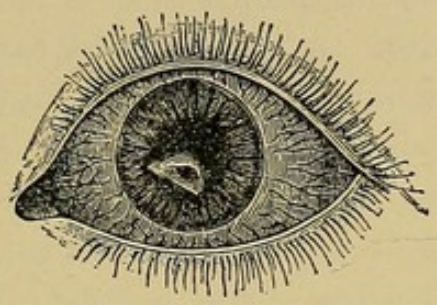
3. In old persons a crescentic ulcer sometimes forms in the situation of, or actually upon, an arcus senilis. Though these cases generally do well, they should be watched, for at first they may be indistinguishable from more serious forms about to be described.

In rare cases, the ulcer instead of healing shows a tendency to spread, and gradually to invade the whole cornea, the characteristic feature being the undermining of the adjacent healthy cornea by the advancing edge of the ulcer. Perforation never takes place, but with occasional periods of quiescence the whole surface of the cornea is invaded, and rendered permanently opaque. This form of *chronic serpiginous* ulcer is more common in tropical coun-

tries than in England, and seems to yield to no treatment short of the actual cautery. It is sometimes known as *rodent ulcer* of the cornea.

4. *Acute infective corneal ulcers.* Several varieties of dangerous corneal ulcer may be grouped together as probably depending upon local infection, and there seems to be no

FIG. 53.



Acute serpiginous ulcer of cornea, with crescentic border of infiltration. (From a sketch by Dr. HERBERT HABERSHON.)

doubt that destructive inflammation of the cornea may occur *in utero*. Differing widely in rapidity and depth, they argee in being often the result of slight injuries by chips of metal, beards of corn, etc., in tending to spread at one border while healing at another, in the absence of "vessels of repair," such as are usually formed during the healing of other ulcers, and in being often complicated with hypopyon. Fig. 54.

The most important variety is the *acute serpiginous* ulcer, which begins as a gray spot showing slight ulceration, and having a sharply cut border, *one part of which is more densely opaque than the rest*, Fig. 53; this infiltrated, advancing edge is the distinguishing mark of the ulcer. If the ulcer have lasted some little time, a portion of its edge, usually that nearest the corneal border, will be more or less filled up; in such a state the most conspicuous part of the ulcer is crescentic. Fig. 53. Unless quickly checked the process often spreads widely, eats deeply, becomes com-

plicated with iritis and hypopyon, and leads to perforation of the cornea.

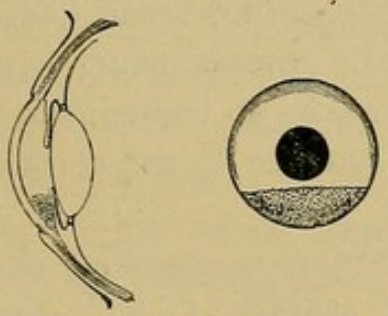
Probably many cases of corneal abscess and acute suppurating ulcer of less distinct type than the above are, like it, due to infection.

Abscess may occur at any age, but, like serpiginous ulcer, is more common in those who are old, underfed, or damaged by drink; the simple ulcer of children, however, may go on to abscess. Abscess usually forms at the centre of the corneal area as a small round raised spot, with great pain and congestion; rapidly enlarging, it usually bursts forward, leaving a round ulcer covered with lymphy pus, but it may perforate the hinder surface of the cornea; hypopyon often occurs. The purulent infiltration may spread rapidly and destroy almost the whole cornea.

Hypopyon signifies a collection of pus or puro-lymph at the lowest part of the anterior chamber; its upper boundary is usually, but not always level. Fig. 54. It may occur with any ulcer, whether deep or not, which is accompanied by purulent infiltration of the surrounding cornea; or with corneal abscess. The pus may be derived either from an abscess breaking through the posterior surface of the cornea, or from suppuration of the epithelium covering Descemet's membrane, or from the surface of the iris. Simple iritis now and then gives rise to hypopyon. The diameter of the anterior chamber being rather greater than the apparent diameter of the clear cornea, a very small hypopyon may be hidden behind the overlapping edge of the sclerotic. In some cases of severe corneal suppuration, Fig. 55, *a*, the pus sinks down between the lamellæ of the cornea, *b*. To this condition the term *onyx* is applied, and should be limited, though it is sometimes used in other senses. The term, however, may very well be discarded. Onyx and hypopyon often co-exist, and then the distinction between them can hardly be made

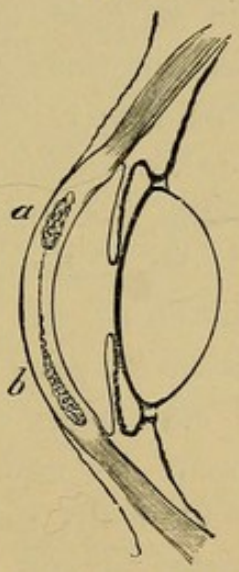
without tapping the anterior chamber. Hypopyon, if liquid, will, but onyx will not, change its position if the patient lies down; as, however, the pus of hypopyon is often gelatinous or fibrinous, this test loses much of its value. The distinction can sometimes be made by means of oblique illumination, if the cornea in front of an hypopyon remain clear.

FIG. 54.



Hypopyon, seen from the front, and in section, to show that the pus is behind the cornea.

FIG. 55.



a. Abscess. *b*. Onyx.

5. *Keratomalacia*, or primary sloughing of the cornea, occurs in young children who are the subjects of grave disturbances of nutrition. The first manifestation of the affection is a dryness of the conjunctiva, which is no longer moistened by the tears; small, triangular patches of roughened epithelium, covered with foam, similar to those which appear in adults with night-blindness, so called *xerotic* patches, are found on each side of the cornea. The dryness spreads to the cornea, which soon becomes dull; this is followed by infiltration and rapid destruction of the whole or part of the cornea. In the typical cases there is little intolerance of light and no discharge. Keratomalacia appears in England mostly in

hand-reared infants who are insufficiently nourished in consequence of unsuitable food or of prolonged diarrhœa; it may occur after severe attacks of measles, scarlet fever, etc., and frequently comes on during the late stages of not very severe ophthalmia neonatorum in children who are the subjects of congenital syphilis. It also occurs in breast-fed infants in countries where long religious fasts are practised. The children are extremely ill, and very frequently die.

6. *Febrile herpes* of the cornea appear as small vesicles which rupture and leave shallow, punched-out ulcers. These sometimes spread generally over the surface, having a defined gray, infiltrated edge, but occasionally the ulceration takes the form of a stem with irregular, broad buds or branches, not unlike a liverwort, the disease being superficial from beginning to end and showing no tendency to the formation of pus, but spoiling the surface of the cornea—*dendritic creeping ulcer*.

In rare cases of keratitis beginning as vesicles, small filaments are seen adhering to the surface of the cornea; these filaments are seen under the microscope to consist of a twisted strand made up of epithelial cells and mucus. This affection has been called *filamentary keratitis* (Leber, Nuel, Hess).

Superficial punctate keratitis (Fuchs) probably also belongs to this group. It begins with the symptoms of an acute catarrh of the eyes and nose. The corneal changes consist of minute gray opacities with a slightly raised surface; the symptoms of irritation soon disappear, but the opacities persist for a longer period. They do not ulcerate, and as a rule the vision is unimpaired.

7. For Herpes Zoster and Neuro-paralytic Keratitis, see Chapter XXIII.

8. Ulceration of the cornea from exposure occurs in paralysis of the orbicularis, in some cases of cicatricial contraction of the lid, in severe cases of exophthalmic goitre,

and in persons who are comatose for any length of time. It is often possible to avoid this by closing the lids with a strip of adhesive plaster, but it may be necessary to pare the edges of the lid and stitch them partly together.

9. A form of keratitis has been observed in those engaged in shucking oysters, to which the name of *oyster-shuckers' keratitis* has been given. Randolph, of Baltimore, showed that this was not a purely infectious disease, but that it was due to mechanical irritation of the cornea by the fine particles of lime of the oyster-shell.

Treatment of Ulcers of the Cornea. The principles of local treatment for the various types of corneal ulceration are: 1. To favor healing by keeping the surface at rest. 2. To relieve pain, photophobia, and severe congestion. 3. To promote absorption of pus, whether in the corneal layers or in the anterior chamber. 4. To check the spread of local infection by scraping, actual cautery, and antiseptics. 5. By incision to evacuate pus between the corneal layers (abscess), or in the anterior chamber (hypopyon), when abundant or increasing. 6. To stimulate the surface of ulcers which have begun to heal, or of indolent ones which are stationary. 7. Counter-irritation by a seton in certain chronic cases. 8. When the corneal ulceration is caused by granular lids, or associated with any form of acute ophthalmia, the treatment of the conjunctiva is usually more important than that of the cornea. 9. Where nutrition is defective, as in keratomalacia, it is highly necessary to inquire into and remedy any defect in feeding; cod-liver oil is generally of great value in such cases.

Often we have no difficulty in deciding upon the treatment. But in some cases, especially the severer ones, much judgment is needed; and it is sometimes impossible to predict with certainty what measures will be best.

Ulcers of the cornea are so often a sign of bad health

that every care should be bestowed upon the patient's general state.

Treating the matter clinically, we shall find that local stimulation is best for a large number of the cases, as they first come under notice, including phlyctenular cases, chronic superficial ulcers of various kinds, and even many recent ulcers if not threatening to suppurate. As a general rule, this plan alone is not suitable when there is much photophobia, but exceptions occur, especially in old-standing cases. The most convenient remedy is the ointment of amorphous yellow oxide of mercury (F. 12 and 13), of which a piece about as large as a hemp-seed is to be put inside the eyelids once or twice a day. If smarting continue for more than half an hour the ointment should be washed out with warm water; and if the irritability increase after a few days' use of the ointment, the preparation must be weakened or discontinued. The same ointment, combined with atropine, gives excellent results in cases of superficial ulcer with much photophobia (F. 14). Calomel flicked into the eye daily or less often is also an admirable remedy. Nitrate of silver in the form of solid mitigated stick (F. 1) is useful if carefully applied to large conjunctival pustules, and occasionally to indolent corneal ulcers; its use, however, needs some skill, and is seldom really necessary—solutions of from 5 to 10 grains to the ounce may be cautiously used by the surgeon instead of the yellow ointment, and are particularly valuable in old vascular ulcers and in ulcers with conjunctivitis. When in doubt it is best to depend for a few days on atropine alone, used once or twice a day.

In all cases of corneal disease attended with intolerance of light the patient is to wear a large shade over *both* eyes, or, better, a pair of "goggles;" a little patch over one eye does not relieve photophobia. If the intolerance of light be excessive, it is sometimes useful to douche the face

and eyes with a stream of cold water. The patients should be allowed to go out; many a child is kept within doors, to the injury of its health, who, with suitable protection, can go out daily without the least detriment to its eyes.

In chronic and relapsing cases, with photophobia and irritability, where all other methods have had a good trial, a seton gives the best results, whether the eye be much congested or not. The silk must be very thick, the punctures should be at least an inch apart, and be so placed that the scars may be hidden by the hair on the temple or behind the ear. The seton is to be moved daily, and if acting badly may be dressed with savin ointment; it should be worn at least six weeks. Severe inflammation, and even abscess, sometimes sets in a few days after the insertion of the thread, and in very rare cases secondary bleeding has occurred from a branch of the temporal artery. To avoid wounding this artery the skin is to be held well away from the head.

Very severe, recent phlyctenular cases are occasionally difficult to influence, and remain practically "blind" with spasm of the lids for weeks. There is seldom any risk, provided that the cornea be examined at intervals of a few days, and in the end such cases do well. Calomel dusted on the cornea sometimes helps more than any other local measure, and change of air, especially to the seaside, frequently effects a more rapid cure than any local treatment.

Cases for which the stimulating treatment is suitable seldom need the eye to be bandaged, though, as mentioned, they often need a shade or goggles.

The remaining methods are applicable to the severer forms of ulceration—the serpiginous ulcer, deep suppurating ulcers, abscess, and generally all ulcers with hypopyon, and all acute ulcers in elderly persons. In many cases of severe type, at an early stage, the pain may be

relieved and the ulceration stopped by *very hot* fomentations (of water, poppyhead, or belladonna) to the eyelids for twenty minutes every two hours, the eye being tied up in the intervals with a large pad of cotton-wool and bandage, and atropine used two or three times a day; the patient must rest, have good food, often with alcohol, and take quinine, or bark and ammonia. If, nevertheless, the ulceration spread, or a hypopyon form or increase, incision of the cornea and the use of topical remedies are called for. Of such remedies the best seem to be the actual cautery, preceded by scraping with a sharp spoon, and followed by iodoform or boric acid. The actual cautery may be either the fine galvano-cautery, or a very small Paquelin; the edge of the ulcer is to be well burnt before the heat is applied to the floor, and I like to burn a little beyond the opaque edge. Instead of the cautery, pure carbolic acid or strong solutions of nitrate of silver, applied directly to the ulcer, often succeed in checking its course.

Iodoform, which is probably the most useful corneal antiseptic, may be used in powder or strong ointment (20 or 30 gr. to ℥j; F. 30) freely three times a day or more; it gives no pain. Boric acid may be used in the same way. For dendritic ulcers, absolute alcohol rubbed thoroughly into the ulcerated surface, or pure carbolic acid or perchloride of mercury of 2 or 4 per cent. strength applied with a camel-hair brush, are generally successful.

Hypopyon, if large, Fig. 54, or increasing, must be let out, and on the whole, for most cases, Saemisch's plan of cutting through the cornea quite across the ulcer is the best for this purpose, because if there be pent-up pus in the cornea this section will allow its removal at the same time; the section should be made with a Graefe's cataract knife, Fig. 170, entered with its back toward the lens at one border of the ulcer, carried across the anterior cham-

ber, and brought out at the other side of the ulcer. It is sometimes an advantage to keep up leakage by reopening the wound with a probe for a few days. Corneal section also often instantly relieves the severe pain of these cases; the section may sometimes be made with equally good effect in the lower part of the cornea away from the ulcer. If the ulcer have already perforated and the eye be worth saving, iridectomy should be done, either by drawing the prolapsed iris freely through the perforation and cutting it off, or by making an incision in a sound part of the cornea. I believe that careful scraping and burning will do much to reduce the severity of infective corneal ulcers.

Some of these ulcers are accompanied by a good deal of muco-purulent conjunctivitis, for which a ten-grain solution of nitrate of silver, painted inside the lower lid with a brush about once a day, may generally be used; its effect must be watched, and its employment discontinued if it increases irritability.

Use of atropine and eserine in severe ulcers of the cornea. Formerly either atropine, or belladonna lotion, was used for nearly every case of severe corneal ulcer. Atropine often relieves pain, prevents or lessens iritis, and probably lessens engorgement of the vessels of the iris and ciliary region; it may generally be used, sparingly, as an auxiliary in suppurating and serpiginous cases, but it tends to increase any existing conjunctival inflammation. During the last few years eserine has come into use for certain cases which would formerly have been treated chiefly by atropine. The deep, funnel-shaped, suppurating ulcer which sometimes develops from a marginal pustule is the most suitable for treatment by eserine, whether complicated with hypopyon or not. Although in a bad case of this sort, hot fomentations and the compress are necessary, I have seen a certain number of less severe ones recover under eserine alone, used about six times a day (F. 39).

Eserine probably acts partly by enlarging the surface of the iris and dilating the ciliary arteries, thus favoring absorption and increasing the nutrition of the cornea. For this reason in keratomalacia, where the cornea suffers from insufficient nourishment, it should be used without delay. The opacity sometimes clears up in a remarkable way under its use; possibly, also, it acts locally on the ulcerated surface. There is no clinical proof that eserine lowers tension unless the tension has been previously increased, as it seldom is in corneal ulcers. Eserine causes congestion of the deep vessels of the ciliary region, and after a time increases the photophobia and irritability of the eye; these symptoms usually coincide with disappearance of the corneal infiltration and the commencement of vascularization of the ulcer, and when this stage is reached the eserine should be discontinued.

The alternate use of heat and cold for short periods is recommended in some obstinate cases of corneal ulceration, the object being to improve nutrition by causing frequent changes in the quantity and rate of the blood-supply.

B. Diffuse Keratitis.

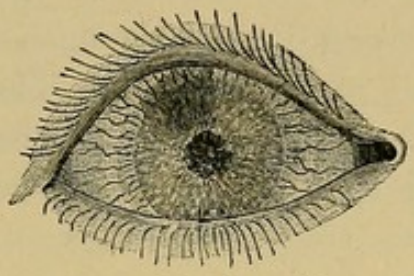
Syphilitic, interstitial, or parenchymatous keratitis.

In this disease the cornea in its whole thickness undergoes a chronic inflammation, which shows no tendency either to the formation of pus or to ulceration. After several months the inflammatory products are either wholly or in great part absorbed, and the transparency of the cornea restored in proportion.

The changes in the cornea are usually preceded for a few days by some ciliary congestion and watering. Then a faint cloudiness is seen in one or more large patches, and the surface, if carefully looked at, is found to be "steamy." These nebulous areas may lie in any part of the cornea. In

from two to about four weeks the whole cornea has usually passed into a condition of white haziness, with steamy surface, of which the term "ground-glass" gives the best idea. Even now, however, careful inspection, especially by focal

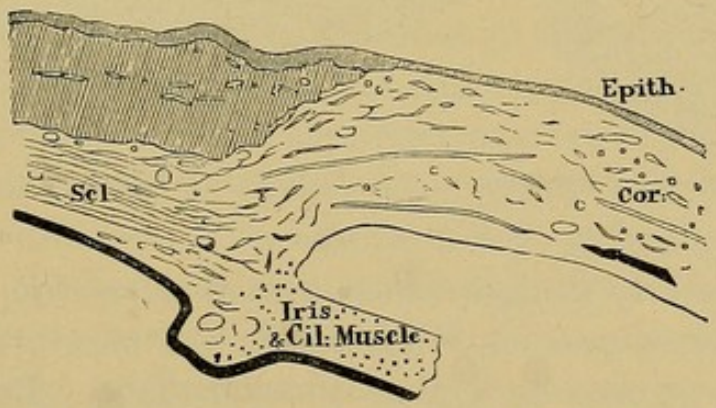
FIG. 56.



Interstitial keratitis.

light, will show that the opacity is by no means uniform, that it shows many whiter spots, or large, denser clouds, scattered about in the general mist; in very severe cases the whole cornea is quite opaque and the iris hidden; but

FIG. 57.

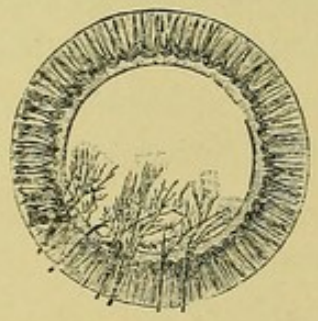


Thickening of cornea and formation of vessels in its layers in syphilitic keratitis. Subconjunctival tissue thickened. × about 10 diameters. Compare with Fig. 48.

as a rule the iris and pupil can be seen, though very imperfectly. Fig. 56. In many cases iritis occurs and posterior synechiæ are formed; cyclitis, with deposit in the back of the cornea, is a very frequent accompaniment of the corneal affection; in a large proportion of cases of interstitial

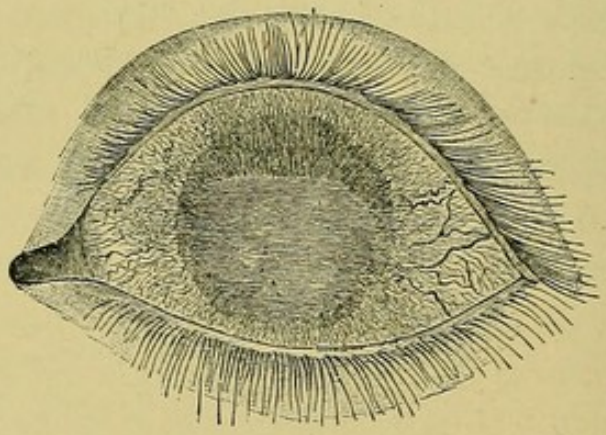
keratitis there is evidence of early participation of the uveal layer in the inflammatory process. Bloodvessels derived from branches of the ciliary vessels, Fig. 23, are often formed in the layers of the cornea, Fig. 57; they are small but set thickly, and in patches; as they are covered by a certain thickness of hazy cornea, their bright scarlet is toned down to a dull reddish-pink color —"salmon patch" of Hutchinson. The separate vessels are visible only if magnified (p. 71), when we see that the trunks, passing in from the border, divide at acute angles into very numerous twigs, lying close to each other, and

FIG. 58.



Vessels in interstitial keratitis.

FIG. 59.



Marginal vascular keratitis.

taking a nearly straight course toward the centre, Fig. 58. These salmon patches, when small, are often crescentic, but if large tend to assume a sector-shape. In another type the vascularity begins as a narrow fringe of looped vessels which are continuous with the loop-plexus of the corneal margin, Fig. 59, compare Fig. 23, *l*, and gradually extend from above and below toward the centre. The vessels in these cases are somewhat more superficial, and the corneal tissue in which they lie is always swollen by infiltration. This type, which forms a variety of *marginal keratitis*, compare p. 131, usually occurs in syphilitic subjects,

but I believe that some of the patients are at the same time strumous. A similar condition, sometimes leading to secondary glaucoma, occurs now and then in elderly people. In extreme cases of either type of vascular keratitis the vessels cover the whole cornea, except a small central island.

The degree of congestion and the subjective symptoms in syphilitic keratitis vary very much; as a general rule there is but moderate photophobia and pain, but when the ciliary congestion is great these symptoms are sometimes very severe and protracted.

The attack can be shortened and its severity lessened by treatment; but the disease is always slow, and from six to twelve months may be taken as a fair average for its duration from beginning to end. Very bad cases with excessively dense opacity sometimes continue to improve for several years, and may recover an unexpected degree of sight. Perfect recovery of transparency is less common, even in moderate cases, than is sometimes supposed, but the slight degree of haziness which so often remains does not much affect the sight. The epithelium usually becomes smooth before the cornea becomes transparent, but in severe cases irregularities of surface may remain and render the diagnosis difficult. Very minute vessels, as in Fig. 58, seen by direct ophthalmoscopic examination with a high + lens (p. 71), nearly straight, and branching at acute angles with short, abrupt rectangular bends here and there, are often left, and when found are good evidence of previous interstitial keratitis.

Syphilitic keratitis is almost always symmetrical, though an interval of a few weeks commonly separates its onset in the two eyes; rarely the interval is several months, a year, or even more. It generally occurs between about the ages of six and fifteen; sometimes as early as two and a half or three years; in rare instances it may set in after forty;

many of the very late cases are severe and complicated. If it occur very early, the attack is generally mild. Relapses of greater or less severity are common. Not only does iritis occur with tolerable frequency, but we occasionally meet with deep-seated inflammation in the ciliary region, giving rise either to secondary glaucoma, or to stretching and elongation of the globe in the ciliary zone, or to softening and shrinking of the eyeball.[1] Dots of opacity may sometimes be seen on the back of the cornea at its lower part, before the cornea itself is much altered (p. 148); sometimes, too, the interstitial exudation is much more dense at the lower part of the cornea than elsewhere. Syphilitic keratitis in strumous children often shows more irritability, photophobia, and conjunctival congestion than in others; but it is very seldom that ulceration occurs, and although in the worst cases the cornea becomes softened and yellowish, and for a time seems likely to give way, actual perforation is one of the rarest events. Pannus from granular disease may coexist with syphilitic keratitis.

TREATMENT. A long but mild course of mercury is certainly of use. It is customary to give iodide of potassium also, and it probably has some influence. If the patients be very anæmic, and they often are so, iron, or the syrup of its iodide, is more advisable than iodide of potassium as an adjunct to the mercury. Locally it is well to use atropine by routine until the disease has reached its height, on the ground that iritis may be present. Setons, in my experience, are seldom of use; but in cases attended by severe and prolonged photophobia and ciliary congestion

[1] When the cornea has cleared, ophthalmoscopic signs of past choroiditis, Chapter XII., are often found at the fundus. The choroiditis often dates much further back than the keratitis, but there is little doubt that it may relapse, or occur as an accompaniment of the corneal disease. Chapter XXIII.

iridectomy is occasionally followed by rapid improvement; this operation, however, is seldom needed or justifiable unless there be decided glaucomatous symptoms. When all inflammatory symptoms have subsided, the local use of yellow ointment or calomel (F. 24 and 25) appears to aid the absorption of the residual opacity.

The form of keratitis above described is caused by *inherited* syphilis. In rare cases it has been seen as the result of secondary *acquired* syphilis. Other cases of diffuse keratitis occur in which syphilis has no share; but they are seldom symmetrical, nor do they occur early in life. That diffuse chronic keratitis, affecting both eyes of children and adolescents, is, when well characterized, almost invariably the result of hereditary syphilis, is proved by abundant evidence. A large proportion of its subjects show some of the other signs of hereditary syphilis in the teeth, skin, ears (deafness), physiognomy, mouth, or bones. When the patients themselves show no such signs, a history of infantile syphilis in the patient or in some brothers and sisters, or of acquired syphilis in one or other parent, may often be obtained.[1] That this keratitis stands in no causal relation to struma is clear, because the ordinary signs of struma are not found oftener in its victims than in other children, because persons who are decidedly strumous do not suffer from this keratitis more often than others, and because the forms of eye disease which are universally recognized as "strumous" (ophthalmia tarsi, phlyctenular disease, and relapsing ulcers of cornea) very seldom accompany this diffuse keratitis. Illustrations of the teeth in inherited syphilis are given in Fig. 181, Chapter XXIII.

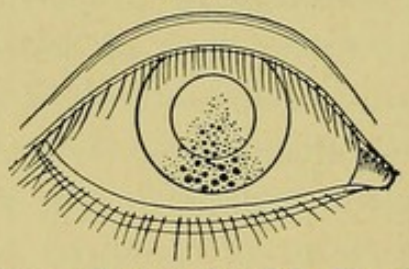
[1] I have found other personal evidence of inherited syphilis in 54 per cent. of my cases of interstitial keratitis, and evidence from the family history in 14 per cent. more—total 68 per cent.; and in most of the remaining 32 per cent. there have been strong reasons to suspect it.

Other Affections of the Cornea.

The cornea is more or less involved in several diseases in which the primary, or the principal, seat of mischief lies in another part of the eye. It is important for purposes of diagnosis to compare these *secondary or complicating affections* with the primary diseases of the cornea already described.

In iritis the lower half of the cornea often becomes steamy, and more or less hazy. In some cases a number of small, separate, opaque dots are seen on the posterior elastic lamina (Descemet's membrane), often so minute as to need magnifying (p. 71). These dots are sharply

FIG. 60.



Keratitis punctata. (From a sketch by DR. HERRINGHAM.)

defined, the large ones looking very like minute drops of cold gravy-fat, the smallest like grains of gray sand ; in cases of long standing they may be either very white or highly pigmented. They are generally arranged in a triangle, with its apex toward the centre and its base at the lower margin of the cornea, the smallest dots being near the centre, Fig. 60; but in some cases, sympathetic ophthalmitis especially, the dots are scattered over the whole cornea. They are of course difficult to detect in proportion as the corneal tissue itself is hazy.

The term *keratitis punctata* is used to express this accumulation of dots on the back of the cornea ; and by some authors is allowed to include also allied cases in which small spots with hazy outlines are seen in the cornea

proper. Keratitis punctata is, almost without exception, secondary to some demonstrable disease of the cornea, iris, or choroid and vitreous. But a few cases are seen, chiefly in young adults, where the corneal dots form the principal, if not the sole, visible change; the number of such cases diminishes, however, in proportion to the care with which other lesions are sought (p. 68). Snellen has found microscopically that these dots on Descemet's membrane consist of colonies of bacteria.[1]

It is now and then difficult to say, in a mixed case, whether the iritis or keratitis have been the initial change; but when this doubt arises the cornea has generally been the starting-point; and with care we are seldom at a loss to decide whether the case be one of syphilitic keratitis with iritis, of sclerotitis with corneal mischief and iritis, or of primary iritis with secondary haze of the cornea. See Chapters VIII. and IX.

Slight loss of transparency of the cornea occurs in most cases of *glaucoma.* The earliest change is a fine, uniform steaminess of the epithelium. In very severe, acute cases the cornea becomes hazy throughout, though not in a high degree. The same haze occurs in chronic cases of long standing with great increase of tension, but the epithelial "steaminess" often then gives place to a coarser "pitting," with little depressions and elevations (vesicles), especially on the part which is uncovered by the lids.

Conical cornea. In this condition the central part of the cornea very slowly bulges forward, forming a bluntly conical curve. The focal length of the affected part of the cornea is thereby shortened, and the eye becomes myopic. The curvature, however, is not uniform, and hence irregular astigmatism complicates the myopia. Chapter XX.

The disease, which is rare, occurs chiefly in young adults,

[2] Ophth. Revue, 1894, p. 259.

especially women, and is often associated with chronic dyspepsia; its onset is sometimes dated from a severe, exhausting illness; it appears to be due to defective nutrition of that part of the cornea which is furthest from the blood-vessels. In advanced cases the protrusion of the cornea is very evident, whether viewed from the front or from the side, but slight degrees are less easily distinguished from ordinary myopic astigmatism. In high degrees the apex of the cone, which is situated rather below the centre of the cornea, often becomes nebulous. The disease may progress to a high degree, or stop before great damage has been done. Concave glasses alone are of little use; but they are sometimes useful in combination with a screen perforated by a narrow slit or small, central hole, which allows the light to pass only through the centre, or through some one meridian, of the cornea. In advanced cases an operation must be performed, which, by substituting a contracting cicatrix for the corneal tissue at or near the apex of the cone, shall lead to a diminution of the curvature. Chapter XXII.

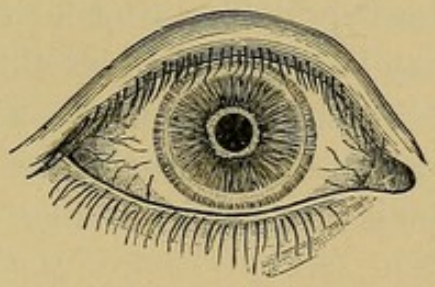
In buphthalmos (**hydrophthalmos**) the corneal changes are often very conspicuous, although not essential. In this rare and very peculiar malady there is a general and slowly progressive enlargement of cornea, anterior part of sclerotic, and iris, together with extreme deepening of the anterior chamber and slight increase of tension. The cornea often becomes hazy or semi-opaque. The disease, which may perhaps be looked upon as a congenital or infantile form of glaucoma, is either present at birth or comes on in early infancy, and usually causes blindness. Operative treatment generally fails, but eserine is said to be useful. See Glaucoma.

A rare but peculiar form of corneal disease, generally seen in elderly persons, is the *transverse calcareous film*, forming an oval patch of light-gray opacity, which runs

almost horizontally across the cornea. It lies beneath the epithelium, and consists of minute crystalline granules, chiefly calcareous.

Arcus senilis is caused by fatty degeneration of the corneal tissue just within its margin. Fig. 61. It first appears beneath the upper lid, next beneath the lower, thus forming two narrow white or yellowish crescents, the horns of which finally meet at the sides of the cornea; it always begins, and remains most intense, on a line slightly within the sclero-corneal junction, and the degeneration is most marked in the superficial layers of the cornea, beneath the anterior elastic lamina; in other words, the change is greatest at

FIG. 61.



Arcus senilis. (From a sketch by DR. HERRINGHAM.)

the part most influenced by the marginal bloodvessels. Arcus, though seldom seen except in senile persons, is not found to interfere with the union of a wound carried through it, though the tissue of the arcus is often very tough and hard.

Less regular forms of arcus are seen as the result of prolonged or relapsing inflammations near the corneal border, whether ulcerative or not. It is generally easy to distinguish such an arcus, because the opacity is denser and more patchy, and its outlines less regular than in the primary form; when arcus is seen unusually early in life it is generally of this inflammatory kind, for simple arcus is rare below forty.

Congenital opacity of the cornea sometimes occurs in more than one generation or in more than one member of a family; one form of congenital opacity closely resembles the arcus senilis in form and situation.

Opacity of a very characteristic kind is likely to follow the use of a lotion containing *lead* when the surface of the cornea is abraded. An insoluble, densely opaque, very white film of lead salts is precipitated on, and adheres very firmly to, the ulcerated surface; the spot is sharply defined, and looks like white paint. If precipitated on a deep and much inflamed ulcer, the layer of tissue to which the film adheres is often thrown off, but when there is only a superficial abrasion or ulcer, the lead adheres very firmly, and can only be scraped off imperfectly. But even in the latter cases the film is probably after a time thrown off or worn off, if we may judge by the fact that nearly all the lead opacities which come under notice are comparatively new. The practical lesson is never to use a lead lotion for the eye when there is any suspicion that the corneal surface is broken.

The prolonged use of *nitrate of silver*, whether in a weak or strong form, is sometimes followed by a dull, brownish-green, permanent discoloration of the conjunctiva, and even the cornea may become slightly stained.

CHAPTER VIII.

DISEASES OF THE IRIS.

Iritis.

Inflammation of the iris may be caused by certain specific blood diseases, especially syphilis; or may be the expression of a tendency to relapses of inflammation in certain tissues under the influence largely of climate and weather; it often occurs in the course of ulcers and of wounds and other injuries of the cornea; also with diffuse keratitis and sclerotitis. Iritis also forms a very important part of the remarkable and serious disease known as sympathetic ophthalmitis.

Acute iritis, whatever its cause, is shown by a change in the color of the iris, indistinctness or "muddiness" of its texture, diminution of its mobility, and the formation of adhesions (*posterior synechiæ*) between its posterior (uveal) surface and the capsule of the lens; there is, besides, in most cases, a dulness of the whole iris and pupil, caused by muddiness of the aqueous humor, and partly also by slight corneal changes (p. 148). The eyeball is congested and the sight usually dimmed. There may or may not be pain, photophobia, and lachrymation.

The congestion is often almost confined to a zone, about one-twelfth or one-eighth of an inch wide, which surrounds the cornea, its color pink (not raw-red), the vessels small, radiating, nearly straight, and lying beneath the conjunctiva, *ciliary or circumcorneal congestion*, Fig. 26. These are the episcleral branches of the anterior ciliary arteries. Fig. 23. Quite the same congestion is seen in many other

conditions, *e. g.*, corneal ulceration (p. 127); while on the other hand, in some cases of iritis, the superficial (conjunctival) vessels are engorged also, especially in their anterior divisions, which are chiefly offshoots of the ciliary system. We, therefore, never diagnose iritis from the character of the congestion alone; but the disease being proved by the other symptoms, the kind and degree of congestion help us to judge of its severity.

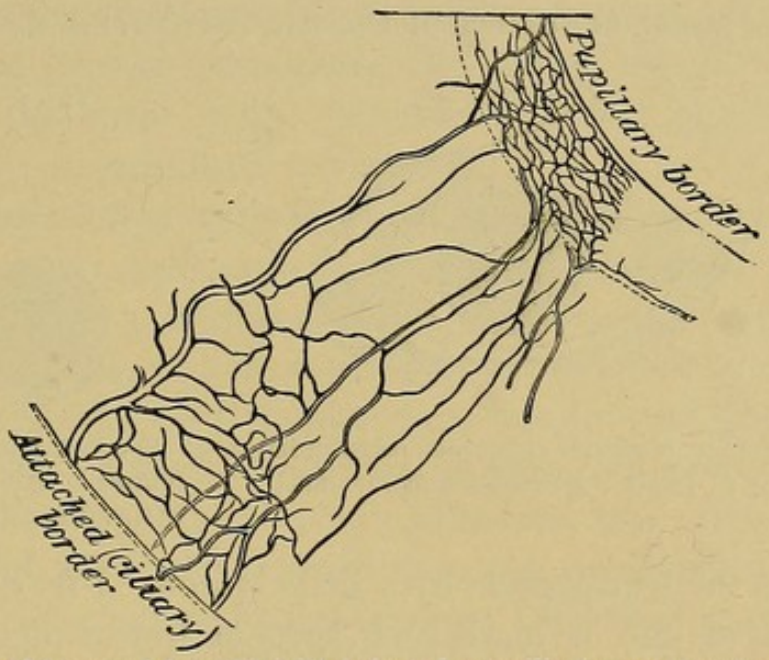
The altered color of the iris is due to its congestion and the effusion of lymph and serum into its substance; a blue or gray iris becomes greenish, a brown one is but little changed. The inflammatory swelling of the iris also accounts both for the blurring (muddiness) of its beautifully reticulated structure, and for the sluggishness of movement noticed in the early period. Lymph is soon thrown out at one or more spots on its posterior surface, and still further hampers its movements by adhering to the lens-capsule; and most cases do not come under notice till such synechiæ have formed. The quantity of solid exudation, whether on the hinder surface or into the structure of the iris, varies much; it is usually greatest in syphilitic iritis, when distinct nodules of pink or yellowish color are sometimes seen projecting from the front surface, generally close to the pupil. In rare cases pus thrown off by the iris into the aqueous subsides and forms hypopyon; a corresponding deposit of blood constitutes hyphæma. Firm adhesions to the lens-capsule may be present without much evidence of exudation into the structure of the iris. Exudative changes are usually most abundant at the inner ring of the iris, where its capillary vessels are far the most numerous. Fig. 62.

Apparent discoloration of the iris is, however, often due entirely to suspension of blood corpuscles, or inflammatory products, in the aqueous humor; sometimes this altered fluid coagulates into a slightly turbid, gelatinous mass,

which almost fills the chamber—"spongy exudation." The aqueous sometimes becomes yellow without losing transparency.

The tension of the eyeball, usually unaltered in acute iritis, may be a little increased; rarely it is considerably diminished, and in such cases there are generally other peculiarities.

FIG. 62.

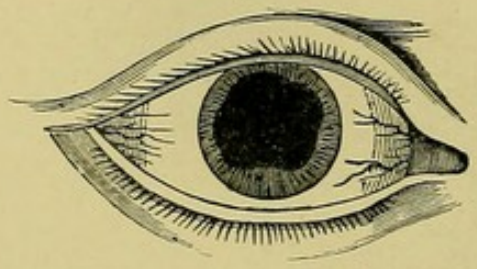


Vessels of human iris artificially injected; capillaries most numerous at papillary border, and next at ciliary border.

The condition of the pupil alone is diagnostic in all except very mild or incipient cases of iritis. It is sluggish or motionless, and not quite round; it is also rather smaller than its fellow, supposing the iritis to be one-sided, because the surface of the iris is increased (and the pupil, therefore, encroached on) whenever its vessels are distended (p. 43). Atropine causes it to dilate between the synechiæ; the synechiæ, being fixed, appear as angular projections when the iris on each side of them has retracted. If there be only one adhesion, it will merely notch the pupil at one spot; if the adhesions be numerous, the pupil will be crenated or irregular. Fig. 63. If the whole pupillary ring,

or still more, if the entire posterior surface of the iris be adherent, scarcely any dilatation will be effected; the former condition is called annular or circular synechia, and its result is *exclusion of the pupil;* the latter is known as *total posterior synechia.* If the synechiæ be new and the lymph soft, the repeated use of atropine will break them down, and the pupil will become round; but even then some of the uveal pigment, which is easily separable from the posterior surface of the iris, often remains behind,

FIG. 63.



Iritic adhesions (posterior synechiæ) causing irregularity of pupil. (WECKER and JAEGER.)

FIG. 64.



Spots of pigment and lymph at seat of former iritic adhesions.

glued to the lens-capsule by a little lymph. Fig. 64. The presence of one or more such spots of brown pigment on the capsule is always conclusive proof of present or of past iritis. The pupillary area itself in severe iritis is often filled by grayish or yellowish lymph, which spreads over it from the iris; if such exudation becomes organized, a dense white membrane or a delicate film, often, however, presenting one or more little clear holes, is formed over the pupil—*occlusion of the pupil.* The iris may be inflamed without any lymph being effused from its hinder surface, and then the pupil, though sluggish, acting imperfectly to atropine, and never dilating widely, will present no posterior synechiæ nor any adhesion of pigment spots to the lens, but it will always be discolored (serous iritis); iritis of this kind often occurs with ulceration of the cornea, and as a complication of deeper inflammations (p. 170).

Pain referred to the eyeball and to the parts supplied by the first, and sometimes by the second division of the fifth nerve, is common with iritis, especially in the early period. It is, however, a very variable symptom, and gives no clue to the amount of structural change, being sometimes quite insignificant when much lymph is thrown out. The pain is seldom constant, but comes on at intervals, is often worse at night, and is described as shooting, throbbing, or aching. It is commonly referred to the temple or forehead, as well as to the eyeball; sometimes also to the side of the nose and to the upper teeth. Photophobia and watering are generally proportionate to the pain.

The duration of acute iritis varies from a few days, when mild, to many weeks when severe. The defect of sight is proportionate to the haziness of the cornea, aqueous, and pupillary space, but in some cases is increased by changes in the vitreous. Iritis sometimes sets in very gradually, causing no marked congestion or pain, but slowly giving rise to the formation of tough adhesions, and often to the growth of a thin membrane over the pupillary area; in some of these cases the iris becomes thickened and tough, and its large vessels undergo much dilatation, while in others keratitis punctata occurs. See Cyclitis, p. 170; Diseases of Cornea, p. 148; and Sympathetic Ophthalmitis, p. 173.

Permanent results of iritis. Reference has been made to the adhesions, which are often permanent, and to the spots of uveal pigment on the lens-capsule, which are always so; either condition tells a tale of past iritis, and is thus a valuable aid to diagnosis. A blue iris which has undergone severe inflammation may remain greenish. Patches of atrophy may follow severe plastic exudations into the iris, and are recognized by their whitish color and thinness. Large patches of new pigment occasionally form, extending from the pupillary border on to the anterior surface.

When the pupil is "excluded" or "occluded," the remainder of the iris being free, fluid collects in the posterior aqueous chamber, and by bulging the iris forward, and diminishing the depth of the anterior chamber, except at its centre, gives the pupil a funnel-like appearance; if the bulging be partial, or be divided by bands of tough membrane, the iris looks cystic. *Secondary glaucoma* is likely to follow, and the tension of the globe should, therefore, be

FIG. 65.

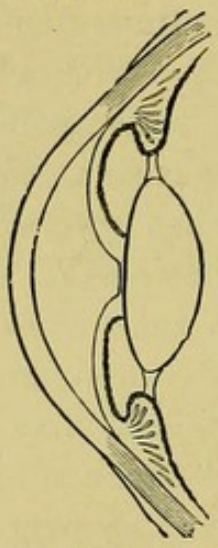


Diagram to show the result upon the iris of exclusion of pupil (p. 156). (From a specimen.)

carefully noted whenever bulging is present; in not a few of these cases, however, we find the eye soft and beginning to shrink, the sequel, perhaps, of a glaucomatous state. "Total posterior synechia" always shows a severe, though often a chronic, iritis; it is often accompanied by deep-seated disease, and followed by opacity of the lens, secondary cataract, and in some cases ultimately the lens becomes absorbed. Relapses of iritis are believed to be induced by the presence of synechiæ, even when there is no protrusion of the iris by fluid; but their influence in this direction has, I believe, been much overrated.

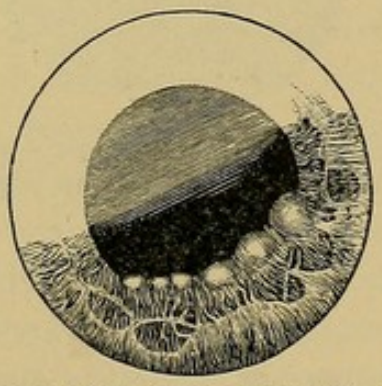
It must, however, be observed that there is still much difference of opinion on the point last referred to. The iritis of

syphilis is held by some to be liable to recur, and to be by no means limited to the secondary stage; and we still often hear it stated that iritic adhesions, by preventing free movement of the iris, operate as sources of irritation, and thus predispose to relapse. I have seldom succeeded in getting a history of recent syphilis in cases of recurring iritis, while in a number of cases of old iritis, with the history that the attack occurred during secondary syphilis years before, I have scarcely found one with well-marked history of relapses. On the other hand, I have several times seen severe relapses in rheumatic cases after iridectomy had been performed as a preventive. All the evidence seems to me to favor the view that recurrences of iritis depend, as a rule, upon the constitutional cause of the disease.

The following are the most important points as to the causes of iritis and the chief clinical differences between the several forms.

Constitutional Causes. *Syphilis.* The iritis is acute; it shows a great tendency to effusion of lymph and forma-

Fig. 66.



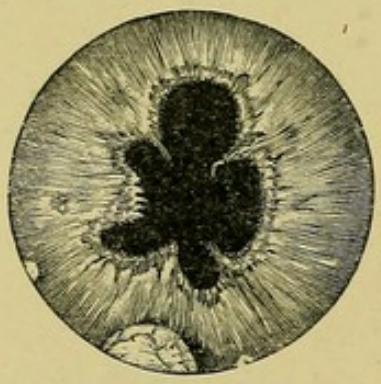
Nodules occurring in the secondary stage of syphilis, situated at the pupillary border of the iris (from a drawing by Mr. W. G. Laws).

tion of vascular nodules (plastic iritis), most commonly situated at the pupillary border of the iris (see Fig. 66); and the nodules, when very large, may even suppurate—it is symmetrical in a large proportion, probably at least two-thirds, of the cases. But asymmetry and absence of lymph-nodules are common. It occurs almost entirely in

secondary syphilis, either acquired or inherited, and seldom relapses. Cases of iritis, associated generally with cyclitis and dots on the back of the cornea, also occasionally appear many years after syphilitic infection. Its significance is thus entirely different from that of the iritis which often complicates syphilitic keratitis (p. 142).

Rheumatism is the cause of most cases of relapsing unsymmetrical iritis. The most common forms of rheumatism which are followed by iritis are the chronic muscular and tendinous, and the gonorrhœal varieties: iritis does not occur as a sequel of acute rheumatic fever. See Chapter XXIII. There is but little tendency to effusion of

FIG. 67.



Plastic iritis with nodules in the angle of the anterior chamber, not syphilitic. Compare with Fig. 66 (from an original drawing by HOLMES SPICER).

lymph, and nodules are never formed, but there is occasionally fluid hypopyon (pp. 134 and 154); the congestion and pain are often more severe than in syphilitic iritis. An attack is usually unsymmetrical, though both eyes commonly suffer by turns. It relapses at intervals of months or years. Even repeated attacks sometimes result in but little damage to sight.

Gout is apparently a cause in some cases of both acute and insidious chronic iritis. It is perhaps doubtful whether the gout or the chronic rheumatism from which the same patients sometimes suffer is the cause of the iritis. In its

tendency to relapse, and to affect only one eye at a time, gouty resembles rheumatic iritis. The children of gouty parents are occasionally liable to a very insidious and destructive form of chronic iritis, with disease of the vitreous, keratitis punctata, and glaucoma. Chapter XXIII.

Chronic iritis (*plastic iridochoroiditis*). In a few cases symmetrical iritis, of a chronic, progressive, and destructive character, is complicated with choroiditis, disease of vitreous, and secondary cataract. These cases, for which it is at present impossible to assign any cause, either general or local, are chiefly seen in adults below middle life.

Tuberculosis of the iris occurs in the young either in the form of miliary deposits or as a single nodular growth; owing to the deep position of the iris, such deposits are secondary to tuberculosis in some other part of the body.

Sympathetic iritis. See Sympathetic Ophthalmitis.

Local Causes. *Injuries.* Perforating wounds of the eyeball, particularly if irregular, contused, and complicated with wound of the lens, are often followed by iritis, and more often if the patient be old than young. If the corneal wound suppurate, or become much infiltrated, the iritis is likely to be suppurative, and the inflammation to spread to the ciliary processes and cause destructive panophthalmitis. Iritis may follow a wound of the lens-capsule without wound of the iris, and with only a mere puncture of the cornea. Examples of traumatic iritis from these several causes are seen after the various operations for cataract. The iritis following extraction of senile cataract is often prolonged, attended by chemosis, much congestion, and the formation of tough membrane behind the iris. See Cataract. Iritis may also follow superficial wounds and abrasions of the cornea, or direct blows on the eye; but it is of great importance, whenever the question of injury comes in, to ascertain whether or not there has been a perforating wound. Iritis often accompanies ulcers and other

inflammations of the cornea, especially when deep or complicated with hypopyon, or occurring in elderly persons. Iritis may accompany deep-seated disease of the eye.

TREATMENT. 1. In every case where iritis is present atropine is to be used often and continuously, in order to break down adhesions already formed, and to allow any lymph subsequently effused to be deposited outside the ordinary area of the pupil. A strong solution (four grains of sulphate of atropine to one ounce of distilled water) or an ointment (see Appendix) is to be placed in the conjunctival sac every hour in the early period. Even if the synechiæ are, when first seen, already so tough that the atropine has no effect on them, it may prevent the formation of new ones on the same circle. Atropine also greatly relieves pain in iritis, and lessens the congestion, and through these means it no doubt helps materially to arrest exudation. Mild acute iritis may sometimes be cured by atropine alone.

2. If there be severe pain with much congestion, three or four leeches should be applied to the temple, to the malar eminence, or to the side of the nose. They may be repeated daily, in the same or smaller numbers, with advantage for several days, if necessary; or after one leeching, repeated blistering may be substituted. Some surgeons use opiates instead of, or in addition to, leeches. Leeches occasionally increase the pain. Severe pain in iritis can nearly always be quickly relieved by artificial heat, either fomentations or dry heat, as hot as can be borne, to the eyelids. To apply dry heat, take a piece of cotton-wool the size of two fists, hold it to the fire, or against a tin-pot full of *boiling* water, till quite hot, and apply it to the lids; have another piece ready, and change as soon as the first gets cool; continue this for twenty minutes or more, and repeat it several times a day.[1] Paracentesis of the anterior chamber should be

[1] I owe my knowledge of the value of dry heat to Mr. Liebreich.

resorted to in severe iritis if the aqueous humor remain very turbid after a few days of other treatment; it may be repeated every day or two unless there is marked improvement.

3. Rest of the eyes is very important. Many an attack is lengthened out, and many a relapse after partial cure is brought on, by the patient continuing at, or returning too soon to, work. It is not in most cases necessary to remain in a perfectly dark room; to wear a shade in the room with the blinds down is generally enough, provided that no attempt be made to use the eyes. Work should not be resumed till at least a week after all congestion has gone off.

4. Cold draughts of air on the eye and all causes of "catching cold" are to be very carefully avoided by keeping the eye warmly tied up with a large pad of cotton-wool.

5. The cause of the disease is to be treated, and into this careful inquiry should always be made. If the iritis be syphilitic, treatment for secondary syphilis is proper, mercury being given just short of salivation for several months, even though all the active eye symptoms quickly pass off. The rheumatic and gouty varieties are less definitely under the influence of internal remedies; iodide of potassium, alkalies, colchicum, salicylate of soda, and turpentine, each have their advocates; when the pain is severe tincture of aconite is sometimes markedly useful; mercury is seldom needed, but in protracted and severe cases it may be given with advantage. It is sometimes advisable to combine quinine or iron with the mercury in syphilis, or to give them in addition to other remedies in rheumatic cases.

6. As a rule, no stimulants are to be allowed, and the bowels should be kept well open.

7. Iridectomy is needed for cases of severe iritis, even when there is no increase of tension, if judicious local and internal treatment have been carefully tried for some weeks without marked relief to the symptoms. It is chiefly in

cases of constitutional origin, either syphilitic or rheumatic, and in the iritis accompanying ulcers of the cornea, that iridectomy is useful; it is not admissible in sympathetic iritis, nor in iritis after cataract extraction. Iridectomy has been largely employed to prevent relapses of iritis, but the operation has much less effect in this way than has often been supposed; it should not, therefore, be employed until the other means of cure have been fairly tried. It must be borne in mind that unless iridectomy is necessary, it is injurious, by producing an enlarged and irregular pupil through which, for optical reasons (p. 22), the patient will often not see so well as through the natural pupil, even though this be partially obstructed. In regard to all methods of local treatment we must bear in mind that acute iritis occurs in all degrees of severity, and that the mildest cases often need only atropine and rest.

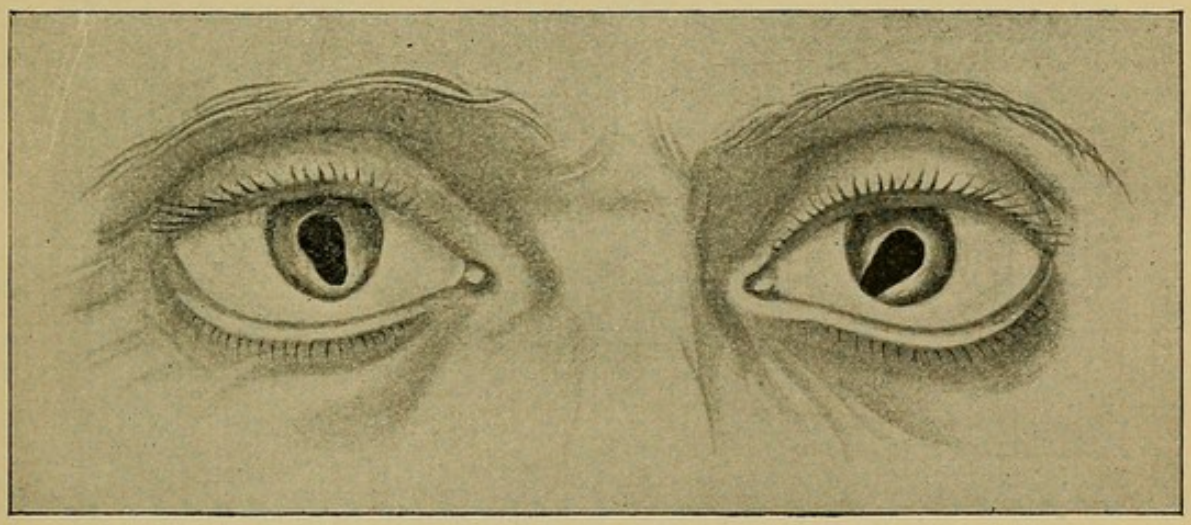
Traumatic iritis, in the earliest stage, is best combated by atropine, continuous cold obtained by laying upon the closed eyelids pieces of lint dipped in iced water and changed every few minutes, and by leeches. *Cold is not to be used in any other form of iritis,* and is useless even for traumatic cases after the first day or so; later, warmth is more appropriate.

Congenital irideremia (absence of iris) is occasionally seen, and is often associated with other defects of the eye, especially opacities in the lens.

Pupillary and capsulo-pupillary membranes. In early fœtal life the capsule of the lens is vascular, supplied with blood by the hyaloid artery; when the iris grows in from the anterior part of the choroid, and comes in contact with the capsule, its vessels anastomose with those of the capsule, and the membrane so formed fills the pupil. Normally this membrane disappears entirely with the vessels of the lens-capsule; sometimes the part attached to the capsule only disappears, leaving behind the anterior part of the

structure, which is known as the pupillary membrane. In this, bands of tissue, resembling that of the iris, run from one part of the anterior surface of the iris to another, springing from near the pupillary edge. Sometimes the whole thickness of the membrane remains, in which case bands of tissue pass from the anterior surface of the iris to the capsule; this forms the capsulo-pupillary membrane. Some of the latter cases have probably been described as the remains of intra-uterine iritis.

FIG. 68.



Coloboma of iris. (SICHEL.)

Coloboma of the iris (congenital developmental cleft in the iris) gives the effect of a very regularly made iridectomy. It is always downward or slightly down-in, and is often, but not always, symmetrical. It occurs in different degrees, and sometimes a mere line or seam in the iris indicates the slightest form of the defect. It often occurs without coloboma of the choroid.

CHAPTER IX.

DISEASES OF THE CILIARY REGION.

This chapter is intended to include cases in which the ciliary body itself, or the corresponding part of the sclerotic, or the episcleral tissue, is the sole seat, or at least the headquarters, of disease. From the abundance of vessels and nerves in the ciliary body, and the importance of its nutritive relations to the surrounding parts we find that many of the morbid processes of the ciliary region show a strong tendency to spread, according to their precise position and depth, to the cornea, iris, or vitreous, and by influencing the nutrition of the lens to cause secondary cataract. Although alike on pathological and clinical grounds it is necessary to subdivide the class into groups, we may observe that the various diseases of this part show a general agreement in some of their more important characters; thus all of them are protracted and liable to relapse, and in all there is a marked tendency to patchiness, the morbid process being most intense in certain spots of the ciliary zone, or even occurring in quite discrete areas. It is convenient to make three principal clinical groups, the differences between which are accounted for to a great extent by the depth of the tissue chiefly implicated. The most superficial may be taken first.

1. **Episcleritis**, more correctly **scleritis**, is the name given to one or more large patches of congestion in the ciliary region, with some elevation of the conjunctiva from thickening of the subjacent tissues. The congestion generally affects the conjunctival as well as the deeper vessels, and

the yellowish color of the exudation tones the bright blood-red down to a more or less rusty tinge, which is especially striking at the central, thickest part of the patch. The thickening seldom causes more than a low, widely spread mound of swelling.

Episcleritis is a rather rare disease. It occurs chiefly on the exposed parts of the ciliary region, and especially near the outer canthus; but the patches may occur at any part of the circle, and exceptionally the inflammation is diffused over a much wider area than the ciliary zone, extending far back out of view. The iris is often a little discolored and the pupil sluggish, but actual iritis is the exception. There is often much aching pain. The disease is subacute, reaching its acme in not less than two or three weeks, and requiring a much longer time before absorption is complete. Fresh patches are apt to spring up while old ones are declining, and so the disease may last for months; indeed, relapses at intervals, and in fresh spots, are the rule. It usually affects only one eye at a time, but both often suffer sooner or later. After the active changes have disappeared, a patch of the underlying sclerotic, of rather smaller size, is generally seen to be dusky as if stained; it is doubtful whether such patches represent thinning of the sclerotic from atrophy, or only staining; it is but seldom that they show any tendency to bulge as if thinned. In rare cases the exudation is much more abundant, and a large swelling is formed, which may even contain pus; such cases pass by gradations into conjunctival phylctenulæ, and are generally seen in children.

Episcleritis is seldom seen except in adults, and is more common in men than women. Inquiry often shows that the sufferer is, either from occupation or temperament, particularly liable to be affected by exposure to cold or by changes of temperature. Some of the patients are rheumatic, some gouty. Similar patches, but of a brownish, rather translu-

cent appearance, are occasionally caused by tertiary syphilis, acquired or inherited—*gummatous scleritis.*

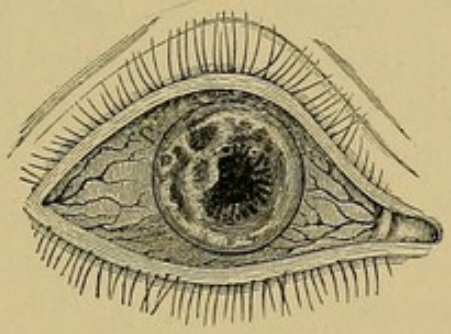
In the treatment, protection by a warm bandage, rest, the yellow ointment (F. 25), the use of repeated blisters, and local stimulation of the swelling are generally the most efficacious. Atropine is very useful in allaying pain. Internal remedies seldom seem to exert much influence except in syphilitic cases. Salicylate of soda has been highly spoken of by some. Systematic kneading of the eye through the closed lids ("massage"), and scraping away the exudation with a sharp spoon, after turning back the conjunctiva, have also been recommended, and are worth trial.

2. **Sclero-keratitis and sclero-iritis** ("scrofulous sclerotitis," "anterior choroiditis"). A more deeply-seated, very persistent or relapsing, subacute inflammation, characterized by congestion, of a violet tint, deep scleral congestion, p. 42, abruptly limited to the ciliary zone, and affecting some parts of the zone more than others—tendency to patchiness. Early in the case there is a slight degree of bulging of the affected part, due partly to thickening; while patches of cloudy opacity, which may or may not ulcerate, appear in the cornea close to, and often continuous with, its margin; iritis generally occurs later; pain and photophobia are often severe. After a varying interval, always weeks, more often months, the symptoms recede; at the focus of greatest congestion, or it may be around the entire zone, the sclerotic is left of a dusky color, sometimes interspersed with little yellowish patches, and permanent haziness of the most affected parts of the cornea remains. The disease is almost certain to relapse sooner or later; or a succession of fresh inflammatory foci follow each other without any intervals of real recovery, the whole process extending over months or years. After each attack more haze of cornea and fresh iritic adhesions are left. The

sclerotic, in bad cases of some years' standing, is much stained, and may become bulged (ciliary or anterior staphyloma), and the cornea becomes more opaque and altered in curve; the eye is then useless, though but seldom liable to further active symptoms.

The characteristic appearance of an eye which has been moderately affected, is the dusky color of the sclerotic, and the irregular, patchy opacities in the cornea, Fig. 69, which are often continuous with the sclerotic. The disease does not occur in children, nor does it begin late in life; most of the patients are young or middle-aged adults, and unlike the former variety, most are women. It is not asso-

FIG. 69.



Relapsing sclero-keratitis. (From nature.)

ciated with any special diathesis or dyscrasia, but generally goes along with a feeble circulation and liability to "catch cold;" in some cases there is a definite family history of scrofula or of phthisis. Predisposed persons are more likely to suffer in cold weather, or after change to a colder or damper climate, or after any cause of exhaustion, such as suckling.

TREATMENT is at best but palliative. Local stimulation by yellow ointment or calomel is very useful in some cases, particularly in those which verge toward the phlyctenular type. In the early stages, especially when the congestion is very violent and altogether subconjunctival, atropine

often gives relief, and it is, of course, useful for the iritis. Repeated blistering is also to be tried, though not all cases are benefited by it. I have not seen much benefit from setons. Warm, dry applications to the lids are, as a rule, better than cold. Mercury, in small and long-continued doses, is certainly valuable when the patient is not anæmic and feeble, but it is to be combined with cod-liver oil and iron. Protection from cold and bright light by "goggles" is a very important measure, both during the attacks and in the intervals between them. There is no rule as to symmetry; both eyes often suffer sooner or later, but sometimes one escapes while the other is attacked repeatedly. Transition forms occur between this disease and episcleritis.

3. **Cyclitis with disease of vitreous and keratitis punctata** ("serous cyclitis," chronic serous iridochoroiditis, "serous iritis"). A small but important series of cases, in which there is congestion, as in mild iritis, and dulness of sight, but usually no pain or photophobia. It has been found by Treacher Collins that the ciliary body in addition to its other functions performs the part of a secreting gland concerned in the nutrition of the vitreous body and in the elaboration of the aqueous fluid. When this gland is diseased it gives rise to exudation into the vitreous, and to a turbidity of the aqueous from which are deposited the dots on the cornea which are commonly known as *keratitis punctata*. Flocculi are found in the anterior part of the vitreous, or numerous small dots of deposit are seen on the posterior surface of the cornea, keratitis punctata, Fig. 60; the anterior chamber is often too deep, and insidious iritis often follows. Patches of recent choroiditis, Chapter XII., are sometimes to be seen at the fundus. In bad cases buff-colored masses of deposit form in the lower part of the angle between iris and cornea; or distinct nodules may be present on the iris near its periphery, but not, as in syphilitic iritis, at the pupillary border, Fig. 61. Persistence,

variability, and liability to relapse are almost as marked here as in other members of the cyclitic group. The tension is often slightly augmented at the beginning, but usually becomes normal again. Sometimes, however, the eye passes into a permanent state of chronic glaucoma, probably from blocking of the ligamentum pectinatum with cells (see Glaucoma); but usually the final condition in bad cases depends on the extent of the iritic adhesions, for when the synechiæ are numerous and tough, and the iris is much altered in structure, or the pupil blocked by exudation, secondary glaucoma is likely to arise from imprisonment of fluid behind the iris, Fig. 65. When seen quite early the diagnosis will probably be "serous iritis," or "ciliary congestion," unless the eye be carefully examined; for the pupil is generally free in all parts, or shows, at most, one or two adhesions after atropine has been used. In a few cases the punctate deposits on the back of the cornea constitute almost the only objective change, but these are rare. The refraction sometimes beomes temporarily myopic in serous cyclitis.

The cases occur in adolescents or young adults, and the disease is often sooner or later symmetrical. Many mild cases recover perfectly, and in most others the final result is satisfactory. In respect to cause, there is strong reason to believe that many of these cases are the result of gout in a previous generation, the patient himself never having had the disease (Hutchinson.) The disease seems often to be excited in predisposed persons by prolonged overwork or anxiety, combined with underfeeding or defective assimilation; the patients often describe themselves as delicate; some are phthisical. On the other hand, in some of the worst cases, leading to secondary cataract, and ultimately to shrinking of the eyes (p. 161), the patient appears to be from first to last, in good health, and free from any ascertainable morbid diathesis.

Treatment. In the treatment prolonged rest of the eyes is important. Atropine is usually necessary, but if there be increase of tension its effect must be carefully watched, and in cases where there are no iritic adhesions, eserine may have to be substituted. If the increase of tension keeps up, and seems to be damaging the sight, iridectomy is necessary. Small doses of iodide of potassium and mercury appear to be useful in the earlier stages, given with proper precautions, and accompanied by iron and cod-liver oil. Change of climate would probably often by very beneficial. In the worst cases, where the changes are like those resulting from sympathetic ophthalmitis, no treatment seems to have any effect.

Cases of acute inflammation are occasionally seen in which most of the symptoms resemble those of acute iritis, but with the iris so little affected that it is evidently not the headquarters of the morbid action. The tension may be much reduced, while repeated and rapid variations, both in sight and objective symptoms, occur. Again, some cases of syphilitic inflammation, which are classed as syphilitic "iritis," might be more correctly called "cyclitis." In some cases of heredito-syphilitic keratitis there is much cyclitic complication (p. 145), and this is always difficult to treat.

Plastic inflammation of the ciliary body, following injury, *traumatic iritis* or *iridocyclitis*, is the usual starting-point of the changes which set up sympathetic inflammation of the fellow-eye; the tension is often lowered, and the symptoms are subacute. The onset of *purulent traumatic cyclitis* (*panophthalmitis*) is signalized by congestion, pain, chemosis and swelling of lids, and the appearance of opacity at the wound. The inflammation quickly spreads to the iris, ciliary body, and vitreous; and then to the capsule of Tenon and the muscles, so that the eye becomes glued to the surrounding parts and fixed. If the lens be trans-

parent a yellow or greenish reflection is, after a few days, sometimes seen behind it, indicating the presence of pus in the vitreous humor; but usually the cornea and aqueous are too turbid, even should the lens be clear, to allow deep inspection. Suppurative panophthalmitis occasionally sets in acutely and without apparent cause in eyes which have long been blind from corneal disease or from glaucoma. It may also occur in pyæmia, Chapter XXIII. See also Pseudo-glioma.

Sympathetic Irritation and Sympathetic Ophthalmitis.

Certain morbid changes in one eye may set up either functional disturbance or destructive inflammation in its fellow. The term *sympathetic irritation* is given to the former, and *sympathetic ophthalmitis*, or *ophthalmia*, to the latter. Though these conditions may be combined, they more often occur separately, and it is very important to distinguish between them.

Although at present the exact nature of the changes which precede sympathetic inflammation is unknown, and their path has not been fully traced out, we are sure (1) that the changes start from the region most richly supplied with vessels and nerves, viz., the ciliary body and iris; (2) that the first changes recognized by the surgeon in the *sympathizing eye* are generally in the same structures; (3) that the *exciting eye* has nearly always been wounded, and in its anterior part, and that plastic inflammation of its uveal tract is always present; (4) that inflammatory changes have in some cases been found in the ciliary nerves, and in the coverings of the optic nerve, of the exciting eye.

Within the last few years the hypothesis of transmission along the ciliary nerves, which had many adherents, has

been almost given up in favor of the theory of infection. Deutschmann has shown (1882–84) that the introduction of certain septic organisms into the interior of the eyeball, in rabbits, is followed by acute inflammatory changes in the other eye; and Gifford (1886), and others more recently, have obtained results which tend to confirm the infection theory. Most of Deutschmann's subjects died in a few days, and though in many of them the ocular changes were those of inflammation traceable along the optic nerve-sheaths of the "exciting" eye, by way of the chiasma, and down the optic nerve to the optic disk of the "sympathizer," still in one or two the morbid process had spread to the vitreous and uveal coat. Berlin[1] had previously suggested that the second eye was infected by a special organism which could flourish only in the eye-tissues, and which was carried by the blood from the first eye; and Hutchinson[2] afterward independently propounded a nearly identical view. Though there are difficulties to be explained and gaps to be filled in our knowledge before the infection theory in any form can be accepted, yet at the present time it claims more and stronger adherents than any other; and the difficulties are perhaps not greater than for any other theory.

In almost every case sympathetic inflammation is set up by a perforating wound, either accidental or operative, in the ciliary region of the other eye—*i. e.*, within a zone, nearly a quarter of an inch wide, surrounding the cornea. The risk attending a wound in this "dangerous zone" is increased if it be lacerated, or heal slowly, or if the iris or ciliary body be engaged between the lips of the sclerotic, or if the eye contain a foreign body; under all conditions, indeed, which make the occurrence of plastic or purulent iridocyclitis probable. Sympathetic inflammation may also

[1] Berlin, 1880.

[2] Hutchinson, 1885.

be set up by a foreign body lodged in the eye, whether the wound be in the ciliary region or not; by an eye containing a tumor, perhaps even if the eye has not been perforated by operation or ulceration; by a purely corneal wound, or a perforating ulcer, if complicated by adhesion of the iris, with dragging on the ciliary body.

Symptoms in the exciting eye. The exciting eye, when it is causing sympathetic *irritation*, generally shows ciliary congestion and photophobia, and often suffers neuralgic pain. In an eye which is causing sympathetic *inflammation*, obvious iritis, often with lowered tension, is usually present; but the iritis is often painless and without noticeable congestion, and thus may easily be overlooked; it is especially important to remember that the exciting eye, though its sight is always damaged, need not be blind, and that under certain circumstances it may in the end be the better eye of the two.

Symptoms in the sympathizing eye. *a. Sympathetic irritation.* The eye is, in common speech, "weak" or "irritable." It is intolerant of light, and easily flushes and waters if exposed to bright light, or if much used; the accommodation is weakened or irritable, so that continued vision for near objects is painful, or even impossible; and the ciliary muscle seems liable to give way for a short time, the patient complaining that near objects now and then suddenly become misty for a while. Neuralgic pains, referred to the eye and side of the head, are also common. Temporary darkening of sight, indicating suspension of retinal function, and subjective sensations of colored spots, clouds, etc., occur in certain cases. Such attacks may occur again and again in varying severity, lasting for days or weeks, and finally ceasing without ever passing on to structural change. Sympathetic irritation is always, and, as a rule, promptly, cured by removal of the exciting eye; but occasionally the symptoms persist for some time afterward. A condition

which cannot be distinguished from hysterical blindness is sometimes seen in the "sympathizing" eye, but the term sympathetic irritation does not then seem suitable.[1]

b. Sympathetic inflammation (ophthalmitis). The disease may arise out of an attack of "irritation," but more commonly it sets in without any such warning. It may be acute and severe, or so insidious as to escape the notice of the patient until well advanced. It is in nearly all cases a prolonged and a recurring disease; when once started it is self-maintaining, and its course usually extends over many months, or even a year or two. In mild cases a good recovery eventually takes place, but in a large majority the eye becomes blind. The disease usually takes the form of a plastic iridocyclitis or iridochoroiditis with exudation from the entire posterior surface of the iris, leading to total posterior synechia. Its chief early peculiarities are a great liability to dotted deposits on the back of the cornea, clouding of the vitreous by floating opacities, and often neuroretinitis; there is a dusky ciliary congestion with marked engorgement of the large vessels which perforate the sclerotic in the ciliary region. In acute and severe cases the congestion is intense, there is severe pain, photophobia, and tenderness on pressure, and the iris, besides being thick, is changed in color to a peculiar buff or yellowish-brown, and shows numerous enlarged bloodvessels. Attacks of intense neuralgia of the fifth nerve characterize some cases. In cases of all degrees the tension is often increased, the eye becoming decidedly glaucomatous for a longer or shorter time. Many dotted opacities appear in the lens, which afterward becomes completely cataractous, and in some cases is finally quite absorbed. In the worst cases the eye finally shrinks, but in many it remains glaucomatous

[1] Mr. Gunn tells me that he has noticed that marked oscillation of the iris often occurs when sympathetic *irritation* is about to give place to *inflammation.*

with total posterior synechia, corneal haze, and more or less ciliary staphyloma. In the mildest cases (the so-called "serous" form) the disease never goes beyond a chronic iritis with punctate keratitis and disease of the vitreous, with which neuro-retinitis often, perhaps always, co-exists.

Sympathetic ophthalmitis generally begins between six weeks and about three months after the injury to the exciting eye; very seldom sooner than three weeks—*i. e.*, not until time has elapsed for well-marked inflammatory changes to occur at the seat of injury. On the other hand, the disease may set in at any length of time, even many years, after the lesion of the exciting eye. It occurs at all ages. Distinct inflammatory changes are probably always present in the exciting eye; but, as already stated, these may be very slight and difficult of detection. When carefully observed, these changes are found to precede by some days, if not longer, the onset of structural disease in the sympathizing eye, the morbid process apparently taking some time to travel from one eye to the other.

TREATMENT. By far the most important measure refers to prevention. When once sympathetic inflammation has begun we can do little to modify its course. The clear recognition of this fact leads us to advise the excision[1] of every eye which is at the same time useless and liable to cause sympathetic mischief—*i. e.*, of all eyes which are blind from injury or destructive corneal disease; and to give this advice most urgently when the blind eye is already tender or irritable, or is liable to become so, when it has been lost by wound, and when it is probable that it may contain a foreign body. Any lost eye in which there are

[1] Feeling doubtful whether either abscission or optico-ciliary neurotomy confers as great safety from sympathetic disease as does excision, I have not performed those operations. The more newly revived evisceration has not yet been performed often enough for trustworthy conclusions to be drawn on this point.

signs of past iritis, even if there be no history of injury, is best removed, especially if shrunken. But much judgment is needed if the damaged eye, though irritable and likely to cause mischief, still retains more or less sight. Every attention must then be paid to the exact position of the wound, the evidence as to its depth, the evidence of hemorrhage, and especially to the condition of the lens, and to the presence of the yellowish haziness behind the lens which indicates lymph or pus in the vitreous. The date of the injury and the condition of the wound, whether healed by immediate union, or with scarring, puckering, or flattening, are very important points. *Irritation* of the fellow-eye may set in a few days after the injury; but since *inflammation* very seldom begins sooner than two or three weeks, we may, if we see the case early, watch it for a little time. Complete and prolonged rest in a darkened room is a very important element in the prevention of sympathetic irritation and inflammation, and should always be insisted on when we are trying to save an injured eye. In rare cases sympathetic inflammation sets in *after* the removal of the exciting eye, even after an interval of several weeks—a contingency which emphasizes the importance of excising every condemned eye at the earliest possible moment.

When sympathetic ophthalmitis has set in we can do comparatively little.

A. *The exciting eye*, if quite blind or so seriously damaged as to be for practical purposes certainly useless, is to be excised at once, though the evidence of benefit from this course is slender. But it is not to be removed if there is reason to hope for restoration of useful sight in it; if there is simply a moderate degree of subacute iritis, with or without traumatic cataract, and with sight proportionate to the state of the lens, the eye is to be carefully treated, since it may very probably in the end be the better of the two (p. 175).

B. *The sympathizing eye.* The important measures are (1) atropine, used very often, as for acute iritis; (2) absolute rest and exclusion of light by residence in a dark room and with a black bandage over both eyes; (3) repeated leeching if the symptoms are severe, or counter-irritation by blisters or by a seton in chronic cases. (4) Mercury is believed by some to be beneficial. Quinine is sometimes given. (5) As a rule, no operation is permissible while the disease is still active, since iridectomy, performed while there are active symptoms, is followed by closure of the gap with fresh lymph. Operations in severe cases which have become quiet are seldom of use, the eye being generally then past recovery.

PROGNOSIS. The prognosis is, as will be gathered very grave; even in the mildest cases, when seen quite early, we must be very cautious, for the disease often slowly progresses for many months.

CHAPTER X.

INJURIES OF THE EYEBALL.

A CLEAR distinction is to be made between contusion and concussion injuries, and wounds of the eyeball.

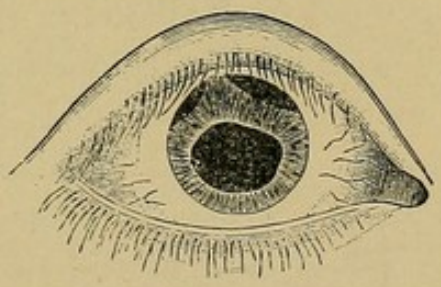
1. **Contusion and concussion injuries.** *Rupture of the eyeball* is commonly the result of severe direct blows. The rent is nearly always in the sclerotic, either a little behind or close to the corneal margin, with which it is concentric; the cornea itself is but seldom rent by a blow. The rupture is usually large, involves all the tunics, and is followed by immediate hemorrhage between the retina and choroid, and into the vitreous and anterior chambers; the lens and some of the vitreous often escape; sight is usually reduced to perception of light or of large objects. The conjunctiva, however, often escapes untorn, and in such a case if the lens pass through the rent in the sclerotic, it will be held down by the conjunctiva, and form a prominent, rounded, translucent swelling over the rupture. The diagnosis of rupture is generally easy, even if the rent be more or less concealed. The eyeball often shrinks; but occasionally it recovers with useful vision. Immediate excision is generally best when the wound is "compound;" but if the conjunctiva be not torn, and ocasionally even when it is, we should wait a few days until the disappearance of the blood from the anterior chamber allows the deeper parts to be seen. The treatment is the same as for wounds of the eye. When the lens is lying beneath the conjunctiva it should

be removed when the scleral wound has healed, if we decide to save the eye.

It may here be mentioned that copious hemorrhage, accompanied by severe pain, sometimes occurs between the choroid and sclerotic as the result of sudden diminution of tension, either by an operation, such as extraction of cataract or iridectomy, or by a glancing wound of the cornea. Eyes in which this occurs are for the most part already unsound and often glaucomatous.

Blows often cause *internal damage without rupture of the hard coats* of the eye. The iris may be torn from its ciliary attachment (*coredialysis*), so that two pupils are formed, Fig. 70, or the lens may be loosened or displaced by partial rupture of its suspensory ligament, so that the iris, having lost its support, will shake about with every movement

FIG. 70.



Separation of iris following a blow.

(*tremulous iris*). Such lesions are likely to be obscured for a time by bleeding into the anterior chamber and into the vitreous. The lens often becomes opaque afterward. Detachment of the retina is often found after severe blows, which have caused hemorrhage into the vitreous. Blows on the front of the eye may cause *rupture of the choroid*, or hemorrhage from choroidal or retinal vessels. These changes are found at the central part of the fundus, and if the yellow spot is involved visual acuteness is much damaged. The rents in the choroid appear after the blood has

cleared up as lines or narrow bands of atrophy bordered by pigment, and often slightly curved toward the disk, Fig. 84. Hemorrhages from the choroidal vessels without rupture of the choroid, usually leave some residual pigment after absorption. In an eye predisposed to detachment of retina, a blow will sometimes determine its occurrence. *Paralysis of the iris and ciliary muscle*, with partial, sometimes irregular dilatation of the pupil, are often the sole results of a blow on the eye; the defect of sight can be remedied by a convex lens. Complete recovery is moderately common, the ciliary muscle recovering before the iris. Partial dilatation or imperfection of the pupil after a blow is sometimes dependent on rupture of the sphincter, one or more notches in the pupillary border of the iris indicating the seat of the lesion or lesions. For Traumatic Iritis, see p. 161.

Great defect of sight following a blow, neither remedied by glasses nor accounted for by blood in the anterior chamber, will generally mean copious hemorrhage into the vitreous, with one or another of the changes just mentioned in the retina and choroid. The red blood may sometimes be seen by focal light, but often its presence can only be inferred from the opaque state of the vitreous. Probably in most of these cases the blood comes from the large veins of the ciliary body, but sometimes from the vessels of the choroid or retina. There may be no external ecchymosis. The tension of the globe is to be noted; it is not often increased unless inflammation has set in, or the eye has been previously glaucomatous, and in some cases it is below normal. The prognosis should be very guarded whenever there is reason to think, from the opaque state of the parts behind the lens, that much bleeding has taken place, or that the retina is detached, or when the iris is tremulous or partly detached, or if any rupture of the choroid can be made out. Blood in the anterior chamber is often com-

pletely absorbed in a day or two, or even sometimes in a few hours; but in the vitreous humor absorption, though rapid, is less complete, and permanent opacities are often left. The use of atropine, the frequent application, during the first twenty-four hours, of iced water, or of an evaporating lotion to the lids, and occasional leeching if there be inflammatory symptoms, will do all that is possible for the first week or two after a severe blow with internal hemorrhage. If the lens be loosened, it may at any time act as an irritating foreign body, or set up a glaucomatous inflammation (Dislocation of Lens, p. 210). Now and then optic neuritis occurs in the injured eye as the immediate effect of the blow. Hemorrhage behind the choroid is believed by some to account for certain well-known cases in which, after a blow, there is defect of sight without visible change, or with localized temporary haze of retina (*commotio retinæ*). Temporary myopia or astigmatism may also follow a blow on the eye; they depend on altered curvature of the lens, and are sometimes entirely removed by paralyzing the ciliary muscle with atropine (see also Hysterical Amblyopia).

2. **Wounds.** A. Superficial *abrasions* of the cornea cause much pain, with watering, photophobia, and ciliary congestion. They are frequently due to a scratch by a fingernail of a baby at the breast. The abraded surface is often very small, and shows no opacity; it is detected by watching the reflection of a window from the cornea, while the patient slowly moves the eye. Now and then the symptoms return after a long interval of cure. Many, if not all, of the cases of relapsing bullæ of the cornea seem to have originated in a slight superficial injury.

Minute fragments of metal or stone flying from tools, etc., often partly embed themselves in the cornea, *foreign body on the cornea*, and give rise to varying degrees of irritability and pain. The fragment soon becomes sur-

rounded by a hazy zone of infiltration, but it remains easily visible unless it be very small or covered by mucus or epithelium. When in doubt always examine the cornea by focal light with magnifying power.

The pupil is often smaller than its fellow, and the color of the iris altered, in cases of superficial injury to the cornea, indicating congestion of the iris. Actual iritis sometimes occurs, but not unless the corneal wound inflame.

TREATMENT. After surface injuries a drop of castor oil may be applied, and the eye kept closed for the day with a pad of wadding and a bandage. Atropine is required if there be much irritation or threatened iritis. If hypopyon appear the case becomes one of hypopyon ulcer. For removal of foreign bodies see Operations.

Foreign bodies often adhere to the inner surface of the upper lid; whenever a patient states that he has "something in his eye" and nothing can be found on the cornea, the upper lid must be everted and examined.

Large bodies sometimes pass far back into the upper or lower conjunctival sulcus, and lie hidden for weeks or months, causing only local inflammation and some thickening of the conjunctiva. Search must be made, if needful, with a small scoop or probe whenever the suspicion arises. See Orbit.

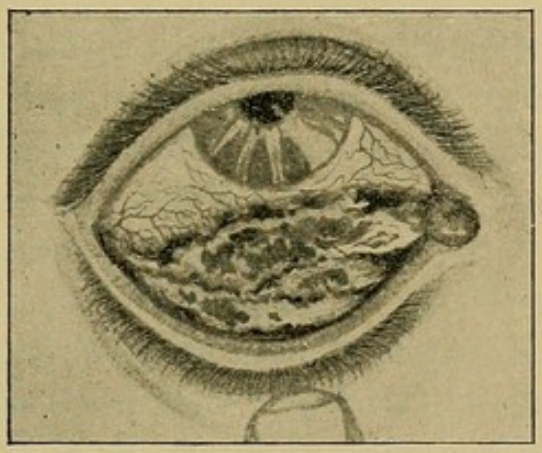
B. *Burns, scalds, and injuries by caustics, etc.* The conjunctiva and cornea are often damaged by splashes of molten lead, or by strong alkalies or acids, of which lime, either quick or freshly slaked, is the more common. The eyeball is not often scalded, the lids closing quickly enough to prevent the entrance of steam or hot water. As the full effect in such cases is not apparent for some days, a cautious opinion should be given in the early stages.

The effects of such accidents are manifested by (1) inflammation of the cornea passing into suppurative kera-

titis with hypopyon, in bad cases; (2) scarring and shortening of the conjunctiva, and in bad cases adhesion of its palpebral and ocular surfaces—*symblepharon.*

The most superficial burns whiten and dry the surface, and in a few hours the epithelium is shed. This is shown on the cornea by a sharply outlined, slightly depressed area. The surface is clear if the damage be quite superficial and recent, but more or less opalescent, or even yellowish, if the case be a few days old, and the burn be deep enough to have caused destruction or inflammation of the true corneal tissue. When there is much opacity it does not completely clear, and considerable flattening of the cornea and neighboring sclerotic often occurs at the seat of deep and extensive burns. The conjunctival whitening is followed by mere desquamation and vascular reaction, or by ulceration and scarring, according to the depth of the damage.

FIG. 71.



Burns of conjunctiva. (WHITE-COOPER.)

TREATMENT. In recent cases, seen before reaction has begun, a drop of castor oil once or twice a day, a few leeches to the temple, and the use of a cold evaporating lotion, or of iced water, will sometimes prevent inflammation. If seen immediately after the accident, the conjunc-

tival sac is to be carefully searched for fragments, or washed with very weak acid or alkaline solution if a liquid caustic of the opposite character have done the damage. If inflammatory reaction be already present, treatment by compress, hot fomentations, and the other means recommended for suppurating ulcers (p. 141), is most suitable. There is often much pain and chemosis. See Operation for Symblepharon.

c. *Penetrating wounds and gunshot injuries.* When a patient says that his eye is wounded, the first step is to examine the seat, extent, and character of the wound, ascertain the interval since the injury, and test the sight of the eye; the next to make out all we can about the wounding body, and especially whether any fragment has been left within the eyeball.

Very large foreign bodies, such as pieces of glass, sometimes lie for a long time in the eye without causing much trouble, the large wound having given exit to the contents of the globe, and been followed by rapid shrinking without inflammation.

Treatment. Penetrating wounds are least serious when they implicate the cornea alone, or the sclerotic behind the ciliary region—*i. e.*, one-fourth inch or more behind the cornea. Penetrating wounds of the cornea without injury to the iris or lens, and without any prolapse of iris, are rare; they generally do very well, and if the case be not seen until one or two days after the injury, the wound will often have healed firmly enough to retain the aqueous, and it may be difficult to decide whether the whole thickness of the cornea have been penetrated or not. Wounds of the sclerotic seldom unite without the interposition of a layer of lymph; when seen early they should, if gaping, clean, and uncomplicated by evidence of internal injury, be treated by the insertion of fine sutures, which should be passed only through the conjunctiva, followed by the use of ice.

But penetrating wounds are usually very serious to the

injured eye; the iris is frequently lacerated and included in the track of the wound; the lens is punctured, and becomes swollen and opaque from absorption of the aqueous humor (*traumatic cataract*); it is liable in its swollen state to press on the ciliary processes, and cause grave symptoms; extensive bleeding perhaps takes place into the vitreous; within the first few days purulent inflammation may destroy the eye. The fellow-eye is, of course, often in danger of sympathetic inflammation. Every case has, therefore, to be judged from two points of view, the damage to the injured eye, and the risk to the sound one; and the question whether to sacrifice or attempt to save the former, is sometimes very difficult to decide.

I. In the two following cases the eye should be sacrificed at once: 1. If the wound, lying wholly or partly in the "dangerous region," be so large and so complicated with injury to deeper parts that no hope of useful sight remains. 2. If, even though the wound be small, it lie in the dangerous region, and have already set up severe iritis (pp. 161 and 172).

II. There is a large class of cases in which it is certain, or very probable, that the eye contains a foreign body, although the injury is not of itself fatal to sight, and has not as yet led to inflammation, or to shrinking, of the eye.

The first question, then, is whether the foreign body can be seen; the second, whether or not it is steel or iron, and therefore possibly removable by a magnet. A foreign body, if lying on or embedded in the iris, the lens being intact, should be removed, usually with the portion of iris to which it is attached; if loose in the anterior chamber its removal may be difficult. If it can be seen embedded in the lens and the condition of the eye be otherwise favorable, a scoop extraction may be done in the hope of removing the fragment with the lens; or the lens may be allowed, or by a

needle operation induced, to undergo partial absorption and shrinking, so as to enclose the foreign body more firmly, and, when subsequently extracted, bring it away. If we are certain that the foreign body has passed into the vitreous, whether through the lens or not, and whether by gunshot or not, we can seldom save the eye. The foreign body can in such a case seldom be seen, but a track of opacity through the lens, with blood in the vitreous, or even the latter alone, with conclusive history that the wound was made by a fragment or a shot, and not by an instrument or large body, will generally decide us in favor of excision. These rules need some modification when the foreign body is of iron or steel, since it is possible in certain cases, by means of a strong electro-magnet, to remove such fragments, even when lying in the vitreous. This may be done either through the wound of entrance, more or less enlarged, or through a fresh wound made where the body is seen, or believed to lie. Many forms of magnet have been employed, the most successful in their application usually being those in which a probe-ended instrument, powerfully magnetized by being attached to the core of an electro-magnetic coil, is introduced into the eye in search of the body. Haab has lately introduced large and very powerful electro-magnets into ophthalmic surgery; but, while very efficacious, they are not often available except in a large hospital service. Though a number of eyes have now been saved with useful sight by means of the magnet, it must be remembered that the extraction of the foreign body does not ensure the safety of the eye; that the eye may inflame or shrink, and remain as potent a source of sympathetic disease as before, especially so if iritis or threatened panophthalmitis were present at the time of operation.[1] Foreign bodies occasionally

[1] Mr. Snell, of Sheffield, who has probably had a larger experience of this method than any one else, has published (June, 1883) an excellent monograph, in which all the cases hitherto recorded are given, in addition to his own. Hirschberg's monograph on the subject (1885) brings the subject up to later date.

become embedded at the fundus, beyond the dangerous region, and cause no further trouble. In gunshot cases the shot often passes out through a counter-opening, and remains without doing harm to the orbit, though the eye is destroyed. Occasionally the choroid and retina are damaged by hemorrhage caused by a shot or bullet traversing the orbit close to, but without demonstrable lesion of, the sclerotic.

Since the introduction of the Röntgen rays into surgery the treatment of eyes containing metallic foreign bodies has been revolutionized, as it is now quite feasible by means of a series of skiagrams to locate accurately the position of the bodies. This being accomplished, its removal is comparatively simple.

III. There remain cases of less severe character, in which there is no foreign body in the eye: (1) the wound is in the dangerous region and complicated with traumatic cataract; (2) in the dangerous region without traumatic cataract; (3) the injury is entirely corneal, and therefore not in the dangerous zone, but the lens and iris are wounded; (4) there is wound of cornea and iris only, the lens escaping. In group (2) there will often be much difficulty in deciding what to do, it being presumed that the wounded eye shows no iritis or other signs of severe inflammation; some of the most difficult cases are those of wounds by sharp instruments close to the corneal border, with considerable adhesion of the iris, or in which there is evidence that the track lies between the lens and the ciliary processes, the lens not being wounded, and useful sight remaining. If the patient be seen within two or three weeks of the injury, and the sound eye show no irritation, we may safely watch the case for a few days. If decided sympathetic irritation be present, and do not yield after a few days' treatment, excision is advisable, even though the lens of the wounded eye be uninjured. In regard to group (1), excision is, with-

out doubt, the safest course in all cases, whether or not the eye be causing sympathetic symptoms or be itself especially irritable; for there is little prospect of regaining useful vision in an eye with a ciliary wound and traumatic cataract. In group (3) excision is necessary if the wound be very large or irregular, and in some cases with small wound but persistent symptoms. In group (4) removal of the eye is very seldom justifiable, unless the iris having healed into the wound chronic inflammatory changes are present, or severe iritis and threatened panophthalmitis come on. The patient in all open cases must be warned, and must be seen every few days for many weeks.

When sympathetic ophthalmitis has set in before the patient asks advice, the rule as to the excision of the exciting eye is different.

The treatment of wounded eyes which are not excised is the same as for traumatic iritis and cataract, viz., atropine, rest, and local depletion. If seen before inflammation (iritis) has begun, ice is to be used. If the iris have prolapsed into the wound the protrusion should be drawn further out and a large piece of iris cut off, so that the ends when replaced by the curette may retract and remain quite free from the wound (see Iridectomy); this may be done as much as a week after the injury. Even when seen within an hour or two of the wound, the prolapse can seldom, in my experience, be either returned by manipulation or made to retract by eserine or atropine.

It is sometimes important to determine whether an excised eye contain a foreign body. If nothing can be found in the blood or lymph, etc., by feeling with a probe, it is best to crush the soft parts, little by little, between finger and thumb, when the smallest particle will be felt. If a shot have entered and left the eye, the counter-opening may, if recent, be found from the inside, although no irregularity be noticeable outside the eyeball.

CHAPTER XI.

CATARACT.

CATARACT means opacity of the crystalline lens, and is due to changes in the structure and composition of the lens-fibres. The capsule is often thickened, but otherwise not much altered. The changes seldom occur throughout the whole lens at once, but begin first in a certain region—*e. g.*, the centre (*nucleus*) or the superficial layers (*cortex*), while in some forms of partial cataract the change never spreads beyond the part first affected.

Senile changes in the lens. With advancing age the lens, which is from birth firmest at the centre, becomes harder, and acquires a very decided yellow color; its refractive power usually decreases, its surface reflects more light, and its substance becomes somewhat fluorescent. The result of all these changes is, that at an advanced age the lens is more easily visible than in early life, the pupil becoming grayish instead of being quite black. This grayness of the pupil may easily be mistaken for cataract, but ophthalmoscopic examination shows that the lens is transparent, the fundus being seen without any appreciable haze. It has hitherto been supposed that the lens became smaller in old age, but the researches of Priestley Smith have lately shown that the lens continues to increase in all dimensions so long as it remains transparent. As a rule, however, cataractous lenses are undersized.

The Etiology of Cataract.—In addition to the influence exerted by age in the production of cataract, there are other causes which occasionally act as factors. Thus,

diabetes mellitus is responsible for about 1 per cent. of cases, this variety being bilateral and developing rapidly. Rachitis, nephritis, and some affections of the skin are credited with the production of the condition. Certain drugs, such as ergot and naphthalin, when introduced into the system are eminently causal in character. Heredity exerts a decided influence, and certain occupations, especially glassblowing, favor its production.

Local conditions within the eye not infrequently give rise to opacity of the crystalline lens, and the frequent congestion of the choroid which has been noted in senile cataracts has occasioned the opinion that cataract may be due to pathological changes in the choroid and ciliary bodies; others believe that cataracts develop as the result of errors of refraction, and seek to prevent further development of the opacity by careful and repeated correction of all forms of ametropia by glasses.

The consistence of a cataract depends chiefly on the patient's age. The wide physical differences between cataracts depend less on variations in the cause, position, or character of the opacity than on the degree of natural hardness which is proper to the lens at the time when the opacity sets in. Below about thirty-five all cataracts are "soft."

Forms of General Cataract.

1. **Nuclear cataract.** The opacity begins in, and remains more dense at, the nucleus of the lens, thinning off gradually in all directions toward the cortex (Fig. 74); the nucleus is not really opaque, but densely hazy. As the patients are generally old, nuclear cataract is usually senile and hard, and also often amber-colored or light brownish, like "pea-soup" fog.

2. **Cortical cataract.** The change begins in the super-

ficial parts, and generally takes the form of sharply defined lines or streaks, or triangular patches, which point toward the axis of the lens, and whose shape is dependent on the arrangement of the lens-fibres. Fig. 75. They usually begin at the edge (*equator*) of the lens where they are hidden by the iris, but when large enough they encroach on the pupil as whitish streaks or triangular patches. They affect both the anterior and posterior layers of the lens, and the intervening parts may be quite clear. Sooner or later the nucleus also becomes hazy (mixed cataract), and the whole lens eventually gets opaque.

Some cases of the large class known as "senile" or "hard" cataract are nuclear from beginning to end—*i. e.*, formed by gradual extension of diffused opacity from the centre to the surface; more commonly they are of the mixed variety.

A few cataracts beginning at the nucleus, and many beginning at the cortex, are not senile in the sense of accompanying old age, and are, therefore, not hard. Some such are caused by diabetes, but in many it is impossible to say why the lens should have become diseased.[1] Meyhöfer (1886), observing that opacities in the lens are disproportionately common in glassblowers, suggests that radiant heat may act as a direct cause of cataract. Many of them are known as "soft" cataracts when complete. They generally form quickly, in a few months. A few are congenital. Whether nuclear or cortical, they are whiter and more uniform-looking than the slower cataracts of old age, and the cortex often has a sheen, like satin or mother-of-pearl, or looks flaky like spermaceti.

In some cortical cataracts we find only a great number

[1] Lowered blood-supply from atheroma of the carotid has lately been suggested as a cause in some cases (Michel). Cataract does not seem to be often related to renal disease; but when renal albuminuria is present in a case of cataract, the prognosis for operation is decidedly less favorable than usual.

of very small dots or short streaks—dotted cortical cataract; this form is generally stationary or nearly so for years. Occasionally a single large, wedge-shaped opacity will form at some part of the cortex, and remain stationary and solitary for many years. Sometimes in suspected cataract, though no opaque striæ are visible by focal illumination, one or more dark streaks, "striæ of refraction" (Bowman), are seen with the mirror, altering as its inclination is varied, and having much the same optical effect as cracks in glass; these "flaws" should always be looked on as the beginning of cataract.

Partial Cataract.

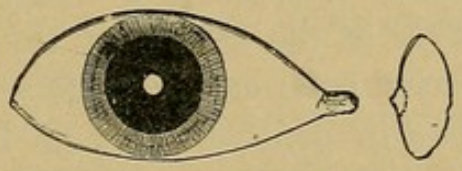
Three forms need special notice.

1. **Lamellar (zonular) cataract** is a peculiar and well-marked form in which the superficial laminæ and the nucleus of the lens are clear, a layer or shell of opacity being present between them. Fig. 77. Examination shows a degenerated layer between the nucleus and cortex; in all the cases the nucleus has been been found degenerated. It is probable that the opacity is present at birth; it certainly never forms late in life. The association of lamellar cataracts with rickets, and with a marked deformity of the permanent teeth, consisting of an abruptly limited deficiency of the enamel on the part furthest from the gums, is a very common one. The teeth affected are the first molars, canines, and incisors of the permanent set; the dental changes are quite different from those which are pathognomonic of inherited syphilis. The great majority of the subjects of lamellar cataract give a history of infantile convulsions. The cataract is probably due to some temporary interference with the nutrition of the lens in intra-uterine life, during the deposition of the affected layers. Mr. Hutchinson has collected many facts in favor

of the belief that the dental defect is due to stomatitis interfering with the calcification of the enamel before the eruption of the teeth, and that mercury is the cause of the stomatitis. On this hypothesis the coincidence of the dental defect and of the cataract is due to mercury having been given for the convulsions from which these children suffer. It is reasonable to suppose, however, that the defect of the crystalline lens and of the enamel, both of them epiblastic structures, may be caused by some common influence. The size of the opaque lamella or shell, and therefore its depth from the surface of the lens, are subject to much variation, and it may be much smaller than is shown in the figure. The opacity is often stationary for years, perhaps for life, but cases are sometimes met with in which we cannot doubt, from the history, that the opacity has, without extending perceptibly, become more dense; instances of lamellar opacity spreading to the whole lens are, however, apparently very rare.

2. **Pyramidal cataract.** A small, sharply-defined spot of chalky-white opacity is present in the middle of the pupil, at the *anterior pole* of the lens, looking as if it lay upon the capsule. When viewed sideways it seems to be superficially embedded in the lens, and also sometimes

FIG. 72.

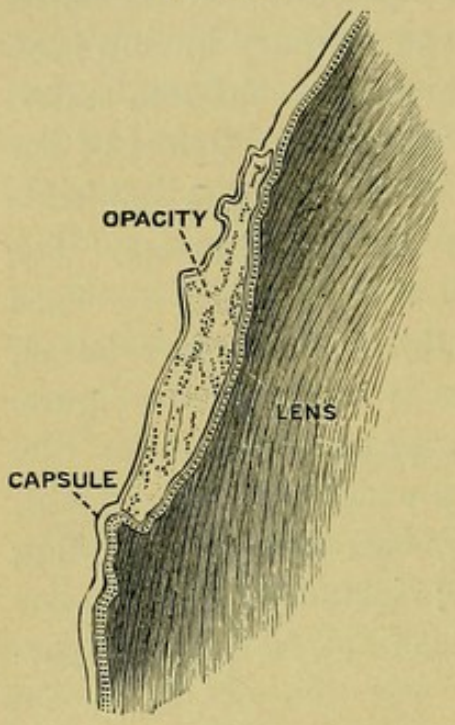


Pyramidal cataract seen from the front and in section.

stands forward as a little nipple or pyramid, Fig. 72. It consists of the degenerated products of a localized inflammation just beneath the lens-capsule, with the addition of organized lymph derived from the iris and deposited on the front of the capsule, the capsule itself being puck-

ered and folded, Fig. 73. It is a stationary form, scarcely ever becoming general.

FIG. 73.



Magnified section of an anterior polar cataract of eleven years' formation. A complete layer of hyaline capsule lined by cells is shown behind the opacity, and a hyaline layer in front of it. (After TREACHER COLLINS.)

Pyramidal cataract is the result of central perforating ulceration of the cornea in early life, and of this ophthalmia neonatorum is nearly always the cause; it is, therefore, often associated with corneal nebula. The contact between the exposed part of the lens-capsule and the inflamed cornea, which occurs when the aqueous has escaped through the hole in the ulcer, appears to set up the localized subscapular inflammation. Iritis in very early life may also cause similar opacities at the points of adhesion between the iris and lens.

The term *anterior polar cataract* is applied both to the form just described and to certain rare cases in which general cataract begins at this part of the lens.

3. Cataract, which afterward becomes general, may begin as a thin layer at the middle of the hinder surface of the lens—**posterior polar cataract.** Fig. 76. There are many varieties, but in general the pole itself shows the most change, the opacity radiating outward from it in more or less regular spokes. The color appears grayish, yellowish, or even brown, because seen through the whole thickness of the lens. Sometimes the opacity is due to formations adherent to the back of the capsule—*i. e.*, in front of the vitreous; but this can seldom be proved during life. Cataract beginning at the posterior pole is often a sign of dis-

ease of the vitreous depending on choroidal mischief; it is common in the later stages of retinitis pigmentosa and severe choroiditis, and in high degrees of myopia with disease of the vitreous. The prognosis, therefore, should always be guarded in a case of cataract where the principal part of the opacity is in this position.

When a cataract forms without known connection with other disease of the eye, it is said to be *primary*. The term *complicate cataract* is used when it is the consequence of some local disease, such as severe iridocyclitis, glaucoma, detachment of the retina, or the growth of a tumor in the eye. Primary cataract is symmetrical in most cases, but an interval, which may extend over several years, usually separates its onset in the two eyes. Complicate cataract, of course, may or may not be symmetrical. Secondary cataract is a term used to designate the remnant of lens and capsular matter which often follows the removal of a primary cataract.

Diagnosis of Cataract. The subjective symptoms of cataract depend solely on the obstruction and distortion of the entering light by the opacities. Objectively, cataract is shown in advanced cases by the white or gray condition of the pupil at the plane of the iris; in earlier stages by whitish opacity in the lens when examined by focal light (p. 58), and by corresponding dark portions, lines, spots, or patches in the red pupil when examined by the ophthalmoscope mirror.

Both subjective and objective symptoms differ with the position and quantity of the opacity. When the whole lens is opaque the pupil is uniformly whitish; the opacity lies almost on a level with the iris, no space intervening, and consequently, on examining by focal light we find that the iris casts no shadow on the opacity; the brightest light from the mirror will not penetrate the lens in quantity enough to illuminate the choroid, and hence no red reflex

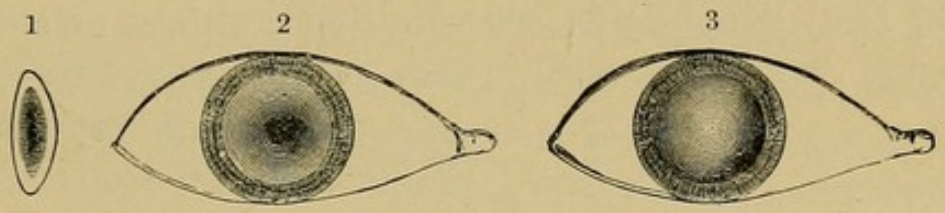
will be obtained. Such a cataract is said to be mature or "ripe," and the affected eye will be in ordinary terms "blind." If both cataracts be equally advanced, the patient will be unable to see any objects; but he will distinguish quite easily between light and shade when the eye is alternately covered and uncovered in ordinary daylight, good *perception* of light, *p. l.*, and will tell correctly the *position* of a candle flame—good *projection.* The pupils should be active to light and not dilated, the tension normal.

In a case of incipient cataract the patient complains of gradual failure of sight, and we find the acuteness of vision impaired, probably more in one eye than in the other, and more for distant than for near objects. In the earliest stages of senile cataract some degree of myopia may be developed (Chapter XX.), or, owing to irregular refraction by the lens, the patient may see with each eye two or more images of any object close together—*polyopia uniocularis.* If he can still read moderate type, the glasses appropriate for his age and refraction, though giving some help, do not remove the defect. If, as is usual, he be presbyopic, he will be likely to choose over-strong spectacles, and to place objects too close to his eyes, so as to obtain larger retinal images, and thus compensate for want of clearness. In nuclear cataract, as the axial rays of light are most obstructed, sight is often better when the pupil is rather large, and such patients tell us that they see better in a dull light, or with the back to the window, or when shading the eyes with the hand. In the cortical and more diffused forms this symptom is less marked.

On examining by focal light, the pupil having been dilated, an *immature nuclear cataract* appears as a yellowish, rather deeply-seated haze, upon which a shadow is cast by the iris on the side from which the light comes. Fig. 74, 3. On now using the mirror this same opacity

appears as a dull blur in the area of the red pupil, darkest at the centre, and gradually thinning off on all sides, so that, at the margin of the pupil, the full red choroidal

FIG. 74.

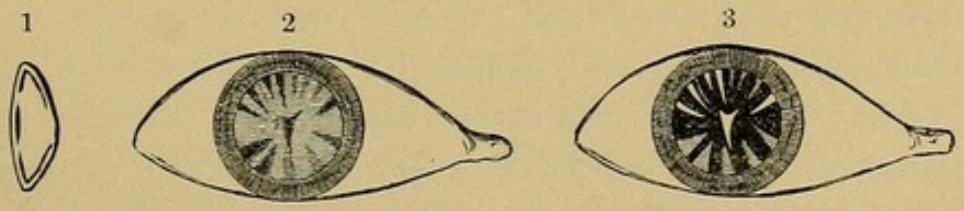


Nuclear cataract. 1. Section of lens; opacity densest at centre. 2. Opacity as seen by transmitted light (ophthalmoscope mirror) with dilated pupil. 3. Opacity as seen by reflected light (focal illumination). The pupil is supposed to be dilated by atropine.

reflex may still be present; the details of the fundus, if still visible, are obscured by the hazy lens, the haze being thickest when we look through the centre of the pupil. Fig. 74, 2. If the opacity be dense and large, a faint dull redness will be visible, and that only at the border of the pupil.

Cortical opacities, if small and confined to the equator (or edge) of the lens, do not interfere with sight; they are easily detected with a dilated pupil by throwing light very obliquely behind the iris. When large and encroaching on the pupil they are visible in ordinary daylight. They occur in the form of dots, streaks, or wedges; seen by focal

FIG. 75.



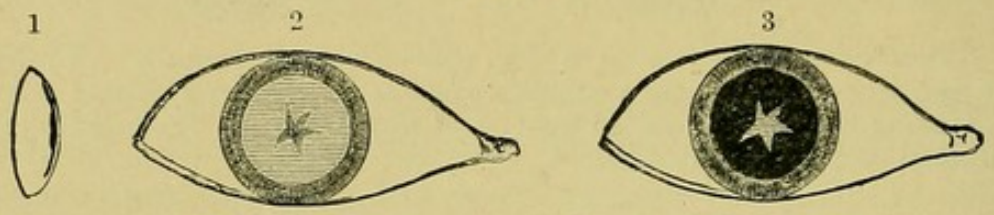
Cortical cataract. References as in preceding figure.

light they are whitish or grayish, and more or less sharply defined according as they are in the anterior or posterior layers. Fig. 75, 3. With the mirror they appear black or grayish, and of rather smaller size, Fig. 75, 2; and if

the intervening substance be clear, the details of the fundus can be seen sharply between the bars of opacity. Some forms of cataract begin with innumerable minute dots in the cortical layer.

Posterior polar opacities are seldom visible without careful focal illumination, when we find a patchy or stellate figure very deeply seated in the axis of the lens, Fig. 76, 3;

FIG. 76.



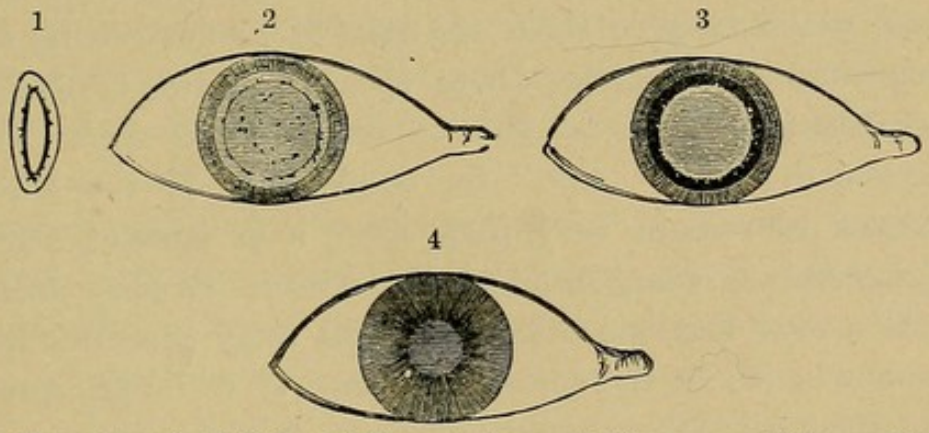
Posterior polar cataract. References as before.

if large it looks concave like the bottom of a shallow cup. With the mirror it is seen as a dark star, Fig. 76, 2, or network, or irregular patch, but smaller than when seen by focal light.

The diagnosis of *lamellar cataract* is easy if its nature be understood, but by beginners it is often diagnosed as "nuclear." The patients are generally children or young adults; they complain of "near sight" rather than of "cataract;" for the opacity is not usually very dense, and whether the refraction of their eyes be really myopic or not, they, like other cataractous patients, compensate for dull retinal images by holding the object nearer, and so increasing the size of the images. The acuteness of vision is always defective, and cannot be fully remedied by any glasses. They often see rather better when the pupils are dilated, either by shading the eyes or by means of atropine; in the latter case convex glasses (+ 4 or + 4.5 D.) are necessary for reading. The pupil presents a deeply-seated, slight grayness, Fig. 77, 4, and when dilated with atropine the outline of the shell of opacity is exposed within it. This opacity is sharply defined, circular and whitish by

focal light, interspersed in many cases with white specks, which at its equator appear as little projections, Fig. 77, 3. By focal illumination we easily make out that the opacity consists of two distinct layers, that there is a layer of clear lens-substance, cortex, in front of the anterior layer, and that the margin, equator, of the lens is clear. By the mirror the opacity appears as a disk of nearly uniform grayish or dark color, sometimes with projections, or darker dots, and surrounded by a zone of bright-red reflection from the fundus corresponding to the clear mar-

FIG. 77.



Lamellar cataract. 1, 2, 3, as before. 4 shows *slight* grayness of the undilated pupil owing to the layers of opacity being deeply seated.

gin of the lens. Fig. 77, 2. The opacity often appears rather denser at its boundary, a sort of ring being formed there; and in some cases quite large spicules or patches project from the part. Not only does the size of the opaque lamella, and, therefore, its depth from the surface of the lens, differ greatly in different cases, but its thickness or degree of opacity varies also. The disease is nearly always symmetrical in the two eyes. Occasionally there are two shells of opacity, one within the other, separated by a certain amount of clear lens-substance.

The lens may be cataractous at birth—*congenital cataract.* This form, of which there are several varieties, is

nearly always symmetrical, and generally involves the whole lens. Often the development of the eyeball is defective, and though there are no synechiæ, the iris may act badly to atropine. Cases are seen from time to time in which juvenile or perhaps congenital cataract appears in many members of a family, even in several generations.

Prognosis of Cataract. *a. Course.* Although opacities in the lens never clear up,[1] they advance with very varying rapidity in different cases. As a rough rule, the progress of a general cataract is rapid in proportion to the youth of the patient. Cataracts in old people commonly take from one to three years in reaching maturity—sometimes much longer; there are cases of nuclear senile cataract where the opacity never spreads to the cortex, and the cataract never becomes "complete," though it may become dry and "ripe" for operation. If the lens be allowed to remain very long after it is opaque, further degenerative changes generally occur; it may become harder and smaller, calcareous and fatty granules being formed in it; or the cortex may liquefy while the nucleus remains hard (*Morgagnian cataract*). A congenital cataract may undergo absorption and shrink to a thin, firm, membranous disk. Soft cataract in young adults, from whatever cause, is generally complete in a few months.

b. Sight. The prognosis *after operation* is good when there is no other disease of the eye, and when the patient (although advanced in years) is in fair general health. It is not so good in diabetes, nor when the patient is in obviously bad health, the eyes being then less tolerant of operation. In the lamellar and other congenital varieties it must be guarded, for the eyes are often defective in other respects, and sometimes very intolerant of operation; the intellect, too, is sometimes defective, rendering the patient

[1] Except sometimes in diabetes. Chapter XXIII.

less able to make proper use of his eyes. In traumatic cataract, of course, everything depends on the details of the injury, but, as a rule, the younger the patient the better the prospect of a quiet and uncomplicated absorption of the lens.

In every case of immature cataract, the vitreous and fundus should be carefully examined by the ophthalmoscope, and the refraction ascertained. The presence of high myopia is unfavorable, and the same is true of opacities in the vitreous, indicating, as they usually do, that it is fluid. Any disease of the choroid or retina will, of course, be prejudicial in proportion to its position and extent. In every case before deciding to operate, the state of the conjunctiva and lachrymal passages, the tension of the eye, and the size and mobility of the pupils to light, are to be carefully noted.

TREATMENT. In the early stages of senile and nuclear cataract, sight is improved by keeping the pupil moderately dilated with a weak mydriatic solution, one-eighth of a grain of atropine to the ounce, used about three times a week. Dark glasses, by allowing some dilatation of the pupil, also assist. Stenopaic glasses are sometimes useful. With these exceptions, nothing except operative treatment is of any use. The management of lamellar cataract requires separate description.

Operations for the removal of cataract are of three kinds: 1. *Extraction of the lens entire* through a large wound in the cornea, or at the sclero-corneal junction, the lens-capsule remaining behind. By a few operators the lens is removed entire in its capsule. 2. For soft cataracts, *gradual absorption*, by the agency of the aqueous humor admitted through needle punctures in the capsule, just as after accidental traumatic cataract, needle operations, *solution, discission.* The operation needs repetition two or three times, at intervals of a few weeks, and the whole process therefore occupies

three or four months. 3. For soft cataracts, *removal by curette or suction syringe*, introduced into the anterior chamber through a small wound near the margin of the cornea, the whole lens having been freely broken up by a discission operation a few days previously. Chapter XXII. The use of the suction syringe is attended by risk of iridocyclitis; evacuation of the swollen lens along the groove of a curette just passed into the wound is much safer, and is almost equally effectual. The great advantage of this method over that of gradual absorption is the saving of time, almost the whole lens being removed at one sitting.

Extraction is necessary for cataracts after about the age of forty. The lens from this age onward is so firm that its absorption after discission occupies a much longer time than in childhood and youth; moreover, as already stated, the swelling of the lens after wound of the capsule is less easily borne as age advances, and hence solution operations become not only slower but attended by more danger. Indeed, though suction and solution operations are applicable up to about the age of thirty-five, extraction is often practised in preference at a much earlier age.

If one eye present a complete cataract while the sight of the other is perfect, or at least serviceable, removal of the cataract will confer little immediate benefit on the patient. Indeed, if one eye be still fairly good, the patient will often be dissatisfied by finding his operated eye less useful than he expected, perhaps even not so useful as the other. In senile cataract, therefore, it is usually best not to operate so long as the lens of the other eye remains nearly clear; but as soon as it becomes sufficiently affected to interfere seriously with vision, extraction of the cataract from the first eye is advisable, provided that the patient has a fair prospect of life. The cataract in the first eye may be overripe and less favorable for operation if it be left until the second eye is quite ready. The removal of a single cata-

ract in young persons is often expedient on account of appearance. In all cases of single cataract it must be explained that after the operation the two eyes will not work together on account of the extreme difference of refraction. See Anisometropia.

Even when both cataracts are mature at the same time, it is safer to remove only one at once, because the after-treatment is more easily carried out upon one eye than both, and because after the double operation any untoward result in one eye adds to the difficulty of managing its fellow; while a bad result after single extraction enables us to take especial precautions, or to modify the operation for the second eye. Even if the patient be so old or feeble that the second eye may never come to operation, we shall consult his interests better by endeavoring to give him one good eye than by risking a bad result in attempting to restore both at the same time.

Cataract occurring after the age of forty can seldom be safely extracted until it is complete or "ripe." The transparent portions of an immature cataract cannot be completely removed, partly because they are sticky, partly because they cannot be seen; and, remaining behind in the eye, they act as irritants, and often set up iritis. Incomplete juvenile cataract—*e. g.*, lamellar cataract, may be safely ripened by tearing the capsule with a needle (see Discission and Suction); but hard cataract cannot be so treated because the lens is too hard to absorb the aqueous well, and the senile eye is intolerant of injury to the lens.

Several years ago Professor Förster, of Breslau, proposed a plan for hastening the completion of very slow senile cataracts; immediately after the iridectomy he bruises the lens by rubbing the cornea firmly over the pupil with a cataract spoon or other smooth instrument; the capsule is not ruptured, but the lens-fibres are broken up or so changed that they often become opaque a few weeks or months after. Others adopt the safer

plan of bruising the lens directly by means of a small bulbous spatula passed through the corneal wound. These methods are very uncertain, sometimes having no effect, but the latter modification may be employed without risk in suitable cases.

The principal causes of failure after extraction of cataract are:

1. *Hemorrhage* between the choroid and sclerotic coming on, usually with severe pain, immediately after the operation. The blood fills the eyeball, and often oozes from the wound and soaks through the bandage.

2. *Suppuration*, beginning in the corneal wound, spreading to the iris and vitreous, and in many to the entire cornea, and ending in total loss of the eye. It occasionally takes a less rapid course, and stops short of a fatal result. The alarm is given in from twelve hours to about three days after operation by the occurrence of pain, inflammatory œdema of the lids, particularly the free border of the upper lid, and the appearance of some muco-purulent discharge. On raising the lid the eye is found to be greatly congested, its conjunctiva œdematous, the edges of the wound yellowish, and the cornea steamy and hazy. In very rapid cases the pupil, especially near to the wound, will already be occupied by lymph. Suppuration is probably always caused by infection, though the source of the mischief of course, often remains hidden. Chronic dacryocystitis is a very dangerous concomitant of cataract operations, the pus escaping through the puncta and infecting the wound. Suppuration is more probable if the wound lie in clear corneal tissue than if it be partly scleral, and if the patient be in bad or feeble health.

The use of hot fomentations for an hour three or four times a day, leeches if there be much pain, and internally a purge, followed by quinine and ammonia, and wine or brandy if the patient be feeble, should be at once resorted to. As to other measures opinions differ. From what I have

seen of my own cases and those of others, I am, at present, inclined to agree with Horner and those who direct most attention to the vigorous antiseptic treatment of the wound itself; I have found that the actual (galvano-) cautery applied deeply along the whole length of the wound, or washing out the wound, and the anterior chamber if necessary, with freshly prepared chlorine water, are more successful than any other measures; they should be assisted, however, by hot fomentations and the use of iodoform or of weak lotions of chloride of zinc or bichloride of mercury, and by leaving the eye open.[1] But only in the cases of moderate rapidity and intensity can we hope, even partly, to arrest the disease, for the great majority of these cases go on to suppurative panophthalmitis, or to severe plastic iridocyclitis with opacity of cornea and shrinking of the eyeball.

3. *Iritis* may set in between about the fourth and tenth days. Here also pain, œdema of the eyelids, and chemosis are the earliest symptoms. There is lachrymation, but no muco-purulent discharge, and the cornea and wound usually remain clear. The iris is discolored (unless it happen to be naturally greenish-brown), and the pupil dilates badly with atropine. Whenever, in a case presenting such symptoms, a good examination is rendered difficult on account of the photophobia, iritis should be suspected. If the early symptoms are severe, a few leeches to the temple are very useful. Atropine and warmth are the best local measures. If atropine irritate, scopoline, daturine, or duboisine should be tried (F. 34, 36, 37).

This inflammation is plastic, ending in the formation of more or less dense membrane in the pupil. Such membrane, by contracitng and drawing the iris with it toward the operation scar, often displaces the pupil. Fig. 158 shows this in an extreme degree. The membrane is formed

[1] Mr. C. T. Collins, the house-surgeon at Moorfields, suggested to me the last-named measure.

partly by exudation from the iris and ciliary processes, *iritis, cyclitis*, partly by the lens-capsule and its proliferated endothelial cells, *capsulitis*. Mixed forms of chronic keratitis and iritis sometimes occur, the corneal haze spreading from the wound in the form of long lines or stripes. Iritis of obstinately plastic type is liable to occur after extraction of cataract in diabetes.

4. The iris may beocome incarcerated in or prolapse through the wound at the operation, or a few days afterward by the reopening of a weakly united wound. When iridectomy has been done the prolapse appears as a little dark bulging at one or both ends of the wound, and often causes prolonged irritability without actual iritis. The best treatment is to draw the protruding part further out, and to cut it off as freely as possible, as in accidental wounds. The occurrence of prolapse is a reason for keeping the eye tied up longer. The capsule also may be incarcerated in or adherent to the wound after extraction, suction, or curette (simple linear) extraction. *After-operations* are needed if the pupil be much obstructed by capsular opacities or by the results of iritis; but nothing should be done until active symptoms have subsided and the eye been quiet for some weeks.

Sight after the removal of cataract. In accounting for the state of the sight we have to remember that the acuteness of sight naturally decreases in old age; that slight iritis, producing a little filmy opacity in the pupil, is common after extraction; and that some eyes, with good sight, remain irritable for long after the operation, and therefore cannot be much used. Thus, putting aside the graver complications, we find that, even of the eyes which do best, only a moderate proportion reach normal acuteness of vision. Cases are considered good when the patient can with his glasses read anything between Nos. 1 and 14 Jaeger and $\frac{6}{18}$ Snellen; but a much less satisfactory result than

this is very useful. About 5 per cent. of the eyes operated upon are lost from various causes. The eye is rendered extremely hypermetropic by removal of the lens, and frequently there is a good deal of astigmatism due to flattening of that meridian of the cornea which is at a right angle with the operation wound. Strong convex glasses are necessary for clear vision; these should seldom be allowed until three months after the operation, and at first they should not be continuously worn. Two pairs are needed: one makes the eye emmetropic, and gives clear distant vision (+ 10 or 11 D.); the other (about + 15 D.) is for reading, sewing, etc., at about 10″ (25 cm.) as during strong accommodation. When there is astigmatism it should usually be corrected. As all accommodation is lost, the patient has no *range* of distinct vision.

Lamellar cataract. If the patient can see enough to get on fairly well at school, or in his occupation, it may be best not to operate; but when, as is the rule, the opacity is dense enough to interfere seriously with his prospects, something must be done. The choice lies between artificial pupil when the clear margin is wide and quite free from spicules, and solution or extraction when it is narrow, or when large spicules of opacity project into it from the opaque lamella. Fig. 77. My own experience is decidedly in favor of removing the lens in the majority of cases. A very good rule is to operate on only one eye at a time, thus allowing the choice of a different operation on its fellow.

When a cataractous eye is absolutely blind some more deeply-seated disease must be present, and no operation should be undertaken; and when projection and p. l. are bad great caution is needed.

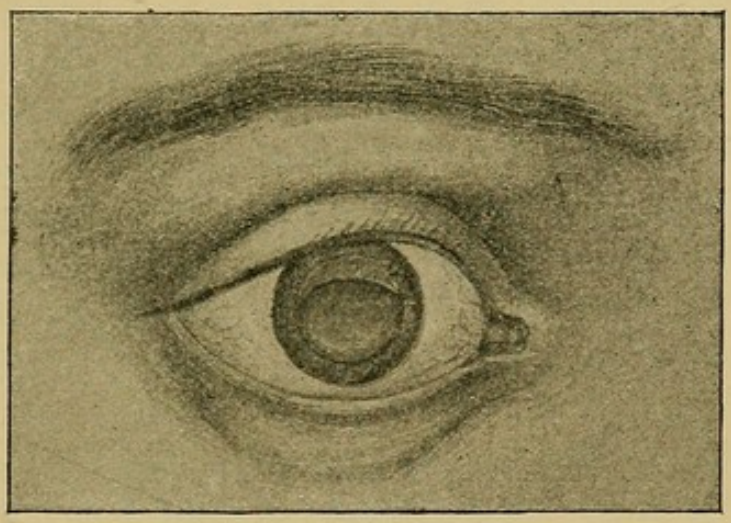
Cataract following injury. Severe blows on the eye may be followed by opacity of the lens, the capsule and often the suspensory ligament being no doubt torn in some part—*concussion cataract.* Lawford has shown that rupture of the

posterior capsule may occur from a blow, while the anterior capsule remains intact (*Ophth. Rev.*, vi. 281). Such a cataract may remain incomplete and stationary for an indefinite period, but often it becomes complete. *Traumatic cataract* proper is the result of wound of the lens-capsule; the aqueous passing through the aperture is imbibed by the lens-fibres, which swell up, become opaque, and finally disintegrate and are absorbed. The opacity begins within a few hours of the wound; it progresses quickly in proportion as the wound is large and the patient young; but both the symptoms and consequences are often more severe in old persons. A free wound of the capsule, followed by rapid swelling of the whole lens, may give rise, especially after middle life, to severe glaucomatous symptoms and iritis. In from three to six months a wounded lens will generally be absorbed, and nothing but some chalky-looking detritus remain in connection with the capsule. A very fine puncture of the lens is occasionally followed by nothing more than a small patch or narrow track of opacity, or by very slowly advancing general haze. Occasionally partial opacities of the lens caused by injury clear up entirely. The objects of *treatment* are to prevent iritis by atropine, and by leeching if there be pain; it is usually safest to leave the wounded lens to become absorbed, but we must be prepared to extract it by linear operation or suction at any time should glaucoma, iritis, or severe irritation arise. A *concussion* cataract, however, is seldom completely absorbed; the lens shrinks, and may then become loosened and fall either into the vitreous or aqueous chamber. I believe, therefore, that it is usually best to remove by operation a cataract following a blow. It will often be observed in both these forms of cataract that the opacity appears at the posterior surface of the lens quite early, whether the wound have penetrated deeply or not.

Dislocation of the lens in its capsule is usually caused

by a blow on the eye, but may be spontaneous; it is, as a rule, only partial. The iris is often tremulous where its support is lost, and bulged forward at some other part where the lens rests against it; by focal light, or by the ophthalmoscope, the free edge of the lens can be seen as a curved line passing across the pupil, more easily if the pupil be dilated. More rarely the dislocation is complete, either into the vitreous or into the anterior chamber. A full-sized lens dislocated into the anterior chamber causes acute glaucoma. Glaucoma, acute or chronic, may also

FIG. 78.



Dislocation of lens. (JAEGER.)

follow at any time after a dislocation, either partial or complete, into the vitreous. Dislocated lenses often become opaque and shrunken, and then either remain loose or become adherent, and in either event are likely, sooner or later, to set up irritation and pain. Such a lens may sometimes be made to pass at will through the pupil by altering the position of the head. The edge of a transparent lens in the vitreous appears, by the mirror, as a dark line; when in the anterior chamber it appears as a bright line, by focal illumination. If the lens be dislocated into the anterior chamber it is necessary to extract it; a

myotic should first be used to prevent backward displacement of the lens into the vitreous. If the lens be floating freely in the vitreous it is impossible to remove it; if it be only partially dislocated it may be removed by the hook or spoon. *Congenital* dislocation, ectopia lentis, is due to defective development of the suspensory ligament; it is often accompanied by other defects of development, such as coloboma.

For dislocation of lens beneath conjunctiva in rupture of the eye, see p. 180.

CHAPTER XII.

DISEASES OF THE CHOROID.

The choroid is, next to the ciliary processes, the most vascular part of the eyeball, and from it the outer layers of the retina certainly, and the vitreous humor probably, are mainly nourished. Inflammatory and degenerative changes often occur, some of them entirely local, as in myopia; others symptomatic or constitutional or of generalized disease, such as syphilis and tuberculosis. Choroiditis, unlike inflammations of its continuations, the ciliary body and iris, is seldom shown by external congestion or severe pain; and as none of its symptoms are characteristic, the diagnosis rests chiefly on ophthalmoscopic evidence.

Blemishes or scars, permanent and easily seen, nearly always follow disease of the choroid, and such spots and patches are often as useful for diagnosis as cicatrices on the skin, and deserve as careful study. The retina lying over an inflamed choroid often takes on active changes, or becomes atrophied afterward; but in other cases, marked by equally severe changes, the retina is uninjured. Indeed, there is sometimes difficulty in deciding which of these two structures was first affected, especially as changes in the pigment epithelium, which is really part of the retina, are as often the result of deep-seated retinitis, or retinal hemorrhage, as of superficial choroiditis. Patches of accumulated pigment, though usually indicating spots of former choroiditis, are sometimes the result of bleeding, either from retinal or choroidal vessels, and their correct interpretation may therefore be difficult.

Appearances in health. The choroid is composed chiefly of bloodvessels and of cells containing dark-brown pigment. The quantity of pigment varies in different eyes, and to some degree in different parts of the same eye; it is scanty in early childhood, and in persons of fair complexion; more abundant in persons with dark or red hair, brown irides, or freckled skin; more plentiful in the region of the yellow spot than elsewhere. In old age the pigment epithelium becomes paler. When examining the choroid we need to think of four parts: (1) the retinal pigmented epithelium, which is for ophthalmoscopic purposes choroidal, seen in the erect image as a fine dark stippling; (2) the capillary layer, chorio-capillaris, just beneath the epithelium, forming a very close meshwork, the separate vessels of which are not visible in life; (3) the larger bloodvessels, often easily visible; (4) the pigmented connective-tissue cells of the choroid proper, which lie between the larger vessels.

In the majority of eyes these four structures are so toned as to give a nearly uniform, full red color by the ophthalmoscope, blood-color predominating. In very dark races the pigment is so excessive that the fundus has an uniform slaty color. In very fair persons, and young children, the deep pigment (4) is so scanty that the large vessels are separated by spaces of lighter color than themselves. Fig. 37. In dark persons these same spaces are of a deeper hue than the vessels, the latter appearing like light streams separated by dark islands. See upper part of Fig. 88. Near to the disk and y. s. the vessels are extremely abundant and very tortuous, the interspaces being small and irregular; but toward and in front of the equator the veins take a nearly straight course, converging toward the *venæ vorticosæ*, and the islands are larger and elongated. The veins are much more numerous and larger than the arteries, Fig. 80, but we cannot often distinguish between them in life. The vessels of the choroid, unlike those of the retina, present no

light streak along the centre. The pigment epithelium and the capillary layer tone down the above contrasts, and so in old age, when the epithelial pigment is bleached, or if the capillary layer be atrophied after superficial choroiditis, Fig. 81, *a* and *b*, the above distinctions become very marked.

A vertical section of naturally injected human choroid is shown in Fig. 79; the uppermost dark line (1) is the pigment epithelium; next are seen the capillary vessels (2), cut across; then the more deeply-seated large vessels (3), and the deep layer of stellate pigment-cells of the choroid proper (4). Fig. 80 is from an artificially injected human choroid seen from the inner surface. The shaded

FIG. 79.



Human choroid, vertical section. Naturally injected. × 20.

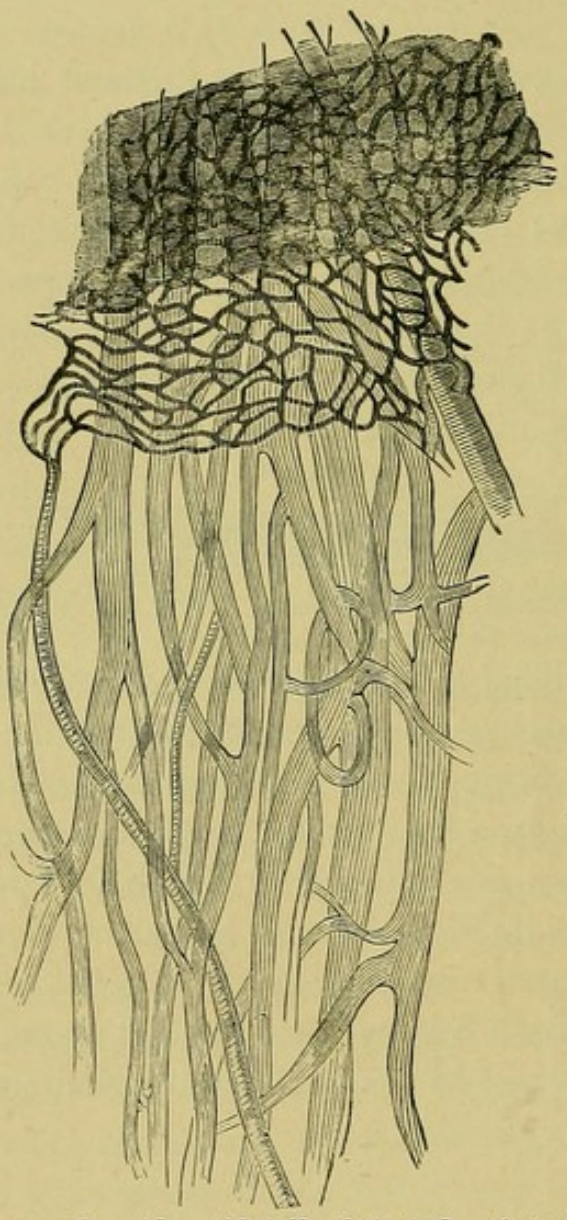
portion is intended to represent the general effect produced by all the vessels and the pigment epithelium. The lowest part shows the large vessels with their elongated interspaces, as may be seen in a case where the pigment epithelium and chorio-capillaris are atrophied, Fig. 81, *b;* in a dark eye the interspaces in Fig. 80 would be darker than the vessels. The middle part shows the capillaries without the pigment epithelium. Both figures are magnified about four times as much as the image in the indirect ophthalmoscopic examination.

OPHTHALMOSCOPIC SIGNS OF DISEASE OF THE CHOROID.

The changes usually met with are indicative of *atrophy.* This may be partial or complete; primary, or following inflammation or hemorrhage; in circumscribed spots and patches, or in large and less abruptly bounded areas.

Secondary changes are often present in the corresponding parts of the retina. The chief signs of atrophy of the choroid are: (1) the substitution of a paler color, varying

FIG. 80.

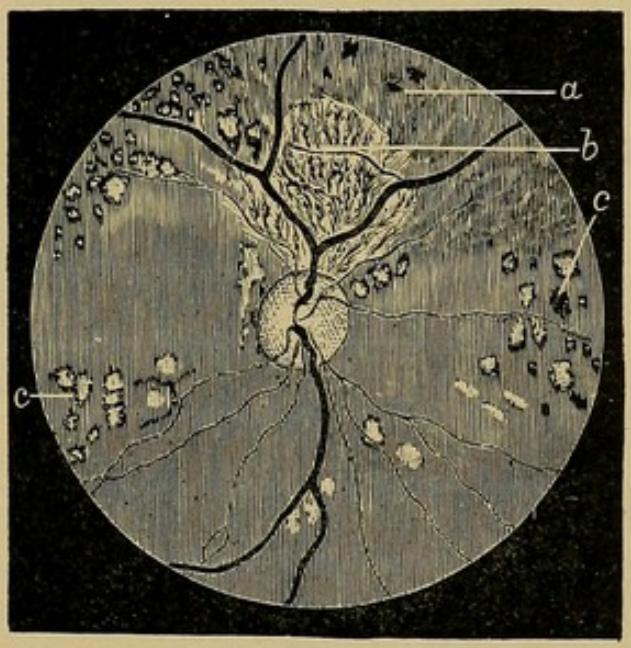


Vessels of human choroid artificially injected. Arteries cross-shaded. Capillaries too dark and rather too small. The uppermost shaded part is meant to represent the effect of the pigment epithelium. × 20.

from pale red to yellowish-white, for the full red of health, the subjacent white sclerotic being more or less visible where the atrophic changes have occurred; (2) black pig-

ment in spots, patches, or rings, and in varying quantity, upon or around the pale patches. These pigmentations result, first, from disturbance and heaping together of the normal pigment; second, from increase in its quantity; third, from blood-coloring matter left after extravasations. Patches of primary atrophy—*e. g.*, in myopia—are never much pigmented unless bleeding has taken place. The amount of pigmentation in atrophy following choroiditis is closely related to that of the healthy choroid—*i. e.*, to the complexion of the person.

FIG. 81.



Atrophy after syphilitic choroiditis, showing various degrees of wasting (HUTCHINSON). *a*. Atrophy of pigment epithelium. *b*. Atrophy of epithelium and chorio-capillaris; the large vessels exposed. *c*. Spots of complete atrophy, many with pigment accumulation.

Pigment at the fundus may lie in the retina as well as in or on the choroid, and this is true whatever may have been its origin, for in choroiditis with secondary retinitis the choroidal pigment often passes forward into the retina. When a spot of pigment is distinctly seen to cover a retinal vessel that spot must be not only in, but very near

the anterior (inner) surface of, the retina; and when the pigment has a linear, mossy or lace-like pattern, Fig. 91, it is always in the retina; these are the only conclusive tests of its position.

It is important, and usually easy, to distinguish between partial and complete atrophy of the choroid. In *superficial atrophy*, affecting the pigment epithelium and capillary layer, the large vessels are peculiarly distinct. Fig. 81, *a* and *b*. Such "capillary" or "epithelial" choriditis often covers a large surface, the boundaries of which are sometimes well-defined, sinuous and map-like, but are as often ill-marked; in the latter case we must carefully compare different parts of the fundus, and also make allowance for the patient's age and complexion. Complete atrophy is shown by the presence of patches of white or yellowish-white color of all possible variations in size, with sharply-cut, circular or undulating borders, and with or without pigment accumulations. Fig. 81, *c*. The retinal vessels pass unobscurbed over patches of atrophied choroid, proving that the appearance is caused by some change deeper than the surface of the retina.

If the patient comes with *recent choroiditis* we also often see patches of palish color, but they are less sharply bounded, and frequently of a grayer or whiter (less yellow) color than patches of atrophy; moreover the edge of such a patch is softened, the texture of the choroid being dimly visible there, because only partly veiled by exudation. If the overlying retina be unaffected its vessels are clearly seen over the diseased part, but if the retina itself is hazy or opaque the exact seat of the exudation often cannot be at once decided; and this difficulty is often increased by the hazy state of the vitreous.

Syphilitic choroiditis begins in, and is often confined to, the inner (capillary) layer of the choroid, Fig. 82, and hence it often affects the retina. In miliary tuberculosis

of the choroid the overlying retina is clear, and the growth is, for the most part, deeply seated. Fig. 83. After very severe choroiditis, or extensive hemorrhage, absorption is often incomplete; we find then, in addition to atrophy, gray or white patches, or lines, which, in pattern and

FIG. 82.



Minute exudations into inner layer of choroid in syphilitic choroiditis. Pigment epithelium adherent over the exudations, but elsewhere has been washed off. *Ch.* Choroid. *Scl.* Sclerotic. × 20.

appearance, remind us of keloid scars in the skin, or of patches and lines of old thickening on serous membranes.

Very characteristic changes are seen after *rupture of the choroid* from sudden stretching caused by blows on the front of the eye. These ruptures, always situated in the central region, occur in the form of long tapering lines of atrophy, usually curved toward the disk, and sometimes branched,

FIG. 83.



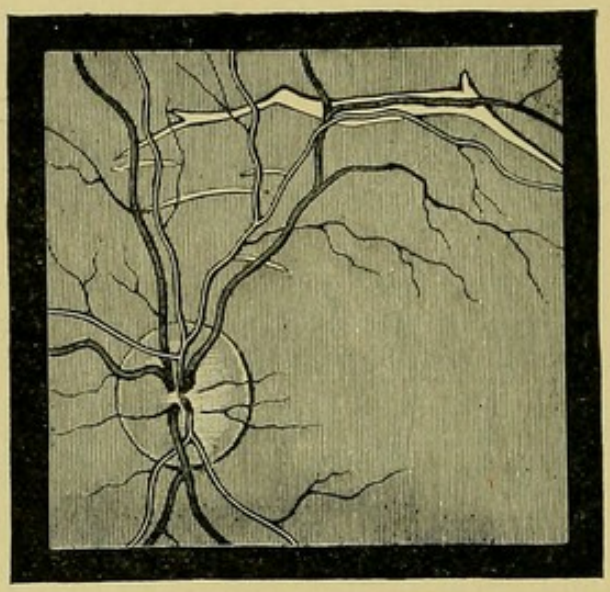
Section of miliary tubercle. Inner layers of choroid comparatively unaffected. The lighter shading, surrounding an artery in the deepest part of the tubercle, represents the oldest part, which is caseating; an artery is seen cut across in this part of the tubercle. × 20.

Fig. 84; their borders are often pigmented. If seen soon after the blow, the rent is more or less hidden by blood, and the retina over it is hazy.

The pathological condition known as "colloid disease" of the choroid consists in the growth of very small hyaline

nodules, soft at first, afterward becoming hard like glass, from the thin *lamina elastica* which lies between the pigment epithelium and chorio-capillaris. It is common in

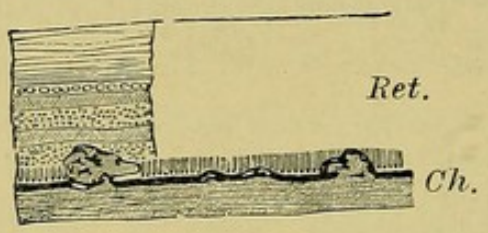
FIG. 84.



Rupture of choroid. (WECKER)

eyes excised for old inflammatory mischief, and in partial atrophy after choroiditis. Fig. 85. But little is known of its ophthalmoscopic equivalent, or its clinical characters.

FIG. 85.



Partial atrophy after syphilitic choroiditis. Minute growths from inner surface of choroid, showing how they disturb the outer layers of the retina. × 60.

Probably it may result from various forms of choroiditis, and may also be a natural senile change.

Hemorrhage from the choroidal vessels is not so often

recognized as from those of the retina, but may be seen sometimes, especially in old people and in highly myopic eyes. The patches are more rounded than retinal hemorrhages, and we can sometimes recognize the striation of the overlying retina. Occasionally they are of immense size. Patches of atrophy may follow.

Clinical Forms of Choroidal Disease.

1. Numerous discrete patches of choroidal atrophy (sometimes complete, as if a round bit had been punched out, in others incomplete, though equally round and well defined) are scattered in different parts of the fundus, but are most abundant toward the periphery; or, if scanty, are found only in the latter situation. They are more or less pigmented, unless the patient's complexion is extremely fair. Fig. 81, *c*.

2. The disease has the same distribution, but the patches are confluent; or large areas of incomplete atrophy, passing by not very well-defined boundaries into the healthy choroid around, are interspersed with a certain number of separate patches; or without separate patches there may be a widely spread superficial atrophy with pigmentation. Fig. 81, *a* and *b*.

These two types of *choroiditis disseminata* run into one another, different names being used by authors to indicate topographical varieties. Generally both eyes are affected, though unequally; but in some cases one eye escapes. The retina and disk often show signs of past or present inflammation.

Syphilis is by far the most frequent cause of symmetrical disseminated choroiditis. The choroiditis begins from one to three years after the primary disease, whether this be acquired or inherited; occasionally at a later period.

The discrete variety, Fig. 81, *c*, where the patches, though

usually involving the whole thickness of the choroid, are not connected by areas of superficial change, is the least serious form, unless the patches are very abundant. A moderate number of such patches, confined to the periphery, cause no appreciable damage to sight. The more superficial and widely-spread varieties, in which the retina and disk are inflamed from the first, are far more serious. The capillary layer of the choroid seldom again becomes healthy, and with its atrophy, even if the deeper vessels be not much changed, the retina suffers, passing into slowly progressing atrophy. The retina often becomes pigmented, Fig. 91, its bloodvessels extremely narrowed, bordered by white lines or sheathed in pigment, and the disk passes into a peculiar hazy-yellowish atrophy, "waxy disk" (Hutchinson); "choroiditic atrophy" (Gowers). The appearances may closely imitate those in true retinitis pigmentosa, and the patient, as in that disease, often suffers from marked night-blindness. Such patients continue to get slowly worse for many years, and may become nearly blind.

Syphilitic choroiditis generally gives rise, at an early date, to opacities in the vitreous; these either form large, easily seen, slowly floating, ill-defined clouds, or are so minute and numerous as to cause a diffuse and somewhat dense haziness, "dust-like opacities," (Förster). Chapter XVI. Some of the larger ones may be permanent. In the advanced stages, as in true retinitis pigmentosa, posterior polar cataract is sometimes developed.

There are no constant differences between choroiditis in acquired and in inherited syphilis; in many cases it would be impossible to guess, from the ophthalmoscopic changes, with which form of the disease we had to do. But there is, on the whole, a greater tendency toward pigmentation in the choroiditis of hereditary than in that of acquired syphilis, and this applies both to the choroidal patches and to the subsequent retinal pigmentation.

In the treatment of syphilitic choroiditis we rely almost entirely on the constitutional remedies for syphilis—mercury and iodide of potassium. In cases which are treated early, sight is much benefited, and the visible exudations quickly melt away under mercury; but I believe that even in these complete restitution seldom takes place, the nutrition and arrangement of the pigment epithelium and bacillary layer of the retina being quickly and permanently damaged by exudations into or upon the chorio-capillaris, as in Fig. 82. In the latter periods, when the choroid is thinned by atrophy, or its inner surface roughened by little outgrowths, Fig. 83, or when adhesions and cicatricial contractions have occurred between it and the retina, nothing can be done. A long mercurial course should, however, always be tried if the sight be still failing, even if the changes all look old; for in some cases, even of very long standing, fresh failure takes place from time to time, and mercury has a very marked influence. In acute cases rest of the eyes in a darkened room, and the employment of the artificial leech or of dry cupping at intervals of a few days, for some weeks, are useful. But it is often difficult to ensure such functional rest, for the patients seldom have pain or other discomfort.

Disseminated choroiditis sometimes occurs without ascertainable evidence of syphilis, chiefly about the age of puberty. Such cases often differ in some of their ophthalmoscopic details from ordinary syphilitic cases, especially in the immunity of the retina and disk; and also in the absence of tendency to recur. It is but seldom that any definite cause, such as exposure to bright light, can be plausibly assigned.

In choroiditis from any cause iritis may occur.

3. The choroidal disease is limited to the central region. There are many varieties of such localized change.

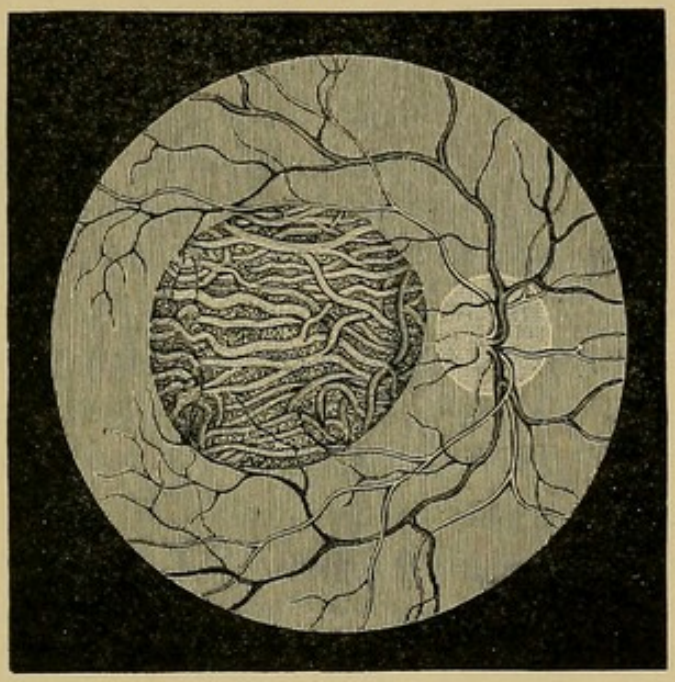
In *myopia* the elongation which occurs at the posterior

pole of the eye very often causes atrophy of the choroidal contiguous to the disk, and usually only on the side next the yellow spot (see Myopia). The term *posterior staphyloma* is applied to this form of disease when the eye is myopic, because the atrophy is a sign of posterior bulging of the sclerotic. The term *sclerotico-choroiditis posterior* is often used, though we but seldom see evidence of exudative changes or hemorrhagic effusions at the fundus in myopia. A similar crescent, but seldom of great width, is very commonly seen bounding the lower margin of the disk in astigmatic eyes; its widest part nearly always corresponds with the direction of the meridian of greatest curvature of the cornea. Chapter XX. A narrow and less conspicuous crescent or zone of atrophy around the disk is seen in some other states, notably in old persons, and in glaucoma. Separate round patches of complete atrophy, "punched-out patches," at the central region may occur in myopia with the above-mentioned staphyloma, and must not then be ascribed to syphilitic choroiditis; in other cases of myopia ill-defined partial atrophy is seen about the y. s., sometimes with spilts or lines running horizontally toward the disk.

Central senile choroiditis. Several varieties of disease confined to the region of the y. s. and disks are seen, and chiefly in old persons. One of these, known as central senile areolar choroiditis, is characterized by a white patch, often very large, occupying the whole central region of the fundus; the particularly striking and rather rare form shown in Fig. 86 may be a late stage of the former. In others a larger but less defined area is affected; some of these appearances undoubtedly result from large choroidal or retinal extravasation. In these areated forms the large deep vessels are often much narrowed, or even converted into white lines devoid of blood-color, by thickening of their coats. In another form, Fig. 87, the central region is occupied by a number of small white or yellowish-white dots,

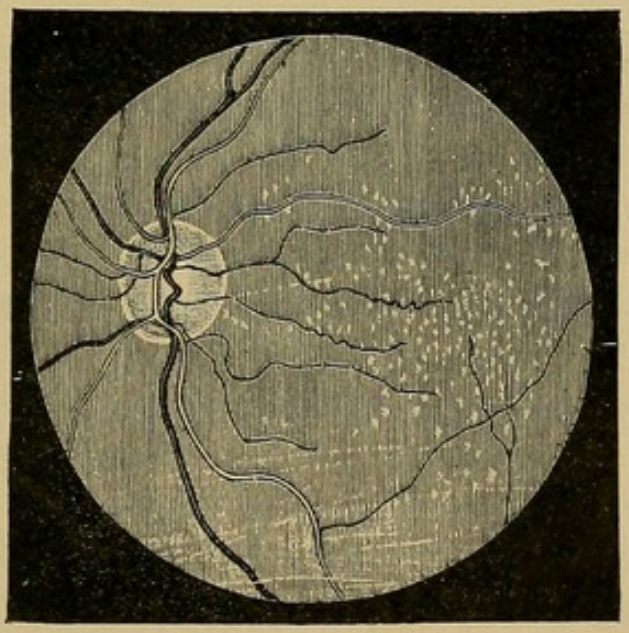
sometimes visible only in the erect image. This condition is very peculiar, and appears to be almost stationary; the

FIG. 86.



Central choroiditis. (WECKER and JAEGER.)

FIG. 87.



Central guttate senile choroiditis.

disks are sometimes decidedly pale; when very abundant the spots coalesce, and some pigmentation is found. The pathological anatomy and general relations of this disease are incompletely known, but the white dots are probably due to a hyaline degeneration of the pigment epithelium of the retina; it was first described by Hutchinson and Tay, and is tolerably common. It is symmetrical, and the changes may sometimes be mistaken for a slight albuminuric retinitis. No treatment seems to have any influence. Every case of immature cataract should, when possible, be examined for central choroidal changes.

4. **Suppurative choroiditis and iridochoroiditis.** In this affection an exudation into the vitreous is produced, which appears as a yellow mass in the fundus of the eye. The inflammation spreads to the ciliary body and iris, and the whole globe becomes congested; panophthalmitis may set in, or the eye may undergo softening and shrink. This is due to (1) infection by pyogenic organisms from penetrating wounds or perforating ulcers; (2) infection from within by septic embolism as in pyæmia (metastatic choroiditis), or by extension of inflammation from behind as in thrombosis of the orbital veins, and in meningitis. The latter occurs mostly in children, and is sometimes known as *pseudo-glioma* from its resemblance to glioma of the retina. In these cases iritic adhesions are usually present, T. is —, the eye somewhat shrunken, the anterior chamber deep at its periphery, while absent or shallow at the centre. There is often the history of some illness with a definite inflammation of the eye before the change is noticed in the pupil. The differential diagnosis from glioma is occasionally very difficult, and in case of doubt it is better to excise the eye (see Glioma, Chapter XVIII.)

5. **Anomalous forms of choroidal disease.** Single large patches of atrophy, with pigmentation, not located in any particular part, are occasionally met with. Probably some

of these have followed the absorption of tubercular growths in the choroid, while others are the result of large spontaneous hemorrhages. A blow by a blunt object on the sclerotic causing local bleeding, or inflammation and subsequent atrophy, may account for such a patch at the anterior part of the fundus. Single large patches of exudation are also met with, and are perhaps tubercular.

Choroidal disease in disseminated patches seems sometimes to depend upon numerous scattered hemorrhages into the choroid, which may occur at different dates, and may lead to patches of partial atrophy with pigmentation. The local cause of such hemorrhages is obscure; the disease may occur in one eye or both, and in young adults of either sex. It may perhaps be called hemorrhagic choroiditis (compare Chapter XVI.) Although the changes produced are very gross, some of these patients regain almost perfect sight—a fact perhaps pointing to the deep layers of the choroid as the seat of disease. It is possible that over-use of the eyes, or exposure to great heat or glare, sometimes causes choroiditis.

Single spots of choroidal atrophy, especially toward the periphery, should, no less than abundant changes, always excite grave suspicion of former syphilis, and often furnish valuable corroborative evidence of that disease. The periphery cannot be fully examined unless the pupil be widely dilated. A few small, scattered spots of black pigment on the choroid, or in the retina, without evidence of atrophy of the choroid, often indicate former hemorrhages. Such spots are seen after recovery from albuminuric retinitis with hemorrhages, after blows on the eye, and sometimes without any relevant history.

Congestion of the choroid is not commonly recognizable by the ophthalmoscope. That active congestion does occur is certain, and it would seem that myopic eyes are especially liable to it, particularly when over-used or exposed

to bright light and great heat. Serious hemorrhage may undoubtedly be excited under such circumstances. In conditions of extreme anæmia the whole choroid becomes unmistakably pale.

Coloboma of the choroid, congenital deficiency of the lower part, is shown ophthalmoscopically by a large surface of exposed sclerotic, often embracing the disk, which is then much altered in form, and may be hardly recognizable, and extending downward to the periphery, where it often narrows to a mere line or chink. The surface of the sclerotic, as judged by the course of the retinal vessels, is often very irregular, from bulging of its floor backward. The coloboma is occasionally limited to the part around the nerve, or may form a separate patch. Coloboma of the choroid is often seen without coloboma of the iris, and when both exist a bridge of choroidal tissue generally separates them in the region of the ciliary body. Cases of so-called coloboma of the choroid at the yellow spot are probably examples of severe fœtal or infantile inflammation of that part.

Albinism is accompanied by congenital absence of pigment in the cells of the epithelium and stroma of the whole uveal tract, choroid, ciliary processes, and iris. The pupil looks pink, because the fundus is lighted, to a great extent, indirectly through the sclerotic. Sight is always defective, and the eyes photophobic and usually oscillating. Many almost albinotic children become moderately pigmented as they grow up.

PLATE I.

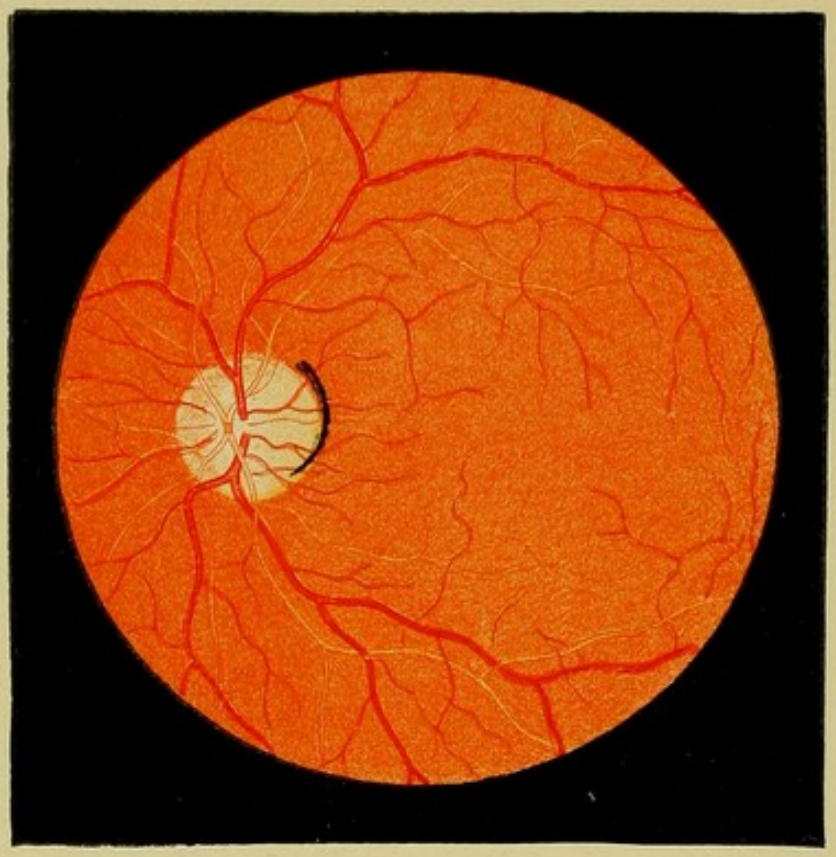


Fig. 1.—Normal Eye-ground (average tint).

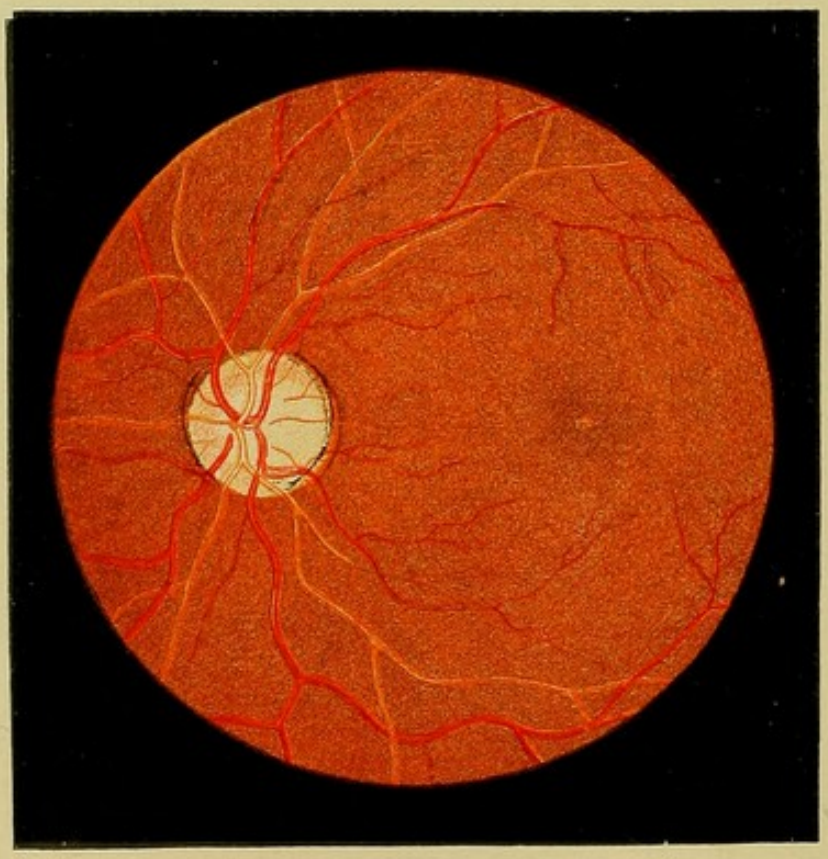


Fig. 2.—Normal Eye-ground (brunette).

CHAPTER XIII.

DISEASES OF THE RETINA.

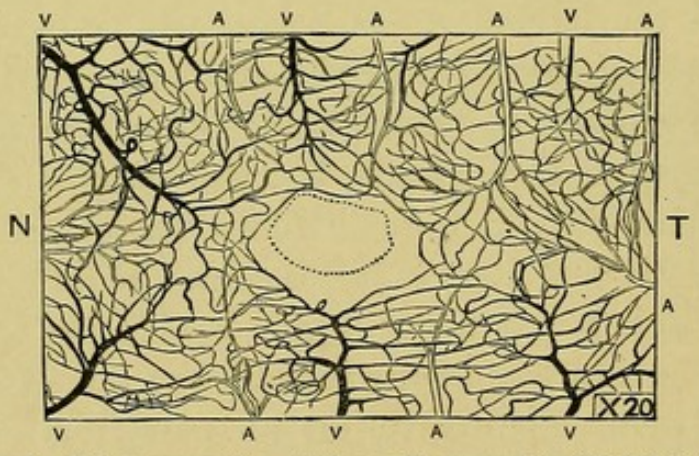
Of the many morbid changes to which the retina is subject, some begin and end in this membrane, such as albuminuric retinitis and many forms of retinal hemorrhage; in others the retina takes part in changes which begin in the optic nerve (neuro-retinitis), or in the choroid (choroido-retinitis); very serious lesions also occur from embolism or thrombosis of the central retinal vessels. The retina may be separated ("detached") from the choroid by serous fluid or blood. The retina may also be the seat of malignant growth (glioma), and probably of tubercular inflammation.

In health the human retina is so nearly transparent as to be almost invisible by the ophthalmoscope during life, or to the naked eye if examined immediately after excision. We see the retinal bloodvessels, but the retina itself, as a rule, we do not see. The main bloodvessels are derived from the *arteria* and *vena centralis*, which enter the outer side of the optic nerve, about 6 mm. behind the eye; the veins and arteries are generally in pairs, the veins not being more numerous than the arteries; all pass from or to the optic disk. Fig. 37. At the disk anastomoses, chiefly capillary, are formed between the vessels of the retina and those of the choroid and sclerotic. As no other anastomoses are formed by the vessels of the retina, the retinal circulation beyond the disk is terminal; and, further, as the vessels branch dichotomously, and the branches anastomose only by means of their capillaries, the circulation of each considerable branch is terminal also. The capillaries, which are not visible by the ophthalmoscope, are

narrower than those of the choroid, and their meshes become much wider toward the anterior and less important parts of the retina.

At the y. s., Fig. 88, the only part used for accurate sight, the capillaries are very abundant, compare Fig. 79; but at the very centre of this region, *fovea centralis*, where all the layers except the cones and outer granules are excessively thin, there are no vessels, the capillaries forming fine, close loops just around it. The nerve-fibres in this part of the retina are finer than in other parts; they seem also to be much more abundant, for Bunge has found that in a case of central scotoma, where only a very small part ($\frac{1}{40}$) of the F. was lost, quite a large tract of fibres ($\frac{1}{4}$ of the whole) was atrophied in the optic nerve. The *fovea centralis* corresponds to an area at the centre of F., measuring only $1\frac{1}{2}°$ in diameter; the part recognized as the *macula lutea* has an area, on the F., of about 7° (Bunge).

FIG. 88.



Bloodvessels of human retina at the yellow spot (artificial injection). The central gap corresponds to the fovea centralis. A. Arteries. V. Veins. N. Nasal side (toward disk). T. Temporal side. The meshes are many times wider at the periphery of the retina.

In children, especially those of dark complexion, a peculiar white, shifting reflection, or shimmer, is often seen at the y. s. region, and along the course of the principal vessels. It changes with every movement of the mirror, and reminds one of the shifting reflection from "watered" and "shot" silk. Around the y. s. it takes the form of a

ring or zone, and is known as the "halo round the macula." When the choroid is highly pigmented, even if this shifting reflection be absent, the retina is visible as a faint haze over the choroid like the "bloom" on a plum. Under the high magnifying power of the erect image the nerve-fibre layer is often visible near the disk as a faintly-marked radiating striation. The sheaths of the large central vessels at their emergence from the physiological pit show many variations in thickness and opacity.

In rare cases the medullary sheath of the optic nerve-fibres, which should cease at the lamina cribrosa, is continued through the disk into the retina, and causes the ophthalmoscopic appearance known as "opaque nerve-fibres." This congenital peculiarity may affect the nerve-fibres of the whole circumference of the disk, or only a patch or tuft of the fibres; it may only just overlap the edge of the disk, or may extend far into the retina; and islands of similar opacity are sometimes seen in the retina quite separated from the disk. It is to be particularly noted that the central part, physiological pit, of the disk is not affected, because it contains no nerve-fibres. The affected patch is pure white, and quite opaque; its margin thins out gradually, and is striated in fine lines, which radiate from the disk like carded cotton-wool; the retinal vessels may be buried in the opacity, or run unobscured on its surface, and are of normal size. The deep layers of the affected parts of the retina being obscurbed by the opacity, an enlargement of the normal "blind spot" is the result. One eye, or both, may be affected. There is seldom any difficulty in distinguishing this condition from opacity due to neuro-retinitis.

Ophthalmoscopic Signs of Retinal Disease.

Congestion. No amount of capillary congestion, whether passive or active, alters the appearance of the retina; and

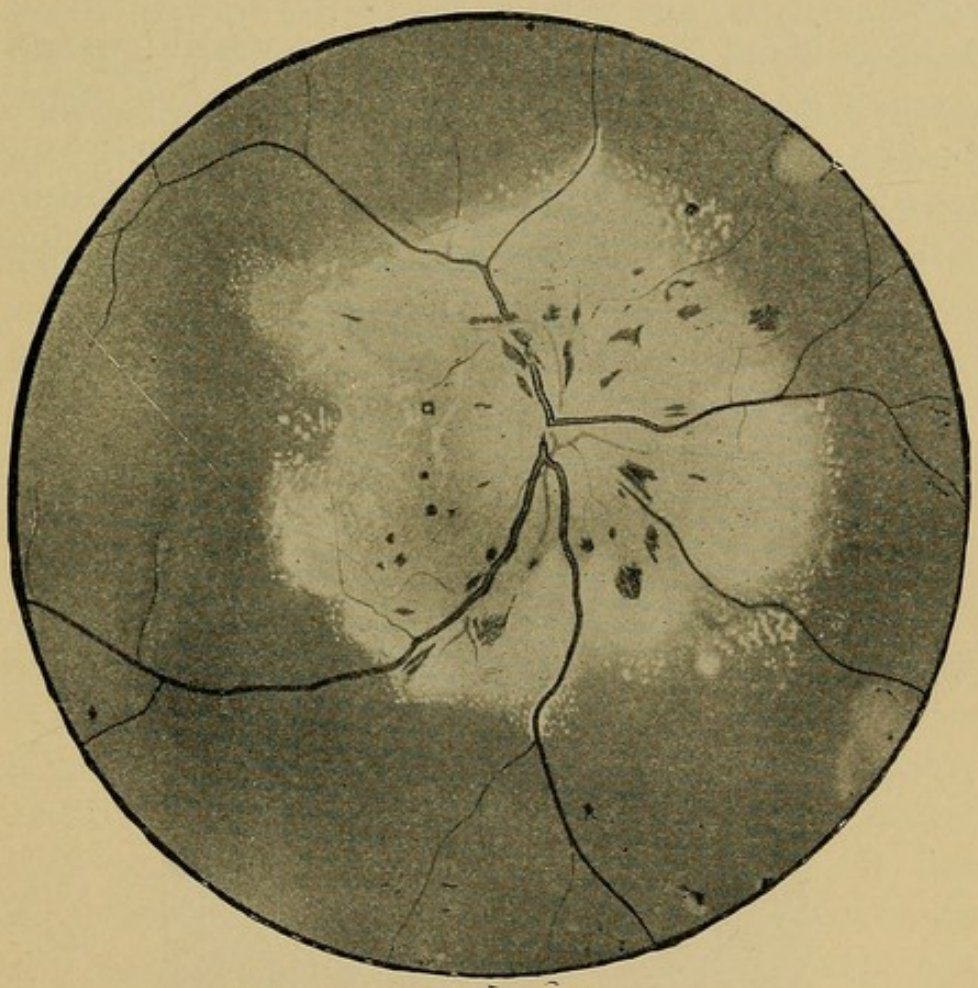
as to the large vessels, it is better to speak of the arteries as unusually large or tortuous, or of the veins as turgid or tortuous, than to use the general term congestion. Capillary congestion of the optic disk may undoubtedly be recognized; but even here caution is needed, and much allowance must be made for differences of contrast depending on variations in the tint of the choroid, for the patient's health and age, and for the brightness of the light used, or, what is the same thing, for the size of the pupil. Caution is also needed against drawing hasty inferences from the slight haziness of the outline of the disk, which may often be seen in cases of hypermetropia, and which is certainly not always morbid.

The only ophthalmoscopic proof of true *retinitis* is loss of transparency of the retina, and two chief types are soon recognized according as the opacity is diffused, or consists chiefly of abrupt spots and patches. Hemorrhages are present in many cases of retinitis; but they may also occur without either inflammation or œdema. The state of the disk varies much, but it seldom escapes entirely in a case of extensive or prolonged retinitis. In a large majority of cases of recent retinitis the visible changes are limited to the central region, where the retina is thickest and most vascular.

1. The lessened transparency which accompanies *diffuse retinitis* simply dulls the red choroidal reflex, and the term "smoky" is fairly descriptive of it. The same effect is given by slight haziness of any of the anterior media, but a mistake is excusable only when there is diffused mistiness of the vitreous from opacities which are too small to be easily distinguished (Chapter XVI.), and the difficulty is then increased because this very condition of the vitreous often co-exists with retinitis. A comparison of the erect and inverted images is often useful; for if the diffused haze noticed by indirect examination be caused by retinitis, the

direct examination will often resolve what seemed an uniform haze into a well-marked spotting or streaking. When the change is pronounced enough to cause a decidedly white haze of the retina there is no longer any doubt. The retinal arteries and veins are sometimes enlarged and tortuous in retinitis, and in severe cases they are generally obscured in some part of their course. These forms of uniformly diffused retinitis are usually caused either by syphilis, embolism, or thrombosis.

FIG. 89.



Albuminuric retinitis. (LIEBREICH.)

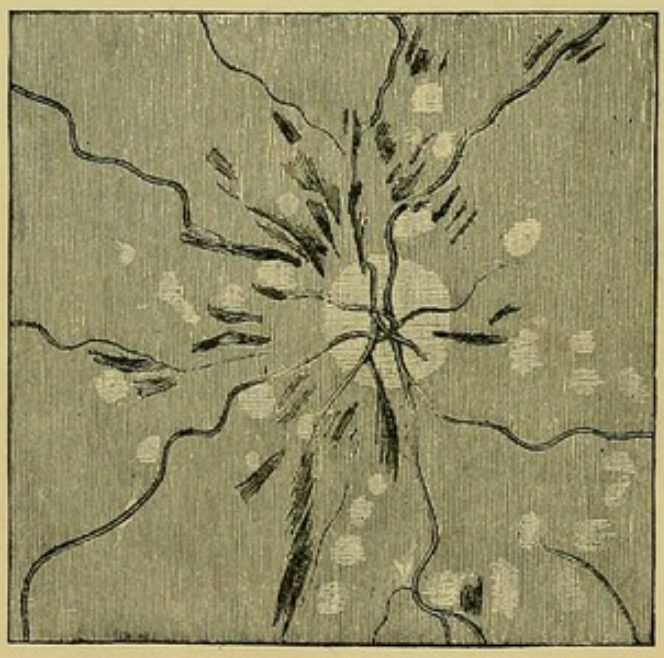
2. Near the y. s. a number of small, intensely white, rounded spots are seen, Fig. 89, either quite discrete or partly confluent. When very abundant and confluent

partly confluent. When very abundant and confluent they form large, abruptly outlined patches, with irregular borders, some parts of these patches being striated, others stippled.

3. A number of separate patches are scattered about the central region, but without special reference to the y. s. They are of irregular shape, white or pale buff, and sometimes striated, Fig. 90; they are easily distinguished from patches of choroidal atrophy by their color, the comparative softness of their outlines, and the absence of pigmentation.

In types 2 and 3 some hemorrhages are usually present; the retina generally may be clear, but more often there is diffused haze and evidence of swelling. The hemorrhages may be so numerous and large as to form the chief feature, and then the retinal veins will be very tortuous and dilated.

FIG. 90.



Recent severe retinitis in renal disease. (GOWERS.)

Forms 2 and 3, which nearly always affect both eyes, are generally associated with renal disease, but in rare cases

similar changes are caused by cerebral disease and other conditions.

4. Rarely a single large patch or area of white opacity is seen with softened, ill-defined edges, any retinal vessels that may cross it being obscured. Such a patch of retinitis is usually caused either by subjacent choroiditis or by local phlebitis or thrombosis.

Hemorrhage into (or beneath) the retina is known by its color, which is darker than that of an ordinary choroid, but redder and lighter than that of a very dark choroid. Blood may be effused into any of the retinal layers, and the shape of the blood patches is mainly determined by their position. When effused into the nerve-fibre layer, or confined by the sheath of a large vessel, the extravasation takes a linear or streaked form and structure, following the direction of the nerve-fibres; extravasations in the deeper layers are rounded. Very large hemorrhages, many times as large as the disk, sometimes occur near the yellow spot, and probably all the layers then become infiltrated, while sometimes the blood ruptures the anterior limiting membrane of the retina and passes into the vitreous.

Retinal hemorrhages may be large or small, single or multiple; limited to the central region or scattered in all parts; linear, streaky or flame-shaped, punctate or blotchy; they may lie alongside large vessels, or have no apparent relation to them. The hemorrhage may, as already mentioned, be the primary change, or may only form part of a retinitis or papillo-retinitis. A hemorrhage which is mottled, and of dark, dull color, is generally old. The rate of absorption varies very much; hemorrhage after a blow is very quickly absorbed, while effusions caused by the rupture of diseased vessels in old people, or accompanying retinitis from constitutional causes, often last for months, and leave permanent traces.

Pigmentation of the retina has been referred to in con-

nection with choroiditis. Whenever pigment in the fundus forms long, sharply-defined lines, or is arranged in a mossy, lace-like or reticulated pattern, we may safely infer that it is situated in the retina, and generally that it lies along the sheaths of the retinal vessels. Compare Fig. 91 with Fig. 78. Pigment in or on the choroid never takes such a pattern, being usually in blotches or rings. The two types, however, are often mingled in cases of choroiditis with secondary affection of the retina; indeed, whenever we decide that the retina is pigmented, the choroid must be carefully examined for evidences of former choroiditis.

FIG. 91.



Study of pigment in the retina in a specimen of secondary retinitis pigmentosa, seen from the inner (vitreous) surface.

Spots of pigment may be left after the absorption of retinal hemorrhages. Such spots can generally be distinguished from those following choroiditis by their more uniform appearance and by the absence of signs of choroidal atrophy.

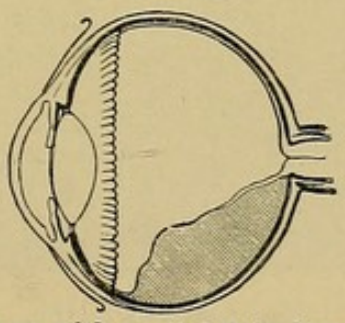
Atrophy of the retina, of which pigmentation of the retina, when present, is always a sign, has for its most constant indication a marked shrinking of the retinal bloodvessels, with thickening of their coats. When the atrophy follows a retinitis or choroido-retinitis (retinitis pigmentosa, syphilitic choroido-retinitis, etc.), all the layers are involved, and the outer layers, those nearest the choroid, earlier than the inner; but when it is secondary to disease of the optic nerve, optic neuritis, progressive atrophy, and glaucoma, only the layers of nerve-fibres and ganglion-cells are atrophied, the outer layers being found perfect even after many years. A retina atrophied after

retinitis often does not regain perfect transparency, and if there have been choroiditis the retina remains especially hazy in the parts where this has been most severe.

The disk after severe retinitis or choroido-retinitis always passes into atrophy, often of peculiar appearance, being pale, hazy, homogeneous-looking, and with a yellowish or brownish tint.

Detachment (separation) of the retina. As there is no continuity of structure between the choroid and retina, the two may be easily separated by effusion of blood or serous fluid, the result either of injury or disease, by morbid growths, and by the traction of fibrous cords in the vitreous. Such fibrous bands and strings develop in the vitreous in some cases of iridocyclitis, and perhaps in myopic eyes without signs of inflammation. Occasionally rents may be seen in the separated retina. It has been suggested that such rents occurring while the retina was still *in situ* might initiate the detachment by allowing the intrusion of vitreous between the retina and choroid; and

FIG. 92.



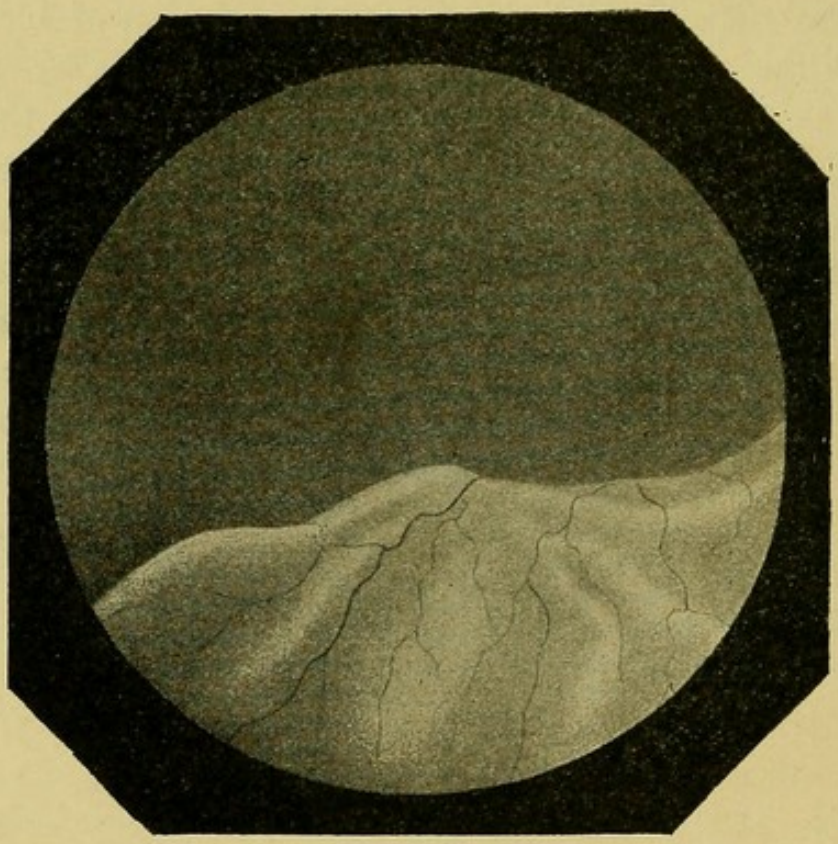
Section of eye with partial detachment of retina.

this explanation may possibly hold good in very myopic eyes. The retina is separated at the expense of the vitreous, which is proportionately absorbed, but always remains attached at the disk and ora serrata, unless as the result of wound or great violence. The depth, area, and situation of the detachment are subject to much variety. Fig. 92 shows a diagrammatic section of an eye in which the lower

part of the retina is separated. The pigment epithelium always remains on the choroid.

The separated portion is usually far within the focal length of the eye; its erect image is, therefore, very easily visible by the direct method, when it appears as a gray or whitish reflection in some part of the field, the remainder being of the natural red color; the detached part is gray

FIG. 93.



Detachment of retina.

or whitish, because the retina has become opaque. With care we can accurately focus the surface of the gray reflection, observe that it is folded, and see one or more retinal vessels meandering upon it in a tortuous course; they appear small and of dark color, and have lost their central light streak. If the separation be deep, the outline of its more prominent folds, Fig. 93, can be seen standing out sharply against the red background, and in some cases the

folds flap about when the eye is quickly moved. In extreme cases we can see the detached part by focal light. When the detachment is recent, especially if shallow, the choroidal red is still seen through it; the diagnosis then rests on the observation of whether the vessels in any part are darker, smaller, and more tortuous than elsewhere, and upon ophthalmoscopic estimation of the refraction of the retinal vessels at different parts of the fundus, for the detached part will be much more hypermetropic than the rest. In very high myopia a shallow detachment may still lie behind the principal focus, and therefore not yield an erect image without a suitable concave lens; in such a case, and in others where minute rucks or folds of detachment are present, examination by the direct method leads to a right diagnosis; as the image of the detached portion is not in focus at the same moment as its surrounding parts, *parallactic movement*[1] is obtained, and the vessels are tortuous. Deep and extensive detachment is often associated with opacities in the vitreous or lens, or with iritic adhesions; and any of these conditions interfere with the conclusive application of the above tests. In some cases of detachment large patches and streaks of choroidal disease are to be found. The treatment of detachment of the retina is very unsatisfactory, improvement if obtained being seldom permanent, even when treatment is undertaken soon after the detachment has occurred. Puncture of the sclerotic over the detachment is occasionally followed by marked improvement, and the result is said to be better if the sclerotic be laid bare by dissecting up the conjunctiva before the puncture, and if the puncture be rather broad, about 2 to 4 mm.; the subretinal fluid rapidly drains away. The conjunctival wound should be

[1] On closing one eye and viewing two objects, one beyond the other, but in the same line, one object seems to move over the other when the head is moved from side to side.

sutured. Profuse sweating and salivation, induced by pilocarpine (F. 41), have been recommended in recent cases. Mere rest in bed for some days in a subdued light, with the eyes tied up, is often followed for a time by decided improvement of sight. The best results seem to have been obtained by this means, combined with scleral puncture, in recent cases.

Clinical Forms of Retinal Disease.

The symptoms of retinal disease relate only to the failure of sight which they cause, and this may be either general, or confined to a part of the field, according to the nature of the case. Neither photophobia nor pain occurs in uncomplicated retinitis.

Syphilitic retinitis is generally associated with, and secondary to, choroiditis, but the retinitis may be primary. The vitreous in this disease, as in syphilitic choroiditis, is often hazy, and the opacities are sometimes seated deeply, just in front of the retina. The changes are those of diffuse retinitis, with slight "smoky" haze, often confined to the region of the yellow spot or disk; but in bad cases the haze passes into a whiter mistiness, and extends over a much larger region; sometimes long, branching streaks or bands of dense opacity are met with, and hemorrhages may occur. The disk is always hazy, and at first too red, while the retinal vessels, both arteries and veins, are somewhat turgid and tortuous; rarely the disk becomes opaque and swollen. At a late period, in unfavorable cases, the vessels shrink slowly, almost to threads, the retina often becomes pigmented at the periphery, and the pigmented epithelium disappears.

Syphilitic retinitis is one of the secondary symptoms, seldom setting in earlier than six or later than eighteen months after the primary disease. It occurs in congenital as well as acquired syphilis. It generally attacks both

eyes, though often with an interval. Its onset is often rapid, as judged by its chief symptom, failure of sight, and it may be stated that, as a rule, the degree of amblyopia is much higher than would be expected from the ophthalmoscopic changes. Night-blindness is often a pronounced symptom. Its course is chronic, seldom lasting less than several months, and it shows a remarkable tendency, for many months, to repeated and rapid exacerbations after temporary recoveries, but with a tendency to get worse rather than permanently better. Among the early symptoms are often a "flickering" and micropsia; these, with the history of variations lasting for a few days and of marked night-blindness, often lead to a correct surmise before ophthalmoscopic examination. There is, however, nothing pathognomonic in any of the symptoms. An annular defect in the visual field ("ring scotoma") may often be found if sought; in the late stages the field is contracted.

Mercury produces most marked benefit, and when used early it permanently cures a large proportion of the cases; but in a number of cases, perhaps in those where there is most choroiditis, the disease goes slowly from bad to worse for several years, in spite of very prolonged mercurial treatment. Of the efficacy of prolonged disuse of the eyes, and of local counter-irritation or depletion, strongly recommended by many authors, I have had but little experience.

Albuminuric retinitis (papillo-retinitis). The changes are strongly marked, and so characteristic that it is possible, in most cases, to say from an ophthalmoscopic examination alone that the patient is suffering from kidney disease. In the sclerosis of the arteries which accompanies chronic renal disease the retinal arteries frequently have an unusually bright and sharp central light streak, and are of a lighter color than normal; they have much the

same appearance as would be presented by a piece of bright copper wire (Gunn). Where these arteries cross the veins the blood-current in the latter is interrupted.

The *earliest change*, the stage of œdema and exudation, is a general haze of grayish tint in the central region of the retina, mostly with some hemorrhages and soft-edged whitish patches, and with or without haze and swelling of the disk. In this stage the sight is often unimpaired, so the cases are seldom seen by ophthalmic surgeons till a few weeks later, when the translucent, probably albuminous exudations in the swollen retina have passed into a state of fatty or fibrinous degeneration, a change which affects both the nerve-fibres and connective tissue.

In the *second stage* we find a number of pure white dots, spots, or patches in the hazy region, and especially grouped around the yellow spot. Their peculiarity is their sharp definition and pure, opaque white color; indeed, when small and round they are almost glistening. When not very numerous they are generally confined to the yellow-spot region, from which they show a tendency to radiate in lines; when very small and scanty they may be overlooked unless we examine the erect image; but frequently large patches are formed by the confluence of small spots, and the borders of these patches are striated, crenated, or spotted. At this stage the soft-edged patches, Fig. 90, have often to a great extent disappeared, or become merged into more general opacity of the retina; the disk is hazy and somewhat swollen, especially just at its margin, and the retina, as judged by the undulations of its vessels and confirmed by post-mortem examination, is much thickened. Hemorrhages are generally still present, and occasionally they constitute the most marked feature; they are usually striated. Sometimes an artery is seen sheathed by a dense white coating.[1] In another group

[1] Illustrations of this are given in Gowers' Medical Ophthalmoscopy, pl. xii. fig. 1, and in Transactions of Ophthalmic Society, vol. ii. pl. ii.

papillitis is the most marked change, though some bright white retinal spots are always to be found by careful examination.

The usual tendency is toward subsidence of the œdema and absorption of the fatty deposits and extravasations, generally with improvement of sight—the *third stage*, or stage of absorption and atrophy.

In the course of several months the white spots diminish in size and number, until only a few very small ones are left near the yellow spot, with perhaps some residual haze: the blood-patches are slowly absorbed, often leaving small, round pigment spots, and the retinal arteries may be shrunken. In cases of only moderate severity almost perfect sight is restored. But when the optic disk suffers severely (severe papillitis), or if the retinal disease be excessive, and attended by great œdema, sight either improves very little, or, as the disk passes into atrophy and the retinal vessels contract, it may sink to almost total blindness. Such a condition may be mistaken for atrophy after cerebral neuritis; but the presence of a few minute bright dots or of some superficial disturbance of the choroid at the yellow spot, or of some scattered pigment spots left by extiavasations, will generally lead to a correct inference. In the cases attended by the greatest swelling and opacity of retina and disk, death often occurs before retrogressive changes have taken place. In extreme cases the retina may become deeply detached from the choroid.

Albuminuric retinitis is almost invariably symmetrical, but seldom quite equal in degree or result in the two eyes.

The kidney disease in the malady under consideration is nearly always chronic. The retinitis may occur in any chronic nephritis and in the albuminuria of pregnancy. Whatever be the form of the kidney disease, the retinitis usually occurs with other symptoms of active kidney mis-

chief, such as headache, vomiting, loss of appetite, and often anasarca; but occasionally the retinitis is the first recognizable sign. The quantity of albumin varies very much. In the absence of anasarca the symptoms are often put down to "biliousness," and as in such cases the failure of sight is the most troublesome symptom, the ophthalmoscope often leads to the correct diagnosis. A second attack of retinitis sometimes occurs in connection with a relapse of renal symptoms. Many of the best marked cases of albuminuric retinitis occur in the albuminuria of pregnancy, and the prognosis for sight is good in many of these if the symptoms come on sufficiently late in the pregnancy to permit of the cause being removed by the induction of artificial labor; but some of them, probably cases of old kidney disease, do very badly, and pass into atrophy of the nerves.

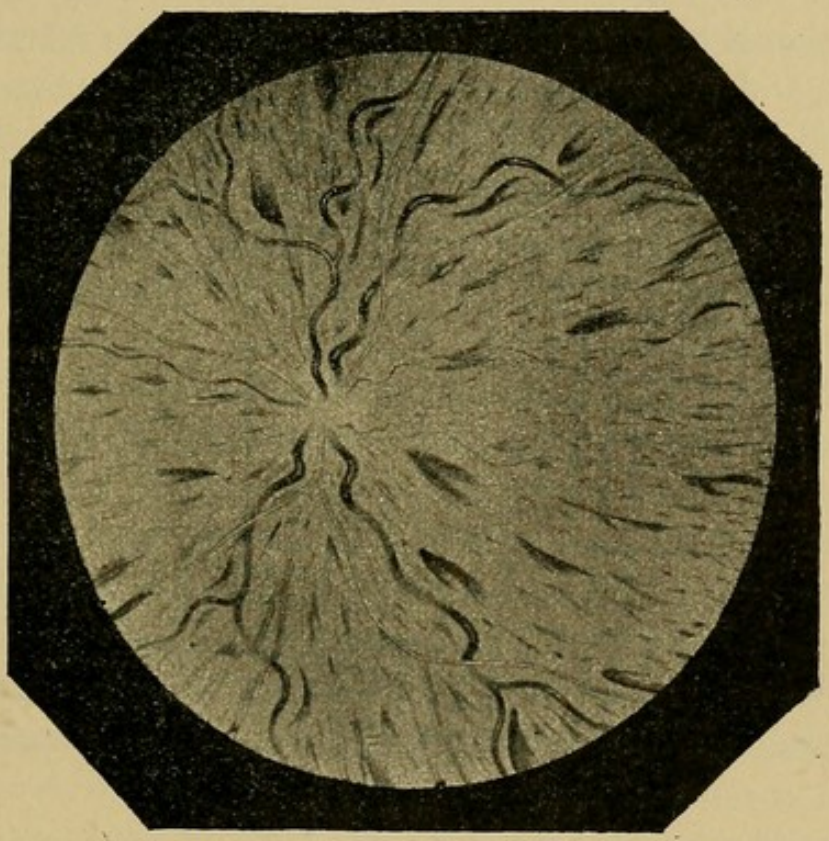
Though the diagnosis of renal disease, based on the presence of the symmetrical retinal changes above described, will usually be verified by the physician, we do unquestionably now and then meet with cases of similar retinitis in which no kidney disease can be clinically proved. Trousseau describes several cases of this sort in which albumin appeared later.[1] Such cases need further attention. The cases of cerebral neuro-retinitis mentioned at p. 260, and rare cases of retinitis, exactly like renal retinitis but confined to one eye, have also to be allowed for. Retinal changes more or less like those above described are also found in other chronic general diseases—*e. g.*, diabetes, pernicious anæmia, and leucocythæmia. Chapter XXIII.

The term **retinitis hæmorrhagica** has been given to cases characterized by very numerous linear or flame-shaped retinal hemorrhages, chiefly of small size, all over the

[1] Bull. de l'Hôpital des Quinze-vingts, iv. 4, 173.

fundus, or limited to the area of one vein, generally with extreme venous engorgement and retinal œdema, but in some cases without these features. It usually occurs in only one eye at a time, and comes on rapidly. The patients are often gouty or the subjects of disease of cardiac valves, or of the arterial system. Thrombosis of the trunk of the *vena centralis retinæ* is probably the determining cause of

FIG. 94.



Hemorrhagic retinitis. (JAEGER.)

the condition[1] when there is much venous distention and retinal œdema; multiple disease of minute retinal vessels when these symptoms are absent. Retinitis hæmorrhagica, of whichever type, is not common.

Other cases are seen where extravasations, varying much in size, number, and shape, are scattered in different parts of the fundus of one or both eyes. Some of them are prob-

[1] Hutchinson, Michel: Graefe's Arch. f. Ophth., xxiv. 2.

ably allied to the above, but often the nature of the case is obscure, or the hemorrhages are related to senile degeneration of vessels. Such cases have been called *retinitis apoplectica.*

Lastly, in an important group, a single very large extravasation occurs on the surface of the retina beneath the internal limiting membrane from rupture of a large retinal vessel, probably a vein—*subhyaloid hemorrhage.* The hemorrhage is generally in the yellow-spot region; in process of absorption it becomes mottled, the densest parts remaining longest, and, if seen in that condition for the first time, the case may be taken for one of multiple hemorrhages. These large extravasations cause great defect of sight, which comes on in an hour or two, but not with absolute suddenness. Absorption, in the several groups of cases just mentioned, is very slow.

Hemorrhages may occur from blows on the eye. They are usually small and quickly absorbed, differing in the latter respect very much from the cases before described.

Leukæmic retinitis is characterized by retinal hemorrhages or by extravasations of white blood-corpuscles into the retina; the veins are enlarged, flattened, and tortuous; the color of the choroid is often pale yellow. Retinal hemorrhages and optic neuritis also occur in *progressive pernicious anæmia.*

Diabetic retinitis. See Chapter XXIII.

Embolism of the central artery of the retina, or of one or more of its main divisions, gives rise to a characteristic retinitis, the cause of which can in most cases be recognized at once if it be recent; while in old cases the appearances, taken with the history, lead to a right diagnosis. *Thrombosis* of the artery causes similar changes.

The leading symptom of embolism is the occurrence of an instantaneous defect of sight, which is found on trial to be limited to one eye; sometimes the feeling is as if one

eye had suddenly become "shut," the blindness being as sudden as that from quickly closing the lids; but whether the defect amounts to absolute blindness or not depends on the position and size of the plug. Many of the patients have evidence of cardiac disease. Chorea has been present in a few. In any case, owing to the temporary establishment of collateral circulation by the capillary anastomoses at the disk, the patient sometimes notices an improvement of sight a few hours after the occurrence. This improvement, however, is but slight, the collateral channels being quite insufficient to meet the demand; nor is it often permanent, because the retina suffers very quickly from the almost complete stasis, œdema, and inflammation rapidly setting in and leading to permanent damage.

If the case be seen within a few days of the occurrence, the red reflex of the choroid around the yellow spot and disk is quite obscured, or partially dulled, by a diffused and uniform white mist. The opacity is greatest just around the centre of the yellow spot, where the retina is very vascular, Fig. 88, and where its cellular elements, ganglion and granule layers, are more abundant than elsewhere; but at the very centre of the white mist a small, round, red spot is generally seen, so well defined that it may be mistaken for a hemorrhage; it represents the *fovea centralis*, where the retina is so thin that the choroid continues to shine through it when the surrounding parts are opaque; it is spoken of by authors as the "cherry-red spot at the macula lutea." This appearance is very seldom seen except after sudden arrest of arterial blood-supply, by embolism or thrombosis of the arteria centralis, and perhaps by hemorrhage into the optic nerve compressing the vessels; and of these causes embolism appears to be the most common. The haze surrounds and generally affects, the disk also, which soon becomes very pale. The small veins in the yellow-spot region often stand out with

great distinctness, being enlarged by stasis, and conspicuous from contrast with the white retina. Small hemorrhages are often present. The larger retinal vessels, both arteries and veins, are more or less diminished at and near the disk, the arteries in the most typical cases being reduced to mere threads; both arteries and veins are, however, sometimes observed to increase in size as they recede from the disk. The arteries, however, are not always extremely shrunken in cases of retinal embolism, the variations depending upon the position and size of the plug—*i. e.*, upon whether the occlusion is complete or not. The sudden and complete failure of supply to a single branch of a retinal artery is sometimes followed by its emptying and shrinking to a white cord almost immediately. In other cases the branch may for a time be little if at all altered in size; and yet its blood column may be quite stagnant, as is proved by the impossibility of producing pulsation in it by the firmest pressure on the globe, while the other branches respond perfectly to this test. Sometimes this pressure-test, which showed blockage of some or all branches shortly after the onset, again produces pulsation a few days later without visible evidence of collateral circulation, thus proving the re-establishment of the main channel.

In from one to about four weeks the cloudiness clears off, and the disk passes into moderately white atrophy; the arteries, or some of them, according to the position of the plugging, are either reduced to bloodless white lines, or simply narrowed.

Sight is almost always lost, or only perception of large objects retained, whatever be the final state of the blood-vessels. In the rare cases, where an embolus passes beyond the disk, and is arrested in the branch at some distance from it, the changes are confined to the corresponding sector of the retina, and a limited defect of the field is the

only permanent result. It is scarcely necessary to say that no treatment can be of any use in cases of lasting occlusion of the retinal arteries. It will be obvious, too, that these lesions will be limited to one eye, though a similar accident is occasionally seen afterward in the other.

In a few cases sudden, simultaneous blindness of *both* eyes has occurred with extremely diminished retinal arteries, *ischæmia retinæ*, and iridectomy has been followed by return of sight, lower tension causing re-establishment of circulation. See also Quinine-blindness.

Retinitis pigmentosa is a very slowly progressive symmetrical disease, leading to atrophy of the retina, with

FIG. 95.

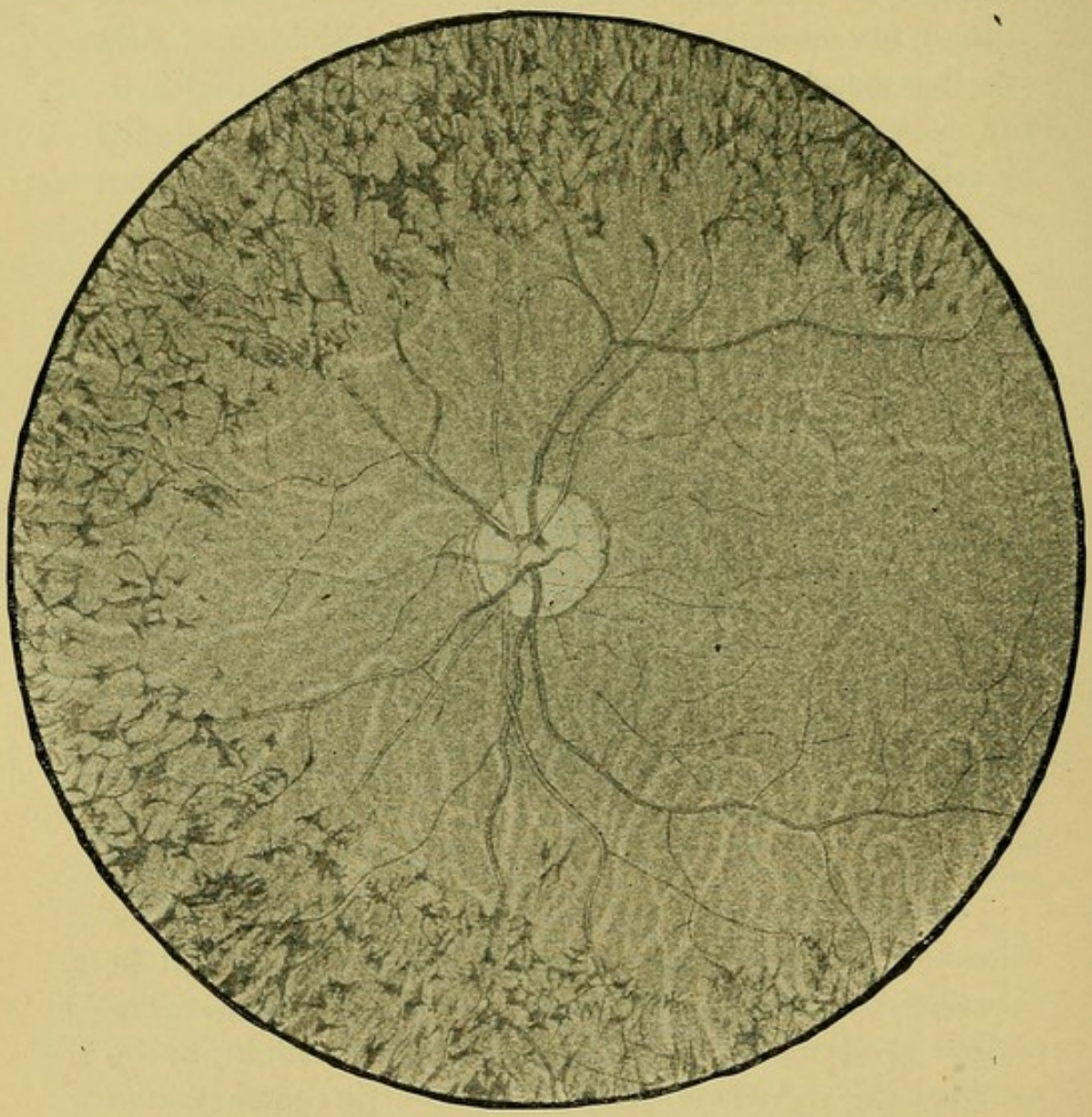


Extreme concentric contraction of field of vision (R.) in a case of advanced retinitis pigmentosa. The central dot shows the fixation point. The black shows the part lost.

collection of black pigment in its layers and around its bloodvessels, and secondary atrophy of the disk. The earliest symptom is inability to see well at night, or by artificial light—night-blindness. Concentric contraction of the visual field soon occurs. Fig. 95. These defects may reach a high degree, while central vision remains excellent in bright daylight. The symptoms are noticed at an earlier stage by patients in whom the choroid is dark, and absorbs much light.

Ophthalmoscopic examination, where these symptoms have been present for some years, shows: (1) at the equator or periphery a greater or less quantity of pigment, arranged in a reticulated or linear manner, Fig.

FIG. 96.



Typical pigmentary degeneration of the retina. (JAEGER.)

91, often with some small, separate dots; (2) in advanced cases, evidence of removal of the pigment epithelium, but no patches of choroidal atrophy; (3) the pigment arranged in a belt, which is generally uniform, the pattern being

most crowded at the centre, and thinning out toward the borders of the belt; (4) that the changes are always symmetrical, and the symmetry very precise. These appearances are quite characteristic of true retinitis pigmentosa. In addition, we find (5) diminution in size of the retinal bloodvessels, the arteries in advanced cases being mere threads; (6) a peculiar hazy, yellowish, "waxy" pallor of the optic disk; (7) sometimes the pigmented parts of the retina are quite hazy; (8) posterior polar cataract and disease of the vitreous are often present in the later stages. The latter changes (5 to 8), however, are found in many cases of late retinitis consecutive to choroiditis, and are not peculiar to the present malady.

The disease begins in childhood or adolescence, progresses slowly but surely, and, as a rule, ends in blindness some time after middle life. A few cases of apparently recent origin are seen in quite aged persons, and a few are considered to be truly congenital. The quantity of pigment visible by the ophthalmoscope varies much in cases of apparently equal duration, and is not in direct relation to the defect of sight; cases even occur, which certainly belong to the same category, in which no pigment is visible during life, the retina being merely hazy, though microscopical examination reveals abundance of minutely divided pigment (Poncet). The pathogenesis of the disease is not finally settled; it is at present doubtful whether there is from the first a slow sclerosis of the connective-tissue elements of the retina, with passage inward of pigment from the pigment epithelium, or whether the disease begins in the superficial layer of the choroid and the pigment epithelium. Its cause is obscure. It is undoubtedly strongly heritable, and many high authorities believe that it is really produced by consanguinity of marriage, either between the parents or near ancestors of the affected persons. Some of its subjects are of full mental and bodily

vigor; but many are badly grown, suffer from progressive deafness, and are defective in intellect. Although want of education, as a consequence of defective sight and hearing, may sometimes account for this result, we cannot thus explain the various defects and diseases of the nervous system which are not infrequently noticed in kinsmen of the patients. That the subjects of this disease should be discouraged from marrying is sufficiently evident. In a few cases galvanism has been followed by improvement both of vision and visual[1] field, but no other treatment has any influence. Complications such as cataract and myopia are not uncommon, and must be treated on general principles.

It is sometimes very difficult to distinguish widely diffused and superficial choroiditis, with pigmentation of retina and atrophy of the disk, from true retinitis pigmentosa. The question will generally relate to cause, as between retinitis pigmentosa and choroido-retinitis from syphilis.

Retinal disease from intense light. A number of cases have now been observed in which blindness of a small area at the centre of the field has been caused by staring at the sun, usually during an eclipse. Corresponding to this functional defect, ophthalmoscopic evidences of choroiditis or choroido-retinitis have been found at the yellow spot. The defect often lasts for months, if not permanently.[2]

White connective-tissue strands are sometimes found in the retina either as the result of hemorrhages or as a primary inflammatory process; bloodvessels of new formation are frequently seen, and from them repeated hemorrhages occur into the retina or vitreous (*retinitis proliferans*).

[1] Gunn: Ophthalmic Hospital Reports, x. 161, and others.

[2] For accounts of cases and experiments on this affection, see London Medical Record, October, 1883; also Ophthalmic Review, April and May.

Retinitis circinata (Fuchs) occurs chiefly in old people, and consists in a gray degeneration of the retina at the yellow spot, surrounded by a brilliant white deposit of small dots which become confluent into large areas surrounding the central gray degeneration. The exact nature of this affection is unknown.

[1] For accounts of cases and experiments on this affection, see London Medical Record, October, 1883; also Ophthalmic Review, April and May.

CHAPTER XIV.

DISEASES OF THE OPTIC NERVE.

THE optic nerve is often diseased in its whole length, or in some parts of its course, either within the skull, in the orbit, or at its ocular end.

The effect of disease of the optic nerve in producing (1) ophthalmoscopic changes in its visible portion, the optic disk, or *papilla optica*, and (2) defect of sight, varies greatly according to the seat, nature, and duration of the disease. The appearance of the disk may be entirely altered by œdema and inflammation, without the nerve-fibres losing their conductivity, and, therefore, without loss or even defect of sight; on the other hand, inflammatory or atrophic changes, causing destruction of the nerve-fibres, may arise in the nerve at a distance from the eye, and, while producing great defect of sight, cause little or no immediate change at the disk. Although we are here concerned chiefly with the ophthalmoscopic and visual sides of the question, a few words are needed as to the morbid changes in the nerve.

The pathological changes to which the optic nerve is liable include those which affect other nerve-tissues. Inflammation (*optic neuritis, papillitis*), varying in seat, cause, and rapidity, and resulting in recovery or atrophy, may originate in the nerve itself, may pass down it from the brain (descending neuritis), or may extend into it from parts around; atrophy may occur from pressure by tumors, or distention of neighboring cavities—*e. g.*, the third ventricle—or from laceration of the nerve or its central vessels in the orbit, or damage from fracture of the optical canal; and the optic nerve is very subject to *primary atrophy*.

PLATE II.

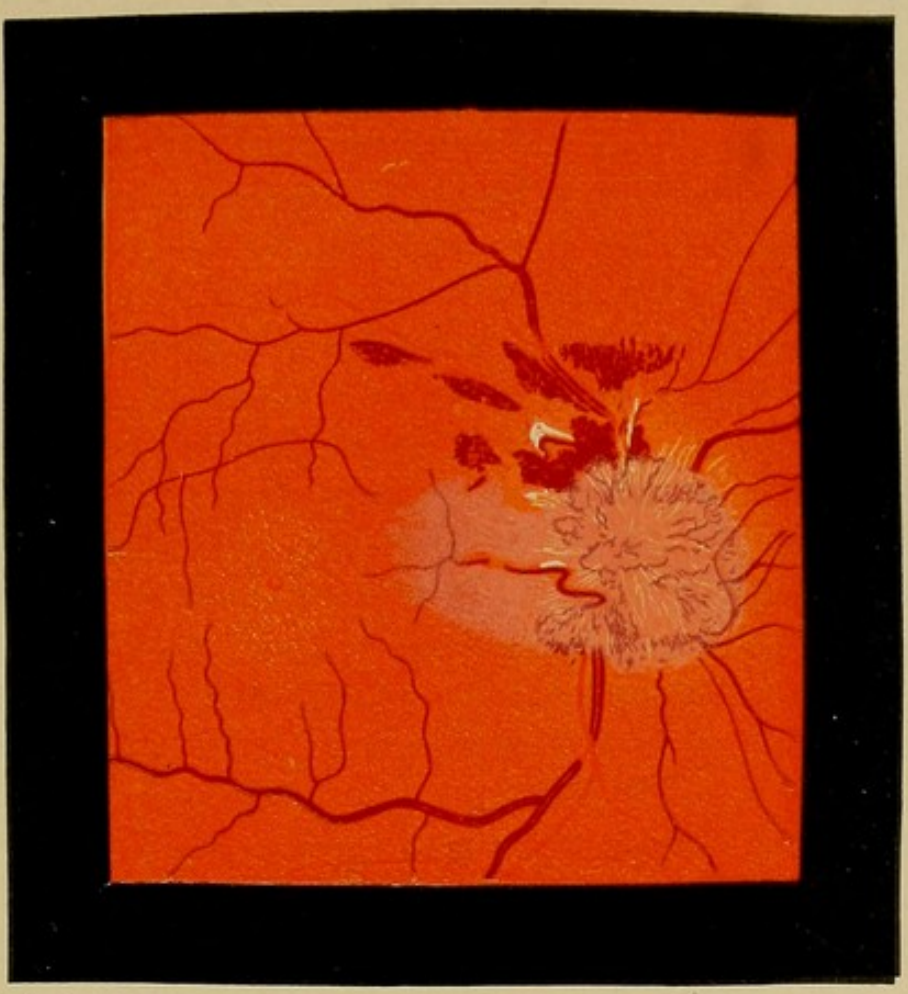


Fig 1.—Ophthalmoscopic Appearances in Early Stage of Papillitis.

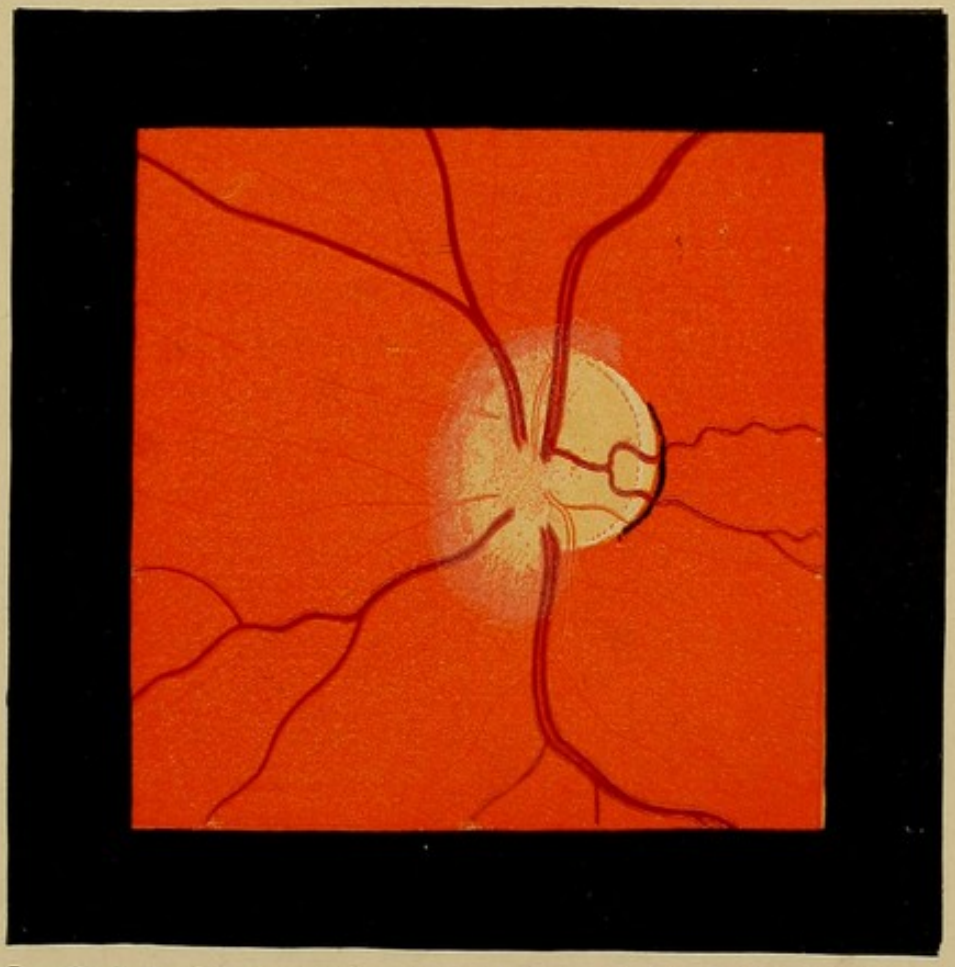


Fig. 2.—Ophthalmoscopic Appearances in Regressive Neuritis.

Lastly, the optic nerve being surrounded by a lymphatic space, "subvaginal space," which is continuous through the optic foramen with the meningeal spaces in the skull, and is bounded by a tough, fibrous "outer sheath," is liable to be affected by morbid processes going on in that space. This subvaginal or inter-sheath space, bounded externally by the outer sheath of the optic nerve, is lined internally by the inner sheath which is closely adherent to the nerve itself. Fig. 40. The relationship between optic neuritis and cerebral disease is still imperfectly understood. Widely differing kinds of intracranial disease, such as tumor or meningitis, produce an increase of fluid in the cavities of the brain. The increased pressure within the skull so produced leads to a distention of the subvaginal space of the optic nerve; this is frequently found *post mortem.*

By many it is held that this alone is a sufficient cause of the optic neuritis, either by compressing the retinal veins and producing "choked disk" (v. Graefe), or by setting up irritation in the nerve (Leber). The fact that optic neuritis very generally subsides after trephining the skull (Victor Horsley), even when the tumor is not removed, gives strong support to this *pressure* theory.

On the other hand, it has been proved microscopically by many observers that the inflammation is not confined to the head of the nerve, but extends backward along its trunk to the substance of the brain, and is continuous with the inflammatory focus in the brain; this occurs not only in meningitis, but in remotely situated tumors, which are always surrounded by an area of hyperæmia. According to this view the inflammatory appearances in the head of the optic nerve are due to a *descending neuritis.*[1]

[1] Gowers: Medical Ophthalmoscopy, Trans. Internat. Medical Congress, 1881; papers by S. Mackenzie, Brailey, Edmunds and Lawford, and Taylor, Trans. Oph. Soc.

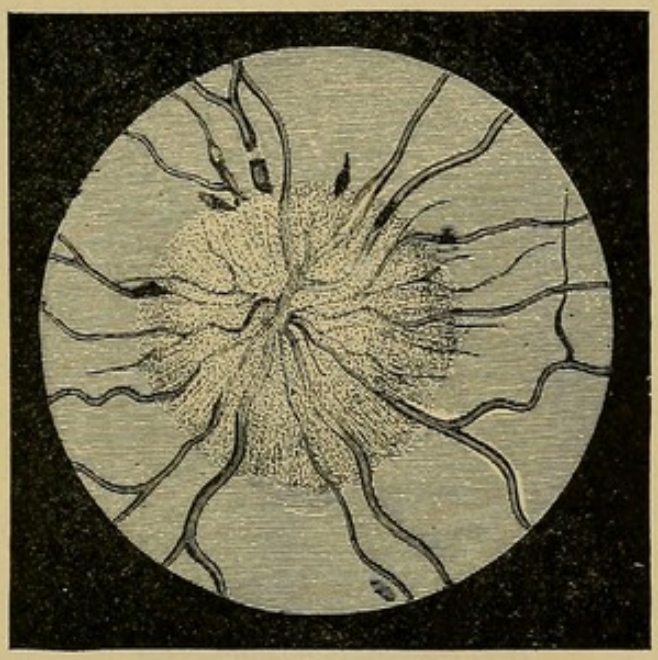
As already stated in previous chapters, inflammation may extend into the disk from the retina or choroid near to it, and may occur in consequence of the sudden arrest of the blood-current caused by embolism and thrombosis of the central retinal vessels in their course through the nerve.

The ophthalmoscopic signs of papillitis are caused by varying degrees of œdema, congestion, and inflammation of the disk. It is no longer useful to maintain the old ophthalmoscopic distinction between "swollen disk," or "choked disk," and "optic neuritis." The latter term was formerly reserved for cases showing little œdema but much opacity, changes which were supposed especially to indicate inflammation passing down the nerve from the brain; but if œdema and venous engorgement predominated, "choked disk," the changes were attributed to compression of the optic nerve by fluid in its sheath-space, or with less reason to pressure on the ophthalmic vein at the cavernous sinus. The changes are often mixed, or vary at different stages of the same case. The terms "neuritis" and "papillitis" will be here used to the exclusion of "choked disk."

The most important early changes in optic papillitis are blurring of the border of the disk by a grayish opalescent haze, distention of the large retinal veins, and swelling of the disk above the surrounding retina. Swelling is shown by the abrupt bending of the vessels, with deepening of their color and loss of the light streak—they are, in fact, seen foreshortened; also by noticing that slight lateral movements of the observer's head, or lens, cause an apparent movement of the vessels over the choroid behind, because the two objects are on different levels ("parallactic test," p. 239). The patient may die, or the disease may, after a longer or shorter time, recede at this stage. But further changes generally occur, the haziness becomes a decided opacity, which more or less obscures the central

vessels, and covers and extends beyond the border of the papilla, Fig. 97, so that the disk appears enlarged; its color becomes a mixture of yellow and pink with gray or white, and it looks striated or fibrous, appearances due to a white opacity of the nerve-fibres mingled with numerous small bloodvessels and hemorrhages. The veins become larger and more tortuous, or even kinked or knuckled; the arteries are either normal or somewhat contracted; there

FIG. 97.



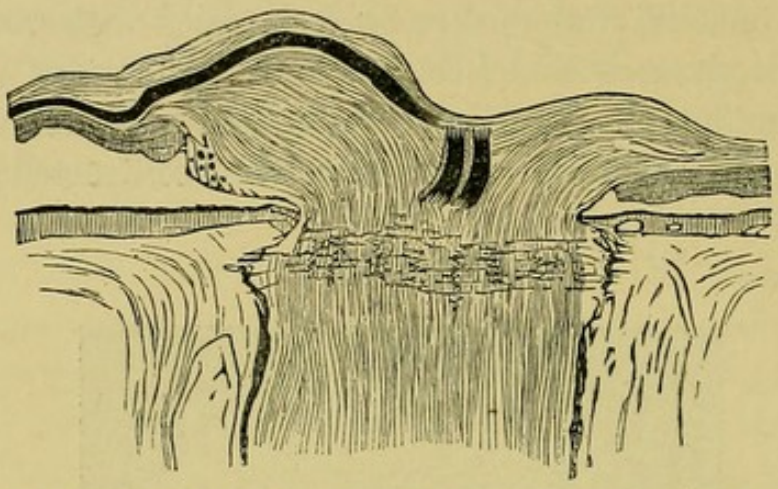
Ophthalmoscopic appearance of severe recent papillitis. Several elongated patches of blood near border of disk. Compare with Fig. 98. (After HUGHLINGS JACKSON.)

may be blood-patches. The swelling of the disk may be very great, and is appreciated either by the above-mentioned foreshortening of the vessels, by the parallactic test, or by ophthalmoscopic measurement.

Such changes may disappear, leaving scarcely a trace; or a certain degree of atrophic paleness of the disk, with some narrowing of the retinal vessels and thickening of their sheaths, or other slight changes, may remain. But

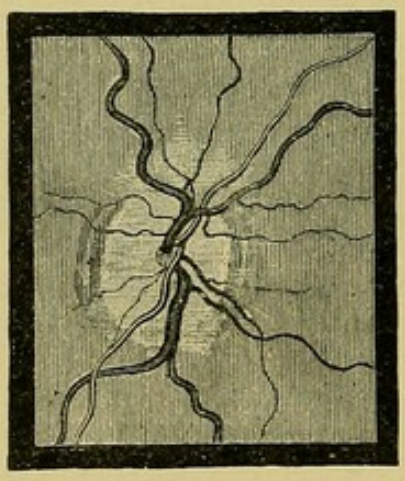
in many cases the disk gradually, in the course of weeks or months, passes into a state of "post-papillitic" or "con-

FIG. 98.



Section of the swollen disk in papillitis, showing that the swelling is limited to the layer of nerve-fibres (longitudinal shading); other retinal layers not altered in thickness. (Compare with Fig. 40). × about 15.

FIG. 99.



Atrophy of the disk after papillitis. Upper and lower margins still hazy; veins still tortuous; arteries nearly normal; disturbance of choroidal pigment at inner and outer border. Sight in this case remained fairly good. The disk is not represented white enough.

secutive" atrophy; the opacity first becomes whiter and smoother looking ("woolly disk""); then it slowly clears off, generally first at the side next the yellow spot, and the

retinal vessels simultaneously shrink to a smaller size, though they often remain tortuous for a long time. Fig. 99. As the mist lifts, the sharp edge, and finally the whole surface of the disk, now of a staring white color, again come into view. A slight haziness often remains, and the boundary of the disk is often notched and irregular; but upon these signs too much reliance must not be placed.

Sight is seldom much affected[1] until marked papillitis has existed some little time. If the morbid process quickly cease, often no failure occurs; or the sight may fail, may even sink almost to blindness for a short time, and recovery may take place, if the changes cease before compression of the nerve-fibres have given rise to atrophy. Early blindness in double papillitis may be due to pressure on the chiasma or tracts rather than to the changes we see in the eyes. Gradual failure late in the case, when retrogressive changes are already visible at the disk, is a bad sign. The sight seldom changes, either for better or for worse, after the signs of active papillitis have quite passed off; and though the relations between sight and final ophthalmoscopic appearances vary, it is usually true (1) that great shrinking of the central retinal vessels indicates a high grade of atrophy and great defect of sight, and is generally accompanied by extreme pallor, with some residual haziness of the disk—advanced post-papillitic atrophy; (2) that considerable pallor and other slight changes, such as white lines bounding the vessels, or streaks caused by increase of the connective tissue of the disk, are compatible with fairly good sight if the central vessels are not much shrunken.

Advanced atrophy, undoubtedly following papillitis, does

[1] Dr. Hughlings Jackson was the first to notice and insist upon the frequency of papillitis without failure of sight. The discovery was of immense value, for double papillitis, without other changes in the eye, is one of the most important objective signs we possess of the existence of tumor, or inflammation, within the skull.

not, however, always show signs of the past violent inflammation; the appearances may, indeed, be indistinguishable from those caused by primary atrophy.

Papillitis is double in the great majority of cases. If single, it generally indicates disease in the orbit. It is true that single papillitis, from intracranial disease, is occasionally met with; and that in many double cases inequalities are often seen between the two eyes, as to time of onset, degree, and final result.

The changes are not always limited strictly to the disk and its border, pure papillitis, for in some cases a wide zone of surrounding retina is hazy and swollen, exhibiting hemorrhages and white plaques, or lustrous white dots—*papillo-retinitis.* It is not always easy to say, in such a case, whether the changes are due to renal disease, with great swelling of the disk, or to some intracranial malady. In renal cases there is albuminuria, the kidney is in an advanced stage of disease,[1] and the patients are seldom young; in the cases of neuro-retinitis most closely resembling renal cases, but caused by cerebral disease, there is no albumin, and the white deposits are seldom arranged quite as in renal retinitis, while the papillitis is greater than is usual in renal cases.

Etiology (compare Chapter XXIII.). Papillitis occurs chiefly in cases of irritative intracranial disease, viz., in meningitis, both acute and chronic, and in intracranial new-growths of all kinds, whether inflammatory, syphilitic gummata, tubercular, or neoplastic. It is very rare in cases where there is neither inflammation nor tissue growth, as in cerebral hemorrhage and intracranial aneurism. Further, it must be stated that no constant relationship has been proved between papillitis and the seat, extent, or duration of the intracranial disease. Papillitis has occa-

[1] Gowers, p. 187.

sionally been found without coarse disease, but with widely diffused minute changes, in the brain. Thus the occurrence of papillitis, although pointing very strongly to organic disease within the skull, and especially to intracranial tumor, is not of itself either a localizing or a differentiating symptom. Inflammation about the sphenoidal fissure, and tumors, nodes, and inflammations in the orbit, are occasional causes of papillitis, which is then usually one-sided, and often accompanied by extreme œdema and venous distention; in some of these there is protrusion of the eye with affection of other orbital nerves, and the exact seat and nature of the disease may be obscure. Optic neuritis from intracranial disease seldom recurs after subsidence.[1]

Other occasional causes of double papillitis, with or without retinitis, are lead-poisoning, the various exanthemata, including recent syphilis, sudden suppression of menses, simple chronic anæmia, rapid copious loss of blood, especially from the stomach, and, perhaps, exposure to cold. In a few cases well-marked double papillitis occurs without other symptoms, and without assignable cause.

Certain cases of failure of sight, usually single, with slight neuritic changes at the disk, followed by recovery or by atrophy, must be referred to a local, primary optic neuritis some distance behind the eye, *retro-ocular* or *retro-bulbar neuritis.* The changes are, clinically, very different from those above described.

Syphilitic disease within the skull is a common cause of papillitis, but the eye changes alone furnish no clue to the cause, nor to its mode of action, which may be (1) by giving rise to intracranial gumma, not in connection with the optic nerves, but acting as any other tumor acts (see above); (2) by direct implication of the chiasma or optic

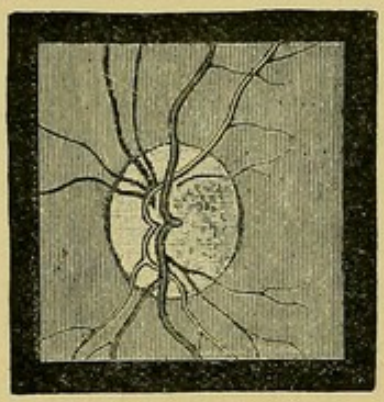
[1] A well-marked case has been recorded by Dr. James Anderson in the Ophthalmic Review for May, 1886.

tracts in gummatous inflammation; (3) in rare cases neuritis, ending in atrophy and blindness, occurs in secondary syphilis, with head symptoms pointing to meningitis; (4) there are few cases of double papillitis in late secondary syphilis without either head symptoms or signs of ocular disease other than in the disks; these may properly be called "syphilitic optic neuritis."

Atrophy of the Optic Disk.

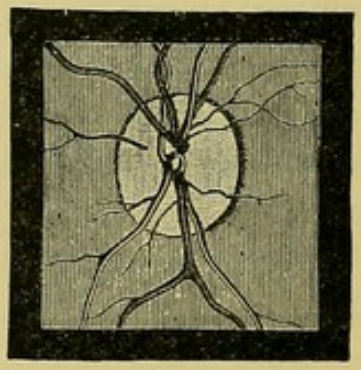
By this is meant atrophy of the nerve-fibres of the disk and of the capillary vessels which feed it. The disk is too white; milk-white, bluish, grayish, or yellowish, in different cases. Its color may be quite uniform, or some one part may be whiter than another; the stippling of the *lamina*

Fig. 100.



Simple atrophy of disk. Stippling of lamina cribrosa exposed. (Wecker.)

Fig. 101.



Atrophy of disk from spinal disease. Lamina cribrosa concealed. Vessels normal. (Wecker.)

cribrosa may be more visible than in health, or on the other hand, entirely absent, as if covered or filled up by white paint. Figs. 100 and 101. The central retinal vessels may be shrunken or of full size, and their course natural or too tortuous; both these points bear upon the diagnosis of cause and the prognosis. The choroidal boundary may be too sharply defined, or, as in Fig. 99, too hazy; it may be even and circular, or irregular and notched. The scle-

rotic ring is often seen with unnatural clearness, exposed by wasting of the overlying nerve-fibres. Mere pallor of the disk, such as we see in extreme general anæmia, must not be mistaken for atrophy; the change is then one of color only, without unnatural distinctness, loss of transparency, or disturbance of outline.

VARIETIES. 1. The nerve-fibres undergo atrophy during the absorption and shrinking of the new connective tissue formed in severe neuritis (post-papillitic atrophy, p. 258; embolism, p. 246).

2. When the disk participates secondarily in inflammation of the retina or choroid it also participates in the succeeding atrophy.

3. Atrophy of any part of the optic nerve or chiasma from pressure—as by a tumor or by distention of the third ventricle in hydrocephalus—from injury, or local inflammation, leads to secondary atrophy, which sooner or later reaches the disk. Such cases often show the conditions of pure atrophy, without adventitious opacity or disturbance of outline, and often without change in the retinal vessels. They are not very common.

4. The optic nerves are liable to chronic sclerotic changes, with thickening of the connective-tissue framework and atrophy of the nerrve-fibres, without the occurrence of papillitis. The change in these cases appears often to begin at the disk, but the exact order of events in this large and important group is not fully known. Groups 3 and 4 furnish the cases which are known clinically as "primary" or "progressive" atrophy of the optic disk.

Clinical aspects of atrophy of the disks. As in optic neuritis, so in atrophy and pallor of the disk, there is no invariable relation between the appearance (especially the color) of the disk and the patient's sight. A considerable degree of pallor, which it may be impossible to distinguish from true atrophy, is sometimes seen with excellent central

vision, though usually accompanied by some defect of the visual field. Again, the disks often look alike, although the sight is much better in one eye than the other.

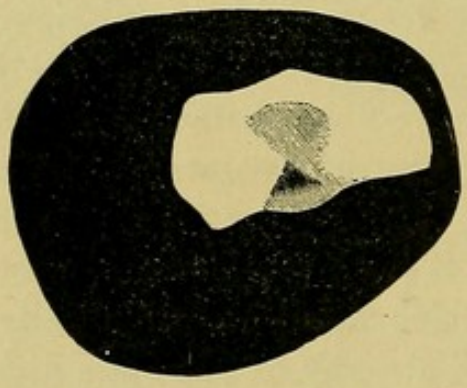
L. FIG. 102. R.



Irregular contraction of fields of vision in a case of progressive atrophy of optic nerves. The loss is symmetrical, but more advanced in the L., where it has extended over the fixation point; in the R. it has just reached the fixation point at one place. The black represents the parts lost.

Patients with atrophy of the disk come to us because they cannot see well, or are quite blind. There are usually no

FIG. 103.



Irregular contraction with central loss of L. visual field from progressive atrophy of optic nerve in locomotor ataxy. The black represents the blind parts; the shading shows partial loss of vision.

other local symptoms except such as may be furnished by the pupils. In post-papillitic atrophy the pupils are generally too large and sluggish or motionless to light; in

most cases of primary progressive atrophy in the early stages they are of ordinary size or smaller than usual, and act very imperfectly. Chapter XXIII. When only one eye is affected, the other being quite healthy, the pupil of the amaurotic eye has no direct action to light and is often a little larger than its fellow.

The visual field in cases of atrophy is generally contracted, or shows irregular invasions or sector-like defects. Figs. 102 and 103. Color-blindness is a marked symptom in nearly all cases, but is not always proportionate to the loss of visual acuteness, being in some much greater and in others much less than the state of central vision would lead us to suspect. Green is the color lost first in nearly all cases, and red next.

A. Cases in which *both disks are atrophied* may be conveniently classified as follows in regard to diagnosis and prognosis.

1. If the changes point decidedly to recently past papillitis, there is some prospect of improvement; but, on the other hand, sight may for a time get worse. The case must of course be investigated most carefully as to the cause of the neuritis. If sight have been stationary for some months, further change is unlikely.

2. If the retinal arteries are much shrunken, whether neuritis has occurred or not, the prognosis is bad.

If we cannot decide after careful examination whether papillitis has been present or not, inquiry should be made as to former symptoms of intracranial disease; since consecutive atrophy cannot always be distinguished from primary. But in a large number of those cases which present no ophthalmoscopic evidences of previous papillitis the history will be quite negative as to cerebral symptoms; and these will, for the most part, fall into the two following groups:

3. There are symptoms of chronic disease of the spinal

cord, usually of locomotor ataxy; or much more rarely symptoms of general paralysis of the insane.

4. No cause can be assigned for the atrophy; these cases are less common than has been supposed.

The sclerosis leading to atrophy of the disks in locomotor ataxy (3) usually comes on early in that disease, often before well-marked spinal symptoms have appeared. The optic atrophy always becomes symmetrical, though it generally begins some months sooner in one eye than in the other; it always progresses, though sometimes not for years, to complete, or all but complete, blindness. The disks are usually characterized by an uniformly opaque, gray-white color, the lamina cribrosa being often concealed, although neither the central vessels nor the disk margins are obscured in the least. Fig. 101. The central vessels are often not materially lessened in size, even when the patient is quite blind.

Cases of progressive atrophy are seen which resemble the above, but where no signs of spinal cord disease are present, even though the patient has been long blind (4). It is known that in some of these patients ataxic symptoms come on sooner or later, and it is highly probable that, could the cases be followed up for a sufficient number of years, this termination would be found to be common;[1] indeed, pre-ataxic optic atrophy is now a recognized method of onset of the disease. Undoubtedly in some cases the optic nerve atrophy is not followed by locomotor ataxy, but some of the other signs of tabes dorsalis may be present, as the Argyll-Robertson pupil or the loss of knee-jerk. We should probably be justified in grouping such cases

[1] I have found decided spinal symptoms in 58 of a series of 76 consecutive cases of progressive atrophy, and of the remaining 18, several showed one or more symptoms which were probably of spinal origin. Peltesohn finds about 40 per cent. of all cases of non-neuritic progressive optic atrophy in Hirschberg's clinic to be associated with spinal or cerebro-spinal disease. Knapp's Arch., xvi. 142.

under the heading of arrested tabes. Cases of Classes 3 and 4 are far more common in men than women. In a few the atrophy is caused by a tumor compressing the chiasma without setting up papillitis.

In making the prognosis of cases of progressive, uncomplicated amblyopia or amaurosis, with more or less atrophy of disks, special attention is to be paid to whether the failure was synchronous or not, and whether it is now equal in the two eyes. The state of the field of vision in cases seen early is also of much importance; peripheral contraction, as distinguished from central defect, is a bad sign, for progressive atrophy seldom begins with defect in the centre of the field. In cases of gradual, uncomplicated failure of sight, where the symptoms have from the beginning been equally symmetrical, the atrophic changes are usually but slight in comparison with the defect of sight.

B. *Single amaurosis with atrophy of the disk* in a majority of cases indicates former embolism of the central artery, some local affection of the trunk of the optic nerve, "retro-ocular neuritis," or pressure on the nerve by tumor just in front of the chiasma. But here it must be remembered that in cases of progressive atrophy, accompanying or preceding spinal disease, a very long interval occasionally separates the onset of the disease in the two eyes,[1] and we may see the first eye before the commencement of the disease in the second.

Blindness of one eye following immediately after a fall or blow on the head indicates damage to the nerve from fracture of the optic canal, or hemorrhage into the nerve-sheath. If the nerve is torn across, visible atrophy of the disk sets in in a few weeks. The blow has generally been on the front of the head and on the same side as the

[1] This interval may be three or four years, and an interval of from one to two years is not very rare.

affected eye. A similar condition follows wound or rupture of the nerve in the orbit, by a thrust, stab, or gunshot injury. Laceration of the central retinal vessels alone, behind the point at which they enter the nerve, is said to cause appearances like those due to embolism and thrombosis. In cases of injury to the optic nerve improvement is rare.

CHAPTER XV.

AMBLYOPIA AND FUNCTIONAL DISORDERS OF SIGHT.

THE term amblyopia means dulness of sight, but its use is generally restricted to cases of defective acuteness of sight, short of blindness, in which there is little or no ophthalmoscopic change. Amaurosis indicates a more advanced affection—complete blindness without visible changes. These terms, then, refer to the patient's symptoms, while papillitis and atrophy imply changes seen by the observer. Amblyopia may depend upon disease in the retina in any part of the optic nerve or tract, or in the optic centres; and it may be temporary or permanent. It is always most important to distinguish single from symmetrical cases.

Two common and important forms of unsymmetrical amblyopia may be considered first.

1. **Amblyopia from suppression of image (congenital amblyopia).** It is well known that many children with convergent squint see badly with the squinting eye; that this defect varies in degree, and may be so great that fingers can hardly be counted; that, at any rate in the higher grades, the defect is chiefly or only present in that part of the visual field which is common to both eyes, Fig. 34, and is irremediable; while in the lower degrees the defect may be more or less removed by separate practice of the defective eye.[1] It has been assumed by one school that this amblyopia is due to a congenital defect, presumably of the visual centre, which determines the incidence of the

[1] Of such improvement I have myself had very little experience.

squint, just as defect due to an ulcer of the cornea may do. Another view supposes that the child, born with two good eyes, but being obliged to squint, owing to hypermetropia, learns to suppress the consciousness of the image in the squinting eye in order to avoid the inconvenience of double vision, and that this habit, if begun very early in life, causes permanent amblyopia of the eye, due to a defective development of the perceptive faculty in the corresponding centre. For the former view it is urged that no one has ever watched the onset of this amblyopia, since it is always present at the youngest age when tests can be applied; that we meet with cases of unexplained defect of one eye without squint; and that this supposed power of suppression cannot be learnt in later life, as is shown by the permanence of diplopia in all cases of paralytic squint acquired after childhood. In favor of the suppression theory we may argue that while such defect might be acquired early, it could not be expected to come on late, after the visual centre in question had been educated; precisely as want of training of the ocular muscles in early infancy, from defective sight due to disease, leads to incurable nystagmus (Chapter XXI.) much more frequently than do similar defects of sight acquired after the muscles have been got into harmonious use; that in many of the cases of defect without squint a history of previous squint can be obtained;[1] and that if the defect were congenital it would involve the whole field equally, not only that part which is common to the two eyes. In alternating concomitant squint, whether convergent or divergent, there is no diplopia, although the vision of each eye is as a rule equally good; the patient has the power of instantaneously suppressing the consciousness of the image in whichever happens to be the squinting eye—a fact in favor, so far

[1] I believe that the spontaneous disappearance of hypermetropic squint, which is not uncommon, has received too little attention.

as it goes, of the suppression theory. On the other hand, it is true that in cases of anisometropia great variations are encountered in the degree of perfection to which the more ametropic eye can be raised by glasses—a fact perhaps in favor of the congenital amblyopia theory.

2. **Amblyopia from defective retinal images.** In cases of high hypermetropia or astigmatism, when clear images have never been formed, the correction of the optical defect by glasses at the earliest practicable age often fails, at any rate for a time, to give full acuteness of sight. Want of education in the appreciation of clear images is probably the chief cause, though defective development of the retina may also come into play. We may explain in the same way the common cases in which, with anisometropia (Chapter XX.), the sight of the more ametropic eye, even when corrected by the proper glasses, remains defective, although no squint has ever existed; and in some degree also the defect often observed after perfectly successful operations for cataract in children. Amblyopia of this kind when discovered late in life is seldom altered by correcting the optical error, but in children the sight often improves when suitable glasses are constantly worn.

Great defect of one eye from the causes just mentioned, or gradual painless failure from disease, often exists unknown for years, until accidentally discovered by closing the sound eye or by trying the sight of each eye separately —*e. g.*, in an examination for the army or other public service. The patient in such cases is naturally concerned at what he thinks is a recent defect, but caution is needed in accepting his view, unless he has previously been in the habit of "sighting" objects with the eye in question, as in rifle-shooting. But *sudden* failure of one eye is, as a rule, dated correctly.

In cases of amblyopia not belonging to the above categories, a definite date of onset will generally be given.

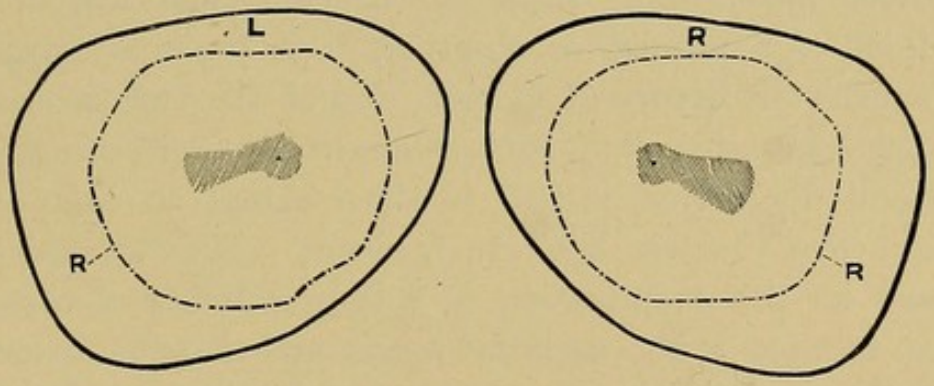
Two principal divisions may be formed, according as the amblyopia affects one eye or both.

3. Cases of recent failure of one eye with little or no ophthalmoscopic change occur rather rarely, and generally in young adults; the onset is often rapid, with neuralgic pain, sometimes very severe, in the same side of the head. There may be pain in moving the eye, or tenderness when it is pressed back into the orbit. The degree of amblyopia varies much, but is often especially marked at the centre of the field. The disk of the affected eye is sometimes hazy and congested. The attack is often attributed to exposure to cold. Most of the cases recover under the use of blisters and iodide of potassium, but in a certain number the defect is permanent, and the disk becomes atrophied. Such cases are most probably caused by a *retro-ocular neuritis*, often slight and transient, and the cases are perhaps analogous to peripheral paralysis of the facial nerve.

4. Much more common is a progressive and equal failure in both eyes, often amounting in a few weeks or months to great defect (14 or 20 Jaeger, or V. from $\frac{1}{5}$ to $\frac{1}{10}$), with no other local symptoms except perhaps a little frontal headache, but often with nervousness, general want of tone, and loss of sleep and appetite. Ophthalmoscopic changes, never pronounced, may be quite absent; at an early period the disk is often decidedly congested and slightly swollen and hazy, but these changes are all so ill-marked that competent observers may give different accounts of the same case; later, the side of the disk near the y. s., and finally in bad cases the whole papilla, become pale, and the diagnosis of incomplete atrophy is given. The defect of sight is described as a "mist," and is usually most troublesome in bright light and for distant objects, being less apparent early in the morning and toward evening. The pupils are normal, or at most rather sluggish to

light. The defect of V. is limited to, or most intense at, the central part of the field (*central scotoma*), occupying an oval patch which extends from the fixation point (corresponding to the y. s.) outward, toward, and often as far as the blind spot, corresponding to the optic disk. The affected area is also found to be color-blind for red and green; but this loss of color perception being usually incomplete, alike in degree and superficial extent, Fig. 104, will often escape detection if large color tests be used; while it will readily be found by using a small colored spot of from 5 to 15 mm.

FIG. 104.



R. right, L. left, visual field in a case of central amblyopia from tobacco smoking. The shaded area is the part over which acuteness of vision and color perception are lowered, relative central scotoma, no part of the field being absolutely blind. The dotted line marked R. shows the boundary of the field for red (see Fig. 33).

square. The patient, closing one eye, "fixes" the finger or nose of the observer, who then removes the colored spot from the fixation point in various directions toward the periphery; the color, instead of appearing brightest at the centre of the field, will be dull or unrecognizable there, becoming brighter and easily recognized toward the periphery. There is no contraction of the field, and thus, since surrounding objects are seen as well as ever, and the patient has no difficulty in going about, his manner differs from that of one with progressive atrophy, who finds diffi-

culty in guiding himself, because his visual field is contracted.

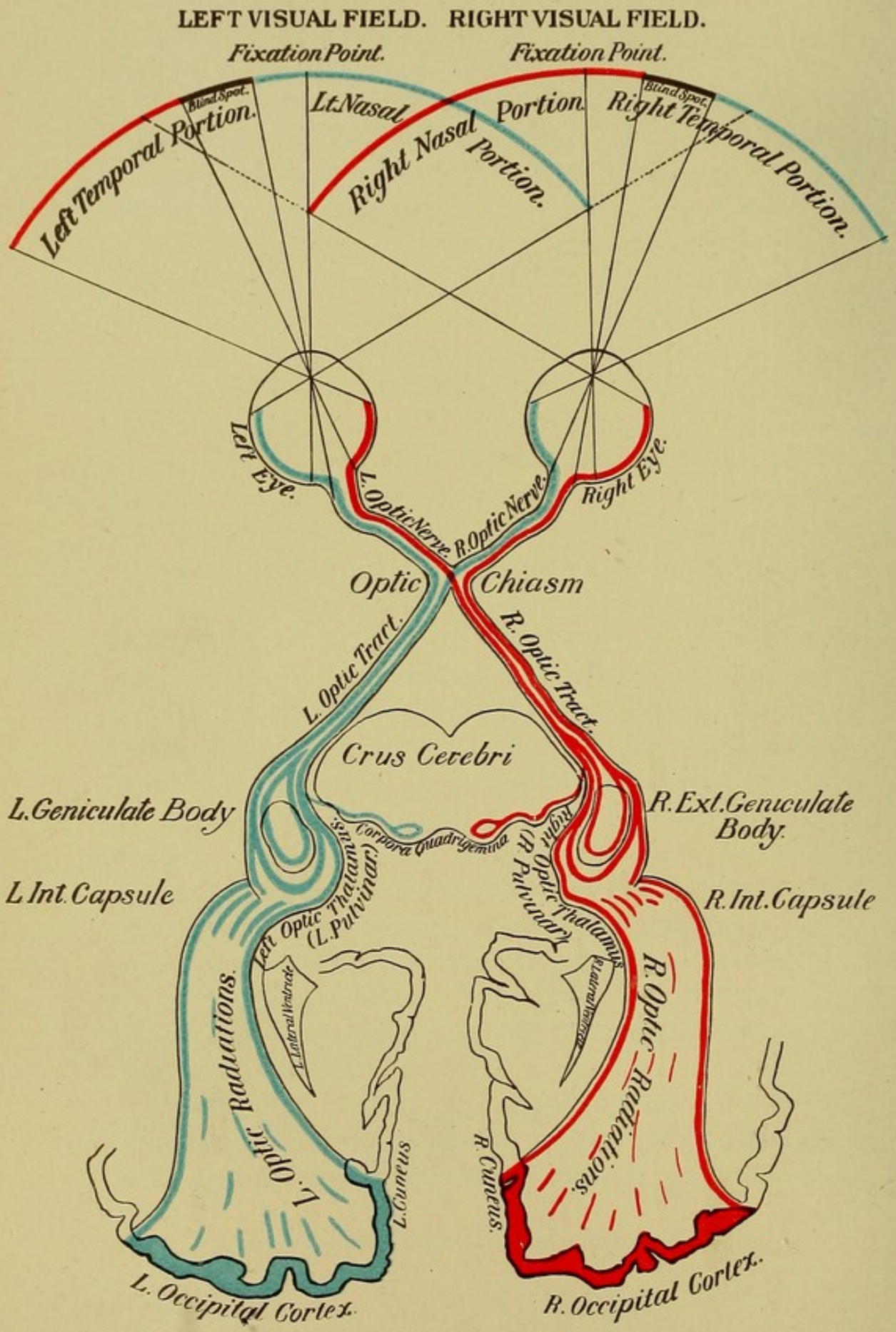
The patients are almost without exception males, and at or beyond middle life. With very rare exceptions they are smokers, and have smoked for many years, and a large number are also intemperate in alcohol. The exceptions occur chiefly in a very few patients in whom a similar kind of amblyopia is hereditary, is liable to affect the female as well as the male members, and may come on much earlier in life. The etiology of such cases is obscure, and in some few of them there is no evidence of heredity.

In the common cases it is now generally agreed that tobacco has a large share in the causation, and in the opinion of a number of observers it is the sole excitant. The direct influence of alcohol, and of the various causes of general exhaustion, such as anxiety, underfeeding, and general dissipation, is still to some extent an open question. See Chapter XXIII., Diabetes. My own opinion, based on the examination of a large number of cases, is that tobacco is the essential agent, and that the disuse or greatly diminished use of tobacco is the one essential measure of treatment. It is important to remember that the disease may come on when either the quantity or the strength of the tobacco is increased, or when the health fails and a quantity which was formerly well borne becomes excessive. Hence cases of *double central amblyopia* may, as a rule, except in the rare form above mentioned, be named *tobacco amblyopia*. The symmetry of tobacco amblyopia is not always precise, and it appears, in very rare cases, to be delayed.[1]

The prognosis is good if the patient come early, and if the failure have been comparatively quick. In such cases really perfect recovery may occur, and very great improve-

[1] J. Hutchinson, Jr.: Ophthalmic Hospital Reports, xi. 1886.

PLATE III.


LEFT VISUAL FIELD.
RIGHT VISUAL FIELD.
Fixation Point.
Fixation Point.
Blind Spot.
Blind Spot.
Left Temporal Portion.
Lt. Nasal Portion.
Right Nasal Portion.
Right Temporal Portion.
Left Eye.
L. Optic Nerve.
R. Optic Nerve.
Right Eye.
Optic Chiasm
L. Optic Tract.
R. Optic Tract.
Crus Cerebri
L. Geniculate Body
R. Ext. Geniculate Body.
L Int. Capsule
R. Int. Capsule
Corpora Quadrigemina
Left Optic Thalamus (L. Pulvinar)
Right Optic Thalamus (R. Pulvinar)
L. Optic Radiations.
R. Optic Radiations.
L. Lateral Ventricle
R. Lateral Ventricle
L. Cuneus
R. Cuneus.
L. Occipital Cortex.
R. Occipital Cortex.

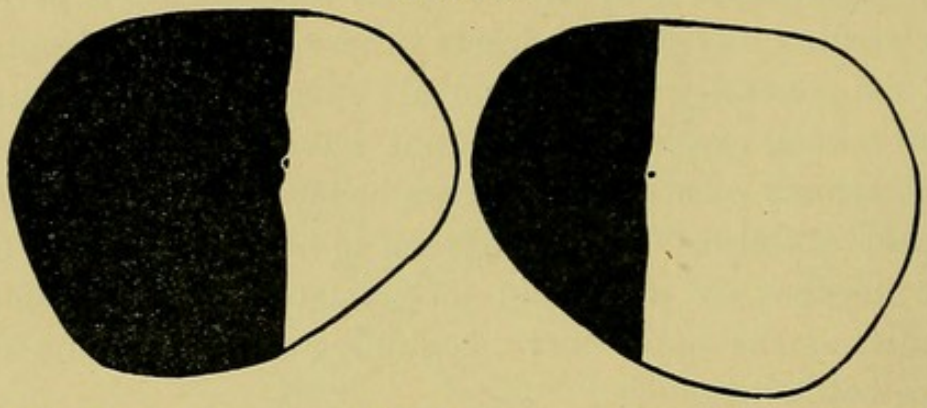
ment is the rule. In the more chronic cases, or cases where already the whole disk is pale, a moderate improvement, or even an arrest of progress, is all we can expect. If smoking be persisted in, no improvement takes place, and the amblyopia increases up to a certain point; but complete blindness very seldom if ever occurs. In the treatment, disuse of tobacco is the one thing essential. Relapse sometimes occurs if smoking be resumed. Drink should, of course, be moderated. It is usual to give strychnia, subcutaneously or by mouth, for a considerable period, but whether any medicine acts otherwise than by improving the general tone is doubtful; subcutaneous injections of strychnia, carefully carried out, have not given definite results in my own cases. Others believe that the constant current is useful. There is reason to believe that the disease depends on a chronic inflammation of the central bundles of the optic nerve, beginning at, or a short distance behind, the eye.[1]

Hemianopia, usually called *hemiopia*, denotes loss of half the field of vision. When uniocular the defect is seldom quite regular, and generally depends upon detachment of the retina or a very large retinal hemorrhage. It is usually binocular, and then indicates disease at or behind the optic chiasma. In the great majority of cases the R. or L. lateral half of each field is lost. Sometimes only a quarter of each field is lost. The line of separation between the blind and seeing halves is usually sharply defined and nearly straight, only deviating a degree or two at the fixation point, so as just to leave central vision intact over an area about corresponding to the fovea centralis. Fig. 105. In other cases the separating line is undulating, and a comparatively large central area of the field remains intact. The boundary between sight and

[1] Transactions Ophthalmic Society, vol. i. p. 124, and iii. p. 160.

blindness in hemianopia, though usually abrupt, is sometimes gradual. The retention of central vision over a considerable central area has been explained on the assumption that the y. s. area receives nerve-fibres from both optic tracts, and Bunge and others have lately found microscopical evidence that such is really the case; in cases like Fig. 105 the apparent deviation of the dividing line may perhaps be explained by the difficulty which the

FIG. 105.



Fields of vision in a case of L. homonymous lateral hemianopia. The dividing line comes within one or two degrees of the fixation point (shown by the central dot) in each eye. The lesion causing this hemianopia is probably in the optic tract, or not higher than the corpora geniculata.

patient has in keeping the eye perfectly fixed when the test object comes close to the centre. Loss of the R. half of each *field*, meaning loss of function of the L. half of each *retina*, points to disease of the L. optic tract[1] or its continuations, or of some part of the L. occipital lobe or angular gyrus. The hemiopic pupillary reaction (Wernicke) assists us in localizing the disease. If, when light is thrown on the blind half of the retina, the pupil contracts as well as when it is thrown on the seeing half in the two eyes, the lesion is in the cortex; but if it does not contract, the lesion is in the optic tract. Loss of the two nasal halves

[1] Because the L. optic tract consists chiefly of fibres which supply most of the L. half of each retina, those of them destined for the R. eye crossing over at the optic commissure.

is extremely rare. Loss of the two temporal halves (temporal hemianopia) points to disease at the anterior part of the chiasma. Even when hemianopia has lasted for years the optic disks seldom show any change. When the lateral hemianopia co-exists with hemiplegia the loss of sight is on the paralyzed side; "the patient cannot see to his paralyzed side" (Hughlings Jackson). If double hemiopia occurs, the patient is totally blind in both eyes. Another less common affection of sight, crossed amblyopia, is believed to be due to a lesion of a higher centre in the angular gyrus which presides in some degree over the whole of both fields of vision, but chiefly over that of the opposite eye. A unilateral lesion of this kind produces amblyopia with great contraction of the field of the opposite eye, and with some contraction of the field of the eye of the same side. The symptoms are much like those of hysterical amblyopia in one eye. If such a lesion were double, it would presumably produce a high degree of amblyopia, with contraction of the fields in both eyes, the activity of the pupils being retained. A few cases of hemianopia for colors alone have been recorded.[1]

Hysterical amblyopia and amaurosis take various forms, and real defect may be mixed up with feigning. In hysterical hemianæsthesia the eye on the affected side is sometimes defective or quite blind. In other cases of hysteria both sides are defective, but one worse than the other; there is concentric contraction of the visual fields, sometimes with, sometimes without, color-blindness, a varying degree of defective visual acuteness, and sight is often disproportionately bad by feeble light, hence the term "anæsthesia of the retina" is sometimes used. There may, however, be in addition irritative symptoms—watering, photophobia, and spasm of accommodation, and then the

[1] See exhaustive paper by Mackay: British Medical Journal, November 10, 1888.

term "hyperæsthesia retinæ" or "oculi" seems more appropriate. Amblyopia with the above characters has been known to follow a blow upon the eye affected which was so slight as not to cause the least ophthalmoscopic change; again, when one eye has been suddenly lost by wound or embolism a condition indistinguishable from hysterical blindness may rapidly come on in the other (compare *sympathetic irritation*). It is important to note that in hysterical amblyopia, even of high degree and long standing, the reflex action of the pupil, direct as well as indirect, is fully preserved, and the ophthalmoscopic appearances are quite normal. The prognosis is nearly always good, though recovery is sometimes slow, and relapses may occur. In some of the worst cases I have seen there has been considerable ametropia.

True hysterical amblyopia seems allied, from the ophthalmic standpoint, with a much larger and more important class, best epitomized by the term *asthenopia*, in which photophobia, irritability, and want of endurance of the ciliary muscle, *accommodative asthenopia*, or sometimes of the internal recti, *muscular asthenopia*, with some conjunctival irritability, are the main symptoms, acuteness of sight being usually perfect, and the refraction nearly or quite normal. Of the retinal, conjunctival, and muscular factors, any one may be more marked than the others, and it would seem that, given a certain state of the nervous system, which may be described as impressionable, or hyperæsthetic, over-stimulation of any one is liable to set up an over-sensitive state of the other two. These patients often complain also of dazzling pain at the back of the eyes, and headache or neuralgia in the head. All the symptoms are worse after the day's work, and sometimes on first waking in the morning, and they are liable to vary much with the health. Artificial light always aggravates them, because it is often flickering and insufficient,

but especially because it is hot. The symptoms often lasts for months or years, causing great discomfort and serious loss of time.

CAUSATION. The patients are seldom children or old people. Most are women, either young or not much past middle life, often very excitable, and often with feeble circulation. If men, they are emotional, fussy, and often hypochondriacal. Some cause, such as prolonged and intense application at needlework or reading, can often be traced, and in such cases the symptoms may come on so suddenly that the patient becomes within a few hours, or a day or two, quite incapacitated for reading. Sometimes bright colors, glittering things, or exposure to kitchen fire seems specially injurious. Or, again, there is a history of phlyctenular ophthalmia or superficial ulcers, which have left the fifth nerve permanently unstable. Accommodative asthenopia with hypermetropia or astigmatism is at the bottom of nearly all the cases in which vision is supposed to have been injured by railway and other accidents; the lowered tone caused by the shock is often more apparent in the ciliary muscle, because this muscle is in almost constant action and has no substitute.

TREATMENT. The refraction and the state of the internal recti should always be carefully tested, and any error corrected by lenses, which may often be combined with prisms, with their bases toward the nose. Plain colored glasses are sometimes useful. But glasses will not cure the disease, and we must not promise too much from their use. The patient may be assured that there is no ground for alarm, and that the symptoms will probably pass off sooner or later. He should be discouraged from thinking about his eyes, and he need seldom be quite idle. The artificial light used should be sufficient and steady (not flickering), and should be shaded to prevent the heat and light from striking directly on the eyes. Bathing the eyes freely

with cold water, and the occasional employment of weak astringent lotions, are useful, and cold air often acts beneficially. The eyes are often much better after a rest of a day or two. Outdoor exercise, and only moderate use of the eyes, therefore, should be enjoined. General measures must be taken according to the indications, especially in reference to any ovarian, uterine, or digestive troubles, or to sexual exhaustion in men.

Functional Diseases of the Retina.

Functional night-blindness (endemic nyctalopia)[1] is caused by temporary exhaustion of the retinal sensibility from prolonged exposure to diffused bright light. The circumstances under which it occurs usually imply not only great exposure to bright light, but lowered general nutrition, and probably some particular defect in diet. It often co-exists with scurvy. Sleeping with the face exposed to bright moonlight is believed to bring it on. It is most common in sailors after long tropical voyages under bad conditions, and in soldiers after long marching in bright sun. In some countries it prevails every year in Lent when no meat is eaten, and again in harvest-time. It is now but rarely endemic in our country, but scattered cases occur in springtime, especially in children, and it still occasionally prevails in large schools.

In this malady two little dry films, consisting of fatty or sebaceous matter and epithelial scales, often form on the conjunctiva at the inner and outer border of the cornea. Their meaning is obscure. A micro-organism, the *bacillus xerosis*, has been described as peculiar to this affection,

[1] Some confusion has arisen as to the use of the words *nyctalopia* and *hemeralopia;* they are used by Continental writers and those who follow them in a sense directly opposed to the common English use of them. It is better, therefore, to discard them for their English equivalents, *night-blindness* and *day-blindness.*

growing in the conjunctival film; its presence seems to be accidental. There are no ophthalmoscopic changes. This night-blindness is soon cured by protection from bright light and improvement of nutrition, and especially by cod-liver oil. That the affection is local in the eye is shown by the fact that darkening one eye with a bandage during the day has been found to restore its sight enough for the ensuing night's watch on board ship, the unprotected eye remaining as bad as ever.

Day-blindness (**hemeralopia**) occurs in certain cases of congenital amblyopia.

Colored vision is sometimes complained of, and red is the color usually noticed. Red vision (erythropsia) is most common some time after extraction of senile cataract, and is associated with fatigue; everything looks rosy-red, "as if there was a most beautiful sunset," as one patient said. Overworked, anxious, neurotic children sometimes complain that after reading or sewing "everything turns red," or "red and blue." I have not heard green or yellow mentioned. It has also been seen in women much exhausted by fasting.

Micropsia. Patients sometimes complain that objects look too small. When not due to insufficiency of accommodative power it is generally a symptom of disease of the outer layers of the retina, especially in the central region, and syphilitic retinitis is the most common cause. Both micropsia and its opposite, megalopsia, are sometimes seen in hysterical amblyopia.

By **muscæ volitantes** are understood small dots, rings, threads, etc., which move about in the field of vision, but do not actually cross the fixation point, and never interfere with sight. They are most easily seen against the sky, or a bright background, such as the microscope field. They depend upon minute changes in the vitreous, which are present in nearly all eyes, though in much greater

quantity in some than others. They vary, or seem to vary, greatly with the health and state of the circulation, but are of no real importance. They are most abundant and troublesome in myopic eyes.

Diplopia. See Chapter XXI.; also pp. 379 and 198 for Uniocular Diplopia.

For affections of sight in Megrim and Heart Disease, see Chapter XXII.

Malingering. Patients now and then pretend defect or blindness of one or both eyes, or exaggerate an existing defect, or sometimes secretly use atropine in order to dim the sight. The imposture is generally evident enough from other circumstances, but detection is occasionally very difficult. Malingering and intentional injuries of the eye are very rare here, but common in countries where the conscription is in force.

The pretended defect of sight is usually confined to one eye. If the patient be in reality using both eyes, a prism held before one, by preference "the blind" one, will produce double vision. The stereoscope, and also colored glasses, may be made very useful in detecting imposture. Another test, when only moderate defect is asserted, is to try the eye with various weak glasses, and note whether the replies are consistent; very probably a flat glass or a weak concave may be said to "improve" or "magnify" very much. Again, atropine may be put into the *sound* eye, and when it has fully acted the patient be asked to read small print; if he reads easily with both eyes open, the imposture is clear, for he must be reading with the so-called "blind" eye. If absolute blindness of one eye be asserted, the state of the pupil will be of much help, unless the patient have used atropine; for if its direct reflex action be good, the retina and nerve cannot be much diseased, but as to this point compare Hysterical Amblyopia, p. 277.

Pretended defect of both eyes is more difficult to expose, and, indeed, it may be impossible to absolutely convict the patient if he be intelligent and instructed. The state of the pupils, of the visual fields, and of color perception are among the best tests.

Priestley Smith has recently suggested the use of a prism which the malingerer will involuntarily overcome by moving the eye before which it is placed, alternately holding the prism before the eye, and removing it. If there is good vision, the eye will be seen to move back and forth to avoid diplopia, which the prism would otherwise cause. If the eye be really blind, no such movement will occur.

Color-blindness may be congenital or acquired. When acquired it is symptomatic of disease of the optic nerve, or, as for example in hysterical amblyopia, of some affection of the visual centre.

Congenital color-blindness is not often found unless looked for. According to recent and extended researches in various countries, a proportion varying from about 3 to 5 per cent. of the males are color-blind in greater or less degree, and it appears to be more common in the lower than in the upper classes. These facts show the importance of carefully testing all men whose employment renders good perception of color indispensable, such as railway signalmen and sailors. Color-blindness is usually partial —*i. e.*, for only one color or one pair of complimentary colors, but is occasionally total. The most common form is that in which pure green is confused with various shades of gray and of red (red-green blindness); blindness for blue and yellow is very rare. The blindness may be incomplete, perception of very pale or very dark red or green —*e. g.*, being enfeebled, while bright red and green are well recognized; or it may be complete for all shades and tints of those colors. Congenital color-blindness is very often hereditary, but nothing further is known of its cause.

It is very rare in women (0.2 per cent.). The acuteness of vision—*i. e.*, perception of form—is normal. Both eyes are affected.[1]

The detection of color-blindness, either congenital or acquired, is easy if, in making the examination, we bear in mind the two points already referred to at p. 57, viz.: (1) Many persons with perfect color *perception* know very little of the *names* of colors, and appear color-blind if asked to name them; (2) the really color-blind often do not know of their defect, having learned to compensate for it by attention to differences of shade and texture. Thus a signalman may be color-blind for red and green; yet he may, as a rule, correctly distinguish the green from the red light, because one appears to him "brighter" than the other. The quickest and best way of avoiding these sources of error has been mentioned at p. 57. A certain standard color is given to the patient without being named, and he is asked to choose from the whole mass of skeins of wool all that appear to him of nearly the same color and shade—no two being really quite alike. If, for example, he cannot distinguish green from red, he will place the green test-skein side by side with various shades of gray and red. Wilful concealment of color-blindness is impossible under this test if a sufficient number of shades be used.

As it is necessary to detect slight as well as high degrees, the first or preliminary test should consist of very pale colors, and a pale pure green is to be taken as the test No. 1 (see plate in the Appendix); Nos. 1 to 5 are liable to be confused with this color. For ascertaining whether the defect be of high degree or not, stronger colors are then used; a bright rose color—*e. g.*, II. *a*, may be confused with blue, purple, green, or gray of corresponding

[1] But on this point further research is needed.

depth (Nos. 6 to 9); and a scarlet, II. *b*, with various shades and tints of brown and green (Nos. 10 to 13).

It may here be noted that the visual field is not of the same size for all colors, Fig. 33, green and red having the smallest fields, and that the perception of all colors is, like perception of form, sharpest at the centre of the field. With diminished illumination some colors are less easily perceived than others, red being the first to disappear, and the blue persisting longest—*i. e.*., being perceived under the lowest illumination; but in dull light the colors are not confused, as in true color-blindness. In congenital color-blindness, as we have seen, red-green blindness is the most common form; and in cases of amblyopia from commencing atrophy of the optic nerve, green and red are almost always the first colors to fail, blue remaining last.

CHAPTER XVI.

DISEASES OF THE VITREOUS.

The vitreous humor is nourished by the vessels of the ciliary body, retina, and optic disk, and is probably influenced by the state of the choroid also; and in most cases disease of the vitreous is associated with, and dependent on, disease of one or other of the structures named.

Thus, in connection with the various surrounding morbid processes, the vitreous may be the seat of inflammation, acute or chronic, general or local, and of hemorrhage. It may also degenerate, especially in old age; its cells and solid parts, undergoing fatty change, become visible as opacities, while its general bulk becomes too fluid. The only alteration that we can directly prove in the vitreous during life is loss of transparency from the presence of opacities moving or more rarely fixed in it, but according as such opacities move quickly or slowly we infer that the humor itself is, or is not, more fluid than in health.

Opacities in the vitreous may take the form of large, dense masses, or of membranes like muslin, crape, "bees' wings" of wine, bands, knotted strings, or isolated dots; and they may be either recent, or the remains of long antecedent exudation, hemorrhage, or degeneration, or newly-formed bloodvessels. Again, the vitreous may become uniformly misty, owing to the diffusion of numberless dots, "dust-like" opacities, which need careful focussing by direct examination with a convex lens (about + 12 D.) behind the mirror, to be separately seen.

Opacities in the vitreous are usually detected, with great

ease, by direct ophthalmoscopic examination at about 12″ from the patient, but are generally situated too far forward —*i. e.*, too far within the focus of the lens system—to be seen clearly at a very short distance without a + lens behind the mirror. If the patient move his eye sharply and freely from side to side and from above downward, the opacities will be seen against the red ground, as dark figures which continue to move after the eye has come to rest; they are thus at once distinguished from opacities in the cornea or lens, or from dimly seen spots of pigment at the fundus, which stop when the eye stops. The opacities in the vitreous move, just as solid particles and film move in a bottle after the bottle has been shaken; the quickness and freedom of their movement in the one case as in the other depending very much on the consistence of the fluid. When the opacities pass across the field quickly and make wide movements, we may be sure that there is *synchysis* or fluidity of the vitreous humor; if they move very lazily, its consistence is probably normal; if only one or two opacities be present they may only come into view now and then. Moving opacities in the vitreous obscure the fundus both to the direct and indirect ophthalmoscopic examination, in proportion to their size, density, and position; a few isolated dots scarcely affect the brightness of the ophthalmoscopic image.

The opacities may lie quite in the cortex of the vitreous and be anchored at the fundus, so as to have but little movement. Such opacities, generally single, are found lying over or near to the disk, and may be the result either of inflammation or of hemorrhage; they are often membranous, more rarely globular, and not perfectly opaque. Such an opacity should be suspected when, by indirect ophthalmoscopic examination, a localized haze or blurring of some part of the disk or its neighborhood is noticed. The opacity must then be searched for by the direct

method, the patient's eye being at rest; by altering the distance from the patient, or by turning on various convex lenses (or concave, if the eye be very highly myopic) the opacity will come sharply into view. The patient's refraction must be approximately known in order to make this examination properly. Densely opaque white membranes may also form over the disk or upon the retina, the nature and situation of which are diagnosed in the same way.

Diffused haziness of the vitreous causes a corresponding degree of dimness of outline and darkening of the details of the fundus, as if these were seen through a thin smoke. The disk, in particular, appears red, without really being so. Much the same appearances are caused by diffused haze of the cornea or lens, but the presence of these changes will, of course, have been excluded by focal illumination. There are even cases of vitreous disease where no details can be seen, even by careful examination, though plenty of light reaches and returns from the fundus. In these the light is scattered by innumerable little particles, each of which is transparent, so that the light, without being absorbed, is distorted and broken up, as in passing through ground-glass or white fog, or a partial mixture of fluids of different densities, such as glycerin and water. This fine general haze is found chiefly in syphilitic choroido-retinitis, in which infiltration of the vitreous with cells is known to occur. It is not always easy, nor indeed possible, to distinguish with certainty between diffuse haze of the vitreous and diffuse haze of the retina.

Crystals of cholesterin sometimes form in a fluid vitreous, and are seen with bright illumination as minute, dancing, golden spangles, when the eye moves about, *sparkling synchysis*. They proportionately obscure the fundus. Large opacities just behind the lens may be seen by focal light in their natural colors. In rare cases of choroido-retinitis,

minute growths, consisting chiefly of bloodvessels, form on the retina, and project into the vitreous; they are rather curiosities than of practical importance.

Parasites (**cysticercus cellulosæ**) occasionally come to rest in the eye, and in development penetrate into the vitreous; they are rarely seen in England, but are comparatively common in some parts of Germany. Very rarely a foreign body may be visible in the vitreous.

The following are the conditions in which disease of the vitreous is most commonly found:

1. Myopia of high degree and old standing; the opacities move very freely, showing fluidity of the humor, and are sharply defined. They are often the result of former hemorrhage.

2. After severe blows, causing hemorrhage from the vessels of the choroid or ciliary body. When recent and situated near the back of the lens the blood can often be seen by focal light; if very abundant it so darkens the interior of the eye that nothing whatever can be seen with the mirror.

3. After perforating wounds. The opacity will be blood if the case be quite recent. Lymph or pus in the vitreous gives a yellow or greenish-yellow color, easily seen by focal light, or even by daylight, and usually most dense toward the position of the wound.

4. In rare cases large hemorrhages into the vitreous occur spontaneously in healthy eyes, with hemorrhages into the retina (not to be confused with retinitis hæmorrhagica, p. 244). Relapses often occur, and detachment of retina may ensue. The subjects are generally young adult males liable to epistaxis, constipation, and irregularity of circulation (Eales); gout may have some influence (Hutchinson). This affection seems sometimes to be related to the form of choroiditis referred to at p. 227.

In all of the above cases detachment of the retina is

likely to occur sooner or later, and if both be present, the differential diagnosis may be difficult.

5. Syphilitic choroiditis and retinitis. There is often diffuse haze, in addition to large, slowly floating opacities. The change here is due to inflammation, and the opacities may entirely disappear under treatment. These are the cases in which new vessels in the vitreous are most common.

6. Some cases of cyclitis and cyclo-iritis. The opacities are inflammatory.

7. In the early stage of sympathetic ophthalmitis. The opacities are inflammatory.

8. In various cases of old disease of choroid, usually in old persons, and without proof of syphilis. No doubt many of these indicate former choroidal hemorrhages.

9. Cases occur in which no cause, either local or general, can be assigned for the presence of opacities in the vitreous.

CHAPTER XVII.

GLAUCOMA.

In this peculiar and very serious disease the characteristic objective symptom is increased tightness of the eye-capsule, sclerotic and cornea, "increased tension;" all the characteristic features of the disease depend upon this. The disease is much more common after middle life, when the sclerotic becomes less distensible than before; and it is more common in hypermetropic eyes, where the sclerotic is thick, than in myopic eyes, where it is thinned by elongation of the globe.

Glaucoma may be primary, coming on in an eye apparently healthy, or the subject of some disease, such as senile cataract, which has no influence on the glaucoma; or it may be secondary, caused by some still active disease of the eye, or by conditions left after some previous disease, such as iritis. It is always important and seldom difficult to distinguish between primary and secondary glaucoma.

Glaucoma differs in severity and rate of progress from the most acute to the most chronic and insidious form; but in every form it is a progressive disease, and unless checked by treatment goes on to permanent blindness. The disease is very often symmetrical, attacking the second eye after a varying interval.

It is customary and useful to speak of glaucoma as either acute, subacute, or chronic. But many intermediate forms are found, and the same eye may, at different stages in its history, pass through each of the three conditions. We may, indeed, here observe that acute and subacute out-

bursts are generally preceded by a so-called "premonitory" stage, in which the symptoms are not only chronic and mild, but remittent; the intervals of remission becoming shorter and shorter, till at length the attacks become continuous, and the glaucomatous state is fully established. Rapid increase of presbyopia (Chapter XX.), shown by the need for a frequent change of spectacles, is a common premonitory sign, though it is often overlooked.

Chronic glaucoma sets in with a cloudiness of sight, or "fog," varying in density and often clearing off entirely for days or even weeks, "premonitory stage." But in some cases the failure progresses without remissions from first to last. During the attacks of "fog," artificial lights are seen surrounded by colored rings, "rainbows" or "halos," due to haze of the cornea, which are to be distinguished from those due to mucus on the cornea. The attacks of fog are often noticed only after long use of the eyes, as in the evening or when exhausted, the sight being better in the early part of the day and after food. Even when the sight has become permanently cloudy, complete recovery no longer occurring between the attacks, variations of sight still form a marked feature. There is no congestion, and neuralgic pain, though not uncommon, is often entirely wanting. The disease has to be distinguished from incipient nuclear cataract, disease of the optic nerve, syphilitic retinitis, and attacks of megrim.

If we see the patient during one of the brief early fits of cloudy sight, or after the fog has settled down permanently, the following changes will be found: a greater or less defect of sight, not remedied by glasses, is present in one eye, or if in both, more in one than the other; the pupil is a little larger and less active than normal; the anterior chamber may be shallow, and there is usually slight dulness of the eye from steaminess of cornea, or haze of the aqueous humor, and some engorgement of the large per-

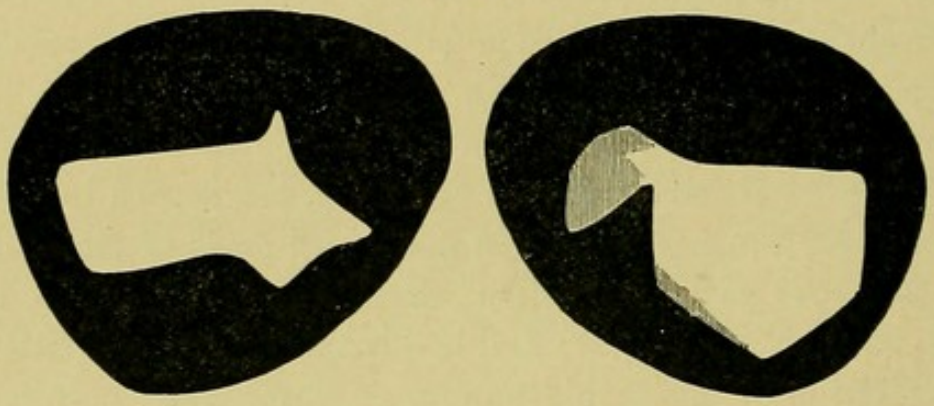
forating vessels situated at a little distance from the cornea, Figs. 23 and 25; the tension is somewhat increased, usually about + 1, p. 46; and the field of vision may be contracted, especially on the nasal side. The optic disk will be found normal, pale, or sometimes congested in early cases; pale and cupped all over at a later stage. There may be spontaneous pulsation of all the vessels on the disk; or the arteries, if not pulsating spontaneously, will do so on *very slight* pressure on the eyeball. If the case be of old standing, the tension will often be much increased, the pupil dilated and sluggish, though not motionless, the lens hazy, the field of vision much contracted, Fig. 106, acuteness of vision extremely defective, the cornea in some cases clear, in others dull. In nearly all cases of glaucoma the temporal part of the field, nasal part of the retina, retains its function longest; and in advanced cases the patient will often show this by his manner or statements; occasionally the field becomes extremely contracted before central vision fails. In some few cases of simple glaucoma scotomata appear at the central parts of the field without contraction.

An eye in which the above symptoms have set in may progress to total blindness in the course of months or several years without a single "inflammatory" symptom, without either pain or redness—*chronic painless glaucoma* (*simple glaucoma*); and since the lens often becomes partially opaque and of a grayish or greenish hue, cases of chronic glaucoma are sometimes mistaken for senile cataract.

But more commonly, in the course of a chronic case, periods of pain and congestion occur, with more rapid failure of sight; or the disease sets in with "inflammatory" symptoms at once. In these cases of *subacute glaucoma*, besides the symptoms named above, we find dusky, reticulated congestion of the small and large episcleral

vessels in the ciliary region, Fig. 25, with pain referred to the eye, the side of the head, or of the nose, and rapid failure of sight. The increase of tension, steaminess, and partial anæsthesia of the cornea, the enlarged and sluggish pupil, and the shallowness of the anterior chamber, are all more marked than is usual in chronic cases, and the media are too hazy to allow a good ophthalmoscopic examination.

FIG. 106.



Irregular contraction of R. and L. fields of vision in chronic glaucoma; from two different cases. The black parts show complete loss; the shaded area shows partial loss. Each field remains best in the outer part. Compare with Figs. 102 and 103.

These symptoms, ending after a few weeks or months in complete blindness, may remain at about the same height for months after that event, with slight variations, the eye gradually settling down into a permanent state of severe, but chronic, non-inflammatory glaucomatous tension. Short attacks of subacute glaucoma, with intervals of perfect recovery, sometimes occur, *remittent glaucoma;* permanent glaucoma usually supervenes.

Acute glaucoma (**inflammatory or congestive glaucoma**) differs from the other forms only in suddenness of onset, rapidity of loss of sight, and severity of congestion and pain. The congestion, both arterial and venous, is intense; in extreme cases the lids and conjunctiva are swollen, and there is photophobia, so that the case may

be mistaken for an acute ophthalmia. All the specific signs of glaucoma are intensified; the pupil considerably dilated and motionless to light, the cornea very steamy, the anterior chamber very shallow, and tension + 2 or 3. Sight will fall in a day or two down to the power of only counting fingers, or to mere perception of light, and if the case have lasted a week or two, even p. l. is usually abolished. The pain is very severe in the eye, temple, back of the head, and down the nose; not infrequently it is so bad as to cause vomiting, and many a case has been mistaken for a "bilious attack" with a "cold in the eye," for "neuralgia in the head," or "rheumatic ophthalmia." Some cases, however, though very acute, are mild and remit spontaneously; but these, like the ones mentioned in the preceding paragraph, often pass on into the severe type now described.

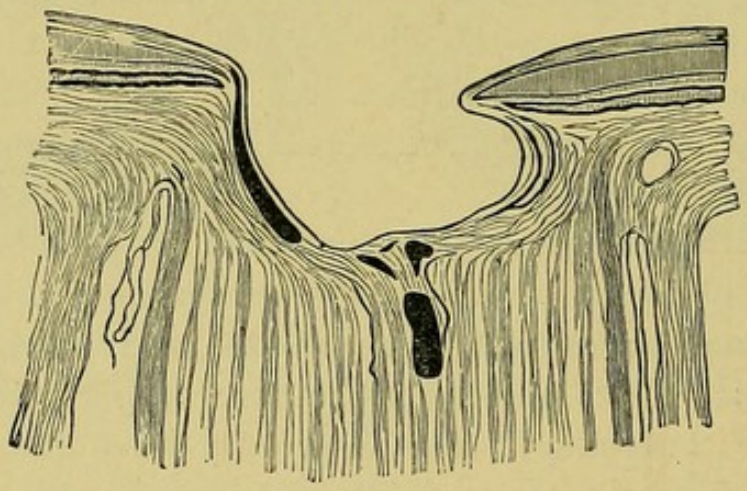
Absolute glaucoma is glaucoma that has gone on to permanent blindness. Such an eye continues to display the tension and other signs of the disease, and remains liable to attacks of pain and congestion for varying periods, but in many "absolute" cases, especially when the original attack has been acute, changes occur sooner or later, leading to staphylomata, cataract, atrophy of iris, and finally to softening and shrinking of the globe.

As a rule glaucoma runs the same course in the second eye as in the first, but sometimes it will be chronic in one and acute or subacute in the other.

Explanation of the symptoms. The causes which produce the temporary attacks or "premonitory symptoms" lead, if continued, to atrophy of the inner layers of the retina and of the disk, and to consequent blindness. The increase of tension damages the retina both by direct compression and by impeding its circulation, the latter being probably the more important factor in the early stages. If the media be clear enough to allow a good

view, the retinal arteries are seen to be narrow, and often pulsating spontaneously, and the veins engorged. The periphery of the retina suffers first and most often from this lowering of arterial blood-supply, and hence probably the contraction of the visual field; but the inner layers of the retina, over its whole extent, suffer if the pressure be kept up (1) from this same insufficiency of arterial blood, and the changes, including hemorrhage, which follow impeded venous outflow; (2) from direct compression of the retina; (3) from stretching and atrophy

FIG. 107.

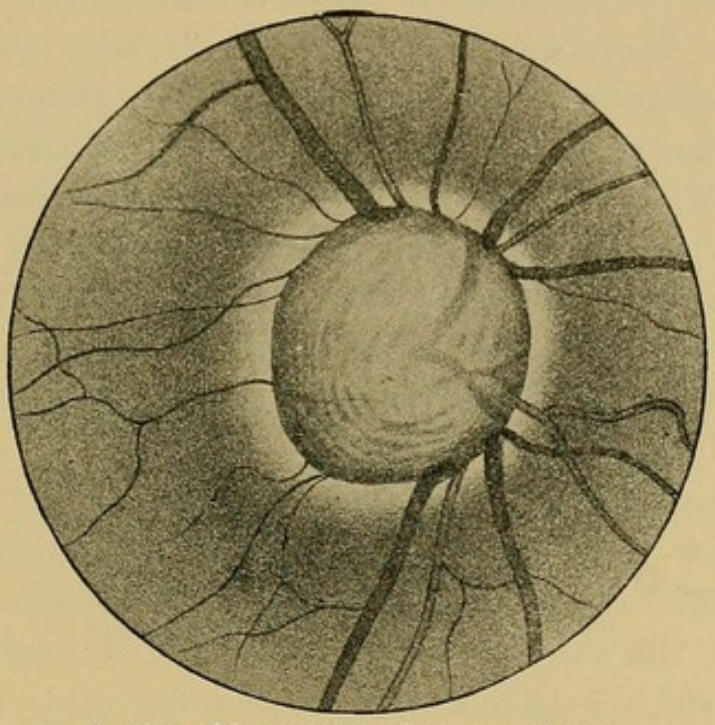


Section of very deep glaucoma cup. Compare Fig. 40.

of the nerve-fibres on the disk. The floor of the disk, *lamina cribrosa*, being the weakest part of the eye-capsule, is slowly pressed backward, the nerve-fibres being dragged down, displaced, and finally atrophied; the direct pressure on the nerve-fibres, as they bend over the edge of the disk, helps in the same process. Hence finally the disk becomes not only atrophied, but hollowed out, Fig. 107, into the well-known "glaucomatous cup." This cup, when deep, has an overhanging edge, because the border of the disk is smaller at the level of the choroid than at the level of the *lamina cribrosa;* its sides are quite steep even when the cup is shallow, Fig. 108.

With the ophthalmoscope this cupping is shown by a sudden bending of the vessels just within the border of the

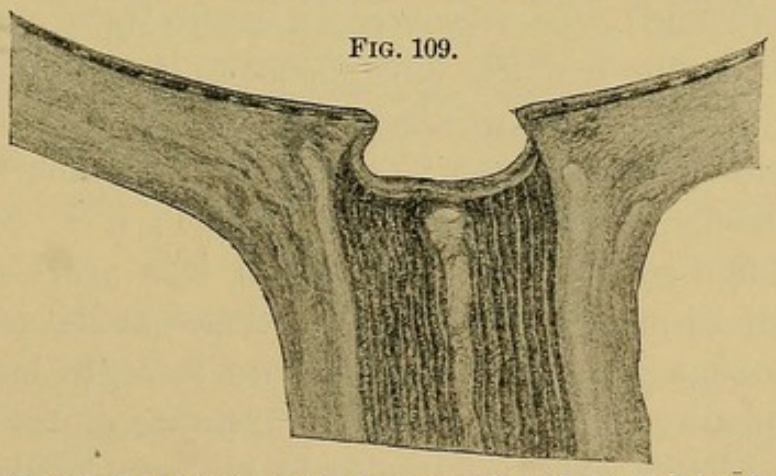
FIG. 108.



Section of less advanced glaucoma cup.

disk, where they look darker because foreshortened; if the cup be deep, they may disappear beneath its edge, to reappear on its floor, where they have a lighter shade, Fig. 109.

FIG. 109.



Ophthalmoscopic appearance of deep cupping of the disk in glaucoma. × about 15. (Altered from LIEBREICH.)

The vessels seldom all bend with equal abruptness, some parts of the disk being more deeply hollowed than others,

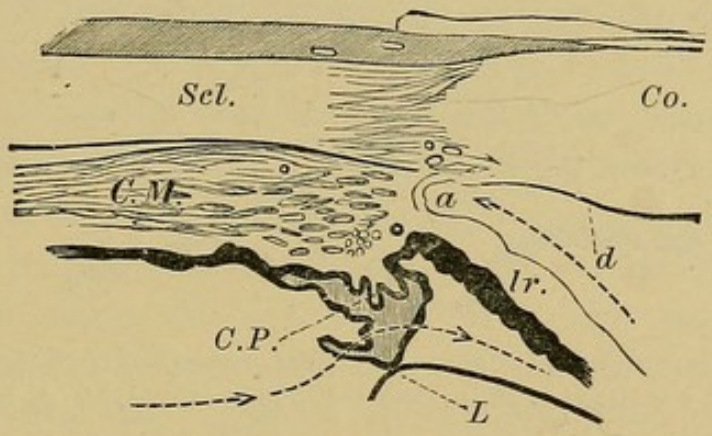
or some of the vessels spanning over the interval instead of hugging the wall of the cup. Increase of tension must be maintained for several months to produce cupping recognizable by the ophthalmoscope. When recent acute glaucoma has been cured by operation, the disk, though not cupped, often becomes rather hazy and very pale. Although usually the excavation extends from the first over the whole surface of the disk, it appears sometimes to begin at the thinnest part, the physiological pit, and spread centrifugally toward the border. A deep cup is sometimes partly filled up by fibrous tissue, the result of chronic inflammation, and its true dimensions are not then appreciable by the ophthalmoscope.

The shallowness of the anterior chamber is probably due to advance of the lens; it is by no means a constant symptom. Compression of the ciliary nerves accounts, in early cases, for the sluggish and usually dilated pupil, and for the corneal anæsthesia. In old-standing cases the iris is often atrophied and shrunken to a narrow rim; in uncomplicated glaucoma iritic adhesions are never seen. The corneal changes depend partly on "steaminess" of the epithelium, partly upon haze of the corneal tissue from œdema (Fuchs). In recent cases, especially if acute, the aqueous humor and the lens appear to become somewhat turbid. In old cases, as already stated, the lens often becomes slowly cataractous. There is some doubt whether the vitreous becomes hazy in glaucoma; it is certainly very seldom so when the cornea and lens are clear, and the point cannot be settled when these media are hazy. The internal pressure tends, in acute cases, to make the globe spherical, by reducing the curvature of the cornea to that of the sclerotic; it also in all cases weakens the accommodation, at first by pressing on the ciliary nerves, later by causing atrophy of the ciliary muscle; these facts together explain the rapid decrease of refractive power

(*i. e.*, rapid onset or increase of presbyopia) which is sometimes noticed by the patient. The choroidal circulation is obstructed by the increase of pressure, and in severe glaucoma, especially of old standing, the *anterior ciliary veins*, forming the episcleral plexus, Figs. 23 and 27, as well as the arteries, Fig. 26, become very much enlarged.

Mechanism of Glaucoma. The increased tension is due to excess of fluid in the eyeball. Impeded escape is probably the chief cause of this excess, and recent research

Fig. 110.

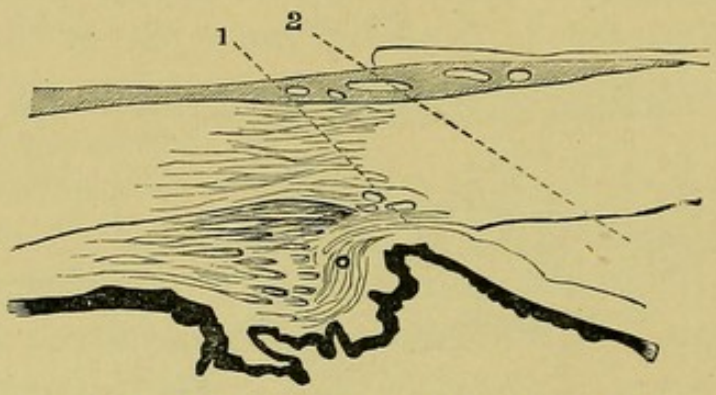


Section through the ciliary region in a healthy human eye. *Co.*, cornea; *Scl.*, sclerotic; *C. M.*, ciliary muscle; *C. P.*, two ciliary processes, one larger than the other; *Ir.*, iris; *L.*, the marginal part of the crystalline lens; *a*, angle of anterior chamber; *d*, membrane of Descemet, which ceases (as such) before reaching the angle, *a*. The dotted line shows the course probably taken by fluid from the anterior part of the vitreous into the posterior aqueous chamber, where it is augmented by aqueous humor secreted by the anterior part of the ciliary process, thence through the pupil (not shown) into the anterior aqueous chamber, to an angle, *a*. Suspensory ligament of lens not shown. × 10.

has proved that changes are present in nearly all glaucomatous eyes, which must lessen or prevent the normal outflow. But increased secretion and internal vascular congestion undoubtedly play an important part in certain cases. Some authorities have attributed the phenomena of glaucoma to vasomotor changes in the size of the blood-vessels, but such hypotheses are wanting in proof. Both

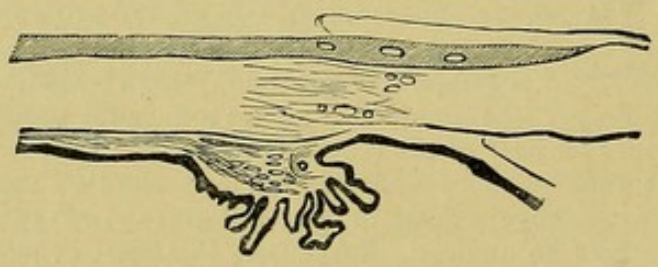
conditions would have most effect when the sclerotic was most unyielding—*i. e.*, in old age and in hypermetropic eyes. It is probable that there is a constant movement of fluid from the vitreous humor through the suspensory ligament of the lens, and also from the anterior part of the ciliary processes, into the anterior chamber, as shown by the dotted line in Fig. 110. The fluid escapes from the anterior chamber into the lymphatics and perhaps into the

FIG. 111.



Ciliary region from a case of acute glaucoma of one month's duration. 1 and 2, situations of iridectomy wounds in two cases. × 10.

FIG. 112.



Ciliary region in chronic glaucoma of three years' standing. × 10.

veins of the sclerotic, through the meshes of the *ligamentum pectinatum* (*Fontana's spaces*), which close the angle *a* (*filtration angle*); and it has been proved that very little fluid can pass through any other part of the cornea. In glaucoma the angle *a* is nearly always closed, in recent cases by contact, in old cases by permanent cohesion, between the periphery of the iris and the cornea, Figs. 111 and 112.

No complete explanation of this advance of the iris has yet been given. Adolf Weber holds that the ciliary processes becoming swollen from various causes, push the iris forward, and so start the glaucomatous state. Priestley Smith[1] believes that the primary obstruction is at the narrow chink between the edge of the lens and the tips of the ciliary processes, "circumlental space," and that the block may depend upon one or more of three factors —increase in the size of the lens due to advancing years,[2] abnormal smallness of the ciliary area, as in hypermetropia, and abnormal enlargement of the ciliary processes. Obstruction of this space leads to rise of pressure in the vitreous, followed by advance of the lens and ciliary processes against the base of the iris, and consequent closure of the angle. Brailey holds that a chronic inflammation of the ciliary muscle and processes, and of the iris, quickly passing on to atrophic shrinking, leads to narrowing of the angle and initial rise of tension;[3] in a later paper, however, he agrees to some extent with the view of Weber, above referred to.[4] Cases of chronic glaucoma have been seen in which the iris was congenitally absent; in some of these cases the angle of the anterior chamber has been found blocked by the rudimentary iris.

But there are cases which show that the matter is not always so simple. Stilling, of Strasburg, contended that the waste fluids escape by the central canal of the vitreous into the optic nerve, and partly also by filtration through the circumpapillary portion of the sclerotic, and that a sclerosis of these parts, by diminishing their permeability, leads to glaucoma; Brailey[5] states from pathological re-

[1] Priestley Smith: Transactions Ophthalmic Society, vol. vi. 1886.

[2] The increase in the size of the lens as age advances has been proved beyond doubt by Priestley Smith's researches. Ibid., vol. iii. 1883.

[3] Brailey: Ophthalmic Hospital Reports, 1880, vol. x., pp. 14, 89. 93.

[4] Ibid., 1881, p. 282.

[5] Ibid., pp. 86, 277, 282.

search that inflammation of the optic nerve is always present quite early in glaucoma, and that it precedes the increased tension; ophthalmoscopic examination in certain cases lends support to this statement.[1] It may be added, in support of these views, that in some cases of glaucoma the angle of the anterior chamber remains freely open, and that the ophthalmoscopical appearances of glaucoma are occasionally seen without increase of T. For other causes, see Secondary Glaucoma, p. 308.

An over-supply of fluid affects the tension differently in different cases. Congestion and ordinary inflammations of the retina and uveal tract do not cause glaucoma, and dilatation of the arteries by vasomotor paralysis is said to be accompanied by diminished tension. But tumors in, and even upon, the eye often give rise to secondary glaucoma, and probably the active congestion and transudation of fluid and small cells, which occur near to a quickly growing tumor, are the chief factors; certainly the glaucoma stands in no constant relation either to the size or position of the tumor. A relation is observed in some cases between glaucoma and neuralgia of the fifth nerve, and T. is said to be lowered in paralysis of this nerve. Probably the pain acts by causing associated congestion, and thus setting up glaucoma in a predisposed eye.

General and Diathetic Causes. In an eye predisposed, by the changes above mentioned in the ciliary region, any cause of congestion may precipitate an acute attack. Congestion of the eyes in connection with disturbances of the general circulation from heart disease, bronchitis, or portal engorgement, or due to loss of sleep from gout, neuralgia, worry, etc., or caused by the over-use of presbyopic eyes without suitable glasses, or by a blow, or prolonged ophthalmoscopic examination, or exposure to

[1] Nettleship: St. Thomas's Hospital Reports, vol. xiv.

cold wind, may all bring it about. Atropine has sometimes caused an attack, because, by lessening the width, it increases the thickness of the iris, and so crowds it into the angle of the anterior chamber. Iridectomy on one eye occasionally sets up acute glaucoma in the other, probably by causing general excitement and disturbance, and it is now customary to use eserine as a preventive in the second eye after iridectomy in the first. Glaucoma is uncommon before the age of forty, and is most frequent between fifty-five and sixty-five;[1] the rare cases seen in young adults and children are generally chronic and often associated with other changes in the eyes, particularly myopia. Acute cases are often dated from a period of overwork of the eyes, or want of sleep, as from sitting up, nursing, etc. Patients who have had glaucoma in one eye should be emphatically warned as to the danger of over-using the eyes, or of working without proper glasses, and against dietetic errors. Primary glaucoma is, according to the latest statistics,[2] as a whole, rather more common in women than men; and while the acute (congestive) forms are much more common in women, very chronic glaucoma are rather more common in men.

TREATMENT. Iridectomy, or an equivalent operation, is, with very few exceptions, the only curative treatment. Eserine or pilocarpine (gr. ½–ij to ℥j) used locally, however, diminishes the tension in acute glaucoma, and a few attacks seem to have been permanently cured by it. But although seldom really curative, eserine is of great temporary value in cases where an operation has to be deferred. It has little or no effect on the tension unless it cause marked contraction of the pupil. Eserine acts (1) by stretching the iris and drawing it away from the angle

[1] Statistics of 1000 cases collected by Priestley Smith, loc. cit., 1886. Gallenga (Turin), in 330 cases, finds the frequency greatest between sixty and seventy.

[2] Priestley Smith: loc. cit., 1886; in 1000 cases, 569 women and 431 men.

[3] Zentmayer and Posey: Archives of Ophthalmology, vol. xxiv., No. 3, 1895.

of the anterior chamber; (2) by the contraction of the ciliary muscle which it causes, the meshes of the tissue bounding this angle are more widely opened. Eserine causes congestion of the ciliary processes, and probably this explains why, if it do not soon relieve, it sometimes aggravates the symptoms. It is of use chiefly in recent, and especially in acute cases; a solution of half a grain or a grain of the sulphate to the ounce is to be used about every two hours and continued if relief be obtained. If in a few hours it increase the pain and do not lessen the T. it should be abandoned. The pain in acute cases may be much relieved by leeching, warmth to the eye, derivative treatment, such as purgation and hot foot-baths, and soporifics. Cocaine is used with eserine by some surgeons, and seems to increase its efficacy.

Iridectomy cures glaucoma by permanently reducing the tension to the normal or nearly normal degree. It is found that the best results are obtained if—(1) the path of the incision lie in the sclerotic from 1 to 2 mm. from the apparent corneal border, Fig. 111; (2) the wound be large, allowing removal of about a fifth of the iris; (3) the iris be removed quite up to its ciliary attachment, which is best done by first cutting one end of the drawn-out loop of iris, then tearing it from its ciliary attachment along the whole extent of the wound, and cutting through the other end separately. See Operation. Puncture of the sclerotic behind the ciliary region has been recommended by Priestley Smith to relieve the tension in the vitreous chamber before proceeding to the iridectomy, or in cases where after iridectomy the tension in the vitreous chamber still remains abnormally high. Evacuation of the aqueous humor by paracentesis of the anterior chamber gives only temporary relief.

A mere wound in the sclerotic, differing but little in position and extent from that made for iridectomy, is sufficient to relieve + T., and to cure some cases of glaucoma

permanently, and this operation, *subconjunctival sclerotomy*, was largely adopted by some operators a few years ago. Iridectomy, however, has held its ground as the more effectual operation. Sclerotomy is open to objection: (1) because the position and length of the wound are not perfectly under control; if too far forward and too short it is ineffectual, if too far back and too long there is risk of wounding the ciliary processes and getting hemorrhage into the vitreous; even shrinking of the operated eye and sympathetic inflammation of the other have occurred; (2) because the iris may prolapse into the wound and need removal, and the operation then becomes an iridectomy; (3) when the anterior chamber is very shallow, sclerotomy cannot be supposed to aid the exit of fluid so much as the removal of a piece of the iris.

Several other operations, the principle of which is to make a puncture at the sclero-corneal junction, have been tried, but have not gained general confidence.

Whichever operation be employed in glaucoma, the formation of the operation scar in the sclerotic is certainly a most important factor.

Iridectomy in acute glaucoma no doubt acts at first by removing a portion of the iris from the blocked angle, Fig. 99, and thus allowing the normal escape of fluid. Some high authorities hold, however, that its permanent effect is due to the formation at the seat of the wound of a layer of tissue more pervious to the eye-fluids than the sclerotic "filtration-scar;" an iridectomy for glaucoma which heals slowly is at any rate believed to be more favorable than one which heals immediately—*i. e.*, with no new tissue, and a slight bulging of the scar is held by some surgeons to be rather desirable than otherwise. That a mere sclerotomy may be sufficient points in the same direction. Such a porous scar never forms if the incision be in the cornea.

An operation, usually iridectomy, is to be done in all

cases of acute and subacute glaucoma, whether there be great pain or not, so long as some sight still remains, and even if all p. l. be lost, provided that the blindness be of only a few days' duration. Even if the eye be permanently quite blind, iridectomy or sclerotomy is sometimes preferable to excision of the globe for the relief of pain.

Chronic "simple" glaucoma should, in my opinion, always, if possible, be operated upon early, as soon as the diagnosis is certain and before the field is much damaged; the prognosis is then fairly good. In advanced chronic glaucoma, when the field has become much contracted, visual acuteness much lowered, and the disk pale and considerably cupped, the rule is less clear, for it is well known that the effect of operation in such cases is far from constant. But as no other treatment is of use, and iridectomy is certainly often beneficial, it should usually be performed, especially if the disease affect both eyes. The patient's prospect of life must be allowed for in chronic glaucoma; if he be old and feeble, life may end before the disease have progressed to blindness.

There is often difficulty in deciding upon the best course in the so-called "premonitory" stage, which consists, in truth, of transient attacks of slight glaucoma. When it is clear that attacks of temporary mistiness and rainbows are glaucomatous, and that they are getting more frequent, iridectomy should seldom be deferred; but if the patient can be seen at short intervals, eserine should have a fair trial before operation is resorted to. It is to be remembered that iridectomy done when sight is still good may, by allowing spherical aberration and causing corneal astigmatism, increase the defect; and this, though not of necessity a contraindication, must be taken into account.

Prognosis. The prognosis after operation is, in general terms, better in proportion as the disease is acute and recent. If operated on within a few days of the onset of

acute symptoms, provided that fingers can still be counted at the time of operation, sight is often restored to the state in which it was at the onset—*i. e.*, if the disease be recent nearly perfect sight will be restored. Even in cases combining the maximum of acuteness and severity, in which vision has for the last few days been reduced to mere p. l., the operation is often successful in restoring some degree of useful sight. But the prognosis is not always so favorable in acute glaucoma, especially if the patient's health be much broken down; and if there be, as is by no means uncommon, evidence that sight had been already damaged by chronic glaucoma before the acute attack set in, the prognosis must be guarded. In simple chronic glaucoma we can only hope as a rule to stop the disease where it is and prevent the sight from getting worse.

The full effect of the operation is not seen for several weeks, though a marked immediate effect is produced in acute cases. In cases of long standing T. may remain permanently rather + after operation, without bad effect, provided it be very much less than before the operation; the eye tissues can in some degree adapt themselves to increased pressure.

A second iridectomy in the opposite direction, or a sclerotomy, should be done if T., having been reduced to normal, or very slightly +, after the first operation, rise definitely, and be accompanied by a return of other symptoms; but several weeks should generally elapse, for slight waves of glaucomatous tension may occur before the eye has fully recovered from the first operation, and these may often be relieved by other means. Cases which relapse definitely, or which steadily get worse after the first operation, are always very grave, and the second operation must not be confidently expected to succeed. If after iridectomy in acute glaucoma the symptoms are not relieved, even for a time, or become worse, some complication is to

be suspected, such as hemorrhage from the retina or choroid, or a tumor. See Secondary Glaucoma.

Other Treatment. If we are obliged to delay the operation, the other means mentioned at p. 303 should be prescribed, including eserine. The diet should, as a rule, be liberal, unless the patient be plethoric. It is very important to ensure sound sleep and mental calm. After the operation, until the eye has become quiet, all causes likely to induce congestion must be carefully avoided, such as use of the eyes, stooping or straining, and prolonged ophthalmoscopic examination. Atropine must never be used. We should be on the alert for the earliest symptoms in the second eye after operation on the first, and the use of eserine may be advisable as a prophylactic.

In a few cases of very chronic or subacute character, with great increase of T., iridectomy seems to aggravate the disease, being followed not even by temporary benefit, but by persistence of + T., increased irritability, and still further deterioration of sight, *glaucoma malignum*. Perhaps the tilting forward of the lens, which sometimes follows iridectomy, may account for the result.

Glaucoma may occur independently in cataractous eyes, and in eyes from which the lens has been extracted, with or without iridectomy.

Secondary glaucoma may be acute or chronic, according as it is a consequence of active disease or of sequelæ. It may be caused by circular iritic synechia with bulging of the iris. Various forms of chronic irido-keratitis and irido-choroiditis, especially the sympathetic form, are liable to be accompanied by it; in the former it may be due to choking of the spaces of Fontana by inflammatory products, and perhaps to excessive secretion from the ciliary processes; in the sympathetic disease, to total posterior synechia. It may follow perforation of the cornea with large anterior synechia. The eye often becomes temporarily

glaucomatous in the course of traumatic cataract from the pressure of the swollen lens on the iris and ciliary processes, especially in patients past middle life. In none of these cases is there much danger of mistaking secondary for idiopathic glaucoma.

But secondary glaucoma may result from various deeper changes. When the lens is dislocated, either behind or in front of the iris, it often sets up glaucoma, sometimes of a very severe type, apparently by pressing on the ciliary processes or iris. There is generally the history of a blow; and in posterior dislocation, even if the edge of the displaced lens cannot be seen, the iris is usually tremulous, and its surface concave or flat at one part, while bulging or prominent at another. If we are sure that a lens dislocated into the vitreous is causing the symptoms, it should be extracted with a scoop (see Operations); and if lying in the anterior chamber should also usually be removed. If the eye becomes glaucomatous immediately after a severe blow the condition of the lens may not be ascertainable, and then an iridectomy must be done and the eye be watched; vitreous is very likely to escape at the operation if there be dislocation of the lens, for the latter condition implies rupture of the suspensory ligament. Hemorrhage into an eye whose retina is detached—*e. g.*, in high degrees of myopia, may give rise to acute glaucoma with severe pain. A glaucomatous attack generally occurs during the growth of an intraocular tumor. It is often impossible to distinguish such a case, in an adult, from one of idiopathic glaucoma of the same severity and standing; for even if the lens be not opaque—and it often is so—the other media will probably be too hazy to allow an ophthalmoscopic examination: the growth itself is usually of a dark color, and both idiopathic glaucoma and choroidal sarcoma are diseases of advanced life. In almost every case, however, the glaucoma will be "absolute," and will be known to have been so for

weeks or months, and there will also be the negative fact that the fellow-eye shows no signs of glaucoma. If a glaucomatous eye, which has been absolutely blind for several months, remain painful and congested, and its media too opaque for ophthalmoscopic examination, it should be excised as likely to contain a tumor. Tumors in the eyes of children also cause secondary glaucoma, but there is seldom any difficulty in making the diagnosis; the patient is far below the age for primary glaucoma, and the growth is usually conspicuous from its whitish color. Secondary glaucoma now and then supervenes in cases of albuminuric retinitis, and of embolism or thrombosis of the retinal vessels, and in cases of retinal hemorrhage from other causes, *hemorrhagic glaucoma.* In glaucoma with hemorrhage the diagnosis can sometimes be completed only after an unsuccessful operation has shown that the case is not a simple one.

CHAPTER XVIII.

TUMORS AND NEW-GROWTHS OF THE EYEBALL AND CONJUNCTIVA.

A. Tumors and Growths of the Conjunctiva and Front of the Eyeball.

Cauliflower warts with narrow pedicles like those on the glans penis, but flattened like a cock's-comb by pressure, are sometimes seen on the ocular and palpebral conjunctiva. Each wart with a small portion of healthy conjunctiva around its pedicle must be snipped off, or the growth is likely to recur.

Tuberculosis of the conjunctiva is found in the form of small gray miliary granulations in the conjunctiva of the upper lid; in late stages the surface becomes ulcerated, ragged, and uneven, and the eyeball itself may be attacked; the gland in front of the ear at the same time frequently becomes enlarged and suppurates. The treatment should be repeated free scraping with a sharp spoon, either with or without cauterization, to remove the tuberculous nodules as they appear. It is scarcely necessary to make a distinction between this affection and lupus, which is of the same nature, but which usually attacks the conjunctiva by extension from the skin.

The eyelid, especially the tarsus, is now and then the seat of diffused gummatous inflammation in the tertiary stage of syphilis. The infiltration gives rise to a hard, indolent swelling of the whole lid, *syphilitic tarsitis.* Chancres and tertiary syphilitic ulcers may occur on the lids.

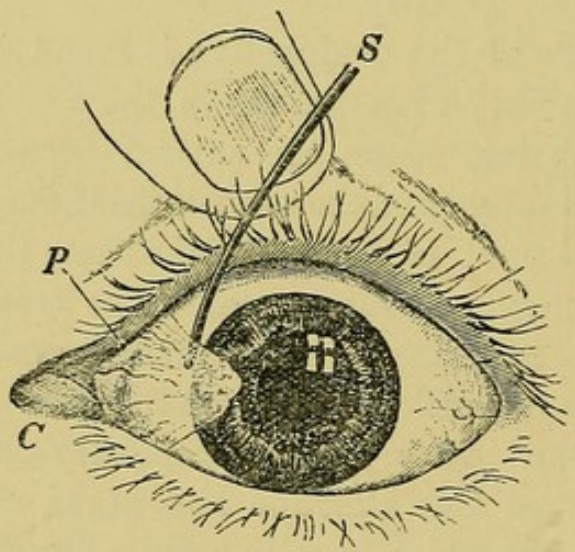
Papilloma of the caruncle and semilunar fold is of rare

occurrence, and takes the form of a pinkish cauliflower-like mass, which readily bleeds. Extirpation of the growth should be thorough, as it manifests a strong tendency to recur. Adenoma, primary sarcoma, and carcinoma of the caruncle also occur.

Pinguecula, a yellowish spot, looking like adipose tissue in the conjunctiva, close to the inner or outer edge of the cornea, consists of thickened conjunctiva and subconjunctival tissue, and contains no fat. It is most common in old people and in those whose eyes are exposed to local irritants. Though of no consequence, advice is often asked about it.

Pterygium is a triangular patch of thickened ocular conjunctiva, the apex of which encroaches upon the cornea;

FIG. 113.



Pterygium. (FUCHS.)

it is almost always seated on the exposed part of the eye. It varies much in area, thickness, and vascularity, and though usually stationary may be progressive. It is to be distinguished from opacity of the cornea, and from the cicatricial band, symblepharon, which often forms between lid and globe after burns or wounds of the conjunctiva. It is rarely seen except in those who have spent some years

in hot countries. The best treatment is, after dissecting up the growth, to double it inward upon itself, drawing its apex into the chink between sclerotic and conjunctiva by means of a deep suture, which is brought out again near the caruncle; or to transplant the growth into a cleft in the conjunctiva below the cornea: excision or ligature is less effectual; it is important to bring the healthy conjunctiva over the wound by sutures after removal of the pterygium. Adhesion of swollen conjunctiva to a marginal ulcer of cornea is the starting-point of pterygium, or it may gradually extend from the edge of a pinguecula (Fuchs).

Small thin cysts, sometimes elongated and beaded, with clear, watery contents, are not uncommon in the ocular conjunctiva near to one of the canthi. They are formed by distention of valved lymphatic trunks.

Dermoid tumors (solid) of the eyeball are less frequently seen than the cystic dermoids of the eyebrow. They are whitish, smooth, hemispherical, and firm. They generally lie in the palpebral fissure, and are either wholly conjunctival and movable, or partly corneal and fixed. They are solid, and hairs may grow from their surface. They may be combined with other congenital anomalies of the eye or lids. The corneal portion of such a tumor cannot always be perfectly removed.

The swelling in some cases of *episcleritis,* syphilitic or not, may be mistaken for a tumor. A few cases of innocent tumor on the edge of the cornea have been described as fibroma; it is not certain that some of these may not have been chronic gummata.

Moles or patches of pigmentation of the ocular conjunctiva are sometimes seen; as a rule they are of no importance, but in later life they sometimes become sarcomatous.

A congenital **fibro-fatty growth** sometimes occurs in the form of a yellowish, lobulated, tongue-like protrusion be-

tween the lid and the globe, and usually at the outer and upper side of the orbit.

Cystic tumors may be met with beneath the palpebral conjunctiva. The very rare form known as *dacryops* is a bluish tumor caused by occlusion and distention of a duct of the lachrymal gland; but other cystic conjunctival tumors are met with which cannot be so explained.

Fibrous and even **bony tumors** are occasionally seen in the substance of the upper lid, perhaps starting from the tarsus; in one case a tooth was removed from the lower lid by Carver (Nagel, p. 432), and soft *polypoid growths* have been met with in the sulcus between lid and globe.

Malignant tumors arise much less commonly on the front of the eye than in the choroid or retina. They may be either epithelial or sarcomatous. An injury is often stated to be the cause of the growth.

Epithelioma may begin on the ocular conjunctiva, in which case it remains movable, or at the sclero-corneal junction, when it quickly encroaches on the cornea, infiltrates its superficial layers, and becomes fixed. It may be pigmented. When such a growth is not seen until late, it may perhaps be as large as a walnut, may cover or surround the cornea, and present a papillary or lobulated surface. The glands in front of the ear may be enlarged.

Sarcoma in this region may or may not be pigmented. It generally arises at the sclero-corneal junction, and when small the conjunctiva is traceable over the growth. But in advanced cases it may be impossible from the clinical features to diagnose the nature of a tumor in this part.

Movable tumors, epithelioma, not involving the cornea, may be cut off, but are very likely to recur; and recurrence is still more likely in the case of growths fixed to the cornea or sclerotic. Removal of the eyeball at an early date, especially in the case of sarcomata, is the best course in the majority of cases.

The lachrymal sac is occasionally the seat of new growth, or of tubercle which may be mistaken for chronic mucocele.

B. Intraocular Tumors.

By far the most common forms are glioma of the retina and sarcoma of the choroid.

Glioma of the retina is a disease of infancy or early childhood, the patients being generally under three years old when first brought for treatment; it may, however, be present at birth, and is said occasionally to begin as late as the eleventh or twelfth year. Glioma is very soft, composed of small round cells which grow from the granule layers of the retina, and it either grows outward, causing detachment of the retina, or inward into the vitreous; often several more or less separate lobules are present. It often fills the eyeball in a few months, and then spreads by contact to the choroid and to the sclerotic and orbit. It is especially prone to travel back along the optic nerve to the brain; and it may cause secondary deposits in the brain and in the scalp, and more rarely in distant parts. If the eye be removed before either the optic nerve or the orbital tissues are infiltrated, the cure is radical; but in the more numerous cases, where the patient is not seen till what may be called, clinically, the second stage (see below), a fatal return in the orbit or within the skull is the rule. Glioma sometimes occurs in both eyes, and in several children of the same parents.

The earliest symptom is a shining, whitish appearance deep in the eye, and the eye is soon noticed to be blind; as there is neither pain nor redness, advice is seldom sought at this stage. T. is n. or rather —. When the peculiar appearance has become very striking, or if the eye becomes painful, the child is brought to be seen. In this (the second) stage there is generally some congestion of the scleral

vessels, and a white, pink, or yellowish reflection from behind the lens (which remains clear), steaminess of the cornea, mydriasis, T. +, anterior chamber shallow and of uniform depth; there may be enlargement or prominence of the eyeball. On examination by focal light some vessels can generally be seen on the whitish background, and white specks, indicating degeneration, are sometimes present.

In young children the above appearances are sometimes simulated by inflammatory changes in the vitreous, with detachment of the retina, the result of spontaneously arrested severe iridochoroiditis.

Sarcoma of the choroid and **ciliary body** is a growth of late or middle life, being rarely seen below the age of thirty-five. The majority of these tumors are pigmented (melanotic), some being quite black, others mottled or streaked. A few are free from pigment. Some are spindle-celled or mixed, others composed of round cells; some are truly alveolar, but in many specimens there is very little connective-tissue stroma, and no very defined arrangement of the cells. These tumors are moderately firm, but friable; some are very vascular, and hemorrhages often occur into them. The tumor grows from a broad base, and usually forms a well-defined rounded prominence, pushing the retina before it; blood or serous fluid is effused round its base, so that the retinal detachment is more extensive than the tumor. These tumors often grow slowly so long as they are wholly contained within the eye, and several years may elapse before the growth passes out of the eye and invades the orbit. Orbital infection does not usually occur till the globe is filled to distention by the growth; but it may happen much earlier, the cells travelling out along the sheaths of the perforating bloodvessels and producing large extraocular growths, while the primary intraocular tumor is still quite small. The lymphatic glands do

not enlarge, but there is great danger of secondary growths in distant parts, especially in the liver, a risk not entirely absent even when the eye tumor is small. Hence early removal of the globe is of the utmost importance, and a good, though not too confident, prognosis may be given when the optic nerve and tissues of the orbit show no signs of disease.

Metastatic growths. In nearly every case malignant tumor of the choroid is primary, but it is important to know that growths may occur here secondary to those in other parts of the body; in one case, quoted by Manz, both eyes were affected, the original growth being cancer of the breast.

Symptoms and Course. If the case be seen early, when defect of sight is the only symptom, the tumor can often be seen and recognized by its well-defined, rounded outline, some folds of detached retina often being visible near it; the pupil, cornea, and tension will probably be natural. When the tumor orginates in the central region the sight is immediately affected, and the patient seeks advice very early; the differential diagnosis then lies between localized plastic choroiditis and tumor. In tumor there is often some detachment of the retina at or near the area of the disease, but there is no evidence of retinitis, and no patches of black pigment about the swelling. By ophthalmoscopic estimation the diseased area is found to be more or less raised. An inflammatory exudation of similar size commonly causes haze of the neighboring retina, and opacities in the vitreous; if of some weeks' duration, part of it will usually have become absorbed, leaving exposed sclerotic with accumulations of pigment. Sooner or later the tumor in its growth sets up symptoms of acute or subacute glaucoma, and sometimes iritis; subsequently secondary cataract forms. It is in this glaucomatous (second) stage that relief is usually sought. Unless some part of the tumor happen to be visible out-

side the sclerotic, or project into the anterior chamber, a positive diagnosis will often now be impossible, owing to the opacity of the media; although by exclusion we may often arrive at great probability. If the eye be left alone, or iridectomy be performed, glaucomatous attacks and pain will recur, and the eye will enlarge and gradually be disorganized by the increasing growth, which will then quickly fill the orbit and fungate. But sometimes a deceptive period of quiet follows the glaucomatous attack; even decided shrinking and softening of the eye may occur; but the growth will sooner or later make a fresh start and become apparent. It is chiefly in very old patients that this slow course is noticed. Sarcoma is especially likely to form in eyes previously injured, or already shrunken from disease.

Thus it is apparent that in a majority of cases of choroidal tumor we can only guess at the truth. We suspect a tumor and urge excision in the following cases: 1. When an eye that has been for some time failing or blind from deep-seated disease becomes painful, congested, and glaucomatous (there being no glaucoma of the other eye), and particularly if there be secondary cataract. 2. Similar eyes with normal or diminished tension are best excised as possibly containing tumor. 3. In extensive detachment of retina confined to one eye, without history of injury or evidence of myopia, the patient should be warned, or the eye excised, according to circumstances.

In all cases of suspected glioma or sarcoma the eye should be opened at once, and if a tumor be found, the cut end of the optic nerve of the excised eye should be carefully looked at; if this be pigmented or thickened, another piece should be at once removed, and the orbit searched by the finger for evidence of growth; the surface of the eye should also be carefully examined for external growths. When infection of the nerve or orbit is sus-

pected, the orbit should be cleared out and chloride of zinc paste applied.

Tumors of the iris are rare. Melanotic as well as unpigmented sarcomata are occasionally met with.[1] The definite development of melano-sarcoma of the iris has been known to be preceded for many years by an apparently innocent pigmented spot on the iris. In eyes blind and degenerated after iridocyclitis, the uveal pigment may increase in amount, and creep round the pupillary border to the anterior surface of the iris; these areas of new pigment might be mistaken for melanotic growths. Sebaceous or epithelial tumors are also seen; they are nearly always the result of transplantation of epithelium, or of a hair, into the iris through a perforating wound of the cornea; they are frequently cystic, implantation cysts. In rare cases cystic tumors with thin walls are formed between the layers, or connected with the posterior surface of the iris, particularly in eyes which have been operated on or otherwise injured.

Diffuse sarcoma of iris. Sarcoma of the iris may be white or pigmented: it usually takes the form of a single large prominent growth. I have twice seen a sarcoma of the iris take the form of a diffused thickening, with a mottled or tortoise-shell aspect; such a diffuse form is more difficult to diagnose, and probably more dangerous, if left alone, than a definite tumor.

Cases of disease of the iris are seen from time to time, the special feature of which is the presence of one or more nodular growths, usually of small size; iritis is generally present. It is often impossible to determine the nature of the growth until the case has been watched, or microscopical examination or inoculation experiments have been

[1] A well-reported case, with numerous references, is given by Little, in Trans. Ophth. Soc., vol. iii. 1883.

made. These cases, which have often been described as granuloma of the iris, are certainly sometimes tubercle, sometimes chronic gummata, sometimes part of a severe so-called serous iritis, and sometimes the nature of the growth is doubtful. Inoculation of tuberculous material into the anterior chamber of rabbits has repeatedly been followed by the formation of multiple nodules, similar in appearance to those in some of these cases, and some of the growths in human cases have given the microscopical reactions of true tubercle. The disease is probably tubercular when the growths are multiple, non-vascular, and gray, especially when accompanied by enlarged glands in the patient, or a family history of tubercle.

Large masses of confluent tubercle occasionally form in the choroid or other parts of the uveal tract, leading to disorganization of the eye, with mixed symptoms of intraocular growth and inflammation. As it is probable that this ocular tubercle may be a source of general tuberculosis, excision of the eye is the best course in any doubtful case where it is clear that the eye is lost.

The cornea is much less liable to tubercular infiltration than the iris, but small growths have been observed in it, both as the result of inoculation and in the course of spontaneous tubercle of the iris.

C. Tumors of the Orbit. See Chapter XIX.

CHAPTER XIX.

INJURIES, DISEASES, AND TUMORS OF THE ORBIT.

1. Contusion and concussion injuries. Bruising of the eyelids from direct blows—"black eye"—may usually with care be distinguished from the deeper extravasation following fracture of the walls of the orbit. In ordinary "black eye" the ecchymosis comes very quickly and remains superficial, and, if it affect either the palpebral or ocular conjunctiva, does not pass far back. The ecchymosis following fracture of the orbital plate of the frontal bone comes more gradually, is deep-seated, often entirely beneath, rather than in, the skin and conjunctiva, diminishes in density toward the front and borders of the lids, and, when considerable, causes proptosis. But if a fracture involve the rim of the orbit, the above characters are likely to be mixed, and therefore misleading. Wasting of the adipose tissue of the orbit, and consequent sinking back of the eye, sometimes follow severe blows, with much extravasation of blood (enophthalmos).

Fracture of the inner wall of the orbit into the nose, the sinuses opening into it, or the nasal duct, is often followed by *emphysema of the orbital cellular tissue.* This can occur only when the mucous membrane is torn. The emphysema comes on quickly from "blowing the nose," and is shown by a soft, whitish, doughy swelling of the lids, which crepitates finely under the finger; the globe is more or less protruded and its movements limited. The emphysema disappears in a few days if the lids be kept bandaged. These fractures are usually caused by blows over the inner

angle of the orbit, but occasionally by blows on the malar region.

Partial ptosis is an occasional result of blows upon the upper lid. It is generally accompanied by paralysis of accommodation and dilatation of the pupil, and it seldom lasts more than a few weeks. Ocular paralysis following injury to head. See Chapter XXI.

2. **Orbital abscess** and **orbital cellulitis** may follow injuries, but their origin is often obscure. Cellulitis may spread to the orbit from the face in erysipelas, from the throat in severe tonsillitis, or from the socket of an inflamed tooth. Diffused acute inflammation of the cellular tissue is difficult to distinguish from acute orbital abscess, since in both there are the signs of deep inflammation, with displacement of the eye and limitation of its movements, chemosis of the conjunctiva, and brawny swelling and redness of the lids. An acute abscess soon points between the globe and some part of the rim of the orbit, but even in cellulitis the swelling may be greater at some one part, and give rise to a feeling deceptively like fluctuation.

Orbital abscess may be so chronic as to simulate a solid tumor until the pus nears the surface; even then an exploratory incision may be needed to set the question at rest. Abscess of the orbit, whether acute or chronic, is very often the result of periostitis, and a large surface of bare bone is often found with the probe.

In acute cases, as soon as fluctuation is certain, an incision is to be made with a narrow, straight knife, generally through the skin, or, if practicable, through the conjunctiva. Chronic cases of doubtful nature may be watched for a time. It may be necessary to go deeply into the orbit, either with the knife, probe, or dressing forceps, before matter is reached. A drainage-tube should be inserted if the abscess be deep. The proptosis does not always disappear when the abscess is opened; it may in-

crease owing to hemorrhage, and there may be much thickening of the tissues. Sight may be injured or lost by stretching of, or pressure on, the optic nerve, and the cornea may lose sensation, and ulcerate from damage to the ciliary nerves behind the globe.

Thrombosis of the cavernous sinus, which may result from several causes, produces local symptoms which it is difficult, often impossible, to distinguish from those of cellulitis beginning in or limited to the orbit. The thrombosis, however, often spreads to the other cavernous sinus and the other orbit; and in any case it produces the gravest head symptoms, which, as a rule, end fatally in a short time.[1]

3. **Wounds.** Wounds of the *eyelids* need no special treatment beyond very careful apposition by sutures, sometimes with a small harelip pin, so as to secure primary and accurate union. Lacerated wounds of the ocular conjunctiva, if extensive, need a few fine sutures, and they seldom lead to any deformity. When a rectus tendon has been torn through I have never succeeded in getting the ends to unite.

Penetrating wounds through the lids or conjunctiva, which pass deeply into the orbit, may be much more serious than they appear at first sight, since the wounding body may have caused fracture of the orbit and damage to the brain membranes, or a piece of the wounding instrument may have been broken off and lie embedded in the roomy cavity of the orbit, without at first exciting disturbance or causing displacement of the eye. Some extraordinary cases are on record[2] in which very large foreign bodies have lain in the orbit for a long time undetected. The optic nerve is occasionally torn across with-

[1] An able paper on this little-known subject has been communicated to the Ophthalmological Society by Dr. Sidney Coupland, October, 1886.

[2] In Mr. Lawson's well-known treatise and elsewhere.

out damage to the globe. Every wound of the eyelids or conjunctiva should, therefore, be carefully explored with the probe, and, whenever possible, the instrument which caused the wound should be examined.

When a foreign body is suspected or known to be firmly embedded, and is not removable through the original wound, it is generally best to divide the outer canthus, and prolong the incision into the conjunctiva; in some cases an incision through the skin over the margin of the orbit, at the situation of the foreign body, will be preferable. Single shot, embedded and causing no symptoms, should not be interferred with unless they can be easily reached.

Wounds of the orbit, by gunshot or other explosives, when extensive and caused by numerous shots or fragments of sand, gravel, etc., driven into the tissues, are of course serious, particularly if the eyeball itself be injured. Such injuries may cause tetanus.

Tumors of the Orbit.

A tumor of any notable size in the orbit always causes protrusion of the eye (proptosis), with or without lateral displacement and limitation of its movement. As a rule, there are no inflammatory symptoms. An exact diagnosis of the seat, attachments, and nature of an orbital tumor is, of course, often impossible before operating; and it may be further observed that there has occasionally been great difficulty in deciding whether the symptoms pointed to a tumor, or to some form of chronic hypertrophy of cellular tissue or quiet gummatous inflammation.

A tumor in the orbit may originate in some of the loose orbital tissues, in the lachrymal gland, in the periosteum, upon or within the eyeball, or from the optic nerve; or it may have encroached upon the orbit from one of the neigh-

boring cavities. Fluctuating tumors in the orbit may be cystic or ill-defined, and may or may not pulsate. Solid tumors in the orbit may be movable, or be fixed by broad attachments to the wall of the cavity. Sight is often damaged or destroyed in the corresponding eye by compression or infiltration of the optic nerve.

1. **Distention of the frontal sinus** by retained mucus causes a well-marked, fixed, usually very chronic swelling, not adherent to the skin, at the upper inner angle of the orbit above the *tendo oculi*. Hard at first, it fluctuates when the bony wall has been absorbed. Its course is usually slow, but acute suppuration may supervene, and the swelling be mistaken for a lachrymal abscess (p. 97). There is generally a remote history of injury. The aim of treatment is to re-establish the opening, closed probably as the result of fracture, between the floor of the sinus and the nose. The most prominent part of the swelling is freely opened; a curved probe is then passed, if possible, from the sinus through the infundibulum into the nose; if the opening has been completely closed, it is sometimes necessary to perforate the base of the sinus by a trocar. A seton or drainage-tube is then passed through the hole, brought out at the nostril, and must be worn for several weeks or months. Cases of the same nature are sometimes seen in which the swelling is at a lower level and further back in the orbit; they are not connected with the frontal sinus, but are probably due to distention of some of the cavities of the ethmoid.

2. Pedunculated *ivory exostoses* sometimes grow from the walls of the same sinus or its neighborhood; beginning early in life, they increase very slowly, cause absorption of their containing walls, and often in the end undergo spontaneous necrosis and fall out. Their removal while still fixed is very difficult and dangerous, owing to the proximity of the dura mater.

3. Tumors encroaching on one or both orbits from the base of the skull, the antrum, the nasal cavity, or the temporal fossa, generally admit of correct diagnosis.

The suspicion of tumor on the inner or lower wall of the orbit should always lead to an examination of the palate, pharynx, and teeth, of the permeability of each nostril, of the functions of the cranial nerves, of the state of the glands behind the jaw on both sides, and to an inquiry as to epistaxis or discharge from the nose.

4. **Pulsating tumors of the orbit and cases of proptosis with pulsation** are in most cases due to arterio-venous intercommunication in the cavernous sinus, in consequence of which the ophthalmic vein and its branches become greatly distended with partially arterialized blood. In a large proportion the symptoms follow rather gradually after a severe injury to the head. In others they come on suddenly with pain and noises in the head, without apparent cause, and these idiopathic cases are usually in senile persons. In several examples of both forms a communication has been found, post mortem, between the internal carotid artery and the cavernous sinus, the result of wound from fracture of the base of the skull in the traumatic cases, and of rupture of an aneurism in the idiopathic ones. The typical symptoms are proptosis, with chemosis, pulsation of the eyeball, paralysis of orbital nerves, a soft, pulsating tumor under the inner part of the orbital arch, and a bruit. A bruit with proptosis and conjunctival swelling may be present without demonstrable tumor or pulsation. Ligature of the common carotid has been practised with good results in a large number of cases; subsequent excision of the eye and evisceration of the orbit for a dangerous return of symptoms in one or two. An unruptured aneurism of the internal carotid does not cause the symptoms just described. Aneurism of the intra-orbital arteries and arterio-venous communications in the orbit, if they

occur, are excessively rare. Erectile tumors, well defined and separable, but not causing decided pulsation, are sometimes met with in the orbit, and can be dissected out.

5. A fluctuating tumor which does not pulsate, is not inflamed, and not connected with the frontal sinus or lachrymal gland, may be a chronic orbital abscess (p. 322), a hydatid, or a cyst containing bloody or other fiuid, and of uncertain origin. An exploratory puncture should be made after sufficiently watching the case, and the further treatment must be conditional. Perfectly clear, thin fluid probably indicates a hydatid, and in this case the swelling is likely to return after a puncture, and the cyst will need removal through a free opening. The echinococcus hydatid often contains daughter-cysts, some of which escape puncture. Suppuration may take place around any species of hydatid.

6. Examination leads to the diagnosis of a *solid tumor limited to the orbit.* We must try to determine whether the growth began in the eyeball or optic nerve, or in some of the surrounding tissues. We therefore examine the globe for symptoms of intraocular tumor (p. 315).

Solid growths independent of the eyeball may arise as follows: (*a*) From the *periosteum;* these are firmly attached by a broad base, are generally malignant, and seldom admit of successful removal. (*b*) The *lachrymal gland* may be the seat of various morbid growths, including carcinoma; a great part of the growth is in the position of the gland, and can be explored by the finger. Although such a growth is often attached firmly to the orbital wall, its position, lobulated outline, and well-defined boundary will often lead to a correct diagnosis. Tumors of the lachrymal gland should always be removed if they are increasing, for we can never feel sure that they are innocent. (*c*) Solid tumors originating in some of the softer orbital tissues, especially the form known as cylindroma, or plexiform sar-

coma, occur more rarely. (*d*) Tumors of the optic nerve, usually myxomatous, occur, though rarely;[1] they generally cause neuro-retinitis and blindness, but no absolutely pathognomonic symptoms; they may sometimes be extirpated without removing the globe.

When an orbital tumor is found during operation to be adherent to bone or to infiltrate soft parts which cannot be removed, chloride of zinc paste (F. 14) should be applied on strips of lint, either at once or the next day when oozing has ceased. If the periosteum be affected, it is to be stripped off, and the paste applied to the bare bone. Hemorrhage from the depth of the orbit can always be controlled by a firm, graduated compress.

In every case of suspected primary orbital tumor the question of syphilis must be carefully gone into; although neither periosteal nor cellular nodes are common in the orbit, both are known to occur and to disappear under proper treatment.

Nævus may occur on the eyelids and in the orbit, and implicate the conjunctiva, both of the lids and eyeball. Deep nævi may degenerate and become partly cystic. Some cases of nævus of the face are associated with nævus of the choroid; in such the eyes are generally very defective.

Dermoid tumors (*cystic*) are not uncommon at the outer end of the eyebrow; more rarely they occur near the inner canthus. Lying deeply beneath the orbicularis, they are not adherent to the skin like sebaceous cysts; the subjacent bone is sometimes hollowed out. They often grow faster than the surrounding parts, and should then be extirpated, the thin cyst-wall being carefully and completely removed through an incision parallel with, and situated in, the eyebrow. They usually contain sebaceous matter and short hairs; occasionally, clear oil.

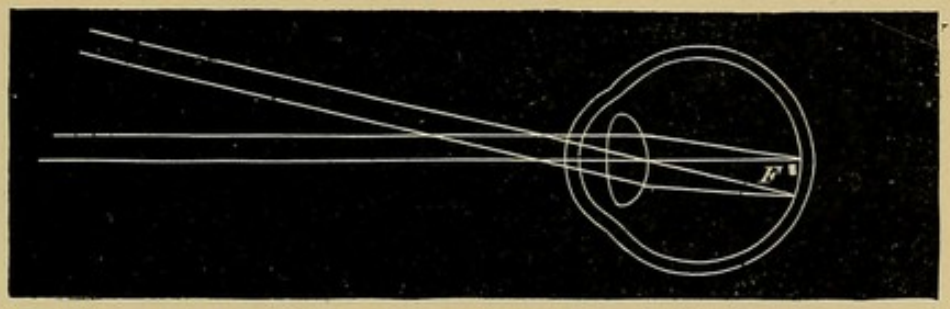
[1] For references see Knapp's Archives of Ophthalmology, xii. 292.

CHAPTER XX.

ERRORS OF REFRACTION AND ACCOMMODATION.

As stated at p. 29, § 19, when the length of the eye is normal, and the accommodation relaxed, only parallel rays are focussed on the retina, and, conversely, pencils of rays

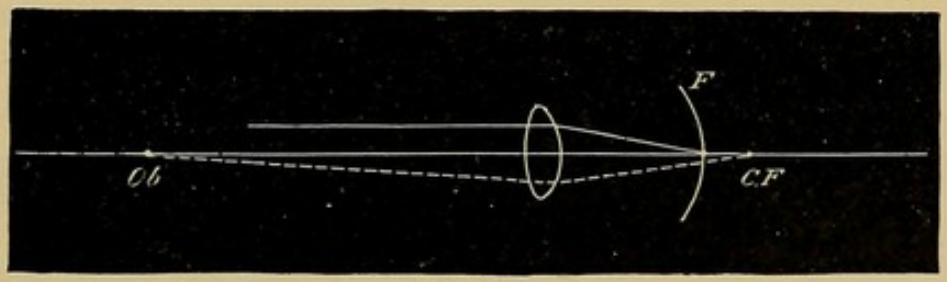
FIG. 114.



Pencils of parallel rays entering or emerging from an emmetropic eye.

emerging from the retina are parallel on leaving the eye, Fig. 114, and this, the condition of the normal eye in distant vision is called emmetropia (E.). All permanent

FIG. 115.

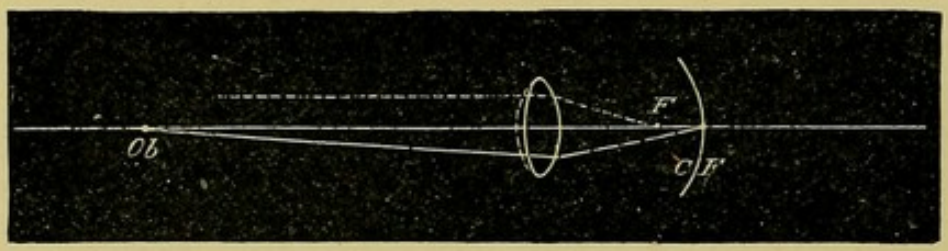


Emmetropia. Distant objects (parallel rays) focussed on retina; near objects (divergent rays) focussed behind retina.

departures from the condition in which, with relaxed accommodation, the retina lies at the principal focus, are known collectively as ametropia.

In E. rays from any near object, *e. g.*, divergent rays from *Ob*, Fig. 116, are focussed behind the retina at CF, every conjugate focus being beyond the principal focus (p. 22, § 13). Reaching the retina before coming to a focus, such rays will form a blurred image, and the object *Ob* will therefore be seen dimly. But by using accommodation the convexity of the crystalline lens can be increased and its focal length shortened, so as to make the conjugate focus of *Ob* coincide exactly with the retina (CF, Fig. 116). Under this condition the object *Ob* will

FIG. 116.



Eye during accommodation. Near objects (divergent rays) focussed on retina; distant objects (parallel rays) focussed in front of retina. The dotted line in front of the lens shows its increase of convexity.

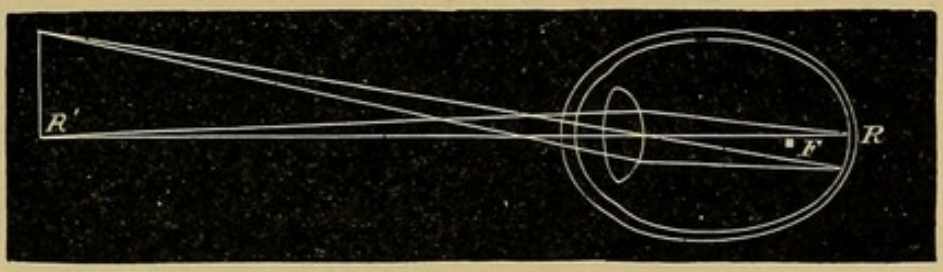
be clearly seen, while the focus of a distant object, which in Fig. 115 was formed on the retina, will now lie in front of it (F, Fig. 116), and the distant object will appear indistinct. The nearest point of distinct vision (*p*) and the farthest (*r*) have been defined at p. 50.

MYOPIA (M.).

In Fig. 115, if the retina were at CF instead of at F, a clear image would be formed of an object at *Ob*, without any effort of accommodation, while objects farther off would be focussed in front of the retina. This state, in which the posterior part of the eyeball is too long, so that, with the accommodation at rest, the retina lies at the conjugate focus of an object at a comparatively small distance, is called short-sight or myopia (M.), *axial myopia.*

In Fig. 117 the inner line at R is the retina, and F the principal focus of the lens-system—*i. e.*, the position of the retina in the normal eye. Rays emerging from R will, on leaving the eye, be convergent, and, meeting at the conjugate focus R′, will form a clear image in the air. Conversely, an object at R′ will form a clear image on the retina (R), compare Figs. 10 and 12. The image of every object at a greater distance than R′ will be formed more or less in front of R, and every such object must, therefore, be seen indistinctly. But objects nearer than R′ will be seen clearly by exerting accommodation, just as in the normal eye, Figs. 115 and 116.

FIG. 117.



Myopia. Retina beyond principal focus, hence only near objects (divergent rays) focussed on retina.

In M. the indistinctness of objects beyond the far point (r) is lessened by partially closing the eyelids. This habit is often noticed in short-sighted people who do not wear glasses, and from it the word myopia is derived.

The distance of r (R′, Fig. 117) from the eye will depend on the distance of its conjugate focus R—*i. e.*, upon the amount of elongation of the eye. The greater the distance of R beyond F, the less will be the distance of its conjugate focus R′ ($=r$); in other words, the higher will be the M., and the more indistinct will distant objects be. If the elongation of the eye be very slight, R nearly coinciding with F, R′ ($=r$) will be at a much greater distance (compare p. 23, § 16), and distant objects will be less indistinct. As the retinal images formed in a myopic eye are larger

than normal (p. 23), myopic persons can distinguish smaller objects at the same distance than those with normal eyes.

Symptoms of M. In low degrees the patient's complaint is that he cannot see distant objects clearly; in moderate and high degrees it is rather that he can see distinctly only when things are held very close, for objects a few feet off are so indistinct that many such persons neglect them. Adults often tell us that their distant sight was good till about eight or ten years of age, that it then began to shorten, and that the defect after increasing for several years at length became stationary.

In high degrees of M. the patient is apt to complain of special difficulty in seeing at night, probably because, (1) the mobility of the eye being below normal, the field of fixation (p. 55) is diminished, and (2) the elongation of the eye by altering the position of the retina leads to some narrowing of the field of indirect vision (p. 54).[1]

In many cases no other complaint is made, but in a certain number complications are present. There is often intolerance of light, an additional cause for the half-closed lids and frowning expression so often noticed. Aching of the eyes is a very common and troublesome symptom, and is especially frequent if the M. is increasing; it is often brought on, and always made worse, by over-use of the eyes, but sometimes it is very troublesome when quite at rest, and even in bed at night. One or both internal recti often act defectively, so that convergence of the optic axes for near vision becomes difficult, painful, or impossible, and various degrees of divergent strabismus result; this occurs oftenest, but by no means only, in the higher degree of M. where r is so near that binocular vision involves a strong effort of convergence. When this "muscular asthenopia," or "insufficiency of convergence," is slight or intermittent

[1] Wecker and Landolt: Traité, t. i. p. 595. Landolt: Refraction and Accommodation of the Eye, p. 425.

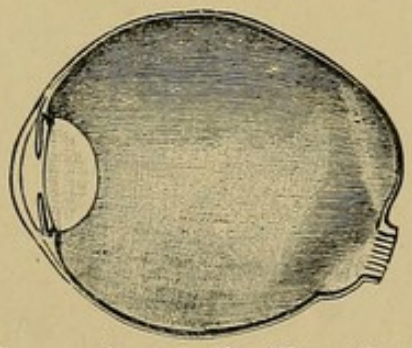
it causes indistinctness or "dancing" of the print, and sometimes actual diplopia, besides the other discomforts above mentioned; but diplopia is seldom present when a constant divergent squint has been established.

This tendency to divergence in M. is also partly due to the natural association between relaxation of the ciliary muscles and of the internal recti—the converse of convergent squint in H.

The lower degrees of M. are sometimes accompanied by involuntary contraction of the ciliary muscle ("spasm of accommodation") by which M. is temporarily increased; and the habitual approximation of objects, which thus becomes necessary, is one cause of still further elongation of the eye and increase of the structural M. Floating specks, *muscæ volitantes*, are especially common and troublesome in myopia.

Objective Signs and Complications. In high degrees of M. the sclerotic is enlarged in all directions, Fig. 120; the eye being too large, often looks too prominent,

Fig. 118.



Section of a highly myopic eyeball. The retina has been removed.

and its movements are somewhat impeded. But apparent prominence of the eye may depend on many other causes.

The existence of M. is made certain by the ophthalmoscope in four different ways:

1. By direct examination, the image of the fundus formed in the air, Fig. 117, is clearly visible to the observer if he

be not nearer to it than his own near point. The image is inverted and magnified, the enlargement being greater the further it is formed from the patient's eye—*i. e.*, the lower the M. For very low degrees this test is not easy to use, because of the great distance (3′ or 4′ *e. g.*) that must intervene between observer and patient; but it is easily applied if the image be not more than 2′ in front of the patient.

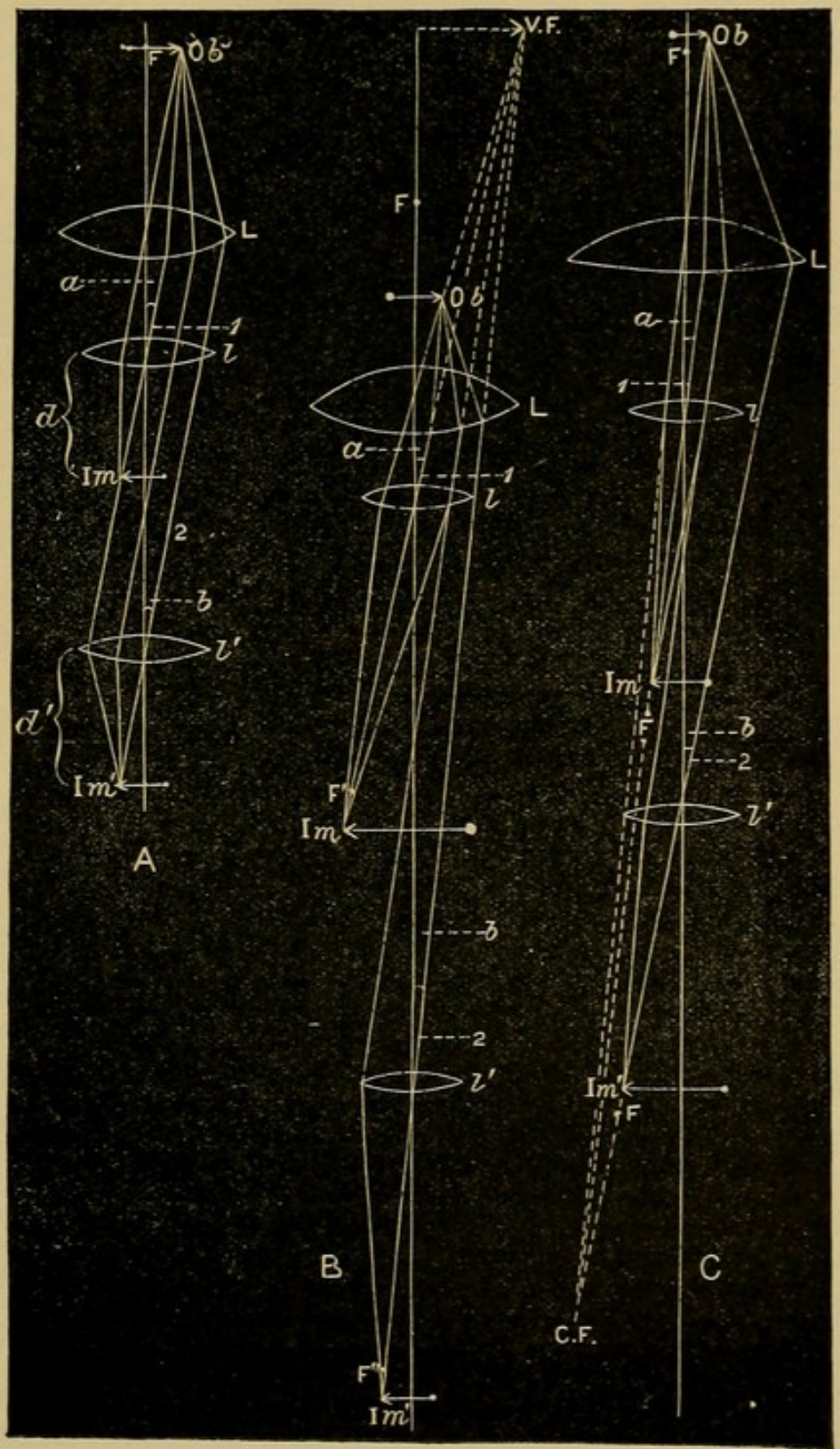
2. By indirect examination the disk in M. appears smaller than usual. If now the object lens be gradually withdrawn from the patient's eye, the disk will seem to grow larger. This appearance, which depends on a real increase in size of the aërial image, is less evident the lower the M., Fig. 119, C.

3. By direct examination no clear view of the fundus is obtained if the distance between patient and observer be less than that between patient and inverted aërial image, Fig. 104, R′; and as R′ is in front of the myopic eye, the image will always be invisible if the observer go close to the patient. Hence, if on going close to the patient the observer cannot, either by relaxing or using his accommodation, see any details of the fundus clearly, the patient is myopic, opacities of the media being of course excluded. This test is applicable to all degrees of M., accommodation being completely relaxed.

4. By *retinoscopy* with a plane mirror the shadow obtained on rotating the mirror moves against the direction of rotation. The tests 1, 2, and 4 are, on the whole, most generally useful for beginners.

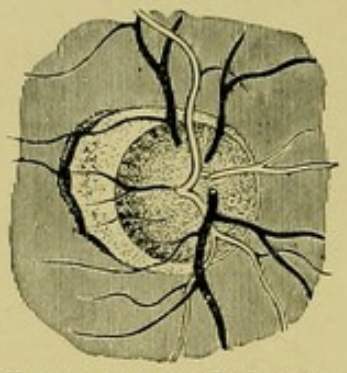
In a large proportion of cases the elongation of the eye causes atrophy of the choroid on the side of the optic disk next to the y. s., the apparent inner side in direct examination. This atrophy gives rise to a crescentic patch, Fig. 120, of yellowish-white or grayish color, whose concavity is formed by the border of the disk, while its convex side

FIG. 119.


F
Ob
L
a
1
l
d
Im
2
b
l'
d'
Im'
A
V.F.
F
Ob
L
a
1
l
Im
F'
b
2
l'
Im'
B
F
Ob
L
a
1
l
Im'
F
b
2
l'
Im'
F
C
C.F.

curves toward the y. s.; it is known as a "myopic crescent," also as a "posterior staphyloma," because it indicates a localized bulging of the sclerotic, Fig. 118.

FIG. 120.



Myopic crescent or small posterior staphyloma. (WECKER and JAEGER.)

It varies in size from the narrowest rim to an area several times that of the disk, and may form a zone entirely surrounding the disk, Fig. 121, instead of a crescent; there

---

DESCRIPTION OF FIG. 119. The figure shows the effect on the size of the inverted image caused by withdrawing the objective lens from the eye, in the indirect ophthalmoscopic examination.

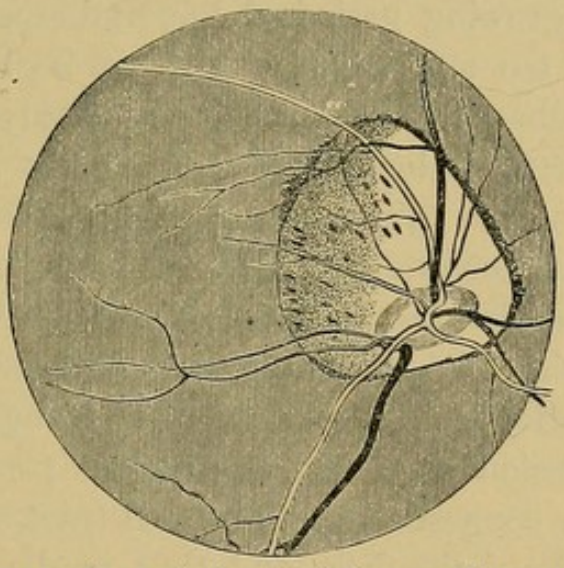
A shows that in emmetropia the image remains of the same size on withdrawal of the lens. *Ob* is the retina lying at the principal focus of the dioptric media of the eye, represented by L; *l* and *l'* show the objective lens at different distances from the eye; *Im* and *Im'* the ophthalmoscopic images formed in each case. Rays from any point on *Ob* emerge from L parallel, and are united by *l* at the point *Im* (the principal focus of *l* for the rays indicated) on the secondary axis 1, which forms with the principal axis the angle *a*. If *l* be removed to *l'*, it will still intercept some of the same bundle of parallel rays, and these will be united in *Im'* at the same distance as before, on the secondary axis 2, which forms with the principal axis the angle *b* = the angle *a*. The relative sizes of *Im* and *Im'* depend on (1) their respective distances *d* and *d'* from the lens, and (2) on the size of the angles *a* and *b*. As in the present case *d* = *d* and *a* = *b*, *Im* must = *Im'*.

B shows the diminution of the image in hypermetropia. The lettering is as before, but F is the principal focus of L, and V. F. the virtual focus of the retina *Ob*. The letters *d* and *d'* are omitted, but can easily be supplied. The angle *b* is now smaller than *a*, because the rays emerge from L divergent (as if from V. F.), and hence (*d* and *d'* being nearly equal) *Im'* must be smaller than *Im*.

C shows the increase of the image in myopia; the retina *Ob* is now beyond F; C. F. is the "far point" of the eye, conjugate to *Ob*. The angle *b* is now larger than *a* because the rays emerge from L convergent (toward C. F.), and hence (*d* and *d'* still being nearly equal) *Im'* must be larger than *Im*.

may also be several spots of atrophied or thinned choroid, beyond the bounds of the crescent, and these also occur in horizontal lines near the y. s. Extensive choroidal changes are generally assumed to be the result of choroiditis, "myopic choroiditis" (p. 223). As a rule, the higher the M. the more extensive are the choroidal changes, but the relation is by no means constant, and occasionally even in high degrees we find no crescent. Hemorrhages may occur from the choroid in the same region, and leave some residual pigment. Owing to the steepness of the

FIG. 121.



Large annular posterior staphyloma. (LIEBREICH.)

bulging the disk is often tilted and appears oval because seen at "three-quarter face" instead of "full face," Fig. 121. It is sometimes very pale on the side next the y. s. when the staphyloma is large.

There is in M. a great liability to liquefaction of, and the formation of opacities in, the vitreous, and, still worse, to detachment of the retina. A large proportion of all retinal detachments occur in myopic eyes. A blow on the eye sometimes appears to have caused the detachment, though often not until after a considerable interval. In high degrees of M. the lens frequently becomes cataractous,

the cataract generally being cortical and complicated with disease of the vitreous.

Thus we arrive at a sum total of serious difficulties and risks to which myopic persons are subject, especially when the myopia is of high degree. It is only when the degree is low (2 D. or less), and the condition stationary, that the popular idea of "short sight" being "strong sight" is at all borne out, or that the later onset of presbyopia (p. 362) counterbalances the disadvantages of bad distant vision.

Causes. M. is very rarely present at birth; the elongation of the globe which constitutes M. comes on gradually during the growing period of life, and especially between the ages of ten and twenty;[1] the eye begins to elongate during childhood. Though M. is strongly hereditary, it may also begin independently, especially from the prolonged use of the eyes for near work. The strain on the internal recti, counterbalanced, it may be, by a corresponding tension on the external recti, is believed to act by compressing the eyeball, and thus causing the unprotected posterior pole of the sclerotic to bulge. The concomitant tension of the ciliary muscle probably aids by bringing on congestion of the uveal tract, as it certainly appears to do of the disk, and thus predisposes to softening and yielding of the tunics; to this congestion the habit of stooping over the book or work contributes by retarding the return of blood. It is evident that if such causes are able to start the disease they must constantly tend to increase it. M. seldom increases after the age of twenty-five, unless under special circumstances; but general enfeeblement of health, as after severe illness or prolonged suckling, seriously increases the risk of its progress, even after middle life. Any condition in which during childhood better vision is gained by holding objects very

[1] Recent examinations by Schleich and Germann upon several hundred infants show that the human eye is almost invariably hypermetropic at birth.

close is likely to bring on M.; and so we find it disproportionately common among those who from childhood have suffered from corneal nebulæ, partial (especially lamellar) cataract, severe choroiditis, or a high degree of astigmatism. A bad supply, or bad arrangement, of light, bad print, and seats or desks so proportioned as to encourage children to stoop over their lessons, are now generally believed to be largely answerable for the production of myopia. It is, however, to be noted that some of the very worst cases occur in persons who have never used their eyes for close observation of any kind.

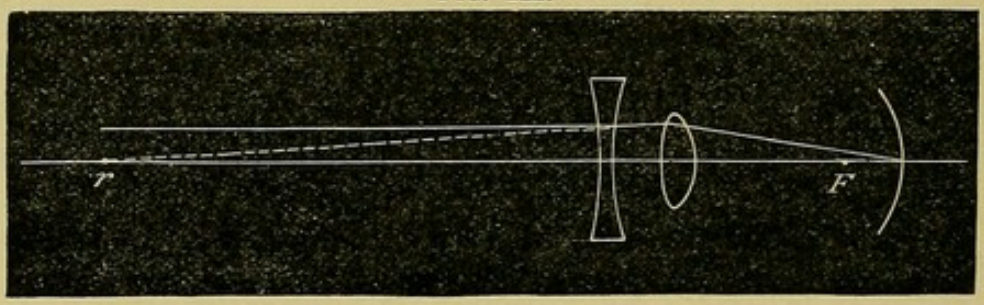
TREATMENT. The treatment is divisible into (1) prophylactic and (2) remedial. 1. Much may be done to prevent M., or to check its increase when it has began, by regulating the light, books, and desks used by children, so as to remove the temptations to stooping. Children should not be allowed to read or work by flickering or dull light; and as we write and read from L. to R., it is best, whenever possible, to admit the light from the left, so that the shadow of the pen is thrown toward the right, away from the object looked at. A myopic child should not be allowed to fully indulge his bent, which is generally strong, for excessive reading. 2. By means of suitable glasses (*a*) distant objects may be seen clearly—*i. e.*, the eye be rendered emmetropic, (*b*) reading and working become possible at a greater distance. The strain on the internal recti usually ceases when the gaze is directed into the distance, whether vision be distinct or not; glasses for distant vision have, therefore, no effect on the progress of the myopia, and are of value only for educational purposes, that the patient may see what is about him as clearly as other people; their use is, therefore, to a great extent optional. But if we can increase the distance of the natural far point (*r*) from the eyes, we lessen the tension on the internal recti in near vision, diminish the temptations to stooping and

to reading by bad light, and so help to check the progress of the disease; hence glasses for near work are very important in the higher degrees of M. (3 D. and more) in early life. When M. has been stationary for years, however, the decision even on this point may be left to the patient.

Before ordering glasses for either purpose we must measure accurately the degree of M. In Fig. 122, let *r* be the far point, and let it be 25 cm. in front of the patient's eye, so that he can see nothing clearly at a greater distance than 25 cm.

(*a*) He is required to see distant objects (objects seen under parallel rays) clearly. A concave lens is interposed of strength sufficient to give to parallel rays a degree of divergence, as if they came from *r*, Fig. 122. The focal

FIG. 122.



Myopia corrected by concave lens.

length of this lens will be the same as its distance from *r*; and, as it is placed close to the eye, its focal length will be very nearly the same as (a little shorter than) the patient's far point. Therefore, if we measure the distance of *r* from the patient's eye, a lens of nearly the same focal length will neutralize his M. He will choose a lens rather higher than this test would lead us to expect if the M. be uncomplicated;[1] while if, owing to complications, there be con-

[1] It is sometimes stated that the glass chosen for distance is rather *weaker* than is indicated by the distance of *r* from the crystalline lens, the associated accommodation having caused an apparent increase of M. This is true only in low degrees of M., and not always in them; most patients choose a rather *stronger* lens than is indicated by *r*—*i. e.*, a lens whose focus is shorter by the distance between its own central point and the cornea.

siderable defect of vision, he will often choose a somewhat lower glass. Hence, it is a good rule to begin the trial with a lens weaker than the one which, judging by the above test, we expect the patient to choose, and to try successively stronger ones till the best result is reached. The weakest concave glass which gives the best attainable sight for the *distant* test types (p. 48) is the measure of the M., and this glass, *but not a stronger one*, may be safely worn for distant vision. Beginners often test M. patients with concave glasses for near types; neither + nor — glasses give any information about the *refraction* when used for near objects, since they merely either substitute or call into use the *accommodation*.

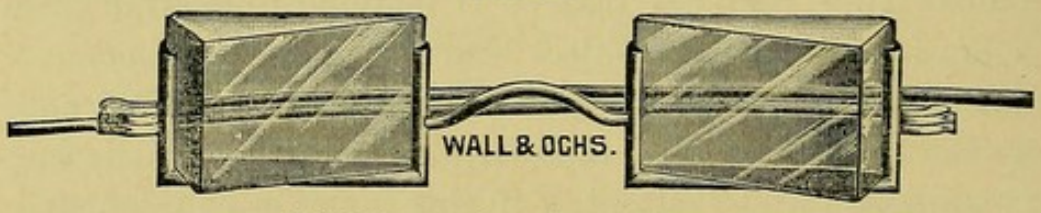
(*b*) A glass is needed with which the patient will be able to read or sew at a distance greater than his natural far point. Theoretically the fully correcting glass (*a*) would suit, since it gives to all the rays a course which, in relation to the myopic eye, is the same as that of the rays entering a normal eye. But this glass can seldom safely be allowed in the higher degree of M. The lens which fully corrects the myopia diminishes the size of the retinal images so much (p. 30) that the patient is tempted to enlarge them again by bringing the object nearer; again, the accommodation is often defective in the higher degrees of M., and, as the fully correcting lens requires full accommodation, it will lead to over-straining if this function be weakened, and so cause discomfort, if nothing worse. For these two reasons the rule is to give, for near work, a glass which will diminish the myopia, but not fully correct it. Glasses for near work are seldom needed unless M. exceed 3 D.

Let M. be 7 D., then r will be at 14 cm. (p. 40) from the eye. If a glass be required with which the patient shall be able to read at 30 cm., or which shall remove r from 14 cm. to 30 cm.—*i. e.*, shall leave the patient with M. 3 D., we must correct the difference between 7 D. and 3 D (7 D.

— 3 D. = 4 D.); a concave lens of 4 D. will make rays from 30 cm. diverge as if they came from 14 cm. But even this partial correction may diminish the images so much that, if vision be imperfect from extensive choroidal changes, reading at the increased distance will be difficult, and the patient will prefer to bring the object nearer again at the expense of his accommodation, and will thus be inconvenienced instead of bettered; it is, therefore, often advisable, even for partial correction, to order a weaker lens than is optically correct.

Preponderance of the external over the internal recti, insufficiency of convergence, p. 332, if not cured by partially correcting glasses, may be treated by division of the external rectus of one or both eyes, but not until after an effort has been made to strengthen convergence by means of properly regulated prismatic exercise. For this purpose the patient fixes his gaze upon a point of light 20 feet away, while the strongest prisms, bases out, with which the patient can fuse the light are placed in a spectacle frame (Fig. 123). After regarding the light a few mo-

FIG. 123.



Trial frames, for prismatic lenses.

ments, the eyes being still fixed upon it, the prisms are raised and the convergent effort relaxed; after a few moments the prisms are again lowered before the eyes, and this alternate lowering and raising of the prisms, and the consequent stimulation and relaxation of the convergence, persisted in for five minutes. These exercises should be repeated three times daily, and the strength of the prisms increased as the patient is found to be able to fuse higher

ones. By this procedure the power of adduction is frequently carried to 100° within a few weeks, with great relief to the asthenopia. Marked benefit will be also obtained by the internal administration of tincture of nux vomica, especially if the drug be given until symptoms of its physiological action appear. Tenotomy of the external rectus muscle may always be done when there is a marked divergent squint, even if the squint be variable. Prismatic spectacles (p. 26), the bases of the prisms being toward the nose, are occasionally serviceable for reading in cases of slight muscular insufficiency. By deflecting the entering light toward their bases, Fig. 16, the prisms give to rays from a certain near point a direction as if they came from a greater distance, and thus lessen the need for convergence of the optic axes. The prisms may be combined with concave lenses.

M. may also be caused by an increase of the curvature, or of the refractive power of the media, *myopia of curvature.* Thus in conical cornea (p. 149) the curvature of the central part of the cornea is increased—*i. e.*, its focal length shortened, and the principal focus of the lens-system lies in front of the retina, often very far in front, without any change of place of the parts at the back of the eye. M., usually of low degree, often comes on in commencing senile cataract (p. 198) from a shortening of the focal length of the crystalline lens, doubtless due to increase of refractive index (p. 17). M. is sometimes simulated in H., and actual M. increased by needless and uncontrollable action of the ciliary muscle—spasm of accommodation. Removal of the lens has lately been extensively practised in the treatment of myopia of high degree, 15 D. and upward. The published results of operations show that this treatment is of advantage in preventing the progressive stretching of the tunics of the eye, and in making vision more comfortable.

The lens is best removed by discission, without removal

of any of the lens matter unless glaucomatous symptoms supervene. An interesting fact in regard to the extraction of the lens in myopia is that the amount of reduction in the refraction of the eye is much greater than one would *a priori* expect. Thus, it is found at times that after removal of the lens the refraction has changed as much as 15 to 20 D., whereas one would expect but a reduction of 10 D., the supposed refractive power of the crystalline lens.

Hypermetropia (H.).

H. is optically the reverse of M. It is one of the most common conditions we have to treat. The eyeball is too short, *axial hypermetropia*, so that when the accommodation is relaxed the retina lies within the principal focus of the eye. As rays from an object within the principal focus of a convex lens emerge from the lens divergent, Figs. 10 and 13, so pencils of rays leaving a hypermetropic eye are

Fig. 124.


Hypermetropia. Parallel rays focussed behind retina. Rays already convergent focussed on retina.

divergent, Fig. 127; and, conversely, only rays already convergent can be focussed on the retina. H. always dates from birth, and does not afterward increase, except slightly in old age. But it may diminish and even give place to M. by elongation of the eye. In Fig. 124 the curved line representing the retina is in front of F, compare Fig. 115. Parallel rays will, after passing through the lens, meet the retina before focussing and form a blurred image, while divergent rays, meeting the retina still further

from their focus, will form an even worse image, compare Fig. 116; hence neither distant nor near objects will be seen clearly. But by using accommodation the focal length can be shortened until the focus falls upon the retina, Fig. 125, and distant objects are then seen clearly; and addi-

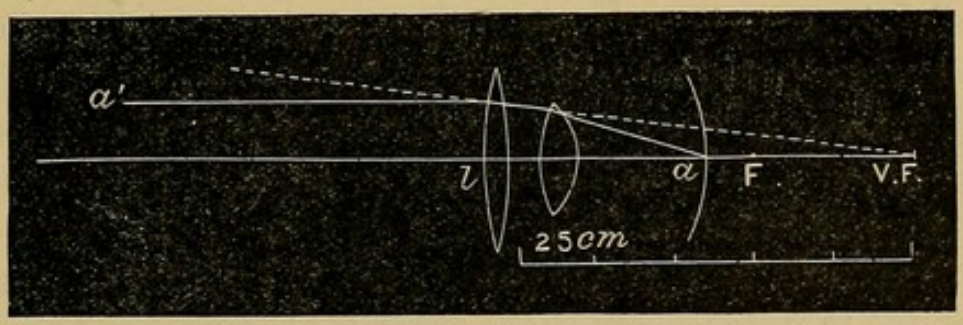
FIG. 125.



Hypermetropia corrected by accommodation. Parallel rays focussed on retina.

tional accommodation will give also distinct vision of near objects, compare Fig. 116. A little consideration will show that the competence of the ciliary muscle to give these results will depend in any given case (1) on the degree of advancement of the retina in front of F—*i. e.*, on the degree of shortening of the eye; and (2) on the strength of Acc.—*i. e.*, on the extent to which the focal length of the lens can be altered.

FIG. 126.



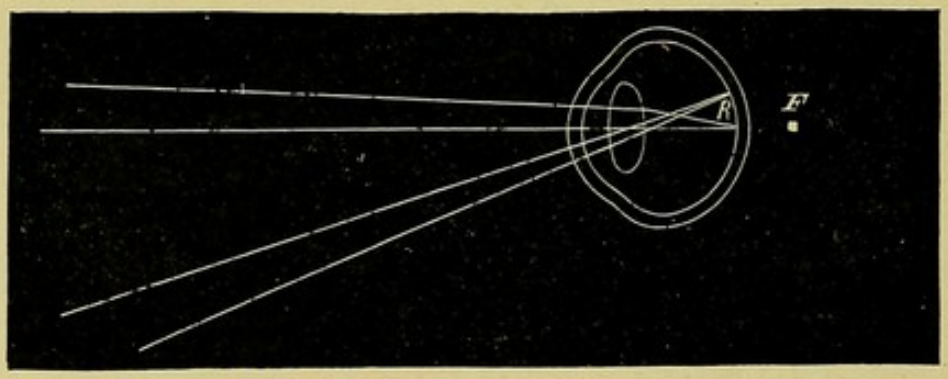
Hypermetropia corrected by a convex lens whose focus coincides with the virtual focus of the retina.

The same result may be gained by placing a convex lens in front of the eye, instead of using the accommodation. In a given case, Acc. being relaxed, let the ray, *a*, Fig. 126,

on leaving the eye diverge from the axis as if it proceeded from a point V. F., compare Fig. 13, 25 cm. behind the cornea. If the ray a', parallel with the axis, pass through a convex lens, l, of 25 cm. focal length held close to the eye, it will be made to converge toward this same point, and, therefore, in accordance with § 12 (p. 22) will be focussed on the retina at a.

Fig. 127 may be taken for a section of a very highly hypermetropic eye, the rays emerging from which are divergent. The image formed on the retina of a hypermetropic eye is smaller than that of the same object placed at the same distance from a normal eye (p. 30).

FIG. 127.



Course of the rays emerging from a hypermetropic eye.

In old age the refractive power of the crystalline lens seems normally to diminish, and, therefore, an eye originally emmetropic becomes unable to focus parallel rays on the retina; this condition causes slight *acquired hypermetropia*, and begins at the age of sixty-five.

SYMPTOMS AND RESULTS OF H. The *direct* symptoms are due to insufficiency of the accommodation; for distinct vision of any object, whether near or distant, requires Acc. proportionate to the degree of shortening of the eye, and the absolute power (amplitude) of Acc. is not increased in H., at any rate not enough to meet the demand.

If H. is slight or moderate and Acc. vigorous, no incon-

venience is felt either for near or distant vision. But if Acc. have been weakened by disease or ill-health, or have failed with age, the patient will complain that he can no longer see near objects clearly for long together; that the eyes ache or water, or that everything "swims" or becomes "dim" after reading or sewing for a short time, *accommodative asthenopia.* There is not usually much complaint of defect for distant objects. Many slight or moderately H. patients find no inconvenience till twenty-five or thirty years of age, when Acc. has naturally declined by nearly one-half. Women are often first troubled after a long lactation, and other persons after prolonged study or desk-work, or when suffering from chronic exhausting diseases. Children often complain of watering, blinking, and headache, rather than of dimness (see also p. 279).

In very high degrees of H., as a large part of the Acc. is always needed from childhood upward for distant sight, even the strongest effort does not suffice to give clear images of near objects, which consequently such a person never sees well. Such patients often partially compensate for the dimness of near objects by bringing them still nearer, thus enlarging the visual angle and increasing the size of the retinal images (p. 30). This symptom may be mistaken for M., but can be distinguished by the want of uniformity in the distance at which the patient places his book, and by his being often unable, at any distance whatever, to see the print easily or to read fluently. In the highest degrees even distinct distant vision is not constantly maintained, the patient often being content to let his accommodation rest except when his attention is roused.

As age advances, a point is reached, even in moderate degrees of H., at which Acc. no longer suffices even for distant, and much less for near vision. Such persons tell us that they early took to glasses for near work, but add that lately the glasses have not suited, and that they are

now unable to see clearly either at long or short distances. Ophthalmoscopic examination shows no change except H., and suitable convex glasses at once raise distant vision to the normal. Occasionally photophobia, conjunctival irritation, and redness are present in H., but the first-named symptom is less common than in M. (see p. 278). The most important *indirect result* of H. is *convergent strabismus* (see p. 368).

TREATMENT. The treatment of H. consists in removing the necessity for overuse of Acc. by prescribing convex spectacles, which, in proportion to their strength, supply the place of the increased convexity of the crystalline lens induced by Acc. In theory, the whole Acc. ought to be corrected by glasses in every case, and the eye be rendered emmetropic. But in practice we find it often better to give a weaker glass, at least for a time.

If Acc. in a H. eye be in abeyance (paralyzed by atropine) vision for distant objects will be distinct only if the rays pass through a convex lens, held in front of the eye, whose focus coincides with the virtual focus of the retina (p. 345, Fig. 126). The strength of this lens is the measure of the H.; thus the patient has H. 2 D. if a convex lens of 50 cm. focal length is necessary for this purpose.

But if Acc. be intact, then, as it has constantly to be used for distant sight, the patient is often unable to relax it fully, when a corresponding convex lens is placed in front of the eye; he will relax only a part, and this part will be measured by the strongest convex lens with which he can see the distant types clearly. That part of the H. which can be detected by this test is called "manifest" (m. H.). The part remaining undetected, because corrected by the involuntary use of Acc., is latent (l. H.). The sum of the m. H. and l. H. is the total H.

Now, most H. people can habitually use some Acc. for distance, and a corresponding excess for near vision with-

out inconvenience, and hence the full correction of H. is by no means always needful, or even agreeable to the patient. In many cases the correction of the m. H. is enough to relieve the asthenopic symptoms, at any rate for a considerable time; but we often find that after wearing these glasses for some weeks or months the symptoms return, and a fresh trial will show a larger amount of m. H., which must then again be corrected by a corresponding increase in the strength of the glasses. This process may have to be repeated several times until after a few months the total H. becomes manifest and may be corrected. This method is most suitable for adults in whom the use of atropine to paralyze Acc., and allow the immediate estimation of the total H., is inconvenient or impossible; or for whom the glasses which correct the total H., as estimated by the ophthalmoscope, without atropinization are found, if ordered at once, to be inconveniently strong. But for children there is seldom any gain and often no little inconvenience from following this gradual plan; with them the better way is to estimate the total H., and to order glasses slightly (about 1 D.) weaker than that amount.

To Examine for H. 1. For m. H. Note the patient's vision for distant types at 6 m., then hold in front of his eyes a very weak convex lens (+ 0.5 D.), and if he sees as well, or better, with it, go to the next stronger lens, and so on until the strongest has been found which allows the best attainable distant vision; this lens is the measure of the m. H.

2. For H. (total). The easiest and most certain plan is to direct the patient to use strong atropine drops (F. 33) three times a day for at least two days, and then to test his distant vision with convex glasses. As in (1), the strongest lens which gives the best attainable sight is the measure of the H.

Ophthalmoscopic Tests. 3. The image of the disk seen by the indirect method becomes smaller when the lens is withdrawn from the eye, Fig. 119, B.

4. The shadow test is described at p. 75.

5. By direct examination an erect image is seen at whatever distance the observer be from the patient (p. 74). The oberver may learn, as stated at p. 74, to estimate H. with almost as great accuracy with a refraction ophthalmoscope as by trial lenses, and this plan, like the shadow test, is extremely valuable with children who are too young or too backward to give good answers. The total, or nearly the total H. may often be found in this way without atropine if the examination be made in a dark room, for then Acc. is generally quite relaxed, however persistently it may have acted when the patient was able to look attentively at objects in the light. The objective estimates, 4 and 5, however, are more easily made after the use of atropine.

The next question is, whether the glasses are to be worn always, or only when Acc. is specially strained—*i. e.*, in near work. They are to be worn constantly (1) whenever we are attempting to cure a squint by their means; (2) in all cases of high H. in children, whether with or without strabismus. But patients who come under care for the first time, as young adults, in whom the H. is, as a rule, of moderate or low degree, may generally be allowed to wear them only for near work. Elderly persons require two pairs—one for distance, neutralizing the m. H., the other stronger, neutralizing the presbyopia also, for near work (p. 361); the use of the former may, however, be left to the patient's choice.

Hypermetropia is frequently associated more or less with high degrees of esophoria, and the oculist will labor in vain who corrects the ametropia without considering the muscle error. In most cases the constant wearing of as nearly a full correction as can be borne with comfort will

be efficacious in establishing a more normal muscle-balance; in other instances, however, further measures will be necessary.

Unlike in exophoria, in which the Editor has had most excellent results follow strengthening convergence by means of prismatic exercise, in esophoria, exercise for the development of the externi has been without beneficial effect. On the other hand, however, he has found a partial correction of the esophoria by means of prisms, bases out, incorporated into the lenses which correct the hypermetropia, to be most efficacious in this class of cases. In addition to this, tincture of belladonna, hyoscyamus, or some of the other sedatives should be given in as large doses as can be borne, to diminish the spasm or abnormal contraction of the adductors.

Astigmatism (As.).

In the preceding cases (M. and H.) the refracting surfaces of the eye (the front of the cornea and the two surfaces of the lens) have been regarded as segments of spheres,

All the rays of a cone of light which issue from a round spot and pass through such a system are, neglecting "spherical aberration," Fig. 9, equally refracted, and meet one another at such a single point—the *focus* of the system. For if such a cone of incident light be looked upon as composed of a number of different planes of rays, situated radially around the axis of the cone, the rays situated in any plane, say the vertical, will, after passing through the lens-system, meet behind it at its focus, while those forming any other plane, as the horizontal, will meet at the same point.

But let the curvature, and, therefore, the refractive power of one of the media, for instance, the cornea, be greater in one meridian, say the vertical, than in the horizontal, then the vertical-plane rays will meet at their focus, while the

hoizontal-plane rays at the same distance, not having yet met, will, if received on a screen, form a horizontal line of light. If the intermediate meridians had regularly intermediate focal lengths, they would form at the same place lines of intermediate lengths, and the image of the round spot of light, if caught on a screen at this distance, would form a horizontal oval. To a retina receiving such an image, the round point of light would appear drawn out horizontally. Such an eye is called astigmatic, because unable to see a point as such; all round points appearing drawn out more or less into lines.

A little reflection will show that in the same case, at the focal point of the hoizontal-plane rays, the rays of the vertical plane will already have met and crossed, and that the image at this point will form a vertical oval.

If the screen be placed midway between these two extreme points, the image will be circular, but blurred, because the vertical-plane rays will have crossed and began to separate, while the horizontal ones will not yet have met, and each set will be equally distant from its focus. The meridians of the astigmatic medium which refract most, shortest focus, and least, longest focus, are the *principal meridians.* The distance between their foci is the *focal interval,* and represents the degree of astigmatism.

The astigmatism of the eye may be *regular* or *irregular.* In **regular astigmatism,** the meridians of greatest and least refractive power, "principal meridians," are always at right angles to each other; and every meridian is nearly a segment of a circle. Of the principal meridians, the most refractive, the one with shortest focal length, is, as a rule, vertical, or nearly so, and the least refractive, therefore, horizontal, or nearly so. The cornea is the principal seat of this asymmetry. The crystalline lens, however, is also astigmatic to a less degree, and its meridians of greatest and least curvature are usually so arranged as

in some degree to neutralize those of the cornea; it thus partially corrects the corneal error. Corneal astigmatism is often caused by operations for cataract or iridectomy (p. 209).

Regular astigmatism is corrected by a lens which equalizes the refraction in the two principal meridians. Such a lens must be a segment of a cylinder, instead of, like an ordinary lens, a segment of a sphere. Rays traversing a cylindrical lens in the plane of the axis of the cylinder are not refracted since the surfaces of lens in this direction are parallel; but rays traversing it in all other planes are refracted more or less, and most in the plane or meridian at a right angle with the axis.

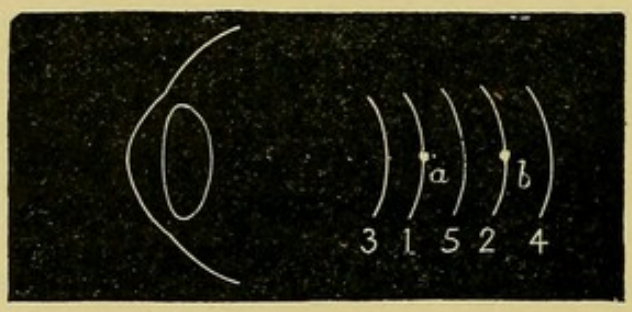
Irregular astigmatism may be caused either by irregularities of the cornea, arising from ulceration, inflammation, or conicity[1] (p. 149); or by various conditions of the crystalline lens, such as differences of refraction in its various sectors, tilting or lateral dislocation of the lens, so that its axis no longer corresponds, as it should nearly do, with the centre of the cornea. Irregular astigmatism causes much distortion of the ophthalmoscopic image, especially when the object lens is moved from side to side. It is seldom much benefited by glasses.

Returning to *regular astigmatism*, it will be seen that the optical condition of the eye depends upon the position of the retina in respect to the focal interval. In the following diagram, Fig. 128, let the most refractive meridian be vertical, and its focus be called *a*, the least refracting meridian horizontal and its focus *b*. The astigmatism is here represented as caused by altered *position of the retina* in different planes, instead of by altered *curvature of the*

[1] There can be little doubt from clinical observation with a refraction ophthalmoscope, that corneal As. is often complicated by the curvature of each meridian being naturally more or less elliptical instead of circular, and this without any tendency toward "conical cornea," as commonly understood.

cornea in different planes, the diagram being, of course, only intended to aid the comprehension of the principle. 1. Let *a* fall on the retina (1, Fig. 128), and *b*, therefore, behind it. There is E. in the vertical meridian, and therefore H. in the horizontal meridian; this is simple H. As. 2. Let *b* fall on the retina, 2, Fig. 128, and *a* in front of it. The horizontal meridian is, therefore, E., and the vertical meridian M.; simple M. As. 3. Let *a* and *b* both lie behind the retina (3, Fig. 128). There is H. in both meridians, but more in the horizontal than the vertical meridian; compound H. As. 4. *a* and *b* are both in front

FIG. 128.



of the retina (4, Fig. 128). There is M. in both meridians, but more in the vertical than the horizontal; compound M. As. 5. *a* is in front of the retina and *b* behind it (5, Fig. 128). There is M. in the vertical and H. in the horizontal meridian; mixed As.

The general symptoms of As. resemble those caused by the simpler defects of refraction; but attention to the patient's complaints, and to the manner in which he uses his eyes, will, in the higher degrees, often give the clue to its presence. Low degrees, especially of simple H. As., often give rise to no inconvenience till rather late in life. As. is most commonly met with in connection with H., because H. is so much more common than M. But it is said to occur with greater *relative* frequency in M., when, if complications be present, it may, if not of high degree, be

readily overlooked unless specially sought for. The higher grades of As. cause much inconvenience, no objects being seen clearly; and spherical glasses, though of use if the As. be compound, are nearly useless if it be simple. As. is always to be suspected if, with the best attainable spherical glasses, distant vision is less improved than it ought to be, supposing of course that no other changes are present to account for the defect. No definite rule can be laid down as to the degree of defect which should raise the suspicion of As.; indeed, in the higher degrees of even simple M. and H., acuteness of vision is often below normal (pp. 271 and 337). It is possible that in young persons with vigorous accommodation the astigmatism of the cornea is partly corrected by the ciliary muscle acting unequally on the different meridians of the lens, and that the seemingly greater frequency of astigmatism in the presbyopic is due to the impairment of this power.

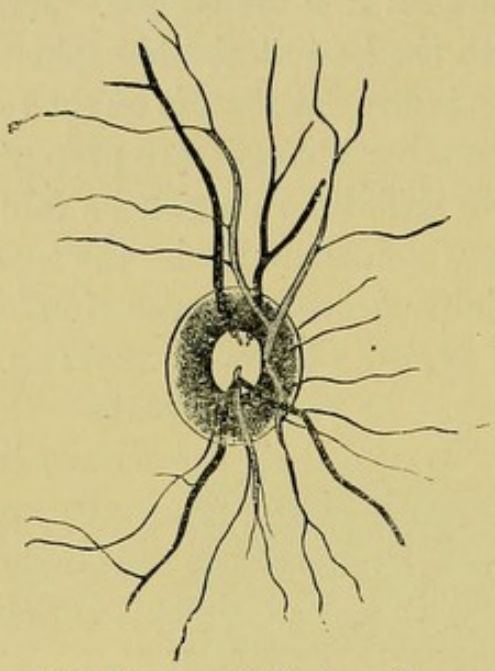
As. may be measured either by trial with glasses, by the shadow test (p. 75), or by ophthalmoscopic estimation (p. 78) of the refraction of the retinal vessels in the two chief meridians. A comparatively easy qualitative test is found in the apparent shape of the disk, which, instead of being round, is more or less oval. In the erect image the long axis of the oval corresponds to the meridian of greatest refraction, and is, therefore, as a rule, nearly vertical, Fig. 129.

In the inverted image, Fig. 130, the direction of the oval is at right angles to the above, provided that the object lens be nearer than its own focal length to the eye. As. is suspected when, in the erect image, an undulating retinal vessel appears clear in some parts and indistinct in others, an appearance which may be taken for retinitis if the examination be confined to the erect image. It may be imitated by looking at a wavy line through a cylindrical lens.

In the indirect examination the shape of the disk changes on withdrawing the lens from the patient's eye. It will be

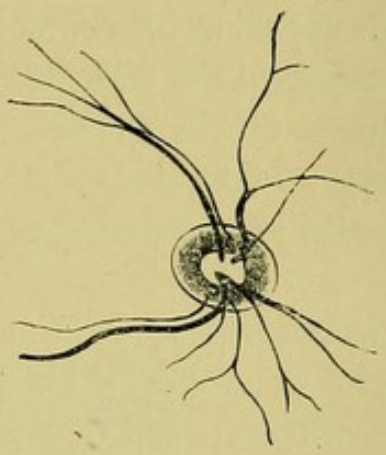
remembered that in M. the image increases as the lens is withdrawn (p. 334, 2), that in E. its size remains the same,

FIG. 129.



Erect image of disk in astigmatism, with meridian of greatest refraction nearly vertical. (WECKER and JAEGER.)

FIG. 130.



The same disk seen by the indirect method. (WECKER and JAEGER.)

while in H. it diminishes, Fig. 119. Thus, in a case of simple M. As. in the vertical meridian, that dimension of the disk which is seen through the vertical meridian will enlarge on distancing the lens; from being oval horizontally when the lens is close to the eye, it becomes first round and then oval vertically on withdrawing the lens. In the other forms of As. the same holds true; the image enlarges either absolutely as in M. As., or relatively as in H. As., in the direction of the most refracting meridian.

The subjective tests for As. are very numerous, but all depend on the fact that if an astigmatic eye look at a number of lines drawn in different directions, some will be seen more clearly than others. The form of this test is not a matter of great consequence, provided that the lines are clear, not too fine, and are easily visible with about half the

normal V. at from 3 m. to 6 m. The forms resembling a clock-face with bold Roman figures at the ends of the radii are very convenient, and I prefer the pattern recommended by Mr. Brudenell Carter (see Appendix) to any other that I have used. On this face are three parallel black lines separated by equally wide white spaces, and which collectively form a "hand" that can be turned round into the positions of best and worst vision.

The easiest case for estimation is one of simple H. As., in which the eye is under atropine. Many cases of simple M. As. are almost as easy to test. In a given case let the eye be E. in the vertical meridian, and H. in the horizontal. With Acc. paralyzed, rays refracted by the vertical meridian will be accurately focussed on the retina, while the focus of those refracted by the horizontal meridian will be behind the retina, Fig. 128, 1, and consequently form on it a blurred image. Now the rays which strike in the plane of the vertical meridian are those which come from the borders of horizontal lines; hence the patient under consideration will see the lines at a distance of 3 m. to 6 m. quite clearly when the "hand" is horizontal, except their ends, which will be blurred. The rays which strike in the plane of the horizontal meridian are those which proceed from the sides of vertical lines, and as this meridian is hypermetropic, the lines in the "hand," when placed vertically, will be indistinct, except their ends, which will be sharply defined. We now leave the "hand" vertical, and test the refraction for the lines in this position (*i. e.*, for the horizontal meridian) in the ordinary way and find, *e. g.*, that with + 2 D. they are seen most clearly, though not perfectly. On substituting for the spherical glass, + 2 D. cylinder with its curvature horizontal—*i. e.*, its axis vertical, the lines of the hand and all the figures on the clock will be seen perfectly; the vertical lines and figures will be seen through the horizontal meridian cor-

rected by the cylinder lens, and the horizontal figures through the unaided vertical meridian, the rays which pass through the cylinder in this meridian not being refracted.

In a case of simple M. As. in the vertical meridian the lines of the "hand" will be dull or invisible when horizontal, while when vertical they will be clear. On trial a concave cylinder will be found, which with its curvature vertical, axis horizontal, makes the lines of the hand quite clear when horizontal, and all the figures quite plain.

The cases of compound and mixed As. are less easily dealt with by this test. It is generally best to find, in the usual way, the spherical glass which gives the best result for the distant types, and then, arming the eye with this glass, to test for As., with the clock-face and cylindrical lenses, as in the simple cases described above. As the letters of Snellen's distant types are made up of lines running in various directions, As. can be very well tested with these, and in actual practice the clock-face is not necessary in most cases.

We may use, instead of a cylindrical glass, a narrow slit in a round plate of metal which can be placed in the direction of either of the chief meridians, the spherical glass being then found with which, in each meridian, the patient sees best. One chief meridian may be ascertained by finding the direction of the slit which gives the best sight with the spherical glass chosen in the preliminary examination, and the other meridian by finding the glass which gives the best result with the slit at a right angle to the former direction.

Another method, that of Javal, consists in making the patient highly myopic for the time being, by means of a convex lens, unless he be myopic already; then accurately finding his far point for the least myopic meridian, and

lastly finding the concave cylinder which is needed to reduce the opposite meridian to the same refraction.

Ophthalmoscopic estimation and retinoscopy, however, save much time, especially in mixed As. If As. be measured by direct ophthalmoscopic examination, we may remember that the axis of the correcting cylinder will be parallel to the vessel used as a guide to either of the chief meridians; and that in retinoscopy the same axis is parallel to the *edge* of the shadow. Thus if a vertical vessel be clearly seen with + 2 D., the horizontal vessels being best seen with no lens, retinoscopy will also show H. 2 D. for the shadow moving horizontally—*i. e.*, with a vertical edge, and the patient will choose a cylinder of + 2 D. with its axis vertical—*i. e.*, its curvature horizontal because the horizontal meridian of his eye has H. 2 D., the vertical meridian being E.

Whatever means be employed, the degree of As. is expressed by the difference between the glasses chosen for the two chief meridians; or by the cylindrical lens which, added to the chosen spherical, gives the best result for the lines or the distant types. When cylindrical glasses are ordered the whole of the astigmatism should be corrected. It is not usually necessary to correct astigmatism of less than 1 D.; but exceptions to this rule are not uncommon, some patients deriving marked relief from the correction of lower grades.

Vision is often defective in As., and in the high degrees we are often obliged to be content with a very moderate improvement at the time of examination. This may sometimes be explained by the retina never having received clear images—*i. e.*, never having been accurately practised (p. 271); V. in such cases often improves after proper glasses have been worn for some months. In other cases irregular As. is the cause of the defect. Much also depends on the intelligence of the patient; some persons are

far more appreciative of slight changes in the power, or in the direction of the axis of the cylinder than others, and this apart from the absolute acuteness of sight.

Unequal refraction in the two eyes (Anisometropia). It is common to find that one eye has more H., more M., or more As. than its fellow; or that one is normal while the other is ametropic. When the difference is not more than is represented by 1.5 D., and V. is good in both (see p. 271), the refraction may with advantage be equalized by giving the glasses which correct each eye, and the development of divergent squint may sometimes be prevented by the increased stimulus to binocular vision thus given. But equalization is seldom possible if the difference be greater, though, especially in myopic cases, advantage is sometimes gained by partial equalization. On the other hand, some patients, probably those who do not possess binocular vision, will not permit even a partial equalization. When no attempt is made to harmonize the eyes, the spectacles ordered should suit the *less* ametropic eye. Often, when one eye is E. and the other M., each is used separately for different purposes, and both remain perfect; but if one be As. or very H., it is generally defective from want of use.

In anisometropia the Editor has found that hyperphoria is present in all cases in which the difference in refraction between the eyes is at all marked, even when associated with a moderate degree of esophoria or exophoria; consequently if binocular vision be aimed at, a partial correction of the hyperphoria should always be attempted by incorporating vertical prisms into the correcting lenses.

Contrary to what might be expected, anisometropia is seldom, if ever, corrected by unequal action of the two ciliary muscles.

Presbyopia (Pr.).

Presbyopia, old sight, often called "long-sight," is the result of gradual recession of p, which takes place as life advances, and which causes curtailment of the range or amplitude of Acc. (p. 50). From the age of ten (or earlier) onward, p is constantly receding from the eye. When it has reached 9″ (22 cm.)—*i. e.*, when clear vision is no longer possible at a shorter distance than 22 cm., Pr. is said to have begun. The standard is arbitrary, 22 cm. having been fixed by general agreement as the point beyond which p cannot be removed without some inconvenience, the point where age begins to tell on the practical efficiency of the eyes unless glasses are worn. In the normal eye this point is reached soon after forty, and the rate of diminution is so uniform that the glasses required to bring p to 22 cm. may often, if necessary, be determined merely from the patient's age. But as there are exceptions to this rule, even for normal eyes, and as allowance has to be made for any error of refraction (H. or M.), it is unsafe in practice to rely upon age except as a general guide.

The slow failure of Acc., causing Pr., depends upon senile changes in the lens, which render it firmer and less elastic, and therefore less responsive to the action of the ciliary muscle. There can be little doubt, however, that failure of the ciliary muscle itself, or of its motor nerves, also forms an important factor in those cases where Pr. comes on earlier or more quickly than usual; but it is a curious fact that in these cases of premature Pr. the mobility of the iris is not affected..

As Pr. depends on a natural recession of the near point, it occurs in all eyes, whether their refraction be E., M., or H. In M., however, Pr. sets in later than in a normal eye, because for the same *range* of Acc. the *region* is always nearer than in the normal eye. In H., on the contrary,

Pr. is reached sooner than is normal, because for the same *range* of Acc. the *region* is always further than in the normal eye. Thus in an E. eye a power of Acc. = 4.5 D. gives a *range* from r = infinity to p = 22 cm. (the focal

FIG. 132.



Region and range of Acc. in E., M., and H. Range of Acc. diminishes with age.



The numbers along the top show the range of Acc. in dioptres from infinity (∞), or beyond it in H., to 15 D. The numbers beyond ∞ represent dioptres of Acc. necessary to correct H. Observe that the *range* of Acc. is always the same at the same age, though its *region* varies with the refraction of the eye.

length of 4.5 D., see p. 50)—*i. e.*, Pr. is just about to begin; at æt. 50, Acc. = 2.5 D., and p = 40 cm. (the focal length of 2.5 D). In a case of M. 3 D., æt. 50, the *range* being = 2.5 D., the *region* of Acc. lies between 33 cm. (the r for this eye) and 18 cm. (= focal length of 3 + 2.5, or 5.5 D.); Pr. has not yet began. In a case of H. 3 D. with 4.5 D. of Acc. 3 D. of it are used in correcting the H.—*i. e.*, in bringing r to infinity, and only 1.5 D. remains; p

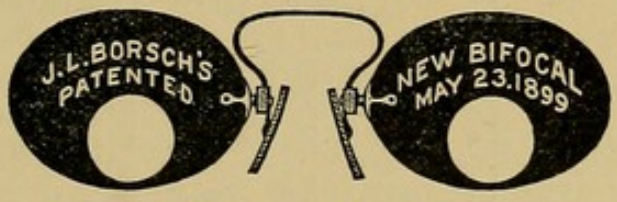
is therefore at 66 cm. = focal length of 4.5 — 3, or 1.5 D.), and a + lens of 3 D. is needed to bring p to 22 cm.; there is Pr. = 3 D. The only cases in which Pr cannot occur are in M. of more than 4.5 D. Thus if M. = 7 D., r is at 14 cm., and though, with advancing years, p will recede to 14 cm., it cannot go further, cannot reach 22 cm.; the patient, who never could see at a greater distance than 14 cm., has simply lost the power to see at a shorter distance. Fig. 132 shows these facts in a graphic manner.

TREATMENT. Convex spectacles are found, by the aid of the Table at p. 364, with which the patient can read at 22 cm..

In practice it is always advisable to examine for H. or M., by taking the distant vision, and trying the patient for m. H. and M. If m. H. be found, arm the patient with the glass which neutralizes it and makes him E., and then add the convex glass that should, by the Table, be required to bring p to 22 cm. If M. be found, subtract its amount from the corresponding convex glass.

As Pr. is usually associated with H., M., or As., it is often necessary that the ametropia should be corrected

FIG. 133.



also; this necessitates the wearing of two sets of glasses. The inconvenience and annoyance necessitated by this have been largely overcome by the bifocal slips, so called, which are small segments of lenses cemented upon the distance lenses. As these slips are somewhat unsightly, and as many patients object to wearing them for cosmetic reasons, Harlan has substituted a small lens made of flint glass for the bifocal, and by sinking it into the distance lens made of

crown glass gained the increased refraction necessitated by the Pr. by means of the higher index of refraction of the flint glass.

In prescribing for Pr. we must often order rather less than the full correction. For instance, if Acc. be almost entirely lost, p is practically removed to r, and the glass which will bring p to 22 cm. will also bring r to the same, or nearly the same point, and the patient will be able to see clearly only just there. Now, 22 cm. is too near for sustained vision, and such patients often prefer a glass which gives them a near point of from 30 to 40 cm. (12″ to 16″), though in choosing it they sacrifice the power of easily reading very small print. The difficulty experienced by these patients in reading with glasses which give $p = 22$ cm. depends on the unaccustomed strain thereby thrown on the internal recti; and it may be removed or lessened by adding to the convex glasses, prisms, with their bases toward the nose, Fig. 16; or by decentring the ordinary convex lenses inward, Fig. 17.

PRESBYOPIA TABLE FOR EMMETROPIC EYES.

Age.	Distance of p.		Pr. expressed by the lens necessary to bring p to 22 cm. or 9″.	
	Cm.	Inches.	Dioptres.	Paris inch scale.
40 . . .	22	9	0	0
45 . . .	28	11	+1	$+\frac{1}{36}$
50 . . .	43	17	2	$\frac{1}{18}$
55 . . .	67	27	3	$\frac{1}{12}$
60 . . .	200	72	4	$\frac{1}{9}$
65 . . .	Infinity.		4.5	$\frac{1}{8}$
70 . . .	Acquired H = 1 D.		5.5	$\frac{1}{6\frac{1}{2}}$
75 . . .	" H = 1.5 D.		6	$\frac{1}{6}$
80 . . .	" H = 2.5 D.		7	$\frac{1}{5}$

CHAPTER XXI.

STRABISMUS AND OCULAR PARALYSIS.

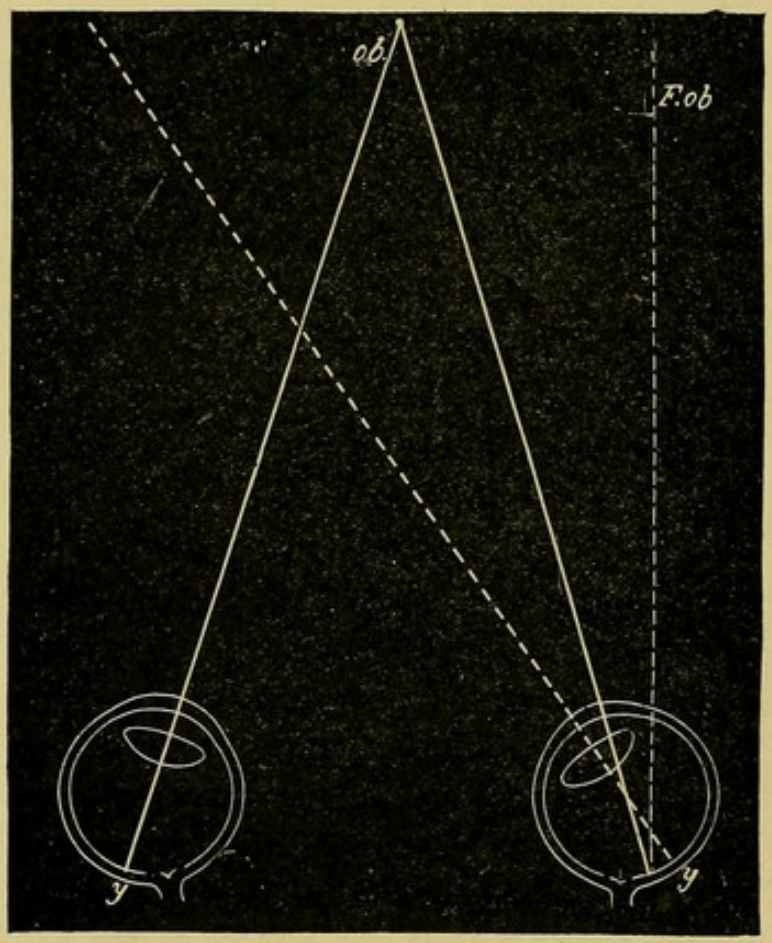
STRABISMUS exists whenever the two eyes are not, as they ought to be, directed toward the same object. The eye is "directed toward" an object when the image is formed on the most sensitive part of the retina, the yellow spot; the straight line joining the centre of this image with the centre of the object is the "visual axis."[1] The action of the ocular muscles is normally such as to keep both visual lines always directed to the object under regard, binocular but single vision being the result. Although each eye receives its own image, only one object is perceived by the sensorium, because the images are formed on parts of the retinæ which "correspond" or are "identical" in function—*i. e.*, which are so placed that they always receive identical and simultaneous stimuli.

But if, owing to faulty action of one or more of the muscles, one eye deviate, and the visual lines cease to be directed toward the same object, the image will no longer be formed on the y. s. in both eyes. In one of them it must fall on some other and non-identical part of the retina, and the result is that two images of the same object

[1] We sometimes meet with an *apparent squint*, either external or internal. The *optic* axis of the eye passes from a point rather to the inner side of the y. s. through the centre of the cornea, and forms a small angle ("angle *a*") with the *visual* axis, the line which joins the y. s. to the object looked at, and which commonly cuts the cornea rather within its centre. As we judge of the apparent direction of a person's eyes by the centres of his corneæ—*i. e.*, by the *optic* axes, a slight apparent outward squint will be produced if the angle, *a*, be, as in many hypermetropic eyes, larger than usual, and an apparent convergent squint if, as in myopia, it be smaller. Apparent squint is always slight, and the screen test described in the text gives a negative result.

are seen (Diplopia, p. 379). In Fig. 134 *y* is the y. s. in each eye, and the visual line of the R. eye (the thick, dotted line) deviates inward; hence the image of the object (*ob.*) which is formed at *y* in the L. eye, will in the R. eye fall on a non-identical part to the inner side of *y*. *ob.* will be seen in its true position by the L. eye To the R. eye, however, it will appear to be at *F. ob.*, because the part

FIG. 134.

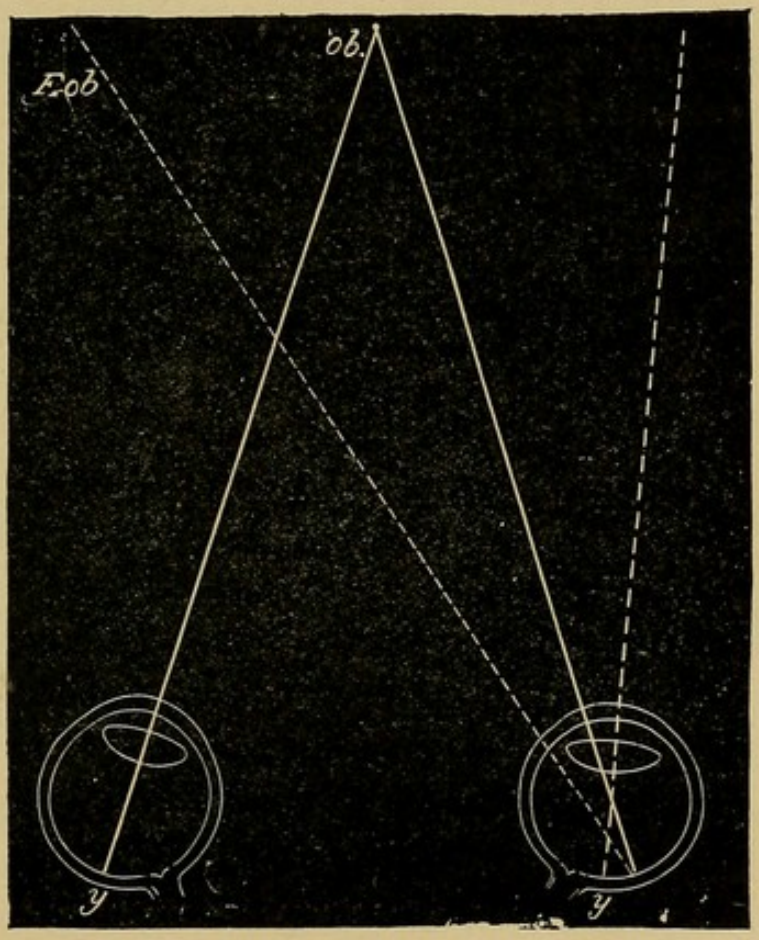


Shows the position of the double images in diplopia from convergent or crossed strabismus. The images are homonymous, or correspond in position to the eyes.

of the R. retina which now receives the image of *ob.* was accustomed, when the eye was normally directed, to receive images from objects in the position of *F. ob.*; and in consequence of this early habit *F. ob.* is the position to which every image formed on this part of the retina is refered.

Hence, if the eye deviate toward its fellow (convergent squint—as in Fig. 134), the false image will seem to the squinting eye to be in the opposite direction; the image (*F. ob.*) for the R. eye being referred to the patient's R., and that for the L. eye (*ob.*) to his L., in convergent or crossed strabismus the double images correspond in position to the eyes, or are *homonymous.* Similar reasoning will

FIG. 135.



Position of double images in divergent strabismus. The images are crossed.

show that if the eye deviate away from its fellow, Fig. 135, divergent squint, the position of the double images must be reversed, and the image belonging to the R. eye appear to be to the left of the other; hence, in divergent squint the double images are *crossed.*

Since the image of *ob.* in the squinting (R) eye is formed on a portion of the retina, more or less distant from the most perfect part (the y. s.), it will not appear so clear or so bright as the image formed at the y. s. of the sound (or "working") eye; it is called the "false" image, that formed in the working eye being the "true" one. The greater the deviation of the visual line (*i. e.*, the greater the squint) the wider apart will be the two images appear and the less distinct will the "false" image be.

The y. s. (*y*) of the squinting (R.) eye will receive an image of some different object lying in its visual line (shown by the thick dotted line); this image, if sufficiently marked to attract attention, will be seen, and will appear to lie upon the image of *ob.* seen by the "working" (L.) eye; two equally clear objects will be seen superimposed. But, as a rule, only one of these images is attended to, the perception of the other being habitually suppressed, even sooner than that of the "false image" (p. 269); the suppressed image always belongs to the squinting eye.

Squinting is not always accompanied by double vision because: (1) if the deviation be extreme, the false image is formed on a very peripheral part of the retina, and is so dim as not to be noticed; conversely, the less the squint the more troublesome is the diplopia, when present; (2) as already mentioned (p. 270), after a time the "false image" is suppressed; or the eye may have been very defective before the squint came on.

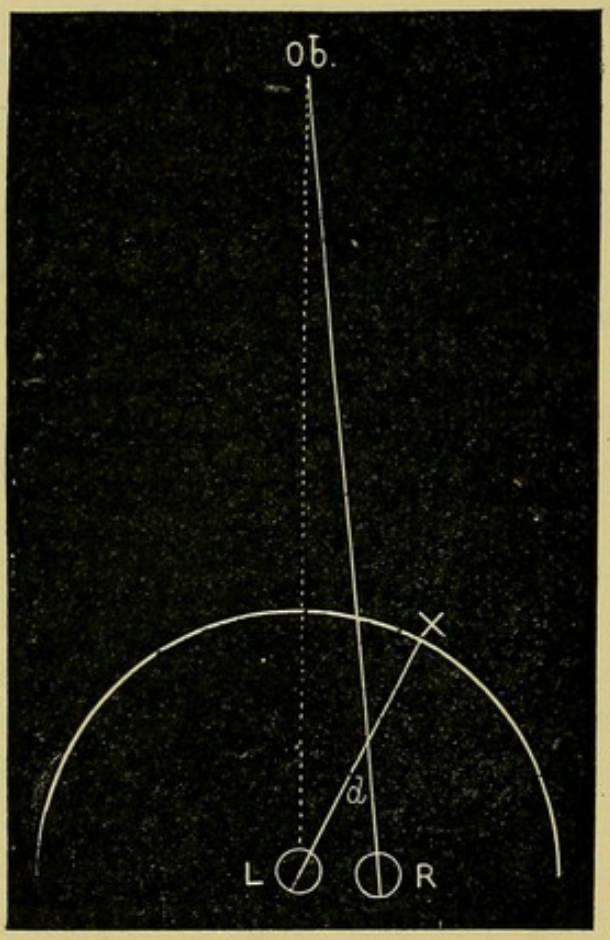
When a squint is well marked there is no difficulty in identifying the squinting eye as the one which is misdirected when an object is held up to the patient's attention: in most cases the patient always squints with the same eye, but a few persons can squint with either indifferently—*alternating squint.* Nor is there often any doubt as to whether the squint is internal (convergent) or external (divergent)—*i. e.*, whether the axis of the squinting eye crosses that of

its fellow between the patient and the object he looks at, or crosses it beyond this object, or even positively diverges from it; upward or downward squint, though less common, is almost as evident. But to prove beyond doubt which is the squinting eye, direct the patient to look at a pencil held up in the middle line at about 18″ from his face, and with a card or piece of ground-glass cover the apparently sound, or "working" eye; the squinting eye will at once move so as to look at, or "fix" the pencil, proving that it had previously been misdirected. If the sound eye be watched behind the screen it will be seen to squint as soon as the affected eye "fixes" the object; this is known as the *secondary squint*, and its direction is the same as that of the original or *primary squint*. Thus if the primary squint be convergent, the secondary will also be convergent. In squint from overaction, or from mere disuse, of one muscle, the secondary and primary deviations are equal, but in paralytic squint the secondary often exceeds the primary. If the squinting eye retain full range of movement—*i. e.*, move in companionship with its fellow in all directions, the squint is termed *concomitant*, in contradistinction to *paralytic;* hence in every case of squint it is necessary to test the mobility of the eyes. It is also important to note whether the squint is constant or only occasional (*periodic*).

It was, until lately, usual to measure the squint, when necessary, by means of a scale placed on the lower lid and graduated in such a way as to indicate in lines (or mm.) the amount of deviation. The centre of this scale, marked zero, is placed over the centre of the lid, and therefore corresponding to the centre of the pupil if there be no squint; the number which corresponds to the centre of the pupil of the squinting eye gives the linear measurement of the deviation. A more accurate and rational method, introduced by Landolt, and known as the angular method,

determines the size of the angle between the positions of the visual axis of the eye when squinting and when properly directed. In Fig. 136, L is the squinting left eye of the

FIG. 136.



Angular measurement of squint. (After LANDOLT.)

patient placed at the centre of a perimeter; L ×, the direction of its visual axis; L Ob, the direction its visual axis should have; Ob an object, as far off as possible, at which the patient is to look; × a small candle flame which the observer, stationed close behind the perimeter, moves along the arc until he sees its image reflected from the centre of the squinting cornea; the size of the angle × L Ob, read off on the perimeter, is nearly the same as that of the angle of deviation. A convenient method of estimating the

amount of angular deviation, introduced by Hirschberg, consists in the observation of the corneal reflex from a candle or ophthalmoscope mirror held about a foot from the eye. When the eyes are properly directed, the position of the reflex occupies the centre of the pupil in each eye unless the angle α be very large. If the eye squint inward, the reflex falls on the outer side of the centre. The pupil being of moderate width, 3 mm., if—

1. The reflex be nearer centre of p. than edge, deviation is <10°
2. " " at edge of p. deviation is . . 12°—15
3. " " midway between edge of p. and edge of C. deviation is 25
4. " " at edge of C. deviation is . . . 45

Strabismus may arise from any one of the following muscular conditions: (1) over-action; (2) weakness following over-use; (3) disuse of an eye whose sight is imperfect; (4) stretching and weakening of a tendon after tenotomy; (5) from paralysis of one or more of the muscles.

Fuchs[1] has shown that considerable variations occur in the attachments of the recti and obliqui to the sclerotic. Such variations in the attachment and power of the muscles probably operate as predisposing causes of the squint in groups 1, 2, and 3.

1. Over-action of the internal recti gives rise to the **convergent squint** of hypermetropia. The association of convergent squint with hypermetropia was first observed by Donders and explained by him in the following way: The relationship between accommodation and convergence is a remarkably close one; most people are unable to accommodate without, at the same time, converging their visual axes. Moreover a given degree of accommodation carries with it a constant degree of convergence. Hypermetropes are obliged to use their Acc. to see even distant things clearly; they are generally unable to dissociate this Acc.

[1] Fuchs: Graefe's Arch., xxx., abstracted in Ophth. Review, vol. iv. 1885, 143.

from its usual amount of convergence. So that in fixing an object at 50 cm. distance, requiring Acc. of 2 D., a hypermetrope of 2 D. uses 4 D. of Acc. in order to see it clearly. But 4 D. of Acc. in the normal eye goes with convergence for a point at 25 cm. distance. Such a person, therefore, has to do two things at once, to look at an object distant 50 cm., and to make his visual axes meet at 25 cm. The former he does by directing an eye—*e. g.*, the R.—to the object 50 cm. off; the latter by converging the visual axis of the L. so that it meets that of the R at 25. cm. In this case the L. eye will squint inward, but both internal recti will act equally in bringing about the convergence, and both eyes will use as much accommodation as a pair of normal eyes would do at 25 cm. In most cases the squint always affects the same eye, and this is generally accounted for by some original defect of the eye itself, such as a higher degree of H. or As., or a corneal opacity; but people who see equally well with each eye often squint with either indifferently (*alternating squint*). This explanation, though it accounts for a large number of the cases of concomitant convergent squint, is not a complete one—squint is not present in every case of H.; it is not always most marked in the highest degree of squint; and some cases of convergent squint occur in E. and M. Schweigger believes that a want of muscular balance is the main cause of strabismus, and that in convergent squint the internal recti preponderate over the external; in H. there is a congenital tendency toward preponderance of the internal recti, and in myopia of the external. Hansen Grut thinks that the preponderance is dependent on the innervation of the muscles. In cases of long standing the range of movement of the squinting eye is often deficient.

This "concomitant" convergent strabismus generally comes on early in childhood, as soon as the child begins

to look attentively and use Acc. vigorously in regarding near objects. In examining cases we shall be struck by finding that (*a*) in some the squint is noticed only when Acc. is in full use—that it appears and disappears under observation, according as the child fixes its gaze on a near object or looks into space, *periodic squint.*

Periodic squint often occurs, chiefly when the child is nervous or tired; several patients have assured me that their occasional convergent squint scarcely ever came on except when eating.

(*b*) In others the squint is constant, but is more marked during strong Acc.; (*c*) it is constant, invariable, and of high degree; (*d*) in most cases patients who see equally well with each eye often squint with either indifferently, *alternating squint.* The squint causes diplopia, and to avoid this inconvenience patients for the most part soon learn to ignore (or "suppress") the image formed in the squinting eye, the result usually being that this eye becomes very defective. This power of suppressing the false image is learned most easily in very early life. In alternating squint no permanent suppression occurs, and consequently both eyes remain good.

The squint sometimes disappears spontaneously as the child grows up; this might be explained by an increased power of dissociating Acc. from convergence, or by a diminution of H. from elongation of the eye, or by a general tendency in all persons, and of this there is other evidence, to weakening of the internal recti with advancing age.

Treatment of Convergent Hypermetropic Squint. (*a*) If the squint be periodic, it can be cured by the constant use of spectacles which nearly correct total H.

(*b*) The same is true in some cases where the squint, though constant, is alternating or varies in degree, being greater during Acc. for near than for distant objects.

(*c*) If the squint be constant in amount and of some years' standing, operation is usually necessary. As the squinting eye is then usually very defective (p. 269), the removal of the deformity is the chief object of the operation, binocular vision being comparatively seldom restored. Hence, in view of the tendency to spontaneous cure already mentioned, I think it better, as a rule, not to operate on children below the age of six, especially as in younger children we cannot always tell whether or not the squint be still periodic. The most rational treatment for children under four, when glasses may often be began, is to cover the eyes alternately with a blind, for some hours daily, to ensure each eye being alternately used; but this plan can seldom be carried out.

In older persons orthoptic training, as suggested by Javal, should be essayed. As it is necessary for this purpose that the patient should be conscious of double images, the squinting eye must be exercised with a prism base downward, and a candle-flame as visual object. After diplopia has been obtained a large sheet of cardboard is held upright between the eyes, and the patient told to regard a candle-flame several metres in front of him. The screen is now removed, and an attempt made to fuse the images by means of a stereoscope, into which + S. 6 D. lenses have been introduced in place of the usual prism. The distance between the pictures in the stereoscope is then diminished until the patient is just able to fuse them.

When operation is decided upon, it is a safe rule to divide only one internal rectus at a sitting. At the end of a few weeks, if the squint still be considerable, the operation is performed on the other eye.[1]

Muscular asthenopia or actual divergence is very likely

[1] Regulations for operating in convergent strabismus in relation to its degree have been laid down by various authors; recently by Hirschberg: Centralblatt für Augenheilkunde, 1896, p. 5.

to come on some years later if both tendons are needlessly divided. It is safer to leave slight convergence than to run this risk. See also Divergent Strabismus.

2. **Divergent squint** from weakness of the internal recti, *insufficiency of convergenee*, depends upon relaxation or absolute weakening of the internal recti. It is most common in M., but is not infrequent in H., and even in E. This form of squint sets in gradually, with difficulty in using the eyes for long together for reading, etc., the internal recti not being able to keep up convergence, *muscular asthenopia;* in this stage it may often be detected by covering one eye while the patient looks attentively at some near object, for the covered eye will diverge when thus excluded, *latent divergent squint*, though in the interest of binocular vision convergence may be maintained for a short time when both eyes are open. The position of the eyes may be more exactly ascertained by the use of Maddox's rod. Latent divergent strabismus is sometimes a temporary condition due to over-use of the eyes, or want of general vigor, in young adults. Anything which lessens the importance of binocular vision predisposes to divergent squint—*e. g.*, defective sight of one eye from anisometropia. Latent divergence is extremely apt to pass gradually into manifest permanent divergent squint. In this form of strabismus the eye can be moved into the inner canthus, even in extreme cases, by making the patient look sideways, though not by efforts at convergence, and it is thus but rarely that the cases simulate paralysis. Tenotomy of the external rectus, and even "advancement" of the weakened muscle, are often needed. In slight cases the symptoms are sometimes quite cured by wearing prisms with their bases toward the nose; but, as far as I know, one can seldom predict success with any certainty from their use. One of the most troublesome features in muscular asthenopia is its great variability with the patient's

state of health; the symptoms sometimes disappear entirely in a bracing climate, returning as soon as the patient comes back to his less invigorating home air.

3. **Strabismus** from disuse is also nearly always divergent, depending as it does on relaxation of the internal rectus. It occurs in cases where convergence is no longer of service, as when one eye is blind from opacity of the cornea, or other cause, or where the refraction of the two eyes is very different (p. 360). Tenotomy of the external, with or without advancement of the internal rectus, may be performed.

4. **Stretching and weakening of the internal rectus** after division of its tendon for convergent squint may give rise to divergence, simulating that caused by paralysis of the internal rectus. The caruncle in these cases, however, is generally much retracted, and this, together with the history of a former operation, will prevent any mistake in diagnosis. Such a squint can always be lessened, and often quite removed, by an operation for readjustment or advancement of the defective muscle.

5. **Heterophoria.**—The tests for heterophoria, or latent squint, have already been given (see p. 51). Sometimes, however, the use of the Maddox rod will not be necessary to ascertain the existence of these deviations, for the simple holding of a colored glass before one eye will be sufficient to remove the inducement to binocular vision, and any latent squint will at once become manifest. The images may also be separated by a prism. Thus, if a prism of 10° be placed with its base up before one eye, any lateral separation indicates the amount of exophoria or esophoria; crossed diplopia indicating the former, homonymous diplopia the latter (modified Graefe test).

In obtaining the distance, as well as the near muscle-balance, it is essential that as much of any existing deviation be made manifest as possible. It suggested itself to

the Editor that it would be well to endeavor to measure the deviation that the eye undergoes when it is screened off in the ordinary refraction-test, whilst the other eye fixes the test-card sharply in the endeavor to obtain the best visual acuity. To accomplish this, the vision of the right eye is first obtained, the left eye being obscured by an opaque metallic disc. This done, the right eye is obscured by the disc and the left eye made to regard the chart. So soon as the vision of this eye has been obtained, instead of removing the shield from before the right eye and permitting the patient to bring the eyes into a state of parallelism by the unconscious desire for fusion necessary for binocular vision, the patient is told to regard a bright electric light placed on a level with the line of test-letters that he has just read, and but a few inches from it, the right eye still being covered. The Maddox rod is then lowered before the left eye, the patient's attention called to the streak, the disc quickly removed from before the right eye, and the patient requested to give the relative positions of the light and the streak. Any deviation, lateral or vertical, is at once measured by means of the rotary prisms that are in position before the eyes. The method is a rapid and satisfactory one, and has frequently revealed the existence of insufficiencies that were not rendered manifest by the usual method of employing the rod-test. The same method has been utilized as a part of every refraction-test. After the refraction of one eye has been determined, the correcting lenses are allowed to remain in position back of the metallic disc that is placed before the eye, while the other eye is examined. So soon as this is accomplished the patient is requested to transfer his gaze to the light, a red Maddox rod is dropped before the eye, and the shield is removed from its fellow, when the slightest deviation will be made manifest and can be accurately determined by the prisms. This last procedure has been

of great value in many intricate cases, and has often directed the attention to the true muscle-error. It is absolutely essential for this test that the point of light at which the patient is requested to transfer his gaze from the letters on the test-chart should be bright and close to the row of letters that he has just read, else the excursions of the eye will be too great, and so great a movement required that impulses will be generated in the deviating eye that will defeat the purposes of the test. This has been accomplished by means of a simple apparatus devised by Messrs. Wall & Ochs, of Philadelphia, which consists of an electric light shaded by a Thorington chimney, attached to a metal rod placed a few inches in advance of and to the side of an ordinary test-card. The light may be adjusted to correspond to any row of letters on the chart, so that in any event the eye will not have to make a greater movement than the few inches from the letters to the light. The light that illuminates the chart is also electric, and, in common with the light for the muscle-test, is so arranged that it may be operated by the surgeon at the patient's side by means of switches. The moment the refraction is ascertained the light in the chimney is turned on and that for the chart off, so that a perfect contrast is obtained and the double images invited to appear and persist.

As a result of the muscle-tests made in this manner, hyperphoria was observed to exist in many cases in which it did not reveal itself to the usual tests with the Maddox rod, or to the disassociation of images accomplished by the use of prisms; and furthermore it was ascertained that muscle-balance is present when the phorometer shows at 5 m. 2° or 3° of homonymous diplopia, and from 2° to 4° of crossed diplopia at the reading distance. Under such conditions abduction will be found to equal 8° or 9° and adduction from 18° to 25°, the ratio that exists in the majority of well-balanced eyes.

6. **Paralytic squint.** The deviation is caused by the unopposed action of the sound muscles. When the palsied muscle tries to act, the eye fails, in proportion to the weakness, to move in the required direction. In many cases there is only slight paresis, and the resulting deviation is too little to be objectively noticeable; but in such cases the diplopia, as mentioned already, is very troublesome, and it is for this symptom that the patient comes under care. Further, in these slight cases the symptoms often vary with the effort made by the patient. In paralysis of the third nerve the several branches are often affected in different degrees, and the strabismus and diplopia are then complex. When paralysis of any ocular muscle is of long standing, secondary contraction of the opponent seems sometimes to occur, and complicates the symptoms. Further difficulty in diagnosis is occasionally caused by the sound yoke-fellow[1] of the paralyzed muscle acting too much, in obedience to efforts made by the latter; when this happens the squint will sometimes, even when both eyes are uncovered, affect the sound instead of the paralyzed eye—*i. e.*, it will alternate.

12. **Diplopia** (**double sight**) is almost always a result of squint, and is usually most troublesome when the deviation is so slight as to be hardly perceptible. Diplopia caused by squint is, of course, binocular, and disappears when one eye is covered. Uniocular diplopia, double sight with one eye, however, often occurs in commencing cataract, and sometimes in healthy but astigmatic eyes; it has also been met with in some cases of cerebral tumor. In the former cases it has a physical cause in the crystalline lens (see Cataract); in the latter it must depend upon some psychical change.

[1] Yoked or conjugate muscles are the muscles of opposite eyes which act together in producing lateral and vertical movements—*e. g.*, the internal rectus of one eye acts with the external rectus of the other in movement of the eyes to the R. or L.

To find out what defect of movement is causing binocular diplopia, darken the room, and ask the patient to follow with his eyes a lighted candle, held about 6′ from him, moved successively into different positions, and to describe the relative places of the double images in each position. Ascertain which of the two images belongs to each eye by placing before one eye a strongly colored glass, or by covering one eye and asking which image disappears. In many cases the image formed in the squinting eye, the "false" image, is less bright or distinct, and this difference gives a valuable means of distinguishing the sound from the affected eye; but the patient does not always notice a difference between the two images, and there may then be difficulty in proving which eye is at fault. The patient's replies may be recorded on such a diagram as Fig. 120; other radii may, of course, be added for intermediate positions; the false image is marked by the dotted line, the true one by the unbroken line. With this graphic representation of the candle as it appears to the patient, we can deduce from the apparent position of the false image what movements of the corresponding eye are at fault, and, consequently, which muscle or muscles are defective. It is *essential that the patient should not move his head* during the examination, and that he remain throughout at the same distance from the candle. Remember that, in the extreme lateral movements, the nose eclipses one image. When the double images are very wide apart—*i. e.*, when there is much squint, the patient often fails to notice the false image.

For the diagnosis of a case of diplopia it is often sufficient to ask in which directions the double sight is most troublesome, and how the images appear in respect to height, lateral separation, and apparent distance from the patient. Chapter XXI.

The most common forms of paralytic squint are due to

affection, separately, of the external rectus (sixth nerve), superior oblique (fourth nerve), or of one or all of the muscles supplied by the third nerve, internal superior and inferior recti, inferior oblique, levator palpebræ.[1]

Paralysis of the external rectus (*sixth nerve*) causes a convergent squint, from preponderance of the internal rectus, which, except in the slightest cases, is usually very noticeable. Movement straight outward is impaired, and if the paralysis be complete, the eye cannot be moved outward beyond the middle line of the palpebral fissure. There is homonymous diplopia; the two images, when in the horizontal plane, are upright and on the same level; the distance between them increases as the object is moved toward the paralyzed side, but it diminishes, or the images even coalesce, in the opposite direction. Thus in paralysis of the left external rectus, Fig. 137, uppermost figure, the images separate more as the object is moved to the patient's left, but approach one another, and finally coalesce, as it is moved over to his right. In slight cases the diplopia ceases when the patient looks at an object a few inches off, but reappears when he gazes straight forward at a distant object. In the upper part of the field the false image is sometimes lower, and in the lower part of the field higher than the true one. I have many times noticed that the pupil is larger in the affected eye than in the other, a condition which we should not expect.

In paralysis of the superior oblique (*fourth nerve*) there is either no visible squint, or only a slight deviation upward and inward. But when the eyes are directed below the horizontal, very troublesome diplopia arises from the defective downward and outward movement, and loss of rotation of the vertical meridian inward, to which the lesion gives rise. In downward movements, especially downward

[1] In 77 cases of paralysis of a single oculomotor nerve I found the third nerve affected in 31 cases, the fourth in 9, and the sixth in 37.

and toward the paralyzed side, the eye remains a little higher than its fellow; in trying to look straight down, inferior rectus and superior oblique, the unopposed action of the inferior rectus carries the cornea somewhat inward, convergent squint, and at the same time rotates the vertical axis outward, while the cornea remains on a rather higher level than its fellow; in following an object from the horizontal middle line down-outward, it will be seen that the vertical meridian of the cornea does not, as it should, become inclined inward.

In many cases, however, the slight defects of movement

FIG. 137.

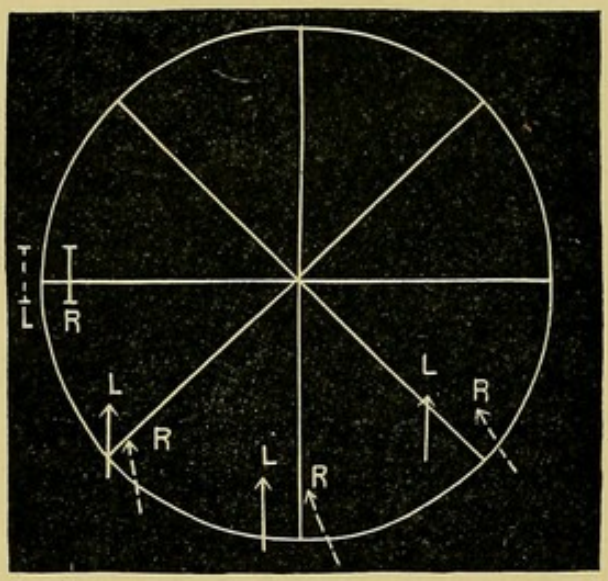


Chart showing position of double images, as seen by the patient in paralysis of L. external rectus and R. superior oblique.

caused by paralysis of the superior oblique are not clearly marked, and the diagnosis has to be based on the characters of the diplopia. In all positions below the horizontal line the false image is below the true one, and displaced toward the paralyzed side (homonymous); thus, if the R. muscle be at fault, the false image will be below and to the patient's R., Fig. 137, arrow-head figure; further, it is not upright, but leans toward the true image. The difference in height between the images is greatest in movements

toward the sound side; the lateral separation is greater the further the object is moved downward; the leaning of the false image is greatest in movements toward the paralyzed side. When the patient looks on the floor—*i. e.*, projects the images on to a horizontal surface, the false image seems nearer to him than the true one. The images are always near enough together to cause inconvenience, and as the diplopia is confined to, or is worst in, the lower half of the field, the half most used in daily life, paralysis of the superior oblique is very annoying, especially in going up or down stairs, in looking at the floor, counting money, eating, etc.

Paralysis of the third nerve, when complete, causes ptosis, loss of inward, upward, and downward movements, loss of accommodation, and partial mydriasis, well-marked divergent strabismus from unopposed action of the external rectus, and crossed diplopia. The downward and outward movement, with rotation of the vertical meridian inward effected by the superior oblique, remains. The mydriasis is much less than that produced by atropine. In many cases the paralysis is incomplete, affecting some branches (and muscles) more than others, and the symptoms are then less typical. Isolated paralysis of a single third-nerve muscle is rare.

There is a peculiar form of intermittent paralysis of the third nerve, known as *ophthalmoplegic migraine,* which occurs in the young, and is associated with headache and at times with vomiting.

Peculiarities of paralytic strabismus. 1. If a patient suffering—*e. g.*, from paresis of one external rectus—look at an object distant about two feet, and the sound eye be then covered by holding a card or a piece of ground-glass before it, the paralyzed eye will make an attempt, more or less successful according to the degree of palsy, to look at the object. The movement affected will call for a greater

effort than if the sixth nerve were healthy, and as the eye muscles always work in pairs, the same effort will be transmitted to the internal rectus of the healthy eye. The latter will, in consequence, describe a larger movement than the paralyzed eye—*i. e.*, the secondary squint will be greater than the primary (p. 369). This test is sometimes of use in distinguishing which is the faulty eye in cases where the squint is slight and the patient unable to distinguish between the false and true images (p. 380). 2. Giddiness is often present when the patient walks with the sound eye closed. This symptom depends on an erroneous judgment of the position of surrounding objects, which is caused by the weakened muscle not being able to achieve a movement of the eye corresponding in magnitude to the effort made. It is absent when both eyes are open, and when the paralyzed eye is covered. It often helps us more than does the former symptom in determining which is the faulty eye; but it varies much in severity in different cases, and may be quite absent. Patients with ocular palsy often keep one eye closed, *nearly always the paralyzed one*, to avoid diplopia.

Paralysis of the ocular muscles is seldom symmetrical; in the rare cases where it is so the disease is usually intracranial. In uncomplicated symmetrical "ophthalmoplegia externa" (paralysis of all the external muscles, the iris and ciliary muscles escaping) the disease is usually nuclear, while in cases of symmetrical disease of oculomotor nerve-trunks both external and internal muscles are paralyzed; but even in nuclear ophthalmoplegia the disease may spread forward and attack the centres for the iris and ciliary muscle, and the differential diagnosis may then be exceedingly difficult to make. In the later stages of nuclear ophthalmoplegia other cranial nerves (especially the optic and fifth) may be involved, and symptoms of spinal or bulbar disease be present.

The fibres of the third and fourth nerves arise from a column of nerve cells beneath the floor of the aqueduct of Sylvius. It is probable that the centre for accommodation lies in front, with that for the sphincter of the pupil next, the centres for the other muscles following, but their exact order is not yet known. The nuclei of the internal and external recti are in communication by the posterior longitudinal fibres, so that their combined action in lateral movements of the eyes is secured. There is a centre for the convergence of the eyes close to the middle line.

Affections of the Internal Muscles of the Eyeball.

Physiological Outline. The nerves of the iris are—*a*, the third for contraction of the pupil; *b*, the cervical sympathetic for its dilatation; and *c*, the fifth supplying sensory fibres. The sympathetic fibres (*b*) come from the cord probably through the anterior root of the second dorsal nerve, and reach the eye—(1) through the Gasserian ganglion from the carotid plexus; (2) through the lenticular ganglion from the cavernous plexus; (3) it is stated that sympathetic (dilator) fibres accompany the fifth nerve directly from its origin. The filaments of the fifth (*c*) form (1) the long root of the lenticular ganglion (which gives off the short ciliary nerves); (2) the long ciliaries, two or three in number, independent of the ganglion. The human iris contains a circular (sphincter) unstriped muscle close to the pupil, and a dilator muscle consisting of a thin layer of plain muscular tissue passing from the sphincter to the circumference of the iris.

If the third nerve be divided or paralyzed, the pupil dilates moderately (never extremely) and becomes motionless to light and accommodation, and accommodation is lost. Of contraction of pupil and spasm of accommodation from irritation of the nerve, we have little clinical knowledge; but experimental stimulation of the nerve produces those effects. Section or paralysis of the cervical sympathetic causes some contraction of pupil and destroys its power of dilating when shaded; stimulation of it, or of the anterior root of the second dorsal (in monkeys, Ferrier), causes well-marked dilatation, which, however, is less than that due to atropine; irritation of the skin,

stimulating the dilator nerve, causes slight, momentary dilatation.

All the drugs which act upon the iris act on the ciliary muscle too, but the iris is affected sooner, for a longer time, and by weaker solutions than the ciliary muscle.

Atropine, and all the mydriatics except cocaine, dilate the pupil and paralyze the accommodation; the effect of atropine on the pupil in old people is often, and in children sometimes, very small; the mydriasis of atropine is greater than that due to paralysis of third nerve, but is somewhat increased if the third nerve be cut. It acts in old-standing paralysis of iris (third nerve) and of cervical sympathetic, but in both conditions the mydriasis is apt to be rather less than full; the mydriasis is said to be rather increased by stimulating the long ciliary nerves, and diminished by cutting the fifth, owing to the sympathetic fibres contained in it. Atropine dilates the pupil of a freshly excised (rabbit's) eye, and of the eye of an animal bled to death, and it acts a little if put on to the human eye very soon after death. From the above it is inferred that atropine acts directly upon the muscular fibres, paralyzing them, and not upon the nerve fibres. Atropine does not act upon the iris of birds containing striped muscle.

Eserine and pilocarpine contract the pupil and cause spasm of accommodation; they have the same action in long-standing paralysis of iris (third nerve), and after section of the third nerve and of the sympathetic; they have very little effect if atropine have been used, but they immediately overcome the mydriasis of cocaine. Eserine and pilocarpine, therefore, probably act directly on the muscular fibres, stimulating them.

Cocaine dilates the pupil, but does not prevent its action to light and accommodation, and has but little action on the ciliary muscle; hence it does not act by paralyzing either the third-nerve fibres or the muscular fibres. It causes further dilatation of a pupil dilated by atropine or by section of third nerve; while it does not dilate the pupil if the cervical sympathetic have been cut or paralyzed for some little time. It also causes retraction of the eyelids and contraction of the superficial bloodvessels of the eye. Hence, cocaine probably acts by stimulating the sympathetic nerve-fibres. Consult Michael Foster's *Physiology;*

Ferrier, *Functions of Brain*, second edition, and *Proc. of Roy. Soc.*, 1883; Gowers, *Diseases of Nervous System*, vol. i.; Jessop, *Proc. of Roy. Soc.*, 1885–86; Marshall, *Lancet*, 1885, ii. 286; Author's own cases.

The following forms of paralysis, or altered innervation, of iris and ciliary muscle agree tolerably with the above physiological facts.

A. **Pupil alone.** 1. Paralysis of dilatation: pupil in good light, equal to or smaller than the other; but when shaded, dilates little if at all, so that in dull light it is much the smaller, *paralytic miosis;* accommodation not affected. This uncommon condition is, when well marked, generally one-sided, and due to paralysis of cervical sympathetic by pressure—*e. g.*, by aneurism or tumor, or enlarged glands at the root of the neck, or injury to the brachial plexus; it should, therefore, always lead to careful examination. A degree of miosis and non-dilatability of pupils is common in old age. 2. The opposite state, *spasmodic mydriasis*, is very rare as a permanent symptom, though temporary, varying dilatation of one pupil is sometimes seen in young or neurotic persons. Persistent spasmodic mydriasis is said to occur in the early (irritative) stage of lesions, which afterward produce paralytic miosis;[1] in this state we should expect the pupil, though dilated, to act both to light and to accommodation, as after cocaine. 3. Of paralytic mydriasis, paralysis of third-nerve fibres of the sphincter muscle, without paralysis of accommodation we know but little,[2] except in a slight degree as a residue after recovery from the double condition (paralysis of sphincter iridis and ciliary muscle), the pupil often not recovering so well or so soon as the accommodation. Compare the action of the drugs above given. 4. Paralysis of iris, *iridoplegia*, with-

[1] Gowers: Diseases of Nervous System, i. 152.

[2] See several cases reported by the author in Ophth. Hospital Reports, vol. xi. iii. pp. 260–264.

out defect of accommodation, usually affects only the action to light, *reflex iridoplegia*, the associated action remaining. It occurs as a very early symptom in locomotor ataxy, sometimes without any other symptoms of that disease, and should always lead to full investigation. It is probably due to degeneration in that part of the nucleus of the third which presides over the reflex action of the pupil.

B. **Paralysis of accommodation alone** (*cycloplegia*) is often seen after diphtheria. It is often incomplete, and the pupils are usually unaffected; but if the cycloplegia be complete there is sometimes mydriasis. In ataxy there is occasionally cycloplegia with a pupil active to light. Accommodation is sometimes quite lost without any alteration of pupil in what is spoken of as premature presbyopia, but this is not called cycloplegia, not being supposed to be paralytic.

C. **Ciliary muscle and iris affected.** 1. *Cycloplegia with mydriasis;* loss of accommodation; pupil dilated to about 5 mm. and motionless; the ordinary condition in complete paralysis of third nerve. It is now and then seen without failure of any other part of the third nerve, and the pupil may then be quite widely dilated. When an old person gets paralysis of the third, the pupil is often very little dilated. 2. Total iridoplegia, with cycloplegia, *ophthalmoplegia interna*, accommodation lost; pupil motionless to reflex and associated stimuli, and of medium size; this is sometimes a later stage of A (4), but it may be primary, due to nuclear disease; the paralysis, both of iris and ciliary muscle, is often incomplete. In paralysis of sixth nerve the pupil of the paralyzed eye is often rather larger than that of the other.

Causes of Ocular Paralysis. It is convenient to separate the external and mixed forms from those in which only the internal muscles are involved, since the local lesions are, as a rule, different in the two groups.

Paralysis of the third, fourth, or sixth nerve may be the

result of tumors or other growths in the orbit, but in such cases, as a rule, the paralysis forms only one among other well-marked local symptoms. In the vast majority of uncomplicated ocular palsies we are quite unable to decide, either from the state of the eye or the orbital parts, whether the lesion be in the orbit or within the cranium. Meningitis, morbid growths, and syphilitic periostitis at the base of the skull, or involving the sphenoidal fissure, often cause ocular palsy, seldom confined to one nerve; aneurism of the internal carotid in the cavernous sinus occasionally does so. Syphilitic gumma of the nerve-trunk is probably the most common cause of single paralysis; the intracranial portion of the nerves is known to be often the seat of such growths, but small neural gummata probably occur also on the orbital part of the nerves. Injuries to the head often cause ocular paralysis; the paralysis is usually noticed very soon after the accident, and is probably always a sign of fracture of the base involving the middle fossa, or of some part of the walls of the orbit. Direct damage to, or thickening subsequent to fracture near the pulley, seems to account for some cases of traumatic paralysis of the superior oblique. Pain in the temple or front of the head is very common in ocular palsies due to periostitis and gummata. In certain cases neither the symptoms nor history enable us to locate the seat or prove the cause of the paralysis; the term "rheumatic" is often applied to such cases, on the assumption that the palsy is peripheral and caused by cold—that it is in fact to be compared to peripheral paralysis of the facial nerve; no doubt some of these are in reality syphilitic. Paralysis, usually of short duration and affecting only one nerve, is not uncommon at an early stage of locomotor ataxy. Ophthalmoplegia externa generally sets in slowly, is bilaterally symmetrical and permanent; it usually indicates sclerotic disease of the nerve centres, often caused by syphilis;

but it is sometimes caused by tumor centrally placed, or by symmetrical gummata on nerve-trunks. Occasionally ocular palsies are "functional," or occur in company with symptoms apparently of hysterical nature, and pass off. Paralysis of oculomotor muscles is in rare cases congenital, occurring in several members of the same family. These cases are perhaps of the same nature as those of congenital ptosis, absence or imperfect development of muscles. Occasionally paralysis of oculomotor nerves from birth has been attributed to instrumental labor.

In respect to the causation of the purely internal paralyses we have but little positive knowledge. Mydriasis with cycloplegia and no other paralysis would be accounted for by disease of the short (third nerve) root of the lenticular ganglion. Iridoplegia and ophthalmoplegia interna are probably the result of chronic, very strictly localized disease of the centres for the pupil and accommodation (Gowers), which have been shown to form separate parts of the nucleus of the third nerve. Complete ophthalmoplegia interna would also be expected if the lenticular ganglion (Hutchinson), or the intraocular ganglionic cells of the choroid (Hulke), were disorganized; but such changes have not yet been proved *post mortem*. Paralysis from blows on the eye is referred to on p. 182. See also Diphtheria, Chapter XXIII.

Treatment of Ocular Paralyses. In estimating the results of treatment it is well to remember that some cases recover spontaneously, that in many the defect is a paresis rather than paralysis, and that in the latter cases the symptoms often vary in severity from day to day, or even while under observation at a single visit, according to the attention given and effort made by the patient. The questions of syphilis and of injury to the head must always be carefully inquired into, especially when only one nerve is paralyzed. When several nerves are involved, tumor,

aneurism, or syphilis, either gummatous inflammation at the base, or sclerotic nuclear disease, is to be suspected. Iodide of potassium and mercury are the only internal remedies likely to be beneficial, and unless syphilis be quite out of the question they should have a full trial; many cases recover quickly under moderate doses of iodide. Faradization of the paralyzed muscles is sometimes used. Operation for paralytic squint of old standing may sometimes be undertaken.[1]

Nystagmus, involuntary oscillating movement of the eyes, is generally associated with serious defect of sight dating from very early life, such as opacity of the cornea after ophthalmia neonatorum, congenital cataract, choroido-retinitis, or disease of the optic nerve. It is, however, also seen in young babies associated with constant rhythmical rolling or nodding movements of the head (spasmus nutans); the nystagmus in these cases usually disappears spontaneously. Nystagmus is present in cases of infantile amblyopia without apparent cause, and constantly in albinoes. Nystagmus is often developed during adult life in coal-miners; it has been attributed to the insufficiency of light furnished by the safety lamps, and with more probability to the necessity which the miner is under of constantly looking in an unnatural direction, upward or sideways, for example; it is often present only when the collier takes up his mining posture. It is occasionally seen in other occupations—*e. g.*, among compositors. Nystagmus occurs as a symptom in some cases of disseminated sclerosis, and in other forms of central nervous disease.

Usually both eyes oscillate, but when only one eye is defective, it alone may oscillate. The movements in nystagmus, whatever may be the cause of the condition, vary much in rapidity, amplitude, and direction in different

[1] Rules for operations for paralytic squint have been laid down by Alfred Graefe: Arch. f. Oph., xxxiii. 3, 179.

cases, and even in the same case at different times; they are generally worse when the patient is nervous, and often there is a particular position of the eyes in which the oscillation is least. Nystagmus often becomes much less marked as life advances. Treatment is useless.

CHAPTER XXII.

OPERATIONS.

A. Operations on the Eyelids.

1. **Epilation of eyelashes.** Position: patient seated; surgeon standing behind. The forceps to be broad-ended, with smooth or very finely roughened blades, which meet accurately in their whole width. Stretch the lid tightly by a finger placed over each end. Pull out the lashes at first quickly in bundles, and finish by carefully picking out the separate ones that are left.

2. **Eversion of upper lid.** Position as for 1, or the surgeon may stand in front. The patient looks down, a probe is laid along the lid above the upper edge of the "cartilage;" the lashes, or the edge of the lid, are then seized by a finger and thumb of the other hand, and turned up over the probe, which is simultaneously pushed down. After a little practice the probe can be dispensed with, and the lid everted by the forefinger and thumb of one hand alone, one serving to fix and depress the lid, the other to turn it upward.

Fig. 138.



Meibomian scoop.

3. **Removal of Meibomian cyst.** Position as for 1. Instruments: a small scalpel or Beer's knife, Fig. 176, and a curette, or small scoop, Figs. 138 and 172. 1. Evert the lid. 2. Make a free crucial incision into the tumor from

the conjunctival surface. 3. Remove the growth, either by squeezing the lid between finger- and thumb-nail, or by means of the scoop. The cavity fills with blood, and may thus for a few days be larger than before. These tumors have no distinct cyst-wall.

4. **Inspection of cornea in purulent ophthalmia, etc.** Position: if the patient be a baby or child, the back of

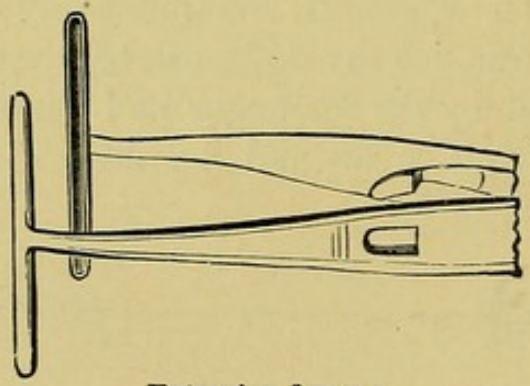
FIG. 139.



Desmarres' lid elevator.

its head is to be held between the surgeon's knees, its body and legs being on the nurse's lap; if an adult, the same as for 1. If the lids cannot be easily separated by a finger of each hand, enough to allow a view of the cornea, retractors should be used, a convenient pattern is shown in Fig. 139, by which one lid, or both, can be raised and held

FIG. 140.



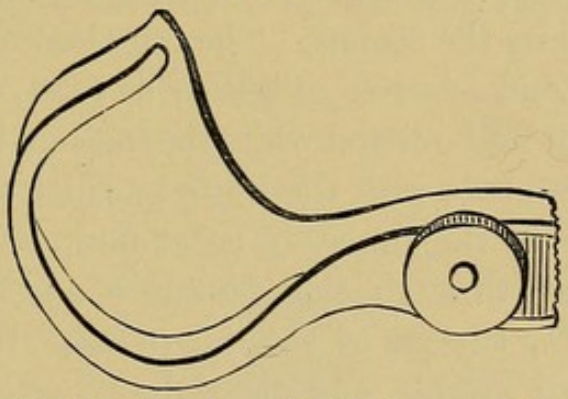
Entropion forceps.

away from the globe. If this instrument be gently used we avoid all risk of causing perforation of the cornea should a deep ulcer be present, an accident which may happen in cases attended by much swelling or spasm of the lids if the fingers be used.

5. **Entropion.** *Spasmodic entropion of the lower lid*, with relaxed skin, in old people. Position as for 1. A fold of skin close to the edge of the lid and of width proportionate to the degree of inversion is removed; the orbicularis muscle is then exposed, and some of its fibres should also be removed; the wound is then closed with sutures. Another good plan is to enter a threaded needle close to the edge of the lid, bring it out half an inch vertically below, tie the intervening skin and muscle tightly, and allow the thread to cut its way out; two or three such stitches will be wanted at equal distances apart; the resulting scars being vertical are rather conspicuous.

6. **Organic entropion and trichiasis.** When the whole row of lashes is turned inward, and the inner surface of the lid much shortened by scarring, *radical extirpation* of

FIG. 141.



Snellen's lid clamp for the R. upper lid.

all the lashes is the quickest and most certain means of giving permanent relief, but it leaves an unsightly baldness, and exposes the cornea to unnatural risk from dust, etc. Position: recumbent; the surgeon stands behind the patient. Anæsthesia seldom necessary. Instruments: a horn or bone lid-spatula, Fig. 142, *s*, or a lid clamp, Fig. 141, a Beer's knife, Fig. 176, and forceps. Make an incision from end to end, beginning just outside the punctum, between the hair-follicles and Meibomian ducts, as

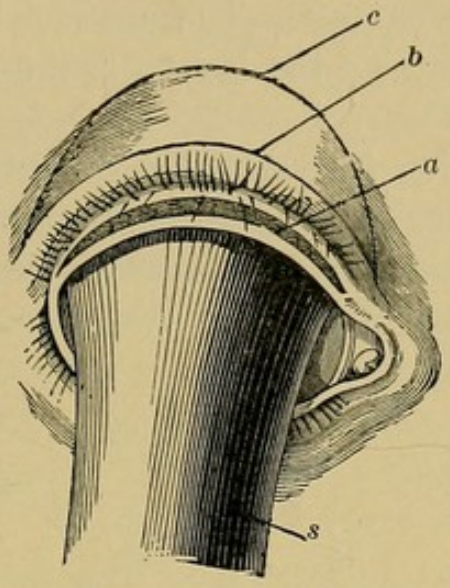
if to split the lid into two layers. Then make a second incision through the skin and tissues, about a twelfth of an inch above the border of the lid, parallel with but in a plane at right angles to the first. The strip of skin and tissues included between these two cuts will now be almost free, except at its ends, which are to be united by a cross-cut, and the strip dissected off; it should include the hair-follicles in their whole depth. Examine the white edge of the "cartilage," now exposed, for any hair-follicles accidentally left behind; they will appear as black dots, and are to be carefully removed.

In the same or slighter cases the inversion of the border of the lid may be much lessened by complete division of the "cartilage" from the conjunctival surface along a line parallel with and 3 mm. from the free border (Burow's operation). Fig. 143, Bu. The wound gapes and the inverted border of the lid falls forward and is kept in its natural place by the cornea. The only instruments needed are a scalpel and scissors. Position as for 1, or recumbent. The lid is kept well everted while the incision is being made. A puncture is made with the knife parallel to the edge of the lid, close to the inner or outer end, one blade of the scissors passed through this puncture and made to run along the outer surface of the "cartilage" between it and the orbicularis muscle, and then the "cartilage" divided by closing the blades parallel to the border. The wound should be at right angles to the surface. A bluish line should be seen through the skin on replacing the lid. This operation gives complete relief for the time, but may need repetition in a few months.

Various operations are performed for transplantation of the displaced lashes forward and upward, so as to restore their natural direction. Arlt's operation: The free border of the lid is split from end to end (leaving the punctum), as for extirpation of the lashes, but more deeply, Fig. 142, *a*.

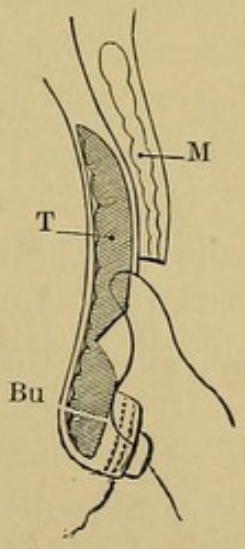
A second incision (*b*), extending beyond the ends of the first, is now made through the skin parallel to and about

FIG. 142.



Arlt's operation for trichiasis. (After SCHWEIGGER.)

FIG. 143.



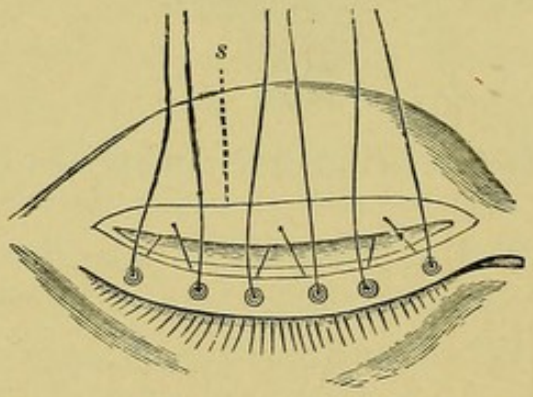
Diagrammatic section of upper lid; showing Snellen's operation, and line of section in Burow's operation (Bu). (Altered from WECKER.)

two lines from the border of the lid, and down to but not through the "cartilage;" thirdly, a curved incision (*c*) is

made, joining *b* at each end and including a semilunar flap of skin, of greater or less width according to the effect desired; fourthly, this flap is dissected off without injury to the orbicularis, and the wound, bounded by the lines *b* and *c*, closed by sutures. The anterior layer of the lid border, which contains the lashes, is thus tilted forward and drawn upward.

A third operation (Streatfeild's) consists in the simple removal of a wedge-shaped strip of the "cartilage" (with its superjacent skin and muscle) from the whole length of the lid at a distance of a line or two from its border. No sutures are used.

FIG. 144.



Snellen's operation for trichiasis. *s*. Edge of retracted skin and muscle. (After WECKER.)

Snellen operates as follows: The incision, *b*, Fig. 142, is carried down to the tarsus, the muscle and skin separated from it and pushed upward, and a wedge, shown by the groove in Fig. 143, cut from the exposed tarsus, as in Streatfeild's operation. The border of the lid is now everted, and kept in its new position by passing two or three threads, as shown in Figs. 143 and 144, and tying them over beads. The skin wound need not be sutured. Various other operations have been introduced from time to time for entropion by Spencer Watson and others by which a flap of skin is inserted between the lashes and the

edge of the lid; the cutaneous hairs on the transplanted flap, however, occasionally irritate the cornea.

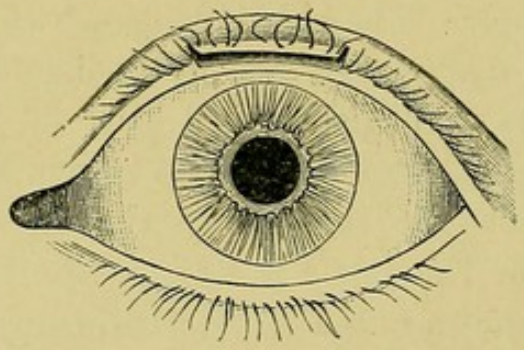
All these operations (except 1) are apt to need repetition sooner or later.

The above operations are most suitable when the whole length of the upper lid is affected; in most hands Arlt's proceeding probably gives better average results than any other. In cases of partial trichiasis, where only a few lashes are misdirected, *electrolysis of the hair-follicles* is a valuable proceeding; a needle connected with the negative pole of a battery is passed into the follicle by the side of the shaft of the hair, the positive pole being applied to the skin of the temple. The hair is loosened, comes away, and does not grow again; this has to be done to each of the displaced lashes. Where only a part of the border is affected, transplantation of a strip of mucous membrane from the patient's lip into the gap made by splitting the diseased part of the lid, Fig. 145, is the best operation. This may be done as follows (van Millingen): 1. Split the affected part of the lid as in Arlt's operation, but turn the cut forward into the skin a little at each end, as shown in Fig. 145. 2. Separate a strip of mucous membrane from the lower lip parallel to its length, leaving its ends attached; the strip should be longer and wider than the gap it is to fill. 3. Take two needles, each with a long thread attached, and pass one through each end of the lid incision from the skin surface into the angle of the wound, draw the needles through, carry them down to the lip, and pass each one through the corresponding end of the bridge of mucous membrane from the deep to the free surface. 4. Cut the attached ends of the bridge, turn the strip over on the thumb-nail, and clean its under surface with scissors, taking care not to cut the thread at each end. 5. Draw the strip up into its new position by pulling on the upper ends of the threads, and tie the threads. A

very fine stitch may be inserted at the centre of the flap if thought necessary, but this can be dispensed with. The split in the lid should be cleaned from clot before the strip is brought into position. The strip usually lives and adheres well under an antiseptic dressing; the stitches may be left to come out.

7. **Ectropion.** Ectropion from thickening of the conjunctiva, aided by relaxation of the tissues of the lower lid, seen chiefly in old people, may be treated by the removal of a V-shaped piece of the whole thickness of the

FIG. 145.



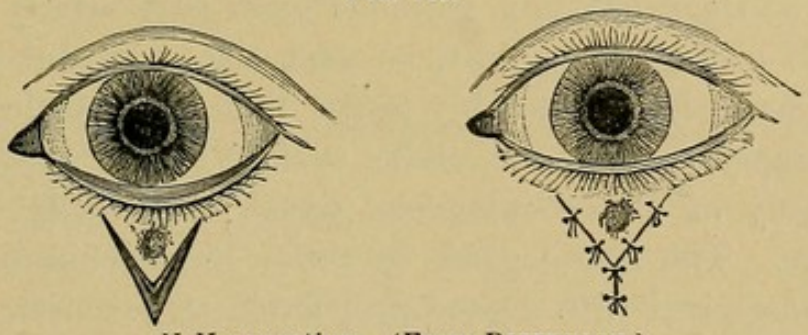
Van Millingen's operation. First stage: the portion of lid containing misdirected lashes split parallel to its surfaces, leaving the lashes in the anterior layer. The incision at each end is carried a short distance into the skin at a right angle with the split.

lid, the edges being brought together with a harelip pin. In Kuhnt's operation the lid is split by an incision in the intermarginal space, and a V-shaped portion of the inner or conjunctival half is removed, the edges being drawn together by sutures. In Snellen's operation the everted mucous membrane is drawn back into the sulcus between lid and globe by a suture, entered into the conjunctiva at two points one-third of an inch apart, passed deeply, brought out on the cheek, and tied over a bit of India-rubber tube; the thread is tightened from day to day until it has nearly cut through. An operation of which the principle is nearly the same, but the execution more complicated, is described

by Argyll-Robertson.[1] Slighter cases may be satisfactorily treated by the excision, or destruction by burning deeply with a fine galvanic cautery, of a strip of the palpebral conjunctiva parallel to the border of the lid; the contraction of the scar draws the margin of the lid into place.

For ectropion from cicatricial changes in the skin a plastic operation is generally needed. At the same time the eyelids should be united by fine sutures, after paring a narrow strip from the border of each lid just within the line of the lashes (blepharoplasty), a proceeding which at once assists the restitution of the displaced lid, and gives protection to the cornea; the lids may be separated a few weeks later. The operation for the cure of the ectropion will naturally vary with the seat, extent, and cause of the deformity, but we may conveniently distinguish three

FIG. 146.



V Y operation. (From RITTERICH.)

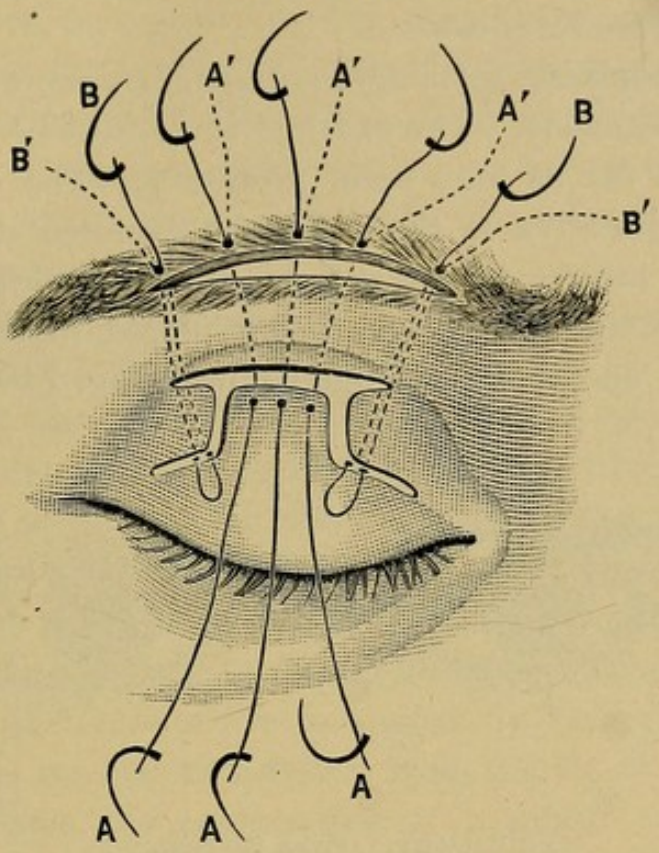
varieties of organic ectropion, according as the condition has followed (1) a wound of the eyelid with faulty union; (2) a deeply adherent scar from abscess, disease of bone, or deep ulceration of the lid; or (3) extensive scarring of the face from burns, lupus, etc. When the cause is quite localized, and there is not much loss of tissue (groups 1 and 2), the scar may be included in a V-shaped incision, the flap separated and pushed up till the lid is in position, and the lower part of the wound then brought together by

[1] Robertson: Edinburgh Clinical and Pathological Journal, December, 1883.

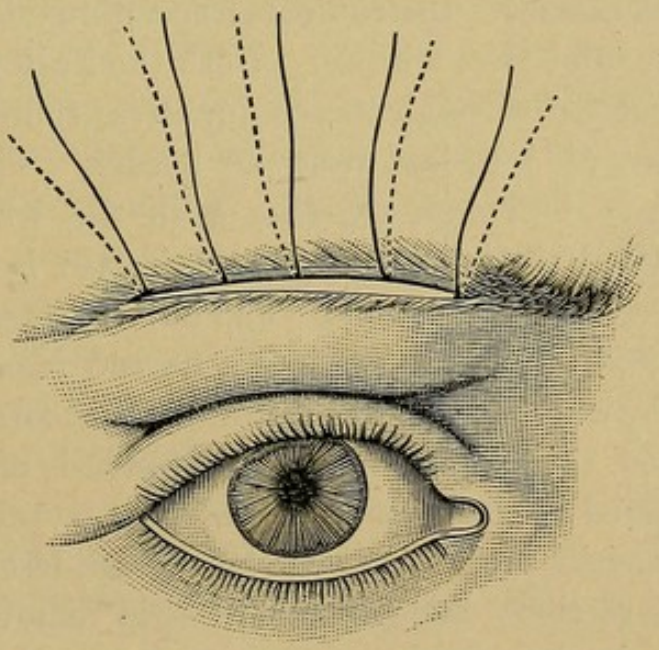
a pin or sutures, so that what was a V now becomes a Y, the edges of the flap being attached by sutures to the limbs of the Y, Fig. 146. As the lid has generally become too long from prolonged eversion, we often have at the same time to shorten it by removing a small triangle from its outer end, and uniting the edges of the gap. When the position of the deformity prevents the above operation, it is necessary to introduce new skin into the gap, made by dissecting out the cicatricial tissue and putting the everted lid into position. This may be done by bringing a flap with a broad pedicle, either by sliding or twisting into the gap; or by the method, introduced into England by Dr. Wolfe, of transplanting from a distant part a single graft of skin without a pedicle, large enough to fill the gap; or, again, by filling the gap with several small pieces of skin. Where there is extensive destruction of skin (group 3) these grafting methods seem particularly valuable. If a single large graft be used, the important points are to make it considerably larger than the deficiency it is to supply, to free the under surface of the graft very thoroughly of all subcutaneous tissue, and apply warm dressings. The single graft operation has now been tried many times, and with a good proportion of successes.

8. Paralytic and congenital **ptosis** have often been treated by the removal of an oval piece of skin from the upper lid, parallel to its length, the orbicularis muscle not being touched. This simple method, however, has but little effect unless the piece removed be so large as to shorten the lid materially, and thus endanger the power of complete closure. More complicated operations, intended to raise the lid by producing contraction of the subcutaneous tissues, or adhesion between these parts and the tendon of the occipito-frontalis at the eyebrow without the removal of any skin, have been recommended by Pagenstecher, Dransart, Meyer, and Panas. I have had, and have seen

FIG. 147.



Panas' operation. *A*, *A′*, central sutures; *B*, *B′*, lateral sutures.

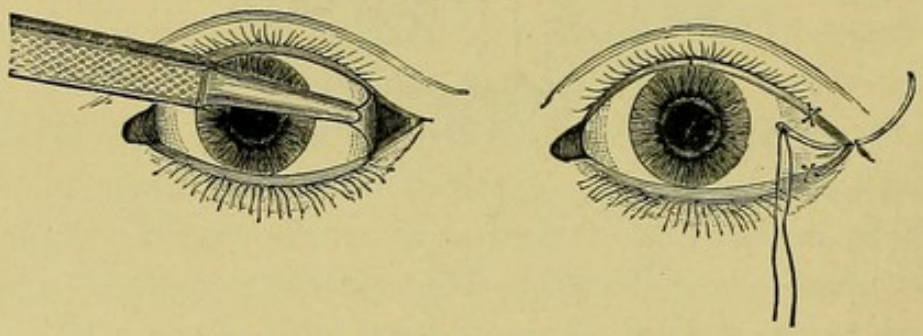


Panas' operation (after).

in the hands of others, satisfactory results from Panas' operation in several cases.

9. **Canthoplasty**, for lengthening the palpebral fissure at the outer canthus. The canthus is divided by scissors or a knife as far as may seem necessary. The contiguous ocular conjunctiva is then slightly dissected up and attached by sutures to the cut edges of the skin, so as to prevent reunion, one suture being placed in the angle of the wound, one above and one below. Fig. 148.

FIG. 148.



Canthoplasty. (From RITTERICH.)

10. **Peritomy**, for obstinate cases of partial pannus. Anæsthesia is necessary. Instruments: speculum, fixation forceps, scissors, and Beer's knife. With the knife a circular incision is carried through the conjunctiva, round the cornea, at 5 mm. ($\frac{1}{5}''$), or less, from its border. The zone of conjunctiva so included, together with the whole of its subconjunctival tissue down to the sclerotic, is now carefully removed by the scissors. The bare surface thus left granulates, and finally contracts to a narrow band of white scar-tissue, by which the vessels running to the cornea should be obliterated. The subconjunctival fascia is often found much thickened in these cases. Care must be taken not to make the incision too far from the cornea, lest the insertions of the recti be damaged. The strip removed should extend completely round the cornea; removal of only a part of the zone is not satisfactory. The symptoms are

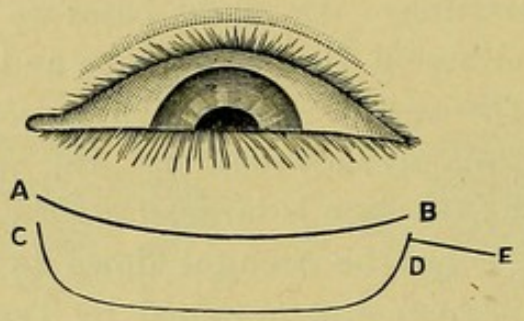
generally made worse for a time, and the final result is not reached for several months. In some cases the operation has, in my experience, been very successful; while in others, without apparent reason, it has quite failed of its purpose. A similar effect may be sometimes produced by making a small linear burn with the galvano-cautery all around the cornea.

Symblepharon, adhesion of lid to globe after destruction of conjunctiva unless very extensive, can be greatly improved by operations. In slight cases we have merely to separate the adhesion from the globe and bring together the edges of the ocular conjunctiva to cover the surface exposed, and thus prevent reunion. But when the surface exposed by the dissection is large, flaps of conjunctiva with broad pedicles must be brought down to cover the deficiency in the manner first proposed by Teale;[1] or mucous membrane may be transferred from the lip of the patient, or even from the conjunctiva of a rabbit. Snellen has lately used a flap of neighboring skin with a pedicle, pushing it through a sort of button-hole in the lid, and attaching it in the gap made by separating the adhesions. Harlan has devised the following operation for the relief of this condition. The adhesion is freely dissected until the upward movement of the ball is entirely unimpaired, and an external incision, represented at A B in the accompanying illustration, along the margin of the orbit, is carried through the whole thickness of the lid, which is thus separated from its connections except at the extremity. A thin flap, C D, is then formed from the skin below the lid, care being taken to leave it attached at its base line by the tissue just beneath A B, as well as at the extremities (Fig. 149). On this attachment it is turned upward as on a hinge, bringing its raw surface into contact with the inner surface of

[1] Teal: Ophth. Hosp. Reports, iii. p. 253, 1861.

the lid, and its sound surface presenting toward the ball, and held in this position by suturing its edge to the margin of the lid. In dissecting up the flap the incisions are carried more deeply into the orbicularis muscle, when the base line A B is nearly reached, to enable it to turn more readily. The bare space left by the removal of the strip of skin is nearly covered without strain by making a hori-

FIG. 149.



Harlan's operation for symblepharon.

zontal incision, D E, at its outer extremity and forming a sliding flap.

Knapp's roller operation for trachoma is applicable to all cases in which there is a marked development of trachoma granules; and it often proves useful when there is great thickening of the lid with deposit of similar material deep within it, but without any appearance of distinct sago-grains upon the surface. The instrument consists of a forceps, in each jaw of which is fixed a corrugated roller. The upper lid should be everted, one roller thrust far into the cul-de-sac, the other placed at the ciliary margin, and the two brought together with considerable pressure and drawn toward the free folded part of the lid. This is repeated until every portion of the lid has been thoroughly gone over. The same is done for the lower lid. For the lid margins one roller may be placed inside the lid, the other on the cutaneous surface. For the retrotarsal folds

as much as possible of the fold is to be grasped between the rollers, and the contents pressed out. Especial care is required to the conjunctiva near the outer or the inner canthus. When bleeding ceases, the eye may be washed out with an antiseptic solution. The operation is usually followed by great swelling of the lids. But this subsides spontaneously in two or three days, or it may be controlled by ice applications. As the operation is painful, and should be thorough, a general anæsthetic is commonly required.

B. Operations on the Lachrymal Apparatus.

1. **Lachrymal abscess.** (See p. 97).

2. **Slitting up the lower canaliculus.** This is best done by means of a knife with a blunt or probe point, and a blade narrow enough to enter the punctum. The best forms of these knives are Weber's knife, with a probe end, Fig. 151; Bowman's, with nearly parallel borders and a rounded end, Fig. 152; and Liebreich's, Fig. 153. Position as for 1. 1. The lower lid is drawn tightly outward and downward by the thumb. 2. The canaliculus knife is passed *vertically* into the punctum, then turned horizontally and passed on through the neck of the canaliculus till it reaches the bony (inner) wall of the lachrymal sac. It is then raised up from heel toward point, and thus made to divide the canaliculus, care being taken that the neck is freely divided. Liebreich's knife cuts its own way without being raised. The lower canaliculus may also be divided with a Beer's knife, Fig. 176, which is run along a fine grooved director, Fig. 150, previously introduced. In cases of mucocele it is good practice to divide the wall of the sac freely, and some surgeons open the upper as well as the lower canaliculus. The canaliculus requires to be kept open every three or four days till its cut edges are healed, or they will unite again.

3. **Probing the nasal duct.** After dividing the canal-

iculus pass a good-sized lachrymal probe horizontally along its floor till it strikes the inner (bony) wall of the sac. Then raise it to the vertical position, and push it steadily down the duct, downward and a very little outward and back-

FIG. 150.



Canaliculus director.

FIG. 151.



Weber's canaliculus knife.

ward, till the floor of the nose is reached. Bowman's earlier probes were in six sizes, of which

FIG. 152.



Bowman's canaliculus knife.

the largest was one twentieth inch in diameter. Bowman afterward adopted much larger probes

FIG. 153.



Liebreich's knife for canaliculus and nasal duct.

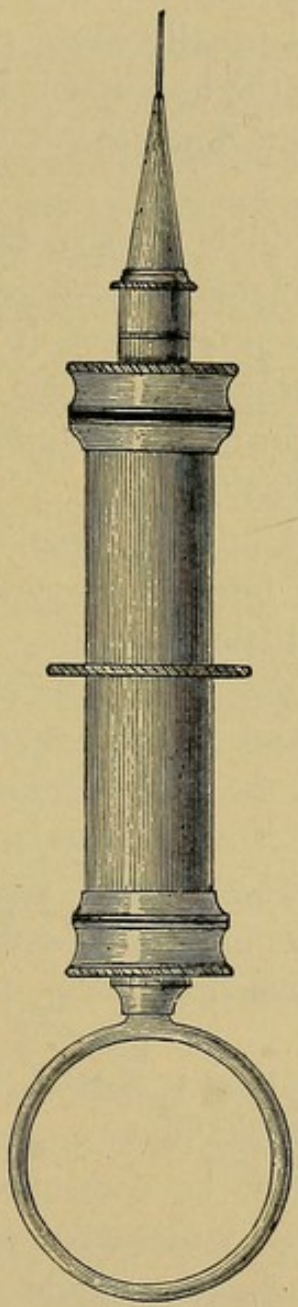
with bulbous ends; and several such patterns are now in use. The probe used should be the largest that will pass easily.

4. **A stricture of the duct** may be incised with any of the canaliculus knives, although Weber's and Bowman's are too slender to be used with safety. Liebreich's is intended to be so used, and a special knife for the purpose had previously been introduced by Stilling. The knife is used as a probe, being pushed quite down the duct, then partly withdrawn, turned in another

direction, and pushed down again. There is generally bleeding from the nose.

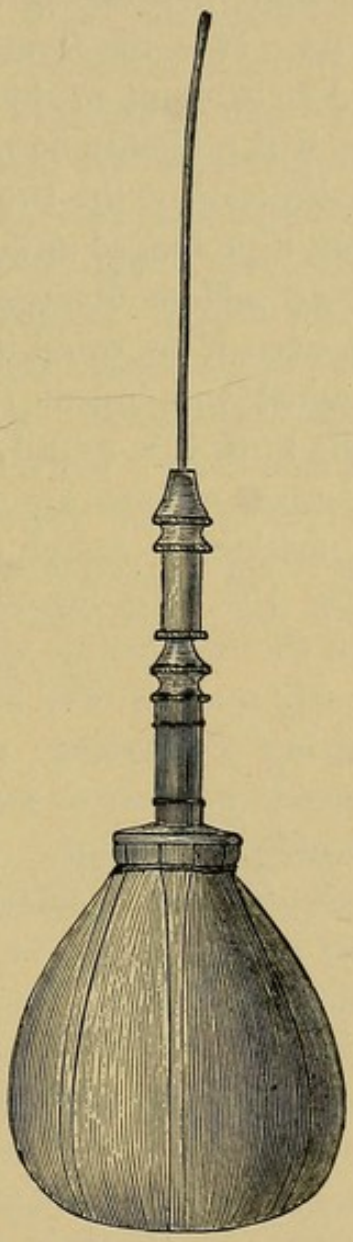
In all these procedures we must be certain that the probe

FIG. 154.



Anel's syringe, full size.

FIG. 155.



Bowman's syringe, about half full size.

or knife rests against the bony (nasal) wall of the lachrymal sac before it is raised into the vertical direction. If

the probe be stopped at the entrance of the canaliculus into the sac, as may easily happen if the canal be not thoroughly slit in its whole length, the lid will be pulled upon and puckered whenever the instrument is pushed toward the nose; but if the probe have reached the sac, backward and forward movements will not usually cause puckering of the lid. If in the former case the instrument be turned up, and an attempt made to pass it down the duct, a false passage will probably be made.

The direction of the two nasal ducts is either parallel, or such that if prolonged upward they would converge slightly; they very seldom diverge. The probe when in the duct should, even if as usual its lower end be curved forward, rest against and indent the eyebrow; if it stand forward from the brow it is usually in a false passage.

Lachrymal syringes are of two kinds: 1. Anel's syringe, with a nozzle fine enough to pass into the unopened punctum, Fig. 154. By injecting a little water into the duct through the canaliculus we can sometimes clear out slight, apparently mucous obstruction, and relieve epiphora without cutting or probing; and by the same method we can often decide whether or not there is an obstruction needing the severer treatment. 2. Hollow probes attached to syringes of various patterns are used for passing down the duct and syringing at the same time. Fig. 155 shows a simple form sold as Bowman's.

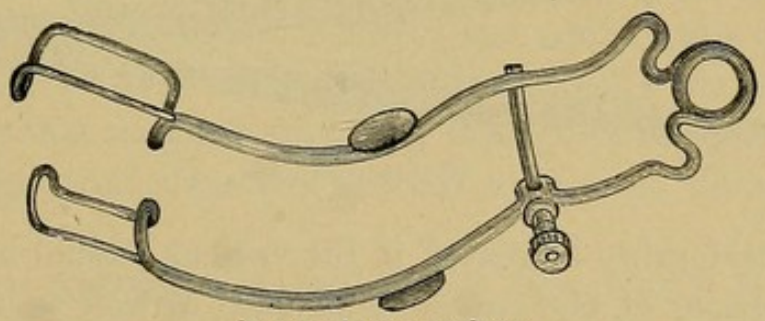
Extirpation of the lachrymal gland is indicated in cases of neoplasms and extreme hypertrophy, or where there is obstinate stillicidium which cannot be controlled in any other way. This is accomplished by removing the gland, either directly through a skin incision made over the gland, or by an incision through the conjunctiva after exposure of the cul-de-sac, by division of the external canthus. The latter procedure is the one usually employed, as the ptosis which has a tendency to follow the first men-

tioned, due to injury of the levator, is avoided, and the resultant scar is much less conspicuous.

C. Operations for Strabismus.

Tenotomy. The object is to divide the tendon close to its insertion into the sclerotic. Critchett's subconjunctival operation, or the operations of Von Graefe and Von Arlt are the ones commonly employed; the advantages of the latter two operations are that the tendon is exposed in its whole length, the parts to be divided can be seen, and there is no risk of wounding the sclerotic. The internal and external recti are the only tendons commonly divided, the internal far the more frequently. Anæsthesia is seldom necessary except for young children. Instruments: stop speculum, Fig. 156, straight scissors with blunted points, toothed fixation forceps, strabismus hook. There are several forms of hook, differing in the length and sharpness of the curve and the shape of the tip.

Fig. 156.

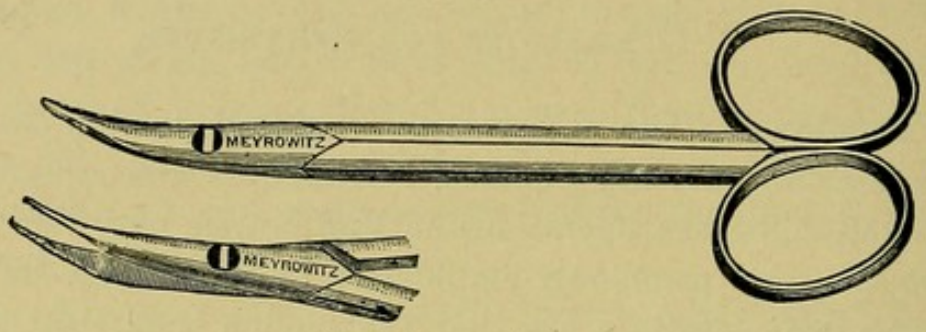


Stop-spring speculum.

Operations. *Graefe's.* After the eye has been thoroughly cocainized the speculum is introduced, and an incision is made transversely over the insertion of the tendon sufficient to expose its whole width; the conjunctiva being pushed aside, Tenon's capsule is opened below the tendon; the hook is then passed under the tendon, and the latter

divided with the scissors. The conjunctival wound may be closed by a single stitch. Von Arlt's operation differs

FIG. 157.



Strabismus scissors.

from the one just described in that the squint-hook is dispensed with; after the tendon is exposed it is grasped by the fixation forceps and divided. It certainly has the merit of being much less painful, and can be used with children frequently without a general anæsthetic. Snellen makes the conjunctival wound parallel to the muscle to avoid gaping. The effect in this and all operations may

FIG. 158.


Fixation forceps.

be considerably increased if the various fascial or indirect connections of the muscle be divided as well as its tendon. This is done (1) by separating the conjunctiva from the fascia and its muscle by a burrowing dissection with the scissors before the tendon is cut; (2) by freely dividing the fascia above and below the tendon, by cutting with the scissors upward and downward after having divided the tendon itself; (3) by tying the eye out with a silk suture passed through the conjunctiva and surface fibres of the

sclerotic, close to the outer border of the cornea, and attaching it to the temple for two days by strapping.

Fig. 159.



Strabismus hook.

Critchett's operation. In this operation a fold of conjunctiva is pinched up over the lower border of the tendon close to its insertion and divided; the exposed capsule of Tenon is similarly divided. The squint-hook is next passed through the opening in the capsule with its concavity downward and point backward; the point is then made to sweep around between the tendon and globe until its end is seen projecting beneath the conjunctiva at the upper border of the tendon. The scissors are next passed into the wound with the blades slightly open *between the hook and the eye* and the tendon snipped across. When the whole tendon has been divided, the hook comes forward beneath the conjunctiva to the edge of the cornea. It is well by introducing the hook to make sure that no small strands of the tendon have escaped, for the operation does not succeed unless the division is complete.

No after-treatment is needed, but the patient is more comfortable if the eye be tied up for a few hours.

The difficulties for beginners are: (1) to be sure of opening the fascia; (2) to avoid pushing the tendon in front of the scissors, especially when only the upper part remains undivided.

Simple division of one internal rectus without separation and division of fascia diminishes the squint by about two

lines (4mm.). The effect, however, is often much less if the patient be adult or nearly so.

Liebreich's operation is Critchett's with the addition of the separation of conjunctiva from the fascia, and the division of the fascia beyond the edges of the tendon described at p. 413. These additions to simple tenotomy can be more easily and thoroughly applied to Graefe's operation when the incision is over the tendon, and after a considerable trial I have ceased to use Liebreich's method. In any case of considerable convergent squint, or squint operated on in an adolescent or adult, I prefer Graefe's method, which admits of the maximum effect being easily obtained.

The immediate effect of the tenotomy of a rectus muscle is lessened after a few days by the reunion of the tendon with the sclerotic, but after a few weeks or months it is sometimes again increased by the stretching of this new tissue.

Readjustment or *advancement* consists in bringing forward to a new attachment the tendon of a rectus (generally the internal) which has become attached too far back after a previous tenotomy, or is acting inefficiently, as in various cases of primary divergent squint; advancement of the external rectus is also used in simultaneous conjunction with tenotomy of the internal in high degrees of convergent squint, especially when the squint is of many years' duration. Indeed, whether performed for divergent or convergent strabismus, tenotomy of the opponent muscle is generally needed. There are several different operations, but in all of them the tendon is held in its new position by sutures. The operation is tedious, but may often be done under cocaine. The instruments are the same as for tenotomy.

I now generally perform the operation as follows (essentially the method described by Tweedy):[1] 1. A stitch of

[1] Tweedy: Lancet, March 22, 1884.

fine silk is first put through conjunctiva and surface fibres of sclerotic close to the inner edge of the cornea and exactly on the horziontal line; this is to serve as a guide in case the eyeball rotates afterward. 2. The tendon is exposed by a vertical wound in the conjunctiva about 5 mm. from the corneal border, the fascia opened above and below, and a hook passed under the tendon. 3. A stitch is passed through the upper part of the muscle alone (not including conjunctiva), some way from its attachment, and tied around the included part of the muscle, and the needle then passed beneath conjunctiva and fascia and brought out above the upper edge of the cornea; the lower part of the muscle is treated in the same way; the tendon is then divided from the sclerotic with scissors, and, if thought necessary, shortened by cutting off the portion in front of the sutures. The needle carrying the central (guide) thread is now passed from behind forward through the muscle between the other two sutures and overlying conjunctiva and tied. The upper and lower stitches are then tied tightly. The conjunctiva is a good deal dragged upon above and below, but soon stretches, or the sutures partly cut through. The opponent rectus is divided before the sutures are tied. The eyes should both usually be kept quietly tied up for several days, and the stitches be left in for a week, or until they come away, if silk.

Capsular Advancement.—This operation was introduced by de Wecker some years ago, and has been found by the Editor to be admirably adapted to the correction of low degrees of divergence in the visual axes. The steps in the operation, as described by its projector, are as follows: The conjunctiva being grasped lightly with forceps slightly to the corneal side of the insertion of the muscle which is to be advanced, an upward incision is made into the conjunctiva parallel with the corneal limbus and attaining the height of the upper edge of the cornea, and

a similar one is made below which reaches to the level of the lower margin of the cornea. After any bleeding has been controlled a small buttonhole is made in the capsule of Tenon above and below, and a little externally to the insertion of the muscle into the globe. The closed points of the scissors are then inserted into one of these holes and passed under the muscle in all directions to free the capsule from its sublying tissue. These preliminary steps having been performed, a delicate curved needle is passed through the episcleral tissues at the summit of the cornea, and then carried through the buttonhole in the capsule, under the capsule for several millimetres, and then finally brought out through the conjunctiva and its sublying tissues near the canthus. A similar suture is then passed below from the base of the cornea through the lower buttonhole, the eye is rotated with forceps in the direction of the muscle which is being advanced, and the ends of the sutures carefully tied. De Wecker claims for this operation the power to accomplish all that is gained by a direct advancement of the insertion of the muscle itself, without the risk of interfering with the axis of the traction of the muscle. The operation in the hands of the Editor, however, has not shown such a wide range of usefulness, for he has never been able to obtain but a moderate degree of permanent advancing power from it.

D. Excision of the Eye.

Instruments as for squint. The operator may stand either behind or in front. 1. Divide the ocular conjunctiva all around, close to the cornea. 2. Open Tenon's capsule, and divide each rectus tendon and the neighboring fascia on the hook; the two obliques are seldom divided on the hook. 3. Make the eye start forward by pressing the speculum back behind the equator of the globe. 4. Pass the scissors

backward along the sclerotic till their open blades can be felt to embrace the optic nerve (recognized by its toughness and thickness), and divide it by a single cut while steadying the globe with a finger of the other hand. Finish by dividing the oblique muscles and remaining soft parts close to the globe. Apply pressure for a minute or two, and then tie up slightly for six or eight hours with an elastic pad of small sponges overlaid by cotton-wool. There is scarcely ever serious bleeding. The artificial eye may be fitted in from three to four weeks.[1]

After some weeks or months a button of granulation tissue occasionally grows from the scar at the bottom of the conjunctival sac, and should be snipped off.

The operation is more difficult when the eye is ruptured or shrunken, or the surrounding parts much inflamed and adherent. The order of division of the muscles is immaterial. The important points are to leave as much conjunctiva as possible, so as to form a deep bed for the glass eye, and by keeping the scissors close to the globe during the whole operation to avoid unnecessary laceration of the tissues.

When, as in some cases of intraocular tumor, it is desired to remove another piece of the optic nerve, the nerve should be felt for with the finger, seized and drawn forward with the forceps, and cut off further back with the scissors.

Substitutes for excision of the eyeball. *Abscission* is the removal of a staphylomatous cornea with the front part of the sclerotic, leaving the hinder part of the globe with the muscles attached to serve as a movable stump for carrying the artificial eye. Four or five semicircular needles carrying sutures are made to puncture and counter-puncture the sclerotic, just in front of the attachments of the recti; the part of the globe in front

[1] The glass eye must be renewed as often as it gets rough, generally at least once a year. Some persons have much difficulty in tolerating it, and they must be content to wear it for only a part of the day. It is always to be removed at bedtime.

of the needles is cut off, the needles drawn through, and the sutures tied. The operation is admissible only when the ciliary region is free from disease, and has therefore a very limited application; even in the most favorable cases the stump is not entirely free from the risk of setting up sympathetic inflammation, and I therefore never perform it. It is said that if the sutures are passed only through the conjunctiva or the muscles, the risk is less than when they are passed through the sclerotic.

The operation of *optico-ciliary neurotomy*, in which the optic nerve and all the ciliary nerves are divided without removal of the globe, with the view of preventing sympathetic disease, appears to me to be bad surgery. The sensibility of the cornea, abolished by the operation, often returns, proving that the ciliary nerves have reunited. The cut ends of the optic nerve have also been found reunited, and though union may be prevented by exsection of a considerable piece of the optic nerve, the same cannot be done with the ciliary nerves. The operation, therefore, cannot be relied upon to destroy these, nor, it may be added, any of the other possible paths (p. 174) along which sympathetic irritation and inflammation may travel; indeed, sympathetic inflammation has been observed to follow the operation in at least one case.

Evisceration of the eye, long ago performed in certain cases by sundry operators, has been systematically practised and advocated by Mr. Mules,[1] of Manchester, and Professor Graefe, of Halle. The front of the eye is removed at the sclero-corneal junction, and the whole contents of the globe emptied out with any convenient instrument, very great care being taken to remove every trace of choroid and ciliary body. Mr. Mules then, after enlarging the scleral opening by a vertical slit, introduces into its cavity an hermetically closed, hollow glass ball, and stitches the sclerotic carefully over it with fine catgut, the conjunctiva being separately sewn afterward. The parts should be irrigated during the whole operation. There is more reaction than after excision, and if the sclerotic be much inflamed, or if suppuration occur, the stitches may give way. The introduction of the glass globe is not an essential part of the

[1] Mules: Trans. Ophth. Soc., vol. v. p 200, 1885.

proceeding, its object being merely to improve the stump. Graefe advocates evisceration as less likely than excision to be followed by meningitis—a terrible accident, which every now and then occurs. Mules defends it as likely to be, equally with excision, a safeguard against sympathetic disease, while allowing a better stump for the artificial eye.

A number of operators have sought to gain the same cosmetic effect as that obtained by the Mules operation, without exposing the patient to the danger of sympathetic trouble, by removing the eyeball in its entirety, and implanting a glass ball within Tenon's capsule. The best of these procedures is that which has been lately introduced by Oliver. The steps in this operation are as follows:[1]

"The conjunctiva around the entire corneal limbus is freed from the globe and dissected sufficiently far back so as to expose the tendons of the four recti muscles. The tendinous extremities of the muscles are made ready for separation from the globe. A half-curved needle with its point directed toward the corneal border, and holding a long piece of catgut thread, is carried directly through the belly of the internal or the external rectus muscle, and brought out of the tendon of the muscle just behind the remaining attachment to the globe. The muscle thus secured is cut loose from the globe just as in an ordinary tenotomy. The catgut thread is drawn through as far as practicable, and a sufficient length of the strand of gut is left untouched in order to allow a loop broad enough for free manipulation between it and the eyeball. The needle is carried over to the opposite side of the cornea, and, with its point directed away from the cornea, is made to transfix the tendinous belly of the other lateral muscle, which is severed and freed from its connection with the eyeball. The vertically placed muscles are dealt with in a similar manner. The four recti muscles are thus freed from their

[1] Philadelphia Medical Journal, May 27, 1899.

tendinous attachments to the globe, and each pair of muscles is secured in a loose sling that can be tied the moment that this becomes necessary. Working in between the broad loops of catgut attached to the ends of the muscles that are held apart by an assistant, the eyeball is enucleated with as much of the optic nerve as may be desired, without any difficulty. The cavity previously occupied by the globe is thoroughly cleansed and a water-tight glass ball of about three-fourths the size of the normal globe is dropped into place. The ends of the lateral rectus muscles which are held by the lower and the first placed catgut thread are neatly trimmed and sutured together. The same is done with the two ends of the vertical rectus muscles. The circular opening made by the cut edges of the overlying conjunctiva is lengthened into a lozenge by a couple of horizontal snips, and is carefully brought into linear apposition by a series of silk threads. The operative field is covered by a gauze protective-bandage upon which ice compresses are placed."

E. Operations on the Cornea.

1. **Removal of foreign bodies.** Instruments: a steel spud, Fig. 160, or a broad needle with double cutting edge, Fig. 161. A 2 per cent. solution of cocaine is to be dropped in

Fig. 160.



Corneal spud.

Fig. 161.



Broad needle.

two or three times within five minutes. The operator stands behind the patient, who is seated in a chair, and keeping the lids apart with his index and ring fingers, steadies the eyeball by placing his middle finger against its outer or inner side. The chip is gently picked or tilted off by placing the edge of the spud beneath it, or, if firmly embedded, a certain amount of scraping may be necessary.

If the foreign body be barely embedded in the epithelium, a touch with a little roll of blotting-paper will often detach it. When a fragment of iron has been present for more than a couple of days its corneal bed is usually stained by rust, and a little plate or ring of brown corneal slough can often be picked off after the removal of the chip; but, as a rule, this minute slough may be left to separate spontaneously.

AFTER-TREATMENT. Tie the eye up, so as to protect the corneal surface from friction and irritation. Atropine is to be used if there be marked congestion and photophobia.

When a splinter is deeply and firmly embedded, especially if it have penetrated the cornea and is projecting into the anterior chamber, its removal is often very difficult. Unless great care be taken the splinter in such a case may be pushed on into the chamber, and the iris or lens be wounded. This may sometimes be prevented by passing a broad needle through the cornea at another part, and laying it against the inner surface of the wound, so as to form a guard or foil to the foreign body, the latter being removed by spud or forceps from the front.

A foreign body in the anterior chamber should in recent cases always be removed, and the piece of iris on which it lies must generally be excised. In cases of old standing we may judge by the symptoms whether to operate or not.

2. **Paracentesis of the anterior chamber.** Position as for 1, or recumbent; general anæsthesia not necessary. Instruments: a paracentesis needle, Fig. 162, with a very

FIG. 162.



Paracentesis needle and probe mounted on same handle.

small, short, triangular blade, bent at an obtuse angle, like a minute bent keratome; or a broad needle, Fig. 161. The former is more safe, as the blade is too short to reach the

iris or lens, even if the patient should jerk his head. If the contents of the chamber do not follow the needle on its withdrawal, a small probe, Fig. 162, is passed into the wound. In cases where the operation needs repeating every day or two the original wound can generally be reopened with the probe. Speculum and fixation forceps should be used unless the patient has good self-control.

3. **Corneal section for hypopyon ulcer.** Position recumbent; general anæsthesia seldom needed. Instruments: a Graefe's or Beer's cataract knife, Figs. 170 and 176, speculum and fixation forceps. The incision is carried through the whole thickness of the cornea from one side of the ulcer to the other, being both begun and finished in sound tissue. Or it may be placed entirely in sound cornea, or at the sclero-corneal junction, leaving the ulcer untouched; the last position avoids all risk of wounding the lens.

The knife is entered at an angle with the plane of the iris, its edge straight forward; when its point is seen, or judged to have perforated the cornea, the handle is depressed until the back of the knife lies parallel with the iris, and the blade then pushed straight across the ulcer to the point chosen for counter-puncture; often in practice it is simply pushed on till it cuts out. The aqueous ought not to escape until the point of the knife is engaged in its counter-puncture, but an earlier escape cannot always be avoided. If it be desired to keep the wound open, its edges are to be separated by a probe every second or third day. The wound closes quickly at first unless kept open, but after having been opened a few times it sometimes remains patent for longer.

4. **Cauterization** of the cornea is best performed with a very fine galvano-caustic terminal. The finest terminal of Paquelin's instrument may be used, but its action cannot be so well localized owing to the greater bulk of the heated metal. If the eye be much congested, I generally apply

solid cocaine hydrochlorate to the part to be burnt and to the part where the fixation forceps will be applied.

Operations for Conical Cornea. The object is to produce a scar at the apex of the cone, which by contracting shall reduce the curvature, and so diminish the high degree of irregular myopic astigmatism to which the condition gives rise.

There are several methods. 1. Graefe's treatment consisted in first carefully shaving off the apex of the cone without entering the anterior chamber, and then producing an ulcer by touching the raw surface with solid mitigated nitrate of silver (F. 1), and so obtaining a scar. This method is more painful and less safe than others, and is now seldom used. 2. In another operation the apex of the cone is cut off with a cataract knife, the anterior chamber being entered, and the wound either left to close or united by sutures; there are several different modes of removing the little piece. 3. Sir William Bowman removed the outer layers of the cone by means of a very delicate cutting trephine, and left the surface to heal and contract. 4. The galvanic cautery is now being a good deal used instead of the knife or trephine; I have found that the opacity left by the cautery is apt to engage a larger area than that caused by the cutting operations, but more experience is needed before deciding on the relative merits of Nos. 2 and 4.

After-treatment. Atropine and compressive bandage until the wound has closed; antiphlogistic treatment, and heat locally, if inflammatory symptoms arise.

All operations for conical cornea are difficult to perform and somewhat uncertain in result, but in many cases vision improves, from barely seeing very large letters before operation to reading small print afterward. The final result is never gained for several months. An artificial pupil may be necessary if a large corneal opacity finally remain.

F. Operations on the Iris.

A portion of the iris is very often removed by operation (iridectomy), with various objects. The principal of these are: (1) the direct improvement of sight by altering the position and size of the pupil (artificial pupil); (2) to influence the course of an active disease—glaucoma, iritis, ulcer of the cornea with hypopyon; (3) to remove the risks attending "exclusion" and "occlusion" of the pupil by restoring communication between the anterior and posterior chambers; (4) as a stage in the extraction of cataract.

Iridectomy often causes astigmatism by giving rise to flattening of that meridian of the cornea which forms a right angle with the operation wound, and by bringing the edge of the cornea and lens into use permits the spherical aberration, Fig. 9, which the iris naturally prevents; striæ, if present in the lens, add to these difficulties, all of which are, *cæteris paribus*, greater if the artificial pupil be large and uncovered by the upper lid. Thus it is evident that an artificial pupil should seldom be made for the optical improvement of sight unless the opacity in or over the natural pupil be such as to interfere seriously with visual acuteness.

Artificial pupil. The object is to remove the portion of iris in the position best adapted to sight; thus, in cases of leucoma the iridectomy is made opposite the clearest part

Fig. 163.



Iridectomy downward and inward for artificial pupil.

of the cornea. When the state of the cornea allows it, the new pupil should be made down-inward or straight downward; the next best place is outward or out-upward; and straight upward is, of course, least useful, because the new pupil will be covered by the lid. The coloboma should

generally be small, and often only the inner (pupillary) part of the chosen portion is to be removed, the outer (ciliary) part being left, Fig. 163, so as to prevent the light passing through the margin of the lens (p. 40). After such an operation the pupil will be oval or pear-shaped, and widest toward the centre. The incision should lie in the corneal tissue if only the pupillary part of the iris is to be removed; but if only a narrow zone of cornea remain clear the incision must lie a little outside the sclero-corneal junction, lest its scar should interfere with the transparency of the remaining clear cornea. The loop of iris should be cut off with a single snip.

In iridectomy for glaucoma the coloboma is to be large, the iris to be removed quite up to its ciliary attachment, and the incision to lie as far back in the sclerotic as possible; 1 to 2 mm. from the border of the cornea is not too far. The coloboma should be wider toward the wound than toward the pupil, so as to form a "keyhole pupil," Fig. 164. The loop of iris, when drawn out, is usually cut

FIG. 164.



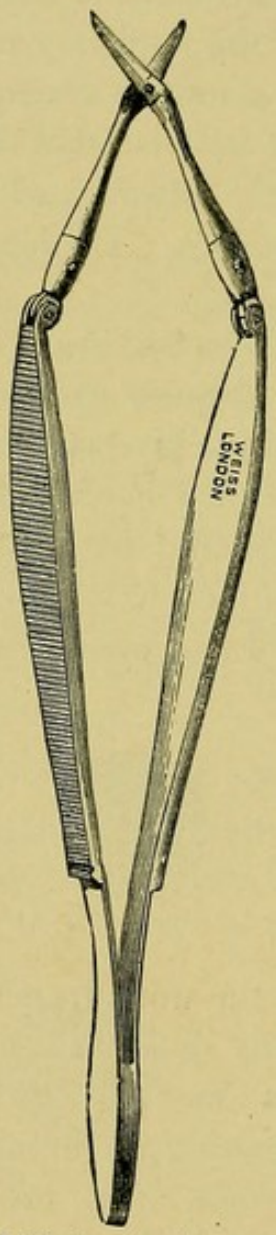
Iridectomy for glaucoma. (DE WECKER)

first in one angle of the wound, then torn from its ciliary attachment by carefully drawing it over to the other angle of the wound, and its other end cut there.

The difficulty of making an artificial pupil for optical purposes of the best shape—*i. e.*, broad toward the natural pupil and narrow toward the circumference, is, owing to the small size of the parts, much greater than would be at first supposed, and several methods are in use. In Mr. Critchett's *iridodesis* a loop of iris is drawn out, and strangulated by a fine ligature tied around it over the

incision; the little loop soon drops off, and the result is a pear-shaped pupil, with its broad end toward the centre. Irritation and even destructive iridocyclitis sometimes follow, and the operation has therefore been abandoned.

Fig. 165.



Iridotomy scissors.

Another plan is to draw out a small loop of iris with a blunt hook (Tyrrell's hook), and to cut off only the pupillary portion; this method is uncertain, but, on the whole, it gives good results.

Iridotomy (*iritomy*). In this operation an artificial pupil is formed by the natural gaping of a simple incision in the iris. It is only applicable when the lens is absent. Through a small incision in the cornea, between the centre and margin, the scissors (shears) shown at Fig. 146 are passed; the more pointed blade is passed behind the iris as far as is deemed necessary, and the iris and false membrane divided by a single closure of the blades. It is sometimes necessary to make a second cut at an angle with the first, so as to include a V-shaped tongue of iris which will shrink and allow a larger pupil.

Iridotomy is most useful when the iris has become tightly drawn toward the operation scar by iritis occurring after cataract extraction, Fig. 178. The line of the cut in the iris should lie, as nearly as may be, *across* the direction of its fibres, and should always be as long as possible. In cases of this sort, or when, even without such dragging of the iris toward the scar, the pupil is filled by iritic or cyclitic membrane after cataract extraction, iridotomy yields a better pupil than iridectomy, with less disturbance of, and no dragging upon, the ciliary body.

THE OPERATION OF IRIDECTOMY. Position recumbent; the operator usually stands behind. Anæsthesia is often

FIG. 166.

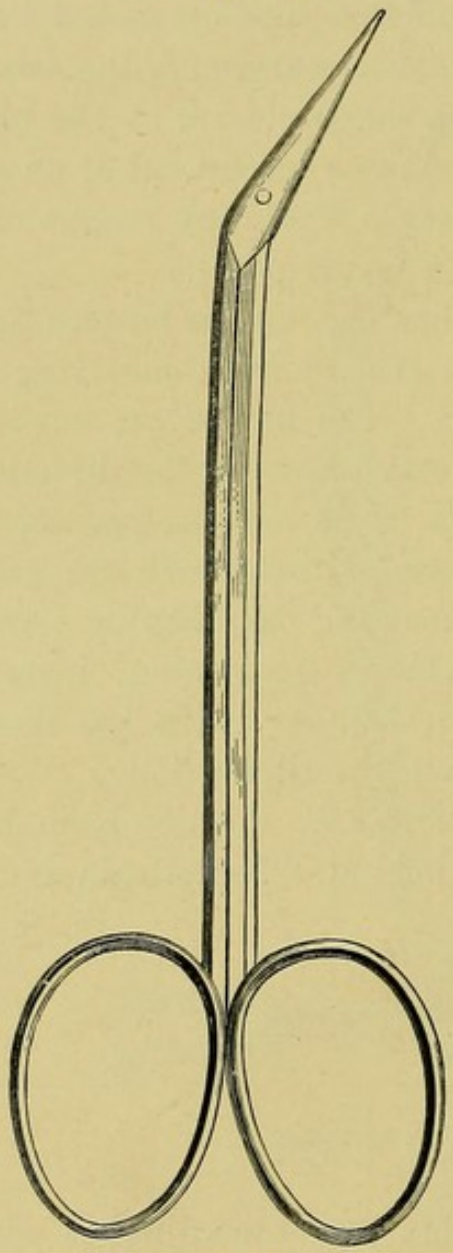


Bent triangular keratome.

advisable, but many operators prefer cocaine; I myself prefer general anæsthesia whenever the operation is critical or likely to be difficult. Instruments: stop speculum, Fig. 156, fixation forceps, bent keratome, Fig. 166, iris forceps, bent at various angles according to the position of the iridectomy, Fig. 168, iris scissors, De Wecker's or those

with elbow bend, Fig. 167, of which some patterns have one or both blades probe-pointed, a curette, Fig. 172, or small metallic spatula for replacing the cut ends of the iris,

FIG. 167.



Iridectomy scissors.

FIG. 168.



Iris forceps.

and preventing their incarceration in the angles of the wound. The iridotomy scissors, Fig. 165, are very convenient, especially for downward and inward operations,

and for the left hand. Most operators prefer Graefe's cataract knife, Fig. 170, to the triangular keratome in iridectomy for glaucoma.

The conjunctiva is held by the fixation forceps near the cornea, at a point opposite to the place selected for puncture. 1. The keratome is to be entered slowly, steadily pushed on across the anterior chamber till the wound is of the desired size, then slowly withdrawn, and, in withdrawal, its blade carefully turned to one side, so as to lengthen the internal wound. Two points need attention: as soon as the point of the knife is visible in the anterior chamber, it must be tilted slightly forward to avoid wounding the iris and lens; and care must be taken not to tilt it sideways, for if this be done the wound, instead of lying parallel with the border of the cornea, will lie more or less across that line. The incision is made almost as much by lifting the eye against the knife with the fixation forceps as by pushing the knife against the eye. The forceps are now laid down, or if fixation be still necessary, they are given to an assistant, who is to gently draw the eye into the position required for the next step; in so doing he is to draw away from the eye, not to push the ends of the forceps against the sclerotic. 2. The iris forceps are introduced, closed, into the wound, and passed very nearly to the pupillary border of the iris before being opened, and made to grasp it. By seizing the pupillary part of the iris its inner circle is certain to be brought ouside the wound, when the forceps are now withdrawn; if the iris be seized in the middle of its breadth a buttonhole may be cut out, and the pupillary part left standing. Often the iris is carried into the wound by the gush of aqueous as the keratome is withdrawn, and it is then seized without passing the forceps so far into the chamber. 3. The loop of iris having been cut off, either at a single snip, or by cutting first one end and then the other, as in glaucoma

(p. 425), the tip of the curette or spatula is passed into each angle of the wound to free the iris should it be entangled; it is important to make sure that no iris is left incarcerated in the track of the wound. The speculum is now removed, and the eye, or both eyes, bandaged over a pad of cotton-wool, either with a four-tailed bandage of knitted cotton, or two or three turns of a soft cotton or flannel roller.

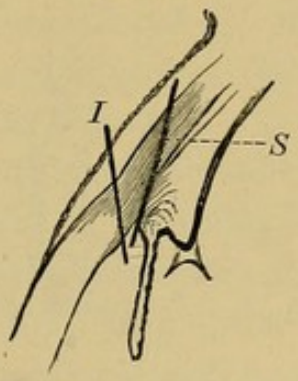
The anterior chamber is refilled in twenty-four hours, except in cases of glaucoma, when the wound frequently leaks more or less for several days. It is as well in all cases to keep the eye bandaged for a week, the wound being but feebly united, and likely to give way from any slight blow or other accident. When the incision lies in or partly in the sclerotic, some bleeding generally occurs; when the eye is much congested this hemorrhage is considerable, and the blood may run into the anterior chamber either during or after the excision of the iris; it can be drawn out by depressing the lip of the wound with the curette, but if the chamber again fills, no prolonged efforts need be made, since the blood is usually absorbed without trouble in a few days. In diseased, especially glaucomatous eyes, however, its absorption is often slow. Secondary hemorrhage sometimes occurs from a diseased iris several days after the operation.

Sclerotomy is an operation for dividing the sclerotic near to the margin of the cornea. It is employed in glaucoma instead of iridectomy, or after iridectomy has failed. The pupil is to be contracted as much as possible by eserine before the operation. It is often performed subconjunctivally, a Graefe's cataract knife, Fig. 170, being entered through the sclerotic near the margin of the cornea,[1] passed in front

[1] De Wecker makes it 1 mm. from the clear cornea. In my own operations the distance is generally about 2 mm.

of the iris, and brought out at a corresponding point on the other side, so as to include nearly one third of the circumference; the puncture and counter-puncture are then enlarged by slow, sawing movements; the central quarter of the sclerotic flap and the whole of the conjunctiva (except at the punctures) are left undivided. The knife is then slowly withdrawn. The whole operation is to be done very slowly, that the aqueous may escape gradually; any rush of fluid is likely to carry the iris into the wound and cause a permanent prolapse, a result to be carefully avoided. If prolapse occur the iris should be excised, and the operation then becomes a very peripheral iridectomy. A moderate degree of bulging and separation of the lips of the two scleral wounds takes place for a week or two, when the scar flattens down, and finally a mere bluish line is left. Sclerotomy is also performed with a triangular keratome, Fig. 166, the incision being just as for a very peripheral iridec-

FIG. 169.



Diagrammatic section of ciliary region, showing path of wound in iridectomy for glaucoma (*I*) and in sclerotomy (*S*). Compare Fig. 100, 1 and 2.

tomy, but no iris being removed or allowed to prolapse. Sclerotomy is difficult to perform well, is not free from risk, and on the whole has not answered early expectations; it is, however, valuable as a reserve for certain cases. In Fig. 169, *I* shows the line of incision in iridectomy for glaucoma, and *S* the line in sclerotomy.

G. Operations for Cataract.

1. **Extraction of cataract** has been systematically practised for nearly a century and a half. The operation has passed through several important changes, and procedures differing more or less from each other are still in use. All the operations are difficult to perform well, and much practice is needed to ensure the best prospect of success. The sources of possible failure

Fig. 170.



Graefe's cataract knife.

Fig. 171.



Cataract spoon.

are many, and as in avoiding one we are apt to fall into another, it cannot be expected that any one operation will, in all its details, ever be universally adopted. At present the majority of surgeons adhere more or less closely to the operation known as the "modified linear" method of von Graefe, in which iridectomy forms a step in the proceeding. Many operators, however, dispense with iridectomy on account of

Fig. 172.



Cystitome (upper end) and curette (lower end).

the cosmetic and optical advantages of a round pupil. That many cataracts can be easily and safely extracted without iridectomy admits of no doubt; and it appears equally certain that some cases, especially where the lens is very hard, cannot be dealt with properly in this way. Any operator of experience is fully justified in leaving the iris intact unless there be difficulty in delivering the lens through the pupil, or difficulty in perfectly replacing the iris afterward, or the patient be very restless; in either of these events iridectomy should be performed at the moment when required. Eserine used just before and a few times after the operation appears to assist in preventing prolapse of the iris afterward. If prolapse occurs, as it may several days after operation, it is best to remove it carefully, as in a case of accidental wound (p. 190).

All operations for extraction of hard cataract agree on the following points: 1. An incision is made in the cornea, at the junction of cornea and sclerotic, or even slightly in the sclerotic, large enough to give exit to the crystalline lens unbroken and unaltered in shape. The knife now almost universally employed is the narrow, thin straight knife of von Graefe, Fig. 170. 2. The capsule is freely opened with a small sharp-pointed instrument, cystitome or pricker, Fig. 172. 3. The lens is removed through the rent in the capsule (the latter structure remaining behind), either by pressure and manipulation outside the eye, or by means of a traction instrument, scoop or spoon, Fig. 171, passed into the eye just behind the lens. Few operators, however, use the scoop, except for certain emergencies and special cases. 4. Iridectomy is very often performed as the second stage. This part of the operation was originally introduced, less with the object of facilitating the exit of the lens than with that of preventing prolapse of the iris and lessening the after-risks of iritis. But these untoward results do not occur so often with cocaine and antiseptics

as formerly; and, as already stated, many now omit iridectomy. A few of the many surgeons who adhere to iridectomy prefer to perform it some weeks or months before the extraction of the lens, *preliminary iridectomy;* the theory being that iritis is less likely to follow if the cut edges of the iris are soundly healed before the lens rubs against them on its way out. Patients, however, will not or cannot always submit to this subdivision of the operation for cataract, and for this and other reasons of expediency preliminary iridectomy cannot be employed so largely as may, perhaps, on theoretical grounds be desirable. In my own practice I keep it for cases where special risks or difficulties are present, as, *e. g.*, where the patient has only one eye.

The following are the chief varieties of operation for cataract at present practised:

(*a*) *Simple linear extraction,* best described here, though not applicable to hard cataract. A small incision (4 to 6 mm.) is made by a keratome, Fig. 166, well within the margin of the cornea, with a small iridectomy if necessary. After opening the capsule the lens is squeezed out piecemeal, or coaxed out by depressing the outer lip of the wound with the curette, Fig. 172. Only quite soft cataracts, or those in which the nucleus, though firm, is very small, can be so dealt with.

The wish to extend the principle of a straight wound to full-sized hard cataracts, led by von Graefe, in 1865, to introduce (*b*) the *modified linear* or *peripheral linear* extraction, in which the incision lies slightly beyond the sclerocorneal junction, Fig. 174, 2, and consequently involves the conjunctiva, of which a flap is made. The incision is intended to form an arc of the largest possible circle—*i. e.*, of the scleral, not of the corneal curve; its plane, therefore, must lie as nearly as may be in a radius of the scleral curve, and at a considerable angle with that of the iris,

Fig. 175, 2. A large iridectomy is performed as the second stage. The incision is made with the Graefe knife, Fig. 170, which is at first directed toward the centre of the pupil and then brought up to the seat of counter-puncture. The edge is turned somewhat forward during the greater part of the proceeding, and the cut completed by sawing movements if needful. The disadvantages of the peripheral linear extraction are: the frequency of bleeding from the conjunctiva into the anterior chamber, the parts being thus obscured; a considerable risk of loss of vitreous, owing to the peripheral position of the wound and sometimes a difficulty in making the lens present well; a small but appreciable risk that the operated eye will set up sympathetic inflammation, the wound lying in the "dangerous region" (p. 173); lastly, there is a tendency to make the wound rather too short in order to avoid some of these risks, and thus difficulties are introduced in the clean removal of the lens. Its great advantage lies in the rapid healing and consequent small attendant risk of suppurative inflammation.

A variety of this operation consists in placing the incision rather further down, and at the same time giving it a somewhat sharper curve, so that it forms an arc of a smaller circle than before, but is still not concentric with the cornea, Fig. 174, 3, upper section. The puncture is directed somewhat downward (as at the right-hand end of the figure), and its plane, which at the puncture and counter-puncture is almost parallel with the iris, alters to nearly a right angle at the summit of the flap. The track of the wound, if shaded, would appear as in the figure.

(*c*) *Short flap* (De Wecker). The incision, made with the same knife, lies exactly at the sclero-corneal junction, and is of such an extent that it has a height of about 3 mm., one-quarter of the diameter of the cornea, Fig. 173. A narrow rim of conjunctiva remains attached to the flap.

The iridectomy, if made, is small, as in Fig. 163. For very bulky cataracts this incision is not quite large enough.

(*d*) The incision has nearly the same curve and plane as in *b*, but the greater part of it lies considerably within the margin of the cornea, *corneal section*, and iridectomy is

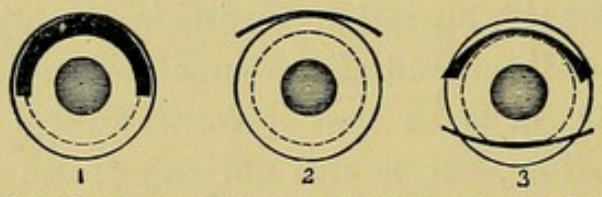
FIG. 173.



Short flap.

usually dispensed with. Liebreich and Bader made the section downward, its plane forming an angle of about 45° with that of the iris, Fig. 174, 3, lower section. In Lebrun's corneal operation an almost identical section is made upward; the upper section of 3, Fig. 174, if placed further in the cornea, would nearly represent it. The corneal operations, without iridectomy, are easy to perform,

FIG. 174.



Paths of incision for extraction of cataract. 1, old flap; 2, peripheral linear; 3 (upper Fig.), a variety of the peripheral linear; (lower Fig.) corneal section. The wound appears as a narrow slit (2) or a broad tract (1), when seen from the front, according to the inclination of its plane. The dotted circle shows the average outline of the lens. Compare Fig. 175.

compared with those in which the section lies further back; the wound, however, does not, on the whole, heal so quickly, and it is more likely to reopen about the fourth or fifth day.

(*e*) *Old flap extraction* (Daviel, Beer, now very little used). The incision was slightly within the visible margin of the cornea, concentric with it, and equal to at least half its circumference, 1, Fig. 174, thus forming a large arc of

a small circle, the plane of the incision being parallel with that of the iris, 1, Fig. 175; no iridectomy was made. The incision was made with the triangular knife of Beer, Fig. 176, in which the blade near its heel is somewhat wider

FIG. 175.



The same section seen in profile showing the plane of the incision in 1, 2, and the lower section of 3.

than the height of the flap, and section being completed by simply pushing the knife across the anterior chamber flat with the iris, its back corresponding to the base of the intended flap. The inner length of the wound is less than the outer by the thickness of the obliquely cut cornea at each end, 1, Fig. 174.

The flap operation was usually done without either anæsthesia, speculum, or fixation forceps. The after-treatment was troublesome. But the great height of the flap, in pro-

FIG. 176.



Beer's cataract knife.

portion to its width, renders it very liable to gape, or even to fall forward; and this, with the fact that the whole wound lies in corneal tissue, considerably increases the risks of large and dangerous prolapse of the iris and of rapid suppurative inflammation of the cornea. For these reasons the old flap extraction has been almost abandoned in favor

of the peripheral linear, corneal section, and short flap operations, which yield a much larger average of useful eyes.

Historically, the flap operation was the earliest; then came the linear operation; thirdly, the modified or peripheral linear operation, with iridectomy; then the modern corneal operations and short flap, the aim of which is to gain the substantial advantages both of the old flap and the modified linear methods without the great risks of the former or the imperfections of the latter; lastly, iridectomy has, as stated above, been again abandoned, more or less completely, by many operators.

Of other operations the most important is Pagenstecher's, in which the lens is removed by a scoop in its unbroken capsule. It is most applicable to cataracts which are overripe or are complicated with old iritis, and to Morgagnian cataract (p. 202).

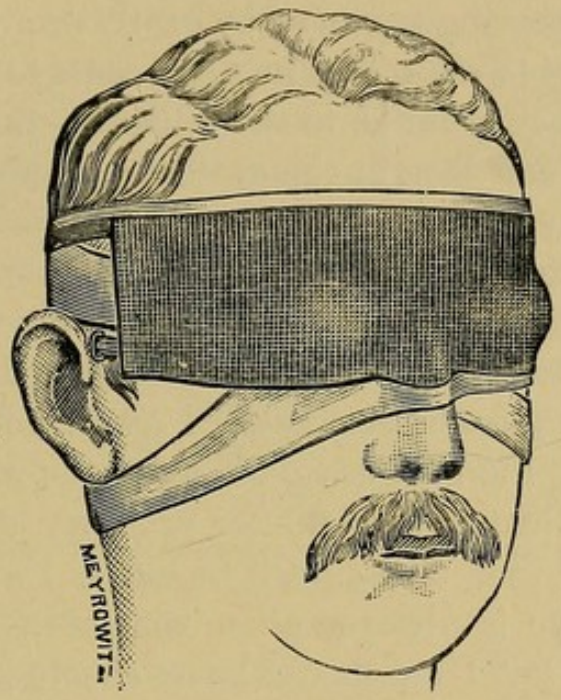
For methods of dealing with unripe senile cataract see p. 205.

The chief *complications* which may arise *during extraction of cataract* are: 1. Too short an incision; this is best remedied by enlarging with a small bent "secondary knife." 2. Escape of vitreous before expulsion of the lens; this is a signal for the prompt removal of the lens with a scoop, Fig. 171, the vitreous being afterward cut off level with the wound by scissors. 3. Portions of the lens remaining behind after the chief bulk has been expelled; they should be coaxed out by gentle manipulation after removal of the speculum.

After-treatment of Extraction. The patient is best in bed for from four to seven days. The dressing consists of a piece of soft linen overlaid by a pad of cotton-wool or alembroth tissue, and kept in place by a four-tailed bandage of knitted cotton, or a narrow flannel or open tissue roller. Both eyes are to be bandaged. It is advantageous to apply outside the bandage a light shield to prevent the

patient from striking or rubbing the eye during sleep. The room is usually kept partly darkened for about a week, all

FIG. 177.



dressings and examinations being made by the light of a candle.

Some operators keep their cataract patients from the first in daylight, and with no other dressing than some strips of isinglass plaster to maintain closure of the lids. Others bandage only the operated eye. Old people occasionally get delirious if kept in bed and in the dark after extraction of cataract or iridectomy, and for such, at any rate, the ordinary rules as to bandaging, darkness, and confinement to bed must be relaxed. In my experience the subjects of this delirium have usually been alcoholics; but I believe that imprudent use of strong mydriatics may produce it in some old persons who have not been habitual drinkers.

During the first few hours there will be some soreness and smarting, and at the first dressing, from twelve to twenty-four hours after operation, a little blood-stained

fluid; but after this there should be no material discomfort, and nothing more than a little mucous discharge, such as old people often have. The dressings are removed, and the lids gently cleansed with warm water once or twice a day, their edges being separated by gently drawing down the lower lid, so as to allow any retained tears to escape: this cleansing is very grateful to the patient. Some surgeons open the lids and look at the eye the day after the operation; but many prefer to leave them closed for several days unless there are signs that the case is doing badly (p. 206). It is a good practice to use one drop of atropine daily after the third day, to prevent adhesions should iritis set in; but if no iridectomy have been made, I prefer not to use atropine till about the fifth day, because if the wound should reopen while the pupil is dilated prolapse of iris is more likely to occur than if the pupil be small. When first examined the eye is always rather congested from having been tied up; but there should be no chemosis, the wound should be united so as to retain the aqueous, and its edges should be clear. The pupil is expected to be black unless it is known that portions of lens matter have been left behind. If all be well the bandage may be left off during the daytime at the end of a week or ten days, a shade being worn; but it should be reapplied at night for the first two or three weeks, to prevent accidents from movements during sleep. At the end of a fortnight, if the weather be fine, the patient may begin to go out, the eyes being carefully protected from light and wind by dark goggles, and he may be out of the surgeon's hands in from three to four weeks.

After-operations. When iritis occurs (p. 207) the pupil becomes more or less occluded by false membrane, and the subsequent contraction of this membrane may draw the iris toward the scar, so that the pupil is at once blocked and displaced, Fig. 178. In slight cases, where

the pupil is not dragged out of place, sight is greatly improved by simply tearing across the membrane and capsule with a fine needle, and treating the case as after discission of soft cataract. In doing this the needle should be passed deeply enough to tear the posterior capsule also, so that the vitreous, by bulging forward, may keep the opening in the capsule patent, compare Discission of Soft Cataract, in which care is taken *not* to go so deeply. But in severer cases an

FIG. 178.

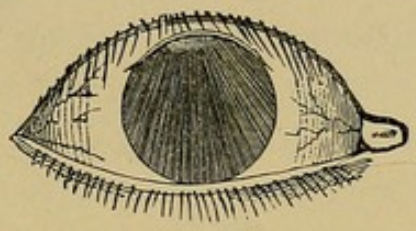


Diagram of occlusion and displacement of pupil from iritis after upward extraction of cataract.

artificial pupil must be made, either by iridectomy or iridotomy (p. 425).

2. **Solution (discission) operations.** In these the lens is gradually absorbed by the action of the aqueous humor admitted through a wound in the capsule (pp. 204 and 210). 1. The pupil is fully dilated by atropine. 2. The lids are held open by the fingers, or a stop speculum and fixation forceps used. 3. A fine cataract needle, Fig. 179, is directed to a point a little within the border of the cornea, usually the outer border, and when close to its surface is plunged quickly and rather obliquely into the anterior chamber. Its point is then carried to the centre of the pupil, Fig. 180, dipped back through the lens-capsule, and a few gentle movements made so as to break up the centre of the anterior layers of the lens. 4. The needle is then steadily withdrawn. Special care is taken not to wound, nor even touch, the iris, either on entering or withdrawing the needle, not to stir up the lens too freely, nor to go so

deeply as to perforate the posterior capsule and so engage the vitreous. A general anæsthetic is necessary only for young children or excessively nervous patients; but it should always be in readiness and the patient prepared.

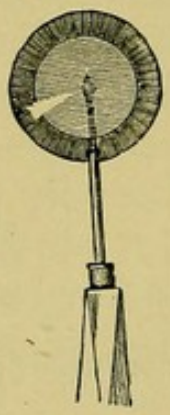
AFTER-TREATMENT. The pupil to be kept widely dilated with atropine (F. 33), a drop being applied after the opera-

FIG. 179.



Cataract needle.

FIG. 180.



Discission of cataract.

tion, and at least six times a day afterward, or much oftener if there be threatening of iritis.. Ice or iced water is usually applied constantly for twenty-four to forty-eight hours after the operation,[1] as for threatened traumatic iritis (p. 164), and the patient to remain in bed in a darkened room for a few days. A little ciliary congestion for two or three days need cause no uneasiness; but the occurrence of pain, increase of congestion, and alteration in the color of the iris (commencing iritis) are indications for the application of leeches near the eye, and the more frequent use of atropine.

If the cataract is complete, no marked change will be seen for some weeks; if partial, *e. g.*, lamellar, in a day or two the part of the lens near the needle wound, and in a few days the whole lens, will become opaque. In from six to eight weeks the lens will have become notably smaller, flattened or hollowed on the front surface. If the eye be

[1] I have to thank my colleague, Mr. Gunn, for this valuable suggestion.

perfectly quiet, but not unless, the operation may now be repeated in exactly the same way, and with the same after-treatment and precautions, but the needle may be used more freely. The bulk of the lens will generally disappear after the second operation, but the needle may have to be used a third or a fourth time for the disintegration of small residual pieces, or in order to tear the capsule if it have not retracted enough to leave a clear central pupil. A small whitish dot remains in the cornea at the seat of each needle puncture.

Extraction by suction. This operation, like *simple linear extraction*, p. 434, is applicable to complete soft cataracts. The pupil is to be dilated by atropine. The lens-capsule is opened as in discission, but more freely. Then an incision is made obliquely through the cornea, between its centre and margin, with a keratome, Fig. 166, or broad needle, Fig. 161, and the nose of the syringe passed through the wound and gently dipped into the lacerated lens-substance. By very gentle suction the semifluid lens-matter is then drawn gradually into the syringe. The instrument is not to be passed behind the iris in search of fragments. Nearly the whole of the lens can thus be removed. The after-treatment is the same as for needle operations. Two forms of syringe are in use: Teale's, in which the suction is made by the mouth applied to a piece of flexible India-rubber tubing; Bowman's, in which the suction is obtained by a sliding piston worked by the thumb moving along the syringe. It is often better, and in lamellar cataract necessary, to break up the lens freely with a fine needle a few days before using the syringe, and thus allow it to be thoroughly macerated and softened in the aqueous humor; atropine and ice must be used freely in the interval between this needle operation and the suction; and the surgeon must be prepared to interfere before the day appointed for the suction, should severe pain or increase of tension occur

from the rapid swelling of the lens (p. 219). Suction is more difficult to perform, and perhaps less safe, than simple linear extraction, but I have myself no objection to make against it.

Anæsthesia in ophthalmic surgery. Before the introduction of cocaine (October, 1884) there was much diversity of practice in respect to anæsthesia, many surgeons preferring to perform extraction of cataract, tenotomy for squint, and simple iridectomy without anæsthesia, while others preferred ether or chloroform for nearly all operations. Cocaine has immensely facilitated operating without general anæsthesia; but of course some will continue to use ether or chloroform, where others feel able to rely solely on the local anæsthetic. In using cocaine for the eye we have to remember that it does not affect the sensibility of the borders of the lids, nor in any constant manner that of the iris, unless used many times for at least half an hour, nor that of the muscles and deeper parts, unless injected under the conjunctiva. Hence the introduction and pressure of the speculum are always more or less felt, there is usually some little pain when the iris is seized and drawn out, and decided pain when, in tenotomy, the tendon is stretched on the hook, unless subconjunctival injection have been resorted to. It must further be remembered that the patient is conscious and knows that something critical is being done, and that his good behavior depends almost as much on absence of fear as on absence of feeling; and, again, that the painlessness of one step of an operation, *e. g.*, the section in extraction of cataract, contrasts strongly with the sensation or pain felt in another stage, *e. g.*, the iridectomy, and that the patient will be likely to start or jump, unless warned, at such a stage. My own experience leads me to use cocaine in all cataract extractions and discissions, unless for some peculiar reason ether or chloroform be needed, for nearly all tenotomies and

operations for corneal ulcer and conical cornea, and for some simple iridectomies; and to avoid it usually in iridectomy for glaucoma and for synechiæ, whether anterior or posterior. I have not myself used it much for lachrymal cases; nor have I excised the eyeball under its influence; but it may be used for both purposes with fair success. For small lid tumors, subcutaneous injection is very successful. For granular lids or lupus of conjunctiva, a strong solution, 10 to 20 per cent., may be painted on before touching with actual cautery or caustics; but it is better for such cases, and also whenever the eyeball is congested and painful, to use the solid cocaine salt, powdered and rubbed over the surface with a brush or the finger. For cataract a solution of 2 per cent., or a single disk containing $\frac{1}{200}$ grain, repeated three times within five minutes of the operation, is generally quite enough. Solutions should be freshly made.

PART III.

DISEASES OF THE EYE IN RELATION TO GENERAL DISEASES.

CHAPTER XXIII.

In stating very shortly the most important facts bearing on the connection between diseases of the eye and of other parts of the body, it is convenient to make the following subdivisions: (A) the eye changes as part of a general disease; (B) the ocular disease as symptomatic of some local malady at a distance; (C) the eye sharing in a local process, affecting the neighboring parts.

(For the clinical details of the various eye diseases referred to in this chapter, see Part II.)

A. General diseases, in which the eye is liable to suffer.

Syphilis is, directly or indirectly, the cause of a large proportion of the more serious diseases of the eye.

1. *Acquired syphilis.* Primary stage: Hard chancres are occasionally seen on the eyelid, and even far back on the conjunctiva (p. 94).

Secondary stage: Sore-throat, shedding of hair, eruption and condylomata. *Iritis* is common between two and eight or nine months, and does not occur later than about eighteen months after the contagion; in from two-thirds to three-fourths of the cases both eyes suffer; there is a marked tendency to exudation of lymph (plastic iritis), shown by keratitis punctata, haze of cornea, and less commonly by lymph-nodules on the iris. In some cases there are symp-

toms of severe cyclitis, leading to detachment of retina and secondary cataract, with little iritis; but the cyclitis of acquired syphilis does not give rise to ciliary staphyloma. (Compare p. 170.) Syphilitic iritis is sometimes protracted, and may relapse after complete subsidence. *Choroiditis* and *retinitis* generally set in rather later, from six months to about two years after the chancre; seldom as late as four years.[1] The two conditions are most often seen together, but either may appear singly; and in each the vitreous generally becomes inflamed. These conditions are essentially chronic, the retinitis being often, and the choroiditis sometimes, liable to repeated exacerbations or recurrences; while in some cases the secondary atrophic changes progress slowly for years, almost to blindness, often with pigmentation of the retina. Syphilitic choroiditis and retinitis usually affect both eyes, but often in an unequal degree, and even when severe the disease is occasionally limited to one eye. *Keratitis*, indistinguishable from that of inherited syphilis, is among the rarest events in the acquired disease; when it occurs it is usually in the secondary stage of the disease.

Later periods: Ulceration of the skin and conjunctiva of the lids, gummatous infiltration of the lids and sclerotic, and nodes in the orbit, whether cellular or periosteal, occur but rarely. *Oculomotor paralysis* is one of the frequent ocular results of syphilis. It may depend upon gumma (syphilitic neuroma) of the affected nerve or nerves in the orbit or in the skull, or upon gummatous inflammation of the dura mater at the base of the skull, matting the nerves together, or on disease of nerve-centres. The gummatous nerve-lesions seldom occur very late in tertiary syphilis.

The optic disk is often inflamed or atrophied as an indirect result of syphilitic disease of the eye or of the nervous

[1] A few cases are on record in which it appeared not to have begun till about ten years after infection.

system; but the terms "syphilitic optic neuritis" and "syphilitic optic atrophy" are not often applicable in any more direct sense, compare p. 260. The retinitis of the secondary stage affects the disk, and, when atrophy of the retina and choroid occur, the disk becomes wasted in proportion; while in rare cases the retinitis of secondary syphilis is replaced by well-marked papillitis. Such cases must not be confused with others, still more rare, in which double papillitis, passing into atrophy, occurs with all the symptoms of severe meningitis in secondary syphilis. Tertiary syphilitic disease, anywhere within the cranium, commonly causes optic neuritis, in the same way as do other coarse intracranial lesions (p. 254); but neuritis may also be caused more directly by gummatous inflammation of the trunk of the optic nerve, or of the chiasma. Primary progressive atrophy of the disks occurs in association with locomotor ataxy and ophthalmoplegia externa of syphilitic origin; probably in a few instances the optic atrophy occurs alone, or for a time precedes the other changes in syphilitic, as it is known to do in non-syphilitic ataxy.

Sight is liable to be rapidly damaged from severe acute loss of blood, especially from the stomach; usually both eyes suffer, but often unequally. When seen quite early papillitis has been found, but the cases are often not seen till the appearances of atrophy have come on.

2. *Inherited syphilis.* *Iritis* corresponding to that in the acquired disease is seen in a small number of cases, and occurs between the ages of about two and fifteen months. It often gives rise to much exudation, leading to occlusion of the pupil, and is frequently accompanied by deeper changes, cyclitis and disease of vitreous. It is very often symmetrical, and is much more common in girls than in boys. *Choroiditis* and *retinitis*, of precisely the same forms as in acquired syphilis, occur at the corresponding period of the disease—*i. e.*, between six months and about three years of

age; and they show as much, some observers think more, tendency to the degenerative and atrophic results already described; in severe cases there are not uncommonly signs of cerebral degeneration. In the later stages, *keratitis*, which is the most common eye disease caused by inherited syphilis, occurs. It is most common between six and fifteen years old, but is sometimes seen as early as two or three years, and is occasionally deferred till after thirty. The disease is frequently complicated with iritis and cyclitis, and, though tending to recovery, shows a considerable liability to relapse. It almost always attacks both eyes, though sometimes at an interval of many months. When the patient is unusually young, the disease as a rule runs a mild and short course. The *oculomotor palsies* occur but rarely in inherited syphilis, but a few well-authenticated cases are on record.

Smallpox causes inflammation and ulceration of the cornea, leading, in the worst cases, to its total destruction, but in a large number to nothing worse than a chronic vascular ulcer. The corneal disease comes on some days after the eruption, tenth to fourteenth day from its commencement, and after the onset of the secondary fever. Iritis, uncomplicated and showing nothing characteristic of its cause, sometimes occurs some weeks after an attack of smallpox. Only in very rare cases do variolous pustules form on the eye, and even then they are always on the conjunctiva, not on the cornea.

Scarlet fever, typhus, and some other exanthemata may be followed by rapid and complete loss of sight, lasting a day or two, showing no ophthalmoscopic changes, and ending in recovery. Such attacks are believed to be uræmic or at any rate dependent on some toxic condition of the blood. A peculiarity of these cases is the preservation of the action of the pupils to light. Very severe purulent or membranous ophthalmia sometimes occurs during scarlet fever.

Diphtheria. By far the most common result is paralysis, often incomplete, of both the ciliary muscles—*cycloplegia;* the pupils are not affected except in severe cases, when they may be rather large and sluggish.[1] The symptoms generally come on from four to six weeks after the commencement of the illness, last about a month, and disappear completely. Diphtheritic cycloplegia is usually, but not invariably, accompanied by paralysis of the soft palate. In most of the cases seen by ophthalmic surgeons the attack of diphtheria has been mild, sometimes extremely so, the case often being described as "ulcerated throat;" but inquiry often yields a history of other and severer cases in the family, and of general depression and weakness in the patient out of proportion to his throat symptoms. We find that most of the patients who apply with diphtheritic cycloplegia are hypermetropic, doubtless because those with normal, and *à fortiori*, with myopic, refraction are much less troubled by paresis of accommodation, and often do not find it necessary to seek advice. Concomitant convergent squint is sometimes developed in hypermetropic children during the diphtheritic paresis, owing to the increased efforts at accommodation (p. 365). Paralysis of the external muscles is occasionally seen; I have never myself seen any except the external rectus affected, and recovery has been rapid.

Diphtheritic and membranous ophthalmia are occasionally caused by direct inoculation of the conjunctiva of the attendant by diphtheritic material from the patient's throat; or in the patient himself by extension up the nasal duct to the conjunctiva. But in many cases of "diphtheritic" and "membranous" ophthalmia the disease seems to be local, the inflammation taking on this special form with-

[1] Further observations are wanted.

out ascertainable relation to any infectious disease. No doubt there is often something peculiar in the patient's health, or in the state of his eye-tissues which gives a proclivity to this kind of inflammation. Thus diphtheritic ophthalmia of all degrees is more common in young children than in adults; the worst cases generally occur after measles, or during or after scarlet fever, broncho-pneumonia, or severe infantile diarrhœa; old granular disease of the conjunctiva also confers a liability to a diphtheritic type of inflammation, and the same tendency is sometimes seen in ophthalmia neonatorum and in gonorrhœal ophthalmia.

Measles is a prolific source of ophthalmia tarsi in all its forms, and of corneal ulcers, particularly of the phlyctenular forms. It also gives rise to a troublesome muco-purulent ophthalmia, and under bad hygienic conditions this may be aggravated by cultivation and transmission into destructive disease of purulent, membranous, or diphtheritic type. Double optic neuritis has been seen in several patients after measles.

Mumps. Enlargement of the lachrymal gland sometimes accompanies or follows that of the parotid. Cases have been reported by Hirschberg and others in which the lachrymal gland, but not the parotid, was enlarged. Dr. Swan M. Burnett[1] called attention to haze of disk with venous engorgement of retina and failure of sight during mumps. Œdema of lids and conjunctiva, and in one case paresis of third nerve, pointed to effusion into the orbit. The symptoms as a rule quickly subsided.

Chicken-pox is sometimes followed by a transient corneal attack of mild conjunctivitis.

Whooping-cough often, like measles, leaves a proneness to

[1] Burnett: American Journal of the Medical Sciences, January, 1886, p. 86.

corneal ulcers. In a few rare cases the condition known as *ischæmia retinæ*, sudden, temporary, arterial bloodlessness, has occurred. Conjunctival orbital or cerebral hemorrhages may occur during the violent attacks of coughing; the latter may occasion muscular paralyses.

Influenza. In the epidemics of the last few years many ocular complications have been reported, optic neuritis, iritis, glaucoma, and muscular defects of various kinds; but considering the almost universal prevalence of the scourge, such complications must be considered uncommon.

Malarial fevers, especially the severe forms met with in hot countries, are sometimes the cause of retinal and other intraocular hemorrhages, and even of considerable neuroretinitis; when there is much pigment in the blood the swollen disk may have a peculiar gray color. When renal albuminuria is caused by malarial disease, albuminuric retinitis may occur. Simple optic neuritis with failure of sight, followed by recovery, seems to occur sometimes, and amblyopia of more than one form is said to be produced by malarial poisoning; some cases have recovered under quinine. Loss of sight from malarial fever must not be confused with blindness due to the quinine administered for its cure (p. 457).

Relapsing fever is sometimes followed, during convalescence, by inflammatory symptoms with opacities in the vitreous (cyclitis), with or without iritis; recovery takes place. These cases are more common in some epidemics than in others. In a large outbreak Lubinski saw no eye cases in patients under twenty years of age, and none in females.

Epidemic cerebro-spinal meningitis also, in a few cases, gives rise to acute choroiditis, with pain, chemosis, and great tendency to rapid exudation of lymph into the vit-

reous and anterior chambers, and often leading to disorganization of the eye and blindness.[1] It is believed that the inflammation may extend to the eye along the optic nerve, or may occur independently in the brain and the eye. Deafness from disease of the internal ear is even more common than the eye disease.

Purpura has been observed in a few cases to be accompanied by retinal or subretinal hemorrhages; they are sometimes perivascular and linear, and in other cases form large blotches.

In **pyæmia** one or both eyes may be lost by septic emboli lodging in the vessels of the choroid or retina, and setting up suppurative panophthalmitis. The symptoms are swelling of the lids, loss of sight, congestion, especially of the perforating ciliary vessels, Fig. 24, chemosis, discoloration, and dulness of aqueous and iris. There may or may not be some protrusion and loss of mobility, and conjunctival discharge. Pain, sometimes very severe, may be almost absent; probably its presence indicates rise of tension. A yellow reflex is often seen from the vitreous. The eyeball generally suppurates if the patient live long enough. Sometimes both eyes are affected, together or with an interval. In cases of *septicæmia* abundant retinal hemorrhages of large size may occur in both eyes; they come on a few days before death, and are thus of grave significance. As they are not present in typhoid and other fevers of corresponding severity, their presence is sometimes an aid in differential diagnosis.[2]

Lead-poisoning is an occasional cause of optic neuro-retinitis leading to atrophy, of atrophy ensuing upon chronic

[1] Possibly a few of the cases in which similar eye conditions are seen without apparent cause may be the accompaniments of slight and unrecognized meningitis. (See Pseudo-glioma, p. 226.)

[2] Gowers: Medical Ophthalmoscopy, second edition, p. 255.

amblyopia, and of rapid, usually transient amblyopia. The two former are the most common; the atrophy, whether primary or consecutive to papillitis, is generally accompanied by very marked shrinking of retinal arteries, and great defect of sight or complete blindness; it is generally symmetrical, but one eye may precede the other. Other symptoms of lead-poisoning, usually chronic, but occasionally acute, are nearly always present. Care must be taken not to confuse albuminuric retinitis from kidney disease induced by lead with the changes here alluded to, which are due in some more direct manner to the influence of the metal.

The deposition of lead upon corneal ulcers has been referred to at p. 152.

Alcohol. Some observers still hold that alcohol, especially in the form of distilled spirits, may cause a particular form of symmetrical amblyopia, the so-called *amblyopia potatorum.* Optic neuritis and paralyses of various single oculomotor nerves are described by Thomsen as occurring in cases of alcoholic paralysis. The difficulty of arriving at the truth depends chiefly upon the fact that most drinkers are also smokers, and that tobacco, whether smoked or chewed, is allowed by all authorities to be one of the causes, or, as most now hold, the sole cause, of a similar disease. The question whether alcohol directly causes disease of the optic nerves will not be settled until observers are much more careful than they have hitherto been to record as typical cases of alcoholic amblyopia only those in which the patient does not use even the smallest quantity of tobacco in any shape.

Tobacco. Whatever may be the truth, and it is confessedly difficult to arrive at, as to the direct influence of alcohol, and of the various substance often combined with it, there is no doubt whatever that tobacco, whether smoked

or chewed, does act directly on the optic nerves, and in such a manner as to give rise to definite, and usually very characteristic symptoms. The amblyopia seldom comes on until tobacco has been used for many years. The quantity needed to cause symptoms is, *cæteris paribus*, a matter of idiosyncrasy, and very small doses may produce the disease in men who, in other respects also, are unable to tolerate large quantities of the drug. Predisposing causes exert a very important influence; among these are to be specially noted increasing age; nervous exhaustion from overwork, anxiety, or loss of sleep; chronic dyspepsia, whether from drinking or other causes; and probably sexual excesses and exposure to tropical heat or light. A large proportion of the patients drink to excess, and thus make themselves more susceptible to tobacco by injuring both the nervous system and the stomach. But some remarkable cases are seen in men who have for long been total abstainers, in others who have lately become abstainers without lessening their tobacco, and in yet others who are strictly moderate in alcohol, are in robust health, and in whom increasing age is the only recognizable predisposing cause. The strong tobaccos produce the disease far more readily than the weaker sorts, and chewing is more dangerous than smoking. Probably alcohol in very moderate doses counteracts rather than increases the injurious effect of tobacco upon the nervous system and optic nerves (Hutchinson).

The vapor of **bisulphide of carbon**, if inhaled in a concentrated form and for long periods, produces at first excitement, then general and severe loss of nerve power, with extreme mental and muscular debility and impotence. In some of the cases the sight fails chiefly in the centre of the field, central scotoma, with haze and pallor of the disks, chronic neuritis. The cases are met with either in India-

rubber works or oil-mills, in both of which the bisulphide is largely used.[1]

Quinine, taken in very large doses at short intervals, has in a few cases caused serious visual symptoms. Sight in both eyes may be totally lost for a time, but recovery more or less perfect takes place eventually, sometimes in a few days, sometimes not for months. There is a great contraction of the visual field even after perfect recovery of central vision; the disks are pale and the retinal arteries extremely diminished. The symptoms are therefore those of almost arrested supply of arterial blood to the retina.

Kidney disease. The common and well-known retino-neuritis associated with renal albuminuria, and of which several clinical types are found, has been already described. It need only be noted that the disease is most common with chronic granular kidneys and in the kidney disease of pregnancy, but that it is also seen in the chronic forms following acute nephritis and in lardaceous disease, and that children suffering from chronic renal disease seem as liable to it as adults. Retinitis with renal albuminuria is usually a sign that the kidney disease is far advanced, and the prospect of life very bad. According to Miley, hospital patients seldom live more than six months after the onset of the retinitis (*Trans. Ophth. Soc.*, viii. 132). C. S. Bull finds that the average duration of life is somewhat longer, according to returns from patients of all classes. There is no doubt that the prospect of life for patients who are able to live carefully is considerably better than for others. It seems likely that there is also a group of cases in which the retinal change precedes the signs of kidney disease, these signs appearing later; thickening of the coats of the smaller retinal arteries, giving them when seen by the ophthalmo-

[1] For full particulars, see Trans. Ophth. Soc., vol. v. 1885, pp. 149-175. Another case is reported by Gunn: Ibid., vi. 1886, 372.

scope an appearance of bright copper wire, is not infrequently seen associated with renal disease of the chronic granular form, as has been pointed out by Gunn;[1] examination of the urine often does not reveal the presence of renal disease, and it is probable that a sclerosis of the small arteries of the body generally may be fairly well advanced without the appearance of any signs of affection of the kidney. Detachment of the retina is an occasional result in extreme cases. The prognosis as regards vision is best in the cases depending on albuminuria of pregnancy. The retinal œdema and exudation are probably caused by the blood-state; but the disease of the small bloodvessels and the cardiac hypertrophy, no doubt add to and complicate the changes. Indeed, the different types of retinal disease which are met probably depend in great measure on the varying parts played by the three factors alluded to. The failure of sight caused by albuminuric retinitis has often led to the correct diagnosis of cases which had been treated for dyspepsia, headache, or "biliousness."

Diabetes sometimes causes cataract. In young or middle-aged patients the cataract usually forms quickly, and is of course soft. As it is always symmetrical, the rapid formation of double, complete cataract, at a comparatively early age, should always lead to the suspicion of diabetes. In old persons the progress of diabetic cataract is much slower, and often shows no peculiarities. The relation of the lenticular opacity to the diabetes has not been satisfactorily explained; the presence of sugar in the lens, the action of sugar or its derivatives dissolved in the aqueous and vitreous, the abstraction of water from the lens owing to the increased density of the blood, and, lastly, degenera-

[1] Gunn: Trans. Ophth. Soc., vol. xii. p. 124.

tion of the lens from the general cachexia attending the disease, have all been offered in explanation. It is important to know that diabetic cataract sometimes disappears entirely if the health improves, the lens completely clearing up.[1] In a few cases retinitis occurs; sometimes with great œdema and copious, probably capillary, hemorrhages into the retina and vitreous, in other cases with numerous white patches, but no œdema. Plastic iritis sometimes occurs in diabetes, both with and without previous operation; Schirmer draws attention to the importance of examining the urine for sugar in cases of intractable iritis. Central amblyopia from disease of the optic nerves has also been observed, even it is said in patients who were not smokers,[2] and according to Hirschberg affords a grave prognosis.

Leucocythæmia is often accompanied by retinal hemorrhages, less commonly by whitish spots bordered by blood, and consisting of white corpuscles; these spots may be thick enough to project forward. Occasionally there is general haziness of the retina. In severe cases the whole fundus is remarkably pale, whether there be other changes or not.[3] The changes are usually symmetrical.

Progressive pernicious anæmia is marked by a strong tendency to retinal hemorrhages; these are usually grouped chiefly near the disk, and are striated (Gowers). White patches are also common, and occasionally well-marked

[1] See cases recorded in Trans. Ophth. Soc., vol. v., 1885, p. 107.

[2] See Leber, in the Graefe-Saemisch Handbuch, and a paper by Dr. Edmunds and the author, Trans. Ophth. Soc., vol. iii, 1883. A doubtful case in a woman is recorded in the same paper; and another, also not completely satisfactory, by Samuel, in Hirschberg's Centralblatt, 1882, p. 202. Paper by Moore: New York Medical Journal, 1888.

[3] For a full account of the changes see Gowers: Medical Ophthalmoscopy. Dr. Sharkey has shown me a case with diffuse retinitis, very numerous punctiform hemorrhages, chiefly peripheral, and dilatation with extreme tortuosity of the veins.

neuritis occurs. The author has seen hemorrhages of different dates, and in one case, shown him by Dr. Sharkey, there had evidently been a large extravasation from the choroid at an earlier period. The disk and fundus participate in the general pallor. In *simple anæmia* optic neuritis or retinitis with hemorrhages is met with: the degree of swelling of the nerve is sometimes very great; it may result in atrophy with permanent impairment of vision. The retinitis sometimes has the appearance of typical renal retinitis; it may be one-sided.

Hemophilia. As yet, no cases have been recorded in which there were hemorrhages into the interior of the eye as a result of this disease. Disturbances of vision, however, have been reported after profuse hemorrhages elsewhere, which were probably due to optic atrophy. Priestley-Smith saw an interesting case of profuse hemorrhage into the orbit following an injury of that cavity in one of these subjects.

Scurvy. In this disease the eyes are so deeply sunken and are surrounded by such dark rings that they give an appearance almost characteristic of this disease. As in purpura, hemorrhages are not infrequent into the retina, and these become yellower as the disease progresses. As a result of the impoverished supply of nutriment to the retina hemeralopia and nyctalopia are occasional symptoms.

In the rare but interesting manifestations of the disease in infancy, œdema of the lids has been considered characteristic of the disease by some clinicians. Hemorrhages into the lids and orbit are also quite common, and are at times very striking. Holmes Spicer has reported three cases in which, as a result of profuse bleeding into the orbits, there were great swelling of the lids and protrusion of the globes.

Secondary Anæmia. Simple loss or diminution in the quality of the blood is very rarely followed by ocular changes, the additional predisposing factor of impoverished blood being apparently necessary to occasion lesions within the eye.

Heart disease is variously related to changes in the eyes and alterations of sight. Aortic incompetence often produces visible pulsation of the retinal arteries. This pulsation often differs from that seen in glaucoma in extending far beyond the disk, and in not being so marked as to cause complete emptying of the larger vessels during the diastole. In glaucoma the pulsation is confined to the disk. The difference is explained by the different mode of production in the two cases: in the one, incomplete closure of the aortic orifice lowers the pressure in the whole blood-column during the diastole, and allows a reflux of blood from the eye; in the other heightened intraocular tension, telling chiefly on the comparatively yielding tissues of the optic disk, increases the resistance to the entrance of arterial blood. Valvular disease of the heart is generally present in the cases of sudden lasting blindness of one eye, clinically diagnosed as embolism of the arteria centralis retinæ; but in some of these thrombosis of the artery or of its companion vein, or blocking of the internal carotid[1] and ophthalmic arteries, has been found *post mortem*. Brief temporary failure, or even loss of sight may occur in the subjects of valvular heart disease, and in some persons who are liable to recurring headache. See Megrim. Repeated attacks of this kind sometimes lead to permanent blindness of one eye, and atrophy of the disk comes on; possibly repeated temporary failures of retinal circulation at length give rise to thrombosis. In another group of cases sight

[1] Gowers: Medical Ophthalmoscopy, p. 26.

fails during successive pregnancies or lactations, recovering between times; some of these may be mere accommodative asthenopia; others may be due to renal retinitis. Others again are due to uræmic poisoning without ophthalmoscopic signs; in the last-named the failure affects both eyes, and usually develops suddenly. The seat of the affection is probably the cerebral cortex. It is probable that high arterial tension predisposes to intraocular hemorrhage in cases where the small vessels are unsound, and that the frequent association of retinal hemorrhage with cardiac disease is thus explained.

Tuberculosis is sometimes accompanied by the formation of tubercle in the choroid. These may occur in acute miliary tuberculosis, whether the meninges be involved or not; but owing to the difficulty of thorough ophthalmoscopic examination in such patients, and the frequently very small size of the choroidal growths, they are much more often seen after than before death. Chronic tubercular tumors of the brain may be accompanied by tubercles of slow growth and larger size in the choroid, and occasionally these attain such dimensions, and cause such active symptoms, as to simulate malignant tumors[1] (p. 320). It is also probable that certain cases of localized choroidal exudation, not accompanied by serious general symptoms or by inflammatory symptoms in the eye, may be of tubercular nature (p. 226, 4).

Barlow[2] has seen tubercles in the choroid *post mortem* in sixteen cases; in thirteen with and three without tubercular meningitis. Sometimes they took the form of extremely minute dots, "tubercular dust." In forty-four children

[1] For interesting cases of and remarks on choroidal tuberculosis in its various forms and relations, see communications by Mackenzie, Barlow, Coupland, and others in Trans. Opth. Soc., vol. iii. October, 1882, p. 119, *et. seq.*

[2] Barlow: Ibid., p. 132.

who died of tubercular disease, forty-two showing miliary tubercles in the meninges, Dr. Money[1] found tubercles in the choroid of one or both eyes in fourteen.

Rheumatism. In acute rheumatism Dr. Barlow informs me that he has more than once seen well-marked congestion of the eyes and photophobia; but neither iritis nor other inflammatory changes occur. The subjects of chronic rheumatism are, however, liable to relapsing inflammation of the eye, usually taking the form of iritis, but sometimes falling entirely on the scleral or episcleral tissues; while in others less common the changes are apparently confined to the conjunctiva—rheumatic conjunctivitis. But, however superficial the inflammation or congestion may be, there is no muco-purulent discharge. Some of these patients give a history of acute articular rheumatism as the starting-point of their chronic troubles, others of a prolonged subacute attack, lasting for many months, while in others again the articular symptoms have never been severe. In yet another series a liability to facial or muscular rheumatism, or to recurrent neuralgia from exposure to cold or damp, is the only "rheumatic" symptom of which a history is given; in some of these the neuralgia is probably gouty, but we have no exact knowledge of the nature of this chronic rheumatism of which complaint is so commonly made. It is to be remembered that the eye is now and then the first part to be attacked by an inflammation, which later events show to be clearly related to rheumatism or to gout.

Gonorrhœal rheumatism is not infrequently the starting-point of relapsing iritis and the other conditions named above, as well as of chronic relapsing rheumatism. Rheumatic iritis occurring for the first time with gonorrhœal rheumatism is, in my experience, more often symmetrical

[1] Money: Lancet, ii. 1883, 813.

than other forms of arthritic iritis, or than the later attacks of iritis in the same patient—a fact which at times makes the distinction between rheumatic and syphilitic iritis difficult.

This statement is based on records of 104 cases of iritis with well-marked rheumatic symptoms, and six with gonorrhœa but no rheumatism, in all of which syphilis was, so far as possible, excluded. (*a*) In thirty-four of this series the first attack of iritis came on during, or very soon after, gonorrhœal rheumatism; and in exactly one-half of these the iritis was double. In six others, making forty in all, there were iritis and gonorrhœa, but no rheumatism, "gonorrhœal iritis," and here the proportions were the same. (*b*) In the remaining seventy cases the first iritis had no relation to gonorrhœa; and in the subseries the attack was single in fifty-six and double in, at the most, thirteen, two or three being doubtful, or about one-fifth. No corresponding difference obtained in regard to relapses, the vast majority of the recurrent attacks in both subgroups (*a* and *b*) affecting only one eye at a time.

Gonorrhœal iritis. Some cases of gonorrhœal iritis have been described in which there is iritis due to gonorrhœa without arthritis being actually present. Probably in these cases the iritis is the first indication of gonorrhœal rheumatism. A variety of quiet conjunctivitis, not due to infection has also been described without pain, and hardly any discharge.

Rheumatic inflammation of the conjunctival or scleral type occurring in gonorrhœa must be carefully distinguished from purulent ophthalmia due to infection with gonorrhœal pus.

In some cases of acute inflammation of joints in infants suffering from purulent ophthalmia, the arthritis is believed to be gonorrhœal, but derived from the conjunctiva instead of the urethra.[1] In a case of this sort fluid

[1] Clement Lucas: Brit. Med. Journ., ii. 1885, pp. 57 and 699; Fenwick: Ibid., p. 830; Saswornitzky: abstracted in Knapp's Archives, xv. 1886, p. 232; Deutschmann: Arch. f. Ophth., xxxvi. 1, p. 109.

obtained from the knee-joint was found by Deutschmann to contain gonococci.

It is believed that rheumatism is the cause of some cases of non-suppurating orbital cellulitis, and of relapsing episcleritis. Rheumatism is also believed to cause some other of the ocular paralyses.

Gout. Gouty persons are not very infrequently the subjects of recurrent iritis indistinguishable from that which occurs in rheumatism. The pathology of rheumatism is so little understood that it it is not possible to distinguish it in some of its forms from gout; but that the subjects of true "chalk gout" are liable to relapsing iritis is undoubted. There is, on the whole, more tendency to insidious forms of iritis in gout than in rheumatism. It is also generally believed that the subjects of gout, or persons whose near relatives suffer from it, are particularly subject to glaucoma; acute glaucoma was, indeed, the "arthritic ophthalmia" of earlier authors. Hemorrhagic retinitis generally due to thrombosis of one or more of the retinal veins is also more common in gouty persons than in others; it may be single or double, and is to be distinguished from albuminuric retinitis. It has also been observed that the children or descendants of gouty persons, without being themselves subject to gout, are liable, in early adult life, to an insidious form of iridocyclitis (p. 171), which sometimes leads to serious consequences;[1] both eyes are likely to be attacked sooner or later. The cases in this group probably seem rarer than they are, from the impossibility in many instances of getting a full family history.

Several different clinical types may be recognized in the large group of maladies referred to in this section under the name of "iritis." Besides cases of pure iritis we meet with examples of cyclitis, in some cases with increase, in

[1] Hutchinson: Lancet, January, 1873.

others with decrease of tension; in other groups either the sclerotic or conjunctiva are chiefly affected, true "rheumatic ophthalmia" without iritis; a fourth group, in which the pain is disproportionately severe, may be spoken of as neuralgic, and these neuralgic cases are marked by sudden onset, short duration, and great frequency. In a large majority, however, the iris is the headquarters of the morbid action. All "arthritic" eye diseases tend strongly to relapse; they usually attack only one eye at a time, though both suffer sooner or later; and they are all much influenced by conditions of weather, being most common in spring and autumn.

The strumous condition is a fruitful source of superficial eye diseases, which are for the most part tedious and relapsing, are often accompanied by severe irritative symptoms, but, as a rule, do not lead to serious damage. The best types are: (1) the different varieties of ophthalmia tarsi; (2) all forms of phlyctenular ophthalmia; (3) many superficial relapsing ulcers of cornea in children and adolescents, though not distinctly phlyctenular in origin, are certainly strumous; (4) many of the less common but very serious varieties of cyclo-keratitis in adults occur in connection with lowered health, susceptibility to cold, and sluggish but irritable circulation, if not with decidedly scrofulous manifestations.

Leprosy may have its seat in almost any part of the eye, but it usually occurs first in the superficial parts, and leads to ectropion, with exposure of the cornea, and xerosis of the conjunctiva; or there may be a deposit of lepromata in the cornea leading to its perforation, and to panophthalmitis; iritis and cyclitis may also occur, and leprous invasion of the retina has also been seen.

Entozoa sometimes come to rest and develop in the eye or orbit. The most common intraocular parasite is the *cysticercus cellulosæ;* it is excessively rare in this country, but

more common on the Continent. The cysticercus may be found either beneath the retina, in the vitreous, or upon the iris, and may sometimes be recognized in each of these positions by its movements. The parasite has been successfully extracted from the vitreous; when situated on the iris its removal involves an iridectomy. Sometimes it develops under the conjunctiva, where I have seen it set up suppurative inflammation. The *echinococcus* hydatid with multiple cysts may develop to a large size in the orbit and cause much displacement of the eyeball.

B. Eye disease, or eye symptoms, indicative of local disease at a distance.

Megrim is well known to be sometimes accompanied, or even solely manifested, by temporary disorder of sight. This generally takes the form of a flickering cloud (*scintillating scotoma*) with serrated borders, which, beginning near the centre of the field, spreads eccentrically, so as to produce a large defect in the field, a sort of hemianopsia; the borders of the cloud may be brilliantly colored. It is referred to both eyes, and is visible when the lids are closed. The attack lasts only a short time, and perfect sight returns. In many patients this amblyopia is the precursor of a severe sick headache, but in others it constitutes the whole attack; it scarcely ever follows the headache. Less definite and characteristic symptoms (dimness, cloudiness, or muscæ), are complained of by some patients. (Compare p. 444.)

Neuralgia of the fifth nerve, especially of its first division, in a few cases precedes or accompanies failure of sight in the corresponding eye, with neuritis or atrophy of the disk. A liability to neuralgia of the face and head is not infrequently observed in persons who subsequently suffer from glaucoma. Intense neuralgic pain in the face or head sometimes causes dimness of sight of the same eye while the pain lasts. The old belief that injury to branches of

the fifth nerve can cause amaurosis is not borne out by modern experience,[1] injury to the optic nerve by fracture of the skull furnishing the true explanation of such cases.

Sympathetic ophthalmitis is the only known instance in which inflammation of the eyeball is caused by local disease of an independent part.

Diseases of the central nervous system may be shown in the eye either at the optic disk (papillitis and atrophy) or in the muscles (strabismus and diplopia).

The diseases which most often cause *papillitis* are intracranial tumors, syphilitic growths, and meningitis. Abscess of the brain and softening from embolism and thrombosis less commonly cause it, and cerebral hemorrhage scarcely ever.[2] Papillitis has been found in a few cases of acute and subacute myelitis;[3] it does not occur in spinal meningitis.

In a very large proportion (Gowers thinks at least four-fifths) of all the cases of *cerebral tumor* (including syphilitic growths) optic neuritis occurs at some period. The severity and duration of the neuritis vary much, and probably depend in many cases on the rate of progress, as well as on the character of the morbid growth. It not uncommonly sets in at no long interval before death, while in other cases it is very chronic. There is not much in the character or course of the papillitis to help us in the localization of intracranial tumor; and although a very high degree of papillitis, with signs of great obstruction to the retinal circulation, generally indicates cerebral tumor, there are many cases in which the presence of papillitis does not help us to decide the nature of the intracranial disease, whether tumor, meningitis, or syphilitic disease.

[1] References to many of the earlier cases supposed to prove this relation between the fifth and optic nerves are given by Brown-Séquard in Holmes' System of Surgery, third edition, vol. ii. p. 206.

[2] A case by Dr. Bristowe in Trans. Ophth. Soc., vol. vi. 1886, p. 363.

[3] Gowers: loc. cit., p. 161; Dreschfeld: Lancet, January 17, 1882; and Sharkey and Lawford. Trans. Ophth. Soc., vol. iv. p. 232.

Analyzing 96 cases of fatal cerebral tumor, Edmunds and Lawford found that optic neuritis was observed in 19 of 41 cases where the disease was at or toward the convexity (or 46 per cent.); while it was seen in 41 of 55 cases where the disease was chiefly at the base (or 75 per cent.). In 43 cases the tumor was either in the basal ganglia or the cerebellum, and in 37 of these (= 86 per cent.) optic neuritis occured (*Transactions of Ophthalmic Society*, vol. iv. 172, 1884).

Tumors also sometimes cause simple optic atrophy by pressing upon or invading some part of the optic fibres.

Intracranial syphilitic disease is a common cause of papillitis, the disease being either a gummatous growth in the brain, or a growth or thickening beginning in the dura mater, or basilar meningitis. The prognosis is much better than in cerebral tumors if vigorous treatment be adopted early; indeed, in all cases of papillitis where intracranial disease is diagnosed, and syphilis even remotely possible, mercury and iodide of potassium should be promptly given.

Meningitis often causes papillitis, but in this respect much depends on its position and duration. Meningitis limited to the convexity, whatever its cause, is seldom accompanied by ophthalmoscopic changes; on the other hand, basic meningitis very often causes neuritis.

Among sixteen cases of injury to the head ending in death Edmunds and Lawford never found optic neuritis without basic meningitis; while they found no neuritis when the damage was limited to the convexity (*Transactions of Ophthalmic Society*, October, 1886).

The neuritis in basic meningitis is probably proportionate to the duration and intensity of the intracranial mischief, being comparatively slight in acute and rapidly fatal cases, whether tubercular or not. In tubercular meningitis, papillitis is very common,[1] and its occurrence seems especi-

[1] Garlick found it in 23 of 26 fatal cases (Med.-Chir. Trans., vol. lxii.). Money (loc. cit.) discovered it in only 16 to 42 fatal cases. Slight papillitis is very easily overlooked in delirious or fretful children.

ally related to the presence of inflammatory changes about the chiasma (Gowers); and even the neuritis occurring in cases of cerebral tumor seems often to be caused by secondary meningitis set up by the growth.[1] In a form of meningitis in young children, named by Drs. Gee and Barlow "posterior basic," optic neuritis is infrequent, though the patients often live some little time. When patients recover from meningitis the neuritis may pass into atrophy and cause amaurosis; such cases are well known to ophthalmic surgeons; it is probable that some of them may be instances of recovery from tubercular meningitis. In rare cases papillitis occurs with severe head symptoms, ending in death, but without macroscopic changes in the brain or membranes. Microscopical changes in the brain substance, justifying the term cerebritis, have been found in one such case by Dr. Sutton, and in another by Dr. Stephen Mackenzie.[2] It must not be forgotten that optic neuritis may be caused by various altered conditions of the blood; and that it is occasionally seen without any evidence either of central nervous disease or of blood changes.

Hydrocephalus rarely causes papillitis, but often at a late stage causes atrophy of the optic nerves from the pressure of the distended third ventricle on the chiasma. Dr. Barlow informs me that he has several times seen a very gross form of choroiditis ending in immense patches of atrophy; I have recorded one such case and seen others.

The diseases most commonly causing *atrophy not preceded by papillitis* are the chronic progressive diseases of the spinal cord, especially locomotor ataxy. The atrophy in these cases is slowly progressive and double, though seldom beginning at the same time in both eyes; it almost always ends in blindness, although sometimes not until after many years. Similar atrophy sometimes occurs in the early stages

[1] Edmunds and Lawford: Trans. Ophth. Soc., iii. 1883, p. 138.
[2] Also a case by Dr. Silk, British Med. Journ., May 26, 1883.

of general paralysis of the insane, but chiefly in cases complicated by marked ataxic symptoms. It is also, but much more rarely, seen in lateral and in insular sclerosis. In the latter amblyopia with slight neuritic changes is occasionally seen, and sight may improve or almost recover after having been defective for some time. In cases of homonymous lateral hemianopia we find that sometimes the blind half of the field is separated from the seeing half by a straight line which seems to pass through the fixation point (Fig. 105); but more commonly this dividing line deviates toward the blind half in the central part of the field, thus leaving a small central area of perfect vision. Careful observations show that the dividing line probably never actually passes through the fixation point; the explanation of this is that fibres from the macular region pass through both optic tracts and both hemispheres, so that central vision is not destroyed by disease of either tract.

Motor disorders of the eyes. Some of the more common causes of ocular palsy have been already given. It may be mentioned here that basic meningitis often causes paralysis of one or more of the ocular nerves, with squinting (and double vision if the patient be conscious); and, further, that the palsy in such cases often varies, or appears to vary from day to day.

Locomotor ataxy and general paralysis of the insane are sometimes preceded by paralysis (usually, but not always, temporary) of one or more of the eye muscles, causing diplopia; and there may for years be nothing else to attract attention. The same diseases may also be ushered in by internal ocular paralysis. The most frequent variety is loss of the reflex action of the pupils to sensory stimulation of the skin and to light, while their associated action remains, "reflex iridoplegia;" when shaded and lighted they remain absolutely motionless, but they contract with convergence of the eyes, and dilate again when the eyes

cease to converge ("Argyll-Robertson symptom").[1] This phenomenon is often, though by no means always, associated with a contracted state of the pupils; hence, the term "spinal miosis" is often but incorrectly used. This reflex paralysis of the iris is one of the most valuable of the early signs of locomotor ataxy. We do not, however, yet know how often it may occur in healthy persons or without eventual spinal disease; it certainly has comparatively little significance in old persons. Recent observations show that, at least in general paralysis of the insane, loss of reflex dilatation to sensory stimulation of the skin is probably the earliest pupillary change.[2] The complementary symptom, loss of associated with retained reflex action of the pupils, has not been fully studied. Any of the other internal paralyses may also in certain cases occur as precursors of ataxy. Paralysis of one third nerve coming on with hemiplegia of the opposite side may, but does not necessarily, indicate disease of the crus cerebri on the side of the palsied third nerve.[3] Ophthalmoplegia externa has been already mentioned; it may here be added that cases occur in which this condition appears to be "functional," in which, at any rate, the symptoms come on quickly and pass off completely, recurring perhaps at a later period; of these cases I have seen several in young adults.

Double ophthalmoplegia externa is the extreme type of a large and important class of ocular palsies, to which much attention has been given recently, characterized by the paralysis of certain *movements* (usually associated movements of the two eyes), not of the *muscles* supplied by a certain nerve. There may be—*e. g.*, loss of power of both eyes to look upward (both superior recti), or loss of power to look to the right (R. external and L. internal rectus); and yet

[1] Argyll-Robertson: Edinburgh Med. Journ., 1869, p. 703.

[2] Bevan Lewis: Trans. Ophth. Soc., vol., iii. 1883.

[3] For exceptions see Robin: Troubles Oculaires dans les Maladies de l'Encéphale, 1880, p. 95.

in the latter case the L. internal rectus, if differently associated, as with the R. internal during convergence, may act perfectly well. Such associated paralyses are explained by lesions (usually sclerotic, occasionally tumor) affecting the centres for certain combined movements, which are more central anatomically and higher physiologically than the centres of origin of the nerve-trunks. Cases of paralysis of both third or both sixth nerves, and also of complete ophthalmoplegia, are sometimes due to symmetrical coarse disease (syphilitic gummata, for instance) of the affected nerve-trunks. The symptoms in all the cases referred to in this paragraph may be temporary or permanent, acute or chronic, and caused by various fine or coarse anatomical changes; and they are frequently associated with other and graver nervous symptoms. It is of great importance in cases of multiple and associated ocular paralysis to make out if we can whether the symptoms point to peripheral disease (disease of nerve-trunks), or to disease of the nuclei of origin of the nerves, or to lesion of the centres for certain movements.

Cases of *recurrent paralysis* of ocular nerves, most frequently of the third nerve, have been described, associated with periodic headache on the same side; from the few *post mortem* examinations that have been made, the symptoms appear to be due to small, innocent growths in the trunk of the affected nerve.[1]

Insular (disseminated) sclerosis is often accompanied by nystagmus, characterized by irregularity both of the amplitude and rapidity of the movements, and by pallor and atrophy of the optic nerves.

Hysterical eye symptoms. See pp. 277, 379.

C. Cases in which the eye shares in a local process affecting the neighboring parts.

[1] See Holmes Spicer and Ormerod : Trans. Ophth. Soc., vol. xvi.

In **herpes zoster** of the first division of the fifth nerve the eye participates. When only the supra-orbital or supra-trochlear branches are attacked the eyeball usually escapes, or is only superficially congested. But if the eruption occur on the parts supplied by the nasal branch—*i. e.*, if the spots extend down to the tip of the nose—there is usually inflammation of the proper tissues of the eyeball (ulceration or infiltration of cornea and iritis); for the sensitive nerves of the cornea, iris, and choroid are derived, through the long root of the ophthalmic ganglion, from the nasal branch. Occasionally the eye suffers, however, when the nasal branch escapes. The pain and swelling of the herpetic region are often so great that the attack gets the name of "erysipelas." In rare cases atrophy of the optic nerve and paralysis of the third and other neighboring nerves occur with the herpes.[1]

In **paralysis of the first division of the fifth** the cornea and conjunctiva are anæsthetic; the cornea may be touched or rubbed without the patient feeling at all. In many cases ulceration of the cornea, usually uncontrollable and destructive in character, takes place. This is probably due to anæsthesia of the cornea; the loss of sensation (1) allows injuries and irritations to occur unperceived, and (2) by removing the reflex effect of the sensory nerves on the calibre of the bloodvessels, permits inflammation to go uncontrolled.

In **paralysis of the facial nerve** the eyelids cannot be shut, and the cornea remains more or less exposed. When a strong effort is made to close the lids the eyeball rolls upward beneath the upper lid. Epiphora is a common result of facial palsy. Severe ulceration of the cornea may result from the exposure.

Paralysis of the cervical sympathetic causes some narrowing of the palpebral fissure from slight drooping of the

[1] A useful paper on facial herpes with many references by Mr. Jessop, is published in vol. vi. of the Ophthalmological Society's Transactions, 1886.

upper lid, apparent recession of the eye into the orbit, and more or less miosis from paralysis of the dilator of the pupil (p. 377). No changes are observed in the calibre of the bloodvessels of the eye, or in the secretion of tears. The pupil is said to be less contracted after division of the sympathetic trunk than when the trunk of the fifth (and with it the oculo-sympathetic fibres) is cut, and knowledge of this may be now and then useful in diagnosis.

In **exophthalmic goitre** (Graves' disease, Basedow's disease) the most prominent symptoms are protrusion of the eye, excited action of the heart, enlargement of the thyroid, and certain nervous phenomena; the protrusion is almost invariably bilateral, though not infrequently greater on the right side. The upper lids do not follow the eyeball in looking down (v. Graefe's sign); infrequency of involuntary winking (Stellwag's sign) and abnormal width of the palpebral aperture are also found.

In severe cases the proptosis may be so great as to prevent full closure of the lids, and in these dangerous ulceration of the cornea is to be feared. In such cases it is beneficial to shorten the palpebral fissure by uniting the borders of the lids at the outer canthus, or even to unite the lids in their whole length (p. 387). No changes are present in the fundus, except occasional dilatation of arteries and spontaneous arterial pulsation. The seat of the lesion causing this peculiar malady is not yet known; it was formerly supposed to be due either to some morbid condition of the sympathetic, or to disease of the heart; there is more to support the view that it is due to a primary localized lesion of the medulla oblongata. More recent observations have tended to show that all the symptoms may be caused by excessive formation of thyroid secretion and by its absorption by the blood.[1]

[1] See discussion, Carlisle meeting of British Medical Association, British Med. Journ., 1896, ii. p. 893.

Erysipelas of the face sometimes invades the deep tissues of the orbit, and causes blindness by affecting the optic nerve and retina; on recovery the eye is found to be blind, and the ophthalmoscope shows either simple atrophy of the disk, or signs of past retinitis also. Other forms of orbital cellulitis may lead to the same result.

Disease of the nose and adjacent sinuses is in certain cases a most important cause of ocular disease. Phlyctenular ophthalmia, particularly when rebellious to treatment, will often be found to accompany a chronic rhinitis. The treatment of the nasal mucous membrane, conjoined with the local and general measures usually recommended, leads to the most prompt and complete recovery.

In many cases of lachrymal obstruction an examination of the nose will show that the duct has been closed at the lower extremity, either by pressure of hypertrophied or distorted turbinals, the tension of cicatricial bands, or by chronic inflammation in the adjoining membrane. The obstruction is most perfectly and readily relieved by direct treatment of the nasal condition.

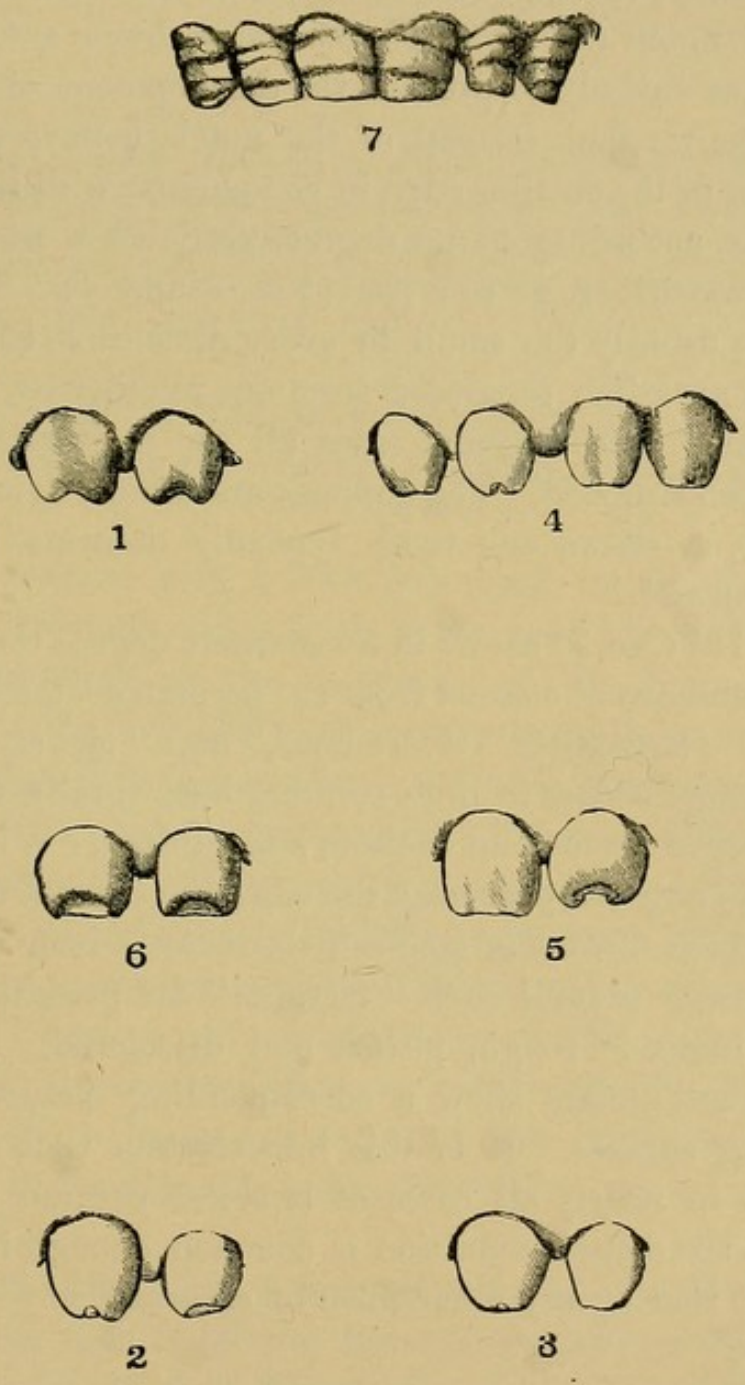
Not rarely, orbital cellulitis is excited by disease of one or more of the cavities surrounding it. At times the inflammatory process is so great that phlegmon of the orbit and extreme proptosis of the eyeball are induced. At other times, however, especially in cases of ethmoiditis, the symptoms are much milder, the most marked being the swelling at the inner canthus and the outward displacement of the globe.

Disorders of the teeth, though rarely, may also induce changes, structural as well as functional. Among the latter may be mentioned restriction in the range of the accommodation and amblyopia, while metastatic choroiditis and iritis have followed dental abscesses.

NOTE ON THE TEETH IN INHERITED SYPHILIS, WITH

DESCRIPTION OF FIG. 181. None of the *first set* of teeth are characteristically altered, though the incisors frequently decay early.

FIG. 181.



In the *permanent set* only two teeth, the central upper incisors, are to be relied upon; but the other incisors, both upper and lower and the first molars, are often deformed

from the same cause. The characteristic change in the central upper incisors appears to depend upon defective formation of the central lobe of the tooth (Fig. 181, 2, 5, and 6). Soon after the eruption of the tooth this lobe wears away, leaving at the centre of the cutting edge a vertical notch (No. 1). If the cause have acted so intensely as entirely to prevent the development of the central lobe, we find, instead of the notch, a narrowing and thinning of the cutting edge in comparison with the crown, and this, according to its degree, produces a resemblance to a screw-driver, or to a peg (Nos. 3 and 4). The teeth are also usually too small in every dimension, so that the incisors are often separated from one another by considerable spaces. In extreme cases all the incisors are peggy and much dwarfed. The changes are usually symmetrical, but No. 5 shows one tooth typically deformed and the other normal.

Fig. 181 (No. 7) shows in an extreme degree the changes due to absence of enamel from the permanent teeth ("mercurial," "stomatitic," "strumous," and "rickety" teeth). The change occurs in lines running horizontally across the whole set of permanent incisors and canines. When slight it affects only the part near the edge, the enamel beginning as a sudden terrace or step a little distance from the edge; in bad cases several such "terraces" are present, and the whole tooth is rough, pitted, and discolored. The first permanent molars show a corresponding change on the grinding surface. It is this imperfection that is found present in nearly all cases of lamellar cataract (p. 193), though the dental condition is common enough in persons without that or any other form of cataract.

[SUPPLEMENT.

THE PRACTICAL EXAMINATION OF RAILWAY EMPLOYÉS AS TO COLOR-BLINDNESS, ACUTENESS OF VISION, AND HEARING, INCLUDING THE SYSTEM ADOPTED IN 1881 BY THE PENNSYLVANIA RAILROAD, AND STILL IN USE.

By William Thomson, M. D.,

EMERITUS PROFESSOR OF OPHTHALMOLOGY IN THE JEFFERSON MEDICAL COLLEGE, PHILADELPHIA.

In accordance with a wish expressed by the President in 1879, that I should suggest some practical method for the examination of the employés of the Pennsylvania Railroad as to their ability to see the colored signals by day and night used in the service, I devoted much time to the subject, in an effort to overcome the following difficulties:

1. To ascertain whether each man possesses *sight* enough to see *form* at the average distance, and *range of vision* to enable him to see near objects well enough to read written or printed orders and instructions. 2. To learn if each man has color-sense sufficient to judge promptly and govern his actions by day or night, by the colors in use for signals. 3. To determine the ability of each man to hear distinctly.

The difficulties to be overcome were found in the magnitude of the task, involving the examination of thirty-five thousand men then in the service, with the necessity of extending it to all who might be hereafter employed, distributed over thousands of miles of road, and in the

absence of ophthalmic experts in sufficient number, possessing enough special training to fit them to decide with precision the points in issue.

It soon became apparent that some system would be needed that could be put in force by each Division Superintendent, acting through intelligent employés, under the general supervision of one or more ophthalmic surgeons of recognized skill, to whom all information collected could be transmitted, and who would be able to decide all doubtful cases, and thus protect the road from any danger arising from incapable employés, and save good and faithful men from the evil of being discharged from the company's service, or prevented from being employed on other roads on insufficient grounds.

It was believed that the facts could be collected by non-professional persons, and could be so clearly presented to the Division Superintendent and to the ophthalmic expert as to enable a perfectly correct decision to be made in every case; and that men fit for service would be recognized, while those deficient in sight, color-sense, or hearing, could be referred to the expert if they so desired, or transferred to places in the service where their defects, if not remediable by treatment, could do no harm either to the road or to the public.

Such a system was submitted to the General Manager of the Pennsylvania Railroad some months later, and was perfected by the labors of a special committee of the Society of Transportation Officers in conjunction with the writer. The entire method was, furthermore, then submitted to a practical experimental test extending over nearly two thousand men, employed as conductors, engineers, firemen, and brakemen, and the results have satisfied the committee and myself that our object has been fully attained, and that the system proposed may now be put in force with confidence in its practical utility. As an evidence of this,

I may cite two complete detailed reports, including 1383 men in all. The blanks upon which the original entries were made have all been submitted to me, and they satisfy me that the results in the summary of each of these excellent reports may be confidently accepted, and thus we have become acquainted with the fact that there were in the service of the Pennsylvania Railroad, of the 1383 men examined, 246 men deficient in the full acuteness of vision, 55 absolutely color-blind, and 21 defective in hearing.

In one of the reports, an examination not included in the instructions from the committee was made with colored flags and colored lights by night, and 13 men failed to be able to recognize them from a total of 24, who were color-blind to the test used for its detection; but I have little doubt whatever that the entire number of color-blind, viz., 55, would also fail under a carefully-devised system of tests by the usual railroad signals.

The entire number reported as *defective* in color-sense, $4\frac{2}{10}$ per cent., is up to the average, as reported by the best authorities in its percentage; but those absolutely color-blind, and hence unable to distinguish between a soiled white or gray and green, or a green and red flag, are fully 4 per cent.; and this proves that the instrument employed in this part of the examination has met our expectations fully.

As this was the point about which I had most doubt, a word or two of explanation may be proper, more especially as many great authorities declare that no examination for color-blindness should be accepted unless made by professional specialists.

The examination for color-blindness now generally accepted and proposed by Prof. Holmgren consists in testing the power of a person to match various colors which are most conveniently used in the form of colored yarns. Usually about 150 tints are employed, in a con-

fused mixture, and three test colors, viz., *light green, rose* or *purple*, and *red*, are placed in the foregoing order before the person examined, who is directed to select similar colors from the mass. The examiner sits then in judgment, and decides whether the color-sense is perfect from the selections made, or from those *not* made, or from them both, and from the prompt or hesitating manner of the examined. It has been our effort to render this more simple, and to so arrange the colors that they may be identified by some number, so that an expert, although absent from the scene, would know by these numbers the exact tints selected, and thus be fully competent to declare from them the color perception of any person whose record had been properly made. From theory based upon scientific knowledge, and from much experience, I was able to arrange an instrument that would have the real colors and those usually confounded with them, "confusion colors," placed in such relations to each other, and so designated by numbers, as to make an examination for color-blindness possible by a non-professional person, who could conduct the testing, record it properly, and transmit it to an expert capable of deciding upon the written results. Hence there is no departure from the system of matching tints already established, the only novelty being in reducing the number of colors to those similar to the test colors, and to those usually chosen by color-blind persons, and so identifying them as to enable an absent expert or superintendent to know precisely what colors had been selected to match the test colors.

The theory of the instrument (consisting of a stick with the yarns attached, see Plate), is that color-blindness is most promptly detected by using the *light green test-skein*, and asking that it be matched in color from the yarns on the stick, which are arranged to be alternately green and confusion colors, and are numbered from one to twenty,

PLATE IV.



the person being directed to select ten tints, and the examiner being required to note the numbers of the tints chosen. It will be seen that the odd numbers are the green, and the even ones the confusion colors, and, that if a person has a good color-sense, his record will exhibit none but odd numbers; while, if he is color-blind, the mingling of even numbers betrays his defect at a glance to the supervising expert or superintendent.

There are forty tints on the stick, and the first twenty are given to the detection of color-blindness, using the *green-test*, and if the color-sense is deficient, it will surely be revealed.

To distinguish, however, between green-blindness and red-blindness, the *rose-test* is used, and those color-blind will select indifferently, either the blues intermingled with the rose, between figures 20 and 30, or perhaps the blue-green or grays from 1 to 20, and thus reveal their defect, and establish either green- or red-blindness.

Finally, the *red-test* corroborates these results, and satisfies the most sceptical of color-defect, when the "confusion tints" or even numbers between 30 and 40 are selected.

On a suitable blank these figures are placed in the order of examination, and a glance of the eye reveals the color-sense of the person examined; since, if anything but odd numbers are chosen, there is a defect; or if, with test one, anything beyond 20 is chosen; or if, with test two, anything but odd numbers between 20 and 30; or, with test three, anything but odd numbers between 30 and 40. The color-skeins can readily be changed in the instrument, if it should be found desirable.

It is theoretically and practically a fact that the tints as arranged on the instrument look quite the same in color to color-blind persons, and that those having a perfect color-sense can thus form an idea of this infirmity. If, then, green and gray are indistinguishable, and green and red,

when of the same depth of color, seem to be entirely the same to the color-blind, it needs no opinion from a scientific expert to convince the manager of a railroad that it would be most dangerous to place the lives of people under the guidance of an engineer who could not distinguish, if green-blind, between a soiled white and a green flag, or between a green and red flag, or other signal of these colors.

It is a fact that some of the color-blind promptly give the proper names to the flags, and answer correctly, when asked what they would do in presence of such signals; but it must be remembered that they may see perfectly, and have always had some perception of these colors, and do give them their conventional names, perhaps, but that they are unable to distinguish them at once and infallibly, and that it will only require a further extension of our method of testing to demonstrate the inability of persons color-blind to our examination to recognize the signals, by day or night, which are now depended upon to prevent accidents of the gravest character. This must be done by demanding that the signals be matched, and not named, and is incorporated in the instructions herewith submitted, so that the tints which color-blind men select with the railroad signals may hereafter be known and recorded.

My conclusions from a study of the subject in connection with the railway service are:

1. That there are many employés who have defective sight, caused either by optical defects, which are, perhaps, congenital, and which might be corrected with proper glasses, or due to the results of injuries or diseases of the eyes, remediable or not by medical or surgical treatment.

2. That one man in twenty-five will be found color-blind to a degree to render him unfit for service where prompt recognition of signals is needed, inasmuch as color-blindness for red and green renders signals of these colors indis-

tinguishable. It is a fact in physiological optics, however, that yellow and blue are seen by those color-blind for red and green, and that yellow-violet blindness is so rare that it might lead to the use of these yellow and blue colors, in preference to red and green, wherever possible.

3. That color-blindness, although mainly congenital and incurable, is sometimes caused by disease or injury, and that precautions might be needed to have either periodical examinations or to insist upon it in cases where men have suffered from severe illness or injury, or when they have been addicted to the abuse of tobacco or alcohol.

4. That the method, when adopted, will enable the authorities to know exactly how many of their employés are "satisfactory in every particular" as to sight and hearing; and that the examination will have the further value of making the division superintendents acquainted with the general aptitude of the men in their divisions as to general intelligence.

5. That the entire examinations can be made at the rate of at least six men an hour; while that for color-sense alone can be done in a very few minutes for each man by an intelligent employé.

6. That to secure the confidence of the employés and of competent scientific critics, as well as of the public generally, it is advisable to have some official professional specialist to whom all doubtful questions could be referred, and who should be held responsible for the accuracy of the instruments, test-cards, etc., to be put in use, and who should have general supervision of the entire subject of sight, color-sense, and hearing.

7. That from the impossibility of subjecting the immense number of employés on our large railways to the inspection of the few surgical experts available, and to secure the examination of those hereafter to be employed, some system of testing by the railway Superintendents has become a

necessity, and it is believed that the one prepared will answer the purpose.

By request, these views were communicated to the proper officials of the Pennsylvania Railroad Company, and on July 1, 1881, I received a communication from the general manager, from which I make the following extract:

"DEAR SIR: I beg leave to inform you that the apparatus invented by you, and the rules and regulations entitled 'Instructions for examinations as to vision, color-sense, and hearing,' prepared by a committee of transportation officers of the Pennsylvania Railroad and yourself, for the use of our officers in examining employés for defects of sight and hearing, were laid before the Board of Directors, who approved and adopted them, and authorized me to put them into effect, subject to such changes from time to time as experience may prove to be necessary for the proper working of the system.

"In putting these rules into effect, I take pleasure in designating you as the expert to whom, under the rules, such cases shall be referred as may require the judgment of an expert."

PENNSYLVANIA RAILROAD COMPANY'S INSTRUCTIONS FOR EXAMINATION OF EMPLOYÉS AS TO VISION, COLOR-BLINDNESS, AND HEARING.

Instructions for examination as to vision, color-blindness, and hearing. The examination will be made as to vision, color-sense, and hearing, and the following apparatus will be used:

1. A card or disk of large letters for testing distant sight. 2. A book or card of print for testing sight at a short distance. 3. An adjustable frame for supporting the print to be read, with a graduated rod attached for measuring the distance from the eye while reading. 4. A spec-

tacle frame for obstructing the vision of either eye while testing the other. 5. An assortment of colored yarns for testing the sense of color. 6. A watch with a loud tick for testing the hearing. 7. A book or set of blanks for recording the observations. 8. A copy of an approved work on "color-blindness."

Acuteness of vision. For distant vision, place the test-disk or card in a good light twenty feet distant, and ascertain for each eye separately the smallest letters that can be read distinctly, and record the same by the number of that series on the card.

Range of vision. For near vision, ascertain the least number of inches at which type D = 0.5 or 1½, can be read with each eye, and record the result.

Field of vision. Let the examiner stand in front of the examined, at a distance of three feet, and directing the examined to fix his eyes on the right eye of the examiner, and keep them so fixed, let the examiner extend his arm laterally, and opening and shutting his hands, let him by questions satisfy himself that his hands are seen by the examined without changing the direction of the eyes; recording the result as good or defective, as the case may be.

Color-sense. Three test-skeins—A, light green; B, rose; C, red—will be used with the colored yarns attached to the stick; of the latter there are forty tints, numbered from 1 to 40, and arranged in three sets—*a*, *b*, and *c*—of which the odd numbers correspond to the colors of the test-skeins, while the even numbers are different or "confusion colors."

The first set is to test for color-blindness; the second to determine whether it be red- or green-blindness, and the third to confirm the opinion formed from the first or second test.

Place the test-skein A at a distance of not less than three feet, and without naming the color, direct the person exam-

ined to name the color, and to select from the first twenty tints, or set (*a*), of the yarns on the stick, ten tints of the same color as skein A, stating that they do not match, but are different shades of the same color. Record the number of the tints so selected. Do the same with skeins B and C, using for B the tints from 21 to 30, and for C the tints from 31 to 40. If the odd numbers are selected readily, the examination may be gone over very quickly.

When color-blindness is detected, any one of the even numbers or "confusion colors" may be used as a test-skein, and the man may be directed to select similar tints, when he will most probably choose odd numbers, which should be recorded, stating the number on the stick of the "confusion color" used for a test, and then giving the numbers chosen to match it.

Then a soiled *white* flag should be shown, and the man be directed to select tints to match it, which should be recorded; next a *green*, and finally a *red* flag.

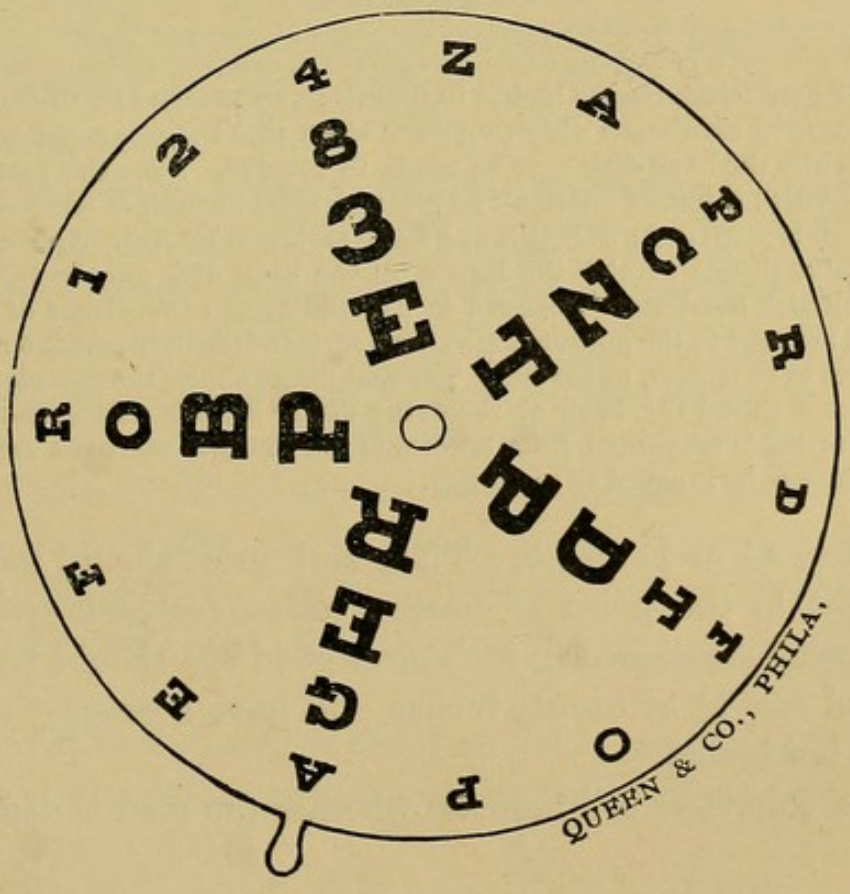
All of the particulars are to be recorded as the examination proceeds, not leaving it to memory. Use the numbers in recording. The letters indicating the set need not be used. Note whether the selection is prompt or hesitating by a distinct mark after the proper word on the blank form. When deficient color-sense is discovered, and variations in the mode of testing are made by the examiner or examined, they should be noted under remarks, or on a separate sheet to be referred to, if the blank has not room enough.

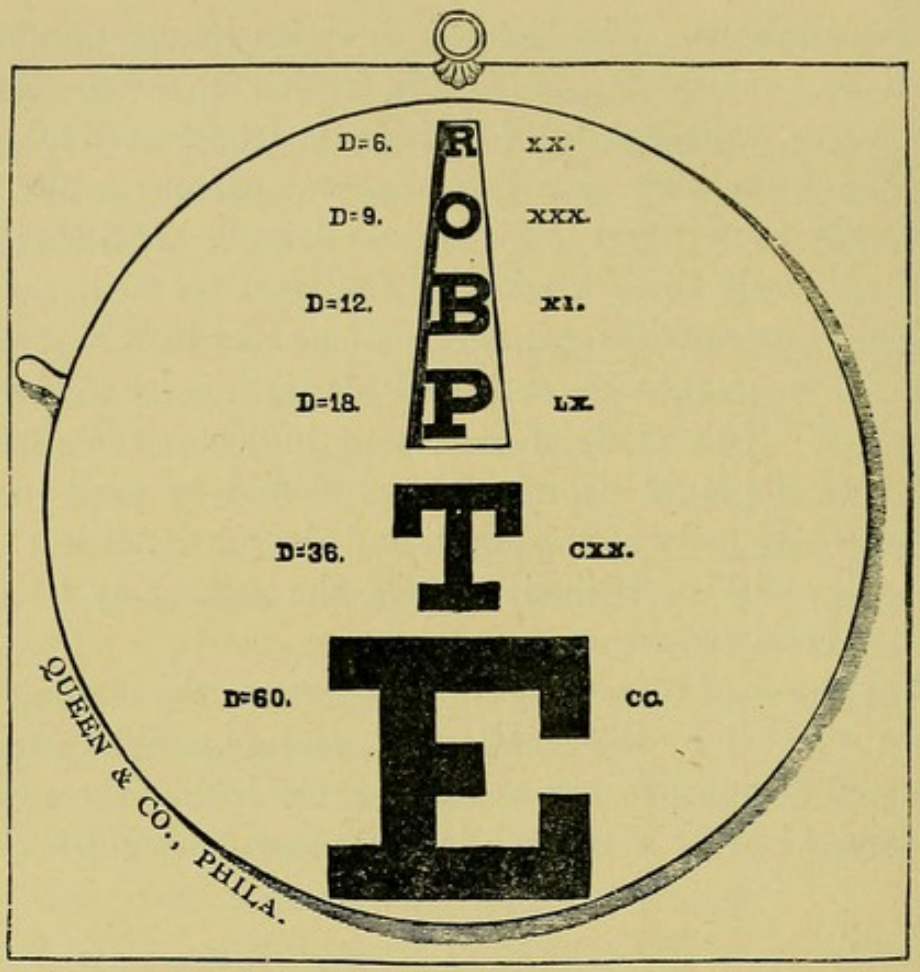
Hearing. Note the number of feet or inches distant from each ear at which a watch, having a tick loud enough to be heard at five feet, is heard distinctly, using a watch without a tick, or a stop-watch, to detect any supposed deception; and the number of feet at which ordinary conversation is heard, and the numeral figures can be repeated when spoken.

Explanations. The test-disk contains letters, numbered from 20 (xx), or D = 6, to 200 (cc), or D = 60. Those measuring three-eighths of an inch, and numbered 20 (xx) or D = 6, are such as a good eye of ordinary power sees distinctly twenty feet or six metres distant. If a man sees distinctly only those marked C (or 100), his acuteness of vision, V., is equal to $\frac{20}{100}$, or $\frac{1}{5}$. If he sees to XX (or 20), then V. is equal to $\frac{20}{20}$, or 1, and his sight is up to the full standard. This mode of statement indicates the relative value of the sight examined, and should be used in the records. If one eye is $\frac{20}{20}$ or 1, and the other not less than $\frac{20}{50}$ or $\frac{1}{2\frac{1}{2}}$, with or without glasses, the sight may be considered satisfactory.

The power of discerning small objects at the reading distance is tested by the small print, and good sight may be assumed if one eye can see at twenty inches the matter marked $1\frac{1}{2}$ or D = 0.5, while the other distinguishes not

FIG. 182.





Dr. Thomson's revolving disk of test-types consists of two superimposed disks of cardboard, twelve inches in diameter, so fastened by their centres to a square of cardboard which supports them that the front disk remains fixed, while the back disk may be made to revolve. Near the bottom of the front disk is one of Snellen's test-letters, large enough to be recognized at 60 meters = 200 feet; over this one for 36 meters = 120 feet. Above this is an opening through which the letters on the back disk may be seen. On the back disk test-letters arranged in five radiating rows, either of which may be brought to the aperture, making a series of test-types from 6 meters, or 20 feet to 60 meters, or 200 feet. The first figure shows the complete test, the second shows the back or revolving disk. By this arrangement, the person tested is prevented from becoming too familiar with the sequence of the letters he is asked to recognize.

less than $4\frac{1}{2}$ or D = 1.5. The small print should then be brought to the point of nearest vision for each eye, and that point mentioned in inches. A good eye should be able to read No. $1\frac{1}{2}$ at twenty inches, and have a *range of vision* up to ten inches.

The color-test will indicate whether the man is deficient

in color-sense. The colors are arranged in three sets, one of 20 and two of 10 each—the odd numbers are the colors similar to the test-skeins, and the even numbers are the "confusion colors," or those which the color-blind will be likely to select to match the sample skeins or colors shown him. The first 20 (*a*) numbered from 1 to 20, have green tints for the odd numbers or test-colors. In the second (*b*), 21 to 30, the test-colors are rose or purple, a combination of red and blue; and in the third (*c*), 31 to 40, they are red. Ordinarily the test will be with each set separately, but the whole 40 may be employed on any test-skein. Anything but *green* matched with *green* indicates a defect in the color-sense, for which use set (*a*).

The test with the second set indicates whether red or green blindness exists. The odd numbers from 21 to 30 are purple. If either of these is matched with test-skein B, nothing is indicated, as they must appear alike to a color-blind person; but if blue is chosen, red-blindness is indicated, and if green, then green-blindness is established.

The third set (*c*) is scarcely needed, but may be used in confirmation of, or in connection with, the last, as to red or green defect.

When the numbers of the tints selected are recorded in the proper blank, color-blindness will be indicated in those instances where even numbers appear, and suspicions will arise where numbers beyond 20 are used with test-skein A., and under 21 or beyond 30 with B, and below 31 with C.

Further tests should be made of those found to be color-blind with the usual signal flags, requesting them to name each color, shown singly, and to match the colors of them from the tints on the stick, and with colored lamps; and finally to state what they understand them to mean as signals.

It will be well not to dwell on the examination of a man found to be defective in color-sense or in vision, but to pass

over each examination with the same general care, and afterward send for those giving indications of defects, to come in singly for fuller examination. The examination should be private as far as practicable, especially excluding persons who are to be subsequently examined.

Inability to name color accurately, or to distinguish nicely as to difference in tint, is not to be taken as an evidence of color-blindness.

In testing as to hearing, if the watch used can be heard at five feet distant, and the person examined hears it only at one foot, his hearing would be 1–5, and may be so recorded in fractions. Conversation in an ordinary tone should be heard at ten feet.

It should be understood that all employés examined failing to come up to the requirements of the above standard shall be accorded the benefit of a professional examination. When acuteness of vision is below the standard adopted, it may be possible to restore full vision by proper glasses, when it is due to optical defects known as near-sight, far-sight, or astigmatism, or by other medical or surgical treatment, and useful men may then be retained in the company's service.

In order to show how the Pennsylvania Railroad Company keeps its records of these examinations we submit the following fac-simile of an actual blank used in detecting a case of color-blindness:

WEST JERSEY RAILROAD COMPANY.

CAMDEN, January 19, 1883.

Examination of sight and hearing of James A. Morris, aged twenty-two, employed as locomotive fireman, applicant for

.....

ACUTENESS OF VISION.	RANGE OF VISION.		
The number of the Series seen at twenty feet distant:	Least number of inches at which type D—0.5 in test-type pamphlet can be read.	Right eye, 4½ inches.	Left eye, 4½ inches.
Right eye, 20–30 Left eye, 20–20	FIELD OF VISION.		
	Good or defective . . .	Good.	

Color-sense.

Test-skein submitted.	Name given.	Numbers selected to match.
A—Green	Green	3, 26, 24, 7, 11, 22, 15, 5, 1, 17, 28, 9, 19, 30, 13
B—Rose	Red	37, 33, 29, 12, 39, 31, 21, 35, 25, 27, 23
C—Red	Red	37, 33, 31, 35, 23

Second Color-test.			Third Color-test.		
Number shown.	Name given.	Numbers selected.	Flag shown.	Name and use given.	Numbers selected.
24	Green.	26, 22	Soiled white.	Safety, white.	2, 4, 6
39	Yellow red.	Could find no match.	Soiled green.	Caution, green.	36, 38
30	Blue.	26	Soiled red.	Danger, red.	37, 33, 31

Selection Prompt or Hesitating:

Prompt.

Hearing.

Right Ear.		Left Ear.	
Watch.	Conversation.	Watch.	Conversation.
8 feet.	20 feet.	8 feet.	20 feet.

Remarks.

Escaping steam prevented watch-test.

J. J. BURLEIGH, *Examiner.*

Acuteness, right eye defective. Range, good. Field, good. Color-sense, defective. Hearing, see Remarks.

JOS. CRAWFORD, *Superintendent.*

NOTE.—Those approved, marked "Appd."
Those not approved, marked "Not Appd."

The color-blind and those found defective in sight and hearing were soon removed from positions of danger. The entire system has been continued on the Pennsylvania Railroad since 1881, giving full satisfaction, and is now used as a barrier before every new applicant, to protect the road from the admission of dangerous men. It has been adopted by the Philadelphia and Reading Railroad Company and by others, as is shown by the replies received in response to a circular sent to a hundred of the most important railroad corporations of this country, controlling 129,970 miles, in 1894, asking if examinations were made as to color-blindness. Thus it was found in 1894 that

Twenty-four using Dr. Thomson's test controlled 38,786 miles.
Eleven using other methods controlled . . . . 15,679 "
Thirty-one making no test controlled . . . . 29,428 "
Thirty-four making no reply controlled . . . 46,077 "

Sixteen other roads having control of 12,947 miles have also adopted my color-stick, thus making a grand total of

51,733 miles protected by this test out of 142,917 covered by the investigation. The total number of roads included is 116; of these 40 use my color-stick; 11 use other color-tests, mainly Holmgren's; 31 use none; 34 have made no response. The entire system has also been in use on the Midland and on the London and Southwestern in England.

The example of the Pennsylvania Railroad has accomplished much good, but there is yet much to be done to bring all the roads in the country under the protection of some efficient method of testing, to secure both the roads and the public against loss of life and property from these well-known defects of their employés. The total mileage of the country, 1894, was 175,233, and there were about 1,000,000 employés.

As the result of much experience, and after a study of the entire subject, I suggested in 1894 some improvements that would enable a new test to be used in connection with the color-stick or as a substitute for it. The color-skeins of this NEW WOOL TEST have been most carefully selected, and a standard set will be kept, so that renewals may be made of the entire set or of those skeins that may become faded, soiled, or lost. The new set consists of a large green and a large rose test-skein, and forty small skeins, each marked with a bangle having a concealed number, extending from 1 to 40, placed in a double box, so arranged as to keep the two series apart and to permit each to be exposed upon a table in a confused mass. The stick is dispensed with, as giving too fixed an arrangement to the skeins and not enough *confusion*, although the skeins can be readily removed from their hooks and changed in position for this purpose, and should be so used.

The large green skein being placed near by, the small skeins, from 1 to 20, are exposed in good daylight, and the employé under examination is directed to select ten shades of the same color of the test-skein. One with normal vision

will choose promptly and with ease the ten greens with odd numbers on the bangles. A color-blind person will hesitate, and his selections will contain some even numbers, and the confusion colors will be shades of brown, etc., containing some red, or shades of gray, and will indicate the color-defect. These figures are to be recorded on a blank, and the twenty skeins are to be removed. The large rose-skein is then used and the examination repeated in like manner with skeins numbered from 21 to 40, and the result recorded. The confusion skeins, which have even numbers, are blue, green, and gray. From the selections made by the man found color-defective by the green test, we are able to decide the character of his color-blindness. Those selecting blues are red-blind; those taking greens and grays are green-blind, according to the nomenclature of Holmgren. There are ten roses and ten confusion colors in the second series.

The red test-skein of the stick, with its confusion-colors, is omitted entirely, and the test is made to conform more strictly with Holmgren's method, while the examiner is also provided with forty questions of decisive clearness. Greater scientific accuracy is obtained by this method, and with the careful selection of these confusion colors I now regard this system as an improvement upon the stick, and as a safer and more simple method to be used by a non-professional examiner. The blank will also give to the division superintendent or to any supervising surgical expert a more simple report of the examination. The yarns are to be kept from the light in the double box, one side of which is colored green and the other rose, to aid the examiner in keeping the series separate and to save time. The test will also be a valuable addition to those to be used by surgical experts and ophthalmic surgeons.

When used in addition to the stick the second and third color-tests may be omitted.

Directions for the Use of this Test.

1. Examine only *one* eye at a time by covering the other eye with a handkerchief, or some other means that will exclude it from vision.

2. Spread a white cloth, like a towel, on a table in a good light.

3. Take out all the worsteds from the green part of the box and put them on the cloth at random.

4. Take from this heap the large light green test, which is marked "A," and laying it to the side in a good light direct the man to select 10 skeins from the heap. Tell him that these are not to be exactly like it in every respect, but that they are to be of the same color, only a little lighter or darker in shade.

5. Write down on your blank the numbers of the 10 skeins selected by the man to match the test-skein A. If only odd numbers appear which he selected *promptly*, then he is not color-blind; but if *even* numbers have been chosen, he must be more or less color-blind.

6. Ask him the name of the color he has been matching, or any other worsted, and register his answer on the blank.

7. Remove now all the worsteds and put them back into the green part of the box.

8. Now take out the second test and expose it on the table in the same way as before.

9. Show him the large rose-colored test-skein, marked "B," and ask him to match this with 10 worsteds in the same sense as before with the first test.

10. Register his 10 selections on the blank. Now any even numbers selected betray and determine definitely his color-blindness. If the man selects *blues*, with the test-skein B, he is *red-blind*; if he selects *grays* or *greens*, he is *green-blind*.

.....189

Examination of sight and hearing of.....

aged....., employed as.....,

Applicant for.....

ACUTENESS OF VISION.		RANGE OF VISION.		
The number of the series on test card seen at twenty feet distant.		Least number of inches at which type D—0.5 in test type pamphlet can be read.	Right Eye	Left Eye .....
Right Eye		FIELD OF VISION.		
Left Eye		Good or defective		

Color-sense. (Dr. Thomson's New Wood Test.)

Test-skein submitted.	Name given.	Numbers selected to match.	
A—Green			
B—Rose			
C—Yellow		Numbers selected.	Colors. selected.
D - Blue			

Selection Prompt or Hesitating:

.....

Hearing.

Right Ear.		Left Ear.	
Watch.	Conversation.	Watch.	Conversation.

Remarks:

.....

.....*Examiner.*

.....

.....

.....

NOTE.—Those approved marked "Appd." Those not approved marked "Not Appd."

Published by
QUEEN & Co., 1010 Chestnut Street,
Philadelphia, Pa.

11. Ask him the name of the test-skein, or any other skein, and register it.

12. Put down whether his selection was prompt or hesitating.

13. Finally, as a control upon the test and as a substitute for the second and third color-test of the stick system, there have been added, especially for the surgical expert, two more large test-skeins, one, C, yellow, and the other, D, blue. The test C is exposed, and you may ask the man to match it if possible by the skeins from 1 to 20. If normal in color-sense, he will decline, or at the most only take the yellow-green skein, but if color-blind he will select a number of the green skeins, which should be recorded. Then use test D, the blue skein, and let him match it from skeins 21 to 40. If normal or green-blind, he will select blues only, but if red-blind he will pick out a series of roses, which should be recorded.

In 1897 it was estimated that seventy-eight corporations, controlling 106,395 miles, have adopted the entire system.

In 1900 reports show that one hundred and eleven corporations, controlling 149,151 miles, have adopted it.

The Lantern.—Inasmuch as for two-fifths of his time, during the night an employé must govern his actions by colored signal lights, I have now to propose a lantern which is to be used by or under the orders of the Division Superintendent in addition to the wool-tests, and which contains those signals universally used on railroads, and additional glasses to imitate the changes induced by rain, smoke, fog, or snow. It consists of a lamp upon which can be placed an asbestos chimney having two disks, 4 in. or 10 centimeters in diameter, so arranged that thin glasses, 10 mm. in diameter, can be superimposed. This can be also placed over an Argand burner or other gas light, or an electric light can be employed to avoid heat, or a standard candle with a spring stick. The upper disk contains four

openings: one, two, five, and ten millimeters each, one white ground glass, one London smoke dark, one London smoke medium, one light pink, one light green, one cobalt.

The lower disk contains the red, green, white, and blue colors in general use. By combining these with the ground or London smoke glasses of upper disk, atmospheric conditions can be imitated. The red placed over the cobalt gives a very deep red color; the green and cobalt imitate the blue green so much in use. To the color-blind cobalt appears as blue with no red or violet, and when combined with the blue of the lower disk appears of a bright red, but is called blue by the color-blind, blind to red.

The effects of distance and size are produced by the openings from 1 to 10 mm. in the upper disk. Normal color-sense is known by the power to recognize the signals at 5 meters through the 1 mm. opening. If with the large one a man fails to see the signal at 5 meters or 16 feet, the color-sense is reduced to $\frac{1}{10}$; and a man placed at one meter, still failing, shows a color-sense = to $\frac{1}{50}$, and at 20″ or $\frac{1}{2}$ a meter, = 100 only. I have endeavored to provide "confusion colors" for both red and green and white in the three glasses in the upper disk mentioned as light red or pink, light green, and grey, or light smoke. Color-blind persons see these as one color, white or grey, and so call them.

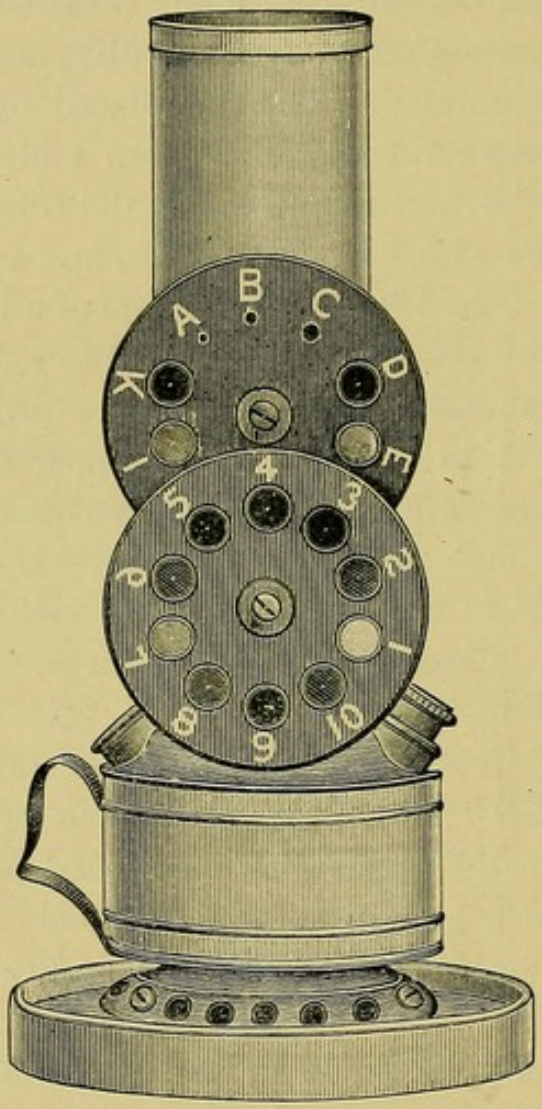
The test should be made in a dark room; the various lights should be brought to view by rotating the disks, and the man be directed to call out the colors of the signals. The failures or successes should be recorded on a blank. No man should be accepted who would call the red signal green, or white; the green one red or white; or the white one red or green. The blue is always seen by the color-blind, and called properly.

Not only congenital color-blindness but that central de-

fect caused by alcohol, tobacco, or other drugs, or diseases, is quickly detected.

The disks may be called upper and lower. The lower is for the "direct," the upper for the "cross" examination.

FIG. 183.



Thomson's lamp.

The lower contains ten glasses, designated by the numbers from 1 to 10. Commencing with the white ground and going to the next green, then to red, etc., the tenth being the blue. These are the signals in use on all roads, and they should be named at once by a man with color-sense normal placed at 5 meters, in a darkened room with

the small opening. The color-blind man may call white correctly, and he always does see blue, hence he has few chances of detection since he does see the green and red lights, and tries to tell them not by their color, but by their intensity. It becomes requisite to present them to his view in various conditions. Should he make no mistakes in his first testing with the lower disk, the openings from 10 mm. to 1 mm. in the upper should be brought into combination, decreasing the apparent size of the light and its intensity, and testing his color power as is done by test-letters. The normal eye should recognize the color through 1 mm, opening at 5 meters.

The upper disk also has ten openings: 1 mm. known as A. 2. B. 5. C. 10. D. Ground white, E. London-smoke dark, F. Light London-smoke, G. Light pink, H. Light green, I. Cobalt, K.

The ground white may be used as a means of making all glasses of the lower disk more solid in color; the dark London-smoke combined with them imitates the effect of fog, rain, or snow; or it may so change the intensity of a red as to cause the color-blind to call the same red either green or red. The light pink, a compound of red and blue, the light green, and the light London-smoke, are "confusion colors" and appear to the color-blind alike, and are called white. This is an attempt to imitate the "confusion colors" of the wool-tests for the first time, and it requires nice adjustment of the source of light. With the pink, the red-blind man sees no red, and the blue which he does see is changed by the yellow of the light within the chimney into his white; the green-blind man, in like manner, failing to see the light green, calls that and the grey-white, alike white. The ground glass of the lower disk should be used with these.

The cobalt gives a red and blue light normally, but the color-blind see it only as blue. It has a value also in

causing the red of the lower disk to be very pure and dark so that a color-blind man may call the same red, with or without the cobalt, either red or green. The cobalt with the pure greens, gives the blue-green color adopted by many roads. Cobalt combined with blue gives a rose which is called blue by the color-blind. The man should be asked to tell what the lights indicate as signals. They mean white, safety; green, caution, run slowly; red, halt, danger; blue, inspector's light, a train or car so guarded must not be moved.

The numbers and letters used on the disks are too small to aid those defective in the testing. Any intelligent, not color-blind, examiner can use this color-tester, and report on the present blank the results, naming the mistakes that have been made. The man's quantitative color-sense may be found and stated. He should be placed at 16 feet or 5 meters from the lantern, the smallest 1 mm. opening being used. This is sufficient for a normal eye. He may fail, and may when told to name the color call red green; white, green; or green, red. The openings are then increased to the largest, 10 mm., and failing again he has less than $\frac{1}{10}$ of color-sense. He is then directed to approach the light to 1 meter, failing here he has $\frac{1}{50}$, and finally he shows $\frac{1}{100}$ only of color-sense, when he fails at $\frac{1}{2}$ a meter or 20 inches away.

A most interesting experiment can be made by placing the chimney over a lamp having some common salt mixed with the alcohol in it. The flame gives a monochromatic light, which renders all the colors alike to the observer with the normal color sense, and enables him to comprehend the defect of the color-blind. The color-stick seen with this yellow light in a dark room loses all its colored tints and becomes grey to the normal eye, and should be exhibited to the examinees by the surgical expert.

The first man tested with the lantern failed on every

color but the blue. Called red green, but never recognized green. His acuteness was ½ Rt. and Lt. Called cobalt blue; called light pink or red green, and London-smoke white. New wool-test: Shown rose called it blue, and selects all the blues, saying the other pinks are shades of green. With spectroscope: Has but two colors, blue and yellow, each shading to black with a light dirty white place where yellow and blue mingle. Stick: Calls red test-skein red, but picks confusion colors.

Green: Calls it green, selects some light green skeins, then more greys, leaving best greens behind.

Rose: Calls it red, then green, and matches it with fine grays. Calls white three squares of color on white paper composed of light pink, light green, and light gray. Finally calls two test glasses 1½ inches in diameter, by day, held one foot away, both red, one being red the other green. Typical green blind.

It may be of service to present to the ophthalmic experts in charge of the examinations of the various railroads the means that I have adopted for my own guidance in giving my final decisions. From the numerous methods described by scientific authorities I have selected ten that are practical, simple, and especially fitted for the detection of color-defects in employés of railroads. A book of record should be kept in which each case, with the results of the testing, should be entered. The Pennsylvania Railroad system provides that the preliminary examination should be made under the direction of the Division Superintendent by non-professional examiners, but it is to be under the supervision of one professional competent surgeon, who is known as the surgical expert, or ophthalmic surgeon, who becomes responsible for the qualities of the tests, and who gives the final decision in all cases referred to him. Thus the men are protected from the errors of lay examiners, and do not lose their places until pronounced defective by professional

authority. With ordinary care no color-blind man should escape detection by the lay examiner, but men really fit for the service might be unfairly treated.

The most important duty of the surgical expert is to explain the entire system to the Division Superintendents and to instruct their examiners.

When referred to the expert the man found color-blind will present himself with the blank of his examination, and the surgical expert will then corroborate this by the following means:

1. The color-stick or the new wool test or both.

2. Holmgren's set of one hundred of fifty various-colored skeins will be used and the proportion of mistakes recorded.

Its main value is to preserve the record, especially of those cases of partial color-blindness so difficult to decide. Let the man assort these skeins at his pleasure, placing them in various piles. He generally concludes with a red, blue, green, yellow, neutral, and grey pile. A small piece clipped from each skein makes a valuable record when placed in an envelope, and marked with the name given, and teaches much to the examiners.

3. Browning's pocket spectroscope will then be used, and the man be directed to describe the colors he sees when looking through the instrument. If color-blind he will say that he sees but two colors, yellow and blue, with a gray or a neutral band between them.

4. The color-tables of Stilling will then be used; these are so arranged that on a colored background letters and figures are printed in the confusion colors of this background so as to be indistinguishable by the color-blind.

It now becomes requisite to test the central vision to detect amblyopia, whether toxic from tobacco, alcohol, drugs, etc., or caused by disease, heredity, or accident, as well as to determine the power to perceive the signal-colors that are used by night.

In the color-blindness of tobacco, alcohol, drugs, etc., the center of the field of vision only is rendered amblyopic, hence the skeins fail to detect it, they being properly seen by the peripheral parts of the retina. It may be suspected by the loss of acuity with the test-letters. Since it is confined to the macular region only the color-test must be small. In a case of tobacco amblyopia, in the absence of a perimeter, I used recently the 5 of hearts held about one foot from the face. The patient saw the four outer hearts red, the center one black, and later on red after treatment by strychnine. The three of the same suit answers well to detect the defect, held horizontally. With one eye closed, the right for example, fixed on the center heart, the one to the right disappears, or is degraded in tone; looking with left eye the heart to the left is lost or changed in tone.

A red Maddox rod demonstrated an entire scotoma in another recent case, the red line being broken for a space in its centre, to be seen later as a white portion, and finally as a full red streak as the case recovered under treatment. These tests demand good faith from the patient, but they show the inability of a man with toxic amblyopia to see the signals used by night.

The color defect generally affects a portion of the centre of the field equal to the diameter of a test-glass held at one foot from the eye = one and a half inches, or about 6°.

5. A piece of dark cobalt-blue glass should be used in the trial-frame over each eye separately, and the man be directed to look at the flame of a candle or other small light, from a distance of twenty feet. An eye normal in refraction and color-sense sees the light colored rose or pink, surrounded by a blue halo. To a hypermetrope there may be a blue light, with a ruby-colored ring or halo; but two colors will always be seen, while the color-blind man sees but one color, blue, or a light spot with a blue halo.

6. Thomson's lantern has already been described and takes the place of Donders' instrument.

7. A tin lantern, with a switch-light condenser having a four-inch opening arranged so as to admit of placing pieces of white (ground), green, red, blue, and London-smoke glass before it, is now employed. This could also be made to take the place of Donders' instrument, if covered with a front, and with a sliding-piece with small perforations. A man failing to recognize the light from a four-inch aperture leaves no possible room for doubt, and this fixture is useful in convincing the friends of the man, and any railroad officers who may desire a rude test. The light is in diameter 100 mm., and should be seen at 500 metres.

8. The instrument of Mr. Carter, of London, is then made use of. This is to guard the surgical expert against a hasty opinion, and is to act as a check upon all wool tests. It is based upon the sensibility of the retina and its power to recognize form and color in various intensities of light. The surgeon and the man examined regard the tests simultaneously while the quantity of light is varied; thus, possible errors with other tests, especially Holmgren's, can be avoided.

9. In Dr. Chibret's instrument, by means of polarized light various colors may be produced at will. The color-blind betray themselves by placing the instrument so that two dissimilar disks of light appear to them alike.

10. Finally, an assortment of flags that have been in actual use new, worn and old, ten of each color, white, green, blue, and red are used as a test. These are thrown down in a confused mass on the floor, and the man is directed to properly assort them, and to tell their color at a distance of twenty feet. Astounding mistakes are often made; as, for example, when a man is directed to take a red flag and use it to protect the rear of a train, he may select a green one. Of two reds he may call one green.

A profound understanding of this curious defect of color-perception must be acquired to enable the surgical expert to make the best use of these various methods, and while they are sufficient, they are decisive and require but little time. Perhaps the transcript of one case from my record-book may illustrate these brief descriptions:

J. H., employed by the Pennsylvania Railroad Company, forty-three years old; found defective and referred for final opinion.

Color-stick: With green, selects Nos. 1, 2, 3, 4, 6, 7, 11, 13, 15, 17; with rose, selects Nos. 22, 25, 21, 27, 28; with red, selects Nos. 31, 32, 33, 34, 37.

Holmgren: Green, selects 2 greens and 21 confusions; rose, selects 5 greens, with 13 confusions; red, selects 8 greens, with 9 confusions, 2 greens.

Donders: Fails at 5 m. on all apertures; fails at 1 m. on all apertures; $\frac{1}{3}$ m. on all apertures.

Calls, with 20 mm. opening, green red; red green and white, light red.

He made more mistakes than successes, with gray (London-smoke glass) over white; called it red and green, as light was increased or diminished, and finally declared that he had never seen such lights on a railroad.

Failed with switch-light, 4 inches in diameter, at 5 m. and at 1 m., and manifested a color-blindness or defect greater than $\frac{1}{500}$, as he failed to see at 1 m. what a normal eye would recognize infallibly at 500 metres.

Cobalt-glass: Sees white light with blue halo; no red or rose.

Flags: At 1 m. calls dirty-white green; fails to distinguish red from green. He was then told to select from a pile of flags the danger-signal, or red one, and to hurry back and protect his train; with his own hands and deliberately he chose six—three red, two green, and one blue—stating that "they would all stop trains."

Stilling's tables: Fails in all but VII., which should be recognized by a color-blind.

Pronounced color-blind and unfit for any duty in which he would govern his actions with color-signals.

I will conclude by a regret that space does not permit a full treatment of more than this system which seems to have gained the confidence of railroad officers, as is proved by its adoption for the protection of 150,000 miles of track. Its chief originality and merit seems to be the placing of the responsibility on the Division Superintendent, who can know the men on his division, and can increase or diminish his force without the delay of medical examinations. The system of odd and even numbers of the wool-tests enables him to supervise at a glance the work of his assistants, who make and record the examinations. He needs to know only that men reach a certain degree of standard in sight, hearing, and color sense. There are now 78,000 men employed on the Pennsylvania railroad, all of whom whose duties demand a high standard have been properly tested. The system acts as a quarantine to prevent admission of defective men into the service.

It is understood that in youth hypermetropic men may gain entrance, but as they reach middle life, the examination for promotion, if they are valuable men, indicates their defect, and they are expected to use glasses to restore normal vision. Re-examinations at stated periods are strongly advised. The standard of vision is not changed. A paper of Dr. A. G. Thomson in the appendix of De Schweinitz and Randall's text-book, on acuity of vision requisite, and used here and abroad, may be consulted.

The New Wool-test introduced in 1894 is an improvement upon, but does not displace the stick.

The revolving test-letters prevents them from becoming too familiar.

The lantern now added to the wool-tests will cover the

two-fifths of the employés' time spent in seeing signals by night; makes the examination of color-sense complete, and detects the central blindness of disease or abuse of tobacco and alcohol.

Like Dr. Allport's method of examination of school-children by their teachers, it makes those defective known, excludes them from the service, or enables the ophthalmic surgeon to use his skill in relieving them. Perhaps in the future the examinations may all be made by skillful surgeons, but the system has done much good, and has induced one hundred and eleven great corporations to adopt some method of control over 150,000 miles of track, and is now rendered more complete than ever before.

The tests here described can be obtained of Queen & Co., of Philadelphia, and with each one will be sent a certificate of its accuracy signed by Dr. Thomson.

APPENDIX.

FORMULÆ, ETC.

NITRATE OF SILVER.

1. *Mitigated Solid Nitrate of Silver* (B. P. 1885):

Nitrate of Silver 1,
Nitrate of Potash 2.

Fused together and run into moulds to form short, pointed sticks.

Used for granular lids and purulent ophthalmia.

The strength above given is known as No. 1, and is that which I generally use; three weaker forms are made, known as Nos. 2, 3, and 4, containing respectively 3, $3\frac{1}{2}$, and 4 parts of nitrate of potash to 1 of nitrate of silver

Pure nitrate of silver is never to be used to the conjunctiva.

2. *Solutions of Nitrate of Silver:*

(1) Nitrate of Silver gr. x or xx,
Distilled Water ℥j.

Used by the surgeon for purulent ophthalmia, granular lids, and chronic conjunctivitis, and some cases of ulcer of the cornea.

3. (2) Nitrate of Silver gr. j or ij,
Distilled Water ℥j.

Used by the patient in various forms of ophthalmia, only a few drops to be used at a time, and not more than three times a day.

All solutions of nitrate of silver should be kept in glass-stoppered bottles; any trace of organic matter decomposes the salt, and a black deposit of metallic silver falls to the bottom; the action of light favors this decomposition: amber-tinted glass is said to counteract the chemical action of light. Dark blue bottles should not be used, as they only hide the deposit of reduced silver.

SULPHATE OF COPPER.

4. A crystal of *Pure Sulphate of Copper*, smoothly pointed, may be used for touching granular lids of old standing.

5. *Lapis Divinus:*

Sulphate of Copper 1,
Alum 1,
Nitrate of Potash 1.

Fused together, and camphor equal to $\frac{1}{50}$ of the whole added. The preparation is run into moulds to form sticks. It should be kept in a stoppered bottle.

Largely used for the treatment of chronic granular lids.

6. Solutions of Sulphate of Copper or of Lapis Divinus gr. j in ℥j of distilled water, are also very useful for many forms of chronic conjunctivitis.

LEAD LOTION:

7. Liquor Plumbi Subacetatis (B. P.) ℥j,
Distilled Water Oj.
(1 in 160.)

Used in chronic conjunctivitis *when the cornea is sound*, and in inflammation of the eyelids and lachrymal sac.

SPIRIT LOTION:

8. Rectified (or Methylated) Spirit ℥iv,
Water ℥xvj.

Used as an evaporatiug lotion to allay or prevent inflammation of the wound after operations on the eyelids.

9. *Lead and Spirit Lotion:*

Spirit Lotion Oj,
Liquor Plumbi Subacetatis (B. P.) ℥ij.

Used in the same cases when there is no fear that the cornea is abraded or ulcerated. A better antiphlogistic than spirit alone.

MERCURY.

10. Weak *Solutions of Perchloride of Mercury* are extensively used for cleansing the conjunctiva, eyelids, etc., before, during, and after operations. A solution of 1 grain in 5000 of water (common or distilled (=gr. j in fl. ℥xij) may be freely used for the above purposes, and a stronger one (1 to 2500) (=gr. j in fl. ℥vj) as a

lotion for catarrhal ophthalmia, etc. Some surgeons use much stronger solutions. The Moorfields Pharmacopœia has a lotion containing 1 grain in fl. ʒ viij, or 1 in 3500.

11. Solutions of Perchloride of Mercury in glycerine and distilled water of the strength of 2 or 4 per cent. have been introduced for the conjunctiva in cases of trachoma, either alone or after expression of the follicles; perchloride of this strength has also been used for some cases of ulcer of the cornea.

SULPHATE OF ZINC:

12. Sulphate of Zinc gr. j or ij,
Water or Rose Water ℥j.

CHLORIDE OF ZINC:

13. Chloride of Zinc gr. ij,
Water ℥j.

If there is a deposit, add of dilute hydrochloric acid just enough to make a clear solution.

14. *Chloride of Zinc Paste (Caustic):*

The exact composition of this paste varies in different hospitals; the followiug is the formula in use at Moorfields:

Chloride of Zinc 480 grains,
Wheat Flour 180 grains,
Water, or Liquor Opii Sedativus, fl. ℥j.

ALUM:

15. A stick of pure crystalline alum forms a very useful application for mild or long-standing cases of granular conjunctiva, and for many forms of chronic palpebral conjunctivitis. It may be used by the patient himself without the slightest risk.

16. *Lotion:*

Alum gr. iv to gr. x,
Water ℥j.

The above lotions are in common use in the milder forms of acute and chronic ophthalmia. The chloride of zinc occasionally irritates; it is specially used in purulent and severe catarrhal ophthalmia instead of the weak nitrate of silver lotions. The stronger alum lotion is often used in the same cases. The alum and sulphate of zinc lotions may be used unsparingly to the conjunctiva; the chloride, even in severe cases, not more than six times a day.

BORIC ACID LOTION:

17. Boric Acid 4.
Water 100 by weight.

Used as an antiseptic before and after operations on the eyeball, and in the treatment of conjunctivitis and of suppurating ulcers of the cornea.

Boric acid in very fine powder may be used for dusting on to the cornea in cases of severe suppurating ulcer; it causes scarcely any pain, and may be applied as often as three times a day (p 139). The crystals are difficult to powder finely, but an almost impalpable amorphous powder, obtained by preventing regular crystallization, can be had.

Mr. Martindale has made for me some soluble styles containing about 60 per cent. of boric acid for use in cases of lachrymal obstruction with much secretion of mucus (p 102).

Solutions of boric acid often tarnish steel; instruments should therefore not be left in them.

CARBONATE OF SODA:

18. Carbonate of Soda gr. x,
Water ℥j.

Used for softening the crusts in severe ophthalmia tarsi. A small quantity of the lotion, diluted with its own bulk of hot water, to be used for soaking the edges of the eyelids for ten or fifteen minutes night and morning.

TAR AND SODA:

19. Carbonate of Soda ℥jss,
Liquor Carbonis Detergens ℥j to ℥ss,
Water to Oj.

Used in the same cases as the last.

BORAX:

20 Biborate of Soda gr. x to xx.
Water ℥j.

Used in the same cases as the last.

QUININE LOTION:

21. Sulphate of Quinine gr. iij,
Acid. Sulph. dil. (B. P.) just enough to dissolve,
Water ℥j.

Used in diphtheritic ophthalmia.

CARBOLIC ACID LOTION:

22. Absolute Phenol 5,
Water by weight 100.

Used in purulent ophthalmia. It is important to use absolutely pure carbolic acid for the conjunctiva. Severe irritation often follows if any other varieties are employed.

23. Pure carbolic acid is useful as an application by the surgeon himself to the surface of infective or obstinate ulcers of the cornea.

Lotion of *salicylic acid* is so irritating to the surface of the eye that it can seldom be used. The same objection applies to salicylic wool used for dressing the eye after operation.

24. *Calomel Powder:*

Used for dusting on the cornea in some cases of ulceration. It is flicked into the eye from a dry camel-hair brush.

25. *Yellow Oxide of Mercury (Yellow Ointment; Pagenstecher's Ointment):*

Yellow Oxide of Mercury gr. xxiv,
Vaseline ℥j
(1 in 20.)

26. Weaker preparations, containing gr. viij or less of the yellow oxide to ℥j (1 in 60 or less), are often better borne.

Used in many cases of corneal ulceration and recent corneal nebulæ, a morsel as large as a hemp-seed being inserted within the lower lid by means of a small brush, once or twice a day. It is also suitable for ophthalmia tarsi.

In some of the Continental eye hospitals, where it is the custom for this remedy, among others, to be applied by the surgeon himself, stronger preparations are used.

27. *Yellow Ointment with Atropine:*

Yellow Oxide of Mercury gr. viij or less,
Atropine gr. $\frac{1}{8}$,
Vaseline ℥j.

Use in the same way as 25 and 26.

28. *Red Oxide of Mercury:*

Red Oxide of Mercury gr. xxiv or less,
Vaseline ℥j.

Used for ophthalmia tarsi, etc. Was formerly used for corneal ulcers and nebulæ; but the yellow oxide, which being made by

precipitation is not crystalline, is now generally preferred because less irritating.[1]

29. *Nitrate of Mercury* (*Citrine Ointment*):

Unguentum Hydrargyri Nitratis (B.P.) ʒj,
Vaseline or Prepared Lard ʒ vij.

Used in the same cases as 28.

30. *Iodoform:*

Iodoform may be used either in substance, or as an ointment made with vaseline.

Iodoform gr. x to gr. xxx or more,
Vaseline ℥j.

Ung. Iodoformi (B.P. 1885):

Iodoform gr. xlviij,
Benzoated Lard ℥j.

30*a*. *Iodol*, which is odorless, may be used in the same way. The precipitated iodoform (impalpable powder) should be used in preference to the ordinary, or crystalline, form for the eye.

Boric Acid Ointment (B P. 1885):

31. Boric Acid gr. lxviij to ℥j of Paraffin.

32 Cocaine.

Cocaine was brought into clinical use in September, 1884, at Vienna and in London and elsewhere early in October.

A 2 per cent. solution of a salt of cocaine dropped into the conjunctival sac causes smarting for about half a minute, followed by numbness, rising to complete anæsthesia of ocular conjunctiva and cornea in about two to five minutes; in three to five minutes after the maximum is reached, feeling begins to return, but slight numbness continues for about twenty minutes. There is often a feeling of coldness as sensation is returning. Cocaine also causes widening of the palpebral fissure by retraction of the upper and lower lids, whitening of eyeball from contraction of bloodvessels, mydriasis, very slight weakness of Acc., and perhaps lowering of the eye tension. These effects last about half an hour, except the mydriasis, which remains in some degree about twenty-four hours. The pupil dilated by cocaine remains active to light and Acc.; if atropine be

[1] The ointnent known as "Singleton's Golden Eye Ointment" appears to contain the crystalline red oxide in fine powder as its active ingredient. A sample kindly analyzed for me by Mr. S. Plowman, contained 70 grains of the oxide to the ounce.

added the pupil becomes larger than from either drug singly. Eserine quickly and fully overcomes the effect of cocaine. Acc. is completely paralyzed for a very short time if cocaine be used every few minutes for about an hour. These effects of cocaine (except the last) are explicable on the supposition that it causes spasm of the sympathetic nerve-fibres to the eyelids, iris, and superficial blood-vessels; whether a similar contraction of the arteries of the ciliary muscle, brought about by the repeated use of the drug, explains the fleeting paralysis of Acc. is open to question. Cocaine has no ascertainable action on the vessels of the retina and choroid. Cocaine is thought by some to aid the action of eserine in chronic glaucoma, when the two are used together; this is intelligible if cocaine acts by contracting the ciliary arteries.

In ophthalmology cocaine is used chiefly for anæsthesia before operations on the eyeball, and painful applications to the palpebral conjunctiva. For the former, a freshly made 2 per cent. solution of perfectly pure hydrochlorate of cocaine in freshly boiled distilled water is the safest preparation; but gelatine disks of the pure salt, if free from hygroscopic tendency, may be safely used. Solutions in oil or vaseline are uncleanly and not suitable for surgical purposes. Watery solutions of cocaine should be used quite fresh; even if made with boric acid or camphor water they often, if kept, grow fungi, and are then unsafe. Cocaine if too freely used causes dryness, loosening, and even separation of the corneal epithelium; the desiccation of the corneal epithelium is said to occur in direct proportion to the frequency of use of the cocaine, and of exposure of the cornea to the air, rather than to the strength of the solution employed. Not more than three applications need be made, within five minutes, before operations for cataract, etc. Cocaine has been accused of producing glaucoma, but, as far as the few recorded cases show, without much reason. For deadening granular lids, or similar conditions, a much stronger solution must be painted over the affected surface (I use a 20 per cent. solution or the solid salt). For small tumors about the lid, etc., a 1 or 2 per cent. solution is injected in different directions at the base of the growth.

If the eye be congested or inflamed cocaine acts much less perfectly on the conjunctiva; but it acts as well upon an ulcerated as upon a healthy cornea. As the cocaine takes effect only on the part which it touches, the solution must be made to flow all over the cornea and conjunctiva; and as it penetrates little, if at all, it must be injected under the conjunctiva if we wish to render the later (tenotomy)

stage of a squint operation painless, or to excise the eyeball under its influence. Cocaine as ordinarily used does not seem greatly to affect the sensibility of the iris; injection into the anterior chamber for this purpose is not practicable even if safe.

Cocaine is used in acute iritis in conjunction with atropine, with the idea that it will assist the anodyne and mydriatic effects of the latter. My own experience does not enable me to speak strongly on this point.

Faintness and other signs of nervous depression have been reported as due to cocaine, even when used to the eye alone. I believe that these symptoms are generally due to reaction after the mental strain attending an operation of which the patient is conscious; for before cocaine was used we were familiar with the occurrence of faintness and vomiting from time to time when eye operations had been undergone without anæsthesia.

MYDRIATICS AND MYOTICS:

33. (1) *Strong Atropine Drops:*

Sulphate of Atropine gr. iv,
Distilled Water ℥j.

Used in cases where the rapid and full local action of the drug is required. For many purposes atropine drops may be used considerably weaker than the above. Atropine (a single drop, of 2 grains to ℥j, or about 0.5 per cent.) begins to dilate the pupil in about fifteen minutes, and to paralyze the accommodation a few minutes later; it produces wide dilatation of the pupil (8 to 9 mm.) in thirty to forty minutes, and full paralysis of accommodation in about two hours. Both remain at their height for twenty-four hours, and the effect does not pass off entirely till from three to seven days, the accommodation recovering rather sooner than the pupil. If stronger solutions be used several times, the action continues longer. The effects of atropine are only very temporarily and imperfectly overcome by eserine. Atropine slightly lowers the tension of the healthy eye, but usually increases the tension in glaucoma.

(2) *Weak Atropine Drops:*

Sulphate of Atropine gr. $\frac{1}{2}$ to $\frac{1}{40}$,
Distilled Water ℥j.

Used when, for optical purposes, it is desired to keep the pupil dilated for a long time, as in immature nuclear cataract. A single drop about three times a week will generally suffice. Very weak atropine acts more on the pupil than on the accommodation.

Solutions of sulphate of atropine keep for an indefinite time; the flocculent sediment which often forms does not impair their efficiency. The mydriatics and myotics may be used in the form of ointment with vaseline; a smaller percentage of the drug is then necessary, and toxic effects are less likely to follow; the alkaloids themselves must be used, their salts not being soluble in fats and oils.

(3) *Ung. Atropinæ:*

Atropine (Alkaloid) gr. iv,
Pure Vaseline ℥j.

This ointment is needlessly strong for most purposes; 1 grain to 1 ounce is usually enough.

(4) *Lamellæ Atropinæ* (B P. 1885) gr. $\frac{1}{3000}$ in each.

34. *Scopolamine:*

Scopolamine Hydrobromate gr. $\frac{1}{4}$ to gr. 1.
Pure Vaseline ℥j.

This is a powerful mydriatic, and may be used where atropine is not tolerated; it is more powerful than the latter, and does not produce local irritation so readily.

35. *Tropacocaine.*—A 3 per cent. solution in normal saline solution is used for anæsthesia of the cornea; its effect begins more rapidly and lasts longer than that of cocaine, and it said to be less toxic; it does not produce mydriasis as a rule.

36. *Daturine:*

Sulphate of Daturine gr. iv,
Distilled Water ℥j.

Used as a mydriatic in cases where atropine causes conjunctival irritation.

37. *Duboisine:*

Sulphate of Duboisine gr. j,
Distilled Water ℥j.

A mydriatic, acting more quickly and powerfully, and passing off in a shorter time, than atropine. It is tolerated in cases where atropine causes conjunctivitis. To be used with caution, as well-marked toxic symptoms are sometimes caused.

Duboisine begins to act on the pupil and accommodation in less than ten minutes, produces full mydriasis in less than twenty minutes, and complete cycloplegia in about one hour The maximum effect does not last quite so long as, and the effect passes off completely rather sooner than, that of atropine. Duboisine seldom breaks

down iritic adhesions which have already resisted atropine. Its chief use seems to be for cases in which atropine causes irritation.

38. *Holocaine* has been employed of late in 1-per-cent. solution as a substitute for cocaine. It possesses the advantage of not enlarging the pupil nor of affecting the ciliary muscle, and has decided bactericidal properties.

39. *Eucain hydrochlorate*, in a 2-per-cent. solution, is an active local anæsthetic, but possesses the disadvantage of exciting a sharp, stinging sensation, which persists for some minutes after its instillation.

40. *Homatropine:*

Hydrobromate of Homatropine gr. iv,
Distilled water ℥j.

A mydriatic, acting rather more quickly and passing off much sooner than atropine; very convenient, therefore, for dilating the pupil for ophthalmocopic examination.

Homatropine begins to act on the pupil and accommodation in from five to fifteen minutes; the greatest dilatation of pupil (usually, however, rather less than that obtained by atropine) is reached in about fifty minutes, and complete or nearly complete cycloplegia in an hour or rather less (with the solution of gr. iv to ℥j). The full effect is only maintained, however, for an hour, more or less, and both pupil and accommodation usually recover completely in twenty-four hours or less. Its action is quicker and rather more powerful if it be used with cocain, 2 per cent. of each in distilled water.

Homatropine Hydrobromate 1,
Distilled Water 40.

A solution of this strength is much used to produce paralysis of the accommodation for the measurement of refraction. A drop should be distilled every five minutes until 4 or 5 drops have been applied, and the refraction measured at the end of one hour.]

For producing rapid but brief paralysis of Acc. (in ametropia) a solution containing 2 per cent. of cocaine and 2 per cent. of homatropine is recommended by Mr. Lang, and is convenient in suitable cases; the maximum effect is gained in from twenty to sixty minutes, but soon begins to decline.

41. *Eserine* (Physostigmine) (Alkaloid of Calabar Bean):

(1) Sulphate of Eserine, gr. iv
Distilled Water, ℥j.

Used in mydriasis and paralysis of the accommodation, whether caused by atropine or by nerve lesions, in some forms of corneal ulcer, and in acute glaucoma.

(2) A weaker solution (gr. j to ℥j) is often better borne.

Eserine begins to contract the pupil and cause spasm of the accommodation in about five minutes; its maximum effect is reached in twenty to forty-five minutes. Its full effect on the accommodation lasts only an hour or two, but the pupil does not completely recover for many hours, sometimes two or three days. A very weak solution acts more on the pupil than on the accommodation. Eserine causes pain in the eye and head, arterial ciliary congestion, and twitching of the orbicularis; the pain, sometimes severe, seldom lasts long. Eserine lessens the tension in primary glaucoma; its effect is increased in this disease if used with cocaine, on account of the contraction of the ciliary arteries brought about by the latter.

(3) *Lamellæ Physostigminæ* (B. P. 1885) gr. $\frac{1}{1000}$ in each.

All the mydriatics and myotics may be obtained in the form of small gelatine disks of known strength (made by Savory and Moore, and by Martindale), which are sometimes more convenient than the solutions. Of the mydriatics, homatropine, scopolamine, and duboisine are much the most expensive.

42. *Belladonna Fomentations:*

Extract of Belladonna ℥j to ℥ij,
Water Oj.

Warmed in a cup or small basin and used as a hot fomentation in suppurating and serpiginous ulcers of cornea.

43. *Pilocarpine for Subcutaneous Injections:*

Hydrychlorate of Pilocarpine gr. v,
Distilled Water ℥j.

Dose, ♏iij, gradually increased, to be injected daily or less often. Used in cases of retinal detachment, choroiditis, and retinitis.

44. *Pilocarpine Drops*, gr. iv to ℥j.

Pilocarpine is a myotic like eserine, but its action is much weaker.

45. *Fluorescine* for staining the cornea.

Fluorescine 2 per cent.,
Bicarbonate of Soda 3 per cent., in distilled water.

A drop placed between the lids will stain the cornea where its

covering epithelium is imperfect. A drop of cocaine used after the fluorescine precipitates it and makes the staining more obvious.

46. "Jequirity" seeds, obtained from a leguminous plant, are used in South America for the cure of granular lids (p. 120). They can now be readily obtained in moderately fine powder. The infusion is made by soaking the powder in cold water for a couple of hours, or better in water at 120° F., allowing it to stand till cool, and straining through muslin; it is then ready for use, but will remain active for several days. When obviously decomposed (fœtid) it is no longer active. The simple powder dusted into the conjunctiva is said to be active, but two or three trials which I made with it were negative.

The action of jequirity probably depends upon a nitrogenous ferment, not as was for a time believed upon a specific microbe. A substance possessing the peculiar properties of the natural seed has been separated by more than one experimenter, but does not appear to be procurable in the market; it is difficult to make, and its composition seems to vary.

As the intensity of action of jequirity infusions of the same strength varies very much in different persons, and is sometimes very severe, it is best to use a weak preparation (1 grain of powder in 100 grains of water, or ʒj to fl. ℥xijss) for all cases at first. A single prolonged application or several applications, within a few minutes to the everted lids will suffice.

47. The infusion of extract of suprarenal capsules possesses marked vaso-constrictor properties, and is of great service in operations upon the ocular muscles in forestalling any hemorrhage that might obstruct the field of operation. When applied locally for either therapeutic or operative purposes, it should always be preceded by a 5-per-cent. solution of cocaine, so as to secure the combined anæsthetic and enhanced effects of the cocaine and extract. The astringent action of the extract begins in from thirty to forty seconds, and lasts from one-half to three hours. As the extract undergoes putrefactive changes very quickly, it should be freshly prepared. Vansant recommends the following solution: 5 grains of the capsule, 11 grains of boric acid, and ½ ounce each of camphor and distilled water, then filter.

48. Subconjunctival Injections.

Injections beneath the conjunctiva of a solution of corrosive sublimate or of normal salt solution have been practised during recent

years by a number of eye surgeons, more particularly by French ophthalmologists. The method of procedure is as follows: After two preliminary instillations of a 2-per-cent. solution of cocaine into the conjunctival sac, $\frac{3}{20}$ of a milligramme of corrosive sublimate, with 5 milligrammes of cocaine hydrochlorate, is injected by means of a Pravaz syringe beneath the conjunctiva. The injection is followed by pain and by marked congestion and swelling of the conjunctiva, the latter symptom not usually disappearing until after several days. These injections have been employed in all forms of corneal ulceration, in scleritis, irido-cyclitis, and choroiditis and retinitis, but the results obtained from them are uncertain, except in progressive corneal ulcers, where they seem to exercise a marked beneficial action.

49. Leeching.

Blood may be withdrawn from the eye either by the application of one or more leeches to the temple, or by the use of an instrument named the artificial leech of Heurteloup. This apparatus consists of a sharp rotary drill for incising the skin, and a suction cupping-glass. If the natural leech be applied, it should be floated in water in a test-tube and brought in contact with the skin of the temple. Leeching is particularly serviceable in combating inflammations of the iris and of various deep-seated affections.

50. Compresses.

Heat and cold may be applied in either a moist or a dry form. A greater penetrating action is usually derived from the moist compress, whether it be hot or cold; and in addition it possesses the greater advantage of washing away all secretions from the conjunctival sac.

The most effective manner of applying moist cold is by means of the ice compress. This is prepared as follows: Several pads of gauze of three or four thicknesses, about the size of a silver dollar, are laid on a block of ice. The ice should be suspended in a receptacle with perforations in its bottom, which will permit the water and any secretion from the compress to drain into a jar beneath it. An ordinary kitchen cullender and wash-basin will answer very well for this apparatus. One of the pads is taken from the ice as soon as it has been saturated and is applied to the closed lids; it should be removed in a few moments and another one substituted for it. Compresses of absorbent cotton which have been soaked in ice-water may also be used; they should be squeezed out sufficiently

to prevent any of the water trickling over the patient's face and neck. Cold may also be applied by means of the ordinary douche, or by holding a small cake of ice directly to the eye; but these should be discarded for the compress, as they can only be used intermittently.

Dry cold is usually applied by placing a bladder or a small ice-bag filled with cracked ice directly over the lids; or a similar effect may be gained by passing a cold stream through a coil of tubing which has been moulded to conform to the shape of the globe. Both of these methods have the objection of making more or less pressure upon a sensitive organ, of being less active than the moist form of application, and of not washing away the secretions.

Moist Heat. Hot compresses consist in several thicknesses of gauze, which have been saturated in very hot water, and then applied to the eye as hot as they can be borne. The same effect may be gained by placing upon the eye little muslin bags filled with camomile flowers, which have been dipped in boiling water. The continuous application of moist heat is best accomplished by preparing a poultice of ground slippery-elm bark, or by bandaging a hot saturated compress of spongiopiline to the eye.

Dry Heat. This is well applied either in the form of a hot-water bag or by packing a pad of heated flannel or absorbent wool into the hollow over the eye and holding it in place with a flannel bandage. These compresses should be as hot as the patient can bear, and care should be exercised that they do not make too much pressure on the globe.

As the prolonged action of either heat or cold is likely to excoriate the skin of the lids, it is well to keep the region about the eye anointed with sweet oil or vaseline. It is also important to remember that the intermittent action of both agents is injurious to the eye, so that the attendant should be charged that the compress be changed every few minutes during the time of application.

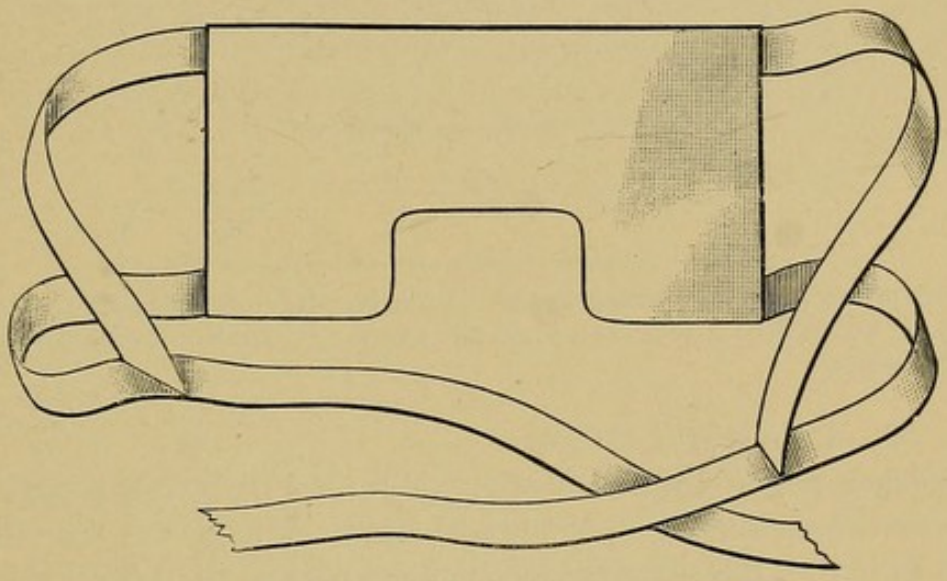
51. BANDAGES for the eyes may be of thin flannel or soft calico. A linen or cotton bandage, about ten inches long, with four tails of tape, or a loop of tape embracing the back of the head (Liebreich's bandage), is very convenient after the more serious operations. An ordinary narrow flannel bandage is better when much pressure is wanted, or if the patient be unruly. The soft, elastic, woven bandage, known as the "Leicester" bandage, is even pleasanter than flannel.

When absolute exclusion of light is desired, it is best to use a bandage made of a double fold of some thin black material.

Fine old linen is better than lint for laying next the skin in dressings after operation.

The Moorfields' eye bandage is made of a double fold of linen, seven or eight inches in length and three in breadth. It may be described as consisting of two squares joined together by a narrower strip, which fits like a spectacle-frame over the bridge of the nose. The four tapes are arranged so as to form two loops, into which the ears fit when the bandage is applied; these loops terminate in free

FIG. 184.



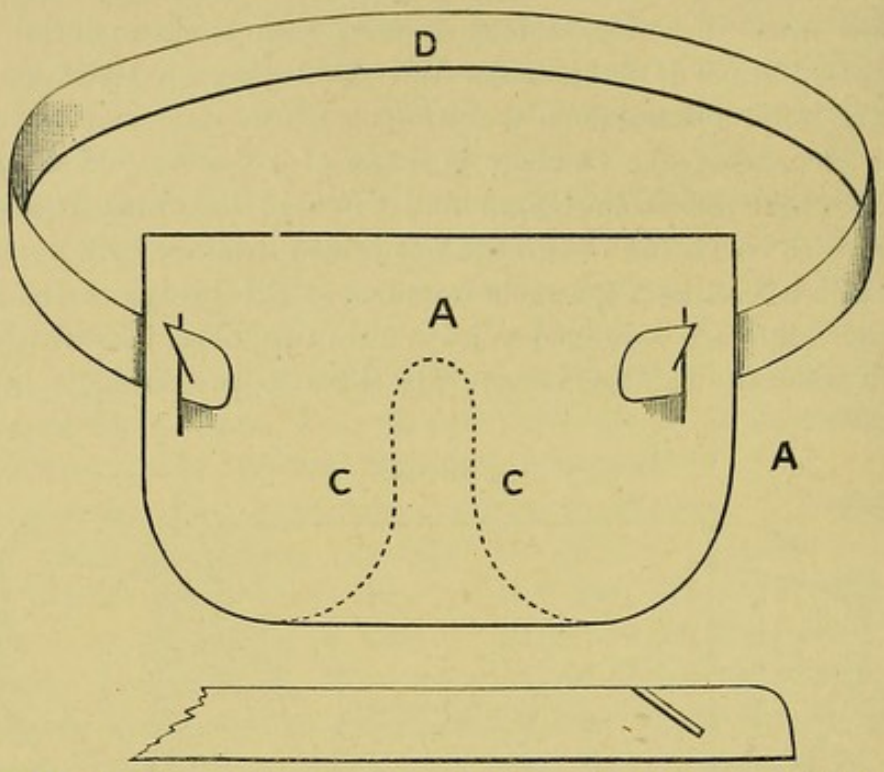
Moorfields' bandage.

ends, which are crossed behind the head, brought forward, and tied in a knot over the forehead.

52. SHADES.

As a rule, the shade should be large enough to cover both eyes, and should be made of some dark material, either green or black, and as they are readily soiled, they should be inexpensive, to permit of their being frequently renewed. Olive-green pasteboard or stout packing-paper answers the purpose admirably. A serviceable pattern, as shown in Figure 185, is so arranged that it fits the bridge of the nose. The band which encircles the head should also be of paper, about an inch and a half broad, and attached to the shield by oblique notches on its upper edge.

FIG. 185.



Paper shade: *A*, completed shade, which consists of *a*, the shield; *D*, the band. The dotted line *C* is an alternate shape; *B*, band enlarged, showing oblique slit.

53. PROTECTIVE GLASSES.

Various patterns of glasses are made for the purpose of protecting the eyes from wind, dust, and bright light. The glasses are either flat, or hollow like a watch-glass, and are colored in various shades of blue or smoke tint. The most effectual are the ones known as "goggles;" in these the space between the glass and the edge of the orbit is filled by a carefully fitting framework of fine wire gauze or black crape, by which side wind and light are excluded. A small air-pad of thin India-rubber tubing makes the frame fit still more closely.

The spectacles ordinarily worn to protect the eyes from light are designated as *coquilles*, referring to their concave shape. They are provided, as a rule, with a non-refracting lens, of a neutral smoked tint of medium intensity. As many of the glasses are imperfect and have considerable refractive power, care should always be employed in their selection, to avoid irritation of the eyes from their use.

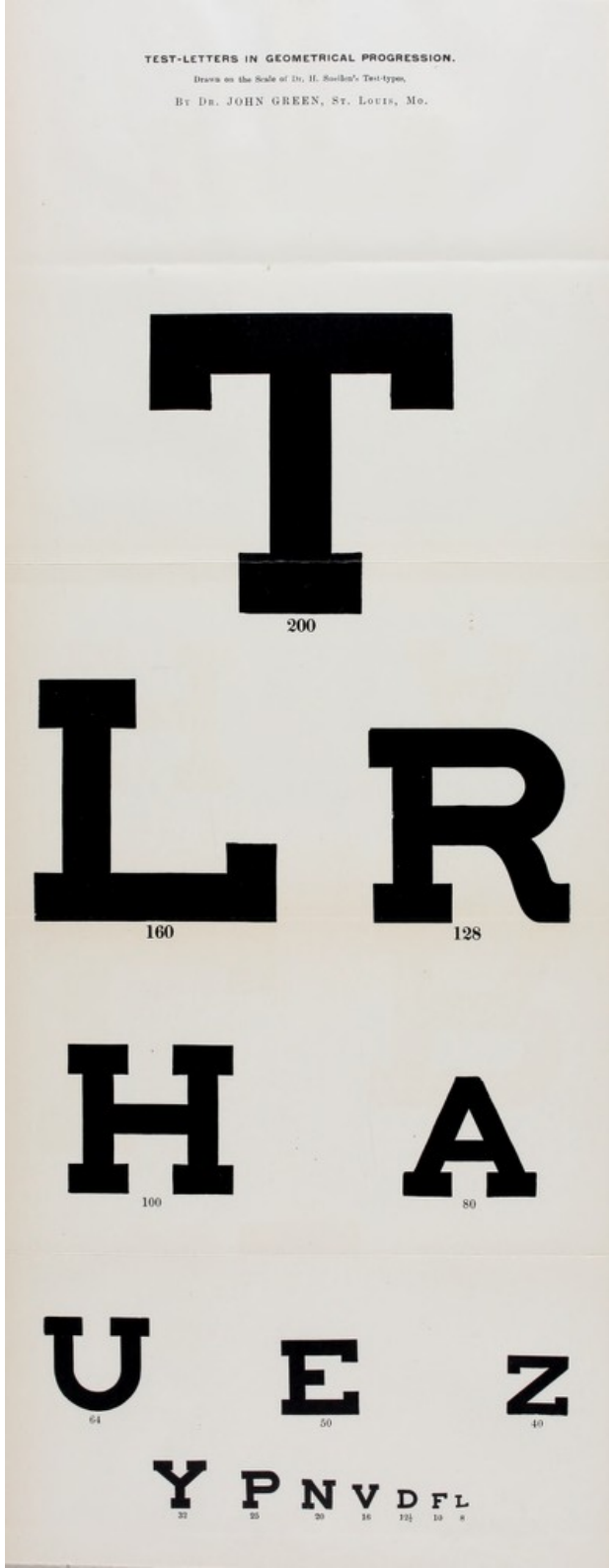
54. ARTIFICIAL EYES.

These are best made of glass; those manufactured from celluloid possess a less natural appearance and soon corrode and set up irri-

TEST-LETTERS IN GEOMETRICAL PROGRESSION.

Drawn on the Scale of Dr. H. Snellen's Test-types.

By Dr. JOHN GREEN, St. Louis, Mo.



tation. An artificial eye should always be removed at night, washed, dried, and placed in a safe place. All eyes create more or less irritation of the mucous membrane of the orbit, but a small amount of vaseline introduced into the orbit will make the move-

FIG. 186.



Artificial human eyes.

ments of the eye much easier and reduce the wear and tear to some extent.

The following are the rules adopted by the authorities of the Moorfields Hospital, London, for the guidance of patients wearing an artificial eye:

"To take the eye out: The lower lid must be drawn downward with the middle finger of the left hand; and then, with the right hand, the end of a small bodkin must be put beneath the lower edge of the artificial eye, which must be raised gently forward over the lower eyelid, when it will readily drop out. At this time care must be taken that the eye does not fall on the ground or other hard place, as it is very brittle, and may easily be broken by a fall.

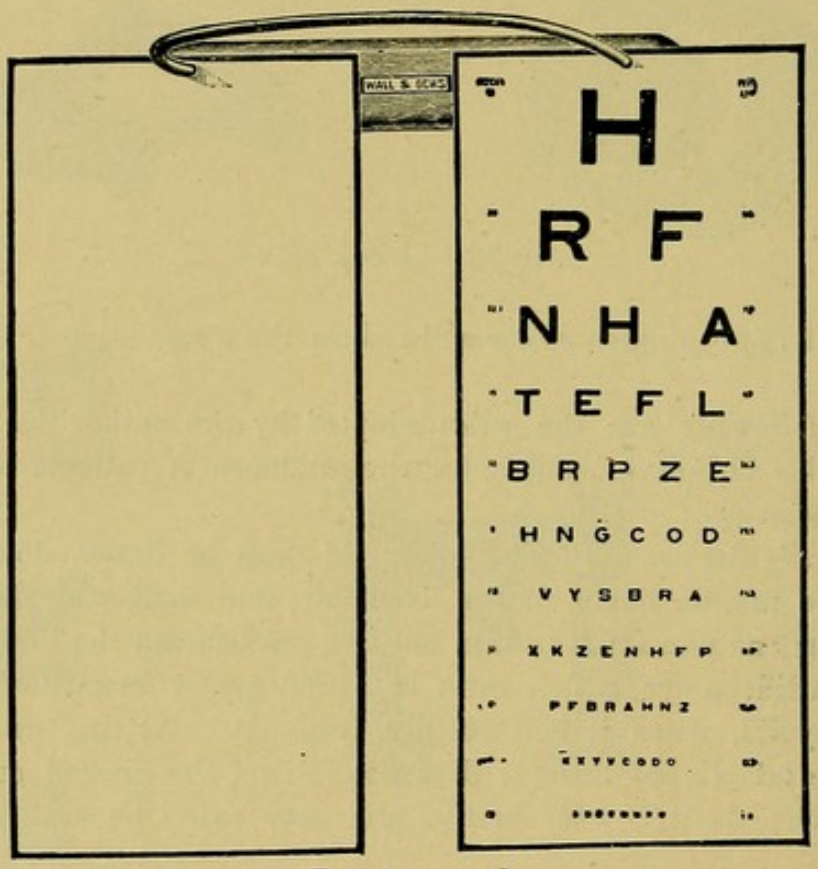
"To put the eye in: Place the left hand flat upon the forehead, and with the two middle fingers raise the upper eyelid toward the eyebrow; then, with the right hand, push the upper edge of the artificial eye beneath the upper lid, which may be allowed to drop upon the eye. The eye must then be supported with the middle fingers of the left hand, whilst the lower eyelid is raised over its lower edge with the right hand."

55. TEST TYPES.

Snellen's types for testing both near and distant vision under an angle of five minutes may be obtained from any optician. A convenient bracket (Fig. 187) for this display of the distant type, devised by Dr. Thorington, may be obtained from Wall & Ochs, of Philadelphia.

A convenient set of tests, small enough to be carried in the pocket, can be obtained through Queen & Co., Philadelphia. It consists of types for near and distant vision, a pupillometer for measuring the pupil, a set of colored stuffs for color-blindness, and a small series of lenses for testing refraction. This case is intended chiefly for

FIG. 187.



Test type-card.

ward work and general medical cases. It may also be bought without the lenses.

56. OPHTHALMOSCOPES.

The ophthalmoscopes usually employed in this country are the Loring and the Morton.

The Loring Ophthalmoscope. This instrument consists of a full disk and a quadrant of a disk, as shown in Fig. 188. The quadrant rotates immediately over the disk and around the same centre, and contains 4 lenses, —.50 and —16, and +.50 and + 16. When not in use the quadrant is beneath its cover, and the instrument then represents a simple ophthalmoscope with 16 lenses, the series running with an interval of 1 D., and extending from 1 to 7 plus and from

PLATE V.






1 to 8 minus. If the higher numbers are desired, they are obtained by combination with those of the quadrant. These progress regularly up to 16 D., every dioptric being marked upon the disk; above

FIG. 188.



The Loring ophthalmoscope.

this up to + 23 D. and — 24 D. it is necessary to add the glass which comes beneath the 16 D., turning always in the same direction.

The Morton Ophthalmoscope. This instrument consists essentially

of 29 separate lenses, inclosed in an endless groove and propelled by a strong driving-wheel. In addition to the lenses just mentioned,

FIG. 189.



The Morton ophthalmoscope.

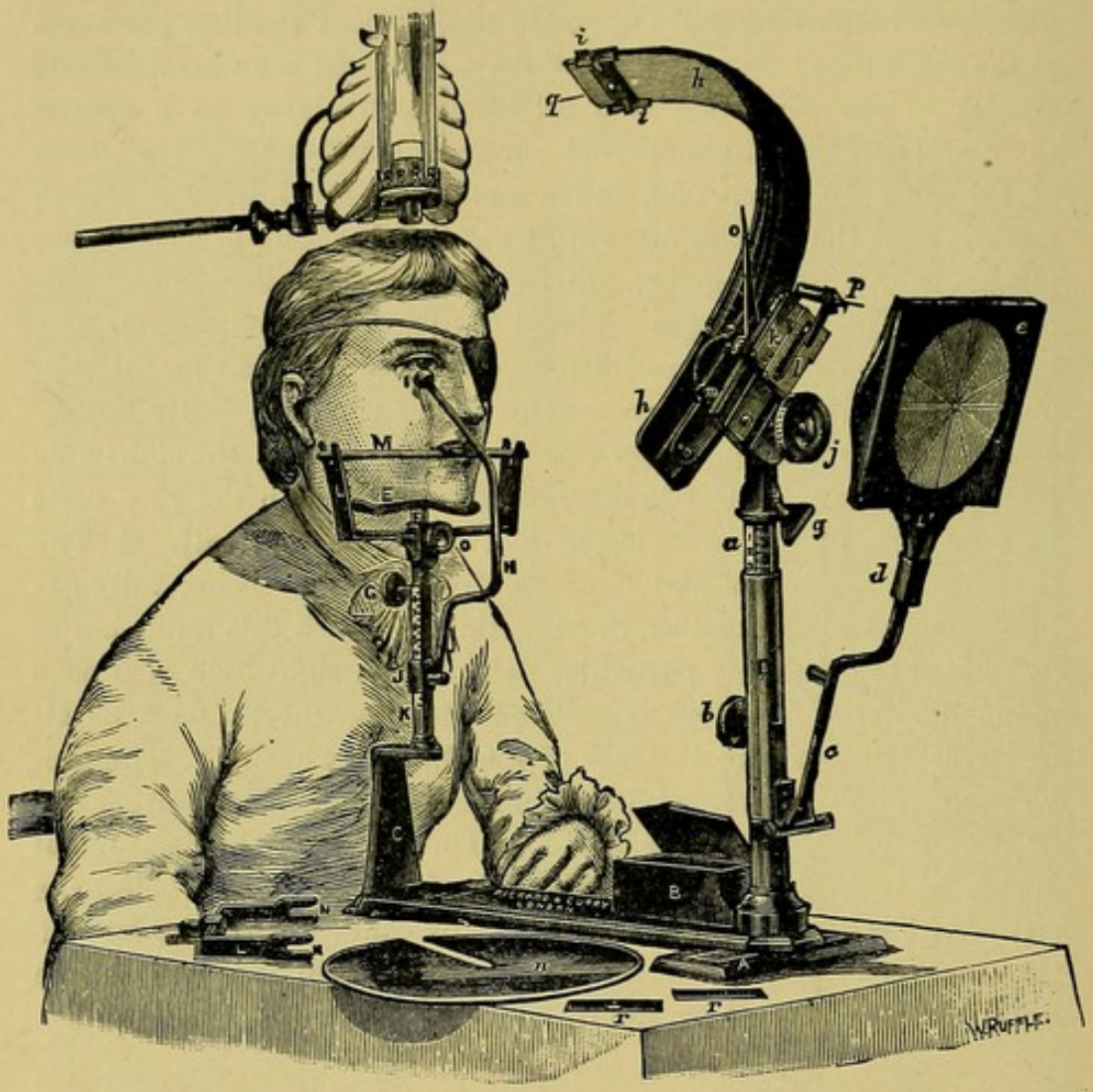
are four others, set in a separate disk, and so placed that they can be instantly put in front of, or removed away from, the sight-hole without rotating the whole series of convex or concave lenses. At

the same time that the driving-wheel propels the lenses it rotates a disk, on which at a certain aperture is indicated the lens presented at the sight-hole. On the front of the instrument is an arrangement similar to the nose-piece of a microscope, revolving on a central pivot and carrying three mirrors—one plane and one concave mirror of 10-inch focus at one end, and a small concave mirror of 3-inch focus at the other. The first two, which are set back to back in one mounting and are reversible, are for indirect examination and retinoscopy. The advantages claimed for this ophthalmoscope are, briefly: 1. A continuous series of single lenses sufficient for all ordinary purposes. 2. The provision of a few separate, easily adjustable lenses for extraordinary cases. 3. The lens in the sight-hole is always shown on the indicating disk (except in the rare cases in which one of the extra lenses just mentioned is used). 4. The numbers of the lenses and their relative positions being fully exposed on an indicating disk, the direction in which this latter has to be rotated to bring any particular lens to the sight-hole is at once made manifest. 5. There is only one driving-wheel. 6. A pupilmeter, which is set in the face of the driving-wheel. 7. The provision of two mirrors revolving on a central pivot, so that either can be at once brought into position. 8. The width of the instrument is only 1¼ inches, while the driving-wheel, being 3 inches below the sight-hole, is unimpeded in its action by contact with the face of the observer or patient. 9. Lastly, the instrument balances well in the hand, is light, and packs into a small compass.

57. Perimeters.

The McHardy Perimeter. This instrument, which is undoubtedly the most complete and accurate perimeter in use, consists of a quadrant of 30 m. radius and 75 mm. wide. This quadrant is divided into single degrees, and carries a movable slide or carriage, which is connected by clock cord to a series of pulleys. These are set in motion by a train of gear-wheels so arranged as to move a pin in proportionate ratio to the motion of the slide on the quadrant. The chart is clamped in a neat holder, which is pressed against the pin, the range of vision being registered in each meridian. The meridian is indicated by a pointer fixed to the disk in the centre of the instrument, which is divided into five degrees. The stand holds an upright bar, on which are the chin- and eye-rests; these are used to keep the patient's face and eye in a steady position, the chin-rest having a vertical adjustment.

FIG. 191.

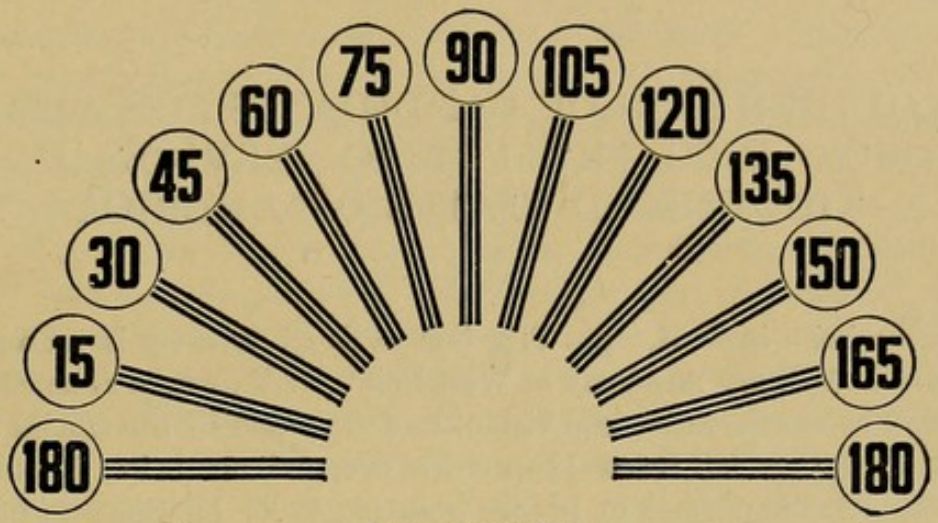


McHardy perimeter.

Another excellent and much cheaper instrument is the *Meyrowitz*. This instrument combines the most practical points of the Landolt and the Priestley-Smith perimeters. It is light and well balanced, and has the broad metal arc, with the sliding object-carrier of the Landolt and the registering attachment of the Priestley-Smith instrument. It has an adjustable double chin-rest, sliding upon an upright bar, the end of which carries a rubber plate and determines the point of fixation. The chart is fitted to a hard-rubber disk at the back of the instrument and is revolved with the arc. A stationary scale, mounted upon an upright arm, is graduated to correspond to the divisions of the arc, and is placed immediately back of the disk holding the chart. By means of this ingenious combi-

nation the exact position of the object point upon the arc and the

FIG. 192.



Astigmatic dial.

meridian of the arc itself may be pricked upon the chart by a single puncture.

58. Type for ascertaining the range of accommodation (Wall & Ochs).

REQUIREMENTS OF CANDIDATES FOR ADMISSION INTO THE PUBLIC SERVICES IN THE UNITED STATES OF AMERICA.

Commission in the Army. The *line corps of the army* is recruited from the Military Academy at West Point, N. Y., where at entrance as well as at graduation the vision, as determined by the official test types, must not fall below $\frac{15}{20}$ in either eye, and not below $\frac{20}{20}$ unless it can be made normal by proper glasses. Color blindness is not a cause for rejection, but must be noted upon the form for physical examination and the applicant so informed.

For admission into the *medical corps* of the army, errors of refraction, when not excessive and not accompanied by ocular disease, and when correctable by appropriate glasses, are not causes for rejection.

Recruiting officers are guided in the examination of applicants for *enlistment into the ranks* of the United States Army by Tripler's *Manual.* As specified in an epitome of this work, prepared by Major Charles R. Greenleaf, the following ocular defects are noted as causes for absolute rejection:

Loss of either eye.

Chronic inflammation of the lids, which may be known by their being red and swollen, with collections of more or less dried matter on the edges between and around the lashes; the ball of the eye will also be "bloodshot."

Inability to count with facility, at twenty feet distance, the black spots on the test cards. This examination requires the greatest care and patience on the part of the recruiting officer; it is made with test cards, "ten in number, with black spots arranged like those on playing-cards, and ranging from 1 to 10 on each card. The spots are circular, and each four-tenths of an inch in diameter." The recruit must be able to count them with facility at twenty feet distance. Each dot presents the same appearance, when seen by the normal eye at this distance, as a black centre three feet in diameter on a white ground at six hundred yards' distance. To use these cards, measure off a line twenty feet long on the floor of a well-

lighted room. Stand the recruit with his toes at one extremity of the line. Let an assistant, holding the pack of cards in his hands, stand with his toes at the other extremity of the line and expose successively the faces of two or three of the cards. The recruit must be able to state promptly the number of dots on each. This examination must be made with each eye separately. The examination may be varied, by showing to the recruit one of the higher numbers, such as the nine or ten card, and covering up a part of its face with another card so as to expose one or more spots at a time. The "assistant" in this case should be the recruiting-officer; and the sergeant should stand behind the recruit, covering one eye completely with a card. It is a custom to cover the eye with the hand; this is very objectionable, because, unconsciously, more or less pressure is made upon the organ, and such a sense of discomfort, as well as disorder in the circulation, produced that clearness of vision when the eye is uncovered is much interfered with; or, a designing man may take advantage of an opening between the fingers of the hand placed over his eye to see to read the cards, while the other eye may be totally defective. The applicant should stand with his face to the light, because in this position the iris is contracted and the pupil becomes so small that any defect of the cornea (or glass of the eye), which may be situated directly in front of the pupil, will so interfere with vision as to be discovered. If the light falls from behind the applicant, or he is in shadow, the iris is relaxed and the pupil dilates sufficiently to allow the rays of light to enter the eyes by the side of a defect, and vision seems to be perfect, while in reality it may be very imperfect. There is often considerable hesitation on the part of the applicant in counting the spots, which may be due to ignorance, and some of the low numbers should be presented to him. It is better to begin the examination with the right eye, and the spots on at least six cards should be counted without hesitation before it can be considered satisfactory; failing in this, the applieant should be rejected.

Prominence of the eyeballs to such an extent as to prevent the lids from closing (exophthalmos); drooping of the upper lids over the eyeballs, with inability to raise them (ptosis); adhesion of the lids to the eyeballs; scalding of the cheeks from tears, indicating closure of the tear-duct; cross-eye, or squint of the right eye, if permanent or well-marked (strabismus): are all causes for disqualification.

The following defects, if discovered, should be noted on the en-

listment papers of the recruit by the recruiting officer, and the question of rejection left to the decision of the surgeon at the depot.

A film across the white of the eye, pyramidal in shape, the base resting on or near the "sight" (pterygium).

Milky opacities on the cornea (leucoma).

Wavering and divergence, generally outward, of one or both eyes when the applicant is required to look steadily at an object, say the hand or fingers, held at a distance of six or eight inches from the face (asthenopia).

A rotary or oscillating movement of one or both eyes when looking at an object at the ordinary visual distance (nystagmus); both eyes are generally affected, and the nervous character of the disease is shown by the increased motion during the examination.

Double vision, or that condition of sight in which two images instead of one are seen when the applicant is required to look steadily at an object (diplopia).

Commission in the Navy. The *line corps of the navy* is recruited from the Naval Academy at Annapolis, Md., where a vision below $\frac{15}{20}$ in either eye is a cause for rejection. No correcting lenses may be worn at the time of the test. Normal color-perception is essential. At graduation the standard for acuteness of vision is the same as at entrance, and no correcting lenses are allowable.

Visual acuity is obtained by means of the Snellen test-types, and the Holmgren method is used for testing the color-sense.

Merchant Marine (*Masters, Mates, and Pilots*). There are no established rules for testing eyesight of the Board of Supervising Inspectors other than for color-blindness, the determination of other defects and the decision regarding the proper qualifications of each candidate being at the discretion of the local inspectors. It is generally understood, however, although not rigidly insisted upon, that in addition to normal color-perception, which is tested by Holmgren's skeins, there must be a visual acuity in each eye of $\frac{15}{20}$, as obtained by the Snellen test-types.

METHOD OF EXAMINING THE EYES OF SCHOLARS IN THE PUBLIC SCHOOLS IN CERTAIN AMERICAN CITIES.[1]

The actual tests in this method are made by the principals and teachers in the various schools, upon account of the impossibility of securing, as yet, the appointment of properly equipped medical men for this purpose. There should, however, be a supervisor, a trained oculist, with a competent corps of assistants, to whom all doubtful cases should be referred. He should also instruct the teachers regarding the manner in which they should make the tests, and should explain to them briefly the salient points of ocular hygiene.

The eyes of all the children should be tested at the commencement of the school term, and if the vision or range of accommodation of either eye be found below the standard, or if symptoms of ocular fatigue be complained of, the parents or guardian should be so informed, and further examination and treatment by an oculist insisted upon.

All that is required for examining the eyes are two charts of Snellen test-letters, one of large letters, for determining the degree of visual acuity; the other, of small type, to ascertain the power of accommodation. The practical method of using these charts is as follows:

1. *To Test the Visual Acuity.* Place the large letters in a good light twenty feet away from the scholar, and ascertain the lowest line of letters which can be read, each eye being tested separately.

2. *To Test the Range of Accommodation.* The nearest point at which the finest type (that marked 0.50 D.) can be read clearly with each eye separately should be ascertained, and should be compared with a table printed on the back of the card, showing the proper near point for a normal eye at all ages ranging from five to twenty

[1] This method of examination is practically the same as that introduced by Dr. Frank Allport some years ago, and which is now in successful operation in Chicago.

years. Brief instructions as to the manner of obtaining the accommodation should also be appended.

The superintending oculist with his assistants should be appointed by the Board of Education, and should be required to report to that body the result of the teachers' examinations. For professional reasons, great care should be exercised regarding the manner in which the parents or guardian are told to consult an oculist, and a list of the different eye dispensaries in the same district as that in which the pupil lives should be furnished them.

INDEX.

A.

Abbreviations, 17
Abduction, measurement of, 52
Abscess of lachrymal sac, 97
Accommodation, 329
  after blows, 322
  amplitude of, 50
  association with convergence, 50
  in hypermetropia, 345
  micropsia due to insufficiency of, 281
  paralysis of, 388
  in presbyopia, 361
  relative, 51
  restriction of, in dental disorders, 476
  spasm of, 277
    in myopia, 333
    tests for, 50
Adduction, measurement of, 53
Adenoma of lachrymal gland, 95
Albinism, 228
Albuminuric retinitis, 241, 457
Alum, preparation of, 515
Amaurosis, 269
  hysterical, 277
  in optic atrophy, 267
Amblyopia, 269
  after blows, 278
  alcohol in, 274, 455
  in anisometropia, 271
  in astigmatism, 271
  central scotoma in, 273
  congenital, 281
  from defective retinal images, 271
    suppression of image, 269
  in dental disorders, 476
  double central in, 274
  glasses in, 271
  in hypermetropia, 270
  hysterical, 277
  ophthalmoscope in, 272
Amblyopia in strabismus, 269
  strychnine in, 274
  tobacco in, 274, 455
Ametropia, 329
  hysteria in, 278
Amplitude of accommodation, 50
Amyloid conjunctivitis, 121, 122
Anæmia a cause of blepharitis, 86
  in corneal ulceration, 128
  optic neuritis in, 261
  pernicious, progressive, 459
    retinitis of, 244, 246
  secondary, 461
Anæsthetics, 444
Aneurism of intra-orbital vessels, 326
Angular gyrus, disease of, hemianopia in, 276
Anisometropia, 360
  amblyopia in, 271
Anterior chamber in glaucoma, 292, 294, 295, 298
    paracentesis of, 421
Aqueous humor, evacuation of, in glaucoma, 304
Arcus senilis, 151
Argyll-Robertson symptom, 472
Army, visual standard in, 535
Artificial eyes, 528
Asthenopia, 278
  accommodation, 278
  after accidents, 279
  astigmatism in, 279
  causes of, 279
  fifth-nerve in, 279
  headache in, 278
  hypermetropia in, 279, 347
  muscular, 278
    in myopia, 332
    treatment of, 279
Astigmatism, 351
  after blows, 183
    extraction of cataract, 209
    operations, 353

Astigmatism, amblyopia in, 271
asthenopia in, 279
in cataract, 192
cornea in, 352
determination of, by ophalmoscope, 73
by shadow-test, 76, 78
disk in, 355
focal interval in, 352
image in, 355
irregular, 352
lenses in, 355
lens in, 352
ophthalmometer in measuring, 54
ophthalmoscope in, 355
principal meridians in, 352
regular, 352
retinoscopy in, 355
symptoms of, 354
tests for, 355
Atropine, 520
action of, 386
in hypermetropia, 349

B.

Bacillus of Weeks, 108
Bandages, 526
Basedow's disease, 473
Belladonna fomentations, 523
"Black eye," 321
Blepharitis, 85
after measles, 452
anæmia a cause of, 86
causes of, 86
epiphora a result of, 86
measles a cause of, 86
scrofula a cause of, 86
sequelæ of, 86
slitting of canaliculus in, 87
symptoms of, 85
treatment, of, 87
types of, 85
Blepharospasm, 127
Blindness from exposure to light, 124
red-green, 284
Bloodvessels of eyeball, 39
of retina, 65, 67
appearance of, 68
obstruction of, 65
Boric acid, 516
Brain, involvement of, in glioma, 315
syphilis of, 448
Brain, tumors of, in ocular paralysis, 389
optic neuritis in, 260
Bright's disease in retinitis, 241
Buller's shield, 103
Buphthalmos, 150

C.

Canaliculus, Bowman's operation on, 407
obstruction of, 96
slitting the, 407
in blepharitis, 87
Cancer, rodent, of eyelids, 90
treatment of, 92
Canthoplasty, 404
Capsulitis after extraction of cataract, 208
Capsulo-pupillary membrane, 163
Carbolic-acid lotion, 517
Carbon, bisulphide of, 456
Cardiac disease in retinitis, 247
Caruncle, after treatment of strabismus, 376
papilloma of, 311
tumors of, 311, 312
Cataract, 191
after choroiditis, 197
disease of vitreous, 197
intraocular tumors, 197
iridocyclitis, 197
retinitis pigmentosa, 197
serous cyclitis, 171
ulceration of cornea, 196
amblyopia after extraction of, 271
astigmatism in, 192
in children, 200
choroiditis as a cause of, 192
ciliary body in, 192
complicated, 197
concussion, 209
congenital, 193, 201
consistence of, 192
cortical, 192, 198
dotted, 193
in detachment of retina, 197
diabetes in, 191
diagnosis of, 197
discission of, 203, 441
drugs as a cause of, 192
etiology of, 191
examination of, by focal illumination, 198
extraction of, 432

Cataract, extraction of, after-treatment of, 438
astigmatism after, 209
capsulitis after, 208
causes of failure after, 206
complications during, 438
conical section in, 436
cyclitis after, 208
dacryo-cystitis in, 206
galvano-cautery after, 207
glasses after, 209
hemorrhage after, 181, 206
hypermetropia after, 209
incarceration of iris after, 208
iritis after, 207
keratitis after, 208
lens in, 203
membrane in pupil after, 207
modified linear, 432, 434
by old flap method, 436
panophthalmitis after, 207
preliminary iridectomy in, 434
prolapse of iris after, 208
shield after, 439
by short flaps, 435
sight after, 208
simple linear, 434
by suction, 443
suppuration after, 206
treatment of, 206
focal illumination in, 198–200
following injury, 209
from diabetes, 458
glass-blowing in, 192
glaucoma complicating, 197, 308
hard, 193
heredity in, 192
immature nuclear, 198
incipient, 198
lamellar, 194, 200, 209
teeth in, 478
light perception in, 198
loss of sight in, 198
mixed, 193
Morgagnian, 202
myopia in, 198
nephritis in, 192
nuclear, 192
operations after, 440
for, 203
iritis in, 160
partial, 191
perception of light in, 198
polar, anterior, 196
posterior, 196, 200
Cataract, polyopia in, 198
primary, 197
prognosis of, 202
projection of light in, 198
pupil in, 198
pyramidal, 195
rachitis in, 192, 194
removal of, by curette, 204
by suction syringe, 204
secondary, 197
in cyclitis, 165
iritis in, 160
senile, erythropsia after, 281
skin affections in, 192
soft, 192
symptoms of, 197
traumatic, 187, 189, 210
glaucoma in, 210, 309
treatment of, 210
treatment of, 203
zonular, 194, 200
teeth in, 194
Catarrh of conjunctiva, 122
spring, 121
Cavernous sinus, thrombosis of, 323
Cellulitis of orbit, 322
Central nervous system, disease of, 468
Cerebral disease, optic neuritis in, 255
tumor, papillitis in, 468
Chalazion, 88
causes of, 88
symptoms of, 88
treatment of, 89
Chancre of eyelids, 92, 311, 447
Chiasma, diseases of, hemianopia in, 275
optic neuritis in, 261
tumor of, optic atrophy in, 267
Chicken-pox, 452
Choked disk, 255, 256
Chorea in retinitis, 247
Choroid, appearance of, in health, 214
atrophy of, 215
complete, 218
partial, 218
signs of, 216, 217
superficial, 218
colloid disease of, 219
coloboma of, 228
congestion of, 227
diseases of, 213

Choroid, diseases of, after blows, 227
hemorrhage, 227
clinical forms of, 221
in myopia, 213
opthalmoscopic signs of, 215
pigment in, 213
retina in, 213
in diseases of vitreous, 286
elastic lamina of, 220
hemorrhage of, 180, 182, 220
miliary tuberculosis of, 219
in myopia, 334
nævus of, 328
pigmentation of, after albuminuric retinitis, 227
in pyæmia, 454
rupture of, 181, 219
sarcoma of, 316
liver in, 317
structure of, 214
syphilis of, 227, 448
tubercular growths of, 227, 462
Choroiditis after infection, 226
pyæmia, 226
anomalous forms of, 226
anterior, 168
atrophy of optic nerve in, 222
cataract after, 197
as a cause of cataract, 192
central senile, 224
disseminata, 221, 223
exudation into vitreous in, 226
from meningitis, 226, 453
thrombosis of orbital veins, 226
haze of vitreous in, 223
iritis in, 160, 223
metastatic, 226, 476
myopia in, 223
panophthalmitis after, 226
posterior staphyloma in, 224
pseudo-glioma after, 226
recent, 218
in serous cyclitis, 170
suppurative, 226
syphilitic, 218, 222
Tays', 226
treatment of, 223
Choroido-retinitis in diseases of vitreous, 288
Cilia, misplaced, 119
treatment of, 121
electrolysis in, 121
Ciliary body in cataract, 192
in glaucoma, 300
Ciliary body, inflammation of, after injury, 172
sarcoma of, 316
in serous cyclitis, 170
in sympathetic ophthalmia, 173
syphilis of, 448
congestion, 41, 153
in serous cyclitis, 171
muscle in hypermetropia, 345
in myopia, 338
paralysis of, after blows, 182
nerves, 173
in glaucoma, 298
region, 165, 167
diseases of, 165
staphyloma, 169
Circumcorneal congestion, 153
Cocaine, 518
action of, 386
Cold, 525
Coloboma of choroid, 228
of iris, 163
of lens, 212
Color-blindness, 283, 479
acquired, 283
confusion colors in, 284
congenital, 283
detection of, 284
heredity in, 283
Holmgren's test for, 481
lantern-test for, 500
new wool-test for, 495
in optic atrophy, 265
partial, 283
Thomson's test for, 482
total, 283
Color perception, tests for, 57
sense, tests for, 487
Compresses, 525
Concave mirrow in shadow-test, 76, 78
Conical cornea, 149
Conjunctiva, 37
after chicken-pox, 452
measles, 452
amyloid disease of, 122
burns of, 184
cauliflower warts of, 31
chemosis of, in cellulitis of orbit, 322
cysts of, 313, 314
diphtheria of, 451
diseases of, 101
in eczema of face, 110
effect of electric light on, 124

Conjunctiva, epithelioma of, 314
in erysipelas, 110
external examination of, 37
fibro-fatty tumors of, 313
foreign bodies in, 184
in glaucoma, 294
hemorrhage from, 108
in whooping-cough, 453
in herpes zoster, 110
in leprosy, 466
lupus of, 311
lymphoma of, 109
in measles, 110
moles of, 313
pemphigus of, 123
in rupture of eyeball, 180
scalds of, 184
scarlet fever in, 451
shrinking of, 122
smallpox of, 450
spring catarrh of, 122
syphilis of, 447
tubercle of, 92
tuberculosis of, 311
treatment of, 311
wounds of, 323
penetrating, 323
xerosis of, 124
Conjunctivitis, 101
acute contagious, zinc chloride in, 109
amyloid, 121
caruncle in, 121
catarrhal, 107
acute, 107
chronic, 121
croupous, 111
diptheritic, 111
antitoxin in, 113
treatment of, 111
epidemic, 108
treatment of, 108
follicular, 110
from drugs, 122
intense light, 124
gonorrhœal, 464
granular, 113
as a cause of keratitis, 132
enlargement of papillæ in, 113
expression in, 117
galvano-cautery in, 117
jeguirity in, 120
nitrate of silver in, 117
opacity of cornea in, 118
prevention of, 116
Conjunctivitis, granular, results of, 117
roller forceps in, 117
treatment of, 116
lachrymal, 121
marginal, 131
membranous, 111
corneal ulceration in, 111
nodosa, 123
Parinaud's, 109
purulent, 101
cold applications in, 108
corneal ulceration in, 103
gonococcus in, 101
to inspect cornea in, 394
nitrate of silver in, 105
protargol in, 105
treatment of, 103
rheumatic, 110, 463
simple acute, 107
Constipation in diseases of vitreous, 289
Convergence, accommodation associated with, 50
insufficiency of, in myopia, 332
in strabismus, 375
Copper, sulphate of, 514
Coquelles, 528
Coredialysis, 181
Cornea, 42
abrasions of, 183
hypopyon in, 164
treatment of, 184
abscess of, 134
after paralysis of fifth nerve, 474
anæsthesia of, in glaucoma, 298
in astigmatism, 352
blisters on, 132
bullæ of, 183
burns of, 184
cauterization of, 422
conical, 149
concave glasses in, 150
operations for, 423
detection of irregularities in surface of, 42
in disease of orbit, 323
diseases of, 125
effect of quinine lotions on, 126
febrile herpes of, 136
fluorescence of, 126
foreign bodies in, 183
detection of, 60
removal of, 420
in glaucoma, 292

Cornea, hypopyon ulcer of, section for, 422
inflammation of, 125
cyclitis, 143
diffuse, 142
filamentary, 136
interstitial, 142
relapses in, 146
results of, 145
treatment of, 146
iritis in, 143
in ophthalmitis, 176
oyster shuckers', 137
parenchymatous, 142
secondary glaucoma in, 146
to other diseases, 148
superficial punctate, 136
symptoms of, 125
syphilitic, 142
treatment of, 137
injury of, iritis in, 184
inspection of, in purulect conjunctivitis, 394
involvement of, in glaucoma, 149
nutrition of, 125
opacities of, 126
congenital, 149
in granular conjunctivitis, 118
in myopia, 339
results of, 126
treatment of, 126
calomel, 126
electrolysis, 126
massage, 126
tattooing, 126
transplantation, 126
yellow oxide of mercury, 126
perforation of, secondary glaucoma after, 308
punctate, deposits on back of, 171
scalds of, 184
syphilis of, 448
transverse calcareous film of, 150
ulcers of, 125, 128
action of lead on, 455
acute infective, 133
serpiginous, 133
anæmia in, 128
cataract after, 196
causes of, 125
chronic serpiginous, 132
Cornea, ulcers of, crescentic, 132
dendritic creeping, 136
exophthalmic goitre as a cause of, 136
in facial palsy, 474
from exposure, 136
in Graves' disease, 475
in herpes zoster, 474
hypopyon in, 133
iridectomy in, 141
lymphatic, 128
marginal, 128
pericorneal injection in, 127
phlyctenular, 128, 129
pustular, 128, 131
recurrent vascular, 131
relapsing bullous, 132
rodent, 133
strumous, 128
treatment of, 137
atropine in, 141
cautery in, 140
eserine in, 141
heat in, 139
incision in, 140
seton in, 139
yellow oxide of mercury in, 138
vesicles of, 136
wounds of, 186, 189
Corneal opacities, examination of, 58–60
reflex, ophthalmoscope in study of, 71
Credé's method of prevention of ophthalmia neonatorum, 106
Crus cerebri, disease of, 472
Cyclitis after extraction of cataract, 208
in corneal inflammation, 143
in diseases of vitreous, 289
with diseases of vitreous and keratitis punctata, 170
purulent traumatic, 172
in relapsing fever, 453
serous, 170
anterior chamber in, 170
cataract after, 171
choroiditis in, 170
ciliary body in, 170
congestion in, 171
etiology of, 171
glaucoma in, 170
gout in, 171
iridectomy in, 172

Cyclitis, serous, iritis in, 170
myopia in, 171
phthisis in, 171
pupil in, 171
synechiæ in, 170
tension in, 170
treatment of, 172
atropine in, 172
vitreous in, 170
syphilitic, 447
Cycloplegia, 388
after diphtheria, 451
with mydriasis, 388
Cysticercus cellulosæ, 289, 466
Cysts of conjunctiva, 313, 314
dermoid, of eyeball, 313
Meibomian (*see* Chalazion).
pellucid, of eyelids, 89

D.

Dacryo-adenitis, 94
acute, 94
causes of, 94
chronic, 94, 97
cold in, 94
mumps in, 94
rheumatism in, 94
septicæmia in, 94
syphilis in, 94
treatment of, 94
poultices in, 94
Dacryocystitis in extraction of cataract, 206
in new-born infants, 100
Dacryoliths, 96
Dacryops, 314
Day-blindness, 281
Diabetes, 458
in cataract, 191
retinitis in, 244
Diagnosis of cataract, 197
Dial, astigmatic, 357
Diarrhœa in keratomalacia, 136
Digestion, irregularities of, asthenopia of, 280
Diphtheria, 451
convergent strabismus after, 451
of conjunctiva, 451
cycloplegia after, 451
extra-ocular muscles after, 451
Diplopia, 379
binocular, 379
causes of, 380
monocular, 379
Diplopia in myopia, 333
in strabismus, 368
tests for, 380
Discission operation, 441
Disk in astigmatism, 355
Distichiasis, 119
Duboisine, 521

E.

Echinococcus, hydatid, 467
Ectropion, 400
operations for, 400
Argyll-Robertson's, 401
Kuhnt's, 400
Snellen's, 400
Eczema, marginal, of eyelids, 86
Electrolysis for hair-follicles, 399
Emphysema of orbital cellular tissue, 321
Enophthalmos, 38, 321
Entozoa, 466
Entropion, 118
operation for, 395
organic, 395
spasmodic, 395
Enucleation, 416
after foreign bodies, 189, 190
Epicanthus, 93
Epilation, 393
Epiphora, 94
causes of, 95
in facial palsy, 474
result of blepharitis, 86
Episcleral tissue, diseases of, 165
Episcleritis, 132, 165
iritis in, 166
phlyctenulæ in, 166
rheumatism in, 463
Epistaxis in diseases of vitreous, 289
Epithelioma of conjunctiva, 314
Erysipelas, 476
of conjunctiva, 110
in orbital disease, 321
Erythropsia, 281
fasting a cause of, 281
senile cataract after, 281
Eserine, 522
action of, 386
Esophoria, 52
in hypermetropia, 350
prism exercise in, 351
Ethmoiditis, 476
Ethmoid sinus, distention of, 325
Eucaine, 522

Evisceration, 418
Examination, external, of conjuctiva, 37
of eye, 37
of iris, 43, 58, 59, 60
of lens, 43, 59, 60
of lids, 37
of fundus by ophthalmoscope, 74
Exanthemata, optic neuritis in, 261
in phlyctenular keratitis, 124
Exciting eye, 173
Exophoria, 52
prism exercise in, 350
Exophthalmic goitre, 475
as a cause of corneal ulceration, 136
Exophthalmos, 37
in goitre, 475
Exostoses, ivory, 325
Eye, examination of deeper media, 60
by focal light, 58–60
by lateral illumination, 58–60
by oblique light, 58–60
superficial media of, 58–60
Eyeball, abscission of, 417
bloodvessels of, 39, 40, 42
burns of, 184
dermoid cyst of, 313
enlargement of, 37
excision of, 416
foreign bodies in, 187
gumma of, 313
injuries of, 180
contusion and concussion, 180
gunshot, 186, 189
treatment of, 186
optic neuritis after, 183
without rupture, 181
prognosis of, 182
treatment of, 183
mobility of, 45
perforating wound of, iritis in, 160
result of blows on, 180
retraction of, 38
rupture of, 180
conjunctiva in, 180
shrinking after, 180
treatment of, 180
scalds of, 184
tension of, 46
after blows, 182
estimation of, 46, 47
Eyeball, tumors of, enucleation in, 315
wounds of, 183
penetrating, 186, 189,
treatment of, 186
Eyelids, chancre of, 92, 447
diseases of, 85
eversion of upper, 393
lupus of, 91
marginal eczema of, 86
operations on, 393
van Millingen's, 399
pellucid cysts of, 89
rodent cancer of, 90
syphilis of, 447
ulcers of, 90
warty formations on, 89
wounds of, 323
penetrating, 323
Eye muscles, external, balance of, 51
nomenclature of, 51
test for, 51

F.

Facial nerve, paralysis of, 474
Far-point 330
Fifth nerve, neuralgia of, in ophthalmitis, 176
paralysis of, 474
Fistula of lachrymal sac, 97
Flags, use of, in testing color-sense, 488
Fluorescine, 523
Focal illumination, 58–60, 184
Focus, conjugate, 331
Fovea centralis, 68, 230
Frontal sinus, distention of, 325
treatment of, 325
Fundus, examination of, by ophthalmoscope, 74

G.

Glasses, protective, 528
Glaucoma, 291
absolute, 295
acute, 291, 294
symptoms of, 294
after influenza, 453
anterior chamber in, 292, 294, 295, 298
atrophy of retina in, 294
blindness in, 294
cataract in, 197, 308

Glaucoma, chronic, 291
symptoms of, 292
ciliary body in, 300
nerves in, 298
complicating cataract, 308
conjunctiva in, 294
cornea in, 292, 294, 295
anæsthesia of, 298
corneal involvement in, 149
excavation of optic nerve in, 296
fifth nerve in, 302
filtration angle in, 300
scar in, 305
general and diathetic causes, 302
gout in, 302, 465
halos, 292
heart disease in, 302
hemorrhage in, 181, 310
hypermetropia in, 291
infantile, 150
inflammation in, 293
iridectomy for, 425
lens in, 293, 298, 301
lids in, 294
ligamentum pectinatum in, 300
loss of sight in, 292, 294, 295
malignum, 308
mechanism of, 299
Brailey's theory of, 301
Smith's theory of, 301
Weber's theory of, 301
in metastatic tumors, 317
neuralgia in, 294, 467
operations for, atropine in, 308
diet in, 308
indications, 305, 306
prognosis of, 306
sleep in, 308
in ophthalmitis, 176
of optic nerve in, 294
pain in, 294, 295
paralysis in, 302
perforation of vessels in, 292, 295
permanent, 296
premonitory stage in, 292
presbyopia in, 292
primary, 291
pulsation of vessels in, 293
pupil in, 292, 294, 295, 298
remittent, 294
retinal vessels in, 297
sclerotic in, 291
sclerotomy for, 430
Glaucoma, secondary, 291, 308
acute, 308
after detached retina, 309
dislocation of lens, 309
intra-ocular tumors in, 309
iritis, 157
hemorrhage into eye, 309
perforations of cornea, 308
traumatic cataract, 309
chronic, 308
in corneal inflammation, 146
in serous cyclitis, 170
simple, 293
symptoms, explanation of, 295
subacute, 291, 293
symptoms of, 294
tension in, 292, 294, 295
in traumatic cataract, 210
treatment of, 303
cocaine in, 304
eserine in, 303, 308
evacuation of aqueous humor in, 304
iridectomy in, 303
leeching in, 304
pilocarpine in, 303, 308
puncture of sclerotic in, 304
tumors in, 301
vessels of retina in, 297
vision in, 292, 294, 295
visual field in, 292, 295
Glioma of optic nerve, 315
of retina, 315
Gonorrhœal rheumatism, 463
Gout, 465
in diseases of vitreous, 289
in glaucoma, 302
in iritis, 159
in scleritis, 166
in serous cyclitis, 171
Graefe's sign, 475
Graves' disease, 475
Gumma of eyeball, 313
intracranial, optic neuritis in, 261
of iris, 320
of orbit, 324
Gummatous scleritis, 168
Gunshot injuries, 186, 189

H.

HEAD, injuries of, in ocular paralysis, 389
Hearing, test for, in railway employés, 488

Heart disease, 461
in glaucoma, 302
pulsation of retinal vessels from, 461
Heat, 525
Hematropine, 522
Hemeralopia, 281
in scurvy, 460
Hemianopia, 275
for colors, 277
crossed, 277
in detachment of retina, 275
double, 277
fixation-point in, 275
in disease of angular gyrus, 276
of chiasma, 275
of occipital lobe, 276
of pupillary reaction in, 276
of tract, 276
hysterical, 277
line of separation in, 275
nasal, 277
optic disk in, 277
in retinal hemorrhage, 275
temporal, 277
transient, 467
with hemiplegia, 277
Hemiplegia with hemianopia, 277
Herpes of cornea, 136
zoster, 474
of conjunctiva, 110
Heterophoria, 52, 376
prism in, 376
Maddox rod in, 377
Holocaine, 522
Hydrocephalus, 470
Hydrophthalmos (*see* Buphthalmos).
Hypermetropia, 344
accommodation in, 345
acquired, 346
after extraction of cataract, 209
amblyopia in, 270
asthenopia in, 279, 347
atropine in, 349
axial, 344
ciliary muscle in, 345
convergent strabismus in, 348
convex lenses in, 346, 348
determination of, by ophthalmoscope, 71
by shadow-test, 76, 78
esophoria in, 350
glaucoma in, 291
images in, 345
latent, 348
Hypermetropia, manifest, 348
ophthalmoscope in, 350
in strabismus, 371
symptoms of, 347
treatment of, 348
Hyperphoria, 52
Hypertrophy of lachrymal gland, 95
Hyphæma, 153
Hypopyon, 153
in corneal ulceration, 133
in iritis, 159
treatment of, 140
ulcer of cornea, section for, 442
Hysteria, 277
in ametropia, 278
anæsthesia of retina in, 277
in asthenopia, 278
contraction of visual field in, 277
lachrymation in, 277
ocular paralysis in, 390
photophobia in, 277
prognosis in, 278
pupil in, 278
spasm of accommodation in, 277

I.

Images, 23, 328, 329, 334
in astigmatism, 355
crossed, 367
false, in strabismus, 368
in hypermetropia, 345
retinal, 31
in strabismus, 365
suppression of, 270, 373
Inflammation, sympathetic, 173
Influenza, 453
Infraduction, measurement of, 53
Intracranial disease, optic neuritis in, 261
syphilitic disease, 469
Intra-ocular hemorrhage, glaucoma after, 309
tumors, detection of, 60
Iridectomy in corneal ulceration, 141
in glaucoma, 303, 425, 427
hemorrhage after, 181, 430
in interstitial keratitis, 147
in iritis, 162
preliminary, in cataract extraction, 434
in serous cyclitis, 172
Irideremia, 163

Iridochoroiditis, 226
chronic serous, 170
plastic, 160
in sympathetic inflammation, 176
Iridodesis, 425
Iridocyclitis, cataract after, 197
gouty, 465
traumatic, 172
Iridoplegia, 387
reflex, 387, 471
Iridotomy, 427
Iris, 43
absence of, 163
artificial pupil, operation for, 424
cleft in, 163
coloboma of, 163
detachment of, 181
in diabetes, 459
diseases of, 153
examination of, 58–60
external examination of, 43
foreign bodies in, 187
gumma of, 320
incarceration of, after extraction of cataract, 208
iridectomy for glaucoma, 425
iridodesis, 425
iridotomy, 427
operations on, 424
paralysis of, after blows, 182
prolapse of, after extraction of cataract, 208
treatment of, 190
sarcoma of, 319
syphilis of, 447
tremulous, 181
tubercle of, 320
wounds of, 186
Iritis, 153
acute, 158
after cataract operations, 160
corneal abrasions, 160
extraction of cataract, 207
influenza, 453
perforating wounds, 160
smallpox, 450
atropine in, 154, 155
causes of, 153, 158
gout, 159
injuries, 160
rheumatism, 159
syphilis, 158
in choroiditis, 160, 223
chronic, in children, 160
Iritis in corneal inflammation, 143
ulcers, 161
in deep-seated diseases of eye, 161
for dental disorders, 476
diagnosed from glaucoma, 292
in diseases of vitreous, 160
duration of, 156
exudation in, 153
in episcleritis, 166
examination of iris in, 58–60
gonorrhœal, 464
gout in, 465
hyphæma in, 153
hypopyon in, 153
in injury of cornea, 184
intra-uterine, 164
iridectomy in, 162
opacities in, 161
pain in, 156
in panophthalmitis, 160
pupil in, 154
relapses in, 157
results of, 156
rheumatism in, 463
in seconday cataract, 160
secondary glaucoma after, 157
serous, 155
cyclitis, 170
suppurative, 160
in sympathetic ophthalmia, 153
tension in, 154
traumatic, 160, 172
treatment of, 163
treatment of, 161
tubercular, 160
in wounds of eyeball, 160
of lens capsule, 160
Irritation, sympathetic, 173

J.

Jequirity, 524
in granular conjunctivitis, 120

K.

Keratitis (*see* Corneal Inflammation, 128 *et seq.*).
after extraction of cataract, 208
measles, 452
whooping-cough, 452
interstitial, iridectomy in, 147
marginal, 131
punctata, 148, 170
in ophthalmitis, 178

Keratitis, syphilis in, 147
Keratomalacia, 135
diarrhœa in, 136
treatment of, eserine in, 141
Kidney disease, 457

L.

Lachrymal abscess, 97
symptoms of, 97
treatment of, 97
conjunctivitis, 121
disease as a cause of conjunctivitis, 121
fistula, 97
gland, adenoma of, 95
after mumps, 452
diseases of (*see* Dacryo-adenitis).
extirpation of, 99, 410
hypertrophy of, 95
neoplasms of, 95
sarcoma of, 95
tumors of, 324
obstruction from nasal disease, 476
sac, distention of, 97
excision of, 99
tumors of, 315
Lachrymation, 94
Lamellar cataract, 194, 200
Lamina cribrosa, 67
in glaucoma, 296
Lantern in color-blindness, 500
Lateral illumination, 58–60
Lead lotion, 514
Lead-poisoning, 455
optic neuritis in, 261
Leeching, 525
Lens in accommodation, 329
anterior force of, 195
in astigmatism, 352
capsule of, 191
coloboma of, 212
cortex of, 191
dislocation of, 181
congenital, 212
secondary glaucoma after, 309
equation of, 193
examination of, 59, 60
external examination of, 43
extraction of, for cataract, 203
foreign bodies in, 187
in glaucoma, 293, 298, 301
gradual absorption of, 203
in myopia, 337
Lens, nucleus of, 191
opacity of, 181, 191
removal of, in myopia, 343
senile changes in, 191
wounds of, 187, 189
Lenses, 18, 20
in astigmatism, 355
bifocal, in presbyopia, 363
convex, in hypermetropia, 346
decentration of, 27
numeration of spectacle, 32
principal axis of, 21
focus of, 21, 23
prismatic effect of decentring, table showing, 27
refractive index of, 18
secondary axis of, 21
Lenticular opacities, examination of, 58–60
Leprosy, 466
Leucocythæmia, 459
retinitis in, 244
Leucoma, 126
Leukæmia, retinitis of, 246
Lids, 37
chancres of, 311
external examination of, 37
in glaucoma, 294
nævus of, 328
polypoid growths of, 314
syphilitic inflammation of, 311
tumors of, 314
ulcers of, 311
Ligament, suspensory, rupture of, 181
Ligamentum pectinatum in glaucoma, 300
Lippitudo, 86
Locomotor ataxia, 449, 471
ocular paralysis in, 389
optic atrophy in, 266
pupil in, 388
Lupus of conjunctiva, 311
of eyelids, 91
Lymph-nodules in iritis, 158
Lymphoma of conjunctiva, 109

M.

Macula, lesions of, after injuries, 181
lutea, 67, 230
Maddox rod, 51
in color-blindness, 507
in heterophoria, 377

Maddox rod in strabismus, 375
Malaria, 453
Malingering, 29, 282
Marines, visual standard for, 537
Measles, 452
  a cause of blepharitis, 86
  in phlyctenular keratitis, 129
Megalopsia, 281
Megrim, 461, 467
  diagnosed from glaucoma, 292
Meibomian cyst (*see* Chalazion).
    removal of, 393
  gland, diseases of, 88
Meningitis, 469
  epidemic cerebro-spinal, 453
  optic neuritis, 469
Mercury, preparations of, 514
Micropsia, 281
  due to insufficiency of accommodation, 281
  in retinitis, 241, 281
Migraine, ophthalmoscopic, 383
Miosis, 386
  paralytic, 387
Mirrors, concave, in shadow-test, 76, 78
  plane, in shadow-test, 76, 79, 82
Mobility of eye, 45
Molluscum contagiosum, 90
Morgagnian cataract, 202
Motor disorders, 471
Mucocele, 97
  treatment of, 98
    curative or operative, 98
    palliative, 98
    by probing, 99
Mumps, 452
  in dacryo-adenitis, 94
Muscæ volitantes, 281
Muscles, action of mydriatics on, 386
    of myotics on, 386
  conjugate, 379
  extra-ocular, abducting, prism, 378
    adducting prism, 378
    paralysis of, 365
  intra-ocular, 385
    physiological outlines of, 386
  paralysis of external recti, 381
    oculo-motor, 383
    superior oblique, 381
  wounds of, 323
Muscular paralysis in whooping-cough, 453
Myelitis, papulitis in, 468
Mydriasis, 386
  cycloplegia with, 388
  paralytic, 387
  spasmodic, 387
Myopia, 329
  after blows, 183
  asthenopia in, 332
  axial, 329
  in cataract, 198
  causes of, 338
  choroid in, 334
  choroiditis in, 223
  ciliary muscle in, 338
  crescent in, 336
  of curvature, 343
  detachment of retina in, 337
  determination of, by ophthalmoscope, 71
    by shadow-test, 76, 78
  diplopia in, 333
  in diseases of choroid, 213
    of vitreous, 289
  heredity in, 338
  images in, 331
  insufficiency of convergence in, 332
  lens in, 337
  muscæ in, 281, 333
  objecive signs of, 333
  opacities of cornea in, 339
  ophthalmoscope in, 333
  presbyopia in, 337
  prism exercise in, 342
  retinoscopy in, 334
  sclera in, 333
  in serous cyclitis, 171
  spasm of accommodation in, 333
  staphyloma in, posterior, 336
  strabismus in, 332
  symptoms of, 331
  tenotomy in, 342
  treatment of, 339
  vitreous in, 337
Myopsia, detachment of retina in, 239

N.

Nævus, 328
Nasal duct, obstruction of, 96
    naso-pharyngitis in, 96
  probing of, 407
  stricture of, 96
    incision of, 408
      scarlet fever in, 97
      smallpox in, 97

Nasal duct, incision of stricture of, syphilis in, 96
stye in, 99
treatment of, 98
Nasopharyngitis in obstruction of nasal duct, 96
Navy, visual standard in, 537
Near-point, 331
Nebula, 126
Nephritis in cataract, 192
Nerves, paralysis of, fourth, 381
sixth, 381
third, 379, 381
recurrent, paralysis of, 473
Neuralgia of fifth nerve, 467
in glaucoma, 294
Neuritis, retro-ocular, amblyopia in, 272
Neuro-retinitis in mumps, 452
Night-blindness, 249, 280
bacillus xerosis in, 280
conjunctiva in, 280
during fasting, 280
from moonlight, 280
in retinitis, 241
in sailors, 280
in soldiers, 280
treatment of, 281
Nose, diseases of, 476
in tumors of orbit, 326
Nyctalopia, endemic, 280
scurvy, 460
Nystagmus, 391, 473

O.

Oblique illumination, 58–60
Occipital lobe, disease of, hemianopia in, 276
palsies, faradization in, 390
Ocular paralysis, causes of, 388
in hysteria, 390
injuries of head in, 389
in locomotor ataxia, 389
rheumatism in, 389
syphilis in, 389
treatment of, 390
tumors of brain in, 389
Oculo-motor paralysis, syphilis in, 448
Onyx, 134
Opacities in media, detection of, 69
Opaque nerve-fibres, 231
Ophthalmia (*see* Conjunctivitis).
neonatorum, 108
prevention of, 108
Ophthalmia, sympathetic, 173
accommodation, 174
blindness in, 176
dangerous zone in, 174
foreign bodies in, 174
iritis in, 174
tumors in, 174
tarsi (*see* Blepharitis).
Ophthalmitis, enucleation in, 177
glaucoma in, 176
inflammation of cornea in, 176
lens in, 176
neuralgia of fifth nerve in, 176
neuro-retinitis in, 177
punctate keratitis in, 178
sympathetic, in diseases of vitreous, 289
synechiæ in, 176
Ophthalmometer, description of, 53
in measuring corneal astigmatism, 54
Ophthalmoplegia externa, 384
interna, 388, 390
Ophthalmoscope, 530
determination of astigmatism by, 73, 355
hypermetropia by, 71, 350
myopia by, 71, 333
refraction by, 71
examination of fundus by, 74
how to use, 61
in study of corneal reflex, 71
Ophthalmoscopic examination, 60
dilatation of pupil in, 64
direct method, 61, 68
indirect method, 61, 68
Optic atrophy associated with neuralgia, 467
in heart disease, 461
in hydrocephalus, 470
in insular sclerosis, 473
paralysis of insane in, 266
pupils in, 264
visual fields in, 264, 267
disk (*see* Optic Nerve).
appearance of, 65
foramen, fracture of, 267
nerve, atrophy of, 254, 262
after fracture of optic canal, 267
hemorrhage into nerve-sheaths, 267
intracranial disease, 265
retinitis, 237
tumors of orbit, 267

Optic nerve, clinical aspects of atrophy of, 263
color-blindness in, 265
consecutive, 258
in disease of cord, 265
in glaucoma, 294
in locomotor ataxia, 266
in paralysis of insane, 266
post-papillitic, 258, 263
primary, 254, 263
pupils in, 264
sclerosis in, 266
in tumors of chiasma, 267
varieties of, 263
visual fields in, 264
with single amaurosis, 267
in diabetes, 459
excavation of, in glaucoma, 296
in glaucoma, 293
glioma of, 315
in hemianopia, 277
in orbital disease, 323
sheath of, 254
structure of, 254
syphilis of, 448
tumors of, 324
wounds of, penetrating, 323
neuritis, 254
after influenza, 453
injuries, 183
measles, 452
anæmia in, 261, 460
ascending, 254
brain tumors in, 260
in cerebral disease, 255
choked disk in, 255
descending, 254
in disease of orbit, 260
exanthemata in, 261
in erysipelas, 476
from alcohol, 455
bisulphide of carbon, 456
lead-poisoning, 455
quinine, 457
tobacco, 456
hemorrhage from stomach in, 261
intracranial disease in, 261
lead-poisoning in, 261
in malaria, 453
meningitis in, 262, 453, 469
ophthalmoscopic signs of, 256
renal disease in, 260, 457
retro-bulbar, 261
sight in, 259
Optic neuritis, suppression of menses in, 261
syphilis in, 260, 261
theories of prevention of, 255
tuberculosis in, 260
tract, disease of, hemianopia in, 276
neuritis in, 261
Optical outlines, 17
Optico-ciliary neurotomy, 418
Ovaries, disease of, asthenopia in, 280
Orbit, abscess of, 322, 327
cellulitis of, 322
in erysipelas, 476
from rheumatism, 465
disease of, erysipelas in, 321
optic atrophy after, 267
nerve in, 323
thrombosis of cavernous sinus in, 323
echinococcus in, 467
foreign bodies in, 323
fracture of, 321
hemorrhage of, in scurvy, 460
in whooping-cough, 453
injuries of, 321
in mumps, 452
sarcoma of, 316
tumors of, 324
cystic, 325
erectile, 327
fluctuating, 327
gummatous, 324
hydatid, 327
hypertrophy of cellular tissue, 324
ivory exostoses, 325
of nose in, 326
proptosis in, 324
pulsating, 326
solid, 327
syphilis in, 328
of teeth in, 326
Orbital cellulitis from inflammation of adjacent sinuses, 476
Orthophoria, 51

P.

Pannus, 119
in phlyctenular disease, 131
treatment of, 119
Panophthalmitis, 172
after choroiditis, 226
extraction of cataract, 207

Panophthalmitis after extraction of foreign bodies, 188
leprosy, 466
pyæmia in, 173, 454
symptoms of, 172
vitreous in, 172
Papillitis in diseases of central nervous system, 468
Papilloma of caruncle, 311
Papillo-retinitis, 260
Papulitis, 254
Paracentesis of anterior chamber, 421
Paralysis in glaucoma, 302
Pediculus pubis, 90
Pellucid cyst of eyelids, 89
Perimeters, 533
testing field of vision with, 55
Periosteum, tumors of, 324
Peritomy, 120, 404
Phlyctenulæ in episcleritis, 166
Phlyctenular disease in nasal disorders, 476
pannus in, 131
inflammation, 128
Phorometer, 48, 378
Photophobia, 127
Phthisis in serous cyclitis, 171
Pinguecula, 312
Physiological cap, 66
Pilocarpine, 523
Pilots, visual standard for, 537
Pink-eye, 108
Plane mirrow in shadow-test, 76
Polar cataract, 196, 200
Polyopia in cataract, 198
Presbyopia, 361
accommodation in, 361
in glaucoma, 292
lenses in, 363
treatment of, 363
Prismatic exercise, 350
Prisms, 18, 19, 26
deviation produced by, 18
employment of, 26–28
to expose malingering, 29
numeration of, 36
to remove double vision, 28
to test ocular muscles, 28
Proptosis, 37, 321, 324
in goitre, 475
with pulsation, 326
Pseudo-glioma, 226
Pterygium, 312
operations for, 313
Ptosis, congenital, 93
Ptosis, operations for, 402
partial, 322
Pupils, 43
action of ophthalmoscope in testing, 69
after blows, 322
paralysis of cervical sympathetic, 475
dilatation of, 387
artificial, operation for, 424
associated action of, 44
in cataract, 198
dilatation of, after blows, 182
examination of, 43
exclusion of, 155
in glaucoma, 292
in hysteria, 278
in iritis, 154
irregularity of, 44
in locomotor ataxia, 388
membrane of, 163
occlusion of, 155
paralysis of, 387
action of, 387
reflex activity of, direct, 44
indirect, 44
in serous cyclitis, 171
sphincter of, rupture of, after blows, 182
Punctum lachrymalia, diseases of, 95
Pupillary membrane, 163
reaction, hemiopic, 276
Purpura, 454
Pyæmia, 454
choroiditis after, 226
in panophthalmitis, 173
Pyramidal cataract, 194

Q.

Quinine, 457, 516

R.

Rachitis in cataract, 192, 194
Railway employés, examination of vision of, 284, 479, 484
Recti, internal, in myopia, 332
Refraction, 329
determination of, by ophthalmoscope, 71
by shadow-test, 76
of eye, 29–31
Relapsing fever, 453

Renal disease, 457
in retinitis, 241
Retina, anæsthesia of, in hysteria, 277
arteries of, 68, 229
atrophy of, 235, 249
in glaucoma, 294
bloodvessels of, 65, 67
congestion of, 231
cysticercus under, 466
detachment of, 181, 237
cataract in, 197
in diseases of vitreous, 289
hemianopia in, 275
in myopia, 239, 337
secondary glaucoma after, 309
treatment of, 239
in diabetes, 459
diseases of, 229
blindness from, 251
clinical forms of, 240
of choroid, 213
gout in, 465
ophthalmoscopic signs of, 231
embolism of central artery of, 246
functional diseases of, 280
glioma of, 315
hemorrhage of, 180
anæmia, 459
in leucocythæmia, 459
in septicæmia, 454
ischæmia of, 249
after whooping-cough, 452
in malaria, 453
in purpura, 454
pigmentation of, 235, 249
reflexes of, 230
in renal disease, 457
in scurvy, 460
structure of, 229
syphilis of, 448
thrombosis of central artery of, 246
vein of, 244
veins of, 68, 229
vessels of, in glaucoma, 297
Retinæ commotio, 183
Retinal epithelium, hyaline degeneration of, 226
images, 31
opacities, detection of, 60
vessels, pulsation in, 68
Retinitis, albuminuric, 232, 241
detachment in, 243
Retinitis, albuminuric, earliest changes in, 241
extravasation in, 241
hemorrhage in, 242
papillitis in, 243
prognosis of, 244
symptoms of, 244
vessels in, 241
apoplectica, 245
Bright's disease in, 241
cardiac disease in, 247
chorea in, 247
circinata, 253
consanguinity in, 251
diabetes in, 244
diffuse, 232
during pregnancy, 244
extravasation in, 233
from intense light, 252
hemorrhage in, 232, 235, 244
heredity in, 251
of leucocythæmia, 244
of leukæmia, 246
mercury in, 241
micropsia in, 241, 281
night-blindness in, 241
œdema in, 244
optic atrophy after, 237
papillo-, 241
of pernicious anæmia, 244, 246
pigmentosa, 249
proliferans, 252
renal disease in, 241
"ring scotoma" in, 241
syphilis in, 240
thrombosis in, 244
vessels in, 233
vitreous haze in, 232
Retinoscopy (*see* Shadow-test).
in astigmatism, 355
in myopia, 334
Rheumatism, 463
in dacryo-adenitis, 94
gonorrhœal, 463
in iritis, 158
in ocular paralysis, 389
in scleritis, 166
Rickets, teeth in, 194
Röntgen rays in detection of foreign bodies, 189

S.

Saemisch's operation, 140
Salmon patch, 144
Sarcoma of choroid, 316

Sarcoma of ciliary body, 316
of iris, 319
of lachrymal gland, 95
of orbit, 316
of sclero-corneal junction, 314
Scarlet fever, 450
in stricture of nasal duct, 97
Schools, examination of eyes in, 538
Sclera in myopia, 333
Scleral ring, 65
Scleritis, 165
gout in, 166
rheumatism in, 166, 463
syphilis in, 167
treatment of, 168
Sclero-iritis, 168
-keratitis, 168
treatment of, 169
Sclerosis, insular, 473
Sclerotic, diseases of, 165
in glaucoma, 291
puncture of, 239
in glaucoma, 304
wounds of, 180, 186, 189
Sclerotico-chorioditis, posterior, 224
Sclerotomy, 305, 430
for glaucoma, 430
Scopilamine, 521
Scotoma, central, in amblyopia, 273
scintillating, 467
Scrofula, a cause of blepharitis, 86
Scrofulous sclerotitis, 168
Scurvy, 460
night-blindness in, 280
Semilunar fold, papilloma of, 311
Septicæmia, 454
in dacryo-adenitis, 94
Sexual disorders, asthenopia in, 280
Shades, 527
Shadow-test, 75
concave mirror in, 76, 78
determination of astigmatism by, 76, 78
hypermetropia by, 76, 78
myopia by, 76, 78
refraction by, 76
plane mirror in, 76, 79, 82
Sight, loss of, after hemorrhage, 449
temporary loss of, 461
Silver, nitrate of, 513
Sinuses, nasal, diseases of, 476
Skiascopy (*see* Shadow-test).
Smallpox, 450
of conjunctiva, 450
iritis after, 450
keratitis after, 450
in stricture of nasal duct, 97
Snellen type, 529
Snow-blindness, 124
Soda, preparation of, 516
Spinal cord, diseases of, optic atrophy in, 265
Squint (*see* Strabismus).
paralytic, vertigo in, 384
Staphyloma, ciliary, 169, 176
posterior, 224, 334
Stellway's sign, 475
Stillicidium lacrymarum, 94
Stomach, hemorrhage from, optic neuritis in, 261
Strabismus, 365
advancement agent in, 375
after operation, 376
alternating, 368
amblyopia in, 269
concomitant, 369
convergent, 368, 373
after diphtheria, 451
in hypermetropia, 348
treatment of, 374
diplopia in, 368
divergent, 366, 375
in myopia, 332
prisms in, 375
treatment of, 375
from disease, 376
images in, 365, 368
in motor disorders, 471
Maddox rod in, 375
measurement of, 369
corneal reflex in, 371
perimeter in, 371
paralytic, 369, 379, 383
periodic, 369
primary, 369, 384
secondary, 369, 384
tenotomy in, 374
treatment of, caruncle after, 376
visual axis in, 365
Strumous diathesis, 466
Stye, 87
symptoms of, 87
treatment of, 88
Subconjunctival injections, 524
Subvaginal space, 255
Supraduction, measurement of, 53

Suprarenal capsules, 524
Sycosis tarsi (*see* Blepharitis).
Symblepharon, 184
operations for, 405
Harlan's, 405
Snellen's, 405
Sympathetic inflammation, 176
prognosis in, 179
treatment of, 177
irritation, 173, 278
symptoms of, 175
ophthalmia, 173
ciliary body in, 173
paralysis of cervical, 474
Sympathizing eye, 173
Symptoms of albuminuric retinitis, 244
astigmatism, 354
blepharitis, 85
cataract, 197
chalazion, 88
glaucoma, 292, 294
hypermetropia, 347
inflammation of cornea, 125
iritis, 153
lachrymal abscess, 97
myopia, 331
panophthalmitis, 172
stye, 87
sympathetic irritation, 175
Synchysis in diseases of vitreous, 287
Syndectomy, 120
Synechiæ, atropine in, 161
in ophthalmitis, 176
posterior, 153
as a cause of relapses in iritis, 158
total, 155, 157
in serous cyclitis, 170
Syphilis, acquired, 447
of brain, 448
of ciliary body, 448
of conjunctiva, 447
of cornea, 448
in dacryo-adenitis, 94
in diseases of vitreous, 289
inherited, 449
of iris, 447
in iritis, 158
in keratitis, 147
of lid, 311, 447
in ocular paralysis, 389, 448
optic neuritis in, 260, 448
in retinitis, 240, 448
in scleritis, 167
Syphilis in stricture of nasal duct, 96
in tumors of orbit, 328
Syphilitic choroiditis, 218, 448
Syringing, lachrymal, 410

T.

Teeth, caries of, in cellulitis of orbit, 322
in inherited syphilis, 476
in rickets, 194, 476
in tumors of orbit, 326
in zonular cataract, 194
Tendo oculi, 325
Tenotomy, 411
in myopia, 342
in strabismus, 374
Tension of eyeball, 46
Test types, 529
Thrombosis of orbital veins, 226
Tinea tarsi (*see* Blepharitis).
Trachoma (*see* Granular conjunctivitis).
operations for, 405
Traumatic cataract, 210
Treatment of abrasions of cornea, 184
asthenopia, 279
blepharitis, 87
cataract, 203
chalazion, 89
choroiditis, 223
conjunctivitis, diphtheritic, 111
epidemic, 108
granular, 116
purulent, 103
dacryo-adenitis, 94
detachment of retina, 239
glaucoma, 303
gunshot injuries of eyeball, 186
hypermetropia, 348
hypopyon, 140
inflammation of cornea, 137
injuries of eyeball without rupture, 183
interstitial inflammation of cornea, 146
iritis, 161
lachrymal abscess, 97
misplaced cilia, 121
mucocele, 98
night-blindness, 281
obstruction of nasal duct, 98
ocular paralysis, 390
opacities of cornea, 126

Treatment, pannus, 119
penetrating wounds of eyeball, 186
presbyopia, 363
prolapse of iris, 190
rodent cancer of eyelids, 92
rupture of eyeball, 180
scleritis, 168
sclero-keratitis, 169
serous cyclitis, 172
strabismus, 374, 375
stye, 88
sympathetic inflammation, 177
traumatic cataract, 210
tuberculosis of conjunctiva, 311
Tremulous iris, 181
Trial frame, employment of, 35
Trichiasis, 119
congenital, 93
operations for, 395
Tropacocaine, 521
Tubercle of conjunctiva, 92
of iris, 320
Tuberculosis, 462
of conjunctiva, 311
optic neuritis in, 260
Tumors and growths of conjunctiva, 311 *et seq.*
intra-ocular, 315
cataract after, 197
detection of, 60
secondary glaucoma after, 309
Typhus fever, 450

U.

Ulcers of eyelids, 90
Uterus, disease of, asthenopia in, 280
Uveal tract, inflammation of, 173

V.

Vertigo in paralytic squint, 384
Vision (*see* Sight).
acuteness of, 48
standards of, 48, 49
tests for, 48, 479, 487
colored, 281
field of, 54
influence of pupil on, 32
optical convictions of clear, 32
Visual axis, 31
field, colors in, 285
Visual field in glaucoma, 292, 295
in hysteria, 277
Vitreous, blood in, 289
cysticercus in, 467
degeneration of, 286
diseases of, 286
cataract after, 197
causes of, 289, 290
cholesterin in, 288
choroid in, 286
choroido-retinitis in, 288
constipation in, 289
cyclitis in, 289
detachment of retina in, 289
epistaxis in, 289
gout in, 289
hemorrhage in, 289
iritis in, 160
muscæ volitantes in, 281
myopia in, 289
ophthalmoscope in, 288
penetrating wounds in, 289
sympathetic ophthalmitis in, 289
synchysis in, 287, 288
syphilis in, 289
examination of, 286
exudation into, in choroiditis, 226
foreign bodies in, 188, 289
hemorrhage into, 180, 182
in myopia, 337
opacities of, 286
detection of, 60
in panophthalmitis, 172
parasites in, 289
pus in, 289
in serous cyclitis, 170

W.

Weeks, bacillus of, 108
Wernicke sign, 276
Whooping-cough, 452

X.

Xanthelasma palpebrarum, 90
Xerotic patches, 135

Z.

Zinc, preparation of, 515
Zone, ciliary, 165
Zonular cataract, 194, 200

CATALOGUE OF PUBLICATIONS OF

LEA BROTHERS & COMPANY,

706, 708 & 710 Sansom St., Philadelphia.
111 Fifth Ave. (Cor. 18th St.), New York.

The books in the annexed list will be sent by mail, post-paid, to any Post-Office in the United States, on receipt of the printed prices.

INDEX.

ANATOMY. Gray, p. 11 ; Treves, 30 ; Gerrish, 11; Brockway, 4.
DICTIONARIES. Dunglison, p. 8 ; Duane, 8 ; National, 4.
PHYSICS. Draper, p. 8 ; Robertson, 24 ; Martin & Rockwell, 20.
PHYSIOLOGY. Foster, p. 10 ; Chapman, 5 ; Schofield, 25 ; Collins & Rockwell, 6. [Luff, 19 ; Remsen, 24.
CHEMISTRY. Simon, p. 26 ; Attfield, 3 ; Martin & Rockwell, 20;
PHARMACY. Caspari, p. 5. [Bruce, 4 : Schleif, 25.
MATERIA MEDICA. Culbreth, p. 6 ; Maisch, 19 ; Farquharson, 9 ;
DISPENSATORY. National, p. 21.
THERAPEUTICS. Hare, p. 13 ; Fothergill, 10 ; Whitla, 31 ; Hayem & Hare, 14 ; Bruce, 4 ; Schleif, 25 ; Cushny, 6.
PRACTICE. Flint, p. 9 ; Loomis & Thompson, 19 ; Malsbary, 20.
DIAGNOSIS. Musser, p. 21; Hare, 12; Simon, 25; Herrick, 15; Hutchison & Rainey, 16 ; Collins, 6.
CLIMATOLOGY. Solly, p. 26 ; Hayem & Hare, 14.
NERVOUS DISEASES. Dercum, p. 7 ; Gray, 11 ; Potts, 23.
MENTAL DISEASES. Clouston, p. 5 ; Savage, 24 ; Folsom, 10.
BACTERIOLOGY. Abbott, p. 2 ; Vaughan & Novy, 30 ; Senn's (Surgical), 25. Park, 22 ; Coates, 6. [Vale, 21.
HISTOLOGY. Klein, p. 17 ; Schafer's, 25 ; Dunham, 8 ; Nichols &
PATHOLOGY. Green, p. 12; Gibbes, 10; Coats, 6; Nichols & Vale, 21
SURGERY. Park, p. 22; Dennis, 7; Roberts, 24; Ashhurst, 3; Treves, 29; Cheyne & Burghard, 5 ; Gallaudet, 10.
SURGERY—OPERATIVE. Stimson, p. 27 ; Smith, 26 ; Treves, 29.
SURGERY—ORTHOPEDIC. Young, p. 31 ; Gibney, 10.
SURGERY—MINOR. Wharton, p. 30. [Ballenger &
FRACTURES and DISLOCATIONS. Stimson, p. 27. [Wippern, 3.
OPHTHALMOLOGY. Norris & Oliver, p. 21; Nettleship, 21; Juler, 17;
OTOLOGY. Politzer, p. 23; Burnett, 5; Field, 9; Bacon, 4.
LARYNGOLOGY and RHINOLOGY. Coakley, p. 6 ;
DENTISTRY. Essig (Prosthetic), p. 9 ; Kirk (Operative), 17 ; American System, 2 ; Coleman, 6; Burchard 4.
URINARY DISEASES. Roberts, p. 24 ; Black, 4.
VENEREAL DISEASES. Taylor, p. 28 ; Hayden, 14 ; Cornil, 6 ;
SEXUAL DISORDERS. Fuller, p. 10 ; Taylor, 29. [Likes, 19.
DERMATOLOGY. Hyde, p. 16 ; Jackson, 16 ; Pye-Smith, 24 ; Morris, 20 ; Jamieson, 16 ; Hardaway, 12 ; Grindon, 12.
GYNECOLOGY. American System, p. 3 ; Thomas & Mundé, 29 Emmet, 9 ; Davenport, 7 ; May, 20 ; Dudley, 8 ; Crockett, 6.
OBSTETRICS. American System, p. 3 ; Davis, 7 ; Parvin, 22 ; Playfair, 23 ; King, 17 ; Jewett, 17 ; Evans, 9.
PEDIATRICS. Smith, p 26 ; Thomson, 29 ; Williams, 31 ; Tuttle, 30.
HYGIENE. Egbert, p. 9 ; Richardson, 24 ; Coates, 6.
MEDICAL JURISPRUDENCE. Taylor, p. 28.
QUIZ SERIES, POCKET TEXT-BOOKS and MANUALS. Pp. 18, 25 and 27.

ABBOTT (A. C.). PRINCIPLES OF BACTERIOLOGY: a Practical Manual for Students and Physicians. New (5th) edition thoroughly revised and greatly enlarged. In one handsome 12mo. vol. of 585 pages, with 109 engrav., of which 26 are colored. *Just ready.* Cloth, $2.75, *net.*

One of its most attractive characteristics is that the directions are so clearly given that anyone with a moderate amount of laboratory training can, with a little care as to detail, make his experiments successfully. To those who require a condensed yet nevertheless complete work upon Bacteriology we most cordially recommend it.—*The Therapeutic Gazette.*

AMERICAN SYSTEM OF PRACTICAL MEDICINE. A SYSTEM OF PRACTICAL MEDICINE. In contributions by Various American Authors. Edited by ALFRED L. LOOMIS, M.D., LL.D., and W. GILMAN THOMPSON, M. D. In four very handsome octavo volumes of about 900 pages each, fully illustrated. *Complete work now ready.* Per volume, cloth, $5; leather, $6; half Morocco, $7. *For sale by subscription only.* Prospectus free on application.

Every chapter is a masterpiece of completeness, and is particularly excellent in regard to treatment, many original prescriptions, formulæ, charts and tables being given for the guidance of the practitioner.

"The American System of Medicine" is a work of which every American physician may reasonably feel proud, and in which every practitioner will find a safe and trustworthy counsellor in the daily responsibilities of practice.—*The Ohio Medical Journal.*

AMERICAN SYSTEM OF DENTISTRY. In treatises by various authors. Edited by WILBUR F. LITCH, M.D., D.D.S. In three very handsome super-royal octavo volumes, containing about 3200 pages, with 1873 illustrations and many full-page plates. Per vol., cloth, $6; leather, $7; half Morocco, $8. *For sale by subscription only.* Prospectus free on application to the Publishers.

AMERICAN TEXT-BOOKS OF DENTISTRY. In Contributions by Eminent American Authorities. In two very handsome octavo volumes, richly illustrated:

PROSTHETIC DENTISTRY. Edited by CHARLES J. ESSIG, M.D., D.D.S., Professor of Mechanical Dentistry and Metallurgy, Department of Dentistry, University of Pennsylvania, Philadelphia. 760 pages, 983 engravings. Cloth, $6; leather, $7. *Net.*

No more thorough production will be found either in this country or in any country where dentistry is understood as a part of civilization.—*The International Dental Journal.*

It is up to date in every particular. It is a practical course on prosthetics which any student can take up during or after college.—*Dominion Dental Journal.*

OPERATIVE DENTISTRY. Edited by EDWARD C. KIRK, D.D.S., Professor of Clinical Dentistry, Department of Dentistry, University of Pennsylvania. 699 pages, 751 engravings. Cloth, $5.50; leather, $6.50. *Net. Just ready.*

Written by a number of practitioners as well known at the chair as in journalistic literature, many of them teachers of eminence in our colleges. It should be included in the list of text-books set down as most useful to the college student.—*The Dental News.*

It is replete in every particular and treats the subject in a progressive manner. It is a book that every progressive dentist should possess, and we can heartily recommend it to the profession.—*The Ohio Dental Journal.*

AMERICAN SYSTEMS OF GYNECOLOGY AND OBSTETRICS. In treatises by the most eminent American specialists. Gynecology edited by MATTHEW D. MANN, A. M., M. D., and Obstetrics edited by BARTON C. HIRST, M. D. In four large octavo volumes comprising 3612 pages, with 1092 engravings, and 8 colored plates. Per volume, cloth, $5; leather, $6; half Russia, $7. *For sale by subscription only.* Prospectus free on application to the Publishers.

AMERICAN TEXT-BOOK OF ANATOMY. See *Gerrish*, page 11.

ALLEN (HARRISON). A SYSTEM OF HUMAN ANATOMY; WITH AN INTRODUCTORY SECTION ON HISTOLOGY, by E. O. SHAKESPEARE, M.D. Comprising 813 double-columned quarto pages, with 380 engravings on stone, 109 plates, and 241 wood cuts in the text. In six sections, each in a portfolio. Price per section, $3.50. Also, bound in one volume, cloth, $23. *Sold by subscription only.*

A PRACTICE OF OBSTETRICS BY AMERICAN AUTHORS. See *Jewett*, page 17.

A TREATISE ON SURGERY BY AMERICAN AUTHORS. FOR STUDENTS AND PRACTITIONERS OF SURGERY AND MEDICINE. Edited by ROSWELL PARK, M.D. See page 22.

ASHHURST (JOHN, JR.). THE PRINCIPLES AND PRACTICE OF SURGERY. For the use of Students and Practitioners. Sixth and revised edition. In one large and handsome octavo volume of 1161 pages, with 656 engravings. Cloth, $6; leather, $7.

As a masterly epitome of what has been said and done in surgery, as a succinct and logical statement of the principles of the subject, as a model text-book, we do not know its equal. It is the best single text-book of surgery that we have yet seen in this country.—*New York Post-Graduate.*

A SYSTEM OF PRACTICAL MEDICINE BY AMERICAN AUTHORS. Edited by WILLIAM PEPPER, M. D., LL. D. In five large octavo volumes, containing 5573 pages and 198 illustrations. Price per volume, cloth, $5; leather $6; half Russia, $7. *Sold by subscription only.* Prospectus free on application to the Publishers.

ATTFIELD (JOHN). CHEMISTRY; GENERAL, MEDICAL AND PHARMACEUTICAL. New (16th) edition, specially revised by the Author for America. In one handsome 12mo. volume of 784 pages, with 88 illustrations. Cloth, $2.50, *net.*

It is replete with the latest information, and considers the chemistry of every substance recognized officially or in general practice. The modern scientific chemical nomenclature has been adopted, bringing the work into close touch with the latest *United States Pharmacopœia*, of which it is a worthy companion.—*The Pittsburg Medical Review.*

BALLENGER (W. L.) AND WIPPERN (A. G.). *Shortly.* A POCKET TEXT-BOOK OF DISEASES OF THE EYE, EAR, NOSE AND THROAT. In one handsome 12mo. volume of about 400 pages, with many illustrations. *Lea's Series of Pocket Text-books*, edited by BERN B. GALLAUDET, M. D. See p. 18.

BARNES (ROBERT AND FANCOURT). A SYSTEM OF OBSTETRIC MEDICINE AND SURGERY. Octavo, 872 pages, with 231 illus. Cloth, $5; leather, $6.

BACON (GORHAM). ON THE EAR. One 12mo. volume, 400 pages, 109 engravings and a colored plate. Cloth, *net*, $2.00. *Just ready.*

It is *the best* manual upon otology. An intensely practical book for students of medicine.—*Cleveland Journal of Medicine.*

BARTHOLOW (ROBERTS). CHOLERA; ITS CAUSATION, PREVENTION AND TREATMENT. In one 12mo. volume of 127 pages, with 9 illustrations. Cloth, $1.25.

BARTHOLOW (ROBERTS). MEDICAL ELECTRICITY. A PRACTICAL TREATISE ON THE APPLICATIONS OF ELECTRICITY TO MEDICINE AND SURGERY. Third edition. In one octavo volume of 308 pages, with 110 illustrations.

BILLINGS (JOHN S.). THE NATIONAL MEDICAL DICTIONARY. Including in one alphabet English, French, German, Italian and Latin Technical Terms used in Medicine and the Collateral Sciences. In two very handsome imperial octavo volumes containing 1574 pages and two colored plates. Per volume, cloth, $6; leather, $7; half Morocco, $8.50. *For sale by subscription only.* Specimen pages on application to the publishers.

BLACK (D. CAMPBELL). THE URINE IN HEALTH AND DISEASE, AND URINARY ANALYSIS, PHYSIOLOGICALLY AND PATHOLOGICALLY CONSIDERED. In one 12mo. volume of 256 pages, with 73 engravings. Cloth, $2.75.

A concise, yet complete manual, treating of the subject from a practical and clinical standpoint.—*The Ohio Medical Journal.*

Concise, practical, clinical, well illustrated and well printed.—*Maryland Medical Journal.*

BLOXAM (C. L.). CHEMISTRY, INORGANIC AND ORGANIC. With Experiments. New American from the fifth London edition. In one handsome octavo volume of 727 pages, with 292 illustrations. Cloth, $2; leather, $3.

BROCKWAY (F. J.). A POCKET TEXT-BOOK OF ANATOMY. In one handsome 12mo. volume of about 400 pages, with many illustrations. *Shortly. Lea's Series of Pocket Text-books*, edited by BERN B. GALLAUDET, M. D. See page 18.

BRUCE (J. MITCHELL). MATERIA MEDICA AND THERAPEUTICS. New (6th) edition. In one 12mo. volume of 600 pages. *Just ready.* Cloth, $1.50, *net.* See *Student's Series of Manuals*, page, 27.

—— PRINCIPLES OF TREATMENT. In one octavo volume. *Preparing.*

BRYANT (THOMAS). THE PRACTICE OF SURGERY. Fourth American from the fourth English edition. In one imperial octavo vol. of 1040 pages, with 727 illustrations. Cloth, $6.50; leather, $7.50.

BURCHARD (HENRY H.). DENTAL PATHOLOGY AND THERAPEUTICS. Handsome octavo, 575 pages, with 400 illustrations. Cloth, *net*, $5.00; leather, *net*, $6.00.

BURNETT (CHARLES H.). THE EAR: ITS ANATOMY, PHYSIOLOGY AND DISEASES. A Practical Treatise for the Use of Students and Practitioners. Second edition. In one 8vo. volume of 580 pages, with 107 illustrations. Cloth, $4; leather, $5.

CARTER (R. BRUDENELL) AND FROST (W. ADAMS). OPHTHALMIC SURGERY. In one pocket-size 12mo. volume of 559 pages, with 91 engravings and one plate. Cloth, $2.25. See *Series of Clinical Manuals*, page 25.

CASPARI (CHARLES JR.). A TREATISE ON PHARMACY. For Students and Pharmacists. In one handsome octavo volume of 680 pages, with 288 illustrations. Cloth, $4.50.

The author's duties as Professor of Theory and Practice of Pharmacy in the Maryland College of Pharmacy, and his contact with students made him aware of their exact wants in the matter of a manual. His work is admirable, and the student who cannot understand must be dull indeed. The book is full of new, clean, sharp illustrations, which tell the story frequently at a glance. The index is full and accurate.—*National Druggist.*

CHAPMAN (HENRY C.). A TREATISE ON HUMAN PHYSIOLOGY. New (2d) edition. In one octavo volume of 921 pages, with 595 illustrations. *Just ready.* Cloth, $4.25; leather, $5.25, *net.*

In every respect the work fulfils its promise, whether as a complete treatise for the student or as an admirable work of reference for the physician.—*North Carolina Medical Journal.*

CHARLES (T. CRANSTOUN). THE ELEMENTS OF PHYSIOLOGICAL AND PATHOLOGICAL CHEMISTRY. Octavo, 451 pages, with 38 engravings and 1 colored plate. Cloth, $3.50.

CHEYNE (W. WATSON). THE TREATMENT OF WOUNDS, ULCERS AND ABSCESSES. In one 12mo. volume of 207 pages. Cloth, $1.25.

One will be surprised at the amount of practical and useful information it contains; information that the practitioner is likely to need at any moment. The sections devoted to ulcers and abscesses are indispensable to any physician.—*The Charlotte Medical Journal.*

CHEYNE (W. W.) AND BURGHARD (F. F.). SURGICAL TREATMENT. In six octavo volumes, illustrated. *Now ready.* Volume 1, 299 pages and 66 engravings. Cloth, $3.00 *net.* Volume 2, 382 pages, 141 engravings. Cloth, $4.00 *net.*

CLARKE (W. B.) AND LOCKWOOD (C. B.). THE DISSECTOR'S MANUAL. In one 12mo. volume of 396 pages, with 49 engravings. Cloth, $1.50. See *Students' Series of Manuals*, page 27.

CLELAND (JOHN). A DIRECTORY FOR THE DISSECTION OF THE HUMAN BODY. In one 12mo. vol. of 178 pages. Cloth, $1.25.

CLINICAL MANUALS. See *Series of Clinical Manuals*, page 25.

CLOUSTON (THOMAS S.). CLINICAL LECTURES ON MENTAL DISEASES. New (5th) edition. In one octavo volume of 750 pages, with 19 colored plates. Cloth, $4.25, *net. Just ready.*

☞ FOLSOM'S *Abstract of Laws of U. S. on Custody of Insane*, octavo, $1.50, is sold in conjunction with *Clouston on Mental Diseases* for $5.00, *net*, for the two works.

CLOWES (FRANK). AN ELEMENTARY TREATISE ON PRACTICAL CHEMISTRY AND QUALITATIVE INORGANIC ANALYSIS. From the fourth English edition. In one handsome 12mo. volume of 387 pages, with 55 engravings. Cloth, $2.50.

COAKLEY (CORNELIUS G.). THE DIAGNOSIS AND TREATMENT OF DISEASES OF THE NOSE, THROAT, NASO-PHARYNX AND TRACHEA. In one 12mo. volume of 526 pages with 92 engravings and 2 colored plates. *Just ready.* Cloth, $2.75. *net.*

COATES (W. E., JR.). A POCKET TEXT-BOOK OF BACTERIOLOGY AND HYGIENE. In one handsome 12mo. volume of about 350 pages, with many illustrations. *Shortly. Lea's Series of Pocket Text-books,* edited by BERN B. GALLAUDET, M. D. See page 18.

COATS (JOSEPH). A TREATISE ON PATHOLOGY. In one vol. of 829 pages, with 339 engravings. Cloth, $5.50; leather, $6.50.

COLEMAN (ALFRED). A MANUAL OF DENTAL SURGERY AND PATHOLOGY. With Notes and Additions to adapt it to American Practice. By THOS. C. STELLWAGEN, M.A., M.D., D.D.S. In one handsome octavo vol. of 412 pages, with 331 engravings. Cloth, $3.25.

COLLINS (C. P.). A POCKET TEXT-BOOK OF MEDICAL DIAGNOSIS. In one handsome 12mo. volume of about 350 pages, with many illustrations. *Shortly. Lea's Series of Pocket Text-books,* edited by BERN B. GALLAUDET, M. D. See page 18.

COLLINS (H. D.) AND ROCKWELL (W. H.). A POCKET TEXT-BOOK OF PHYSIOLOGY. 12mo. of 316 pages, with 153 illustrations. *Just ready.* Cloth, $1.50; flexible red leather, $2.00, *net. Lea's Series of Pocket Text-books,* edited by BERN B. GALLAUDET, M. D. See page 18.

CONDIE (D. FRANCIS). A PRACTICAL TREATISE ON THE DISEASES OF CHILDREN. Sixth edition, revised and enlarged. In one large 8vo. volume of 719 pages. Cloth, $5.25; leather, $6.25.

CORNIL (V.). SYPHILIS: ITS MORBID ANATOMY, DIAGNOSIS AND TREATMENT. Translated, with Notes and Additions, by J. HENRY C. SIMES, M.D. and J. WILLIAM WHITE, M. D. In one 8vo. volume of 461 pages, with 84 illustrations. Cloth, $3.75.

CROCKETT (M. A.). A POCKET TEXT-BOOK OF DISEASES OF WOMEN. In one handsome 12mo. volume of about 350 pages, with many illustrations. *Shortly. Lea's Series of Pocket Text-books,* edited by BERN B. GALLAUDET, M. D. See page 18.

CROOK (JAMES K.) ON MINERAL WATERS OF THE UNITED STATES. Octavo, 575 pages. *Just ready.* Cloth, $3.50, *net.*

CULBRETH (DAVID M. R.). MATERIA MEDICA AND PHARMACOLOGY. In one handsome octavo volume of 812 pages, with 445 illustrations. Cloth, $4.75.

CUSHNY (ARTHUR R.). TEXT-BOOK OF PHARMACOLOGY. Handsome 8vo., 728 pages, with 47 illus. *Just ready.* Cloth, $3.75, *net.*

DALTON (JOHN C.). A TREATISE ON HUMAN PHYSIOLOGY. Seventh edition. Octavo, 722 pages, with 252 engravings. Cloth, $5; leather, $6.

——— DOCTRINES OF THE CIRCULATION OF THE BLOOD. In one handsome 12mo. volume of 293 pages. Cloth, $2.

DAVENPORT (F. H.). DISEASES OF WOMEN. A Manual of Gynecology. For the use of Students and Practitioners. New (3d) edition. In one handsome 12mo. volume of 387 pages, with 150 illustrations. Cloth, $1.75, *net*. *Just ready.*

DAVIS (EDWARD P.). A TREATISE ON OBSTETRICS. FOR STUDENTS AND PRACTITIONERS. In one very handsome octavo volume of 546 pages, with 217 engravings and 30 full-page plates in colors and monochrome. Cloth, $5; leather, $6.

From a practical standpoint the work is all that could be desired. A thoroughly scientific and brilliant treatise on obstetrics.—*Med. News.*

DAVIS (F. H.). LECTURES ON CLINICAL MEDICINE. Second edition. In one 12mo. volume of 287 pages. Cloth, $1.75.

DE LA BECHE'S GEOLOGICAL OBSERVER. In one large octavo volume of 700 pages, with 300 engravings. Cloth, $4.

DENNIS (FREDERIC S.) AND BILLINGS (JOHN S.). A SYSTEM OF SURGERY. In contributions by American Authors. Complete work in four very handsome octavo volumes, containing 3652 pages, with 1585 engravings and 45 full-page plates in colors and monochrome. Per volume, cloth, $6.00; leather, $7.00; half Morocco, gilt back and top, $8.50. *For sale by subscription only.* Full prospectus free on application to the publishers.

It is worthy of the position which surgery has attained in the great Republic whence it comes. — *The London Lancet.*

It may be fairly said to represent the most advanced condition of American surgery and is thoroughly practical.—*Annals of Surgery.*

No work in English can be considered as the rival of this.—*The American Journal of the Medical Sciences.*

DERCUM (FRANCIS X., EDITOR). A TEXT-BOOK ON NERVOUS DISEASES. By American Authors. In one handsome octavo volume of 1054 pages, with 341 engravings and 7 colored plates. Cloth, $6.00; leather, $7.00. *Net.*

Representing the actual status of our knowledge of its subjects, and the latest and most fully up-to-date of any of its class.—*Jour. of American Med. Association.*

The most thoroughly up-to-date treatise that we have on this subject. —*American Journal of Insanity.*

The work is representative of the best methods of teaching, as developed in the leading medical colleges of this country.—*Alienist and Neurologist.*

The best text-book in any language.—*The Medical Fortnightly.*

DE SCHWEINITZ (GEORGE E.). THE TOXIC AMBLYOPIAS. Their Classification, History, Symptoms, Pathology and Treatment. Very handsome octavo, 240 pages, 46 engravings, and 9 full-page plates in colors. Limited edition, de luxe binding, $4. *Net.*

DRAPER (JOHN C.). MEDICAL PHYSICS. A Text-book for Students and Practitioners of Medicine. In one handsome octavo volume of 734 pages, with 376 engravings. Cloth, $4.

DRUITT (ROBERT). THE PRINCIPLES AND PRACTICE OF MODERN SURGERY. A new American, from the twelfth London edition, edited by STANLEY BOYD, F. R. C. S. In one large octavo volume of 965 pages, with 373 engravings. Cloth, $4; leather, $5.

DUANE (ALEXANDER). THE STUDENT'S DICTIONARY OF MEDICINE AND THE ALLIED SCIENCES. New edition. Comprising the Pronunciation, Derivation and Full Explanation of Medical Terms, with much Collateral Descriptive Matter. Numerous Tables, etc. Square octavo of 658 pages. Cloth, $3.00; half leather, $3.25; full sheep, $3.75. Thumb-letter Index, 50 cents extra.

DUDLEY (E. C.). THE PRINCIPLES AND PRACTICE OF GYNECOLOGY. New (2d) edition. Handsome octavo of 717 pages, with 453 illustrations in black and colors, and 8 colored plates. Cloth, $5.00, *net;* leather, $6.00, *net. Just ready.*

The book can be safely recommended as a complete and reliable exposition of the principles and practice of modern gynecology.—*International Medical Magazine.*

DUNCAN (J. MATTHEWS). CLINICAL LECTURES ON THE DISEASES OF WOMEN. Delivered in St. Bartholomew's Hospital. In one octavo volume of 175 pages. Cloth, $1.50.

DUNGLISON (ROBLEY). A DICTIONARY OF MEDICAL SCIENCE. Containing a full explanation of the various subjects and terms of Anatomy, Physiology, Medical Chemistry, Pharmacy, Pharmacology, Therapeutics, Medicine, Hygiene, Dietetics, Pathology, Surgery, Ophthalmology, Otology, Laryngology, Dermatology, Gynecology, Obstetrics, Pediatrics, Medical Jurisprudence, Dentistry, etc., etc. By ROBLEY DUNGLISON, M. D., LL. D., late Professor of Institutes of Medicine in the Jefferson Medical College of Philadelphia. Edited by RICHARD J. DUNGLISON, A. M., M. D. Twenty-first edition, thoroughly revised and greatly enlarged and improved, with the Pronunciation, Accentuation and Derivation of the Terms. With Appendix. In one magnificent imperial octavo volume of 1225 pages. Cloth, $7; leather, $8 Thumb-letter Index for quick use, 75 cents extra.

The most satisfactory and authoritative guide to the derivation, definition and pronunciation of medical terms.—*The Charlotte Med. Journal.*

Covering the entire field of medicine, surgery and the collateral sciences, its range of usefulness can scarcely be measured.—*Med. Record.*

Pronunciation is indicated by the phonetic system. The definitions are unusually clear and concise. The book is wholly satisfactory.—*University Medical Magazine.*

DUNHAM (EDWARD K.). MORBID AND NORMAL HISTOLOGY. Octavo, 450 pages, with 363 illustrations. Cloth, $3.25, *net.*

The best one-volume text or reference book on histology that we know of published in America.—*Virginia Medical Semi-Monthly.*

EDES (ROBERT T.). TEXT-BOOK OF THERAPEUTICS AND MATERIA MEDICA. In one 8vo. volume of 544 pages. Cloth, $3.50; leather, $4.50.

EDIS (ARTHUR W.). DISEASES OF WOMEN. A Manual for Students and Practitioners. In one handsome 8vo. volume of 576 pages, with 148 engravings. Cloth, $3; leather, $4.

EGBERT (SENECA). A MANUAL OF HYGIENE AND SANITATION. In one 12mo. volume of 359 pages, with 63 illustrations. *Just ready.* Cloth, *Net*, $2.25.

It is written in plain language, and, while primarily designed for physicians, it can be studied with profit by any one of ordinary intelligence. The writer has adapted it to American conditions, and his suggestions are, above all, practical. —*The New York Medical Journal.*

ELLIS (GEORGE VINER). DEMONSTRATIONS IN ANATOMY. Eighth edition. Octavo, 716 pages, with 249 engravings. Cloth, $4.25; leather, $5.25.

EMMET (THOMAS ADDIS). THE PRINCIPLES AND PRACTICE OF GYNÆCOLOGY. Third edition. Octavo, 880 pages, with 150 original engravings. Cloth, $5; leather, $6.

ERICHSEN (JOHN E.). THE SCIENCE AND ART OF SURGERY. Eighth edition. In two large octavo volumes containing 2316 pages, with 984 engravings. Cloth, $9; leather, $11.

ESSIG (CHARLES J.). PROSTHETIC DENTISTRY. See *American Text-Books of Dentistry*, page 2.

EVANS (DAVID J.). A POCKET TEXT-BOOK OF OBSTETRICS. In one handsome 12mo. volume of about 300 pages, with many illustrations. *Shortly. Lea's Series of Pocket Text-books*, edited by BERN B. GALLAUDET, M. D. See page 18.

FARQUHARSON (ROBERT). A GUIDE TO THERAPEUTICS. Fourth American from fourth English edition, revised by FRANK WOODBURY, M. D. In one 12mo. volume of 581 pages. Cloth, $2.50.

FIELD (GEORGE P.). A MANUAL OF DISEASES OF THE EAR. Fourth edition. In one octavo volume of 391 pages, with 73 engravings and 21 colored plates. Cloth, $3.75.

FLINT (AUSTIN). A TREATISE ON THE PRINCIPLES AND PRACTICE OF MEDICINE. Seventh edition, thoroughly revised by FREDERICK P. HENRY, M. D. In one large 8vo. volume of 1143 pages, with engravings. Cloth, $5.00; leather, $6.00.

The work has well earned its leading place in medical literature.—*Medical Record.*

The best of American text-books on Practice.—*Amer. Medico-Surgical Bulletin.*

——— A MANUAL OF AUSCULTATION AND PERCUSSION; or the Physical Diagnosis of Diseases of the Lungs and Heart, and of Thoracic Aneurism. Fifth edition, revised by JAMES C. WILSON, M. D. In one handsome 12mo. volume of 274 pages, with 12 engravings.

——— A PRACTICAL TREATISE ON THE DIAGNOSIS AND TREATMENT OF DISEASES OF THE HEART. Second edition enlarged. In one octavo volume of 550 pages. Cloth, $4.

——— A PRACTICAL TREATISE ON THE PHYSICAL EXPLORATION OF THE CHEST, AND THE DIAGNOSIS OF DISEASES AFFECTING THE RESPIRATORY ORGANS. Second and revised edition. In one octavo volume of 591 pages. Cloth, $4.50.

——— MEDICAL ESSAYS. In one 12mo. vol. of 210 pages. Cloth, $1.38.

——— ON PHTHISIS: ITS MORBID ANATOMY, ETIOLOGY, ETC. A Series of Clinical Lectures. In one 8vo. volume of 442 pages. Cloth, $3.50.

FOLSOM (C. F.). AN ABSTRACT OF STATUTES OF U. S. ON CUSTODY OF THE INSANE. In one 8vo. vol. of 108 pages. Cloth, $1.50. With *Clouston on Mental Diseases* (new edition, see page 6) $5.00, *net*, for the two works.

FORMULARY, POCKET, see page 32.

FOSTER (MICHAEL). A TEXT-BOOK OF PHYSIOLOGY. New (6th) and revised American from the sixth English edition. In one large octavo volume of 923 pages, with 257 illustrations. Cloth, $4.50; leather, $5.50.

Unquestionably the best book that can be placed in the student's hands, and as a work of reference for the busy physician it can scarcely be excelled.—*The Phila. Polyclinic.*

This single volume contains all that will be necessary in a college course, and all that the physician will need as well.—*Dominion Med. Monthly.*

FOTHERGILL (J. MILNER). THE PRACTITIONER'S HANDBOOK OF TREATMENT. Third edition. In one handsome octavo volume of 664 pages. Cloth, $3.75; leather, $4.75.

FOWNES (GEORGE). A MANUAL OF ELEMENTARY CHEMISTRY (INORGANIC AND ORGANIC). Twelfth edition. Embodying WATTS' *Physical and Inorganic Chemistry.* In one royal 12mo. volume of 1061 pages, with 168 engravings, and 1 colored plate. Cloth, $2.75; leather, $3.25.

FRANKLAND (E.) AND JAPP (F.R.). INORGANIC CHEMISTRY. In one handsome octavo volume of 677 pages, with 51 engravings and 2 plates. Cloth, $3.75; leather, $4.75.

FULLER (EUGENE). DISORDERS OF THE SEXUAL ORGANS IN THE MALE. In one very handsome octavo volume of 238 pages, with 25 engravings and 8 full-page plates. Cloth, $2.

It is an interesting work, and one which, in view of the large and profitable amount of work done in this field of late years, is timely and well needed.—*Medical Fortnightly.*

The book is valuable and instructive and brings views of sound pathology and rational treatment to many cases of sexual disturbance whose treatment has been too often fruitless for good. — *Annals of Surgery.*

FULLER (HENRY). ON DISEASES OF THE LUNGS AND AIR PASSAGES. Their Pathology, Physical Diagnosis, Symptoms and Treatment. From second English edition. In one 8vo. volume of 475 pages. Cloth, $3.50.

GALLAUDET (BERN B.). A POCKET TEXT-BOOK ON SURGERY. In one handsome 12mo. volume of about 400 pages, with many illustrations. *Shortly. Lea's Series of Pocket Text-books*, edited by BERN B. GALLAUDET, M. D. See page 18.

GANT (FREDERICK JAMES). THE STUDENT'S SURGERY. A Multum in Parvo. In one square octavo volume of 845 pages, with 159 engravings. Cloth, $3.75.

GIBBES (HENEAGE). PRACTICAL PATHOLOGY AND MORBID HISTOLOGY. Octavo, 314 pages, with 60 illustrations. Cloth, $2.75.

GIBNEY (V. P.). ORTHOPEDIC SURGERY. For the use of Practitioners and Students. In one 8vo. vol. profusely illus. *Preparing.*

GERRISH (FREDERIC H.). A TEXT-BOOK OF ANATOMY. By American Authors. Edited by Frederic H. Gerrish, M. D. In one imp. octavo volume of 915 pages, with 950 illustrations in black and colors. *Just ready.* Clth, $6.50; flexible waterproof, $7; leath., $7.50, *net.*

In this, the first representative treatise on Anatomy produced in America, no effort or expense has been spared to unite an authoritative text with the most successful anatomical pictures which have yet appeared in the world.

The editor has secured the co-operation of the professors of anatomy in leading medical colleges, and with them has prepared a text conspicuous for its simplicity, unity and judicious selection of such anatomical facts as bear on physiology, surgery and internal medicine in the most comprehensive sense of those terms. The authors have endeavored to make a book which shall stand in the place of a living teacher to the student, and which shall be of actual service to the practitioner in his clinical work, emphasizing the most important subjects, clarifying obscurities, helping most in the parts most difficult to learn, and illustrating everything by all available methods.

GOULD (A. PEARCE). SURGICAL DIAGNOSIS. In one 12mo. vol. of 589 pages. Cloth, $2. See *Student's Series of Manuals*, p. 27.

GRAY (HENRY). ANATOMY, DESCRIPTIVE AND SURGICAL. New and thoroughly revised American edition, much enlarged in text, and in engravings in black and colors. In one imperial octavo volume of 1239 pages, with 772 large and elaborate engravings on wood. Price of edition with illustrations in colors: cloth, $7; leather, $8. Price of edition with illustrations in black: cloth, $6; leather, $7.

This is the best single volume upon Anatomy in the English language.—*University Medical Magazine.*

Gray's Anatomy affords the student more satisfaction than any other treatise with which we are familiar.—*Buffalo Med. Journal.*

The most largely used anatomical text-book published in the English language.—*Annals of Surgery.*

Particular stress is laid upon the practical side of anatomical teaching, and especially the Surgical Anatomy.—*Chicago Med. Recorder.*

Holds first place in the esteem of both teachers and students.—*The Brooklyn Medical Journal.*

The foremost of all medical text-books.—*Medical Fortnightly.*

Gray's Anatomy should be the first work which a medical student should purchase, nor should he be without a copy throughout his professional career.—*Pittsburg Medical Review.*

GRAY (LANDON CARTER). A TREATISE ON NERVOUS AND MENTAL DISEASES. For Students and Practitioners of Medicine. New (2d) edition. In one handsome octavo volume of 728 pages, with 172 engravings and 3 colored plates. Cloth, $4.75; leather, $5.75.

An up-to-date text-book upon nervous and mental diseases combined. A well-written, terse, explicit, and authoritative volume treating of both subjects is a step in the direction of popular demand.—*The Chicago Clinical Review.*

The descriptions of the various diseases are accurate and the symptoms and differential diagnosis are set before the student in such a way as to be readily comprehended. The author's long experience renders his views on therapeutics of great value.—*The Journal of Nervous and Mental Disease.*

GREEN (T. HENRY). AN INTRODUCTION TO PATHOLOGY AND MORBID ANATOMY. New (8th) American from the eighth London edition. In one handsome octavo volume of 582 pages, with 216 engravings and a colored plate. Cloth, $2.50, *net. Just ready.*

A work that is the text-book of probably four-fifths of all the students of pathology in the United States and Great Britain.—*The American Practitioner and News.*

It is fully up-to-date in the record of fact, and so profusely illustrated as to give to each detail of text sufficient explanation. The work is an essential to the practitioner—whether as surgeon or physician. It is the best of up-to-date text-books.—*Virginia Med. Monthly.*

GREENE (WILLIAM H.). A MANUAL OF MEDICAL CHEMISTRY. For the Use of Students. Based upon BOWMAN'S *Medical Chemistry.* In one 12mo. vol. of 310 pages, with 74 illus. Cloth, $1.75.

GROSS (SAMUEL D.). A PRACTICAL TREATISE ON THE DISEASES, INJURIES AND MALFORMATIONS OF THE URINARY BLADDER, THE PROSTATE GLAND AND THE URETHRA. Third edition. Octavo, 574 pages, with 170 illustrations Cloth, $4.50.

GRINDON (JOSEPH). A POCKET TEXT-BOOK OF SKIN DISEASES. In one handsome 12mo. volume of 350 pages, with many illustrations. *Shortly. Lea's Series of Pocket Text-books,* edited by BERN B. GALLAUDET, M. D. See page 18.

HABERSHON (S. O.). ON THE DISEASES OF THE ABDOMEN Second American from the third English edition. In one octavo volume of 554 pages, with 11 engravings. Cloth, $3.50.

HALL (WINFIELD S.). TEXT-BOOK OF PHYSIOLOGY. Octavo of 672 pages, with 343 engravings, and 6 full page colored plates. *Just ready.* Cloth, $4.00; leather, $5.00, *net.*

HAMILTON (ALLAN MCLANE). NERVOUS DISEASES, THEIR DESCRIPTION AND TREATMENT. Second and revised edition. In one octavo volume of 598 pages, with 72 engravings. Cloth, $4.

HARDAWAY (W. A.). MANUAL OF SKIN DISEASES. New (2d) edition. In one 12mo. volume of 560 pages, with 40 illustrations and 2 plates. Cloth, $2.25, *net. Just ready.*

The best of all the small books to recommend to students and practitioners. Probably no one of our dermatologists has had a wider every-day clinical experience. His great strength is in diagnosis, descriptions of lesions and especially in treatment.—*Indiana Medical Journal.*

HARE (HOBART AMORY). PRACTICAL DIAGNOSIS. THE USE OF SYMPTOMS IN THE DIAGNOSIS OF DISEASE. New (4th) edition. In one octavo volume of 623 pages, with 205 engravings and 14 full-page colored plates. Cloth, $5.00, *net. Just ready.*

It is unique in many respects, and the author has introduced radical changes which will be welcomed by all. Anyone who reads this book will become a more acute observer, will pay more attention to the simple yet indicative signs of disease, and he will become a better diagnostician. This is a companion to *Practical Therapeutics,* by the same author, and it is difficult to conceive of any two works of greater practical utility.—*Medical Review.*

HARE (HOBART AMORY). A TEXT-BOOK OF PRACTICAL THERAPEUTICS, with Special Reference to the Application of Remedial Measures to Disease and their Employment upon a Rational Basis. With articles on various subjects by well-known specialists. New (7th) and revised edition. In one octavo volume of 776 pages. Cloth, $3.75, *net;* leather, $4.50, *net.*

Its classifications are inimitable, and the readiness with which anything can be found is the most wonderful achievement of the art of indexing. This edition takes in all the latest discovered remedies.—*The St. Louis Clinique.*

The great value of the work lies in the fact that precise indications for administration are given. A complete index of diseases and remedies makes it an easy reference work. It has been arranged so that it can be readily used in connection with Hare's *Practical Diagnosis.* For the needs of the student and general practitioner it has no equal.—*Medical Sentinel.*

The best planned therapeutic work of the century.—*American Practitioner and News.*

It is a book precisely adapted to the needs of the busy practitioner, who can rely upon finding exactly what he needs.—*The National Medical Review.*

HARE (HOBART AMORY) ON THE MEDICAL COMPLICATIONS AND SEQUELÆ OF TYPHOID FEVER. Octavo, 276 pages, 21 engravings and two full-page plates. *Just ready.* Cloth, $2.40, *net.*

A very valuable production. One of the very best products of Dr. Hare and one that every man can read with great profit.—*Cleveland Journal of Medicine.*

HARE (HOBART AMORY, EDITOR). A SYSTEM OF PRACTICAL THERAPEUTICS. In a series of contributions by eminent practitioners. In four large octavo volumes comprising about 4500 pages, with about 550 engravings. Vol. IV., *just ready. For sale by subscription only.* Full prospectus free on application to the Publishers. Regular price, Vol. IV., cloth, $6; leather, $7; half Russia, $8. Price Vol. IV. to former or new subscribers to complete work, cloth, $5; leather, $6; half Russia, $7. Complete work, cloth, $20; leather, $24; half Russia, $28.

The great value of Hare's *System of Practical Therapeutics* has led to a widespread demand for a new volume to represent advances in treatment made since the publication of the first three. More than fulfilling this request the Editor has secured contributions from practically a new corps of equally eminent authors, so that entirely fresh and original matter is ensured. The plan of the work, which proved so successful, has been followed in this new volume, which will be found to present the latest developments and applications of this most practical branch of the medical art. The entire *System* is an unrivalled encyclopædia on the practical parts of medicine, and merits the great success it has won for that reason.

HARTSHORNE (HENRY). ESSENTIALS OF THE PRINCIPLES AND PRACTICE OF MEDICINE. Fifth edition. In one 12mo. volume, 669 pages, with 144 engravings. Cloth, $2.75.

——— A HANDBOOK OF ANATOMY AND PHYSIOLOGY. In one 12mo. volume of 310 pages, with 220 engravings. Cloth, $1.75.

——— A CONSPECTUS OF THE MEDICAL SCIENCES. Comprising Manuals of Anatomy, Physiology, Chemistry, Materia Medica, Practice of Medicine, Surgery and Obstetrics. Second edition. In one royal 12mo. vol. of 1028 pages, with 477 illus. Cloth, $4.25; leather, $5.

HAYDEN (JAMES R.). A MANUAL OF VENEREAL DISEASES. New (2d) edition. In one 12mo. volume of 304 pages, with 54 engravings. Cloth, $1.50, *net.*

It is practical, concise, definite and of sufficient fulness to be satisfactory.—*Chicago Clinical Review.*

This work gives all of the practically essential information about the three venereal diseases, gonorrhœa, the chancroid and syphilis. In diagnosis and treatment it is particularly thorough, and may be relied upon as a guide in the management of this class of diseases.—*Northwestern Lancet.*

It is well written, up to date, and will be found very useful.—*International Medical Magazine.*

HAYEM (GEORGES) AND HARE (H. A.). PHYSICAL AND NATURAL THERAPEUTICS. The Remedial Use of Heat, Electricity, Modifications of Atmospheric Pressure, Climates and Mineral Waters. Edited by Prof. H. A. HARE, M. D. In one octavo volume of 414 pages, with 113 engravings. Cloth, $3.

This well-timed up-to-date volume is particularly adapted to the requirements of the general practitioner. The section on mineral waters is most scientific and practical. Some 200 pages are given up to electricity and evidently embody the latest scientific information on the subject. Altogether this work is the clearest and most practical aid to the study of nature's therapeutics that has yet come under our obser vation.—*The Medical Fortnightly.*

For many diseases the most potent remedies lie outside of the materia medica, a fact yearly receiving wider recognition. Within this large range of applicability, physical agencies when compared with drugs are more direct and simple in their results. Medical literature has long been rich in treatises upon medical agents, but an authoritative work upon the other great branch of therapeutics has until now been a desideratum. The section on climate, rewritten by Prof. Hare, will, for the first time, place the abundant resources of our country at the intelligent command of American practitioners. — *The Kansas City Medical Index.*

HERMAN (G. ERNEST). FIRST LINES IN MIDWIFERY. In one 12mo. vol. of 198 pages, with 80 engravings. Cloth, $1.25. See *Student's Series of Manuals*, page 27.

HERMANN (L.). EXPERIMENTAL PHARMACOLOGY. A Handbook of the Methods for Determining the Physiological Actions of Drugs. Translated by ROBERT MEADE SMITH, M. D. In one 12mo. volume of 199 pages, with 32 engravings. Cloth, $1.50.

HERRICK (JAMES B.). A HANDBOOK OF DIAGNOSIS. In one handsome 12mo. volume of 429 pages, with 80 engravings and 2 colored plates. Cloth, $2.50.

Excellently arranged, practical, concise, up-to-date, and eminently well fitted for the use of the practitioner as well as of the student.—*Chicago Med. Recorder.*

This volume accomplishes its objects more thoroughly and completely than any similar work yet published. Each section devoted to diseases of special systems is preceded with an exposition of the methods of physical, chemical and microscopical examination to be employed in each class. The technique of blood examination, including color analysis, is very clearly stated. Uranalysis receives adequate space and care.—*New York Med. Journal.*

We commend the book not only to the undergraduate, but also to the physician who desires a ready means of refreshing his knowledge of diagnosis in the exigencies of professional life.—*Memphis Medical Monthly.*

HILL (BERKELEY). SYPHILIS AND LOCAL CONTAGIOUS DISORDERS. In one 8vo. volume of 479 pages. Cloth, $3.25.

HILLIER (THOMAS). A HANDBOOK OF SKIN DISEASES. Second edition. In one royal 12mo. volume of 353 pages, with two plates. Cloth, $2.25.

HIRST (BARTON C.) AND PIERSOL (GEORGE A.). HUMAN MONSTROSITIES. Magnificent folio, containing 220 pages of text and illustrated with 123 engravings and 39 large photographic plates from nature. In four parts, price each, $5. *Limited edition. For sale by subscription only.*

HOBLYN (RICHARD D.). A DICTIONARY OF THE TERMS USED IN MEDICINE AND THE COLLATERAL SCIENCES. In one 12mo. volume of 520 double-columned pages. Cloth, $1.50; leather, $2.

HODGE (HUGH L.). ON DISEASES PECULIAR TO WOMEN, INCLUDING DISPLACEMENTS OF THE UTERUS. Second and revised edition. In one 8vo. vol. of 519 pp., with illus. Cloth, $4.50

HOFFMANN (FREDERICK) AND POWER (FREDERICK B.). A MANUAL OF CHEMICAL ANALYSIS, as Applied to the Examination of Medicinal Chemicals and their Preparations. Third edition, entirely rewritten and much enlarged. In one handsome octavo volume of 621 pages, with 179 engravings. Cloth, $4.25.

HOLMES (TIMOTHY). A TREATISE ON SURGERY. Its Principles and Practice. A new American from the fifth English edition. Edited by T. PICKERING PICK, F.R.C.S. In one handsome octavo volume of 1008 pages, with 428 engravings. Cloth, $6; leather, $7.

——— A SYSTEM OF SURGERY. With notes and additions by various American authors. Edited by JOHN H. PACKARD, M. D. In three very handsome 8vo. volumes containing 3137 double-columned pages, with 979 engravings and 13 lithographic plates. Per volume, cloth, $6; leather, $7; half Russia, $7.50. *For sale by subscription only.*

HORNER (WILLIAM E.). SPECIAL ANATOMY AND HISTOLOGY. Eighth edition, revised and modified. In two large 8vo. volumes of 1007 pages, containing 320 engravings. Cloth, $6.

HUDSON (A.). LECTURES ON THE STUDY OF FEVER. In one octavo volume of 308 pages. Cloth, $2.50.

HUTCHISON (ROBERT) AND RAINY (HARRY). CLINICAL METHODS. A GUIDE TO THE PRACTICAL STUDY OF MEDICINE. In one 12mo. volume of 562 pages, with 137 engravings and 8 colored plates. Cloth, $3.00.

A comprehensive, clear and remarkably up-to-date guide to clinical diagnosis. The illustrations are plentiful and excellent. As examples of the more recent additions to medical knowledge which receive recognition, we mention Widal's test for typhoid and the Neuron theory of the nervous system.—*Montreal Medical Journal.*

HUTCHINSON (JONATHAN). SYPHILIS. In one pocket-size 12mo. volume of 542 pages, with 8 chromo-lithographic plates. Cloth, $2.25. See *Series of Clinical Manuals*, p. 25.

HYDE (JAMES NEVINS). A PRACTICAL TREATISE ON DISEASES OF THE SKIN. New (4th) edition, thoroughly revised. In one octavo volume of 815 pages, with 110 engravings and 12 full-page plates, 4 of which are colored. Cloth, $5.25; leather, $6.25.

This edition has been carefully revised, and every real advance has been recognized. The work answers the needs of the general practitioner, the specialist, and the student.—*The Ohio Med. Jour.*

A treatise of exceptional merit characterized by conscientious care and scientific accuracy.—*Buffalo Med. Journal.*

A complete exposition of our knowledge of cutaneous medicine as it exists to-day. The teaching inculcated throughout is sound as well as practical.—*The American Journal of the Medical Sciences.*

It is the best one-volume work that we know. The student who gets this book will find it a useful investment, as it will well serve him when he goes into practice.—*Virginia Medical Semi-Monthly.*

A full and thoroughly modern text-book on dermatology.—*The Pittsburg Medical Review.*

It is the most practical handbook on dermatology with which we are acquainted.—*The Chicago Medical Recorder.*

JACKSON (GEORGE THOMAS). THE READY-REFERENCE HANDBOOK OF DISEASES OF THE SKIN. New (3d) edition. In one 12mo. volume of 637 pages, with 75 illustrations and a colored plate. *Just ready.* Cloth, $2.50, *net.*

As a student's manual, it may be considered beyond criticism. The book is singularly full.—*St. Louis Medical and Surgical Journal.*

Without doubt forms one of the best guides for the beginner in dermatology that is to be found in the English language.—*Medicine.*

JAMIESON (W. ALLAN). DISEASES OF THE SKIN. Third edition. In one octavo volume of 656 pages, with 1 engraving and 9 double-page chromo-lithographic plates. Cloth, $6.

JEWETT (CHARLES). ESSENTIALS OF OBSTETRICS. In one 12mo. volume of 356 pages, with 80 engravings and 3 colored plates. Cloth, $2.25. *Just ready.*

An exceedingly useful manual for student and practitioner. The author has succeeded unusually well in condensing the text and in arranging it in attractive and easily tangible form. The book is well illustrated throughout.—*Nashville Jour. of Medicine and Surgery.*

——— THE PRACTICE OF OBSTETRICS. By American Authors. One large octavo volume of 763 pages, with 441 engravings in black and colors, and 22 full-page colored plates. *Just ready.* Cloth, $5.00, *net;* leather, $6.00, *net.*

A clear and practical treatise upon obstetrics by well-known teachers of the subject. A special feature of this work would seem to be the excellent illustrations with which the book abounds. The work is sure to be popular with medical students, as well as being of extreme value to the practitioner. — *The Medical Age.*

JONES (C. HANDFIELD). CLINICAL OBSERVATIONS ON FUNCTIONAL NERVOUS DISORDERS. Second American edition. In one octavo volume of 340 pages. Cloth, $3.25.

JULER (HENRY). A HANDBOOK OF OPHTHALMIC SCIENCE AND PRACTICE. Second edition. In one octavo volume of 549 pages, with 201 engravings, 17 chromo-lithographic plates, test-types of Jaeger and Snellen, and Holmgren's Color-Blindness Test. Cloth, $5.50; leather, $6.50.

The volume is particularly rich in matter of practical value, such as directions for diagnosing, use of instruments, testing for glasses, for color blindness, etc. The sections devoted to treatment are singularly full and concise.—*Medical Age.*

KING (A. F. A.). A MANUAL OF OBSTETRICS. Seventh edition. In one 12mo. volume of 573 pages, with 223 illustrations. Cloth, $2.50.

From first to finish it is thoroughly practical, concise in expression, well illustrated, and includes a statement of nearly every fact of importance discussed in obstetric treatises or cyclopedias. The well-arranged index renders the book useful to the practitioner who is in haste to refresh his memory. — *Virginia Medical Semi-Monthly.*

KIRK (EDWARD C.). OPERATIVE DENTISTRY. Handsome octavo of 700 pages, with 751 illustrations. *Just ready.* See *American Text-Books of Dentistry*, page 2.

We have only the highest praise for this valuable work. It is replete in every particular, and surpasses anything of the kind heretofore attempted. We can heartily recommend it to the profession.—*The Ohio Dental Journal.*

KLEIN (E.). ELEMENTS OF HISTOLOGY. New (5th) edition. In one 12mo. volume of 506 pages, with 296 engravings. *Just ready.* Cloth, $2.00, *net.* See *Student's Series of Manuals*, page 27.

It is the most complete and concise work of the kind that has yet emanated from the press.—*The Medical Age.*

This work deservedly occupies a first place as a text-book on histology.—*Canadian Practitioner.*

LANDIS (HENRY G.). THE MANAGEMENT OF LABOR. In one handsome 12mo. volume of 329 pages, with 28 illus. Cloth, $1.75.

LA ROCHE (R.). YELLOW FEVER. In two 8vo. volumes of 1468 pages. Cloth, $7.

LAURENCE (J. Z.) AND MOON (ROBERT C.). A HANDY-BOOK OF OPHTHALMIC SURGERY. Second edition. In one octavo volume of 227 pages, with 66 engravings. Cloth, $2.75.

LEA'S SERIES OF POCKET TEXT-BOOKS, edited by BERN B. GALLAUDET, M. D. Covering the entire field of Medicine in a series of 16 very handsome 12mo. volumes of 350-450 pages each, profusely illustrated. Compendious, clear, trustworthy and modern. The following volumes constitute the series.

COATES' Bacteriology and Hygiene. BROCKWAY'S Anatomy. COLLINS and ROCKWELL'S Physiology. MARTIN and ROCKWELL'S Chemistry and Physics. NICHOLS and VALE'S Histology and Pathology. SCHLEIF'S Materia Medica, Therapeutics, Medical Latin, etc. MALSBARY'S Practice of Medicine. COLLINS' Diagnosis. POTTS' Nervous and Mental Diseases. GALLAUDET'S Surgery. LIKES' Genito-Urinary and Venereal Diseases. GRINDON'S Dermatology. BALLENGER and WIPPERN'S Diseases of the Eye, Ear, Throat and Nose. EVANS' Obstetrics. CROCKETT'S Gynecology. TUTTLE'S Diseases of Children.

For separate notices see under various authors' names.

LEA (HENRY C.). A HISTORY OF AURICULAR CONFESSION AND INDULGENCES IN THE LATIN CHURCH. In three octavo volumes of about 500 pages each. Per volume, cloth, $3.00.

—— CHAPTERS FROM THE RELIGIOUS HISTORY OF SPAIN; CENSORSHIP OF THE PRESS; MYSTICS AND ILLUMINATI-THE ENDEMONIADAS; EL SANTO NIÑO DE LA GUARDIA; BRIANDA DE BARDAXI. 12mo., 522 pages. Cloth, $2.50.

—— FORMULARY OF THE PAPAL PENITENTIARY. In one octavo volume of 221 pages, with frontispiece. Cloth, $2.50.

—— SUPERSTITION AND FORCE; ESSAYS ON THE WAGER OF LAW, THE WAGER OF BATTLE, THE ORDEAL AND TORTURE. Fourth edition, thoroughly revised. In one handsome royal 12mo. volume of 629 pages. Cloth, $2.75.

—— STUDIES IN CHURCH HISTORY. The Rise of the Temporal Power—Benefit of Clergy—Excommunication. New edition. In one handsome 12mo. volume of 605 pages. Cloth, $2.50.

—— AN HISTORICAL SKETCH OF SACERDOTAL CELIBACY IN THE CHRISTIAN CHURCH. Second edition. In one handsome octavo volume of 685 pages. Cloth, $4.50.

LEHMANN (C. G.). A MANUAL OF CHEMICAL PHYSIOLOGY. In one 8vo. volume of 327 pages, with 41 engravings. Cloth, $2.25.

LIKES (SYLVAN H.). A POCKET TEXT-BOOK OF GENITO-URINARY AND VENEREAL DISEASES. In one handsome 12mo. volume of about 350 pages, with many illustrations. *Shortly.* *Lea's Series of Pocket Text-books*, edited by BERN B. GALLAUDET, M. D. See page 18.

LOOMIS (ALFRED L.) AND THOMPSON (W. GILMAN, EDITORS). A SYSTEM OF PRACTICAL MEDICINE. In Contributions by Various American Authors. In four very handsome octavo volumes of about 900 pages each, fully illustrated in in black and colors. *Complete work now ready.* Per volume, cloth, $5; leather, $6; half Morocco, $7. *For sale by subscription only.* Full prospectus free on application to the Publishers. See *American System of Practical Medicine*, page 2.

LUFF (ARTHUR P.). MANUAL OF CHEMISTRY, for the use of Students of Medicine. In one 12mo. volume of 522 pages, with 36 engravings. Cloth, $2. See *Student's Series of Manuals*, page 27.

LYMAN (HENRY M.). THE PRACTICE OF MEDICINE. In one very handsome octavo volume of 925 pages, with 170 engravings. Cloth, $4.75; leather, $5.75.

Complete, concise, fully abreast of the times and needed by all students and practitioners.—*Univ. Med. Mag.*

An exceedingly valuable text-book. Practical, systematic, complete and well balanced.—*Chicago Med. Recorder.*

LYONS (ROBERT D.). A TREATISE ON FEVER. In one octavo volume of 362 pages. Cloth, $2.25.

MACKENZIE (JOHN NOLAND). ON THE NOSE AND THROAT. Handsome octavo, about 600 pages, richly illustrated. *Preparing.*

MAISCH (JOHN M.). A MANUAL OF ORGANIC MATERIA MEDICA. New (7th) edition, thoroughly revised by H. C. C. MAISCH, Ph. G., Ph. D. In one very handsome 12mo. volume of 512 pages, with 285 engravings. *Just ready.* Cloth, $2.50, *net.*

Used as text-book in every college of pharmacy in the United States and recommended in medical colleges.—*American Therapist.*

Noted on both sides of the Atlantic and esteemed as much in Germany as in America. The work has no equal.—*Dominion Med. Monthly.*

The best handbook upon pharmacognosy of any published in this country.—*Boston Med. & Sur. Jonr.*

MALSBARY (GEORGE E.). A POCKET TEXT-BOOK OF THEORY AND PRACTICE OF MEDICINE. In one handsome 12mo. volume of 405 pages, with 45 illustrations. *Just ready.*. Cloth, $1.75, *net;* flexible red leather, $2.25, *net. Lea's Series of Pocket Text-books*, edited by BERN B. GALLAUDET, M. D. See page 18.

MANUALS. See *Student's Quiz Series*, page 27, *Student's Series of Manuals*, page 27, and *Series of Clinical Manuals*, page 25.

MARSH (HOWARD). DISEASES OF THE JOINTS. In one 12mo. volume of 468 pages, with 64 engravings and a colored plate. Cloth, $2. See *Series of Clinical Manuals*, page 25.

MARTIN (EDWARD). A MANUAL OF SURGICAL DIAGNOSIS. In one 12mo. volume of about 400 pp., fully illustrated. *Preparing.*

MARTIN (WALTON) AND ROCKWELL (WM. H.). A POCKET TEXT-BOOK OF CHEMISTRY AND PHYSICS. In one handsome 12mo. volume of about 350 pages, with many illustrations. *Shortly. Lea's Series of Pocket Text-books*, edited by BERN B. GALLAUDET, M. D. See page 18.

MAY (C. H.). MANUAL OF THE DISEASES OF WOMEN. For the use of Students and Practitioners. Second edition, revised by L. S. RAU, M. D. In one 12mo. volume of 360 pages, with 31 engravings. Cloth, $1.75.

MEDICAL NEWS POCKET FORMULARY, see page 32.

MITCHELL (S. WEIR). CLINICAL LESSONS ON NERVOUS DISEASES. In one 12mo. volume of 299 pages, with 19 engravings and 2 colored plates. Cloth, $2.50. Of the hundred numbered copies with the Author's signed title page a few remain; these are offered in green cloth, gilt top, at $3.50, *net.*

The book treats of hysteria, recurrent melancholia, disorders of sleep, choreic movements, false sensations of cold, ataxia, hemiplegic pain, treatment of sciatica, erythromelalgia, reflex ocularneurosis, hysteric contractions, rotary movements in the feeble minded, etc. Few can speak with more authority than the author.—*The Journal of the American Medical Association.*

MITCHELL (JOHN K.). REMOTE CONSEQUENCES OF INJURIES OF NERVES AND THEIR TREATMENT. In one handsome 12mo. volume of 239 pages, with 12 illustrations. Cloth, $1.75.

Injuries of the nerves are of frequent occurrence in private practice, and often the cause of intractable and painful conditions, consequently this volume is of especial interest. Doctor Mitchell has had access to hospital records for the last thirty years, as well as to the government documents, and has skilfully utilized his opportunities. —*The Med. Age.*

MORRIS (MALCOLM). DISEASES OF THE SKIN. New (2d) edition. In one 12mo. volume of 601 pages, with 10 chromo-lithographic plates and 26 engravings. Cloth, $3.25, *net. Just ready.*

MÜLLER (J.). PRINCIPLES OF PHYSICS AND METEOROLOGY. In one large 8vo. vol. of 623 pages, with 538 cuts. Cloth, $4.50.

MUSSER (JOHN H.). A PRACTICAL TREATISE ON MEDICAL DIAGNOSIS, for Students and Physicians. New (3d) edition, thoroughly revised. In one octavo volume of 1082 pages, with 253 engravings and 48 full-page colored plates. *Just ready.* Cloth, $6.00, *net;* leather, $7.00, *net.*

Notices of previous edition are appended.

We have no work of equal value in English. — *University Medical Magazine.*

His descriptions of the diagnostic manifestations of diseases are accurate. This work will meet all the requirements of student and physician.—*The Medical News.*

From its pages may be made the diagnosis of every malady that afflicts the human body, including those which in general are dealt with only by the specialist.—*Northwestern Lancet.*

It so thoroughly meets the precise demands incident to modern research that it has been adopted as a leading text-book by the medical colleges of this country.—*North American Practitioner.*

Occupies the foremost place as a thorough, systematic treatise.—*Ohio Medical Journal.*

The best of its kind, invaluable to the student, general practitioner and teacher.—*Montreal Medical Journal.*

NATIONAL DISPENSATORY. See *Stillé, Maisch & Caspari*, p. 27.

NATIONAL FORMULARY. See *Stillé, Maisch & Caspari's National Dispensatory*, page 27.

NATIONAL MEDICAL DICTIONARY. See *Billings*, page 4.

NETTLESHIP (E.). DISEASES OF THE EYE. New (5th) American from sixth English edition, thoroughly revised. In one 12mo. volume of 521 pages, with 161 engravings, and 2 colored plates, test-types, formulæ and color-blindness test. Cloth, $2.25. *Just ready.*

By far the best student's text-book on the subject of ophthalmology and is conveniently and concisely arranged.—*The Clinical Review.*

It has been conceded by ophthalmologists generally that this work for compactness, practicality and clearness has no superior in the English language. — *Journal of Medicine and Science.*

The present edition is the result of revision both in England and America, and therefore contains the latest and best ophthalmological ideas of both continents.—*The Physician and Surgeon.*

NICHOLS (JOHN B.) AND VALE (F. P.). A POCKET TEXT-BOOK OF HISTOLOGY AND PATHOLOGY. In one handsome 12mo. volume of 452 pages, with 213 illustrations. *Just ready.* Cloth, $1.75, *net:* flexible red leather, $2.25, *net.*

Lea's Series of Pocket Text-books, edited by BERN B. GALLAUDET, M. D. See page 18.

NORRIS (WM. F.) AND OLIVER (CHAS. A.). TEXT-BOOK OF OPHTHALMOLOGY. In one octavo volume of 641 pages, with 357 engravings and 5 colored plates. Cloth, $5; leather, $6.

A safe and admirable guide, well qualified to furnish a working knowledge of ophthalmology. — *Johns Hopkins Hospital Bulletin.*

It is practical in its teachings. We unreservedly endorse it as the best, the safest and the most comprehensive volume upon the subject that has ever been offered to the American medical public.—*Annals of Ophthalmology and Otology.*

OWEN (EDMUND). SURGICAL DISEASES OF CHILDREN. In one 12mo. volume of 525 pages, with 85 engravings and 4 colored plates. Cloth, $2. See *Series of Clinical Manuals*, page 25.

PARK (ROSWELL). A TREATISE ON SURGERY BY AMERICAN AUTHORS. New and condensed edition. *Just ready.* In one royal octavo volume of 1261 pages, with 625 engravings and 37 full-page plates. Cloth, $6.00, *net*; leather, $7.00, *net*.

☞This work is also published in a larger edition, comprising two volumes. Volume I., *General Surgery*, 799 pages, with 356 engravings and 21 full-page plates, in colors and monochrome. Volume II., *Special Surgery*, 800 pages, with 430 engravings and 17 full-page plates, in colors and monochrome. Per volume, cloth, $4.50; leather, $5.50, *net*.

The work is fresh, clear and practical, covering the ground thoroughly yet briefly, and well arranged for rapid reference, so that it will be of special value to the student and busy practitioner. The pathology is broad, clear and scientific, while the suggestions upon treatment are clear-cut, thoroughly modern and admirably resourceful.—*Johns Hopkins Hospital Bulletin.*

The latest and best work written upon the science and art of surgery. *Columbus Medical Journal.*

The illustrations are almost entirely new and executed in such a way that they add great force to the text.—*The Chicago Medical Recorder.*

The various writers have embodied the teachings accepted at the present hour.—*The North American Practitioner.*

Both for the student and practitioner it is most valuable. It is thoroughly practical and yet thoroughly scientific.—*Medical News.*

A truly modern surgery, not only in pathology, but also in sound surgical therapeutics. — *New Orleans Med. and Surgical Journal.*

PARK (WILLIAM H.). BACTERIOLOGY IN MEDICINE AND SURGERY. 12mo., 688 pages, with 87 illustrations in black and colors, and 2 plates. *Just ready.* Cloth, $3.00 *net*.

PARRY (JOHN S.). EXTRA-UTERINE PREGNANCY, ITS CLINICAL HISTORY, DIAGNOSIS, PROGNOSIS AND TREATMENT. In one octavo volume of 272 pages. Cloth, $2.50.

PARVIN (THEOPHILUS). THE SCIENCE AND ART OF OBSTETRICS. Third edition. In one handsome octavo volume of 677 pages, with 267 engravings and 2 colored plates. Cloth, $4.25; leather, $5.25.

In the foremost rank among the most practical and scientific medical works of the day.—*Medical News.*

The book is complete in every department, and contains all the necessary detail required by the modern practising obstetrician. — *International Medical Magazine.*

Parvin's work is practical, concise and comprehensive. We commend it as first of its class in the English language.—*Medical Fortnightly.*

PEPPER'S SYSTEM OF MEDICINE. See page 3.

PEPPER (A. J.). FORENSIC MEDICINE. *In press.* See *Student's Series of Manuals*, page 27.

——— SURGICAL PATHOLOGY. In one 12mo. volume of 511 pages, with 81 engravings. Cloth, $2. See *Student's Series of Manuals*, p. 27.

PICK (T. PICKERING). FRACTURES AND DISLOCATIONS. In one 12mo. volume of 530 pages, with 93 engravings. Cloth, $2. See *Series of Clinical Manuals*, page 25.

PLAYFAIR (W. S.). A TREATISE ON THE SCIENCE AND PRACTICE OF MIDWIFERY. Seventh American from the ninth English edition. In one octavo volume of 700 pages, with 207 engravings and 7 plates. Cloth, $3.75 *net;* leather, $4.75, *net. Just ready.*

In the numerous editions which have appeared it has been kept constantly in the foremost rank. It is a work which can be conscientiously recommended to the profession.—*The Albany Medical Annals.*

This work must occupy a foremost place in obstetric medicine as a safe guide to both student and obstetrician. It holds a place among the ablest English-speaking authorities on the obstetric art.—*Buffalo Medical and Surgical Journal.*

An epitome of the science and practice of midwifery, which embodies all recent advances. — *The Medical Fortnightly.*

——— THE SYSTEMATIC TREATMENT OF NERVE PROSTRATION AND HYSTERIA. In one 12mo. volume of 97 pages. Cloth, $1.

POCKET FORMULARY, see page 32.

POCKET TEXT-BOOKS, see page 18.

POLITZER (ADAM). A TEXT-BOOK OF THE DISEASES OF THE EAR AND ADJACENT ORGANS. Second American from the third German edition. Translated by OSCAR DODD, M. D., and edited by SIR WILLIAM DALBY, F. R. C. S. In one octavo volume of 748 pages, with 330 original engravings. Cloth, $5.50.

The anatomy and physiology of each part of the organ of hearing are carefully considered, and then follows an enumeration of the diseases to which that special part of the auditory apparatus is especially liable. The indications for treatment are clear and reliable. We can confidently recommend it, for it contains all that is known upon the subject.—*London Lancet.*

A safe and elaborate guide into every part of otology.—*American Journal of the Medical Sciences.*

POTTS (CHARLES S.). A POCKET TEXT-BOOK OF NERVOUS AND MENTAL DISEASES. In one handsome 12mo. volume of about 450 pages. *Shortly. Lea's Series of Pocket Text-books*, edited by BERN B. GALLAUDET, M. D. See page 18.

PROGRESSIVE MEDICINE, see page 32.

PURDY (CHARLES W.). BRIGHT'S DISEASE AND ALLIED AFFECTIONS OF THE KIDNEY. In one octavo volume of 288 pages, with 18 engravings. Cloth, $2.

PYE-SMITH (PHILIP H.). DISEASES OF THE SKIN. In one 12mo. vol. of 407 pp., with 28 illus., 18 of which are colored. Cloth, $2.

QUIZ SERIES. See *Student's Quiz Series*, page 27.

RALFE (CHARLES H.). CLINICAL CHEMISTRY. In one 12mo. volume of 314 pages, with 16 engravings. Cloth, $1.50. See *Student's Series of Manuals*, page 27.

RAMSBOTHAM (FRANCIS H.). THE PRINCIPLES AND PRACTICE OF OBSTETRIC MEDICINE AND SURGERY. In one imperial octavo volume of 640 pages, with 64 plates and numerous engravings in the text. Strongly bound in leather, $7.

REICHERT (EDWARD T.). A TEXT-BOOK ON PHYSIOLOGY. In one handsome octavo volume of about 800 pages, richly illustrated. *Preparing.*

REMSEN (IRA). THE PRINCIPLES OF THEORETICAL CHEMISTRY. New (5th) edition, thoroughly revised. In one 12mo. volume of 326 pages. Cloth, $2.

A clear and concise explanation of a difficult subject. We cordially recommend it.—*The London Lancet.*

The book is equally adapted to the student of chemistry or the practitioner who desires to broaden his theoretical knowledge of chemistry.—*New Orleans Med. and Surg. Jour.*

The appearance of a fifth edition of this treatise is in itself a guarantee that the work has met with general favor. This is further established by the fact that it has been translated into German and Italian. The treatise is especially adapted to the laboratory student. It ranks unusually high among the works of this class. This edition has been brought fully up to the times.—*American Medico-Surgical Bulletin.*

RICHARDSON (BENJAMIN WARD). PREVENTIVE MEDICINE. In one octavo volume of 729 pages. Cloth, $4; leather, $5.

ROBERTS (JOHN B.). THE PRINCIPLES AND PRACTICE OF MODERN SURGERY. New (2d) edition. In one octavo volume of 838 pages with 473 engravings and 8 plates. *Just ready.* Cloth, $4.25, *net;* leather, $5.25, *net.*

—— THE COMPEND OF ANATOMY. For use in the Dissecting Room and in preparing for Examinations. In one 16mo. volume of 196 pages. Limp cloth, 75 cents.

ROBERTS (SIR WILLIAM). A PRACTICAL TREATISE ON URINARY AND RENAL DISEASES, INCLUDING URINARY DEPOSITS. Fourth American from the fourth London edition. In one very handsome 8vo. vol. of 609 pp., with 81 illus. Cloth, $3.50.

ROBERTSON (J. MCGREGOR). PHYSIOLOGICAL PHYSICS. In one 12mo. volume of 537 pages, with 219 engravings. Cloth, $2. See *Student's Series of Manuals*, page 27.

ROSS (JAMES). A HANDBOOK OF THE DISEASES OF THE NERVOUS SYSTEM. In one handsome octavo volume of 726 pages, with 184 engravings. Cloth, $4.50; leather, $5.50.

SAVAGE (GEORGE H.). INSANITY AND ALLIED NEUROSES, PRACTICAL AND CLINICAL. In one 12mo. volume of 551 pages, with 18 typical engravings. Cloth, $2. See *Series of Clinical Manuals*, page 25.

SCHAFER (EDWARD A.). THE ESSENTIALS OF HISTOLOGY, DESCRIPTIVE AND PRACTICAL. For the use of Students. New (5th) edition. In one handsome octavo volume of 359 pages, with 392 illustrations. Cloth, $3.00, *net*. *Just ready.*

Nowhere else will the same very moderate outlay secure as thoroughly useful and interesting an atlas of structural anatomy.—*The American Journal of the Medical Sciences.*

The most satisfactory elementary text-book of histology in the English language.—*The Boston Med. and Sur. Jour.*

——— A COURSE OF PRACTICAL HISTOLOGY. New (2d) edition. In one 12mo. volume of 307 pages, with 59 engravings. Cloth, $2.25.

SCHLEIF (WILLIAM). MATERIA MEDICA, THERAPEUTICS, PRESCRIPTION WRITING, MEDICAL LATIN, ETC. 12mo., 352 pages. Cloth, $1.50, *net;* flexible red leather, $2.00, *net. Just ready. Lea's Series of Pocket Text-books.* Edited by BERN B. GALLAUDET, M. D. See page 18.

SCHMITZ AND ZUMPT'S CLASSICAL SERIES. Advanced Latin Exercises. Cloth, 60 cts. Schmidt's Elementary Latin Exercises. Cloth, 50 cents. Sallust. Cloth, 60 cents. Nepos. Cloth, 60 cents. Virgil. Cloth, 85 cents. Curtius. Cloth, 80 cents.

SCHOFIELD (ALFRED T.). ELEMENTARY PHYSIOLOGY FOR STUDENTS. In one 12mo. volume of 380 pages, with 227 engravings and 2 colored plates. Cloth, $2.

SCHREIBER (JOSEPH). A MANUAL OF TREATMENT BY MASSAGE AND METHODICAL MUSCLE EXERCISE. Octavo volume of 274 pages, with 117 engravings.

SENN (NICHOLAS). SURGICAL BACTERIOLOGY. Second edition. In one octavo volume of 268 pages, with 13 plates, 10 of which are colored, and 9 engravings. Cloth, $2.

SERIES OF CLINICAL MANUALS. A Series of Authoritative Monographs on Important Clinical Subjects, in 12mo. volumes of about 550 pages, well illustrated. The following volumes are now ready: YEO on Food in Health and Disease, new (2d) edition, $2.50; CARTER and FROST'S Ophthalmic Surgery, $2.25; HUTCHINSON on Syphilis, $2.25; MARSH on Diseases of the Joints, $2; OWEN on Surgical Diseases of Children, $2; PICK on Fractures and Dislocations, $2; SAVAGE on Insanity and Allied Neuroses, $2.

For separate notices, see under various authors' names.

SERIES OF STUDENT'S MANUALS. See page 27.

SIMON (CHARLES E.). CLINICAL DIAGNOSIS, BY MICROSCOPICAL AND CHEMICAL METHODS. New (2d) edition. In one very handsome octavo volume of 530 pages, with 135 engravings and 14 full-page colored plates. Cloth, $3.50. *Just ready.*

This book thoroughly deserves its success. It is a very complete, authentic and useful manual of the microscopical and chemical methods which are employed in diagnosis. Very excellent colored plates illustrate this work.—*New York Medical Journal.*

In all respects entirely up to date.—*Medical Record.*

The chapter on examination of the urine is the most complete and advanced that we know of in the English language.—*Canadian Practitioner.*

SIMON (W.). MANUAL OF CHEMISTRY. A Guide to Lectures and Laboratory Work for Beginners in Chemistry. A Text-book specially adapted for Students of Pharmacy and Medicine. New (6th) edition. In one 8vo. volume of 536 pages, with 46 engravings and 8 plates showing colors of 64 tests. Cloth, $3.00, *net*. *Just ready.*

It is difficult to see how a better book could be constructed. No man who devotes himself to the practice of medicine need know more about chemistry than is contained between the covers of this book.—*The Northwestern Lancet.*

Its statements are all clear and its teachings are practical.—*Virginia Med. Monthly.*

SLADE (D. D.). DIPHTHERIA; ITS NATURE AND TREATMENT. Second edition. In one royal 12mo. vol., 158 pp. Cloth, $1.25.

SMITH (EDWARD). CONSUMPTION; ITS EARLY AND REMEDIABLE STAGES. In one 8vo. volume of 253 pp. Cloth, $2.25.

SMITH (J. LEWIS). A TREATISE ON THE DISEASES OF INFANCY AND CHILDHOOD. Eighth edition, thoroughly revised and rewritten and much enlarged. In one large 8vo. volume of 983 pages, with 273 engravings and 4 full-page plates. Cloth, $4.50; leather, $5.50.

A safe guide for students and physicians.—*The Am. Jour. of Obstetrics.*

For years the leading text-book on children's diseases in America.—*Chicago Medical Recorder.*

The most complete and satisfactory text-book with which we are acquainted.—*American Gynecological and Obstetrical Journal.*

SMITH (STEPHEN). OPERATIVE SURGERY. Second and thoroughly revised edition. In one octavo volume of 892 pages, with 1005 engravings. Cloth, $4; leather, $5.

One of the most satisfactory works on modern operative surgery yet published. The book is a compendium for the modern surgeon.—*Boston Medical and Surgical Journal.*

SOLLY (S. EDWIN). A HANDBOOK OF MEDICAL CLIMATOLOGY. In one handsome octavo volume of 462 pages, with engravings and 11 full-page plates, 5 of which are in colors. Cloth, $4.00. *Just ready.*

A clear and lucid summary of what is known of climate in relation to its influence upon human beings. —*The Therapeutic Gazette.*

The book is admirably planned, clearly written, and the author speaks from an experience of thirty years as an accurate observer and practical therapeutist.—*Maryland Med. Jour.*

Every practitioner of medicine should possess himself of a copy and study it, and we are sure he will never regret it.—*St. Louis Medical and Surgical Journal.*

STILLÉ (ALFRED). CHOLERA; ITS ORIGIN, HISTORY, CAUSATION, SYMPTOMS, LESIONS, PREVENTION AND TREATMENT. In one 12mo. volume of 163 pages, with a chart showing routes of previous epidemics. Cloth, $1.25.

——— THERAPEUTICS AND MATERIA MEDICA. Fourth and revised edition. In two octavo volumes, containing 1936 pages. Cloth, $10; leather, $12.

STILLÉ (ALFRED), MAISCH (JOHN M.) AND CASPARI (CHAS. JR.). THE NATIONAL DISPENSATORY: Containing the Natural History, Chemistry, Pharmacy, Actions and Uses of Medicines, including those recognized in the latest Pharmacopœias of the United States, Great Britain and Germany, with numerous references to the French Codex. Fifth edition, revised and enlarged, including the new U. S. Pharmacopœia, Seventh Decennial Revision. With Supplement containing the new edition of the National Formulary. In one magnificent imperial octavo volume of about 2025 pages. with 320 engravings. Cloth, $7.25; leather, $8. With ready reference Thumb-letter Index. Cloth, $7.75; leather, $8.50.

STIMSON (LEWIS A.). A MANUAL OF OPERATIVE SURGERY. New (3d) edition. In one royal 12mo. volume of 614 pages, with 306 engravings. Cloth, $3.75.

A useful and practical guide for all students and practitioners.—*Am. Journal of the Medical Sciences.*

The book is worth the price for the illustrations alone.—*Ohio Medical Journal.*

STIMSON (LEWIS A.). A TREATISE ON FRACTURES AND DISLOCATIONS. In one handsome octavo volume of 831 pages, with 326 engravings and 20 plates. Cloth, $5.00, *net;* leather, $6.00, *net.*

Prëeminently the authoritative text-book upon the subject. The vast experience of the author gives to his conclusions an unimpeachable value. The work is profusely illustrated. It will be found indispensable to the student and the practitioner alike.—*The Medical Age.*

Taken as a whole, the work is the best one in English to-day.—*St. Louis Medical and Surgical Journal.*

Pointed, practical, comprehensive, exhaustive, authoritative, well written and well arranged.—*Denver Medical Times.*

STUDENT'S QUIZ SERIES. Thirteen volumes, convenient, authoritative, well illustrated, handsomely bound in cloth. 1. Anatomy (double number); 2. Physiology; 3. Chemistry and Physics; 4. Histology, Pathology, and Bacteriology; 5. Materia Medica and Therapeutics; 6. Practice of Medicine; 7. Surgery (double number); 8. Genito-Urinary and Venereal Diseases; 9. Diseases of the Skin; 10. Diseases of the Eye, Ear, Throat and Nose; 11. Obstetrics; 12. Gynecology; 13. Diseases of Children. Price, $1 each, except Nos. 1 and 7, *Anatomy* and *Surgery*, which being double numbers are priced at $1.75 each. Full specimen circular on application to publishers.

STUDENT'S SERIES OF MANUALS. 12mos. of from 300–540 pages, profusely illustrated, and bound in red limp cloth. HERMAN'S First Lines in Midwifery, $1.25; LUFF'S Manual of Chemistry, $2; BRUCE'S Materia Medica and Therapeutics (sixth edition), $1.50. *net.* BELL'S Comparative Anatomy and Physiology, $2; ROBERTSON'S Physiological Physics, $2; GOULD'S Surgical Diagnosis, $2; KLEIN'S Elements of Histology (5th edition), $2.00, *net;* PEPPER'S Surgical Pathology, $2; TREVES' Surgical Applied Anatomy, $2; RALFE'S Clinical Chemistry, $1.50; and CLARKE and LOCKWOOD'S Dissector's Manual, $1.50. The following is in press: PEPPER'S Forensic Medicine.

For separate notices, see under various author's names.

STURGES (OCTAVIUS). AN INTRODUCTION TO THE STUDY OF CLINICAL MEDICINE. In one 12mo. volume. Cloth, $1.25.

SUTTON (JOHN BLAND). SURGICAL DISEASES OF THE OVARIES AND FALLOPIAN TUBES. Including Abdominal Pregnancy. In one 12mo. volume of 513 pages, with 119 engravings and 5 colored plates. Cloth, $3.

TAIT (LAWSON). DISEASES OF WOMEN AND ABDOMINAL SURGERY. Vol. I. contains 546 pages and 3 plates. Cloth, $3.

TANNER (THOMAS HAWKES) ON THE SIGNS AND DISEASES OF PREGNANCY. From the second English edition. In one octavo volume of 490 pages, with 4 colored plates and 16 engravings. Cloth, $4.25.

TAYLOR (ALFRED S.). MEDICAL JURISPRUDENCE. New American from the twelfth English edition, specially revised by CLARK BELL, ESQ., of the N. Y. Bar. In one 8vo. vol. of 831 pages, with 54 engrs. and 8 full-page plates. Cloth, $4.50; leather, $5.50 *Just ready.*

To the student, as to the physician, we would say, get *Taylor* first, and then add as means and inclination enable you.—*American Practitioner and News.*

It is the authority accepted as final by the courts of all English-speaking countries. This is the important consideration for medical men, since in the event of their being summoned as experts or witnesses, it strongly behooves them to be prepared according to the principles and practice everywhere accepted. The work will be found to be thorough, authoritative and modern.—*Albany Law Journal.*

Probably the best work on the subject written in the English language. The work has been thoroughly revised and is up to date.—*Pacific Medical Journal.*

——— ON POISONS IN RELATION TO MEDICINE AND MEDICAL JURISPRUDENCE. Third American from the third London edition. In one octavo volume of 788 pages, with 104 illustrations. Cloth, $5.50; leather, $6.50.

TAYLOR (ROBERT W.). THE PATHOLOGY AND TREATMENT OF VENEREAL DISEASES. In one very handsome octavo volume of 1002 pages, with 230 engravings and 8 colored plates. Cloth, $5.00, *net;* leather, $6.00, *net.*

By long odds the best work on venereal diseases.—*Louisville Medical Monthly.*

In the observation and treatment of venereal diseases his experience has been greater probably than that of any other practitioner of this continent.—*New York Medical Journal.*

The clearest, most unbiased and ably presented treatise as yet published on this vast subject.—*The Medical News.*

Decidedly the most important and authoritative treatise on venereal diseases that has in recent years appeared in English.—*American Journal of the Medical Sciences.*

It is a veritable storehouse of our knowledge of the venereal diseases. It is commended as a conservative, practical, full exposition of the greatest value.—*Chicago Clinical Review.*

The best work on venereal diseases in the English language. It is certainly above everything of the kind.—*The St. Louis Medical and Surgical Journal.*

TAYLOR (ROBERT W.). A PRACTICAL TREATISE ON SEXUAL DISORDERS IN THE MALE AND FEMALE. In one 8vo. vol. of 448 pp., with 73 engravings and 8 colored plates.

The author has presented to the profession the ablest and most scientific work as yet published on sexual disorders, and one which, if carefully followed, will be of unlimited value to both physician and patient.—*Medical News.*

——A CLINICAL ATLAS OF VENEREAL AND SKIN DISEASES. Including Diagnosis, Prognosis and Treatment. In eight large folio parts, measuring 14 x 18 inches, and comprising 213 beautiful figures on 58 full-page chromo-lithographic plates, 85 fine engravings and 425 pages of text. Complete work now ready. Price per part, sewed in heavy embossed paper, $2.50. Bound in one volume, half Russia, $27; half Turkey Morocco, $28. *For sale by subscription only.* Address the publishers. Specimen plates by mail on receipt of ten cents.

TAYLOR (SEYMOUR). INDEX OF MEDICINE. A Manual for the use of Senior Students and others. In one large 12mo. volume of 802 pages. Cloth, $3.75.

THOMAS (T. GAILLARD) AND MUNDÉ (PAUL F.). A PRACTICAL TREATISE ON THE DISEASES OF WOMEN. Sixth edition, thoroughly revised by PAUL F. MUNDÉ, M. D. In one large and handsome octavo volume of 824 pages, with 347 engravings. Cloth, $5; leather, $6.

The best practical treatise on the subject in the English language. It will be of especial value to the general practitioner as well as to the specialist. The illustrations are very satisfactory. Many of them are new and are particularly clear and attractive.—*Boston Med. and Sur. Jour.*

This work, which has already gone through five large editions, and has been translated into French, German, Spanish and Italian, is the most practical and at the same time the most complete treatise upon the subject.—*The Archives of Gynecology, Obstetrics and Pediatrics.*

THOMPSON (SIR HENRY). CLINICAL LECTURES ON DISEASES OF THE URINARY ORGANS. Second and revised edition. In one octavo vol. of 203 pp., with 25 engravings. Cloth, $2.25.

—— THE PATHOLOGY AND TREATMENT OF STRICTURE OF THE URETHRA AND URINARY FISTULÆ. From the third English edition. In one octavo volume of 359 pages, with 47 engravings and 3 lithographic plates. Cloth, $3.50.

THOMSON (JOHN). DISEASES OF CHILDREN. In one crown octavo volume of 350 pages, with 52 illus. Cloth, $1.75, *net. Just ready.*

TODD (ROBERT BENTLEY). CLINICAL LECTURES ON CERTAIN ACUTE DISEASES. In one 8vo. vol. of 320 pp., cloth, $2.50.

TREVES (FREDERICK). OPERATIVE SURGERY. In two 8vo. vols. containing 1550 pp., with 422 illus. Cloth, $9; leath., $11.

—— A SYSTEM OF SURGERY. In Contributions by Twenty-five English Surgeons. In two large octavo volumes. Vol. I., 1178 pages, with 463 engravings and 2 colored plates. Vol. II., 1120 pages, with 487 engravings and 2 colored plates. Complete work, cloth, $16.00.

TREVES (FREDERICK). SURGICAL APPLIED ANATOMY. In one 12mo. volume of 540 pages, with 61 engravings. Cloth, $2. See *Student's Series of Manuals*, page 27.

TUTTLE (GEORGE M.). A POCKET TEXT-BOOK OF DISEASES OF CHILDREN. In one handsome 12mo. volume of 374 pages, with 5 plates. *Just ready.* Cloth, $1.50, *net;* flexible red leather, $2.00, *net. Lea's Series of Pocket Text-books*, edited by BERN B. GALLAUDET, M. D. See p. 18.

VAUGHAN (VICTOR C.) AND NOVY (FREDERICK G.). PTOMAINS, LEUCOMAINS, TOXINS AND ANTITOXINS, or the Chemical Factors in the Causation of Disease. New (3d) edition. In one 12mo. volume of 603 pages. Cloth, $3.

The work has been brought down to date, and will be found entirely satisfactory.—*Journal of the American Medical Association.*

The most exhaustive and most recent presentation of the subject.—*American Jour. of the Med. Sciences.*

The present edition has been not only thoroughly revised throughout but also greatly enlarged, ample consideration being given to the new subjects of toxins and antitoxins.—*Tri-State Medical Journal.*

VISITING LIST. THE MEDICAL NEWS VISITING LIST for 1900. Four styles: Weekly (dated for 30 patients); Monthly (undated for 120 patients per month); Perpetual (undated for 30 patients each week); and Perpetual (undated for 60 patients each week). The 60-patient book consists of 256 pages of assorted blanks. The first three styles contain 32 pages of important data, thoroughly revised, and 160 pages of assorted blanks. Each in one volume, price, $1.25. With thumb-letter index for quick use, 25 cents extra. Special rates to advance-paying subscribers to THE MEDICAL NEWS or THE AMERICAN JOURNAL OF THE MEDICAL SCIENCES, or both. See p. 32.

WATSON (THOMAS). LECTURES ON THE PRINCIPLES AND PRACTICE OF PHYSIC. A new American from the fifth and enlarged English edition, with additions by H. HARTSHORNE, M. D. In two large 8vo. vols. of 1840 pp., with 190 cuts. Cloth, $9; leather, $11.

WEST (CHARLES). LECTURES ON THE DISEASES PECULIAR TO WOMEN. Third American from the third English edition. In one octavo volume of 543 pages. Cloth, $3.75; leather, $4.75.

——— ON SOME DISORDERS OF THE NERVOUS SYSTEM IN CHILDHOOD. In one small 12mo. volume of 127 pages. Cloth, $1.

WHARTON (HENRY R.). MINOR SURGERY AND BANDAGING. New (4th) edition. In one 12mo. volume of 594 pages, with 502 engravings, many of which are photographic. *Just ready.* $3.00, *net.*

We know of no book which more thoroughly or more satisfactorily covers the ground of Minor Surgery and Bandaging.—*Brooklyn Medical Journal.*

Well written, conveniently arranged and amply illustrated. It covers the field so fully as to render it a valuable text-book, as well as a work of ready reference for surgeons.—*North Amer. Practitioner.*

The part devoted to bandaging is perhaps the best exposition of the subject in the English language. It can be highly commended to the student, the practitioner and the specialist.—*The Chicago Medical Recorder.*

WHITLA (WILLIAM). DICTIONARY OF TREATMENT, OR THERAPEUTIC INDEX. Including Medical and Surgical Therapeutics. In one square octavo volume of 917 pages. Cloth, $4.

WILLIAMS (DAWSON). THE MEDICAL DISEASES OF CHILDREN. In one 12mo. volume of 629 pages, with 18 illustrations. *Just ready.* Cloth, $2.50, *net.*

The descriptions of symptoms are full, and the treatment recommended will meet general approval. Under each disease are given the symptoms, diagnoses, prognosis, complications, and treatment. The work is up to date in every sense.—*The Charlotte Medical Journal.*

WILSON (ERASMUS). A SYSTEM OF HUMAN ANATOMY. A new and revised American from the last English edition. Illustrated with 397 engravings. In one octavo volume of 616 pages. Cloth, $4; leather, $5.

——— THE STUDENT'S BOOK OF CUTANEOUS MEDICINE. In one 12mo. volume. Cloth, $3.50.

WINCKEL ON PATHOLOGY AND TREATMENT OF CHILDBED. Translated by JAMES R. CHADWICK, A. M., M. D. With additions by the Author. In one octavo volume of 484 pages. Cloth, $4.

WÖHLER'S OUTLINES OF ORGANIC CHEMISTRY. Translated from the eighth German edition, by IRA REMSEN, M. D. In one 12mo. volume of 550 pages. Cloth, $3.

YEAR-BOOK OF TREATMENT FOR 1892, 1893, 1896, 1897 and 1898. Critical Reviews for Practitioners of Medicine and Surgery. In contributions by 25 well-known medical writers. 12mos., about 500 pages each. Cloth, $1.50. In combination with THE MEDICAL NEWS and THE AMERICAN JOURNAL OF THE MEDICAL SCIENCES, 75 cents.

YEO (I. BURNEY). FOOD IN HEALTH AND DISEASE. New (2d) edition. In one 12mo. volume of 592 pages, with 4 engravings. Cloth, $2.50. See *Series of Clinical Manuals*, page 26.

We doubt whether any book on dietetics has been of greater or more widespread usefulness than has this much-quoted and much-consulted work of Dr. Yeo's. The value of the work is not to be overestimated. —*New York Medical Journal.*

——— A MANUAL OF MEDICAL TREATMENT, OR CLINICAL THERAPEUTICS. Two volumes containing 1275 pages. Cloth, $5.50.

YOUNG (JAMES K.). ORTHOPEDIC SURGERY. In one 8vo. volume of 475 pages, with 286 illustrations. Cloth, $4; leather, $5.

In studying the different chapters, one is impressed with the thoroughness of the work. The illustrations are numerous—the book thoroughly practical—*Medical News.*

It is a thorough, a very comprehensive work upon this legitimate surgical specialty and every page abounds with evidences of practicality. It is the clearest and most modern work upon this growing department of surgery.—*The Chicago Clinical Review.*

PERIODICALS.

PROGRESSIVE MEDICINE.

A Quarterly Digest of New Methods, Discoveries, and Improvements in the Medical and Surgical Sciences by Eminent Authorities. Edited by Dr. Hobart Amory Hare. In four abundantly illustrated, cloth bound, octavo volumes, of 400–500 pages each, issued quarterly, commencing March 1st, 1899. Per annum (4 volumes), $10.00 delivered.

THE MEDICAL NEWS.

Weekly, $4.00 per Annum.

Each number contains 32 quarto pages, abundantly illustrated. A crisp, fresh weekly professional newspaper.

THE AMERICAN JOURNAL OF THE MEDICAL SCIENCES.

Monthly, $4.00 Per Annum.

Each issue contains 128 octavo pages, fully illustrated. The most advanced and enterprising American exponent of scientific medicine.

THE MEDICAL NEWS VISITING LIST.

Four styles, Weekly (dated for 30 patients); Monthly (undated, for 120 patients per month); Perpetual (undated, for 30 patients weekly per year); and Perpetual (undated, for 60 patients per year). Each style in one wallet-shaped book, leather bound, with pocket, pencil and rubber. Price, each, $1.25. Thumb-letter index, 25 cents extra.

THE MEDICAL NEWS POCKET FORMULARY.

Containing 1600 prescriptions representing the latest and most approved methods of administering remedial agents. Strongly bound in leather; with pocket and pencil. Price, $1.50, net.

COMBINATION RATES:

PER ANNUM.

	Alone.	In Combination.
American Journal of the Medical Sciences,	$ 4.00	$7.50
Medical News	4.00	
Progressive Medicine	10.00	$15.00
Medical News Visiting List	1.25	
Medical News Formulary	1.50 net,	
	In all $20.75 for $16.00	

First four above publications in combination . . $15.75
All above publications in combination 16.00

Other Combinations will be quoted on request.
Full Circulars and Specimens free.

LEA BROTHERS & CO., Publishers,

706, 708 & 710 Sansom St., Philadelphia.

111 Fifth Avenue, New York.

