A handbook of ophthalmic science and practice / by Henry E. Juler.

Contributors

Juler, Henry E. 1866-1921.

Publication/Creation

London : Smith, Elder, 1884.

Persistent URL

https://wellcomecollection.org/works/t9b23uqv

License and attribution

This work has been identified as being free of known restrictions under copyright law, including all related and neighbouring rights and is being made available under the Creative Commons, Public Domain Mark.

You can copy, modify, distribute and perform the work, even for commercial purposes, without asking permission.

wellcome collection

Wellcome Collection
183 Euston Road
London NW1 2BE UK
T +44 (0)20 7611 8722
E library@wellcomecollection.org
https://wellcomecollection.org


22101807167

Digitized by the Internet Archive
in 2015

https://archive.org/details/b20392382

With the Author's compliments

OPHTHALMIC SCIENCE AND PRACTICE

8752

A HANDBOOK OF

OPHTHALMIC SCIENCE

AND PRACTICE

BY

HENRY E. JULER, F.R.C.S.

OPHTHALMIC SURGEON TO ST MARY'S HOSPITAL; SURGEON TO THE ROYAL WESTMINSTER OPHTHALMIC HOSPITAL; CONSULTING OPHTHALMIC SURGEON TO THE LONDON LOCK HOSPITALS

WITH ILLUSTRATIONS

Second Edition

LONDON
SMITH, ELDER, & CO., 15 WATERLOO PLACE
1893

[*All rights reserved*]

89
06739

M20491

WELLCOME INSTITUTE LIBRARY
Coll. welMOmec
Call No. WW100 1893 J94h

PREFACE

TO

THE SECOND EDITION.

In the Second Edition of this work considerable alterations and additions have been made both in the text and in the illustrations.

I regret that Mr. Adams Frost has not been able to assist me with the chapter on Refraction, but his place has been taken by Mr. John Griffith. I have to thank Mr. Griffith also for much help in the preparation of the Photomicrographs, Original Drawings, and the derivations of Ophthalmic Terms to be found in the Index; and Mr. Tillinghurst Atwool for many new Coloured Drawings of the Fundus Oculi.

HENRY JULER.

23 Cavendish Square, W.

PREFACE

TO

THE FIRST EDITION.

In the preparation of the following work, it has been my endeavour to produce concise descriptions and typical illustrations of all the important affections of the eye.

With one exception, the coloured plates have all been taken from cases met with in the course of clinical work, chiefly at the Royal Westminster Ophthalmic Hospital, St. Mary's Hospital, and the Royal London Ophthalmic Hospital, Moorfields. With regard to the drawings of these and the other illustrations, I have received valuable suggestions and assistance from Mr. E. Noble Smith.

The chapter on Refraction has been jointly written by my colleague Mr. Adams Frost and myself, and that on Colour-Vision is entirely his work.

My best thanks are due to my friend and colleague Mr. Anderson Critchett for the kind way in which he has allowed me to make use of any cases coming under his, or our joint, care at St. Mary's Hospital, and for many valuable practical suggestions as to diagnosis and treatment.

I also have to thank Dr. E. J. EDWARDES for considerable help in the chapter on the Optic Nerve and Retina, more especially with regard to the views of Continental writers.

Finally, I am indebted to Mr. ADAMS FROST and Mr. ARTHUR K. WILLIS for their valuable help and suggestions in passing the book through the press.

77 WIMPOLE STREET, CAVENDISH SQUARE, W
May 1884.

CONTENTS.

CHAPTER I.

THE EYELIDS.

PAGE

Anatomy and physiology—Blepharitis—Phtheiriasis—Œdema—Hordeolum—Chalazion—Translucent cysts—Dermoid cyst—Nævi—Xanthelasma—Epithelioma (Rodent ulcer)—Papilloma—Molluscum contagiosum — Sarcoma — Chancre — Gumma — Blepharospasm — Ptosis — Trichiasis—Entropion—Ectropion—Epicanthus—Injuries—Wounds—Burns — Herpes ophthalmicus — Ankyloblepharon — Symblepharon—Coloboma palpebræ 1

CHAPTER II.

THE LACHRYMAL APPARATUS.

Anatomy and physiology—Diseases of the lachrymal gland—Hypertrophy—Sarcoma—Extirpation—Cysts—Fistula of gland—Displacement of puncta—Slitting up canaliculus—Probing—Obstruction of canaliculi and of nasal duct—Abscess of lachrymal sac—Fistula of sac . . 37

CHAPTER III.

THE CONJUNCTIVA.

Anatomy and physiology—Catarrhal conjunctivitis—Purulent ophthalmia—Granular conjunctivitis—Membranous conjunctivitis—Phlyctenular conjunctivitis—Spring catarrh—Pterygium—Pinguecula—Amyloid degeneration—Xerosis—Pemphigus—Sarcoma—Lupus—Injuries . 54

CHAPTER IV.

THE CORNEA.

Anatomy and physiology—Oblique focal illumination—Inflammation—Interstitial keratitis—Punctate keratitis—Vascular keratitis (Pannus)—Peritomy—Inoculation—Jequirity ophthalmia—Phlyctenular keratitis — Herpes corneæ — Suppurative keratitis — Abscess — Onyx — Hypopyon—Ulcers (superficial, deep, serpiginous)—Paracentesis—Saemisch's operation—Galvano-cautery—Opacities of the cornea—Tattooing—Transplantation — Deposits — Anterior staphyloma — Abscission and evisceration—Enucleation of the eye—Artificial eyes—Conical cornea—Wounds—Foreign bodies—Tumours—Epithelioma—Sarcoma 91

CHAPTER V.

THE SCLEROTIC.

PAGE

Anatomy and physiology—Canal of Schlemm—Ligamentum pectinatum—Capsule of Tenon—Inflammation—Episcleritis—Sclerotitis—Contusions—Rupture—Wounds—Foreign body 140

CHAPTER VI.

THE TUNICA VASCULOSA.

The iris and pupil—The ciliary body—The choroid—The lymphatics of the eye—Iritis—Serous iritis—Plastic iritis—Suppurative iritis—Chronic iritis—Tubercular iritis—Posterior synechia—Cyclitis—Irido-cyclitis—The normal fundus—Choroiditis (plastic, suppurative, and irido-choroiditis)—Pseudo-glioma—Disseminated choroiditis—Central choroiditis—Peripheral choroiditis—Diffuse choroiditis—Myopic choroiditis—Posterior staphyloma—Chronic irido-choroiditis—Tubercle of choroid—Rupture of choroid—Sympathetic irritation—Sympathetic ophthalmitis—Tumours—Gummata—Miliary tubercle—Sarcomata—Congenital affections—Irideremia—Coloboma—Persistent pupillary membrane—Polycoria—Heterochromia—Albinism—Congenital crescent—Corectopia—Iridectomy—Iridodesis—Iridotomy . 150

CHAPTER VII.

THE OPTIC NERVE AND RETINA.

Anatomy and physiology of the optic nerve—Ophthalmoscopic appearance of the optic disc—Anatomy and physiology of the retina—Appearance of the retina—Congenital anomalies—Coloboma of the retina—Opaque nerve-fibres—Vascular peculiarities—Pigmentary deposits—The physiological cup—The scleral ring—Hyperæmia of the disc—Optic neuritis (papillitis)—Optic nerve atrophy—Optic nerve hæmorrhages—Ischæmia of the retina—Embolism of the retinal arteries—Retinal hæmorrhages—Retinitis—Albuminuric retinitis—Diabetic retinitis—Leucocythæmic retinitis—Syphilitic retinitis—Pigmentary retinitis—Detachment of retina—Glioma of retina—Pseudo-glioma . . . 211

CHAPTER VIII.

THE VISUAL FIELD AND THE PERIMETER.

The visual field—The perimeter—Scotomata—The blind spot—McHardy's perimeter—Priestley Smith's perimeter—Importance of perimetry—Field of fixation—The angle 'gamma' 258

CHAPTER IX.

AMAUROSIS, AMBLYOPIA, AND SOME FUNCTIONAL DISORDERS OF VISION.

Amaurosis—Tobacco amblyopia—Amaurosis in infancy—Hemianopsia—Hysterical and cerebral hemianæsthesia—Night-blindness—Snow-blindness—Malingering 271

CHAPTER X.

COLOUR-VISION AND ITS DEFECTS.

PAGE

Solar spectrum—Complementary colours—Young's theory—Young-Helmholtz theory—Hering's theory—Congenital defects of colour-vision—Total colour-blindness—Complete blindness for one of the fundamental colours—Incomplete blindness for one of the fundamental colours—Incomplete blindness for all three—Methods of testing colour-vision—Holmgren's wools—Thomson's arrangement of Holmgren's wools—Frequency of colour-blindness 283

CHAPTER XI.

ON THE CRYSTALLINE LENS.

Anatomy of lens—Suspensory ligament—Cataract—Varieties of cataract—Causes—Symptoms—Treatment—Artificial pupil—Solution—Needle operation—Linear operation—Suction operations—Extraction of the entire cataract—Preliminary iridectomy—Flap operation—Graefe's linear operation—Modifications of Graefe's operation—Irrigation—Accidents and complications of extraction—After-treatment—Spectacles—Opaque capsule—Dislocation of the lens 303

CHAPTER XII.

ON THE VITREOUS HUMOUR.

Anatomy—Muscæ volitantes—Opacities in the vitreous—Degenerative changes—Abnormal fluidity—Synchisis scintillans—Foreign bodies—The electro-magnet—Cysticercus—Pseudo-glioma—Hæmorrhages . 347

CHAPTER XIII.

GLAUCOMA.

Symptoms—Premonitory—Increased tension—Cupping of disc—Pulsation of vessels—Contraction of visual field—Varieties—Pathology—Treatment—Secondary glaucoma 354

CHAPTER XIV.

ERRORS OF REFRACTION.

Section I.—OPTICAL PRINCIPLES.

Laws of reflection—Reflection by a plane surface—Reflection by a concave surface—Reflection by a convex surface—Laws of refraction—Refraction at parallel surfaces—Refraction through a prism—Refraction at single spherical surface—Refraction through a biconvex lens—Images formed by spherical lenses—Spherical aberration—Chromatic aberration 375

Section II.—THE EYE CONSIDERED AS AN OPTICAL INSTRUMENT.

Construction of the eye—Angle alpha and gamma—Frost's artificial eye—Optical defects of the eye—Visual angle and visual acuteness—Snellen's test-types 392

PAGE

Section III.—Normal Refraction.

Emmetropia—Definition—An eye at rest—Accommodation—Amplitude of accommodation—Convergence—Range of convergence—Metre-angle—Prisms—Landolt's dynamometer—Decentration of spherical lens . 403

Section IV.—The Errors of Refraction.

Myopia. Definition—Symptoms—Pathology—Prevention . . . 416

Hypermetropia. Definition—Far- and near-points—Symptoms . . 421

Astigmatism. Definition—Regular astigmatism—Refraction at an astigmatic surface—Varieties of astigmatism—Vision in simple astigmatism—Irregular astigmatism—Asthenopia 424

Section V.—Lenses used in Testing Refraction. The Ophthalmoscope.

Trial lenses—Trial frame—Ophthalmoscopes—Direct ophthalmoscopic examination—Indirect method—Difficulties to be overcome . . . 429

Section VI.—Methods of Estimating Refraction.

(i.) Testing by trial lenses—Subjective tests for astigmatism—(ii.) Other subjective tests—(iii.) Testing by direct ophthalmoscopic examination—(iv.) Testing by indirect method—(v.) Testing by mirror alone at a distance—(*a*) Fundus-image test—(*b*) Shadow test—(vi.) Other objective tests—Javal's ophthalmometer—Keratoscope 440

Section VII.—General Considerations.

Use of mydriatics—When full correction should be ordered—Whether glasses should be worn constantly—Correction of presbyopia . . 468

CHAPTER XV.

AFFECTIONS OF THE OCULAR MUSCLES.

Anatomy and physiology—Associated movements—Strabismus (false, paralytic, spastic, concomitant)—Ophthalmoplegia—Associated paralyses—Angular measurement of strabismus—Operations for strabismus—Nystagmus—Muscular insufficiency—Affections of the intra-ocular muscles—Pupil 473

CHAPTER XVI.

DISEASES OF THE ORBIT.

Cellulitis—Acute abscess—Chronic abscess—Periostitis—Œdema—Thrombosis of the cavernous sinus—Emphysema—Distension of frontal sinus—Meningocele—Exophthalmic goitre—Tumours—Pulsating exophthalmos—Injuries and foreign bodies 514

Appendix 529

Snellen's Reading-Types 533

Large Test-Types . . . . . *To face* 536

Index 537

LIST OF ILLUSTRATIONS.

CHROMO-LITHOGRAPHIC PLATES.

PLATE I.

FIG.
1. Pannus
2. Pterygium
3. Local Keratitis
4. Interstitial Keratitis
5. Punctate Keratitis
6. Ulcer of Cornea (healing)
7. Phlyctenular Conjunctivitis
8. Plastic Iritis
9. Gummatous Iritis
10. Posterior Synechiæ
11. Hypopyon
12. Hyphæma

To face p. 100

PLATE II.

1. Normal Fundus
2. Normal Fundus

To face p. 177

PLATE III.

1. Disseminated Choroiditis
2. Disseminated and Central Choroiditis

To face p. 179

PLATE IV.

1. Myopic Crescent
2. Posterior Staphyloma with patches of Choroidal Atrophy

To face p. 181

PLATE V.

1. Embolism of Central Artery of Retina
2. Rupture of Choroid

To face p. 188

PLATE VI.

1. Congenital Crescent
2. Coloboma of Choroid

To face p. 201

PLATE VII.

1. Physiological Cup
2. Opaque Nerve-fibres

To face p. 227

PLATE VIII.

1. Early Optic Neuritis
2. Neuro-Retinitis with Hæmorrhages

To face p. 229

PLATE IX.

FIG.
1. Papillitis following Influenza
2. Post-papillitic Atrophy following Influenza *To face p.* 232

PLATE X.

1. Atrophy of Optic Nerve
2. Consecutive Optic Atrophy

To face p. 236

PLATE XI.

1. Diabetic Retinitis
2. Albuminuric Retinitis with Hæmorrhages *To face p.* 242

PLATE XII.

1. Pigmentary Retinitis
2. Pigmentary Retinitis (advanced)

To face p. 247

PLATE XIII.

1. Slight Detachment of Retina
2. Severe Detachment of Retina

To face p. 251

PLATE XIV.

1-13. Tests for Colour-Blindness

To face p. 298

PLATE XV.

1, 2. Dislocation of Lens
3, 4. Pyramidal Cataract
5, 6. Lamellar Cataract
7, 8. Cortical Cataract
9, 10. Nuclear Cataract
11, 12. Posterior Polar Cataract

To face p. 306

PLATE XVI.

1. Glaucoma Cupping
2. Glaucoma Cupping

To face p. 356

PLATE XVII.

1. Appearance of the Disc and Vessels in Astigmatism
2. Appearance of the Disc and Vessels in Astigmatism

To face p. 454

WOODCUTS.

FIG.		PAGE
1.	Section through Upper Eyelid	2
2.	Griffith's Expression Forceps	10
3.	Section of Dermoid Cyst	11
4.	An Epithelioma, 'a cell-nest'	14
5.	Congenital Ptosis	20
6, 7.	Panas' Operation	22
8.	Arlt's Operation for Entropion	24
9, 10.	Streatfeild-Snellen Operation	25
11.	Snellen's Entropion Forceps	26
12.	Adam's Operation	29
13, 14.	Wharton Jones' Operation	30
15, 16.	Dieffenbach's Operation	31
17.	Symblepharon	35
18.	Lachrymal Apparatus	38
19.	Weber's Canaliculus Knife	43
20.	Probes for Nasal Duct	48
21.	Probe in First and Second Positions	49
22.	Syringe for Lachrymal Sac	50
23.	Style for Nasal Duct	51
24.	Chronic Catarrhal Conjunctivitis	57
25.	Follicular Conjunctivitis	61
26.	Gonococci	64
27.	Lid Retractor	67
28.	Everted Granular Lids	73
29.	Granular Conjunctivitis	75
30.	Normal Cornea	92
31.	Oblique Focal Illumination	94
32.	Interstitial Keratitis	97
33.	Atrophied Blood-vessels	98
34.	Keratitis Punctata	99
35.	Pannus	101
36.	Section of Anterior Chamber	107
37.	Corneal Cicatrix	110
38.	Paracentesis of Anterior Chamber	114
39.	Blunt Probe	115
40, 41.	Galvano-cautery	116
42.	Tattooing Needle	119
43.	Staphyloma of Cornea	122
44.	Speculum	126
45.	Fixation Forceps	126
46.	Squint Hook	126
47.	Curved Scissors	126
48.	Corneal Spud	137
49.	Epithelioma of the Cornea	138
50.	Snell's Electro-magnet	148
51.	Ciliary Region	151
52.	Section of Normal Iris	153
53.	Coronal Section of Ciliary Region	156
54.	The Blood-vessels of the Eye	157
55.	Plastic Iritis	165
56.	Posterior Synechia	166
57.	Artificial Leech	172
58.	Choroido-Retinitis	182
59.	Suppurative Choroiditis	186
60.	Bent Triangular Keratome	202
61.	Graefe's Cataract Knife	202
62.	Iris Forceps	202
63.	Iris Scissors	203
64.	De Wecker's Iris Scissors	203
65.	Iridectomy with Keratome	205
66.	Iridectomy	206
67.	Bent Broad Needle	207
68.	Iridectomy for Artificial Pupil	207
69.	Tyrrel's Hook for Iridectomy	208
70.	Diagram to illustrate the Nervous Apparatus of Vision (Sherrington)	212
71.	Normal Optic Disc	215
72.	Normal Retina	218
73.	Visual Field in Optic Atrophy	235
74.	Œdema of Retina	243
75.	Visual Field in Retinitis Pigmentosa	248
76.	Retinitis Pigmentosa	249
77.	Normal Visual Field	260
78.	McHardy's Perimeter	263
79.	Priestley Smith's Perimeter	264
80.	Testing for the Angle of Strabismus	269
81.	Visual Field in Tobacco Amblyopia	272
82.	Visual Field in Temporal Hemianopsia	277
83.	Relative Colour-sensations	287

FIG. PAGE
84–86. Colour-Vision represented by Curves 289, 294, 295
87. Thomson's Arrangement of Holmgren's Wools . . 300
88. Side view of Cataractous Lenses 310
89. Cataract Needles 317
90. The Needle Operation for Cataract 318
91. Curette 320
92. Teale's Suction Apparatus for Cataract 322
93. Flap Operation — Daviel's Incision 325
94. Beer's Cataract Knife . . 326
95. Flap Operation—Beer's Incision 326
96. Flap Operation—Jacobson's Incision 326
97. Speculum 327
98. Noyes' Specula 328
99. Critchett's Method for holding the Lids apart . . 328
100. Fixation Forceps 329
101. Forceps for seizing the Sclerotic 329
102. Graefe's Linear Cataract Knife 329
103. Graefe's Linear Operation . 330
104. The Incision in Cataract Extraction 331
105. The Iridectomy in Cataract Extraction 332
106. Cystitome and Curette . 332
107. The Removal of the Lens in Cataract Extraction . . 333
108. Critchett's Cataract Scoop . 337
109. Optical Parallax 357
110. Visual Field in Glaucoma . 358
111. Ciliary Region in early stage of Glaucoma 364
112. Ciliary Region in late stage of Glaucoma 365
113. Optic Disc in Glaucoma . . 367
114. Lines of Incision in Iridectomy and Sclerotomy . 371
115. Reflection by a Plane Surface 376
FIG. PAGE
116. Virtual Image in a Plane Mirror 377
117. The Movement of the Virtual Image upon Rotating the Mirror 378
118. Reflection by a Concave Mirror 379
119. A Virtual Erect Image by a Concave Mirror . . . 380
120. A Real Inverted Image by a Concave Mirror . . 380
121. The Movement of the Real Image upon Rotating the Mirror 381
122. Reflection by a Concave Mirror 382
123. Refraction at Parallel Surfaces 384
124. Refraction through a Prism 385
125. Refraction at a Single Spherical Surface . . . 385
126. Conjugate Foci on opposite sides of Refracting Surface 387
127. Conjugate Foci on the same side of Refracting Surface 387
128. Axes of a Bi-spherical Lens 389
129–132. Images formed by Bi-spherical Lenses . 390, 391
133. The Angle α, and Angle γ . 394
134. Frost's Artificial Eye . . 395
135. Visual Angle 401
136. No. 6 Snellen 402
137–139. Rays entering an Emmetropic Eye under Different Conditions . . 403, 404
140. Position of Retina in Emmetropia and Ametropia . . 405
141. Accommodation 406
142. The Amplitude and Range of Accommodation . . 408
143. Range of Accommodation at Different Ages . . . 409
144. Convergence and Metre-angle 410
145. Diplopia caused by a Prism 412

FIG. PAGE
146. Virtual Image caused by a Prism 413
147. Landolt's Dynamometer . 414
148, 149. Myopia . . . 416
150. Correction by Concave Lens 417
151. Hypermetropia . . . 422
152. Correction by Convex Lens 422
153. Refraction at an Astigmatic Surface 425
154. Linear Diffusions in Astigmatism 427
155. A Cylinder 430
156. Adjustable Trial Frame . . 431
157. Juler's Ophthalmoscope . 433
158. Juler's Electric Ophthalmoscope 433
159. Direct Ophthalmoscopic Examination 436
160. Rays in the Direct Method . 436
161. Indirect Ophthalmoscopic Examination . . . 437
162. Rays in the Indirect Method 438
163. Correction of Myopia . . 447
164. The 'Dot' Test . . . 452
165. Emergent Rays in Emmetropia 456
166. Emergent Rays in Myopia . 456
167. Emergent Rays in Hypermetropia 457
168. Appearance of Pupil in 'Shadow-test' . . . 457
169. Positions of Lamp, Mirror, and Eye in Shadow-test . 458
170, 171. Shadow-test in Hypermetropia 460
172, 173. Shadow-test in Myopia 460, 461
174. The Shadow in Astigmatism 462
175. Javal's Ophthalmometer . 467
176. Plates adjusted properly . 467
177. Plates overlapping . . 467
178. Diagram of Ocular Movements 475
179. Diagram of the Ocular Muscles 476
180. The Visual Axes in Strabismus 478
181. Paralysis of Right External Rectus 484
182. Paralysis of Right Superior Oblique 485
183. Paralysis of the Right Third Nerve 486
184. Paralysis of the Right Internal Rectus 486
185. Paralysis of the Right Superior Rectus . . . 487
186. Paralysis of the Right Inferior Rectus . . . 487
187. Paralysis of the Right Inferior Oblique . . . 487
188, 189. Werner's Figures . . 490
190. Measurement of the Angle of Strabismus . . . 496
191. Strabismus Scissors . . 499
192. Convergent Strabismus . 500
193. Convergent Strabismus: after Operation . . . 500
194. Divergent Strabismus . . 501
195. Divergent Strabismus: after Operation 501
196. Prince's Catch Forceps . 502
197. Operation for Advancement of xternal Rectus . . 503
198. After Operation . . . 503
199. Maddox Test 509
200. Bilateral Graefe's Lid-sign . 520
201. Monolateral Graefe's Lid-sign 520

A HANDBOOK

OF

OPHTHALMOLOGY.

CHAPTER I.

AFFECTIONS OF THE EYELIDS.

ANATOMY AND PHYSIOLOGY—BLEPHARITIS—PHTHEIRIASIS—ŒDEMA—HORDEOLUM—CHALAZION—TRANSLUCENT CYSTS—DERMOID CYST—NÆVI—XANTHELASMA—EPITHELIOMA (RODENT ULCER)—PAPILLOMA—MOLLUSCUM CONTAGIOSUM—SARCOMA—CHANCRE—GUMMA—BLEPHAROSPASM—PTOSIS—TRICHIASIS—ENTROPION—ECTROPION—EPICANTHUS——INJURIES—WOUNDS—BURNS—HERPES OPHTHALMICUS—ANKYLOBLEPHARON—SYMBLEPHARON—COLOBOMA PALPEBRÆ.

Anatomy and Physiology.—From without inwards each eyelid presents the following structures (fig. 1): skin, connective tissue, sphincter orbicularis, and the ciliary muscle of Riolanus, the glands of Moll, a loose cellular interval with the expansion of the tendon of the levator palpebræ muscle, the tarsus with the Meibomian glands and glands of Krause, the muscle of Müller, and the conjunctiva. *The skin* is continuous with that of the face; at the free border of the lid it becomes continuous with the conjunctiva. It is delicate, but otherwise resembles the general integument; it is freely movable on the subjacent connective tissue. *The cilia* are slightly curved, and are placed in from two to four rows in the skin at the anterior border of the lids; at each side of the follicle of each cilium there opens a sebaceous gland. Between and behind the cilia are found the ducts of the glands of Moll, which are modified sweat

glands, situated deeper than the follicles of the eyelashes, pyriform in shape, each consisting of a dilated fundus twisted upon its long axis, from which a long narrow duct passes to the surface; the gland is lined with flattened nucleated epithelium, the duct with cuboidal cells, and its expanded mouth with stratified epithelium. The subcutaneous connective tissue is devoid of fat-cells, and communicates with the subconjunctival tissue by a plexiform meshwork, in which the fibres of the sphincter orbicularis are em-

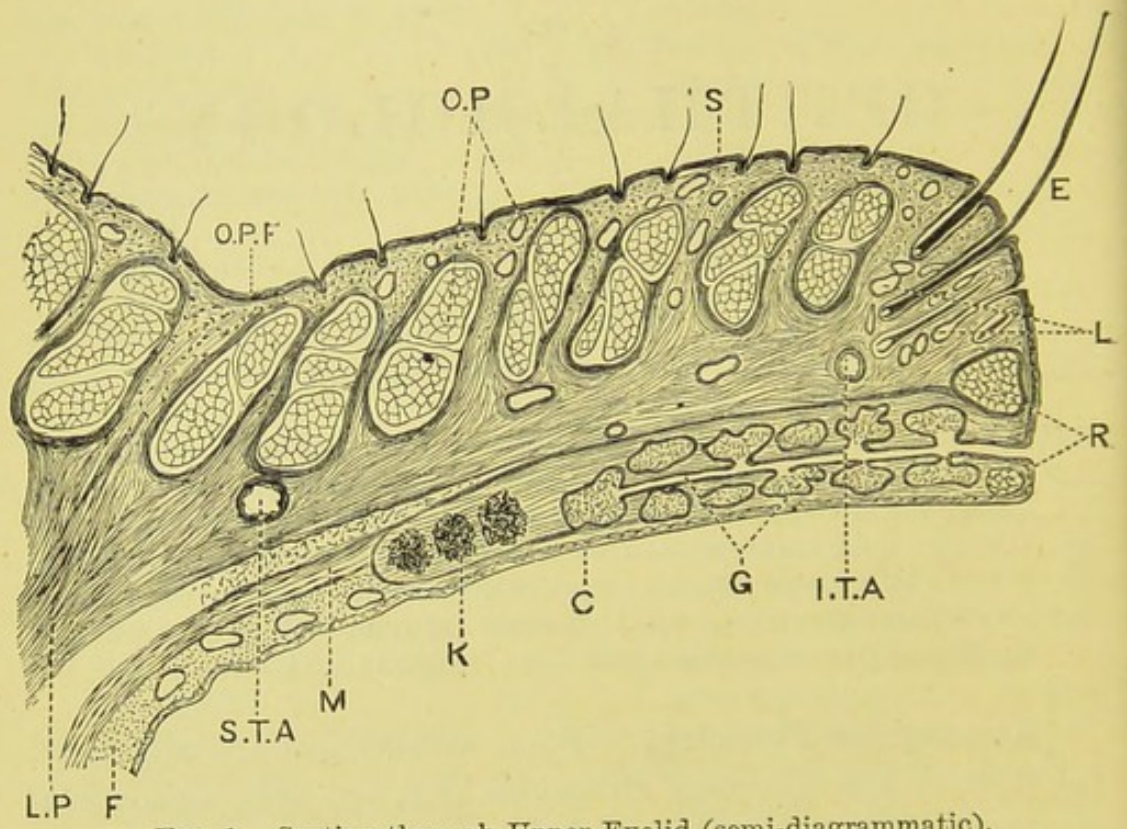


FIG. 1.—Section through Upper Eyelid (semi-diagrammatic).

O.P.F, orbito-palpebral fold; O.P, orbicularis palpebrarum; S, skin; E, eyelashes; L, glands of Moll; R, muscle of Riolanus; I.T.A, inferior tarsal arch; G, Meibomian gland; C, conjunctiva; K, gland of Krause; M, muscle of Müller; S.T.A, superior tarsal arch; F, fornix; L.P, tendon of levator palpebræ.

bedded. The palpebral portion of the *orbicularis palpebrarum muscle* consists of thin, pale, and slightly curved fibres, surrounding the fissure between the eyelids. It is closely adherent to the skin by fine connective tissue, but glides loosely over the tarsi; internally it is attached to the tendo oculi, and, receiving some fibres from the tensor tarsi muscle which arises from the ridge on the lachrymal bone, spreads outwards into the lids; some fibres, however, surround the upper end of the lachrymal sac and are attached to the orbital ridge of the nasal process of the superior

maxilla. Other fibres derived from the orbicular muscle encircle both canaliculi. *The tarsi* (tarsal cartilages) are two thin elongated plates composed of dense connective tissue. They give firmness and shape to each eyelid. They are situated beneath the fibres of the sphincter orbicularis muscle. The upper tarsus is somewhat oval in shape, and is thickest at its anterior edge; its anterior surface receives some of the tendinous fibres of the levator palpebræ, and into its posterior border the muscle of Müller is inserted. The lower tarsus is thinner, narrower, and of nearly uniform breadth throughout. The tarsi are fixed by fibrous tissue internally to the tendo oculi, externally to the malar bone, and above and below to the margin of the orbit by the palpebral ligament. This ligament in the upper lid is a white aponeurotic membrane attached above to the margin of the orbit along its whole length, and blends below with the fibrous expansion of the levator palpebræ muscle; in the lower lid its structure is not so definite. *The Meibomian* glands number from thirty to forty in the upper lid, and from twenty to thirty in the lower. They are embedded in the under-surface of each tarsus, and are arranged in linear series parallel to the surface. In structure they exactly resemble sebaceous glands. Each consists of a long excretory duct which extends the greater length of the tarsus, and into which several cæcal appendages open. The duct is lined with stratified epithelium; the appendages, which are sacculated, possess three distinct kinds of epithelium: an outer single layer of flattened nucleated cells; then two or three layers of large glandular spheroidal cells with marked reticulated protoplasm, a large nucleus with one, two, or more nucleoli; an inner set of partially disintegrated cells, with shrunken, irregular, and deeply staining nuclei. The duct contains a fatty secretion which extends a short distance into each cæcal appendage. Their excretory ducts open on the free borders of the lids. Between these ducts and the cilia is a layer of muscular tissue, which is an offshoot of the orbicularis palpebrarum—the musculus ciliaris Riolani; a few of the muscular fibres run along between the ducts and the conjunctiva. *The gland of Krause* is a small racemose gland embedded in the hinder part of the tarsus and lined by short cuboidal cells; the ducts, two or three in number, open on the conjunctiva. *The*

tendon of the levator palpebræ superioris upon reaching the lid splits up into several bundles : the lower bundles are inserted into the anterior surface of the tarsus ; the uppermost bundle passes directly forwards to be inserted into the skin, giving rise to the orbito-palpebral cutaneous fold, and marks the upper limit of the lid; intermediate bundles passing forwards and downwards interlace with the muscular fasciculi of the orbicularis muscle, and are lost in the subcutaneous tissue. *The muscle of Müller* is a layer of unstriped muscular fibres which have an anterior attachment to the posterior border of the tarsus and extend backwards over the cul-de-sac of the conjunctiva, some of which reach the ocular portion of that membrane ; others in the upper lid form an attachment to the under-surface of the levator palpebræ tendon.

The palpebral conjunctiva lines the posterior surface of each lid; it is continuous at the free margin with the skin, and extends along the canaliculi as far as the lachrymal sac. It is closely adherent to the subjacent tarsus, and, being a smooth secerning membrane, glides easily over the eyeball. Its minute structure consists of stratified epithelium and a little subepithelial connective tissue which supports vertically arranged vessels derived mainly from the superior tarsal arch, a few lymphatic vessels, and a fine plexus of nerve-fibres which renders it a highly sensitive membrane. The arteries of the eyelids proceed from the ophthalmic artery; each lid receives a palpebral branch at the inner canthus, which, dividing into two, form by their anastomosis with palpebral branches from the lachrymal artery a superior and an inferior tarsal arch in each lid. In the upper lid the superior arch lies immediately beneath the uppermost fibres of the levator palpebræ tendon, and the inferior arch between the ciliary follicles and the tarsus; from these arches the whole lid is supplied. The sensory nerves are derived from the fifth pair. The orbicularis muscle is supplied by the facial, the levator palpebræ by the third nerve, and the muscle of Müller by the sympathetic.

The mechanism concerned in the movements of the eyelids is one of great pathological and physiological interest, but is not yet thoroughly made out. The normal position of the eyelids is such that, when the eyes are open and looking straight forward, the corneæ are exposed to view except at their upper parts. This

position is relatively nearly the same when the eyes are directed either upwards or downwards, the lids thus moving with the globes. The eyelids are opened by the action of the levator palpebræ superioris, which is supplied by the third nerve. They are closed by the relaxation of this muscle, and by the contraction of the sphincter orbicularis, which is supplied by the facial nerve. The upward movement of the upper lid is effected by the contraction of the levator palpebræ superioris, acting probably in association with the rectus superior and obliquus inferior; and the lower lid is lifted up by means of its connection with the upper at the canthi. The lower lid is probably depressed by means of the relaxation of the levator palpebræ, and the contraction of the rectus inferior, which acts upon Tenon's capsule, with which the inferior tarsus is connected. The upper lid is thought to be pulled downwards by the lower through its attachment at the canthus. The action of the muscle of Müller is involuntary: it re-opens the palpebral fissure at each involuntary nictitation (blinking). For further information on this subject the reader is referred to a paper by Mr. Lang and Dr. Fitzgerald, published in vol. ii. of the 'Transactions of the Ophthalmological Society.'

The eyelids serve to protect the eye from injury and undue exposure; their edges are lubricated by the secretion of the Meibomian glands. By their closure at frequent intervals they serve to convey the tears from the lachrymal gland to the lachrymal sac, and thus to lubricate the surface of the conjunctiva, and to clear away mucous secretion from the corneal surface.

Blepharitis (ophthalmia tarsi, tinea tarsi, sycosis tarsi) is an inflammation of the free edges of the eyelids.

Causes.—The most constant cause is uncleanliness during an attack of catarrhal or granular ophthalmia. The discharge is allowed to cake at the roots of the eyelashes, which, together with the marginal glandular elements, take on a chronic inflammatory action very difficult to subdue. It frequently occurs in strumous subjects who have been exposed to bad hygienic conditions. It is very common in childhood, often following an attack of measles. It may be brought on by excessive use of the eyes, especially when working by artificial light. Other causes are errors of refraction and obstruction of the lachrymal passages.

Symptoms and pathology.—There are numerous degrees of the affection, varying from simple hyperæmia to severe ulceration. It begins with painful sensation of pricking and burning in the eyelids, which is increased on exposure to bright light or to cold winds. There is an increase of the glandular secretion, and the eyelids are found sticking together in the mornings by gummy exudation. The patient experiences inability to do prolonged eye-work. In the simplest forms there is only slight redness and swelling, no marked anatomical lesions. In the more severe forms, the smarting, pricking, and burning sensations are more severe; and lachrymation and photophobia are present. The edges of the lids are red and thick, and the roots of the lashes are seen to be surrounded by yellow incrustations of pus, beneath which are found more or less severe ulcerations. The lids are so glued together in the morning that the patient is unable to open them without the use of warm water. If neglected, the ulceration may become deep and severe, and thus destroy the glandular elements. The fatty secretion is thus suppressed, the tears overflow and cause irritation of the surrounding skin, which often becomes the seat of chronic eczema. The edges of the lid become thickened, the eyelashes become loose and fall out and are replaced by others of stunted growth, or the lids are deprived of lashes (lippitudo), or everted (ectropion); the closure of the palpebral aperture may be imperfect, and the globe of the eye, being exposed, is frequently inflamed.

Prognosis and treatment.—The treatment must be general as well as local. Tonics should be administered: iron in some form, quinine, cod-liver oil. The patient should avoid fatigue of the eyes, cold winds, and artificial light. The lachrymal passages should be examined; any errors of refraction should be corrected by spectacles. Locally, the treatment must depend on the severity of the case; in the simpler forms it is generally sufficient to thoroughly cleanse the eyelids from all incrustation two or three times daily with warm water, or with warm alkaline lotion, and then to smear the edges with some stimulating ointment—such as that of the yellow or red oxide, or of the nitrate of mercury (F. 31, 32, 34); or a lotion of acetate of lead may be employed. *In the severer forms*, the incrustations

must be cleared away by warm alkaline lotions, as borax (F. 13), or carbonate of soda (F. 14). Those lashes which appear to be the seat of inflammation should be cut off with scissors, and the edges of the lids should be brushed with a 2 per cent. solution of nitrate of silver. This application should be repeated once or twice a week until a healthy condition is established; and an ointment of the red or yellow oxide, or of the nitrate of mercury should be smeared on the lids night and morning after each cleansing with the alkaline solution.

Phtheiriasis or **pediculosis** is a parasitic affection which may involve the eyelids. The louse which infests this region is one whose seat of election is on the pubes, the *pediculus pubis*; it will be found close to the root of an eyelash. Both lids are invariably affected. It is often symmetrical; and this region is usually only secondary to parasitic disease on the pubes. The cilia support the nits. Low life, filthy habits, and uncleanliness predispose to pediculosis. Women and children are more often the sufferers than men. The condition is readily diagnosed: numerous black granules are visible at the roots of the lashes, and nits are seen adherent to the latter; with a lens the movements of the lice can leave no doubt as to the nature of the disease. There is intolerable itching, for which the patient seeks advice. The complete absence, as a rule, of all inflammatory signs is in itself a sufficient distinction from marginal blepharitis. The *treatment* consists in cleanly habits, and the use of a mercurial lotion (F. 9) and a mercurial ointment (F. 31); the lids being bathed several times a day with the lotion, and the ointment applied immediately after each wash.

Œdema of the Eyelid is hardly an affection of itself, but it is a symptom so often met with, and causing so much alarm to the patient, as to deserve special notice. It may be the result of a superficial affection such as hordeolum, abscess of the lachrymal sac, erysipelas, periostitis of the edge of the orbit, injury, or catarrhal or purulent ophthalmia.

It is often noticed in the subjects of chronic nephritis on awaking from sleep, when it occurs on the side which has been lowest during the recumbent posture. It may be caused by more deeply seated troubles, such as panophthalmitis, orbital cellulitis, thrombosis of the cavernous sinus, tumour of the orbit.

Hordeolum (stye) is a circumscribed inflammation at the root of an eyelash involving its sebaceous glands.

Cause.—Styes occur most frequently at that time of life when acne spots are prone to appear; at that age when the functional activity of the sexual organs has just commenced. Any temporary derangement of them may be the possible cause of these cutaneous lesions. They may, however, occur at any age. Over-use of the eyes, especially in hypermetropes, and exposure to cold winds are exciting causes.

Symptoms and pathology.—It begins as a circumscribed red patch; redness and swelling soon extend to the neighbouring parts, sometimes to an alarming extent. Pain is sometimes very severe. At the end of three or four days a yellowish point appears at the centre of the swelling, generally around the base of one of the lashes; this indicates that suppuration has taken place, and that the abscess will point externally. Several of these styes may occur at the same time, or there may be successive crops of them.

A hordeolum occurring close to the inner canthus may closely simulate abscess of the sac. In such a case the sac and nasal duct should be syringed with boracic lotion or water, through the lower canaliculus. If the fluid flows freely into the nose, it is evident that there is no obstruction of the sac or duct.

Treatment must be constitutional as well as local. The general health should be improved by exercise in the open air and the administration of good food, and tonic medicines, such as iron and quinine, or bark and ammonia. Great benefit is often derived from the internal administration of small doses of sulphide of calcium, a $\frac{1}{4}$ or $\frac{1}{6}$ grain in the form of a pill immediately after meals three times daily. They should be continued for at least a week or ten days after the disappearance of the styes. Over-use of the eyes should be avoided. Locally the pain will be much relieved by frequent fomentations, or the application of bread-and-water poultice. An antiphlogistic lotion should be prescribed to be used warm; and a pad of cotton-wool can be soaked in this and placed over the eye in the form of a compress once or twice daily. When pointing has commenced, the cure is accelerated and the pain relieved by an incision in the direction of the hair-follicle.

Chalazion (Meibomian cyst, tarsal tumour) is a small tumour situated in the substance of the tarsus.

Cause.—Obstruction of the excretory duct of a Meibomian gland, or a primary mucoid degeneration of its epithelial elements.

Symptoms and pathology.—The tumour is more commonly situated in the upper lid than in the lower; several may occur at the same time. They vary in size, their diameter ranging from 3mm. to 10 mm. Each consists of a chronic hypertrophy of the deep portion of a Meibomian gland, containing accumulated secretion, which is sometimes liquid and puriform, sometimes solid, gelatinous, and homogeneous, and composed microscopically of numerous nucleated cells undergoing mucoid degeneration. The tumour is generally hard and spherical, fixed to the tarsus, but not to the skin. On everting the eyelid, a bluish discoloration is observed; this is due to thinning of the tissues beneath, and corresponds to the position of the tumour. It develops slowly, and may cause no inconvenience for several months; but, if left alone, it often inflames, and sometimes suppurates, pointing generally through the conjunctiva, but occasionally externally. In this way it may finally disappear by contraction. As a rule, however, this spontaneous rupture is followed by the protrusion of masses of granulation-tissue on to the conjunctival surface, which are apt to cause irritation, and may continue for months before disappearing. Chalazion is sometimes difficult to distinguish from hordeolum. In making the diagnosis, it must be borne in mine that hordeolum is always an acute inflammation extending over a definite time, and either terminating in resolution or suppuration; that it is always situated at the edge of the eyelid in connection with the gland of a hair-follicle. Chalazion, on the other hand, is a chronic affection, extending over months or years. It usually begins and continues for some time without marked signs of inflammation; it usually occupies the surface rather than the edge of the eyelid; its presence may be made at once evident by everting the lid, when the conjunctiva corresponding to its position will show the change mentioned above; and, finally, it tends to the formation of granulation-tissue.

Treatment.—Very small Meibomian cysts, especially when

they are not causing inconvenience or disfigurement, are best left alone. Large cysts must be removed by surgical means, both on account of the deformity they produce and the irritation they are likely to set up in the eye as well as the eyelid. When situated in the upper lid, this must be everted, and a vertical incision, through the conjunctiva, made deeply into the cyst, extending from behind forwards, by means of a pointed scalpel or Beer's knife. After the fluid contents have escaped, the remaining thick gelatinous-looking granulation-tissue can be removed by a small scoop. If its contents are not thoroughly removed, the tumour is apt to recur. The remaining wall of the cyst is sometimes thick at first, and the cavity often fills with blood immediately after the operation; but the wall soon shrinks, and the blood becomes absorbed in about a week. When the tumour occupies the lower lid it is not so easily removed. In

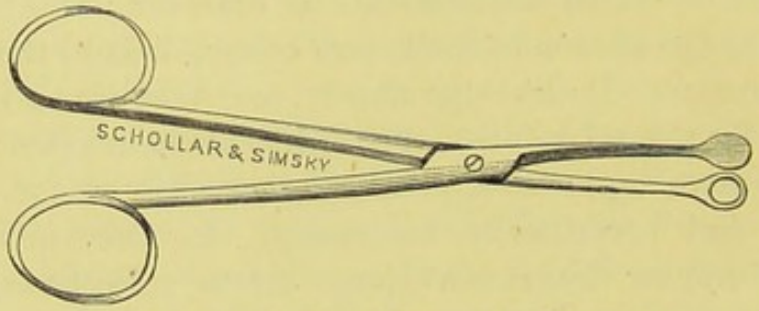


FIG. 2.—Griffith's Expression Forceps.

this case it is well first to transfix the cyst by plunging a curved needle, supported on a handle, into it and out again at the distance of a few millimetres, so as to be able to hold the lid everted whilst the incision is made. Another method of controlling the lower lid is to hold it between the blades of a pair of forceps made for the purpose (fig. 2), and incise the conjunctival aspect of the cyst through the fenestration. The surgeon, in this instance, stands in front of his patient, and, holding the forceps with the left hand, incises the cyst with the right. By the firm closure of the forceps the contents may be expressed.

Translucent Marginal Cysts are occasionally seen on the margin of the lid near the inner canthus, caused by the blocking of one of the ducts of the glands of Moll; the gland becomes distended with retained watery secretion. They are readily cured by the removal of their anterior wall.

Dermoid Cyst is congenital, and contains epithelial structures.

Symptoms and pathology.—It is a painless, uninflamed, spheroidal mass, situated generally at the outer angle of the orbit, on a level with the outer end of the eyebrow. Less frequently it occurs at the inner angle above, and is then to be approached with caution, as this is sometimes the position of *meningocele*, which is a congenital affection, having the same relation to the cranium and brain which spina bifida has to the spinal column and cord, *i.e.* incomplete development of the

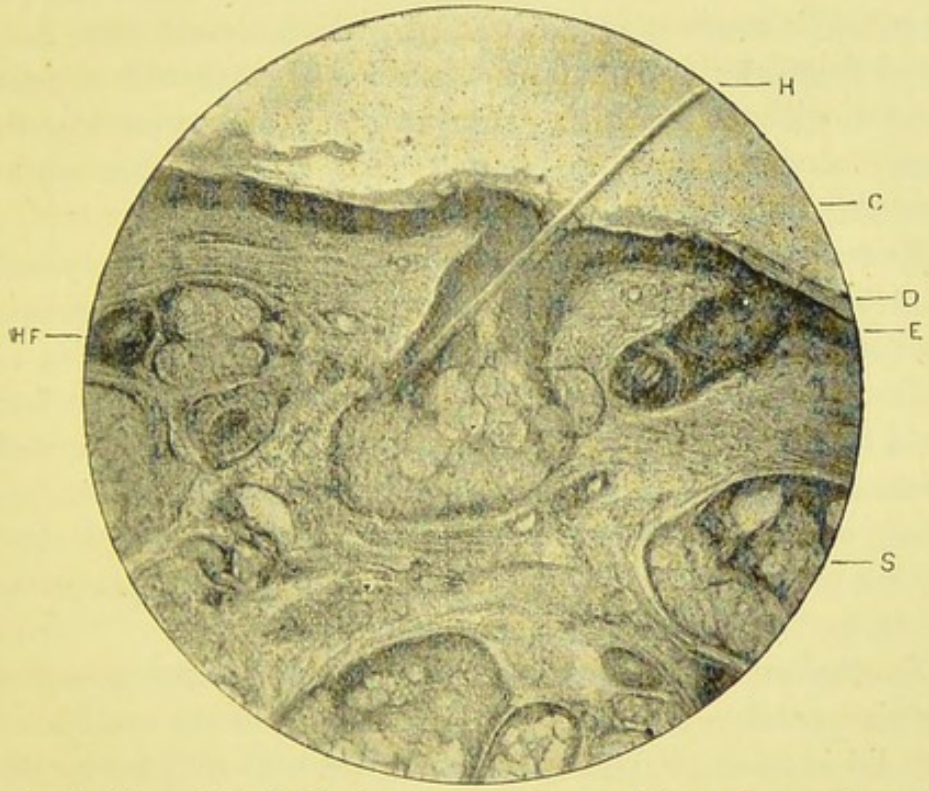


FIG. 3.—Section of the Wall of a Dermoid Cyst. (Photomicrograph × 112.)
H, hair with its follicle and sebaceous gland; C, cavity of cyst; D, desquamating epithelium; E, epidermis; S, sebaceous gland; HF, hair-follicle cut transversely.

bone, with protrusion of the dura mater in the form of a sac containing fluid. The meningocele can usually be emptied on pressure; it also has a slight impulse, and is less movable. A dermoid cyst cannot be emptied; it is more or less movable; it is non-adherent to the skin; sometimes it is hard, sometimes semifluctuant on pressure. It is found beneath the orbicularis muscle, and is often firmly attached to the periosteum; sometimes it extends deeply into the orbit.

On microscopic examination its wall is seen to resemble the

skin and its appendages, such as epidermal epithelium, hair-follicles with their sebaceous glands and condensed connective tissue, which forms the outer part of the wall and blends with the surrounding tissue, in which it is embedded (see fig. 3). The contents appear similar to sebaceous secretion, in which hairs, cholesterin crystals, and epithelial cells are found microscopically. It develops slowly, but is usually seen during childhood. It causes but little inconvenience beyond the deformity.

The treatment consists in early excision. A good large incision must be made over the tumour, which should then be well cleared from the surrounding tissues. This should if possible be done without rupturing the tumour, otherwise the white sebaceous contents immediately escape, and the thin walls are afterwards difficult to find.

Nævi occur in the eyelids. They are similar in appearance and structure to those of other parts. Like dermoid cysts, they occasionally extend into the orbital cavity.

Treatment is the same here as in other parts, but preference should be given to those methods by which the destruction of the surrounding healthy tissues can be reduced to a minimum, on account of the deformity produced by subsequent cicatrisation. For this purpose I have found the galvano-puncture (electrolysis) and the galvanic cautery equally valuable.

Xanthelasma (vitiligo) is characterised by the presence of yellowish patches, or nodosities, in the skin of the eyelids. The upper lid is most frequently attacked, but both may be simultaneously affected. The patches first appear near the inner angle, and spread outwards parallel to the edges of the lids, being always elongated in form. They occur most frequently in women of middle age. The condition is due to proliferation of certain granular cells, some of which are pigmented, which appear normally in the deep parts of the skin of the eyelid ; besides this, the sebaceous glands of the part are hypertrophied, and a cyst may form at the site of this new formation. Their presence causes no pain or inconvenience ; but when numerous and of considerable size they are cosmetically objectionable, and the patient may desire to have them removed. This can be easily done by raising them with forceps and using a pair of curved scissors. Sutures

are not generally required, and no scar is perceptible after the operation.

Epithelioma (rodent ulcer, rodent cancer, flat epithelial cancer, cancroid) is the most frequent of malignant growths affecting the eyelid.

Symptoms and pathology.—It seldom appears before the age of forty. It most commonly attacks the skin at the inner angle of the lower lid just below its free edge, but it may occur in other parts of the eyelids. It first appears as one or more small hard nodules, which the patient describes as a 'pimple;' this sooner or later becomes covered with a yellowish incrustation, beneath which the skin is found to be excoriated. At this stage it causes but little inconvenience; the patient is in the habit of wiping away the scab from time to time, but finding that it does not heal, he presents himself to the surgeon, and it is at this period of the disease that we generally see it. It now presents a brownish exudation, which is hard and dry, and consists of inspissated sanio-purulent matter; beneath this is an ulcerated surface, which at first may be little more than an excoriation, and may appear to heal up for a time, but soon breaks out again, and becomes deeper, with hard, nodulated, everted edges and purulent discharge. It may remain indolent, or only occasionally irritable, for months and even years, without making visible progress either in surface or depth; but sooner or later it will take on a rapid action, destroying not only the skin, but the deeper parts of the eyelids, the connective tissues of the orbit, the cornea and globe of the eye, and finally the bones of the face. This disease is called rodent ulcer by many English writers, and is regarded by them as the mildest expression of a malignant disease—chiefly because of the long indolent stage, during which there is no pain and no infiltration of the neighbouring lymphatic glands; but as soon as the active stage has commenced, and the deeper tissues have become affected, the pain grows intense, the lymphatics in the neighbourhood of the parotid gland are affected, and the destruction of tissue is so rapid that the term 'mildness' is no longer applicable.

Microscopy.—If the tumour be immersed in spirit until it is sufficiently hard for section, and then cut vertically just at the junction of the tumour with the healthy skin, and stained with

logwood, it will in many cases be found to consist of ingrowths of epithelial cells; these are very abundant, and in the deeper layers typical 'nests' composed of concentric rings of flattened cells may often be seen—such an appearance, in fact, as is represented in fig. 4. Another form of new-growth occurring in the eyelids with similar clinical features has, microscopically, the appearance of a malignant growth of the Meibomian gland, resembling scirrhus or alveolar cancer. There is, at first, very little disturbance on the surface epithelium, which, however, in the

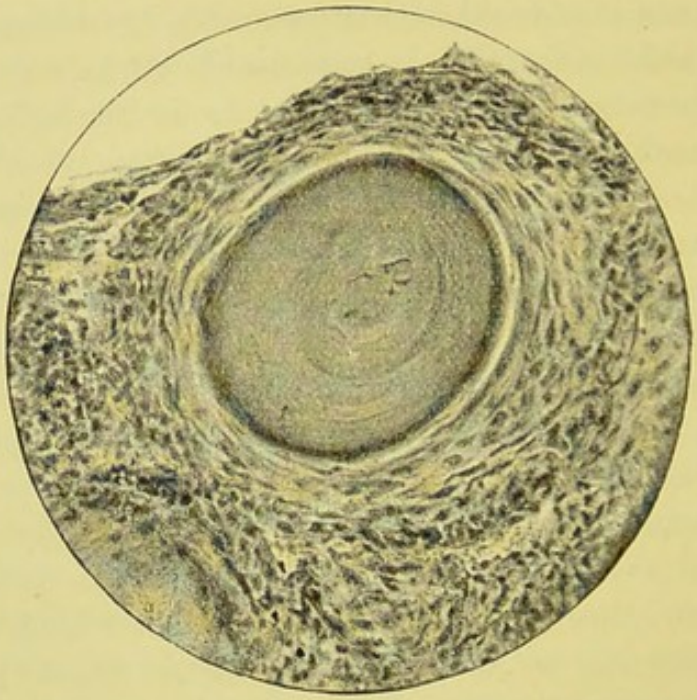


FIG. 4.—An Epithelioma: a 'cell-nest.' (Photomicrograph × 300.)

later stages participates in this malign activity. The glandular cells are arranged in irregular, intercommunicating alveolar spaces of fibrous tissue. Near the growing margin these alveolar spaces are arranged concentrically with the Meibomian duct.

The diagnosis of epithelioma from tertiary syphilitic ulcer is sometimes difficult. As a rule, however, the age and history of the patient, the presence of collateral evidence of syphilis, and, locally, the sharply defined edges of the ulcer, the duration of its existence, and its rapid subsidence under antisyphilitic remedies, easily clear up the diagnosis.

The treatment consists in the effectual removal of all the diseased tissue. This may be done in various ways, either by

the knife, the thermal cautery, or by scraping with a steel scoop.

Patients are often very reluctant to submit to operative interference, and will sometimes allow the disease to advance until it is too late to afford relief. They should be warned of the great danger of such neglect. In severe cases it is well to apply chloride of zinc paste (F. 6) to the surface of the wound after removal. Even in those cases where the disease has been allowed to proceed beyond hope of permanent recovery, the removal of the diseased tissues by the knife or thermal cautery, and the subsequent application of chloride of zinc paste to the surfaces of the wound, appear to afford great relief from pain, and even to check the progress of the disease.

Papillomata (warts) are occasionally found on the edge of the eyelid, and upon the conjunctiva. They should be snipped off with curved scissors, care being taken to cut well below their bases. Horny growths are also sometimes seen, and should be treated in a similar manner.

Molluscum contagiosum is an epithelial affection of the eyelids and face, which occurs either alone or in conjunction with other parts of the integument.

Clinical and pathological features.—One, two, or more hemispherical umbilicated prominences of a white waxy appearance present themselves on one or both eyelids of a child. They vary in size from a pin's head to a large-sized pea. No pain nor inflammation as a rule attends them. They take months in growing to any appreciable size, and occasionally inflame and necrose; extrusion with a spontaneous cure is the result. Their histological characters are essentially epithelial. They consist of numerous follicles closely packed together, which open chiefly at the central umbilication. The base is lobulated, and situated 1 mm. or 2 mm. below the level of the corium. The skin over the larger growths is stretched and devoid of papillæ. Each follicle has a basement membrane which supports a single layer of columnar cells; then two or three rows of polygonal cells, a row of granular cells resembling the stratum granulosum of the cuticle; lastly, and most internally, one, two, or more rows of clear spheroidal cells, called 'molluscum corpuscles,' which stain yellow with picro-carmine.

The peculiar character of these several epithelial layers suggests the growth being epidermal, as if Nature had attempted to form a sebaceous gland by the usual ingrowth of the epiblastic cells, which, however, refused the customary glandular transformation and became pathological epidermal new-growths. The scanty supply of blood-vessels between the follicles explains the reason of occasional necrosis of the tumours from self-strangulation. The prominence is caused by the resistance of the subjacent tissues.

Treatment.—Each tumour must be transfixed through its base with a small scalpel, and divided; its contents can then be evacuated either by squeezing between the thumb-nails or with forceps.

Sarcoma may present itself as a primary new-growth in either eyelid. It is a rare affection, seen in children or young adults. It usually takes the form of a round- or spindle-celled growth. Free removal is the only treatment likely to be attended with success.

Lipoma, Fibro-adenoma, and Fibroma of the eyelid are very rare. They present the same characters here as in other regions.

Indurated Chancre sometimes occurs on the eyelids, usually at the inner canthus. It is accompanied by much swelling. The glands of the parotid region become enlarged and indurated.

Gummata occasionally occur in the eyelids, their seat of election being usually at the outer part of the upper lid. The induration is sometimes accompanied by swelling of the surrounding tissues of the lid, and more or less redness. They are accompanied by other symptoms of syphilis.

Tertiary Syphilitic Ulcers also occur on the eyelids. When more than one ulcer is present they are easily recognised, but when occurring singly, with indurated edges and of slow increase, they are frequently difficult to distinguish from epithelioma (see p. 14).

Blepharospasm is an involuntary closure of the eyelids owing to spasm of the orbicular muscle. It may occur as a symptom of some other eye-affection, or it may exist by itself.

Symptomatic blepharospasm is likely to accompany any

irritative affection of the eye such as the presence of a foreign body in the palpebral sac, abrasion or ulcer of the cornea, inversion of the eyelashes, and the various forms of conjunctival inflammation. The severity of the spasm is not, however, always in proportion to the severity of the affection which it may accompany. It is frequently intensified by any attempt to examine the cornea by separating the eyelids in a bright light. One of the most acute and obstinate forms is that which often attends catarrhal ophthalmia in strumous children. Such cases frequently present no other physical sign beyond that of simple conjunctivitis; the cornea is, to all appearances, quite clear, and shows no sign of having lost its epithelium, although the probability is that such loss has taken place. These poor little sufferers are quite unable to open their eyes in any but the darkest room, and will skulk away into shaded corners all day long in order to avoid the light.

The treatment of symptomatic blepharospasm consists in removing as far as possible the affection of the eye which causes it. In order to render examination of the cornea and palpebral sac more easy, a 4 per cent. solution of cocaine hydrochlorate should first be dropped into the palpebral sac every few minutes. This drug is very efficient in overcoming the spasm, and thus facilitates the opening and eversion of the eyelids. If cocaine does not suffice for this purpose a general anæsthetic should be employed.

The chief forms of blepharospasm which are not accompanied by other eye-affection are the hysterical and the convulsive.

Hysterical blepharospasm.—In young hysterical subjects it is not uncommon to find one or even both eyes suddenly closed, whilst the patient declares she is quite unable to open them. The affection can be diagnosed from ptosis by the fact that, in ptosis, when the upper lid is gently raised by the finger there is no resistance, whilst in hysterical blepharospasm this act is resisted by spasm of the orbicularis. These cases get well of themselves after varied intervals of weeks or months.

Convulsive tic usually attacks one eye only. It consists of a series of spasms of the orbicular muscle, which vary in severity and in duration. The eyelids are observed to twitch, at first slightly, and then, after a few seconds, more severely, until the

lids are finally closed and the patient quite unable to open them perhaps for several minutes. In severe cases the spasmodic twitching extends to the entire side of the face. The attacks appear to be accelerated by any excitement, such as the presence of a stranger, or the crossing of a crowded thoroughfare. The cause of these nictitations is unknown, and their treatment has not hitherto been attended with much satisfaction.

Paralysis of the Orbicularis Palpebrarum is characterised by inability to close the affected eyelids (*lagophthalmos*); it is usually associated with other signs of paralysis of the facial nerve, which supplies this muscle. In recent cases no marked changes can be perceived in the affected eye, but in those of long standing the eye exhibits signs of disturbance resulting from exposure. The lower part of the cornea, which, during sleep, is incompletely covered by the lower lid, becomes dry and cloudy. The lower lid falls away from the globe and forms a kind of ectropium; and the lower punctum lachrymale, being thus everted, causes a disturbance in the flow of the tears. In slight cases this lachrymation is almost the only trouble complained of by the patient. This paralysis of the facial nerve may be due to a nuclear lesion, or, as is mostly the case, the lesion may be situated somewhere in the course of the nerve outside the skull, in the middle ear, in the parotid region, or in its terminal branches. Paralysis of the sixth nerve on the same side, with crossed hemiplegia, is often associated with nuclear lesions of the facial (see chapter on Paralyses). The most frequently occurring form of facial paralysis is that which is due to neuritis; it is sometimes termed 'rheumatic.' It often follows exposure of the face to severe or prolonged cold, as in driving in a cold wind or sleeping in a draught of cold air. The prognosis in such cases is usually good, although it may require some weeks or even months to effect a cure. Daily massage, fomentations, and the use of the constant and induced electrical currents are the chief points of treatment. During the treatment the eye should be kept closed at night by a light bandage. In incurable cases the exposure of the eye by ectropion may be modified by the operation of tarsorrhaphy, in which the edges of the lids are pared near the outer canthus and then made to unite by sutures.

Ptosis presents itself in all stages, varying from a slight

drooping to a complete falling of the upper eyelid. In slight degrees the lid only covers a little more of the corneal surface than it ought to do; but on telling the patient to look upwards it will be found that the lid does not move with the globe, but allows the cornea to glide beneath it. The patient will now be observed to wrinkle the forehead in order to bring the fibres of the occipito-frontalis muscle into play, and so to further elevate the lid. In severe cases the whole cornea is covered by the drooping lid, and the patient can only see by lifting the lid with his finger.

Ptosis may be hysterical, congenital, or paralytic.

Hysterical ptosis is practically identical with hysterical blepharospasm (p. 17), and requires no further description.

Congenital ptosis is the result of insufficient development, or even complete absence of the levator palpebræ muscle. It is generally bilateral and partial, and is sometimes transmitted by heredity through several generations. It is frequently associated with other congenital anomalies, one of which is the absence or defective development of the superior recti muscles. When both sides are affected, the patient cannot see well in front of him without throwing the head backwards and wrinkling the forehead.

Paralytic ptosis is the result of paralysis or injury of the branch of the third nerve supplying the levator palpebræ muscle. When resulting from disease, it must be treated in the same way as other forms of paralysis of the third nerve, viz. by the internal administration of iodide of potassium, the use of the galvanic and faradic currents, and massage. The result of such treatment is often very satisfactory, the ptosis entirely disappearing, together with such other symptoms of third-nerve paralysis as may accompany it. In any case, the therapeutic treatment should be steadily persevered with for many months unless a cure has been previously effected.

Slight ptosis is sometimes caused by paralysis of Müller's muscle. This is accompanied by contraction of the pupil, diminished intra-ocular tension, enlarged retinal veins, and hypersecretion of the conjunctiva on the affected side. It is symptomatic of disease of the cervical sympathetic, and may have been caused by surgical operation in the parotid region.

Operative treatment of ptosis.—In no case should operative measures be resorted to until a considerable period of time has elapsed after therapeutic treatment has failed to make any improvement. It is necessary also, before operating for ptosis, to make sure that there is no paralysis of the extra-ocular muscles of the eye, otherwise the restoration of the use of the eyelid might be attended with troublesome diplopia.

1. In cases where the ptosis is only slight, and where there is evidently some remaining power in the levator muscle, the method of von Graefe may be employed with advantage. This consists in removing an elliptical portion of the skin and the orbicular muscle from the upper lid at a distance of 5 mm. from its ciliary border, and extending from one end of the lid to the other. If the skin is abundant, a wide strip of this should be removed; if scanty, a narrow strip will suffice. Care must be taken not to remove so much as to prevent closure of the eye during sleep. The edges of the muscle must first be brought together by fine catgut sutures, then the edges of the skin-wound.


FIG. 5.—Partial Congenital Ptosis.

The aim of the operation is to assist the levator palpebræ—firstly, by weakening the orbicular muscle, which is its antagonist, and, secondly, by shortening the eyelid.

2. In congenital and other cases where the levator has little or no action, an attempt must be made to establish connection between the lid and the occipito-frontalis muscle. The best methods of effecting this are those of H. Pagenstecher and Panas.

Pagenstecher's operation for partial ptosis is performed as follows: A strong thread is armed with a needle at each end. One needle is then introduced beneath the skin of the upper lid parallel to and near its ciliary border for about 1 mm. or 2 mm. At the point of exit the same needle is again introduced and

carried beneath the skin, but over the tarsus, and again brought out about 2 cm. above the supraciliary arch, and 2 mm. external to its middle line. The second needle is then introduced at the point of entry of the first needle, directed upwards, and brought out at the same point of exit above the supraciliary arch. The two threads are then tied together and moderately tightened, thus forming a subcutaneous ligature, which must be left a longer or shorter time, and in severe cases may be allowed to entirely cut its way out. By this means a subcutaneous cicatricial band is produced, which will transmit the action of the occipito-frontalis to the upper lid.

For complete ptosis.—A needle armed with a thick thread is introduced beneath the skin about 2 cm. above the supraciliary edge, and 2 mm. to the outer side of its middle line. It is then guided downwards and inwards beneath the skin, and brought out about the middle of the upper lid close to its ciliary margin. The ends of the thread are then tied in a knot, and moderate tension is made. The tension is gradually increased day by day, so as to make it cut its way through the skin, by drawing it tighter. The inflammatory symptoms are comparatively slight. The scar is not extensive. One ligature generally suffices, but two may be required.

Panas' operation consists in dissecting and gliding a flap of skin from the upper lid beneath the skin of the eyebrow, and causing it to unite with the skin of the forehead immediately over the fibres of the occipito-frontalis muscle. It is performed as follows: An incision rather more than an inch in length is made along the upper edge of the eyebrow, so deep as to expose the periosteum without wounding it. A second incision is then made about an inch in length along the fold separating the eyelid from the eyebrow (see fig. 6) just above the margin of the orbit; this must also be made to divide the orbicularis muscle and to expose the periosteum. Care must be taken not to cut below the margin of the orbit, otherwise the suspensory ligament of the lid will be divided. The bridge formed by these two incisions must now be undermined with a steel director. This being done, a curved incision is made extending to within a few millimetres of each canthus, as shown in fig. 6, dividing the orbicularis and exposing the tarsus. The flap thus marked

is then dissected carefully away from the tarsus down to its ciliary border.

Fine catgut sutures, armed with a small needle at each end, are now introduced into the flap, and their proximal extremities are passed beneath the bridge of skin and eyebrow and through the skin at the upper edge of the wound above the brow; their distal ends are then also passed beneath the same archway. Now, by making slight tension upon the lid-flap by means of the sutures and by manipulation, the upper part of the lid-flap can be brought into apposition with the upper edge of the

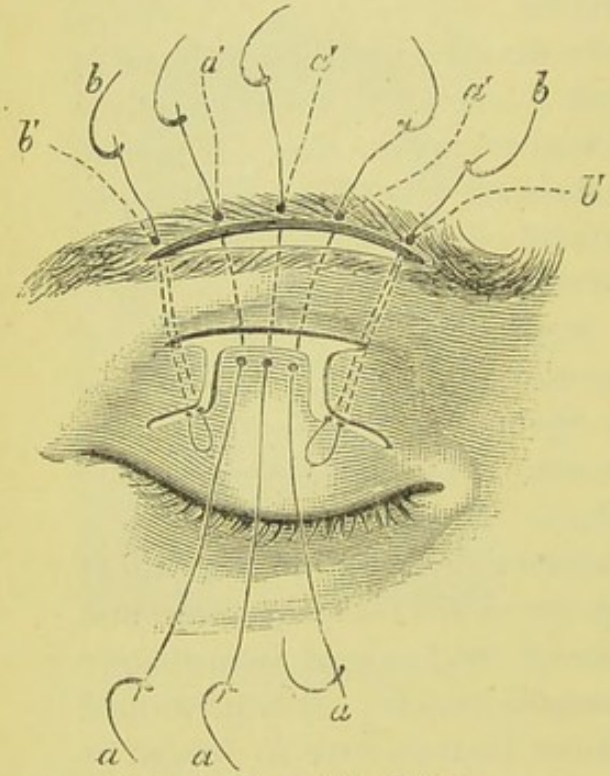


FIG. 6.—Panas' Operation.
a a', central sutures; *b b'*, lateral sutures.

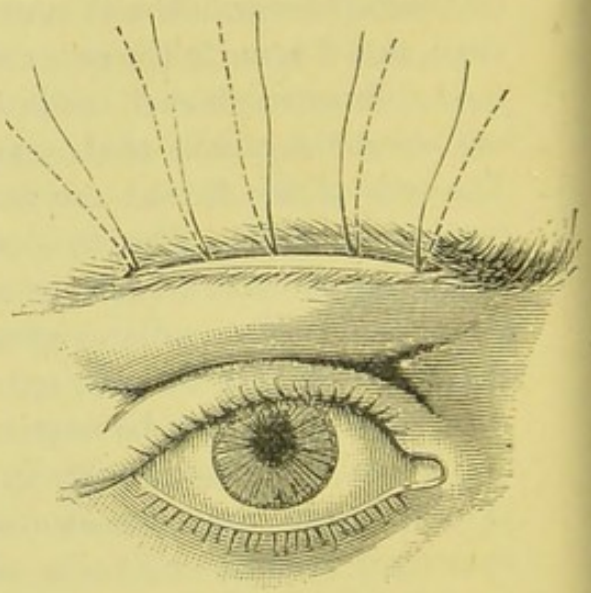


FIG. 7.—Panas' Operation (after)

frontal wound and secured in that position by tying the sutures (see fig. 7). This operation produces excellent results, whilst the deformity is very slight.

Eversbusch's operation is sometimes employed when there is some remaining power in the levator palpebræ. It consists in the advancement of the tendinous attachment of the muscle on to the anterior surface of the tarsus, and is most useful in cases of partial congenital ptosis.

The following are the chief points of the operation: A transverse incision is made through the skin and orbicular

muscle of the lid, parallel to its ciliary margin, and midway between the latter and the brow. The tendinous insertion of the levator palpebræ muscle is exposed. Through its centre, and as high up as possible, a suture, armed with a curved needle at each end, is passed so as to take up some of its fibres; both needles are then passed downwards beneath the skin and orbicular muscle to the ciliary margin, and the suture is tied tightly over a glass bead internal to the eyelashes. Two other lateral sutures are used in a similar way. The use of the beads is obviously to prevent the sutures from cutting into and damaging the margin of the lid. The eyes should be bandaged for at least a week, at the end of which time the sutures may be removed and the dressings abandoned.

Trichiasis, Distichiasis, and Entropion are all modifications of the same affection of the eyelids. In *trichiasis* the eyelashes are inverted so as to rub against the surface of the globe; the number of the lashes which are thus turned in varies from one, two, or three to the whole number. In *distichiasis* there appear to be supplementary rows of cilia developed, which are incurved. It may be congenital or acquired; if the latter, it is generally attended with more or less thickening of the free edge of the eyelid. In *entropion* there is inversion of the lid as well as of the cilia. The amount of inversion varies from a slight incurvation to complete reduplication, so that the cilia are in contact with the upper cul-de-sac. Entropion may be acute (spasmodic) or chronic. The acute form is common in the lower lid in old people after an operation on the eye. The chronic is usually due to cicatrisation of the inner surface of the upper lid.

Causes.—The most common cause of all these affections is chronic granular conjunctivitis, which, having been imperfectly cured, has been followed by contraction of the conjunctival surface of the lid. Sometimes they are due to contraction of the sphincter orbicularis. They may be the result of injuries of the conjunctiva, lacerations, burns, &c.

Treatment.—For trichiasis: When the number of incurved cilia is small they may be removed by epilation forceps. Each lash should be firmly seized close to its base and pulled out steadily. They will probably recur after a few weeks, and may be subjected to the same treatment. In case of a third or

fourth recurrence, some method of destroying the incurved lashes should be adopted. Various methods are employed for this purpose.

(1) The galvano-puncture has been successfully used in destroying aberrant lashes of this description by Dr. Benson of Dublin. One pole of a constant-current battery is applied to the temple on the side of the affected eye, the other pole is attached by an insulated handle to a sharp sewing-needle. The eyelid is fixed by means of a Snellen's clamp so as to expose the incurved lashes. The needle is now pushed well down to the root of each offending cilium. Immediately after plunging the needle into the tissue a bubbling of gas will be observed, and the lash will become loosened so that it can be pulled out without any difficulty. The process is a very painful one, and the simple instillation of cocaine into the palpebral sac does not suffice to prevent suffering. Either cocaine must be injected subcutaneously into the affected area or a general anæsthetic used.

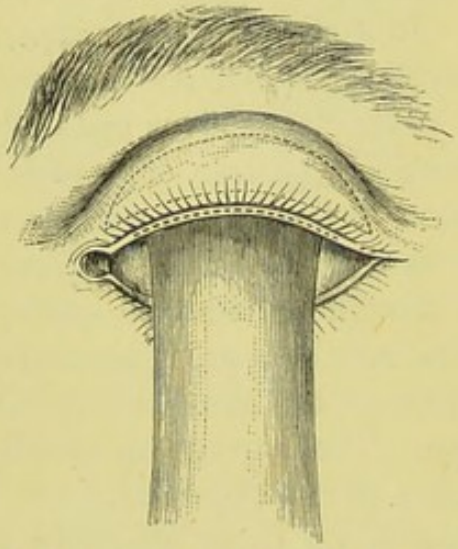


FIG. 8.—Lines of Incision in Arlt's Operation.

(2) In more severe cases of trichiasis, the whole ciliary margin of the eyelid should be shifted away from the cornea.

Arlt's method of doing this is as follows: A small double-edged straight knife is inserted at one or other end of the eyelid between the cilia and the Meibomian ducts, and its point is made to come out through the skin about 2 mm. above the lashes. It is then made to cut its way along the whole length of the edge of the lid (see fig. 8), and thus forms a bridge of tissue containing the lashes only. A second incision is now made from the two extremities of the first, curving upwards to the extent of 3 mm. or 4 mm. This forms a semilunar flap on the upper lid which must be dissected off. The bridge of skin containing the cilia has now to be shifted upwards, and its upper edge attached by sutures to the

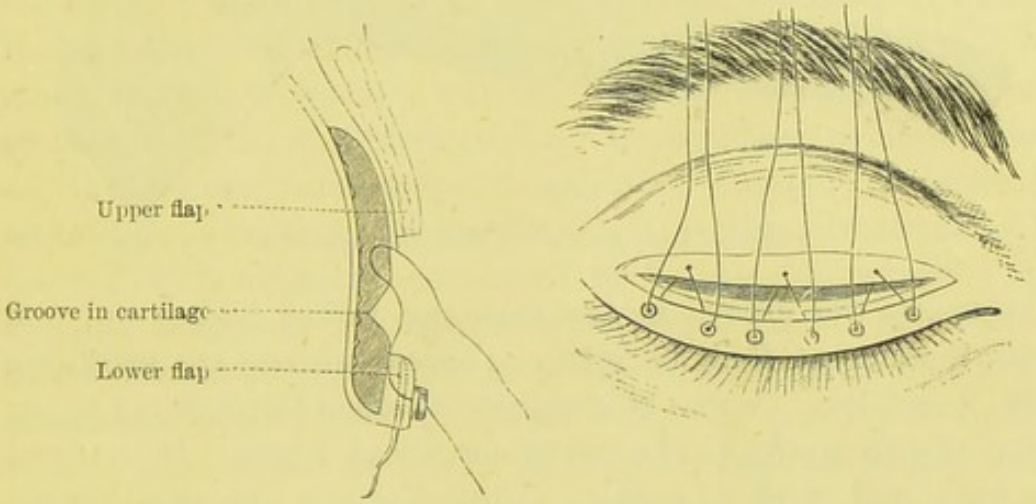
skin of the lid, its lower edge being left free. Simple water-dressing is all that is necessary.

Another method of dealing with extensive trichiasis is that of *scalping*. The whole ciliary margin of the lid is dissected away. The practice is becoming obsolete.

Entropion, (1) *When spasmodic*, is generally relieved by excising a strip of the skin and orbicularis muscle from the whole length of the lid, parallel to its margin. The width of the flap to be removed must vary according to the laxity of the tissue, which is generally great in these cases. The edges of the wound are united by sutures, and water-dressing applied.

(2) *When chronic*, it may be treated by either of the following methods :

A. By **Arlt's method** of transplanting the ciliary border, which is the same as that just described for trichiasis.



FIGS. 9 and 10.—The Streatfeild-Snellen Operation for Entropion.

B. By **Streatfeild's operation** for 'grooving' the tarsus. This is best described in Mr. Streatfeild's own words: 'The lid is held with entropion forceps (fig. 11, p. 26), the flat blade passed under the lid, and the ring fixed upon the skin so as to make it tense, and expose the edge of the lid. An incision with a scalpel is made of the desired length, just through the skin, along the palpebral margin, at a distance of a line or less, so as to expose, but not to divide, the roots of the lashes; and then just beyond them the incision is continued down to the cartilage (the extremities of this wound are inclined towards the edge of the lid); a second incision, farther from the palpebral margin, is

made at once down to the cartilage in a similar direction to the first, and at a distance of a line or more, and joining it at both extremities; these two incisions are then continued deeply into the cartilage in an oblique direction towards each other. With a pair of forceps the strip to be excised is seized, and detached with the scalpel.'[1] Three sutures are then introduced as follows: A small curved needle, armed with fine silk, is passed first through the lower edge of the skin-wound, then through the upper edge of the groove in the tarsus, and the two ends tied tightly together. The upper edge of the skin-wound is thus left free, and unites very well without sutures. This operation gives excellent results. It has been slightly modified by Snellen,

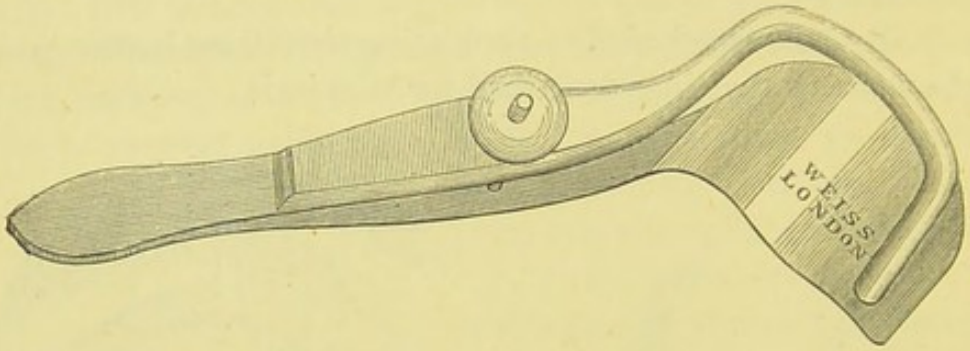


FIG. 11.—Snellen's Entropion Forceps.

who makes the groove in the cartilage rather higher up, and uses a different form of suture. Three sutures are used (see figs. 9 and 10). A fine silk suture is passed through the upper edge of the groove in the tarsus for about 1 mm. It is armed at each end with a needle. These needles are then passed through the lower edge of the skin-wound, just above the cilia; their distance apart should be about 4 mm. All the sutures being similarly introduced, a glass bead is passed over the end of each, and they are all tightened together by gentle traction, and then each suture tied.

C. By **grafting**. This operation was first demonstrated to me by Dr. Van Millingen of Constantinople, and has proved itself to be a most efficient method of relieving the cornea from the irritation of the lashes and the free edge of the upper lid in old-standing entropion. It consists in separating the free edge of the tarsus from the eyelashes by incision, and in transplanting

[1] *R.O.H. Reports*, vol. i. p. 125.

a portion of the mucous membrane of the lower lip of the patient into the gap thus formed.

Operation.—A horn spatula is placed beneath the lid as far as the upper border of the tarsus, and is held in that position by an assistant, who endeavours to tilt its upper end forwards in such a manner that the surgeon can make tension upon the skin of the lid by dragging upon the latter with the fingers of his left hand whilst, with a sharp scalpel in his right hand, he splits the lid by an incision along its whole length just internal to the roots of the lashes. This should be about 3 mm. deep. Then, continuing to make traction with the fingers, he proceeds to free the tarsus still further by a series of small cuts until an interval of about 5 mm. is produced. This wound is now made to gape by means of three sutures, passed first through the skin of the lid close to its ciliary border, and then just below the eyebrow above—at the outer, middle, and inner portions. By now tying up the sutures pretty tightly, the wound will be found to gape in such a way as to favour the reception and adaptation of the graft from the lip. Hæmorrhage being stopped and the mucous membrane of the lip duly washed, the latter is made slightly tense by an assistant, and a long narrow strip is excised with scissors and placed in the gaping wound. In excising the graft, it must be remembered that it will shrink immediately after separation from the lip, and so should be made rather large and tapering at each end. In placing it in the wound, care should be taken to keep the mucous surface outwards so that the raw surface can come into immediate contact with that of the wound; whilst its free edges and tapering extremities should be carefully tucked into the wound, so that the latter may hold it *in situ*. Some surgeons employ fine sutures for this purpose. The surface is then covered with dressing of iodoform ointment, and bandaged. Sutures are placed in the lip-wound. The stitches are removed from the upper lid on the fourth day, by which time the grafts are usually well united; and the bandage is replaced by a shade. On the fifth or sixth day the patient can usually open the eyes quite freely, and from that time experiences great relief.

Ectropion is that condition in which the eyelid is everted and its conjunctival surface exposed. It most commonly affects

the lower lid. It may be *partial* or *complete*, and the eversion may cause displacement of the lower punctum lachrymale, drawing it so much away from the globe as to prevent the tears from entering it. The exposed conjunctiva is always more or less thickened.

Causes.—An acute form of ectropion, due to tumefaction of the conjunctiva, is sometimes met with in ophthalmia neonatorum, in which the lids become everted on the orbicularis muscle being called into action, as in crying, &c. Chronic forms are generally caused by cicatrices of the skin of the eyelid or neighbouring parts following wounds, burns, scalds, abscess, ulceration, paralysis of the orbicularis palpebrarum, &c.

Treatment must vary with the cause of the eversion.

1. In the acute form, efforts must be made to reduce the inflammation of the conjunctiva by leeches, scarification, compresses of lint dipped in iced water, or even the excision of a portion of the mucous membrane with scissors.

2. When there is persistent eversion of the lower punctum lachrymale the lower canaliculus should be slit up and kept open.

Dr. Argyll Robertson's method is well suited for cases of ectropion of the lower lid in old people, in which the conjunctiva is thickened and the tissues of the face lax. Each end of a stout ligature, armed with a needle, is passed from without inwards through the margin of the eyelid, the punctures being about a centimetre apart. In this way a loop is left externally parallel with the edge of the lid. Each end is then thrust through the lower cul-de-sac and made to emerge upon the cheek well below the eyelid.

The operator now takes a piece of sheet-lead, shaped and moulded to resemble the normal tarsus: this he places in the conjunctival cul-de-sac, beneath the ligatures, so that, on tightening the latter, the lid is moulded to the lead, and lead and eyelid are together drawn towards the eye. A stout piece of drainage-tube is now placed beneath the external loop, and the ends of the ligature tied over it below; this prevents the skin being cut, and by its elasticity allows a certain amount of swelling to occur. After about ten days the ligatures are cut and removed, when a considerable improvement, and often a complete cure, will be found to have been effected.

3. When the edge of the lid has become elongated as well as everted, **Adam's operation** may be performed. This consists in removing a triangular wedge from the whole thickness of the lower lid (see fig. 12). The base of the triangle must be at the edge of the lid; its width may vary, according to circumstances, between 5 and 10 mm. The sides of the triangle should be from 10 to 20 mm. The edges of the wound are brought together by a fine pin, and secured by one or two sutures. This operation is often more advantageously performed near the outer canthus.

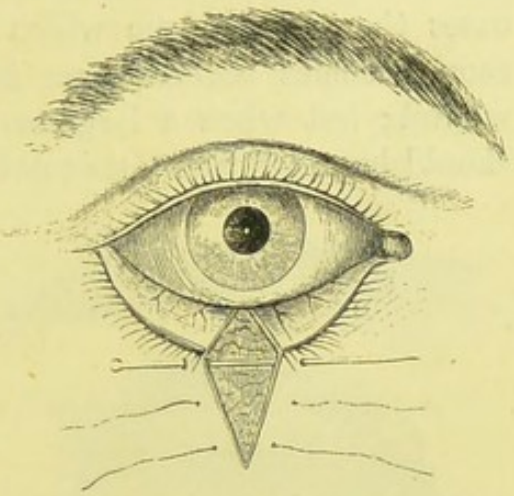


FIG. 12.—Adam's Operation for Ectropion.

4. When the eversion is due to contraction of neighbouring cicatrices on the face, the nature of the operation must depend upon the site and extent of the lesion, and much scope is often afforded for the exercise of ingenuity on the part of the surgeon.

In all such cases no plastic operation should be attempted until the skin of the affected part has as far as possible recovered from the injury. It sometimes requires six months or more for the hardness and thickening of the skin and subcutaneous tissue to have passed away. The variety of plastic operations performed for ectropion is very great; those of Wharton Jones and of Dieffenbach will serve as examples.

Wharton Jones' operation.—The eye is to be protected by a horn spatula placed beneath the lower lid. A V-shaped (fig. 13) incision is to be made with a small scalpel, including as far as possible the cicatricial tissue; the flap thus formed is to be dissected from the subjacent parts sufficiently to enable the lid to be pressed upwards to its normal position. There then remains a raw surface, which is to be covered by bringing together the edges of the V-shaped wound by means of fine pins in such a manner that the V-shaped incision becomes Y-shaped (see figs. 13 and 14).

In **Dieffenbach's operation** the diseased tissue is dissected

away by a triangular incision, which has its base at the lower lid; a flap of skin of equal size is then marked off from the immediate neighbourhood (see fig. 15). This is loosened by careful dissection and then glided on to the recently exposed surface beneath the lower lid. It is then kept in position by fine hare-lip pins and sutures, as shown in fig. 16. In slight cases the surface from which the new skin has been removed soon becomes covered over by growth from the edges of the wound; but when a large surface is thus exposed, skin-grafts should be made from other parts of the body.

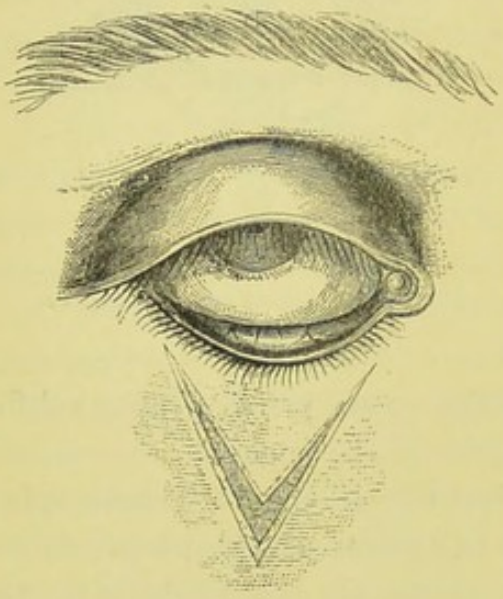


FIG. 13.—Wharton Jones' Operation (first stage).

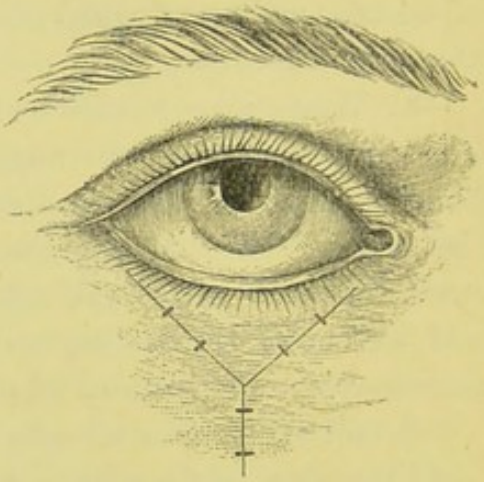


FIG. 14.—(Final stage.)

Transplantation of skin.—The operation for the transplantation of skin *en masse* in the treatment of ectropion and other deformities of the eyelids is now extensively practised. It is particularly valuable in all cases where skin is required to replace cicatricial tissue, such as that which so often follows burns of the cheek and eyelids. **The operation** is long and tedious; like all blepharoplastic procedures, it requires great care and ingenuity on the part of the surgeon.

1. The mucous membrane is to be pared from the margins of both eyelids, and the raw surfaces thus produced are to be brought into apposition and united by four fine silk sutures, in order to produce temporary ankyloblepharon. The eyelashes should, if possible, be undisturbed.

2. The affected eyelid is then to be liberated from the cicatricial tissue by an incision through the skin along its whole length, parallel to its ciliary border. The contracted skin is then to be loosened by subcutaneous incision, so as to form a semilunar raw surface, or, if quite deformed and useless, it had better be dissected away. The bleeding from the surface thus exposed is to be entirely stopped.

3. A piece of skin of similar shape and about one-third larger in each diameter of the exposed surface is now to be carefully dissected from some other part of the body of the patient, or of

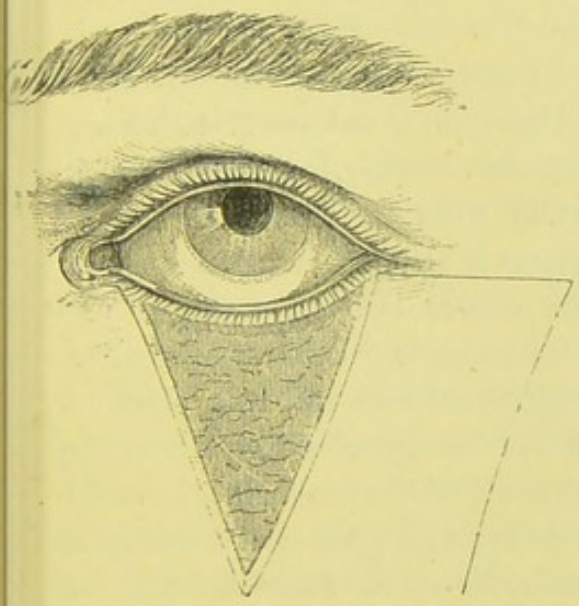


FIG. 15.—Dieffenbach's Operation for Ectropion (first stage).

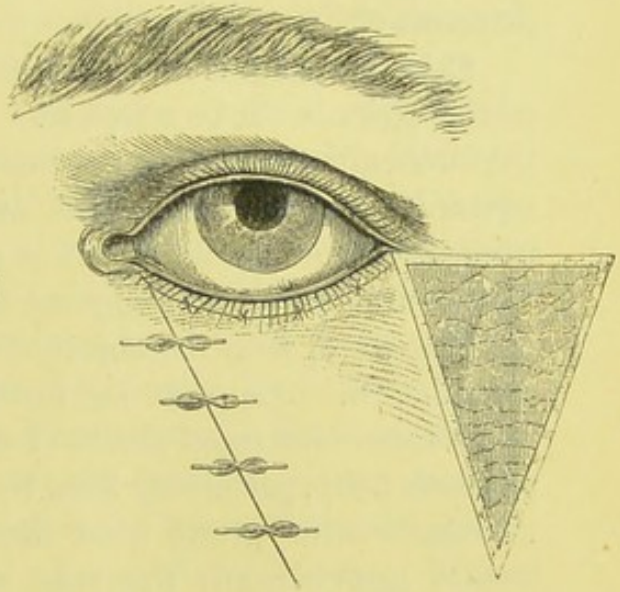


FIG. 16.—(Second stage.)

another person. The inner side of the arm, the front of the forearm, the front of the leg, and the foreskin are all convenient parts for this dissection, which should be made as far as possible without removing subcutaneous connective tissue and fat; great care should also be taken not to bruise the skin with the forceps used in its dissection. Before detaching the flap of skin which is to be transplanted, it is well to pass three or four sutures into different points at its margin, otherwise it shrivels up in such a manner that it cannot be opened out without difficulty and loss of time. The same sutures can be used to secure it in its new position.

The object of making the flap so much larger than the surface is that it contracts immediately after removal, as well

as after union. As soon as removed it is to be transposed, and secured in its new position by numerous fine silk sutures.

4. Various methods of dressing are recommended. The plan I have adopted with success is to apply first a piece of goldbeater's skin, then a dossil of dry lint, and over these a large pad of dry and warm cotton-wool and a bandage. The dressings should be carefully removed once daily. The eyelids can remain united for a longer or shorter period according to the nature of the case. When their union is considered to be no longer conducive to the prevention of eversion of the lid, they can be carefully separated by incision with a sharp scalpel on a grooved director.

Skin grafting is often useful in cases where other operative procedures cannot be adopted. The plan I adopt is to loosen the unhealthy skin by subcutaneous section, and to shift it upwards so as to liberate the eyelid from its traction. If the tissue is very much diseased, I remove it altogether by dissection. Water-dressing is then applied for one or two days to the exposed surface, with the object of inducing a condition of healthy granulation. As soon as the surface looks red and clean, I make numerous small grafts of skin from some other part of the patient's body, preferably from the front of the forearm. In order to detach these grafts from the forearm I pass a flat surgical needle just beneath the true skin, so as to raise a bridge of about 2 mm. This bridge is cut through at each end by small thin scissors, and can be transferred to the raw surface. No scar is left on the arm, nor is there any great pain caused by the process. The more grafts thus made, the greater is the success of the operation. If the first batch does not succeed, other attempts must be made. As soon as the grafting is completed, a piece of goldbeater's skin is placed over the patch, then a piece of dry lint, and this is secured by good strapping. The patient should remain as quiet as possible after the operation, and should be cautioned not to rub the part, should it be irritable. The strapping and lint should be carefully removed once daily, and the condition of the grafts examined through the transparent goldbeater's skin. The grafts at first have a white sodden appearance, but on the second or third day they become pink, and increase rapidly in all directions.

Epicanthus is a congenital deformity in which a crescentic fold of skin projects in front of the inner canthus. It is generally symmetrical, giving a broad appearance to the root of the nose. By pinching up the skin at the root of the nose, the epicanthus can be made to disappear. It generally improves as the child grows and the bones of the face become developed. Vision is not interfered with. Operative interference is seldom required except for cosmetic purposes, and should not be adopted during childhood.

When required, it is simply necessary to remove an oval flap of skin from the median line over the root of the nose, the size of which must vary with the extent of the deformity, and to bring the edges of the wound together by sutures.

Contusions are very common, and may vary from slight redness to severe cutaneous and subcutaneous ecchymoses ('black-eye'). They are not unfrequently accompanied by other more serious lesions of the globe, or of the orbit. The absorption of the ecchymosis in 'black-eye' is often hastened by the use of cold-water compresses or of evaporating lotions.

Wounds, when **incised** or **lacerated**, should have their edges brought into exact apposition by fine sutures. Great attention should be given in these cases to the position of the puncta lachrymalia, as the slightest eversion of these from the globe is sufficient to interfere with the natural flow of tears. When wounds are **penetrating**, the condition of the globe and of the orbit should be carefully examined. They heal with great rapidity. A pad of lint and a light bandage should be applied in either of the above cases.

Burns and **scalds** of the eyelids require similar treatment to that employed in other parts of the body. In case of destruction of tissue, great care should be exercised to keep the lids from uniting to each other by their edges (ankyloblepharon), and to prevent the ocular and palpebral portions of the conjunctiva from becoming adherent (symblepharon). Burns from quicklime are of frequent occurrence. The eyelids should be well everted and carefully washed with cotton-wool and water; a little castor oil and atropine should then be dropped into the palpebral aperture, and a compress of lint and a light bandage applied.

The eye should afterwards be examined daily, and any adhesions broken down with a probe.

Herpes ophthalmicus (Herpes zoster frontalis, zona) is a form of herpes zoster occurring along the course of one or more branches of the ophthalmic division of the fifth cranial nerve. It is characterised by an eruption of vesicles upon an inflamed area extending from the brow of the affected side to as far back on the scalp as the lambdoid suture, and attended with considerable heat, itching, and neuralgia. If the nasal nerve is also involved, vesicles will appear on the same side of the nose. It is an affection more commonly met with in elderly debilitated subjects, but has been seen in children. Premonitory symptoms in the form of local tenderness and pain are usually complained of. Eventually the skin becomes red and swollen, and the herpetic vesicles appear in the form of groups, which, lasting for only a few days, coalesce, and their contents dry up, leaving an irregular patchwork of brown scabs along the course of the nerve; these come away in scales, and a permanent scarring remains indicative of what has taken place.

Intractable neuralgia and ocular lesions are the two important *sequelæ* to be feared.

The only trouble for which this affection is liable to be mistaken is erysipelas; the characteristic vesicles occurring along the course of a nerve, its strict asymmetry, and the associated hemicrania are sufficient points to lead to a correct *diagnosis*.

Herpes corneæ may also occur while herpes ophthalmicus is at its height or as it subsides. According to Hutchinson, the eye hardly ever suffers much except when the nasal branch is affected. Vesicles occurring on the side and tip of the nose are sufficient to cause one to apprehend ocular troubles.

Treatment must be local and constitutional. Sedative lotions, as lead and opium, belladonna, and cocaine, will be most beneficial over the affected area of the skin. Internally, tonics must be given—quinine and nux vomica, or ammonia and bark. The neuralgic pains will be best relieved by the administration of chloral and bromide of potassium, and by the application of the galvanic current over the area affected.

Ankyloblepharon signifies the adhesion of the ciliary margins of the eyelids. It may be congenital or acquired, complete or

partial. It often accompanies and is produced by the same cause as symblepharon. The adhesion is rarely so complete as to involve the entire edges of the lids—it usually only occupies their outer half; even in the most complete cases a small opening usually exists near the inner canthus, through which the tears and mucus can escape. *The treatment* consists in dividing the cicatricial structures which hold the lids together. To do this, a grooved director should first be passed behind the lids, and the incision made with a small scalpel.

Symblepharon is the abnormal adhesion of the eyelids to the globe. It is usually caused by burns or injuries, but occasionally follows granular and diphtheritic conjunctivitis. Symblepharon may be *partial*, consisting of one or more bands of cicatricial tissue extending from the conjunctiva of the lid to that of the globe, and thus forming a bridge of tissue beneath which a probe can be passed; or it may be *complete* —that is, the entire surface of the affected portion of the lids becomes united to the globe. The lower lid is most commonly adherent; in severe cases this becomes united to the cornea, thus producing great deformity, limitation of the upward and lateral movements of the globe, and partial or total loss of vision (see fig. 17).

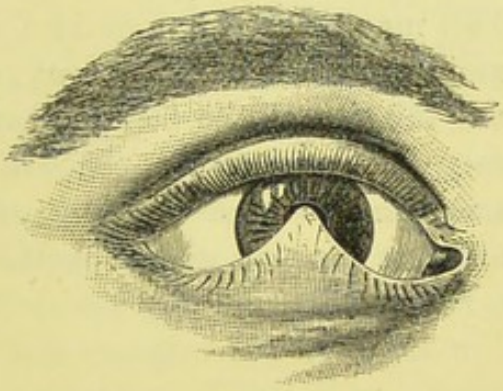


FIG. 17.—Symblepharon. (After Anderson Critchett.)

Treatment.—In the simpler forms of partial symblepharon, where only a band of cicatricial tissue extends from the palpebral to the ocular conjunctiva, and where a probe can be passed beneath, it is usually sufficient to snip away the adhesion close to both surfaces with scissors, and to keep the raw surfaces from uniting by separating them with a probe every day. When more extensive adhesions exist, we must have recourse to other procedures.

1. **Teale's operation** consists in the dissection of the adherent lid from the globe, so that the latter can move freely in all directions. This done, the neighbouring healthy conjunctiva is

utilised, by dissection and stretching, so as to form flaps to cover the ocular and, if possible, the palpebral surfaces. Numerous fine silk sutures are used to draw the edges of the new flaps together. Various modifications of this operation are performed by different surgeons.

2. In more severe cases, where there is not sufficient ocular conjunctiva to admit of its being utilised, the conjunctiva of another eye or from that of a rabbit, or the mucous membrane from the patient's lip, may be transplanted.

Coloboma palpebræ, or congenital cleft of the eyelid resembling hare-lip, is a disfigurement occasionally seen. It may be present in either lid, usually at the junction of its middle and inner third. Two may be seen in one lid dividing it into three folds. A dermoid growth is often present on the cornea or conjunctiva opposite the site of the cleft; other congenital anomalies, as accessory auricles, hare-lip, &c., are frequent accompaniments. The treatment adopted by most surgeons is to pare the edges and angle of the cleft and bring the sides together with sutures.

CHAPTER II.

THE AFFECTIONS OF THE LACHRYMAL APPARATUS.

ANATOMY AND PHYSIOLOGY—DISEASES OF LACHRYMAL GLAND—INFLAMMATION—HYPERTROPHY—SARCOMA — EXTIRPATION— CYSTS — FISTULA OF GLAND—DISPLACEMENT OF PUNCTA—SLITTING UP CANALICULUS—PROBING—OBSTRUCTION OF CANALICULI AND OF NASAL DUCT—ABSCESS OF LACHRYMAL SAC—FISTULA OF SAC.

Anatomy and Physiology.—The lachrymal apparatus consists of the lachrymal gland and its excretory ducts, the lachrymal canaliculi, the lachrymal sac, and the nasal duct.

The lachrymal gland is placed in the upper and outer part of the orbit, a little behind its anterior margin. It consists of a large superior and a small inferior portion. The larger portion is about 2 cm. in length, 1 cm. in breadth, and 0·5 cm. in thickness; it is lodged in a depression in the orbital plate of the frontal bone, to which it adheres by fibrous bands; its long diameter is placed transversely. The smaller portion is separated from the larger by connective tissue; it is closely adherent to the back of the upper eyelid, and is covered on its ocular surface by conjunctiva (see fig. 18).

From both portions of the gland there proceed numerous small ducts—**the lachrymal ducts**—varying from seven to fourteen in number; they run obliquely under the conjunctiva, and open by separate orifices into the fornix conjunctivæ at its upper and outer part.

The lachrymal gland is similar in structure to the salivary glands, consisting of acini, which contain cuboidal cells with large nuclei. In the centre of each acinus the duct begins.

The nervous mechanism of the lachrymal gland is very complex. A flow of tears may easily be excited in a reflex manner by stimuli applied to the conjunctiva, the nasal mucous

membrane, the tongue, the optic nerve, &c.; and in a direct manner by the emotions.

The lachrymal canaliculi are two in number, situated on the margin of each lid, at the inner angle. Each commences by a small aperture, **the punctum lachrymale**, which may be seen situated on a slight eminence (papilla). The upper canal is rather smaller and longer than the lower; it first ascends and then turns downwards and inwards to the lachrymal sac. The lower canal first descends, and then runs horizontally to the sac. They usually unite just before reaching the sac. Near the punctum the diameter of each canaliculus is about 0·5 mm.; just beyond

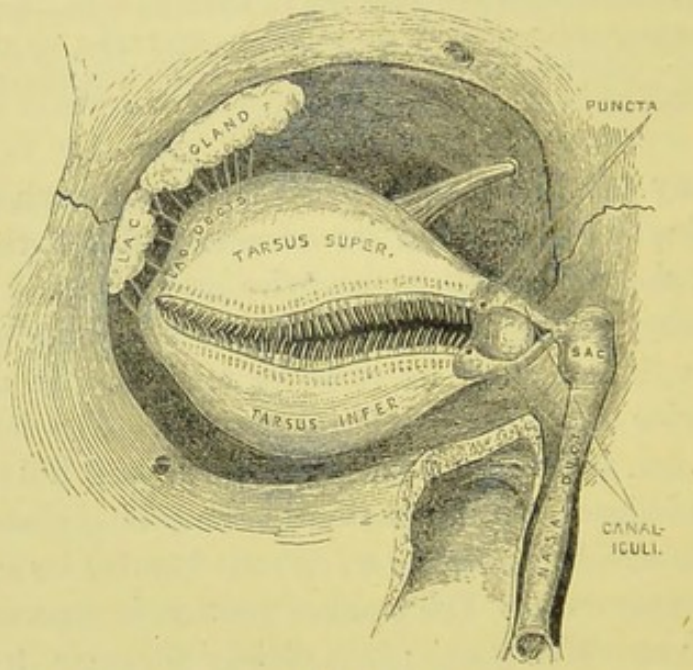


FIG. 18.—Dissection of the Lachrymal Apparatus.

this it becomes suddenly dilated to 1 mm.; and for the remaining two-thirds of its course it is about 0·6 mm. Its walls are extremely thin, and are lined by stratified epithelium. Striped muscular fibres derived from the orbicularis palpebrarum encircle each canaliculus.

The lachrymal sac is the upper dilated portion of the passage which conveys the tears from the lachrymal canals to the cavity of the nose. It is situated in a deep groove formed by the lachrymal and superior maxillary bones. Its upper end is closed and rounded, and its lower part tapers off into the nasal duct. On its outer side and rather anteriorly its receives the canaliculi.

In front of it are the tendo palpebrarum and some fibres of the orbicular muscle; behind is the tensor tarsi muscle. It is composed of fibrous and elastic tissue, and adheres closely to the bones. It is lined by ciliated epithelium.

The nasal duct extends from the lachrymal sac to the inferior meatus of the nose. The osseous canal is formed by the superior maxillary, the lachrymal, and the inferior turbinated bones. This is lined by a tube of fibrous membrane, continuous with that of the lachrymal sac, and is similarly lined with ciliated epithelium. At the entrance into the inferior meatus there is sometimes an imperfect valvular arrangement of the mucous membrane. The length of the duct varies with the development of the face; it is usually a little more than half an inch. Its **direction** is downwards, and slightly outwards, and backwards.

The lachrymal secretion is a faintly alkaline fluid containing about 1 per cent. of solids, of which a small part is proteid in composition. It passes by the lachrymal ducts into the sac of the conjunctiva, where it serves to moisten the anterior part of the eye. Its exit from the sac of the conjunctiva is effected by the act of winking, which takes place at frequent intervals. In this act of closure of the lids not only is there contraction of the palpebral portion of the orbicularis, but also of those fibres which surround the lachrymal sac; thus, the palpebral fissure being closed, the tears are pressed successively through the puncta lachrymalia, the canaliculi, the lachrymal sac, and the nasal duct, into the inferior meatus of the nose, where they are evaporated by the act of respiration.

Diseases of the Lachrymal Gland.

Inflammation of the lachrymal gland (dacryo-adenitis) is extremely rare. It may be acute or chronic. In the **acute form** there is great swelling and redness of the upper lid, especially towards the outer angle of the orbit. The swelling may be so great as to displace the globe downward and inwards, in which case the upward and outward movements of the eye are affected. The conjunctiva is injected, and frequently there is chemosis. Pain is severe, of a throbbing nature and increased on pressure. It may terminate by resolution, it may go on to suppuration, or it may become chronic.

The formation of abscess is indicated by increased local redness, swelling, and intensification of the throbbing pain.

In **chronic inflammation** of the gland there is also considerable swelling, but the other symptoms of the acute form are less severe. Digital examination in the region of the gland shows it to be distinctly enlarged, but there is less redness of the skin of the eyelid, little or no chemosis, pain is slight, and not of a throbbing nature; and there is scarcely any tenderness on pressure.

Causes.—Dacryo-adenitis, whether acute or chronic, is generally caused by injury to the parts in the region of the gland.

Treatment.—In the early stage, the acute form of inflammation should be combated by energetic antiphlogistic measures, such as the local application of several leeches, frequent hot-water fomentations, emollient compresses bandaged on and kept warm by a large pad of cotton-wool. When suppuration is evidently established, a free incision should at once be made by plunging a scalpel into the most prominent part of the swelling, the point of the knife being carefully kept away from the globe; the incision should, if possible, be made through the conjunctiva so as to avoid the formation of lachrymal fistula; but if there is pointing through the skin of the upper lid this must be the point of election. When the affection is chronic, any patent cause of the affection should be as far as possible removed. The application of an ointment of mercury and belladonna to the surrounding surface may be useful.

Hypertrophy of the lachrymal gland has been occasionally seen, but is very rare, most of the cases described under this name being probably sarcomata. It is characterised by the presence of a circumscribed, nodular, somewhat elastic tumour in the region of the gland. It is not painful or tender, nor is there any marked swelling of the upper lid. It occurs in young subjects, and has been seen shortly after birth. It always increases, though its growth is usually slow. The edge of the tumour can be distinctly felt beneath the orbital ridge, as it gradually extends over the upper part of the globe.

Pathology.—These tumours do not present the microscopic

characters of simple hypertrophy of gland-tissue. They present the appearance of fibro-sarcoma or adeno-sarcoma.

Treatment of a palliative nature may at first be tried; iodide of potassium may be given internally, and absorbents applied locally to the surface; but the tumour will generally be found to increase, in which case extirpation of the whole mass is the only reliable remedy.

Operation for extirpation of the lachrymal gland.—The patient is to be fully anæsthetised in the supine position upon a moderately high table. Instruments required are a small scalpel, a horn spatula, a vulsellum forceps, curved scissors, toothed forceps, and artery forceps. The operator should stand on the patient's right, his assistant on the patient's left. The upper lid is to be drawn down until the lower edge of the eyebrow becomes on a level with the edge of the orbit. An incision is then made parallel with the eyebrow and quite close to its lower part, extending from the middle of the upper edge of the orbit as far as its outer angle. All structures are to be divided down to the periosteum. The fibrous tissue of the palpebral ligament will now be exposed, and must be carefully divided close to the edge of the orbit with scissors or scalpel. The lachrymal gland, if large, will now present itself to view; if small, it will be found deeply seated in the lachrymal fossa. In either case it must be firmly seized with the vulsellum forceps and dissected from its surrounding connective tissue with scissors. The dissection should be begun from the orbital surface of the gland. In clearing it from its ocular relations, great care should be taken to *avoid laceration of the levator palpebræ* muscle. The edges of the wound are to be brought together by fine silk or catgut sutures, and a light compress of dry lint applied. The antiseptic method of operating is very desirable here.

Cysts of the lachrymal gland sometimes occur. They are mostly due to obstruction of the excretory ducts, but sometimes are caused by hydatids. When present, they may be felt as a small tumour of from 1 cm. or 2 cm. diameter in the upper and outer angle of the orbit. On raising the upper lid, they may often be recognised by their transparency beneath the conjunctiva.

Treatment.—Simple puncture through the conjunctiva is sometimes sufficient to establish a cure, but it is better to remove a small portion of the wall of the cyst in addition to the puncture. Some surgeons prefer to pass a ligature of silk through the cyst, which is gradually tightened, and finally ulcerates through; others recommend extirpation of the lachrymal gland.

Fistula of the lachrymal gland is usually the result of injury or of abscess. A small opening exists in the skin near the upper and outer angle of the orbit, through which the tears almost constantly escape. The flow of tears through this abnormal passage may be increased by irritation of the conjunctiva.

Treatment.—The edges of the opening will sometimes unite by the application of solid nitrate of silver every few days, or by the introduction of a wire of the thermal cautery at a dull red heat. These measures may be assisted by previously establishing an artificial opening into the sac of the conjunctiva by the introduction of a seton in the region of the lachrymal ducts. Some cases are obstinate, and require ultimate extirpation of the gland.

Affections of the drainage system may be classified as those of the puncta lachrymalia, those of the canaliculi, and those of the lachrymal sac and nasal duct. In each of these affections *lachrymation*, or overflow of tears (epiphora), is a troublesome symptom, which is always aggravated by exposure of the eye to cold or wind, or by any cause which would increase the secretion of the lachrymal gland.

Displacement of the punctum of the lower lid is a not unfrequent cause of lachrymation. It occurs in elderly people in whom the orbicularis muscle has become relaxed, so that the lower lid, with its punctum, falls away from its proper apposition to the globe. The punctum is often drawn outwards in cases of ectropion.

Treatment.—This must vary with the cause of the eversion, and its degree. If the punctum cannot be restored to its proper position, the best method of restoring conduction of the tears into the lachrymal sac is by slitting up the lower canaliculus, so that they may enter its channel nearer the sac.

Operation for slitting up the lower canaliculus.—No anæs-

thetic is required, except in the case of children and persons of nervous temperament. In all cases, however, it is well to inject a 6 per cent. solution of cocaine hydrochlorate into the lachrymal sac by means of a lachrymal syringe about ten minutes before operating. Patient to be seated on an ordinary chair with the head thrown back, so that the face looks towards the ceiling. Operator to stand behind the chair. The lower lid is to be tensely drawn downwards and outwards, and slightly everted by the thumb of one hand (fig. 21), while with the other hand the probe point of a canaliculus knife (fig. 19) is introduced vertically. When the knife has well entered the canaliculus, its point is to be directed inwards, and slightly backwards in the direction of the lachrymal sac, until it reaches the inner wall. The edge of the knife during its passage is to be turned towards the conjunctiva, so as to divide the canaliculus close to the muco-cutaneous junction. When the knife has thus reached the inner wall of the sac, it must be boldly brought up from the horizontal to the vertical position, the eyelid being still kept tensely drawn outwards by the opposite thumb. Thus the whole length of the canaliculus is divided quite into the sac.



FIG. 19.
Weber's Canaliculus Knife.

Several other methods of slitting up the canaliculus are adopted. A fine grooved director (Critchett's) is passed through the canaliculus, along which a fine knife is passed into the sac. Fine scissors are sometimes used, one blade of which is passed into the canaliculus.

The upper canaliculus is more easily divided than the lower, except that it is often more difficult to find its punctum. Here the upper lid must be made tense as the probe-pointed knife is passed downwards and inwards to the sac.

Various modifications of the knife represented in fig. 19, such as Bowman's, Wecker's, Liebreich's, and others, are used.

It sometimes happens that the punctum is very small, and will not admit the probe-point of the knife; in these cases a fine conical probe should be first introduced, by which means it may be sufficiently dilated to admit the knife.

Obstruction of the lower canaliculus is not unfrequent. It may be caused by inflammation of the mucous membrane extending from the conjunctiva, or by the presence of a foreign body such as an eyelash. It is sometimes due to chalky concretions, and is often the result of cicatrix following burns, and lacerated wounds. The upper canaliculus is less frequently affected except in the case of wounds and burns.

Treatment.—This must vary as the cause of the obstruction or obliteration. When a foreign body or concretion is present, it should if possible be removed with fine forceps. When its removal is found to be impracticable, the canaliculus should be slit up. There is sometimes a difficulty in finding any opening into the canaliculus. In this case, careful search should be made in the region of the punctum with a fine conical probe; this will sometimes find an entrance when no aperture is visible, and should then be forcibly passed in the direction of the canaliculus, so as to dilate it sufficiently for the reception of the knife. Mr. Streatfeild had an ingenious method of finding the canal in these cases. Having first slit up the upper canaliculus, he passed a piece of bent silver wire through this into the lower one. When no opening can thus be found, a minute aperture should be made in the direction of the canal at its middle third; this can be done with a fine knife or scissors, and will afford greater facility of entrance than incision of the tissues about the punctum. A very frequent point of obstruction is just at the entrance to the lachrymal sac. This is indicated by the movement of the whole lower lid when the knife or probe is pressed towards the sac. Firm pressure in the inward and slightly backward direction will generally overcome this resistance.

Stricture of the nasal duct is the most common affection of the lachrymal apparatus.

Cause.—The original cause of this affection is frequently difficult to make out. It appears in many cases, however, to commence by extension of catarrhal inflammation of the lining

membrane of the nose. It is possible for it to be caused by extension from the conjunctiva through the lachrymal sac, but more frequently it is the obstruction which causes the conjunctivitis. In strumous and syphilitic subjects, periostitis of the bones forming the nasal canal is a frequent cause of obstruction by extension of inflammation to the fibro-mucous lining. It may also be caused by injury to the nasal bones, and by the existence of carious teeth in the upper jaw. Pressure, causing more or less obliteration of the canal, by tumours of various kinds, as fibro-sarcoma, myxoma, and exostosis developed in the upper jaw, the antrum, or the nasal fossa, is not uncommon.

The seat of the stricture is usually at the upper part of the tube just below its junction with the lachrymal sac, but it may be situated anywhere in its course.

The symptoms of stricture of the nasal duct are very variable. In some cases the only observable departure from the normal condition is an overflow of the tears, which is increased by exposure to cold wind or bright light. There may be little or no inflammatory redness of the conjunctiva. The puncta lachrymalia and canaliculi are found to be quite patent, and in their normal position. There is no perceptible tumour in the region of the lachrymal sac. On making firm pressure with the finger over the region of the sac, there may be no regurgitation of its contents; more frequently, however, there is some reflux of a viscid secretion through the canaliculi, which may be quite clear and colourless, or may be more or less purulent, but is always of a more tenacious character than the tears. In the majority of cases, however, there is distinct **swelling of the lachrymal sac** (chronic dacryo-cystitis, mucocele). The amount of swelling varies from a mere fulness to an absolute protuberance of the skin just below the internal palpebral ligament. Firm pressure with the finger over this will usually cause the dispersion of its contents either upwards through the canaliculi, or downwards through the nasal duct. The nature of this liquid varies according to the gravity of the lesions of the sac; it may be simple mucus or muco-pus, or even pus. Lachrymation is troublesome, causing irritation and redness of the conjunctiva and eyelids. The swelling is usually free from pain and devoid of tenderness, even on pressure; it is localised, and

increases but slowly. It is, however, liable at any time to take on an active state of inflammation and suppuration, thus constituting **abscess of the lachrymal sac,** in which the symptoms are altogether more severe. The swelling now becomes suddenly increased, and of a tense brawny nature. The root of the nose, the lower part of the frontal region, the upper part of the cheek, are œdematous; the eyelids, also, are frequently infiltrated. The skin over the region of the lachrymal sac and the surrounding parts is of a dusky red colour. There are intense local pain and heat, in addition to the redness and swelling. General symptoms, such as pyrexia, rigors, and vomiting, may occur. This kind of inflammation of the sac never terminates in resolution; suppuration first takes place inside the sac, forming an abscess, which soon perforates its walls, setting up inflammation of the surrounding cellular tissue.

Perforation of the wall of the sac is attended by diminution of the pain, which, although it does not disappear, becomes greatly lessened in intensity. Then commences the more serious inflammation and swelling of the tissues around the sac and in its vicinity, leading to the formation of abscess, which, if untreated by surgical interference, usually terminates by pointing through the skin about 1 cm. below the lower punctum lachrymale. This opening gives exit at first to purulent matter, which gradually decreases as the inflammation and swelling subside. It may heal up of its own accord, but generally remains as a **fistula of the lachrymal sac,** giving exit at first to the purulent matter, then to muco-pus mixed with the tears, and finally to the tears alone, which ought to have passed down the nasal duct.

The *diagnosis* of swelling of the lachrymal sac is easily made when there is but little inflammatory trouble. Its situation, its history and accompanying lachrymation, its more or less complete disappearance on firm pressure, serve to distinguish it from other tumours of this region. When inflammation is severe, it may at first simulate erysipelas of the eyelids, but in abscess of the sac we have seen that the redness is most intense over the seat of inflammation, and shades off and becomes simple œdema of the surrounding parts, that there is always a history of lachrymation, and generally of tumour of the sac.

In erysipelas, the redness is equal all over the swelling, its outer edge is seen to spread to surrounding parts, and there is no history of previous lachrymation or tumour. It may be difficult to distinguish from a chalazion occurring near the inner canthus in the upper lid. In any case, the canaliculus should be syringed, when it will be at once evident whether any obstruction exists or no. It may also be difficult to say whether an abscess at the inner angle of the eye had its commencement within or outside the sac. Here, again, the previous history of overflow of tears and the presence of a tumour of the sac are useful aids to diagnosis, and all doubt can often be dispelled by pressure over the swelling, when a regurgitation takes place through the puncta lachrymalia.

Stricture of the nasal duct also gives rise to the development of serious lesions of the cornea, conjunctiva, and eyelids. After prolonged obstruction, a chronic inflammation of the conjunctiva is often established. This may spread to the edges of the eyelids, causing blepharitis and even ulceration. The cornea also often becomes affected with superficial, ill-defined, greyish-white opacities and ulcers. Any operation involving wound of the cornea, such as that of iridectomy or extraction of cataract, that might be performed under this condition of lachrymation, would be seriously interfered with; the wound healing but slowly if at all, and suppuration being very easily provoked.

Treatment must be directed to the permanent cure of the stricture.

I. *When there is no abscess of the sac, but only swelling, or even only lachrymation*, the lower canaliculus should be slit up in the manner indicated above (p. 42), and a probe should be passed through the stricture at once. It should be passed again within forty-eight hours to prevent the closing up of the canaliculus, and the operation should be repeated twice or thrice a week until lachrymation has ceased, and all symptoms of obstruction have disappeared. Even then it is well to continue the probing once a week for a few times.

The kind of probe used is a matter of little importance so long as it is of the right calibre, and is passed in the proper direction—viz. downwards and rather outwards and backwards. Many varieties of probes are now in use. Those of Couper are

curved in opposite directions towards each end, and instead of being of equal calibre throughout they are bulbous towards each extremity, as shown in fig. 20. These probes number from 1

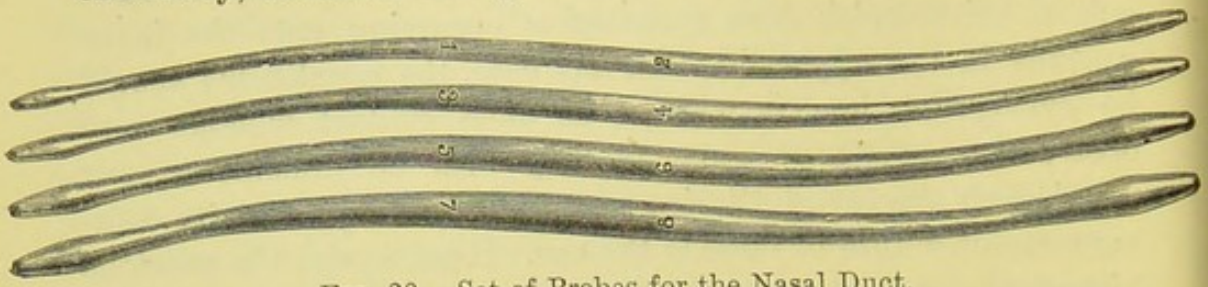


FIG. 20.—Set of Probes for the Nasal Duct.

to 8, No. 1 being about 1 mm. across the bulb, No. 8 about 3·5 mm., and the remainder of intermediate sizes. There are numerous other varieties of probes which it is not necessary to describe.

The mode of introducing the probe is similar to that of introducing the canaliculus knife (see fig. 21). It is passed horizontally along the canaliculus until it reaches the inner wall of the lachrymal sac, the lower lid being kept tense by the thumb of the opposite hand. The probe is known to be well inside the sac by the resistance offered by the lachrymal bone, and by the absence of dragging on the skin of the lower lid. The end of the probe being kept in contact with the inner wall of the sac, it must now be brought from the horizontal to the vertical position and pushed down the duct. The direction of the duct, as we have seen, is downwards and slightly backwards and outwards; pretty firm pressure can be made in this direction. I usually commence with a probe of 2 mm. diameter; if this passes easily, I try the next size larger; if it does not pass without great force, I try smaller sizes until one is found which will pass through the stricture. It seldom happens that a stricture is so tight that it will not admit a probe of 0·5 mm. diameter. Thus we are enabled to form an estimate of the extent and the nature of the constriction. One of three methods can now be adopted—viz.: 1. *Gradual dilatation*, by slightly increasing the diameter of the probe used at each sitting. 2. *Rapid dilatation*, by the passage at one sitting of a probe of 2·5 mm. to 3·5 mm., and continuing this practice at after-sittings. 3. *The incision* of the stricture by means of

a knife, and the subsequent passage of probes. This is of great service in very tight strictures. The best knife for this purpose is that of **Stilling**. It is introduced into the lachrymal sac in the same way as the probe, and then forced down in the

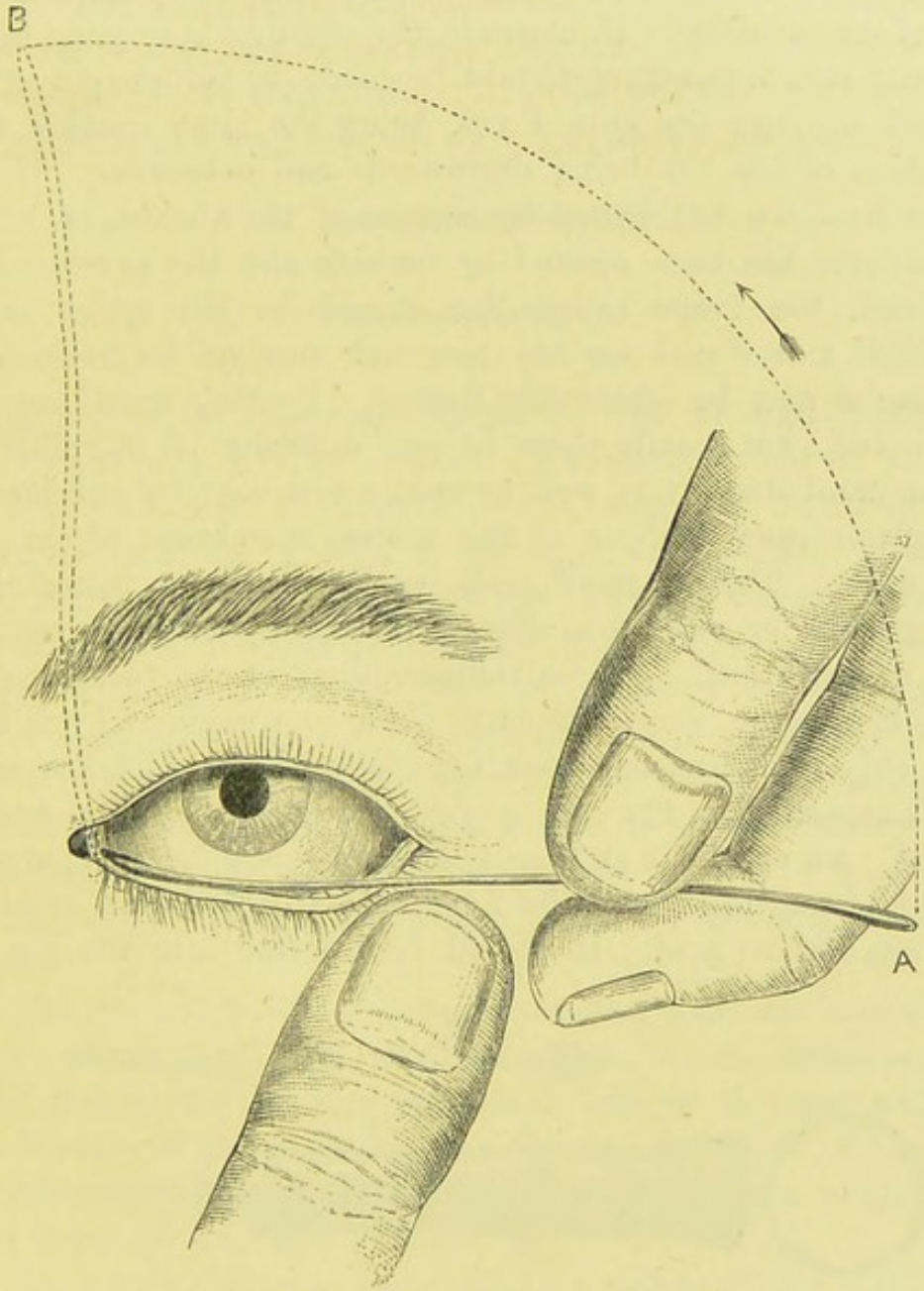


FIG. 21.—Probe in First and Second Positions.

direction of the duct two or three times in succession, the blade being turned in different directions at each passage, after which probes of 1 mm., 2 mm., or 3 mm. can be passed. Other knives, such as those of Bowman and Weber, can be used for

this purpose, but, owing to their brittleness and delicacy, their blades are apt to be left in the stricture.

II. *When there is abscess of the sac*, and fistula has not yet formed, an immediate effort should be made to give free exit to the pus. This should, if possible, be effected by slitting up one of the canaliculi; if, however, the swelling is so great as to prevent this, a puncture should be made by thrusting a small scalpel through the skin 1 cm. below the inner canthus, the direction of the cut being downwards and outwards. When fistula has been established by rupture of the abscess, or when the abscess has been opened by incision and the swelling has subsided, the lower canaliculus should be slit up so as to establish a free exit for any pus that may yet be retained in the sac or may be afterwards formed. Probing must now be attempted; but should there be any difficulty of introduction to the nasal duct, it is well to wait a few days for subsidence of inflammatory swelling of the mucous membrane of the sac and duct. Then a small probe can generally be introduced, and gradual or rapid dilatation or incision by Stilling's method may be performed. These inflammations of the sac, whether chronic or acute, very frequently yield to treatment by dilatation only; but in some cases, especially where there has been much suppuration, the cure is often accelerated by local astringents. An excellent astringent and antiseptic for this purpose is to be found in the use of a 2 per cent. to 4 per cent. solution of pure boracic acid. It should be injected into the sac by

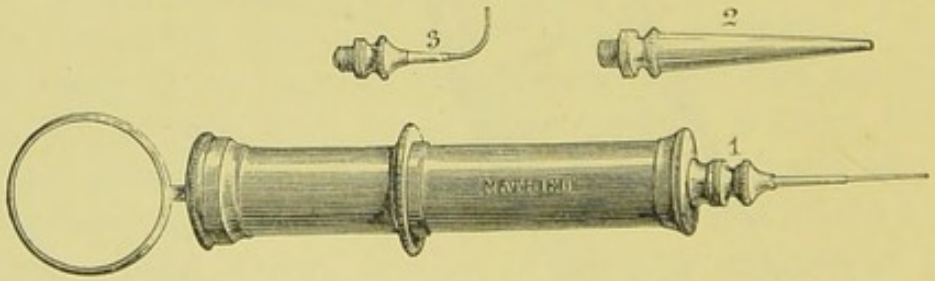


FIG. 22.—Anel's Syringe for Injecting Lachrymal Sac.

means of a syringe, the nozzle of which (fig. 22, 1 or 3) can be easily introduced. Other solutions than that of boracic acid can be used for this purpose, such as those of alum, sulphate of zinc, and lapis divinus of the same strength. Solution of nitrate of

silver of strength ½ per cent. is beneficial in some cases, more especially where the discharge is markedly purulent.

It sometimes happens that there is a tendency to closure by cicatrisation of the entrance to the sac, which renders the introduction of the probe difficult at each sitting. In such a case the insertion of a small silver or lead style of the shape shown in fig. 23 is very convenient. A probe should first be passed to ascertain the length of the duct, and a style of proper length


FIG. 23.—Style for Nasal Duct.

being chosen, its upper end should be bent at right angles to the extent of 4 mm. or 5 mm. It is then introduced so that its lower end rests on the floor of the nose, and its upper bent portion lies in the groove of the open canaliculus. After its introduction it must be watched lest the parts become inflamed, in which case it must be removed and re-inserted after a few days; if the parts remain quiet, it can be allowed to remain for several weeks, and will be found to be of great service, the lachrymation being often improved even whilst the patient is wearing the style. This method is also useful in ordinary cases where the passage of the probe is inconvenient or impossible owing to the patient living at a distance, or being unable to attend.

The general health of the patient should be carefully looked after. Fresh air, good nourishing diet, tonic medicines, and local cleanliness are very important here as in other surgical affections. When there has been great distension of the sac, its restoration is much facilitated by gentle pressure in the form of a compress and light bandage.

In certain obstinate cases, where overflow of the tears still persists after all the efforts above indicated have failed, the extirpation of the lachrymal gland is recommended. The removal of this organ (see p. 41) has been repeatedly performed without injurious results; and the operation is well spoken of by Lawrence, Abadie, and other surgeons.

Obliteration of the lachrymal sac, by means of the actual

cautery, strong caustics, as the potassa cum calce, chloride of zinc, &c., is also occasionally practised by some surgeons in obstinate ulceration of that organ, the sac being first laid open by a free external incision. I have never had occasion to resort to this heroic treatment.

The above methods of treatment are strongly objected to by some surgeons on the grounds—(1) that the lachrymal sac acts as an aspirator to the tears, and that its action as such is impaired by an artificial opening; (2) that the normal condition of the nasal duct is that of a capillary tube, or a system of such tubes, and that the passage of a probe of above 0·75 mm. or 1 mm. in diameter is likely to destroy this capillary action. Perhaps the best answer to these objections is to be found in the fact that so many cases are thus successfully treated by this method; and, further, that those who condemn this practice in theory are frequently obliged to resort to it in practice, although they may content themselves with probes rather smaller than we are accustomed to use.

Fistula of the lachrymal sac is a frequent result of neglected inflammation. It consists of a sinus extending from the sac to the skin just below (about 1 cm.) the inner canthus. The opening is usually small and gives passage to the tears and mucus which ought to pass down the nasal duct. The skin and subcutaneous tissue in the vicinity of the fistula may be but little affected, but is usually swollen and red; sometimes there is indolent ulceration extending over a considerable area of the cheek.

Treatment must first be directed to the stricture (p. 44). This being so improved that the tears can flow through the nasal duct, we may attack the fistula. In slight cases the application of simple astringents by means of a compress of lint is often sufficient. In old, inflamed, and ulcerated cases this is not sufficient. Various methods of promoting their healing are employed, such as paring the edges, the galvano-cautery, &c. I have found the most speedy and efficient help in these chronic cases from the use of the lupus scoop. I first open up the canaliculus and nasal duct, and then proceed to scrape away all the red unhealthy surrounding skin as well as

the ulcerated surface. The process is very painful, and requires an anæsthetic. When the scraping is effectually done, there is considerable oozing of blood. Water-dressing is applied, and the surface usually heals rapidly. To prevent or lessen cicatricial contraction, I usually graft some patches of skin from another part of the body in the same way as indicated on p. 32; this accelerates the healing of the wound.

CHAPTER III.

ON THE AFFECTIONS OF THE CONJUNCTIVA.

ANATOMY AND PHYSIOLOGY—THE VARIETIES OF CONJUNCTIVITIS—SPRING CATARRH — PTERYGIUM — PINGUECULA — AMYLOID DEGENERATION — XEROSIS—PEMPHIGUS—SARCOMA—LUPUS—INJURIES.

The Conjunctiva.

Anatomy and Physiology.—The healthy conjunctiva varies very slightly in different individuals; in the dark races it is the rule to find it somewhat pigmented, in white people it is the exception.

For convenience of description the conjunctiva is divided into three portions—the *palpebral*, the *ocular*, and the *culs-de-sac*; the latter are the reflections of the membrane.

The *palpebral* lines the posterior surface of each lid, and has already been described (p. 4). Its vascularity, apart from local causes, affords a valuable indication of the state of the circulatory system, being blanched in anæmic subjects, bright red in plethoric persons. The *ocular* conjunctiva covers the anterior third of the globe, and is subdivided into *scleral* and *corneal*.

The scleral portion is a thin, loose, and almost transparent membrane which glides freely over the subjacent sclera and capsule of Tenon. At the sclero-corneal junction it is slightly thickened (*limbus conjunctivæ*), and in it the conjunctival vessels terminate in vascular loops, which, under pathological conditions bud out between the corneal epithelium and Bowman's membrane, giving rise to the condition known as *pannus*. Œdema of the limbus causes it to swell and overlap the cornea (*chemosis*). Above and below, the ocular conjunctiva is continuous with the fornices. Internally, it forms a semilunar fold (*plica semilunaris*), upon which, and slightly internal to it, is situated a small

granular and vascular elevation (*caruncula lachrymalis*); these constitute Nature's steps for the exit of foreign bodies, which, having entered the palpebral sac, are, by the action of the orbicular muscle, and by the flow of tears, directed towards the inner canthus. The plica semilunaris is considered to be the rudiment of the *membrana nictitans* or *palpebra tertia*, present in birds and most quadrupeds. The concavity of the fold points outwards. The caruncle is composed of vascular connective tissue covered by modified skin, upon which a few fine hairs may be seen. The conjunctival vessels are derived chiefly from the muscular and lachrymal branches of the ophthalmic artery. They can rarely in a healthy membrane be traced to the corneal margin; in inflammatory changes, however, the extreme vascularity of the ocular conjunctiva becomes apparent. The microscopic structure consists of stratified epithelium supported upon a loose fibro-vascular membrane, in which nerves and lymphatic vessels are found. The latter form a well-developed network, diminishing in size towards the corneal margin, where they are connected with the cell-spaces of the cornea. The corneal conjunctiva is entirely epithelial (see Cornea).

The *fornices* (culs-de-sac, retrotarsal folds) of the conjunctiva are the reflections of that membrane from the eyelids on to the globe. They form a favourite hiding-place for foreign bodies, micro-organisms, &c. Their value lies in shutting off the cavity of the orbit from the external world, and, at the same time, from their laxity, offering no impediment to the movements of the eyeball. The lower cul-de-sac is readily exposed by drawing down the lid when the patient is looking up. This is not the case with the upper, which is hard to examine thoroughly; after everting the upper lid, gentle but firm pressure is made upon the eyeball in an upward and backward direction, the patient looking down all the while. The pressure on the globe, of course, is made with the intervention of the lower lid. This method is, after a little practice, readily acquired. The membrane in the culs-de-sac is thicker than elsewhere, and is arranged in transverse rugæ.

Microscopically, this portion of the conjunctiva consists of epithelium and subepithelial tissue; the former is of the stratified variety, but the arrangement of its cells differs from the

epithelium on the palpebral and ocular conjunctiva. The deepest cells are short and cuboidal, the surface cells are triangular with a long apical process extending downwards towards the limiting membrane; intervening are spindle and polygonal cells. The subepithelial tissue is composed mainly of fibro-vascular connective tissue, containing a few elastic fibres, and here and there a lymphoid follicle. Lymphoid follicles can, in a healthy membrane, always be found in the lower cul-de-sac, whereas very few, if any, exist in the upper. The sub-epithelial tissue of the upper fornix is limited by the muscle of Müller, some fibres of which are reflected around it into the ocular conjunctiva; similar unstriped muscle-fibres limit the deeper strata of the lower cul-de-sac.

Inflammation of the conjunctiva (ophthalmia, conjunctivitis) presents a variety of more or less typical forms, although cases often occur which seem to occupy the border-land between one form and another. The chief classes are:

1. Catarrhal conjunctivitis { *a*. Chronic. *b*. Acute. *c*. Follicular.
2. Purulent conjunctivitis { *a*. Gonorrhœal ophthalmia. *b*. Ophthalmia neonatorum.
3. Granular conjunctivitis.
4. Membranous conjunctivitis { *a*. Croupous. *b*. Diphtheritic.
5. Phlyctenular conjunctivitis.

1. **Catarrhal conjunctivitis.**—(*a*) *Chronic catarrhal conjunctivitis* is of very frequent occurrence, and presents itself under different aspects.

Symptoms.—In mild cases the symptoms are very slight: there is slight redness of the palpebral conjunctiva and of the fornices, increased secretion of mucus, sticking together of the lids on awaking in the morning, and a sense of discomfort and gritty feeling in the eyes, more especially in the evening and by artificial light. In more severe cases these symptoms are exaggerated; the patient complains of difficulty in keeping the eyes open, especially in the evening, although they may feel pretty well by day. There

is a sense of pricking and irritation in the eyes as if from the presence of an eyelash or of sand in the eyes. The vision, also, is troubled, and artificial lights are often surrounded by haloes or rainbow colours. Other unpleasant sensations may occur, as burning, itching, early fatigue in using the eyes for fine work. In the morning the eyelids are gummed together by a dry yellowish secretion, which can be seen at the roots of the lashes and at the inner canthus. It chiefly occurs in adolescents and in old people. Its duration is variable, but frequently very persistent and difficult of cure.

Complications may occur if proper treatment is neglected; the chief of these is inflammation of the edges of the lids —blepharitis—owing to the irritation caused by increased lachrymation, and by adhesion and incrustation. The overflow

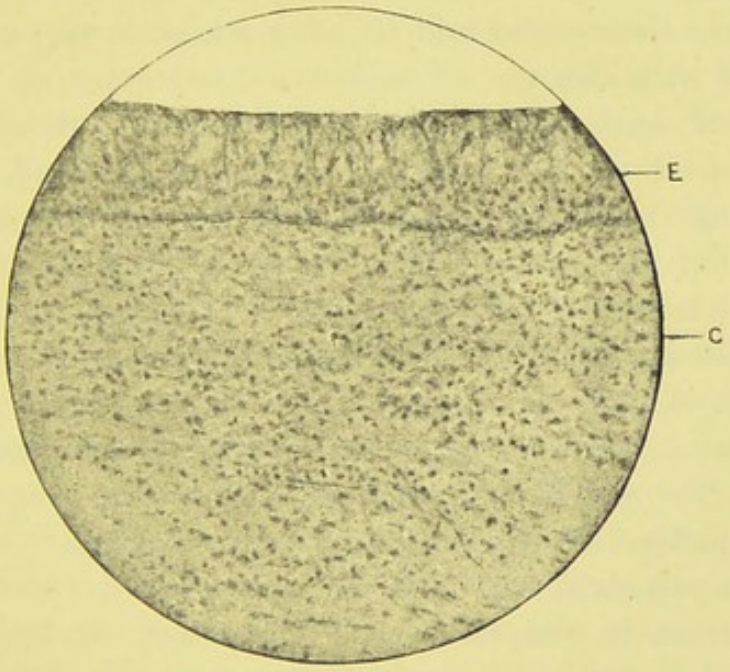


FIG. 24.—Chronic Catarrhal Conjunctivitis. (Photomicrograph × 300.)
E, epithelium; C, infiltrated connective tissue.

of tears also causes eczematous contraction of the lower lid so that it becomes everted and the inferior lachrymal punctum displaced.

Pathology.—Fig. 24 shows a section of the conjunctiva in this affection. The epithelial layer E is but little affected, and the basement-membrane is quite distinct, whilst the subepithelial connective tissue C is seen to be filled with leucocytes.

Causes.—(1) A previous attack of acute catarrhal conjunctivitis which has passed into a chronic stage. (2) Defective hygienic conditions, vitiated air, smoke, dust, crowded dwellings, sitting up late at night, excessive indulgence in strong drink. (3) Overwork of the eyes, especially by hypermetropic and astigmatic subjects, undoubtedly leads to hyperæmia of the conjunctiva, and so tends to produce chronic catarrh. (4) Local irritation, as from the presence of a foreign body in the palpebral sac. (5) A gouty constitution, especially when associated with an overloaded portal system and deficient exercise. (6) The lachrymal passages are often wanting in patency.

Treatment consists: (1) In the removal as far as possible of all local and general causes of irritation. Proper regulation of the mode of life and of hygienic conditions. (2) In mild cases, the application of a 1 per cent. solution of nitrate of silver to the everted lids at intervals of three or four days, combined with the use of cold wet compresses of 2 per cent. solution of boric acid applied for fifteen minutes three times daily, and the use of simple ointment to prevent adhesion of the lids during sleep. In the more severe cases the same treatment applies, but the silver solution should be stronger (2 per cent.) and the lotion of a more astringent nature, such as sulphate of zinc, lapis divinus, tannin, alum, and others—from $\frac{1}{6}$ to 1 per cent. It is well to change these lotions from week to week, as they seem to lose their beneficial effect when used for a long period. The wet lint should be applied loosely over the eyelids, and the patient should open the eyes so as to allow the lotion to enter the palpebral sac. (3) It is always well, especially where lachrymation is complained of, to syringe the lachrymal sac and nasal duct with the lachrymal syringe (fig. 22) in order to be sure that there is no obstruction.

(*b*) *Acute catarrhal conjunctivitis* (catarrhal ophthalmia, muco-purulent conjunctivitis, blight).

Symptoms.—The conjunctiva of the lids is intensely injected, and in more severe cases the ocular conjunctiva is also affected. According to the degree of severity of the attack, so is there much or little swelling of these parts as well as of the plica semilunaris and of the eyelids. Frequently small ecchymoses

can be seen on the swollen mucous membrane. There is increased secretion of tears, and a copious muco-purulent discharge. The lymph appears in small or large flakes, floating in the lower cul-de-sac. The more severe the inflammation, the greater is the amount of discharge and the more purulent its character; indeed, in the severe forms of acute catarrhal conjunctivitis, where there is much purulent discharge and great œdema of the lids, it is sometimes difficult, at first, to distinguish the affection from gonorrhœal ophthalmia. During the course of a few days, however, the swelling subsides, the discharge diminishes, and the diagnosis is assured. The lids become firmly closed during sleep, so that they can only be opened after fomentation with warm water. The patient complains of copious lachrymation, intolerance of light, pricking and burning in the eyes. The intensity of these vary with the intensity of the attack. As a rule, there is not much pain, unless some complication, such as ulcer of the cornea, or iritis, occur. The sensation, generally, is that of a foreign body in the eye. The vision is much disturbed by the presence of mucus or muco-pus upon the cornea. All the symptoms are more marked in the evening than in the morning, especially by artificial light.

This affection usually yields to treatment in from eight to fourteen days; after that time it either gets quite well or passes into the chronic stage. It usually attacks both eyes, either simultaneously or within a few days of each other. It is sometimes complicated by corneal ulcers and iritis. Small grey ulcers appear at the edge of the cornea, which in a few days may unite so as to form a crescentic ulcer involving a considerable portion of the circumference. The iritis may be caused by the ulcer, but it sometimes exists without the presence of ulceration.

Causes.—This form of ophthalmia is considered by many to be due to a specific bacterial poison. Wecks of America and Kartulis of Alexandria have described an organism, which they have frequently found in the discharges of acute catarrhal ophthalmia, and which they believe to be characteristic of the disease. I have now, with the assistance of Mr. John Griffith, made repeated examinations of these cases, and have found an

organism similar to theirs in many, but not in all, cases. It differs from the gonococcus in not occurring in pairs, and in being a bacillus with a slight central constriction. Further researches are necessary before we can be positive as to the organism. There is no doubt that atmospheric influence has much to do with this disease: it is not a simple cold, but probably some specific infection brought to the eye by means of the air. It is more common in springtime, but is frequently seen at all times of the year. Frequently it is epidemic. It commonly attacks all the children of a household, and often the adults as well, although it is not always possible to produce the affection in a healthy eye by simple transposition of the discharge from one eye to another.

Treatment.—The best and surest remedy is to brush the everted lids and culs-de-sac with a 2 per cent. solution of nitrate of silver. The mucous membrane should be gently dried with a piece of clean lint before applying the silver. This immediately produces a thin layer of albuminate of silver over the surface touched. The excess should be washed away with water before the lids are replaced. The brushing should be repeated every morning. It is followed by considerable pain and irritation immediately after the application, but these usually pass away in the course of half an hour, and the patient experiences relief, whilst the mucous membrane looks paler and less inflamed. When the patient cannot be seen daily by the surgeon, he may be allowed to use a weaker solution of nitrate of silver ($\frac{1}{4}$ to $\frac{1}{2}$ per cent.) in the form of drops. This is less satisfactory, as the drops must come in contact with the cornea, and the weak solution is slower in action.

In addition to the nitrate of silver, it is well to place cold compresses of a solution of boric acid (2 per cent.) upon the eyelids for half an hour, every few hours, and to use a simple ointment to the edges of the eyelids to prevent their adhesion during sleep. Besides this, the eyes should be cleansed with warm water from all crusty exudations, and protected from the light by means of a large shade; this is better than closing them up with a handkerchief or bandage, as it allows the discharges to escape more freely from the palpebral sac.

When the acute condition has passed into a chronic state it

must be treated as directed under the head of Chronic Catarrhal Conjunctivitis.

(*c*) *Follicular conjunctivitis* is recognised by the presence of small transparent elevations upon the lids and the culs-de-sac. These may be associated with acute or with chronic catarrh, and according to the intensity of the inflammation so will their appearance be more or less modified. They are due to the abnormal development of the lymphoid follicles which, in health, are sparingly scattered in the subepithelial tissue of the conjunctival reflections (fig. 25). They are frequently grouped

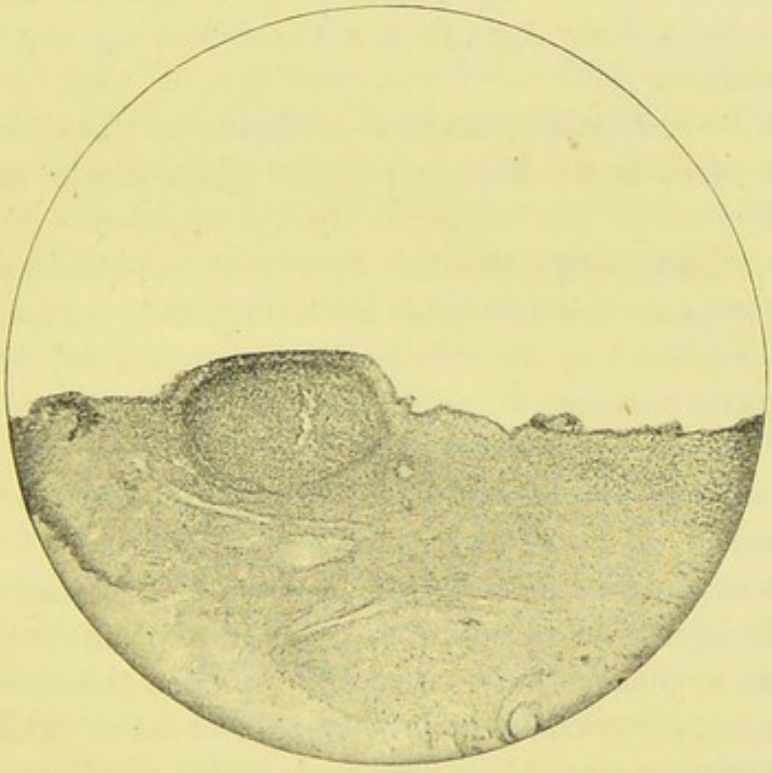


FIG. 25.—Follicular Conjunctivitis. (Photomicrograph × 75.)

together, forming surface elevations which, though smaller than the large 'sago-grain' prominences of typical granular ophthalmia, are nevertheless easily visible to the naked eye. Besides these well-defined follicles, which are made up of lymphoid tissue and resemble in structure the solitary glands of the small intestine, we find microscopically a lymphoid cellular infiltration of the subepithelial tissue. This is distinctly marked off from the epithelial elements by the basement-membrane, as well as from the follicles by their vascular surrounding. The follicles may be situated deeply in the fibrocellular tissue or immediately beneath

the epithelium; in the latter case they may or may not produce prominences on the conjunctival surface.

The *cause* of their unnatural increase is uncertain. The disease is more frequently found in youth than in adult life. It is very common in crowded dwellings, pauper schools, orphan asylums, and amongst those who dwell in vitiated atmosphere. It is often produced in a mild degree by the prolonged use of eserine drops in cases of chronic glaucoma.

The *treatment* is the same as that for chronic catarrhal conjunctivitis. The symptoms are often relieved before the follicles have disappeared, but by persevering treatment these will ultimately take their departure without leaving any trace of their existence.

It will be seen under the head of Granular Ophthalmia how difficult it often is to make a positive diagnosis in these two affections.

2. **Purulent conjunctivitis** (purulent ophthalmia, blennorrhœa) is an acute suppurative inflammation of the conjunctiva which is produced by inoculation with gonorrhœal virus, and whose copious purulent secretion can likewise produce inoculation. For convenience of description and treatment it is divided into two classes—viz. gonorrhœal ophthalmia and ophthalmia neonatorum.

(*a*) *Gonorrhœal ophthalmia.—Symptoms.*—It commences from one to four days after inoculation. The lids become swollen and œdematous, so that the patient is unable to open the affected eye, and the medical attendant may be unable to do so without the use of a retractor (fig. 27). The conjunctiva of the lids and of the fornix is intensely swollen, and that of the globe is in a state of chemosis. In severe cases of acute catarrhal ophthalmia we have seen that the lids are sometimes much swollen, but here the infiltration often becomes so great that the lids are quite stiff and brawny; they are sometimes so thickened that they can only be everted by dividing the skin at the outer canthus. The lymphatic glands immediately in front of the ear are often swollen and tender. The disease is very painful during the first two or three days. This is called the *period of infiltration*; the discharge at this time is chiefly composed of serum mixed with tears, and is sometimes even bloodstained; the swelling of the

lids reaches its maximum. Next comes the *period of suppuration*, in which the discharge becomes intensely purulent, and the swelling of the lids begins to show signs of relaxation by the appearance of slight wrinkling of the skin. The pain becomes decidedly less, and the swelling of the conjunctiva gradually diminishes. In favourable cases it returns to the normal in four or five weeks, whilst in the majority there follows a condition of chronic conjunctivitis similar to that already described as chronic catarrhal ophthalmia; the thickness and swelling of the lids having gone, and the purulent discharge having ceased, the conjunctiva is red, rough, velvety, and thickened, especially over the tarsus.

In the most intense cases the infiltration is sometimes so severe that the conjunctiva is no longer red, but assumes a greyish-yellow appearance, whilst a stiff, elevated, grey or grey-red wall is formed around the circumference of the cornea.

Mild cases of gonorrhœal ophthalmia sometimes occur, in which there is less pain, less infiltration of conjunctiva, less swelling of the lids, and even less discharge of pus than is described above. Such cases are often difficult to distinguish from acute catarrhal conjunctivitis (p. 58), and demand the most careful attention on the part of the medical attendant in order to arrive at a correct diagnosis. The most convincing proof of the gonorrhœal nature of the affection is the presence of the gonococcus of Neisser in the discharge; whilst its absence, as proved by thorough microscopic examination, is strongly in favour of the case being one of acute catarrh only.

The presence of the gonococcus is easily ascertained by the use of a $\frac{1}{12}$ inch oil-immersion lens. The examination is made as follows: Place a drop of the discharge on a cover-glass; place a second cover-glass over this, and press them gently together so as to form a thin layer of pus on each; then slide them apart and dry gently over a gas flame. Place a drop of a 2 per cent. alcoholic solution of methylene blue upon the cover-glass, and leave it for thirty seconds; now wash away with care the excess of stain, dry as before, and mount in Canada balsam. It is now ready for microscopic examination.

The appearance of the organisms is shown in fig. 26. They occur mostly in pairs, and are somewhat kidney-shaped. They

are found in the epithelial cells, in the pus cells, and in the fluid containing these. They are exactly similar to the organisms found in the urethral discharge of gonorrhœa.

Complications.—The complications liable to accompany gonorrhœal ophthalmia are inflammation, ulceration and sloughing of the cornea, iritis, and panophthalmitis. The cornea should be thoroughly examined every day by carefully separating the eyelids and raising the upper lid by means of a lid retractor (fig. 27).

Corneal ulcers.—The first sign of corneal trouble usually shows itself by superficial dulness; this may be only partial or

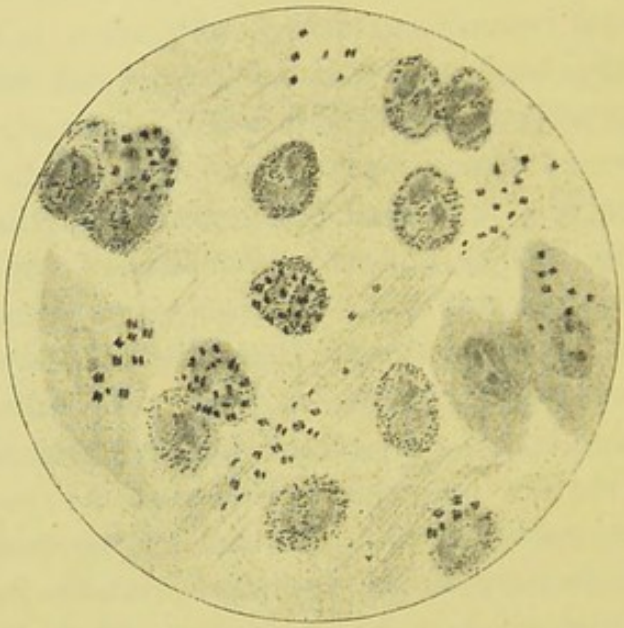


FIG. 26.—Gonococci.

may occupy the entire surface. It next becomes more opaque, causing a milky-white or yellowish-white appearance. Ulceration now commences and extends deeply into the substantia propria of the cornea, so that, owing to the normal intra-ocular pressure, perforation may soon take place, and the eye is thus placed in jeopardy. Ulceration often occurs near the circumference of the cornea, leaving the central portion free, or only hazy. It is better for perforation to take place here than at thecentre of the cornea, as the latter may become clear after the attack has passed off. Sometimes, however, inflammation occurs all around the corneal margin, giving rise to a ring-abscess, and, by thus interfering with its nutrition, causes total sloughing.

The earlier in the course of the disease the cornea becomes affected, the greater is the danger of ultimate loss of sight; hence the importance of making a careful examination of the cornea each day after the onset of the disease. Should this become hazy or ulcerated during the first few days, it must be regarded as a sign of great danger. On the other hand, when ulceration only makes its appearance after the tenth day, it is less likely to cause total destruction of sight, and, with careful treatment, may not extend so deeply into the substantia propria as to cause perforation, but may heal up with very slight loss of tissue and even of transparency. These late-appearing ulcers occasionally occur without previous opacity; they generally occupy only a portion of the surface.

Iritis may occur without corneal trouble; it is usually present when the cornea is ulcerated, especially when perforation has taken place.

Panophthalmitis.—When the ulcer is large and occupies the central portion of the cornea, there is first a bulging of Descemet's membrane in the form of a pouch, into which the iris is pushed; then perforation takes place, and the iris protrudes from the aperture. Thus exposed to the purulent discharge, inflammation is immediately increased and conveyed to the ciliary body, the choroid and all the remaining tissues of the eye causing acute panophthalmitis. Sometimes even the crystalline lens and part of the vitreous body will escape from the corneal opening. After severe perforation and inflammation of this kind there is but little hope of restoration of vision, the corneal tissue which remains being usually opaque, and the iris being either clamped in the cicatrix or adherent to its posterior part.

Causes.—The only cause of this terrible disease is infection from the genitals or from a similarly affected eye, either of the patient or of another person. The poison may be conveyed by the finger, by pocket-handkerchiefs, by towels, or in other ways.

Treatment.—Prophylactic measures constitute not the least important part of the treatment. If one eye only is attacked, the other must be protected. Patients suffering from gonorrhœa should be warned of the danger attending the introduction of discharge from the genitals into the eyes of themselves and others, either directly by the finger or indirectly by means of

towels, handkerchiefs, or other things. The medical attendants and others who may have charge of the patient should be most careful of their own eyes.

To protect the sound eye Buller's shield may be employed. This has the double advantage of giving the patient a certain amount of vision and of enabling the surgeon to examine the eye without disturbing its dressings. It is constructed as follows: Take a watch-glass and two pieces of very adhesive plaster, one about 4½ in. square and the other 4 in. square; cut a round hole slightly smaller than the watch-glass in the middle of each piece of plaster. Then insert the watch-glass between the two, and stick them together so as to form a small window. Now arrange the plaster by its free edge along the nose, forehead, and cheek.

The sound eye may also be protected by clean lint or Gamgee tissue and a bandage, but in this case it should be examined daily and re-dressed at once.

In treating the affected eye, the indications are to cut short the inflammatory process, to reduce excessive pressure upon the globe by the swollen lids and retained secretions, and to treat any complications that may arise.

In the first stage—the stage of infiltration, before suppuration has set in—iced-water compresses of lint should be laid gently over the closed lids and changed at frequent intervals as soon as they seem to get warm. If pain and infiltration are severe, six to twelve leeches should be applied to the outside of the lids. The palpebral sac should be frequently washed out with solution of corrosive sublimate 1 in 4,000; this should be done at least every hour. If the lids are so stiff and swollen that they cannot be separated by means of the lid retractors (fig. 27), the outer canthus must be divided. One blade of a pair of strong scissors being placed inside the sac and the other outside, all the structures are freely divided as far as the outer angle of the orbit. This gives rise to free hæmorrhage and escape of serum; it relieves the tension of the lids and their consequent pressure upon the globe; it often diminishes the pain, and it enables the surgeon not only to separate the lids and so irrigate the palpebral sac, but also to evert them and examine the palpebral conjunctiva and the upper and lower culs-de-sac. Bleeding should

be encouraged by fomentation for a short time, and then the iced-water dressings should be re-applied. After the cure of the ophthalmia the lids can be easily restored to their former condition by a cantho-plastic operation, should they require it.

As soon as the *stage of suppuration* has set in, we use a 2 per cent. solution of nitrate of silver once in twenty-four hours in addition to the other local applications. The palpebral sac is first



FIG. 27.—Lid Retractor.

cleansed by irrigation with the sublimate solution; the lids are then everted and carefully dried with a piece of dry lint, and the nitrate of silver is applied with a small brush and allowed to remain for about a minute, when it is washed away with sublimate solution and the lids carefully restored to their normal position. The condition of the cornea should be carefully examined at this time, and a drop of atropine sulphate solution ($\frac{1}{2}$ per cent.) applied in order to keep the pupil dilated, in case of iritis.

The duration of this kind of treatment varies with the nature of the case: it may have to go on for ten to twenty days. In slight cases, where swelling, pain, and suppuration are not excessive, the irrigation with sublimate and the daily application of the nitrate of silver may suffice to cure the affection in a comparatively short time.

When the *third or chronic stage* is reached—that is, when the swelling, suppuration, and pain have departed, leaving only a velvety or granular-looking thickened palpebral conjunctiva and a muco-purulent discharge—the case must be treated with milder astringents in the same way as a case of chronic catarrhal conjunctivitis.

Complications.—The most serious complication in gonorrhœal ophthalmia is, as we have just mentioned, ulceration of the cornea. It behoves us, therefore, to be very careful and gentle in the manipulation of the eye and the eyelids, during the necessary and numerous examinations, not to cause any abrasion of the corneal epithelium and so favour the entrance of the virus into

the deeper layers of the cornea. For this reason irrigation by means of cotton-wool or lint is preferable to the use of a syringe. For the same reason, when a slight ulcer is found to exist we must be careful not to aggravate it; and when an ulcer has proceeded to the point of perforation this carefulness is all the more necessary.

In very severe and extensive ulcers almost all treatment is powerless to prevent the destruction of the corneal tissue.

When ulcer of the cornea exists, the treatment of the case requires to be modified. The eye must be lightly bandaged so as to give support to the cornea through the lids. The bandage must be removed at intervals and the irrigation with weak sublimate solution performed. Atropine and cocaine solution may then be dropped in; it will dilate the pupil and soothe pain. If suppuration is abating, it would be well now to discontinue the daily use of nitrate of silver to the lids; but if not, this must be continued, great care being exercised not to allow the application to extend to the cornea. Iodoform ointment, 1 per cent., may be placed in the palpebral sac. Iced-water compresses had better be substituted by warm fomentations every few hours. If a perforation should occur near the margin of the cornea, eserine drops may be used instead of atropine, with the view of contracting the pupil and so preventing prolapse of the iris; if perforation is central, the atropine should be continued with the hope of keeping the iris out of the central opening; this, however, is rarely effected, especially where the perforation is at all extensive.

Besides these medical remedies for the complications of ulcer of the cornea, we must also resort to operative treatment. This should commence early in all severe cases, and should not be delayed even in small ulcers when these do not quickly respond to the medicinal remedies which have just been enumerated. The best and most reliable way of checking the rapid inroads of the suppurating ulcer is by the galvano-cautery.

This small eye-cautery should be used at a dull red heat. The patient should be placed under chloroform, as in this inflamed condition the cornea does not become fully anasthetised by cocaine. The cautery should be thoroughly applied to the whole floor of the ulcer and made to touch the edges of the healthy

tissues around. The object of the cauterisation is twofold—first to destroy as far as possible the infecting virus which has entered the corneal tissue, and secondly to give free outlet to the pus which has formed. The instrument thus used may perforate the cornea. If hypopyon already exists, this may be desirable, but otherwise it is better, if possible, to leave Descemet's membrane intact, and so prevent protrusion of the iris and other possible consequences of perforation.

The older method (Sæmisch) of incising the abscess or ulcer quite through its base and into the anterior chamber is more likely to produce the sequelæ just mentioned; although, failing cauterisation, it liberates the pus from the cornea, and so tends to prevent that total destruction of tissue which, without some aid of this kind, so frequently takes place.

After the operative treatment, the local medication is continued as before mentioned.

(*b*) *Ophthalmia neonatorum*, or purulent conjunctivitis occurring in the newly born, is identical with that just described as gonorrhœal ophthalmia.

Cause.— In the passage of the child's head through the vagina the eyelids become smeared with vaginal and urethral secretion, and as soon as the eyes are open they can easily become inoculated with any gonorrhœal virus that may be contained in the discharge; or, supposing the discharge to be free from gonorrhœal poison, it is equally possible for an acute catarrhal conjunctivitis to be set up in the same way. It is remarkable that a very slight and old-standing gonorrhœal discharge will set up a very acute gonorrhœal ophthalmia either in the eyes of the newly born or in those of adults. The affection usually declares itself on the second or third day, rarely on the fourth or fifth day. Should it come on at a later date, it can no longer be attributed to the birth, but some other means of inoculation must have been in operation.

Its *symptoms* and *complications* are essentially the same as those occurring in gonorrhœal ophthalmia, except that they are somewhat less pronounced in degree. The swelling of the lids is less hard and brawny; the flow of pus is less copious; the ocular conjunctiva is not so much affected, as shown by the absence of any extensive chemosis. The cornea is less liable to

inflammation, abscess, or ulceration. If ulcers do appear, as they frequently do in neglected cases, they are less rapid and destructive in their course.

As in the case of adults, so here we have to diagnose between a merely acute catarrhal ophthalmia and a virulent affection arising from inoculation with gonorrhœal pus from the genitals of the mother. This can only be done by careful microscopic examination of the discharge, as described on p. 63.

If gonococci are absent, we are justified in concluding that the case is not one of gonorrhœal origin, and, therefore, is neither dangerous nor difficult of cure.

Treatment.—As with adults, so with the newly born, the most scrupulous and diligent attention should be given to prophylactic measures. In whatever station of life our patient may be, it is always a safe preventative against this form of ophthalmia to thoroughly disinfect the vagina by injections of sublimate solution 1 in 1,000 during the act of parturition. Secondly, the eyes of the child should be thoroughly cleansed, if possible before they are opened, with clean lint. During the *first bath* the eyes of the child should not be exposed to the bath water; but as soon as the rest of the body is cleansed, and the child wrapped up, the eyes should first be cleansed with clean water and a special towel, and then a drop of 2 per cent. solution of nitrate of silver should be dropped into each eye. If this method, which was introduced by Credé, were carefully practised, this frequently occurring and dangerous affection would be seldom seen.

Both eyes are usually attacked in children; but if only one is affected, the Buller's shield is hardly applicable and not necessary. The other eye should, however, be closed and secured from infection by lint, cotton-wool, collodion, and strapping. It should be examined once daily.

The treatment of ophthalmia neonatorum is the same in principle as that for adults, but, owing to the tender age and delicacy of the subject, it requires a few remarks as to detail. The child should always be seen at least once in twenty-four hours. In order to examine the eyes, the surgeon, being seated and in a good light, directs the nurse to place the child's head between his knees, which are protected by a towel. He then

first cleanses the eye by irrigation with tepid solution of corrosive sublimate 1 in 5,000. He next everts both eyelids and cleanses them; dries them with soft lint, and applies a 2 per cent. solution of nitrate of silver to their surfaces; the excess of this is then washed off and the lids closed. Having done this, he separates the eyelids by means of two retractors (fig. 27) in order to examine the cornea. Should this be at all cloudy, a little atropine, $\frac{1}{2}$ per cent., must be dropped in to dilate the pupil in case of iritis. Should ulceration of the cornea be found to exist, it must be treated on the same lines as have just been described for adults (p. 68), but always bearing in mind the greater delicacy of the young organism. Before suppuration has set in, simple and thorough cleansing of the palpebral sac with the sublimate solution and cold compresses of the same are sufficient. After suppuration has commenced, the daily application of the 2 per cent. silver-nitrate solution must be added. In these cases the latter should be persevered with until complete cure is effected, otherwise the disease is apt to relapse. In a case of excessive suppuration it is sometimes well to apply the nitrate of silver twice daily. The object of this apparently severe remedy is germicidal. The caustic destroys the superficial layers of epithelium, which are immediately cast off, and so enables the silver and the sublimate to act upon the deeper layers of the tissue into which the virulent germs have penetrated. In sections of the mucous membrane in these gonorrhœal affections the gonococci may be seen abounding in the deeper layers of the epithelium. If we find the cornea clear in a case of ophthalmia neonatorum, at whatever stage, we may safely prognosticate that by proper attention to the above details no bad results will occur.

In those cases where no gonococci can be found in the discharges, and which therefore, as already mentioned, need not give so much anxiety, the same treatment can be employed as in the virulent cases. They will yield much more quickly to treatment.

3. **Granular conjunctivitis** (trachoma, granular ophthalmia, Egyptian ophthalmia, military ophthalmia) is a disease characterised by the presence of granular elevations in the culs-de-sac and, to a less extent, on other parts of the conjunctiva,

attended with inflammatory changes and subsequent cicatricial contraction.

This complaint may be *acute* or *chronic*. The latter form is far more frequently met with in this country, and presents great variations in kind.

Acute granular ophthalmia is recognised by the presence of semi-translucent granules in the culs-de-sac of the conjunctiva. This is the only distinctive feature between it and acute catarrhal ophthalmia: when this is not pronounced it is impossible to distinguish the two affections. The granules are not usually seen at this early stage on the palpebral conjunctiva, as they will be when the disease lapses, as is only too probable, into the chronic form. The resistance to treatment and eventual chronicity will suggest the nature of the affection we have to deal with.

Symptoms.—There is more or less copious muco-purulent discharge, intense photophobia, with a gritty feeling as of sand in the eye; lachrymation is marked, the hot tears gushing out when any attempt is made to separate the lids. Exposure of the eye or painting the lids often produces a paroxysm of violent reflex sneezing. Upon everting the lids and examining the culs-de-sac (see p. 55), the conjunctiva will be found intensely injected, the rugæ in the fornices present a granular appearance, and flakes of lymph will be seen caught between the folds of the membrane. The small 'sago-grain' granules are seen most distinctly on the summits of the rugæ; they are devoid of vessels, and so appear translucent. The plica semilunaris and caruncle are red and swollen, and chemosis may be present. As a rule, after a week or fortnight the symptoms gradually subside, the inflammatory changes become less marked, and a simple form of chronic trachoma remains. Complete resolution is sometimes seen, especially in those countries where acute trachoma is common, as in Egypt and in the woods of Southern Australia. In some instances, acute trachoma continues with unabated severity for weeks or months, resisting all treatment; this class of cases will come under the heading of the malignant variety of chronic trachoma (p. 73).

Chronic granular ophthalmia may follow an acute attack, or be chronic and almost devoid of all inflammatory changes from

its onset. It is convenient to classify chronic trachoma into three chief groups:

(*a*) *Slight forms*, in which there is slight redness of the free edges of the lids, a feel of grittiness in the eyes, and an increase in the secretion of mucus. On everting the lids, however, we find fine granulations disseminated over the conjunctiva, mostly in the position of the upper and lower culs-de-sac. The conjunctiva over the tarsi is often free, or the granulations may be seen creeping over their borders near the canthi.

(*b*) *More severe forms*, in which there is granulation and *infiltration* of the conjunctiva of the lids as well as that of the culs-de-sac. The mucous membrane is thickened, and presents a greyish rough appearance, being studded with grey or yellow

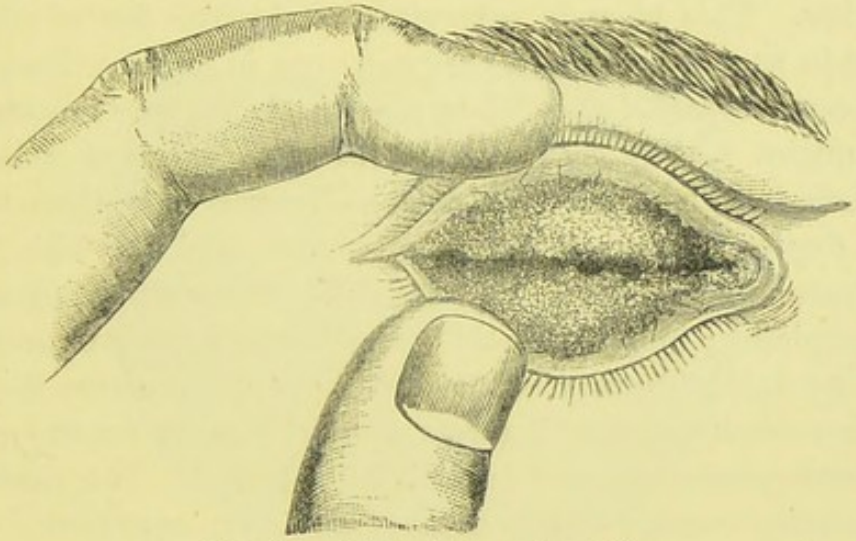


FIG. 28.—Everted Granular Lids.

translucent roundish granules. The edges of the lids are reddened; there is much secretion of mucus, which is often semi-purulent. Lachrymation and photophobia are always present, and in some cases are very troublesome.

(*c*) *Malignant.*—This third group may be considered the perpetuation of acute trachoma. It is a still more grave and troublesome class of cases. The inflammatory signs are very marked, and the granular affection extends to the ocular conjunctiva, and even to the cornea. The whole inner surface of the eyelids and the culs-de-sac are infiltrated with villous-looking hypertrophies of the mucous and submucous tissues, which bleed on the slightest touch. The whole episcleral and corneal surfaces become filled with tortuous blood-vessels, and the

cornea becomes quite opaque and fleshy-looking—*pannus*. There may be superficial, deep, or even perforating ulcer of the cornea.

The most discouraging feature of this malignant form of trachoma is its obstinate resistance to treatment. The inflamed tissues do not return to their normal state, but appear to undergo an ultimate fibroid degeneration. The mucous membrane becomes thin, shrunken, and tightly adherent to the tarsi; the culs-de-sac are obliterated at the tarsi, become shrunken and incurved, causing entropion. This condition must not be confused with the essential shrinking and other symptoms attending pemphigus of the conjunctiva.

Causes and pathology.—The chief cause of this affection is contagion. This view is substantiated by the fact of its prevalence in pauper schools in past and even in present times; also in prisons, barracks, and other places where there are crowded communities, having facilities for the conveyance of unhealthy secretions from eye to eye by means of towels and otherwise.

In foreign climes, as Egypt, Australia, and the like, where the disease is rampant, the flies are the chief agents in spreading the complaint; and, no doubt, from the simple conjunctivitis set up by dust, intensity of light, &c., the conjunctiva is placed in such a condition that it forms a suitable *nidus* for the growth and development of any infecting organism. The disease is undoubtedly caused by a pathogenic micro-organism, which alone can furnish us with a scientific diagnostic proof. Unfortunately, however, neither its morphology nor its life-history have hitherto been satisfactorily made out. Cases do occur, however, which appear to be spontaneous, no source of infection appearing to be within the patient's reach. In all cases, whether produced by contagion or otherwise, the subjects of the affection appear to have been predisposed to it by ill-feeding, over-fatigue, bad ventilation, and other debilitating causes. It is rarely seen in the better classes of society.

This disease first appears in the form of numerous small greyish, hemispherical, semi-translucent elevations, having a great resemblance to boiled sago-grains (follicular granulations). These usually appear first in the upper and lower culs-de-sac, and thence spread to the lids.

Microscopically, these granular elevations are usually found to be non-vascular lymphoid follicles, situated immediately beneath the epithelium. They are composed of a circumscribed collection of lymph-corpuscles, without any perceptible reticulum. Surrounding each follicle is a capillary network of blood-vessels, which separates them from a diffuse vascularised lymphoid tissue, in which they are imbedded. The surface epithelial cells of the conjunctiva are disturbed by the migration of these lymph-corpuscles between them, and the outline of the basement-membrane becomes completely lost (see fig. 29). Many of the epithelial cells become vacuolated, others distended with mucin. Ingrowths

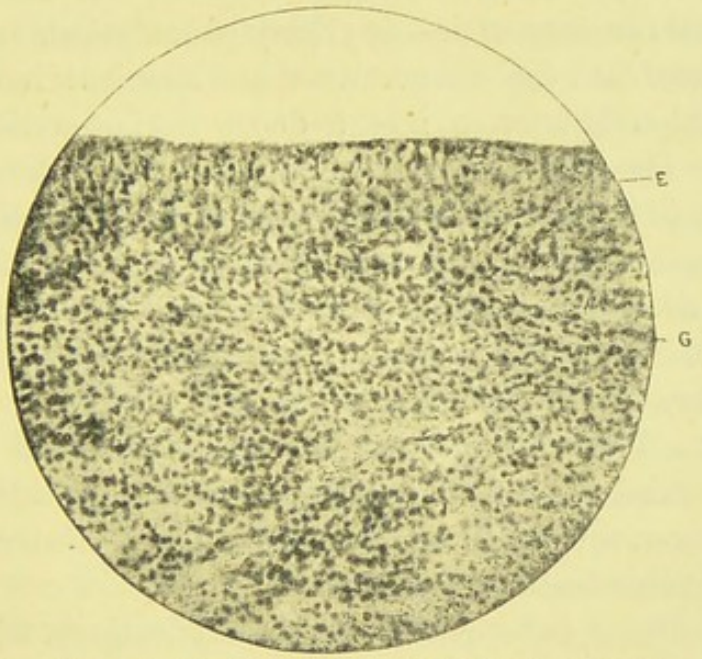


FIG. 29.—Granular Conjunctivitis. (Photomicrograph × 300.)
E, epithelium; G, diffuse vascularised lymphoid tissue.

of the epithelium may take place and form simple tubular glands, lined by columnar and goblet cells which secrete mucin. This occurs in all chronic inflammations of the conjunctiva.

Though lymphoid follicles are usually found in excess in the conjunctival membrane during an attack of trachoma, they are not essential, for in some forms of granular ophthalmia the granulations are caused by projections of diffuse vascularised lymphoid tissue, without the presence of a single follicle (see fig. 29). On the other hand, a proof of their new formation in this disease is illustrated by a case under my care in which I had the opportunity of examining the cornea, vascularised and

disorganised throughout by a severe and progressive pannus. Imbedded in the cellular new-growth which occupied the place of the substantia propria, I found well-marked circumscribed and non-vascular lymphoid follicles exactly similar to those found in the retrotarsal folds of similar cases of trachoma. Beneath these follicles, in the deeper layers of the conjunctiva, numerous vessels are seen traversing fibrocellular connective tissue. Around the vessels are aggregated numerous formative or epithelioid cells indicative of developing fibrous tissue. After the follicular granulations have existed some time, the adjacent papillæ become hypertrophied, and the whole lid assumes the rough villous appearance which is so often left after catarrhal or purulent conjunctivitis—papillary granulations (see fig. 28). As time goes on, the connective-tissue element increases, and converts the conjunctiva into a dense fibrous structure. The culs-de-sac become obliterated and the eyelids deformed; the movements of the globe also are interfered with by this universal cicatricial contraction of its enveloping mucous membrane.

From what has been said with regard to the pathological anatomy of this affection and follicular conjunctivitis, it is evident that, by the aid of the microscope alone, a distinction is difficult. The scantiness of the diffuse lymphoid tissue, and the well-defined basement-membrane to the epithelium in the latter affection, are points of difference worthy of mention. The main distinctive features are clinical.

Complications and sequelæ.—As complications, ulceration of the cornea and pannus are most common. Marginal blepharitis may be caused by the irritating discharge; spasmodic entropion of the lower lid from persistent blepharospasm. As sequelæ, cicatricial entropion of the upper eyelid, trichiasis and nebulous condition of the cornea, are more frequently seen. The palpebral fissure, from the general cicatricial contraction of the conjunctiva, is rendered smaller, and cannot be opened to such a wide extent as formerly.

Treatment must in all cases be general as well as local. The *general treatment* consists in placing the patient under the best possible hygienic conditions. Good and plentiful nourishment, exercise in the open air, and well-ventilated sleeping accommodation are essential adjuncts to local treatment.

Change of air, or a sea voyage, is frequently of great assistance. The eyes should be protected from bright light and from dust by smoked glasses. The patient should avoid as far as possible over-fatigue of the eyes, especially by artificial light. Tonics, such as iron, quinine, cinchona, and cod-liver oil, should be administered. Parrish's food, Easton's syrup, and similar forms of medicine, are beneficial.

The local treatment must have the twofold object of, first, reducing the inflammation and its accompanying copious and infectious secretion; and, secondly, of destroying or eradicating the granular infiltration of the conjunctiva and subconjunctival tissues.

Apart from surgical interference, the treatment resolves itself into the daily application of caustics, the chief of which are the nitrate of silver in 2 per cent. solution and the sulphate of copper in crystal. *The nitrate of silver* is less irritating than the blue-stone, and is indicated in all recent cases attended with inflammation and copious purulent or semi-purulent secretion—indeed, in any case, whether old or recent, where purulent discharge is present, it is the better agent to employ. The lids must be well everted and the culs-de-sac exposed, their surface being dried with lint before the application, and the excess being washed away after an interval of one or two minutes by water or 1 per cent. solution of common salt. This prevents the brown staining of the sclerotic which is sometimes produced.

The sulphate of copper crystal is indicated in all cases where inflammatory signs are slight and there is much hypertrophy of the diseased parts. Its action is much more irritating than that of the silver, but it is more efficient in reducing the hypertrophy. It is not tolerated where there is much inflammation.

It will thus be seen that nitrate of silver is indicated until the secretion is reduced and the inflammation diminished, after which it can be advantageously replaced by the blue-stone. One application daily is sufficient for all but severe cases, when it is better to apply it twice. It should also be applied energetically—*i.e.* with some pressure and rubbing—in severe cases, and lightly in slight ones. The process is a very long and tedious one, extending possibly over months or even years. It must be continued regularly until all traces of the affection have

disappeared, and must be renewed immediately if the affection crops up again, as it is always liable to do. Should the cornea be ulcerated, care must be taken to keep these caustics as much as possible away from the ulcer, and to wash the excess well away from the palpebral sac after each application. These reagents may be supplemented by cold compresses of boric acid 2 per cent., or sublimate solution 1 in 5,000.

Owing to the tedious nature of the treatment, it is well to teach a friend of the patient to evert the lids and apply the blue-stone.

Reference has been made elsewhere to the treatment of pannus by producing jequirity ophthalmia.

The classical treatment just described, however, is wearisome alike to the patient and to the medical attendant. The patient is usually poor and unable to attend regularly for treatment; he consequently is often obliged to suffer for months or years, and finally to find himself the subject of shrunken conjunctiva, entropion, pannus, or even loss of sight. This being the case, more active measures have been tried with a view to a more rapid and radical cure: the galvano-cautery, electrolysis, excision of the culs-de-sac, scarification, scraping, expression, and other means have been tried with considerable success. *The galvano-cautery* applied to the granulations once a week, and combined with the caustic treatment above mentioned, I have found a very beneficial adjunct.

Darier's method.—Better than this, however, is the surgical procedure recently introduced by Dr. Darier, consisting of free scarification of all the affected surfaces, followed by scraping with a sharp spoon, brushing away of the gelatinous infiltration with a small hard toothbrush steeped in 1 per cent. solution of perchloride of mercury, and final washing with a solution 1 in 1,000 of the same.

This is a severe method of procedure. It requires the administration of an anæsthetic, and produces considerable reaction; but it is followed by marked improvement within the first few weeks, and the disease is usually almost exterminated in from one to three operations.

It is applicable to almost all cases of trachoma—exception being perhaps made in violently acute cases, where there is excessive redness and tumefaction of the whole conjunctival

surface, œdema of lids, and copious discharge. Here it is well to modify the operation until the acute symptoms have become reduced. This will be effected by scarifying the conjunctiva and applying solution of nitrate of silver (2 per cent.) immediately after the operation, and continuing to apply it once daily. When the extreme inflammatory symptoms have subsided, recourse may be had to the more radical cure above referred to.

Before commencing the operation, a careful examination of the entire conjunctival surface must be made, so that the exact distribution of the affected surface can be made out. If this precaution be not taken, it will be less easy to do so when the operation has commenced, owing to the hæmorrhage, which is often copious. It is most important that the whole affected area should be attacked, so that every possible 'trachomacoccus' shall be either removed or destroyed.

In order to thoroughly evert the upper lid and expose the upper cul-de-sac, a pair of thin-bladed dressing-forceps may be used. These are inserted at the outer canthus so as to grasp the lid parallel to its ciliary border. Mr. Sattler has introduced some spikes to this, so as to form a male and female blade, which renders the lid more secure. Should there be difficulty in everting the lid, it is better to divide the outer canthus with scissors. Very little harm is done by this incision: it usually comes right of itself, or can be afterwards rectified by a small operation. Should the caruncle show signs of infiltration, it may be excised with scissors. Should the cornea be affected with fleshy pannus, it may be gently scraped and brushed from the centre towards the periphery.

It is well to commence the scarification, scraping, and brushing upon the lower lid and cul-de-sac so as to avoid the hæmorrhage which would proceed from the upper parts. The lid must be seized with the forceps about 2 mm. from its margin, and well everted by one or, if necessary, two turns. The scarifications are then cautiously made so as to divide and open up the granulations—a sharp scalpel or a cataract needle will suffice for this. The depth of the incisions must be proportionate to that of the infiltration. The scarification is followed by gelatinous exudation, which must be wiped away with a piece of clean lint.

Next, a sharp spoon is used to scrape the incised surface and so get away or loosen the diseased tissue. After this, a small toothbrush with short stiff bristles is steeped in 1 per cent. solution of sublimate and used pretty vigorously over the surface which has been incised and scraped. The forceps are then removed, and the conjunctival surface which they covered is treated in a similar way. Next, the upper lid and upper cul-de-sac are attacked in a similar way, it being remembered that the upper cul-de-sac is the principal habitat of the disease. The incisions here require to be rather deeper than in the lower parts. After these parts have been duly scarified, scraped, and brushed, the whole conjunctival surface is carefully washed with sublimate solution 1 in 1,000. A few drops of atropine and cocaine solution are instilled into the palpebral sac, and the eyelids are closed and kept cool by cold or iced compress of perchloride solution 1 in 5,000.

The whole conjunctival surface must be examined once daily after the operation, and its surface cleansed by cotton-wool steeped in warm perchloride solution 1 in 1,000.

This operation is somewhat heroic, and would appear calculated to destroy the whole conjunctival surface. It is, however, less destructive of that membrane than the disease; the long strips of conjunctiva appear to grow rapidly, and the surface soon appears to be intact again. Of course, great care must be taken to separate the opposed surfaces each day after operation, or symblepharon is pretty certain to ensue.

4. **Membranous conjunctivitis** is comparatively rare in this country; nevertheless, a good number of cases have been recorded; and in Germany, where the graver forms of the affection appear to be of more frequent occurrence than in Great Britain and France, the subject has received considerable attention.

A. von Graefe endeavoured to arrange these cases into two classes—viz. croupous and diphtheritic; and, for convenience of description, this method is adopted here, although intermediate cases occasionally present themselves.

(*a*) *Croupous or pseudo-membranous* conjunctivitis is characterised by the appearance of a whitish-grey membrane occupying the conjunctiva of one or both the eyelids, and sometimes that of the globe or culs-de-sac also. This adheres somewhat tightly to

the subjacent tissue, but it can be removed with forceps. The surface beneath is found to be very red and perhaps bleeding here and there. The exact nature of this affection is obscure, and whilst some cases are attended with considerable inflammation, especially at the onset of the disease, others appear to be quite chronic and persistent. The treatment consists in removing the fibrinous exudation and stimulating the subjacent surface with lapis divinus or 2 per cent. solution of nitrate of silver daily. Should inflammatory symptoms be very troublesome, they may be treated as in catarrhal ophthalmia.

(*b*) *Diphtheritic conjunctivitis* is similar in nature to diphtheria of the throat or other membranes, and, like them, is accompanied by fever and great prostration. It is peculiarly dangerous to sight, owing to the rapid destruction of the cornea which it frequently produces. It most commonly occurs in children under twelve years of age.

Symptoms.—In severe cases, the first signs are those of catarrh; the lids are red, swollen, hot, and painful. After twenty-four hours, however, the swelling becomes considerably greater: the lids are so stiff and brawny that they can hardly be separated so as to expose the cornea. The conjunctiva also is much thickened, deeply congested, and shows isolated areas of a pale greyish-yellow colour in which ecchymotic patches are visible. These patches are diagnostic of the disease, and indicate that exudation is taking place into the deeper parts of the membrane, leaving it pale and bloodless. There is also a thin milky discharge which is extremely infectious. This condition—*the stage of infiltration*—continues for five to ten days, by which time the whole surface is often covered by and infiltrated with a greyish membrane, which cannot be peeled off with forceps, but tears away in shreds.

This is followed by *the stage of suppuration*, in which the brawny swelling of the lids disappears, and they are softer and more elastic. The discharge becomes purulent, the exudation is partly thrown off, leaving the conjunctiva in a sloughy and granular condition. The cornea, also, is usually involved in the process; it has probably lost its transparency, and may have become partly or totally necrosed. The necrotic tissue is then gradually cast off; the discharge diminishes, and *the period of*

cicatrisation sets in. In severe cases this is attended with perforation and destruction of the cornea, shrinking of the conjunctiva, and symblepharon.

In lighter cases all the above symptoms are modified in degree, although they pass through similar stages of infiltration, suppuration, and contraction.

This disease may be mistaken for purulent or severe catarrhal ophthalmia, especially at its commencement or during the suppurating stage. It differs from these, however, (1) in the great stiffness of the lids, and its long duration. (2) In the smooth yellowish non-vascular patches of the conjunctiva covered with small ecchymoses. In purulent ophthalmia there is regular redness and succulent swelling of the mucous membrane. (3) In the presence of fibrinous infiltration in the depths of the tissue, rendering it adherent, whilst any membrane existing in purulent cases can be easily removed. (4) In the absence of the Neisser gonococcus and the presence of the micrococcus peculiar to diphtheria in the discharges.

Treatment.—Prophylaxis is of the first importance. If only one eye is attacked, the other should be protected as in purulent ophthalmia. Children, who are most liable to be attacked, should be kept away from the possibility of infection. During the stage of infiltration the eye should be carefully cleansed with weak antiseptic lotions; where there is great swelling, with heat and pain, these may be applied in the form of iced compresses. Atropine should be instilled, with the hope of keeping the pupil dilated. Towards the end of this stage warm fomentations may be substituted for the iced compresses, so as to favour absorption of exudation and separation of sloughs.

When the stage of suppuration has set in, weak astringent lotions may be used.

The cornea must be carefully watched during the whole process, for upon its condition depends the future visual power of the eye. Should it be found to be gangrenous in its entirety, there is little to be hoped for; if only partly ulcerated, it must be treated according to the rules laid down in the chapter on Corneal Affections.

5. **Phlyctenular conjunctivitis** (also called pustular, scrofulous, and strumous conjunctivitis) is characterised by the presence of one or more small vesicles attacking the sclerotic portion

of the conjunctiva (see fig. 7, opposite p. 100). Each is at first small, conical, and well-defined; it seldom measures more than from 1 to 2 mm. across the base. Its contents are at first clear and transparent, but soon become yellowish, indicating the formation of pus. Sometimes it becomes solid in texture, forming a somewhat hard prominence. The surrounding conjunctiva is swollen and injected, and there is frequently a triangular leash of enlarged blood-vessels, having its apex at the phlyctenula and its base towards either the inner or the outer canthus. The number of these phlyctenulæ varies from one to five or six. One or two will appear by preference at the sclero-corneal junction, although they may be entirely corneal, or entirely in the sclerotic portion of the conjunctiva, or they may occupy any of these positions simultaneously; when, however, more than two occur, they generally appear in successive crops. So long as the corneal portion of the conjunctiva is not simultaneously affected there is little or no inconvenience beyond a pricking sensation, increased secretion of mucus, and more frequent blinking than normal. As soon, however, as the cornea is attacked (phlyctenular keratitis), even though it be near the periphery, there is increased lachrymation, and photophobia may be so great as to cause blepharospasm. In some cases these pustules are accompanied by a more extended inflammation of the conjunctiva, presenting the combined symptoms of mucopurulent and phlyctenular conjunctivitis.

This affection is common in children up to the age of ten or twelve years, but may occur at any period of life. It is frequently accompanied by impetigo of the face and head. The subjects are generally anæmic, badly nourished, and live in crowded and ill-ventilated dwellings.

Prognosis and treatment.—So long as the corneal conjunctiva is unaffected, the phlyctenules break down after a few days, leaving a superficial ulcer, which rapidly heals, and the conjunctival redness disappears. The disease, however, shows a great tendency to recurrence.

The process of healing is assisted by the use of mild astringents, such as the yellow oxide of mercury ointment (F. 31), the solution of boracic acid (F. 10), and other simple astringents.

Constitutional treatment is also important. A wholesome diet and good hygienic conditions should be prescribed; also plentiful exercise in the open air, and the internal administration of tonic medicines—Parrish's food, cod-liver oil, decoction or tincture of cinchona, &c.; also sulphide of calcium in $\frac{1}{10}$ gr. doses every few hours.

Spring catarrh (Saemisch) is an affection of the conjunctiva very rare in Great Britain, but sometimes seen in young male subjects. It is characterised by the presence of large flattened papillæ or granular elevations over the tarsi, generally of the upper lid; these are somewhat flattened on the surface, and they are not of the semi-transparent appearance of boiled sago-grains, but more like the reddened conjunctiva in which they are seated. It is very chronic in its nature, extending over several years and liable to recur, especially in the spring or early summer. It is not very painful, but is liable to be mistaken for trachoma.

The *symptoms* are slight intolerance of light, lachrymation, slight mucous or muco-purulent discharge. Occasionally the ocular conjunctiva becomes reddened, and at the limbus near the outer and inner edges of the cornea there appears a reddish-brown, vascular, gelatinous-looking growth. The cornea is seldom affected.

The *treatment* consists in allaying the irritation by cocaine and using slight astringents, as in chronic catarrhal conjunctivitis. I have found the galvano-cautery, freely used every one or two weeks, very efficient in reducing the large granular-looking elevations.

Its cause is unknown; but it certainly is not a catarrh.

Pterygium is a thickened condition of a part of the ocular conjunctiva. It usually commences opposite to the aperture formed by the opened eyelids, and is more common on the nasal than on the temporal side of the cornea, although it may occupy both these positions in the same eye, or even in both eyes at the same time. Each patch appears in the form of a triangle, of which the apex is directed towards, or encroaches upon, the cornea, the sides being free and formed by a double fold of the mucous membrane, under which a probe can be easily passed. Its colour is generally so similar to that of the conjunctiva that it usually passes unnoticed until it attacks the cornea

(see fig. 2, opposite p. 100); sometimes, however, it becomes vascular in structure, and then has a bright red colour. It varies greatly in thickness and in the rapidity of its growth. In some cases it continues for many years without apparent increase; in others, especially those of the vascular kind, the increase may be rapid. In the majority of cases it causes but little or no inconvenience; but when the thickening is great, the conjunctiva is liable to inflammatory attacks. So long as the growth does not extend to the front of the pupillary aperture, the vision is unaffected; but after it has reached this region, the vision decreases in proportion to the extent of the pterygium. Pterygium is thought to be caused by persistent exposure of the conjunctiva to irritating substances, and to commence as a small abrasion or ulcer opposite the sclero-corneal junction. It is most common amongst persons of middle age and loose conjunctivæ, in those who have travelled or spent some years in hot dusty countries, and in stonemasons and others who are exposed to irritating substances. It may form the starting-point of an epithelioma.

Treatment.—When the cornea is only slightly or not at all involved, and when the increase is evidently slow—that is, where increase is imperceptible during six or twelve months' observation—no treatment is called for.

Where increase is evident, and the pterygium has commenced its march upon the cornea, its removal by operation should be at once resorted to. This can be effected by (1) transplantation, (2) excision, or (3) ligation.

1. *Transplantation* (Desmarre's operation).—The lids being separated by a speculum, the pterygium is seized with forceps and dissected completely away from the cornea and the conjunctiva as far as its base. The lower flap of the incision formed in the ocular conjunctiva by the removal of the pterygium is now enlarged by an incision of several millimetres in length, made parallel to the lower margin of the cornea. The conjunctiva is then dissected away from the globe to an extent sufficient to receive the pterygium beneath it. The pterygium is then twisted under this flap of conjunctiva and fastened in its new position by one or two fine silk sutures. Finally, the cut

edges of the conjunctiva are brought into apposition by similar sutures.

The dissection can be made with curved scissors or a Beer's cataract-knife. An excellent little knife is used for this purpose by Mr. Anderson Critchett. It is rounded at its extremity, and the cutting edge is continued a short way up the back of the blade. It is made by Weiss. This method gives very satisfactory results; the transplanted conjunctiva soon becomes shrunken and imperceptible.

2. *Excision* is performed in a manner similar to the first stage of transplantation, the mass being cut away at its base by two incisions meeting at the commissure. The edges of the wound are brought together by fine silk sutures. Before inserting the ligatures the ocular conjunctiva should be dissected away from the globe above and below so as to loosen it, and thus enable the upper and lower edges of the wounded surface to be brought into apposition. It is well to unite these close up to the edge of the cornea, otherwise the pterygium is apt to recur.

3. *Ligation* is performed by transfixing the base of the pterygium by several silk ligatures and tying them tightly in such a manner as to involve the whole of the base of the growth, which soon sloughs, and can be removed with forceps.

Pinguecula is a small whitish or yellowish-white tumour of from 1 mm. to 4 mm. diameter, situated in the ocular conjunctiva close to the cornea, and opposite the palpebral fissure. It more commonly occurs on the temporal than on the nasal side of the cornea, but it frequently comes on both sides and in both eyes. It involves the whole thickness of the conjunctiva, with which it moves when the latter is displaced. It is more common after middle age than before that period, also in persons who are exposed by their occupation to irritating vapours and substances. Microscopically, pinguecula consists chiefly of condensed cellular tissue; the epithelial layer of the conjunctiva is thickened, and the blood-vessels are obliterated. It causes no trouble or inconvenience; after attaining a certain magnitude it remains stationary. As a rule, no treatment is required, but no harm would be done by its removal.

Amyloid degeneration of the conjunctiva.—This is a rare affection, in which there is a soft gelatinous-looking hypertrophy

of the conjunctiva, unattended by inflammation or pain. It appears first to attack the sclerotic portion of the conjunctiva, and thence to spread to that of the palpebræ and the cornea. According to Leber, amyloid degeneration is a purely local malady; it may come on as a primary affection of the conjunctiva, or it may be consecutive to chronic granular conjunctivitis. The process consists in the development of amyloid corpuscles or trabeculæ, which are situated in a clear liquid matrix, and are enclosed in a special membrane, containing numerous nuclei. The corpuscles and trabeculæ give a decided amyloid reaction when treated with iodine and sulphuric acid.

Xerosis is a very uncommon form of disease, which is characterised by a peculiar dryness of the conjunctiva, giving it a shrivelled, skin-like character, in consequence of atrophy of its tissue, and obliteration of its secretory elements. The cornea also participates in the change; its epithelium, as shown by Treacher Collins,[1] is considerably thickened, and sends downwards into the altered substantia propria finger-like processes resembling the inroads of commencing epithelioma. The surface cells are flattened, corneous, and without nuclei. The subjacent substantia propria is degenerated into vascularised fibrous tissue; this, without doubt, precedes the epithelial change.

It may arise from a variety of causes—either from shrinking of the conjunctiva, from trachoma, diphtheritic conjunctivitis, or pemphigus conjunctiva, or from exposure of the eye owing to imperfect protection, as in ectropion; or it may be the result or accompaniment of a general disease. It sometimes accompanies a special form of night-blindness in which, with the gradual loss of vision, there are dry patches developed on the corneal surface. These are somewhat triangular in shape, and occur chiefly in adults.

A more serious symptom of general disease is kerato-malacia. Its treatment is very unsatisfactory. The application of glycerine and bandaging is advised as a palliative. M. Ollier, of Lyons, has found benefit from keeping the eyelids closed for many months. In order to effect this, he pares the edges of the lids and brings them together by sutures, so as to produce ankyloblepharon.

[1] Vide *Trans. Ophth. Soc.* vol. x. p 62

Sarcoma of the conjunctiva is a rare affection. When it does occur it is usually pigmented, and sometimes almost black; its favourite situation is on the ocular conjunctiva near the cornea, whence it spreads to the lower cul-de-sac and lower lid. Free excision of the affected tissues is the only hope for the cure of this malignant growth, which is liable to recur after all efforts have been made to remove it.

Pemphigus conjunctivæ is a rare affection. It is usually associated with pemphigus of the pharynx, palate, or skin. It is attended with general redness and thickening of the whole conjunctival surface, a gritty sensation as of sand in the eyes, increased lachrymation and photophobia. At first, therefore, it simulates chronic catarrh, but it refuses to yield to ordinary treatment. By careful examination, a small clear vesicle, a greyish discoloured patch, or a slight ulcer may sometimes be found either on the scleral conjunctiva or in the lower cul-de-sac—or even on the cornea. The throat, mouth, and skin should be carefully examined for bullæ, as the presence of these would considerably elucidate the diagnosis. The conjunctiva also should be carefully examined day after day, as during the progress of the disease these vesicles present themselves and immediately break down, forming a greyish patch, which is followed by shrinking of the conjunctival tissue. This process may extend over months or even years, but is attended during the whole period by gradual cicatrisation of the whole conjunctiva, which finally becomes whitish, cloudy, dry, smooth, and tense. First the upper and lower culs-de-sac disappear, then there are cicatricial bands extending between the lids and the globe, until these become quite adherent to each other. The cornea at the same time becomes cloudy and dry, and the vision is greatly deteriorated, or entirely lost. The prognosis is very unfavourable, especially as the disease usually attacks both eyes, either at the same time or in succession.

Many cases of shrinking of the conjunctiva have occurred in which no trace of bullæ of the conjunctiva has been observed; so much so, that A. von Graefe described them as *essential shrinking*. In the light, however, that has been thrown upon the subject by Steffan, Baümler, W. Lang, and others, it is possible

that these may have been overlooked, and that most, if not all, cases of this class are due to pemphigus.

Treatment is unavailing to check the progress of the disease. Moist protection with vaseline or glycerine, especially during the night, seems to comfort the patient. Arsenic has been recommended internally, but nothing is satisfactory.

Lupus conjunctivæ occasionally occurs. It is generally an extension of the disease from the face across the edge of the eyelids.

Injuries of the Conjunctiva.

(*a*) *Foreign bodies.*—Small foreign bodies, as dust on a windy day, bits of cinder on the railway, or particles of steel, often enter the palpebral sac. As a rule, they cause considerable irritation, lachrymation, and photophobia; this is much intensified if the particle be situated on the inner surface of the upper lid and rub against the cornea. This is a very common situation for foreign bodies. They are easily seen and removed by everting the upper lid.

Sometimes sharp particles become fixed in the cornea or in the ocular conjunctiva, and occasionally they find their way into the upper cul-de-sac.

In searching the upper cul-de-sac the patient should look well downwards, and whilst the everted upper lid is pulled upwards the globe should be pressed upon by the non-everted lower lid. This causes the upper fornix to bulge forwards.

(*b*) *Burns and chemical injuries* are of frequent occurrence. Hot water, quicklime, cigar-ashes, and molten metal are frequent causes of this trouble. The action of these agents is very similar to that of strong caustic: the mucous membrane is partly or entirely destroyed at the part affected, and is likely to be followed by cicatrisation. This fact has to be borne in mind during the treatment of the case, and the prognosis will be much influenced (1) by the extent to which the cornea has been involved in the accident, and (2) by the extent of the conjunctiva that has been doomed to destruction. If both palpebral and ocular conjunctivæ are injured, there is great danger of symblepharon.

Treatment.—First, all traces of the offending substance

must be removed from the palpebral sac, and the latter carefully washed. Strong chemicals should be neutralised by appropriate solutions. Secondly, cold compresses should be applied, and atropine and cocaine drops instilled. At each daily dressing the eyelids should be well separated from the globe in order to prevent their growing together, and a lubricating emollient, as olive or castor oil, dropped into the palpebral sac. Should the injury have extended as far as the fornix, it will be found impossible to prevent union of this kind. See Symblepharon.

CHAPTER IV.

DISEASES OF THE CORNEA.

ANATOMY AND PHYSIOLOGY—INFLAMMATION—INTERSTITIAL KERATITIS—PUNCTATE KERATITIS—VASCULAR KERATITIS—PHLYCTENULAR KERATITIS—HERPES CORNEÆ—SUPPURATIVE KERATITIS—ULCERATIVE KERATITIS—METALLIC AND CHALKY DEPOSITS—LEUCOMA—STAPHYLOMA—CONICAL CORNEA—WOUNDS—TUMOURS.

Anatomy and Physiology.—The cornea is nearly circular in shape, and is quite transparent; its arc extends to about one-sixth of the circumference of the globe. It has a smaller radius of curvature than that of the sclerotic, and so projects forwards beyond the general surface of curvature of that membrane.

In the cornea we find from before backwards the anterior epithelium, Bowman's membrane, the substantia propria, the posterior elastic lamina, or Descemet's membrane, and the posterior epithelium.

The anterior epithelium is of the stratified variety (fig. 30), arranged in several layers, the deepest of which is composed of columnar cells, each with an oval nucleus; then follow two or three layers of polyhedral cells, each with a spherical nucleus; lastly, there are two or three layers of flattened cells, each with a discoid nucleus. This epithelium is continuous with that of the conjunctiva, from which it differs in being somewhat thicker.

Bowman's membrane is the transparent homogeneous-looking anterior part of the substantia propria. It is considered by some high authorities to be a distinct and almost structureless membrane, but recent researches show that it only differs from the rest of the lamellæ in containing fewer lacunæ and corneal corpuscles.

The substantia propria is continuous with the sclerotic; it consists of numerous lamellæ of modified connective tissue. They are united by a semi-fluid, albuminous, interstitial cement substance and by a few interlamellar connecting fibres. This cement substance is arranged in distinct layers between the lamellæ, and in each of these layers are found lacunæ, and anastomosing canaliculi, constituting the lymph canalicular system of Recklinghausen. These anastomose freely with the lymphatics of the conjunctiva at the circumference of the cornea. Each lacuna contains a corneal corpuscle, from which branches extend into the canaliculi, thus forming a network of corneal

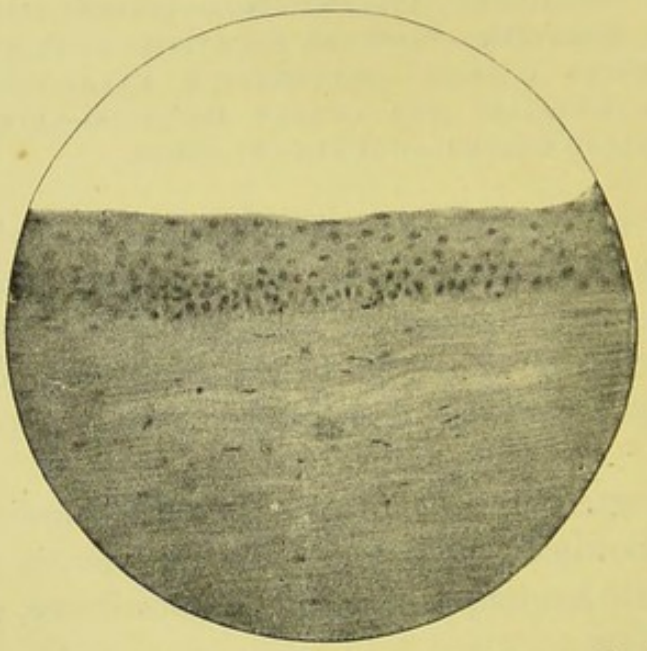


FIG. 30.—Normal Cornea, anterior Epithelium, and subjacent Substantia Propria. (Photomicrograph × 300.)

corpuscles. The lacunæ, however, are not completely filled by these branched corneal corpuscles; there is sufficient space left for the circulation of plasma, for the passage of migratory cells, and in some parts for the passage of nerve-fibrils (Klein, Recklinghausen, Stricker, Rollett). Each corneal corpuscle contains an oval nucleus, and exhibits contractile movements under the influence of electrical, thermal, and mechanical influences. In the normal cornea only a few migratory cells can be observed in these lacunæ, but in inflammatory conditions they can be seen squeezing themselves through the finest canaliculi (Klein).

The posterior elastic lamina, or Descemet's membrane, is

strongly resistant, and is composed of bundles of very fine elastic tissue. At the circumference of the cornea it becomes split up into a leash of fibres to form the ligamentum pectinatum: these pass to the iris and ciliary body; they also give attachment to some fibres of the ciliary muscle. Its posterior surface is lined by a single layer of flattened nucleated cells. These cells are continued along the fibres of the ligamentum pectinatum, and over the anterior surface of the iris.

The nerves of the cornea are derived from the ciliary nerves; they enter the fore part of the sclerotic, and thence pass to the substantia propria of the cornea. They retain their dark outline for about 1 mm., but then become transparent, and form a plexus throughout the laminated structure. From this primary plexus, other nerves proceed to form a finer plexus just beneath the epithelial layer, and this gives off branches between the epithelial cells, to form a still more superficial network.

All round the periphery of the cornea is a *fringe of capillaries*; these are continuous with the vessels of the limbus conjunctivæ, and extend for about 1·5 mm. into the corneal tissue.

Oblique focal illumination is a useful method of examining the cornea, the anterior chamber, the iris, the crystalline lens, and even the anterior part of the vitreous. It should be adopted as a routine practice in all cases where the presence of a foreign body or of disease in these parts is suspected. The patient should be seated in a dark room, with the ophthalmoscope lamp placed about 30 cm. to 40 cm. to the temporal side and slightly in front of the plane of the patient's face. Then by using a convex lens of 14 D or 16 D, and slightly changing the position of the lamp and lens, the light can be easily brought to a focus upon either of these structures. The part thus illuminated can at the same time be magnified by using a second lens held in the other hand (see fig. 31). This lens should be held at its own focal distance from the part to be viewed: the rays are then parallel as they reach the observer's eye, E′.

Inflammation of the cornea (keratitis, corneitis) occurs in various forms and degrees of severity. It is nearly always accompanied by more or less injection of the vessels of the circumcorneal zone. There is always some loss of transparency

in the corneal tissue, although this may in some cases be so slight that it can only be seen by focal illumination. The vision is impaired in proportion to the corneal opacity. The

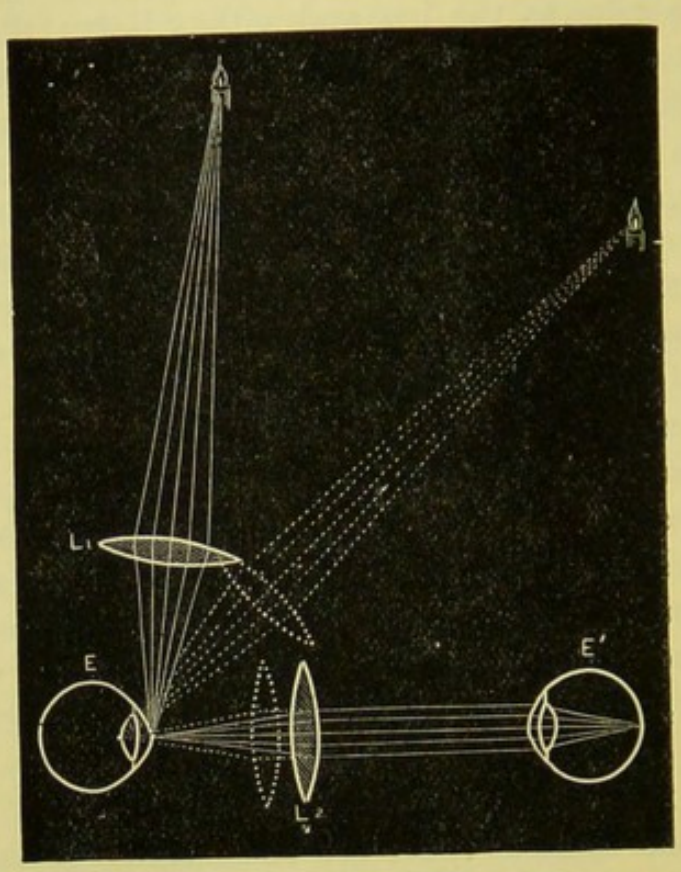


FIG. 31.—Oblique Focal Illumination.

following classification of inflammations of the cornea is convenient:

1. Interstitial or diffuse keratitis.
2. Punctate keratitis.
3. Vascular keratitis or pannus.
4. Phlyctenular keratitis.
5. Herpes corneæ.
6. Suppurative keratitis.
7. Ulcerative keratitis { *a*. Superficial ulcers. *b*. Deep ulcers. *c*. Serpiginous ulcers.

1. **Interstitial keratitis** (syphilitic, strumous, parenchymatous).

Symptoms.—In these forms of keratitis, the whole cornea undergoes a chronic inflammatory change, and evinces no

tendency either to the formation of pus or to ulceration. First, there is slight congestion of the vessels in the ciliary region around the margin of the cornea, then a diffused greyish opacity at the centre; this may be so slight that it is only recognised by oblique focal illumination; soon, however, it becomes decidedly cloudy, some of the opacity being near the surfaces, and other patches deeper. This cloudiness, or ground-glass appearance, gradually extends over the cornea, until the pupil and iris are more or less hidden from view. In the most severe cases the opacity assumes a yellowish tint, and no trace of the iris can then be seen, even with the oblique illumination. The degree of pain, photophobia, and congestion of the conjunctiva is variable. In some cases these symptoms are very slight from the beginning to the end of the case; in others the eyes are extremely hypersensitive to light, very painful, and the ocular conjunctiva much congested.

In many cases, very minute blood-vessels are formed in the layers of the cornea. These are derived from branches of the ciliary vessels; they are extremely fine, and their separate branches can only be distinguished by means of a magnifying lens, when they appear in the form of a fine network of branches which are given off from a larger trunk at the periphery of the cornea. These vascular areas are not of a bright red colour, unless they are very near the surface; when deep down in the corneal tissue their colour is modified by the opacity, and they appear to be of a dull reddish colour—the 'salmon-patch' of Hutchinson. They may occur in any position; and often attack the upper or lower margin of the cornea. Fig. 4, opposite p. 100, represents a severe case of this disease. The whole cornea is opaque, and a salmon-patch is seen over its upper third.

It is sometimes difficult to diagnose between superficial forms of keratitis and those which attack chiefly the substantia propria. In *superficial keratitis* the corneal surface is usually rough and uneven. When vessels are present, they may be traced directly from the cornea across the limbus on to the conjunctiva; they are clearly defined, having a bright red colour, and they branch off in an arching manner like the branches of a tree. In *interstitial keratitis* the surface of the

cornea may be lustreless, but it is not rough or uneven. When vessels are present, they cannot be traced from the ocular conjunctiva across the limbus, but they disappear beneath the latter in order to reach the sclera. They are not clearly defined, but require a magnifying lens to render them distinct; they are of a dull 'salmon'-red colour, and their branches are given off in a nearly parallel (birch-like) way.

Complications are not unfrequent in the tissues of the neighbouring parts. The most common of these are iritis and cyclitis. Diffuse keratitis usually attacks both eyes, but as a rule one cornea is first invaded and rendered fairly opaque before the attack in the second eye commences. The interval between the attacks in the two eyes varies from two or three weeks to as many months. It generally occurs between the ages of six and fifteen; although it is sometimes seen as early as three, and has been known as late as thirty-five years.

The duration of this affection under proper treatment is on an average from about six months to a year; but severe cases are sometimes several years before they become stationary.

Vision is nearly always somewhat impaired after this disease. The cornea may look very transparent, and only the faintest haze may be detectable by focal illumination; but this will almost invariably be found to interfere with distinct vision.

Causes.—The majority of cases of diffuse keratitis undoubtedly result from inherited syphilis, and in a few it has been traced to acquired syphilis. Many cases, however, come under notice in which no specific history can be traced. When due to inherited syphilis, other symptoms of this affection can generally be discovered. The patient presents a *very peculiar physiognomy*, of which a coarse flabby skin, pits and scars on the face and forehead, the definite outline between the latter and the scalp being destroyed by irregular short downy hairs, cicatrices of old fissures at the angles of the mouth, a sunken bridge to the nose, deafness, and a set of permanent teeth peculiar for their smallness, bad colour, and the *vertically notched edges of the upper central incisors*, are the most striking characters.[1]

Other symptoms of inherited specific disease can often be

[1] *Syphilitic Diseases of the Eye and Ear*, by Jonathan Hutchinson, p. 30.

detected in the brothers and sisters of the patient, and the history of acquired syphilis can often be elicited from one of the parents, either directly from their own statements, or indirectly by interrogation. Thus it will frequently be found that the mother of the patient suffered from numerous miscarriages, or that several children prior to the patient were either prematurely born, still-born, or died in early infancy, often with specific symptoms. With regard to this method of ascertaining the cause of diffuse keratitis otherwise than in the eyes of the patient, Mr. Nettleship says: 'I have found other personal evidence of inherited syphilis in 54 per cent. of my cases of inter-

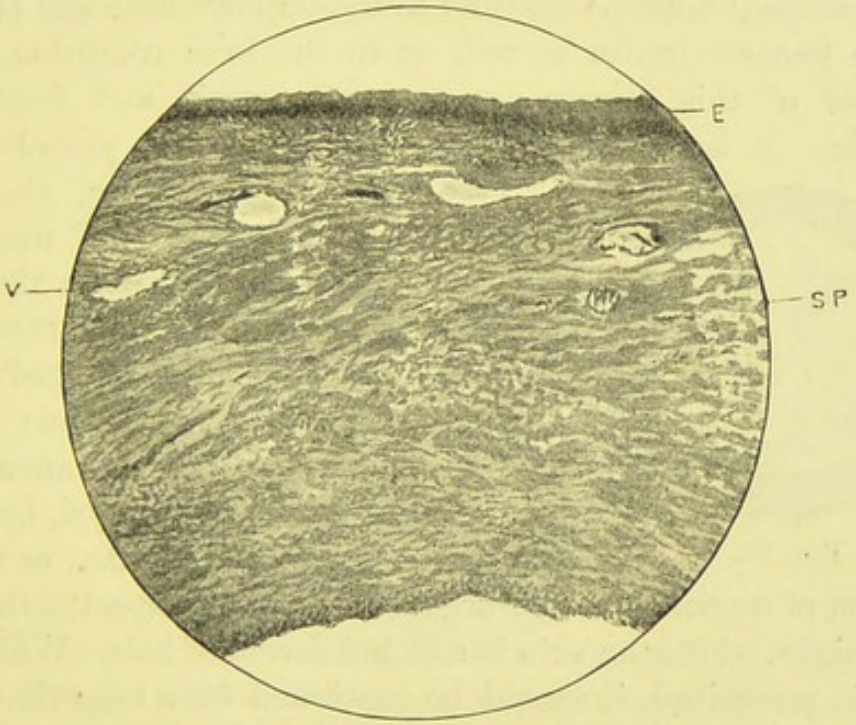


FIG. 32.—Interstitial Keratitis. (Photomicrograph × 75.)
E, epithelium; SP, substantia propria; V, blood-vessels.

stitial keratitis, and evidence from the family history of 14 per cent. more; total 68 per cent.; and in most of the remaining 32 per cent. there have been strong reasons to suspect syphilis.'[1]

Pathological anatomy.—The anatomical lesion in this affection is a chronic inflammatory exudation into the substantia propria of the cornea. It commences at the sclero-corneal junction. The leucocytes gradually invade the whole cornea until it has the characteristic ground-glass appearance. The deeper lamellæ are more involved than the superficial; the surface

[1] *Diseases of the Eye*, by E. Nettleship (1882), p. 104.

epithelium remains intact throughout (fig. 32). Exudations on Descemet's membrane, in the form of keratitis punctata, occur in the most severe cases; a few giant-cells are seen in the interlamellar exudation. Many vessels grow from the periphery and are engorged with blood; they form the salmon-patch of Hutchinson, and their atrophied remains, after the subsidence of the trouble, are recognisable throughout life (fig. 33). The cornea is about twice its natural thickness, and of less resistable texture. The destroyed lamellæ are replaced by fibrous tissue which produces the nebulous condition of the cornea so constantly seen after the inflammatory symptoms have abated.

Treatment must be directed to the improvement and support of the general health as well as to the local condition. The subjects of this disease are generally weak, and frequently anæmic. It is important that they should be placed under the best hygienic conditions, that they should have abundance of nutritious food, and plenty of exercise in the open air. Strong alcoholic drinks should be scrupulously avoided. A prolonged course of mercury should be prescribed; any of the mercurial preparations will answer the purpose, such as pil. hydrargyri, hydrarg. cum cretâ, the perchloride, &c., or the inunction of unguentum hydrargyri in the inner aspect of the arms and thighs, where the skin is soft and devoid of hair. Whichever form is prescribed, it should be continued for a long time; but its action must be carefully watched lest salivation be produced. The state of the gums and inside of the lips should be examined at each visit; and any sponginess being observed, the medicine should be stopped until these symptoms have disappeared. In addition to mercury, the internal administration of cod-liver oil, of the syrup of phosphates of iron, quinine, and strychnine, of the syrup of the iodide of iron, or of the perchloride of iron with quassia, is a very valuable adjunct. The eyes should be shaded from bright light and exposure to cold by means of tinted glasses; if there is photophobia, they had better be closed, and covered by small pads of cotton-wool and a bandage. A ½ per cent. solution of atropine should be systematically

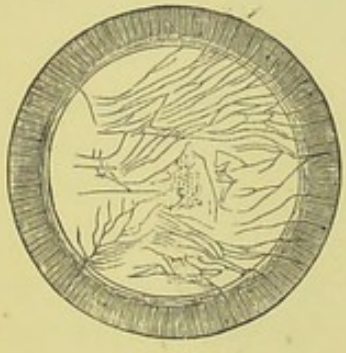


FIG. 33.

dropped into the palpebral aperture once or twice daily throughout the active, inflammatory stage: this not only acts as a sedative, but, by causing dilatation of the pupil, prevents adhesions (synechiæ) if iritis is present; if photophobia be very acute, cocaine is a valuable adjunct. When inflammation has subsided, and there is no redness in the circumcorneal zone, nor any photophobia remaining, the use of the yellow oxide of mercury ointment (F. 31) is advisable, as it promotes absorption of the opacity; it should be put into the palpebral aperture night and morning.

2. **Punctate keratitis** is not a disease *per se*, but an evidence

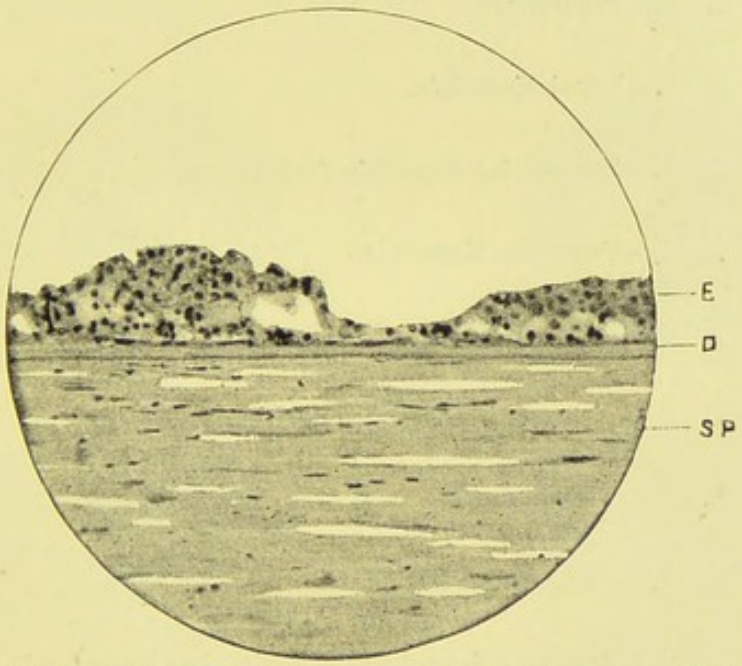


FIG. 34.—Punctate Keratitis. (Photomicrograph × 300.)
E, exudations; D, Descemet's membrane; SP, substantia propria.

of serous irido-cyclitis; it is characterised by the existence of dots of opacity on the posterior surface of Descemet's membrane (see fig. 5, opposite p. 100). The term was formerly employed by some surgeons to indicate any dotted appearance in this or other parts of the cornea. The dots are variable in size and arrangement, sometimes being visible to the naked eye, at others requiring oblique focal illumination and the use of a magnifying lens. *Microscopically* they are seen as accumulations of nucleated cells of similar nature to those of the epithelioid layer which is also thickened in other parts (see fig. 34). It occurs in the sympathising eye in sympathetic ophthalmitis, where the

DESCRIPTION OF PLATE.

FIG 1.—Pannus (partial).

„ 2.—Pterygium.

„ 3.—Local Keratitis.

„ 4.—Interstitial Keratitis (Salmon-patch above).

„ 5.—Punctate Keratitis.

„ 6.—Ulcer of Cornea (healing).

„ 7.—Phlyctenular Conjunctivitis.

„ 8.—Plastic Iritis.

„ 9.—Gummatous Iritis.

„ 10.—Posterior Synechiæ (Atropine has been used).

„ 11.—Hypopyon.

„ 12.—Hyphæma

Plate I.



1.



2.



3.



4.



5.



6.



7.



8.



9.



10.



11.



12.

Danielsson & Co., Chromolith.

dots are usually distributed irregularly over the epithelioid layer. It often appears in the course of specific serous irido-cyclitis, where it usually assumes a triangular form; the apex of the triangle is in front of the pupil, and the base at the circumference of the cornea, usually below.

3. **Vascular keratitis** or **pannus** is a superficial vascularity and opacity of the cornea (fig. 1, opposite p. 100; also fig. 35). In it we find the deep portions of the epithelial layer of the cornea infiltrated with a number of nucleated cells, amongst which very fine blood-vessels make their appearance, and finally become so large as to be visible to the naked eye; these vessels

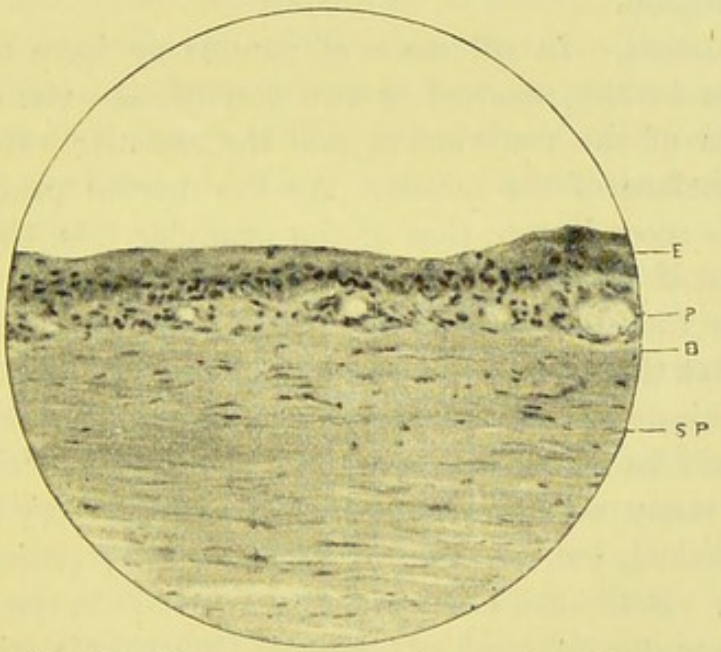


FIG. 35.—Pannus. (Photomicrograph × 300.)
E, epithelium; P, vascularised cellular tissue; B, Bowman's membrane; SP, substantia propria.

are continuous with those of the limbus conjunctivæ, and, when sufficiently far apart to be seen separately, present a tortuosity which distinguishes them from those met with in other forms of inflammation of the cornea. The superficial layers of the corneal tissue also become somewhat affected, being invaded by patches of opacity. The number of vessels varies with the severity of the case; sometimes they are only three or four in number, and the opacity so slight as to be hardly perceptible. In the severer forms they are so numerous as to constitute a thick fleshy-looking web, and the opacity of the sub-epithelial tissue is so great that the patient's vision is reduced to mere

perception of light. In such a case the cellular deposit invades and destroys the substantia propria, the deeper laminæ only being seen in their natural state upon microscopic examination. In this cellular new-growth lymphoid follicles similar to those present in the fornix conjunctivæ may be found.

Pannus is almost invariably caused by granular conjunctivitis, and commences usually in that part of the cornea which is rubbed against by the upper lid; it is always accompanied by more or less photophobia, lachrymation, pain in the eye, swelling of the edges of the lids, and impairment of vision. It is sometimes complicated by other lesions, as ulcer of cornea, iritis, and entropion.

Treatment.—In all cases of pannus we have to direct our attention to the removal of two conditions—viz. the granular condition of the conjunctiva and the vascular web and opacity of the surface of the cornea. As the morbid condition of the cornea is secondary to that of the granular lids, this should be first treated by the methods recommended under the head of Granular Conjunctivitis (p. 71); and it will almost invariably be found that the cure of the granular roughness of the lids and of any trichiasis or entropion that may be causing friction of the cornea will be followed by a gradual clearing-up of the cornea. It may be many weeks or months before satisfactory transparency is established, but the improvement will, nevertheless, be very marked. Reference has been already made to the treatment of pannus, under the head of Granular Ophthalmia (p. 71).

The operation of **peritomy** (syndectomy) is sometimes performed in cases of pannus. It consists in the removal of a zone of conjunctiva about 4 mm. in width from the immediate vicinity of the cornea. New fibrous tissue is formed, which subsequently contracts, and strangles the vessels.

When pannus has been allowed to become complete, so that a fleshy-looking vascular web has formed over the whole cornea, and *no transparent portion remains*, **inoculation** of pus is sometimes performed. The process consists in simply transferring some purulent matter from the eye of an infant during the first week of an attack of ophthalmia neonatorum into the palpebral aperture of the patient. An acute attack of purulent conjunctivitis is thus established, and is sometimes followed by clearing

up of the cornea. Not unfrequently, however, the process is followed by complete destruction of the eye. The contagious and destructive nature of this remedy renders it very objectionable. It should only be adopted as a last resource.

The artificial production of purulent conjunctivitis by means of jequirity, as a means of cure both for granular lids and for pannus, is a milder remedy for this extreme condition, but is still fraught with considerable danger of causing panophthalmitis. It should only be employed in chronic persistent cases where other remedies have failed, after patient trial, and in which there is considerable opacity of the cornea. It is particularly dangerous where ulceration of the corneal surface is present. An infusion of the seeds of jequirity[1] is used for this purpose. It is prepared as follows: Take 3 grammes of the pulverised seeds, and macerate for twenty-four hours in 500 grammes of cold water, and then add 500 grammes of boiling water. Allow the infusion to cool, then filter immediately.

This infusion is to be introduced to the palpebral sac three times in the day. If the resulting irritation is severe, this will be sufficient, otherwise the application must be continued on the second, and, if necessary, on the third day.

It is followed in a few hours by severe irritation of the ocular and palpebral conjunctiva. Acute inflammation follows the next day; the patient can no longer open his eyes; the lids are œdematous, and there is serous secretion, which is sufficiently copious to drop from the lids if the patient lowers his head.

This continues for several days, and is accompanied by pyrexia, sleeplessness, headache, and constipation. After the third day the period of suppuration sets in, and lasts about five days. The suppuration then gradually decreases, and the patient begins to feel improvement up to the fifteenth day, about which time he is finally free from inflammation, and is often cured of his granulations, whilst the cornea gradually begins to clear.

4. **Phlyctenular keratitis** (pustular keratitis, vesicular keratitis) is characterised by the appearance of one or more small pustules on the surface of the cornea. They are similar to those

[1] *Annales d'Oculistique*, August 1882, p. 24. Also see *Ophthalmic Review*, vol. ii. p. 19.

occurring in phlyctenular conjunctivitis (p. 82): in fact, both cornea and conjunctiva are frequently attacked together. Each consists of an aggregation of leucocytes just beneath the epithelial layer. They may occur simultaneously or in successive crops. They may attack any part of the cornea, but are usually found near the sclero-corneal junction. At the end of three or four days they usually rupture, and form a superficial ulcer.

There is always photophobia, which is sometimes so great as to cause acute blepharospasm. The ocular conjunctiva is usually injected, and often contains similar pustules. As the ulcer heals, a leash of vessels is often developed between it and the margin of the cornea. This disappears when the ulcer has quite healed.

This affection is common amongst strumous children, and occurs more frequently amongst the poor and ill-fed than amongst the well-to-do.

A variety of this affection, and one frequently overlooked, presents distinctive features: numerous small white vesicular-looking spots occur at the sclero-corneal margin, accompanied by intense photophobia and lachrymation, marked myosis, and considerable conjunctival injection. Slight chemosis of the conjunctiva often hides the trouble, and the condition is put down as one of catarrhal ophthalmia. The contraction of the pupil, the intensity of the symptoms, together with the absence of lymph-flakes in the culs-de-sac, readily clear up the doubt. The trouble is usually symmetrical, and liable to recur.

Treatment.—The local treatment consists in shading the eyes from light, and in applying slightly astringent and antiseptic remedies to the affected part. The cold compresses or drops of boracic acid (F. 10) and the oxide of mercury ointment (F. 31) are beneficial; and when there is much pain these can be combined with atropine drops or ointment of similar strength. The general health must be improved.

5. **Herpes corneæ** is a rare form of superficial keratitis, occurring usually in conjunction with, or following an attack of herpes ophthalmicus (p. 34). One, two, or more blebs form on the cornea, more frequently upon its lower half, which eventually burst, leaving small ulcers in their place. These corneal changes are attended with considerable circumcorneal injection, slight

photophobia and lachrymation. A characteristic feature is the loss of all sense of touch and pain in the cornea. This anæsthesia is very detrimental to the healing process of the ulceration, as the patient is liable to rub the cornea with a handkerchief to 'try and clear the eye,' not aware of the damage that is being self-inflicted. Intense frontal neuralgia is a usual accompaniment of this complaint, and is difficult to relieve. The loss of corneal epithelium is readily shown by the instillation of a drop of fluorescin solution, which stains the denuded substantia propria green, whereas the healthy epithelium remains unstained (F. 29).

Treatment.—Keep the eye bandaged, and allow no one except a nurse or intelligent friend to remove it when the necessary atropine drops are instilled. Cocaine should be avoided, as it is not necessary and only detrimental to the corneal epithelium. Counter-irritation usually intensifies the neuralgia. Tonics, as quinine and strychnine, are beneficial and necessary, as well as a supporting diet. The application of the continuous galvanic current, one pole placed at the nape of the neck and the other over the closed eyelids, appears to relieve pain and hasten the cure.

6. **Suppurative keratitis** may be diffuse or circumscribed. In the **diffuse form** the cornea first loses its brilliancy, then assumes a greyish-white appearance, which soon becomes of a yellowish tint, indicating the formation of pus between the lamellæ. This process of infiltration and suppuration takes place very rapidly, a few days sufficing for the whole of the cornea to become involved. The epithelium disappears, the more superficial lamellæ become separated from the deeper by a layer of pus, and are detached, causing so much loss of substance that the deeper parts, unable to resist the intra-ocular pressure, are pushed forwards and ruptured, thus forming an extensive perforation. In the more favourable cases of diffuse keratitis there may be no perforation, but there is always considerable bulging forwards (staphyloma) of the anterior part of the globe, and so much corneal opacity that vision is greatly interfered with.

This affection may come on as a complication, or extension, of some other local affection ; thus it is frequently found during

the course of purulent conjunctivitis. It not unfrequently appears with traumatic iritis and irido-cyclitis after the extraction of cataract.

In the **circumscribed form** of keratitis, some portion of the cornea becomes dull in appearance, an opaque whitish patch appears, and is surrounded by a greyish halo; the central part of the patch then assumes a yellowish tint, indicating the existence of **abscess of the cornea.** When the abscess is near the surface, the superficial layers of the cornea break down and form a superficial ulcer. When it is deeply situated the pointing takes place inwards, and the pus passes into the anterior chamber. It occasionally happens that an abscess opens both outwards and inwards, and so forms a fistulous opening into the anterior chamber. The contents of the localised suppurations are more tenacious in character than pus from other tissues; this is particularly evident after rupture, or after incision by the surgeon, when the contained matter often comes away *en masse*, rather than in the liquid form. Microscopically, it consists of pus-cells and broken-down connective tissue of the cornea.

The laminæ, between which the pus is situated, are sometimes so separated that the latter gravitates towards the inferior part, and so presents a fancied resemblance to the lunule at the base of the finger-nail; hence the condition has been termed **onyx.** When puro-lymph is present in the anterior chamber it gravitates towards the lower part, and the condition is then termed **hypopyon**; this is a frequent complication of deep ulcers of the cornea, especially in old people. The quantity of pus in the anterior chamber is very variable, sometimes only a faint yellow line can be seen at the lower part of the chamber. Hypopyon can generally be distinguished from onyx by the fact that the upper level of the fluid is a horizontal line, while in onyx the limit is usually irregular. If the pus in hypopyon is sufficiently fluid to shift its position with movements of the head, this fact at once establishes the diagnosis (see fig. 11, opposite p. 100; also fig. 36). In onyx, focal illumination will generally render it evident that the pus is in the substance of the cornea. The two conditions may, however, coexist.

Suppurative keratitis may come on spontaneously in persons of scrofulous diathesis. It may occur at any age, and is common

in old people where the cornea has received some injury, as from a foreign body under the eyelid, or an abrasion near the centre.

Treatment.—In the early stage, the eyelids should be well fomented with warm water or warm decoction of poppy-heads every few hours, and a ½ per cent. solution of atropine dropped into the palpebral aperture at frequent intervals. The eyes after each bathing should be covered by a compress of lint dipped in hot water, and covered over with cotton-wool or a light bandage. Some surgeons prefer that the fomentation should be rendered antiseptic by the presence of ½ per cent. of carbolic or salicylic acid. When the abscess is established, it may be treated either by puncture, or by the method of Saemisch. When hypopyon exists, paracentesis of the anterior chamber should be performed. Small collections of purolymph are, however, frequently absorbed from the anterior chamber. The general health of the patient should be sustained by good food, fresh air, ammonia and bark, or quinine.

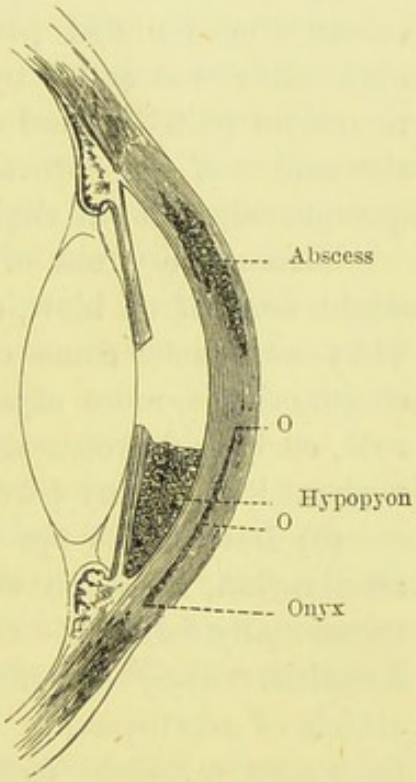


FIG. 36.—Vertical Section through anterior part of Globe (diagrammatic).

7. **Ulcers of the cornea** constitute an important part of ophthalmic practice. They are mostly preceded by more or less infiltration and greyish opacity; first the superficial and then the deeper laminæ break down at the centre of the part thus affected, causing actual loss of corneal tissue. In most cases of ulcer there is more or less pain, intolerance of light, and injection of the circumcorneal zone of vessels.

Ulcers may be classified into three chief groups: (*a*) **Superficial.** (*b*) **Deep.** (*c*) **Serpiginous.**

(*a*) **Superficial ulcers** are usually circumscribed, and often so transparent that they may escape attention unless oblique focal illumination is used. By this method of examination, however,

they can always be detected, and are usually found to have margins more or less infiltrated and opalescent. Any doubt as to the existence of an abraded surface or ulcer of the cornea can be at once dispelled by the use of solution of fluorescin (F. 29), a drop of which, when placed in the palpebral sac, will at once colour the denuded portion bright green. Both ulcers and abrasions are attended by severe photophobia, lachrymation, and neuralgic pains in and around the eye. When situated near the centre of the cornea, vision is much interfered with; when peripheral, it is but slightly affected.

Ulcers are often of traumatic origin, being caused by a slight scratch or blow, or by the presence of a foreign body. They sometimes come on during the course of an attack of conjunctivitis, more especially in the phlyctenular form. As a rule, early and proper treatment will cause healing of the ulcer without leaving any permanent opacity.

(*b*) **Deep ulcers** are frequently caused by an injury, such as an abrasion, a scratch, or a contused wound of the cornea; they occasionally follow the rupture of a pustule, as in phlyctenular keratitis. They are not unfrequent complications during an attack of small-pox, or after measles. They constitute, as we have seen, a serious feature in severe inflammation of the conjunctiva, be it granular, purulent, or diphtheritic. Occasionally we find ulceration of the cornea supervening in cases of *paralysis of the fifth nerve*, which supplies the trophic and sensory fibres to the eyeball (neuro-paralytic keratitis). It is a most destructive kind of inflammation: the cornea may necrose and slough away, with loss of the eyeball. There is anæsthesia of the cornea and conjunctiva. The inflammatory symptoms of ulceration, as photophobia, lachrymation, pain, and redness, are not pronounced. In those cases that improve, the process of recovery is most tardy. Herpes corneæ is a very similar affection, and is said to be due to changes occurring in the Gasserian ganglion.

Deep ulcers commence by first attacking the epithelium, and then spreading both in extent and depth to the proper tissue of the cornea, destroying both the corneal corpuscles and the intercellular substance. Their edges are copiously infiltrated with leucocytes and present a greyish-white colour, which gradually shades off into clear corneal substance. When the process has

ceased to be progressive, the edges of the ulcer become less abrupt, and its floor is gradually filled by regular layers of cells, which become organised into white fibrous tissue; the epithelium then begins to be restored, and the surrounding corneal tissue regains its transparency. Ulcers vary much in size, and may attack any part of the cornea. They are always attended by photophobia, lachrymation, and pain in and around the eye; the degree of severity of these symptoms is very variable. In deep ulcers there is always danger of perforation. The posterior elastic lamina may be ruptured by intra-ocular pressure; or it may be pushed forwards, so as to protrude in the form of a small transparent bladder. This protrusion may contain more or less of the pupillary margin of the iris, especially if rupture takes place; the crystalline lens and its capsule may also be pushed forwards against the back of the corneal fistula thus established. Iritis follows, and plastic exudation is thrown out, by which the iris becomes adherent to the cicatrix in the cornea, and the inflammatory process and exudation may extend to the capsule of the lens, producing a permanent white opacity (pyramidal cataract) such as we so frequently see after ulceration in ophthalmia neonatorum.

When the deep ulceration has been extensive, we may find forward bulging of part or whole of the altered cornea to a variable extent (anterior staphyloma) (see fig. 43). When perforation is large, almost the whole of the iris may be protruded, and in some severe cases even the crystalline lens, and the vitreous humour may be pushed forwards and evacuated. In the majority of cases the position of the ulcer is marked by a persistent patch of opacity. The density of this presents every shade of variety; when very slight, so as to be perceptible only on close examination, it is usually called a *nebula*; when distinctly opalescent, a *leucoma*.

When the substantia propria of the cornea is destroyed it is not regenerated, but replaced by fibrous tissue, the amount of which determines the degree of opacity (see fig. 37).

If the patch of opacity thus established happens to be opposite the aperture of the pupil, there is necessarily much interference with vision; if situated nearer the periphery, this is less marked; but in either case it often happens that after cicatrisa-

tion the cornea is not restored to its normal thickness, but has a faceted appearance, or even a depression corresponding to the position of the ulcer. This irregularity of surface is in itself sufficient to cause serious diminution of vision. See Irregular Astigmatism.

(*c*) **Serpiginous ulcers** generally occur in elderly or prematurely-old people. They are most common amongst those whose occupation exposes them to slight wounds of the cornea. A strongly predisposing and aggravating cause undoubtedly exists in obstruction of the nasal duct. From the clinical aspect of

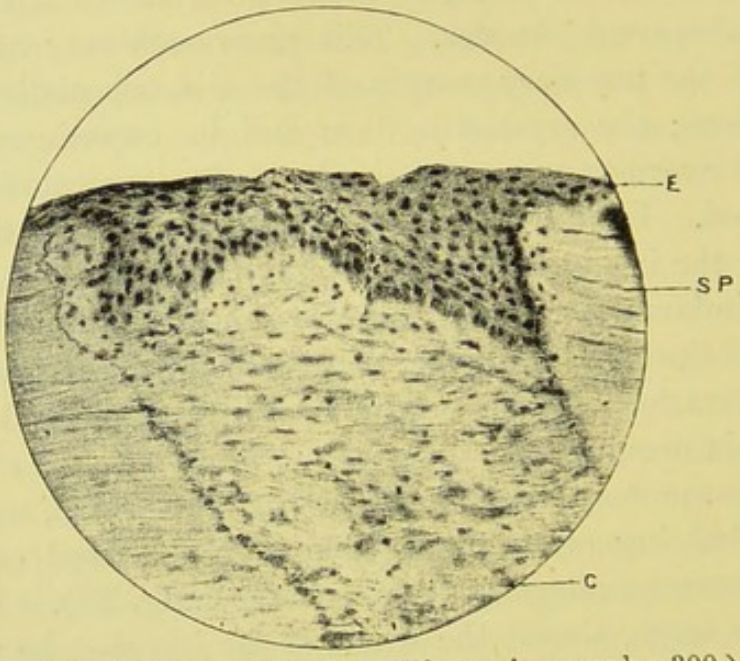


FIG. 37.—Corneal Cicatrix. (Photomicrograph × 300.)
E, epithelium dipping down into the scar-tissue; SP, substantia propria; C, cicatrix.

these ulcers, it is highly probable that they are caused by the presence of micro-organisms.

This kind of ulcer may commence in any part of the cornea. It is usually crescentic in form, and presents the appearance of a deep groove having almost perpendicular walls. The edges of the ulcer are swollen and infiltrated, they have a greyish-yellow tint and a punched-out appearance. The surrounding cornea is frequently more or less infiltrated. The part first attacked may become filled up by new tissue, whilst the ulceration creeps along the cornea.

A serpiginous ulcer may be comparatively chronic, but is generally attended with considerable pain, photophobia, and

lachrymation. Unless its progress can be checked by treatment, it usually involves a large extent of the cornea, which, by thus having its nutrition cut off, may partly or entirely slough. Hypopyon, iritis, and even panophthalmitis, may also be set up by severe ulcer of this kind.

The treatment of ulcers of the cornea.—In all recent cases, especially when the ulcer appears to be of a progressive nature, it is well to make careful inquiry as to causation. Where an injury has been inflicted, there may be a foreign body still in the cornea or conjunctival sac; if eyelashes are inverted they must be removed; if catarrhal, granular, or purulent ophthalmia exists, attention to the conjunctival affection becomes of the greatest importance; but it must be remembered that irritating substances, such as nitrate of silver and sulphate of copper, if used, must as far as possible be kept away from the ulcer of the cornea—indeed, blue-stone had better not be used at all in such cases; the same remark applies to the use of lead-lotions, for fear of lead deposit. The chief objects to be aimed at in treatment are:

1. To soothe local pain.
2. To protect the ulcer from friction against the eyelids, and from exposure to light.
3. To diminish intra-ocular tension.
4. To stimulate and depurate the ulcerated surface.
5. To produce counter-irritation.
6. To improve the general health.

1. *Local pain* can be soothed by the use of atropine drops every few hours (F. 18 or 24). This will also dilate the pupil in case of iritis being present, and in simple cases may be all that is required. In rapidly progressive cases, however, the atropine must be combined with cocaine, and used frequently in the form of drops. Its sedative action will be further assisted by the use of hot-water fomentations. Pads of cotton-wool or lint, steeped in very hot water, should be laid over the closed eyelids at frequent intervals, and covered with a thick layer of dry warm cotton-wool so as to retain the heat.

Belladonna fomentations and compresses (F. 37) are also useful in allaying pain, but the odour is very offensive, and the skin of the face is stained. Subcutaneous injection of morphia over the temporal region gives temporary relief.

Where there is acute and prolonged blepharospasm, as not unfrequently happens in ulcers of the cornea, great relief is sometimes given by paracentesis of the anterior chamber. It is also often relieved by treating the skin over the eyebrows and lower frontal regions by the solid nitrate of silver stick. The application should be repeated every second day. Both of these remedies may be combined.

2. *Friction of the lids* against the ulcer by constant winking and exposure to light can be diminished by wearing a large black or green shade over both eyes. When there is but slight non-purulent discharge, the eye may be entirely closed by a light pad and bandage; but when the discharge is purulent or muco-purulent, it must be allowed free exit and, indeed, be irrigated with weak antiseptic lotion. The disease being probably due to the presence of infecting micro-organisms, their retention in the palpebral sac by the use of a pad would be fraught with danger.

3. *Diminution of intra-ocular tension* is often indicated, especially in deep ulcers, where there is danger of perforation or protrusion of Descemet's membrane. We are led to this conclusion by the fact that after the spontaneous rupture of a long-standing ulcer the healing process is immediately accelerated; also, by the clinical experience that, when paracentesis is performed upon an eye which is in danger of perforating ulcer, that calamity is prevented, the spreading of the ulcer is stopped, and its cure accelerated. The intra-ocular tension may be reduced in several ways.

(i.) *The use of eserine drops* (F. 26), with the addition of cocaine, every few hours has the combined effect of relieving the tension and stimulating the ulcerated surface. This remedy is strongly advocated by some surgeons; but it must be remembered that eserine is an irritating substance, and so is likely to increase any iritis that may exist; also, that it is a powerful myotic, and thereby favours the formation of extensive posterior synechiæ. When an ulcer is small and *peripheral* and in danger of perforation, or has recently perforated, the use of eserine may prove very useful in drawing the iris away from the affected part; but when the ulcer is *central*, the use of atropine is a much better agent, since it not only soothes the eye, but tends

to keep the pupil dilated and away from the perforation if it should occur.

When the iris has actually prolapsed through the perforated cornea, the protruding portion should be removed as far as possible so as to prevent the iris being clamped in the scar of the cornea. In cases of recent date, say under eight days, the iris can easily be seized with iris forceps, drawn well forward, and cut off close to the cornea with iris scissors, after which it will generally recede into the anterior chamber, and either keep free of the wound or only be adherent to its posterior surface. In older perforations this cannot be done; but even here it may sometimes be liberated from its adhesions in the perforating wound and cut off level with the surface of the cornea. In large perforations with prolapse, where the lens also presents itself, its capsule may be lacerated and the lens allowed to escape.

(ii.) *Paracentesis of the anterior chamber* is a very excellent means of temporarily reducing the tension of the eye, and is most useful in these cases of threatening or actual perforation. It is superior to the use of eserine, inasmuch as it completely relieves tension, and often gives marked relief to the intense pain which is frequently experienced.

The operation is performed as follows: The eye having been cocainised, the patient is placed in the horizontal posture, and the eyelids separated by a speculum; the eye is fixed by means of fixation forceps in the manner shown in fig. 38. A triangular keratome is then introduced at the lower part of the sclero-corneal junction. Moderately firm pressure is first made in the direction of the *centre* of the globe—that is, at right angles to its surface. As soon as the point of the instrument is seen just within the periphery of the anterior chamber, its direction is immediately changed, so that the blade passes in a plane parallel to and just in front of the iris; it is continued in this direction until the external wound is about 3 mm. or 4 mm. in length. The keratome is then gradually withdrawn, its blade being kept nearer to the back of the cornea than before.

In performing this operation, attention should be paid to the following points: (1) If the incision is made obliquely, and not at right angles to the surface, there is danger of passing the blade of the instrument between the lamellæ of the cornea

instead of directly into the anterior chamber. (2) The direction of the instrument must be changed as soon as the point has entered the anterior chamber, otherwise there is danger of wounding the iris and the crystalline lens. (3) During the withdrawal of the keratome, its blade should be still more approximated to the cornea, as, with the escape of the aqueous,

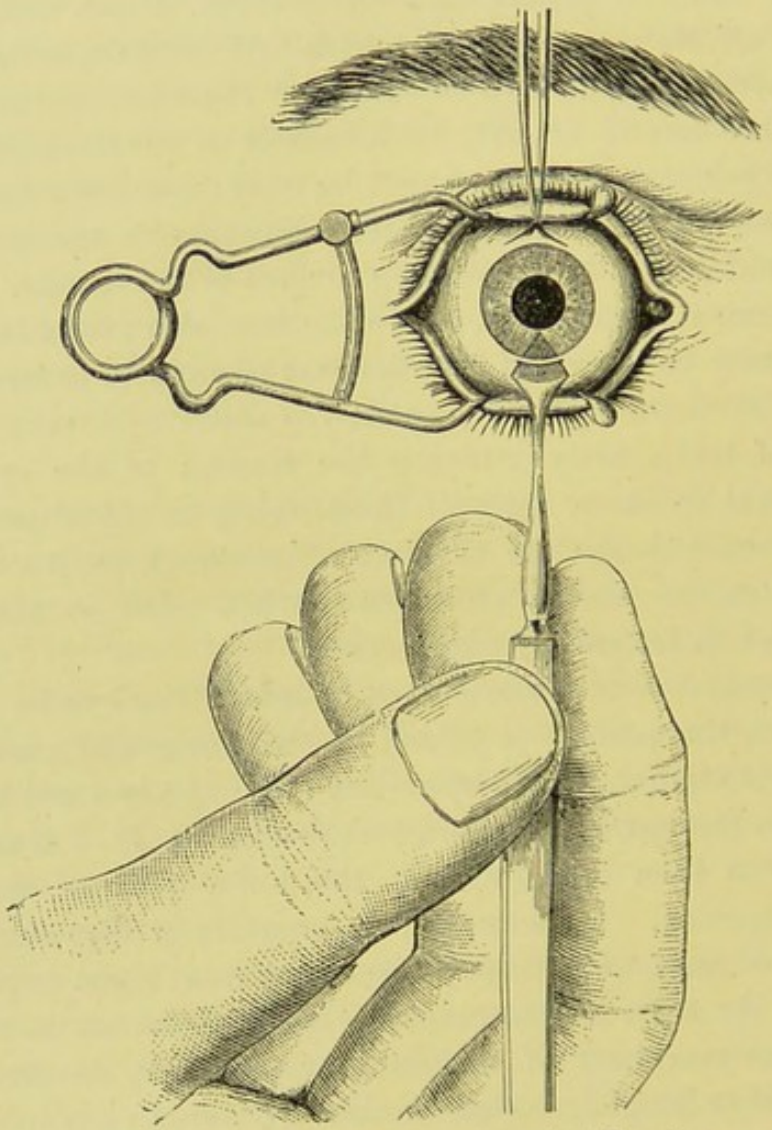


FIG. 38.—Paracentesis of the Anterior Chamber.

the lens and iris frequently bulge forwards. (4) Should the iris protrude through the wound, it must, if possible, be returned by means of a blunt spatula (fig. 39), or, if this cannot be accomplished, the hernia must be seized with the iris forceps and cut off as in the operation for iridectomy.

Saemisch's operation was formerly much used for relieving

tension, and at the same time giving free exit to pus in cases of abscess and suppurating ulcers of the cornea. It consists in completely dividing all the affected structures, as well as Descemet's membrane. This remedy, however, is gradually dropping out of use, its place being taken by the actual cautery.

4. *Depuration and stimulation of the ulcer* are frequently indicated. When an ulcer is suppurating, and especially when it is rapidly extending, or when it has a greyish sluggish appearance, the application of iodoform, either as a fine powder dusted into the eye, or in the form of an ointment 2 per cent. placed within the closed eyelids, is a good remedy.

If after a few days the surface shows no sign of improvement, or should the ulcer appear to be encroaching still further upon the healthy tissue, the actual cautery must be used without delay. For this purpose a small pointed Paquelin's thermo-cautery may be used; but a still better instrument is the small galvano-cautery represented in figs. 40 and 41.[1] It is light and easily manipulated, and is supplied with a variety of small platinum terminals, which are flat, blunt, or sharp, and so can be applied to the surface and beneath the edges of the ulcer in the most efficient manner; and should it be desired to perforate the anterior chamber at the same time, this can easily be effected by the pointed terminal. Six per cent. solution of cocaine instilled for some minutes before the operation suffices to prevent all severe pain.



FIG. 39.
Blunt Spatula.

The object of the actual cautery is essentially to destroy infective micro-organisms which are presumed to be rampant just at the junction of the healthy and the suppurating tissue. The surface should be gently dried with lint before using the cautery, and the latter used at a dull red heat.

[1] Made by K. Schall, 55 Wigmore Street, London, W

When an ulcer has become indolent and chronic, and when there is but little congestion of the ciliary region, although there may be some vascularity of the cornea at the edge of the ulcer —in other words, when the process of cicatrisation has set in, attempts should be made to reproduce the lost tissue by stimulating substances applied to, or even rubbed into, its surface. One of the best stimulants and absorbents for this purpose is the yellow oxide of mercury; it may be applied in the form of

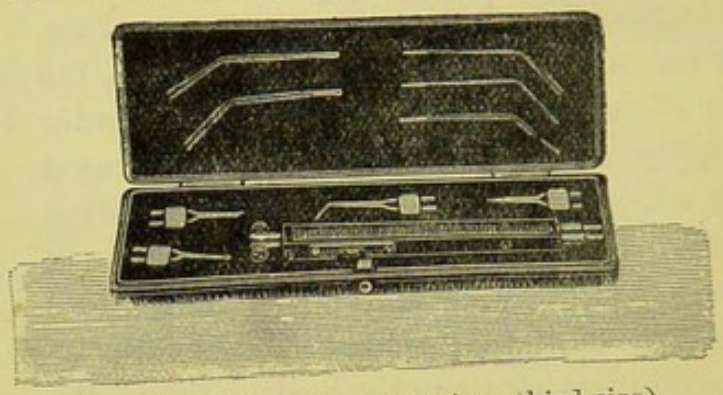


FIG. 40.—Galvano-cautery (one-third size).

ointment (F. 31), a few grains being placed inside the palpebral aperture twice daily. This should be well rubbed in by means of the finger placed outside the upper lid, the lid being thus used as an instrument of massage, for several minutes after each application. If much pain is complained of, a little cocaine used before the rubbing will prevent suffering. This remedy is somewhat irritating, and therefore cannot be used where much



FIG. 41.—Cautery Points (natural size).

pain and congestion are still present. It is, nevertheless, well to persevere with it in chronic or indolent cases in spite of apparent aggravation of the case, so long as the ulcer appears to heal and the surface to become clearer.

Solid mitigated nitrate of silver (F. 4), or a 2 per cent. solution of nitrate of silver, is sometimes beneficial in ulcers of long standing, especially if they are accompanied by conjunctivitis. It should be applied once in twenty-four to forty-eight hours,

but its action requires to be watched for fear of aggravating the disease.

Calomel dusted into the palpebral aperture is often beneficial in these chronic ulcers; this practice, however, sometimes causes intense pain, and I prefer the use of the yellow oxide of mercury ointment.

5. *Counter-irritation* is an old and well-known assistant in the cure of chronic forms of ulcer. If the foregoing remedies have failed to produce the desired effect, they will be more likely to succeed in conjunction with a seton. This should consist of a ligature of stout silk passed beneath the skin for a distance of about 2 cm. It should be introduced just below the hair at the nape of the neck, or in the temporal region, and retained for many weeks if necessary, not being removed until at least two weeks after the cure of the ulcer; the silk should be loosely tied so that it can be moved to and fro in the wound every day. A blister to the temporal region or behind the ears, although useful, is less effectual than the seton.

6. *Improvement of the general health* is also a cardinal point in the treatment of all ulcers of the cornea. The patient should be placed under the best possible hygienic conditions; good food, plentiful exercise in the open air, and the internal use of tonic medicines, such as iron, quinine, ammonia and bark, or cod-liver oil, as the nature of the case may indicate.

In the case of ulcer from nerve-lesion, the eye should be closed by means of a light compress and bandage. A little atropine should be used daily to prevent iritic adhesions, while the affection of the nerve is treated by the primary galvanic current, iodide of potassium, and other remedies.

The use of applications containing the salts of lead is particularly to be avoided in all corneal ulcerations, inasmuch as a permanent opacity may be formed from the deposit of an insoluble carbonate of the metal.

Prognosis in corneal ulcer is frequently very difficult both as to the duration of the case and the visual defect which may result. Small dense opacities are generally less deleterious to vision than slighter, nebulous conditions which extend over a larger surface. One may, therefore, be less anxious about a small, somewhat deep ulcer, than about one which is larger and

superficial. The nearer to the corneal centre an ulcer is situated or seems to be progressing, the greater the danger of future visual trouble.

When vascularity can be seen at the edges or upon the surface of an ulcer, it may be taken as a sign of repair, and that the destruction of corneal tissue is at an end.

When an ulcer has extended as far as the limbus conjunctivæ, it seldom progresses into the sclera.

After extensive suppuration of the cornea, such as sometimes accompanies purulent ophthalmia and abscess, there often remains some peripheral portion of the cornea which is still transparent and can be rendered useful by a well-chosen iridectomy.

Opacities of the cornea.—These are chiefly due to ulceration, but may result from other causes, as local or diffuse keratitis, metallic deposits, burns, &c. When they are the result of ulceration or inflammation, much improvement may be hoped for by the continued use of such remedies as are prescribed under the respective headings; indeed, no operative interference is justifiable until the opacity shows no further signs of absorption.

In cases where the opacity is slight, but the vision much impaired, we generally find that the regularity of the curvature of the cornea is interfered with, thus producing irregular astigmatism.

When the opacity is dense, and situated in front of the pupillary aperture, but not involving the whole extent of the cornea, the vision may be very much improved by the formation of an **artificial pupil.** For this purpose that part of the cornea which is clearest and most regular in curvature should be chosen. In order to ascertain the position best suited for this operation, the pupil should be dilated with atropine, and the eye examined by the oblique focal illumination (p. 93), and by the ophthalmoscope. With the former, any nebulous opacities will appear as a greyish haze, and any facets or depressions will be directly seen; with the latter, on tilting the mirror in various directions at 20 to 40 cm. without a lens, the red fundus-reflex is interfered with by the appearance of dark patches of the cornea. The methods of operating for artificial pupil are described under the head of Iridectomy.

When the opacity of the cornea is only slight (nebula), it can still be penetrated by rays of light, but, as these are distorted, and thus interfere with the images formed by rays passing through the clear portion of the cornea, the optical effect of an artificial pupil is unsatisfactory. In such cases, to make an artificial pupil alone is useless, but great improvement is often obtained by rendering the nebula completely opaque by tattooing; then, if the nebula is of large size, an artificial pupil may still further assist vision.

The probable effect of an artificial pupil may be ascertained by dilating the pupil with atropine; if the distant vision is improved by this an artificial pupil will be still more beneficial; if, on the contrary, the distant vision is confused, the operation would probably cause confusion also.

When the opacity is not central, the vision may be but little interfered with, but here the appearance of the eye might also be improved by tattooing the leucoma.

The operation for tattooing the cornea.—The eye must be anæsthetised by the introduction of a few drops of cocaine solution (6 per cent.) for a few minutes before operating. The eyelids are separated by a speculum, and the globe held in position by a fixation forceps. An assistant should hold a small sponge firmly against the upper and outer side of the globe to prevent any tears running over the cornea during the operation. The portion to be tattooed should be well covered with punctures or scratches, by using a grooved needle such as is shown in fig. 42; then Indian ink, in very fine powder or made into a thick paste, should be thoroughly rubbed in with a blunt instrument, such as a spud or the back of a cataract scoop.



FIG. 42. Tattooing Needle.

Except in the case of large leucomata, a single sitting will usually suffice.

It is sometimes advisable to tattoo also the periphery of the cornea opposite the artificial pupil, so as to prevent the entry of rays through the part, which otherwise cause some blurring of the retinal image from spherical aberration.

Owing to the impossibility of rendering an opaque cornea

clear, and the absolute destruction of useful vision which its presence entails, the attention of ophthalmic surgeons has naturally turned in the direction of inquiring whether it would not be possible to transplant a transparent cornea in the place of the opaque one. So far it must be confessed that experiments on **transplantation of the cornea** have not been followed by much success. The cornea of one rabbit has been transplanted on to the eye of another both in France and Germany by Münck, Kœnigshoffer, Desmarres, and others, but always with the result that, although union might take place between the new and the old tissues, yet the new cornea became shrunken and opaque. The cornea of the rabbit and other animals has also been transplanted to the human eye by Pluvier, Power, and others, with similar results.

Metallic and chalky deposits.

When resulting from the use of lead lotion in ulcer, or abrasion of the cornea, the carbonate of lead is seen as an opaque milky-white patch, situated just beneath the epithelial layer. This and other deposits can be removed either by *scraping* or by *excision en masse* of the superficial part of the cornea in which the foreign substance is lodged.

Scraping is best performed by means of a small lupus scoop. The eyelids are separated by a speculum, and the globe held in a convenient position by fixation forceps. By gentle scraping, first the epithelium and then the deposit is gradually removed. Cocaine should be used before the operation.

After the operation, a few drops of olive oil and atropine are applied, the lids closed, and a light compress of wet lint is put on.

Excision of the deposit is performed with a Beer's cataract knife. An incision is made all round the deposit into the corneal tissue, and the whole superficial part of the cornea thus marked out is carefully dissected up. The after-treatment is the same as for scraping.

Anterior synechia, or adhesion of the iris to the cornea, is caused by perforation of the latter, either from disease or injury. The anterior chamber being thus emptied of its aqueous humour, the iris is pushed forward so as to come into contact with the perforation, inflammatory exudation takes place, and the iris

becomes adherent, either to the posterior surface or in the depths of the cicatrix.

The *symptoms* and the *consequences* of anterior synechia vary in proportion to the extent of the lesion. In slight cases, where there is only an adhesion of a portion of the pupillary edge of the iris to the posterior surface of the cornea, there may be but little inconvenience; the vision, however, is usually more or less defective, and, the movements of the iris being limited by the synechia, the patient is always liable to attacks of iritis, pain, &c.

When the iris is entangled in the cicatrix, it shows itself as a black patch in the cornea. The vision here is always extremely deficient, and although sometimes there is no great inconvenience except that of the loss of vision, yet these cases are liable to attacks of severe pain in and around the eye, to recurrent iritis, and even to panophthalmitis.

When the iris protrudes through a perforation, and becomes adherent in that position, there is frequently at first a leakage of the aqueous humour from the exposed surface; as contraction of the cicatrix goes on, however, this leakage lessens, and the surface of the iris becomes finally covered with a layer of lymph. The organisation of this lymph so stops the filtration as to increase the intra-ocular tension. See Secondary Glaucoma.

Anterior staphyloma (fig. 43) signifies a bulging forwards of the whole or part of the cornea beyond its normal curvature. Of this there are two distinct classes—viz. the *opaque* and the *transparent* or *conical cornea*.

Opaque anterior staphyloma is almost invariably the result of perforation of the cornea, either from ulceration or from injury. As soon as perforation takes place, there is immediate escape of the aqueous humour, and, as we have just seen, the iris comes forwards in contact with the opening, and may protrude through it; inflammation then takes place from exposure, and the parts become matted together by exudation, so as to fill up the orifice. The cicatrix, however, being weaker, is unable to resist intra-ocular tension, which is now re-established by the closure of the perforation, and bulges forwards. The extent of this deformity presents every degree of variation, from a small bladder-like protrusion to that of the whole corneal surface; the extent of

the projection is sometimes so great as to prevent complete closure of the lids. The structure of the cornea becomes much altered, the epithelial layer is thickened, the substantia propria is thin, opaque, and of a grey or yellowish colour; the iris also is much altered, and often becomes atrophied. Vision is impaired in proportion to the extent and position of the corneal surface affected. This condition of bulging of the cornea, and consequent dragging upon the adherent iris, is liable to set up serious trouble, not only of these structures, but also of the neighbouring structures in the ciliary region, which may lead to complete disorganisation of the globe.

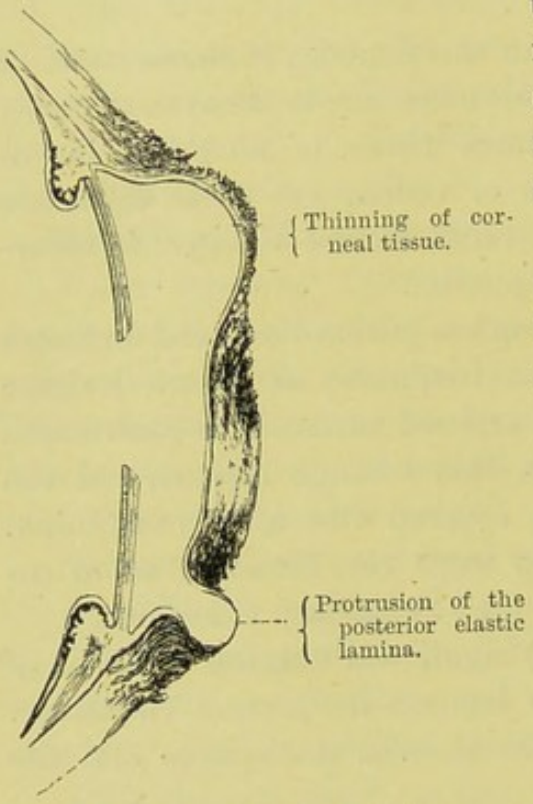


FIG. 43.—Staphyloma of Cornea. (After Stellwag von Carion.)

Treatment.—Directions have already been given under the head of Ulcers of the Cornea for the prevention of staphyloma. When once fully formed, it is far from amenable to treatment.

In small, partial, and recent cases the compress should be continued, and the intra-ocular tension diminished by *paracentesis* of the anterior chamber; by repeating this every second or third day for a few times, the cicatrix often gains strength and becomes stationary. Should the tension not be sufficiently diminished by this means, or should it become increased above the normal, more benefit would be derived by excising a portion of the iris (see Iridectomy). A good large iridectomy should be performed opposite the clearest portion of the cornea. This would permanently relieve the tension, and an artificial pupil would be at the same time established.

When the staphyloma is small and circumscribed, some portion of the cornea remaining sufficiently clear for useful vision, the projection may with advantage be excised and an

artificial pupil at the same time made by a small iridectomy behind the clear cornea. The excision may be performed either by seizing the projection with forceps and cutting it off with curved scissors, or by using the corneal trephine as for conical cornea. This mode of procedure often results in a sufficiently firm cicatrix.

When the whole cornea has become involved, the eye often becomes the seat of severe pain, and the increased dragging of the iris upon the ciliary region causes its disorganisation; the lens becomes opaque and perhaps dislocated. The staphyloma may become so large as to be unsightly, and to prevent proper closure of the eyelids. When such is the case, it becomes necessary to remove the protruding portion, not only on account of its unsightliness, but because, by constant exposure and irritation from the partly closed eyelids, it would undergo ulceration and sloughing, with escape of the contents of the globe. It may be removed (1) by abscission, (2) by abscission with evisceration, (3) by abscission with evisceration and the introduction of a glass or metal globe, or (4) by enucleation.

Abscission consists in removing the anterior part of the globe by incision of the sclera at a distance of 2 or 3 mm. from the corneal margin. The globe is fixed by forceps in the usual way, and a Beer's knife is used to incise the upper half of the sclera and ciliary body; the lower half is then excised with scissors. The iris and part of the ciliary body, the lens, and such of the vitreous body as may be presenting, are also removed. In former days the eye was left in this condition until the extensive opening became filled with granulations and finally healed up. In order to accelerate the healing of the wound and to improve the shape of the stump, the use of sutures were introduced by De Wecker and G. Critchett. Owing to the liability of sympathetic irritation and inflammation supervening after this operation, it has recently been abandoned and succeeded by the following.

Evisceration (exenteration) was proposed by Alfred Graefe in 1884 with the view of preventing death from meningitis in cases where suppuration and panophthalmitis were present at the time of the enucleation of an eye. It consists in first removing the cornea by means of an incision at the

sclero-corneal junction, the upper incision being made with a linear cataract knife and the lower completed with scissors; then the whole contents of the remaining cavity of the sclera are removed by means of a steel scoop. Great care must be exercised to thoroughly remove all traces of the choroid, which can be peeled off from before backwards as far as the optic disc before much scraping is required. Dry lint will be found useful in stopping hæmorrhage and clearing away remaining fragments of choroid, which are seen as brown or black patches. It is often very difficult to illuminate the interior of the globe when eviscerating it in this manner, both owing to its shape and the necessary oozing of blood from the retinal and short ciliary arteries. I find a small electric lamp such as that used with my ophthalmoscope (see Refraction) very useful in overcoming this difficulty. Strict antiseptic rules should be followed, and the parts well irrigated with solution of corrosive sublimate 1 in 5,000, before and after closing the wound. Finally, the margins of the wound are drawn together by a few sutures.

Mules' operation.—A modification of the above operation was about the same time introduced by Mr. Mules, with the object of providing a still better stump upon which an artificial eye could move more freely and appear less sunken in the orbit. The operation consists in the removal of the cornea and the contents of the sclera, and of introducing an 'artificial vitreous' into the scleral cavity in the form of a hollow glass ball. It is performed as follows: The conjunctiva is first dissected from the scleral edge as far as the equator of the globe. The cornea is then removed at the sclero-corneal junction as in simple evisceration. Next, the choroid is separated from the sclera by a special steel scoop and scraped away from the optic disc. Then a glass ball is selected which is slightly smaller than the cavity it is destined to occupy, and, all hæmorrhage being stopped and the cavity carefully washed out with antiseptic solution, is enclosed in the sclera, which is united *vertically* by silk or catgut sutures. After carefully washing once more, the conjunctival edges are brought together by sutures placed *horizontally*. Finally, iodoform powder is dusted over the surface of the conjunctival wound, the eyelids closed, and a firm antiseptic bandage applied. Strict antiseptic rules must be

observed throughout the operation and afterwards. Mr. Mules provides for drainage of the orbit by introducing a gold wire to the back of the globe from the outer canthus; this is left *in situ* for at least three days. He also endeavours to diminish inflammatory reaction by placing an icebag over the dressing. There is generally, in my experience, a considerable amount of pain, chemosis, and swelling of the eyelids immediately after the operation; this may subside in the course of six or eight days. In some cases suppuration sets in, especially where the selected glass globe is too large; in such a case there may be no union of the scleral wound at all, or it may open up afterwards and give exit to the glass ball, so that the condition of the eye is similar to that following simple evisceration.

When all goes well with the operation, the cosmetic result is all that could be desired, and the artificial eye moves freely in almost every position of regard. The danger of broken fragments of glass resulting from any severe blow upon the eye seems to me very great, although no cases of the kind have hitherto been recorded.

Enucleation of the eye.—*Operation.*—The patient to be fully anæsthetised. The operator to stand behind the patient's head. The instruments required are speculum, fixation forceps, curved scissors, and strabismus hook (figs. 44 to 47). The eyelids to be widely separated by the speculum, and the globe held steady by seizing the conjunctiva with the forceps near the margin of the cornea.

The conjunctiva is then divided all round, and close to, the cornea, leaving only sufficient for the forceps to hold on by; the capsule of Tenon is at the same time opened by carrying the deeper blade of the scissors well beneath the conjunctiva close to the sclerotic.

The strabismus hook is now passed into Tenon's capsule and successively glided beneath the tendon of each muscle, which is divided with the scissors between the hook and the globe. The speculum is now allowed to open more widely by loosening the screw, and is pressed slightly backwards; the globe then starts forwards, and protrudes through the palpebral aperture. The scissors are now introduced either at the inner or outer canthus, having their concavity towards the globe. As

they reach the back of the eye the blades are opened, and they are pushed in till they are felt to grip the optic nerve, which is then divided. One or two more snips are now required to sever any remaining tissues, and the globe is removed. One now observes a smooth cavity, corresponding to the position of the

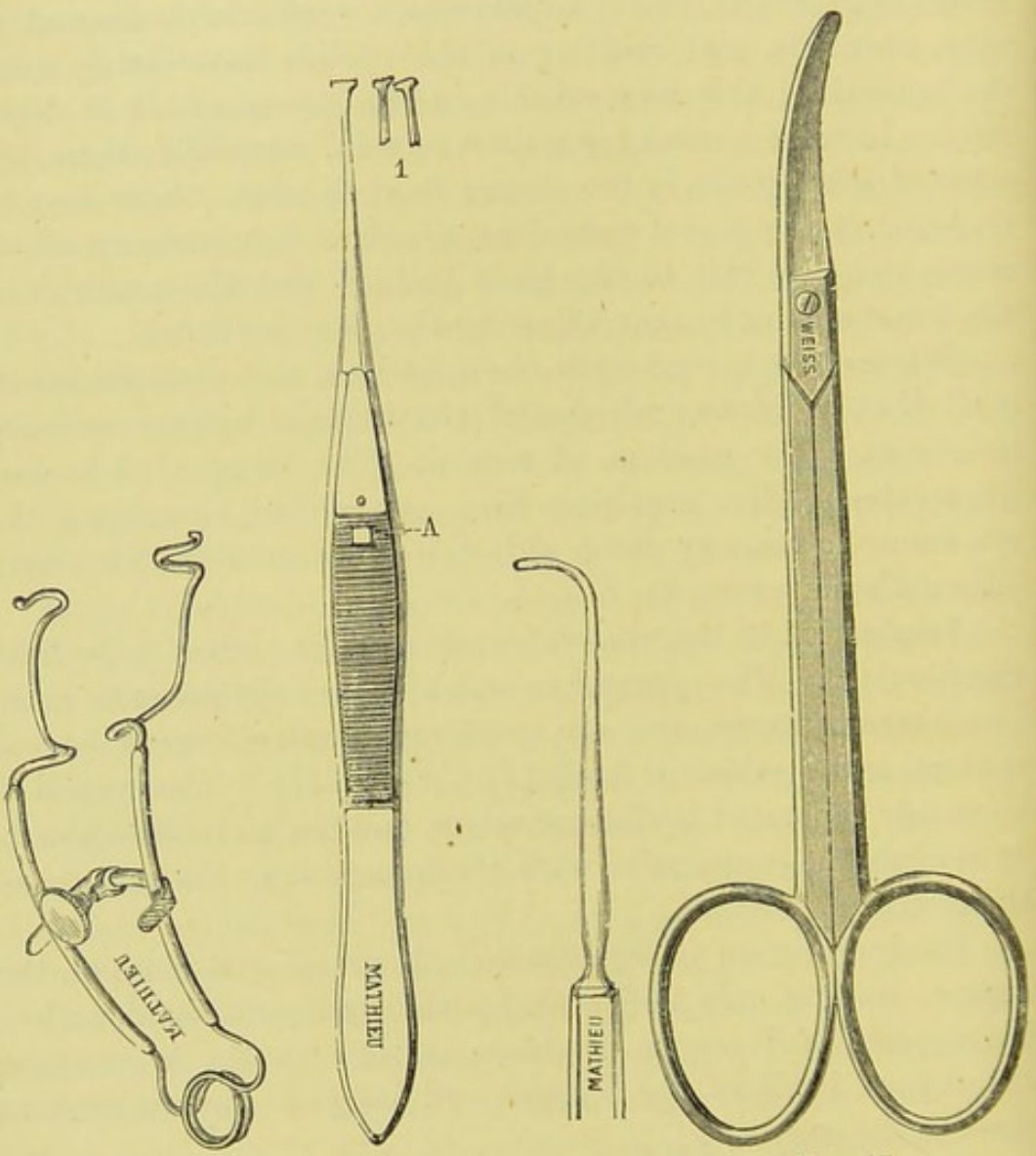


FIG. 44. Speculum. FIG. 45. Fixation Forceps. FIG. 46. Squint Hook. FIG. 47. Curved Scissors.

eye, which is lined by the capsule of Tenon and is bounded in front by the detached ocular conjunctiva. The speculum is then taken out. Hæmorrhage is easily stopped by firm pressure with pledgets of cotton-wool which have been previously saturated with cold solution of corrosive sublimate 1 in 5,000, and wrung out; the same solution can be used to thoroughly

cleanse the wound. This done, a *tight compress* of two or three layers of Gamgee tissue is applied. This should be retained for at least six hours, when a fresh dressing may be substituted and the bandage replaced less tightly.

In excising an eye, care must be taken not to puncture the globe, as the flaccidity caused by the consequent escape of vitreous renders the completion of the operation more difficult than when the globe is intact. The presence of old or recent inflammatory adhesions often renders excision difficult. In this case, if it is found that the hook cannot be passed under the tendons, the adherent tissues must be carefully dissected away from the globe with the scissors alone. When an eye is excessively large and elongated, as happens in some cases of buphthalmos and myopia, it is very difficult to divide the optic nerve without cutting the sclerotic at the posterior pole of the eye. Should this accident occur, and the back of the globe be left in the orbit, it should be removed at once.

Some surgeons prefer to bring the edges of the conjunctiva together by fine silk sutures after excision.

Arlt's method of enucleation is quicker than the foregoing, and is preferred by some surgeons. It is performed as follows: First, an incision is made through the conjunctiva over the insertion of the internal rectus; the tendon is exposed and divided near its insertion. The small portion left upon the sclera is then seized with the fixation forceps, and thus used to rotate the globe in any required direction until the completion of the operation. From the conjunctival wound thus made the conjunctiva and capsule of Tenon are divided with the scissors, first below and then above the corneal edge. Next, the inferior rectus is divided by passing one blade of the squint scissors beneath its tendon and the other blade above it, and cutting as close to the sclera as possible. Then the superior rectus is divided in a similar manner. This being done, the closed scissors are passed from the inner canthus behind the globe until the optic nerve can be felt; the globe is at the same time drawn forward by the forceps attached to the internal rectus, so that the optic nerve is somewhat tense. When the optic nerve is thus felt the scissors are opened and the nerve divided as close to the globe as possible. After the division of the nerve, the

globe will be more freely movable in every direction; the obliqui and external rectus must now be divided close to the sclera, and the operation is complete. No squint hook is used.

When the operation of enucleation has been aseptically performed, the union of the wound usually takes place by first intention. The cavity formed by the removal of the eye is enclosed posteriorly by Tenon's capsule and is bounded in front by the ocular conjunctiva, which has been dissected from the globe. In the posterior part of the stump thus formed is situated the optic nerve; with its sides the tendons of the ocular muscles become united, and its anterior part becomes closed in by the conjunctiva.

When suppuration follows the operation, it must be concluded that there has been infection of the wound either from the palpebral sac or from some other source.

A few cases have been recorded in which enucleation, performed whilst the eye was in a condition of suppurative panophthalmitis, has been attended with a fatal result owing to the supervention of suppurative meningitis. It is therefore a rule with some surgeons not to enucleate a suppurating eye, but either to wait until the process has subsided or to perform abscission with evisceration.

In my own practice, I should not hesitate to enucleate a suppurating eye provided that strict antiseptic precautions were observed and the after-dressings were loosely applied, so that free exit of infecting organisms could be obtained.

Indications for abscission or enucleation.—It may be well here to consider under what conditions it may be desirable to abscise or to enucleate an eye:

1. The question of removing a wounded eye will be found discussed under the head of Sympathetic Ophthalmitis.

2. When malignant growths exist upon or within an eye, and cannot be effectually removed by operation without removal of the whole globe, enucleation should be performed without delay. Tumours occupying the posterior part of the eye, such as glioma of the optic nerve or retina, or sarcoma of the choroid, are very apt to travel along the optic nerve. In removing eyes thus affected, as much as possible of the optic nerve should, therefore, be removed.

3. When an eye is deprived of sight owing to irido-cyclitis, or phthisis bulbi, and appears to have caused or to be causing sympathetic trouble in the other eye, it should be removed. The same operation is indicated when such an eye is in severe or prolonged pain and will not yield to other treatment.

When a blind glaucomatous eye is causing great pain or is inflamed, it is better to excise it or to abscise and eviscerate it than to perform iridectomy. The latter operation might cause sympathetic inflammation.

4. Severe corneal or ciliary staphyloma has already been referred to (p. 121) as necessitating one of these operations.

5. Hæmorrhage from the fundus oculi, whether owing to an operation or to accidental wound of the globe, which cannot be stopped, must also be treated by enucleation or abscission with evisceration.

Artificial eyes are made of glass, and are kept in great variety as to size and colour by the best opticians. When the cicatrix of the conjunctiva and other tissues of the orbit is firm, quiet, and free from ulceration or discharge, it is ready to receive the artificial eye; this condition is usually established in from four to eight weeks. The eye should not be worn continuously. For the first few weeks it may be worn a few hours daily; after that, if no irritation is experienced, it can be worn all day, but never during the night. The artificial eyes in ordinary use require to be renewed about every twelve months, as they are apt to become rough, and therefore irritating to the conjunctiva.

Celluloid is now frequently used as a substitute for glass in the manufacture of artificial eyes. The eyes made of this substance are unbreakable, and are lighter than the glass eyes. The edges can be cut with an ordinary penknife to adapt the eye to any peculiarity of the stump. In appearance they exactly resemble those made of glass, and they are said to be more durable.

The insertion of an artificial eye is very easy, and is soon learned by the patient. It must first be steadily pushed beneath the upper lid, and held there whilst the lower lid is brought round its lower edge.

Its removal is still more simple. The lower lid is depressed

so as to expose the lower edge of the eye, and beneath this a probe is placed, by which the eye is brought forward. It then slips out by its own weight, and should be caught in a handkerchief held for its reception.

Conical cornea (keratoconus, transparent anterior staphyloma) consists in a bulging forwards of the central part of the cornea beyond its normal curvature, so that it assumes the form of an obtuse transparent cone.

The conicity may usually be seen with the naked eye by looking at the cornea from the side, but unless a careful examination is made as to the state of refraction of the eye, the early stage of this disease may be mistaken for ordinary myopia or regular myopic astigmatism. By the ophthalmometer of Javal and Schiötz (see Refraction), the reflected images are of various sizes and cannot be brought into parallel lines; this shows an irregular astigmatism of the cornea.

By retinoscopy we find the shadow to be quite different in appearance and movement from those of myopia and hypermetropia. There is a bright central reflex surrounded by a crescentic shadow which moves round the centre, but never crosses it as the mirror is rotated.

If the ophthalmoscope be so manipulated that the light is thrown *round* the cornea instead of across it, this appearance is very characteristic; it may be likened to a slowly moving catherine-wheel.

By the ophthalmoscope the vessels of the optic disc and the optic disc itself appear to be distorted, and to alter in shape and size with each movement of the observer's head, just as occurs in looking at an object through a pane of bad glass. The first symptom of the disease is that of diminished vision, first for distant and then for near and small objects. The disease usually comes on gradually, and without pain or inflammation. As it progresses, the cornea becomes perceptibly conical in appearance and the vision sometimes so defective that the patient can only read large type (Snellen, 6, 9, or 12). Often, however, even with very great conicity, the near vision remains fairly good, but the object has to be brought extremely close to the eye. Such cases differ from simple myopia, however, in the fact that no lens improves the distant vision. In advanced cases,

the top of the cone sometimes becomes opaque, but there is seldom perforation of the cornea, unless the case is complicated by injury.

The disease generally comes on at the age of fifteen to twenty years, sometimes later; it usually undergoes a steady progress for two or three years, and then remains stationary. It appears to be more common in young women than in men, and to occur more frequently in England than in other parts of the world.

The pathology of conical cornea is still obscure. The cornea, especially at its central part, is always thinned; it may be that this thinning of the corneal tissue is the essential feature of the affection, causing the weakened cornea to yield to the normal intra-ocular tension. On the other hand, it is possible, as was supposed by Von Graefe, that the affection commences with increased intra-ocular tension, and that the thinning and bulging of the cornea are secondary to this. Against this theory, however, is the fact that no history of the symptoms which generally accompany increased tension can usually be obtained, and that the rare cases of glaucoma in subjects of this age do not follow this course.

Mr. Tweedy propounds a very feasible hypothesis. He is of opinion that, during the development of the eye, the mesoblastic material which, surrounding the optic cup, forms the fibro-vascular supports of the globe, meets last at the anterior central region—*i.e.* the centre of the cornea is the last part to be completed in the development of the outer tunics of the eyeball; and any arrest of development would materially weaken the corneal centre. He explains the reason for the non-appearance of the cone before the age of fifteen or later to the fact that the globe has not completely finished growth, and that the tunics all yield equally until the finish, when the natural intra-ocular tension causes the weakest spot, the centre of the cornea, to bulge.

Treatment.—The treatment of this very serious affection has received much attention during the last half-century. Bowman, Critchett, Graefe, Donders, Wecker, and many others, have spared no pains in their endeavours to prevent its progress and to remedy its bad results.

Donders found that near vision could be improved by placing a stenopaic disc in front of the affected eye; but the smallness of the circle which he found it necessary to use for this purpose was too limited to be useful for distant vision, the visual field being so contracted that the patient could only see objects which are situated immediately in front of the eye. These stenopaic spectacles are therefore only useful for near work, such as reading, needlework, and the like. They are of but little use during the progressive stage of the disease, as, owing to the increasing myopia, they would require to be changed too frequently before the eye had reached a stationary condition. In exceptional cases, a strong concave cylindrical glass (5 D to 15 D) without the stenopaic circle or slit is beneficial.

The advantage obtained by the stenopaic slit induced Mr. Bowman to try to diminish the aperture of the pupil by lateral deviation and elongation. This he succeeded in doing by the operation of **iridodesis**, and the method was attended with considerable improvements as to vision, and was at one time much practised. The delicacy of the operation, however, requires great skill in its performance, and the act of incarcerating the iris in a corneal cicatrix is one which is rather to be avoided, owing to the troubles which may be thereby set up, not only in the wounded eye, but in that of the opposite side. See Sympathetic Ophthalmitis.

Graefe first suggested imitating the contraction of tissue, which occurs in the healing of perforating ulcers, by the production of an ulcer artificially. To effect this he removed the apex of the cone; the part excised was about 2 mm. or 3 mm. in diameter, and involved about two-thirds of the thickness of the cornea. For some ten to fifteen days after this excision he applied the crayon of nitrate of silver to the exposed surface, and finally allowed the surface to heal; the result was that the curvature of the cornea became reduced and the vision considerably improved. It must be admitted that the operation of removing so thin a portion from the apex of the cone is not easy to perform. The cornea is very thin, and perforation is most likely to be the result of such an attempt. The application of nitrate of silver for so many consecutive days is, again, very painful. The operation is also certain to produce a dense

opacity of the central parts of the cornea, and is pretty sure to necessitate the formation of an artificial pupil.

Bowman, acting on the same principle as that of Von Graefe, determined to remove a circular piece from the apex of the cone by means of a small trephine, involving the whole thickness of the cornea. He did not apply caustic to the wound, but allowed it to cicatrise.

After the cicatrix has formed, an artificial pupil is made opposite that part of the cornea which is thought to be most desirable.

Abadie states that he has been successful in combining the operation of iridotomy with that of trephining. He first excises the circular piece of cornea as recommended by Bowman, and then introduces the blades of the iridotomy scissors through the opening thus made, and divides the iris vertically downwards.[1] This method of Bowman, with or without modifications as to the shape of the trephine, has been extensively practised, and is often attended with excellent results in the improvement of vision.

During the after-treatment the eyelids should be kept constantly closed for a week; and as it is desirable to obtain dilatation of the pupil as soon as possible, atropine ointment (F. 35) should be applied to the outside of the closed lids.

Excision of an oval piece of the cornea is an operative procedure which is sometimes adopted. Similar in principle to the preceding, it is followed by equally good results, and takes less time in healing.

Operation.—A Graefe's linear knife is made to transfix the apex of the cone, so that the point just passes through the fore part of the anterior chamber; the distance between the puncture and the counter-puncture should not exceed 4 mm. Having transfixed in this way, the knife must be made to cut its way out in a direction upwards and forwards, the eye being held steady with the fixation forceps. The lower flap of the wound is now seized with forceps, and an oval portion is cut from it with scissors; the widest part of this portion should not exceed 1 mm. The eyelids are then closed, and the case is afterwards treated as for trephining. I have seen very good results from

[1] *Maladies des Yeux*, par Ch. Abadie. Paris, 1876.

this method of operating both in my own practice and in that of my colleagues Mr. Cowell and Mr. Anderson Critchett. The bane of the operation is its tendency to the formation of anterior synechiæ. The scar opacity is great at first, but clears up considerably in the course of three or four months. An artificial pupil is usually necessary either before or after the removal of the flap from the cornea.

The galvano-cautery is also employed by some surgeons to destroy the apex of the cone, with the hope of subsequent cicatricial contraction. Mr. Anderson Critchett [1] speaks very favourably of his results by this method.

Whatever method is adopted no *great* improvement of vision can be expected.

In the early stages of conical cornea, before operation has been decided upon, or when the patient will not submit to operation, the general health should be supported by tonic regimen. The application of a compress of lint to the closed eyelids daily, taking each eye on alternate days, has also been advised. The use of $\frac{1}{2}$ or 1 per cent. solution of eserine dropped into the eyes three times daily, with the hope of diminishing intra-ocular tension, may also be tried. Paracentesis of the anterior chamber at intervals may also be of benefit.

Burns, wounds, and other injuries of the cornea are of frequent occurrence.

Burns and scalds are produced by quicklime, mineral acids, caustics, boiling water, strong ammonia, fusing metals, gunpowder, curling-tongs and the like. The action of quicklime upon the cornea is very destructive, more so than the appearance of the cornea immediately after the accident would lead us to imagine. The surrounding limbus conjunctivæ is swollen and yellowish-white from solid œdema, the ocular conjunctiva is blanched and spotted here and there with petechial hæmorrhages. When only the superficial portion of the corneal tissue is cloudy, the deeper parts remaining transparent, we may hope for some preservation of vision; but when there is a diffused and deep grey appearance, the prognosis is very unfavourable.

Treatment must be immediate. Both the eyelids should be everted and thoroughly cleansed with tepid water and cotton-

[1] *Trans. Ophth. Soc.* vol. xii.

wool; all particles of lime having been removed from the conjunctival sac, a drop of ½ per cent. solution of atropine should be placed in the eye, and a slight compress applied. Should the conjunctiva and neighbouring parts become much inflamed, soothing lotions and atropine and cocaine drops must be employed. The eyelids must be opened daily, and precautions taken to prevent adhesions between the globe and the lids. See Symblepharon.

Wounds of the cornea are of frequent occurrence. They may be superficial or penetrating.

Superficial wounds may consist of a simple abrasion, or a scratch, with or without contusion. These injuries usually heal without trouble; they simply require that the eye should be thoroughly cleansed, and that a few drops of ½ per cent. solution of atropine and a light compress should be applied. If there is any doubt as to abrasion of the cornea, a drop of solution of fluorescin (F. 29) will at once decide the question by rendering the abraded surface green and opaque. A nebula or leucoma may remain at the seat of injury, and the patient should be prepared for this defect, which may interfere with the vision of that eye. When there is any persisting purulent affection of the injured eye, such as dacryo-cystitis, or granular conjunctivitis, the cornea is less able to recover from the traumatism. The wound may become inflamed, and suppuration with hypopyon supervene.

Penetrating wounds of the cornea are of great importance, on account of the grave complications which sometimes attend them. In all cases there is immediate escape of the aqueous humour through the wound, and, the anterior chamber being thus emptied, the iris is approximated to, if not brought into actual contact with, the posterior surface of the cornea. Sometimes it protrudes through the wound.

Treatment.—If the wound is near the periphery of the cornea, eserine (½ per cent. solution) should be dropped into the palpebral aperture so as to contract the pupil, and so draw the iris from the wound. If the wound is at or near the centre, then for similar reasons the use of a solution of atropine (1 per cent.) is indicated. The eye should be at once closed by a light compress of lint, which can be kept moist with cold water.

When the iris is entangled or protruding from the wound, the case is more serious. If seen within a few hours after the accident an attempt should be made to return it. Bearing in mind that the anterior chamber is now quite shallow, we must be careful not to wound the crystalline lens, which is immediately behind the iris. For reducing the hernia of the iris a blunt-ended caoutchouc spatula (fig. 39) may be used, combined at the same time with the local use of atropine or eserine, according as the wound is central or peripheral.

It is sometimes found impossible to effect a return of the iris in this manner; in which case the protruding portion should be seized with forceps and snipped off with scissors on a level with the surface, and the edges of the prolapsed portion reduced if possible; atropine or eserine should be instilled and a light compress applied.

If the case is not seen till two or three days after the accident, no attempt should be made to return the iris, as it will by that time have become inflamed, swollen, and perhaps adherent; the projecting portion must be excised with scissors in the manner just indicated.

When the crystalline lens is wounded, it is liable to become greatly swollen, and to set up glaucomatous tension and inflammatory trouble.

The cause of injury should always be carefully ascertained, in order to be sure that no foreign body has entered the eyeball.

Foreign bodies in the cornea are of frequent occurrence, and of great variety. Those most commonly met with are small bits of metal, coal-dust, and sand.

The presence of a foreign body in the corneal tissue is marked by immediate pain, photophobia, and lachrymation; the pain is most intense when the substance is so situated as to be rubbed against and pressed upon by the eyelid. If not quickly removed, local keratitis is set up. The presence of a foreign body is sometimes difficult to recognise, especially when it is very small; but by careful examination with oblique focal illumination (p. 93) it can always be detected.

Immediate removal is in all cases imperative. The difficulty of this will depend upon the depth to which the particle

has become embedded in the tissue. Cocaine should first be instilled to produce anæsthesia of the cornea and flaccidity of the eyelids. For ordinary cases, in which it is situated on a level with the surface, the surgeon stands behind the patient, who is seated in a good light, with his head thrown back and protected by a towel, so that it can be steadied against the surgeon's chest; the eyelids are now separated by the fingers of the left hand and the globe held in position by firm pressure of the same fingers against the ocular conjunctiva. The patient is directed to look in such a direction as may bring the foreign body most clearly into view, and to fix his vision in that direction as much as possible. A small spud (fig. 48) is now used; this should be passed fairly beneath the embedded particle, which can then be elevated and removed.



FIG. 48. Corneal Spud.

When the foreign body is deeply embedded in the cornea, so that it touches or even perforates Descemet's membrane, it may be impossible to remove it by the above method; in this case a broad needle should be passed through the cornea into the anterior chamber, in such a way that the flat portion of the needle can be passed behind the part where the foreign body is embedded. A little pressure is here made, and the point of a Beer's cataract knife or a keratome can now be used to cut down to the particle, and remove it without fear of its falling into the anterior chamber. This done, the broad needle is withdrawn. Great care must be taken not to wound the crystalline lens. A drop of atropine solution is used, and the eye closed by a light compress for a few days.

When a foreign body is allowed to remain in the cornea, it establishes local keratitis, which may be very severe and extend to the whole cornea; the surrounding tissue becomes hazy and rather swollen, and the particle sooner or later becomes loose and detached. The resulting opacity in this case is much greater than it would have been had the particle been removed at once; and in the case of some metals there is often a considerable stain left from deposit of the oxide.

Tumours of the cornea are very rare. They occasionally occur primarily in this tissue, but usually extend from similar growths either of the ocular conjunctiva or of the interior of the eye.

The chief tumours are epithelioma, sarcoma, fibroma, and dermoid cyst.

Epithelioma of the cornea[1] usually invades this structure by extension from the ocular conjunctiva; it sometimes, however, appears as a small whitish or yellowish-white nodule at the sclero-corneal junction, or it may follow a pterygium. At first it causes but slight pain or inconvenience, and may be mistaken for a phlyctenule; sooner or later it spreads and becomes painful; the surface may soften and break down. The tumour has a greater tendency to grow outwards like a papilloma than to

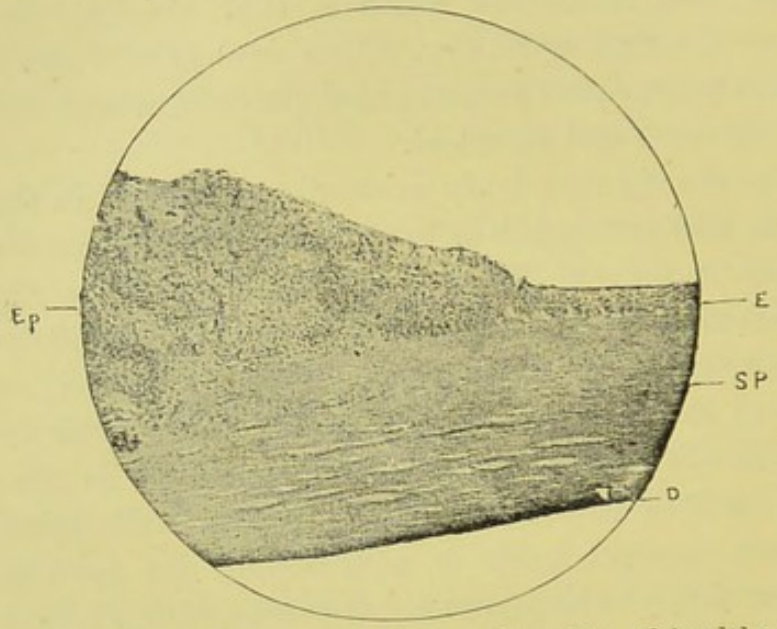


FIG. 49.—Epithelioma of the Cornea: junction of healthy and diseased parts. (Photomicrograph × 75.)

E, epithelium; EP, epithelioma; SP, substantia propria; D, Descemet's membrane.

invade the deeper structures of the globe. The conjunctival vessels become somewhat congested, and slight excess of mucus is secreted. It may eventually prevent closure of the eyelids. Its repeated recurrence after removal, and the presence of 'cell-nests,' suggest the nature of the growth.

Fig. 49 is a section of epithelioma in this region. It presents the typical appearance of epithelioma, viz. excessive growth of epithelial tissue, in the depths of which the cells arrange themselves in concentric circles, thus assuming a 'nest-like' form.

Treatment.—Complete removal of the diseased tissue is the

[1] *Trans. Ophth. Soc.* vol. xi. p. 47.

only way of preventing the spread of this new-growth. This may be attempted by scraping with the lupus scoop, or by excising with a knife. As a rule, the disease returns and spreads to the surrounding tissues. Under such circumstances the eye had better be enucleated, and any surrounding tissues that may be affected should at the same time be cut away.

Sarcoma of the cornea more commonly occurs by extension from neighbouring tissues. It varies in its rate of progress, but as a rule is rapidly destructive. *Treatment* consists in early excision of the eye and all surrounding tissues which may be implicated.

CHAPTER V.

THE DISEASES OF THE SCLEROTIC.

ANATOMY AND PHYSIOLOGY—INFLAMMATION—EPISCLERITIS—SCLERITIS—CONTUSIONS—RUPTURE—WOUNDS—FOREIGN BODIES.

Anatomy and Physiology.—The sclerotic is a strong, opaque, fibrous structure continuous with the cornea, from which it extends backwards so as to complete the external coat of the eye. Its outer surface is white and smooth; its inner surface is of a light brown colour. It is thickest at the back part of the eye, and thinnest about 6 mm. from the cornea; at the point of union with the latter it again becomes thicker. Posteriorly it is pierced by the optic nerve at a point about 2·5 mm. internal to the antero-posterior axis of the globe.

At the opening through which the optic nerve passes the sclerotic is not altogether absent, for it sends across fine trabeculæ, which form a sieve-like membrane through which the nerve-fibres pass. This, which is called the *lamina cribrosa*, is composed of an interlacement of bundles of white fibrous tissue.

The texture of the sclerotic is permeated by a network of capillaries having very wide meshes; towards the cornea this network becomes much increased, forming a vascular ring—*the ciliary or circumcorneal zone*—which terminates in loops at the periphery of the cornea.

The canal of Schlemm (see fig. 51) is a small, flattened, somewhat oval space, situated in the anterior part of the sclerotic, close to its junction with the cornea. It communicates with the anterior chamber by fine clefts between the fibres of the ligamentum pectinatum. The precise manner in which it communicates with the veins in its immediate vicinity is still disputed. In all probability certain valvular arrangements exist

which, under ordinary conditions of intra-ocular pressure, allow the contents of the canal to pass outwards, either directly into the veins or into lymphatic spaces surrounding the latter.

The ligamentum pectinatum is situated just inside the sclero-corneal junction (fig. 51). It is intimately attached to this part, and thence extends to the iris, the ciliary processes, and the ciliary muscle. Its trabeculæ and lamellæ are composed of elastic fibres, which are derived from the splitting up of the membrane of Descemet. The epithelium from the posterior surface of Descemet's membrane is continued over these fibres, and on to the anterior surface of the iris.

Between the sclerotic and the anterior part of the ocular conjunctiva is found some loose connective tissue; this, which varies in amount in different individuals, is called episcleral tissue.

Covering the sclerotic is the **capsule of Tenon**. This is a fibrous capsule, which envelops the sclerotic and sends off processes in various directions. Anteriorly, it extends to within about 3 mm. of the cornea, and blends with the sclerotic and conjunctiva. Another portion passes in a radial direction behind the conjunctiva and the palpebral ligament, to become united with the periosteum; other reflections take place along the ocular muscles in the form of sheaths. Posteriorly, the capsule is continued along the optic nerve as far as the optic foramen. This capsule is lined by flattened epithelioid cells, similar to those of serous membrane. It forms a socket in which the globe can rotate in any direction. Its cavity communicates with the space between the lamina fusca and the lamina suprachoroidea by means of the perivascular lymph spaces surrounding the venæ vorticosæ.

Inflammation of the sclera is of comparatively rare occurrence, and is usually confined to the circumcorneal or anterior zone which lies between the cornea and equator of the globe. Sometimes only the superficial (episcleral) portion of the tunic is affected, whilst in more serious cases both the superficial and deeper layers are involved. The superficial form, **episcleritis**, at first appears as a dusky red nodular swelling beneath the ocular conjunctiva. One or more patches may occur; they usually occupy the portion of the sclera opposite to the palpebral fissure.

They are not movable upon the sclera, but the conjunctiva can be freely moved over them. The violet tint is due to the episcleral vessels showing through the congested conjunctiva. The affection is usually very slow in progress, often lasting many months. It does not go on to suppuration. It is liable to recur, and may leave one portion of the sclera and crop up at another place. It mostly occurs in adults. It is usually unattended by pain or other subjective symptoms; occasionally there is considerable discomfort from photophobia and lachrymation, in addition to unsightliness of the eye. The vision is unaffected.

When the deeper portions of the sclera are affected (**scleritis**) the swelling may be associated with episcleritis, but generally extends over a larger surface, frequently all round the circumcorneal zone; the swelling is, therefore, less nodular and sharply defined. The greater part or even the whole zone is of a dusky bluish-red colour. It usually attacks both eyes, and runs a very protracted course. It does not lead to suppuration, but causes absorption or thinning of the superficial layers of the sclera, so that the underlying uveal tract gives the circumcorneal zone a bluish dusky aspect; sometimes the thinning is such as to lead to staphyloma of the ciliary region. This deep form of scleritis differs from episcleritis in the fact that it usually extends to the cornea and the uveal tract. If the case is at all severe, it will be found that there is haziness of the deep layers of the cornea, also signs of serous or plastic iritis and cyclitis, with the formation of posterior synechiæ and even occlusion of the pupil; the vitreous is often found to be hazy, owing probably to choroiditis as well as cyclitis. The visual acuteness is consequently impaired; pain, photophobia, and lachrymation are usually more or less severe. The disease is, therefore, one which may terminate very seriously; yet in many cases the corneal opacity disappears, the vitreous becomes clear, and other inflammatory troubles subside, leaving the vision good, although the dusky ring surrounding the cornea gives the eye a peculiar and unhealthy appearance.

Causes.—Both superficial and deep forms are found associated with rheumatism, gout, syphilis, scrofula, anæmia, and dysmenorrhœa. Often, however, no other disease is apparent. Patients

suffering from gonorrhœal rheumatism are sometimes attacked with scleritis, associated with muco-purulent conjunctivitis.

Treatment is of little avail either in superficial or deep scleritis. *In the superficial form* the eyes may be protected by coloured glasses. Should subjective symptoms be present, soothing remedies, cocaine, atropine, and warm fomentations may be used locally, but on no account should irritating remedies, such as zinc or cupric sulphate, be employed. Subconjunctival injection of corrosive sublimate 1 in 5,000, once or twice a week, is recommended by Snellen. Pagenstecher considers that massage with yellow precipitate ointment 1 per cent. accelerates the absorption of the nodules; the ointment is introduced to the palpebral sac and rubbed in by placing the finger outside the upper lid. *In deep scleritis* the treatment must vary with the local and general conditions. When pain, iritis, and keratitis are impending or present, leeching, warm fomentations, atropine, and cocaine are indicated; whilst the general or associated affection, such as rheumatism or syphilis, must be treated *secundum artem*.

Superficial wounds are of but slight importance, and usually heal without trouble.

Contusions of the sclera without rupture are only of importance according as they affect the internal structures of the eye. It is not unfrequent to find dislocation of the lens, partial detachment of the iris, rupture of the choroid, and hæmorrhage into the anterior chamber or vitreous resulting from a severe blow upon the eye, which may not have caused rupture of the sclera.

Rupture of the sclera occasionally results from a severe blow upon the eye. The violence of such an injury is usually sufficient to produce other lesions of the deeper structures. A blow upon the cornea coming directly from the front of the eye usually produces rupture in the region of the equator of the globe. The more common position for the eye to be struck is below the cornea in a direction upwards and backwards; this usually produces rupture of the sclera above about 2 to 4 mm. from the corneal margin and concentric with it.

Such wounds are usually irregular. They are caused by blows with the fist, a stick, stone, racquet-ball, or door-handle. The rupture is generally complicated by injury of the subjacent

structures. Extensive wounds are often associated with escape or protrusion of the contents of the globe and total collapse of the eye. Ruptures near the equator are usually attended with more or less hæmorrhage from the choroid into the vitreous chamber; this may be slight, in which case the blood is visible by means of the ophthalmoscope, or it may be so extensive as to prevent all reflection from the fundus, and thus prevent any of its details being seen. When the rupture occurs in the anterior portion of the sclera, the ciliary body is in jeopardy and may be protruding from the wound; the iris may also be drawn outwards with the ciliary body; the crystalline lens may be partly or entirely dislocated, and, indeed, may have escaped from the globe altogether; in some cases the lens becomes lodged outside the globe beneath the ocular conjunctiva. The vitreous humour may be more or less protruding from the wound, and will be recognised by its clear viscid nature. The conjunctiva, owing to its elasticity, may have escaped laceration; this is always a favourable coincidence, inasmuch as the entire membrane protects the lacerated globe from possible septic infection.

Wounds of the sclera are most common in the anterior portion of the globe between the margin of the cornea and the equator. They are often sclero-corneal, mostly penetrating and involving the deeper structures of the eye, and sometimes, especially in gun-shot wounds, they not only penetrate the globe, but perforate it, leaving a counter-puncture somewhere in the posterior hemisphere. Punctured wounds are made with a fork, needle, bradawl, or other sharp-pointed instrument. Incised wounds are made with sharp instruments such as a penknife or scissors. Lacerated wounds are not only produced by rupture of the sclera but by splinters of metal, glass from bursting bottles, ricochet bullets, and other projectiles.

When wounds are small there is sometimes difficulty in ascertaining whether they are penetrating or not. If penetrating, the intra-ocular tension is more or less diminished when compared with that of the other eye; if the wound be in the region of the anterior chamber, this will be shallow, owing to escape of the aqueous. The ophthalmoscope may also be helpful in establishing a diagnosis by revealing a localised hæmor-

rhage in the vitreous cavity, or a disturbance of the lens substance. In larger wounds the tension of the eye is reduced to flaccidity; the condition of the subjacent parts is indicative of the depth of the wound.

In all wounds of the sclera it is of the greatest importance to ascertain whether any **foreign body** has been retained in the eye, and whether the instrument causing the wound was contaminated by septic matter. The exact nature of the accident must be carefully ascertained. The earlier a case is seen after the injury the easier it usually is to discern the presence of a foreign body in the eye: after the space of one or two days such bodies are usually obscured by haziness of the surrounding media; only in rare cases do they remain for long without setting up inflammation. The exact position of a foreign body is often difficult to decide, especially when it is thus obscured by inflammatory haziness or deposit in its vicinity. The probable direction of the path of the fragment, the position of the entrance-wound, the great sensitiveness to the touch of any portion of the globe, and the presence of a defective area (scotoma) of the visual field, may help in the localisation of the fragment.

In the case of particles of iron and steel, which are forcibly attracted by the presence of a powerful electro-magnet in their vicinity, that instrument is sometimes useful as a means of diagnosis; by bringing the magnet into contact with the sclera or cornea the patient will sometimes feel distinct discomfort owing to the movement of the particle of metal.

The presence of a foreign body almost invariably leads to the destruction of an eye. This may not take place for months or even years after the accident. It is true that a small and thoroughly aseptic particle may enter the eye and remain there for a long period without causing more than a slight disturbance of the visual field or visual acuteness; but, on the other hand, we never can be sure that the particle is aseptic, and such cases are rare indeed. In the majority, inflammation follows immediately after the accident. The inflammation either takes the form of plastic irido-cyclitis or of panophthalmitis, and is particularly liable to set up sympathetic inflammation in the other eye.

Treatment and prognosis.—Simple contusions without rupture of the sclera should be treated with cold-water compresses. Atropine should be used to dilate the pupil for the better examination of the fundus, vitreous, and lens, as well as a precaution against subsequent iritis. Where the vision is good within the first few hours after the accident, and the lens is found to remain *in situ*, the prognosis is favourable. When the lens is found to be partly or entirely dislocated, either backwards or forwards, it will probably become cataractous after a longer or shorter period. Partial or complete dislocation of the lens is also liable to set up glaucomatous tension. Hæmorrhage into the anterior chamber may be slight or extensive; even when it is so great as to obscure the whole iris, it will often become entirely absorbed in the course of a few days without having caused much injury either to the eye or its vision. Hæmorrhage into the vitreous chamber, whether associated with that of the anterior chamber or without it, is of much greater import. Its presence and extent are approximately gauged by the power of perception and projection of light in the affected eye. In cases of hæmorrhage into the anterior chamber only, perception and projection of a strong light are fairly good; whilst with hæmorrhage into the vitreous, these senses are impaired almost directly in proportion to the extent and situation of the extravasated blood. In the latter case, also, the prognosis is much less favourable—recovery of vision will be very slow in all cases, and in many will never be complete. When blood is absent or has become absorbed from the area of the dilated pupil, the condition of the vitreous can be tested with the ophthalmoscope; with partial or slight hæmorrhage there will be fairly good reflection of light from the fundus, whilst in extensive bleeding no illumination of the fundus can be obtained.

Contusion with rupture of the sclera is always of a grave nature. There is not only a lacerated wound of this outer tunic of the globe, but its contents are necessarily much injured and disturbed. Healing of such wounds can hardly be expected without much inflammatory trouble, especially when the conjunctiva is also involved in the laceration. Only in cases where the rupture is slight and the conjunctival layer is intact, so as to form a barrier to the entrance of septic organisms, can

healing without inflammation be hoped for, and even then its probability is very remote. In all cases, therefore, the retention of the eye is fraught with the danger of inflammation in itself, and of causing sympathetic trouble in the other eye. The wounded eye should therefore be removed without delay.

When a foreign body is lodged within the eye it must be removed as soon as possible after the accident. If, owing to its position, it cannot be removed without destruction of the eye, the latter must be enucleated or eviscerated without delay. The only exception to this rule is in those cases in which a fine particle of steel or other material has become embedded within the substance of the crystalline lens; here the lens will afterwards probably become cataractous, and can then be removed with the foreign body inside it.

The earlier a case is seen after the injury, the more easy will it be to find and remove the foreign body. In the case of chips of iron or steel being present, and the wound recent, the use of the electro-magnet will sometimes draw the particle out along its path of entrance, or through an opening made by incision near the situation of the particle. This instrument (see fig. 50) is provided with ingenious nozzles of different sizes and shapes, which can be inserted through the wound in the direction of the metal.

When such a body has been some time in the eye, and the entrance-wound has healed, its exact position must be ascertained, and an incision made as near to it as possible, so that the nozzle of the electro-magnet can be introduced. When the particle is other than iron and steel, the magnet is, of course, of no avail, but extraction must be attempted by means of small forceps; these can be introduced into the wound in a closed condition, and so used as a probe or sound, and when the particle is felt they must be gently opened and the particle groped for.

In enlarging an incision, or in making any new incision for the removal of a foreign body, it is well to avoid wounding the ciliary body: the sclera may be incised behind this, or the cornea in front of it. When the particle is seen embedded in or adherent to the iris, it is best removed through an incision at or near the periphery of the cornea. If the electro-magnet fails to extract

it by introducing its nozzle through the wound thus made, it is well to proceed very cautiously in attempting its removal by means of small forceps. If the particle cannot be easily seized with the forceps and extracted from the eye at the first attempt, the iris will immediately bleed into the anterior chamber and so at once render it invisible through the cornea; in this case it is better not to grope for it again, but at once to seize that portion of the iris in which the particle is situated, draw it through the corneal wound, and perform iridectomy in such a way that the particle is included in the excised portion of the iris.

If by these or any more ingenious method the foreign body cannot be removed from the eye, then, with the one exception mentioned above, the sooner the eye is eviscerated or removed the better.

If there is not a foreign body in the eye it is often difficult,

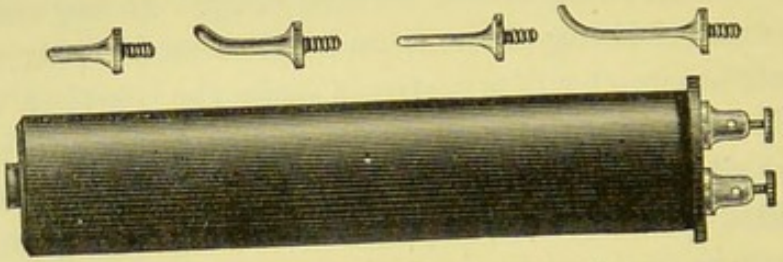


FIG. 50.—Snell's Electro-magnet.

even with great experience, to decide whether a wounded eye should be retained or sacrificed. When the wound is small and not involving the ciliary region, the tension of the globe is not greatly diminished, and the vision is still good, it is best to wait and watch the case, being prepared to enucleate the eye should unfavourable symptoms arise. The patient should be placed in bed, the wound carefully cleansed and disinfected with sublimate solution 1 in 5,000, atropine instilled to dilate the pupil, the eyes lightly bandaged and protected from light. If the iris is protruding, as might be the case in a sclero-corneal wound, it should be carefully excised, as in iridectomy; if the ciliary body or choroid lies in the wound, it should not be excised, otherwise the vitreous will escape. Sometimes a small suture may be introduced with advantage, either into the sclera or into the conjunctiva, immediately over the wound. Small wounds often heal without difficulty, but much depends

upon the introduction of septic matter into the eye, either at the time or after the injury. Occasionally a small wound near the edge of the cornea will remain patent beneath the conjunctiva, forming a continuous leakage from the anterior chamber (cystoid cicatrix).

Large wounds which cause collapse of the globe and prolapse of its contents, can give rise to no hesitation as to treatment; if allowed to remain, they are sure to become inflamed, to cause great and prolonged suffering, to terminate in blindness and disfigurement of the wounded eye, and to cause great danger of sympathetic inflammation in the other eye. They should, therefore, be eviscerated or excised without delay.

It is only in eyes which still retain vision, and are only moderately wounded, involving probably the ciliary region, that both the treatment and the prognosis become difficult and uncertain; the case must then be carefully treated in the manner mentioned above, and a daily examination made not only of the injured eye, but also of its fellow. Any inflammatory sign occurring in the wounded eye must be looked upon as a danger signal for this and for the opposite eye, and it must be remembered that when once the second eye has been overtaken by sympathetic inflammation it is too late for operative interference.

CHAPTER VI.

THE DISEASES OF THE IRIS, THE CILIARY BODY, AND THE CHOROID.

ANATOMY AND PHYSIOLOGY—IRITIS—CYCLITIS—IRIDO-CYCLITIS—CHOROIDITIS—IRIDO-CHOROIDITIS—SYMPATHETIC IRRITATION—SYMPATHETIC OPHTHALMITIS—INJURIES—TUMOURS—CONGENITAL DEFORMITIES—OPERATIONS—IRIDECTOMY—IRIDODESIS—CORELYSIS—IRIDOTOMY.

The Tunica Vasculosa or Uveal Tract.

Anatomy and Physiology.—This, the second tunic of the eye, is found immediately beneath the sclerotic. It consists of three parts which from before backwards are respectively called the iris, the ciliary body, and the choroid.

The Iris is the anterior part of the tunica vasculosa, which is suspended in front of the crystalline lens. It is the beautifully coloured and contractile membrane which is seen through the transparent cornea. By its circumference it is attached to the ligamentum pectinatum and to the ciliary body. At its centre is the aperture of the pupil. Its anterior surface is free, whilst the posterior surface rests by its pupillary edge against the capsule of the crystalline lens; an absence of this support causes the iris to be tremulous—*iridodonesis*.

On section of the iris we find from before backwards the following structures:

1. *The epithelioid membrane*, which is continuous with, and similar to, that on the back of Descemet's membrane.

2. *The substantia propria*, which consists of a stroma of connective tissue containing branching connective-tissue cells, many of which, in dark eyes, contain pigment-granules. Within this stroma are found muscular fibres, blood-vessels, lymphatic tissue, and nerves. *The muscular fibres* are of the unstriped variety, and consist of a flattened ring around the

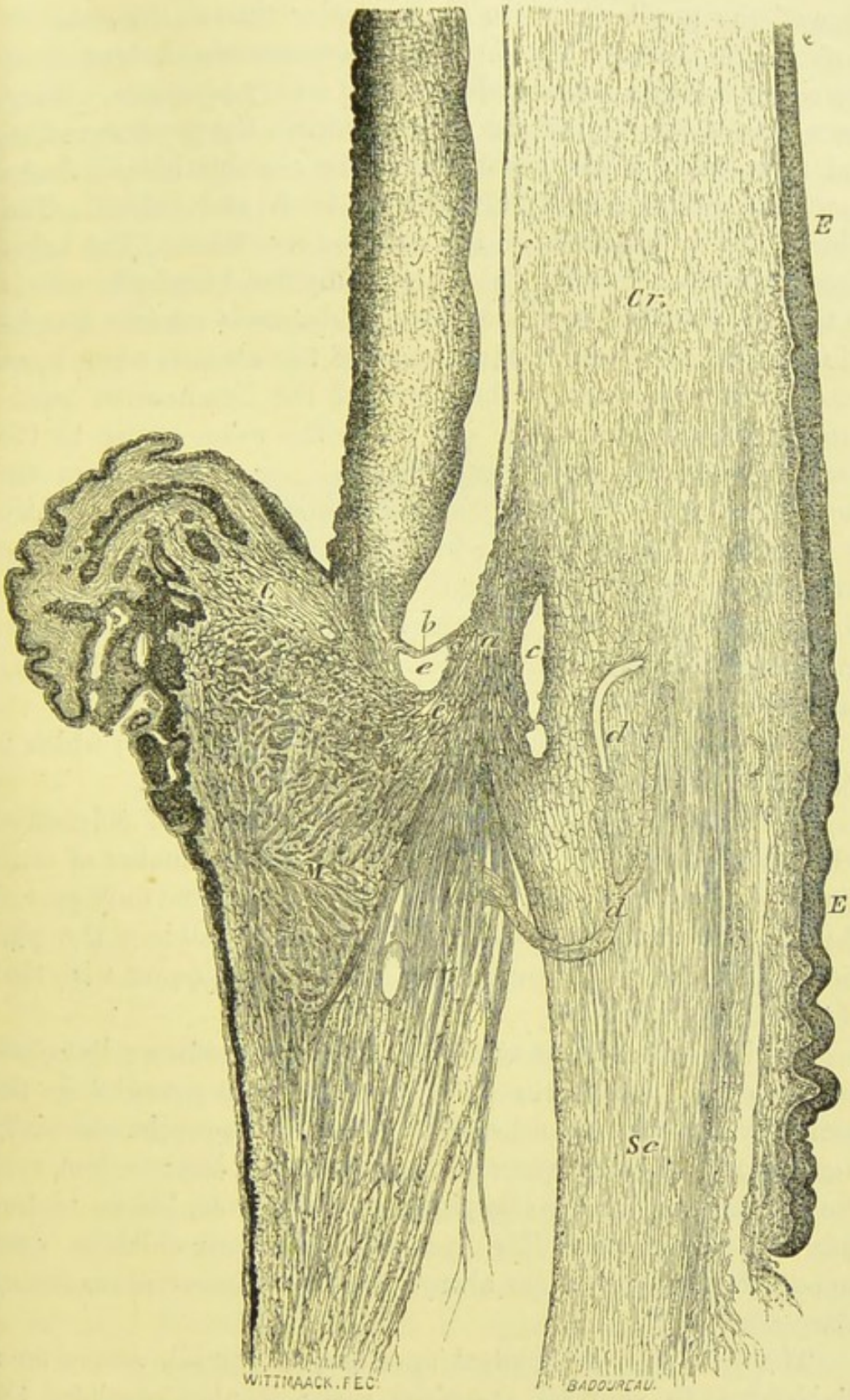


FIG. 51.—Section of the Ciliary Region. (After Waldeyer.)

a, cavernous tissue of the ligamentum pectinatum; *b*, prolongation of the iris; *c*, canal of Schlemm; *dd*, blood-vessels; *ee*, spaces of Fontana; *f*, Descemet's membrane; *I*, iris; *M*, ciliary muscle; *Cr*, cornea; *Sc*, sclerotic; *EE*, epithelium.

edge of the pupil nearer to the posterior than to the anterior surface (the *sphincter pupillæ*). The arteries are derived from the circulus iridis major and from the ciliary processes. They proceed in the middle of the stroma towards the pupillary edge, and there form a free anastomosis, the circulus iridis minor; they give off capillary networks in front and behind. The middle and outer coats of the arteries are thick. The veins accompany the arteries. There are no distinct lymphatic vessels in the iris, but the sheaths of the blood-vessels contain lymphatic sinuses, as also do the trabeculæ of the stroma, which open into the spaces between the fibres of the ligamentum pectinatum. The nerves of the iris follow the same course as the vessels; they are very numerous, and are derived from the short ciliary nerves coming from the ophthalmic ganglion, which is connected by its roots with the third nerve, the cervical sympathetic, and with the nasal branch of the ophthalmic division of the fifth nerve. The short ciliary nerves are, moreover, accompanied by the long ciliary nerves coming from the same nasal branch of the fifth nerve.

3. *A hyaline thin membrane* (membrana pigmenti) which is continuous with the lamina vitrea of the ciliary body.

4. *The uvea*, consisting of one or two layers of polyhedral cells, each containing an oval nucleus, and a number of dark brown pigment-granules. In blue eyes this is the only part of the iris containing pigment. In the eyes of albinos the pigment is absent even here. This layer is continuous with that of the ciliary body.

The iris in health presents a brilliant appearance; its colour in dark eyes is due to the presence of pigment-granules in the connective-tissue corpuscles of the substantia propria, especially those in the anterior layers of the iris (see fig. 52); in blue eyes the colour is not due to the pigment of the uvea, but to 'interference' phenomena. The eyes of newly born children, even among the dark races, are always blue, the pigmentation taking place after birth.

The iris, with its central aperture, the pupil, serves as a diaphragm to shut off marginal rays; it also regulates the amount of light entering the eye, and it acts as an auxiliary to accommodation. The size of the pupil depends upon the state

of contraction of the two antagonistic sets of muscular fibres, the sphincter and dilatator pupillæ.

The mobility of the pupil should be examined in every patient; its action to direct and consensual light reflex, its reflex dilatation to cutaneous irritation, and its reaction to accommodation, should be tested according to the method described in the chapter on Diseases of the Ocular Muscles.

The nervous mechanism of the pupil is of a peculiar and complex nature. *Contraction of the pupil occurs*: (1) When the retina is stimulated, as when light falls upon the retina:

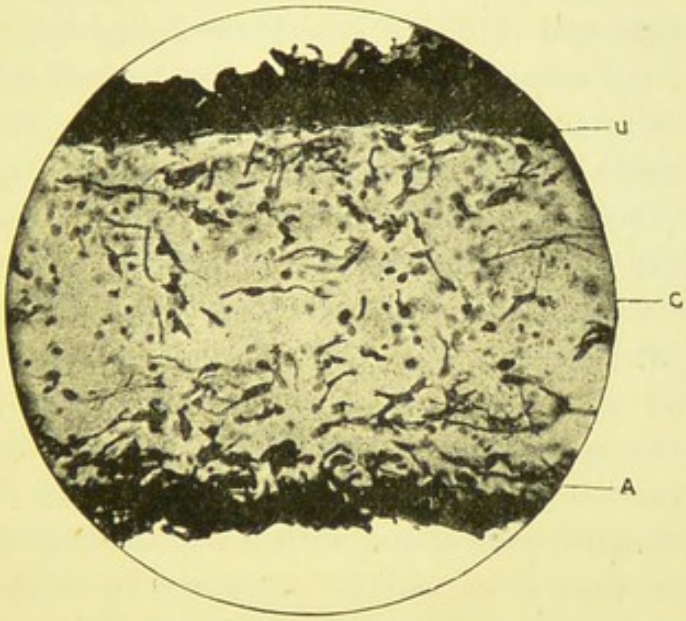


FIG. 52.—Section of Normal Iris. (Photomicrograph × 300.)
A, anterior surface; C, connective-tissue stroma; U, uvea.

the brighter the light the greater the contraction. (2) When the optic nerve is stimulated by other agents, as electricity. (3) When the eyes are accommodated for near vision. (4) In the early stages of poisoning by chloroform, alcohol, &c.; and in nearly all stages of poisoning by morphia, eserine, and some other drugs. (5) In deep sleep. (6) After the local application of eserine and other myotics. *Dilatation of the pupil occurs*: (1) When the stimulus of light is withdrawn from the retina, as by passing from a bright into a dim light. (2) When the eye is adjusted for distant vision. (3) During dyspnœa, during powerful irritation of the sensory nerves, during violent muscular efforts, in the later stages of poisoning by chloroform,

and in all stages of poisoning by atropine and certain other drugs. (4) After the local action of atropine and other mydriatics.

'The pupil may be considered to be under the dominion of two antagonistic mechanisms: one a contracting mechanism, reflex in nature, the third nerve serving as the efferent, and the optic as the afferent tract; the other a dilating mechanism, apparently tonic in nature, but subject to augmentation from various causes, and of this the cervical sympathetic is the efferent channel. Hence, when the optic or third nerve is divided, not only does contraction of the pupil cease to be manifest, but active dilatation occurs, on account of the tonic dilating influence of the sympathetic being left free to work. When, on the other hand, the sympathetic is divided, this tonic influence falls away, and contraction results. When the optic or third nerve is stimulated, the dilating effect of the sympathetic is overcome, and contraction results; and when the sympathetic is stimulated, any contracting influence of the third nerve which may be present is overcome, and dilatation ensues' (M. Foster).

Further considerations, however, show that the matter is still more complex than this. When eserine is applied to the eye, contraction of the pupil is caused whether the third nerve has been divided or not, and with a strong dose the contraction is so great that it cannot be overcome by stimulation of the sympathetic. From these and other facts it is evident that this myotic acts either directly upon the plain muscular fibres of the iris, or upon some local mechanism which is supposed to exist either in the iris itself or in the choroid, where, indeed, ganglionic cells are abundant.

With regard to the contraction of the pupils, which takes place when the eyes are accommodated for near vision, and turned inwards (the two actions being closely allied, since the eyes converge to see near objects), and the return to the more dilated condition, when the eyes return to rest and regain the accommodation for distant objects; these actions are explained by what are called 'associated movements.' Two movements are said to be 'associated' when the special central nervous mechanism employed in carrying out the one act is so connected with that employed in carrying out the other, that when

we set the one mechanism in action we unintentionally set the other in action also.

The ciliary body is that part of the tunica vasculosa which extends backwards from the base of the iris to the anterior part of the choroid (see fig. 51). Anatomically it consists of two parts, an anterior thick portion, which supports the ciliary processes, *pars plicata*, and a posterior portion devoid of processes, *pars non-plicata*, which gradually thins off into the choroid. The ciliary processes are composed of a connective-tissue stroma, similar to that of the iris and continuous with it, limited externally by the ciliary muscle. Lining them, as well as the remainder of the ciliary body, are two layers of cells separated from the underlying connective tissue by the *lamina vitrea*. The outer layer is pigmented and continuous with the pigmentary epithelium of the retina behind and with the uvea on the posterior surface of the iris in front. This layer of cells, from the pupillary margin in front, to the edge of the optic disc behind, is sometimes called *the uveal tract*. The inner layer devoid of pigment-granules is the sole representative of the remaining layers of the retina in front of the ora serrata, and is called the *pars ciliaris retinæ*; it consists of two kinds of cells, one set being cuboidal, granular and with prominent nucleus; the other set are extremely fine and elongated so as to form slender fibrils which unite together and aid in the formation of the suspensory ligament (fig. 53). Secretory tubular glands have been described and demonstrated by Mr. Treacher Collins.[1] They exist for the greater part at the junction of the plicated and non-plicated portions of the ciliary body, and to them Mr Collins attributes the secretion of the natural intra-ocular fluids. The connective tissue between the bases of the processes and the ciliary muscle contains the larger vessels derived from the circulus iridis major (p. 159), which distribute small arterioles to each of the ciliary processes: these break up into a capillary network, from which an afferent vessel passes out. These veins convey the blood backwards to the venæ vorticosæ.

The ciliary muscle (Bowman) arises from the fibres of the ligamentum pectinatum opposite to the sclero-corneal junction;

[1] *Trans. Ophth. Soc.* vol. xi. p. 55.

from this origin the greater part of its fibres (meridional) pass directly backwards to be inserted into the choroid. Other fasciculi (oblique) pass inwards to the ciliary processes; these run divergingly, and frequently anastomose with one another; having reached the inner side they become circular. Others appear to pass in a direction almost circular (Müller's annular muscle).

In hypermetropes this annular muscle is more developed than in the emmetropic eye. In myopes, on the contrary, the

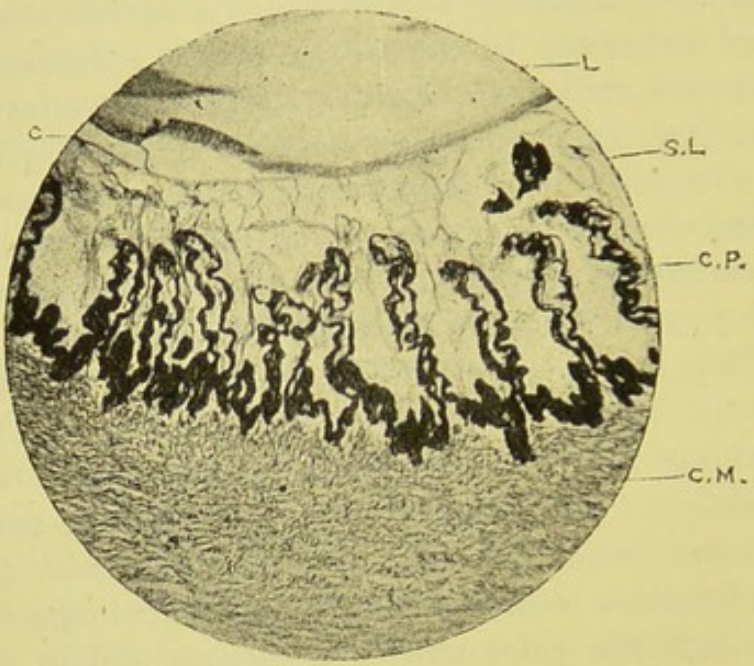


FIG. 53.—Coronal Section of Ciliary Region. (Photomicrograph × 75.)
C, capsule of lens; L, lens; S.L, suspensory ligament; C.P, ciliary process; C.M, ciliary muscle.

circular fasciculi are feebly developed, the meridional fibres constituting nearly all the muscle (A. Iwanoff).

The fibres are of the unstriped variety; the muscle possesses a network of capillaries and a plexus of non-medullated nerve-fibres, with numerous ganglion cells.

(For the action of the muscle, see Refraction.)

Between the ciliary muscle and the sclerotic coat is a *lymph space* continuous with that between the lamina suprachoroidea and the lamina fusca, and limited anteriorly by the attachment of the ciliary muscle (see fig. 51). It is a common seat for inflammatory exudations or hæmorrhage in cyclitic troubles.

The choroid is the posterior part of the tunica vasculosa, which extends from the ciliary body to the optic disc, and lies

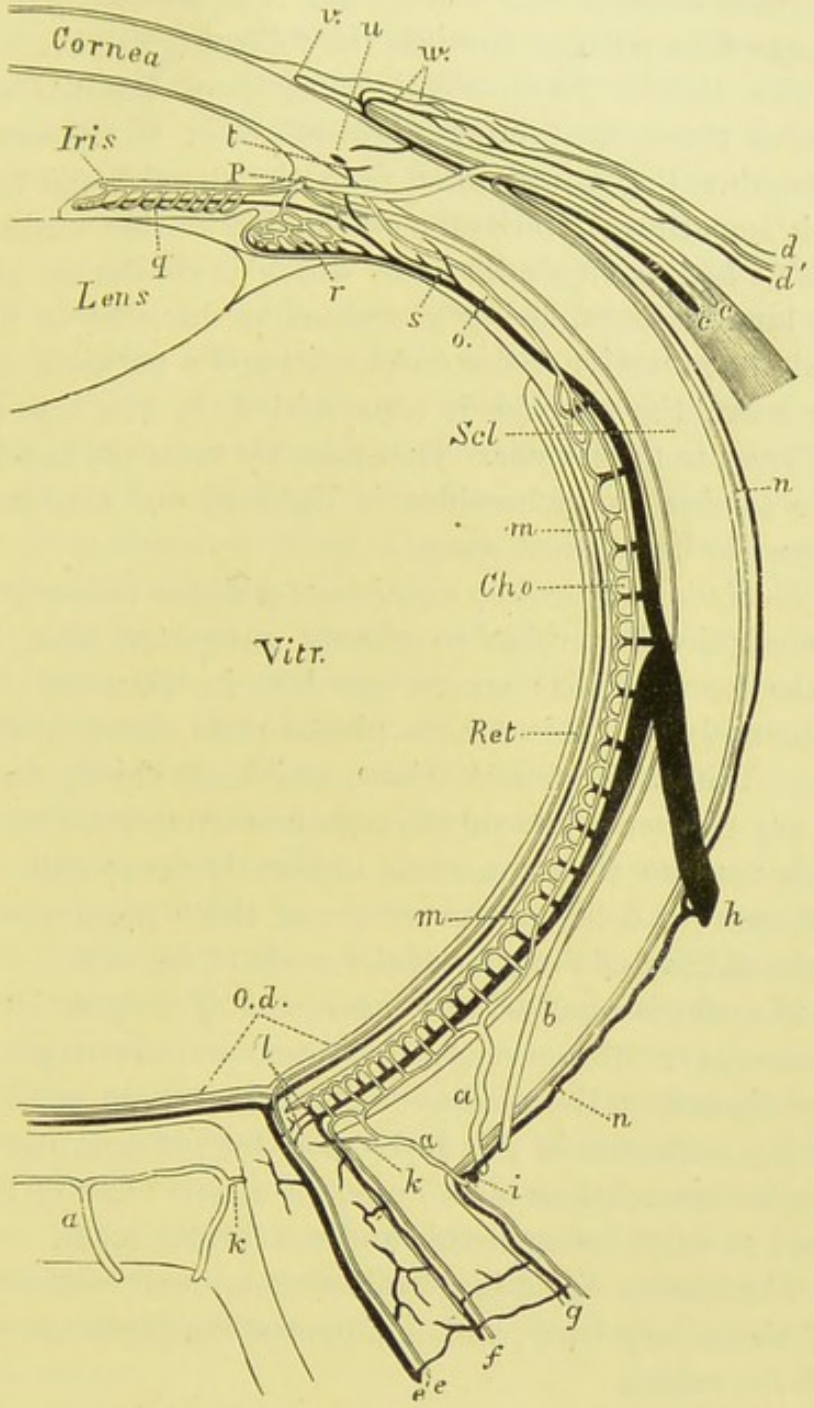


FIG. 54.—Diagrammatic Representation of the Course of the Vessels in the Eye. Horizontal Section. (After Leber.) The veins are represented black; the arteries clear.

a, arteriæ ciliares posteriores breves; *b*, arteriæ ciliares posteriores longæ; *c'c*, arteriæ et venæ ciliares anteriores; *dd'*, arteriæ et venæ conjunctivales posteriores; *e'e*, arteriæ et venæ centrales retinæ; *f*, vessels of the internal, and *g*, of the external optic sheath; *h*, vena vorticosa; *i*, venæ ciliares posteriores breves; *k*, branch of the posterior short ciliary artery to the optic nerve; *l*, anastomoses of the choroidal vessels with those of the optic nerve; *m*, choriocapillaris; *n*, episcleral branches; *o*, arteria recurrens choroidalis; *p*, circulus arteriosus iridis major; *q*, vessels of iris; *r*, of the ciliary processes; *s*, branch to the vena vorticalis from the ciliary muscle; *u*, circulus venosus; *v*, marginal loop plexus of the cornea; *w*, arteria et vena conjunctivalis anterior.

between the sclerotic and the retina. On microscopic section, it presents from without inwards the following parts:

1. *The lamina fusca.*—This consists of lamellæ of loose connective tissue containing pigment-cells; it adheres to the sclerotic when that is separated from the choroid, and from this fact it is sometimes described as belonging to that tunic.

2. *The lamina suprachoroidea*, which is similar in structure to the lamina fusca, being composed of lamellæ of branched pigmented connective-tissue corpuscles and a network of elastic tissue; when the choroid is separated from the sclerotic this part adheres to the former. The space between the lamina fusca and the lamina suprachoroidea is lined by endothelium and is considered to be a *lymph space.*

3. *The lamina vasculosa* consists of a dense network of large intercommunicating veins so closely connected that in some parts the intervascular spaces are less in diameter than the veins themselves. This venous plexus ends abruptly at the ora serrata. Within the fenestrations, which are chiefly fusiform in shape, are pigmented connective-tissue corpuscles, the presence of which renders this membrane uniformly dense and reflective in most eyes; a deficiency or excess of these pigment-cells will cause the outline of the choroidal vessels to be seen.

4. *The chorio-capillaris* or *membrane of Ruysch* is a reticulated vascular membrane of closely intercommunicating capillaries of large diameter; the meshes of this network are small. There are no pigment-cells in this layer, and few, if any, round cells. A delicate structureless membrane, *the elastic layer of Sattler*, is supposed to exist between this and the former layer.

5. *The lamina vitrea* is a hyaline membrane continuous with that of the ciliary body, which supports the pigmentary epithelium of the retina.

The blood-supply of the tunica vasculosa is very free (see fig. 54), and is divided into two distinct regions, the posterior part or choroid being supplied by the *short posterior ciliary* arteries, whilst the ciliary body and the iris are supplied by branches from the *long posterior ciliary* and the *anterior ciliary arteries*. *The short posterior ciliary arteries*, ten or twelve in number, pierce the sclerotic close to the optic nerve, passing through the lamina fusca into the deeper part of the lamina

suprachoroidea; they divide dichotomously, and ultimately pass into the capillaries of the chorio-capillaris. Except in the region of the optic nerve, where a circular arterial anastomosis exists around the disc, the branches do not anastomose much with one another. Anteriorly they receive a few anastomotic communications from the ciliary region.

The long posterior ciliary arteries, two in number, pierce the sclerotic posteriorly, and pass forwards between this and the choroid as far as the ciliary body. They give off no branches until they arrive at the ciliary region. Having reached this, they give branches to the ciliary muscle, and then, uniting with branches from the anterior ciliaries, which have pierced the sclerotic from the front, they take a circular direction and form the circulus iridis major.

The anterior ciliary arteries, about five in number, are supplied from the muscular and lachrymal branches of the ophthalmic artery; they pierce the sclerotic near the margin of the cornea, and then divide into branches to the ciliary muscle and to the circulus iridis major above mentioned.

The circulus iridis major gives off branches to the ciliary processes, which divide up into numberless fine branches. It also gives branches to the iris, which pass radially towards the pupillary margin, where they form an anastomotic ring, *the circulus iridis minor*.

The veins of the tunica vasculosa are somewhat different in their mode of termination to that of the arteries. Thus the anterior ciliary veins are quite rudimentary, and the blood from the veins of the iris and ciliary region is all returned to the choroidal veins. In the region of the canal of Schlemm there is a venous plexus, which also sends its blood to the choroidal veins.

The veins of the choroid anastomose very freely with one another; they do not accompany the posterior short ciliary arteries, but are arranged in curves (venæ vorticosæ) as they converge to about four principal trunks; these pierce the sclerotic very obliquely about half-way between the optic nerve and the cornea to join the ophthalmic vein (*h*, fig. 54).

The function of the tunica vasculosa is of great importance. In the first place there is a slight anastomosis between the

vessels of the choroid at the edge of the optic disc and those of the optic nerve at the same place, so that these may have some influence in the nutrition of the optic nerve and retina. Secondly, the capillary layers of the choroid, the chorio-capillaris, and its corresponding parts in the ciliary processes and in the iris, are of great importance in the general nutrition of the eye, and in the regulation of intra-ocular tension. Then the chorio-capillaris undoubtedly supplies nutrition and warmth to the *outer layers of the retina*; in conjunction with the ciliary processes it also supplies nourishment to the vitreous. The ciliary processes, by their proximity to the edge of the lens, are considered to be the chief agents of nutrition to that body (Brailey).

The aqueous humour is secreted by the ciliary processes. The course of the circulation of the aqueous humour will be presently considered under the lymphatic system of the eye.

The ciliary nerves, about fifteen in number, are derived from the ophthalmic ganglion and from the nasal branch of the fifth nerve. They pierce the sclerotic near the optic nerve entrance; passing forwards between this tunic and choroid they send branches to the latter, and to the ciliary body, iris, and cornea.

The lymphatics of the eye.—Schwalbe [1] has shown that there exist in the eye several spaces in which lymph is formed, and from which it is discharged in three directions. These he classifies into an anterior and two posterior systems.

The anterior lymphatic system comprises the canal of Petit, the aqueous chamber, the spaces of Fontana, the canal of Schlemm, and the venous or lymphatic plexus in connection with this canal. The lymph secreted by the ciliary processes travels to the aqueous chamber by three channels; a large proportion passes to the vitreous humour and the canal of Petit, and thence through the suspensory ligament to the aqueous chamber, then forwards through the pupil; another portion passes directly into the aqueous chamber, and then forwards through the pupil; a third current takes place from the ciliary processes through the base of the iris into the periphery of the aqueous chamber. The *aqueous humour* thus formed leaves the aqueous chamber at the angle between the iris and the cornea by passing through the meshwork of the ligamentum pectinatum (spaces of Fontana);

[1] Stricker's *Handbook of Histology*.

it then reaches the canal of Schlemm, where there exists a system of valves through which the aqueous passes directly into the plexus of veins in its immediate vicinity. Having thus reached the blood-current, it is conveyed to the choroidal veins.

The posterior lymphatic spaces are two in number—viz. those of the choroid and the sclerotic, and those of the retina and optic nerve. The first of these has already been mentioned as existing between the lamina fusca and lamina suprachoroidea; this space communicates, by means of perivascular sheaths surrounding the venæ vorticosæ, with the lymph space within the capsule of Tenon, which, as we have seen, extends along the outside of the optic nerve, through the cranium, and into the lymphatics of the neck.

The lymphatics of the retina form sheaths to the blood-vessels, and so pass to the optic nerve. The optic nerve also possesses another lymph space between its pial and dural sheaths, *the intersheath space*, which communicates posteriorly with the sub-dural cavity, and terminates anteriorly at the lamina cribrosa.

Congestion of the iris attends many local inflammatory changes, as purulent ophthalmia, severe catarrhal conjunctivitis, and other severe forms of conjunctival inflammation; keratitis, especially if due to a foreign body deeply embedded in the substance of the cornea; other forms of injury; also after intra-ocular operations, as iridectomy, cataract extraction, &c.; and since it is the first stage of inflammation, its early recognition, combined with prompt treatment, will often cut short an impending attack of acute plastic iritis. It is characterised by contraction and sluggish action of the pupil, slight discoloration of the iris with indistinctness of its reticulum; the outline of the pupil is clear, the media are not hazy, and the pupil dilates fully and regularly under a mydriatic. There is always injection of the circumcorneal zone. The *treatment* mainly consists in local depletion by leeches and the instillation of atropine drops.

Iritis.—*Symptoms.*—The different forms of iritis have many signs, subjective and objective, common to them all; they are as follows: 1. *The mobility of the iris is diminished.* In all cases of inflammation of the iris, the pupil will be found to move

less actively than in health; in some cases its movements are sluggish, in others it is quite inactive.

2. *Vision is impaired.* The normal eye, when emmetropic, is able to read No. 6 of Snellen's test-types at six mètres distance ($\frac{6}{6}$), but in iritis this will nearly always be found to be impossible. The patient will only be able to see the larger types, $\frac{6}{60}$ or $\frac{6}{36}$, rarely any smaller.

3. *The colour of the iris is altered.* This change is sometimes very slight, and liable to escape notice, but by a careful examination with oblique focal illumination, there will nearly always be found a change in the colour of the tissue surrounding the edge of the pupil. In many cases this is very marked, the blue or grey iris becoming of a yellowish-green tint, whilst the dark brown colour assumes a brownish red, or rust colour. Besides this, there is generally a dull muddy appearance of the tissue of the iris.

4. *The blood-vessels immediately surrounding the cornea are injected.* These are always seen as a pink, or deep red ring, whenever iritis is present (see fig. 8, opposite p. 100).

5. *Pain* may be entirely absent, or may exist in various degrees of severity within the eye, and in the surrounding temporal, frontal, and malar regions. It is often associated with photophobia and lachrymation.

Varieties and Pathology:—

Acute iritis, serous, plastic, and suppurative.

Chronic iritis, simple and tubercular.

1. **Iritis serosa** (keratitis punctata, descemetitis, aquocapsulitis).—This affection is recognised by a *sluggish, somewhat dilated, pupil*, by *raised tension*, by a *deepened anterior chamber*, and by the presence of *keratitis punctata*. The iris becomes lustreless and rather muddy in appearance; it evinces but little tendency to the formation of plastic exudations. There is slight injection of the circumcorneal zone, rarely very marked. The aqueous humour is turbid and distends the anterior chamber; the cornea presents a hazy appearance at its lower part. Upon examining the latter by the oblique focal illumination, or with the ophthalmoscope, small dots of opacity are seen on the back of that membrane—*keratitis punctata*—the microscopic appearance of which is represented in fig. 34, p. 99. These dots may be

irregularly scattered or, as is more often the case, may occupy a triangular area, the apex of which is opposite the pupil and the base at the periphery of the cornea, either below or at one side (fig. 5, opposite p. 100).

Treacher Collins[1] considers that these cells aggregated on the back of Descemet's membrane are derived from the ciliary glands, the cells of which have proliferated from catarrhal inflammation, and, being thrown off, are carried by the lymph-stream through the pupil to the back of the cornea. If such be the case—and there appears to be no reason to doubt it—this affection cannot any longer be considered an iritis *per se*, but a primary catarrhal cyclitis, or, as Mr. Priestley Smith suggests, 'a serous cyclitis.' However, other observers still support the theory that these cells are due to a hyperplasia of the epithelial elements lining Descemet's membrane.

Since cyclitis is an invariable accompaniment of this affection, there is always found a considerable cellular exudation into the substance of the ciliary body. At the iritic angle it is usually most marked, the fibres of the ligamentum pectinatum iridis are completely obliterated by cells, and the spaces of Fontana become blocked. This mechanical obstruction, together with hypersecretion of lymph from the ciliary body, are sufficient causes to account for the increase of tension. Glaucomatous cupping of the disc, with considerable impairment of vision, may follow.

2. **Iritis plastica.**—Under this head may be placed a large and varied class of cases, in all of which, however, we find a tendency to *plastic exudation*, to *contraction and sluggish action of the pupil*, and to *irregular dilatation under a mydriatic*. The change in colour of the iris is often very marked, especially if the natural colour be blue; and, from the turbidity of the aqueous and the exudation within and upon its surface, the iris loses its natural brilliancy and assumes a muddy and lustreless appearance. The exudation of lymph occurs on the back as well as on the front of this membrane, and occasionally fills the pupillary area; the irregular dilatation of the pupil upon instilling atropine in a recent attack of iritis is due to *lymph adhesions* between the iris and lens capsule, which form *temporary posterior synechiæ*.

[1] *Trans. Ophth. Soc.* vol. xi. p. 55.

The outline of the pupil in all cases of plastic iritis becomes blurred and indistinct (see fig. 8, opposite p. 100.) There are different varieties of plastic iritis, classified according to their cause as Syphilitic Iritis, Rheumatic Iritis, &c.

Syphilitic iritis comes on as a secondary symptom, as a rule within nine months after the acquirement of the initial lesion, generally appearing a few weeks after the occurrence of the rash; it is exceedingly rare after the second year. It differs from other forms of plastic iritis in the large amount of lymph which is thrown out, and in the rapidity with which this becomes organised, causing marked change in the colour of the iris, especially around the edge of the pupil, and extensive adhesions. It also shows no tendency to recur when once it is cured. Gummatous nodules are sometimes seen, and occur in those rare forms of iritis which appear late in the second year of syphilis. Yellowish-red nodules are formed near the pupillary margin during the attacks of inflammation—*gummatous iritis*; they subside and entirely disappear under treatment. Pain and conjunctival injection are often comparatively insignificant.

Rheumatic iritis is most common in the chronic forms of rheumatism. It is attended with greater pain and conjunctival injection than the syphilitic form. The plastic exudation, however, is less; there is consequently less change of colour in the iris, and the adhesions are less extensive and form less rapidly. It shows great tendency to relapse.

The minute anatomical changes consist in general vascular engorgement, with a rapid cellular exudation into the whole thickness of the iris, so that its connective-tissue stroma is densely infiltrated with migratory cells. Only a few cells can be seen in a healthy membrane; in iritis, the interstices of the iris are crowded with them (compare fig. 55 with fig. 52). Besides the leucocytes, many red corpuscles escape into the connective tissue. Inflammatory lymph is deposited on the back of the uvea, and coagulated lymph often occupies the lower part of the anterior chamber. Fig. 55 is a photograph of a section of an acutely inflamed iris with plastic exudation.

Plastic iritis differs markedly from serous iritis, in that the ciliary body is rarely much, if at all, inflamed. Unless the pupil is dilated by atropine, or some other mydriatic, this lymph

becomes organised, and causes a *permanent* **posterior synechia,** or a *fibrous* adhesion between the back of the iris and the capsule of the lens (see fig. 56). This synechia may be partial or complete; when partial, there may be one or many points of attachment, so that when atropine is used the unattached portion of the iris is drawn out, whilst the attached portion remains in position, giving the pupil an irregular outline, which varies considerably in different cases (see fig. 10, opposite p. 100). When the whole of the edge of the pupil is adherent to the capsule of the lens, so that no fluid can pass from behind through its aperture, the

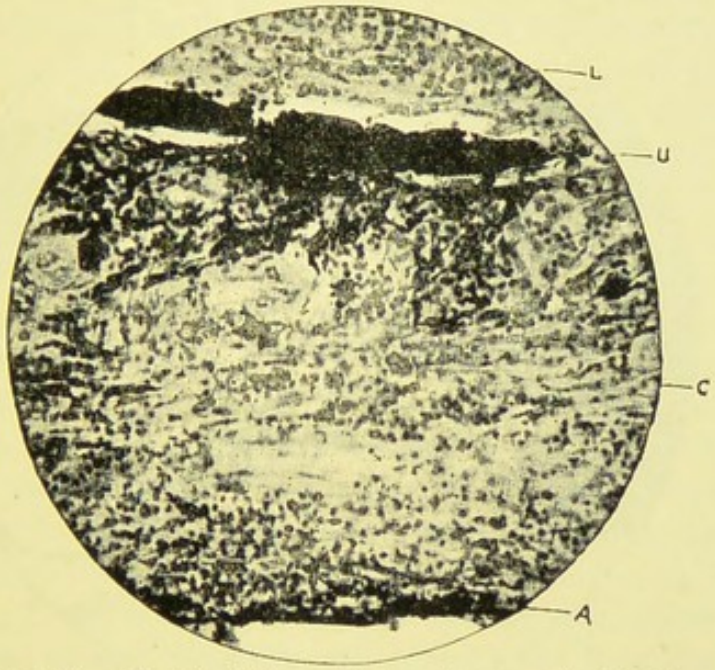


FIG. 55.—Plastic Iritis. (Photomicrograph × 300.)
L, lymph exudation on the back of the uveal pigment (U); C, connective-tissue stroma infiltrated with leucocytes; A, anterior surface.

condition is called **total posterior synechia**, or **exclusion of the pupil.** It not unfrequently happens in severe plastic iritis that lymph is also thrown out, so as to occupy the area of the pupil, there becoming organised into an opaque persistent membrane, which may be perforated by one or more small apertures. This condition is termed **occlusion of the pupil.**

In cases of iritis following penetrating wounds, and perforating ulcers of the cornea, the escape of the aqueous having allowed the iris to come into contact with the cornea, an adhesion—**anterior synechia**—often takes place between the iris and cornea.

3. **Iritis suppurativa** is characterised by marked and rapid

changes in the iris. The pupil is contracted, and either sluggish or immovable. The tissue of the iris is swollen, and its colour changed to a muddy green or brownish-yellow. The aqueous humour is at first slightly turbid, but before long there is a collection of yellowish puro-lymph at the bottom of the anterior chamber, which may increase so much as to occupy the greater part of that cavity. Suppurative iritis is seldom confined to the tissue of the iris, but is usually either derived from or extends to the surrounding tissues, as the cornea, the

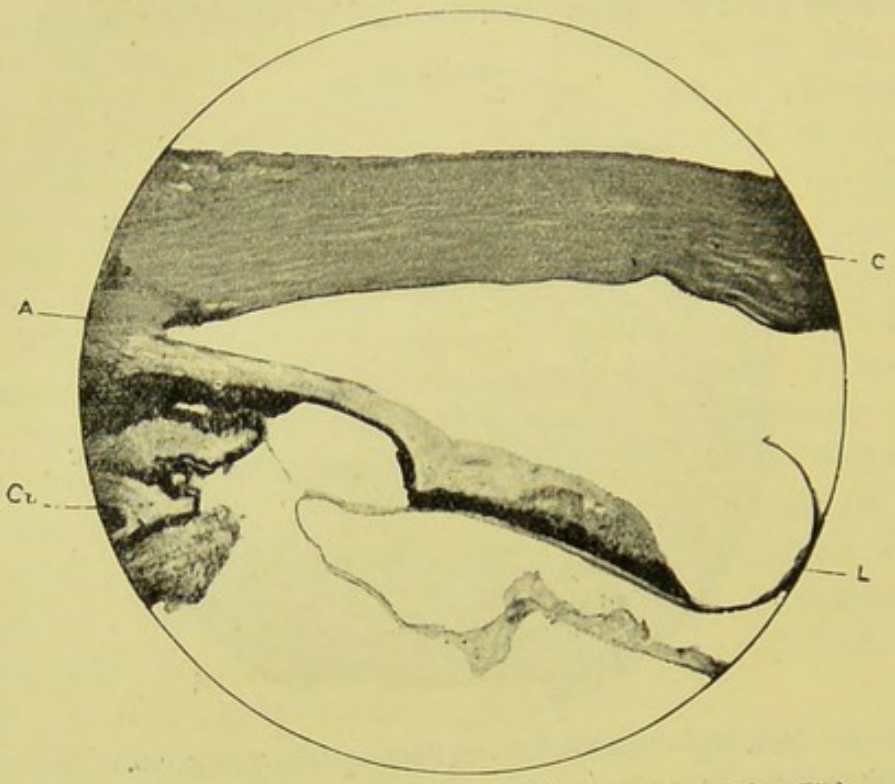


FIG. 56.—Posterior Synechia. (Photomicrograph × 75.)
C, cornea; L, lens capsule separated from lens in preparation, with iris attached; *Ci*, ciliary body; A, iritic angle.

ciliary body, the choroid, and the vitreous (see Panophthalmitis). When not due to injury, it is usually associated with a low state of health.

4. **Iritis chronica simplex.**—The acute symptoms of plastic iritis will sometimes subside without complete resolution, even under the most judicious general and local treatment. A persistent slight circumcorneal injection remains, with photophobia, impaired vision, and the presence of muscæ volitantes. The media do not clear up readily, and a dull aching pain persists in the eye. This condition may last some weeks, and is essentially

a subsidence of the acute into a chronic form of iritis. A similar form of iritis, without the primary acute stage, is apt to follow cataract extraction, the iris being slowly dragged upwards to the cicatrix without any appreciable evidence of inflammation—*quiet iritis*.

Iritis tuberculosa.—A form of iritis, which is essentially chronic, and which differs chiefly in this respect from all other varieties, is occasionally seen, though, from the rarity of its occurrence, it is liable to be overlooked in its early stages. The pupil is usually contracted and immobile. The iris is at first nodulated on its surface, but eventually, from its gradual increase in thickness, it fills the anterior chamber and becomes flush with the posterior surface of the cornea. Its colour is a dull brick-red, mottled with grey, and presents an appearance of being very vascular. The pain and circumcorneal injection are not very marked at first, though in the later stages, owing to the supervention of secondary glaucoma, the pain becomes intense and persistent, in spite of all palliative measures ; chemosis and intense circumcorneal injection accompany this increase of tension. It usually occurs in young subjects. The diagnosis is determined by the chronicity of the affection, by the characteristic appearance of the iris, and by its resistance to all ordinary treatment for iritis. Upon making an antero-posterior section of the excised eye, the tubercular appearance of the iris is most striking. It fills the whole of the anterior chamber and moulds itself to the shape of that cavity, becoming adherent to the cornea in front and lens behind. It presents to the naked eye the appearance of small white nodules, massed together and interrupted here and there by the disturbed uveal pigment, giving the growth the resemblance of marble, just as is seen in tubercular lung. Microscopically, these nodules present the characteristic features of miliary tubercle, central giant-cells, epithelioid cells, and small round cells. They are non-vascular, though the vessels between them are considerably enlarged and numerous. The ciliary body is usually involved, and the uveal pigment is so interrupted that it would be difficult to believe from the appearance that it was ever a continuous tract. The presence of the tubercle bacillus has in many instances been demonstrated in this affection.

Iritis granulosa vel papulosa.—This is an equally rare form of iritic inflammation, and is only worthy of mention to exclude the possible error of mistaking it for tubercular iritis. Semitranslucent gelatinous-looking granules of a pale fawn colour appear on the front of the iris, varying in size from ·5 mm. to 2 or 3 mm. in diameter.

They remain discrete, and disappear in a week or fortnight's time under the ordinary treatment for iritis. The few cases that have come under my notice occurred during attacks of serous iritis. Many authors designate this affection 'granuloma of iris,' classifying it under tumours; others place it under the heading of tubercular iritis, though its rapid subsidence under treatment without loss of iritic tissue, and the usual absence of collateral evidence of tubercle, justify its exclusion from that class.

Causes of iritis.—In many cases of either serous or plastic iritis it is quite impossible to trace any cause whatever.

Plastic iritis may be brought about by some constitutional taint, as syphilis, rheumatism, gout, or even in rare instances by diabetes. It occurs sometimes during an attack of one of the exanthemata. Injuries or operations, as iridectomy, cataract extraction, or needling a lens or opaque capsule, may start an attack of acute plastic iritis. It may come as a secondary trouble following purulent ophthalmia, severe corneal ulceration, interstitial keratitis, choroiditis, &c. (secondary iritis). Plastic iritis is liable to occur in those suffering from gonorrhœal rheumatism.

Serous irido-cyclitis may be due to syphilis. It is the form of inflammation assumed in sympathetic ophthalmitis. This form may at any time take on a plastic nature.

Suppurative iritis is in the majority of instances, if not in all, due to the entrance of septic material into the interior of the eyeball. It may follow penetrating wounds of the cornea, either accidental or operative, and suppurating corneal ulcers, especially those due to purulent ophthalmia. A low state of health is a powerful predisposing cause. A common and typical example may be cited of a mother, suckling her child twelve, fifteen, or more months old, receiving a scratch on the cornea from the child's finger-nail. A septic ulcer of the cornea ensues, followed by suppurative iritis, panophthalmitis, and complete destruction of the eyeball. Certain other causes, more uncommon, may be mentioned, as variola, puerperal fever, pyæmia, and ulcerative endocarditis; the majority of these act by metastasis.

Tubercular iritis is dependent upon the entrance of the infective bacillus into the general system, the iris forming in such cases a suitable nidus for its development. *Granular iritis* is in

many instances traceable to syphilis, but is quite distinct from gumma of the iris.

Iritis is more common in adults than in young subjects. When observed in children under ten years of age, it is almost invariably due to an injury, to inflammation or ulcer of the cornea, or to inherited syphilis. It may even occur *in utero*.

The *complications* that may arise during an attack of iritis are not many, though important. *Synechiæ*, anterior and posterior, may occur: the former are almost invariably the result of a perforating wound or ulcer of the cornea—in rare instances they may be due to tubercular or gummatous deposits on the front of the iris; the latter (posterior synechiæ) may arise from not dilating the pupil early in an attack of plastic iritis: exclusion and occlusion are the more serious forms. Extension of inflammation, *cyclitis* or *choroiditis*, may supervene. The former, as has already been stated, always exists in conjunction with serous iritis. In suppurative iritis, cyclitis and choroiditis, as a rule, exist; in plastic iritis they are exceptional complications. *Secondary glaucoma* is liable to occur during an attack of serous iritis, or in cases of total posterior synechia. Lastly, the inflammation may lapse into *chronic iritis*.

The *prognosis* of iritis, if seen early, is, in the majority of instances, good. Syphilitic iritis almost invariably subsides under judicious treatment without much, if any, deterioration in vision. Rheumatic iritis is less amenable to treatment, and liable to recur; in fact, this is its chief characteristic feature. Extensive synechiæ, especially exclusion or occlusion of the pupil, are grave conditions, and liable to be complicated with secondary glaucoma; the latter (occlusion) is attended with complete loss of vision save perception of light. Operative measures in such cases are alone attended with any success; the result may be very decided, or, on the other hand, if the condition has existed for years, much improvement cannot be entertained. Should the tension be subnormal, operative treatment is contra-indicated. Serous irido-cyclitis, if not due to sympathetic trouble, subsides fairly readily, and with favourable results, though unrelieved tension may be the cause of glaucoma cupping, with atrophy of the optic disc, attended with partial or complete loss of sight.

Sympathetic irido-cyclitis and tubercular iritis are most serious; in the former, little hope of sight can be hoped for, and in the latter enucleation is imperative. Suppurative iritis rarely exists as a local affection, and consequently the prognosis in these cases is also unfavourable.

The *treatment* of iritis depends to a certain extent upon the cause and kind to be dealt with. There are, however, certain important points in all cases which require strict attention; they are as follows:

1. To dilate the pupil.
2. To relieve pain and congestion.
3. To treat any constitutional dyscrasia, and attend to the general health.
4. To subdue any increase in the intra-ocular tension.
5. To combat complications and sequelæ.

1. *Dilatation of the pupil* is of paramount importance, and should be done immediately the condition is recognised. The object of this is to prevent the formation of plastic adhesions to the lens or to break them down if recent, to keep the inflamed iris at rest by paralysing the sphincter pupillæ, and, by contracting the iritic blood-vessels, to diminish the amount of plastic exudation. The best mydriatic is undoubtedly **atropine sulphate**, and should be used in the form of drops (1 per cent. solution) instilled into the palpebral sac every three or four hours, or as an ointment (F. 35) introduced between the lids. This causes the widest possible dilatation of the pupil, and, by keeping the pupillary edge of the iris away from the capsule of the lens, prevents the formation of posterior synechiæ. If adhesions have already formed and are recent, it is a good plan to use atropine every hour for six consecutive hours; this treatment is likely to break them down, leaving perhaps a few dots, or a ring of pigmented lymph upon the capsule, which, however, may partially or entirely disappear. Dots of pigment seen on the capsule of the lens are always indicative of previous iritis. If the adhesions are of sufficient age to have become firmly organised, the atropine will not break them down; but it will still cause dilatation of any part of the pupil that may be unattached, and so prevent further complication of this kind.

In using atropine, it must be remembered that the ciliary muscle is temporarily paralysed, and that near vision is therefore greatly impaired for the time. Again, the use of this drug occasionally gives rise to what is called **atropine irritation** or even **atropine poisoning**. The former consists of irritable conjunctivitis, and of swelling and erythema of the skin of the eyelids and surrounding region. In some cases it is very severe. I have a patient under my care, in whom a single application of atropine is sufficient to set up violent pain in the eyes, with photophobia, intense injection of the conjunctiva, with chemosis, great redness, swelling, and a vesicular eruption of the skin of the eyelids, cheeks, and forehead. When this complication arises, the atropine must at once be stopped, and some other mydriatic substituted. For this purpose a $\frac{1}{2}$ per cent. solution of duboisin, or a 5 per cent. solution of hyoscyamine, should be tried with caution. Patients who cannot tolerate atropine are in some cases also unable to withstand the action of these agents, although as a rule these are less irritating than atropine. *Atropine poisoning* is recognised by heat and dryness in the mouth and throat, difficulty in swallowing, thirst, and loss of appetite. The face becomes hot and flushed, and the patient has a strange noisy manner; he may be delirious or have convulsions. Should such symptoms present themselves, the atropine should be stopped for a few days and stimulants be given along with a hypodermic injection of pilocarpin (half a grain) or morphia (quarter of a grain).

2. *To relieve pain and congestion.*—One of the best methods we possess of doing this is by the alternate application of moist and dry heat. For this purpose, let the eye be bathed every few hours with hot water, and then apply a large pad of hot dry cotton-wool to the closed eyelids and keep it there until the next fomentation. The wool is easily made hot by contact with the outside of a can of boiling water. The dry hot wool alone is also very comforting and beneficial. Belladonna or poppy-head fomentations (F. 37) should be applied in cases of suppurative iritis, and changed every two or three hours. The atropine which has been used for dilating the pupil is also a sedative, and will help to relieve the pain. The eye should be shaded from the light, and on no account should caustic applications be applied to the conjunctiva or powerful astringent lotions, as sulphate of zinc, used. *Cocaine* can be suitably combined with atropine; it further assists the sedative effect of the latter drug;

it is a vaso-constrictor and a mydriatic; the latter action, however, is insignificant compared with atropine. The use of several leeches applied to the temple, eyelids, or malar eminence, or the application of Heurteloup's artificial leech to the temple, often gives relief. **Heurteloup's artificial leech** consists of a sharp cylindrical drill, and a glass exhausting-tube with an air-tight piston (see fig. 57). The drill can be set at any depth by means of a screw. It is applied to the temple, the hair having been previously shaved off from a space sufficiently large to accommodate the end of the cylinder. The blade, being set at a depth sufficient to penetrate the skin, is firmly applied to the temple, and the incision made by rotating the upper knob; this done, and the cutter being withdrawn, the exhaustion is effected by gradually rotating the screw. The cylinder holds about an ounce of blood, and ought to fill in the course of five minutes. Light should be excluded from the eye for about twelve hours after the use of the artificial leech. In lieu of ordinary leeches or the artificial one, wet cupping may be performed over the temple by making a few small cutaneous incisions and applying a small glass cup from which the air has been exhausted in the usual manner. Alcoholic stimulants of all kinds should be avoided during iritis.

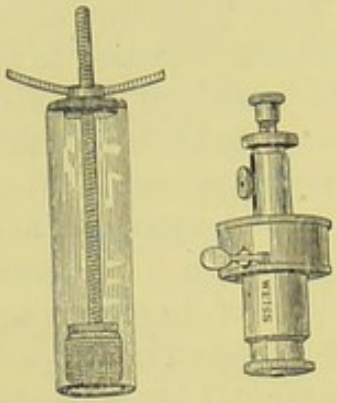


FIG. 57.—Artificial Leech.

Another important aid in the relief of pain and congestion is the operation of **paracentesis of the anterior chamber** (see p. 113). This simple proceeding will often give immediate relief when other methods are only partially successful. It is never attended by bad results, and its value should not be overlooked, especially when other means have failed, and the aqueous humour is turbid or contains puro-lymph. After the operation has been performed, the wound should be prevented from healing for a few days by the introduction of a small blunt probe (fig. 39) between the lips of the wound.

In iritis resulting from injury, when seen in the early stage, the continuous application of cold to the closed eyelids, by means of lint dipped in iced water, is the best means of allaying in-

ammation; this should be combined with atropine and the use f leeches.

3. *General treatment* is also of great importance. It is dvisable in all cases of acute plastic iritis to give a brisk **purge** t the onset. Calomel along with colocynth and hyoscyamus as pill, or the former as a powder, should be given at night, fol- owed by a saline purge in the morning. **Sleep** is most essential: t gives rest to the eye as well as relief from pain. It may be rocured by administering at night a bromide of potassium and hloral hydrate draught, or morphia by the mouth or hypo- ermically. Plethoric subjects, besides requiring leeches and he initial purge, need a daily dose of mercury—two grains of lue pill every night, followed by a slight saline draught each norning for three or four days. **Diaphoresis** by hot-air baths, Turkish baths, or by drugs such as Dover's powder, &c., is xceedingly valuable in treating these patients; especially if he inflammation be due to gonorrhœal or simple chronic heumatism. Depletory treatment is contra-indicated in anæmic nd weakly individuals, and in those suffering from suppurative ritis; leeches should not be used; and after the first purge, nics, as bark and ammonia, good fresh air, and a supporting nd nourishing diet, are to be recommended.

When *syphilis* is found to be the cause of the iritis, the eneral disease must be rigorously treated in addition to the ocal affection. Mercury should be given daily in conjunction ith iodide of potassium, and the usual precautions adopted—viz. voidance of malt liquors and fruit, protection against chills, and annel worn next to the skin. The mercury must be stopped ' the gums become spongy, the mouth sore, and salivation xcessive.

In the rheumatic form, salicin or salicylate of soda should be iven. Iodide of potassium is sometimes very useful. Turkish aths are of great service. The pain in *gouty iritis* is some- mes completely relieved by colchicum; at other times the drug ppears quite inert. The constitution should be treated upon roper dietetic principles.

Tubercular iritis is rarely amenable to any local or constitu- onal treatment; and as it forms a centre for the dissemination f tubercular matter, it should be treated by prompt excision.

If tubercular changes exist elsewhere, an attempt might be made to save the eye, though the precipitation of acute glaucoma will necessitate its removal.

4. *To diminish any increase in tension* is very necessary in serous iritis (irido-cyclitis). If it is raised, the atropine must be discontinued, and either replaced by the use of eserine drops ($\frac{1}{2}$ per cent.), by paracentesis, or by iridectomy. The former of the two operations is often performed in suppurative iritis to relieve tension and to evacuate pus from the anterior chamber. The only other form of iritis likely to be attended with glaucomatous symptoms is tubercular iritis, the treatment of which has already been discussed.

5. *The treatment of complications and sequelæ.*—For **chronic iritis** iridectomy is the most reliable remedy; but, before resorting to operative measures, a sufficient length of time should be expended in the trial of milder means, such as change of air, particular attention to regular habits, an improvement of the general health by tonics, and by changing the mydriatic or stopping its use altogether. Iridectomy should be, if possible, done upwards; it is usually followed by subsidence of all inflammatory signs and relief from pain.

When **posterior synechiæ** have formed, the number and extent of the adhesions will be shown by the effect of a 1 per cent. solution of atropine dropped into the palpebral aperture. If only one or two points of attachment exist, they may be left alone and disregarded so long as the eye remains quiet; but should they be found to cause **recurrent inflammatory attacks** something must be done in the way of operative procedure. By most ophthalmic surgeons such cases are treated by iridectomy, but some operators prefer to detach the adherent portion of the iris from the capsule of the lens. This may be done either by the method of Passavant, or by that of Streatfeild.

Passavant's method consists in making an incision in the periphery of that part of the cornea which is in front of the synechia, seizing with forceps and drawing outwards the attached portion of the iris; the internal margin of the iris being thus set free, it is released from the forceps and the latter withdrawn from the wound. In this method the capsule of the lens

is not touched, so that it is not likely to be wounded by the forceps.

Streatfeild's method (**corelysis**) consists in making a puncture in the cornea with a broad needle, on the side opposite to the principal adhesion, and then passing a Streatfeild's hooked spatula through the wound into the anterior chamber across the pupil, and between the iris and lens, taking care to direct the blunt end of the instrument away from the latter, and far enough beneath the iris to be able, by lateral movements and traction, to lift the iris away from the capsule, and so to break down the adhesion.

The after-treatment of both these operations consists in the use of atropine, with a light pad and a bandage, keeping the eye closed for ten days.

When **extensive synechiæ**, or **total posterior synechia**, with or without **occlusion of the pupil**, are found to exist during or after an attack of iritis, their presence must be regarded as antagonistic to the welfare of the eye. By the dragging and limited movement thus imposed upon the iris, and by the obstruction constantly offered to the circulation of the intra-ocular fluids through their ordinary channel, the pupil, they are sure at some time to set up further trouble. This may appear in the form of recurrent inflammation, which often extends from the iris to the ciliary body and the choroid, or it may manifest itself by increased tension of the globe, either with or without these inflammations—**secondary glaucoma.** After this condition has existed for some time, the periphery of the iris will be observed to bulge forwards, whilst its pupillary margin is bound down to the lens—*iris bombé.* This is caused by the pressure of the fluid which is pent up behind the iris. Every possible effort must therefore be made to remove these adhesions, and to establish the circulation of the aqueous humour through the pupil. In the first place, by the use of strong mydriatics, such as atropine, and by the treatment of constitutional symptoms, much breaking down and re-absorption of the plastic exudation may sometimes be accomplished. If these means fail to liberate the iris from its adhesive bonds, the next step is to perform a free **iridectomy** without further delay. This should be done whether chronic recurrent iritis be present or not. The position of the section

of the iris must depend upon the condition of the pupil; if this be occluded, the iridectomy should be made downwards and inwards, so as to give an artificial pupil; if the pupil be tolerably clear, the section may be made upwards. Von Graefe found this operation to be of the greatest service, not only in the reduction of inflammation and intra-ocular tension, but in the improvement of vision, and in the prevention of recurrent attacks. His experience has been fully confirmed by others, and his practice is now generally adopted, with the best results.

Cyclitis.—Inflammation of the ciliary body is rarely found to exist without a similar condition of either the iris or the choroid, or both.

When cyclitis occurs without iritis, it is only in a chronic form, and is unattended by severe inflammatory symptoms; the pupil is slightly enlarged, the iris appears normal, there is but little circumcorneal redness. The chief signs are punctate keratitis, cloudiness of the vitreous with corresponding loss of visual acuteness.

Irido-cyclitis.—When cyclitis is present with iritis, we find intense injection of the vessels in the circumcorneal zone of the sclerotic and episcleral tissues. The aqueous humour is turbid, and presents flocculi of lymph; sometimes flakes of pus, and even of blood, may be seen in the anterior chamber. On making slight digital pressure through the closed eyelids, we find the ciliary region to be intensely tender. The vision is always impaired. If we try to explore the fundus oculi by means of the ophthalmoscope, after dilatation of the pupil by atropine, it is impossible to gain any definite outline of the optic disc or of the vessels of the retina. This obscurity is due in the first place to the turbidity of the aqueous already mentioned; and secondly to a similar condition of the vitreous, in which floating opacities can often be seen. *Keratitis punctata* (p. 99) is always present, and constitutes one of the chief signs of cyclitis. After cyclitis has existed for some time, the sclerotic becomes thinned, and allows the dark colour of the ciliary body to be seen through it; whilst, owing to the diminished resistance which it offers to the intra-ocular pressure, it sometimes bulges, forming a ciliary staphyloma, and the globe becomes softened.

The appearance of the healthy choroid must be carefully

Plate II.

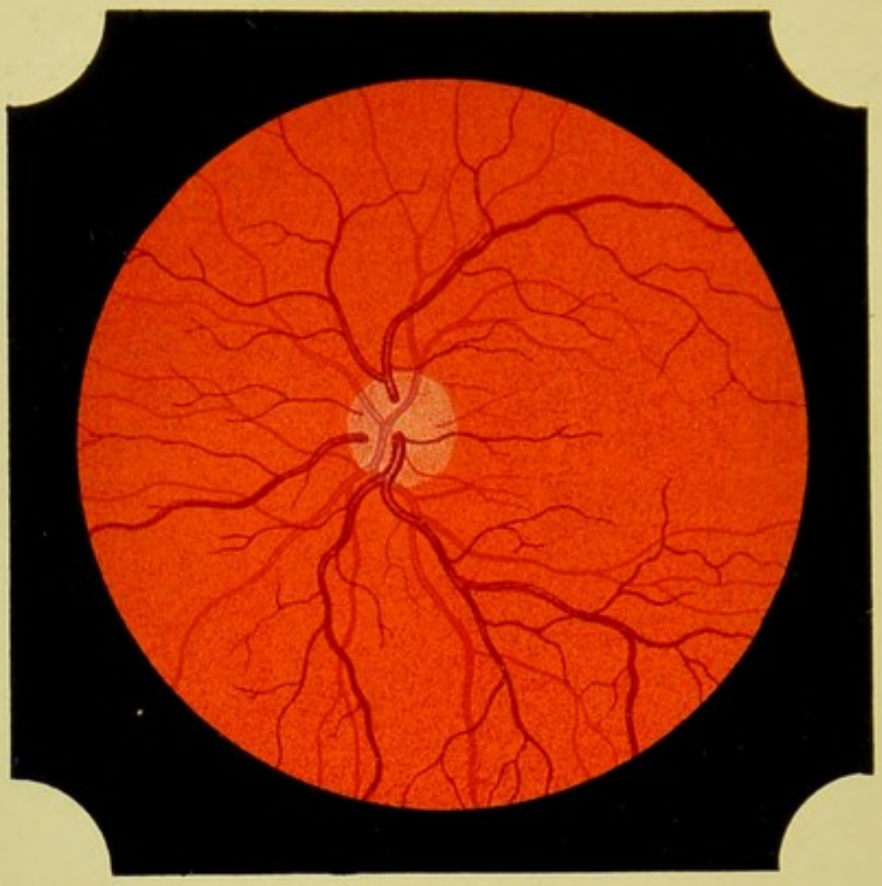


Fig. 1.—Normal fundus.

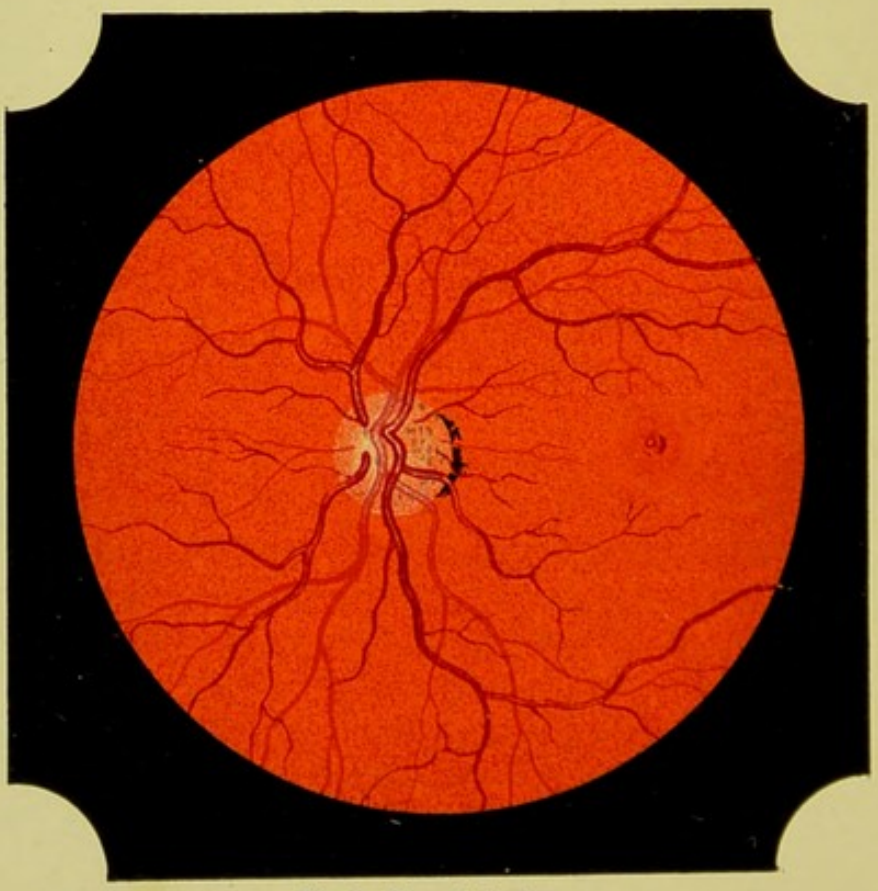


Fig. 2.—Normal fundus.

Danielsson & Co., Chromolith.

studied before we can properly appreciate the localised inflammatory and other changes which occur in the course of the diseases of that part of the eye.

We have seen (p. 158) that the choroid consists from within outwards of five layers of structure, which, for convenience of description, are called (1) the lamina vitrea, (2) the chorio-capillaris, (3) the lamina vasculosa, (4) the lamina supra-choroidea, and (5) the lamina fusca.

Now *the colour of the fundus oculi*, which is seen by reflected light when we use the ophthalmoscope, is due to two chief causes—viz. the *blood* contained in the chorio-capillaris and lamina vasculosa and the *pigment*-granules contained in the cells of the uvea, and in the interstices of the vascular layer, besides the lamina fusca and lamina suprachoroidea.

When this pigment is altogether absent, as in the case of *albinos*, we get a light yellowish-red colour, reflected from the blood within the capillaries; whilst the interstices between the latter are seen to be of a lighter, almost white, appearance, owing to the reflection from the sclerotic beyond the lamina fusca, and thus a fairly well-defined outline of the choroidal vessels is obtained.

In fair persons, where the pigment-granules contained within the cells are only of a faintly brown colour, the fundus has a yellowish-red colour, and the vessels of the choroid can often be seen, although less distinctly than in albinos.

In moderately dark persons this pigment becomes of a deeper brown, and the fundus presents a light brownish-red colour, no choroidal vessels being seen (see figs. 1 and 2, on the opposite page). In very dark persons the brown tint becomes more predominant, at the expense of the yellowish-red, and a network of red vessels is seen upon a dark background (*choroid tigré*).

In negroes, and all *dark races*, the pigment is so abundant as to prevent the appearance of almost all red reflex from the choroid, the fundus assuming a brownish-grey, or even slate colour.

The colour of the fundus varies very much with the intensity and colour of the light used, and with the state of dilatation of the pupil. It is brighter, *cæteris paribus*, in proportion to the number of rays of light that can be thrown into the eye.

Choroiditis.—Inflammation of the choroid is accompanied by infiltration and exudation, which may be re-absorbed with or without atrophic changes, or may pass into the stage of suppuration. If the morbid process is limited to the choroid proper it is frequently unattended by external signs of inflammation, being recognised chiefly by visual troubles and ophthalmoscopic appearances. When the other portions of the uveal tract—the ciliary body and iris—are involved in the process, as is usually the case in acute and suppurative forms, the external signs of these inflammations are always present. Three chief kinds of choroiditis may be conveniently classified—viz.: I. **Plastic or Exudative.** II. **Suppurative.** III. **Irido-choroiditis.**

I. **Plastic or Exudative Choroiditis** is the most common form, and presents itself under several forms, the symptoms varying with the extent of the area affected and with its position with regard to the yellow spot region. When unattended with cyclitis or iritis, there are no external signs of the disease, the circumcorneal zone is not injected, the cornea is clear and free from keratitis punctata, the pupil is normal in shape and colour and responds to light. *Subjective symptoms* are usually the earlier and more important indications of the disease. The patient complains of seeing lights of a pale-blue or red colour—*phosphenes*—at night, when in bed and the eyes are closed and the room dark. In the daylight he sees large floating specks, especially when looking at a white object such as a sheet of paper; these are larger than the ordinary muscæ volitantes, and tend to obscure the vision by settling upon one portion of the paper looked at. Distortion of outline of objects—*metamorphopsia*—is also a characteristic feature, especially when the exudative change is situated in the macular region; if parallel straight lines are held in front of the eye, they will appear to be curved in various ways. On carefully testing the visual field by means of the perimeter, it will be found that its whole area is not intact, but that, according to the position and extent of the disease, there will be small and large areas in which vision is either defective or altogether absent—*relative* or *absolute scotomata*. The light-sense is also appreciably diminished in choroiditis, especially when there is cloudiness of the vitreous. In many cases the patient will complain of a dull

Plate III.

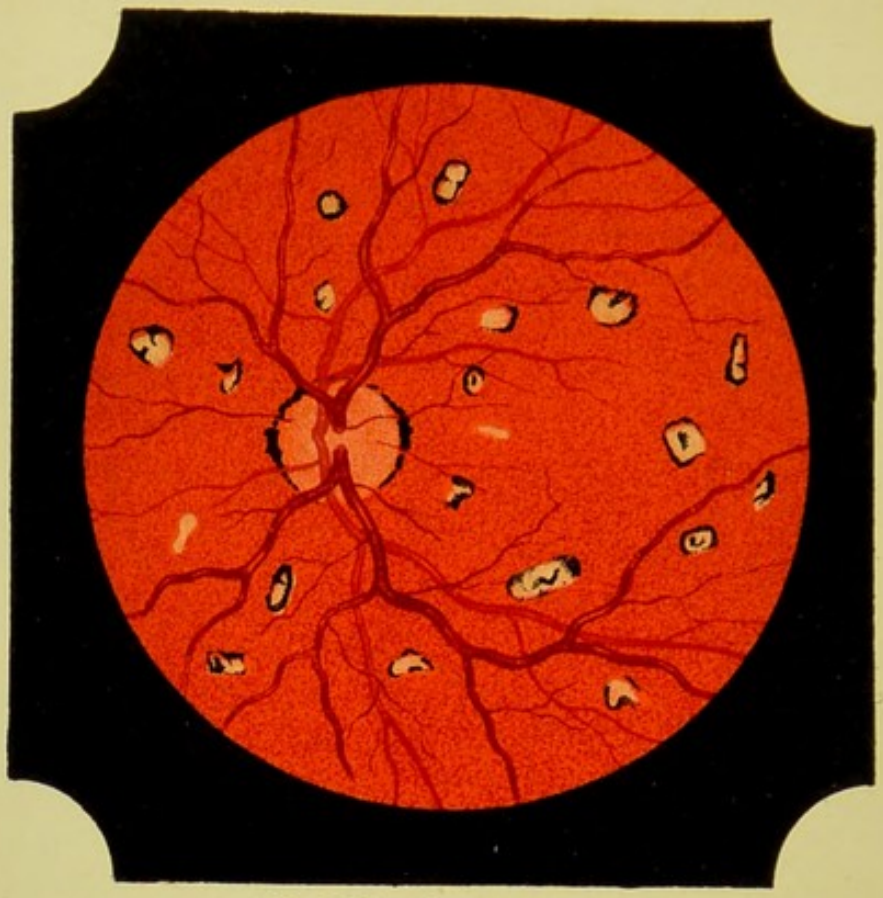


Fig. 1.—Disseminated Choroiditis.

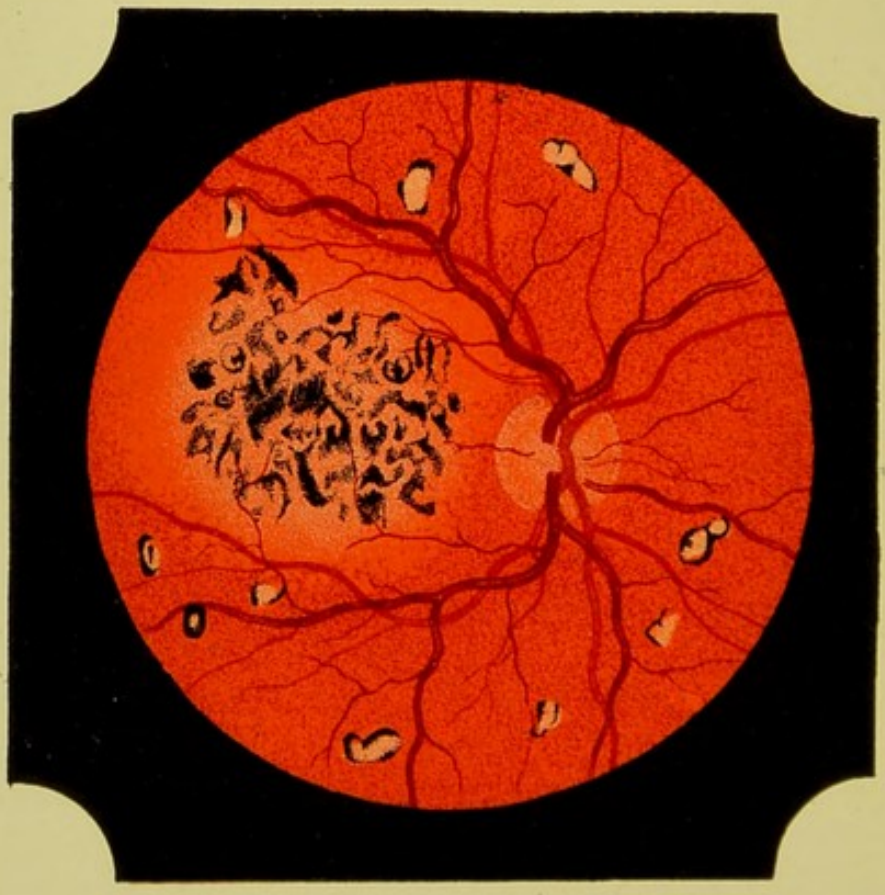


Fig. 2.—Disseminated and Central Choroiditis.

Danielsson & Co., Chromolith.

aching pain at the back of the eyes, but this symptom is never pronounced and may not be noticed.

Ophthalmoscopic signs.—Recent patches of choroiditis appear as yellowish ill-defined areas lying beneath the retinal vessels upon and in the red background of the choroid. This yellow exudation may entirely disappear after some weeks. In rare cases, and under proper treatment, it leaves the choroid intact; but more commonly, as it disappears the affected area is found to be more or less atrophic, occupied by partly cicatrised connective tissue, through which the sclerotic can be seen, and having a glistening white appearance. The pigment is found to be much disturbed, being massed up either at the edge or within the area of the patches. Fig. 1, opposite p. 179, represents a case in which the patches present this characteristic appearance; whilst fig. 2 shows a more advanced case of the same disease. It is not uncommon to find both old and recent patches in the same eye. The inflammation does not limit itself to the choroid, but usually attacks the adjacent retina; indeed, the exudation often extends quite through the retina and into the vitreous, in front of each patch. The vitreous is therefore often in a cloudy condition owing to the presence of fine opacities. This is more particularly the case in syphilitic choroido-retinitis. The nebulous condition of the vitreous not only interferes with the patient's vision, but prevents the details of the fundus from being clearly made out with the ophthalmoscope; the existence of cloudiness of the vitreous is therefore always suggestive of choroiditis being present, although hyalitis without choroiditis is sometimes found. Exudative choroiditis runs a chronic course; its worst feature is a tendency to recurrence. Many cases are so chronic that they extend over years without perceptible change; whilst others present new spots of exudation from time to time until the choroid is ultimately covered with large and small atrophic patches. In bad cases the optic nerve and retina are involved in the process, and partial or total blindness results.

Causes.—The most common cause is syphilis, inherited or acquired. Many chronic cases occur in which no definite cause can be assigned. Exceptionally, choroiditis is associated with malnutrition, scrofula, chlorosis, and anæmia. It is often associated with a high degree of myopia, but in this case there

is but little exudation: the change seems to be more like atrophic degeneration.

Pathology.—When a recent patch is examined microscopically, we find a cluster of round and fusiform cells in the region of the lamina vitrea and the chorio-capillaris. The pigment-layer is then unaffected. As the disease progresses, the cells of the pigment-layer begin to proliferate, and the part which is immediately opposite to the patch becomes absorbed, giving it a white appearance; the pigment becomes accumulated at the edges of the patch, and the inflammation extends to the layer of rods and cones, and the outer granular layer of the retina. Later on, this inflammatory deposit becomes absorbed, and gives place to cicatricial tissue; but the structures involved—viz. the outer granular layer, the rods and cones, the uveal tract, and the vessels of the choroid—are found to be destroyed, and their place occupied by this new cicatricial tissue.

Varieties.—Many different kinds of exudative choroiditis are found. The following may be mentioned as those more frequently met-with: (1) Disseminated; (2) Central; (3) Peripheral; (4) Diffuse exudative; (5) Myopic.

(1) *Disseminated choroiditis* consists of numerous round or irregular spots scattered over the fundus (fig. 1, p. 179). These exudations may be of the same or of different ages, and they may finally become confluent, involving the whole or greater part of the fundus. The optic nerve may be involved in the process, in which case it becomes first hyperæmic and finally atrophic. This form of choroiditis may easily be mistaken for a peculiar condition of the choroid, first described by Mr. Waren Tay as *guttate choroiditis*. This consists of non-pigmented, disseminated, yellowish spots, occurring chiefly in the macular region of the choroid. They appear to be quite stationary, and in many cases they do not affect either direct or indirect vision.

(2) *Central choroiditis* consists of exudation in the macular region, forming a small or large irregular, more or less circular, patch, with considerable pigmentation. Vision is much deteriorated, and a large central scotoma is present. In old people, a well-defined atrophic change, without much pigmentation or previous exudation, is not uncommon. In such cases the fenestrated arrangement of the choroidal vessels is clearly seen.

Plate IV.

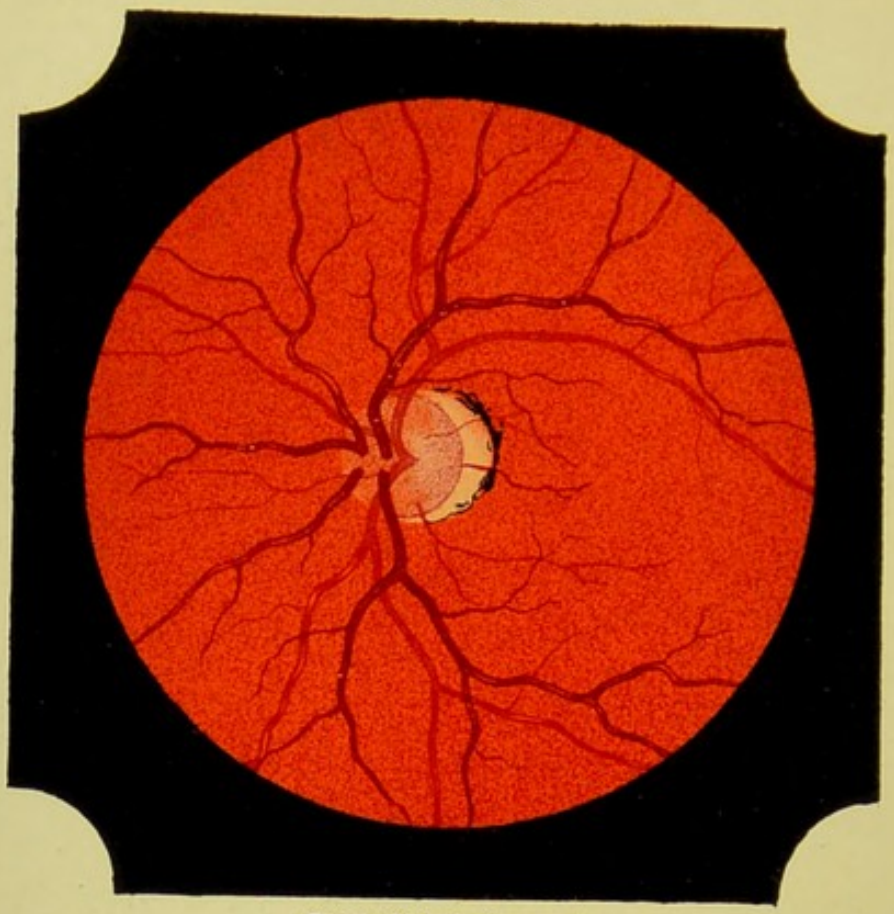


Fig. 1.—Myopic Crescent.

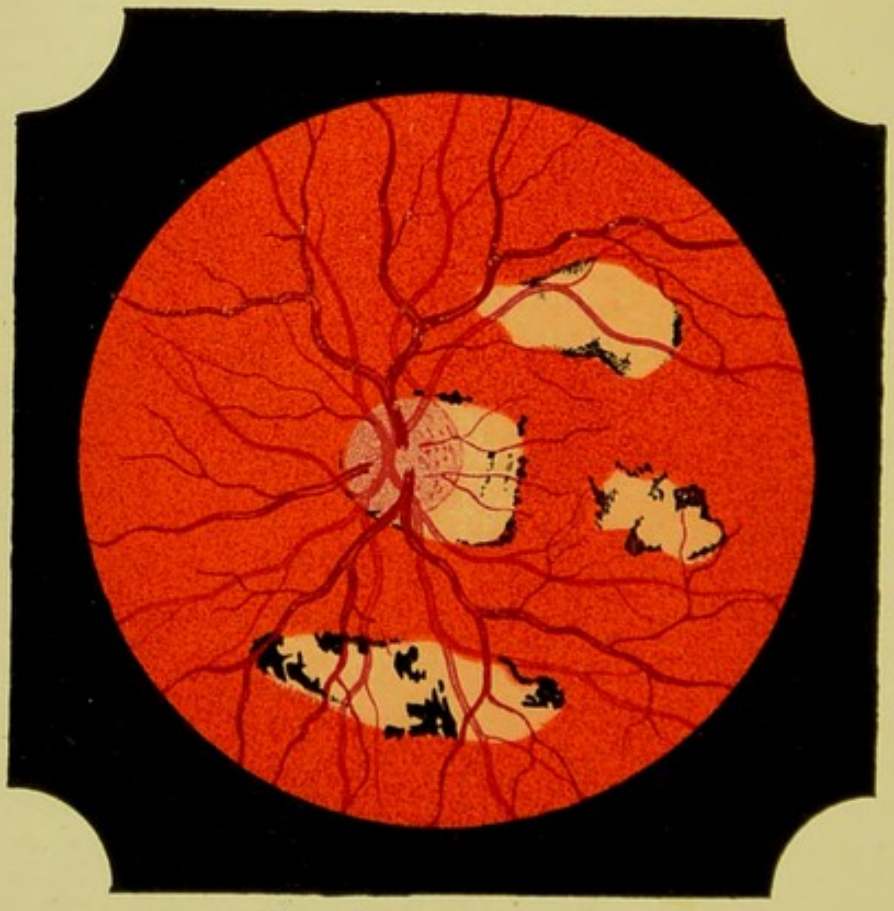


Fig. 2.—Posterior Staphyloma.
Patches of Atrophy following Choroiditis.

Danielsson & Co., Chromolith.

(3) *Peripheral*, or *anterior choroiditis* is that form in which the central portions of the choroid are unaffected, whilst the peripheral parts are interspersed with the diseased patches. Owing to the outlying position of the lesion, the direct and ordinary vision is but little disturbed, and the disease may on this account be easily overlooked unless the peripheral portions of the fundus are carefully examined with the ophthalmoscope.

(4) *Diffuse exudative choroiditis*, extending over the whole fundus, is sometimes associated with syphilis. Although the whole choroid is affected, yet the deposit of lymph appears to assume the form of circumscribed patches, varying somewhat in tint from a yellowish-red to white, with pigmentation according to the stage of the affection. It is always more or less obscured from view by the presence of fine 'dust-like' opacity of the vitreous, and not unfrequently large membranous, floating opacities of the vitreous are present. The vitreous and the retina may ultimately become clear, and then the ophthalmoscope reveals more definitely the large atrophic patches in which masses of pigment are here and there distributed. Such cases, when they have arrived at an advanced stage, are often difficult to distinguish from *retinitis pigmentosa* (see Retinitis), for the retinitis secondary to syphilitic choroiditis tends to simulate that disease. Peripheral retinal pigmentation, night-blindness, and contraction of the visual field occur; and it is only by the presence of *vitreous opacities*, patches of *choroidal atrophy*, and *relative distension of the veins* that the diagnosis can be arrived at. The visual field, too, may help, for in some instances there is no peripheral contraction, but a *ring scotoma*, which is almost pathognomonic of syphilitic choroido-retinitis.

This kind of choroiditis usually affects the retina to a serious extent. Fig. 58 shows a section in which the rods and cones are quite destroyed, and the pigment arranged in heaps, whilst the choroidal tissue shows signs of infiltration with lymph-cells and cicatricial contraction.

(5) *Myopic choroiditis* is an atrophied condition of the choroid in the region of the optic disc, the yellow spot, and other parts. It differs from the atrophied patches already described in other forms of exudative choroiditis in presenting little or no cicatricial tissue. It is most common in myopia, more especially in

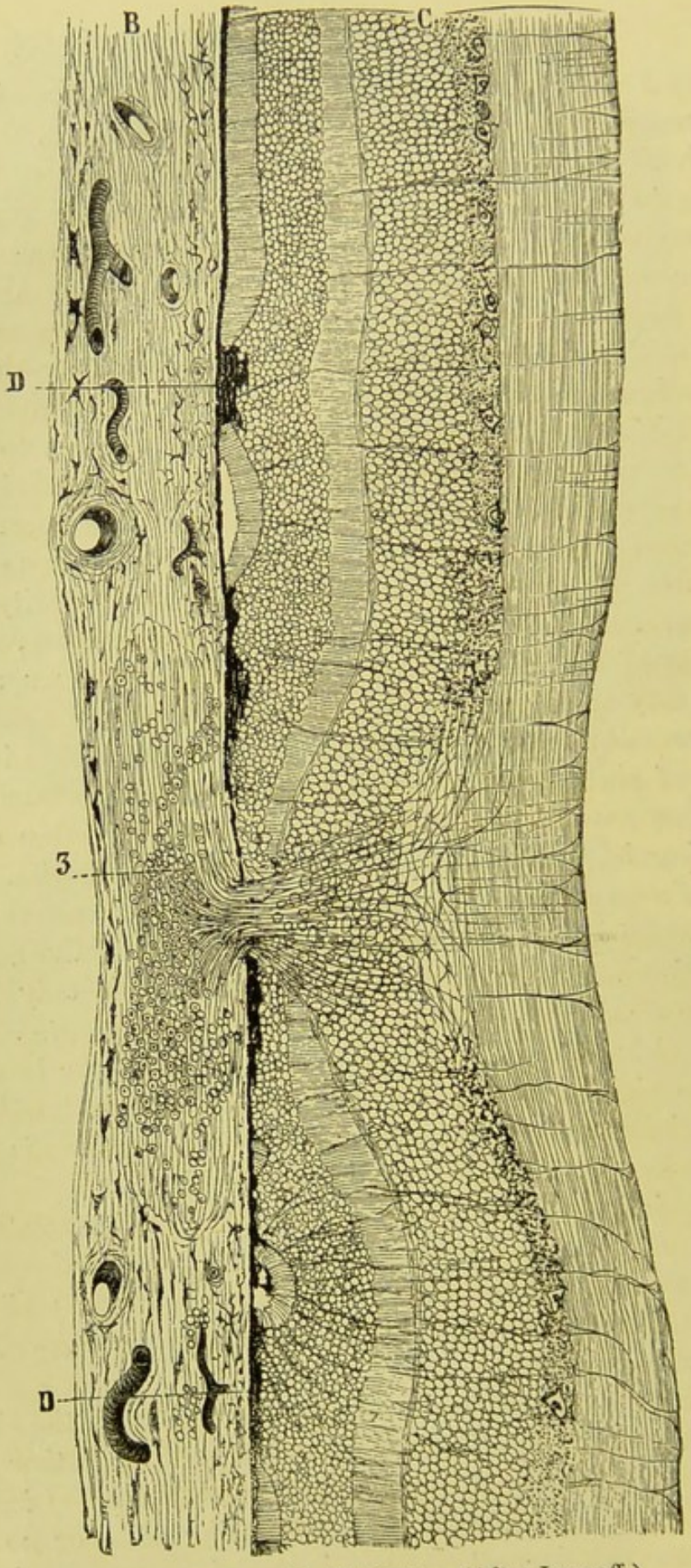


FIG. 58.—Choroido-Retinitis. (After Iwanoff.)

B, choroid ; C, retina ; 3, nodule on choroid to which the retina is adherent by its radial fibres ; DD, reunion of the retina and choroid.

cases of high degree. It usually appears in the form of a crescent situated at the outer side of the optic disc; the concavity of the crescent coinciding with the edge of the disc, whilst its convexity projects towards the yellow spot (see fig. 1, opposite p. 181). It varies in size from a very narrow rim to an area equal to several times that of the optic disc, round which it occasionally forms a complete ring, and is usually a little pigmented. When there is bulging backwards of the sclerotic at the posterior pole of the eye, in addition to the atrophy of the choroid, the term **posterior staphyloma** is used. This is the result of *posterior sclerotico-choroiditis*. Sometimes it remains quite stationary, but it is frequently progressive. In the latter case, the bulging backwards at the posterior pole goes on increasing, as well as the inflammatory change in the choroid at the outer edge of the crescent. We can often see the effects of successive outbreaks of the disease by the appearance of the staphyloma, which then presents several secondary crescentic edges, each being less white than the first.

The subjects of these changes at the posterior pole of the eye are sometimes able to see very well when the proper correcting glass is used. When, however, there is a posterior staphyloma, and especially when this is progressive, the vision is almost invariably diminished to a great extent. When the yellow spot is actually involved, we of course find that all central vision is lost. The patient can then only see large objects, and to effect this he is obliged to rotate the head or the eyes to one side, so that rays from the object may fall on the peripheral parts of the retina. During the course of a progressive posterior staphyloma, which is usually very slow, it is not uncommon to find hyperæmia of the papilla, and even small hæmorrhages at the edge of the staphyloma.

The treatment of myopic crescent and progressive posterior staphyloma will be considered in the chapter devoted to the subject of Refraction.

Prognosis and treatment of Exudative Choroiditis.—It is necessary to find out, if possible, the cause of the disease. A history of syphilis can in many instances be elicited, and should be treated on general principles with mercury and iodide of potassium. Other constitutional causes require general treat-

ment. Locally, if the condition is in an active stage, as shown by dull pain, diffuse vitreous haze, and fresh exudations, leeches applied to the temple, diaphoresis, and other forms of depletory treatment are necessary. The eyes should be protected from the light by the use of tinted glasses; they should be rested as much as possible, and no near work be attempted. It may be necessary to atropise the eyes to prevent accommodation. Should there be no history of syphilis, it is, in many cases, advisable to try such alteratives as the mercurials and iodides, as great improvement is often obtained by their use independent of any syphilitic history. If the general health is run down, it must be supported by a nutritious diet, regular outdoor exercise, and by the exhibition of tonics, as iron, strychnine, quinine, &c.; local treatment must also be adopted as indicated above. It is advisable in most cases of choroiditis to avoid alcoholic stimulants. Vision may almost completely be restored so long as no exudation occurs in the macular region. Central changes, like peripheral, are attended with subsequent atrophy, which gives rise to permanent and absolute scotomata; consequently, direct vision becomes completely lost. Diffuse exudative choroiditis is invariably attended with gradual failure of sight until complete blindness ensues.

II. **Suppurative Choroiditis** is a diffuse suppurative inflammation of the choroid, and is always attended with suppurative irido-cyclitis. There is, in fact, a general inflammation of the tunica vasculosa, which usually spreads to the other tunics of the globe and gives rise to that condition known as **panophthalmitis**.

The symptoms from the first are those of intense inflammation. The conjunctiva and subconjunctival tissues are densely infiltrated with serum, so that the cornea is partly covered in by the swollen tissues. The eyelids, also, are red and swollen; so much so, that were it not for the absence of discharge the case might be considered to be one of purulent conjunctivitis. The iris is changed in colour, and becomes muddy in appearance, the pupil fixed, and the cornea hazy and anæsthetic. The globe of the eye appears swollen and pushed forwards; it is hard to the touch, and extremely painful on pressure. There is excessive pain, at first in the eye, and afterwards in and around the orbit. Vision is of course soon diminished, and finally lost altogether.

Pus forms in the anterior chamber, and is accompanied by general pyrexia.

The causes of suppurative choroiditis are various. It may follow a perforating wound, whether caused by an accident or operation—*e.g.* that of cataract extraction; or it may be caused by the entry of a foreign body. It may be caused by extension of inflammation from the cornea and iris, as in perforating and serpiginous ulcers of the cornea with hypopyon. It sometimes occurs in typhoid and puerperal fevers. Occasionally it is seen as a metastatic phenomenon in amputations, and other states where, owing to septicæmia, thromboses are liable to occur. In some cases, however, the cause of this affection is difficult to trace.

Pathological anatomy. — Suppurative irido-choroiditis is attended with suppurative retinitis; the vitreous, also participating in this progressive and destructive inflammation (suppurative hyalitis), becomes destroyed and replaced by pus, and the eyeball is converted into an abscess-cavity the tunics of which form its wall. In such a state one of two terminations will occur—either the cornea will slough and the pus be discharged, or the pus will become inspissated by absorption of its liquor puris; in either case, the globe will shrink. If perforation has not taken place the shrinking will occur *pari passu* with the gradual subsidence of the inflammatory changes (*phthisis bulbi*). In many cases the exudation in the vitreous is more puriform than purulent, and the yellowish-white reflex seen both by oblique focal illumination and upon ophthalmoscopic examination may at first sight be mistaken for a glioma—**pseudo-glioma**; but the presence of inflammatory signs, followed by diminished tension, shrinking of the eyeball, and other distinctions (see Glioma), render it easy to establish a diagnosis. This puriform exudation (puro-lymph) often undergoes partial organisation, and so the ophthalmoscopic condition may remain for some weeks after the subsidence of active inflammatory changes; eventually, however, the eyeball is certain to shrink, become puckered and hardened, and in some cases the choroid will undergo ossification.

Microscopically, the choroid will be found to be several times its natural thickness and exceedingly cellular, the cells aggregating into clusters which form small abscesses; these soon

coalesce and convert the choroid into a diffuse suppurative tract (see fig. 59). The inflammatory changes in the iris, ciliary body, retina, and vitreous are similar to the microscopical characters of inflammation in other parts of the body. It is advisable to mention, however, that the partially organised exudation in the ciliary body looks under the microscope not unlike a melanotic sarcoma, on account of the complete derangement and multiplication of the pigment-cells. The clinical history, together with the

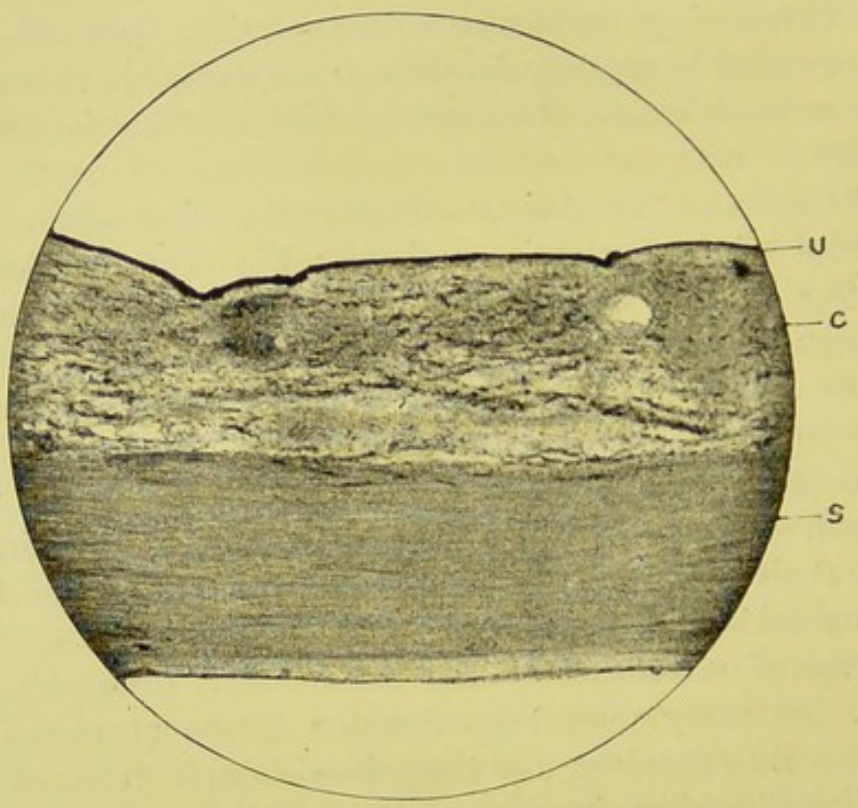


FIG. 59.—Suppurative Choroiditis. (Photomicrograph × 75.)
U, uveal pigment; C, choroid greatly thickened from inflammatory exudation; S, sclerotic coat.

condition of the vessel-walls, will explain the nature of the growth.

The treatment.—Local leeching, hot fomentations and poultices, combined with morphia, either hypodermically or otherwise administered, are very useful in allaying pain. As soon as pus is evidently accumulating in or behind the aqueous chamber, prompt surgical interference is indicated. If the eye be left to itself, there is considerable risk of the inflammation extending backwards along the optic nerve to the brain and its membranes, and so causing a fatal termination. Excision of the

globe is, in my opinion, the best and safest way of treating this severe condition. Some surgeons, however, are doubtful as to the propriety of removing an eye whilst in this inflamed and suppurating condition, and prefer first to make an incision through the anterior part of the globe so as to relieve pain, tension, &c., and to postpone the excision until the inflammatory symptoms have subsided.

III. **Irido-choroiditis** (uveitis) is an inflammatory condition involving the whole uveal tract, the iris, ciliary body, and choroid. It may be *acute* or *chronic*.

Acute irido-choroiditis is either suppurative (see Suppurative Choroiditis) or sero-plastic (see Sympathetic Ophthalmitis).

Chronic irido-choroiditis is a slow form of inflammation which attacks each part of the uveal tract either simultaneously or successively. It is very often preceded by an acute attack of iritis or choroiditis. Subacute exacerbations occur from time to time. Its tendency to relapse is its predominating feature; years may pass away before there is a permanent cessation of inflammatory symptoms. The prevailing clinical features are evidences of iritis, cyclitis, and choroiditis, such as posterior synechiæ or pigment on the lens capsule; thinning of the iritic tissue so that in some cases the dull choroidal reflex may be seen through the reticulum of the iris as if through a curtain; thinning of the sclera over the ciliary body, from chronic cyclitis, which allows the blue ciliary body to be seen through; eventually a ciliary staphyloma may appear. Numerous and large vitreous opacities are seen; and, if the vitreous is not so cloudy as to obstruct the view of the fundus, patches of choroiditis and choroidal atrophy, with general choroidal thinning, may be made out. Posterior polar opacity or irregular opacities in the lens are not uncommon, and at last the whole lens may become cataractous. Subjective signs are present in the form of defective vision, sometimes so bad as to have only perception of light, flashes of light in the dark, dull aching pain in the eyes, &c. The tension is usually slightly raised at first, but soon becomes subnormal (T—1 or T—2). The prognosis is unfavourable. It is usually symmetrical, and complete blindness will almost certainly ensue sooner or later.

Treatment.—Little can be done beyond treating the symptoms as they appear, and supporting the general health. Iodide of

potassium assists in some cases, chiefly on account of its alterative action and its power in aiding the absorption of all chronic inflammatory exudations. Iritis must be treated in the early stage by instilling atropine and cocaine. Increase of tension is rarely present, and is certainly never sufficiently pronounced to necessitate operative interference.

Tubercle of the choroid occupies the region of the choriocapillaris and the vascular layer, and is quite behind the uvea. It is most commonly found in cases of acute miliary tuberculosis, but it may be present in all forms and stages of tubercular disease.

When seen with the ophthalmoscope, it appears as a greyish hemispherical eminence, varying from 1 mm. to 3 mm. in diameter. One or several of these first appear in the yellow spot region, and are afterwards followed by others in the surrounding neighbourhood. The youngest tubercles are very small; the oldest are the largest, and are somewhat white at the centre. They are distinguished from patches of choroidal atrophy, in being more clearly defined, less brilliantly white, and in presenting no pigment-masses around the edges.

In cases of acute tubercular disease where there are typhoid symptoms, and in tubercular meningitis where the diagnosis is not always easy, the detection of tubercles of the choroid is of great assistance in clearing up the case, although the absence of choroidal tubercle does not prove the absence of tubercular disease in other organs.

Rupture of the choroid is always the result of external violence, such as a blow, a kick, or a fall, in which the eye is struck with great force, causing sudden change of form. The accident is usually followed by hæmorrhage into the vicinity of the wound, causing opacity of the vitreous. This at first prevents the choroidal lesion from being seen with the ophthalmoscope. After a few days, however, as the blood becomes absorbed, we can see a whitish line in the fundus, immediately opposite to that part of the globe which received the blow. There is usually a little blood clinging to the edges of the rupture for some time after the latter is visible; but finally the rupture appears as a permanent white or yellowish-white line, which is usually curved in a direction concentric with the edge

Plate V.

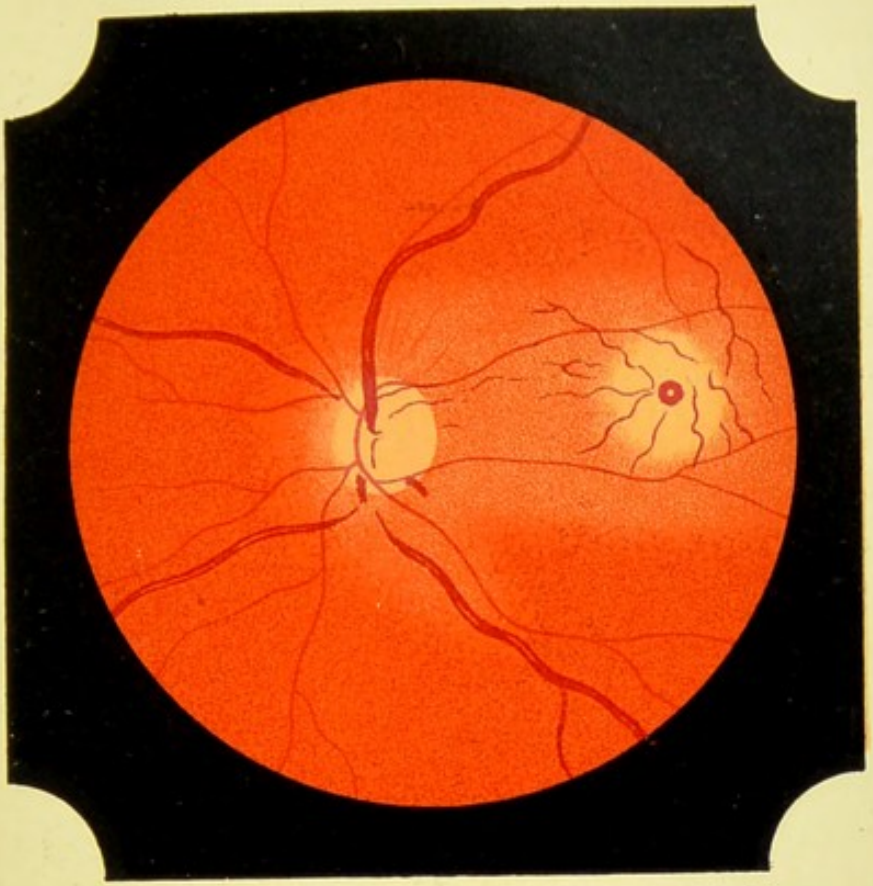


Fig. 1.—Embolism of Central Artery of Retina (*after Liebreich*).

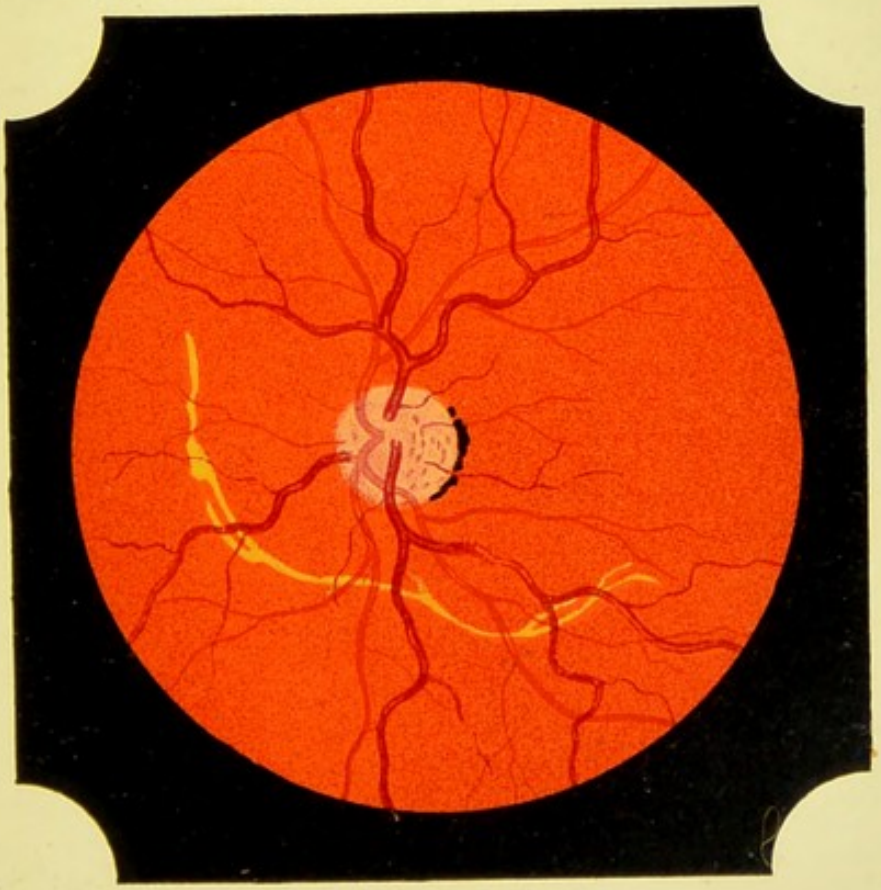


Fig. 2.—Rupture of the Choroid.

Danielsson & Co., Chromolith.

of the disc, but occasionally it runs obliquely. Fig. 2, opposite p. 188, shows a drawing from a boy who had received a blow on his eye from a stick.

Sympathetic Irritation and Sympathetic Ophthalmitis.

These terms are applied to certain affections which are set up in one eye in consequence of some organic lesions of its fellow on the opposite side. The eye which is first affected is usually spoken of as the *exciting eye*, whilst the second is called the *sympathising eye*.

In the exciting eye there is almost always a history of an injury at some time or other. In the majority of cases this has been a penetrating, incised, lacerated, or contused wound of the *ciliary region*. It sometimes happens that the wound produced by a blow is subconjunctival, and so may escape the notice of the surgeon.

The presence of a foreign body lodged within any part of the globe, such as a shot or a chip of metal, is, if not removed, very likely to cause disorganisation of the injured eye, and a very probable forerunner of sympathetic trouble in the other.

Wounds of the cornea which do not extend to the ciliary region have of themselves little tendency to set up sympathetic inflammation; but should they be attended by dislocation of the crystalline lens, or by the formation of anterior synechia, these lesions are very liable to produce it.

In the case of spontaneous inflammation of one eye, followed by similar symptoms in the other—as, for example, chronic irido-choroiditis, ciliary staphyloma, glaucoma, &c.—it is difficult or impossible to prove that the affection of the second eye is due to an extension of the disease from the first, and not to a common cause. An eye, however, which is shrunken and disorganised is very liable to take on an inflammatory condition which may cause irritative symptoms in its fellow, and such an eye should therefore always be regarded with suspicion, especially when the other eye is in any way irritable, or inflamed without apparent cause.

Condition of the exciting eye.—In the majority of cases where a wound of the ciliary region is followed by such a condition as to set up sympathetic inflammation, we find the

presence of **plastic inflammation** of the iris, the ciliary body, and the choroid (irido-cyclo-choroiditis). During the first week after the infliction of the wound a violent reaction is set up, in which there is intense pain in the eye, orbit, and the surrounding temporal, frontal, and malar regions. There is marked congestion of the circumcorneal zone of vessels, and the ciliary region is tender when digital pressure is made through the closed eyelids. There is great intolerance of light and overflowing of tears. The vision is much impaired. These symptoms are succeeded by those of chronic irido-cyclitis. The iris becomes extensively adherent to the capsule of the lens, it is changed in colour, and the pupil may be occluded with organised lymph. The vitreous, when the pupil is not occluded, is found to be so hazy, and crowded with opacities, as to prevent the retina and choroid from being seen with the ophthalmoscope. If the lens has been wounded in the accident, it of course becomes swollen and opaque. Upon section and microscopic examination of an eye in this condition of traumatic irido-cyclitis, from five to ten days after the infliction of the wound, we find evidence of severe plastic inflammation in the iris, ciliary body, and choroid. **The iris** is thickened by infiltration with lymphoid cells, which are arranged in clusters. These first appear in the middle strata, and then coalesce, and extend to all the tissue of the iris. The blood-vessels appear to be blocked by white corpuscles, and their walls are thick and translucent. The pigment-layer at the back of the iris is altered in appearance, its cells having undergone proliferation; it is less dark in colour, and there is a thick deposit of lymphoid cells on its posterior surface. **The ciliary body** is similarly affected. Clusters of cells first appear on the inner surface of the ciliary muscle; these increase and coalesce until they occupy the entire part between the muscle and the pigment-layer. The pigment-layer, again, is much altered, and only appears as an irregularly scattered line in the midst of lymphoid cells. The fibres of the ciliary muscle are not much infiltrated. The pars ciliaris retinæ is but little altered, except that it is separated from the basement-membrane by exudation. **The choroid** also shows clusters of leucocytes, first appearing in the middle or vascular layer, which multiply, coalesce, and finally occupy its

whole extent. Its thickness may be increased eight or ten times. The blood-vessels are blocked with leucocytes, and are ultimately destroyed. The pigment-layer is not affected. In the lymph spaces around the blood-vessels of the retina clusters of lymphoid cells are also sometimes seen. Similar cells are also found in the intersheath space, and around the vessels of the optic nerve.

Septic bacteria can often be found in eyes which have been enucleated. Snellen has traced these along the optic nerve sheath, and believes that they are concerned in the production of sympathetic inflammation.

In some cases the active inflammatory changes in the exciting eye, as above described, are much less marked.

Symptoms and pathology of the sympathising eye.—It is important to distinguish between *irritation* and *inflammation* of this eye.

By sympathetic irritation is meant a functional derangement only. It is characterised by intolerance of light, lachrymation, and inability to use the eye for reading or work for more than a short period without a sense of fatigue. The vision may be normal, but is sometimes impaired. There are sometimes temporary sensations of darkness (obscurations) which last for several seconds. There may be considerable neuralgic pains in and around the eye. No physical signs of inflammation can be detected, either with the oblique focal illumination or with the ophthalmoscope. Sympathetic irritation frequently precedes inflammation, but it may exist for weeks, months, or even years before the inflammation of the eye supervenes. It is not a necessary forerunner of sympathetic inflammation, inasmuch as the latter often comes on without any symptom of irritation; on the other hand, it often subsides, and is not followed by sympathetic inflammation. The excision of the exciting eye usually causes speedy removal of the symptoms of irritation.

Sympathetic ophthalmitis may, as we have just seen, be ushered in by irritation, but it may come on in the most insidious manner, without pain, photophobia, or lachrymation; it usually commences as a *serous irido-cyclitis*, the inflammation thence extending to the choroid. The symptoms of this early stage are easily overlooked; but when carefully examined the pupil is

found to be sluggish, the vision more or less impaired, the vitreous hazy so as to prevent a clear view of the retina and choroid. Floating opacities of the vitreous are often present. Dots of opacity on the back of the cornea (keratitis punctata) can usually be seen as soon as this disease has fully set in. These are sometimes extremely minute, and then can only be seen by using a magnifying lens with the oblique focal illumination (p. 94). The dots are either scattered irregularly over the surface, or they assume a triangular arrangement, the apex of which is opposite to the pupil, and the base either below or on one side. The serous inflammation may continue as such throughout the whole course of the disease, or it may at any time assume the more severe plastic form. In the majority of cases of long-standing sympathetic disease, we find both the clinical and anatomical characters of *severe sero-plastic inflammation of the whole uveal tract.* The iris looks thick and fleshy, and is changed to a buff or brownish-yellow colour. Its blood-vessels become large and visible. The pupil may be blocked by lymph. The vitreous, when visible, is found to be hazy, and to contain floating opacities. The zone of vessels around the cornea is intensely congested. There is sometimes intense neuralgic pain in the regions supplied by the fifth nerve.

The interval of time between the injury of the exciting eye and the onset of inflammation in the sympathising eye is very variable. It is seldom less than three weeks. The usual period is from eight to twelve weeks, but cases not unfrequently occur after a much longer period, even many years from the date of the original injury or disease.

The mode of production of sympathetic disease has yet to be explained. The oldest theory, which goes by the name of Mackenzie's, is that the inflammation spreads to the sympathising eye along the optic nerve and chiasma. More recently it has been held that the ciliary nerves formed the conducting paths, the inflammation being conveyed to a centre of the ciliary nerves of the injured eye, and thence reflected down the ciliary nerves of the other eye, or else that the vaso-motor centre was acted upon in such a way as to interfere with the nutrition of the other eye. Pathological proof in support of this theory is wanting; the material, however, is not plentiful, and it would

be easy to overlook morbid changes in nerves so minute and numerous as are the ciliary nerves. A more powerful argument against the reflex production of sympathetic ophthalmitis lies in the fact that true inflammation has never been produced experimentally by irritation of a nerve.

Observations and experiments have proved that the space between the dural and pial sheaths of the optic nerve, and the lymph sheaths surrounding the arteries of the retina and of the optic nerve, are often occupied by a number of lymphoid cells, similar in nature to those which are so abundant in the uveal tracts of the eyes affected. This fact has led to the theory that it is along these lymphatic spaces that the morbid process extends to the second eye; the chain of evidence is, however, incomplete, for it has not been proved that the chiasma is affected; while the fact that in some of the cases examined the changes have become less marked in each nerve as the chiasma was approached, renders it quite possible that the change observed indicated a morbid process extending backwards from *each* eye. The known facts about the occurrence of sympathetic ophthalmitis are hardly yet sufficient to establish a theory as to its mode of transmission; before this can be done more data must be collected as to the essential nature of the injury which gives rise to it, the shortest interval that can elapse between the receipt of the injury and the appearance of symptoms in the other eye, and, above all, as to the exact nature of the morbid changes in all the possible paths in *both* eyes.

Prevention and treatment.—The exciting eye should be carefully treated and rendered aseptic, and every effort made to allay inflammation in this, as well as to prevent irritation or inflammation in that of the opposite side. The patient must be warned of the possible danger to the opposite eye, which should be shaded from light, and kept at rest, not only during the attack, but for several weeks after the inflammation of the exciting eye has apparently subsided.

When the exciting eye is evidently rendered useless, either by the wound or by the consequent inflammation—that is, when its vision has quite gone, or only amounts to perception of light, and when there is no probability that its sight will improve—it

should be immediately excised. The necessity for its immediate removal is still more urgent when it is giving rise to irritation or to inflammation in the opposite eye.

When the exciting eye, although damaged, is still in the possession of useful vision, or if there is hope of such being restored to it, the question as to whether it should be removed or not becomes most difficult to decide.

If the sympathising eye is only suffering from irritation, and presents no symptom of inflammation, the removal of the exciting eye is usually attended by immediate relief of the irritation, and no symptoms of inflammation are likely to appear; whilst, as we have just seen, the danger of inflammation is very great if the eye is not removed. It therefore becomes a most important and urgent matter to decide whether it is not better to sustain the loss of the eye which is already partially disabled, than to incur the risk of loss of sight to the sympathising eye. Careful consideration of the bearings of the case is necessary in accidents of this kind, which in practice are liable to occur at any moment. A decision having been arrived at, the patient and his friends should be clearly and forcibly warned of the danger to which the sympathising eye is exposed by further retention of the injured eye.

If sympathetic inflammation has already commenced in the second eye, although it may only be of the serous type, then the exciting eye should be preserved; its removal at this late period is not likely to stop the disease in the other eye; in fact, the sympathising eye may become so affected by the progress of the disease that the exciting eye may ultimately prove to possess the better vision of the two. When it is decided to preserve the exciting eye, this should be carefully treated in the manner recommended for plastic iritis, light being carefully excluded from both eyes.

The sympathising eye must be treated in the same way as a case of severe plastic iritis (p. 170), that is, with complete rest, exclusion of light, the alternate application of moist and dry warmth, atropine, and leeches, if necessary. In no case, however, must any operative interference, as iridectomy, be attempted, as the aperture caused by the excision of the iris would immediately become filled up by the same exudation as

has been thrown out elsewhere. Tonics are to be administered internally. Mercurials are given by some surgeons; but unless constitutional syphilis is suspected, I should hesitate before adopting this treatment.

Operative treatment of either the exciting or the sympathising eye must not be commenced until all inflammatory symptoms have entirely passed away.

The condition of the sympathising eye after the inflammation has subsided is generally very bad. In the mildest cases there are usually extensive posterior synechiæ, but the pupil may remain sufficiently clear to allow of some useful vision. The fixed position of the iris, however, is likely to lead to future inflammatory trouble in the eye, the risk of which would be diminished by the removal of a portion of the adherent iris by the operation of iridectomy upwards. In other cases, the layer of plastic exudation between the iris and the lens capsule is more excessive, and extends to the area of the pupil, which is quite occluded.

The crystalline lens also is frequently involved, and is found to be more or less opaque. Here, of course, the vision is greatly impaired and may amount to perception of light only. An attempt to restore the sight may be commenced by the performance of iridectomy in the upward direction. The operation is by no means easy to perform, owing to the toughness of the adhesions and the rottenness of the iris tissue. If an artificial pupil can be thus made, and the lens substance is found to be transparent, no further proceeding is at present necessary. Should the lens be found to be opaque, an attempt may be made to extract it through the wound already made for the iridectomy. Its removal is usually attended with difficulty, owing to the extensive iritic adhesions. These may sometimes be more or less detached by means of a Streatfeild's hook; and even then it is usually necessary to use the scoop in order to get the lens away from its incarcerated capsule. After the recovery from the iridectomy or the extraction of the lens, the vision may sometimes be still more improved by iridotomy (see p. 209).

Tumours of the Tunica Vasculosa.—Gumma occasionally occurs during the secondary stage of constitutional syphilis.

It may attack either portion of the tunica vasculosa, and it may be single or multiple.

Gumma of the iris appears in the form of one or several nodules, which may be clearly seen through the cornea. The inflammatory deposit first commences in the connective tissue of the middle strata of the iris and causes a slight change of colour only; the swelling gradually increases until there is distinct bulging of the anterior surface. In light-coloured eyes these little hemispherical elevations are of a reddish-yellow colour; in dark ones they are more of a tan colour. Their diameter varies from 1 to 6 mm. When small, they may, under proper treatment, become absorbed and disappear; when large, they usually suppurate, causing hypopyon, and permanent alteration in the tissue of the iris (fig. 9, opposite p. 100).

Gummata of the ciliary body and of the **choroid** also occur, but their presence is usually attended by a hazy condition of the vitreous humour, which renders their diagnosis more difficult than gumma of the iris. The connective tissue of the middle part of both structures is first affected.

Miliary tubercle is sometimes seen in the iris and in the choroid. **Tubercle of the iris** occurs less frequently than gumma, but when present it occupies a similar position and presents at first a similar appearance to that affection, so much so that it is only by the collateral symptoms of the presence of constitutional syphilis, or tuberculosis, that a diagnosis can be correctly arrived at. In later stages the appearance is more characteristic. See Tubercular Iritis.

Tubercle of the choroid has been already described (see p. 188).

Sarcoma mostly attacks the choroid or the ciliary body; it hardly ever occurs primarily in the iris.

Sarcoma of the choroid and ciliary body usually commences in a manner so insidious as to be unnoticed even by the patient until the tumour has attained a considerable magnitude; even then it is sometimes discovered accidentally by the patient closing one eye and finding the vision of the affected eye diminished. Sometimes, however, the growth of sarcoma is accompanied by local pains, flashings of light, &c. It usually occurs during middle life or old age, being seldom seen before the age of thirty-five.

Symptoms.—When seen at an *early stage*, there may be nothing in the exterior of the eye to attract notice.

In addition to the dimness of sight which may have first caused the patient to apply for advice, we find that the visual field is deficient in some parts, and, when it is examined by means of the perimeter, presents a scotoma corresponding to the position of the tumour. With the ophthalmoscope an outline of the tumour can sometimes be seen to form a rounded prominence, pushing the retina forwards into the vitreous cavity. It is, however, always a matter of difficulty to say whether this is due to a sarcomatous growth in the choroid, or to simple detachment from subretinal effusion. When due to sarcoma, the detached or bulging portion of the retina may retain some colour or be pigmented; it may occur at any part of the fundus, and it does not flap about when the eye is moved. In simple detachment, the detached portion has a bluish-white appearance; it usually occurs at the lower segment of the fundus, and it may flap about freely when the eye is moved. Occasionally a vascular network of the sarcomatous growth can be detected through the retina.

Sarcomata in the ciliary region are readily recognised by the changes they produce in the iris. There is at first a bulging forwards of that membrane against the cornea, and eventually it separates from its ciliary attachment, the growth presenting itself through the gap caused by the irido-dialysis. The pupil is altered in shape and is displaced away from the position of the growth. The condition of ciliary sarcoma is usually recognised before it has grown sufficiently large to raise the intra-ocular tension.

In the *advanced stage*, the presence of the tumour is accompanied by a distinct increase of the tension of the globe, and the eye presents other symptoms of glaucoma. The anterior ciliary vessels are congested; the cornea becomes dull in appearance and is more or less deprived of sensation. The anterior chamber gradually becomes shallow by the pressure from behind the iris. The iris is sometimes subacutely inflamed, and forms posterior adhesions to the capsule of the lens, which render the pupil irregular. Not unfrequently the iris is atrophied, and it may be detached at that part of its periphery

which corresponds to the position of the tumour. The vitreous also is frequently rendered cloudy by the presence of numerous opacities. The vision has gradually become worse, and is now reduced to bare perception of light. When the disease has progressed to such an extent as to destroy vision, there is frequently considerable trouble from pain in the ciliary region and lachrymation, which are of a more severe character than those met with in true glaucoma.

Examination of the fundus with the ophthalmoscope is now rendered impossible by the opacity of the media; and the increased tension of the globe, together with the general appearance of the eye, frequently render it a matter of difficulty to decide whether the case be one of sarcoma or true glaucoma. So much is this the case that it occasionally happens that the true state of the eye is not discovered until an operation for iridectomy has been attempted, and is found to be accompanied by escape of vitreous and by greater hæmorrhage than is usual in glaucoma.

Diagnosis.—Sarcoma of the choroid should always be suspected when an eye that has been gradually losing sight, or quite blind for some time, is suddenly attacked by pain, congestion, and increased tension, or even if the tension be normal, while the other symptoms exist. In any case of extensive detachment of retina occurring in one eye only, and when there has been no myopia or history of a blow upon the eye, we must be cautious in prognosis. Since increase of tension is a most valuable sign in the diagnosis of intra-ocular tumours, it is easy to understand how sarcoma of the choroid may be mistaken for *acute primary glaucoma*; and as Hill Griffith[1] points out in his valuable paper, the treatment is diametrically opposite—that is to say, iridectomy is imperatively called for in acute glaucoma, whereas its performance for a new-growth is worse than useless. If the fundus can be seen, there is, as a rule, no difficulty; but supposing the media and cornea are so hazy as to obstruct all view of the fundus, as is not unfrequently the case, the diagnosis must be made by the history of the case, whether any symptoms of glaucoma had previously existed, and by the condition

[1] *Medical Chronicle*, April and May, 1892.

of the visual field and the projection of light. If the vision is completely lost and pain is persistent, removal of the eyeball is the correct treatment, whether it be a case of simple or secondary glaucoma.

Pathology.—Sarcoma of the choroid is usually more or less pigmented (melanotic) and consists of spindle-shaped and round cells. These spindle cells are about $\frac{8}{1000}$ inch in diameter. They contain a large nucleus, surrounded by a hyaline substance (protoplasm), which tapers off at each end. The tumours are usually of firm consistence; they generally contain some blood-vessels, and sometimes are very vascular; the walls of the blood-vessels are composed of sarcomatous elements, as is seen in sarcomata in other parts of the body. They usually bulge towards the vitreous cavity, where the retina is seen to be pushed forwards in front of the tumour. They have an even and smooth convex surface, so long as the lamina vitrea remains intact. When they perforate this membrane it grows more rapidly, becomes hour-glass shaped, and presents an irregular granular surface. Sometimes there is also effusion of serum or blood beneath the retina. They may increase so as to fill the whole globe and distend its walls before invading the extra-ocular tissues of the orbit; but in many cases the tissues outside the sclerotic are affected by the new-growth, whilst the tumour within the globe is quite small; in these cases the cells pass to the outside by means of the sheaths of the blood-vessels, which are seen to be thickened and altered by the presence of cells similar in character to those of the tumour.

The state of tension of the globe is of importance, as it helps us to form some idea of the progress which the new-growth may have made. Thus, if the tension has steadily increased to $+1$, $+2$, or $+3$, we infer that the sclerotic coat is still unaffected. If tension is reduced from $+1$, 2, or 3 to normal, this indicates that there may be thinning of this tunic. Should the tension be diminished to -1, -2, or -3, we know that the sclerotic has given way in one or more places, and so offers no further resistance to the intra-ocular fluids.

The neighbouring lymphatic glands are not affected, but secondary sarcoma is liable to be set up in distant parts of the body, the cells being conducted from this primary source by

means of the blood-current. The liver is the organ which is usually first affected in this way.

The period of duration of sarcoma of the choroid varies from a few months to several years.

The only intra-ocular tumour for which it might be mistaken is that of glioma, which we shall see only occurs in young children.

The *treatment* consists in the enucleation of the eye as soon as the disease is recognised.

In removing the eye, it is well to take away 4 to 5 mm. of the optic nerve, and to examine the cut end of this after removal. If it should be found to be pigmented or thickened, as much of the remaining nerve as possible should be removed, as well as any other tissues that may be considered to be attacked by the new-growth. Besides this removal with the scissors or knife, the treatment of the orbital contents by means of chloride of zinc paste should be rigorously carried out, as the only possible means of saving the life of the patient.

Congenital Affections of the Tunica Vasculosa.

Irideremia, or congenital absence of the iris, is occasionally met with. Sometimes the iris is not altogether absent, but is only represented by a mere rudimentary band of tissue, occupying the periphery of the anterior chamber. This affection is often accompanied by other defects of the eye, such as partial dislocation of the lens, cataract, nystagmus, and imperfect power of accommodation.

Coloboma iridis consists in a congenital cleft in the iris. It is usually directed downwards, or downwards and slightly inwards, and may easily be mistaken for the gap which is made by iridectomy. It varies in extent, and sometimes occurs in both eyes. It is generally accompanied by coloboma of the choroid.

Persistent remains of the pupillary membrane are sometimes found. This membrane is a fœtal structure, which closes the aperture of the pupil. Normally it disappears before birth. When persistent, it appears as one or more very slender threads extending across the pupil, and attached to the anterior surface

Plate VI.

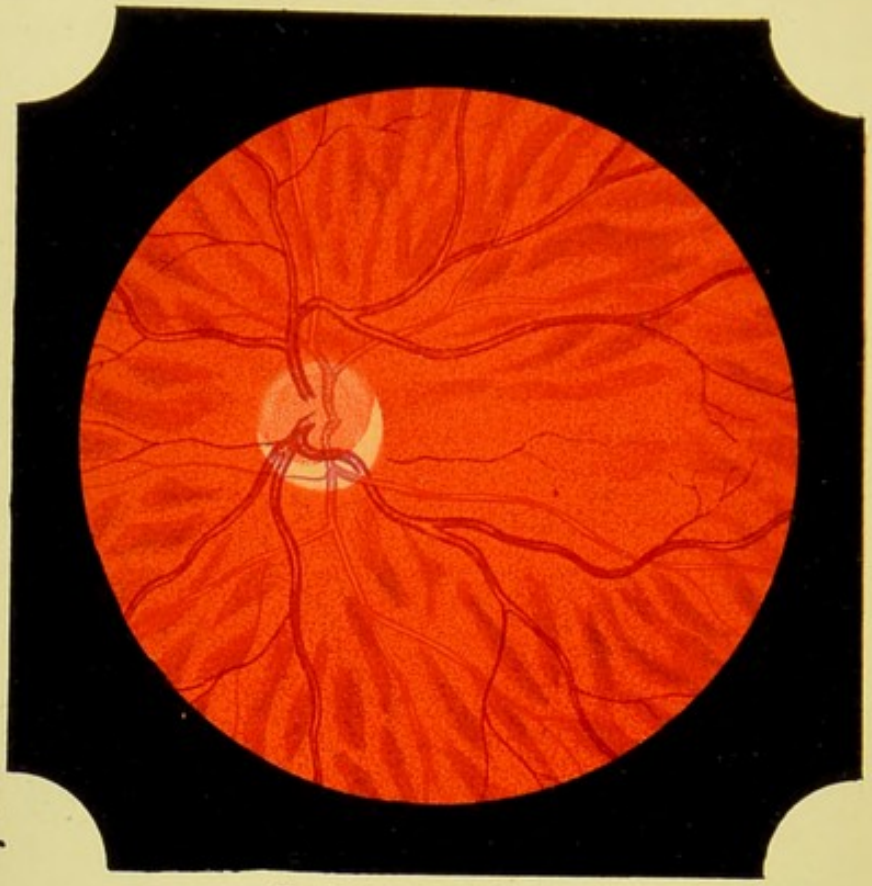


Fig. 1.—Congenital Crescent.

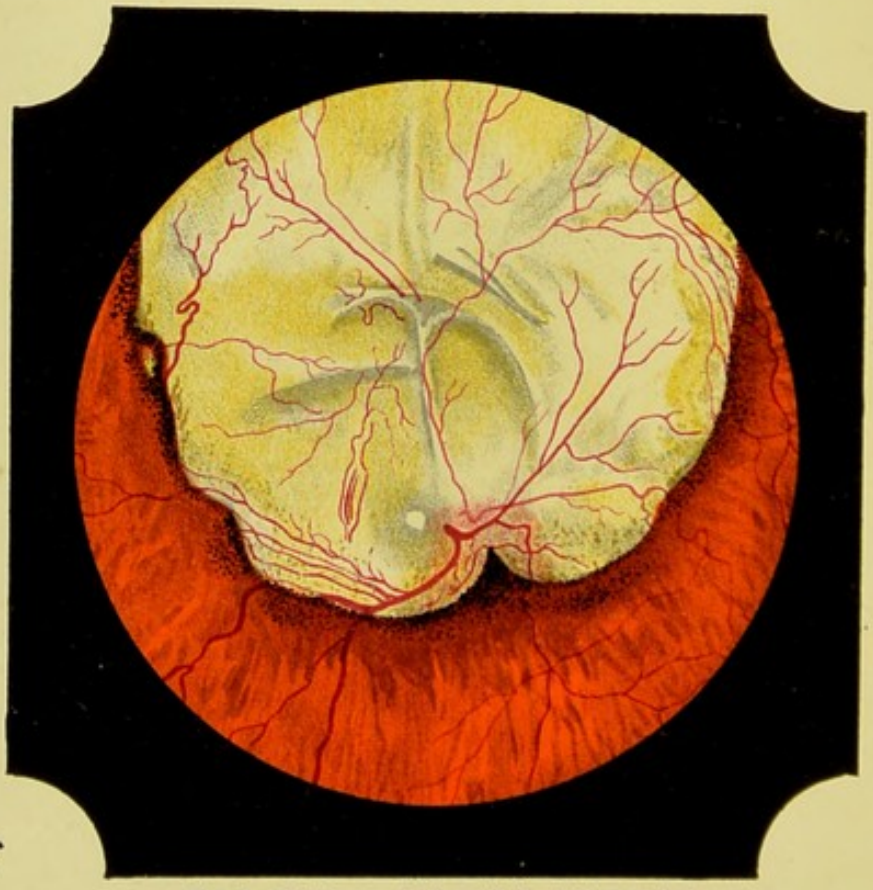


Fig. 2.—Coloboma of Choroid (*by indirect method*).

Danielsson & Co., Chromolith.

of the iris. It can be best seen by the oblique focal illumination.

Coloboma of the choroid is a congenital deformity, which consists in the absence of a more or less considerable portion of this part of the tunica vasculosa at the lower and internal part of the globe. When examined by means of the ophthalmoscope, it appears of a bluish-white colour; a few small vessels are seen scattered over its area, and masses of pigment, varying in quantity, are sometimes present. The surface of the sclerotic often appears very irregular. The extent of the coloboma is variable; it usually extends from the edge of the optic disc nearly as far as the ciliary body. It may embrace the optic disc, in which case the latter is changed in appearance, and looks as if it were hyperæmic by contrast with the white area round it. It may occur in the yellow spot region: it is often accompanied by a coloboma of the iris. Occasionally it occurs in both eyes, but when unilateral the left eye is most commonly affected. There is of course a large scotoma in the visual field, corresponding to the extent of the coloboma, but otherwise the sight in some cases is fairly good.

Polycoria is a peculiar condition in which the natural pupil is divided into two or more apertures by bands of iritic tissue. It is an exceedingly rare condition. Sometimes the extra pupil is situated at the periphery.

Heterochromia (heterophthalmos) is a congenital colour peculiarity of the irides. It may be partial or complete. Partial heterochromia is that condition in which a segment of the iris differs in colour from the rest of the membrane; it may be symmetrical. Complete heterochromia is when the iris of one eye is of a different hue to that of the other; the colour of the father's irides will correspond to one, and that of the mother's to the other. Small dots of pigment on the iris may be mistaken for foreign bodies; they are usually, however, multiple and symmetrical.

Albinism, or congenital absence of pigment throughout the body, may be relative or absolute. In *absolute* albinism the pupils and irides appear pink from the reflections of the choroid, the iris also on account of the blood contained in its vessels. This condition is usually attended with defective visual acuity,

photophobia, and nystagmus. Upon ophthalmoscopic examination, the choroidal vessels are seen most distinctly as a pink



FIG. 60.
Bent Triangular Keratome.


FIG. 61.—Graefe's
Cataract Knife.

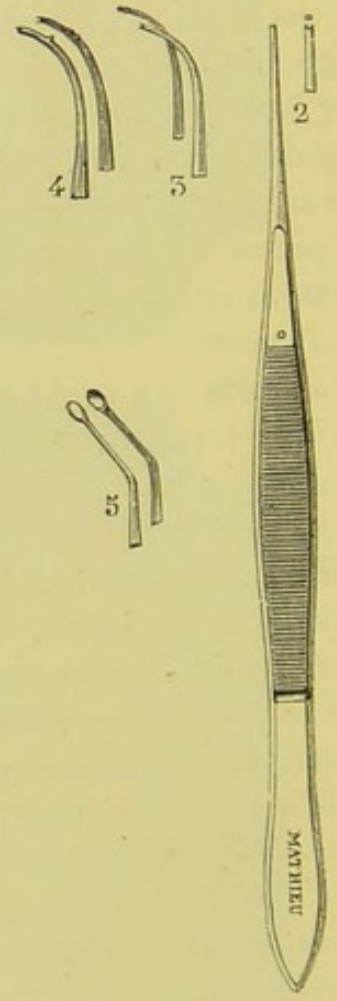


FIG. 62.
Iris Forceps.

fenestrated membrane upon a pale, almost white, background. The hair is usually white throughout the body. In *relative* albinism the hair is a pale straw colour; the irides present a pale

purplish hue, and do not completely shut off the choroidal reflex; the symptoms also are less marked. There is a tendency to acquire pigment as the child grows (for the child is invariably brought during infancy); the improvement, however, is rarely more than a change from the absolute to the relative condition.

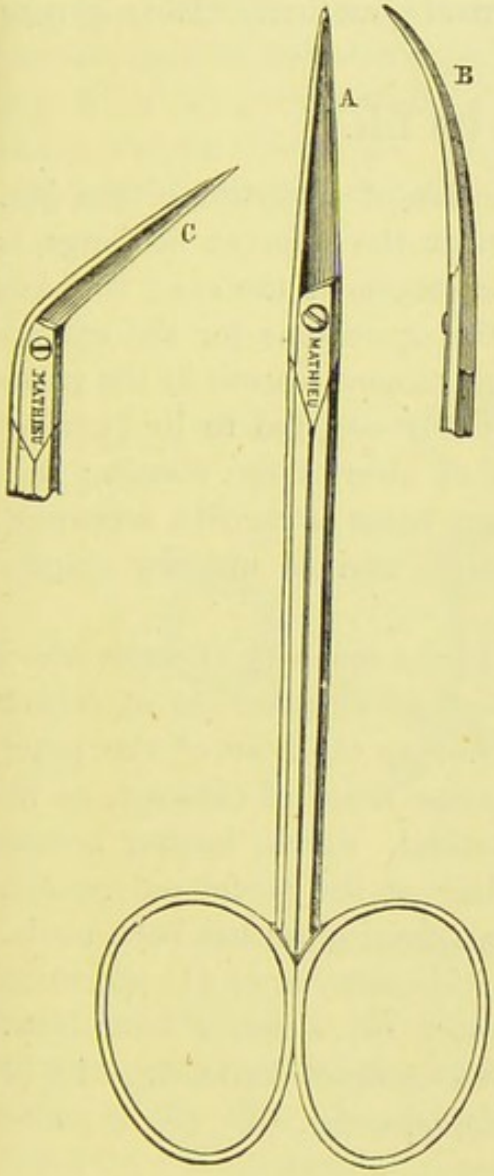


FIG. 63.—Iris Scissors.

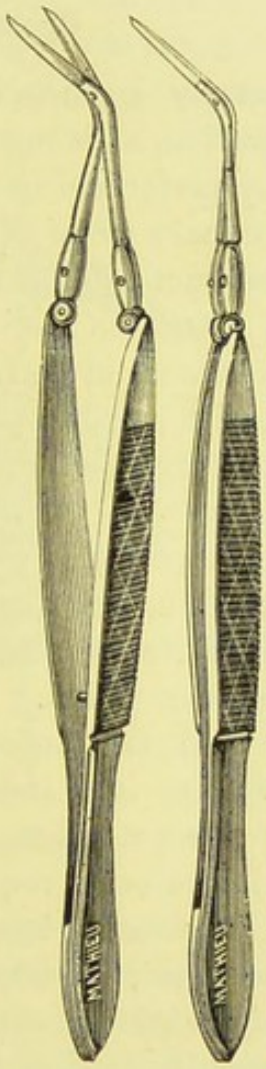


FIG. 64.—De Wecker's Iris Scissors.

Congenital crescent is a peculiar greyish-white crescentic patch immediately below or, in rarer instances, to the outer side of the optic disc. The disc, excluding the crescent, is usually oval, but with it appears circular or slightly oval in the opposite direction. These crescents present no marginal

pigment, which is so often seen in myopic crescents (compare fig. 1 opposite p. 201, with fig. 1 opposite p. 181); besides, they differ from the latter in being usually below the disc. It is very probable that this crescent is a partial coloboma of the choroid.

Corectopia, or eccentric pupil. The pupil may be congenitally misplaced—so much so that it may be situated quite at the periphery, close to the sclero-corneal junction. It is a rare deformity.

Operations on the Iris.

Iridectomy consists in the excision of a portion of the iris. This operation, as is mentioned under the different headings, is frequently performed in various affections of the eye; it forms the preliminary stage of some of the operations for the extraction of cataract; it constitutes a prominent feature in the treatment of glaucoma; it is occasionally resorted to in purulent infiltration, and in certain forms of ulcer of the cornea; it is adopted, with great benefit, in many cases of chronic, recurrent, and serous iritis, of irido-choroiditis, and of anterior staphyloma.

Iridectomy is also resorted to in the majority of cases where an artificial pupil is required for *optical* purposes, as in central opacities of the cornea, which cover up the front of the pupil, and so prevent vision. Also in some forms of cataract, as the lamellar and the anterior pyramidal, which, having become stationary, are still sufficiently clear at the peripheral zone to admit of distinct vision, after an artificial pupil has been made.

The instruments required for iridectomy are: (1) speculum, fig. 44; (2) fixation forceps, fig. 45; (3) either a bent triangular keratome, fig. 60, or Graefe's cataract knife, fig. 61; (4) a pair of straight or curved iris forceps, fig. 62; (5) a pair of iris scissors, figs. 63 or 64.

The operation varies in detail according to the object with which it is performed. It is divided into two stages: the first stage consists in opening the anterior chamber by an incision of the sclerotic or the sclero-corneal junction; the second in seizing, drawing out, and excising the portion of iris to be removed. When the operation is intended for the relief of glaucoma, or for the purpose of subduing or preventing inflammatory affections,

the iridectomy should be made in the upward direction, so that the gap thus formed in the iris shall be situated beneath the upper eyelid. The patient must be thoroughly cocainised upon a firm table or couch, of such a height that his head reaches the level of the umbilical region of the operator, who stands behind the patient's head. The eyelids are kept open by means of a spring-stop speculum (fig. 44), and the globe is held steady by seizing the conjunctiva and subconjunctival tissue with fixation forceps (fig. 45) at the part immediately opposite to that at which the incision is about to be made. A bent triangular keratome (fig. 60) is then deliberately inserted into the sclerotic at from 1 to 2 mm.

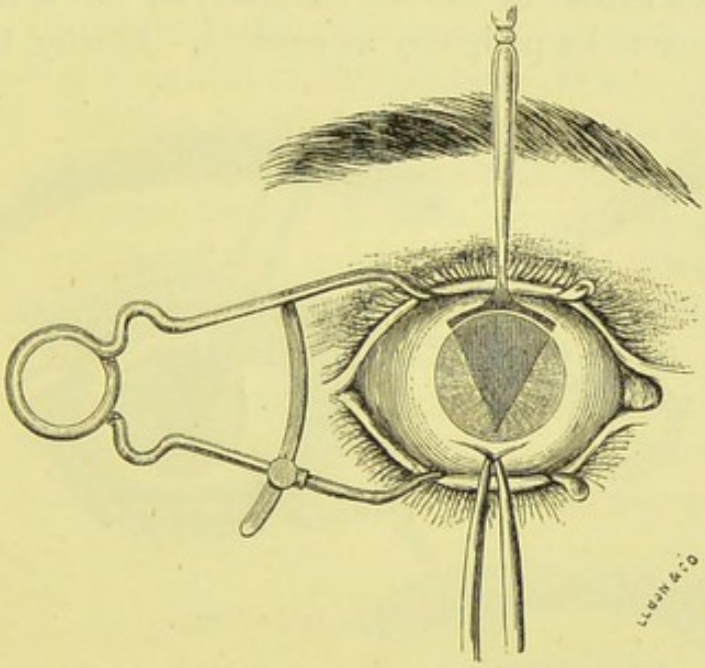


FIG. 65.—Iridectomy with Keratome.

from the edge of the cornea, and pushed downwards across the anterior chamber until the wound thus made is from 6 to 8 mm. wide (see fig. 65). In doing this, the instrument is passed in obliquely and in such a direction that if continued it would cause a wound of the iris and lens; as soon, therefore, as its point is seen through the clear cornea, the handle is slightly depressed, so as to bring the blade into a plane anterior and parallel to that of the iris (fig. 65).

The keratome is now steadily withdrawn. In doing this it is important to keep its apex well away from the plane of the iris and lens. Its withdrawal is accompanied by an escape of

the aqueous, which may cause protrusion of the iris between the lips of the wound.

The keratome is now laid aside, and the fixation forceps entrusted to an assistant, who, if necessary, holds the globe in a state of slight rotation downwards, but *without undue pressure or traction.* The closed iris forceps (fig. 62) are now passed into the anterior chamber, the iris is seized near its pupillary edge, and dragged just outside one angle of the wound; whilst slight traction is made upon it in this position a snip is made through its outer part with the iris scissors (figs. 63 and 64) in the manner shown in fig. 66; the portion of iris held in the forceps is then gently drawn across to the other angle, and the excision completed as near to its periphery as possible. Finally, the curette,

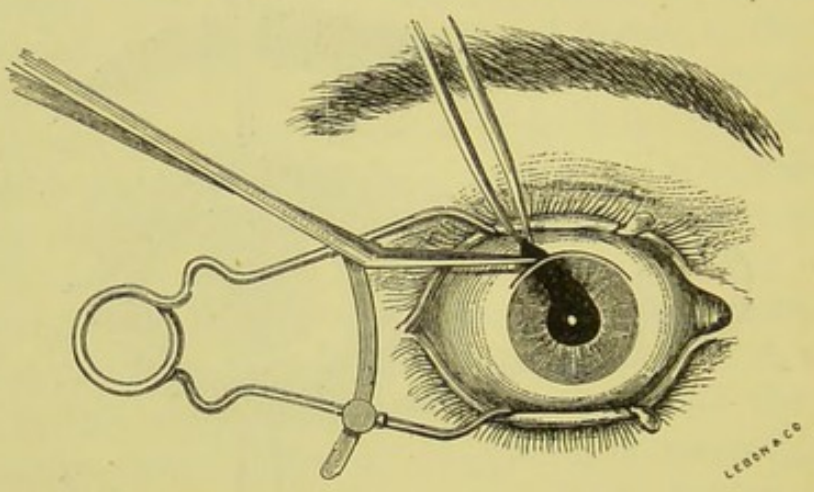


FIG. 66.—The Iridectomy.

or the probe (fig. 39), should be passed into the angles of the wound, so as to liberate any portion of iris that is entangled there, and the edges of the wound are brought into exact apposition. The speculum is then removed, the eyelids are gently closed, and a light compress of wet lint and a bandage are applied.

When the anterior chamber is very shallow, by the bulging forwards of the iris and crystalline lens, the danger of wounding the latter is lessened by the use of the linear knife (fig. 61), as in the preliminary iridectomy for cataract extraction (see Cataract). Some surgeons, however, always make use of the linear knife in performing iridectomy.

Mr. Streatfeild makes an incision at the periphery of the cornea by the use of a Sichel's knife. See Cataract.

When the operation is required for optical purposes only, the position of the new pupil necessarily depends upon that of the lesion of the cornea. The best position, when possible, is either downwards and slightly inwards, or straight downwards. The object here is not to remove a large portion of the iris, but only so much as is necessary for distinct vision. Instead of the large bent keratome, a narrower one (broad needle, fig. 67) is employed for the first stage of the operation. The position of the first incision must depend upon the situation in which the new pupil is required. When this is only slightly eccentric, the incision can be made just within the margin of the cornea. When the pupil is required to be opposite the margin of the cornea, the incision must be made in the sclerotic, about 1 mm. beyond the sclero-corneal junction. The width of the incision should in either case be at least 3 mm. The globe is fixed by the assistant. The iris forceps (fig. 62) are now passed into the anterior chamber, and the iris seized at its pupillary edge and gently withdrawn through the wound, and, whilst held in this position, the


FIG. 67.—Bent Broad Needle.

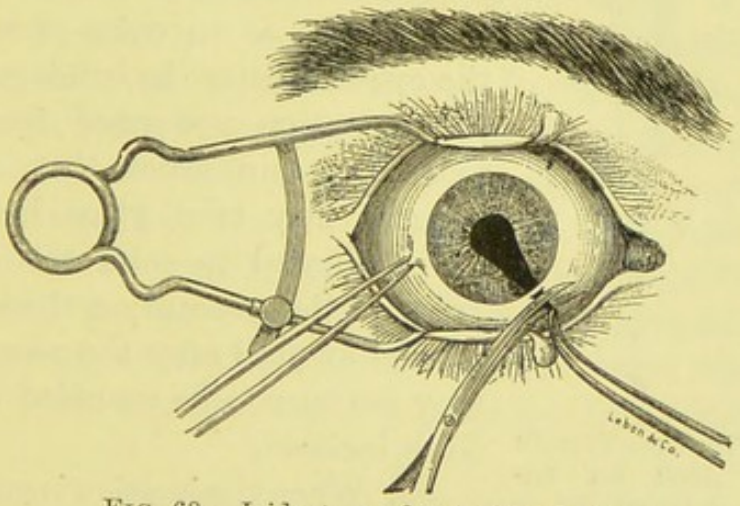


FIG. 68.—Iridectomy for Artificial Pupil.

portion which is outside the wound is snipped off close to the globe with the iris scissors (see fig. 68).

When the pupil is required to extend quite to the margin

of the cornea, slight pressure should be made upon the globe with the scissors as the iris is being cut away.

Instead of the iris forceps, a Tyrrel's hook (fig. 69) may be used. This is introduced on the flat, and passed as far as the centre of the pupil; it is then half rotated downwards, so as to catch the pupillary edge of the iris, then once more turned on the flat and withdrawn, by which means the iris is extracted, and cut off as before.


FIG. 69.—Tyrrel's Hook for Iridectomy.

The accidents and complications of iridectomy. — 1. The lens may be wounded, either during the insertion or the withdrawal of the keratome. This is a very serious accident, as it is sure to be followed by partial or complete cataract.

2. The blade of the keratome may get between the layers of the cornea, instead of passing directly into the anterior chamber. This accident arises from it being held too obliquely at the *commencement* of the incision. As soon as this condition is discovered, the instrument should be immediately withdrawn, and another position selected for a fresh incision; if, however, the blade has finally entered the anterior chamber, so as to cause escape of the aqueous, the eye had better be bandaged up at once, and the operation postponed for at least twenty-four hours, in order that a re-secretion of aqueous may take place before the knife is again allowed to enter the anterior chamber. Without this precaution, the iris and lens are so pushed forward after the escape of aqueous that they are sure to be wounded at the time of the fresh incision.

3. When the incision is made in the sclerotic, there may be considerable hæmorrhage into the anterior chamber either before or after the excision of the iris. The blood can usually be made to flow out by depressing the upper lip of the wound with the curette. When the excision

of the iris is completed, no anxiety need be entertained on account of the presence of a moderate amount of blood in the anterior chamber, as it usually becomes absorbed within a few days.

Iridodesis (G. Critchett) consists in drawing the pupillary edge of the iris through a small opening in the margin of the cornea, and securing it by a fine silk ligature on the outside.

The incision is made immediately in front of the sclero-corneal junction, by means of a broad needle, bent at an obtuse angle. The needle is then removed, and a loop of fine black silk is placed immediately around the wound. A Tyrrel's hook or a pair of iris forceps is then passed through the loop and wound into the anterior chamber, and the pupillary edge of the iris seized and withdrawn through the wound to the desired extent. Whilst the iris is held in this position by the operator, the two ends of the ligature are picked up by the assistant, by means of broad cilia forceps; they are then tightened close to the surface of the cornea, and the knot is completed. The strangulated portion of iris quickly shrinks, and the ligature can be removed after a few days. By this means the original pupil is shifted to one side, and a new somewhat pear-shaped pupil is formed.

This method is particularly useful in certain cases of conical cornea and lamellar cataract, also where a central nebula of the cornea is sufficient to blur the vision, though not to exclude the light; the original pupil being obliterated by the traction upon the iris, the rays which formerly passed through the nebula are now excluded, whilst the new pupil only admits those rays which pass through the clear part of the cornea. Iridodesis was formerly practised somewhat extensively by G. Critchett, Bowman, and others; but the occurrence of sympathetic irritation and of sympathetic ophthalmitis in a few cases where the operation had been performed has caused it to be less frequently adopted.

Iridotomy (iritomy) consists in the formation of artificial pupil by simple incision of the iris. It can only be safely adopted when the crystalline lens is absent, and is mostly applied to those cases in which the iris has become tightly

drawn upwards towards the cicatrix as the result of inflammation after the extraction of cataract.

Operation.—The eyelids being separated, and the globe steadied, as in the previous operations, a narrow lance-shaped keratome (fig. 67) is plunged through the upper part of the cornea about 2 mm. from the sclero-corneal junction; it is then pushed onwards through the membranous exudation to the back of the iris, and finally withdrawn. The iridotomy scissors (fig. 64) are now passed through the corneal wound, their blades being closed; as soon as they reach the iris, one blade is passed behind and the other in front of that structure, which is now divided by a single snip from above downwards; this single incision is usually followed by immediate separation of the cut edges so as to form a slit-like or triangular pupil. In some cases it is necessary to make a second incision at an acute angle with the first, so as to include a V-shaped piece of iris, which can either be left to atrophy or be removed. My colleague, Mr. Anderson Critchett, has a dexterous method of detaching and bringing away this triangular piece of iris with the same iridotomy scissors.

Iridotomy is also practised by De Wecker and others for the production of artificial pupil in certain cases of lamellar cataract, &c.; the advantage claimed being that the small slit-like aperture thus obtained is better for optical purposes than the larger opening produced by even a small iridectomy. In such a case the incision in the cornea must be made at the side opposite to that at which the new pupil is required; it should be about 4 mm. wide. De Wecker's iridotomy scissors (fig. 64) are now carefully introduced to the anterior chamber; having reached the pupil, the blunt-ended blade is passed behind the iris, between it and the capsule; the other blade, which is usually gilt, is passed in front of the iris in the direction of the desired pupil; the iris is now divided by a single cut, and the closed instrument is cautiously withdrawn.

CHAPTER VII.

DISEASES OF THE OPTIC NERVE AND RETINA.

ANATOMY AND PHYSIOLOGY OF THE OPTIC NERVE—ASPECT OF THE HEALTHY DISC—ANATOMY OF THE RETINA—PHYSIOLOGY OF THE RETINA—ASPECT OF THE HEALTHY RETINA—PULSATION OF THE RETINAL VESSELS—CONGENITAL ANOMALIES—HYPERÆMIA OF THE OPTIC DISC—OPTIC NEURITIS—OPTIC ATROPHY—HÆMORRHAGES OF THE OPTIC NERVE—RETINAL ISCHÆMIA—EMBOLISM OF THE CENTRAL ARTERY—RETINAL HÆMORRHAGES—ALBUMINURIC RETINITIS—SYPHILITIC RETINITIS—PIGMENTARY RETINITIS—DETACHMENT OF THE RETINA—GLIOMA OF THE RETINA—PSEUDO-GLIOMA.

Anatomy and Physiology of the Optic Nerve.—Each optic tract arises by two roots, of which *the external* (anterior brachium) takes origin from three centres of grey matter—viz. the optic thalamus, the external geniculate body, and the anterior tubercles (nates) of the corpora quadrigemina—*the three primary visual centres* (Foster); while *the internal* (posterior brachium) arises from the internal geniculate body and the posterior tubercles (testes) of the corpora quadrigemina. The fibres which form the posterior brachium resolve into the inferior commissure of Gudden, and the fibres of Meynert; they are not true visual fibres. The true optic centres are connected with the cerebral cortex by a system of fibres—*the visual tract*—which pass upwards through the internal capsule in the hinder part of the main sensory tract and spread out in the *optic radiation* to the cortex of the occipital lobe. Its exact cortical centre has not at present been accurately determined, though it appears highly probable from recent *post-mortem* examinations in cases of hemianopsia that it is situated in the cuneus and posterior extremity of the uncinate gyrus (lingual)—that is to say, at the apex of the occipital lobe, and probably more on the mesial than the external aspect of the hemisphere. A few

fibres of the optic tract are said to pass directly to the cortex without the interruption of basal ganglia (direct tract). *The*

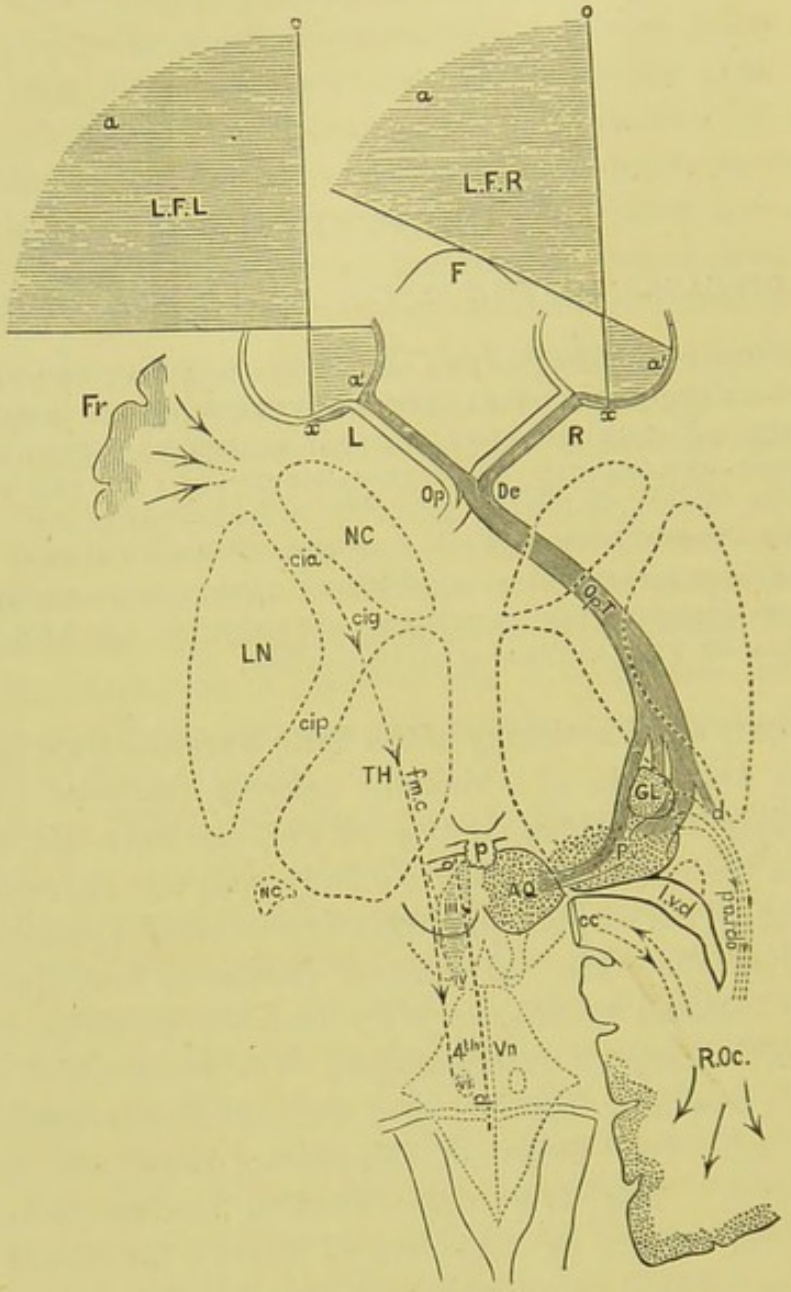


FIG. 70.—Diagram to illustrate the Nervous Apparatus of Vision. (Sherrington.)

L, left eye; R, right eye; o.x, optic axis; F, outline of face between the eyes; Op.T, right optic tract (shaded); Op. De, optic decussation; L.F.L and L.F.R, the left visual fields of the left and right eye respectively; G.L, corpus geniculatum externum; Pv, the pulvinar, and AQ, corpus quadrigeminum anterius (all stippled); Op. rad., optic radiation; R.Oc., the right occipital lobe, whose stippled cortex indicates the 'visual area'; d, the direct tract to cortex; cc, corpus callosum; l.v.d, descending horn of lateral ventricle; Fr indicates the cortical motor area for the eyes; f.m.c, the motor path from the cortex to the nuclei of the third, fourth, and sixth nerve-nuclei, iii, iv, vi.

optic tract formed by the union of its two roots then passes forwards along the posterior inferior surface of the optic

thalamus, winds round the crus cerebri, and runs along the side of the tuber cinereum to the front of the infundibulum, where it unites with the optic tract of the opposite side to form the *optic commissure* or *chiasma*. While crossing the grey matter forming the floor of the third ventricle it gives off the fibres of Meynert, and at the chiasma the rest of the fibres of the posterior brachium arch back along the opposite tract to the internal geniculate body of the other side. The fibres from the anterior brachium undergo semi-decussation: the greater part passes to the *nasal* half of the retina of the *opposite* eye, the rest supply the *temporal* half of the eye *on the same side* (fig. 70). From the optic commissure the two optic nerves arise, and pass forwards and outwards to the two optic foramina. As they pass through these, they become invested by prolongations from the pia mater and the dura mater of the brain. Each nerve is about 4 mm. in diameter, and its orbital portion is about 28 mm. in length. The nerve is made up of numerous bundles of nerve-fibres, with intervening septa of connective tissue. The nerve-fibres possess the white substance of Schwann, but are devoid of the external primitive sheath; the axis cylinders with their fatty insulation are supported by a very delicate network of fine connective tissue (neuroglia). The ophthalmic artery entirely supplies the optic nerve with blood.

Near the globe (about 10 mm. behind it) the optic nerve is penetrated by the central artery of the retina with its vein. These are accompanied by distinct lymphatic sheaths, and pass obliquely to the centre of the nerve. The central artery of the retina does not supply the optic nerve with blood, though it gives off a few minute branches immediately behind the lamina cribrosa, which pass forward in a parallel direction to supply that structure and the optic papilla.

The pial sheath is a fibro-vascular structure, which closely invests the nerve, and sends off numerous bands between the fibres of the latter, so as to form a network of trabecular tissue; the trabeculæ thus formed give off still finer connective-tissue filaments, which extend between the nerve-fibres. The pial sheath terminates anteriorly by blending with the inner fibres of the sclerotic at the edge of the optic disc. It is supplied with blood from the branches of the ophthalmic artery,

and thus, by its continuity with the pia mater, establishes arterial communication between the intracranial and orbital arteries.

The dural sheath forms a complete fibrous investment to the nerve, and terminates anteriorly by blending with the sclerotic at the optic nerve entrance.

The intersheath space is the space between these two membranes, and is considered to be a lymph space (Schwalbe). It is imperfectly divided by a delicate prolongation of connective tissue from the arachnoid membrane of the brain; this is attached partly to the dural, and partly to the pial sheath. The intersheath space communicates posteriorly with the subdural space of the brain, and anteriorly with certain lymph spaces in the optic nerve at the lamina cribrosa.

The optic disc or **papilla** (fig. 71) is formed by the radiating fibres of the optic nerve immediately after their passage through the openings in the sclerotic and choroid at the back of the eye. *The sclerotic opening*, as we have just seen, is guarded by the lamina cribrosa. In front of this is a delicate layer of connective tissue containing capillaries, which is derived from the choroid. *The capillaries* of the disc are supplied from three sources—viz. the posterior short ciliary arteries of the choroid, the central artery of the retina, and the arterial twigs of the pial sheath. These three sets of vessels anastomose freely at the optic disc. As the nerve-fibres pass through the lamina cribrosa they become divested of their medullary sheaths (white substance of Schwann), and are reduced to axis cylinders only, surrounded by a little transparent gelatinous substance (neuroglia). Being thus rendered quite transparent, they radiate towards the retina.

When examined with the ophthalmoscope, the healthy optic disc usually appears as a whitish circular area surrounded by the orange-coloured groundwork formed by the choroid. It usually has a slight pinkish tint, such as is presented in figs. 1 and 2, opposite p. 177; but its appearance is subject to numerous slight variations, which can only be learned by frequent examination of healthy fundi. The white reflection is caused chiefly by the lamina cribrosa, which shines through the transparent nerve-fibres, partly by the white substance of the nerve-sheaths which terminates just behind the disc; it is usually most marked at the outer part of the disc, where the fibres are

thinnest. The pinkish tint is due to the presence of capillaries, and is more marked when these are distended than when they contain but little blood. In fair persons, where the pigment-layer of the retina is thin, the disc often appears darker by contrast with the rest of the fundus than in persons of dark complexion. It occasionally happens that the disc looks quite white, although the visual and other functions of the eye are normal.

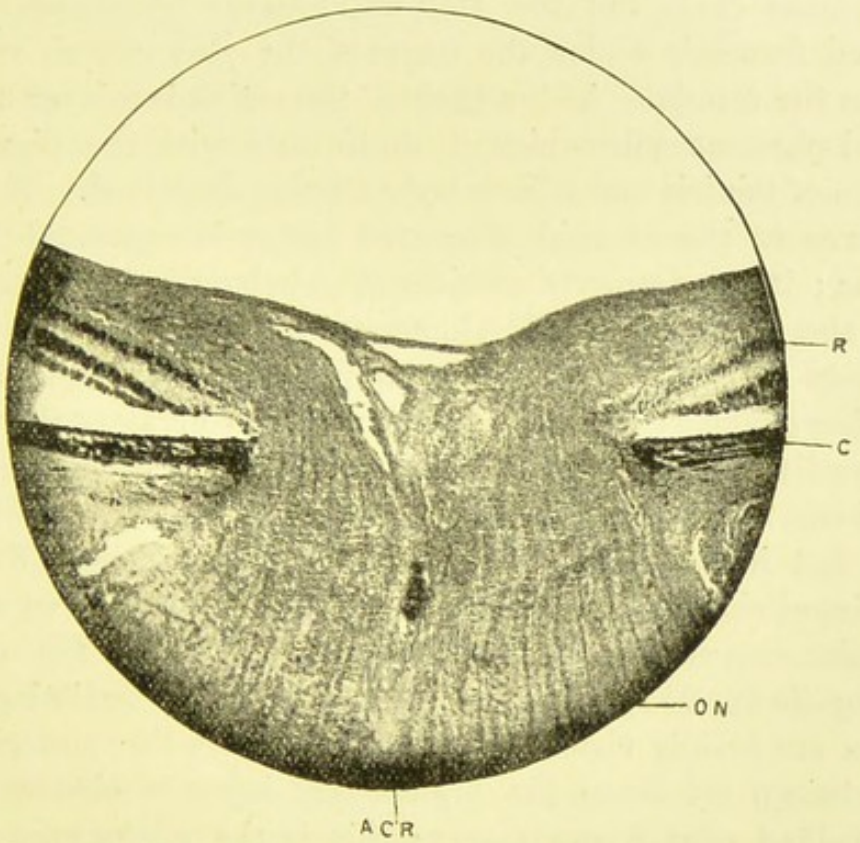


FIG. 71.—Normal Optic Disc. (Photomicrograph × 75.)
R, retina; C, choroid; ON, optic nerve; ACR, arteria centralis retinæ.

The central artery of the retina is seen to emerge from the depths of the optic nerve rather to the inner side of the centre of the disc; it sometimes divides before traversing the lamina cribrosa, but more commonly its point of bifurcation is anterior to that structure, and can be seen from the front. The two chief divisions thus formed pass vertically, the one upwards and the other downwards, to the retina (see Retina). The central vein accompanies the artery, and is distinguished by its somewhat darker colour and larger size.

Along the margin of the disc there is often seen a small

patch or line of dark pigment. It may occur at any part of the circumference, and is of no pathological importance.

The retina is a delicate membrane containing the terminal end-organs of the fibres of the optic nerve, supported by a connective-tissue framework. It lies between the choroid and the vitreous humour, and extends from the optic disc to the outer part of the ciliary processes, where it presents a finely indented border, the *ora serrata*. At this point the nervous elements of the retina cease, but the connective-tissue framework is continued forwards under the name of the *pars ciliaris retinæ* as far as the zonula. At the back of the retina is a layer of hexagonal pigment-cells which is continuous with the pigmentary layers of the iris and ciliary body already described. This layer adheres to the choroid when the latter is separated from the retina; it was formerly considered to belong to that membrane, but the study of the development of the part shows that it belongs to the retina. By carefully removing the anterior portion of the globe with scissors, and clearing away the vitreous (immediately after an eye has been excised from the living subject), we find that the inner surface of the retina is smooth, and that its substance is quite transparent. About 3 mm. to the inner side of the posterior pole of the globe is seen a white circular disc of about 1·6 mm. diameter. This is the *optic disc* or *papilla* (p. 214), from the centre of which the radiating retinal veins are plainly visible as red streaks. At the posterior pole the brown colour of the pigmentary layer is observed to be intensified over a small area; this is the yellow spot (*macula lutea*), and if the segment of the globe be placed in water and examined under a low power of the microscope, this area will be found to be depressed at the centre: the depression is the *fovea centralis*. In most cases also there will be found a yellowish appearance, hence the name of 'yellow spot' which has been given to this, the most sensitive portion of the retina, although in some cases the difference of colour between this region and the remainder of the retina is extremely slight. The yellow spot region is about 1·25 mm. in diameter, and is somewhat elliptical in shape, the long axis being horizontal.

Microscopic anatomy.—The elementary structures of the retina are arranged in several layers, the chief of which are

shown in fig. 72. These may be enumerated from before backwards, as follows:

1. The internal limiting membrane
2. The nerve-fibre layer
3. The ganglionic layer
4. The inner molecular layer
5. The inner granular layer
6. The outer molecular layer
7. The outer granular layer
8. The outer limiting membrane
9. The rods and cones
10. The pigmentary layer
11. The connective-tissue framework

1. *The internal limiting membrane* is very thin and imperfect; its inner surface rests against the vitreous humour, while its outer surface is in contact with the nerve-fibre layer, and is intimately connected with the terminal extremities of the fibres of Müller.

2. *The nerve-fibre layer* is formed by the fibres of the optic nerve on their way to the ganglion cells; these, as we have seen, consist simply of the axis cylinder surrounded by a little neuroglia.

3. *The layer of ganglion-cells* is composed of structures similar to those of nerve-centres. They are multipolar cells containing a nucleus and a bright nucleolus; their prolongations are directed inwards to communicate with the axis cylinders of the nerve-fibre layer, and outwards towards the inner molecular layer.

4. *The inner molecular layer* is composed of fine fibrillæ irregularly disposed amongst grey amorphous molecules.

5. *The inner granular layer* (inner nuclear layer) consists of two kinds of cellular elements, and two kinds of fibres. The larger cells are nerve-cells, and are similar to the bipolar ganglion-cells, having a large nucleus and a small nucleolus. Each of these cells has two tail-like processes—one passes to the outer granular layer to anastomose with the nerve-element of that part, the other goes inwards and is lost in the inner molecular layer. The other cells of this layer are connected with the fibres of Müller.

6. *The outer molecular layer* is similar to the inner molecular.

7. *The outer granular layer* (or outer nuclear) consists of

nerve elements and of connective-tissue elements, like the inner granular layer. The nerve elements consist of bipolar cells (containing nuclei and granules), from which delicate fibres pass inwards to the inner granular layer, and outwards to the rods and cones. The nuclei thus connected with the cones are situated nearer to the external limiting membrane than those communicating with the rods, the cone-fibres being shorter than the rod-fibres.

8. *The external limiting membrane* is the expansion formed by the terminal extremities of the fibres of Müller. It is a well-

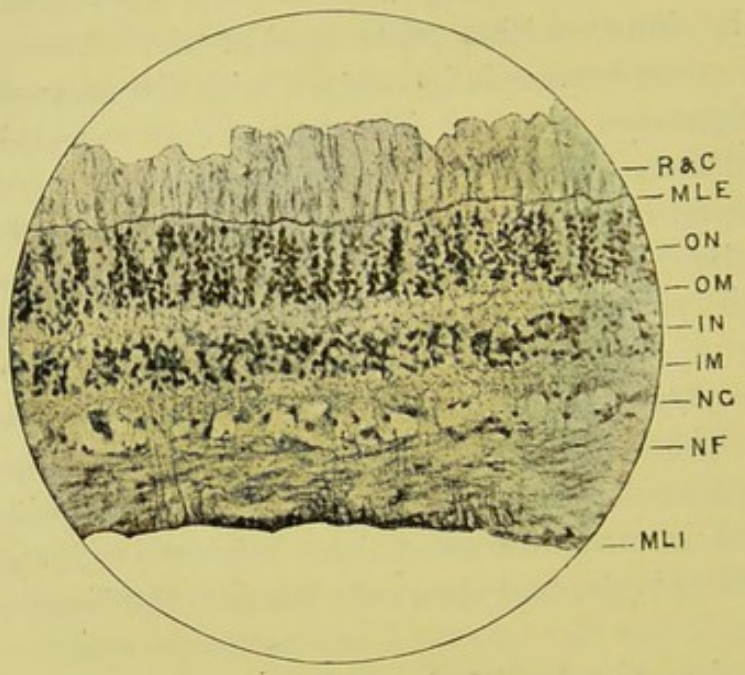


FIG. 72.—Normal Retina. (Photomicrograph × 300.)
R and C, rods and cones; MLE, membrana limitans externa; ON, outer nuclear layer; OM, outer molecular layer; IN, inner nuclear layer; IM, inner molecular layer; NC, nerve-cell layer; NF, nerve-fibre layer; MLI, membrana limitans interna. (*Note.*—Pigmentary layer absent.)

marked membrane and separates the outer nuclear layer from the rods and cones.

9. *The layer of rods and cones* is the most important part of the retina. The rods are cylindrical in form; the cones are shorter, thicker, and bulged at the inner extremity, whilst they terminate externally by a tapering filament. The rods and cones are placed side by side, perpendicularly to the plane of the retina, between the external limiting membrane and the pigmentary layer. They are divided into two segments—an outer and an inner. The outer segments present a fibrillated structure,

and have a remarkable tendency to split up spontaneously into highly refractile, superposed, circular discs, presenting the appearance of a pile of coins; they are unaffected by carmine, iodine, and other stains. The inner segments are singly refractile, stain with carmine, are finely fibrillated, and are connected by fine filaments with the nuclei in the outer granular layer. The broad base of the cones is seen to be connected with a prominent nucleated cell immediately subjacent to the external limiting membrane, from which a nervous filament can be traced inwards as far as the external molecular layer, where it becomes lost to view. In the dark, the cones protrude into the pigmentary granules and appear pedunculated; when exposed to light they retract and appear sessile on the membrana limitans externa.

10. *The pigmentary layer* bounds the retina externally. It consists of a single layer of hexagonal nucleated cells. The outer surface of each cell is smooth, flattened, and devoid of pigment; the inner surface is loaded with pigment-granules, and is prolonged by filamentous processes into the region of the rods and cones.

11. *The connective-tissue framework* is composed of fibres called the *fibres of Müller*, which traverse the various retinal layers from the external to the internal limiting membrane, and which spread out on reaching each of these layers. Some writers assert that the fibres of Müller are epithelial structures, and do not belong to the connective tissues, being derived from the ectoderm, or neuro-epithelial layer of the embryo.

At the yellow spot the structures just mentioned become greatly modified. There are no rods, and the cones which occupy this region are elongated, and narrower than in other parts of the fundus. All the other layers are greatly thinned at the fovea centralis, but towards the margin of this they are for the most part thicker than over the rest of the retina. The ganglionic layer is especially increased in thickness. The nerve-fibre layer becomes gradually thin towards the edge of the fovea, owing to the dipping of its fibres to join the ganglion-cells.

At the ora serrata the layers of the retina terminate almost abruptly; only the fibres of Müller are continued as trans-

parent, columnar, epithelial-like cells, each with an oval nucleus (Schwalbe).

The vascular supply of the retina is derived entirely from the central artery of the retina, with the exception of a slight anastomosis with the choroidal vessels at the optic disc. There is no anastomosis with the ciliary vessels at the ora serrata. The artery breaks up into an upper and lower branch on the disc. These branches then bend outward, giving off twigs in their course, and describe a large ellipse around the yellow spot. A great number of capillary meshes are formed around the latter and in its outer margin, but no vessels reach the fovea centralis. Each artery has generally a vein accompanying it, so that, as a rule, four chief vessels are seen upon the disc. The larger vessels occupy the nerve-fibre layer, but the capillaries ramify wholly in the middle portion of the retina, and never pass external to the inner granular layer. There are two chief networks of capillaries, one in the inner granular layer, and the other in the layer of ganglion-cells.

The lymphatics of the retina exist around the vessels in the form of perivascular lymph spaces. They can be injected from the optic nerve beneath the pial sheath (Schwalbe).

Physiology of the retina.—The rods and cones of the retina may be considered as the terminal organs of the optic nerve. Their function is to receive the waves of light which impinge on the retina, and to convert the vibrations of these into impulses which are capable of being conducted along the nerve-fibres of the retina, the optic nerve, and optic tract, to the brain (see fig. 70). The effect produced in the brain is perceived by the mind as the sensation of *light*. The organ in the brain with which these are connected being incapable of conveying to the mind any other sensation than that of light, the same sensation is produced whether the stimulation is mechanical, electrical, or what not, and in whatever part of the course of the conducting chain it is applied.

It is generally believed that the ethereal undulations which constitute light, having traversed the retina, are reflected from the choroid. In their passage back through the retina they are polarised by the outer segments of the rods and cones, and the luminous movements are changed into molecular movements

which traverse the retinal layers to reach the nerve-fibres, whence they are conducted to the brain.

In consequence of the optical properties of the eye and the arrangement of the retinal elements, each of the latter receives light from one point in the visual field, and from no other; this correspondence between the element which is excited and the position of the point from which the light proceeds enables us to judge of the relative position of the points where images are formed in the retina. Our judgment, however, receives much unconscious support from other senses, and many sensations which seem to be simply visual—such as the sense of size, distance, and solidity—are in reality complex, and depend to a great extent on the teaching of experience, on muscular sense which tells us the position the eyes are in, on the amount of convergence and accommodation used, and on a comparison with well-known objects.

For *distinct* vision the image of the object must fall upon the yellow spot, or rather its central part, the fovea centralis. This is called *direct* vision, in opposition to *indirect* vision, which occurs when the image falls on any other portion of the retina.

In order that two points may give rise to separate visual impressions their images must be at least 0·002 mm. apart; for, since this is approximately the diameter of the cones, images which were nearer together than this would only stimulate one cone, and therefore give rise to but one visual impression.

Over the optic disc there is no retina, and therefore no perception of light—hence this point is called the blind spot, and its existence is shown by the familiar experiment of making a dot and a small circle about 5 cm. apart, the dot being placed to the left. If, with the left eye shut, the right eye views the dot steadily when held near to and in front of the eye, the circle will usually be also in view. On moving the paper slowly away from the eye the circle will be found to vanish, and on moving it still farther away it will again come into view. When it vanished from sight its image fell wholly on the blind spot. This occurs when the distance of the dot from the eye is about four times that between the dot and the circle. The percipient elements of the retina are the rods and cones, especially their outer segments. This is proved by the fact, firstly, that only

cones are found over the fovea centralis; secondly, that the vessels of the retina can be perceived entoptically under certain conditions. If a thin metal disc, having a pin-hole aperture at its centre and a piece of pale blue glass behind it, be rapidly moved in a small circle in front of the pupil while we steadily look through the pin-hole at a white cloud, a complete outline of all the network of capillaries around the fovea centralis can be speedily obtained. Purkinje's experiments, as described in text-books of physiology, also show the existence of the blood-vessels to be in front of the sensitive elements of the retina.

Corresponding retinal areas.—In order that the two retinal images of an object may give rise to a single visual impression, it is necessary that images should fall upon corresponding retinal areas. Thus the upper halves of the retinæ correspond, and also the lower halves; but the nasal side of one retina corresponds to the temporal side of the other, and *vice versâ*. When we see (in indirect vision) to the left side, it is not so much with the external part of the right as with the internal part of the left retina, and *vice versâ*. Now all rays affecting the external aspect of the retina come from the nasal *visual field*; and this field, tested separately for each eye, is always found deficient in extent compared to the temporal visual field, even when the influence of the projecting bridge of the nose is eliminated (Landolt). It is probable that it is only when the images fall near the central part of the retina that they continue to form a single visual impression; when one falls near the centre, and the other on a very peripheral part, the latter image, being less intense, is disregarded.

The ophthalmoscopic appearance of the retina.—When the healthy fundus is examined by the direct method, and with a bright illumination, the retina is, in the majority of cases, found to be perfectly transparent. It reflects little or no light and offers no resistance to that reflected from the choroid, and is therefore quite invisible—in fact, were it not for the presence of its blood-vessels, it would be impossible by this test alone to assert that the retina existed. When only a feeble illumination is used, a slight brilliant reflex can be obtained from the region immediately surrounding the optic disc. This is caused by reflection of the light from the curved surface, where the fibres of

the nerve are spreading out to reach the retina. The appearance is difficult to describe: it varies with each tilting of the mirror, is somewhat like the reflection from shot-silk, and is lost in the red reflex from the choroid when the intensity of the light is increased. In certain cases, however, there is a retinal reflex of this nature whatever the intensity of the illumination; this usually obtains in young children, and in persons of very dark complexion, where the choroid is highly pigmented. Along the course of the vessels also this may be usually observed in the form of a bright line; it is distinguished from a pathological change by the fact that the reflection will shift from one side of the vessel to the other by the slightest movement of the mirror.

The yellow spot is to be sought on the outer side of the optic disc, at a distance equal to twice the diameter of the latter. In many cases, especially in adult fair persons, the healthy so-called yellow spot presents the appearance shown in fig. 1, opposite p. 177; that is, it differs but little, if at all, in colour from the surrounding fundus, and can only be distinguished from the other parts of the retina by the absence of visible vessels, and by its position with regard to the optic disc. In the majority of eyes, however, there is an intensification of the colour, giving an appearance similar to that shown in fig. 2, opposite p. 177. In some cases, more especially in young subjects, and dark eyes, a small, yellowish, somewhat brilliant spot is seen; this is the fovea centralis. It is surrounded by an ill-defined dark area, and around this again there is sometimes a greyish halo, which changes its appearance when the mirror is tilted.

The vessels of the retina are easily distinguished from those of the choroid by their radiating course, their dichotomous mode of branching, their clearness of tint, and their well-defined outline.

The peripheral as well as the central portions of the retina should always, as far as possible, be examined; these are better seen when the pupil has been previously dilated. The ophthalmoscope should be held as close to the cornea as possible (about 5 mm.), and the patient told to look successively in the outward, inward, upward, and downward directions; this brings into view the outer, inner, upper, and lower portions of the retina respectively. In order to see the lower portion when

the patient looks downwards, it is necessary to elevate the upper lid with a finger of the hand which is not holding the ophthalmoscope. The examination of the peripheral parts of the fundus is especially important, because certain morbid conditions—such as pigmentary retinitis, disseminated choroiditis, detachment of retina, and other affections, often make their first appearance in that part, whilst the central portions are apparently normal.

The arteries of the retina are from two-thirds to three-fourths the size of the veins, they are lighter in colour, and their course is somewhat straighter.

Pulsation of the retinal veins is sometimes observed, even in normal eyes. This is only seen upon the optic disc, and various theories have been propounded as to its causation.

1. Donders considered it to be owing to the rhythmically increased arterial tension communicated to the veins, the vitreous body being less compressible than these. It occurs only on the disc because here the tension of the veins is most feeble. The pulsation thus appears in the diastolic arterial interval.

2. Schön ascribes it to the pulsation of the artery communicated to the vein as they lie together in the optic nerve.

Pulsation of the retinal arteries is very rarely found in normal eyes, although both arterial and venous pulsation can be produced by digital pressure upon the globe during ophthalmoscopic examination. When it does exist it may be due to one of two local causes: (i.) It may be nothing more than a pulsation communicated from the neighbouring vein, in which case the pulsation of the artery would succeed that of the vein. (ii.) It may arise from the fact that the branches at the disc are given off at right angles to the main trunk immediately after its bifurcation (Otto Becker).[1] With these rare exceptions, therefore, the existence of arterial pulsation at the optic disc is indicative of some pathological condition either of the eye itself, of the orbit, or of the general circulation—*e.g.*:

1. Arterial pulsation may be caused by increased intra-ocular pressure which prevents the retinal arteries from becoming filled except at the acme of the pulse-wave. It is not uncommon in glaucoma; and when not occurring spontaneously in glaucoma,

[1] *Archiv für Ophth.* vol. xviii. part i. p. 266.

it can usually be temporarily produced by very slight pressure upon the globe, whereby the tension is still more increased.

2. It is also occasionally seen in cases where the trunk of the central artery has become compressed, as in certain cases of optic neuritis, and in tumours of the orbit where the optic nerve is pressed upon.

3. The tension of eye being normal, arterial pulsation may be caused by low arterial tension, arising from deficient action of the heart. It is common in aortic regurgitation with hypertrophy of the left ventricle, in Basedow's disease, in syncope following loss of blood, and it is said to be present during the period of asphyxia in cholera.

Congenital anomalies.—Many changes are seen in the fundus oculi which exist at birth, and persist throughout life without changing in appearance or producing any deterioration in visual acuity or visual range. Such anomalies may be mistaken for diseased conditions, and consequently their recognition is essential in order to be able to arrive at a correct diagnosis. They may be present in the vascular coat—*the choroid*; or in the nervous tunic—*the optic disc and retina*. It is well to bear in mind that the retina, disregarding its pigmentary epithelium, is a transparent membrane with the exception of the blood contained within its vessels.

Congenital affections of the choroid have already been described, including changes in its colour and appearance, coloboma, and congenital crescent (p. 201). Though coloboma is described under Choroid, it must be remembered that the primary cause of the deficiency is a non-closure of the choroidal fissure, a cleft in the lower part of the optic cup, an epiblastic formation; this developmental deficiency in the nervous structure is attended with a similar flaw in the development of the choroidal coat. A coloboma of the choroid is therefore always associated with a *coloboma of the retina*, and a loss of a corresponding area of the upper half of the visual field. The retinal vessels, however, usually ramify over the exposed sclerotic coat, supported in an indefinite connective-tissue membrane (see fig. 2, opposite p. 201).

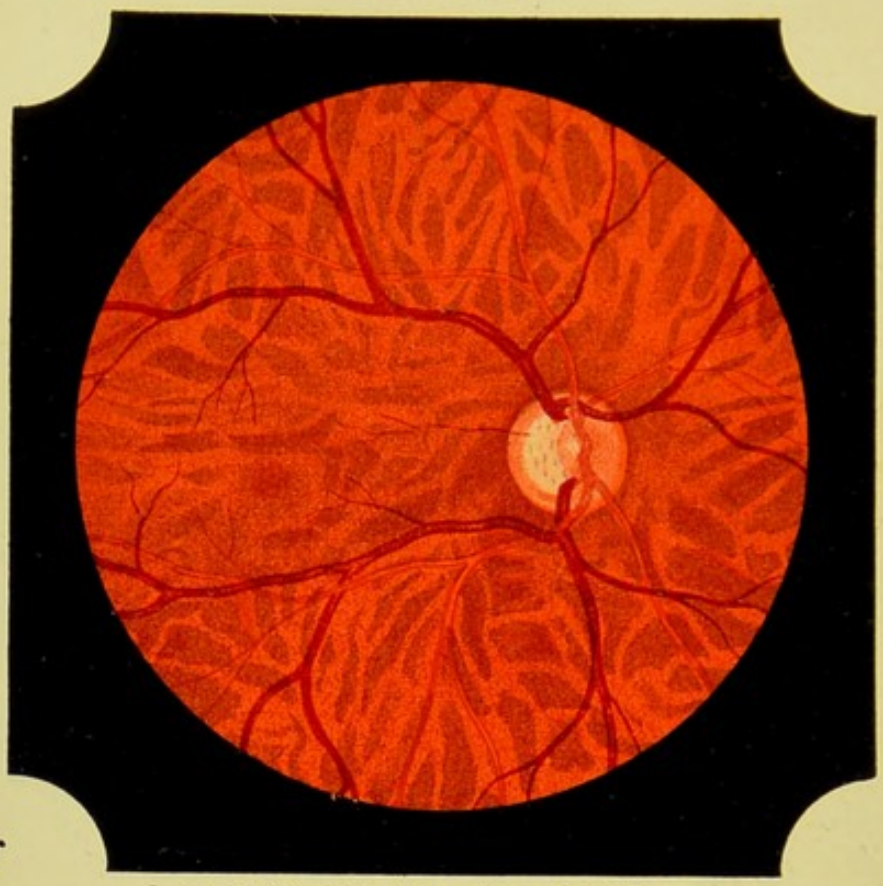
The following comprise most of the congenital peculiarities of the optic disc and retina.

Opaque nerve-fibres.—As we have seen (p. 217), the normal optic nerve-fibres, having passed through the lamina cribrosa, become, as a rule, entirely deprived of their medullary sheath, and are quite transparent both in the papilla and in the retina. In some cases, however, it is found that the medullary sheaths are persistent, and may be seen with the ophthalmoscope as opaque, brilliant, white patches, occupying more or less of the area and circumference of the disc, and extending towards the periphery of the fundus in comet-like processes. Sometimes only a single patch exists, forming a snowy-white spot on the edge of the disc; in other cases there are several of these; more usually, however, the opaque nerve-fibres are most visible where the fibres are naturally most abundant—that is, in the directions of the chief divisions of the retinal artery. In many cases they have a distinctly fibrillated appearance, more especially towards their free edges. They can be distinguished from morbid products by their brush-like extremities and the fact that *they are in front of the retinal vessels*, and that some part of the retinal artery can be seen to be embedded, as it were, in the midst of the opaque fibres (see fig. 2 on opposite page). They hardly ever occupy the region of the yellow spot.

Visual acuity may be quite normal as far as the opaque fibres are concerned, although this affection is often accompanied by other abnormal conditions, as hypermetropia, astigmatism, &c., which may cause deterioration of vision. *The visual field* also is normal, with the exception of the blind spot, which is generally large and irregular in proportion to the extent of the patch or patches of opacity.

Vascular peculiarities.—(*a*) Bifurcation of retinal veins is a rare condition occasionally seen; the division usually occurs near or on the disc. (*b*) Cilio-retinal vessels are sometimes present, and are recognised by appearing or disappearing at the margin of the disc, and by not being connected with the central vessels. They are usually small, and are not as a rule attended with much diminution in size of the arteria centralis retinæ. In rare cases the central artery is very small, and almost entirely replaced by cilio-retinal vessels. They are derived from the short posterior ciliary arteries. (*c*) White lines along the vessels may exist, and be mistaken for pathological changes, such as is seen after papillitis or neuro-retinitis. They are due to a prolongation of the connective tissue which supports the

Plate VII.



W.J.A.

Fig. 1.—Physiological cupping of Optic Disc.

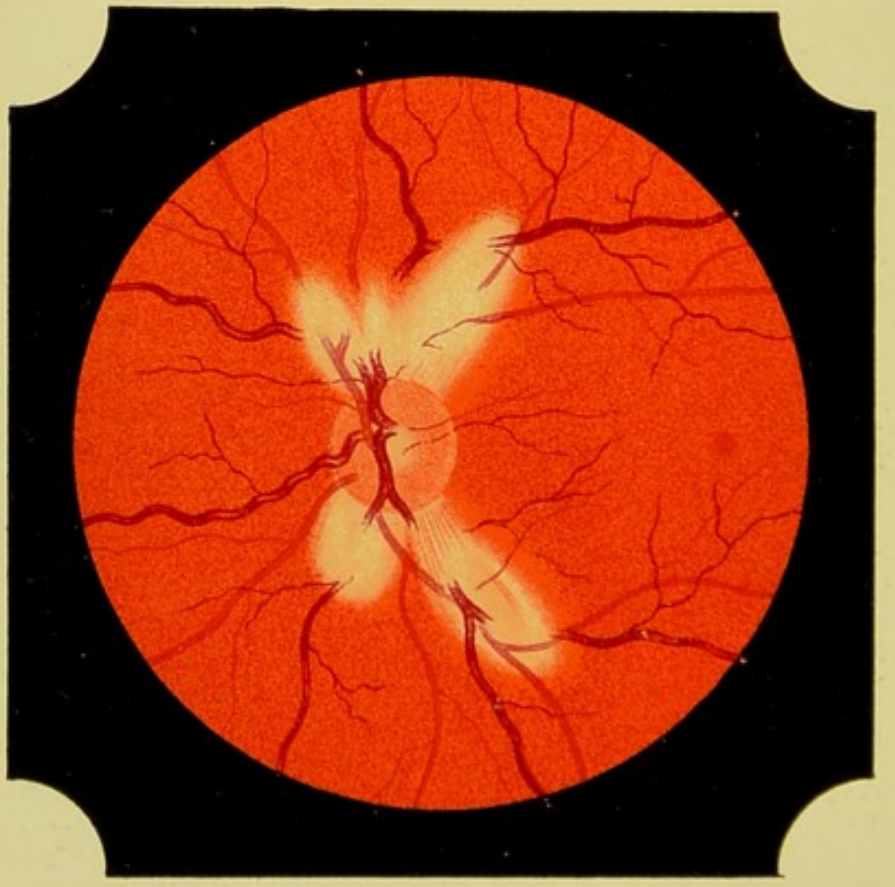


Fig. 2.—Opaque nerve fibres.

Danielsson & Co., Chromolith.

vessels while in the substance of the optic nerve beyond the lamina cribrosa. This tissue does not extend beyond the margin of the disc; in post-papillitic changes the white lines are invariably seen beyond the edge of the disc. (*d*) Remains of the hyaloid artery. The capsulo-pupillary membrane, which surrounds the fœtal lens to nourish it, is vascular and receives its blood-supply from a branch of the arteria centralis retinæ, the hyaloid artery, which traverses the vitreous in a special canal (canal of Stilling) to the posterior surface of the lens, where it breaks up into numerous branches, and supplies the membrane. Sometimes this vessel does not undergo complete atrophy. A few fibrous filaments may be seen floating in the vitreous, being attached posteriorly to the centre of the disc. Occasionally, the remains will extend to the posterior surface of the lens, at the posterior pole of which a white patch (posterior polar cataract) will be seen. Sometimes a small portion of the vessel will remain pervious with circulation through it; in such a case it appears in the form of one or more vascular loops. Newly formed vessels in the vitreous may be mistaken for persistent remains of the hyaloid artery; they differ, however, in being numerous and, as a rule, associated with some gross fundus lesion.

Pigmentary deposits.—Marginal pigment at the disc has already been referred to; it is more usual to see it at the outer side, though it may completely encircle the disc—*choroidal ring.* Pigment on the disc is rarely, if ever, seen. Peripheral pigmentation is a congenital anomaly which is sometimes met with, and is unattended with any visual defect or alteration in the disc or retinal vessels. Some interesting cases of this condition have been recorded with illustrations by Mr. Sidney Stephenson.[1] He points out that the deposit involves a sector of the fundus, that it is non-progressive, asymmetrical, and not attended with symptoms or other signs suggestive of pigmentary degeneration of the retina.

The physiological cup.—On examination by the direct method, the optic disc frequently presents an excavation at its centre, just at the point of emergence of the central vessels. This is due to exposure of the central part of the lamina cribrosa by the divergence of the nerve-fibres (see fig. 1, on the opposite page). The central hollow thus formed is known as the

[1] *Trans. Ophth. Soc.* vol. xi. p. 77.

physiological cup or pit; it is usually funnel-shaped, and varies considerably in extent, but it never extends to the extreme edge of the disc, as is the case in glaucomatous cupping. Moreover, it does not interfere with visual acuity.

The scleral ring is another feature of the normal disc which is frequently observed. It is a whitish ring, situated at the edge of the disc, which is caused by the aperture in the choroid being somewhat larger than that in the sclerotic, so that the edge of the latter is seen as a white band through the transparent nerve-fibres. It is often more visible on the outer side of the disc than throughout the rest of its extent, owing to the fact that the optic nerve-fibres are thinner at that part. It can generally be seen as a complete ring when the optic nerve-fibres are atrophied, as in chronic glaucoma and grey atrophy of the disc.

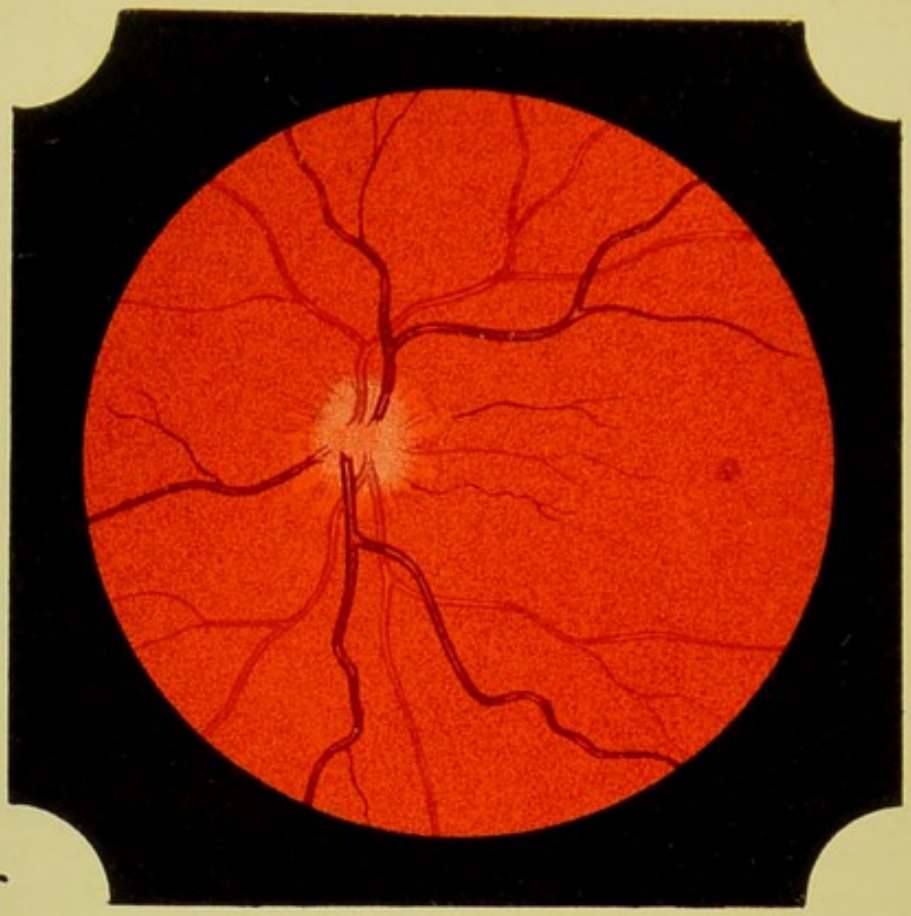
The optic disc is usually circular in form; in some cases, however, it appears somewhat elongated in one direction. This may be its real condition, in which case its form will be the same in whatever way it is examined; or the oval appearance may be due to astigmatism. If due to astigmatism, examination by the indirect method will show that the direction of its long axis and its length compared with the short axis vary with the position of the lens. The average diameter of the disc is about 1·6 mm.; its apparent size varies with the refractive condition of the eye. See Refraction.

Hyperæmia of the disc is characterised by increased redness. The large central vessels can be plainly seen, but the colour of the area of the disc is intensified; in severe cases its redness is only with difficulty distinguished from that of the surrounding region (see fig. 1, opposite p. 229). It is, as a rule, unattended by impairment of the visual function, although there may be hypersensitiveness to light (photophobia), early fatigue in reading, and indistinct pain in and around the globe.

Hyperæmia is frequently found in the subjects of hypermetropia and hypermetropic astigmatism. It is also common amongst those who are obliged to work for long periods in a bright light, such as gaslight. It is usually seen in the early stage of optic neuritis.

In some cases the congestion is of a passive or venous nature, resulting from obstruction to the return of blood to

Plate VIII.



W.J.A.

Fig. 1.—Commencing Optic Neuritis.



W.J.A.

Fig. 2.—Neuro-retinitis with hæmorrhages.

Danielsson & Co., Chromolith.

the heart; under these circumstances the veins of the disc are tortuous and distended, and its colour is deeper than that which occurs in active hyperæmia.

In treatment the cause of this affection must be borne in mind. Any existing error of refraction must be corrected by suitable glasses. Over-use of the eyes must be discontinued, and bright light avoided by the use of neutral-tinted glasses.

Optic Neuritis.—Papillitis.—The optic nerve may be inflamed in the whole of its course, or the signs of inflammation may be most marked at one particular point, either within the skull, within the orbit, or at the papilla within the globe.

It is with the last of these that we are chiefly concerned, and, following the suggestion of Leber, we propose to use the term 'papillitis' in preference to 'choked disc,' 'descending neuritis,' and other terms, which are misleading as involving theories of causation not yet proved.

The ophthalmoscopic signs of papillitis.—During the active stage the appearances are quite characteristic, and are as follow:

1. *Loss of the outline of the disc.*—The margin of the disc, which in a healthy fundus is so well defined, becomes gradually indistinct until it completely fades out of recognition. Congestion alone will cause the disc-outline to become obscure by changing the paler colour of the papilla to a hue similar to that of the surrounding fundus. When the second stage of inflammation sets in, the exudation entirely obliterates any existing trace of the disc. Its position is recognised by the entry and exit of the retinal vessels, also by a characteristic radial appearance which is often seen at the site of the hidden disc. These radii are caused by the fibres of the optic nerve, which spread out to form the nerve-fibre layer of the retina. In health they are transparent and invisible; inflammation renders them swollen and semi-opaque from the imbibition of inflammatory œdema.

2. *Change in colour.*—It has already been mentioned that the disc becomes redder than natural from hyperæmia; this redness, with the radial streaks, remains throughout the acute attack. Subsidence of the inflammation is shown by the centre of the papilla becoming pale, eventually white; this spreads peripherally, until a pale woolly white disc remains with an indefinite margin (consecutive atrophy).

3. *Swelling of the disc.*—Since the radial appearance around the entry of the arteria centralis retinæ extends outwards beyond the margin of the normal disc, it is customary to say that the disc is larger than natural. Again, if the direct method of ophthalmoscopic examination is adopted, it will be noticed that the details at the papilla are more clearly made out by the use of convex lenses; with the same lenses, however, with which the disc can be seen the details of the fundus of the periphery are blurred and out of focus, and the convex lenses must be reduced before the peripheral vessels are clearly seen. The cause of this is an undue prominence of the papilla or nerve-head from œdema and cellular infiltration. So great is the swelling of the disc in some cases that it can be seen distinctly with a lens as high as +6 D. The adjacent optic nerve, with the swollen disc, has been aptly compared to a champagne-cork.

4. *Interruptions in the course of the vessels.*—The exact point of entry of the retinal vessels is often obscured, and the arteries may be so hidden from view by the inflammatory exudation as not to be seen at all in the region of the disc, only appearing at the periphery of the striations. The veins, however, can usually be seen following a serpentine course through the œdematous papilla, here and there dipping down into the exudation which temporarily hides them from view. The exudation often produces a general haziness of all the details in the neighbourhood of the disc.

5. *Distension and tortuosity of the retinal veins.*—The exudation at the papilla retards the venous return and impedes to a less degree the arterial inflow. Mechanical congestion therefore occurs, and the veins consequently become distended and tortuous, and as they approach the swollen nerve-head they are seen to bulge forward and bend abruptly as they course to the centre of the papilla. The arteries, beyond being lost in the region of the disc, do not present any marked peculiarity; in severe cases they may be smaller than normal.

6. *Hæmorrhages.*—In severe papillitis, hæmorrhages are not uncommonly seen in the neighbourhood of the disc, usually along the course of the vessels, and at the periphery of the striations in the form of small dots, or linear 'torch-like' extravasations; large hæmorrhages are rare. Soft woolly white patches may be seen on or near the disc: these are old hæmorrhages, in which the

colouring matter has been absorbed, whilst the coagulum crowded with leucocytes remains; they eventually become absorbed.

This affection is seldom confined to the papilla; it can usually be observed to invade more or less of the surrounding retina.

In the post-papillitic stage these changes in the appearance of the disc undergo gradual subsidence. At the end of some weeks or months the opacity begins to disappear, and the edge of the disc may be seen as through a mist ('woolly disc') which gradually becomes less and less. The edge of the disc is thus again brought into view, and may present the same appearance as it did before the papillitis, or its outline may be somewhat irregular. The vessels gradually become less tortuous, and may undergo permanent contraction. White spots arranged in radial lines are sometimes seen in this stage radiating from the yellow spot. They only appear after severe papillitis; they differ from those of albuminuric retinitis in that they only occur to the inner side of the macula lutea, not, as in the latter affection, all round it; and they tend to disappear spontaneously after the lapse of a few months (see fig. 1, opposite p. 232). The area of the disc may resume its normal pinkish tint, or may be more or less blanched. See Atrophy.

Other symptoms of papillitis.—It is remarkable that considerable swelling and haze of the optic disc *may* exist before the patient experiences any serious interference with vision. Thus, there may be unimpaired visual acuity, good colour-perception, and an unrestricted visual field.

Vision is seldom much impaired until papillitis has existed for some time. If resolution take place quickly—that is, before the inflammation has given rise to atrophy of the nerve-fibres—there may be no failure of vision at all; or the sight, having become affected even to a serious degree, may quite recover. As a rule, however, it is common to find papillitis attended with considerable derangement of vision: (1) *Visual acuity* may be much impaired, or may even be reduced to mere perception of light. (2) *Colour vision*, more especially for green and red, may be considerably interfered with. (3) *The visual field* may be found to differ from the normal in various ways. The blind spot—that is, the scotoma corresponding to the optic disc—is usually enlarged. The field for white may be

but slightly, if at all, contracted; whilst the field for green may be much diminished or entirely lost. The field for red may also be diminished. These changes in the visual field become more marked as the atrophic changes set in.

Both eyes are usually affected, but the vision is generally worse in one eye than in the other at the same time. The appearance of a central scotoma for colours (such as is found in tobacco amaurosis) is rare. Failure of vision usually comes on gradually; in some cases, however, it has been known to be very considerable in the course of a few days.

When blindness supervenes, as it unfortunately often does, it generally does so gradually.

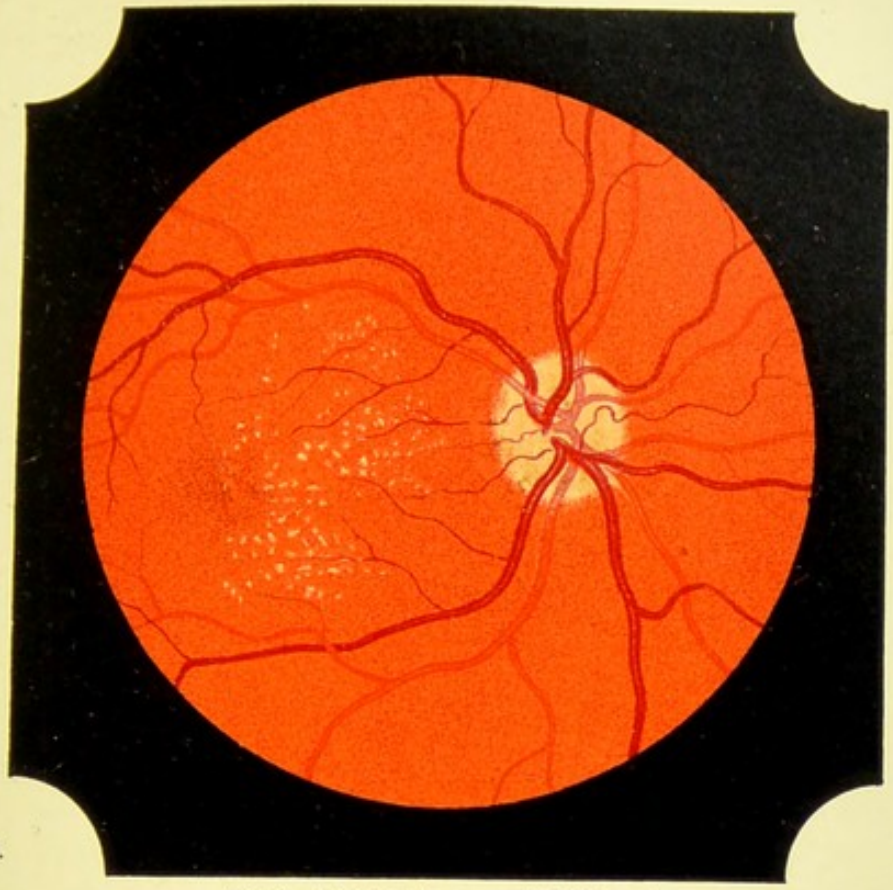
Pathology of papillitis.—If we examine the optic nerve microscopically, by making horizontal and vertical sections through the region of the optic disc of an eye removed during the acute stage of papillitis, we find all the trabecular tissue, the neuroglia, and the blood-vessels, infiltrated with freely staining nuclei. There is often, also, considerable œdema of the trabecular tissue. The intersheath space of the optic nerve is also affected; it may be distended with fluid, and contain only a few inflammatory nuclei, or there may be little or no fluid, but many nuclei. The intra-ocular portion of the nerve (papilla) is found to be swollen, and to bulge forwards into the vitreous cavity. In thus starting forwards, it often causes separation of the retina from the choroid near the edge of the disc, so as to give to the section of the inflamed papilla a pedunculated appearance.

This condition of hypernucleation of the nerve, nerve-sheath, and papilla is more marked in cases of meningitis than in papillitis arising from other causes. Recent observations,[1] however, tend to prove that in all cases of papillitis there can usually be found more or less hypernucleation in the optic nerve-trunk, as well as in the papilla; this may be more abundant at the disc than in the nerve-trunk, or *vice versâ*.

The causes of papillitis.—(1) *Intracranial diseases* are by far the most frequent; they are said to give rise to at least

[1] *Vide* Gowers on *Medical Ophthalmoscopy*, 1882; also Brailey, Walter Edmunds, Stephen Mackenzie, and Leber in the *Trans. Internat. Med. Cong.* 1881; and the *Trans. of Ophth. Soc.* 1881 and 1882.

Plate IX.



A.W.H.

Fig. 1.—Macular changes with Atrophy.

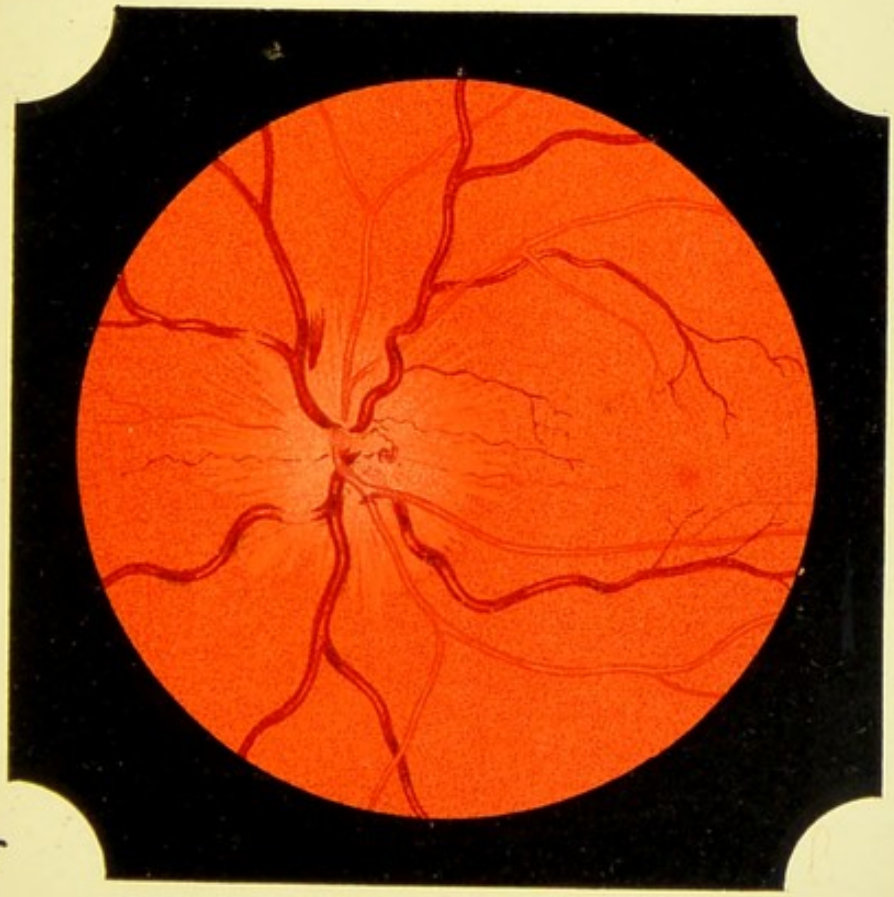


Fig. 2.—Optic Neuritis.

Danielsson & Co., Chromolith.

four-fifths of the cases of papillitis (Mauthner). Of these the most common is cerebral tumour. Next in frequency come meningitis and other inflammatory affections. Then follow abscess of the brain, hydatid-disease of the brain, and cerebral softening from vascular obstruction. (2) *Renal disease*—albuminuria, glycosuria. (3) *Local lesions of the eye—e.g.* ulcer of the cornea. (4) *Lead poisoning.* (5) *Errors of refraction*, more especially hypermetropia and astigmatism. (6) *Amenorrhœa, anæmia, and other morbid states.* (7) *Local lesions in the orbit* may cause the unilateral form. (8) *Syphilis.* (9) *Influenza.*

The theories as to the cause of papillitis in cerebral disease are chiefly as follow :

1. The mechanical theory of Graefe assumed venous obstruction from increased intracranial pressure affecting the cavernous sinus. This view is now abandoned, because free anastomosis has been demonstrated between the orbital and facial veins, and because large tumours of the brain may exist with very little papillitis ; besides, thrombosis of the cavernous sinus is not always attended with papillitis, which should be the case if this theory was correct ; while, on the other hand, tumours too small to appreciably increase the cranial contents frequently produce papillitis.

2. Manz[1] assigned dropsy of the intersheath space of the optic nerve as the cause. This he considered to be due to admission of the cerebro-spinal fluid in cases of intracranial pressure, or increase of subarachnoid fluid. This theory is supported by Dr. Broadbent[2] and others.

3. Schmidt, however, found that a coloured injection passed from the sheath space into the lymphatics of the papilla at the lamina cribrosa ; and he considered the inflammation to be produced not alone by the pressure of the fluid in the intersheath space, but by its pressure in these lymphatic spaces.

4. Leber[3] considers the inflammation to be caused not at all by the *pressure* of the fluid in the sheath, but by the conveyance of *pathogenic material* in that fluid to the optic nerve at the back of the eye.

5. Dr. Hughlings Jackson considers the most plausible hypothesis to be that first proposed by Schweller—viz. that a cerebral tumour acts as a source of irritation which has a reflex influence through the *vaso-motor* nerves upon the optic disc, leading to its inflammation.

[1] *Deutsch. Arch. f. Klin. Med.* vol. ix. 1871.

[2] *Trans. Ophth. Soc.* vol. i. p. 108.

[3] Discussion at International Medical Congress, London, 1881.

This theory is rejected, however, by most writers, on the ground that we possess no anatomical knowledge of such nerves.

6. Galezowski believes that the inflammation is in all cases propagated by continuity of tissue. If Galezowski and his followers were correct, we should expect to have papillitis with intra-ocular neoplasms, also with local inflammatory changes, as orbital cellulitis, &c., but such is exceptional. Moreover, tumours are essentially non-inflammatory new-growths. How is it that a glioma of the cerebellum is attended with papillitis? Is it by continuity of tissue? Does the tumour excite inflammation which courses to the optic nerve and papilla without producing any visible organic change between its commencement and its termination?

The cause of papillitis in cerebral lesions is one of many pathological problems which have yet to be solved.

Treatment must be directed as far as possible to the removal of the cause of the affection. The various intracranial diseases must therefore be treated by appropriate measures independently of the papillitis, which, although serious on account of its pernicious effects upon the vision, is still only a symptom. The same rule applies to other causes. The eyes should be protected from bright light by the use of neutral-tinted glasses. When no satisfactory cause can be found for the existence of papillitis, the use of mercurials, short of salivation, and of iodide of potassium, is advisable.

Optic neuritis is occasionally met with in young girls from fifteen to twenty, and the cause usually assigned is some irregularity of the menstrual function; often, however, careful inquiry fails to elicit any history of this. The neuritis is generally preceded by severe headaches, and the prognosis as regards sight is extremely unfavourable.

Atrophy of the Optic Nerve.—*Symptoms.*—1. *Pallor of the optic disc* is one of the first signs of atrophy of the optic nerve (see figs. 1 and 2, opposite p. 236); the usual slight rose or pink tint has become diminished or is altogether lost. The direct method of examining with the ophthalmoscope is the best here, and the details of the papilla can often be best seen when a feeble illumination is used. The various appearances of the healthy eye (see p. 176) should be borne in mind when making the examination; and it must not be forgotten that, as before mentioned, a very white-looking disc occasionally occurs

in a perfectly normal eye. As a rule, however, the pallor of the disc is in proportion to the amount of atrophy present.

2. *Diminution of visual acuity* almost invariably takes place from the onset of the affection. Its rate of progress is also subject to variation: as a rule, it proceeds slowly towards total blindness, but it may become more rapid and lead to this result in a comparatively short time; on the other hand, it occasionally becomes stationary.

3. *Impaired colour vision* is an almost constant symptom. The patient at first finds a difficulty in recognising green, and if asked to match a pure green with the confusion-colours for

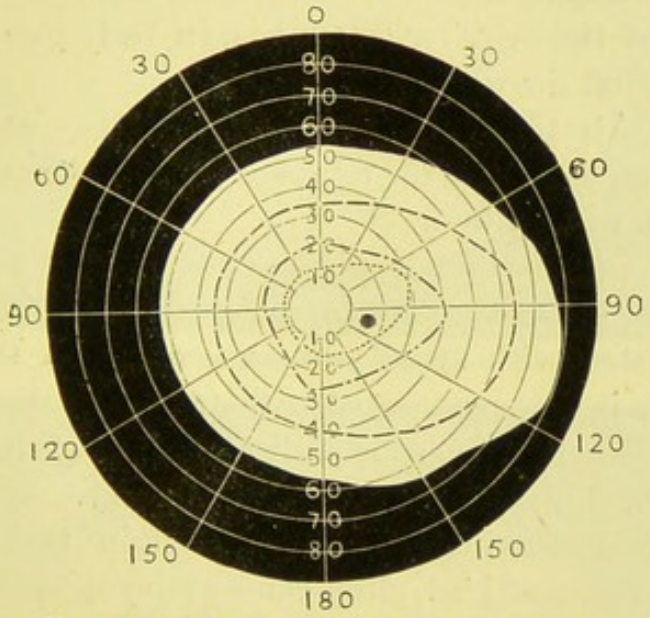


FIG. 73.—Visual Field in Optic Atrophy.
— — — blue, — · — · — red, ... green.

green (see Colour Vision) he will be unable to do so. Green appears to him to be a grey or yellow. Further than this, the progress of the disease is marked by gradually increasing trouble in the perception of colours. Next the red, and then the yellow, can no longer be recognised with any degree of certainty, thus leaving only the power of discerning blue. Finally, this also disappears, and the colour-blindness is complete.

4. *Alterations in the visual field.*—The failure of visual acuity, already mentioned, is usually accompanied by more or less *contraction of the visual field for white.* This generally consists in a regular contraction, the outline of which is concentric with the macula; it may, however, take the form of a

sector-like defect, or one-half of the field (apart from the hemianopsia of cerebral disease) may be lost; lastly, the alteration may consist in an irregular scotoma in the middle of the field. Again, it is frequently found that *the limits of the field for colours are also contracted.* By the method of testing indicated in the chapter on Perimetry, we find that the field for green becomes smaller by degrees, and finally disappears. With the progress of the atrophy this contraction of the field for green is followed by a similar limitation for red, then for yellow, and finally for blue. Fig. 73 shows the commencing concentric contraction of the visual field; the contraction for colours is relatively more marked than that for white. The contraction of the field for colours is, in fact, more constantly found than that for white.

Causes.—Atrophy of the optic nerve may be a *primary* change, it may be *secondary* to some previous lesion, or it may be *consecutive* to papillitis.

Primary atrophy often comes on without any apparent cause. It is more common in males than in females. It is often associated with spinal diseases, of which the most important class is that connected with tabes dorsalis. It is also caused by other diseases, as syphilis, acromegaly, diabetes, intermittent fever, cold, and menstrual irregularity. It is sometimes congenital and hereditary. Lastly, certain toxic agents, as tobacco, alcohol, and lead, often cause amblyopia, and may cause partial or complete atrophy.

Secondary atrophy is the result of some lesion, either of a portion of the brain (cerebral centre), from which the optic nerves arise, or of some part of the optic nerve-fibres (see Hemianopsia). Pressure on the chiasma from various causes, lesions affecting the optic nerve in the skull and in the orbit, and blows upon the head, may all induce secondary atrophy.

Consecutive atrophy is that form which results from papillitis (post-papillitic).

	Primary atrophy	*Consecutive atrophy*
Outline of disc	Well-defined	Woolly and indistinct
Colour	White or grey	Always white
Lamina cribrosa	Usually visible	Rarely seen
Vessels	Normal or contracted	Veins distended and tortuous
,,	No white lines along them	White lines frequently seen

Plate X.

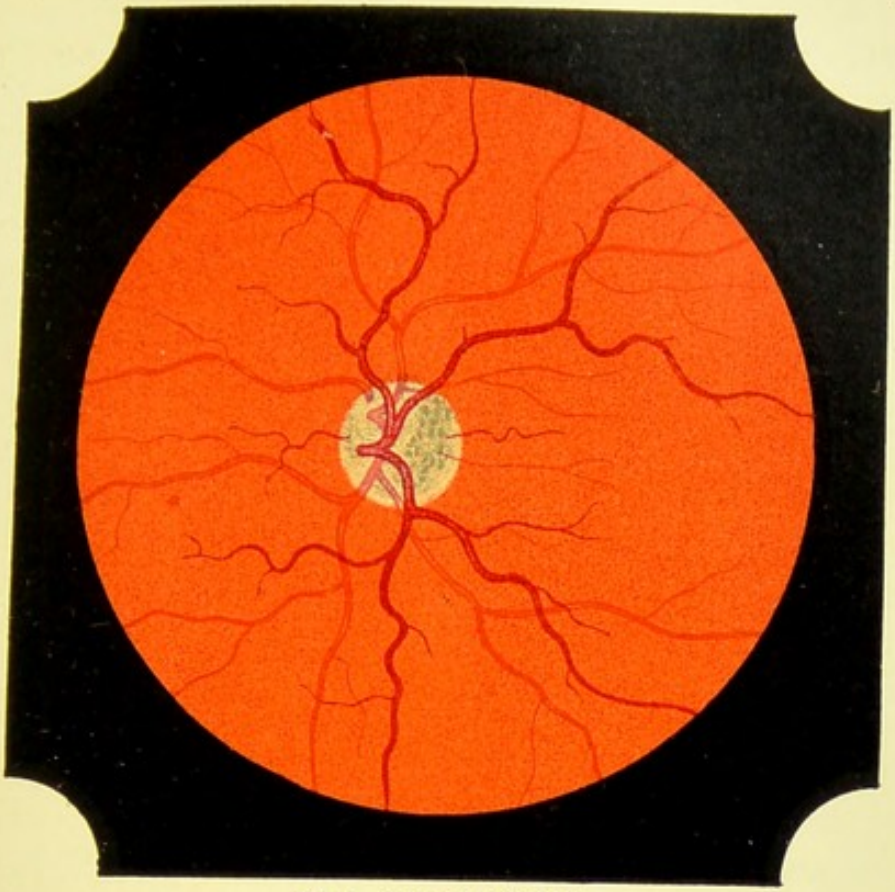


Fig. 1.—Primary Atrophy.

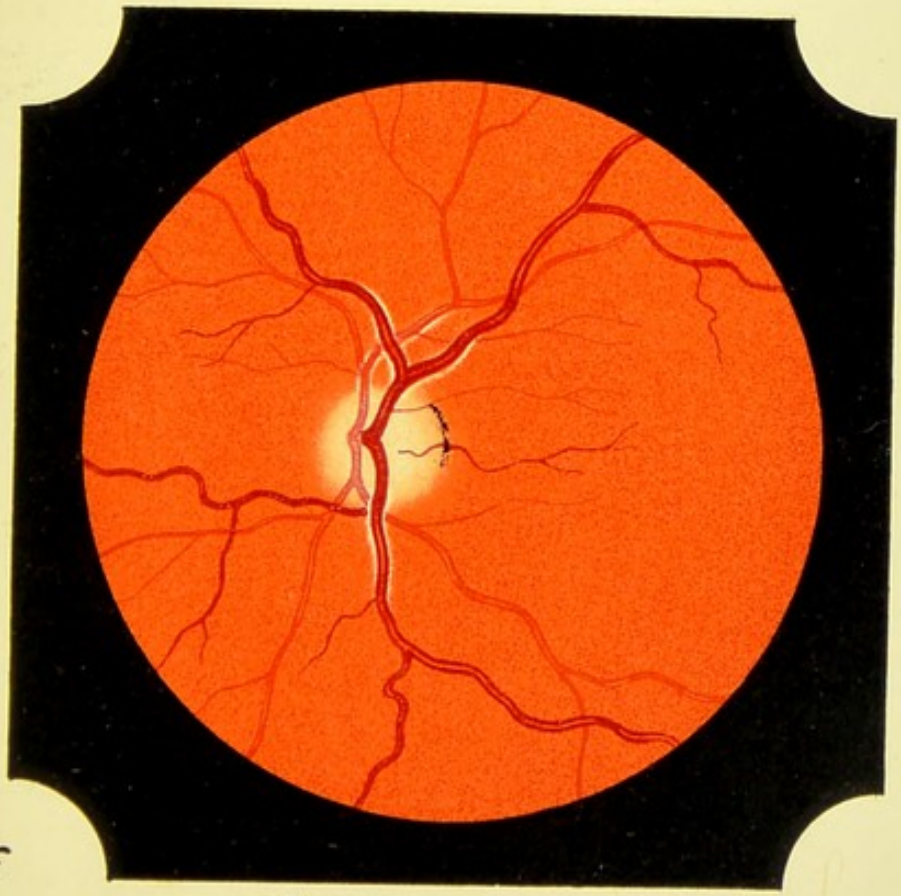


Fig. 2.—Consecutive Atrophy.

Danielsson & Co., Chromolith.

Microscopic examination of the atrophied nerves shows that the atrophy is not confined to the optic disc. The fibres and the connective-tissue elements of the nerve-trunk present various degrees of wasting. As a rule, these elements are increased, and the nerve-fibres partially or totally destroyed. In some cases the latter appear to be partially replaced by particles of fatty matter.

Prognosis is always unfavourable, especially in cases where the cause of the affection is beyond control. Progressive atrophy usually attacks both eyes, and terminates very often in complete blindness. Perimetric observation of the visual field at stated intervals gives the best indication of the progress of the disease. Those forms in which the visual field is not concentrically contracted, but diminished in one part more than another, are the least pernicious.

Treatment is frequently of no benefit.

The continuous voltaic current has been tried by Remak, Benedict, Pye-Smith, Gunn, and others, with the effect of some restoration of vision. The current must be varied in strength according to the susceptibilities of the patient. About three to five milliampères can usually be borne; but it is well to be very cautious in the application of this remedy, as a comparatively weak current sometimes produces vertigo and other symptoms, which are very alarming to the patient. The positive pole is placed over the mastoid process, and the negative pole upon the closed eyelids. The current is continued for five minutes at each sitting, and is repeated daily. Dr. Gowers states that he has tried this treatment in many cases, but without results which could reasonably be ascribed to the treatment.

The hypodermic injection of strychnine is advocated by Nagel and others. He injects about 1 milligramme of the sulphate of strychnine, dissolved in 10 minims of distilled water, every second day. If there is no improvement by the end of six weeks, the treatment can be discontinued as useless.

General treatment must vary according to the evident or probable cause of the affection—*e.g.* the removal of toxic influences, abstinence from excesses of all kinds, &c. Where syphilis is suspected, the appropriate treatment for this disease should be carried out.

Hæmorrhages of the optic nerve are considered to take place

occasionally, (1) into the intersheath space,[1] and (2) into the interstices of the nerve behind the disc. They are very rare. Their chief characteristic is the occurrence of sudden blindness, which is unaccompanied by any immediate physical signs of disease, either of the fundus oculi or of the brain. They are occasionally recovered from, but are generally followed by optic nerve atrophy.

Ischæmia of the retina signifies a sudden, often total, arrest of the retinal blood-current, accompanied by entire loss of sight. It is unattended by any tissue-change of the retina and optic nerve. Both eyes are usually affected.

Symptoms.—The optic disc is pale or white. The arteries are either completely empty and reduced to fine white threads, or they may contain a delicate continuous column of blood, which is seen as a red line in the axis of each vessel, or they may be empty in certain parts and contain a little blood in other parts. The veins are generally smaller than normal, and may be more contracted in one part than another. The affection is very rare. It is said sometimes to be present during an epileptic seizure.

Embolism of the central artery of the retina may occur in the trunk or its branches, and may be complete or partial. The clot is usually just behind the lamina cribrosa.

Symptoms.—Sudden unilateral blindness, which may have been preceded by temporary obscurations. Supposing the trunk of the artery to be affected, we find by the ophthalmoscope that the arteries are extremely shrunken, and their smaller branches invisible. The veins also are reduced in size, but more so at the optic disc than in the rest of their course. Sometimes a broken column of blood can be seen in the veins, and then during the first few days an oscillatory movement of the blood can sometimes be observed. Pressure upon the globe will not produce pulsation either of the arteries or the veins. Hæmorrhages are few and slight. The characteristic feature is a greyish-white opacity surrounding the region of the macula; this is several times the diameter of the optic disc in breadth, and is marked at its centre by a *cherry-red spot* corresponding to the position of the

[1] Knapp, *Archiv für Ophth.* vol. xiv. part i. p. 252; Abadie, *Union Médicale*, Nos. 15 and 16, 1874. See also an interesting case by Mr. Silcock, *Trans. Ophth. Soc.* vol. iv.

fovea centralis. A similar white haze often surrounds the papilla. The brilliancy of the red spot at the fovea is not of equal intensity in all cases; sometimes it is speckled with grey; usually, however, it is of a bright cherry-red colour, and is either circular or oval. Its red hue is not due to effused blood, but is produced by contrast between the white haze of the surrounding retina and the red colour of the blood in the choroid being seen through the thin fovea centralis.

After some weeks the retina becomes again clear, and the optic nerve takes on the white appearance of atrophy. The cherry-red spot at the fovea is then less marked; there are generally a few specks and traces of deposit in the retina.

As a rule, there is no sight at any time, although a few cases are recorded in which some perception of light has reappeared after a short time in the outer part of the field.

Fig. 1, opposite p. 188, copied from Liebreich's atlas, represents the appearance of this affection. The opacity of the retina in the region of the macula and of the optic disc is often more marked than this, and the veins less visible. *If a branch only* of the retinal artery is obstructed, the cloudy opacity is localised, and only the corresponding part of the retina suffers. This is indicated by a scotoma, which may vary in extent from a mere spot to half the visual field.

The causes are chiefly cardiac valvular diseases. It is also, more rarely, caused by albuminuria and advanced pregnancy. It is probable that, in many cases, as suggested by Mr. Priestley Smith ('Ophth. Review,' 1884), the clot is formed in the artery, and would therefore be more correctly termed thrombosis.

The prognosis is very bad.

Retinal Hæmorrhages may occur without inflammation. The number, aspect, and extent of these extravasations vary indefinitely; they may be divided into superficial and deep varieties. The superficial naturally occur in the course of the vessels in the nerve-fibre layer, and hence present a striated aspect. The deeper extravasations of blood pass backwards between the fibres of Müller; they are not striated, but are seen as irregular rounded masses; they vary in volume and depth, but usually occupy only the intergranular layer. Occasionally the blood passes forwards into the vitreous body, or backwards between

the retina and choroid. *Hæmorrhage in the region of the yellow spot* deserves special mention on account of its frequency and importance. This is a rounded or elliptical patch of varied extent; it is usually about three or four times the size of the optic disc. Smaller hæmorrhagic points are often seen in its neighbourhood. The retina is never raised, and the extravasation is never deep. The absence of nerve-fibres and of any considerable vessels in this region explains these peculiarities. The frequency of return of visual acuity also shows the slightness of the lesion as regards the cones and the ganglion-cells; indeed, it is possible that the blood has not extravasated within the yellow spot, but from some marginal vessel, and that it has filtered between the retina and the vitreous body. If resorption occurs, the clot becomes decolorised centripetally. If the resorption be incomplete, white patches remain, mixed with more or less pigmented matter. This is after large or repeated hæmorrhages. When the macula is affected the central vision is suddenly impaired or lost. This may not be an absolute central scotoma, but is often a uniform cloud, covering objects in front of the eye. If into the periphery, the visual field is affected accordingly.

The causes of retinal hæmorrhages may be classified as follows:

1. *Injuries*, such as blows, wounds of the eye, causing sudden alteration of the intra-ocular tension, as when there is escape of aqueous or vitreous humour.

2. *Derangements of the vascular system.*
   - General arterial sclerosis.
   - Heart-disease, especially mitral.
   - Embolism and thrombosis of small arteries.
   - Miliary aneurisms.
   - Fatty degeneration (after endarteritis).

3. *Alteration in the quality of the blood.*
   - Diabetes.
   - Albuminuria.
   - Leucocythæmia.
   - Simple or pernicious anæmia.
   - Purpura and scurvy.
   - Hæmorrhagic diathesis.

4. *Local diseases.*

Optic neuritis.
Retinitis.
Myopia (progressive).

Some of these conditions also give rise to inflammatory changes, and will be referred to again later on. Retinal hæmorrhage occasionally occurs in young persons. It is usually central, extensive, and relapsing. The subjects of it are generally feeble or anæmic; they are also frequently myopic.

Retinitis.—Inflammation of the retina seldom occurs idiopathically; it is usually the result of some constitutional dyscrasia, as albuminuria, glycosuria, syphilis; or else it is caused by extension of an inflammation from the neighbouring choroid or ciliary processes. We shall consider retinitis under three chief headings:

1. *Albuminuric retinitis* and its allied forms occurring in glycosuria, leucocythæmia, &c.
2. *Syphilitic retinitis.*
3. *Pigmentary retinitis.*

Albuminuric Retinitis.—*Ophthalmoscopic signs.*—In the early stage of the affection we find a dull grey haze all over the central region of the fundus. The papilla is somewhat swollen and its outline blurred. There are generally some hæmorrhages in the region of the disc, and a few *soft-edged* white patches can be seen in various parts of the retina. After a few weeks, when the affection is established, we find—(1) *White spots or patches*, sometimes as small as a pin's head, more or less collected into groups around the yellow spot (see fig. 1, opposite p. 242). Sometimes they assume the form of white or yellowish-white striæ, arranged in a radiating manner around the same focus. Larger spots than these of the macular region are found scattered over the fundus; when occurring in the vicinity of a vessel, they are usually found to cover it. (2) *Hæmorrhages* are usually found; these may be small and in the form of dots, but they are usually striated and torch-like in appearance. They vary in colour according to the length of time which may have elapsed since their extravasation, the most recent being of a bright arterial red colour, whilst the oldest are of a yellowish-white, waxy appearance. As a rule they run parallel with the

larger vessels, although the particular vessel from which the blood is extravasated can seldom be seen. When large they are irregular in shape, and extend to the deeper layers of the retina. (3) *The optic papilla* may be only slightly affected, but is usually swollen, hazy, and blurred in outline. In occasional cases there is an inflammatory change in the perivascular lymph space which gives to the arteries or veins a whitish halo or even an opaque white appearance along the whole or a part of their course, through which the contained blood can be dimly seen. Detachment of the retina sometimes occurs, but it is not common. In most cases we find that one or other of these changes predominates, and, according to the most conspicuous feature, Dr. Gowers[1] proposes to distinguish four types of cases—the degenerative, the hæmorrhagic, the inflammatory, and the neuritic.

Both eyes are always affected, but the lesion is almost always more marked in the one eye than in the other.

Functional disturbances do not always correspond with the ophthalmoscopic signs. It is not uncommon to find considerable retinal disturbance with only slight amblyopia; and on the other hand, the retina may appear to be but slightly affected, whilst the patient can hardly see sufficiently to find his way about. The gravity of the functional disturbance depends greatly upon the region affected; so long as the yellow-spot region remains intact the visual acuity is tolerably good, but as soon as this part is attacked the central vision immediately suffers.

Prognosis.—The relation between the progress of the kidney-affection and that of the retinitis is not constant. With the improvement of the renal disease there is usually a tendency towards subsidence of the swelling, absorption of the deposits and extravasations, and recovery of vision. This is particularly exemplified in the albuminuric retinitis of pregnancy. The lesion of the kidney may remain stationary or become aggravated, whilst that of the retina may disappear, and vision be re-established. Even where the retinal deposits persist, there is sometimes a very considerable improvement in vision. On the other hand, the urine may be almost free from albumen, but the retinal

[1] *Medical Ophthalmoscopy*, p. 185.

Plate XI.

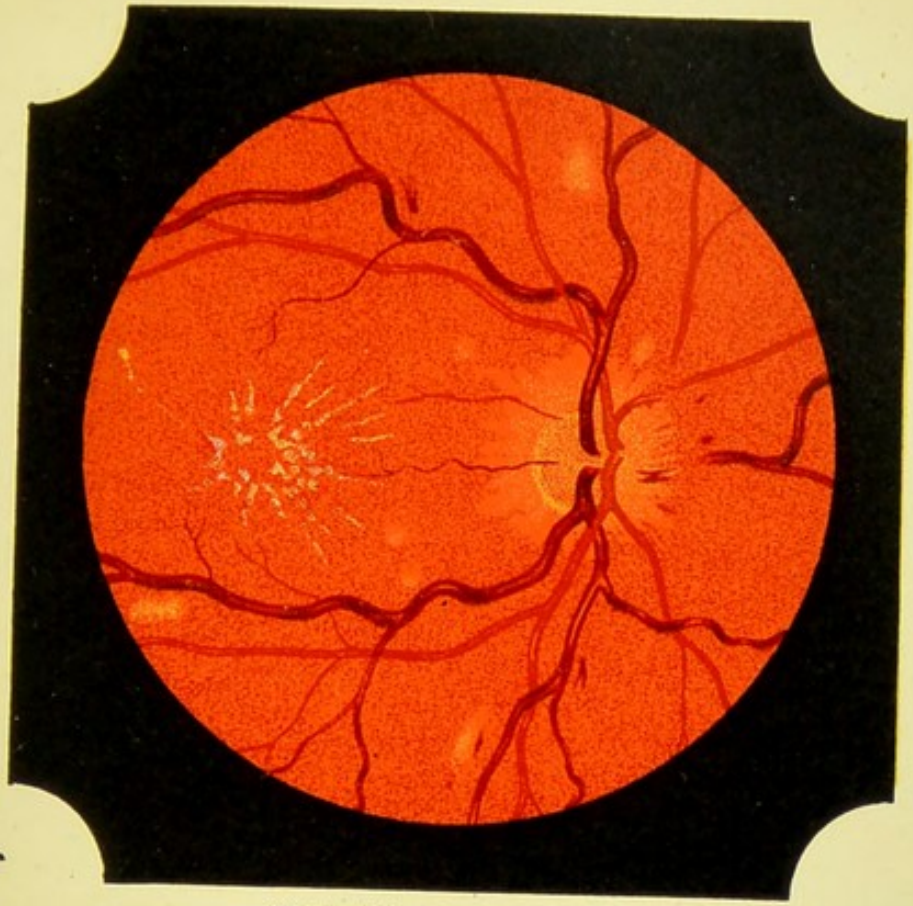


Fig. 1.—Albuminuric Retinitis.

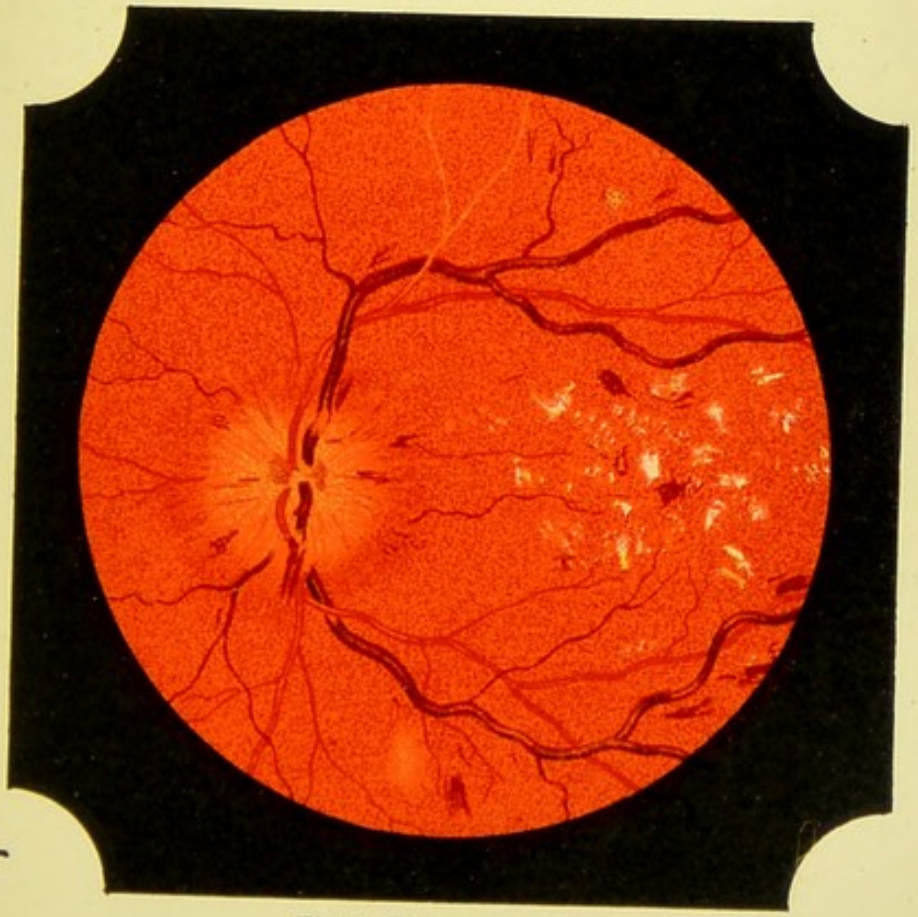


Fig. 2.—Diabetic Retinitis.

Danielsson & Co., Chromolith.

affection get worse and worse. As a rule, in the milder forms of albuminuria, the lesions of the retina disappear, and the sight is restored; but in the severer cases, where there has been swelling of the optic disc and œdema of the retina, the loss of vision is very great, and is not likely to improve, although it may remain stationary. Should severe atrophic changes of the optic nerve supervene, the sight may be permanently reduced to an extreme degree ($V < \frac{6}{60}$, J 20, or even fingers only).

In all cases where albuminuric retinitis is suspected, the urine should be *repeatedly* examined, the absence of albumen

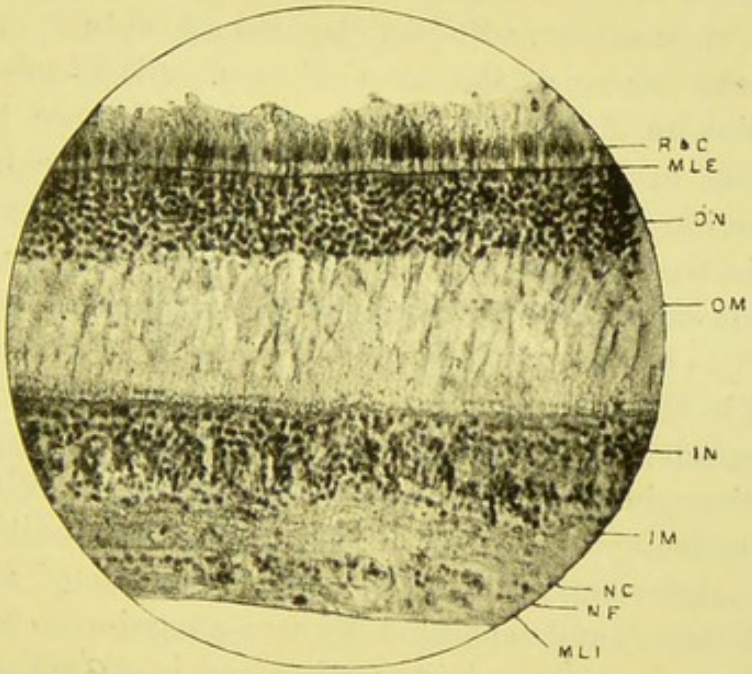


FIG. 74.—Œdema of the Retina. (Photomicrograph × 300.)
OM, marked separation of the granular layers by œdema of the outer molecular and adjacent part of the outer granular layer, exposing the sustenacular fibres of Müller to view.

on one occasion being insufficient to disprove the existence of renal disease.

Pathology.—Albuminuric retinitis is most commonly found in the advanced form of contracted granular kidney-disease, although it is not a very frequent complication of that affection (probably not more than 8 or 10 per cent.) It occurs, however, in other renal affections, and in the albuminuria of pregnancy. It is rare in children, but sometimes follows scarlatinal nephritis.

On microscopic examination of the affected optic disc and

retina, we find the following changes: (1) The nerve-fibre layer of the retina is swollen and œdematous; there is also œdema in the outer molecular layer in some cases (see fig. 74). (2) *The arteries of the retina* present thickened patches in certain parts of their course; and sections through these nodules show a general thickening of all their coats, especially of the subendothelial part of the intima, in consequence of which the outside diameter of each vessel is much increased, and its lumen diminished or entirely obliterated; indeed, according to Brailey and Edmunds,[1] some impervious arteries are generally to be found in a state of fibrous or hyaline degeneration. *The capillaries* also present a marked degree of hyaline thickening; although thickened, they are nevertheless disposed to rupture, and this is probably the source of the hæmorrhages. (3) *Blood-corpuscles* are found more abundantly in the region of these thickened patches than in other parts of the retina; they are found not only in the inner layers of the retina, where the capillaries exist, but also in the intergranular layer. After a time the hæmorrhages thus extravasated are seen as *crystalline masses* and *fatty substances*. (4) *Inflammatory nuclei*, probably of the neuroglia, are found in the inner layers of the retina, also large spheroidal cells in an advanced stage of fatty degeneration (corpuscles of Gluge); they give rise to the opaque spots in the macular region, the opacity being due to the highly refractive condition of the fatty granules composing them. (5) *The fibres of Müller are greatly thickened*, and separated by sero-albuminous fluid; they eventually undergo fatty degeneration, and in all probability give rise to the above-mentioned *granular spheroidal cells*.

Treatment.—The general treatment must be directed to the renal affection. Locally, the use of smoked glasses, and rest to the eyes, is all that can be advised.

Diabetic Retinitis is very rare, and is so similar to the albuminuric form that it is almost impossible to distinguish the one from the other by means of the ophthalmoscope alone. The white spots, however, in the macular region are larger and more irregular in outline in this affection, and they have no tendency to be radially arranged around the yellow spot. Hæmorrhages

[1] Vide *Ophth. Trans.* vol. i. p. 45.

occur in all parts of the fundus; the extravasations appear either in the form of dots, or as irregular patches or lines. In the early stage papillitis is not a marked sign, but later on it becomes very pronounced. The disease tends to progress, *new vascular formations appear in the vitreous*, and the latter becomes crowded with membranous and other opacities; lastly, the retina becomes detached, with complete loss of vision. The retinitis is symmetrical. The prognosis is very unfavourable. The treatment must be entirely directed to the diabetes. Local blood-letting, by leeching or other means, blisters, scarifications, &c., are more likely to do harm than good.

Leucocythæmic Retinitis was first noticed and described by Liebreich. It is characterised by the existence of yellowish, rounded, hæmorrhagic spots or patches; these occur in the region of the macula, and at the periphery of the fundus; they are perceptibly prominent, and, when examined by the direct method, they may be seen to project into the vitreous cavity. In the majority of cases, whitish streaks can also be seen along the course of the retinal vessels. Various scotomata, corresponding to the position of the whitish patches, are found to exist in the visual field. The normal orange-red colour of the whole fundus is frequently changed to that of a paler orange-yellow. The spots and streaks are due to accumulations of leucocytes which have escaped from the walls of the vessels by diapedesis, and the change of tint of the whole fundus is caused by the altered condition of the blood in this disease (O. Becker).

This affection is by no means constant in leucocythæmia; it only occurs in from 20 to 30 per cent. of the cases, and these are mainly in the splenic form. Treatment must be general.

Syphilitic Retinitis is mostly associated with, and secondary to, choroiditis. A description of *syphilitic choroido-retinitis* will be found on p. 181. Occasionally, however, we meet with isolated syphilitic retinitis.

Symptoms.—Ophthalmoscopic examination shows a *cloudy opacity*; this may be confined to the region of the yellow spot and optic disc, or may extend over a larger area of the fundus, or it may follow the course of the larger retinal vessels in the form of cloudy streaks. The periphery of the retina is

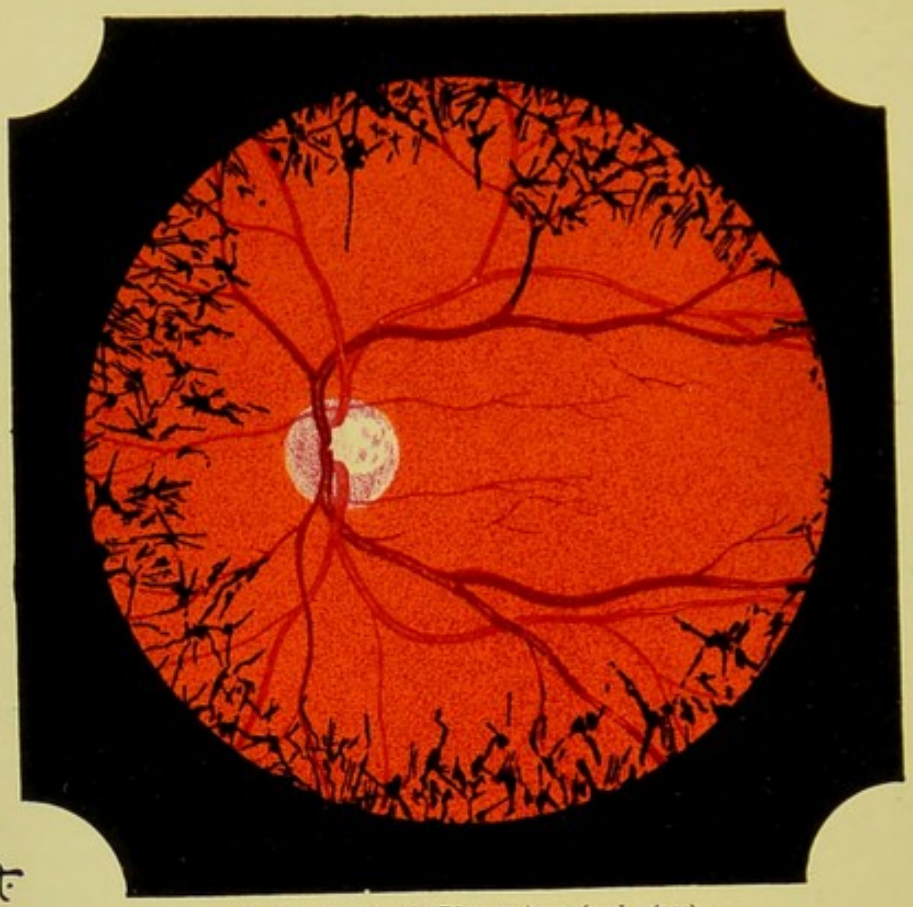
usually clear and visible. Occasionally the disc is swollen. Hæmorrhages are very rare. Very often, as in choroido-retinitis, we find numerous fine 'dust-like' opacities situated in the deeper portions of the *vitreous*, near the posterior pole of the eye. This *vitreous haze* is apt to be mistaken for optic neuritis or neuro-retinitis, unless care is taken to use the plane mirror as in retinoscopy. Larger floating opacities of the vitreous are also common, and not unfrequently we may detect the signs of recent or old iritis in the pupil. The smallest traces of pigment upon the front of the lens, or of adhesion of the iris to the lens, are enough to establish this.

Failure of vision is very marked from the first, and may, if the case is left untreated, go on to complete blindness. This failure is often greater than the ophthalmoscopic changes would lead us to anticipate. The patient also complains of fog before the eyes, muscæ volitantes, and of inability to see in a dull light. There is always torpor of the retina, which often goes on to absolute *night-blindness*. This form of retinitis usually attacks one eye at a time, but, in the absence of proper treatment, it sooner or later comes on in the second eye. It is one of the secondary symptoms of syphilis, and usually appears between the sixth and eighteenth month after the primary affection. Its course is usually protracted over many months, and evinces a tendency to relapses and exacerbations after slight temporary improvements. When seen early and treated by mercurials, great benefit may be effected, but with neglect of treatment, and under bad hygienic conditions, it generally gets worse, and goes on to more or less complete atrophy of the optic nerve and retina.

Retinitis Pigmentosa or **Pigmentary degeneration of the Retina.**—The chief *symptoms* are: (1) Pigmentary deposits in the peripheral portions of the retina, and other ophthalmoscopic changes; (2) Night-blindness; (3) Concentric limitation of the visual field.

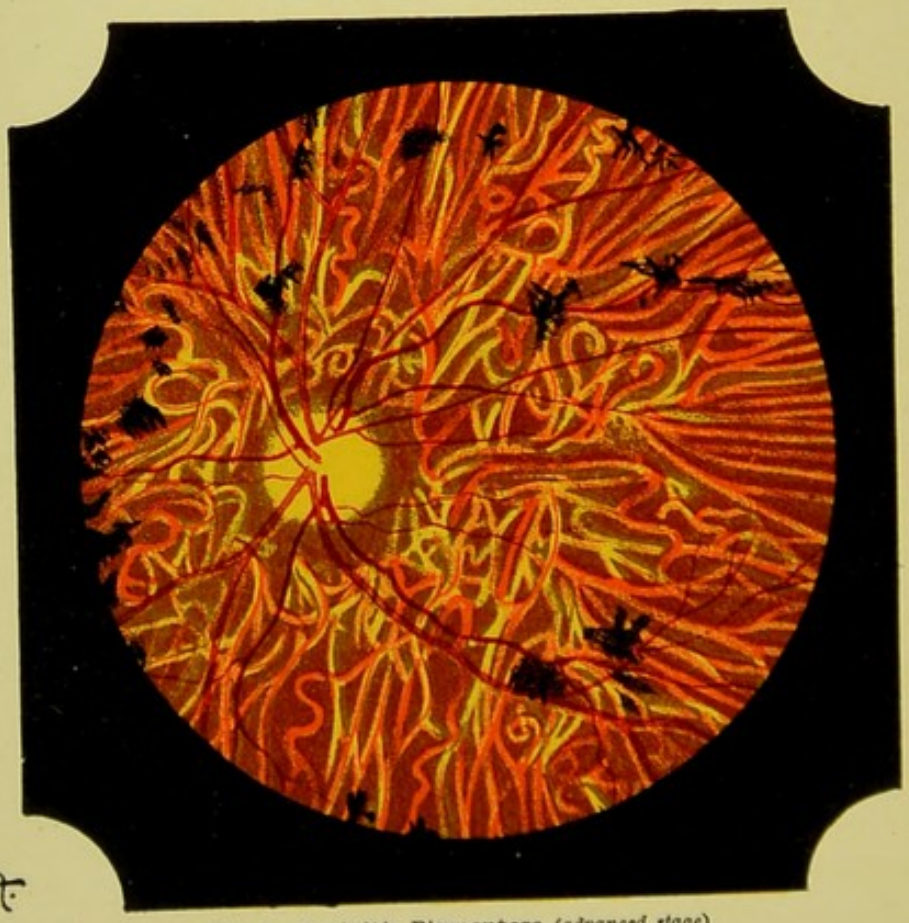
1. *The pigmentary deposits* in the retina may be easily overlooked in the earlier stages of the affection, inasmuch as the central portion of the fundus then appears quite normal. On examining the periphery of the retina, the appearance presented in fig. 1, opposite p. 247, will be observed. The masses of

Plate XII.



W.J.A.

Fig. 1.—Retinitis Pigmentosa (*early stage*).



W.J.A.

Fig. 2.—Retinitis Pigmentosa (*advanced stage*).

Danielsson & Co., Chromolith.

brownish-black pigment here shown look very similar to the lacunæ and canaliculi of bone when seen under the microscope. They may be few in number, and scattered about the periphery; but more usually they are numerous, of moderate size, and their arrangement corresponds more or less to the direction of the smaller retinal arteries. In the later stages of the affection the pigmentary deposits approach nearer to the central portions of the fundus; they also become larger, and are more isolated.

In the early stages the ophthalmoscope reveals no change in the optic disc and yellow spot regions, nor are the blood-vessels perceptibly altered; but as the disease advances, the disc becomes gradually pale, and finally assumes a yellowish waxy appearance; the blood-vessels also undergo gradual diminution in calibre, and are finally reduced to mere threads, or become altogether invisible. In this last stage the pigmentary layer of the retina often disappears altogether, by which the vessels and intervascular spaces of the choroid are rendered plainly visible. Fig. 2, on the opposite page, represents an advanced case of this kind, in which there are waxy pallor of the disc, reduction of the retinal vessels to mere threads, and total disappearance of the pigment-layer of the retina. The stroma of the choroid is visible in the form of yellowish wavy streaks, and the large masses of pigment are plainly seen. Posterior polar cataract and opacities of the vitreous are frequently present in the later stages.

2. *Night-blindness* constitutes a marked and very early symptom of retinitis pigmentosa. Visual acuity is usually good in *bright daylight*; but directly the sun sets, or if the patient is placed in a dimly lighted room, he is more or less completely deprived of the power of vision.

3. *Contraction of the visual field* is always present, and becomes very marked; it consists in concentric limitation of the fields for white and for colours around the central region. This contraction also bears a definite relation to the intensity of the illumination employed in the use of the perimeter; the feebler the illumination the more contracted does the field become. Fig. 75 represents a tracing taken from a case of moderately advanced retinitis pigmentosa in bright daylight. The central

vision was fairly good ($V=\frac{6}{18}$), but the patient could only distinguish objects situated close to the visual axis.

These functional derangements—night-blindness and contraction of the visual field—are extremely distressing. From the earliest date of the disease it becomes more and more difficult for the patients to see their way about after dark, or even in the twilight; and with the advance of contraction of the visual field, there is proportionate difficulty in indirect vision. The patient can then only see the object directly looked at; his freedom of movement is consequently much impaired, because he is compelled constantly to turn his head or his eyes in differ-

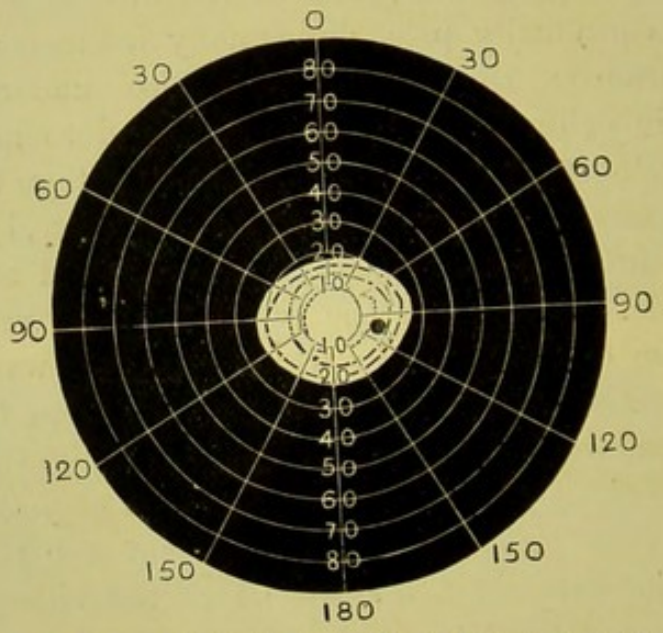


FIG. 75.—Visual Field in Retinitis Pigmentosa (right eye).

ent directions in order to acquaint himself with surrounding objects. After a time central vision, even with good light, becomes affected, and in the end total blindness often ensues.

The symptoms usually begin in early life, while in a few cases no trouble is noticed until the age of fifteen or twenty years. The consummation of the disease generally comes after the age of twenty or thirty years. Both eyes are similarly and simultaneously attacked.

Pathology.—The disease is essentially a primary degeneration of the retina; there is no ophthalmoscopic or microscopic evidence whatever of inflammation. The affected portions of the retina show complete atrophy of the nerve-elements (rods,

cones, and fibres). There is interstitial development of connective tissue. The walls of the vessels are found to have undergone hyaline thickening, by which their lumen is greatly diminished; the finer arterioles of the periphery being completely transformed into tracts of connective tissue. The pigment is found in granular masses in the inner layers of the retina (see fig. 76), often arranged around the vessels in their surrounding lymph sheaths. Colloidal degeneration of the retinal epithelium usually takes place, and these swollen colloidal cells grow into

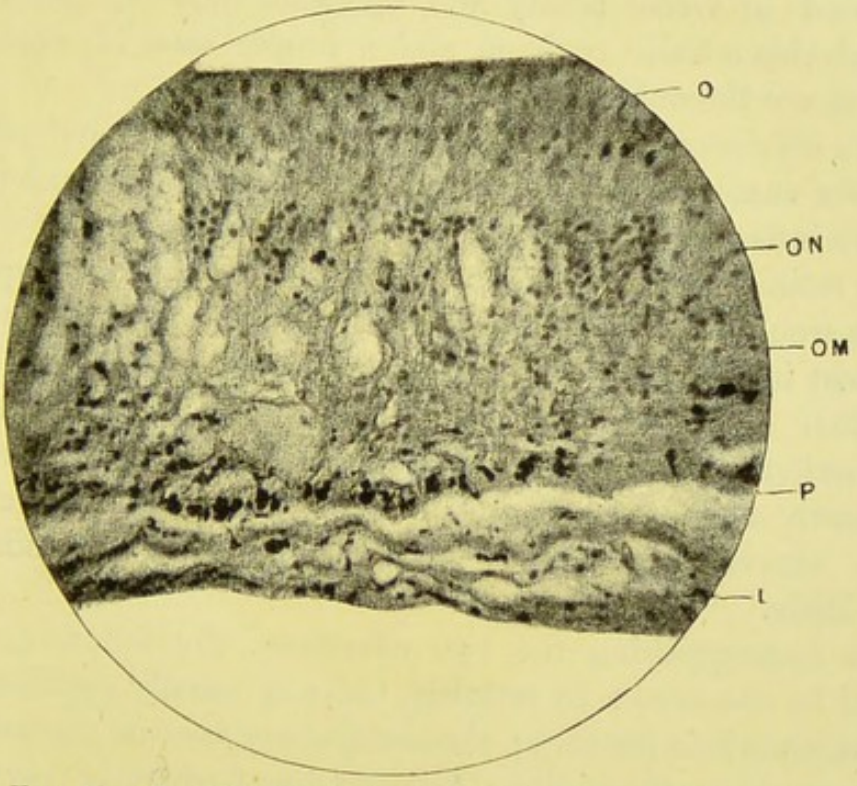


FIG. 76.—Retinitis Pigmentosa. (Photomicrograph × 300.)
O, outer part of membrane; ON, outer nuclear layer; OM, outer molecular layer; I, inner part of retina; P, pigmentary deposits.

the substance of the retina and may be found in the perivascular lymph spaces with masses of pigment. The choroid appears to be unaffected in true pigmentary retinitis, although it often presents lesions in syphilitic choroido-retinitis.

The causes are unknown. *Heredity* has a great influence. It is frequently found in several members of the same family. *Consanguinity in the parents* has been proved to exist in about 25 per cent. of the cases (Leber, Hutchinson), and congenital syphilis has been put forward as a cause (Galezowski), but is not generally accepted.

The diagnosis is easy in ordinary cases. Difficulty sometimes arises in cases of advanced syphilitic choroido-retinitis, where there is much pigment. In true retinitis pigmentosa there should be *no patches of choroidal atrophy*, and *no vitreous opacities*.

Prognosis is unfavourable, but the rate of progress is usually slow, and the patient may go on to the age of fifty or sixty before he is absolutely blind.

Treatment is unavailing. A few cases have been somewhat improved in visual acuity and in visual field by galvanism.[1] Beyond this a tonic regimen and a proper care of what sight remains are the only means in our power.

The differences in appearance between choroiditis and retinitis. It is, for anatomical as well as physiological reasons, exceptional to have inflammation of the choroid alone, since the outer layers of the retina are nourished entirely by the choroid. Consequently, as one would expect, inflammation of the choroid always involves the most important elements of the retina—the rods and cones: irritation at first—*phosphenes*—and other visual disturbances; destruction at last—*scotomata*. Retinitis, on the other hand, frequently occurs without inflammatory changes in the choroid. Thus choroido-retinitis is almost invariably secondary to choroiditis.

In distinguishing the two affections, the following points should be observed: In **retinitis**, there is usually *papillitis* with its characteristic features; the *changes are finer* in character, not so gross as in choroiditis; *hæmorrhages* frequently occur along the course of the vessels, and the *exudations* or pigmentary deposits may be situated *on* the retinal vessels, temporarily hiding them from view. In **choroiditis** (by choroiditis we mean inflammation of the choroid which originates and mainly involves that membrane) the changes occur *beneath* the retinal vessels; the latter are often seen coursing over the exudations or atrophic patches; *vitreous opacities* are usually present; the lesions are, in the atrophic stages, very pronounced; there are *no visible changes in the disc or retinal vessels*, neither are retinal hæmorrhages seen. In **choroido-retinitis**, in which both membranes are equally involved, a combination of the above ophthalmoscopic

[1] Gunn, *Ophth. Hosp. Reports*, vol. x. p. 161.

Plate XIII.

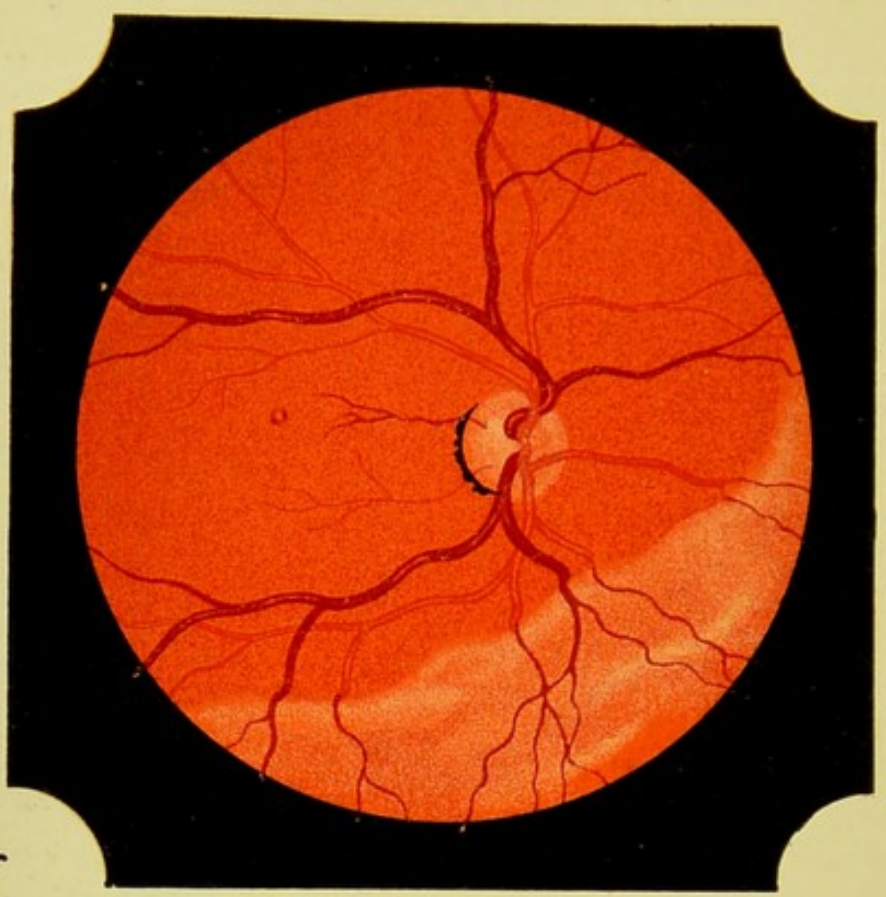


Fig. 1.—Slight Detachment of Retina.

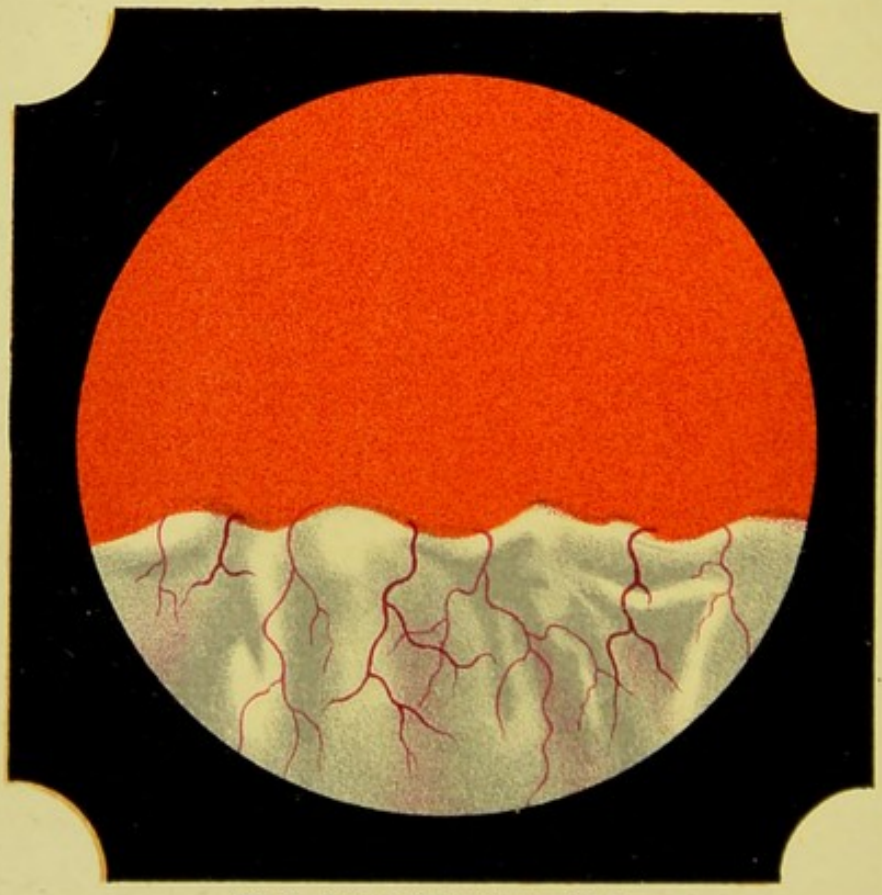


Fig. 2.—Severe Detachment of Retina.

Danielsson & Co., Chromolith.

signs is found. Syphilitic choroido-retinitis is liable to simulate retinitis pigmentosa. For the points in diagnosis, see p. 181.

Detachment of the Retina.—*Symptoms.*—*By direct ophthalmoscopic examination* various appearances are presented, according to the nature and quantity of the effused subretinal fluid, and the length of time the detachment has existed. The detachment may be slight or extensive, it may involve the whole or a part of the retina, it may occur at any part of the fundus, but is usually situated near the equator at the lower part. Whenever the retina is separated from the choroid, that part of the fundus is changed in appearance. When the detachment is recent and the retina retains its transparency, the alteration in focus, the dark colour and the wavy outline of the vessels, are the only signs. When the detachment has existed for some time, the normal orange-red aspect of the corresponding part of the fundus is generally found to assume a greyish, semi-transparent, or opaque appearance. When the subretinal effusion is slight, and the retina transparent, there is still a red reflex from the choroid. When the detached portion of the retina is opaque, this reflex is altogether absent. When the detachment has existed for a considerable period, it is usually found to float up and down in the vitreous with quick movement of the globe. When a considerable portion of the retina is separated, its surface is found to present an undulating, rippled appearance (see figs. 1 and 2 on the opposite page). The line of demarcation from the rest of the fundus is usually distinct. The retinal vessels are seen to follow the undulations; their colour is usually darker than normal, and they appear to be diminished in size; at the posterior edge of the detachment they suddenly dip and disappear. In thus examining the detached portion of the retina by the direct method it must be remembered that whilst this is in focus, and can be best seen by a strong convex lens, the rest of the fundus is out of focus, and may require even a concave lens in order to be properly examined. *By the indirect method* the greyish or bluish-grey aspect of the detachment is less apparent than by the direct; and unless the media are very clear and the detachment sharply limited, it becomes difficult to ascertain the extent of the lesion by this method. In all cases the pupil should be dilated by atropine or homatropine. Sometimes the

detachment extends as far as the edge of the disc, so that a part of the latter is obscured, whilst the remainder can be seen. Occasionally the detachment extends to the whole retina, which is then pushed forwards in a funnel-shaped manner, so that all fundus-reflex is destroyed.

The functional troubles of this lesion are severe and characteristic. The onset is usually sudden, but only one eye may be affected, so that the patient is not always aware of the change, and may not discover it until some time afterwards. Generally, however, the patient notices a sort of cloud appear before the eye, which obscures the sight. The visual field is found to present a scotoma corresponding to the detached portion of the retina. A careful examination in this direction should be made, inasmuch as the scotoma often extends over a greater area than the corresponding apparent detachment; we may thus learn that the adjacent parts are threatened with further separation, which indeed has already commenced. Objects sometimes appear to be distorted in different ways (metamorphopsia).

The tension of the eyeball may be normal, raised, or diminished. In traumatic detachments it usually remains normal; in myopic detachment there is nearly always diminished tension; and if the detachment be caused by an intra-ocular growth the tension may be raised.

Premonitory symptoms, as muscæ volitantes, are sometimes observed; patients also complain of subjective sensations of flashes of light. The fluid beneath the retina is albuminous in nature; it usually contains blood, lymph, fat, pigment, and epithelial cells. The vitreous is often more fluid than normal, and usually contains floating opacities. After prolonged separation, but not at first, the structure of the retina becomes altered.

The causes of detachment are various. The most common is the posterior sclero-choroiditis, which is allied with *progressive myopia*. *Traumatism* may produce detachment either immediately or at a remote period. Inflammation of orbital tissues, intra-ocular tumours, or inflammatory products in the vitreous, also not unfrequently cause detachment at some period of their existence.

The prognosis is generally unfavourable. Even in the best

cases, where the disease remains stationary, the vision is always defective, and we are never certain that the affection may not extend to the rest of the retina. A few cases of spontaneous recovery are on record, and some good has been effected by treatment. It must be borne in mind that where one eye only is affected, the second eye is generally in danger of a similar attack.

The treatment.—The eyes should be rested, and protected from the light by means of a large shade, or by smoked glasses. The general health should be supported by a tonic regimen. The hypodermic injection of hydrochlorate of pilocarpine (F. 39) has been recently tried in some cases with good results, in others without benefit. Operative procedures of various kinds have been performed by Sichel, Bowman, De Wecker, Graefe, Hirschberg, and others, but without very satisfactory results. *Simple puncture* is easily performed. Having ascertained by ophthalmoscopic examination the exact position of the detachment, the eyelids are separated by a speculum, and the globe is held firmly by the fixation forceps in such a position that the detached portion is brought towards the front; a broad needle or a Sichel's cataract knife is then plunged through the conjunctiva and the tunics of the globe into the middle of the detachment; in doing this the point of the instrument should be directed towards the centre of the globe—that is, away from the lens. In the act of *slowly* withdrawing the instrument, its blade may be half rotated whilst between the lips of the wound; this will facilitate the escape of the subretinal fluid. After the operation a light compress is applied and the patient kept quietly in bed. This method has in a few instances been attended by partial replacement of the retina, considerable improvement in visual acuity, and diminution of the visual scotoma. In the majority of cases, however, it has been of no perceptible benefit, and in a few the eye has become much worse after the puncture.

Prophylactic measures would appear to be most strongly indicated in this affection. In the case of high myopia, for example, it is of the greatest importance that the error of refraction should be corrected by the use of proper spectacles, whilst the eyes are spared from all strain and, indeed, as much as possible from ordinary work.

Glioma of the Retina.—*Symptoms.*—Glioma usually occurs in early life, either intra-uterine, or during the first three or four years; occasional cases have been recorded up to ten years. *In the early stage* the ophthalmoscope reveals one or more brilliant white or pinkish-white patches in some part of the retina. These patches differ considerably from those of retinitis in being of a brighter, more metallic, lustre. The tension is normal (Tn) or slightly diminished (Brailey). There are no external changes in the appearance of the eye, no pain is complained of; the eye is quite blind, but this is not discovered owing to the youth of the patient; hence the disease is rarely seen at this early period; it usually passes unnoticed until the growth has become sufficiently large to be visible through the pupil; it is then detected by the parents, and sooner or later the patient is brought for advice. In this, *the second stage*, the pupil of the affected eye usually becomes considerably dilated. The tension is increased (T+(?), T+1). The pupil no longer has its normal black appearance, but presents a white, pink, or yellowish lustrous look, the 'cat's eye' appearance. *By focal illumination* the tumour may be observed to project into the vitreous cavity; the surface may be smooth or nodulated; and some blood-vessels can generally be seen upon the white background. *By the ophthalmoscope* a similar condition is observed. The lens and vitreous are usually clear. In this stage there is often pain in the eye, and inflammatory symptoms are liable to supervene in the form of congestion of the scleral vessels. As the growth increases the lens is pushed forward, the anterior chamber becomes shallow, the cornea becomes dull and opaque, and loses its sensitiveness; the eye, in fact, becomes glaucomatous. As the growth continues to increase in volume, the tunics of the globe can no longer sustain the intra-ocular pressure, and usually become ruptured in the region of the sclero-corneal junction. In this, *the third stage*, the tension is suddenly decreased, and the disease rapidly extends to the surrounding parts, and backwards along the course of the optic nerve to the brain.

Pathology.—When an eye with glioma is opened during the second stage the tumour presents a yellowish-white appearance; it contains blood-vessels, hæmorrhages are seen, and in some parts there are calcareous particles. *Histologically* this new-

growth consists of small round cells exactly similar to those found in the granular layers of the normal retina. Each cell is a rounded body about $\frac{8}{1000}$ mm. in diameter, and contains a large, freely staining nucleus, in the centre of which are a few granules. Blood-vessels are found in the tumour; they are not in actual contact with the cells, but usually have a distinct sheath, probably a lymph space; outside this clear space is found a zone of cells which stain freely; beyond these the staining becomes more feeble, and the cells are found to have undergone either fatty or calcareous degeneration. Finally, the vessels become destroyed, and the whole glioma degenerates from absence of blood-supply. If we examine the free or spreading edge of the tumour, we find that the granular layers and the layer of nerve-cells are the parts first attacked. Two chief kinds of glioma are recognised, viz. *G. exophytum* and *G. endophytum*. *Glioma exophytum* commences in the inner granular layer, which becomes thickened to join the outer; a diffuse thickening of the whole retina is formed, with nebular bulging on its outer side, from which the disease extends to the choroid. This is the form most frequently met with; and as it does not perforate the internal limiting membrane until a late stage, the smooth contour of the growth is maintained, which accounts for its glistening nature. *Glioma endophytum* commences in the nuclear and nerve-fibre layers of the retina, whence it usually extends along the optic nerve. The parts of the retina which are not *at first* attacked would seem to be the rods and cones, the molecular layers, the system of Müller's fibres, the basement or limiting membranes, and the pars ciliaris retinæ. The structures which are attacked appear to be the nerve-elements and the very delicate neuroglia. *The mode of extension* of glioma is important. *Its chief direction is along the fibres of the optic nerve.* Here the cells first plug up the optic disc so as to push back the lamina cribrosa; after a time they appear on the outside of the latter, in the form of clusters occupying the bundles of nerve-fibres; the coarse trabecular tissue is but little affected, even in advanced cases. The central artery and vein are not attacked. From the optic nerve the cells sometimes get into the nerve-sheath, and thence extend to the intracranial meninges, occasionally also to the diploë of the cranial bones. Sometimes the child has glioma in the other

eye, but we have no evidence to prove that the disease spreads from one eye to the other.

Another mode of extension is by way of the choroid; glioma exophytum usually spreads in this way. The part of the choroid first invaded is that nearest to the optic disc. When the cells get into the choroid itself they immediately increase by multiplication, and the tissue of the choroid is destroyed, its place being occupied by a thicker layer of glioma cells. These cells then extend to the sclerotic, which is attacked in the direction of its component fibres. They then pass forwards along the suprachoroidal lymph space, through the fibres of the ligamentum pectinatum, into the anterior chamber. They may thus push back the lens; sometimes they cause necrosis of the cornea. When not in the anterior chamber they may cause forward bulging of the lens. The vitreous undergoes atrophy, and causes a peculiar wavy appearance of the retina (detachment).

Metastatic gliomatous tumours are said to occur in the liver and other parts, but these are very rare, if they occur at all. No new-growth similar to glioma is found in any other part of the body except the nervous system. Glioma was formerly called carcinoma, fungus hæmatodes, &c. At present it is considered to grow from the delicate connective tissue of the neuroglia, and ought therefore to be called a sarcoma. *Heredity* appears to play an important *rôle* in the existence of these tumours; two or more children of the same parents may suffer, and a history of cancer of the eye during the early part of the parent's life may sometimes be elicited.

Diagnosis is usually quite easy. Given a lustrous, white, or pinkish-white tumour, occurring in a young child, where there have been no perceptible inflammatory symptoms, and where the intra-ocular tension is increased, we have no hesitation in pronouncing this to be glioma.

In suppurative hyalitis, which may have disappeared leaving the retina detached, in exudative cyclitis, and in exudative choroiditis, a condition is not unfrequently present which is somewhat similar to glioma, and for that reason such cases are known by the vague term **pseudo-glioma.** The clinical features of this condition are such that a diagnosis from true glioma is not difficult. The reflex from the surface of this exudation, which is

usually flush with the back of the lens, is not brilliant or *glistening*, it is yellowish-white in colour, whereas glioma is white or pinkish-white, the tension is usually *reduced*, and there is generally a history or some other symptom of previous inflammation in the eye. Another important difference consists in the appearance of the iris; in glioma the whole of this is pushed forwards towards the cornea, but in the so-called pseudo-glioma the contraction of the inflammatory products in the vitreous causes retraction of the ciliary edge of the iris, so that the latter presents the appearance of a truncated cone with its narrow end projecting forwards. Other points, as the age of the patient, evidences of old iritis, as pigment on the capsule of the lens, synechiæ, &c., assist in the diagnosis. Hill Griffith [1] has pointed out that pseudo-glioma may complicate a glioma of the retina; the former being visible and the latter not. He is of opinion that the presence of a pseudo-glioma in a child's eye accompanied with increase of tension demands early enucleation.

The treatment of glioma consists in *the immediate removal* of the whole of the affected globe and as much of its optic nerve as possible. By this means the disease is prevented from spreading backwards to the brain and in other directions, so that, although the eye is lost, the patient's life may be saved. After excision of the globe in this manner, the cut end of the optic nerve should be examined microscopically. If this is of normal size, and contains no glioma-cells, we may hope for a good result. If slightly swollen, and a few of the nuclear bodies are found, the result is doubtful. If much swollen, and numerous nuclear bodies are found, there will probably be a return of the disease in the optic nerve in the course of a few months.

When the disease has perforated the ocular tunics and affected the surrounding parts, the whole of the contents of the orbit must be extirpated, although the prognosis is extremely grave.

[1] *Med. Chron.* April and May, 1892.

CHAPTER VIII.

ON THE VISUAL FIELD AND THE USE OF THE PERIMETER.

The visual field is the extent of a plane at right angles to the visual axis, over which the eye can recognise objects. Thus the eye being fixed on any point, 'the fixation point,' its image will fall on the yellow spot (direct vision); at the same time other objects will be less distinctly seen by the peripheral portions of the retina (indirect vision). The objects most distant from the fixation point will represent the limits of the visual field, and the latter may be considered as subtending a cone-shaped space whose apex is situated at the eye, and whose base becomes larger in proportion to its distance from the eye.

If the yellow spot were the only portion of the retina used for visual purposes we should suffer the greatest inconvenience from being able to see nothing but the object to which the visual axis was directed; all side objects, such as passers-by in the street, the ground on which we walk, and the thousands of other objects which we see indirectly with the peripheral portions of the retina, could then only be observed by constant turning of the eyes or head.

The limits of the visual field may be roughly ascertained in various ways.

1. Place the patient with his back to the window or gaslight; let him close one eye, and with the other look straight at your nose at a distance of about two feet; then hold up your two hands on opposite sides of your nose in the plane of the face, and ascertain to what extent they can be separated in the vertical, horizontal, and oblique directions before they disappear from his indirect vision.

2. **The Perimeter** consists of the arc or quadrant of a circle which in turning on a point describes a hemisphere, at the

centre of which the eye of the patient is placed. The hemisphere thus described must be amply illuminated by diffused white light. At the pole of the hemisphere which is opposite to the patient's eye is a white spot, which the patient can fix by direct vision. The arc is divided into degrees, starting from 0°, which marks the white spot, up to 90°. These divisions are marked upon the arc. The test-objects should consist of small discs of white and coloured paper, of 3 to 10 mm. diameter. In order to ascertain the limits of the visual field we proceed as follows:

The head being fixed, and the eye to be examined being placed at the centre of the hemisphere, the other eye is covered with a shade. The patient is then told to look steadily at the white spot above mentioned, while the surgeon, placing himself behind the perimeter, keeps a watch on the patient's eye, so as to be able to check its least deviation from the centre. Then, the arc of the perimeter being held in a certain plane, the vertical for example, the test-object is advanced from the periphery towards the centre of the arc until it is just recognised by the eye under examination. This point corresponds to the limit of the visual field for that meridian.

The horizontal and oblique meridians are then similarly ascertained, and the data are transcribed on to a diagram or 'chart,' such as is shown in fig. 77, which represents the projection of a hemisphere upon a plane surface. In that diagram we have a series of concentric circles cut by numerous radii or diameters. The centre corresponds to 0° or the point of fixation, and the diameters to the different planes in which the measurements have been made. At the extremity of each radius a number shows the inclination of the corresponding meridian to the vertical. The radii themselves are also divided into equal parts, each corresponding to 10° of the divisions upon the arc of the perimeter.

Thus, supposing the right eye to be under examination for white, and we find the limits of indirect vision in the horizontal meridian to extend to 90° on the outer side, 70° on the inner; we proceed to mark these by dots or pricks upon the horizontal line of the chart at the points corresponding to 90° and 70° on the outer and inner parts respectively. The other meridians are similarly measured and marked off; and the dots are finally

joined together by a continuous line, in the manner represented in fig. 77.

In this way we find that the normal visual field is not circular, but that it is more extensive in the outer and lower than in the inner and upper portions. This is due partly to the fact that the retina extends slightly farther forwards on the inner side (which of course corresponds to the outer side of the visual field), but chiefly to the circumstance that the outer part is less used than the inner, in consequence of the projection of the nose shutting off peripheral rays coming from the inner side.

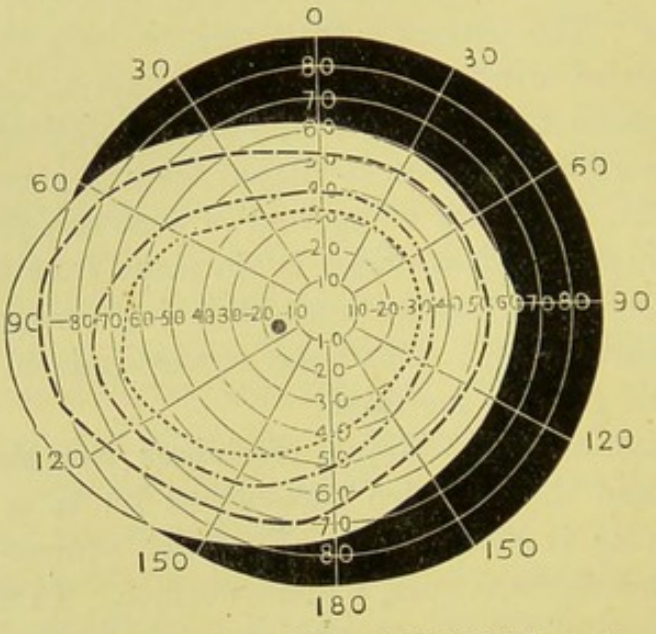


FIG. 77.—Normal Visual Field (left eye).
— — — blue, — · — · — red, ... green.

Visual field for colours.—In testing the limits of the field for colours, Landolt[1] found that when colours of great intensity, such as those of the solar spectrum, are used, they can be recognised quite up to the limits of the field for white. When, however, ordinary discs of coloured paper of about 2 cm. diameter are used in the manner above indicated for white, it is found that the peripheral portions of the retina are less easily excited by coloured than by white discs, and that each colour has its own limits, beyond which it ceases to be perceived by the retina. Thus, if we test the normal eye with the fundamental colours, blue, red, and green, in ordinary bright, well-diffused

[1] *Examination of the Eyes*, 1879. By Dr. E. Landolt.

daylight, we find that on passing the test-object from the periphery towards the centre, the blue is the first to be recognised, after that the red, and next the green. If the fields for each of these colours are respectively taken, and their outlines marked with coloured pencils, we obtain a chart similar to that represented in fig. 77. Thus we find that the field for blue is almost as large as that for white, that it is larger than that for red, whilst the field for green is considerably smaller than that for red.

Of the other colours of the spectrum, the field for yellow is very similar to that for blue; the field for orange exists between the limits of the yellow and the red. Violet is a difficult colour to test; it appears for a considerable distance as blue before its colour is really recognised as violet. The three fundamental colours, red, green, and blue, are really all that are required in practice.

The limits of the normal fields for colour are necessarily difficult to fix with accuracy, because, as we have seen, the sensibility of the retina varies with the intensity of the colour and the brightness of the illumination; and the acuteness of vision for colour is much less marked at the periphery than towards the centre of the field.

From a number of experiments on this subject, Landolt is of opinion that the following should represent the minimum extent of the normal visual field for colours:

	Blue	Red	Green
Upper . . .	50°	35°	30°
Outer . . .	80°	70°	55°
Lower . . .	55°	45°	35°
Inner . . .	50°	40°	30°

Other observers, however, consider that the normal limits are considerably less than this. This difference of opinion is doubtless owing to different conditions in experimenting.

Scotomata.—Having ascertained the limits of the visual field, it is necessary to examine its area in order to ascertain if there exist any blind spots (scotomata). Scotomata may be *relative* or *absolute*. When relative, the test-object is only obscurely seen over the area affected; or certain colours may be lost, whereas others are retained. An absolute scotoma is present when the object is completely lost to view over a limited area of the field.

To find them, the test-object should be passed from the periphery of the field towards its centre in the different meridians. The patient fixes the white spot on the perimeter as before, and is instructed to give a sign the moment that the object becomes obscure or entirely disappears, and when it again becomes clearly visible. These points are then recorded on the chart.

The blind spot.—There is one part of the field in which a scotoma is always present; this corresponds to the optic disc, where, as we have seen, the retina does not exist. In emmetropic eyes the position of this, the blind spot, is about 15° to the outer side, and 3° below the centre of the field. In hypermetropia this distance is greater, and may be as much as 19°; whilst in myopic eyes it is less, and seldom exceeds 11°. The form of the blind spot is usually round, and its diameter subtends an angle of 5° to 6°.

Scotomata for colours are tested for in the same way as those for white.

Numerous forms of the perimeter have been introduced since this instrument was first used by Aubert. For a long time I was in the habit of using the instrument known as Förster's perimeter; this is, however, an exceedingly cumbersome apparatus, consisting of a broad semicircle of wood, which can be rotated about its centre; the test-object is moved along this by a system of pulleys. There is, however, no advantage in using a semicircle, and most modern instruments have a quadrant only.

The self-registering machine recently invented by Mr. McHardy, and that still more recently introduced by Mr. Priestley Smith, are very excellent for the rapidity, accuracy, and facility with which they can be employed.

In McHardy's perimeter (fig. 78) there is a chin rest (E) and a biting fixation bar (M). The height of the rest and of the stem which supports the quadrant can be regulated to suit different patients.

The test-object—a disc of white and coloured paper—is fixed on a traveller (*i i*), which is moved by an endless band worked by rotating the milled head (*j*). The hand of the surgeon can be concealed while rotating this by affixing the shield shown detached in the figure (*n*).

The chief novelty in the instrument is the mechanism by which the registering of the field is accomplished. The milled head (*j*), in addition to moving the traveller (*i*), rotates two toothed wheels, which cause two slips of metal (*k* and *l*) to move in the same direction as the traveller, and at $\frac{1}{10}$ and $\frac{1}{5}$ of its speed respectively; from each of these there projects backwards a sharp pointer (*p*); these are so placed that when the traveller

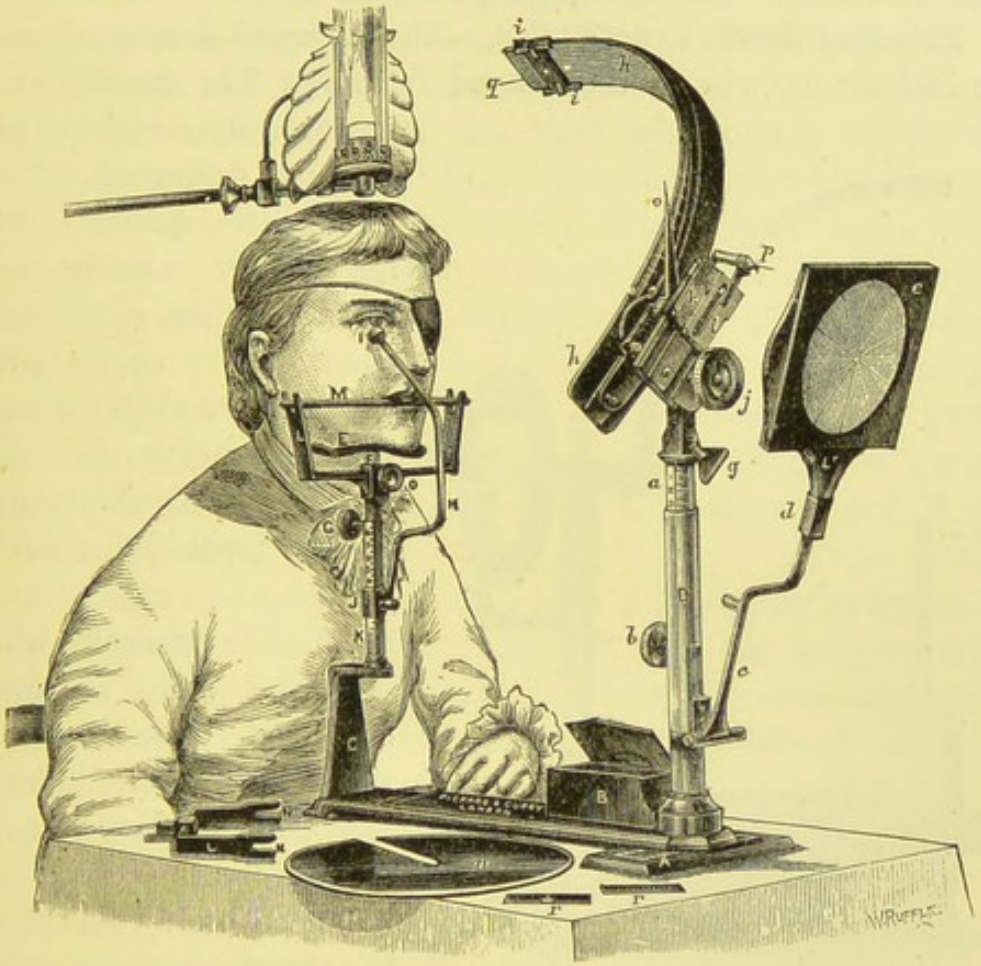


FIG. 78.—McHardy's Perimeter.[1]

is at the fixation point (zero) their extremities lie exactly behind the fixation point.

The chart is placed in a frame supported on a hinged limb (*c*), in such a position that when the traveller is at zero the pointers correspond to the centre of the chart.

The quadrant can be rotated to, and fixed in, any position; and as the plates supporting the pointers move with it, their

[1] This instrument (with charts) is sold by Messrs. Curry & Paxton, of 195 Great Portland Street, W. Its price is 8*l*. 10*s*.

line of movement always corresponds with the position of the quadrant.

In using the instrument the slow-travelling pointer is usually employed, and the other (which is intended for mapping out limited areas on an enlarged scale) is removed. When the traveller has reached the limit of the visual field the chart is pressed against the pointer; the position of the test-object is thus recorded on the chart by a puncture.

Priestley Smith's perimeter.—The general arrangement of the instrument will be understood from fig. 79; the following points, only, need be particularly described.

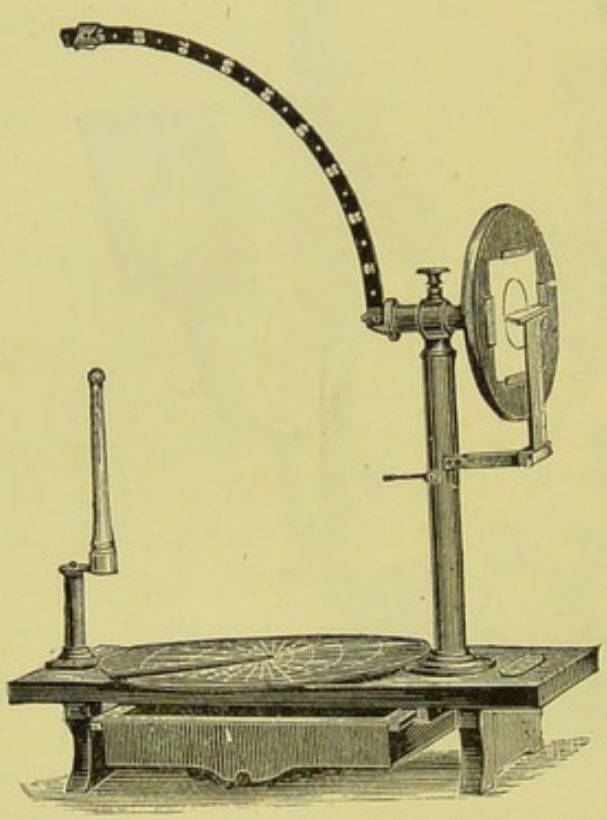


FIG. 79.—Priestley Smith's Perimeter.[1]

1. The patient rests his cheek against the wooden pillar, so that the eye is about an inch and a half above the knob, and vertically over it. The height of the instrument is regulated by movable blocks.

2. The quadrant, which is a flat strip of metal engraved upon its two sides, is rotated by a wooden hand-wheel attached to the axis; it is balanced by a weight upon the hand-wheel, so that it will stand in any position without being fixed.

3. The test-object is a square of paper gummed upon a light vulcanite wand which the operator holds in the left hand. With the right hand he rotates the hand-wheel, and pricks the chart.

4. The chart is placed upon the hinder surface of the hand-wheel, and rotates with it. There is a mark on the hand-wheel

[1] This instrument (with charts) is sold by Messrs. Curry & Paxton, of 195 Great Portland Street, W. Its price is 4*l*. 4*s*.

to show which way the chart is to be placed. This mark is brought to the top, and the chart is then slipped in from above downwards and in the upright position.

5. Immediately behind the hand-wheel is fixed a horizontal scale, the divisions of which correspond with the circles on the chart. As the quadrant rotates the chart rotates with it; and in whatever position the quadrant stands, the corresponding meridian of the chart stands against the scale. This arrangement enables the operator to prick off his observations with the greatest ease, and has the further advantage that the chart is constantly under inspection, and that any portion of the field can be immediately brought under examination at any time.

6. The charts are of two kinds, A and B. The A charts correspond to the entire field, and are divided by circles from 0° to 90°, the limits of the average normal field being shown by a dotted line. The B charts are for mapping the central part of the field on a larger scale, and are divided from 0° to 45°. The scale of the perimeter is graduated accordingly on its two sides: and A side is to be used with the A charts, and B side with the B charts.

7. There are many cases in which it is better to sweep the field, or parts of it, in circles rather than in meridians, *e.g.* hemiopic and sector-like defects, in which the boundary-line of the field runs in a meridional direction. In cases of this kind, the test-object may be placed in the clip which slides upon the quadrant, and carried round the field in successive circles. *Vide* 'Ophthalmic Review,' November 1882.

The importance of systematic observation by means of the perimeter is paramount. There is scarcely a lesion of the interior of the eye which is not accompanied by perimetric symptoms. Not only does it frequently assist in establishing a diagnosis which without its aid would have been doubtful, but a prognosis of the case can often be effected by this means which would otherwise have been impossible. Thus, *in atrophy of the optic nerve* there is always found to be a contraction of the visual field at least for colours; and although this affection is easily recognised in the advanced condition, yet there are many cases occurring in practice where, at the onset of the disease, the discs are not particularly pale, nor are the vessels

contracted. Under such circumstances the discovery of contraction of the visual field for *colours* is of great assistance, both in the diagnosis and in the prognosis of the affection. In advancing optic atrophy, the contraction of the visual field is almost as constant a symptom as the failure of acuteness of vision.

In glaucoma, the contraction of the visual field is quite characteristic of the disease. First the inner, and then the upper and lower portions of the field begin to contract, and this gradually extends towards the centre of the field, the central and outer parts alone remaining unaffected. At a later period even the central vision is abolished, leaving only a portion of the outer part of the field intact. Finally even this is lost. The remarkable feature of this diminution is, that the contraction of the fields for colours appears to advance at the same rate as that for white, and so retain throughout a *concentric* arrangement similar to that existing in health. There is sometimes a difficulty in distinguishing between chronic glaucoma and partial atrophy of the optic nerve. The cupping of the disc may be slight, and there may be pallor in both affections; but in the case of glaucoma the fields for colour are usually limited in proportion to the contraction for white, whilst in atrophy the colour sense, more especially for green and red, may be almost abolished. Compare the charts of optic-nerve atrophy and glaucoma.

In pigmentary retinitis there is also contraction of the field, which is alone almost characteristic of the disease. Here we usually find concentric limitation of the field, which involves all the peripheral portions, and leaves a small circular area around the centre in which the vision for colours is comparatively good. Fig. 75 shows the chart of a man suffering from this affection.

In detachment of the retina, also, the use of the perimeter is often of service. Thus, having found by the ophthalmoscope that a portion of the retina is detached, we proceed to ascertain the limits of the field for white. Finding a limited portion in, say, the upper half of the field, destroyed, we know from this that the corresponding lower half of the retina is separated from the choroid. Now, by further testing the lower half of this field for colours we may still learn something as to pro-

gnosis. If we find the limits of the fields for colour extending quite up to the edge of the detachment, this may be regarded as a favourable indication; if, on the contrary, the colour-sense is defective at some distance from the detachment, a further separation of the retina is to be feared.

In the various forms of hemianopsia, again, it is advisable to keep a record of the limits of the persistent part of the field both for white and for colours. It is not at all uncommon, especially in homonymous hemianopsia, to find the persistent half of the visual field in a state of perfect visual acuity, both for white and for colours A chart of such a field is shown in fig. 82. Now, it is possible for the central cause of this affection, such as a small hæmorrhage in the corresponding hemisphere, or the pressure of a gumma upon the optic tract, to recede, and so allow the hemianopsia to disappear; and, on the other hand, the central lesion may so increase as to extend to the opposite optic tract. A lesion in the tract causing homonymous hemianopsia is not usually attended with any peripheral limitation in the retained half of the field, whereas a lesion in the internal capsule or cortex is almost invariably accompanied by peripheral contraction. By careful perimetric observation we may, to a great extent, ascertain the condition of things going on within.

In the various forms of *toxic amaurosis*—of which those due to tobacco and alcohol (*vide* p. 271) are the most common—the perimeter is a valuable instrument of diagnosis, for by it we are enabled to discern a central scotoma for colours, which is pathognomonic of these affections.

Other forms of scotoma are sometimes found. That known as the *ring scotoma* forms a band round the point of fixation, while the adjacent portion of the field is unaffected, and may easily be overlooked unless the field be very carefully tested. A ring scotoma is not uncommonly found in those cases of syphilitic choroido-retinitis which simulate pigmentary degeneration of the retina (retinitis pigmentosa). What the significance of this and other rare forms of scotoma is we are not at present in a position to state; but there can be no doubt that the perimeter will in the future be of considerable help in the differential diagnosis of many of the cases of amblyopia without

ophthalmoscopic signs, the pathology of which is at present obscure.

The field of fixation is a term used to express the amount of angular deviation from a line at right angles to the plane of the face which can be given to the eye by its muscles. This can also be measured by means of the perimeter. The patient is placed in the same position as for testing the visual field. Instead of employing discs as test-objects, we substitute a letter of the alphabet, which is of such a size that its form can only be recognised when its image falls on the yellow spot. The slide of the perimeter, with the letter attached, is now passed from the centre towards the periphery of the arc, and the patient is told to follow it with his eye, and to give a sign as soon as he can no longer distinguish its form. The angle at which the form of the letter is lost is then marked upon a chart similar to those used for the visual field. The process is repeated for the remainder of the horizontal, the vertical, and the intermediate meridians. The points thus obtained are then connected by a continuous line, which maps out the limits of the field of fixation for that eye.

From a large number of experiments made in this way upon healthy eyes, Landolt has found that the average limitations of the normal field of fixation are as follow:

Outwards	45°	Inwards	45°
Outwards and downwards	47°	Inwards and upwards	45°
Downwards	50°	Upwards	43°
Downwards and inwards	38°	Upwards and outwards	47°

It is evident that this method of testing the movements of the eye produced by the action of the ocular muscles would be of great help in recording any deficiency in the action of these muscles. Thus, supposing the external rectus to be paralysed, we should find that the limits of the field of fixation would not extend to 45°, but would be nearer to zero in proportion to the completeness of the paralysis. Similarly for all the ocular muscles.

In the chapter on Strabismus it will be found that the use of the perimeter in tracing the field of fixation is not only useful in this way, but also in distinguishing the paralytic from other forms of squint.

The field of fixation can also be ascertained *objectively*. To effect this a lighted taper is passed along the arc of the perimeter instead of the letter just mentioned. The positions of the patient and the observer are the same as before. The patient is then told to direct the eye as far as possible in the direction of the periphery of the arc. Having done this, the

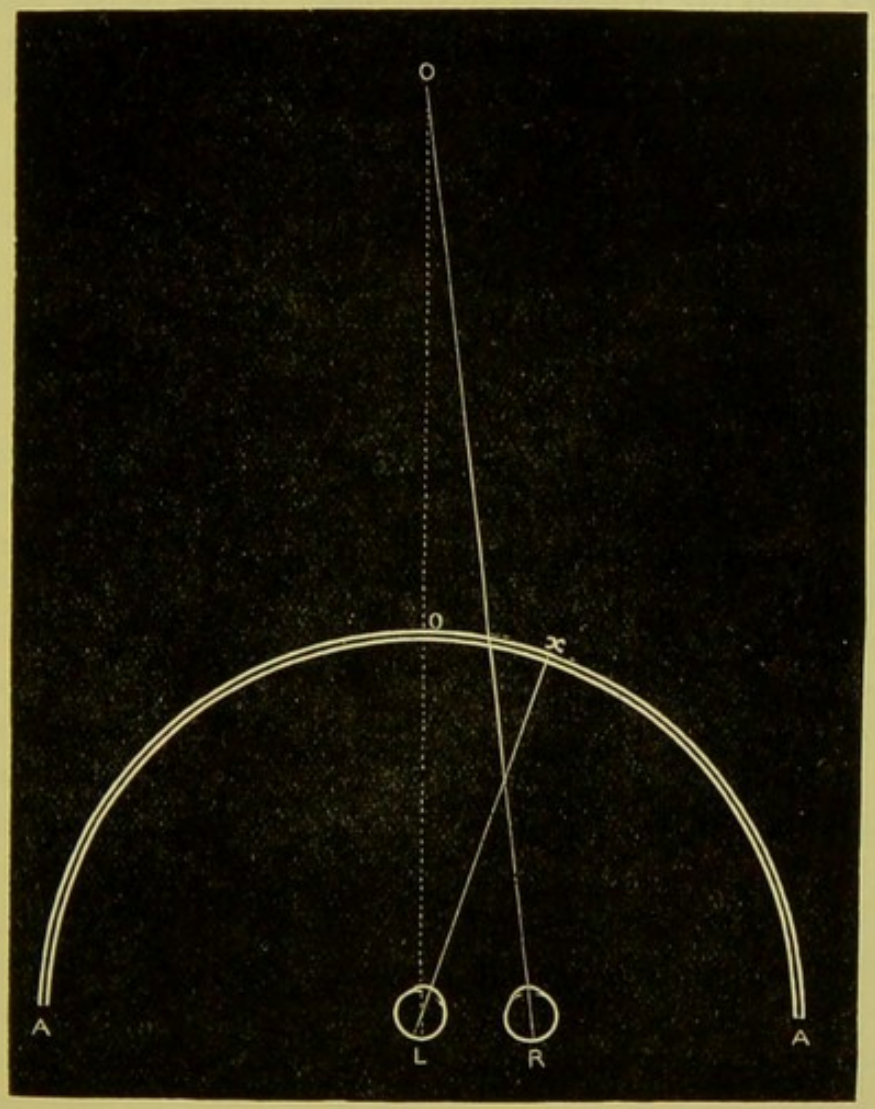


FIG. 80.—Arc of Perimeter.

observer passes the light along the arc until, by keeping his own eye just behind it, he is able to see its image in the centre of the patient's cornea. Since the reflected pencil of rays only coincides with the incident rays when it lies on the principal axis of the cornea, this test gives the position of the latter, and although this does not exactly coincide with the *visual* axis, the difference is unimportant. He then reads upon the arc (A A,

fig. 80) the position (x) of the taper, and then proceeds to register the other meridians in a similar manner (Javal).

The angle '*gamma*,' or the angle formed by the intersection of the line of fixation and the optic axis, can also be determined by the perimeter. The patient must be made to fix the lighted taper placed at zero; the observer then moves his eye along the arc until the reflection of the flame is seen in the centre of the cornea; he then reads the angle between this point and the flame. (This experiment is accurate only when the principal axis of the cornea coincides with that of the whole eye.)

CHAPTER IX.

ON AMAUROSIS, AMBLYOPIA, AND SOME FUNCTIONAL DISORDERS OF VISION.

Amaurosis signifies loss of sight without perceptible ocular lesions. With the advance of knowledge in ophthalmology that term is becoming less and less required, and is gradually falling into disuse. Several grades of amaurosis are recognised.

In the first grade, which is generally called *Amblyopia*, there is merely diminution of visual acuity; the patient is not able to read small print with the amblyopic eye, but he can distinguish large objects, and find his way about.

In the second grade there is only *quantitative* perception of light. The patient can only distinguish light from darkness.

In the third grade, usually called *complete* or *absolute amaurosis*, both qualitative and quantitative perception of light have disappeared.

Tobacco Amblyopia (tobacco amaurosis).—This is a disease which occurs in tobacco-smokers, and is attended with defective central vision without any definite change in the fundus oculi.

Symptoms.—Defective sight is the chief complaint. There is progressive failure in both eyes, which, in the course of a few weeks, or months, may have become so marked that the patient can only distinguish $\frac{6}{36}$ or $\frac{6}{60}$, or No. 6 or 9 of the Snellen reading-types. The sufferer is apt to mistake gold and silver coins; every object he looks at appears misty or as if in a fog, and he is apt to attribute it at first to a bilious attack; it is only after some weeks, finding his sight failing instead of improving, that he comes for advice. He will often say that he can see people better and clearer as they pass him, than if he looks straight at them.

The visual field is almost characteristic. In every case of tobacco amblyopia there is to be found a *central relative scotoma*;

beyond this, any other change in the field is exceptional. The central defect is chiefly one of colour; green and red are the colours which cannot usually be recognised. Green is always lost before red. The scotoma varies in size and kind with the strength and amount of the poison taken, and so mainly depends upon the length of time that has elapsed since the onset of the visual failure. In slight cases, where the disease has not been in progress for more than one or two months, a central scotoma for green only may be found, and it is often necessary to use a very small colour-disc (2·5 mm. in diameter) before it can be made manifest. In exceptional instances the green colour may be

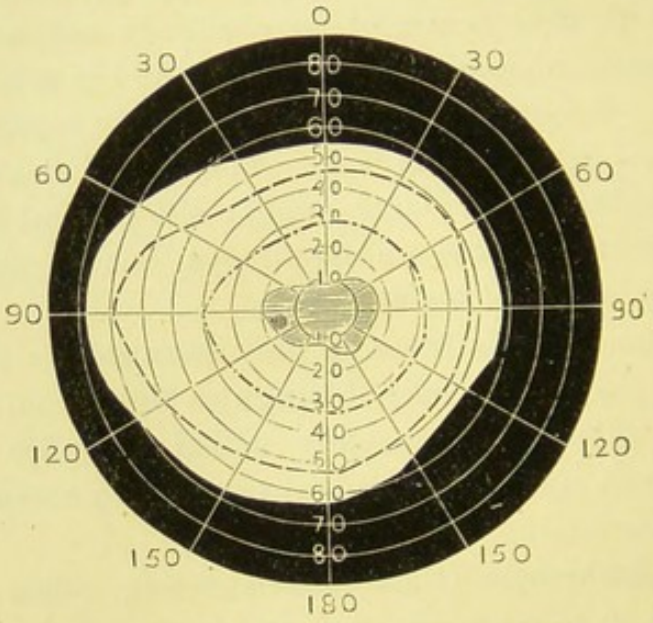


FIG. 81.— Visual Field in Tobacco Amblyopia (left eye).

perceived in the central region, though less distinctly than in the visual field immediately around it. In a more advanced condition a definite central scotoma for green and red is readily found, and can be mapped out clearly on a chart as in fig. 81.

In severe cases, in which the vision has been impaired for twelve months or longer, the scotoma will be larger, and may involve blue; yellow is very rarely lost, though it is a frequent occurrence to find both yellow and white less distinct in the central region than just outside it. The field for green may be completely lost, or a small area may be left like an oasis in a desert to the inner or outer side. Peripheral contraction for colours, and even white, may be seen, and is suggestive of com-

mencing optic atrophy (see fig. 81); it is more often witnessed in subjects who deeply indulge in the commonly associated poison, alcohol. The scotoma is never absolute, complete central blindness is never seen in this affection. Green and blue appear white, red looks a 'drab' or dirty brown colour, white is less bright by direct vision. The shape of the scotoma is generally found to be oval with its long axis transverse; it encroaches more on the temporal than the nasal half of the field.

The subjects of this affection are most troubled by bright light and by distant objects; they can generally see better in twilight than in open day, and they find some help for this defect in the use of neutral-tinted glasses, by which the brighter rays are cut off. The peripheral portions of the field being good, they experience no difficulty in seeing surrounding objects; they therefore differ somewhat in manner from patients who are suffering from diseases in which contraction of the visual field forms a prominent feature, such as advanced retinitis pigmentosa, optic atrophy, and chronic glaucoma.

The ophthalmoscope reveals nothing of importance in the condition of the fundus. Occasionally we find hyperæmia of the optic disc, and some enlargement of the retinal veins. In advanced cases there is sometimes a pale (atrophic) condition of the optic disc.

The onset of the disease is very insidious; in some cases hardly any other symptoms beyond the visual derangements are to be found, in others there may be frontal headache, nervousness, insomnia, and loss of appetite.

Causes.—This form of amblyopia is now generally admitted to be produced chiefly, if not entirely, by tobacco intoxication. The subjects of it are generally males, at or beyond middle life, who have long been in the habit of smoking large quantities of strong tobacco. Unfortunately many excessive smokers are also accustomed to free indulgence in alcoholic liquors, so that it is difficult to make out how far the defective vision may be due to the direct influence of alcohol. Mackenzie and Sichel long ago pointed out the deleterious effect upon vision of the excessive use of tobacco; the latter believed that any person smoking more than half an ounce of tobacco daily would experience considerable defect both of sight and of memory. He

mentions a case[1] of a man who, not content with smoking throughout the entire day, assumed the pipe at intervals during the night to soothe his wakeful hours. He became completely blind, but recovered his sight after total abstinence from smoking, combined with antiphlogistic treatment. In speaking of this affection Nettleship[2] says, 'My own opinion, based on the examination of a large number of cases, is that tobacco is the essential agent, and that the disuse or diminished use of tobacco is the one essential measure of treatment.' It is but fair to add, however, that competent observers are far from unanimous on this subject.

People suffering from diabetes, or from some mental distress caused by family or business troubles and the like, are more prone to fall victims to this malady than those in sound health and free from anxieties. Workers in india-rubber manufactories and excessive tea-drinkers are also said to be predisposed to this affection.

The treatment consists in the removal of the cause and the improvement of the general condition of the patient. *Total and unconditional abstinence from all forms of tobacco and alcoholic liquors* should be insisted on. The patient will be greatly chagrined at the sudden cessation of these, to him, poisonous habits; he will beg hard to be allowed just one cigar and one glass of wine per diem; but he must not be humoured. Total abstinence is by far the most certain and speedy mode of cure; it should of course be combined with a tonic regimen. Nutritious food, plenty of exercise in the open air, sedatives at night if necessary to produce sleep, strychnine and iron internally, and similar remedies, are essentially helpful, and will generally restore the visual acuity, disperse the central scotoma for colours, and greatly improve the patient's general physique in the course of six to twelve weeks.

Prognosis.—As a rule, the results of treatment are more pronounced in proportion to the rapidity of failure, and to the shortness of the duration of the disease. In the majority of instances, if the treatment is properly carried out, a very favourable result may be anticipated, for vision is often completely

[1] *Annales d'Oculistique*, vol. liii. p. 122.
[2] *Diseases of the Eye* (1882), p. 217.

restored. If there is no peripheral contraction of the colour-fields, and if the condition has not lasted longer than three months, complete restoration of vision is almost certain. In old-standing chronic cases, and especially where there is some pallor of the optic disc, the improvement is less marked, and perfect vision ($V = \frac{6}{6}$) may not be re-established. Relapses are rarely met with even if the habit becomes as bad as ever.

Amaurosis is occasionally seen in young infants. The aimless movements of the eyes (nystagmus) generally first attract the mother's attention, and it is then observed that the child takes no notice of a light. In such cases the fundus is sometimes normal, not unfrequently the discs have a greyish appearance, and their edges are a little blurred; later on they usually become atrophic. In these cases there is sometimes a history of convulsions, and often there is evidence of inherited syphilis. The prognosis is absolutely unfavourable.

Amblyopia, from suppression of the image in one eye, is often found in cases of strabismus. See Strabismus.

Hemianopia or Hemianopsia[1] is characterised by the loss of one half of the visual field. It usually occurs in both eyes, and is then indicative of some lesion at or beyond the optic commissure. When only one eye is affected, the line of separation between the part of the visual field which is lost and that which is retained is generally irregular; the affection is then the result of some lesion of the optic nerve in front of the commissure, or of the retina itself.

The majority of cases of hemianopsia affecting both eyes are either *right* or *left* lateral—that is, there is homonymous loss of the right or of the left half of the visual field in each eye—*homonymous hemianopsia*. The right half of each visual field of course corresponds to the left half of each retina, and *vice versâ*. As a rule, the point of fixation lies in the part which retains its functions in both eyes, but occasionally the line of demarcation seems accurately to bisect it.

[1] The term *hemiopia* is used to denote the blind half of the retina, whereas *hemianopia* or *hemianopsia* expresses the defective visual field; acknowledging such, a lesion causing *right* hemiopia is one which produces *left* hemianopsia. It would cause less confusion to discard the word 'hemiopia' altogether.

Varieties of Hemianopsia.

1. Homonymous hemianopsia { Complete. / Partial. / Relative.
2. Temporal hemianopsia } Lesion almost invariably at the chiasma.
3. Nasal hemianopsia } Lesion almost invariably at the chiasma.
4. Altitudinal hemianopsia } Lesion almost invariably at the chiasma.

In *temporal* hemianopsia the lesion involves the chiasma at the point of crossing of the inner half of each tract. Both nasal retinæ become functionless, and each of the temporal visual fields lost.

In *nasal* hemianopsia the lesion involves the fibres at the commissure which do not cross, so the temporal retina in one eye only is affected, and the nasal half of its field lost.

Altitudinal hemianopsia is loss of one or both upper or lower visual fields, and is likewise due to a lesion of the lower or upper portion of the chiasma.

These three varieties are rarely seen, and require no further comment.

The symptoms of homonymous hemianopsia.—The patient usually complains of sudden diminution or disturbance of vision. He only sees half of an object placed immediately in front of him.

In right homonymous hemianopsia there is marked inconvenience in reading. This is because, in order to read with fluency, it is necessary that words should be seen which are a little in advance of those which are being pronounced; when the right half of each visual field is lost, the words cannot be seen until their image falls on the yellow spot of the corresponding half of each visual field. The line of demarcation between the sensitive and the inactive portions of the retina is usually vertical, either at, or just internal to, the yellow spot. The transition from the one part to the other may be quite abrupt, or it may be gradual.

Fig. 82 represents a chart of the visual field for white, blue, red, and green, which was taken from the left eye of a patient suffering from left homonymous hemianopsia. By comparing this with the normal visual field represented in fig. 77, it will be observed that the whole of the outer part of the field is lost.

The exact situation of the intracranial lesion giving rise to hemianopsia is still somewhat uncertain. It may be situated anywhere in the *visual tract* (p. 211) beyond the chiasma. The lesion may be in the optic tract, at the optic centre, in the internal capsule, in the optical radiations, or in the cortex. If it be a cortical lesion or one occurring in the optic radiations, it may not be complete; that is to say, it may cause only *partial* homonymous hemianopsia; or, again, it may only involve the colour, or the colour and form centre (relative), without causing complete loss of sight; in the former case, colour will be lost, form retained; in the latter, a distinction between light and

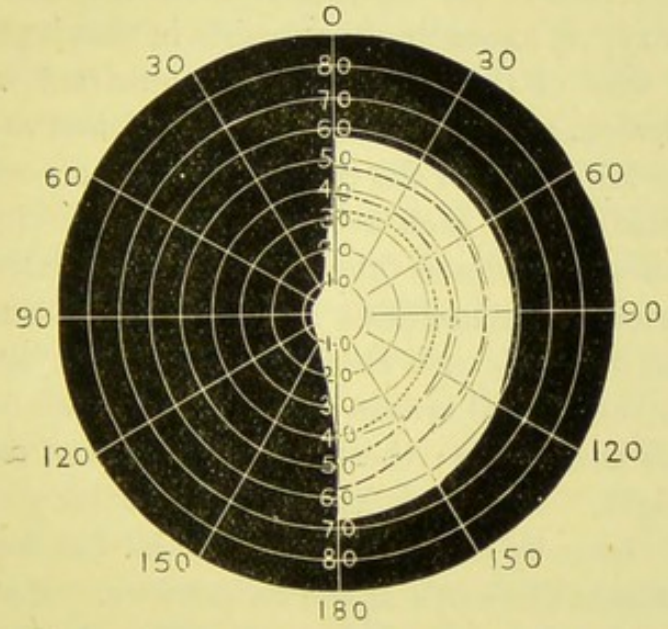


FIG. 82.—Visual Field in Temporal Hemianopsia (left eye).

dark only will be made. It is exceptional to get hemiplegia with these cortical lesions. A lesion in the capsule, at the optic centre or in the tract would be attended with *complete* homonymous hemianopsia. A lesion involving the basal centre or the tract would give rise to the hemiopic pupil (see chapter on Paralyses), a point of distinction from capsular lesions; lesions in the capsule are frequently attended with hemiplegia.

Though the above course is mapped out for the visual path in which only a partial decussation is accepted as taking place between the optic nerve and its cortical centre, it does not explain the cause of crossed amblyopia; we have, however, sufficient pathological as well as experimental evidence to justify the

assumption. Just as no centre in the cortex can be found controlling the action of the ocular muscles on the other side of the body, but only for their conjugate movements, so no cortical centre can be discovered having complete command over the vision of the opposite eye. Thus, there is an homonymous association in both the motor and sensory functions of the eye.

A lesion of the cortex attended with defective visual acuity as well as concentric contraction of the visual field of the opposite eye (*crossed amblyopia*) has been occasionally observed, and this, according to Gowers, is brought about by a lesion involving the angular gyrus.

Dr. Hun's case of partial homonymous hemianopsia, quoted by Mr. Swanzy,[1] is exceedingly valuable in that it gives an exact and limited area of the cortex for one quadrant of the visual field. The lesion, an old hæmorrhage, was found at the autopsy involving the lower half of the right cuneus ; there was loss of the left lower quadrant of each field—*i.e.* the upper right quadrant of each retina was rendered functionless by that lesion.

In **hysterical hemianæsthesia** and in **cerebral hemianæsthesia** the unilateral defect is not confined to common sensibility; it involves also the special senses on the same side of the body as the cutaneous anæsthesia ; these are the nerves of taste, hearing, smell, and sight. Attention has been particularly called to the condition of vision by the observations of M. Landolt in certain cases of Professor Charcot's at the Salpétrière. He found—

(1) Normal ophthalmoscopic appearance of the fundus.

(2) Reduction of visual acuity to one half or more in the eye on the same side as the hemianæsthesia (crossed amblyopia).

(3) Concentric and general contraction of the visual field for white and for colours.

Night-blindness[2] has already been referred to as a symptom of pigmentary degeneration of the retina, and other lesions of the fundus. Under certain circumstances, however, this affection

[1] *Trans. Ophth. Soc.* vol. xi. p. 183.

[2] Formerly the term *hemeralopia* was used to indicate this symptom, and *nyctalopia* the opposite condition of 'night-sight,' or day-blindness. An article, however, by Dr. Greenhill (*Ophth. Hosp. Reports*, X. ii. p. 284) shows that the true meaning of the words, according to their derivation and classical use, is the exact reverse of this. Under these circumstances it would create confusion to retain either term.

is found to exist as a functional disorder. The characteristic symptom of functional night-blindness is that visual acuity, which is perfectly good in a bright solar or artificial light, becomes suddenly reduced when the sun gets below the horizon, or when the artificial light is reduced. The patient can see perfectly well during the day, but immediately after sunset, or when placed in a moderately dark room, the sight is so impaired that he has to grope about, and in some cases cannot find his way without the help of a guide; the visual field is not contracted; the fundus is normal in appearance; the pupil is sometimes half dilated; and there is generally some reduction in the range of accommodation.

The most common cause of night-blindness is the prolonged exposure of the retina to the action of strong brilliant light. It is common among sailors who have made long voyages under a tropical sun, and soldiers after prolonged marches; painters and masons who have been employed on white buildings are also sometimes affected. This trouble is more prone to occur in persons whose vitality is lowered from insufficient or improper food, excessive work, and other causes. It is often associated with scurvy. A paper by Dr. Forster ('Rec. d'Ophth.' Oct. 1882, p. 577) would seem to prove that the affection often makes its appearance in hot climates without exposure to bright light, especially in districts where ague is common.

Prognosis and treatment.—Night-blindness always improves under favourable conditions, although it sometimes evinces a tendency to recurrence. The first indication is to protect the eyes from all bright light. This may be done by keeping the patient in a feebly illuminated room, or by the use of very dark smoked glasses. The use of eserine drops (F. 26) is also advisable. A nourishing diet, and the use of iron, quinine, and other tonics, are valuable adjuncts. Cod-liver oil is also strongly recommended in this affection.

Snow-blindness, which is sometimes experienced by persons who have travelled over extensive tracts of snow, presents the same functional derangements as the night-blindness just mentioned, but there is usually congestion of the conjunctiva, with pain and photophobia. The pain in the eyes is often intense, the tears will stream out, and it is almost impossible to keep the eyes

open. Instant relief is felt upon coming across a tract of bare ground devoid of snow. The symptoms may last a few days after the removal of the cause. It is prevented by the use of deeply tinted glasses, so arranged that the intense glare of the snow cannot reach the eyes.

Micropsia signifies a condition of sight in which objects look too small. Its occurrence is indicative of the rods and cones being pressed asunder, so that images formed on the retina coincide with fewer retinal elements. It is sometimes found in syphilitic retinitis. '*Megalopsia*,' the apparent enlargement of objects, and micropsia are sometimes found in hysterical amblyopia. '*Metamorphopsia*' means the apparent distortion of objects.

Malingering.—Simulated amblyopia, or simulated complete amaurosis of one or both eyes, is occasionally met with, but is less common in Great Britain than in countries where conscription is in force. It is found chiefly amongst those who wish to escape service; after injury, also, it is sometimes feigned with the hope of receiving compensation for damages. Amongst children, the desire to avoid school and lessons is sometimes the chief motive. It also occurs among nervous and hysterical young women.

One eye, usually the right, is generally complained of as being defective, the other eye being declared normal. Under such circumstances the distant vision of each eye should be carefully tested, and the first statement as to the vision of the supposed amblyopic eye carefully noted. The deception may then be discovered in various ways.

1. *Graefe's method.*—Place a prism of 10°, base inwards, before the sound eye. If the patient be really using both eyes this will produce diplopia, and he will be observed to squint in order to correct this.

2. By means of Snellen's coloured test-types suspended in front of a window. The alternate letters are red and bluish-green—the exact complement of the red. The patient is told to read these with the good eye. Thus, suppose he reads the word FRIEND, of which FIN are green and RED are red; then, by placing a bluish-green plane glass in front of the good eye he will only see the letters FIN if the other eye be amblyopic—for the

red letters cut off all rays of light except the red, while these are cut off by the green glass which transmits none but green rays, therefore no light can pass through both glasses. If the patient is malingering he will still see the whole word FRIEND with the observed eye.

3. Two very weak lenses may be alternately and repeatedly placed in front of the affected eye; if the patient believes that a succession of lenses is being tried, he will sometimes admit a gradual improvement, often up to normal vision.

4. By paralysing the accommodation of the good eye, or by placing a strong concave lens (−20 D) in front of this, and then directing the patient to read, we know that he can only do so with the affected eye.

5. Place a prism of 6° base upwards in front of the good eye so that the base corresponds to the middle of the pupil; this allows rays to pass into the eye above as well as through the prism, and *monocular diplopia* is produced. Now uncover the doubtful blind eye and simultaneously move the prism slightly upwards, so that rays can now enter the eye only through the prism; if diplopia still exists, it is binocular, and proves that vision is present in both eyes. If the supposed blind eye be once more covered, only one object will be seen.

6. The stereoscope and other methods are also useful in the discovery of this kind of deception.

When amblyopia in both eyes is complained of, the mode of detection is more complicated, and requires greater tact on the part of the surgeon.

The refraction of each eye and the ophthalmoscopic appearance of the fundus being ascertained, the visual acuity of each eye should then be carefully recorded; then by placing feeble convex or concave glasses in front of either eye, the patient will often betray himself by inconsistent replies. The visual field for white and for colours (p. 260) should then be tested. The nature of the answers to questions will here be also useful.

When complete amaurosis of one eye is asserted, it must be remembered that in such an eye the pupil would be dilated if the amaurosis had existed for a long time, and would not contract by the projection of a cone of light upon the cornea, supposing the opposite eye to be completely shaded from the light. In

order to distinguish between dilatation of the pupil from blindness and that from atropine, we must bear in mind that the dilatation from atropine is usually greater than from amaurosis; again, while in amaurosis a cone of light thrown upon the retina of the good eye would produce contraction of the sphincter pupillæ of the other, this would not be the case with dilatation from atropine.

CHAPTER X.

ON COLOUR-VISION AND ITS DEFECTS.

By W. Adams Frost, F.R.C.S.

Normal colour-vision.—Light is transmitted by means of transverse waves of ether; the waves, however, in white or colourless light are not of one uniform type, but vary in length and rapidity of vibration. The waves of greatest length and slowest vibration are less easily refracted than the smaller waves with more rapid vibration; hence, when a beam of solar light passes through a prism, it undergoes *dispersion*, or a separation into waves of different rates of vibration. Such of these waves as are capable ot exciting the retina give rise to the sensation of *colour*, and the series of colours caused by the decomposition of light is called a spectrum. The largest waves which are capable of exciting the retina give rise to the sensation of red, the smallest to that of violet; between these extremes are waves of gradually decreasing size and increasing rates of vibration from the red to the violet, and these give rise to various colours.

The colours of the spectrum, and their order, are as follows: (*Heat rays*), Red, Orange, Yellow, Green, Prussian Blue, Indigo, Violet (*chemical rays*).

These are the only ether waves capable of exciting the retina; but at each end of the visible spectrum there are invisible waves. Those beyond the red are of still greater length, and are called heat rays; and beyond the violet are smaller waves, which are called chemical rays. The difference, however, is of degree, and not of kind, for all the rays possess heat and chemical action, and the visible portion of the spectrum owes its visibility, not to any difference in its physical character, but to the construction of our visual apparatus.

Light is reflected from objects in various ways. A surface reflecting light perfectly—a perfect mirror— would be colourless and invisible. A surface which reflects all the waves in the same proportion as they exist in white light, but reflects the waves irregularly, appears *white*. A surface reflecting no light, but quenching or absorbing all, would be invisible; if it reflected only sufficient light to render it visible, it would appear *black*, so that a black surface is visible only in consequence of the imperfection of its blackness. A coloured surface quenches some waves of colourless light, and reflects others; it is from the latter that we judge of the *colour* of the surface. Objects differ also in the manner in which they transmit light. Some are said to be opaque since no light rays pass through them, others are so perfectly transparent that they appear to transmit all light rays. Both terms are, of course, relative, since a layer of infinitesimal thickness of an opaque substance will transmit rays, and a great thickness of a transparent substance will obstruct them. Other substances transmit rays of a certain wave-length only; we have familiar examples in the red and blue glasses in railway signals.

The following are some of the principal terms which are applied to colours. Differences in *hue* or *tone* are those which exist between the various colours of the spectrum, as red, yellow, blue, &c. *Luminosity* or *brightness* indicates the total amount of light reflected by a coloured surface. Yellow is the most luminous part of the spectrum. A *dark* or *dull* colour, on the contrary, is one from which the total amount of light is small. All colours contain a certain amount of white light; even a spectrum, if thrown upon a white surface, receives some admixture of white light from it. Several terms are used to indicate the extent of this dilution. Thus the terms *saturated*, *deep*, *pure*, indicate that there is but little admixture of white, while the terms *pale*, *diluted*, *light* indicate on the contrary a low degree of saturation, or much dilution with white.

Additional proof that white light is composite is afforded by the fact that the colours of the spectrum can be re-combined, so as to form white, by means of a prism placed in the reverse position to that of the dispersion prism; and that if the colours be painted on a disc (Maxwell's disc) in the same proportions

as they exist in the spectrum, and the disc be rotated rapidly, a grey is produced, which approaches white in proportion to the purity of the pigments used and the accuracy with which the relative quantity of each colour has been measured.

In order to produce white, however, it is not necessary to employ all the colours of the spectrum; a mixture of red, green, and violet will suffice for this purpose; and because these colours cannot be produced by a mixture of others, they are called *fundamental* or *primary*. Any other colour of the spectrum (or a colour indistinguishable from it by the eye) can be produced by a combination of the primary colours on either side of it. In speaking thus of the mixture of colours it must be understood that coloured *light* is meant; the effect of mixing *pigments* is different, because the pigments are impure. Thus a mixture of blue and yellow light produces white, but if blue and yellow pigments be mixed, green is produced; this is because each of the pigments reflects some green light in addition to its own colour, so that by their union a green, more or less mixed with white, is produced.

Since white can be made by mixing the three primary colours, it follows that to each one of these there corresponds a *complementary colour* (*i.e.* a colour whose addition is required to make white), which is formed by a combination of the other two.

Thus the complement of *red* is green + violet = *bluish-green*.
" " *green* is red + violet = *purple*.
" " *violet* is red + green = *yellowish-green*.

In the same way, to each colour in the spectrum there is another which, added to it, produces white, and which is therefore said to be complementary to it. The relative positions of a colour and its complement are the same throughout the spectrum. Thus, if a colour be taken which lies to the right of red, *e.g.* orange, its complement will lie to the right of bluish-green, viz. blue, and so throughout the spectrum.

But here we must guard against an error. The centre of each band of colour in the spectrum has a definite wave-length and rapidity of vibration peculiar to itself; and on either side the waves gradually approximate in character to that of the adjacent colour. By the mixture of two of the so-called fundamental colours a visual sensation is produced which is indistinguishable from

that produced by the spectral colour that lies between them; this resemblance is probably only due to the imperfection of our colour-sense. Viewed in this light, the separation of the colours of the spectrum into fundamental and non-fundamental has a great value in relation to our perception of colours, but none in relation to their physical properties; in other words, its value is physiological rather than physical.

Purple seems to occupy an anomalous position in the scale of colours, for it is formed by the union of red and violet; yet these do not lie on either side of it, but at opposite ends of the spectrum. We have seen that beyond either end of the visible spectrum there are waves the rates of whose vibrations form a continuous series with those of the visible spectrum; so that from the large, slowly vibrating, ultra-red waves the rate of vibration gradually increases through all the spectral colours to the invisible ultra-violet rays; how far they extend in either direction we have no means of knowing, but there is no ground for supposing that they stop short at the point where we cease to be able to follow them. If we assume that beyond the violet these waves extend *ad infinitum*, their rate of vibration increasing at the same rate as in the visible spectrum, it is evident that at some distance beyond the violet they would form a series of waves which would stand in the same relation to the colours of the visible spectrum as a series of musical notes to their octaves. On this hypothesis, purple would take its proper place between the violet of the visible spectrum and the octave of the visible red, and the light of the sun would consist of an infinite series of waves, of which only a single octave would be capable of exciting any visual sensation.

The relation of the colour-sensations to each other and to white may be conveniently represented by a circle formed by all the colours of the spectrum, the red and violet being united by various shades of purple, and white being placed in the middle. Each colour and its complement would then lie at opposite extremities of the same diameter, while white, which is formed by their union, would lie between them. Such a diagram, however, would give no indication of the proportion of each colour necessary; this can be done by altering the circle to a triangle, and placing the fundamental colours at the angles; a colour

formed by the combination of any two will then be found on the line between them (fig. 83). We shall presently see that the purest primary colours do not give rise to the purest possible sensation of those colours, so that the sensations which we call red, green, and violet are indicated by a position a little removed from the angles. The position of the various colours, and of white, is so chosen that the latter always lies on the line connecting the complementary colours, and proportionately nearer to that one of which it contains most; and in the same way, any compound colour lies on the line between its com-

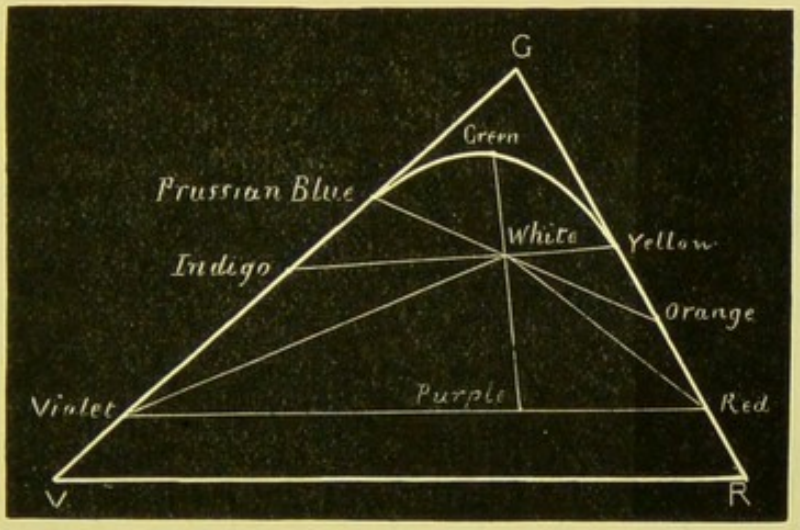


FIG. 83.—Relation of Complementary Colours (From Hermann; modified.)

ponents, and proportionately nearer to the one of which it contains most.

There is reason to believe that our sense of colour is very defective. In the first place, we know that there are waves on each side of the visible spectrum, which, although they possess no other difference, as far as we can ascertain, from those of the visible spectrum, yet excite no visual sensation. In the second place, the same visual impression is caused by colours that have no other claim to be considered as identical. Thus, a mixture of red and bluish-green, and one of yellowish-green and violet, alike produce the sensation of white; yet a surface illuminated by the first would in a photograph come out black, while the second under the same conditions would appear very bright; by means of a prism, too, the mixtures could be resolved into their component colours. Helmholtz has compared our

colour and musical senses, and shown how much more highly developed the latter is; for a good musical ear can not only assign to every note heard singly its true value, but can resolve a chord into the notes of which it is compounded, and even in the combined effect of an orchestra can recognise each component sound.

We shall presently see that the visual sensations produced by the fundamental spectral colours, although the purest ever experienced, are under the ordinary conditions of vision less pure than certain *subjective* sensations of these same colours.

We must first glance at the physiological relation that exists between complementary colour-sensations. If any bright colour be looked at steadily for about half a minute, and the eye be then directed to some white or grey surface, an *after-image* is seen, whose colour is complementary to that of the surface originally looked at. If the complement to one of the spectral colours is looked at in this manner, the hue in the after-image is brighter than the corresponding hue in the spectrum, and gives rise to a purer sensation of that colour than can be obtained in any other way.

To construct a theory of the mode in which colours are perceived, which should explain the relation of the fundamental to the other colours, the physiological relation of the complementary colours, and the mistakes made by those who are colour-blind, was a problem which occupied physicists and physiologists during the first half of this century. In 1800, however, the mighty intellect of Thomas Young had already formulated such a theory; but as it was in advance of the accepted physiology of his day, it lay dormant and forgotten, until revived and slightly modified by Helmholtz, when it was found not only to explain nearly all the phenomena associated with our perception of colours, but to be in strict accordance with many facts which have been discovered and theories which have been accepted since it was first constructed.

Young's theory was, that in the eye there existed three sets of fibres, each of which was excited by one of the fundamental colours and by the non-fundamental colours near it in the spectrum, so that each fundamental colour excited only one set of fibres, but a non-fundamental colour excited the fibres corre-

sponding to the fundamental colours on each side of it. Thus red and green would each excite one set of fibres only, while yellow, which lies between them in the spectrum, would excite both the red and green fibres; this explains why the same visual sensation is produced by a pure spectral yellow, and a yellow produced by mixing red and green. This theory, however, although capable of accounting for most of the facts connected with colour-vision, leaves a few unexplained—for instance, the fact of the subjective sensation of the after-image of bluish-green (the complement of red) being more intense than that caused by the primary sensation of the purest red in nature, namely, that of the spectrum; it fails to explain, also, why those who are blind to red confuse certain shades of red and green, for according to it pure red would excite no visual sen-

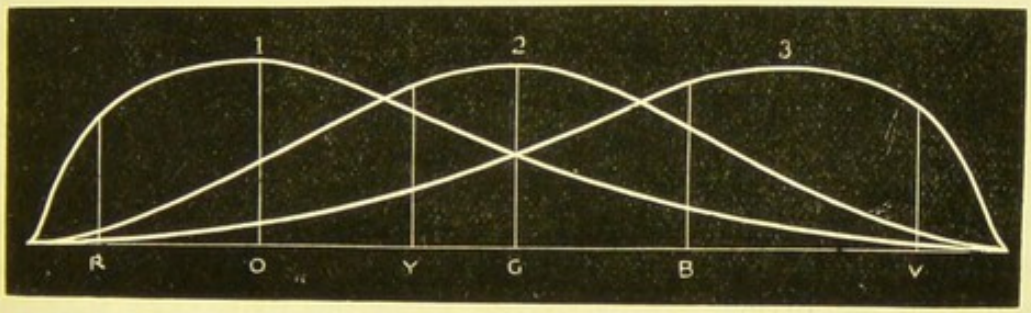


FIG. 84.—Holmgren's Diagram of Normal Colour-vision.

sation at all. To meet these difficulties, Helmholtz modified the theory somewhat.

Young-Helmholtz theory.—This modified theory is as follows: That there exist, as assumed by Young, three sets of nerve-elements corresponding to the three fundamental colours, but that each of these colours, in addition to exciting its own special elements, excites also, but in a much less degree, the others. The effect of the various colours of the spectrum in different sets of elements can be conveniently shown by the accompanying diagram (fig. 84). The curves 1, 2, and 3 represent respectively the nerve-elements corresponding to red, green, and violet; the height of the curve at any point is in proportion to the degree in which it is stimulated by the colour indicated below by a letter. The sensation of white is produced by the maximum stimulation of all three.

According to this view, red not only stimulates strongly the

red elements, but also to a slight extent those for green and violet. If, then, we could eliminate the action of the two latter, we should get a purer sensation of red; this can be done by gazing at a colour formed by the union of green and violet, viz. bluish-green; the elements corresponding to green and violet then become fatigued, and the complementary red of the after-image consequently appears more vivid than the purest red with the eye in its natural condition. The Young-Helmholtz theory is now very generally accepted. There are, however, several rival theories, most of which are merely modifications of it, and need not detain us; but what may be termed the photo-chemical theory of Hering must be briefly noticed.

Hering's theory.—It was discovered a few years ago that there existed in the retina a substance, which received the name of *visual purple*, upon which light under certain conditions acted chemically, producing a kind of photograph of external objects. Hering assumed that there are three substances, each of which is acted on chemically by two colours but in opposite ways, the one colour causing disintegration of the substance, the other building up; and he accordingly designated each as an *assimilation* or a *dissimilation* colour; these substances he considers as corresponding to the following pairs: (1) Red and green, of which red is the dissimilation and green the assimilation colour. (2) Blue and yellow—of these he is uncertain which to consider as dissimilation and which assimilation. (3) White and black, of which white is the dissimilation colour.

According to this view, white and black are considered as specific colour-sensations, and not as expressing the combined effect of all colours or the absence of light.

The foundation for Hering's theory is the assumption that the visual purple plays an essential part in vision; but this is by no means proved. That prolonged exposure to light of a delicate membrane like the retina should produce some changes is not surprising; but if such changes were essential to vision they would surely be most marked where vision was most acute—viz. at the yellow spot—but here the visual purple is absent. This theory, however, does explain a fact that the Young-Helmholtz theory does not account for—viz. that a complementary after-image is seen when the eyes are closed.

Dr. Edridge-Green [1] has recently propounded a theory of colour-vision which assumes that every individual has a number of primary colour-sensations corresponding to the number of hues which he sees in the spectrum. Considering the visible spectrum as a physical series, he calls the different bands of colour 'approximate psycho-physical units,' the word 'approximate' indicating that they are not absolutely homogeneous; for example, the blue and yellow ends of the green band differ from each other, and therefore spectral green is an approximate and not an 'absolute' unit. He would classify the colour-perception of individuals according to the number of colours which they see in the spectrum. Those who see all seven colours he designates as '7-units'; those who see no distinction between indigo and blue—a very large class—as '6-units.' The next grade—the '5-units'—see no distinct orange, red appearing to pass directly into yellow, so that to them the spectrum consists of three colour-bands, of which the brightest parts correspond respectively to the red, green, and violet of the normal-sighted. In the '2-unit' the colours at the two ends of the spectrum may meet, or they may be separated by a neutral band of variable width. If this neutral band occupies the whole spectrum, the case may be classed as a '1-unit'—*i.e.* totally colour-blind.

Assuming that the facts are correct, we have here an excellent method for indicating the different grades of colour-vision; but it does not appear to us in any way to explain colour-vision and its defects, while the perception of the various kinds of physical series given by Dr. Edridge-Green seems to present little or no analogy with that of the spectrum.

The retinal elements which are essential to colour-vision are probably the cones, for they are most abundant at the yellow spot where colour-vision is most acute, and more sparsely scattered at the periphery where colour-vision is very defective; and in animals whose habits are nocturnal the cones are absent (Schultze).

The periphery of the visual field is blind to all colours, the field for green being the smallest. It has, however, been said (Landolt) that, if colours of great intensity be employed, they

[1] *Colour-Blindness*: Kegan Paul, Trench, Trübner & Co., 1891.

can be recognised quite up to the periphery of the field. Since the colour of objects depends on the light reflected from them, it will necessarily vary with the incident light: if the amount of light reflected is sufficiently bright to stimulate all the three sets of elements to their maximum extent, the sensation of white is produced whatever may be the colour of the reflecting surface by a feebler illumination. A colour which has the greatest intrinsic brightness—*i.e.* reflects the most light—most easily passes into white; in this respect yellow takes the lead. For the same reason colours of a low degree of saturation—*i.e.* containing much white light—differ less from each other in appearance than more saturated colours; this fact has an important practical bearing in testing the colour-vision.

Congenital defects of colour-vision.—It has long been known that persons are occasionally met with who, although possessing normal sight in all other respects, fail to see any difference between colours which to other people are totally distinct; they are therefore said to be *colour-blind*. The earliest published case of colour-blindness is that of a shoemaker in Cumberland named Harris ('Phil. Trans. of Royal Soc. 1777'). In 1794 Dalton discovered his own defect, and mentioned other cases. But it is only within the last twenty years that attempts have been made to ascertain the frequency of colour-blindness; and the result of the examination of large numbers of persons, in this country, on the Continent, and in America, has been to establish the fact that, although it is a rare defect among females, the proportion of colour-blind persons among males whose sight is otherwise normal is not less than 4 per cent.

That the percentage should be so high seems at first sight almost incredible, but the defect is one that can not only easily be concealed by the subject of it, but one of which he may be himself entirely unconscious. In early life we learn to associate the names of certain colours with the names of common objects; thus we learn very early that grass is green, the clear sky blue, and that a soldier wears a red coat; a child who has normal colour-sense soon learns to recognise similar qualities in other objects and to call them by the same name, whilst one whose colour-vision is defective learns by heart the colours of common objects, without recognising the true distinctions. As he grows

older he is puzzled to find other objects designated by the same epithet; if he attempts to name the colour of unfamiliar objects he makes mistakes, for which he is laughed at, and he probably thinks no more about the matter, but does not again commit himself to giving a name to a colour. Except in certain employments, it is very seldom that one is called upon to name a colour or to match two coloured objects; and it must, moreover, be borne in mind that the colour-blind do not confuse all colours, but only a few, and not all shades of those; so that a man may easily reach adult life without suspecting his defect himself, and still more easily without exciting any suspicion of it among his friends. The case of a woman is somewhat different. Except in the lowest grades of society, it would hardly be possible for a woman who was colour-blind long to conceal her defect; but among women the defect is, as we have said, extremely rare.

Throughout this chapter it must be understood that we are speaking of a congenital, not of an acquired, defect; in many morbid conditions the loss or impairment of colour-sense is an important symptom, and in some toxic forms of amaurosis—notably that due to tobacco—the loss of colour-vision over a limited area of the visual field is a characteristic symptom. These acquired defects will, however, be more appropriately considered under the diseases in the course of which they occur.

Defective colour-vision may present several varieties and degrees, and these have been variously classified. The mistakes made by the colour-blind can, however, be conveniently explained by means of the Young-Helmholtz theory, and this therefore is usually employed as the basis of classification. As the essence of this theory is the existence of separate nerve-elements for each of the three fundamental colours, so defective colour-vision is explained by the absence, or impaired function, of one or more of these sets of elements. Thus we may have—

A. **Total colour-blindness** (achromatopsia), in which there would be only one set of fibres capable of excitation, and therefore all differences of colour would only make themselves known according to the degree of excitation they caused, and would be perceived only as various degrees of brightness. Total colour-blindness is, however, extremely rare, and need not be further considered here.

B. **Complete blindness for one of the fundamental colours** (partial achromatopsia). Thus we may have—

i. Complete red-blindness;
ii. ,, green-blindness;
iii. ,, violet-blindness (or blue, according to Maxwell).

C. **Incomplete blindness for one of the fundamental colours.**

D. **Incomplete blindness for all three.**

The two latter may be conveniently classed together as feeble chromatic sense.

Among pronounced cases of colour-blindness—Group B—red-blindness is the most common, while violet-blindness is very rare.

The red- and the green-blind possess, as we shall presently see, many points of resemblance, and are equally important in cases where the competence of the subject to distinguish signals

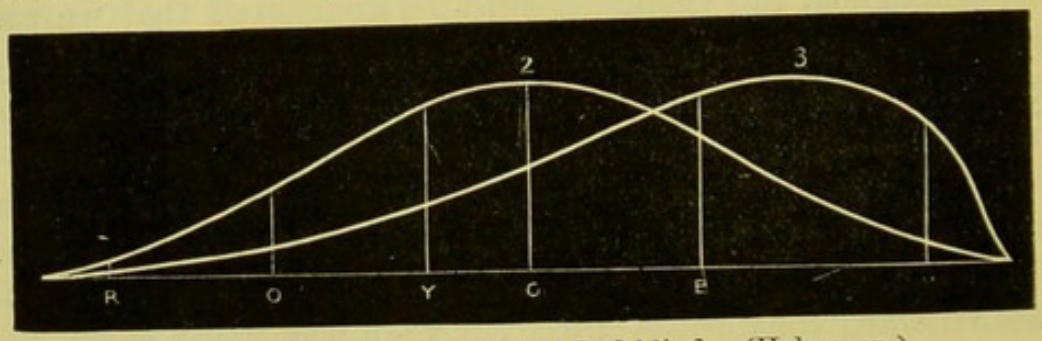


FIG. 85.—Colour-perception of Red-blind. (Holmgren.)

is in question. For these reasons, those coming under B i. and B ii. are sometimes classed together as 'red-green-blind,' as they would necessarily be if Hering's theory were taken as the basis of classification.

We have seen that, according to the Young-Helmholtz theory, each fundamental colour, in addition to exciting the special fibres corresponding to it, excites also, but in a less degree, the other fibres; it is evident, therefore, that the absence of one set of fibres must alter the perception not only of the fundamental colour which most powerfully excites it, but also of those which excite it in a less degree. This will be made clearer by a reference to the annexed diagram (fig. 85), which is a reproduction of fig. 84 with the curve 1 omitted, and therefore represents the colour-vision of the red-blind. The sensation of white is now produced by the excitation of *two* instead of *three* sets of

fibres. *Red* will excite the fibres for green, and very slightly indeed those for violet; therefore, the sensation of green will be produced. Since the amount of excitation of each set of fibres is comparatively slight, the colour will appear to be lacking in brightness; but as the stimulation is confined almost entirely to the one set of fibres, there will be little appearance of admixture with white: therefore the red will appear as a saturated green of low intensity.

Red, orange, yellow, and green will obviously produce very similar sensations, but the green will be the most intense—*i.e.* the brightest, and at the same time the least saturated—that is, will contain the greatest amount of white. A red-blind person, therefore, would distinguish red and green only by their difference in brightness; if the two appeared of the same intensity to the normal eye, the green would appear the brightest to the red-

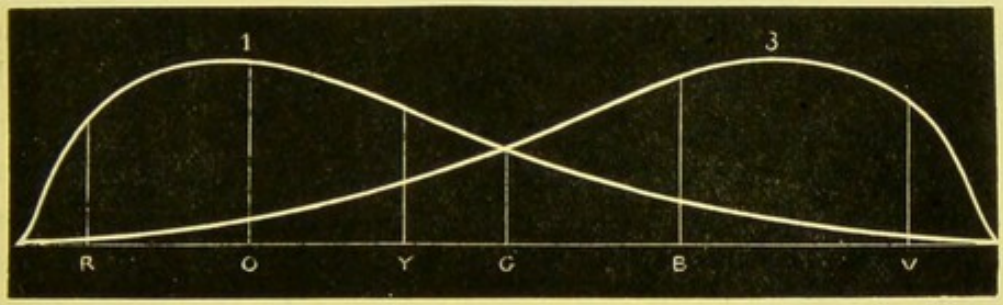


FIG. 86.—Colour-perception of Green-blind. (Holmgren.)

blind; and if given several shades of red and green, and told to find two—one of each colour—which appeared to him alike, he would match a dark saturated red with a bright green. It is evident, however, that yellow and blue would give rise to totally different sensations, and would therefore not be confounded by him.

In the same way, for the green-blind curve 2 is omitted (fig. 86).

Red will be a saturated colour of low intensity; yellow will be slightly more intense, and whiter.

Green is composed of nearly equal parts of the two fundamental sensations which in the green-blind produce white by their combination, but being of low intensity is equivalent to grey. The impression produced by a yellowish-green, however (between yellow and green), would not be easily distinguished from a yellowish-red (scarlet) between red and orange, except

that the latter would appear brighter. Hence the green-blind will not unfrequently match a scarlet with a yellowish-green which to the normal sight is much brighter.

Violet-blindness is extremely rare, and not of so much practical interest as the preceding varieties, as it produces no confusion between red and green, which are the colours used in signalling.

According to Edridge-Green's classification, we have a gradual transition from the normal '7-unit' to the totally colour-blind '1-unit,' and in any grade there may be shortening of one or both ends of the spectrum. For practical purposes, those below the 4-units must be considered to be colour-blind.

Methods of testing colour-vision.—The practical importance of being able with certainty to detect defective colour-vision lies in the fact that the lives of many may be sacrificed by one man mistaking a red for a green signal. Hence it would seem at first sight that the best test would be to show the examinee red and green signals in succession, and ask him to name the colour. Such a test would, however, be inefficient for several reasons. We have seen that the red- and green-blind do not confound all reds and greens, but only certain shades of these colours; given a red and green, which to the normal eye appear of equal brightness, the red will appear the brighter to the green-blind, and the green to the red-blind. Seeing the two lights in quick succession, a man who is red- or green-blind may recognise the difference between them, and name them correctly; possibly he is unaware of his defect, and believes that he recognises the true difference between them. But this is not sufficient; he may in clear weather, and at a known distance, recognise a signal correctly; but if that which is to him the brighter light is obscured by steam or mist, how is he then, with no standard of comparison, to recognise it? At sea, too, a fresh difficulty is interposed by the fact that the distance of the light is unknown. The use of coloured lanterns, or a lamp with coloured glasses and diaphragms, so that signal lamps at different distances can be represented, is interesting as a confirmation of other tests, but is utterly unreliable as a first test.

Many lanterns have been devised which show coloured lights under the same optical conditions as those under which their

recognition is necessary by engine-drivers and others. Some of these are provided with iris diaphragms, which enable the light to be increased in size at a rate corresponding to any given speed of a train. Mr. Nettleship, in conjunction with Mr. Brailey, made some experiments on colour-blind people, from which the following conclusions were arrived at: [1]

1. When red and green are shown together, they are often correctly distinguished if well within the maximum distance.

2. If white and red, or white and green, are shown together, they are always seen to be different, but are often wrongly named.

3. By using various shades of smoked glass it is possible to make the white light indistinguishable from either red or green to the colour-blind.

4. When only one light is shown, whether white, red, or green, it is often, but by no means always, wrongly named.

A test should be sufficiently rapid to enable a large number of persons to be examined in a short space of time, and should not require the correct naming of colours. Although few with normal colour-sense could have any difficulty in naming such shades of red and green as are employed in signalling, it is otherwise with the more diluted colours which are used in most tests; hence ignorance of colour-names may easily cause the rejection of a candidate whose colour-perception is normal, if the naming of the colours be insisted on. Another objection to the naming of colours is that, if the number of test-objects is small, the candidate may have been taught to name them correctly. It is, of course, essential that it should be a real test—*i.e.* that it should allow no one with defective colour-vision to pass, or condemn any with normal colour-sense.

Holmgren's wools constitute a test which fulfils these requirements better than any other. This method consists in making the observer pick out from a heap of wools those which seem to him to be the same colour as one given to him. Skeins of wool have been chosen as the test-objects, for the following reasons amongst others: the colours are purer, and the surface reflects less white light than pieces of paper, glass, or other stiff material. They can be obtained in any variety of colour, and are uniformly coloured throughout.

[1] Appendix C to Report on Colour-Blindness, *loc. cit.* p. 206.

The tests are three in number: the first will detect all those who have any defect of colour-vision, the others will determine the nature of the defect.

The wools must be placed on a flat surface, on a white cloth, in good daylight.

Test I.—In the first test a skein is taken as the colour, which is a pure green rather freely mixed with white; it is represented very accurately in the colour-plate on the opposite page.[1]

The heap of wools should consist of: (1) A variety of shades of green of the same character as the test-colour; other greens also may be added, such as blue-green, but they make the test longer, and do not add to its efficiency. (2) Various shades of the confusion-colours (1–5, in the opposite plate), consisting of greys, drabs, yellows, rose, and salmon colours, all freely diluted with white.

The test-colour is shown to the examinee, and he is told to look at the heap and to pick out from it those skeins which appear to him to be the same colour as it, it being explained that they may be of lighter or darker shades.

With people of low intelligence, and with children, it is a good plan for the examiner to go through the test himself to show how simple a matter it is; if the number of wools be sufficient, and they are properly mixed afterwards, this gives no unfair assistance to those whose colour-vision is defective.

The directions may be given to a large number—as many as can conveniently see—at the same time, and then each one is told to step forward in turn and go through the test. Those with normal colour-sense, as a rule, pick out the correct wools quickly and without hesitation; those who have any defect choose their wools in a slow, hesitating manner, and with them select one or more of the confusion-colours, and miss some of the greens. Any who choose a confusion-colour, or show a genuine doubt as to whether they should choose one—even though they reject it—should be subjected to the second test. Those who

[1] Great pains have been taken by Messrs. Lebon & Co. to reproduce the colours of the wools in the plate, but it is difficult or impossible to do so accurately. The plate is only intended to represent the wools, and must on no account be itself used as a test, as some of the compound colours are composed differently to the dyes used for the wools.

Plate XIV.

To face page 298.

TESTS for COLOUR BLINDNESS.

(After Holmgren)



Danielsson & Co, lith.

pick out all the correct wools and no confusion-colours may be considered to possess normal colour-sense. After a little experience one learns to recognise those who suspect their own deficiency, by their general behaviour; they generally hang back, and watch the performance of others with great care; when their turn comes they are most laboriously careful, taking up each skein and looking at it minutely. The inexperienced examiner may, however, if he trusts to general behaviour, occasionally mistake nervousness or stupidity for defective colour-sense; the difficulties arising from the former can always be overcome by tact and patience.

The object of Test I. is to separate those whose colour-vision is normal from those in whom it is defective: the nature of the defect is determined by the following test.

Test II.—A rather pale but bright shade of purple (rose) is taken as the test (II. a represents it fairly well, but is a little too dull). The heap of wools consists of (1) various shades of purple, (2) various shades of the *confusion-colours* (6–9)—blues, violets, greys, and greens.

Purple, being composed of red and violet or blue, is to the red-blind identical with the two latter colours. For the green-blind a combination of red and violet produces white or grey, and green (*vide* G, fig. 86) produces a similar effect, but less intense.

Therefore—

The *red-blind* chooses *blue* and *violet* (6 and 7);

The *green-blind* chooses *grey* and *bright green* (8 and 9).

He who, having failed in Test I., chooses only purples, has a weak chromatic sense—*i.e.* he may have any of the defects enumerated under C and D on p. 294. There is no practical advantage in endeavouring to distinguish between these. The examination may close here; but the following may be used to confirm the result in those who have failed in the preceding tests.

Test III.—A bright red, such as is employed in signal flags (II. b), is used as the test-skein. The confusion-colours are dark and light shades of green and brown (10–13), which should be rather darker than 10, or olive colour.

The red-blind chooses a green and a dark brown (10 and 11), the latter being a combination of greenish-yellow with black.

The green-blind chooses a green, brighter to the normal eye than the red, or lighter brown (12 and 13).

A convenient arrangement of Holmgren's wools has been adopted by Dr. Thomson of Philadelphia, and is shown in the annexed woodcut (fig. 87). The skeins, instead of being thrown promiscuously on the table, are hung by one extremity from a bar, and to each skein is attached a number, which is, however, concealed from view while the instrument is in use. The skeins, of which there are forty, are numbered in the following manner: The test-colours are Nos. 1, 21, and 31. Nos. 1 to 20 consist alternately of colours matching the test-colour and the confusion-colours. In the same way with Nos. 21 to 30 in the second

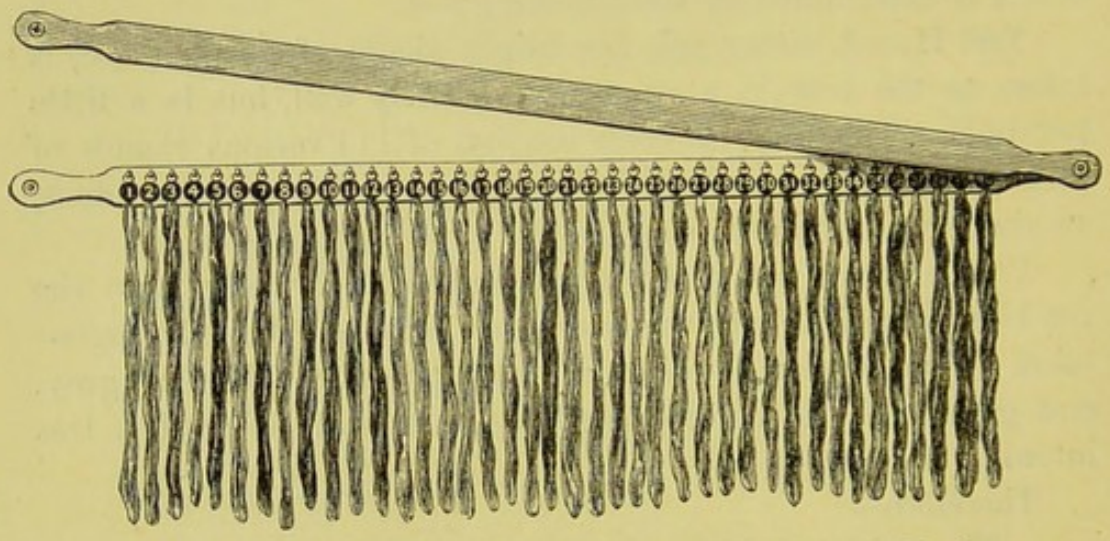


FIG. 87.—Dr. Thomson's Arrangement of Holmgren's Wools.

test, and with Nos. 31 to 40 in the third test. The wools should be arranged in an irregular order on the bar (not as they are shown in the figure), and the numbers of the skeins which the examinee chooses in each test are noted; if his colour-vision is normal, these will of course consist only of odd numbers.

The frequency of colour-blindness.—It has been ascertained by the examination of large numbers of people, chiefly by Continental and American observers, that the number of colour-blind persons is on an average a little over 4 per cent. of the male population. In consequence of this discovery, the Governments of various countries have been urged to make compulsory the testing of the colour-vision of railway *employés* and sea-

men; and in this respect Professor Holmgren in Sweden, and Dr. Joy Jeffries in America, have been especially active.

It was felt that it was extremely important to ascertain whether the frequency of colour-blindness was as great in this country; and the Ophthalmological Society of Great Britain accordingly, in 1880, appointed a committee, of which the writer was a member, to investigate the subject. The following are some of the results [1]

The total number examined was 18,088; of these, 16,431 were males and 1,657 were females.

Of the males, 1,785 were taken from classes which it was suspected might contain an exceptionally high percentage of colour-blind—these were imbeciles, deaf-mutes, members of the Society of Friends, and Jews: all, except the first, gave a percentage above the average.

Deducting these, there remain 14,646 males, and of these 4·16 per cent. had defective colour-vision, in 3·5 per cent. the defect being of the pronounced character classified under B on p. 294. Comparing different classes of society together, colour-blindness would seem to diminish in proportion as education improves. Thus, among the schools of the poorer classes in Dublin [2] the average of pronounced cases was 4·2 per cent. Among the London metropolitan police and schools of the same rank, it was 3·7 per cent. In middle-class schools it was 3·5 per cent. Among medical students and the sons of medical men it was 2·5 per cent. Among the boys at Eton it was only 2·46 per cent.

Although, however, the frequency of the defect diminishes with the education of the class, the education of the individual has no tendency to remove the defect; this is shown by the fact that there was no appreciable difference between the children and adults in the same class, and is consistent with the history of individuals who have known themselves to be colour-blind. Thus, Dalton discovered his defect in early life, and always took

[1] The Report of the Committee is published in the *Transactions of the Ophthalmological Society*, vol. i. p. 191.

[2] These are not included in the grand total, which is for England only. The results were obtained by Mr. Swanzy from an examination of 2,859 male children.

great interest in comparing his ideas of colours with those of other people; yet he remained colour-blind to the same extent throughout his life; and the same has been recorded of others. Indeed, there is no case on record in which a person proved to have had congenital colour-blindness has succeeded in removing the defect.

There can be little doubt that practice in distinguishing between colours, continued through several generations, would have a tendency to produce higher development of the percipient elements, while want of practice continued in the same way would lead to their degeneration. In this way may probably be explained the great rarity of colour-blindness among women (only 0·4 per cent. of the number examined, and those for the most part slight cases), and its comparative frequency among the Society of Friends (5·9 per cent. of males and 5·5 of females).

The defect, having once appeared, would have a tendency to be handed down to posterity, especially if intermarriage took place within a class in which colour-blindness was especially frequent. In connection with this, it is interesting to note that the daughters of a colour-blind parent, although not exhibiting the defect themselves, may yet transmit it to their children. Thus, in an instance which came under the writer's own observation: a colour-blind parent had seven sons, all of whom were colour-blind except the youngest, and three daughters, none of whom were colour-blind; but the son of the only daughter who married was colour-blind.

CHAPTER XI.

ON THE CRYSTALLINE LENS.

ANATOMY—VARIETIES OF CATARACT—ETIOLOGY—SYMPTOMS—TREATMENT—NEEDLE OPERATION—LINEAR EXTRACTION—SUCTION—FLAP OPERATION—GRAEFE'S LINEAR AND ALLIED OPERATIONS—AFTER-TREATMENT—COMPLICATIONS—DISLOCATION OF THE LENS.

The crystalline lens is a transparent, bi-convex, solid body, enclosed in a transparent elastic membrane—the lens capsule. In front of the lens is the iris. When the pupil is contracted the iris rests on the anterior surface of the lens, and is pushed somewhat forwards by it; when the pupil is fully dilated, no part of the lens is in contact with the iris; while in intermediate conditions a corresponding extent of the surface of the iris is in contact with the lens. Behind, the lens rests entirely against the vitreous humour.

When the accommodation is relaxed, the convexity of the lens is greatest posteriorly (fig. 88 A); during the act of accommodation, the convexity of the anterior surface is greatly increased, and that of the posterior very slightly, if at all, so that the curvature of the two surfaces is then very nearly equal. See Accommodation.

The measurements of the lens in adult life are from 8 to 9 mm. across, and 4 to 5 mm. from before backwards.

By a series of admirably conducted experiments made upon lenses in each decade of adult life, Priestley Smith[1] has found that the average weight of the lens continually increases, the increase being at the rate of about 1·5 milligrammes each year; also that the volume of the lens increases continually, at the rate of about 1·5 cubic mm. each year.

Histology.—The capsule is thickest in front, and diminishes

[1] *Trans. Ophth. Soc.* vol. iii.

towards the posterior pole. The part which covers the front of the lens (anterior capsule) is lined with a single layer of hexagonal, transparent, granular-looking, epithelial cells, each having an oval or a spherical nucleus. This layer of cells is of great physiological importance; from it the lens fibres are probably derived. It governs the nutrition of the lens by promoting proper osmosis between the lens tissue and the lymph in the anterior chamber (Leber). In this nutritive function it is probably greatly assisted by the ciliary processes, which are in close contact with the suspensory ligament just before it reaches the capsule.

The part which is behind the lens (posterior capsule) has no epithelial lining of this kind; it is in close contact with the lens-substance in front and with the vitreous humour posteriorly.

The substance of the lens is made up of lens fibres and interstitial substance. The fibres are band-like structures, each containing an oval nucleus; they extend between the anterior and posterior surfaces of the lens, and are arranged in concentric lamellæ parallel to the surface. Each lamella consists of a single layer of lens fibres joined at their broad surfaces. Their extremities are slightly enlarged. At the two surfaces of the lens these extremities are united together by three ray-like structures, which in the early stage of cataract can often be seen by focal illumination, in the form of white lines diverging from the poles to the circumference at equal angles. In the natural state these sutures contain a semi-fluid, homogeneous, interstitial cement substance. A similar substance is contained between the lamellæ, and, in smaller quantity, between the fibres of each lamella (Klein). In this cement substance there exist certain channels, from which fine canals extend between the fibres of the lamellæ. These probably have an important bearing on the changes in the shape of the lens during accommodation, and in the nutrition of the organ (Otto Becker). The central portion of the lens is of firmer consistence than that of the periphery; hence the central portion of the lens is called *the nucleus* and the peripheral portion *the cortex*. This distinction is, however, entirely arbitrary, there being no distinct line of demarcation between the two portions. In young sub-

jects the lens substance is soft and easily broken down; with age it becomes gradually firmer, and its form less convex.

The suspensory ligament of the crystalline lens (zonule of Zinn) is a fibrillated elastic membrane, extending from the region of the ora serrata of the retina to the equator of the crystalline lens. It was formerly considered to be formed by the anterior division of a hyaloid membrane which enclosed the vitreous humour; the researches of Iwanoff,[1] however, have shown that this membrane is identical with the membrana limitans of the retina, and that the suspensory ligament is formed from three chief sources: (1) from the continuation of the membrana limitans interna of the retina; (2) from fine fibrils derived from just below the surface of the vitreous in the region of the ora serrata; (3) from fine filaments arising from the rod-like cells of the pars ciliaris retinæ, from between the ciliary processes (see fig. 53). The membrane thus formed follows the sinuosities of the ciliary processes, and is continued forwards to the anterior part of the equator of the capsule of the lens, to which it is firmly attached in a tortuous line. Before it reaches the equator of the lens the suspensory ligament is separated from the vitreous by a space—*the canal of Petit*—which is probably occupied by lymph during life. The relation of the suspensory ligament to the surrounding structures is of great practical importance, more especially with regard to accommodation, to the extraction of cataract, and to dislocation of the lens. The function of the suspensory ligament is probably that of maintaining the lens *in situ*, and of controlling its accommodative changes. It offers no obstacle to the interchange of fluids between the aqueous and vitreous chambers.

Lenticonus, or conicity of the lens, occurs either at its anterior or posterior pole. It is recognised by a circular shadow seen occupying the pupillary area on retinoscopy, by distortion of the retinal vessels on direct ophthalmoscopic examination, and by the centre of the lens being more highly refractive than its peripheral part. All these signs are also present in conical cornea, but, by the use of the keratoscope or Javal's ophthalmometer, the latter as the cause of these signs can be excluded.

Coloboma lentis is a congenital deficiency which is occasion-

[1] Stricker's *Handbook of Histology.*

DESCRIPTION OF PLATE.

FIG. 1.—[1]Partial dislocation of lens (backwards and outwards).

„ 2.—Dislocation of lens (forwards).

„ 3.—Pyramidal Cataract.

„ 4.—Pyramidal Cataract.

„ 5.—Lamellar Cataract.

„ 6.—Lamellar Cataract.

„ 7.—Cortical Cataract.

„ 8.—Cortical Cataract.

„ 9.—Nuclear Cataract.

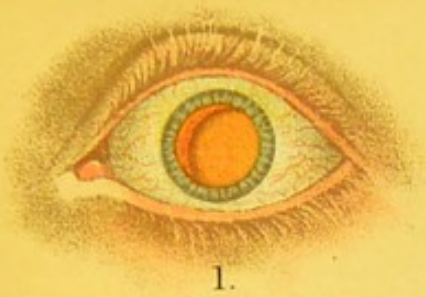
„ 10.—Nuclear Cataract.

„ 11.—Posterior Polar Cataract.

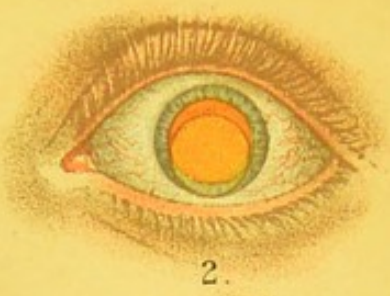
„ 12.—Posterior Polar Cataract.

[1] N.B.—The figures in which the pupil is red represent the eye as seen by using the ophthalmoscope mirror; others, as seen by the oblique focal illumination.

Plate XV.



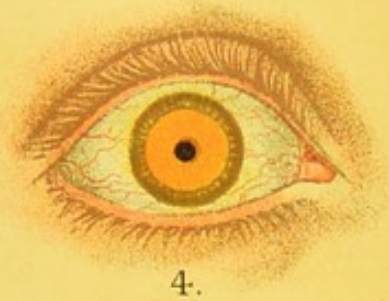
1.



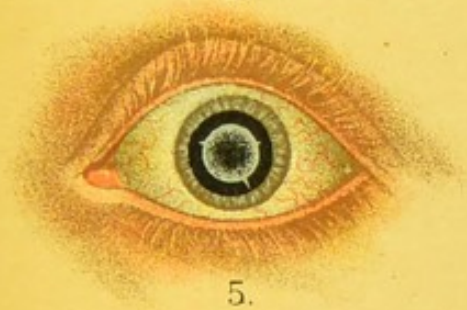
2.



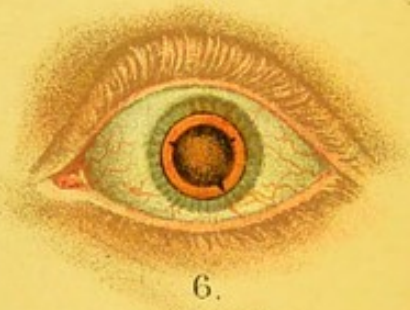
3.



4.



5.



6.



7.



8.



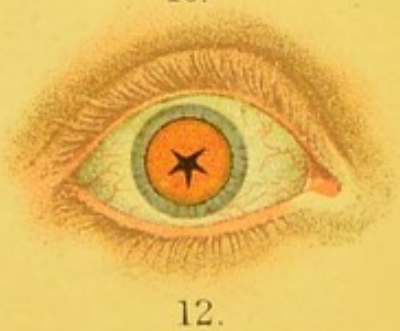
9.



10.



11.



12.

Danielsson & Co., Chromolith.

ally seen in the margin of the lens opposite the site of a coloboma of the iris and choroid. The deficiency may appear in the form of a small indentation, or even as a mere flattening of the natural convex margin. A rare case of a bulging of the lens substance instead of a depression opposite the position of a coloboma of the choroid and iris has recently been recorded by Doyne of Oxford.[1]

Cataract is an opaque condition of the crystalline lens, which is due to structural changes of its component fibres. The opacity varies so much in the portion of the lens which is first affected, in its rate of progress, in the time of life at which it occurs, in its colour and consistency, and in its causes, that it is difficult to construct a good classification. The following arrangement of the different forms of cataract may be found useful:

(1) *Nuclear*; (2) *Cortical*; (3) *Lamellar*; (4) *Pyramidal*; (5) *Posterior polar*; (6) *General* or *mixed*.

1. *Nuclear* or *central cataract*.—In this form the opacity commences in the central portion of the lens, and gradually shades off towards the periphery (see figs. 9 and 10, opposite p. 306; also fig. 88 E). Its rate of increase varies considerably, the whole lens in some cases becoming opaque in the course of a few months, whilst in others the cortex may remain clear for years. Its colour is usually that of amber; sometimes it is almost white, in other cases brown, and occasionally quite black. It mostly occurs after the age of fifty—very frequently from fifty to fifty-five. It may, however, come on at any age, or be present at birth.

2. *Cortical cataract* commences on both surfaces of the lens in the form of pyramidal streaks, having their bases at the equator of the lens, and their apices directed towards its antero-posterior axis (see figs. 7 and 8, opposite p. 306; also fig. 88 D); these are usually irregular in length and breadth. They are at first quite covered by the iris, and can then only be seen by dilating the pupil. After a time, however, they encroach upon the central portion of the lens, and can be seen within the normal pupillary area. These streaks finally become united into a mass of cortical opacity; the central portion also becomes

[1] *Trans. Ophth. Soc.* vol. xi. p. 220.

opaque, and the whole lens is thus rendered cataractous. This form of opacity is of frequent occurrence in old people, and is but rarely seen before the age of fifty. When progressive, as it usually is, cortical cataract shows great variation in its rate of increase.

3. *Lamellar cataract* (zonular).—In this form both the central and the peripheral portions are unaffected, but a shell-like layer of opacity exists between the centre and the surface of the lens (see figs. 5 and 6, opposite p. 306; also fig. 88 F). The exact position of this lamina is variable, but it is usually between the inner and outer fourths of the substance of the lens. Upon oblique focal illumination the cataract will be seen to be whiter at its periphery than at its centre, also upon ophthalmoscopic examination the peripheral portion of the opacity will appear denser; this is just the reverse to the condition seen upon examining a nuclear opacity. It is generally very thin and delicate in structure, and has a faint bluish-white semi-transparent appearance; its surface is smooth, or only slightly granular; and, if this condition continues, it appears to remain stationary; occasionally, however, there appear dots of denser opacity upon its surface, which increase at the expense of the peripheral portion of the lens, and may often be seen as delicate radial projections directed towards the surface. As a rule, lamellar cataract remains stationary; occasionally, however, it gradually extends, and involves the whole lens. This form of cataract generally comes on a few months after birth; but, as the opacity is not usually sufficiently dense to be conspicuous, the condition is often not discerned until the child learns to read.[1]

[1] Since the growth of the lens takes place by means of new material formed on its surface, the occurrence of a layer of cloudy lens substance at a certain depth would seem to indicate that, at some period during its growth, there had been an interference with the general health, which had led to the deposit during that period of imperfect lens material. This is supported by the fact that in children with lamellar cataract a history of convulsions in infancy can generally be obtained, while there is usually a peculiar appearance of the permanent teeth, consisting in a defect in the enamel which renders them of a bad colour; they generally present a constriction a little below the summit of the teeth, and the surface has a corrugated appearance. These changes are generally most marked in the molars. It will often be found that mercurial powders have been administered for the convulsions, and

4. *Pyramidal cataract* consists in a dense, chalky-white, circular patch of opacity at the anterior pole of the lens, on and immediately beneath its capsule (see figs. 3 and 4, opposite p. 306); it is usually about 1 or 2 mm. in diameter, and when viewed from the side it is seen to stand out in front of the lens in a pyramidal form (fig. 88 B). The opacity only extends for a short distance into the lens substance; that portion of the capsule which is in front of the cataract is often somewhat puckered, and may contain deposits of organised lymph upon its anterior surface.

This condition is sometimes congenital, the cause in these instances being probably intra-uterine iritis or the remains of the capsulo-pupillary membrane on the front of the lens; more often, however, it is the result of an attack of *ophthalmia neonatorum*, which has caused a central perforating ulcer of the cornea; on the escape of the aqueous humour, the lens has been pressed forwards against the cornea, the perforation becoming closed by lymph; the aqueous has then re-collected, and the lens, being thus pressed back to its normal position, has carried with it a little mass of lymph. A local multiplication of the subcapsular epithelial cells has been assigned as the cause of the opacity. In such cases, a central opacity of the cornea can usually be seen by focal illumination; occasionally, however, cases are met with in which there are a faint central nebula of the cornea and pyramidal cataract without any history of purulent conjunctivitis. Pyramidal cataract is always stationary.

5. *Posterior polar cataract* is the term applied to any opacity situated on the posterior pole of the lens or its capsule. The opacity is usually small, round, and white; it not unfrequently has minute streaks radiating from it (see figs. 11 and 12, opposite p. 306). Posterior polar cataract may be congenital or acquired. The congenital form is probably in some way connected with imperfect absorption of the fœtal hyaloid artery; and cases have been recorded in which a minute thread, corresponding in position and size to that structure, has been visible passing back from the opacity towards the optic disc. This is

it is thought by some that the condition of the teeth, and possibly also that of the lens, is due to this circumstance.

a spurious form of cataract, since there is no opacity of the lens or its capsule, but merely a small piece of the opaque capsulo-pupillary membrane adherent to the latter. The acquired form is generally progressive, and is nearly always secondary to pigmentary degeneration of the retina or chronic inflammatory changes in the choroid and ciliary body attended with numerous vitreous opacities. The change occurs in the posterior central radiating fibres of the lens (fig. 88 C).

6. *General* or *mixed cataracts* include all those in which the opacity occurs both in the cortex and nucleus, whether these are completely opaque or merely dotted throughout with spots or striæ of opacity. Such cataracts are met with in endless variety, and no useful purpose would be served by a more detailed classification of them.

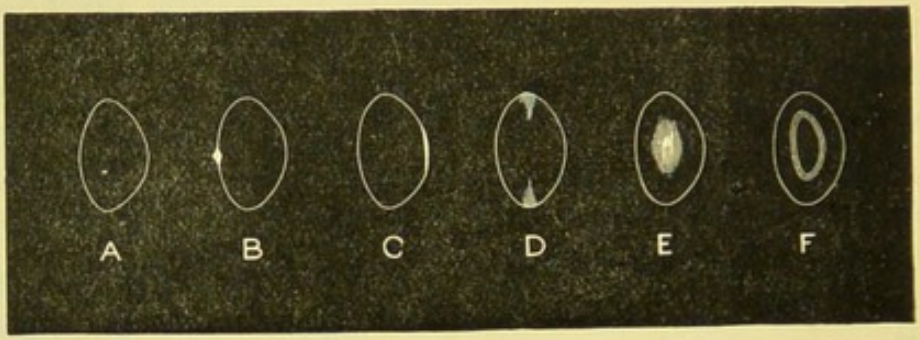


FIG. 88.—Cataractous Lenses, seen sideways.

Many of the *congenital cataracts* would come under this heading. These may occur in one or both eyes. Usually the whole lens is opaque; but exceptional forms occur, such as the anterior and posterior polar, and cataracts in which the opacity is distributed irregularly. Not unfrequently, in congenital cataracts the pupil acts very imperfectly to atropine, and the eye is often defective in other respects, so that, even after a successful operation, the vision is not good.

Cataracts are generally classed as being either *hard* (senile) or *soft*; and, although all intermediate degrees of consistency are met with, the distinction has a practical importance, as the two classes are amenable to different modes of treatment. The soft, if broken up, are readily dissolved by the aqueous, and can be absorbed with that fluid, while it is impossible to extract the lens from its capsule *en masse*. The hard cataracts, on the

contrary, when broken up, imbibe the aqueous humour, and undergo much swelling, but show little tendency to become absorbed; on the other hand, when they have reached a certain stage of maturity, they can be shelled out entire from the capsule. One may say that, as a rule (to which there are many exceptions), cataracts which occur before the age of thirty or thirty-five are soft, and those occurring after that age are hard.

A hard cataract which has reached its full development may undergo pathological softening; this usually begins in the cortical portion of the lens, which becomes more or less milky in appearance. Sometimes the fluidity of the cortical structure is such that the harder central portion (nucleus) floats about; this constitutes what is known as the *cataract of Morgagni.*

The causes of cataract are still very obscure. The opacity appears to be due to an atrophic granular degeneration of the lens fibres. This is probably the result of defective nutrition, although it is frequently developed without any perceptible local or general cause.

1. *Senility.*—In many cases the disease appears to be due to the decline of vitality in the tissues of the body, either from age, anxiety, or dissipated habits.

2. *Diabetes.*—A large proportion (about 6 per cent.) of diabetic patients suffer from cataract. This is usually of the soft variety, and matures slowly. It is well to bear in mind that other ocular affections are common in this disease, such as *paresis of accommodation*, *amblyopia*, *hemianopsia*, *retinitis*, and *optic nerve atrophy*. Nevertheless, diabetic cataracts may be operated upon successfully; in fact, many surgeons are of opinion that the eye recovers from the effect of the operation as readily as in health.

3. *Ergotism* has been observed to produce cataract; it is supposed to act by causing spasmodic contraction of the vessels of the ciliary body.

4. *Local diseases* of the iris, choroid, or ciliary body, as in the secondary cataract of glaucoma, and of sympathetic disease.

5. *Injury.*—This may consist in a blow upon the globe, by which the capsule is ruptured, or the lens is entirely or partially

dislocated; it may be wounded by a sharp instrument, or a foreign body may have entered or passed through it. Opacity may follow a perforation caused by an ulcer of the cornea, as, for example, the pyramidal cataract.

6. *Convulsions.*—The possibility of convulsions being a cause of lamellar cataract has already been referred to (p. 308).

7. *Inherited syphilis* is considered to be an occasional cause of congenital cataract (Hutchinson).

The symptoms and diagnosis of cataract.

1. Gradual failure of vision, and an inability to obtain suitable glasses, are usually the first symptoms complained of by elderly patients. The vision is generally worse in one eye than in the other. In the early stage of those forms of cataract where the opacity commences within the central portions of the lens, the patient can always see better when placed in any condition that favours the dilatation of the pupil; he will therefore prefer a dull day or the twilight, and his vision will be improved by wearing a shade, or by standing with his back to the light; his distant vision will be better after the use of atropine.

With the progress of the cataract towards maturity, all useful vision disappears. First, all distant test types and objects are lost to sight; then the reading power, even for the largest type, gradually goes; lastly, the patient is unable to count fingers when held up within from 20 to 40 cm. of the affected eye. In no case of cataract, however, is the opacity so dense as to prevent the patient from distinguishing between light and darkness. In the broad daylight, when placed with his face towards the window, he perceives a shadow when the hand is passed in front of the eyes—*perception of light*; and in a dark room he can localise the position of the flame of a lamp or candle—*projection of light*. *Perception of light* should always be present in mature cataract; its absence indicates the existence of disease in the fundus oculi; of course, in such a case no operation could be of any considerable benefit.

If there is perception of light but bad projection, a good result must not be expected by operation, though a certain amount of vision may be restored to the patient sufficient to elicit gratitude.

Owing to the changes which occur in the various sectors of

the lens during the development of cataract, it sometimes happens that monocular diplopia and irregular astigmatism are developed.

In children there is generally a history of 'near-sightedness,' which is usually noticed as soon as the child begins to read. This is due to the fact that the book is held close to the face in order to obtain larger retinal images; it is more particularly noticeable in lamellar cataracts. When the opacity is denser, as is usually the case in congenital cataracts, the white reflex from the pupil is often noticed within a few days after birth.

2. *Changes in the appearances of the pupil.*—In young subjects the normal pupil looks quite black, whether seen by diffused light or by focal illumination; after the age of thirty-five, however, it often happens that a grey, hazy appearance is presented, which may easily be mistaken for cataract. A diagnosis should therefore never be given on the strength of this appearance only. When, on account of gradual failure of sight or other symptoms, the presence of opacity of the lens is suspected, the pupil should be dilated by the use of some mydriatic (F. 19 or 18), and the patient examined in a dark room by means of *the ophthalmoscope*, and by *the oblique focal illumination*. By using a concave or a plane mirror at a distance of about one metre (40 inches) in front of the eye, any opacity of the transparent media can be at once detected. In the normal fundus, as already described (p. 177), there is a homogeneous, bright, orange-red reflection lighting up the whole area of the dilated pupil. Any opacity existing in the vitreous, the crystalline lens, or the cornea would intercept the rays reflected from the fundus, and so would appear dark (black) in proportion to its density.

To ascertain the position of the opacity, oblique focal illumination (p. 93) should be employed; by this means opacities of the cornea or lens can be at once recognised. If the opacity cannot be thus detected, recourse should be had to direct ophthalmoscopic examination, when an opacity in the vitreous will at once be recognised, and its depth approximately measured by finding what is the strongest convex lens with which it can be distinctly seen. In many cases the vitreous is fluid,

and the opacities are seen to float about as the affected eye is quickly moved in any direction. As seen by the oblique focal illumination, the opacity of the lens appears in its true colour, and the transparent portions no longer present a red reflex. The characters presented by the various immature and partial cataracts when examined by these methods, are given in the figures opposite p. 306; it will be observed that in the nuclear form the opacity is most dense at the centre, and gradually fades away at the outer part. When the cortical or central portion of the lens is sufficiently clear for an ophthalmoscopic examination to be made, advantage should be taken of this opportunity to ascertain the condition of the fundus; such knowledge will be useful with regard to the probable results of a future operation, and cannot be obtained later on when the cataract has become more general.

In the lamellar form, if the pupil is widely dilated the periphery of the lens is seen to be clear, while in the centre of the pupil the shell of opacity forms a regular circular area of darker colour, which is often sufficiently thin to allow of the fundus being seen through it; the edge of this often appears darker owing to the opaque shell being viewed 'end-on'; occasionally minute striæ can be seen radiating from the opacity into the otherwise clear periphery.

3. *Sanson's images*, or the *catoptic test*, was formerly, before the introduction of the ophthalmoscope, a valuable method for proving the presence or absence of lenticular opacity. It is the test for demonstrating that, during the act of accommodation, the anterior surface of the lens bulges forwards to increase the refraction of the eye. If a light is thrown into the eye obliquely in a dark room, three reflection images are seen occupying the pupillary area, one from the cornea, a small, bright, and erect image; one from the front of the lens, large, indistinct, and erect; and a third reflex from the posterior surface of the lens, the smallest image, relatively brighter than the last but differing from the other two by being inverted, for it is reflected from the anterior surface of the vitreous, a concave mirror, whereas the other surfaces reflect as convex mirrors. If there is opacity of the lens, the inverted image cannot be seen. This test, in the present day, is only called into use to diagnose between hæmor-

rhage into the vitreous and a black cataract, for in both these affections the pupil may appear black by oblique focal illumination as well as upon ophthalmoscopic examination.

The treatment of cataract.—In no case can the opacity of the crystalline lens be made to recede by the use of therapeutic agents; the question of treatment therefore resolves itself into the best means of restoring vision by operative measures.

1. **By artificial pupil.**—When the cataract is non-progressive, and the extent of the opacity is such that its area is equal to, or very slightly greater than, that of the normal pupil, much benefit is sometimes derived from the formation of an artificial pupil. In such cases the patient may be able to see tolerably well in the twilight with deeply tinted glasses, by shading the eyes, or by other conditions which favour the dilatation of the pupil; but is quite incapacitated for useful vision by the presence of diffused bright light, which causes contraction of the pupil. In order to ascertain the probable result of an artificial pupil in a case of this description, the pupil should be thoroughly dilated with atropine; the vision for distant types should then be carefully tested, any existing error of refraction being at the same time neutralised by means of the correcting glasses. If this dilatation of the pupil is found to materially improve the distant vision, so that the patient is enabled to see the letters corresponding to $\frac{6}{12}$, $\frac{6}{18}$, or even $\frac{6}{24}$ of Snellen, it may be anticipated that the vision will be still more improved by the formation of a small artificial pupil in the downward and inward direction; and that after the operation, when the accommodating power of the eye is no longer paralysed by atropine, he will also possess good near vision. The size of the artificial pupil must vary according to the extent of the opacity; so long as it is brought opposite to the clear portion of the lens, the smaller it is, the better will it be for distinctness of vision. It may be made by iridectomy, by iridotomy, or by iridodesis. The method I prefer in these cases is that of iridectomy by means of the hook, as described on p. 207. The artificial pupil made in this manner is narrow, especially at its periphery, and there is not so much spherical aberration as occurs in larger iridectomies in which a considerable extent of the lens margin is exposed.

In suitable cases this operation possesses at least two advantages over the removal of the lens—namely, that the operation itself is practically free from risk; and, secondly, that the power of accommodation is retained.

When the distant vision is not improved by full dilatation of the pupil, it may be concluded that an artificial pupil would be of no service, and recourse had better be had to one of the operations to be presently described for the absorption or the removal of the lens itself.

2. **By solution and absorption.**—Any kind of cataract, whether nuclear, lamellar, cortical, or general, occurring in subjects under thirty-five years of age, is, as we have mentioned, *soft* in structure. By lacerating the anterior capsule, and breaking up the laminæ of such a lens, the aqueous humour is brought into immediate contact with its fibres, and has the effect of causing them to become opaque and swollen. This effect is produced within the first twenty-four hours after the operation, and is immediately followed by a process of gradual disintegration, solution, and absorption. This method is called discission, or the needle operation. It may be employed in any soft cataract which is not amenable to treatment by the formation of an artificial pupil. The younger the subject the more quickly do solution and absorption take place, and the less liable is the eye to severe inflammation after the operation. After the age of thirty the nuclear portion of the lens is so hard that the number of operations, and the time required for solution, are beyond endurance, while the larger size of the lens, and the greater intolerance of the eye to increased intra-ocular tension, render this operation more dangerous than in younger subjects.

The needle operation (Discission, Solution) gives so little pain that, except in young children and in persons of nervous temperament, anæsthesia is not necessary. The pupil must be dilated by the previous use of a mydriatic (F. 18, 20, 21, 22). The positions of the operator and the patient are the same as for iridectomy (p. 205). The lids being separated by a speculum, and the globe held steady by fixation forceps or with the fingers, a cataract needle (fig. 89) is passed obliquely through the outer part of the cornea into the anterior chamber. Its point is then made to perforate the anterior capsule of the lens

within the area of the dilated pupil (see fig. 90). By gentle to-and-fro movements the capsule is now lacerated; and the lens matter having been broken up to the extent desired, the needle is gradually withdrawn. The best part of the cornea at which to insert the needle is that at from 2 or 3 mm. from the outer extremity of its horizontal diameter. The extent to which the capsule should be lacerated, and the lens matter stirred up, depends upon the nature of the case. Care should be taken not to wound the posterior capsule of the lens, as the vitreous is then liable to come forward, and so to interfere with the action of the aqueous upon the lens. To prevent this accident needles are often made with a shoulder or 'stop,' as the left one in fig. 89; this, however, is not a sufficient safeguard for a clumsy operator, and is quite unnecessary for anyone of average dexterity; it is, however, a slight advantage, as it gives firmness to the needle. In a properly constructed cataract needle the shaft should exactly fit the puncture: if it fits too loosely aqueous will leak out, if too tightly its movements will be impeded. The complete solution of a lens by this process usually requires the performance of three or four needle operations, and occupies a period varying from four to eight weeks. At the *first needling* it is best not to do more than lacerate the capsule and the most anterior layers of the lens substance by a slight vertical or crucial incision. This is usually followed by increased opacity of the lens substance, which swells up and bulges forwards through the pupil, so that it may be seen projecting into the anterior chamber. After the operation the pupil must be kept dilated by the use of 1 per cent. solution of atropine every three hours; the patient should be kept in bed, the room darkened, and the lids kept closed by means of Gamgee tissue and a bandage; both the



FIG. 89.
Cataract Needles.

eyes should be screened from the light, either by means of a dark shade over the bandage, or by remaining in the dark room.

Complications.—Although a simple and easy operation, several precautions are necessary.

(i.) The laceration of the capsule and the lens must not be too extensive, especially at the first needling, otherwise the masses of crystalline lens become so rapidly swollen by imbibition of the aqueous as to set up *increased intra-ocular tension.* For similar reasons the iris and ciliary body are liable to become irritated by the swollen lens to such an extent as to cause *iritis* or *irido-cyclitis.*

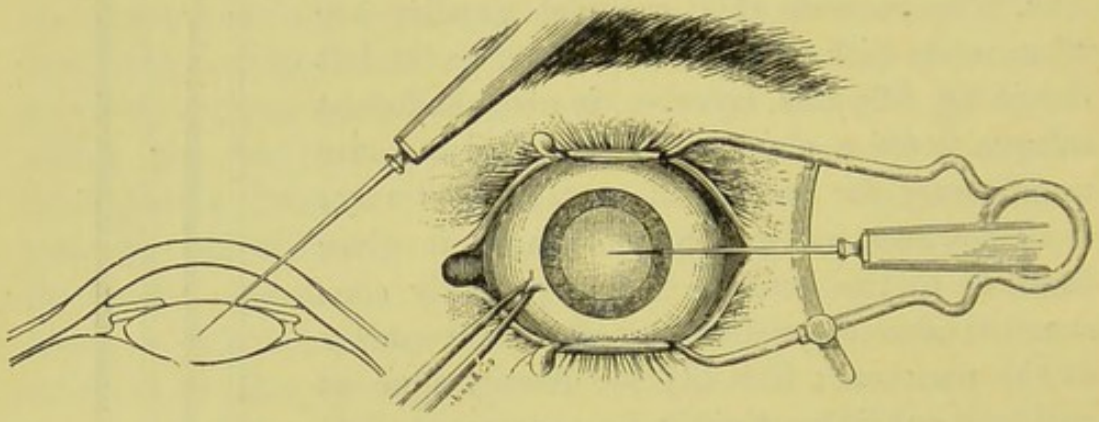


FIG. 90.—The Needle Operation.

(ii.) During the three days succeeding the operation the eye requires careful watching and treatment. The occurrence of slight ciliary congestion, without pain, need cause no anxiety; but if the redness around the circumference of the cornea increase, and be accompanied by pain, and by symptoms of commencing iritis, a few leeches should be at once applied to the lower lid, the atropine repeated more frequently, and the iced-water dressing continued.

(iii.) If these remedies do not cut short the inflammatory symptoms, but are followed by increasing pain, congestion, and symptoms of irido-cyclitis, or glaucomatous tension, the soft lens matter must be *immediately* removed, either by the method of linear extraction or by suction.

The exact period at which to perform the *second needling*

must be decided by the condition of the eye. In no case should it be undertaken until all the inflammatory symptoms which may have been produced by the first operation have entirely subsided, leaving the eye perfectly quiet, free from all pain, and without a trace of redness in the circumcorneal zone. As a rule, it is well to wait until the process of absorption seems to be at a standstill; if, however, it is wished to hasten the process there is no objection to repeating the needling as soon as all irritation has ceased.

In the second and third operations the needle may be used more freely than in the first, as there is less risk of setting up inflammatory mischief. When absorption progresses slowly, some surgeons perform repeated paracenteses of the anterior chamber in order to evacuate the aqueous humour, which is saturated with the substance of the lens.

The needle operation is often required after the extraction of cataract, when a portion of opaque capsule lies in the pupil. A single needle may suffice for this purpose, but when the capsule is tough it is always better to use two, otherwise the attachment of this membrane in the region of the ciliary body is necessarily dragged upon, and cyclitis is very likely to be set up; if, on the other hand, two needles are used, the rent can be made by tearing from the centre, without traction on the ciliary attachment.

The needle operation is often supplemented by the subsequent removal of the soft lens matter, either by linear extraction or by suction. These operations save a good deal of time, and are sometimes necessary, as we have seen, to counteract inflammatory symptoms after a simple needling.

The linear operation (Gibson) consists in the removal of a soft lens through a small incision in the cornea. It is especially indicated in cases of traumatic cataract, whether produced by the needle operation or by any other injury, in which the eye has become painful and inflamed. When employed for the removal of other forms of soft partial cataract, as the lamellar, the linear extraction should be preceded by the needle operation (p. 316), the anterior capsule of the lens being *freely* lacerated, in order that the lens matter may be rendered more soft and so escape more freely from the corneal wound. Some surgeons

however, prefer to complete the operation at one sitting, and in order to do this they lacerate the anterior capsule of the lens by means of a cystitome (fig. 106) introduced on the flat, through the corneal wound.

When the needle operation is performed as the first stage of the operation, the interval of time which should elapse between this and the extraction of the softened lens matter must vary with the condition of the eye. Should the latter remain quiet, and free from any marked pain or redness, it may with advantage be left until the sixth or eighth day. But should there be considerable pain, and especially if this is combined with inflammatory or glaucomatous symptoms, the extraction should be effected without further delay.

Operation.—The pupil being widely dilated by atropine, the eye thoroughly anæsthetised by *cocaine*, the eyelids separated by a speculum, and the globe held steady by fixation forceps, a bent broad needle (fig. 67) is passed through the cornea into the anterior chamber in a direction parallel to the plane of the iris. The incision should be about 2 mm. within the margin of the cornea on its temporal side; its width should be about 5 or 6 mm. If the greater part of the lens substance still lies within the capsule, the latter should be freely incised before the needle is withdrawn. The broad needle is then withdrawn and laid aside, and the curette (fig. 91) taken up. Gentle pressure is first made with this upon the outer lip of the wound, and is usually followed by the exit of a considerable quantity of aqueous humour and soft lens matter; the curette may then be carefully introduced through the wound into the area of the pupil, when any remaining lens matter will usually be found to escape along its groove. Should any fragments of lens still remain, they may be followed by the curette, and the point of the latter dipped beneath them so as to scoop them out.



FIG. 91. Curette.

Accidents and complications.—(i.) Care must be taken in using the curette not to rupture the posterior capsule; this accident is liable to be followed by protrusion of the vitreous forwards into the anterior chamber and through the corneal

wound. If this should occur, no further attempt should be made to remove the lens matter.

(ii.) Unless the curette be gently manipulated, the iris may be contused; a slight injury of this structure is liable to be followed by inflammation and plastic exudation.

(iii.) At the time of the first escape of the aqueous, after the incision of the cornea, the iris is occasionally found to protrude between the lips of the wound. This can often be returned by gentle pressure with the curette or spatula. Should it be found impossible to do this, the protruding portion must be seized with forceps and excised with the iridectomy scissors. Some surgeons prefer to remove a small piece of iris in all cases.

The after-treatment is the same as for the needle operation.

The suction operation is similar in principle to that just described, and, like it, may be performed all at one sitting, but is generally more successful when preceded by the needle operation. It consists in the removal of the soft lens matter by means of an aspirator passed through a small wound in the cornea. The same interval of time, &c., between the needling and the removal of lens matter is necessary here as in the linear operation.

Operation.—The eye being cocainised and fixed as before, an incision is made in the cornea by means of an angular broad needle (fig. 67, p. 207); the wound should be just large enough to easily admit the nozzle of the aspirator; it should be on the temporal side of the cornea, about 2 or 3 mm. from the sclerotic. The aspirator consists of a small flattened cannula, having a free opening on one side (*b*, fig. 92), and connected with a glass tube (*d d*). This is attached either to a metal piston-syringe (Bowman's) or to an india-rubber tube and mouthpiece (*e*) (Teale's). The nozzle of this instrument is passed into the anterior chamber with its concavity upwards, and placed in the most favourable position for withdrawing the lens matter without injuring the iris. It is well to keep the nozzle of the syringe well in view just behind the cornea in the area of the pupil; it should not be allowed to dip deeply behind the plane of the iris in search of fragments, lest it tap the vitreous instead of the lens matter. Gentle suction is then made, and as much lens matter removed as possible.

The after-treatment is the same as for the needle and the linear operations.

This operation requires great care and delicacy in manipulation; when successful it gives very satisfactory results, more especially in the saving of time which it effects by the early removal of the lens matter.

Unfortunately it is occasionally followed by inflammatory trouble, which sometimes leads to loss of the eye by suppuration. Strict antiseptic precautions, especially with regard to the nozzle of the instrument, should be exercised here as in all cataract operations. The first symptom of such a mishap is a continuance of the conjunctival injection and pain beyond the third day; signs of iritis then supervene—dulness of the iris

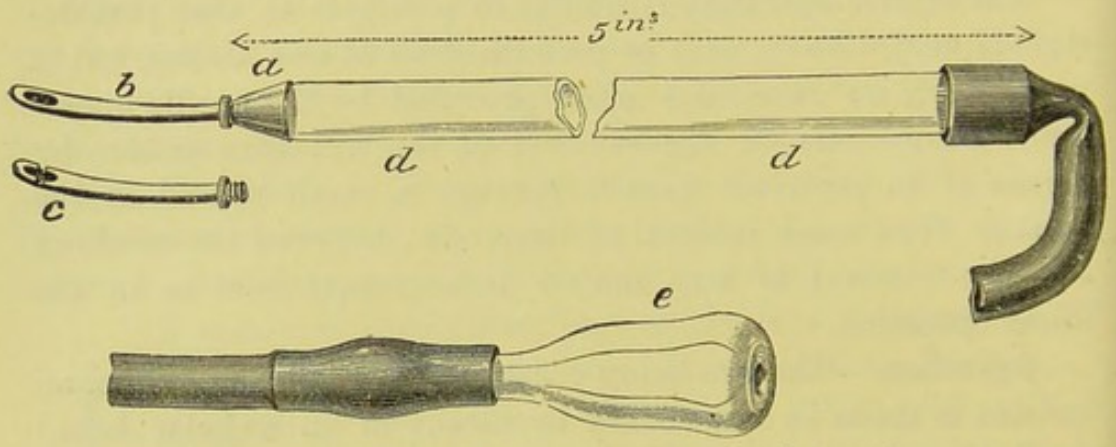


FIG. 92.—Teale's Suction Apparatus for Cataract.

and incomplete dilatation with atropine; a day or two later hypopyon may make its appearance. A good-sized iridectomy downwards will sometimes do good in this state of affairs, and occasionally the pus will be absorbed and a good result obtained; the suppuration may, however, extend to the vitreous, and shrinking of the globe ensue.

3. **By the extraction of the entire cataract.**—After the age of thirty the structure of the lens is so dense, and its nucleus so large, that its removal requires a larger incision than that just mentioned for the linear operation.

It is usually advisable to avoid operating until the opacity has extended to the greater part of the lens, otherwise the unaffected cortical substance remains adherent to the capsule; and although, owing to its transparency, it is difficult or impossible

to see it at the time of the operation, it afterwards becomes swollen and opaque, and gives rise to trouble to be presently described. When the whole of the lens has become opaque, the cataract is said to be 'mature' or 'ripe'; the signs of this condition are, that no red reflex can be obtained from the choroid by the use of the ophthalmoscope, and no shadow is thrown by the iris upon the lens when light is projected upon the eye by oblique focal illumination. If the cataract is removed before it has reached this condition of maturity, it does not so readily shell out from the capsule, but is liable to leave behind it more or less of the transparent portion either adherent to the capsule or within the pupillary area. These remains, however, can often be evacuated at the time of the operation; when left in the eye they are apt to swell up and to cause iritis. In such cases lymph is often thrown out in considerable quantity, and, becoming organised, may form a dense membrane completely occluding the pupil. As a rule, these fragments of cortical matter are eventually absorbed, but in the meantime irreparable mischief may have been set up by their presence.

There are, however, many circumstances which sometimes render it highly inconvenient, if not altogether impossible, to wait for the complete maturity of a cataract. There may be commencing, or equally advanced, cataract in the second eye, by which the patient is deprived of all useful vision, and is consequently debarred from following his usual occupation. The patient's place of residence may be beyond the reach of surgical skill, and he may be unable to present himself for periodical examination. In such cases the extraction of the immature cataract at the earliest possible date is imperative. Under such circumstances it is best to perform an iridectomy upwards as a preliminary operation, and after the lapse of six or eight weeks to extract the cataract from one eye at a time. This **preliminary iridectomy** does not interfere with what little vision the patient may possess—indeed, the enlargement of the pupil may improve this, and it has the effect of lessening the danger of iritis after the extraction; it also enables the cataract to be removed before it is quite mature without much risk, and in some cases seems to hasten the maturing of the cataract.

When one eye only is affected, or when the second eye is still

serviceable, the removal of the lens is less urgent; if, however, the cataract is quite complete, it is better that it should be extracted without further delay. The result of the operation will not be so satisfactory to the patient as it would be if the second eye were blind, on account of the *difference of refraction* between the operated and the sound eye; but delay in extraction might cause the cataractous lens to undergo fatty degeneration and to set up inflammatory trouble in the eye, and so prevent the possibility of a successful operation. The increased visual field which is obtained by the use of both eyes is of considerable advantage, while the operated eye will be ready for use in case of the other becoming cataractous. Finally, the removal of a disfigurement, which is often very marked, is of importance from an æsthetic point of view.

When both eyes are affected at the same time, and both the cataracts mature, it is well that the two extractions should not be performed at the same sitting, but that they should be separated by an interval of some weeks. If both eyes were done together, and one of them should progress badly, it would complicate the management of its fellow; whilst in two separate operations, the failure of the first eye, during or after extraction, may enable us to take special precautions with the second; thus it might be considered better to make the incision more or less peripheral, to perform preliminary iridectomy, to extract the lens in its capsule, or to use the scoop instead of pressing upon the cornea in the removal of the lens.

Artificial maturation of immature cataracts is practised by some surgeons in order to accelerate the restoration of vision by means of operation. Various methods of producing the artificial maturation are recommended; they are chiefly modifications of the method of Förster.[1]

Förster's method of artificial maturation consists in performing a preliminary iridectomy. This in itself produces a disturbance in the clear cortical matter by the lens starting forwards at the escape of the aqueous humour; he increases this disturbance by gently rubbing the cornea with the blunt angle of a tenotomy hook, or with the closed iris forceps, immediately after the iridectomy. The increase in the opacity

[1] *Archives of Ophthalmology*, vol. xi. (1882), p. 344.

caused by this treatment may be so great as to shut off all choroidal reflex in six days. The lens may be extracted about one or two months after this ripening process. Iritis may follow; and if the manipulation has been too severe, vitreous will almost certainly escape at the time of the extraction. Nuclear cataracts are preferable to cortical in choosing a case for this treatment.

Theoretically, of course, this operation is delightful. Its advocates maintain that it shortens the period of useless vision, restores useful sight within a definite time, and is attended with little or no risk of destruction to the eye. Practically, however, and judging from what I have seen in the practice of others, I am of opinion that it would be safer to extract an immature lens than to injure it by this method of procedure, which can hardly fail to set up inflammation in the ciliary body, iris, cornea, and other parts.

The flap operation.—It was not until towards the middle of the last century that the operation of extracting a cataractous lens became a regular surgical proceeding. Previous to that date, the recognised treatment of cataract was that of *reclination* or *couching*, which consisted in dislocating the lens into the vitreous. The immediate effect of this was of course satisfactory as regards the improvement in vision, but subsequent trouble nearly always arose from the irritation set up by the displaced lens, and the eye was generally eventually lost from irido-choroiditis or glaucoma.

During the first half of the eighteenth century extraction was occasionally performed; but to Daviel certainly belongs the credit of having definitely established the superiority of extraction over reclination.



FIG. 93.

Daviel's method was to make in the cornea near its lower margin an incision with a lance-shaped knife, and to enlarge this in both directions with scissors, so that he obtained an incision concentric with the lower margin of the cornea, and extending a little above the horizontal meridian (fig. 93).

The flap having been raised, the capsule was lacerated, and the lens expressed through the pupil.

Beer modified the operation by using the triangular knife

which bears his name. The point of this was introduced into the cornea level with its horizontal meridian, and, while the point of the knife was carried across the anterior chamber to make its exit at a corresponding point on the other side, the edge cut its way out at the sclero-corneal junction, thus forming a flap which corresponded almost exactly with the lower half of the cornea (fig. 95). The flap thus formed was slightly smaller



FIG. 94.—Beer's Knife.



FIG. 95.

than Daviel's, and, being made by a simple cut, allowed of more perfect adaptation of the parts.

There is no doubt that the above method was a very great advance on former proceedings, and that many most excellent results were obtained by it; indeed, nothing could be more perfect than a flap operation which succeeded well: after the wound had healed there was hardly a trace of its existence left upon the cornea, and the pupil retained its natural size, form, and function; but the percentage of failure was very high, and this was in great part due to faults inherent in the method.

In the first place, the nutrition of the cornea was seriously imperilled by a section including half its circumference; in the second, the large size of the wound predisposed to prolapse of the iris, which not only delayed the union of the wound, but by its adhesion gave rise to subsequent inflammatory trouble, such as iritis and irido-cyclitis. The iris itself was, moreover, necessarily contused by the passage of the lens through the pupil, and this was often followed by iritis, which led to closure of the pupil by lymph.

Some of these dangers were lessened by *Jacobson*, who made the section in the sclerotic concentric with the cornea, thus carrying it through vascular tissue, while, owing to the larger circumference of the globe here, the same length of incision was obtained without carrying its extremities as high as the horizontal meridian (fig. 96). It is doubtful whether to *Mooren* or to *Jacobson* should be ascribed the credit



FIG. 96.

of adding an iridectomy, thus obviating effects of contusion of the iris and preventing its prolapse.

Undoubtedly the most important modification since the introduction of the operation of extraction is that which constitutes Von Graefe's operation. The principle of his operation is, that the section should be as near an approach to a straight line as possible, since a linear wound allows of a more perfect coaptation than a flap; that the wound should by preference be entirely in the sclerotic; and that an iridectomy should form part of the operation.

Since the wound must have a minimum extent of 10 mm., and the ciliary body must be avoided, the direction of a 'linear' section which is to be wholly in the sclerotic allows of comparatively little variation.

Von Graefe's linear operation.—1. *The incision* is made with the right hand for the right eye, and the left hand for the left eye, the surgeon standing behind the patient's head.

The eyelids are kept open by means of a stop-speculum. There are several varieties of this instrument. The form I prefer for this operation is that shown in fig. 97. It is curved in such a manner as not to impede the movement of the instruments

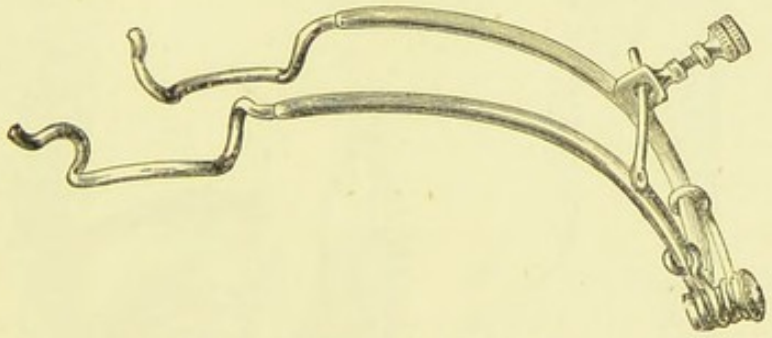


FIG. 97.—Spring Stop Speculum.

used, and its outer end, being well behind the plane of the eye, can, if necessary, be held by an assistant without interfering with the operator.

Noyes' specula (fig. 98) are also admirably adapted for cataract extraction.

Still better than the speculum is the separation of the lids by the fingers of a good assistant. The speculum undoubtedly holds the lids well apart, but it also affords a fulcrum by which,

if the patient should make a violent attempt to close the lids, the vitreous is more likely to be extruded by the *vis a tergo*.

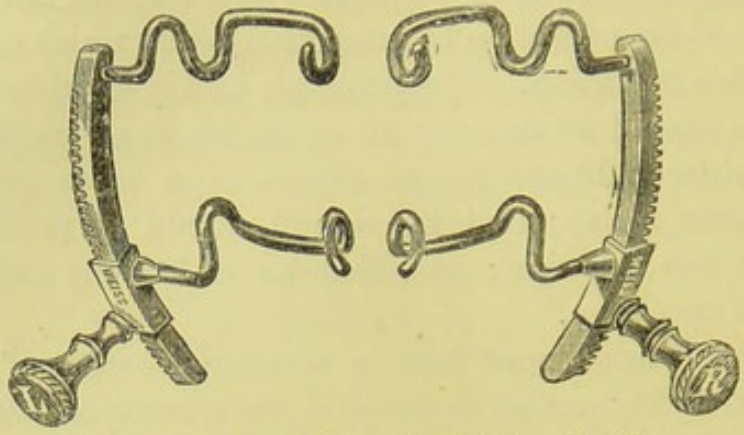


FIG. 98.—Noyes' Specula (right and left).

Mr. Anderson Critchett [1] prefers to elevate the upper lid by means of his own finger, which he does with the third finger

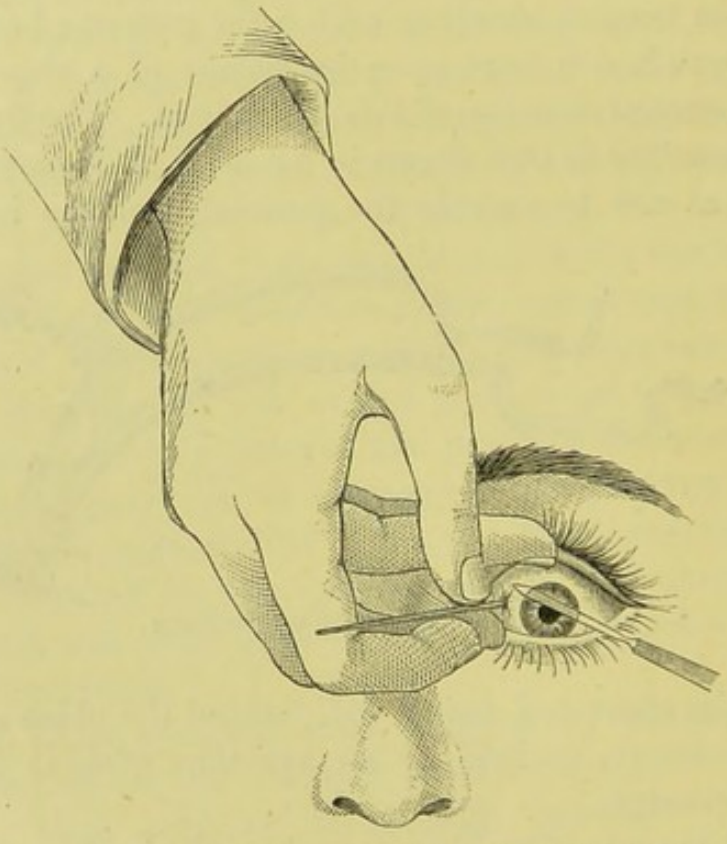


FIG. 99.—Nature's Speculum (Anderson Critchett).

of the hand, holding the fixation forceps as shown in fig. 99. He claims for this method that he can raise the lid sufficiently for

[1] *Trans. Soc. Française d'Ophtalmologie*, 1886, p. 320.

the incision without causing discomfort to the patient, and that in the event of any involuntary spasmodic contraction on the



FIG. 100.—Fixation Forceps.



FIG. 101.—Forceps for seizing the Sclerotic.



FIG. 102.—Graefe's Linear Cataract Knife.

part of the patient, he can relax the lid immediately and so prevent the calamity of losing the vitreous humour.

The globe must be held steady, and kept under the control

of the operator by some fixation instrument. The conjunctiva may be seized just below the position of the counter-puncture with the fixation forceps (fig. 100), or when the conjunctiva is extremely brittle the sclerotic may be held by means of a forceps with sharper and longer teeth (fig. 101).

Graefe's linear knife (fig. 102), held with its cutting edge upwards, is then made to enter the sclerotic at a point 2 mm. below the upper tangent of the vertical meridian, and lying on the tangent of the transverse meridian of the cornea (A, fig. 103), and to penetrate the anterior chamber; the direction of this penetration should be downwards and inwards towards C (fig. 103); the knife having reached the middle of the anterior chamber, its handle is slightly depressed, and its point pushed steadily onwards in front of the plane of the iris, so that a counter-puncture may be made in the sclerotic on the opposite side, in a position which should correspond to that of the puncture (B, fig. 103). The knife is now made to cut its way upwards through the sclerotic, and to come out at the junction of this with the upper part of the cornea; this is effected by pushing the knife steadily onwards as far as its heel, and then withdrawing it if necessary.



FIG. 103.

The above incision, which ordinarily goes by the name *Von Graefe's*, has been slightly modified by different operators, and Von Graefe himself at one time made the puncture and counter-puncture somewhat higher, so that the height of the flap was less than a millimetre.[1] In nearly all modern operations the puncture and counter-puncture are made a little beyond the sclero-corneal junction, and from 2 to 4 mm. below the horizontal tangent of the cornea; the line of incision in some instances traverses the cornea, in others the sclero-corneal junction or the sclerotic.

Fig. 104 represents the modification of this incision which, in suitable cases, I usually adopt in my own practice. The puncture and counter-puncture are made in the sclerotic at 1 mm. from the edge of the cornea and 3 mm. below its upper tangent; the knife is brought out through the sclerotic immediately above the cornea—a little nearer to this than is represented by the dotted line.

[1] *Vide* letter of Von Graefe in De Wecker's *Chirurgie Oculaire*, p. 30. Paris, 1879.

2. *The iridectomy.*—The fixation forceps are now entrusted to the assistant, who, if necessary, will seize the ocular conjunctiva below the cornea, and gently rotate the globe downwards. The iris is now to be seized with the iris forceps near its pupillary edge, and drawn just outside one angle of the wound; whilst slight traction is made upon it in this position, a snip is made through its outer part with the iris scissors in the manner

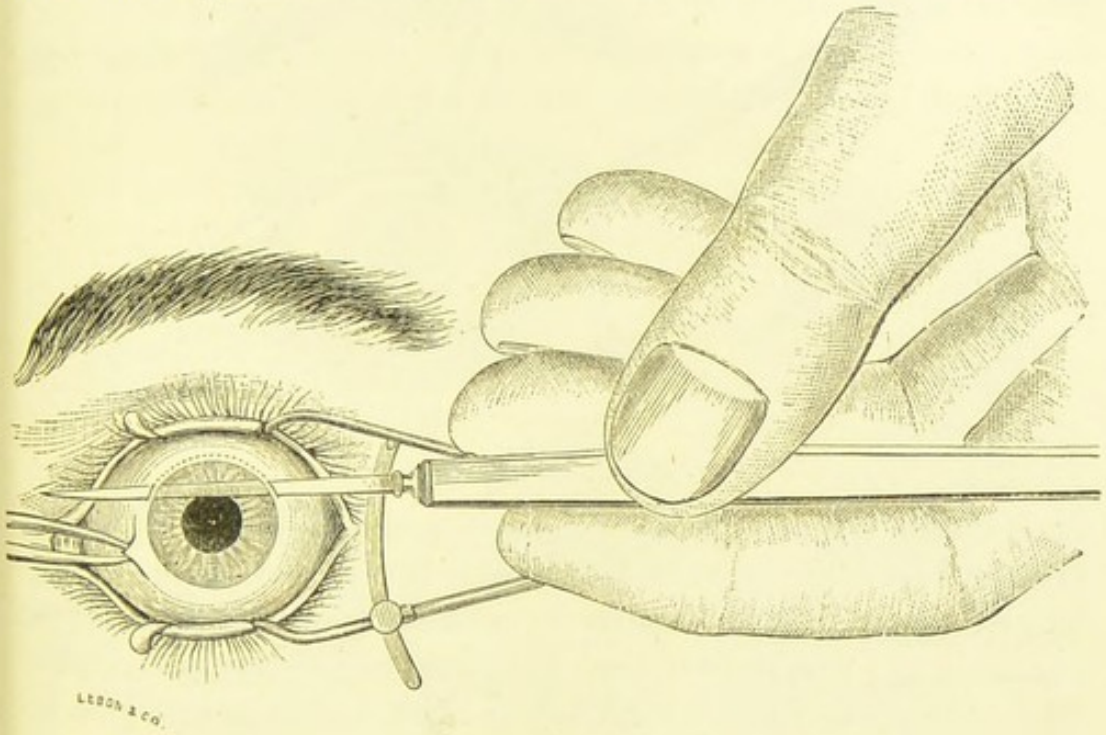


FIG. 104.—The Incision.

shown in fig. 105; the portion of the iris held in the forceps is then gently drawn across to the other angle, and the excision completed as near to the periphery as possible. In doing this, if the anterior conjunctival flap should be long, it must be turned forwards on to the cornea, otherwise it may be caught in the forceps with the iris, and so interfere with the excision of the latter.

There has been considerable controversy of late years concerning the performance of iridectomy in the operation of cataract extraction. There are many surgeons who consider iridectomy an unnecessary mutilation of the eye, an operation more liable to set up iritis, and attended with optical defects, besides being a permanent disfigurement. On the other hand, there are powerful advocates for the performance of iridectomy, and these hold

to the opinion that cataract extraction with iridectomy is an operation less likely to be attended with prolapse of the iris, that the delivery of the lens is brought about with less force, so that the iris is not subjected to bruising, and the fear of subsequent destructive irido-cyclitis is reduced to a minimum.

This is not the place to discuss the points in favour of or

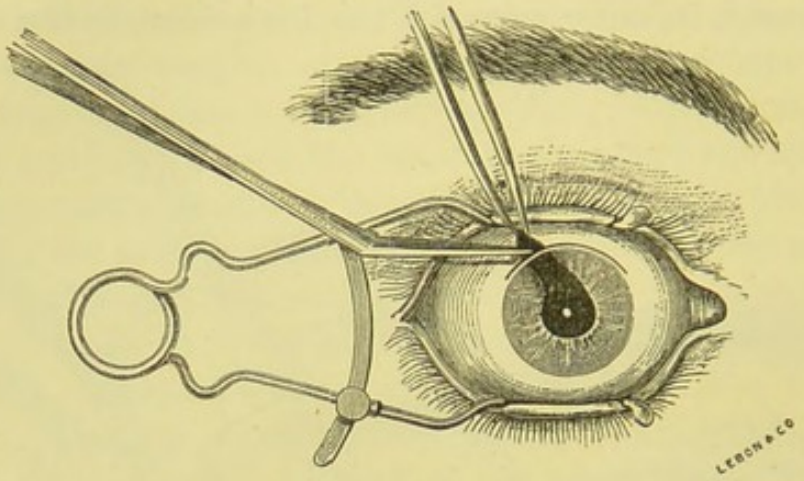


FIG. 105.—The Iridectomy.

against such a proceeding, beyond mentioning that the optical results *without iridectomy* are decidedly better should the operation be successful; but the liability to anterior synechiæ, prolapse of iris, involvement of iris in the cicatrix, with irido-cyclitis, is sufficient to raise doubts as to which is the better procedure.

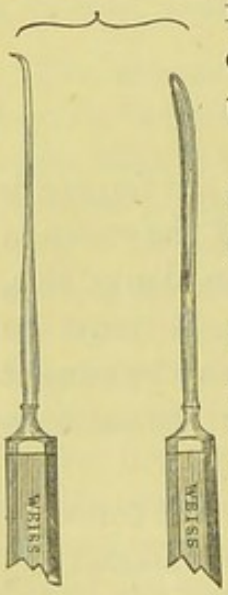


FIG. 106. Curette and Cystitome.

Some surgeons prefer to instil eserine into the eye before and after either operation, others do not.

3. *The laceration of the anterior capsule of the lens* is the next step in the operation. The operator again takes the fixation forceps in order to steady the globe with his left hand. The cystitome (fig. 106) is now to be gently passed, on the flat, into the anterior chamber; when it has reached the lower edge of the pupil its point is rotated towards the capsule, and the latter is freely lacerated from below upwards, and from side to side. In doing this it should be remembered that the capsule tears very readily, and that any undue pressure on the lens may cause it to sink back into the vitreous.

The elasticity of the capsule causes the rent made by the cystitome to gape widely, so that if properly incised a large triangular gap is left after the lens has been removed.

4. *The removal of the lens.*—In order to bring about the delivery of the lens, the eye must be gently rotated downwards by means of the fixation forceps; it will also greatly assist the operator if the patient will endeavour to look downwards at the same time. Then by the exercise of gentle pressure with the back of the curette upon the sclerotic and on the lower part of the cornea, the edges of the wound are seen to become

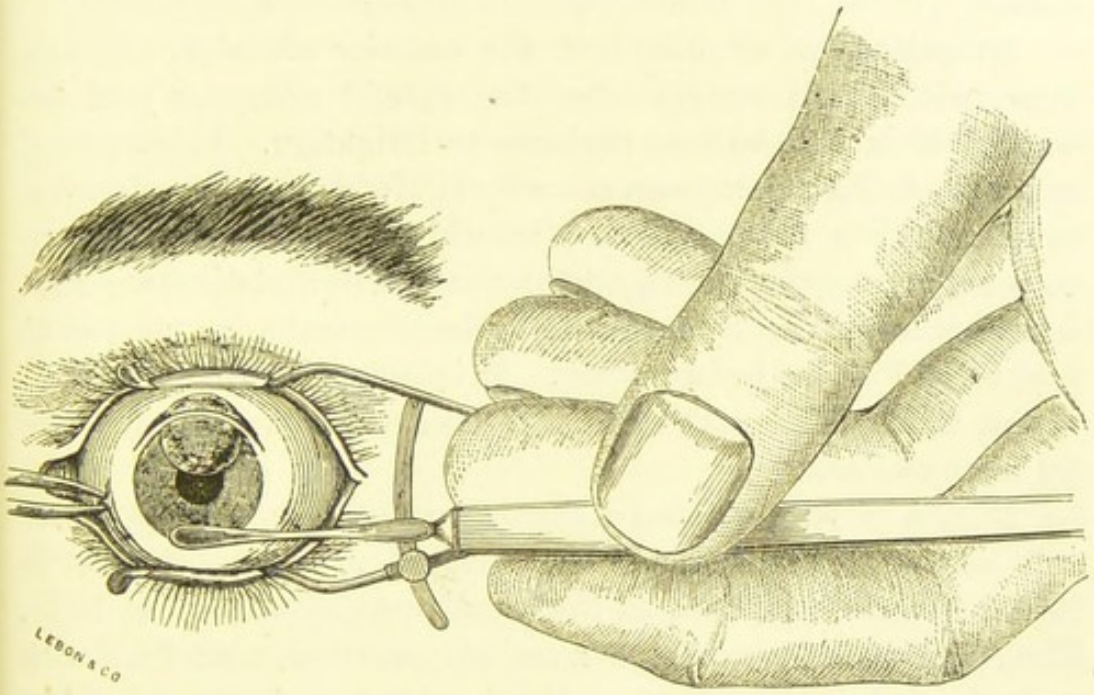


FIG. 107.—The Removal of the Lens.

separated, and the upper edge of the lens presents itself between them; by the continuation of this pressure in a direction backwards, and slightly upwards, the lens is presently expelled (fig. 107). In immature cataracts there will still remain a certain amount of soft cortical matter within the anterior chamber. This should, as far as possible, be evacuated at once. Its removal may be attempted before the speculum is taken out, by gently stroking the cornea with the back of the curette from below upwards towards the wound; or, the speculum being removed, a similar pressure may be made upon the cornea through the lower lid, either with the finger or the back of the curette.

Either one or other of these methods of coaxing out the soft matter should be repeated until the pupil looks quite black and clear.

Operation without Iridectomy.—The incision is made in the same way as in the former operation. The capsule of the lens is now lacerated through the pupil, and pressure is made below at the sclero-corneal junction, so as to tilt the upper margin of the lens forwards and to cause the cataract to present through the wound; as it does so it pushes the iris out with it, which either retracts by itself or has to be carefully replaced with the curette.

Irrigation *or washing out the anterior chamber.* Should lens matter still remain after the careful *nettoyage* just described, it is well to have recourse to irrigation. This method was introduced a few years since by M'Keown, who uses a glass syringe with a flat nozzle. Wickerkiewitz of Posen has constructed an elegant glass bottle provided with a platinum nozzle, in which water can be sterilised by boiling and then allowed to cool to 100° Fahr. before using. It is called 'Undina' from its shape, which is similar to that of Undina's lamp. It is made by Luer of Paris.

I have of late adopted a similar method for getting rid of soft lens matter from the anterior chamber. Distilled water is boiled as above and used at the same temperature as the body. The apparatus is very simple: an ordinary Bohemian flask with a perforated india-rubber cork, a central perforation for the thermometer, and two others supporting two glass tubes—one bent at an obtuse angle and only projecting a short distance below the cork, the other bent at an acute angle extending down into the sterilised water and connected outside with a broad flat nozzle by means of india-rubber tubing. The water is made to run out through the nozzle by blowing down the short tube; the bottle can be raised or lowered according to the pressure required. It is of great importance to have the nozzle thoroughly aseptic; it should be made of platinum, and must be heated in a spirit-flame each time before it is used. The soft sticky lens matter is easily washed out, leaving behind the desired black pupil. I have not seen any harm attend irrigation, and its value cannot be doubted.

Finally, the condition of the edges of the wound has to be looked after. It is a good plan to pass the iris forceps between the lips of the wound and gently grope for any tags of transparent capsule that may be between; if such be found they should be snipped off with the scissors. If any portion of the iris is prolapsed into or through the wound it must be similarly treated. The curette or tortoise-shell spatula should then be passed just within the wound, so as to push the iris into its proper position, and to procure an exact adaptation of its flaps.

Accidents and immediate complications.—1. *Wrong position of the knife.*—The operator may find that he has introduced the blade of the knife with its cutting edge downwards instead of upwards. In case of this awkward occurrence, the knife must be cautiously withdrawn on the flat, so as to avoid much escape of aqueous. If only a little aqueous is lost, the knife may be again introduced, either at the same place, or by making a fresh puncture; if much aqueous has escaped, so that the iris is bulging forwards against the cornea, the operation had better be postponed for a day or two, in order to allow time for re-secretion of the aqueous; without this, the reintroduction of the knife and the upward section would cause an irregular wound of the iris.

2. *Early escape of the aqueous.*—Having completed the puncture and the counter-puncture, the section must not be made too slowly, or the aqueous escapes, and the iris bulges forwards in contact with the edge of the knife before the section is finished. Such an accident is not very serious, as the iris is often excised in the second stage of the operation; it is, nevertheless, much better to avoid its occurrence, because the outline of the excised portion of iris is likely to be jagged and less regular than when the iridectomy is made with scissors, and the hæmorrhage is likely to be troublesome in the succeeding steps of the operation.

As the counter-puncture is being made, there is sometimes a rush of aqueous into the sub-conjunctival tissue, which causes the conjunctiva in its vicinity to start forwards in the form of a bladder, which obscures the point of the knife. This should be disregarded, and the blade of the knife pushed on in the

horizontal direction until its point has passed through the conjunctiva.

3. *Hæmorrhage into the anterior chamber.*—The iridectomy is liable to be followed by hæmorrhage into the anterior chamber. The extravasated blood in this case comes partly from the iris and partly from the vessels in the neighbourhood of the canal of Schlemm; it usually ceases to flow after a few seconds, and should, if possible, be evacuated from the anterior chamber before the operation is proceeded with. This can usually be effected by gentle pressure with the end of the curette upon the posterior flap of the wound, or by gently stroking the cornea from below upwards with the back of the same instrument. If the bleeding cannot be stopped by these means the operation must be proceeded with. Although the capsule is now rendered invisible by the existing blood in the anterior chamber, it must still be lacerated with the cystitome, and the lens removed in the ordinary way. It usually happens that the blood escapes, and the hæmorrhage ceases with the removal of the lens.

4. *Difficulty in removing the cataract.*

(*a*) *Dislocation of the lens.*—If too great pressure is made on the lens in lacerating the capsule, and occasionally without any fault of the operator, the suspensory ligament is ruptured; the lens may then immediately sink back into the vitreous, or this may not occur until pressure is made with the view of causing it to present; vitreous at the same time often appears in the wound. This backward dislocation of the lens is one of the most serious accidents that can occur during a cataract operation; not a moment should be lost in passing the large scoop (fig. 108) into the eye well behind the presumed position of the lens, and attempting to extract it in its capsule. A good deal of vitreous is generally lost, but if the lens is extracted a very fair result may be obtained.

(*b*) *The wound may be too small.*—When this is the case the edge of the cataract may be seen to present between the lips of the wound, whilst the remainder refuses to come through. Under such circumstances, the section had better be enlarged at one or both extremities with small blunt-ended scissors; by making extreme pressure on the globe, the contusion of the iris and cornea in the region of the wound is liable to be followed by

inflammatory trouble; while, by endeavouring to squeeze the lens through too small an opening, its cortical portion is likely to be scraped off and to remain in the eye. Sometimes when the lens appears in the wound during the pressure with the curette, its exit may be facilitated by gentle leverage. The assistant may be able to make traction upon it by means of the cystitome, or a small hook.

(*c*) *The capsule may be incompletely lacerated.*—Here the lens does not present at all. The use of the cystitome must be repeated.

5. *Escape of vitreous.*—This is always a serious complication, but the consequences of its occurrence will depend in a great measure on whether it occurs before or after the extraction of the lens. The presence of vitreous in the wound is indicated by the appearance of a perfectly transparent viscid fluid.

(*a*) If it occurs *before* the extraction of the lens, it is generally due either to the counter-puncture having been made too far from the cornea, or to too great pressure having been employed, either with the cystitome or with the curette in the fourth stage. If the vitreous is abnormally fluid, this acts as a predisposing cause. However the escape is caused, all pressure must be at once abandoned, the speculum removed, and a lid retractor (fig. 27) substituted for it; the lens should then be immediately removed with the scoop; if it still lies in its capsule, the latter must be removed with it.



FIG. 108.—Critchett's Cataract Scoop.

The scoop (fig. 108) is introduced through the wound, and, with slight lateral movements, directed downwards and slightly backwards, so as to insinuate it behind the lens; when it has reached the lower edge of the latter, its handle is slightly depressed, and it is then gradually withdrawn, with the hope of bringing out the cataract at the same time. In case of failure in this method of traction, further attempts must be made so long as the cataract can be seen through the cornea.

(*b*) If vitreous *follows* the escape of the lens, it is due either to the latter having been expressed too suddenly, to a weak

posterior capsule, or to compression of the globe by contraction of the ocular muscles. Very slight spasm of these muscles is liable to cause evacuation of the greater part of the vitreous humour. In order to prevent this accident, the eye should be kept thoroughly under the influence of cocaine, for, besides its anæsthetic properties, cocaine widens the palpebral aperture and temporarily arrests involuntary nictitation (blinking). The retractor should either be held forwards by the assistant or removed altogether, and the lids then separated by the surgeon's fingers. If vomiting occur at this period, the eyelids must be closed, and supported by a compress of cotton-wool during its continuance. The treatment to be followed will depend on the amount of vitreous which escapes. If this is considerable, not a moment should be lost in removing the speculum, closing the eyelids, and applying the pad. If only a small bead presents in the wound, separating its lips, the projecting part may be cut away with scissors; many operators, however, prefer to close the eye at once and trust to the vitreous falling back.

The loss of a small quantity of vitreous is not a serious accident; in fact, a considerable portion may escape without any *immediate* ill effects; but this is often followed at a later date by detachment of the retina, and consequent loss of vision.

The after-treatment and remote complications of cataract extraction.—No food or drink should be given during the three hours following the operation; should thirst be complained of, the patient may be allowed to suck a small lump of ice. After that time a light diet of beef-tea, fish, and farinaceous food may be given. After the first day ordinary nourishing diet may be ordered. Alcoholic drinks are not necessary, but a small allowance may be made if the patient cannot sleep without it.

Immediately after the operation, the eye should be gently bathed with a weak antiseptic solution (F. 9) and closed, a little iodoform ointment smeared along the edges of the lids, and a light dressing in the form of Gamgee tissue applied. The bandage should on no account exert pressure upon the eyeball, but on the forehead; to turn it twice round the head is quite sufficient, and then it should be pinned on either side to a night-cap, with which the patient should be adorned, whether male or female, before the operation. The room must be darkened. The

dressing should be carefully removed once daily, and the margins of the lids bathed with a tepid antiseptic lotion (F. 9), and the lower lid should then be slightly depressed with the finger, in order to give vent to any pent-up tears. If iridectomy has been performed, it is not necessary to examine the eye until the third or fourth day, so long as pain and swelling of the lid are absent, since active iritis or any other serious complication would not present itself without such warning. On the other hand, if iridectomy has not been performed it is absolutely necessary to examine the eye on the morning following the operation, inasmuch as prolapse of the iris may have occurred, necessitating immediate iridectomy. If this operation be deferred, plastic iritis will almost certainly ensue, the wound will not heal properly, and when healed will so clamp the iris (for it will be impossible to disentangle it at a later date) that recurrent attacks of iritis may occur and threaten sympathetic trouble.

On the third day, under favourable circumstances, the patient may be dressed and allowed to rest for a few hours on a couch, or on the outside of his bed, the eyes being still bandaged, and the room darkened. On the twelfth day the bandage may be replaced by a large black shade covering both the eyes, so that the latter may be well protected from direct rays of bright light.

About the eighteenth day the shade may be substituted by the use of protective spectacles of dark neutral tint. About the sixtieth day the eyes will have reached the maximum of visual acuteness; they may then be tested for correcting glasses. The removal of the crystalline lens has rendered the eye exceedingly hypermetropic, and has destroyed the power of accommodation. The patient will therefore require two pairs of convex spectacles for the purposes of distinct vision—the one to render the eye emmetropic, which will enable him to see all distant objects clearly, and the other to render him myopic, so that he may be able to read small print, or to do fine work at 20 to 40 cm. from the eyes. The strength of the lenses required for these purposes is usually about 10 D and 14 D respectively; but this will of course vary with the refraction of the eye. See Refraction.

The use of the spectacles should be gradually acquired, commencing with about half an hour's practice daily.

The slight pain arising from the operation usually ceases in

the course of a few hours; its disappearance is always a favourable sign. On removing the dressings during the first few days succeeding the operation, the absence of pain in and around the eye, of any swelling of the lids, and of any muco-pus, is always a guarantee that the eye is progressing favourably. If the pain should reappear towards night, and become continuous so as to render the patient restless and uncomfortable, some sedative should be given, in order to procure sleep.

The occurrence of severe and increasing pain during the first few days after the operation is always an indication of some complication in the process of healing, and is sufficient to justify an immediate examination of the eye. The lids should be carefully separated, and the wound and other parts examined by means of focal illumination from the light of a single candle. We may thus find that the pain is simply due to accumulated tears, to an inverted lower lid, to the presence of eyelashes within the palpebral aperture, or to the commencement of inflammation.

Iritis is an extremely common complication of cataract extraction; if an iridectomy has formed part of the operation its effects are less injurious than in the old flap operation, where it was the cause of a large percentage of failures. The most usual time for it to come on is about the fifth day after the operation. Its presence is indicated by photophobia, œdema of the lids, pain, and chemosis; there is also copious lachrymation, but not muco-purulent discharge; the cornea may be clear, but the aqueous is turbid, and the iris somewhat changed in colour. In such a case a few leeches should be applied to the temple, 1 per cent. solution of atropine dropped into the eye three or four times daily, and the eye kept constantly warm by a large pad of cotton-wool over the closed eyelids. The extent of the damage the iritis may bring about will chiefly depend upon the amount of plastic exudation thrown out into the pupillary area; the amount of this exudation may be so great as to cause occlusion of the old pupil and of the new one formed by the iridectomy; the thick membrane thus established may also contract and draw the iris upwards towards the cicatrix, so as to diminish and displace the pupil. The inflammation may also extend to the rest of

the uveal tract, setting up cyclitis or choroiditis, which may lead to complete loss of vision.

Entanglement of the iris in the angles of the wound is not uncommon where iridectomy has been performed. It is indicated by the presence of black nodules in the wound; these are of variable magnitude, and may be so extensive as to impede union, and even to form small cysts within the cicatrix. The entangled iris may also cause serious trouble by dragging upon the wound during contraction; this, again, may retard the healing process, and is often the cause of *recurrent iritis*. It may further be the means of setting up plastic *irido-cyclitis* in the operated eye; and this, as we have seen (p. 189), may extend to the second eye, and so set up *sympathetic ophthalmitis*.

The means of preventing this entanglement of iris at the time of operation have already been pointed out (p. 334); sometimes, however, this condition supervenes on the second or third day. If a knuckle of iris does appear, and especially it it evinces a tendency to increase in size, and to cause irritation of the eye, an attempt must be made to remove the prolapsed portion. This must be seized with forceps, and cut off level with the globe by means of iris scissors. The eye must be kept closed with a light compress for at least a week after this, in order to favour the consolidation of the cicatrix. Should there be a recurrence of the prolapse after the operation, it can be lightly touched from time to time with nitrate of silver.

Suppuration is attended by violent and increasing pain in and around the eye, by swelling of the eyelids, chemosis, and a copious muco-purulent discharge. It may commence at any time during the first few days following the extraction. When the lids are separated, and the eye examined during the early stage, the ocular conjunctiva is found to be distended with serum, the cornea is hazy, and the edges of the wound present a greyish-yellow appearance, indicating the formation of pus. Unless this process can be immediately checked, it will extend to the whole of the cornea, to the tunica vasculosa, and to the vitreous, thus constituting severe panophthalmitis, which must terminate in the destruction of the globe. No time must, therefore, be lost in endeavouring to reduce the inflammation. The eyelids should be widely separated and the discharge well

washed away with warm water four or five times daily; after each ablution the outsides of the eyelids and surrounding parts should be well fomented with hot water for at least an hour; between the fomentations the lids should be closed, and compressed with a disc of linen, layers of absorbent cotton-wool, and a bandage. Good nourishing diet, port-wine or brandy, quinine or bark and ammonia, should be given internally, with opiates if necessary. By these means the affection may take on a less destructive form, and may occasionally be arrested before total destruction of the eye has taken place.

Intra-ocular hæmorrhage from the choroidal or retinal vessels may come on immediately or shortly after the operation. Its advent is marked by severe pain; the globe is seen to be filled with blood, which escapes through the wound and oozes through the dressings. Such an eye is sure to be lost, and may require immediate excision on account of the pain and the bleeding.

Spasmodic entropion is a troublesome complication which is apt to come on a few days after the operation. The lax state of the tissues acts as a predisposing condition, while the operation-wound, and possibly the compressing bandage, excite contraction of the orbicularis muscle. Unless this condition is quickly remedied, the irritation set up by the inverted lashes of the lower lid brushing against the cornea is very likely to lead to loss of the eye.

Treatment.—Sometimes it is sufficient to substitute a large shade for the bandage; if this is ineffectual or undesirable, the lid should be drawn down, and the face just below the eye well covered with a film of contractile collodion. If this fails—and it seldom does if properly applied—a fold of skin must be at once excised, as described on p. 25.

Cystoid degeneration of the cicatrix may occur after the peripheral operation with iridectomy. The iris is usually more or less entangled in the wound. It is usually due to a glaucomatous condition of the eye.

Opaque capsule. Secondary pupillary membrane.

If the anterior layer of the capsule of the lens has been properly lacerated, a large triangular gap generally remains; sometimes, however, owing either to the laceration having been

insufficient, or to the capsule floating back over the pupil, a layer is left which interferes with vision; sometimes the capsule is so transparent that it can only be seen by very careful focal illumination or by the use of the ophthalmoscope with a + 20 D lens; but even in these cases it causes considerable interference with vision, probably because it is always slightly wrinkled. In other cases the capsule forms an opaque membrane, which can be distinctly seen with the naked eye. Occasionally, a pupil which was quite clear at the time of the operation and some weeks later subsequently presents a capsular opacity; in such cases it is probably always the anterior capsule that is in fault.

The membranes which form in the pupil as a consequence of iritis are of much more serious importance. They are generally thick and tough; they adhere by their margins to the iris, and by their contraction tend to narrow the area of the pupil.

Treatment.—No operative measures must be had recourse to until all active signs of inflammation have subsided.

The fine membranous opacities formed of capsule only can be readily torn through with cataract needles; for this purpose two needles should always be used, and the opening made by tearing from the centre. When it was the custom only to employ a single needle, some traction was necessarily made upon the ciliary attachment of the capsule, and, as a consequence of this, inflammatory symptoms frequently followed. To Sir William Bowman is due the credit of having suggested the simple expedient of using two needles, and thus avoiding this risk.

For the tougher membranes formed by lymph, or lymph and capsule, needling is not sufficient; in the first place, it is difficult in such a case, even with two needles, to avoid making some traction, and if inflammatory symptoms follow, the opening made generally gets closed by fresh lymph. By far the most effectual proceeding is to divide the membrane and the iris with scissors. This operation is called *iridotomy*, and is described on p. 209.

Dislocation of the crystalline lens may be congenital, spontaneous, or traumatic. *When congenital* it is due to irregular or imperfect closure of the choroidal fissure, and to deficient

formation of the suspensory ligament; the luxation is usually partial, in the upward and outward direction, and generally occurs in both eyes. *When spontaneous*, it is usually the result of pathological degeneration of the vitreous humour, and of the suspensory ligament. It is more commonly found amongst diseases in which these structures are known to be affected, as in sparkling synchisis, high degrees of myopia, staphyloma of the ciliary region, &c. *When traumatic*, it is usually the result of a contusion of the globe, which has caused rupture of the suspensory ligament.

The symptoms vary with the extent of the displacement.

In partial dislocation, by using the ophthalmoscope mirror the edge of the lens can be seen as a narrow dark line, slightly curved, crossing the peripheral part of the pupil. The appearance presented by the lens margin is quite unmistakable, and is diagnostic of dislocation of the lens, as, even in extreme dilatation of the pupil, it can never be seen when the lens is *in situ* (*vide* figs. 1 and 2, opposite p. 306). With focal illumination (p. 93) the lens can often be distinguished by a sort of greyish opalescence. When the displacement is such that the edge of the lens extends to the visual field, the symptoms are more numerous and pronounced. The surface of the iris is seen to be irregular, one part being more or less bulged forwards towards the cornea, whilst the remainder is depressed; this depressed portion may also be tremulous when the eye is moved. A tremulous iris (*iridodonesis*) is always a sign of a dislocated lens, whether the displacement be partial or complete. Absence of the lens is not always attended with iridodonesis, as may be noted in some cases of cataract extraction. The patient often complains of monocular diplopia. The visual acuteness is also greatly impaired, the oblique position of the lens having produced irregular astigmatism, which cannot be corrected by spectacles. The power of accommodation is very defective. When the pupil is fully dilated with atropine it is often found that by using a stenopaïc disc the double vision of the eye is dispersed, and that the vision is different when the slit is held in front of the partly dislocated lens from that which is obtained when it is held in front of the part where the lens is absent; in the latter position the eye is found to be highly hyper-

metropic. On examining the fundus with the ophthalmoscope, either by the direct or indirect method, two images of the optic disc and retinal vessels are seen; this phenomenon, as well as that of the monocular diplopia, is explained by the fact that the rays passing through the lens and those passing outside it have different foci.

In complete dislocation the lens falls either backwards into the vitreous or forwards into the anterior chamber. *In dislocation into the vitreous*, this substance, being more liquid than normal, allows the lens to sink to the bottom of the chamber. In this new position it gradually becomes opaque; by focal illumination it may sometimes be seen, and with the ophthalmoscope it appears as a dark floating mass at the bottom of the cavity when the eye is moved. The iris, having lost the support of the lens, falls somewhat backwards, and undergoes a tremulous motion when the eye is moved. The refractive condition of the eye is the same here as it is after cataract extraction.

In dislocation into the anterior chamber the lens in its capsule passes forwards through the pupil and becomes wedged between the iris and the back of the cornea. The appearance presented by the transparent lens in the anterior chamber is that of a drop of oil. The iris is pushed backwards, the pupil somewhat dilated; the refraction is myopic and the power of accommodation abolished. The lens may remain for some time in the anterior chamber without becoming opaque, and without causing pain; as a rule, however, it gradually becomes opaque, is attended with pain in and around the eye, and with more or less severe plastic inflammation of the iris.

When dislocation arises from an injury it is frequently accompanied by other lesions, such as rupture of the choroid and of the sclerotic; hæmorrhage may also take place either into the fundus, or into the anterior chamber, or both. Sometimes the lens escapes from the globe altogether through a wound in the sclerotic, and may be discovered beneath the ocular conjunctiva.

Treatment.—1. *When the luxation is partial* the treatment which should be adopted will depend on the amount of displacement and the interference with vision. When vision is not

much impaired, and the lens always remains in the same position, no treatment is advisable. These partial luxations, however, often become complete, the lens falling forwards into the anterior chamber or backwards into the vitreous.

When the displaced lens is transparent and its position permanent, but vision is seriously interfered with, some improvement may sometimes be obtained by making an artificial pupil in the direction towards which the lens is displaced; the results, however, are uncertain, and apt to be disappointing.

When the lens is opaque, and in a young subject, an attempt may be made to get rid of it by needling; but in a person over thirty-five it had better be extracted by the method of Graefe (p. 327).

2. *When the dislocation is complete* the lens is useless, and its presence is liable to cause an attack of glaucoma; hence its removal should be undertaken when this can be done without much risk. The removal of the lens is especially indicated in cases in which inflammatory symptoms have already appeared. Unfortunately, the removal of the lens from the vitreous involves so great a loss of that fluid, while the difficulty in extracting the lens is so great, that the operation is attended with great difficulty; an attempt, however, should be made to remove it by means of a scoop after the ordinary incision and iridectomy. If the lens cannot be delivered, or if the vitreous is all lost during the operation, it is better to eviscerate the globe (p. 123) at once, and so save the patient prolonged suffering and risk of sympathetic trouble.

When the lens lies in the anterior chamber it may be removed either by needling and solution or by linear extraction; the former methods are only adapted for children. It may be necessary to remove the capsule later; this can be done by seizing it with fine forceps, introduced through a small wound.

In performing linear extraction in these cases, it should be remembered that there is usually no separation between the aqueous and vitreous. One serious difficulty of the operation is the liability of the lens to slip back into the vitreous chamber; hence it is generally desirable to have the pupil contracted by eserine, and to fix the lens, by a needle passed through the cornea, while making the incision.

CHAPTER XII.

ON THE VITREOUS HUMOUR.

The vitreous body or humour is the transparent jelly-like substance which occupies the whole of that part of the globe which lies behind the lens and its suspensory ligament. The crystalline lens rests in a depression on its anterior surface, and the attachment of the vitreous to the posterior capsule is firmer than elsewhere. Traversing the vitreous, from the optic nerve to the middle of the posterior capsule, is a canal of about 2 mm. diameter—the hyaloid canal. The consistence of the vitreous gradually becomes less firm as age advances; in adult life it is a viscid fluid, somewhat more tenacious than the uncoagulated white of egg. Its index of refraction is 1·337, and therefore identical with that of the aqueous humour.

Structure.—When hardened in chromic acid, or by freezing, the vitreous shows a tendency to split into concentric layers in its peripheral portions, while the central part shows a less marked radial striation. The lamellæ thus formed do not, however, as far as is known, correspond with any structural arrangement of the solid constituents, although it was formerly thought that such was the case. In the recent state we find a perfectly clear homogeneous matrix containing a few characteristic vitreous cells; these are of a roundish shape, somewhat larger than white blood-corpuscles, and contain one, two, or three perfectly transparent vesicles which nearly fill up the cavity. In the peripheral portions of the vitreous, stellate and fusiform cells are also found, which contain similar round transparent vesicles. The outline of the cells can be made more apparent if a portion of recent vitreous is stained in a weak

solution of logwood. If examined on the warm stage these vitreous cells are found to exhibit amœbiform movements.

Muscæ volitantes.—Under ordinary conditions the cells which float in the vitreous do not give rise to any visual sensation, although shadows must be thrown by them upon the retina. This is probably because, in the first place, the mind is accustomed to disregard them; and, secondly, the shadows are much less defined than the images of external objects. If, however, the light enter the eye in an unaccustomed manner, as when a strongly diverging pencil of rays is employed, as is the case in looking through a pin-hole aperture held close to the eye, they become visible, especially if the eye be directed to a large white surface, such as a white cloud, so that there are no other retinal images with which to compare them. Occasionally, owing either to hyperæsthesia of the retina, or to an error of refraction which impairs the definition of the retinal images of all objects, the shadows of the vitreous cells become visible by ordinary light, and then constitute the troublesome symptom known as muscæ volitantes. In this condition the vision is unimpaired, but the patient is often much alarmed by the muscæ, which he looks upon as an indication of impending blindness. In reality they are of no importance whatever, except in so far as they indicate the necessity of examining for any errors of refraction, and improving the general condition.

Opacities in the vitreous may be floating or fixed. The free opacities are usually multiple and of small size, while the fixed, which are less common, are more often single, and assume the form of a membrane. Both forms are usually due to the exudation of inflammatory material, and are generally secondary to disease of the ciliary body or choroid. Cases, however, are frequently seen in which no cause whatever can be found for the opacities.

In order to ascertain if there are any opacities in the vitreous the plane mirror should be employed; if this be held at a distance of 8 or 10 inches from the eye, and the patient move the latter successively in different directions, any opacities in the vitreous, unless they are extremely minute, will come into view; if not seen by this method the mirror should be held quite close to the eye, and convex lenses of gradually increasing strength

be placed behind it, so that different parts of the vitreous are successively brought into view, from the deeper to the more superficial layers. If the examination be conducted in this manner, the presence of vitreous opacities can hardly be overlooked.

Floating opacities.—These are usually of very small size, but occasionally there are mixed with the smaller ones a few of larger size, which are probably formed by their coalescence; the latter always appear black when viewed with the ophthalmoscope, because they intercept the light reflected from the fundus; but if, as occasionally happens, an opacity is sufficiently far forwards to be seen by focal illumination, it appears white or greyish.

The fixed membranous opacities usually present sufficient surface to reflect light thrown into the eye, and so appear white; they are much rarer than the small floating opacities, of which they are probably in many instances a further development. Occasionally vessels can be seen running on them for a short distance.

Opacities of the vitreous are met with in the following conditions. *In myopia of high degree complicated with posterior sclero-choroiditis* we frequently find flocculi floating about in the unnaturally fluid vitreous. They are usually few in number; as a rule they do not interfere greatly with vision, and need not give rise to much anxiety; but should they be numerous and the vision much impaired, a guarded prognosis must be given, as this condition may be the forerunner of detachment of the retina. *In choroiditis* where the pigmentary layer of the retina is thick, the appearance of numerous floating opacities in the vitreous is sometimes the only symptom of the inflammation. In severe choroiditis and cyclitis membranous opacities occasionally form, which completely prevent any reflex being obtained from the fundus. Syphilitic retino-choroiditis has already been mentioned (p. 181) as being accompanied by opacities in the vitreous.

Degenerative changes. — Abnormal fluidity. — Occasionally, in old persons, especially if they are myopic, the vitreous becomes unnaturally fluid without any other morbid change being apparent in it; unless there are floating opacities also, this condition cannot be diagnosed, but its presence may complicate the

operation of cataract extraction by predisposing to an escape of vitreous.

Synchysis scintillans is the term applied to a variety of softening of the vitreous, in which a number of brilliant floating particles are observed. When the ophthalmoscope is used they look like floating spheres or discs of gold moving in all directions. They are extremely numerous in the anterior layers of the vitreous. When the pupil is dilated they can be seen by the oblique focal illumination, as well as by the ophthalmoscope. On careful examination two kinds of particles may be seen: the one, small and white, composed of *tyrosin*; the other, larger and more lustrous, consisting of *cholesterin*. The vitreous is usually rendered so opaque by the existence of these bodies that no detail of the fundus beyond can be obtained. The affection is mostly observed in old people. It may exist for some time without causing great visual trouble.

Foreign bodies occasionally lodge in the vitreous, although more often they are either arrested in the lens, or pass right through the vitreous chamber. The crystalline lens also may be dislocated backwards, and so act as a foreign body. When penetrating the eye from without, the foreign body is usually surrounded in a few hours by cloudy opacity, which may become organised into a cyst-like casing; when thus encysted it may be tolerated for an indefinite period without pain, and even the vision may be to a great extent restored. As a rule, however, no such favourable condition is arrived at, but we find one of the following conditions: (1) Inflammation and abscess of the vitreous; (2) localised inflammation, followed by contraction of the vitreous and detachment of the retina, with final atrophy of the whole globe; (3) acute inflammation of the vitreous may spread to the surrounding parts, causing panophthalmitis; (4) the foreign body may not be fixed or encysted, but may remain for some time visible and movable in the vitreous cavity; and whilst in this condition it may bring on a glaucomatous attack in this eye, or it may produce sympathetic inflammation in that of the opposite side.

The treatment must vary with the position of the wound and the presence of other complications, such as hæmorrhage, wound of the lens, &c. The danger of sympathetic trouble in the other

eye is of such magnitude that it is imperative either to remove the offending particle, or to enucleate the eye containing it.

The electro-magnet.—When the foreign body consists of a portion of iron or steel, the electro-magnet is frequently found to be of great service in its removal from the vitreous cavity as well as from the crystalline lens, the iris, and other parts of the eye. The practical utility of this instrument has been amply proved in the practice of Snell,[1] Hirschberg, McHardy, Bradford, and others. The instrument (fig. 50) consists of a core of soft iron, around which is placed a coil of insulated copper wire; the whole being enclosed in an ebonite case. At one end are two screws to receive battery connections, at the other end the core of the magnet projects in such a manner that either of the nozzles represented in the figure can be screwed into it. The cases in which the electro-magnet has been employed most successfully are recent accidents, but several are recorded in which a good result was obtained even after a lapse of a considerable interval. In recent cases it will generally be well to introduce the point of the instrument through the original wound, but it will sometimes be advisable to make a fresh incision, as being more conveniently situated for reaching and removing the fragment; in the older cases a new puncture will be required.

If the particle be visible, either with the ophthalmoscope or by focal illumination, the needle of the electro-magnet may be advanced up to the chip, and the circuit completed when the point of the instrument is in close proximity to it. For diagnostic purposes, also, the electro-magnet is of service. For instance, if a body be detected, but its nature uncertain, and on the approach of the electro-magnet to the outside of the eye it is noticed to quiver or alter its position, its character is thus rendered evident. The electro-magnet may for this purpose be used without a needle attached, employing in this manner an instrument of considerable power. If a particle of iron or steel be present in the eye, the presence of the electro-magnet thus approximated to the globe will sometimes give a distinct sense of discomfort owing to the movement or attempted movement of the particle. A delicate suspended magnetic needle also, held

[1] See *The Electro-magnet in Ophthalmic Surgery*, by Simeon Snell. London, 1883.

over the eye, in some cases in which the presence of a foreign body in the interior of the globe is doubtful, by its movements sometimes affords aid in diagnosis. The contained particle should previously be magnetised by holding an electro-magnet in contact with the globe for a time.

When the object can be seen to occupy the floor of the fundus at some distance behind the lens, an attempt may be made to remove it by an incision through the sclerotic choroid and retina at the lowest part of the globe; after the incision, the foreign body may present in the wound, and can then be removed with forceps. When the particle is in the anterior part of the vitreous, near the lens, the latter had better be removed in the manner recommended for the extraction of cataract; the foreign body may then follow the lens in the direction of the wound, and so come within reach of the forceps.

Cysticercus is occasionally found in the vitreous in Germany, but in this country it is almost unknown. It is generally developed beneath the retina, and, after having perforated that membrane, projects into the vitreous. When the media are clear, the parasite can be seen with the ophthalmoscope as a bluish-white semi-transparent cyst; it moves about with the slightest deviation of the eye, and possesses certain undulating movements of its own. Hill Griffith gives the following description of the cases he had seen: 'In each case one saw with the ophthalmoscope a very large spherical bluish-white cyst, and springing from this the neck of the animal, like an alabaster pillar, surmounted by the head and suckers, which, with its slow, regular, and graceful movements, reminded one of an elephant's trunk, the whole appearance presenting a picture never to be forgotten.' Its presence is usually followed by loss of the eye, which becomes disorganised and atrophied.

Pseudo-glioma has been already referred to (p. 185).

Hæmorrhages into the vitreous are usually caused by injury, as a direct blow or wound of the eye, or by concussion propagated through the skull. Occasionally they are idiopathic, and then the extravasation is from the choroidal or retinal vessels.

Symptoms.—The hæmorrhages announce themselves by partial or total darkening of the field of vision; this may come

on gradually, or occur suddenly. The extravasations can usually be seen with the ophthalmoscope, and frequently also by the oblique focal illumination. Sometimes, however, the extravasated blood cannot be seen, neither can any red reflex be obtained; the pupil looks black both upon ophthalmoscopic examination and by oblique focal illumination. The presence of Sanson's images (see p. 314) will show that the opacity is behind the lens; besides, a cataract is rarely so black as to be mistaken for this condition.

The hæmorrhages may disappear in the course of a few weeks, but more frequently are followed by pigmented floating opacities.

CHAPTER XIII.

ON GLAUCOMA.

GLAUCOMA is the name given to the group of symptoms caused by an excess of intra-ocular tension. It is essentially a disease of advanced life, 70 per cent. of the cases occurring in those who are over fifty. A large proportion of glaucomatous eyes (50 to 75 per cent.) are found to be hypermetropic. When it occurs independently of any other affection of the eye, it is called *primary*; when it is caused by pre-existing eye-disease, it is known as *secondary* glaucoma.

Primary glaucoma occurs in every degree of severity, and varies exceedingly in its rate of progress; it may be so acute as to terminate in total blindness in the course of twenty-four hours, or so chronic as to go on for months, and even years, before arriving at this condition. It is, however, always progressive, unless checked by remedial measures.

The symptoms may be divided into:

1. Those which are premonitory.
2. Those which accompany the actual attack.

Premonitory symptoms are seldom wanting, although they are frequently unheeded by the patient until the true onset of the attack. One of the earliest is the rapid impairment of accommodation—rapidly increasing presbyopia. The patient has been unable to read small print (No. 0·5 Snellen) without spectacles of greater strength than should be required at his age (see Refraction), and has found it necessary to increase the strength of the latter perhaps several times in the course of a few months. All artificial lights, such as the gas or candle flame, have at times been surrounded by a halo of brightness,

or by coloured rainbow-like rings. In some cases the patient complains of cloudiness of sight, which he describes as 'fog,' or 'mist,' before the eyes. This is not always present, but comes and goes at intervals; it is more likely to supervene after prolonged use of the eyes, and is therefore more common at night than in the morning. Occasionally the patient may find himself in total darkness for several seconds from sudden failure of vision.

Of the symptoms which accompany the actual attack, the most important are:

1. Increased intra-ocular tension.
2. Cupping of the optic disc.
3. Limitation of the visual field.
4. Dilatation of the pupil.
5. Pain and other symptoms.

1. *Intra-ocular tension is always increased*; in fact, this symptom is pathognomonic of the disease. *In order to ascertain the degree of tension*, the patient should be directed to look towards the floor, whilst the head is retained erect; the upper part of the globe is thus brought well forward, so that it can be reached by the tips of the surgeon's two index fingers, and so examined by gentle pressure through the upper lid. Considerable practice in this palpation is necessary before the *tactus eruditus* can be acquired; the affected eye should be compared with the other, and with the normal eye of another person. The following method of indicating the amount of intra-ocular tension (Bowman) is now almost universally adopted:

T*n*, normal tension.
T+? tension probably increased.
T+1 ,, perceptibly increased.
T+2 ,, increased, but the globe can be dimpled.
T+3 ,, increased so much that the globe cannot be dimpled (stony hardness).
T−? ,, probably diminished.
T−1 ,, certainly diminished.
T−2 ,, much diminished.
T−3 ,, very much diminished (globe flaccid).

The increase of tension is almost in direct proportion to

the severity of the disease; in the most acute cases it is usually very high (T = +2 or +3); in the subacute forms it is less increased (T = +1 or +2); and in the chronic varieties it may be only slightly augmented (T = +?+1 or +2).

2. *Cupping of the optic disc* is not present in the earlier stage of glaucoma, but is always found where increased intra-ocular tension has existed for some time. The depth of the cup is very variable; it is more marked in persons under fifty than in those above that age. Its floor presents a bluish-white appearance; this is most pronounced in advanced cases.

The cupping can be best seen by the direct method of ophthalmoscopic examination; but atropine must on no account be used to dilate the pupil, as this invariably aggravates the symptoms. Examined in this way, the cupped disc presents the appearance represented in figs. 1 and 2 on the opposite page. Fig. 1 is the condition seen when the vessels on the fundus are in focus. The vessels at the bottom of the cup are blurred and indistinct, for they are on a posterior plane and consequently out of focus. There appears to be a loss of continuity in the vessels at the margin of the disc; this is due to the vessels being hidden under the shelf of the excavation, around which they curve to reach the level of the fundus (see fig. 113). In order to bring the disc or bottom of the cup into view, it will be necessary to interpose one of the concave lenses of the ophthalmoscope, the strength of the lens thus required to bring the lamina cribrosa into focus being proportionate to the depth of the cup (see fig. 2). In fact, we have only to allow 0·3 mm. for each dioptre of the lens used, in order to obtain an approximate estimate of this. Thus, suppose the edge of the disc and the vessels there to be in focus without any lens being interposed between the two eyes, and that a lens of 4 D is required to bring the lamina cribrosa into focus, then (0·3 × 4 = 1·2) the approximate depth of the cup will be 1·2 mm. If the head be moved from side to side, the bottom of the cup being farther away appears to move in the same direction as the observer's head; this parallax or change in the relative positions of the floor and edge of the cup is quite diagnostic.

The parallax can also be seen by the *indirect method*; in this case, if the lens which is used by the observer be moved through

Plate XVI.

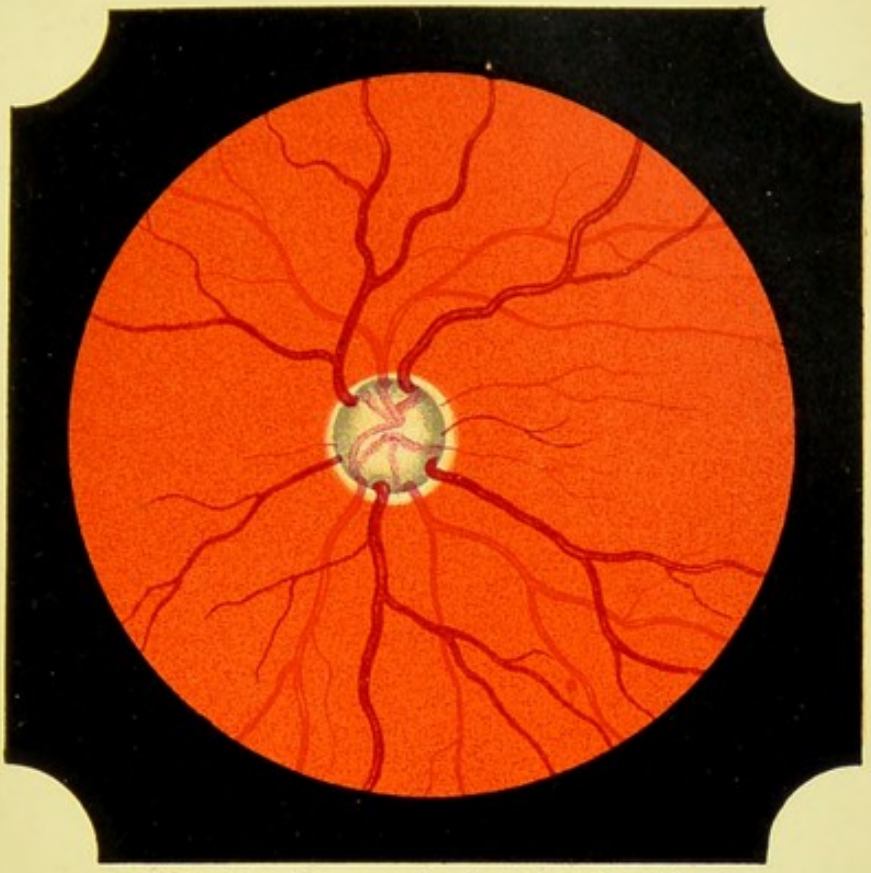


Fig. 1.—Deep Glaucoma Cupping (*edge of disc in focus*).

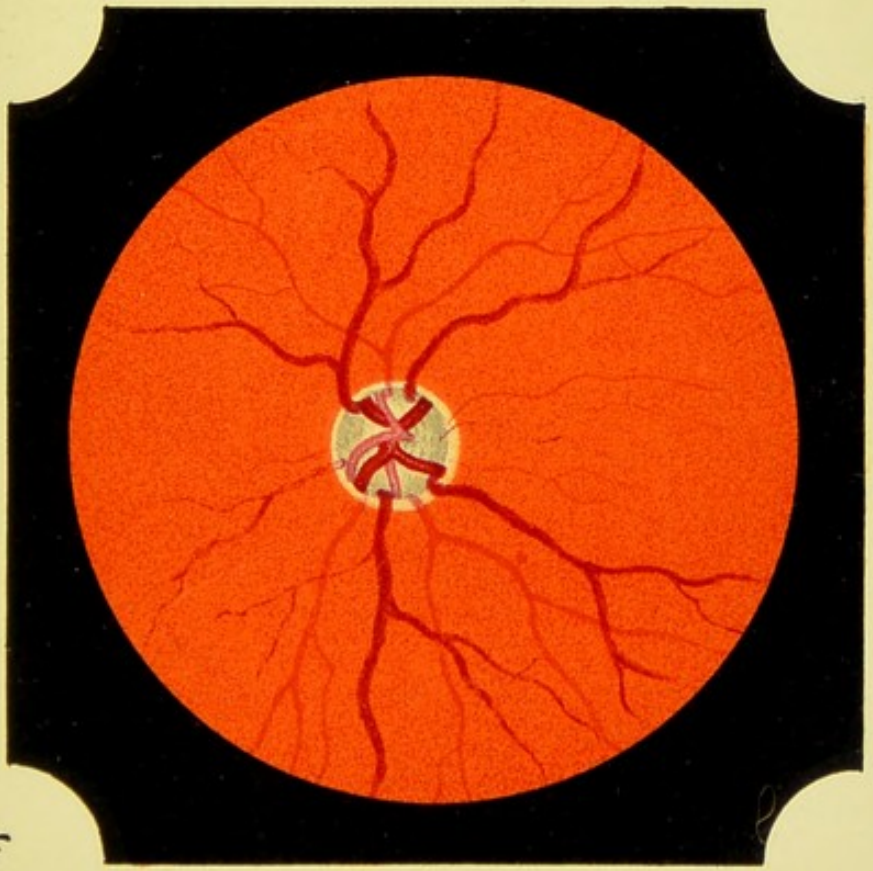


Fig. 2.—The same (*bottom of excavation in focus*).

Danielsson & Co., Chromolith.

a small space in front of the eye, the images of the vessels at the edge of the cup, and those of the vessels at the bottom of the cup, appear to change their relative positions; those of the former seem to move more quickly than those of the latter. This phenomenon is easily explained. In fig. 109, let o be the position of the vessel at the edge of the disc, and *o* that of a vessel at its bottom. Let I and *i* be the respective images of these vessels. Then the distance L I is greater than L *i*. If the lens be moved from L to L′, the image I′, being farther from the centre L′ than the image *i*′, will have to describe a greater

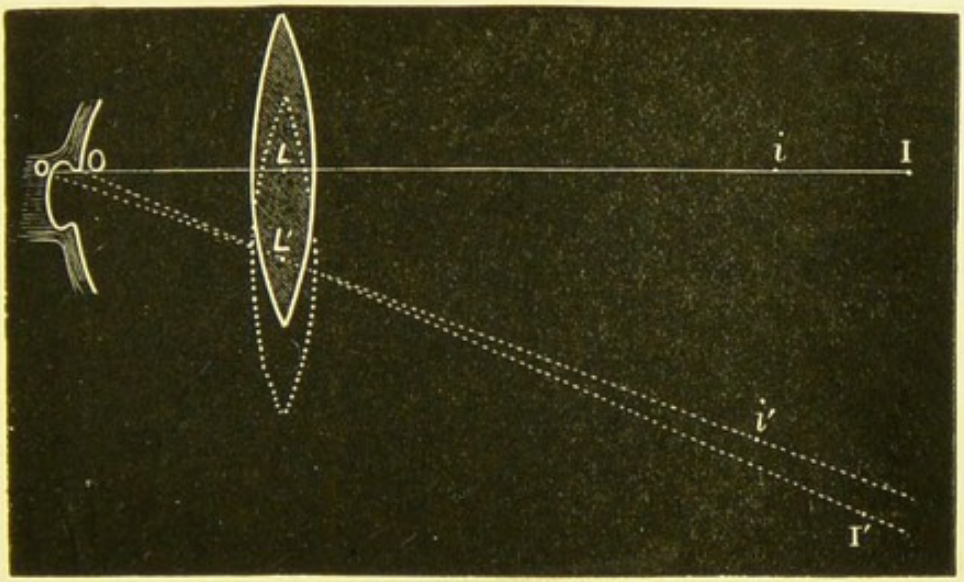


FIG. 109.—Optical Parallax.

space in the same time, and so I′ will be displaced more quickly than *i*′.

It is important to distinguish between the cupping of the optic disc which is due to increased intra-ocular pressure, and the physiological cupping already described on p. 227. By comparing fig. 1, opposite p. 227, with fig. 1, opposite p. 356, it will be seen that the physiological excavation only occupies a part of the area of the disc, whilst in glaucoma the whole disc is depressed.

Pulsation of the veins of the optic disc is always produced by increased tension, but, as it is very frequently present in healthy eyes, it is of little value as a symptom unless it can be proved that it did not previously exist. *Arterial pulsation* at the optic disc is occasionally seen, and when present is an important diagnostic sign. It is 'the expression of the contention between

the pressures in the arteries and in the ocular chambers, and the alternate supremacy of each' (Priestley Smith). With the exceptions mentioned on p. 224, it is always due to increased intra-ocular tension or to aortic regurgitation. It may be present before the onset of an acute attack, and at any stage in the course of chronic glaucoma.

3. *Contraction of the field of vision* is always present in glaucoma. The field for white first commences to contract on the inner part, and then over the upper and lower portions of the periphery; from these inner, upper, and lower portions the obliteration gradually proceeds towards the point of fixation,

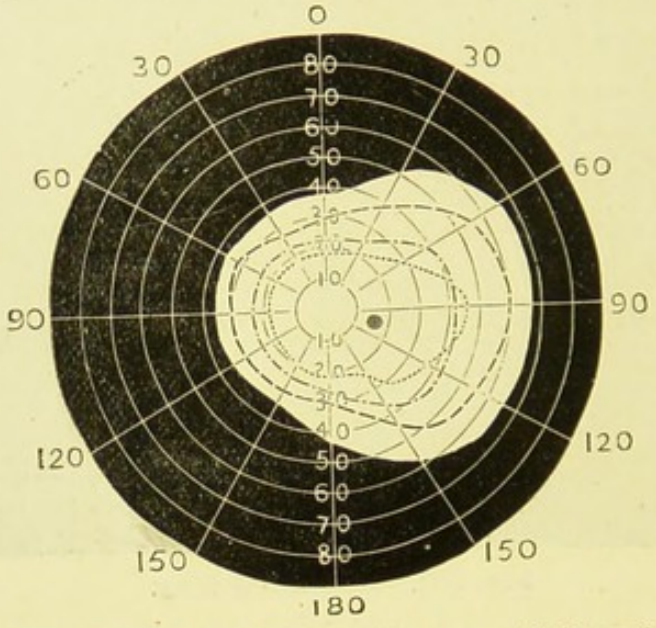


FIG. 110.—Visual Field in Glaucoma (right eye).
——— Blue. — - — - — Red. ..... Green.

which is ultimately destroyed, leaving only a contracted space in the outer part of the field in which vision still remains, although its acuity is necessarily much diminished.

It is an interesting fact, and one which is almost peculiar to glaucoma, that the limits of vision for colours follow the same kind of contraction as those for white (see Perimetry). Fig. 110 is a chart showing the visual field for white, blue, red, and green respectively, which was taken from a case of moderately advanced primary glaucoma. On comparing this with the normal visual field (fig. 77) it will be seen that all the areas for colours are contracted almost concentrically with that for white. So long as the central part of the field of vision—that is,

the part which corresponds to the yellow spot region of the retina—is not encroached upon, the patient may enjoy very good central vision both for white and for colours; he will, however, be unable to perceive other objects than those towards which his eye is directed; his vision is similar to that of a person looking through a tube. After the obliteration has passed the central region the vision becomes very defective, and finally is lost altogether.

4. *Dilatation of the pupil.*—In the *early stage* of primary glaucoma the pupil is always somewhat dilated; it is usually oval, and is moderately active. As the disease advances, the dilatation becomes greater, the activity is lost, the periphery of the iris adheres to the back of the cornea near the circumference of the latter. In very advanced cases the edge of the pupil forsakes its normal position against the capsule of the lens and becomes everted (ectropion iridis), so that a ring of brown pigment (uvea) is now seen to encircle the pupil in front. Finally, the iris becomes reduced to a narrow band of atrophied tissue.

5. Other important symptoms present themselves in glaucoma, but are less constant than those just mentioned.

Pain is sometimes a premonitory symptom. The actual onset of acute glaucoma is nearly always marked by intense pain in the eye and in surrounding parts, as the side of the nose, the temple, and the back of the head. The sudden appearance and extreme violence of the pain are important features in acute cases. Similar but less severe pain is sometimes present in subacute glaucoma, and occasionally in the chronic forms; but the majority of the last are free from this symptom.

Inflammatory symptoms are always present in the acute and subacute forms, but are absent in chronic glaucoma. In the most acute cases there is intense congestion of the circumcorneal zone of vessels, and often of the whole conjunctiva; there may be considerable chemosis of the ocular conjunctiva, and œdema of the eyelids. The iris loses its brilliancy, the aqueous and vitreous humours become turbid, and the cornea may be steamy. In subacute cases there is dusky redness of the vessels in the circumcorneal zone.

Shallowness of the anterior chamber is frequently found in cases of increased tension, but it is not a constant symptom;

the iris appears to be pushed forwards by advancement of the lens. In acute and subacute cases this forward bulging of the iris and lens is sometimes so pronounced that these structures appear to be in actual contact with the back of the cornea.

Impaired sensation of the cornea is a common symptom. When the tension is greatly increased, and especially where it has been of long duration, the cornea may be touched without exciting reflex contraction of the orbicularis, and without discomfort to the patient.

Opacities of the media are nearly always present in the acute and subacute, but are rare in the chronic forms of glaucoma. The cornea often becomes dull and 'steamy' in appearance, and small transparent vesicles may appear; the aqueous is turbid, and may contain small hæmorrhages; the vitreous frequently presents floating opacities. In old-standing cases the lens becomes opaque.

From what has been said of the symptoms of primary glaucoma it will be evident that an extensive range of cases is met with, and that, according to the nature of their prominent symptoms, they may be conveniently divided into three or four groups—viz. *the acute*, *the subacute*, *the chronic*, and *the hæmorrhagic*. The first three differ rather in degree than in kind, for intermediate forms occur, and a case belonging to one group may at any time assume the characters of the other. *The hæmorrhagic*, however, presents marked differences in its cause, and in the effect of treatment.

In acute cases the actual attack is generally ushered in by severe pain in and around the eye, often extending over the whole side of the head; vomiting is not unfrequently present, and this, with the pain in the head, may cause the local trouble to be overlooked. The conjunctiva is usually intensely injected and covered by large tortuous veins. The pupil is inactive, semi-dilated, and oval. The cornea and media are always turbid; so that the iris looks muddy and the fundus cannot be seen. Tension is greatly increased, and vision becomes rapidly impaired, so that in the worst cases (*glaucoma fulminans*) total blindness may ensue in twenty-four hours or less.

The subacute cases resemble in many respects those just described, but the premonitory symptoms extend over a longer

time, and those which mark the actual onset of the attack are less severe. The injection of the conjunctiva in this case is often confined to the circumcorneal zone, a fact which, combined with the immobility of the pupil, not unfrequently leads to a diagnosis of *iritis*—a mistake which may have most disastrous consequences, for, while atropine does good in iritis, it invariably does harm in primary glaucoma.

Chronic glaucoma differs from the preceding forms in the absence of conjunctival injection, and of opacities in the media. The absence of inflammatory symptoms led to these cases being formerly classed as *simple* or *non-inflammatory glaucoma*, but the distinction is probably not a sound one. Cases of chronic glaucoma often extend over many years, there being very slight increase of tension, but progressive failure of vision, with contraction of the visual field, cupping of the optic nerve and atrophy of its fibres.

Hæmorrhagic glaucoma is characterised by hæmorrhages from the retinal vessels in addition to the other symptoms of glaucoma.

When the media will allow of ophthalmoscopic examination, it is found that these hæmorrhages do not materially differ from those of other diseases; they appear in dark red, somewhat elongated patches, running in the direction of the retinal vessels, which they sometimes render obscure; the veins appear dilated and tortuous, the arteries are of more normal calibre; the optic disc is hazy and congested.

When retinal hæmorrhages exist, the other symptoms of glaucoma are less evident than in ordinary cases.

The tension is sometimes only slightly augmented. The visual field does not present the typical concentric limitation, but contains various irregular blind spots (scotomata) corresponding to the positions of the blood-extravasations; and should these be situated near the yellow spot region, the central vision will be destroyed. Sooner or later, however, all doubt as to the nature of the case is dispelled by the onset of markedly increased tension, and of violent pains in and around the eye. In this variety operative treatment is very undesirable, as any sudden diminution of tension, such as takes place in performing an iridectomy, is liable to be followed by fresh hæmorrhage,

often necessitating immediate enucleation. Should the pain, however, be so great as to demand some operative interference, sclerotomy would alone be justifiable.

Primary glaucoma usually attacks both eyes, but rarely at the same time; the affection of the second eye may set in at any time from a few hours to several years after the first.

Pathology.—As we have already seen (p. 160), the intra-ocular fluid is mainly secreted by the ciliary processes, although a small portion may be given off by the iris. Part of this fluid passes directly into the aqueous chamber; another portion passes into the vitreous chamber, and from the vitreous chamber through the suspensory ligament into the posterior part of the aqueous chamber. *The aqueous humour* thus formed flows forward from behind the iris, mainly through the aperture of the pupil, but a portion of it passes through the tissues at the periphery of the iris; having thus reached the anterior part of the aqueous chamber, it flows between the fibres of the ligamentum pectinatum at the angle of the anterior chamber (iritic angle) and reaches the canal of Schlemm; from this it passes into the venous plexus, situated in the vicinity of the canal; it either enters directly into these veins by means of valvular apertures, and so enters the blood-current, or it passes into the perivascular lymph spaces surrounding the veins, and is carried by these to the capsule of Tenon. The increased tension of glaucoma is undoubtedly due to an excess of this fluid within the globe, but ophthalmologists are somewhat at variance as to the exact cause of this phenomenon.

Priestley Smith believes[1] that the comparatively large size of the lens in advanced life (see p. 303) accounts for the special liability of elderly people to primary glaucoma. He found by experiment that if the vitreous chamber be overfilled with fluid, so that the lens and suspensory ligament move slightly forwards, the ciliary processes are pressed against the base of the iris, and this, in turn, against the cornea, so that the filtration channels at the angle of the anterior chamber are shut up in a manner closely resembling what is found in the early stage of primary glaucoma. He is of opinion that primary

[1] *Glaucoma.* London, 1879.

glaucoma is the consequence of a shutting up of the angle of the anterior chamber, arising precisely in this way. In the normal state of the eye the waste fluid of the vitreous body passes forwards through the suspensory ligament to mingle with the aqueous fluid; but in glaucoma this escape of the vitreous fluid appears to be checked by closing up the space between the ciliary body and the lens, and so the vitreous chamber gets overfilled. The *immediate* cause of the obstruction appears in most cases to be a swelling up of the ciliary processes, but it is obvious that the large size of the senile lens will act as a *predisposing* cause of glaucoma wherever such swelling occurs. This opinion as to the participation of the lens is supported by the fact that swelling of the lens as the result of injury is very apt to induce glaucoma in elderly people, in whom the lens is already of large size, and less so in young people, in whom it is small. It is, however, insufficient to account for certain forms of glaucoma, such as sometimes occur in eyes from which the lens has been removed, and in eyes where the lens has been dislocated backwards.

Dr. Brailey[1] believes glaucoma to be primarily due to a vascular change; he considers that before the development of the increased tension there is always inflammation of the ciliary body, iris, and optic nerve; that this is most pronounced in the ciliary body, especially in and around its muscular fibres; that the inflamed condition gives rise in the first instance to hypersecretion of fluid from the ciliary body and iris; that the enlargement of the ciliary folds, due to their vascular turgescence, causes the advancement of the periphery of the iris towards the cornea, by which the outflow of fluid from the globe through the angle of the aqueous chamber and the canal of Schlemm is impeded.

Weber[2] does not believe in the theory of hypersecretion of fluid, but in a diminished outflow. He does not consider that the hindrance to the outflow is limited to the iritic angle of the anterior chamber, but that impediments may exist in the vitreous, in the suspensory ligament, the anterior chamber, the canal of Schlemm, or in the superficial layers of the sclerotic. He also

[1] *Lond. Ophth. Hosp. Reports*, vol. x. part ii.
[2] *Trans. Int. Med. Congress*, vol. iii. 1881.

is of opinion that a higher 'condition of albuminosity' of the intra-ocular fluid may tend to prevent its outflow.

Whatever may be the *initial cause* of primary glaucoma, whether from (i.) hypersecretion of the inflamed ciliary body, (ii.) impeded outflow caused by pressure of the enlarged ciliary body upon the periphery of iris, (iii.) impeded outflow from the vitreous chamber by enlargement of the lens, or from all these causes combined, there are certain pathological conditions which are pretty constantly found in glaucomatous eyes. These will now be considered.

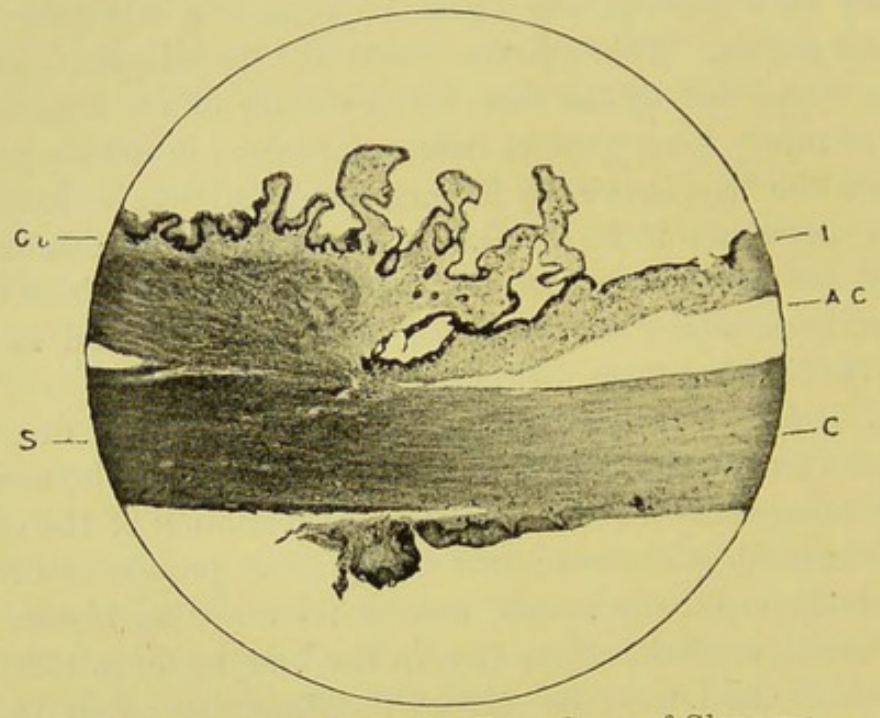


FIG. 111.—Ciliary Region in Early Stage of Glaucoma.
(Photomicrograph × 75.)

Ci, ciliary body; S, sclerotic; C, cornea; A C, anterior chamber with blocked iritic angle (the iris has become detached from the cornea at the iritic angle in the preparation); I, iris.

The ciliary body.—In the early stage there is always inflammation of the ciliary muscle, and enlargement of the ciliary folds (cyclitis). This condition of capillary distension of the ciliary body is believed by Dr. Brailey to cause increased secretion, which may of itself be sufficient to cause glaucomatous tension. Its appearance at this early stage is very similar to that of serous iritis. It differs from that affection in becoming rapidly atrophic, the atrophy being accompanied by great dilatation of the blood-vessels. *In the advanced stage* of primary glaucoma the ciliary body is always found to be atrophied (see

fig. 112); not only the muscle, but the ciliary folds, are found to be shrunken and the vessels widely dilated. In old people this atrophy is accompanied by the formation of dense connective tissue, whilst in the more rare attacks in young people the part becomes stretched, owing to the elasticity of the tissues, thus forming a general bulging of the anterior part of the eye, and giving rise to the condition known as *buphthalmos*.

The iris is also slightly inflamed, and the pupil somewhat

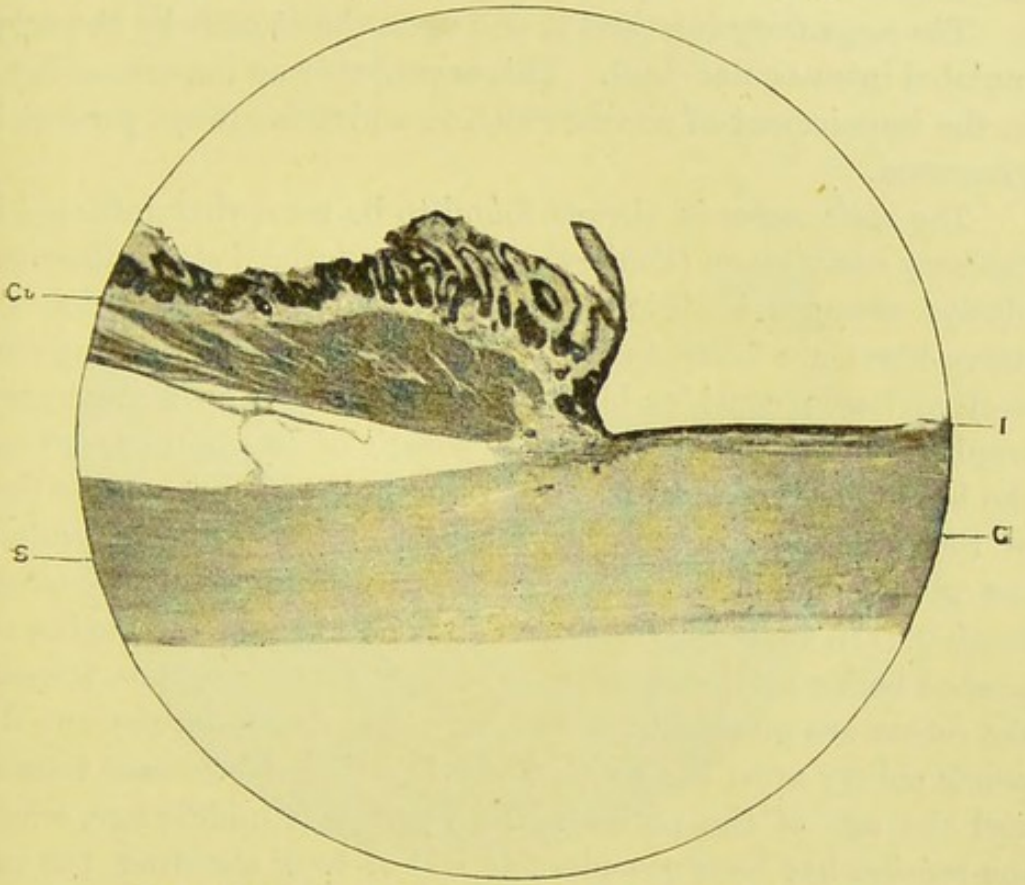


FIG. 112.—Ciliary Region in Late Stage of Glaucoma.
(Photomicrograph × 100.)
Ci, ciliary body; S, sclerotic; I, atrophied iris adherent to C, cornea, no anterior chamber.

dilated and sluggish in the *early stage*. Its periphery is approximated to the back of the cornea at the iritic angle so as to diminish the size of that outlet (fig. 111); the fibres of the ligamentum pectinatum as they pass from Descemet's membrane to the base of the iris are found to be swollen by hypernucleation of their epithelioid covering, and, by being thus increased in calibre, the spaces between them (spaces of Fontana) are considerably diminished, thus forming a further obstruction to the outflow of the fluid from the anterior chamber to the canal of

Schlemm. In the *advanced stage* the periphery of the iris is found to be in actual contact with the cornea, and adherent to it (see fig. 112), so that the iritic angle is more or less completely blocked. Under these circumstances the edges of the pupil are sometimes everted, and the pupillary margin of the iris no longer rests upon the capsule of the lens. Finally, the iris may become atrophied and reduced to a mere band of slate-coloured tissue around the widely dilated pupil.

The suspensory ligament is put upon the stretch by the accumulated intra-ocular fluid. This is probably an important factor in the impairment of accommodation which is always present in glaucoma.

The optic nerve is always found to be somewhat inflamed in the very early stage (Brailey). In the *advanced stages* there are always changes in this structure. On transverse section the nerve-fibres are found to be shrunken, and the intervening connective tissue considerably hypertrophied. The same hypertrophy is found to affect the pial sheath of the optic nerve and the lamina cribrosa. This latter structure, which forms the floor of the optic disc, is the weakest part of the fibrous capsule of the globe, and is therefore the first to yield to glaucomatous tension. *In cupping of the optic disc* the fibres of the lamina are pushed backwards, and the nerve-fibres as they radiate towards the retina are pressed back with it. The depth of the cup depends chiefly upon the amount and duration of increased tension and the age of the patient. In a person of middle age, where the tension has been considerable and of long standing, the cup is generally deep with overhanging edges, but in an older person (over sixty) it is less deep, owing to the unyielding nature of the fibrous tissue.

Fig. 113 is a photomicrograph of the optic disc as seen in chronic glaucoma upon microscopic examination.

The choroid.—It was formerly considered (Graefe) that choroiditis serosa was one of the chief causes of glaucoma, but it is found that this structure is not affected in the early stage, and only evinces a tendency to atrophy in the later period of glaucoma, when the optic disc is often seen surrounded by a ring of choroidal atrophy.

The retina suffers from prolonged pressure in several ways.

In the first place, the compression of so delicate a structure is alone sufficient to impair its function; then we have seen that the fibres of the optic nerve are compressed and atrophied at or near the optic disc, especially as they pass over the sharp knife-like margin of the scleral ring (see fig. 113); finally, the flow of arterial blood to the retina is impeded, and the efflux of venous blood is retarded. The want of arterial blood is probably the cause of the characteristic limitation of the visual field; the course of the vessels to the periphery being longer, and so

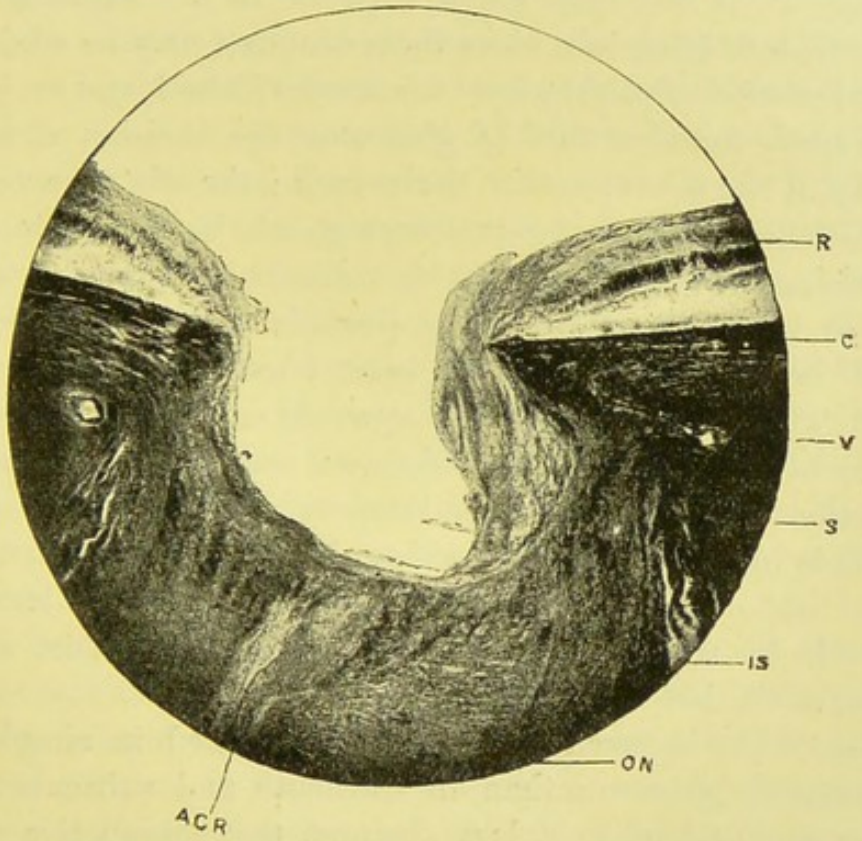


FIG. 113.—The Optic Disc in Glaucoma. (Photomicrograph × 75.)
ACR, arteria centralis retinæ; ON, optic nerve; IS, intersheath space; S, sclerotic; V, arterial circle around the disc; C, choroid; R, retina.

having greater resistance to overcome than those at the centre. The vessels of the retina are frequently found to be degenerated. The walls of the arteries are often thick, and present a hyaline appearance; sometimes aneurismal dilatations may be seen, and hæmorrhages are frequently found.

Treatment.—In the year 1856 Albrecht Graefe, having discovered that *iridectomy* was effectual in reducing intra-ocular tension, employed this operation in the treatment of glaucoma; his attempts in this direction were followed by the most brilliant

success. The operation of iridectomy has been and is almost universally adopted for this disease, and is the means of rescuing hundreds of persons from blindness every year.

Before the time of Graefe's discovery, glaucoma held a prominent place in the category of incurable diseases.

Since that time iridectomy has been universally practised, and has proved itself to be the best remedial measure at our disposal. Other operative measures, as sclerotomy and paracentesis of the aqueous and vitreous chambers, have been introduced, but have in no way been found superior to the original operation, although in certain cases their adoption may be advisable.

The method of performing iridectomy will be found on p. 155. When made for the relief of glaucoma, the incision should be entirely in the sclera, not in the cornea; the distance between the puncture and counter-puncture should be from 6 to 8 mm. In excising the portion of iris, care should be taken to cut it off as close to its ciliary border as possible. A large iridectomy should be made involving at least one-fifth of the iris. It should, when possible, be made upwards so that the upper eyelid may afterwards cover the coloboma, and so prevent spherical aberration. It often happens, however, that the upper part of the iris is in an atrophied condition, in which case the performance of iridectomy is not only more difficult but is less satisfactory in its results, so that it is desirable to select another portion of the iris for excision.

Iridectomy is much more easily performed in simple non-inflammatory glaucoma than in the acute and subacute kinds; the anterior chamber is less shallow, the conjunctiva is less injected, and there is no chemosis, the cornea is clear, and the iris uninflamed.

The best time for operation is during the early stage of the disease; whether the case be one of simple, subacute, or acute glaucoma, the earlier it is operated upon after the actual onset of the disease the greater are the probabilities of immediate and of permanent success. *In acute glaucoma* the danger in delaying an operation is so great that an eye may become so destroyed in the course of twenty-four hours as to render it quite blind and beyond possibility of recovery. Should it be found necessary to postpone operation for a limited period, the danger from

tension may be modified by the free use of eserine drops (F. 26) instilled every hour, combined with leeching and hot fomentations.

In subacute cases the same rule applies: eserine instillation should be commenced at once, and iridectomy performed at as early a date as possible.

In simple glaucoma (chronic) the immediate performance of the operation is less imperative, although, from what has been said, its beneficial results will be greater in recent than in old-standing cases.

It generally happens that patients who present themselves with acute or subacute glaucoma have previously been the subjects of the simple or chronic form of this disease, although they were possibly unaware of the fact. A careful inquiry into the history of such cases will generally elicit confirmatory evidence of this. In the treatment and prognosis, therefore, of *any* case, it behoves us to inquire carefully as to the particular stage at which the disease may have arrived, and to what extent the retina may have suffered from intra-ocular pressure; for whenever increase of tension has existed for any length of time, we find that atrophic changes have appeared in the optic disc and retina which cannot possibly be removed by reducing the tension of the eye.

The best results from iridectomy are obtained in the acute and subacute cases of recent date. Pain is speedily relieved, chemosis, haziness of the cornea, and of the other media, are quickly dispersed; vision is forthwith improved, and in the majority of cases the visual acuteness and the visual field after operation are restored to a condition nearly equal to that which existed before the onset of the inflammatory attack. This, of course, only applies to those cases which have been operated upon within a reasonable time after the onset of the attack. Exceptions, however, sometimes occur in which a well-performed iridectomy fails to reduce tension in a satisfactory manner. In such cases recourse must be had to sclerotomy or to a second iridectomy. In other exceptional cases it unfortunately happens that all operative interference fails to arrest the course of the disease, which steadily progresses to complete blindness.

In simple glaucoma little more can be effected by iridectomy

than a stoppage or retardation of the progress of the disease. The conditions of visual acuteness and visual field will remain about the same as before operation.

The instillation of eserine (F. 26) or **pilocarpine** (F. 27) is of great service in all cases where for any reason operative interference is postponed. The constant use of either of these drugs is, however, very irritating to the conjunctiva; and although the disease is kept somewhat in abeyance, it will nevertheless make such advances as to render iridectomy finally compulsory.

In hæmorrhagic glaucoma, when the condition of the media will admit of the detection of hæmorrhages in the retina, the vitreous, or the anterior chamber, iridectomy is contra-indicated. Owing to the diseased condition of the blood-vessels, an iridectomy is certain to aggravate the mischief, the sudden lowering of the intra-ocular pressure causing further hæmorrhage. The operation of sclerotomy, in which the diminution of tension is more gradual, has not so far been followed by these untoward results.

In very old people the probable duration of life must be considered; where the disease is of the mild and chronic form the *central* vision may continue fairly good until the end.

In advanced disease, where the vision is perhaps totally gone from one eye, and greatly impaired in the other, the iris is usually atrophied, and sclerotomy would be more easily performed than iridectomy, although but little benefit, beyond the relief of tension and consequent cessation of pain, could be expected.

Sclerotomy has of late years been extensively tried as a substitute for iridectomy in glaucoma; this is owing to the widespread conviction that the latter operation owes its efficacy to the incision in the sclerotic rather than to the excision of a portion of the iris. Various methods of performing sclerotomy are in use; the following plan, as recommended by De Wecker, is the one I usually adopt.

Operation.—A Graefe's linear knife (fig. 61, p. 202), or one of De Wecker's sclerotomes, is introduced into the sclerotic at 1 to 2 mm. from the margin of the cornea, in the same way as for iridectomy in the extraction of cataract (see p. 330), except

that the incision is slightly more posterior than in the iridectomy; its point is carried across the anterior chamber in front of the iris, and the counter-puncture made in the opposite corresponding position. The knife is now carried upwards by a sawing movement until its edge is just covered by the sclerocorneal junction, that is, until its edge forms a tangent with the highest point of the cornea; the incision is then stopped without cutting through the remaining bridge of sclerotic above, and the knife is slowly withdrawn. Great care should be taken not to wound the iris, also to prevent a sudden rush of the aqueous from the wound, whereby the iris might be caused to protrude, and so become entangled in the wound.

By sclerotomy performed in this manner all the tissues at the iritic angle are divided, except the bridge of sclerotic tissue

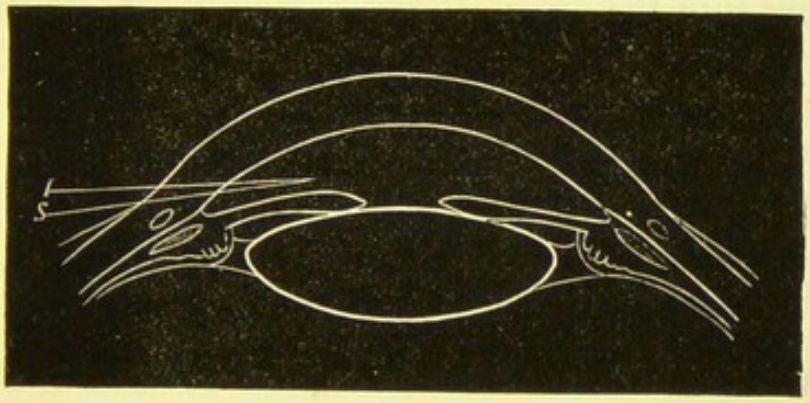


FIG. 114.—Lines of Incision.
I, in iridectomy; *S*, in sclerotomy.

which is left. The operation is 'subconjunctival.' The line of incision which it is desirable to obtain in sclerotomy is shown in fig. 114, where it is seen to be somewhat posterior to that of iridectomy. It is evident that in this operation, if the incision is too far removed from the cornea, there is danger of wounding the ciliary body, and consequent hæmorrhage into the vitreous chamber, also of possible plastic cyclitis, and consequent sympathetic inflammation in the other eye.

With the view of preventing the prolapse of the iris through the wound in the sclerotic, as well as for the continued reduction of tension, the use of eserine (F. 26) is advisable both before and after the operation.

Sclerotomy, although generally admitted to be theoretically equivalent to iridectomy, has not yet gained the universal

confidence of ophthalmic surgeons. Speaking on this subject in 1878, De Wecker,[1] one of the strongest supporters of sclerotomy, says: 'Although I shall, probably, during the whole course of my career continue to give preference to excision of the iris as being the surest operation against glaucoma, I hold the conviction that our progressive science will substitute for it a simpler and more logical proceeding. . . . Under two circumstances only do I strongly recommend you to renounce iridectomy and to resort to my operative procedure; first, when you recognise that you are dealing with hæmorrhagic glaucoma, for here the double section with the narrow sclerotome (2 mm.) enables you to avoid the danger of the section for iridectomy; and secondly, in cases of absolute glaucoma: in these, sclerotomy ought always to be preferred to iridectomy, the operation being undertaken only with the object of freeing the patient from severe pain.'

Paracentesis of the vitreous chamber is practised by Cowell for the relief of certain forms of chronic and secondary glaucoma; he plunges the point of a Beer's cataract knife to the extent of 5 mm. through the conjunctiva, sclerotic, choroid, and retina, as near as possible to the space between the insertions of the superior and external recti. The incision is sometimes attended with excellent results, not only in relieving tension, but in the improvement of vision, &c.

When an eye is lost from glaucoma and continues to be painful after sclerotomy or any other operation, excision of the globe is the only remedy.

Secondary glaucoma signifies a condition of increased intraocular tension, occurring as a complication of some other affection of the eye. It is most common amongst those maladies which interfere with the normal movements and position of the iris.

Perforating ulcer of the cornea with protrusion of the iris is a common example of this. The whole or part of the pupillary edge of the iris becomes entangled in the wound, where it appears as a black point; if this be carefully examined, the protruding portion of the iris will be found to act as a filter, and for a certain period to give rise to a constant leakage; finally,

[1] *Thérapeutique Oculaire*, part i. p. 378. 1878.

this black point becomes covered over by a layer of lymph which cicatrises and the leak is closed. Increased tension is the immediate result; the fluid can no longer pass through the cicatrix; the periphery of the iris is jammed against the cornea by the fluid pressure behind it, and so the entrance to the canal of Schlemm is closed. Unless the tension is relieved by iridectomy, or an equivalent operation, the iris becomes atrophied and adherent to the cornea; anterior staphyloma or bulging of the whole anterior part of the eye may occur; the iris is greatly stretched, and tension is made upon the ciliary processes; the lens is carried forward as well as the iris; the zonula is stretched, and so traction is made upon the pars ciliaris retinæ. The vitreous undergoes degeneration, and becomes more fluid than normal.

Complete posterior synechia is another common cause of secondary glaucoma: the pupil being bound to the anterior capsule of the lens, the passage of fluid forwards through this is arrested; pressure is thus made upon the iris from behind, and its peripheral portion is bulged forwards, thus closing the angle of the anterior chamber, while the attachment of its pupillary edge to the lens gives a *funnel-shaped* appearance to the pupil.

Wound of the lens, as in the needle operation or by accident, often gives rise to increased tension, probably by causing swelling of the lens-structure within its capsule. The remains of soft lens-matter after cataract extraction is also a cause of increased tension.

Dislocation of the lens either forwards or backwards, and partial dislocation of the lens, sometimes give rise to glaucoma.

Foreign bodies in the globe may cause glaucomatous tension; this, again, is probably generally by wound of the lens and iris or ciliary body.

Sarcoma of the choroid and *glioma of the retina* are usually attended at some period of their history by a rise of tension. This sign occurring in an eye with retinal detachment is strong evidence in favour of an intra-ocular new-growth.

Symptoms.—Increased tension is the chief sign of secondary glaucoma. The other symptoms of contracted field, haloes, impaired visual acuity, and changes in the refractive condition,

are seldom to be made out, on account of the lesions of the cornea, iris, lens, &c.

The treatment of secondary glaucoma must vary with the cause. In the case of a dislocated lens being the cause of the trouble, an attempt should be made to remove it (see p. 346). Where the iris is adherent, either anteriorly or posteriorly, iridectomy (see p. 204) should be performed. When the eye is quite blind and the media opaque, if it is painful, and especially if the other eye remains unaffected, it probably contains a tumour, and should therefore be excised.

The after-treatment of iridectomy or sclerotomy for glaucoma is simple enough. After iridectomy, the eyelids are closed and covered with a piece of wet lint and a light bandage. After sclerotomy, the bandage is generally dispensed with altogether, and the eyes shaded from the light. On the second or third day the use of eserine (F. 26) should be resumed. The general health should be supported by tonics, any excess in diet, and especially in alcoholic drinks, being avoided. Any constitutional dyscrasia, as gout or rheumatism, should be combated by suitable remedies. For the first few days the patient had better be kept in bed, and should not leave the darkened room for at least a week. After that time he should wear spectacles of the darkest neutral tint; he should avoid over-use of the eyes, and be as far as possible removed from over-work and worry.

CHAPTER XIV.

THE REFRACTION OF THE EYE

By John Griffith and Henry Juler.

I. OPTICAL PRINCIPLES. — II. THE EYE CONSIDERED AS AN OPTICAL INSTRUMENT.—III. NORMAL REFRACTION.—IV. ERRORS OF REFRACTION.—V. LENSES. — THE OPHTHALMOSCOPE. — VI. METHODS OF ESTIMATING REFRACTION.—VII. GENERAL CONSIDERATIONS.

Section I.—Optical Principles.

From every point on the surface of an illuminated or luminous object light is given off in every direction in straight lines. Hence the light from any such point may be considered, and represented diagrammatically, as fine radiating lines; such imaginary lines are called *rays*. Adjacent rays coming from the same point constitute a *pencil* of light. Rays of light coming from any one point must necessarily be *divergent*: the greater, however, the distance of the source of the light, the more nearly will they approach to parallelism. Thus, in the case of rays from the sun, it is impossible by the most accurate measurement to demonstrate that they are not parallel. Here we shall be chiefly concerned with rays which enter the eye through the pupil; and of these we may, for all practical purposes, consider as parallel those which come from a point distant not less than 6 mètres (20 feet).

As long as rays of light travel in the same medium they continue their original course; if, however, they pass into a medium of different density, they undergo a change of direction; some are reflected, some are refracted, and some absorbed.

Reflection and refraction occur at the surface which separates the two media.

A. Reflection.

Reflection may occur at almost any surface, but it is greatest from the highly polished surface of an opaque body. The laws of reflection are as follows:

(*a*) *The plane of reflection coincides with the plane of incidence.*

If any ray of light falls on a reflecting surface, it is reflected in the same vertical plane, but not along the path of incidence unless its original direction is perpendicular to the reflecting surface.

(*b*) *The angle of reflection is equal to the angle of incidence.*

The angles of incidence and reflection are the angles which the incident and reflected rays respectively make with the normal or perpendicular to the reflecting surface.

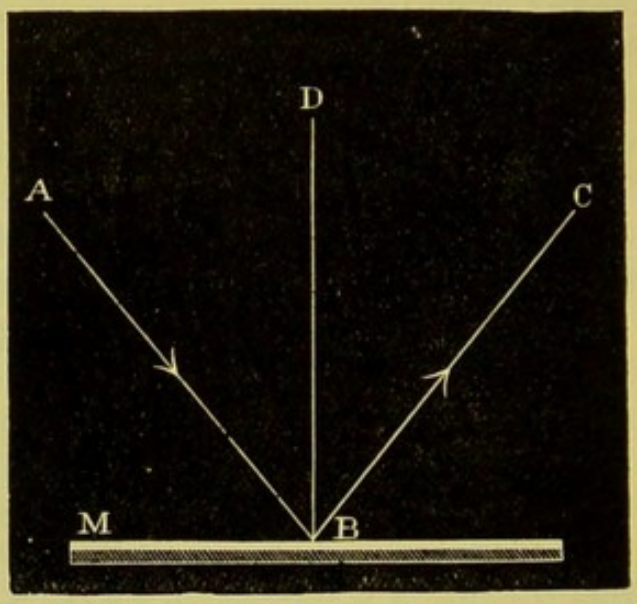


FIG. 115.—Reflection by a Plane Surface.

In fig. 115 let M be a plane mirror and A B an incident ray which strikes the reflecting surface at B: it will be reflected to C. Draw B D perpendicular to the surface of the mirror. The angle of reflection D B C is equal to the angle of incidence D B A.

Reflection by a plane mirror.—The reflection of an object in a plane mirror is seen as a virtual erect image situated behind the mirror.

The image and the object are equidistant from the mirror, and are always of the same size.

Assuming the object to be a lamp, the reflected rays would appear to come from a virtual image at an equal distance behind the mirror.

In fig. 116 let M be a mirror and L a light, the observer O will see L as if it came from L′, its virtual image. L and L′ are equidistant from the mirror M.

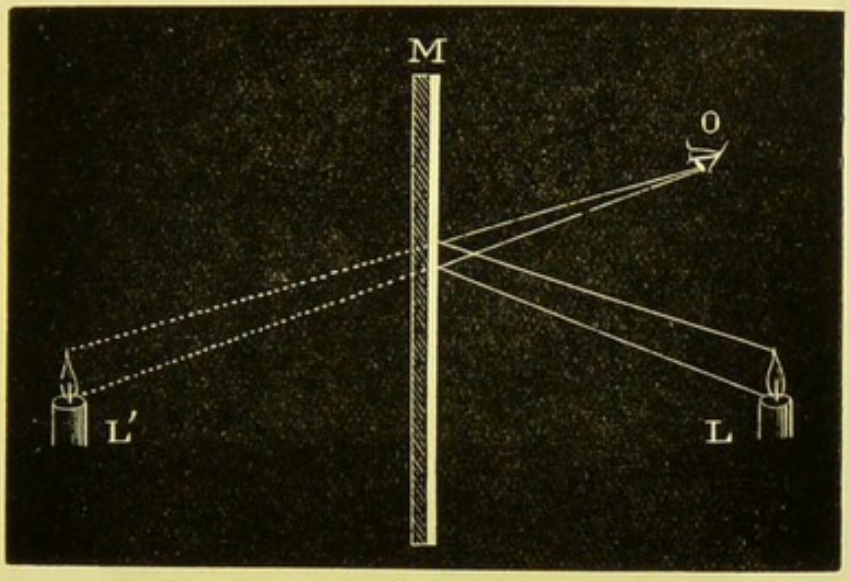


FIG. 116.—Reflection by a Plane Mirror.

If a plane mirror be rotated on any axis in its own plane the virtual image of the object moves in an opposite direction to the rotation of the mirror.

In fig. 117 let M be a mirror, O an observer, and A B an object of which *a b* is the (virtual) image. If the mirror M be rotated upwards on its horizontal axis to M′, *a b* will move downwards towards *a′ b′* in order to maintain its proper relationship to the mirror according to the laws of reflection. The observer will see the reflection from a different portion of the mirror.

Reflection by a concave mirror.—In a plane mirror the reflected image was seen to be always virtual and erect. The image and object appeared equidistant from the mirror, but on opposite sides, and always of the same size as one another. In a concave mirror, however, three different phenomena may occur according to the relationship the object bears to the principal focus of the mirror.

If the object be placed at the principal focus the reflected rays are parallel, so that a blurred reflection without any image is seen.

If the object be placed within the principal focus an erect, enlarged, virtual image of the object is visible, which diminishes in size as the object approaches the mirror.

If the object be placed beyond the principal focus the reflected rays are convergent, and come to a focus in front of the mirror, forming a real inverted image of the object. The image is the same size as the object if the latter is situated at the centre of curvature; larger if the object is in front, *i.e.* between the centre of curvature and the principal focus; smaller, if beyond the centre of curvature.

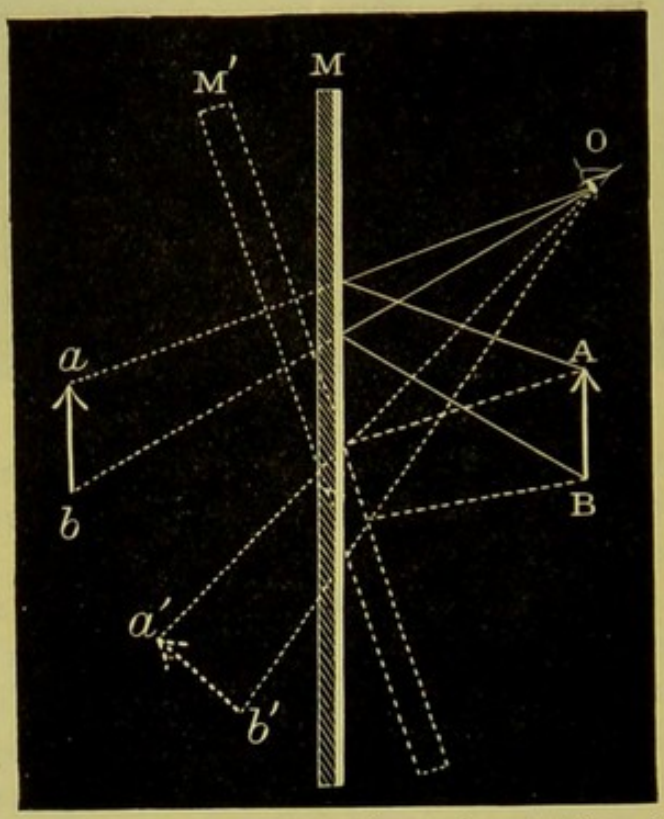


FIG. 117.—Movement of the Virtual Image by rotation of the Mirror.

To understand these phenomena it will be necessary to explain the reflection of simple rays from a concave mirror.

In a plane mirror all rays parallel to any given perpendicular ray are themselves normals to the reflecting surface.

In spherical mirrors all rays parallel to the principal axis are brought, directly or indirectly, to a real or virtual focus; *i.e.* they all meet in a point.

The principal axis of a spherical mirror is an imaginary line drawn through the centre of the mirror and passing through its centre of curvature.

All radii of curvature are themselves normals, *i.e.* axes of incidence. Spherical mirrors, therefore, only differ from plane mirrors in that each point has its own axis of incidence.

In fig. 118 let M be a concave mirror, A B its principal axis, and C its centre of curvature; any rays, D and E, parallel to A B will meet after reflection on A B at F. F is, therefore, the principal focus of the mirror, and *f* its focal length, which is half the radius of curvature C P. To the point H at which the parallel ray E H strikes M draw the radius of curvature C H, the angle C H F is equal to the angle C H E. Since all parallel rays come to a focus at F, all rays from F are reflected parallel. Rays from any point within the principal focus are reflected

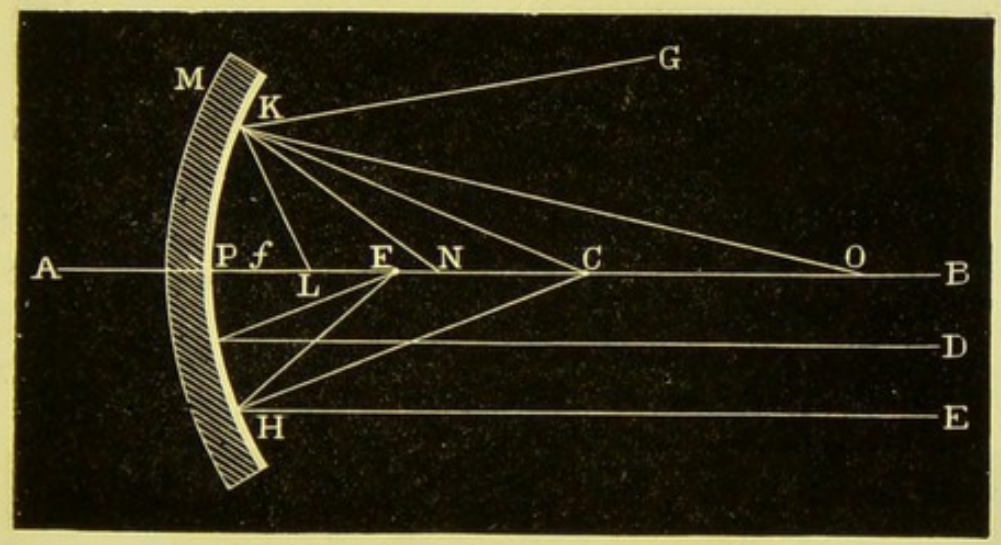


FIG. 118.—Reflection by a Concave Mirror.

divergent. Rays from any point beyond the principal focus are reflected convergent. Let L K be a ray coming from any point L within the principal focus F, and striking M at K; it will be reflected towards G, diverging from the principal axis. Let N K be a ray from any point N on the principal axis between F and C; it will on reflection meet the principal axis at O beyond the centre of curvature C. Conversely, any ray from O will meet A B at N after reflection. That is to say, all rays from N would, after reflection, come to a focus at O, and all rays from O would come to a focus at N; O and N are conjugate foci.

If the object be placed within the principal focus a virtual erect image is formed behind the mirror.

In fig. 119 let O P be an object within the principal focus

F; rays from O P will be reflected divergent as if coming from a virtual image behind the mirror. From the centre of curvature C draw the axis of incidence C O S, passing through the extremity of the object O P. From O draw another ray O H; it will, according to the laws of reflection, be reflected towards K. The

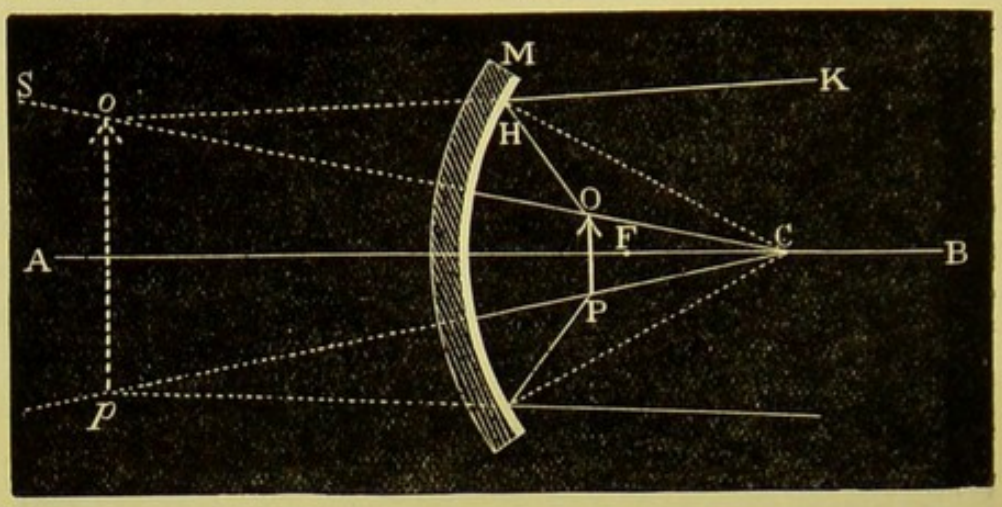


FIG. 119.—Virtual Erect Image formed behind a Concave Mirror.

virtual image of the point O of the object will be situated at the point *o*, where K H (produced) meets C S; and all rays from O will, after reflection, appear to proceed from that point. Similarly, the point P will have its virtual image at *p*; *o p* is, then, the erect virtual image of the object O P.

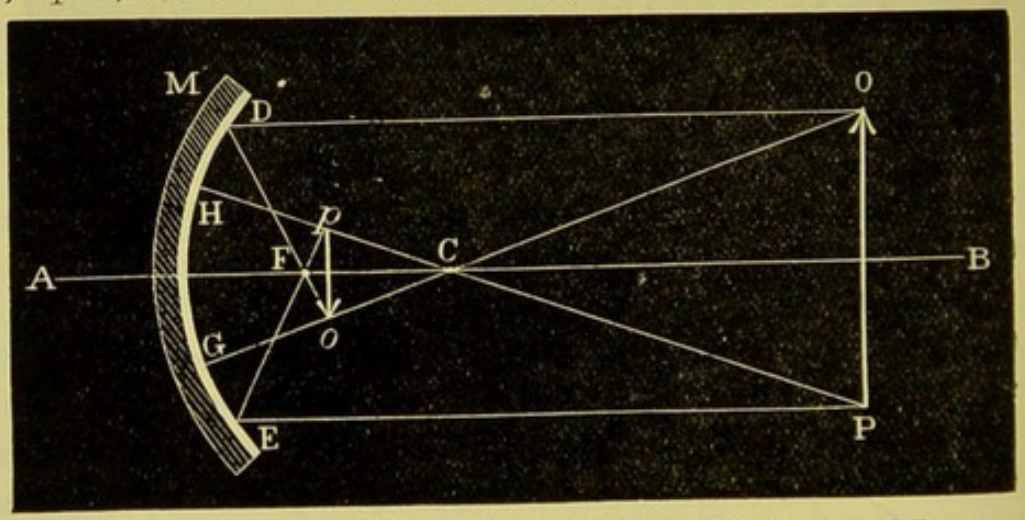


FIG. 120.—Real Inverted Image formed in front of a Concave Mirror.

If the object be situated beyond the principal focus a real inverted image is formed in front of the mirror.

In fig. 120 let O P be an object beyond the centre of curvature C; rays from the object O P will be reflected convergent, and will form a real inverted image between C and the principal focus F.

From the point O, the extremity of the object O P, draw the ray O C G passing through the centre of curvature; it will be reflected back along the same path, since it is an axis of incidence. From O draw another ray O D parallel to the principal axis A B; it will, on reflection, pass through the principal focus F and meet the axis of incidence C G at o; all other rays from O would meet at o; therefore o is the image of O. Similarly p can be shown to be the image of P; and since all other points between O and P of the object O P have corresponding images between o and p, $o\,p$ is the real inverted image of O P.

Let it be supposed that $o\,p$ is the object, its image would be O P; *i.e.* the corresponding points which build up the object O P and the image $o\,p$ are conjugate foci.

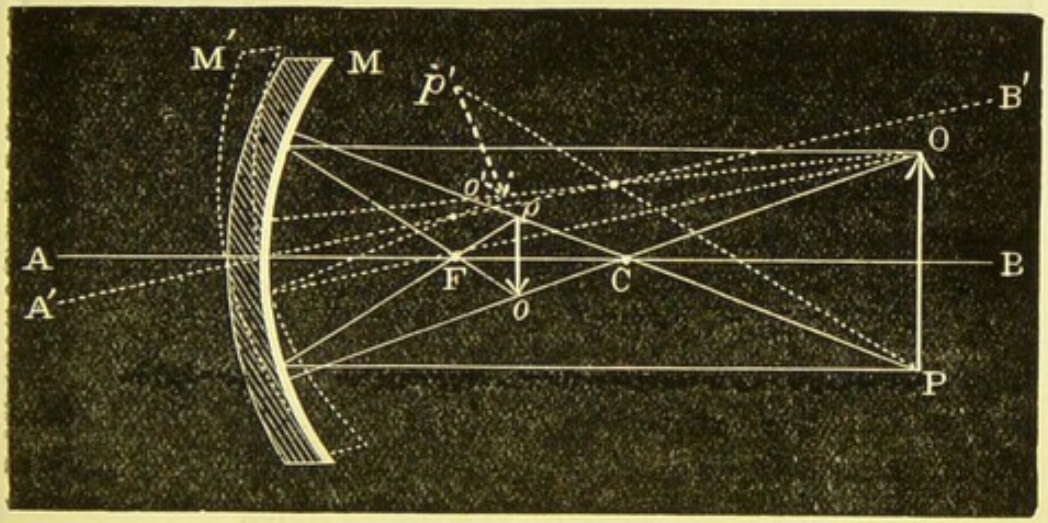


FIG. 121.—Movement of the True Image by rotation of the Mirror.

If a concave mirror be rotated the real inverted aerial image of any object will move in the same direction as the rotation of that mirror.

For example, if a concave mirror be held 1·5 m. (5 ft.) from a lamp, an inverted image of that lamp will be formed just beyond the principal focus of the mirror; it will move upwards on upward rotation of the mirror, and *vice versâ*.

Let the real inverted image $o\,p$ of the object O P (fig. 121) on the principal axis A B, be situated just beyond the principal focus of the mirror. If the mirror be rotated upwards $o\,p$ will move upwards. Rotate M to M′; the object is no longer on the principal axis but below it, for A B has moved to A′ B′; consequently, by the laws of reflection, the image will be formed

above A′ B′ at o' p'; thus, the image has moved upwards in the same direction as the rotation of the mirror.

Reflection by a convex mirror.—*The reflection of an object by a convex mirror is seen as a small virtual and erect image behind the mirror.*

Parallel rays falling on a convex mirror are reflected divergent as if coming from a point behind the mirror. This point is called the *virtual principal focus* of the mirror.

Divergent rays are reflected more divergent than parallel rays, and, being prolonged backwards, meet at a point within the principal focus of the mirror.

Thus only distant objects can form virtual images at the principal focus; the virtual images of near objects are formed within it.

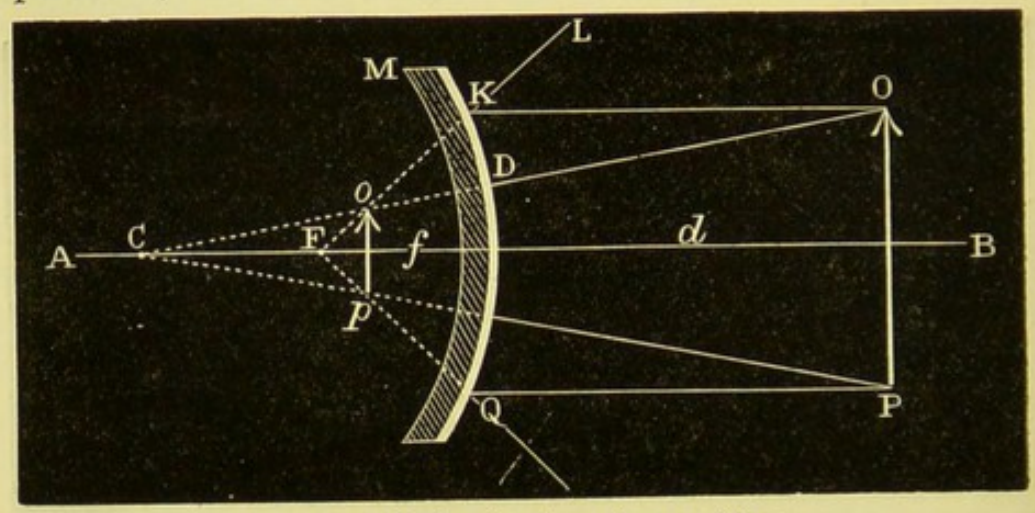


FIG. 122.—Reflection by a Convex Mirror.

In fig. 122 let M be a convex mirror, C its centre of curvature, F its principal focus, and f its focal length. Let O P be any object. From the centre C draw C O, a prolonged radius of curvature, meeting the extremity of the object O P. Since O D coincides with the radius of curvature C D, it is an axis of incidence; so the reflected ray passes back along the path of incidence.

From O draw O K parallel to A B; it will be reflected towards L. Prolong L K backwards, it will meet the principal axis at the principal focus, since K L is a reflection of a parallel ray. At the point o at which L F crosses O C, all reflected rays of the point O will meet if prolonged backwards; o is the virtual image of the point O of the object. In a similar manner, p may be shown to be the virtual image of the point P. Therefore, $o\,p$ is the virtual erect image of the object O P.

The size of the image will be to the size of the object as the focal length f of the mirror is to the distance d of the object from the centre of curvature. That is $\frac{i}{o} = \frac{f}{d}$ (i = image, o = object). Writing r for the radius of curvature, since $r = 2f$ we have $\frac{i}{o} = \frac{r}{2}{d}$ or, expressed differently, $r = \frac{2\ di}{o}$.

Any three of these terms being known, then, we can by the above formula find the fourth.

B. **Refraction.**

When rays of light pass obliquely from one medium into another of different density, those that are not reflected upon entering the new medium undergo a change of direction; that is to say, they are turned aside out of their original course. They continue their new direction until they meet with another medium, when they will again suffer deflection. This change in the ray's course is called *refraction*. The direction and amount of the change depend on two factors—the difference in the refracting power of the two media, and the form of the surface of separation. As a rule, the refracting power of a medium is in proportion to its density; thus glass is more refracting than water, and water than air, while air, as compared with vacuum, has a definite power of refraction. The following are the laws of refraction: (1) *A ray in passing from a less into a more refracting medium is refracted towards the normal.* (2) *In passing from a more into a less refracting medium a ray is refracted away from the normal.* A ray whose course coincides with the normal undergoes no change of direction. The normal, in the case of a plane surface, is the perpendicular to the surface drawn from the point of contact of the ray; in the case of a spherical surface it is identical with the radius of curvature.

It is evident that if a ray pass right through the more refracting medium into the same medium which it traversed before, it will be refracted at the surfaces both of entry and of exit.

Refraction at a plane surface.—We will consider first the case of a ray passing through a piece of glass *whose surfaces are parallel*, as in an ordinary plate-glass window. Let *a b*

(fig. 123) be such a ray passing through n'; then at h it is refracted towards the perpendicular $p\,h$, and at h' it is again refracted away from the perpendicular $p'\,h'$ to the same extent—*i.e.* the amount of refraction is the same, but its direction is opposite to that which it underwent on entering the glass; hence its ultimate direction is parallel to that which it originally had, and it has merely undergone *parallel displacement.* The amount of this displacement obviously depends on the obliquity with which the ray strikes the glass, and on the thickness of the latter. In all the cases with which we shall be concerned the parallel

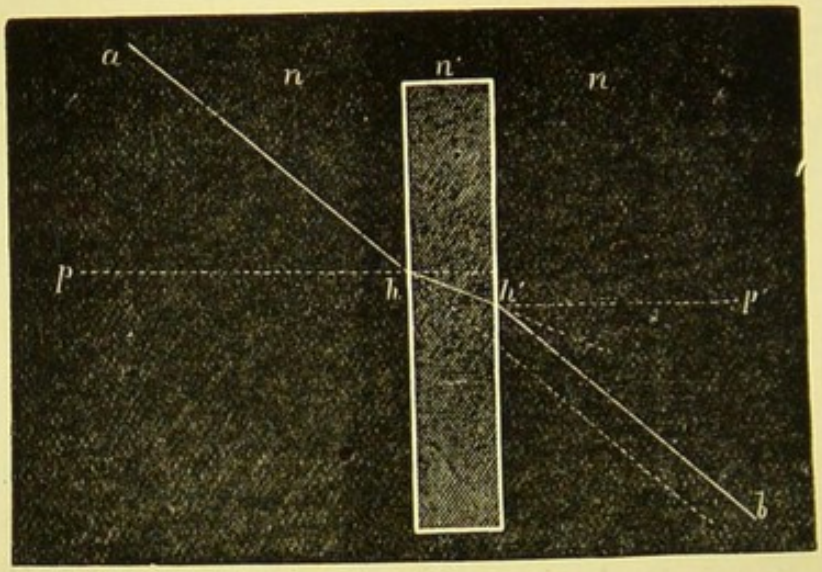


FIG. 123.—Refraction through a Medium with Parallel Surfaces.

displacement may be disregarded, and rays which pass through a body whose surfaces are parallel or concentric may be considered to be unchanged in their course, provided that the media on each side of the body have the same power of refraction.

If, instead of being parallel, *the surfaces of the glass converge as in a prism* (fig. 124), the prolongations of the normals, $p\,h$ and $p'\,h'$, are no longer parallel, but are directed towards the base of the prism; hence the ray $a\,b$, following the laws of refraction, will also be refracted towards the base both on entering and leaving the glass. Therefore, *rays passing through a prism are refracted towards its base.*

By refraction at a plane surface the *actual* direction of rays is changed, but not their *relative* direction; thus rays which were parallel or divergent before remain parallel or divergent

after refraction. This results from the fact that the normals to a plane surface are parallel to each other.

Refraction at a spherical surface.—If the separating surface is curved (fig. 125), the normals are no longer parallel, but, in the case of a spherical surface, meet at the centre of curvature; hence rays by refraction at such a surface are rendered more or

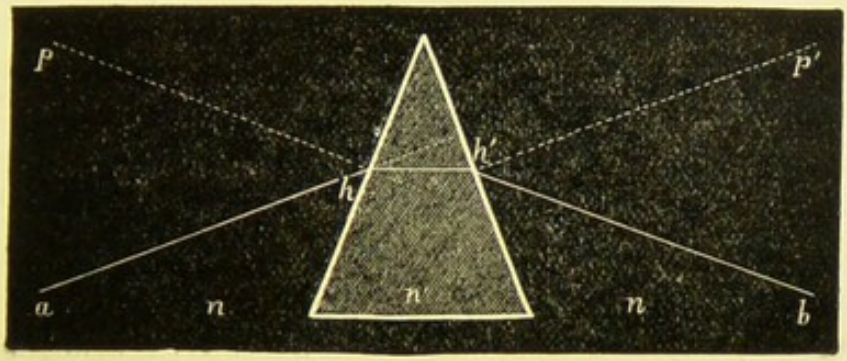


FIG. 124.—Refraction through a Prism.

less divergent, according as they are made to approach or recede from the normals.

We will consider first refraction at a single spherical surface.

Let C D (fig. 125) be a portion of such a surface separating the media n and n', of which n' is the more refracting, and let k be its centre of curvature. Then lines drawn from k to any

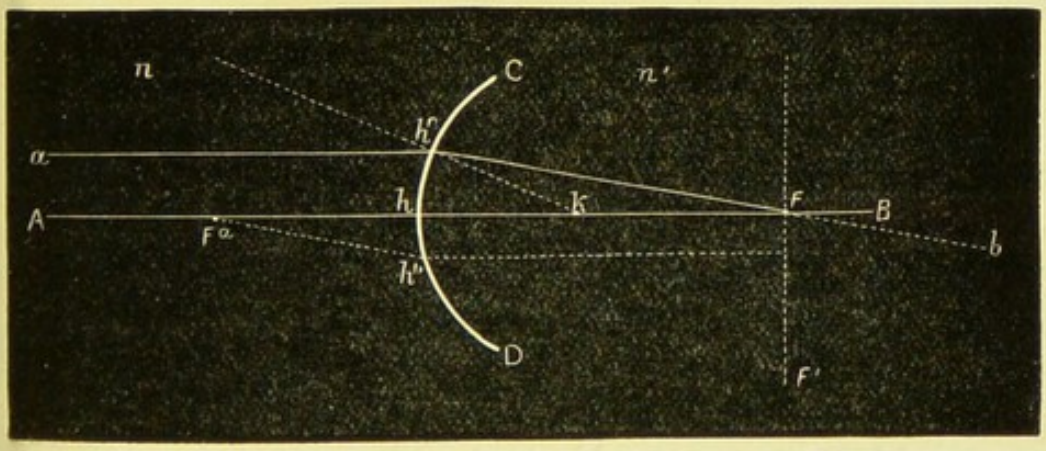


FIG. 125.—Refraction at a Single Spherical Surface.

points in C D will constitute normals to the surface C D, and, since rays which coincide with the normal are unrefracted, any ray which is directed to k is unrefracted—hence k is called the *optical centre*—(it coincides in this case with the centre of curvature). A line, A B, joining in the centre of C D (h) with k, is called the *principal axis* of the surface; all other rays which pass through k are called *secondary axes*.

Let $a\,h'$ be a ray parallel in n to the principal axis A B. Draw the normal $h'\,k$; then at the point h' the ray $a\,h'$ will be refracted towards $h'\,k$, and would intersect the principal axis A B at F. In the same way any other ray parallel in n to the principal axis would intersect it at F. The point at which the rays of a pencil meet after refraction is called a *focus*. The focus for parallel rays is called the *principal focus*. The distance ($h\,F$) of the principal focus from the refracting surface is called the *principal focal distance*. Rays parallel to any secondary axis are focussed on that axis in the same vertical plane as the principal focus; this plane ($F\,F'$) is called the *principal focal plane*.[1]

The radius of curvature (r) of the refracting surface, and the relative refracting power of the two media (n and n') being known, the principal focal distance F can be found by the formula—

$$(1) \quad \ldots\ldots\ldots \quad F=\frac{n'\,r}{n'-n}.$$

Rays coming from n' and passing into n are of course subject to the same laws, so that rays which are parallel to the principal axis in n' will have their focus on it in n; this is called the *anterior focus* (F^a). Its distance from the refracting surface can be found by the formula—

$$(1\,a) \quad \ldots\ldots\ldots \quad F^a=\frac{n\,r}{n'-n}.$$

Now let a ray $f\,h'$ (fig. 126), instead of being parallel to the principal axis A B, come from some point, f, on it; since $f\,h'$ diverges from A B, it meets the normal $h'\,k$ at a greater angle than if it were parallel to A B, so that the same change in its direction will not cause it to intersect A B at F, but at some greater distance, f'; and any other rays from f would meet at f'. Conversely, if we considered the rays as starting from f' they would be focussed at f, hence the two points f and f' are said to be *conjugate foci*. Conjugate foci are situated on the same axis. The principal focal distance (F) being known, the conjugate focus (f') of any point (f) can be found by the formula—

$$(2) \quad \ldots\ldots\ldots \quad \frac{1}{F}=\frac{1}{f}+\frac{1}{f'}$$

[1] It would be more accurately represented by the arc of a circle having k as centre, and $k\,F$ as radius.

provided that the foci are on *opposite* sides of the refracting surface; the case in which they are both on one side will be considered presently.

If the positions of k and F are known, the conjugate focus of f can also be found by construction. Draw $h\,k$ (fig. 126) parallel to $f\,h'$; prolong it to meet the principal focal plane at F'; then $h\,F'$

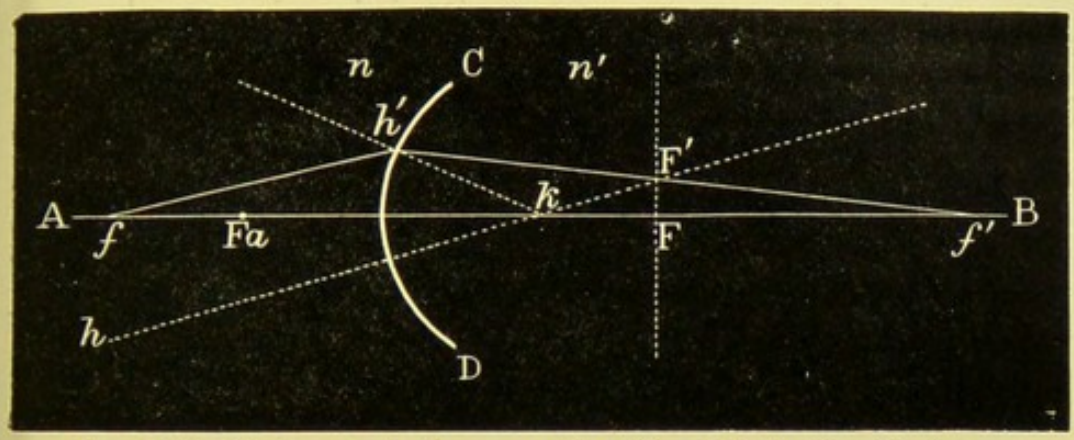


FIG. 126.—Conjugate Foci on opposite sides of Refracting Surface.

forms a secondary axis. Since $f\,h'$ is parallel in n to the secondary axis, $h\,F'$, it will after refraction intersect the latter at the principal focal plane $F\,F'$, *i.e.* at F', but the conjugate focus of f must lie on $A\,B$; prolong $h'\,F'$ until it intersects $A\,B$, and the point of intersection, f', will be the conjugate focus of f.

Both from the formula (2) and from fig. 126 it is evident that the nearer f is brought to the refracting surface the farther will

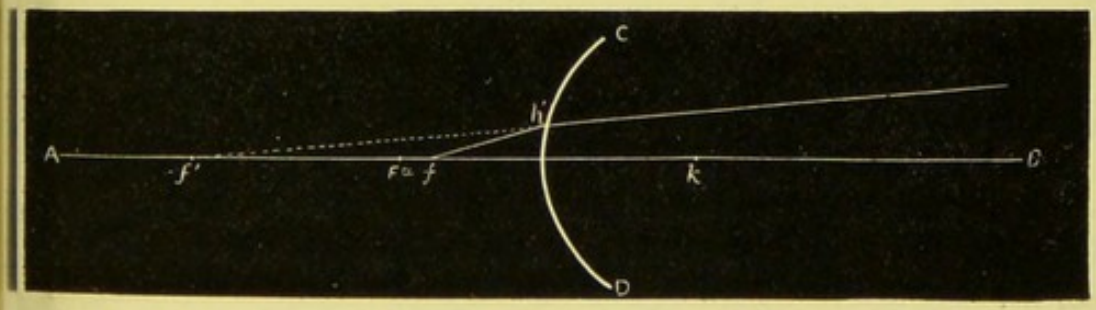


FIG. 127.—Conjugate Foci on the same side of Refracting Surface.

f' recede; when the distance of f from the surface is equal to twice the principal focal distance ($f=2F$), f' will be at the same distance on the other side; so we get this rule:

When conjugate foci are at equal distances from the refracting surface, that distance is double that of the principal focus.

If f coincides with F^a, the rays in n' will be parallel; if it is brought still nearer to the refracting surface, as in fig. 127, the rays will diverge in n', and therefore would only meet if prolonged backwards, so that the conjugate focus of f would now be on the same side of the refracting surface (f', fig. 127).

The conjugate focus of f is now said to be *negative*, and is a *virtual*, as distinguished from a *real*, focus—*i.e.* it is not formed by a meeting of the actual rays, but of their imaginary prolongations; and formula (2) must now be altered by giving the minus sign to f', so that it becomes:

$$(2\,a) \quad \ldots\ldots \quad \frac{1}{F}=\frac{1}{f}-\frac{1}{f'}.$$

So far we have considered refraction at one spherical surface only; if, however, a ray passes through the more refracting medium, and again emerges into the less refracting, it is refracted again at the second surface.

Lenses are portions of a highly refracting substance, generally glass, having one or both surfaces curved. Those with which we shall deal at present are biconvex and biconcave, and their surfaces are portions of a sphere; they are therefore called spherical lenses; later on we shall have to deal with cylindrical lenses.

A biconvex lens renders rays less divergent, and a biconcave renders them more divergent, at both surfaces.

If parallel before refraction, the convex lens will render them convergent, and the concave divergent.

The above rule as to the action of lenses only applies if, as is usually the case, the material of the lens is more refracting than the medium in which it is placed; if these conditions are reversed, the convex lens becomes a diverging and the concave a converging lens. Divers sometimes use spectacles in which the lenses are formed of air, *i.e.* they are composed of two curved plates of glass enclosing a cavity which is the shape of a concave lens, and contains air. A concave air-lens of this nature, when used in water, has the same effect as a convex glass-lens in air. In air it would have no action.

In a bispherical lens, the *principal axis* is the line joining the centres of curvature of the two surfaces ($c\,c'$, fig. 128).

In considering refraction at a single surface, we saw that

rays which passed through the optical centre (which, in that case, coincided with the centre of curvature) underwent no change of direction; in double refraction, the only ray whose course remains absolutely unchanged is the one which coincides with the principal axis; for every bispherical lens, however, there are two '*nodal points*' (k^1 k^2, fig. 128), whose relation to each other is such that a ray which is directed to the one before refraction is directed to the other after refraction, and its course is then parallel to its previous direction. The ray *a b* (fig. 128) therefore undergoes parallel displacement; it is evident, however, that, except in very thick lenses, or with great obliquity of the incident ray, a very trifling difference would be made by drawing the ray through a point *o* between the nodal points.

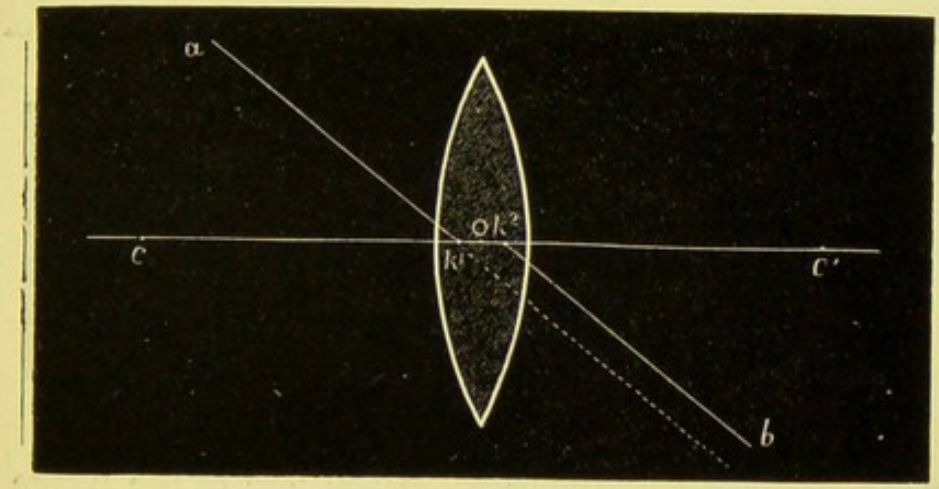


FIG. 128.—Axes of a Bispherical Lens.

Such a point constitutes the *optical centre*, and rays which pass through it may, for all practical purposes, be considered to undergo no change in their direction, and to constitute *secondary axes*.

The principal focus of a bispherical lens is found by the following formula, r being the radius of the first surface, and r' that of the second, and n' and n the refractive indices[1] of the material of which the lens is made, and of the medium in which it is placed, respectively:

$$(3) \quad . \quad . \quad . \quad . \quad \frac{1}{F}=(n'-n)\left(\frac{1}{r}+\frac{1}{r'}\right).$$

[1] The index of refraction of any substance is its refractive power as compared with that of air, the latter being expressed by unity.

In most bispherical lenses, the curvature of both surfaces is the same; and, as the index of refraction of glass is approximately 1·5, and that of air is 1·0, the formula becomes:

$$\frac{1}{F}=\frac{(1{\cdot}5-1)\,2}{r};\ \text{or}\ F=r;$$

that is to say, in bispherical lenses with similar surfaces the principal focal distance is equal to the radius of curvature.

Conjugate foci are found by formulæ (2) and (2 *a*), as in single refraction.

At the conjugate focus of any point an exact image of the point is formed. When the image is formed by the actual meeting of the rays it is said to be *real*, when it is only formed by an imaginary prolongation of the rays it is said to be *virtual*.

The image of an object is the sum of the images of all

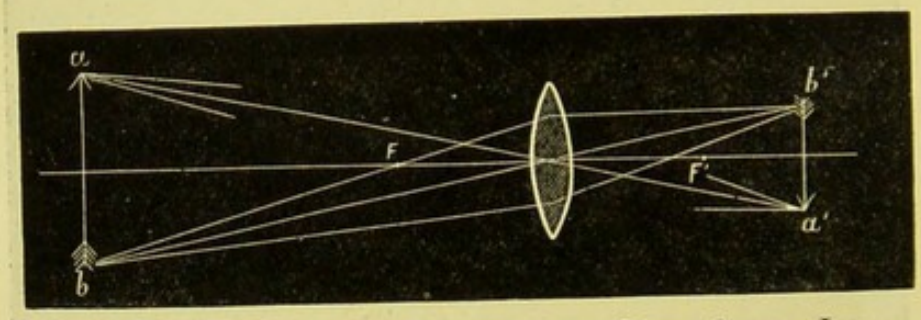


FIG. 129.—A Real Inverted Image formed by a Convex Lens.

points of the object. The position and size of the image can therefore be found by finding the position of the conjugate focus of the extreme points of the object. For the images of all the other points of the object will lie between these, and in the same focal plane.

As rays coming from any point on an axial ray are focussed on the same axis, and as the course of the latter is not changed, it follows that the size of the image in relation to that of the object is the same as the relation of their distances from the optical centre.[1]

Examples.—If the object (*a b*, fig. 129) be situated at more than twice the principal focal distance, the image (*b'a'*) is smaller than the object, real, and inverted.

[1] Strictly speaking, as the distance of the image and the object respectively from the *nodal point* which is situated on the same side of the optical centre.

If situated at twice the principal focal distance, it is of the same size, real, and inverted.

The farther the object from the lens the nearer will be its inverted image to the principal focus of the lens.

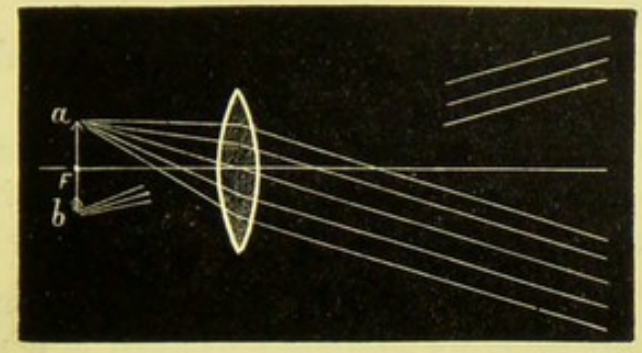


FIG. 130.—No Image is formed of an Object situated at the Principal Focus of a Convex Lens.

If the object is beyond the principal focal distance, but at less than twice that distance, the image is larger than the

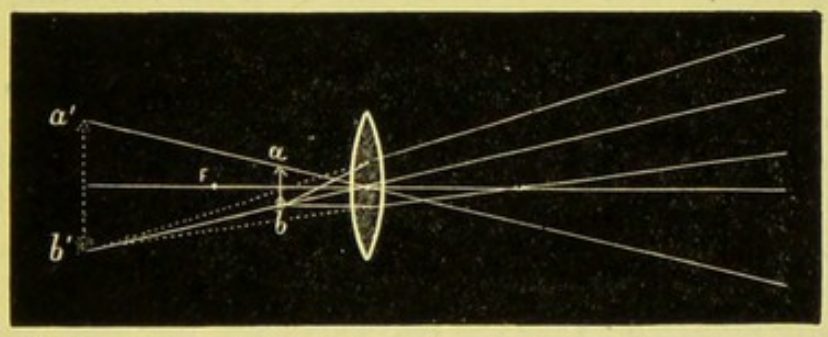


FIG. 131.—A Large Virtual Erect Image formed by a Convex Lens.

object, real, and inverted. This will be seen if, in fig. 129, $a'\ b'$ is considered as the object, and $a\ b$ as the image.

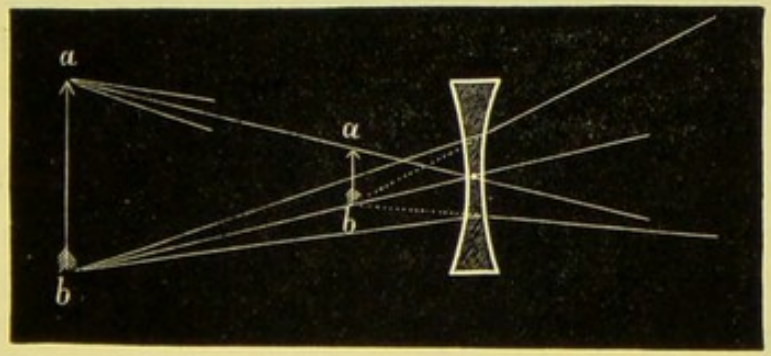


FIG. 132.—A Small Virtual Image formed by a Concave Lens.

If situated at the principal focus (fig. 130), the rays would be parallel, and, as they would never meet, no image would be formed.

If nearer still (fig. 131), the rays would be divergent, and would therefore only meet when prolonged *backwards*; the image is therefore larger than the object, virtual, and erect. Such an image could only be seen by looking *through* the lens.

With a concave lens (fig. 132) the image is always smaller than the object, virtual, and erect.

When the image is real it can be projected on to a screen, but this cannot of course be done with virtual images, which can only be seen by looking *through* the lens.

Spherical aberration.—We have hitherto assumed that rays coming from any point are accurately focussed in a point; this is, however, only true of those which fall upon the refracting surface at no great distance from its principal axis. As long as the aperture of a lens (*i.e.* the angle formed by lines drawn from its edges to the principal focus) does not exceed 12°, the error from this source may be disregarded. But rays which fall upon the refracting surface beyond this limit are refracted more powerfully than the more central rays; this, which is called *spherical aberration*, causes slight loss of definition in an image; it can be overcome in optical instruments by the use of diaphragms, by employing refracting surfaces whose curves are parabolic, and by a combination of lenses.

Chromatic aberration.—Impaired definition of the image also arises from the fact that all the constituents of colourless light are not equally refracted; thus the red waves are the least, the violet the most refractile (see Chapter X.) If an image of a brightly illuminated white spot be formed on a screen by a lens, the central part will be white because there all the rays are combined, but the edge will be fringed with colour; this is called *chromatic aberration*, and is overcome in optical instruments by using a combination of lenses composed of different materials.

Section II.—The Eye considered as an Optical Instrument.

For distinct vision three factors must be associated: (1) well-defined images of external objects must be formed on the retina at the posterior pole of the eye.

(2) The nervous elements of the retina which correspond to this image must be stimulated, and the effect be conducted to the brain.

(3) The mind must be able to interpret correctly the impres-

sions thus received. The first is the result of the optical properties of the eye, and with it alone we are here concerned.

The eye is a closed, nearly spherical, chamber, measuring 22·2 mm. in its antero-posterior diameter. It is almost impervious to light except in front, where it is closed in by a transparent membrane, the cornea, which is more sharply curved than the opaque portion of the investing tunic, having a radius of curvature of nearly 8 mm.

The opaque portion of the sphere is formed by a firm fibrous membrane, the sclerotic, whose structure is continuous with that of the cornea. This is lined by an extremely vascular membrane, the choroid, and this again by a layer of nervous tissue, the retina, which is an expansion of the optic nerve. The latter enters the eye a little to the inner side of its posterior pole through an aperture in the sclerotic and choroid.

The eye contains a transparent fluid, the aqueous humour, and a transparent gelatinous substance, the vitreous; the refractive indices of these are, however, almost the same, and for optical purposes they may be considered as a single medium, having an index of refraction of 1·337.

Since the surfaces of the cornea are parallel, rays passing through it alone, from air on the one side into air on the other, would merely undergo parallel displacement. Its thickness may therefore be disregarded, and it may be looked upon as the surface of separation between the air and the intra-ocular fluids. If this constituted the whole of the refracting system of the eye, as it does after the operation of cataract extraction, its principal focal distance calculated by formula (1) would be about 31·5 mm.; but suspended in the eye, between the aqueous and the vitreous, is a biconvex lens of still more highly refracting substance; this is placed in the eye in such a position that its optical centre is 5·8 mm. behind the anterior surface of the cornea. The effect of this combination is such that the principal focus for the whole eye is 22·2 mm. from the cornea, that is, on the retina. The following are the optical constants of the normal eye which are the most important (Helmholtz):

	mm.
Radius of curvature of cornea	8
„ anterior surface of lens	10
„ posterior surface of lens	6

Distance from anterior surface of cornea :	mm.
To anterior surface of lens	3·6
To posterior surface of lens	7·2
To principal focal point	22·2

The nodal points are only 0·4 mm. apart, and may be replaced by an optical centre situated at the posterior surface of the lens.

The part of the retina which is most sensitive is that known as the 'yellow spot,' and for accurate vision it is necessary that the retinal image should be formed on this.

The angle alpha and the angle gamma (fig. 133).—An imaginary line drawn through the centre of the cornea, through the nodal point and centre of rotation to the posterior pole of the eye, is called the *optic axis* ; it divides the eyeball into symmetrical halves, and is, therefore, the geometrical axis of the eye (fig. 133, A A′).

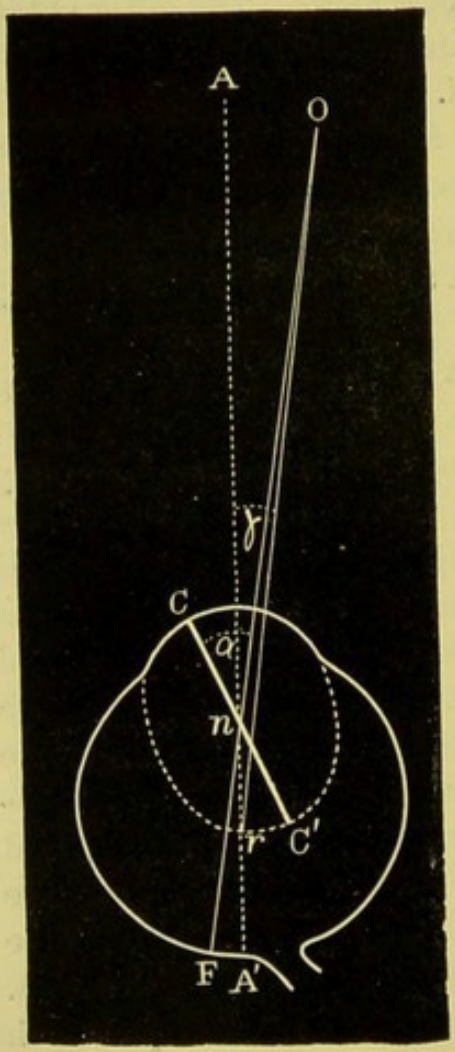


FIG. 133.—The Angles 'Alpha' and 'Gamma.'

The *visual axis* (O F) is the line of connection between the object looked at and the yellow spot ; it passes through the nodal point *n*, crossing the optic axis, and emerges from the eye internal to the centre of the cornea. A line drawn from the object looked at to the centre of rotation is called the *line of fixation* (O*r*). The angle formed by the line of fixation with the optic axis is called the *angle gamma* (γ) ; the size of this angle varies with the refraction of the eye : it increases in hypermetropia ; it diminishes in myopia, so that sometimes the line of fixation coincides with the optic axis, or even a negative angle may be formed by the line of fixation being external to the optic axis. These alterations in the angle gamma give rise to apparent squints (see Strabismus), convergent in myopia, divergent in hypermetropia.

The cornea forms part not of a sphere, but of an ellipse, the major axis (C C′) of which meets the cornea, as a rule, just outside the optic axis. The angle formed by the major

axis of the corneal ellipse with the visual axis is called the *angle alpha* (α). The knowledge of the latter angle is of value in explaining the cause of apparent deviations when the angle γ is found upon examination to be its natural size. The size of the angle γ is estimated by the use of the perimeter ; it is in emmetropia about 5°.

In distant vision the visual axes are parallel, the optic axes diverge, and so, to a still greater extent, will the major axes of the corneal ellipses ; the light falling on their summits gives to the eyes an appearance of divergence. Similarly, by a reversion of these corneal points an appearance of convergence may be noticed.

The *dioptric system* of the eye consists, then, of three refracting surfaces—the cornea, and the anterior and the posterior surfaces of the lens ; and of three refracting media—the aqueous, lens, and vitreous ; the first and third, however, have the same index of refraction. Rays entering the eye are refracted at each of the three refracting surfaces, each refraction rendering them more convergent. In front of the lens is the iris, which forms a diaphragm whose aperture can be varied.


FIG. 134.—Frost's Artificial Eye.

Artificial eye. — Mr. Adams Frost has invented a very useful instrument in the form of an artificial eye for learning the practical use of the ophthalmoscope and for demonstrating the optical properties of the natural eye (see fig. 134).

Its simplicity makes it useful to all, even to those who do not possess more than the most elementary knowledge of optical principles. It is an inexpensive instrument, and therefore easily obtainable.

The method of estimating and correcting errors of refraction can be completely mastered by its use. It is, besides, of great value in teaching students the use of the ophthalmoscope when it is impossible to obtain patients.

The dioptric system of the eye is represented by a biconvex lens of 40 mm. focus. Immediately in front of this is a disc containing diaphragms of several sizes, to represent different-sized pupils. By means of a rack and pinion the length of the eye can be varied between 30 and 65 mm., the distance of the retina from the posterior nodal point being shown by an index on a scale. There are two surfaces to represent the retina: the one, a ground glass, divided into millimetres—so that the formation of images can be seen and their size measured; the other painted to represent a normal fundus. In front of the lens are two fixed clips A and B, placed respectively at 5 and 10 mm. from the anterior nodal point; while a third (C) clip travels on a graduated bar which can itself be lengthened, shortened, or removed, and is constructed to hold a lens, test-object, or a ground-glass screen.

Tables showing mode of representing various degrees of ametropia are upon the foot-support of the artificial eye, although they are not shown in the figure.

MYOPIA		HYPERMETROPIA	
Correcting Lens in A	Length of Eye	Correcting Lens in A	Length of Eye
−1 D	41·66	1 D	38·45
−2 D	43·47	2 D	37·0
−3 D	45·36	3 D	35·65
−4 D	47·44	4 D	34·38
−5 D	49·7	5 D	33·19
−6 D	52·17	6 D	32·06
−7 D	54·83	7 D	31·0
−8 D	57·77	8 D	30

To represent Emmetropia, adjust the artificial eye so that the index points to 40—the retina is at the principal focus of the lens, when the eye will be emmetropic. If the ground-glass retina is placed at the back, and the eye directed to some distant object, it will be clearly seen as an inverted image on the glass retina. This is the appearance seen on the ground-glass or focussing screen of a camera while taking a landscape photograph. Direct the eye to some near object; the retinal image is out of focus; if a convex lens be now placed in A, its focus coinciding with the position of the object, the latter will form a clear image on the retina. In the living eye this *accommodation* for near objects is accomplished by increasing the convexity of the crystalline lens. In this respect the eye differs from a photographic camera, which otherwise it closely resembles. In taking a portrait, the camera is accommodated for

near objects by increasing the distance between the optical centre of the lens and the focussing screen. The artificial eye with a glass retina is practically a diminutive camera ; the natural eye is analogous, the retina taking the part of the sensitive plate ; the chemical change, however, produced in the retina by the images of external objects is transitory, whereas in a sensitive plate it is permanent.

Remove the ground-glass retina and affix the painted retina. In looking directly into the eye without an ophthalmoscope, nothing can be seen, all is dark within, because the observer's head intercepts the rays of light which should enter the eye, so that by their reflection from the retina the details of the fundus may be seen. The ophthalmoscope was invented to overcome this difficulty : the mirror reflects the light into the eye and the central aperture in it allows the returning rays to enter the observer's eye.

On ophthalmoscopic examination by the direct method, the details of the fundus (painted retina) can be clearly seen if the observer can completely suspend his accommodation, otherwise the details will be ill-defined and only clearly seen by adding concave lenses. It is very difficult at first to relax one's accommodation upon looking at so near an object. The image of the fundus is erect and magnified. If the head be gradually withdrawn from the eye the details will disappear, though the whole pupillary area maintains its illumination ; owing to the rapid divergence of the issuing axial rays, and consequently the rays parallel to them, only a small area of the fundus is seen, yet sufficiently magnified to illuminate the whole pupil.

By the indirect method the fundus details are seen inverted. This is due to the fact that the eye has been rendered so myopic by the strong convex lens held in front of it that its far-point is at the principal focus of the lens (about 3 inches) ; this image is seen by the observer.

Replace the ground-glass retina, and fix in the rod supporting the clip C. Place in A the lens + 10 D. If the ground-glass screen be placed in C 10·5 cm. from the eye, and the latter placed with its retina towards a good light, an inverted image of the markings on the retina will be formed at its conjugate focus on the ground-glass screen.

Myopia can be produced by lengthening the artificial eye to more than 40 mm. Since the retina now lies beyond the principal focus of the lens, only diverging rays can be focussed on the glass retina. Retain the ground-glass screen in the clip C, but remove the strong convex lens. Move the screen along the bar until the cross lines on the glass retina become clearly visible and distinct upon it ; this is the punctum remotum (*p.r.*, or far-point) of the eye. The

longer the eye is made, the shorter the distance of its *p.r.* Replacing the painted fundus and examining by the direct method, no definite details will be seen unless concave lenses be used ; the lowest concave lens with which the fundus details are distinct is the measure of the amount of myopia. If, using the mirror alone, the head be withdrawn, the details of the fundus will be seen distinctly as an inverted image ; this is the real, inverted, aërial image corresponding to the *p.r.* of the eye. The 'far-point' of the myopic eye can be found by the following formula, F being the principal focal distance of the lens=40 mm., *f* the distance of the retina from the lens, *p.r.* the 'far-point ;' then

$$\frac{1}{p.r.}=\frac{1}{F}-\frac{1}{f}$$

So that, if the eye were lengthened to 50 mm., the *p.r.* would be at 200 mm.—

$$\frac{1}{p.r.}=\frac{1}{40}-\frac{1}{50}\text{ ; i.e. } p.r.=200\text{ mm.}$$

In order that a lens shall correct the myopia, it is necessary for its principal focus to coincide with the 'far-point,' so that it will render parallel rays divergent as if they came from that point.

In indirect ophthalmoscopic examination the image will increase in size as the lens is withdrawn from the eye.

By retinoscopy, the shadow will be seen to move in the same direction as the rotation of a concave mirror. Replace the glass retina and fix the ground-glass screen at the *p.r.* of the myopic eye. Impinge upon the back of the glass retina by means of a convex lens a circular diffusion image of some luminous source ; an image of it is formed on the glass screen. Make the diffusion image on the glass retina move upwards ; the image on the screen will move downwards ; *i.e.* the image at the punctum remotum moves in an opposite direction to the movement of the diffusion image on the retina.

To represent Hypermetropia, shorten the eye to less than 40 mm. ; the ground-glass retina now lies within the principal focus of the lens ; only convergent rays, then, can come to a focus on the retina, and since no such rays exist in nature it is impossible to see any clear images of distant objects on the glass retina.

By direct ophthalmoscopic examination the details of the fundus (painted retina) can be distinctly seen without the use of any lens in the ophthalmoscope, because the observer can, by accommodating, focus diverging rays on his retina—*i.e.* by increasing the strength of his own lens and so making up for the deficiency which exists in the

artificial eye or the eye of any person under examination. The accommodation will give way *pari passu* with the addition of convex lenses, allowing the fundus details to be seen distinctly with several different lenses ; the highest, however, with which the details are seen clearly is the measure of the amount of hypermetropia.

If, using the mirror alone, the observer withdraws his head, he will see an erect image of a considerable portion of the fundus, owing to the fact that the emergent rays of a hypermetropic eye are divergent, and that diverging rays from any one point on the retina intermingle with similar diverging rays of adjacent pencils of rays ; consequently, a virtual image of the fundus can be seen.

If F is the principal focal distance = 40 mm., f the distance of the retina from the lens, and *p.r.* the 'far-point,' the latter may be found by the following formula :

$$\frac{1}{p.r.} = \frac{1}{f} - \frac{1}{F}.$$

The shadow, by retinoscopy, will be seen to move in an opposite direction to the rotation of a concave mirror. For an explanation of this phenomenon see Section VI.—Shadow Test.

Astigmatism may be produced by adding a cylindrical lens. Lengthen the eye so that the index again points to 40 mm., thus making it emmetropic. Place in front of it a convex cylinder lens, axis horizontal, so as to make the eye myopic in the vertical meridian. It is now astigmatic, having different degrees of refraction in its two chief meridians. Affix the glass retina so that the cross lines correspond to the chief meridians. If an emmetrope now examines the eye by the direct method, he will notice that the vertical lines are distinct, whereas the horizontal lines which are parallel to the emmetropic meridian are out of focus. If concave lenses are used in the ophthalmoscope, the horizontal lines will come into focus and the vertical lines become indistinct. To understand this phenomenon see Section IV. Similarly, if the painted retina is examined, the vertical vessels in focus point to the condition of the refraction in the horizontal meridian, and the horizontal vessels in focus reveal the refractive condition of the vertical meridian. It is necessary to remember that the highest convex lens and the lowest concave are the estimates of the chief meridians in mixed astigmatism.

An experiment may be shown to demonstrate that the 'fundus-illumination' is oval in astigmatism.

The peculiar features of the different kinds of astigmatism may be readily demonstrated upon the artificial eye by retinoscopy and ophthalmoscopy.

Optical defects of the normal eye.—The eye is sometimes spoken of as if it were a perfect optical instrument; this, however, is very far from being the case. It is, it is true, wonderfully well adapted to its purpose, for the range of its vision extends in a straight line from a few inches from the eye to an infinite distance, whilst with the eyes directed forward, objects can be seen, although indistinctly, which lie as much as 90° on both sides of the head, and this lateral range can be increased still farther on either side by a movement of the eyes—the head remaining fixed; and of course to a much greater extent by movement of the latter. The perfect adaptation of the eye to all the requirements of vision does not depend so much on its perfection as an optical instrument as on its free mobility, the great sensibility of the retina, and the readiness with which the mind interprets the impressions conveyed to it.

Spherical aberration is to a great extent, but not entirely, obviated by the iris, and chromatic aberration is considerable. The cornea is not a perfectly spherical surface,[1] for its vertical meridian generally has a shorter radius of curvature than the horizontal. In consequence of this few people see vertical and horizontal lines with quite equal clearness. There is also a slight amount of irregular astigmatism present in the normal eye, which gives the radiate appearance to stars. The media of the eye, moreover, are not perfectly clear, for in the lens are numerous striæ and spots, besides the regularly radiating striæ which mark its division into sectors, and in the vitreous are a large number of floating cells and fibres. All these structures can be brought into view by throwing light into the eye in an unusual manner so that their shadows are formed on a part of the retina unaccustomed to them. The retina, too, does not form a continuous surface for the reception of visual impression, for besides the large hiatus formed by the entrance of the optic nerve—the 'blind spot'—the blood-vessels of the retina itself pass in front of its sensitive elements and cause linear gaps in the visual field.

The sensibility of the retina varies very greatly at different parts. So great is it at the centre—the fovea centralis—that the average eye can distinguish two points if they are separated by an angular measurement of only one minute, while many eyes can do the same with a somewhat smaller angle; but from this point towards the periphery its sensibility rapidly diminishes, owing to the greater scarcity of the cones, so that as an object is moved towards the peripheral part of the visual field, its colour is first lost and then its form,

[1] Strictly speaking, the cornea is not a portion of a spherical surface at all, but forms the extremity of an ellipse. A small circle described on the blunter extremity of an egg would give a good idea of its form.

although a visual impression, sufficient to indicate the presence of the object and its position, remains longer.

The eye can be so readily directed towards an object, so that its image falls on the fovea centralis, that this indistinct lateral vision is all that is really required for practical purposes; while, owing to our visual impressions being formed as the result of experience, we notice the defects in the visual field so little that most people are quite unaware that they have in each field a gap sufficient to include a man's head at a distance of seven feet.

Visual angle.—It will be seen from what has preceded that the distance between the retinal images of any two points will depend not only on the distance of the two points from each other, but also on their distance from the eye.

Thus in fig. 135, the retinal image $b'a'$ would occupy the

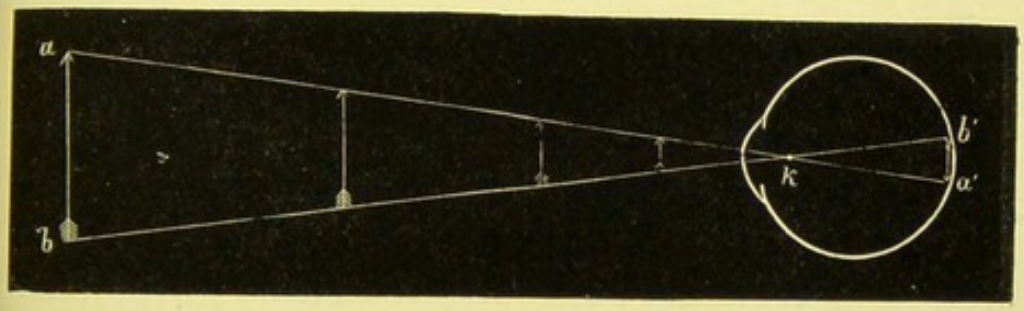


FIG. 135.—Visual Angle.

same position at whatever points on the line $a\,a'$ and $b\,b'$ the points a and b were situated; and if a and b were the terminal points of an object $a\,b$, the retinal image of the object would be of the same size as long as it subtended the angle $a\,k\,b$.

The angle made by the axial rays from the terminal points of an object at the optical centre is called the *visual angle*. The size of the retinal image of an object is in direct proportion to the visual angle under which it is seen; therefore, objects which are seen under the same visual angle have retinal images of the same size.

Visual acuteness.—It is essential to have a standard of normal vision, and some method of expressing numerically departures from it. This is very conveniently supplied by Snellen's test-types, which are those in ordinary use in this country, and of which a copy will be found at the end of this book. These consist of letters of various sizes, the strokes of which the letters

are formed being in every case a fifth of the diameter of the letter. The smallest letters are 9 mm. in diameter, and at 6 metres are therefore seen under a visual angle of five minutes (5′); while each component stroke is seen under an angle of one minute (see fig. 136). This has been found to be the smallest visual angle under which the majority of healthy eyes can recognise an object. If, therefore, the row of smallest letters can be distinctly seen at 6 M, the visual acuteness is said to be normal, or it may be expressed as $V=1$.



FIG. 136. No. 6 Snellen.

Each row of letters has a number indicating the distance at which it must be placed, in order to be seen under a visual angle of 5′, and the visual acuteness may be conveniently expressed by a fraction, the numerator of which is the distance in metres at which the letters are situated, and the denominator the distance at which the smallest letters which can be read would make a visual angle of 5′.

For example: (1) Standing at 6 M, the smallest letters are read $V=\frac{6}{6}$. (2) But, if at 6 M the smallest letters which can be read are those which would make a visual angle of 5′ if removed to 12 M, it is evident that the visual acuteness is only half that of the normal eye, $V=\frac{6}{12}$. (3) The letters which should be seen at 60 M cannot be read until they are brought as near as 3 M, $V=\frac{3}{60}$, and so on.

In this country the distance is sometimes expressed in feet instead of in metres.

Besides the test-types just described, there are others which form a continuous series with them, and which are adapted for distances ranging from 5 M to 0·50 M. These, for distinction, are called Reading-Types, and a sample of them will also be found at the end of the book. They are not so well adapted for testing the visual acuteness as the distance-types, as for near objects the accommodation must be used, and a defect due to weakness of the latter might be mistaken for diminished acuteness of vision. Objects, on the other hand, held near the eye are rather more easily recognised than more distant ones which are seen under the same visual angle, because the amount of light entering the eye in the former case is proportionately greater; for, while the size of the retinal image varies directly

as the distance, the amount of illumination varies as the square of the distance. Notwithstanding this source of error, the reading-types often form a very convenient rough test of the visual acuteness. In this country Snellen's reading-types are less used than those of Jaeger, which are not arranged on any scientific plan, but are simply ordinary printer's types of various sizes from 'Brilliant' to '8-line Roman,' numbered consecutively.

Section III.—Normal Refraction, or Emmetropia.

Def.—*An emmetropic eye is such that all parallel rays entering it while at rest are so refracted that they come to a focus on the retina* (fig. 137).

Thus, the retina of an emmetrope is situated at the principal focus of the dioptric system.

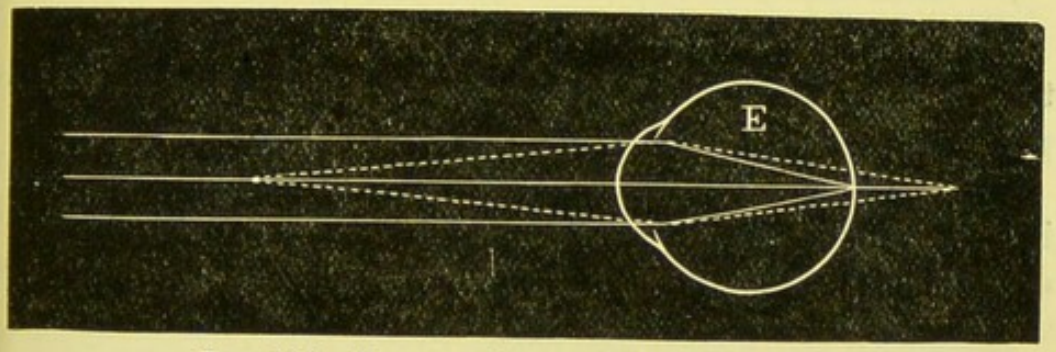


Fig. 137.—Rays entering an Emmetropic Eye.

This refractive condition of the eye is taken as the normal, since it possesses the greatest range of visual power.

An eye at rest is one in which all accommodation is suspended, and is the lowest refraction of any given eye. Rays from near objects in an emmetropic eye at rest do not come to a focus on the retina, but (if produced) beyond it (fig. 137, dotted line).

Since rays from a distance of six metres or beyond enter any eye, for all practical purposes, parallel, objects at or beyond that distance, which subtend an angle not less than 5′, can be distinctly recognised as to their form and nature by an emmetropic eye. The far-point (often written *p.r.*, *punctum remotum*), therefore, of an emmetrope may be considered as at infinity.

The near-point (*punctum proximum*, *p.p.*) varies with age. See Accommodation.

If a biconvex spherical lens be placed in front of an emmetropic eye (fig. 138), parallel rays will be rendered convergent upon entering it, and will come to a focus in front of the retina. Distant vision will be subnormal. It is evident that accommodation would make matters worse.

Rays, however, coming from the principal focus of the lens, or from any adjacent point in the same vertical plane, will come

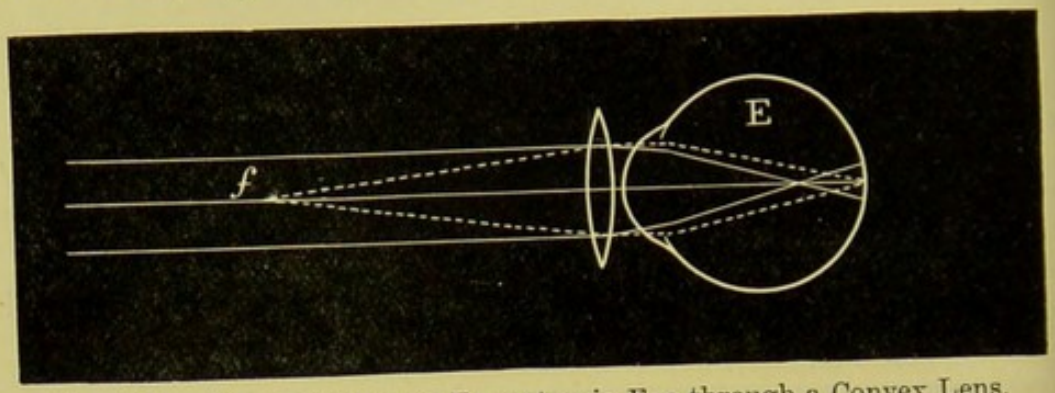


FIG. 138.—Rays entering an Emmetropic Eye through a Convex Lens.

to a focus on the retina (see fig. 138, dotted line); *f* is the real principal focus of the lens.

Conversely, if a biconcave spherical lens (fig. 139) be placed in front of an emmetropic eye, parallel rays will be rendered divergent upon entering it, and will not come to a focus on the

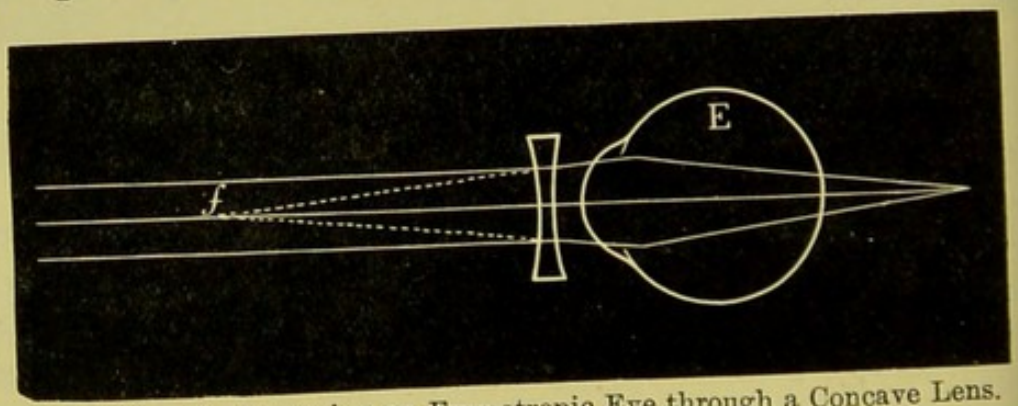


FIG. 139.—Rays entering an Emmetropic Eye through a Concave Lens.

retina, but, if prolonged, behind it. Distant vision will be subnormal. If, however, accommodation be brought into play, it will rectify the visual defect so long as the lens does not exceed a certain strength. In fig. 139, *f* is the virtual principal focus of the lens.

From the foregoing we may conclude that an emmetropic eye can see $\frac{6}{6}$; a low convex sphere will lower its visual power,

and a low concave will *not* do so unless the accommodation be suspended, as when an eye is atropised, or by old age. An emmetrope, if atropised, still maintains perfect distant vision.

It is easy to understand that parallel rays may come to a focus before they reach the retina, or only come to a focus if produced behind the retina.

Thus, in hypermetropia the retina is in front of the principal focus of the dioptric system (fig. 140, H), whereas in myopia it is beyond it (M).

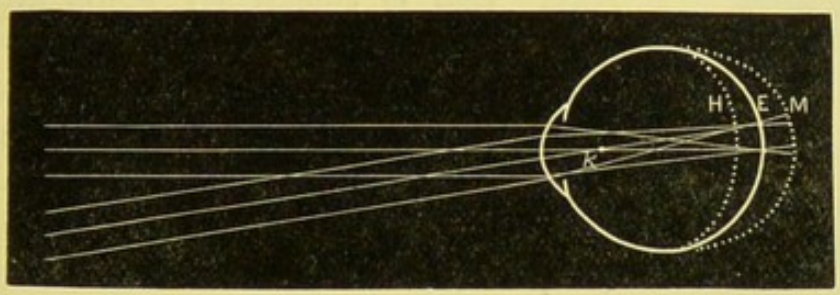


FIG. 140.—Position of Retina in Emmetropia and Ametropia.

Emmetropia, therefore, forms the unit or mean refraction (fig. 140, E), while any departure from this is called an *error of refraction* or *ametropia*.

Accommodation and convergence.—So far the eye has been described as a passive instrument in which images of distant objects only can be formed with any clearness on the retina, for the latter is placed at the principal focus of its dioptric system. The eye, however, possesses the means of increasing its refractive power, and so adapting itself for near objects. The crystalline lens is composed of a somewhat elastic substance, and it is suspended in its position by a membrane—the suspensory ligament—which is stretched tightly across the eye near the junction of the cornea and sclerotic, and attached to the capsule of the lens. By the tension of this membrane the lens is made to assume a flatter shape than it would if left to itself. By the action of the ciliary muscle (see fig. 141) the suspensory ligament is relaxed, and the natural elasticity of the lens then causes it to become more convex, the greatest change taking place in the form of its anterior surface. This muscular act, which is called *accommodation*, because by it the eye is accommodated for near objects, has always associated with it a contraction of the pupil, which prevents the most divergent rays from entering the eye.

Amplitude of accommodation (A.A.) is the total accommodative power of any given eye. It must be distinguished from the *range of accommodation*, which is the distance between the punctum remotum (*p.r.*) and punctum proximum (*p.p.*) They both vary physiologically with age.

As age advances, the substance of the lens becomes less elastic, and the same muscular effort does not then produce so great an increase in its convexity. At the age of ten the accommodation is sufficiently powerful for an object to be clearly seen at 7 cm. ($2\frac{3}{4}$ in.), but after this it gets gradually weaker, so that the nearest point of distinct vision (often written *p.p.*, punctum proximum) recedes farther and farther from the eye, until, at the age of seventy-five, all accommodation is lost.

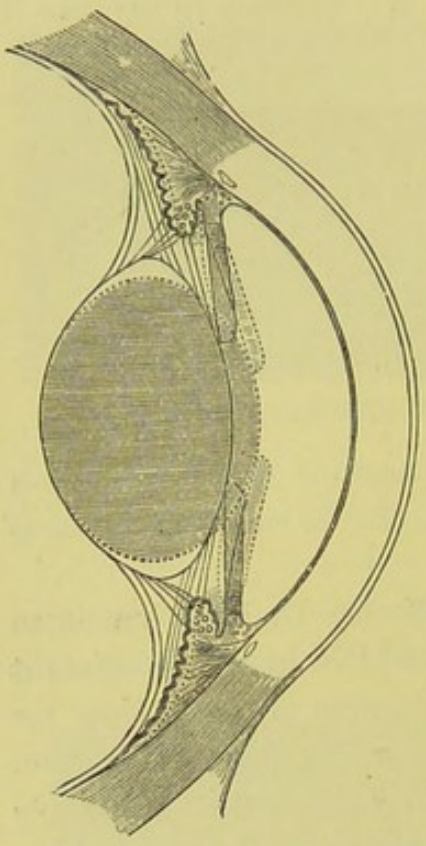


FIG. 141.—Diagram illustrating Accommodation. (After Landolt.)

A knowledge of the strength of accommodation proper to each period of life is necessary in order that any departure from the normal condition of this function may be recognised.

In the following table, opposite each age, is placed in the first column the strength of the lens, in dioptres, which is equivalent to the maximum amount of accommodation which can be used, and which therefore expresses the *amplitude of accommodation*. In the last two columns are given the distances of the 'near-point' in centimetres and inches.

The amplitude of accommodation (A.A.) is measured as follows: Let it be supposed that the person is emmetropic, and that his *p.p.* is 10 cm., then the unit of accommodative power, one dioptre—equivalent to one metre—divided by his *p.p.* in centimetres, is the method for finding his A.A.; thus:

$$\frac{1\text{ D}}{10\text{ cm.}}\text{ or }\frac{100}{10}=10\text{ D of A.A.}$$

Table of Amplitude of Accommodation. (*From Landolt.*)

Age	Amplitude of accommodation	Distance of 'near-point'	
	D	cm.	ins.
10	14	7	$2\frac{3}{4}$
15	12	8	3
20	10	10	4
25	8·5	11·7	$4\frac{1}{2}$
30	7	14	$5\frac{1}{2}$
35	5·5	18	7
40	4·5	22	$8\frac{3}{4}$
45	3·5	28·6	$11\frac{1}{2}$
50	2·5	40·5	16
55	1·75	57	23
60	1	100	$39\frac{1}{2}$
65	0·75	—	—
70	0·25	—	—
75	0·0	—	—

Since his *p.p.* is situated at 10 cm., the rays from that point enter his eye divergent; the lens which renders these rays parallel upon entering the eye is a convex sphere with its principal focus situated at his *p.p.*—*i.e.* +10 D (see p. 409).

Therefore, *the highest convex lens with which a person can see clearly small reading-type at the distance of his punctum proximum is the measure of his amplitude of accommodation.*

The A.A. may also be estimated by concave lenses; the strongest concave lens with which an emmetrope can see $\frac{6}{6}$ is the measure of his amplitude of accommodation.

A hypermetrope uses some of his accommodation so that he may see $\frac{6}{6}$; the amount he uses (the total error) must be added to the A.A. found, according to the method adopted in an emmetrope. Thus: H = 5 D, *p.p.* = 20 cm.,

$$\frac{100}{20} + 5\text{ D} = 10\text{ D} = \text{A.A.}$$

If A.A. is known, and also the amount of H, the *p.p.* can be found.

Let H = 6 D, A.A. = 10 D.

Since 6 D of H is used up for distant vision,

$$10 - 6 = 4\text{ D only for reading, } \frac{100}{4} = 25\text{ cm.} = p.p.$$

In myopia, the amount of error must be subtracted from the A.A., as estimated by the position of the *p.p.*

Perhaps a better and easier plan is first to correct the error, and then to estimate the A.A. by the new position of the *p.p.*

Fig. 142 illustrates the differences between the amplitude and the range of accommodation under different refractive conditions and at different ages. The line N passes through the nodal point of each eye. The vertical lines indicate, in centimetres, different distances from the nodal point. The thick horizontal lines show the range of accommodation in dioptres, from which it will be seen that in A, an emmetropic eye, and D, a very myopic eye, both belonging to persons of the same age and the same amplitude of accommodation (10 D), a very marked difference exists in the *range* of accommodation, the latter only

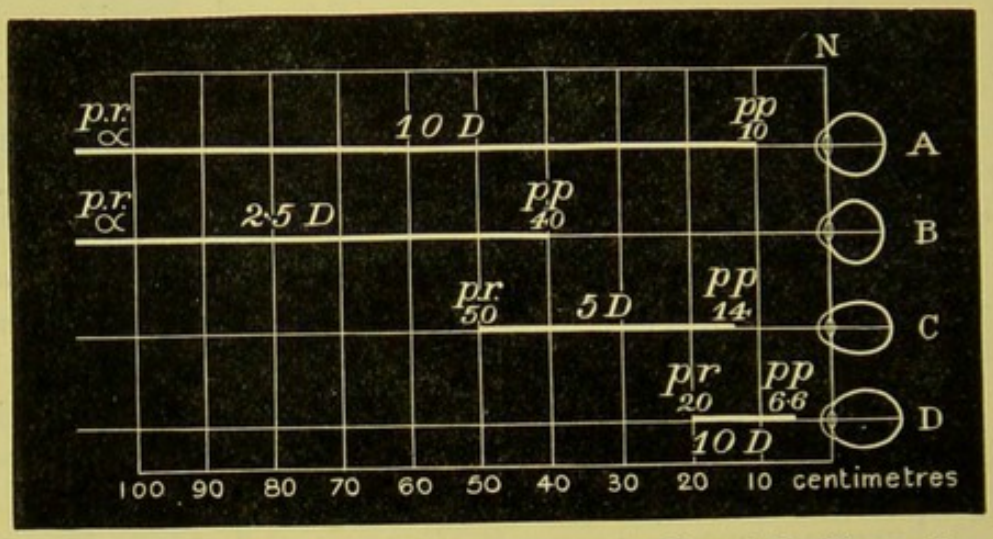


FIG. 142.—Differences between the Amplitude and the Range of Accommodation.

possessing 14·4 cm. B is an emmetropic eye of a person aged fifty; the range is slightly less than in A, but the A.A. is decidedly less, being only 2·5 D. C is a myopic eye of a person aged about thirty-seven, who possesses only half as much A.A. as D, but over twice the range.

When the near-point recedes farther than 25 cm. (10 in.) reading, &c., becomes difficult, because, at the distance at which the book is ordinarily held the whole accommodation available has to be used, and hence fatigue is soon experienced—*accommodative asthenopia*; while if the book is held farther away, only large print can be read, because of the diminution in the size of the retinal images.

When, owing to the failure of accommodation, the 'near-

point' has receded beyond 22 cm. (9 in.), the condition is called *presbyopia* (aged sight), and its effects are obviated by supplementing the accommodation by convex spectacles of such a strength as to bring the near-point back to 22 cm. If the refraction of the eye is normal, the lens which will be required to do this will depend on the age of the patient. The presbyopic correction proper to any age can be found by ascertaining the difference between the amplitude of accommodation which

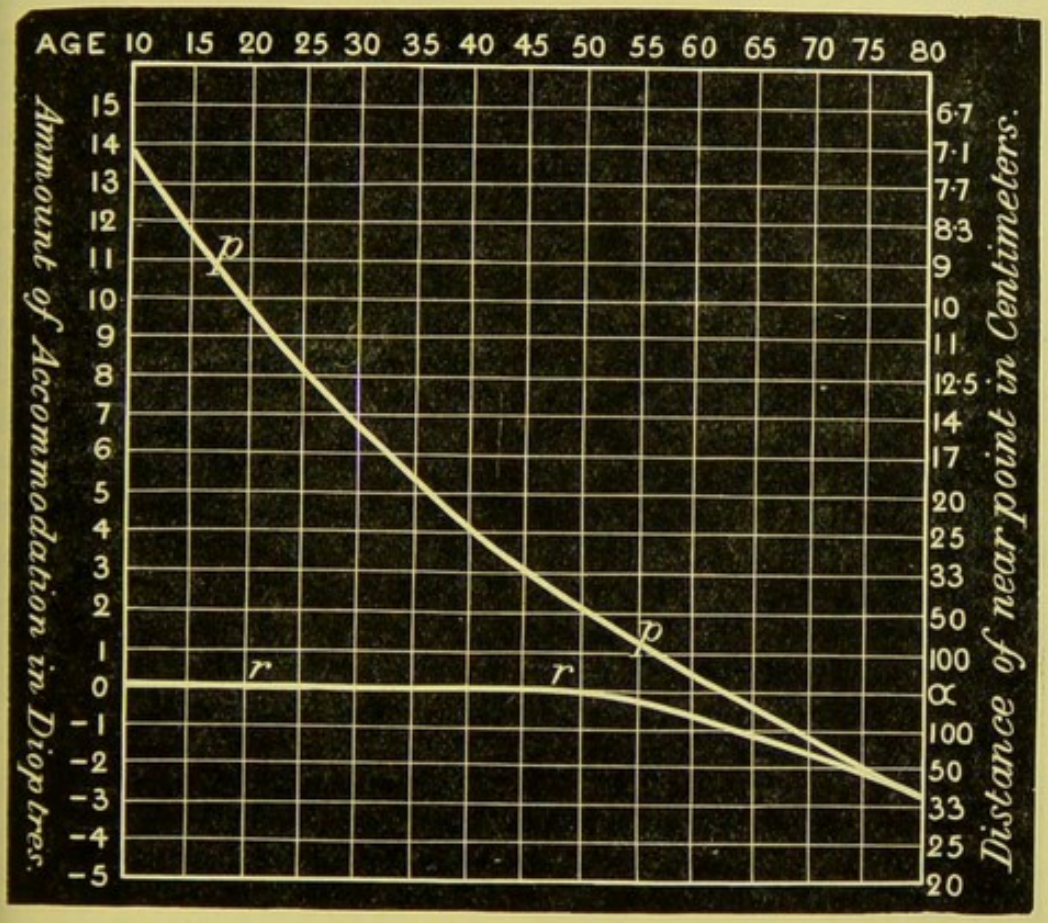


FIG. 143.—Diagram showing the Range of Accommodation at Different Ages. (After Donders.)

corresponds to that age and 4·5 D, which is the amount required to bring the near-point to 22 cm. A useful practical rule to remember is to add 1 D for every five years after forty; thus an emmetrope at forty-five would require sph. + 1 D; at 50, sph. + 2 D; at 55, sph. + 3 D; at sixty, sph. + 4 D, for reading and near work only; beyond the age of sixty, however, this does not hold good. If the refraction is not normal, it must be corrected first, and then the presbyopic correction added to

the glass which is required for this purpose. In cases where the patient requires to see at his work at a greater distance than that at which a book is generally held, glasses slightly weaker than would correct the presbyopia must be given; in such cases, however, the patient is generally the best judge. This subject will be referred to again in a later section.

Loss of accommodation may occur as a pathological affection from defective action of the ciliary muscle, as cycloplegia (see Chap. XV.), spasm, or hysteria; or from absence of the lens, as after solution or extraction for cataract, or when the lens is dislocated.

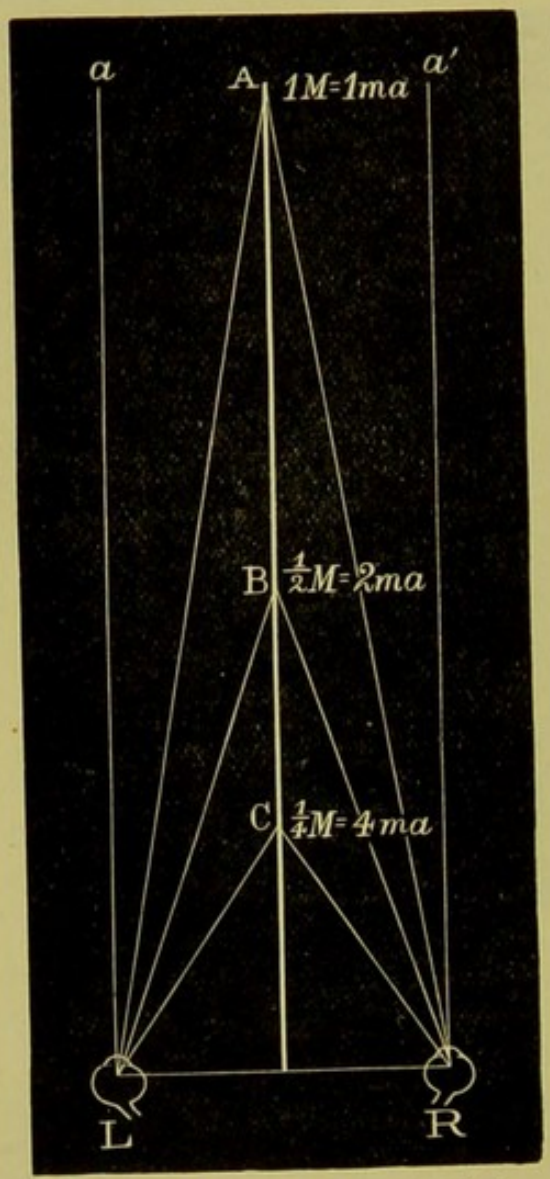


FIG. 144.—The 'Metre-angle.'

Convergence is the symmetrical rotation inwards of the two eyes, so that the visual axes may meet at any point desired between infinity and a few centimetres from the nose. It may be defined as *the maintenance of binocular vision for near objects.*

The range of convergence is the difference between the position of the visual axes for the 'near' and 'far points' of binocular vision. It is measured by 'metre-angles.' In fig. 144, let L and R be the left and right eyes of any person, with their visual axes parallel, directed to *a* and *a'*. Let the eyes converge to an object A at one metre distance: this is the unit of convergence, and is called *one metre-angle* (1 *ma*); at B, half a metre distance, the angle LBR is twice the size of the angle LAR; it is therefore called *two metre-angles* of convergence, *i.e.* the measure of the metre-angle is the inverse ratio of the distance;

just as the measure of the amplitude of accommodation is, in dioptres, the inverse ratio of the distance.

The *absolute* value of the 'metre-angle' depends on the distance between the two eyes, and is constant for each individual. In a person whose eyes are 7 cm. apart, the metre-angle has a value of 2°. If the eyes are 6·4 cm. apart, the metre-angle is equivalent to 1° 50′.

Since accommodation and convergence are associated acts under the control of a common centre in the brain, it is necessary to make a few remarks about their relationship to one another. This is not absolute; there is a slight margin left, so that a little more or less convergence may occur with any given distance of accommodation. This margin is greatly augmented in refractive errors, whilst in emmetropia it is slight.

Thus, an emmetrope wishing to see an object at a distance of 20 cm. would have to converge $\frac{100}{20} = 5$ *ma*, and to accommodate 5 D.

In hypermetropia accommodation is necessary in order to see distant objects; if H = 2 D, 2 D of accommodation is required for distant objects; therefore 2 *ma* of convergence ought to be brought into play. This would produce diplopia, since the images on the fundus would be formed on non-corresponding areas of the retina; so, to avoid a convergent strabismus, convergence must be kept in abeyance for distant objects. In looking at near objects there must, of necessity, be a similar altered relationship between these two forces.

In myopia, on the other hand, no accommodation is required for objects placed at the *p.r.*, which, being at a limited distance, necessitates convergence in order to allow the visual axes to meet at that point; if M = 1 D, convergence = 1 *ma*. Accommodation ought to be 1 D, but it is not needed. If accommodation could not be kept in abeyance without suspending convergence, it is easy to conceive that divergence might ultimately ensue.

The maximum and minimum of convergence are the extremes of the range of convergence; the former has an average of 9·5 *ma*, the latter is a negative quantity equivalent to −1 *ma*.

The measurement is made by prisms, and in order to

appreciate their value it will be necessary to give a brief description of them.

A prism is a wedge of transparent substance, possessing at least two plane surfaces, which are divergent and enclose an angle. The thick end of a prism is called its base, the thin end its apex.

Rays of light passing through a prism are refracted towards its base (see fig. 124, Sect. I.).

The amount of refraction depends upon the strength of the

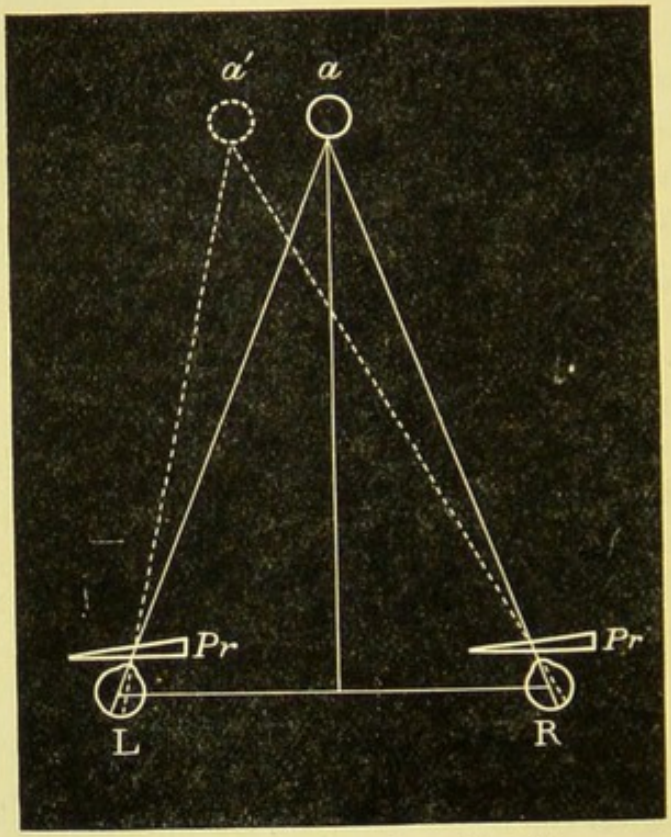


FIG. 145.—Diplopia produced by Prisms.

prism. The strength is equal to half the number of any prism. Prisms are numbered according to the size of the angle formed by the diverging surfaces; thus, a prism of 10° has a deviating strength of 5°. Objects when looked at through a prism appear to be displaced in the direction of its apex.

Example.—Hold a prism of 12° in front of the right eye, with its *base inwards*, and look at a distant object; homonymous diplopia is produced, *i.e.* the image is to the right of its object, displaced to the same side as the eye under cover of the prism. Now converge, and the image and object will separate. Reverse

the prism, *base outwards*—crossed diplopia occurs. Now converge, and the image and object will fuse, *i.e.* a prism of 12° base outwards is easily overcome by convergence.

If in fig. 145 a prism (*Pr*) be placed in front of the right eye (R) with its *base out*, the object *a* will form a retinal image on the fundus of R, external to the yellow spot, and so an image *a'* will be perceived to the left of its object in the visual field (crossed diplopia). Similarly, if a prism be placed in front of L with its *base in*, homonymous diplopia is the result, because L perceives *a* as if it came from *a'*, *i.e.* the object appears to be displaced in the direction indicated by the apex of the prism.

If two prisms of the same strength be placed before the eyes,

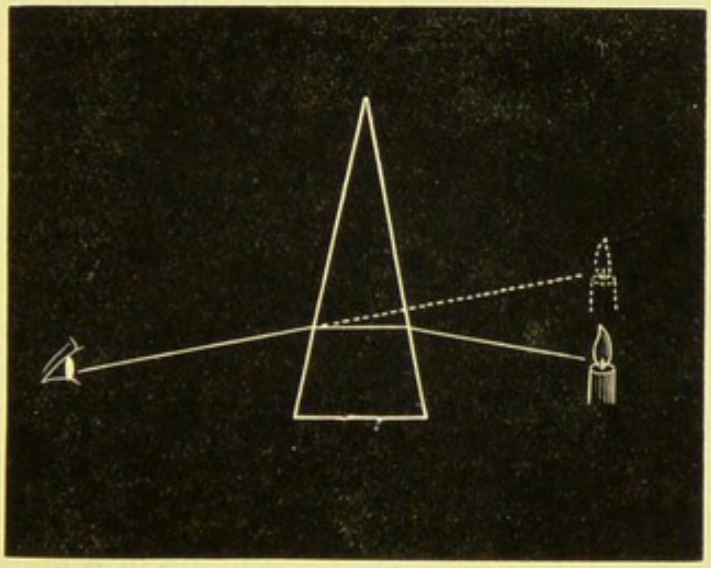


FIG. 146.—Virtual Image caused by a Prism.

one *base in* and the other *base out*, as in fig. 145, lateral displacement of the image occurs, but no diplopia.

Though the object is received on the yellow spot of the observer, yet an apparent displacement of it towards the apex of the prism is noticed. This is the virtual image of the object (see fig. 146). If a prism, base in, be placed in front of one eye of a person who is fixing some distant object, in order to avoid diplopia he turns the eye out so as to allow the object to fall on the yellow spot. The strongest prism, *base in*, that does not produce diplopia of a distant object is the measure of the minimum of convergence; at the same time, it is the measure of the maximum divergence. (This, in emmetropia, is usually equivalent to a prism of 8°, or a prism of 4° in front of each

eye.) Since the eyes are divergent, the rays prolonged backwards would meet behind the eyes at a distance of about one metre; the minimum convergence can thus be acknowledged as -1 *ma.*

Conversely, the highest prism, base outwards, which does not produce diplopia upon looking at an object as near as accommodation will permit, is the estimate of the maximum convergence. It is equal to about 9·5 *ma.*

It is evident from what has been said that prisms with their *bases inwards* relieve convergence, and with their *bases outwards* promote convergence. Consequently, prisms are occasionally prescribed in practice. See Muscular Insufficiency.

A ready test for finding the maximum convergence is to see how near to the nose the patient can fix with both eyes a vertical black line on a sheet of white paper, without diplopia. A more accurate estimation, and one more simple than the prism test, is based upon this principle. The measurement is made by the use of Landolt's dynamometer (fig. 147), which, described in his own words, 'consists of a hollow metallic cylinder, blackened on the outside, which can be fitted on to a candle of ordinary size. The cylinder has a vertical slit 0·3 mm. in breadth, covered by a ground glass. This, being illuminated by the flame of the candle, forms a luminous vertical line, and serves as an object of fixation. Beneath this is attached one end of a tape-measure, that can be rolled up by means of a spring. This is graduated on one side in centimetres, and on the other in metre-angles.

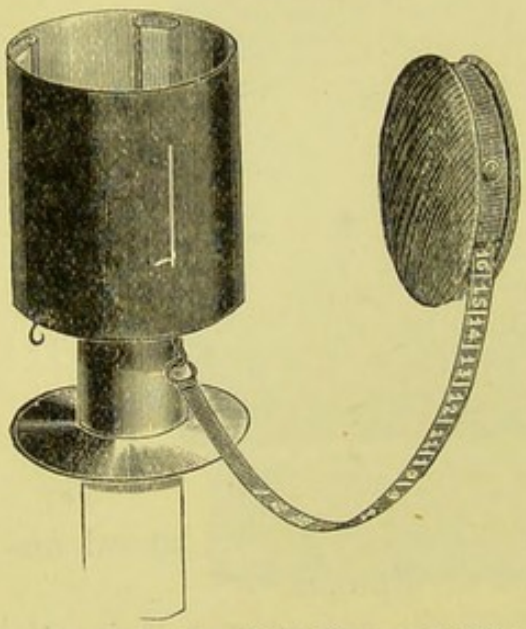


FIG. 147.—Landolt's Dynamometer.

'If it be desired to find the punctum proximum of convergence, allow the spring to roll up the tape until the point is reached, when the luminous slit commences to be seen as double.

Read off on the tape the measure of the maximum convergence.'

Decentration of spherical lenses.—A section of a spherical lens presents the appearance of two prisms, either with their bases touching (convex) or their apices touching (concave). If a sphere be displaced inwards or outwards, so that the visual axis does not pass through its centre, it is clear that the lens will possess a prismatic action upon rays of light entering the eye. If a prism is required for any person wearing spherical lenses, it is only necessary to *decentre* the sphere to produce the combined effect. Convex lenses displaced inwards, and concave outwards, act as prisms with their bases in, and so relieve convergence; convex lenses displaced outwards, and concave inwards, will act as prisms with their bases out, and so promote convergence. The amount of prismatic effect of a spherical lens depends upon its strength and displacement.

The value of prisms in paralytic affections will be described in the chapter on that subject.

Section IV.—Errors of Refraction, or Ametropia.

There are three forms of Ametropia—**Myopia**, **Hypermetropia**, and **Astigmatism**.

If parallel rays come to a focus before they reach the retina, the condition is called *myopia* (fig. 148).

If parallel rays do not come to a focus on the retina, but if prolonged behind it, the condition is called *hypermetropia* (fig. 151).

Thus, a myopic eye is apparently one with a higher refracting system, and a hypermetropic one with a lower refracting system.

If rays are refracted unequally in different meridians of the eye, the condition is called *astigmatism*.

Owing to occasional irregularity of the surface of the cornea from conicity or previous ulceration, rays may be irregularly refracted, and produce distorted images of external objects on the retina; this is known as *irregular astigmatism*, and is practically unassisted by glasses.

If rays are refracted equally in any one meridian, but unequally in different meridians, so that the meridians of the

highest and lowest refractive powers are at right angles to one another, the condition is known as *regular astigmatism*, and is greatly benefited by the use of proper glasses.

It must be understood that in speaking of the refraction of an eye the accommodation is always assumed to be relaxed, unless mentioned to the contrary.

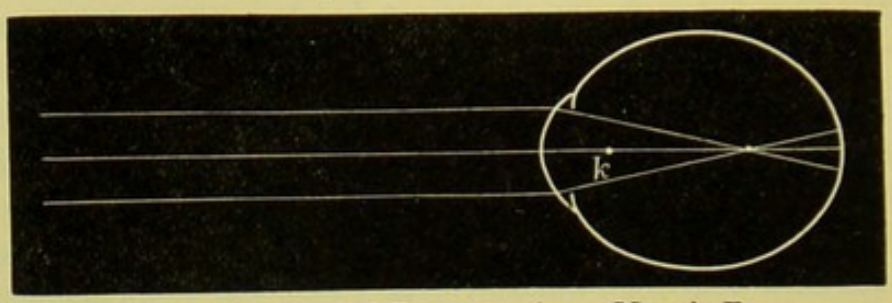


FIG. 148.—Parallel Rays entering a Myopic Eye.

(i.) **Myopia** (fig. 148). DEF.—*Myopia is that condition in which parallel rays come to a focus before they reach the retina—i.e.* the retina lies beyond the principal focus of the dioptric system. This may be due (1) to the antero-posterior axis of the eye being too long, or (2) to the refraction of the eye being too great. The first, which is called *axial myopia*, is by far the more common; the second, *refractive myopia*, may be due to an increase in the refractive power of the nucleus of the crystalline lens, and is sometimes met with in the early stages of nuclear cataract.

Since the retina lies beyond the principal focus of the dioptric

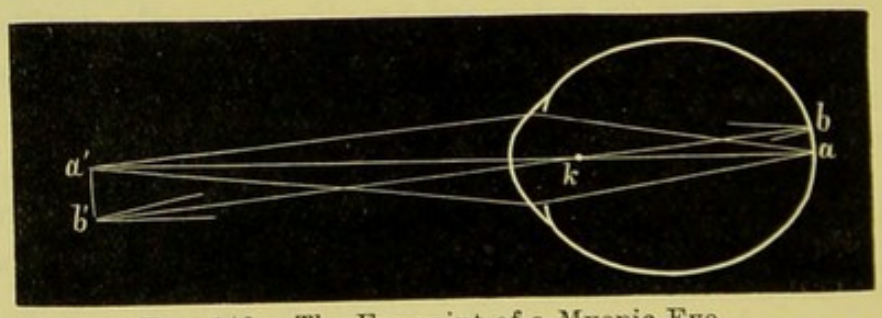


FIG. 149.—The Far-point of a Myopic Eye.

system of the eye, rays from any point (*a*, fig. 149) on the retina do not leave the eye parallel, as in emmetropia, but converging (compare fig. 129 on p. 390), and they will therefore meet at a focus (*a'*) in front of the eye. Conversely, the only rays which can come to a focus on the retina, while the accommodation is at rest, are diverging rays from points which lie in the same

plane as a', as, for instance, b'. Since rays coming from a' and b' come to a focus at a and b respectively, it follows that a retinal image would be formed of any object of which a and b were the terminal points.

If the accommodation were used, rays which were more divergent—*i.e.* coming from a nearer point than a'—could be brought to a focus on the retina; but under no circumstances could this occur with those which are less divergent—*i.e.* coming from a greater distance than a'. For this reason a' is called the '*far-point*' of the eye, as it is the farthest point of distinct vision, and may be defined as the conjugate focus of the yellow spot; it is positive and finite.

Not only is an image of an object, which is situated at the far-point of a myopic eye, formed on the retina, but a real inverted image of the fundus is formed at the far-point (see p. 386).

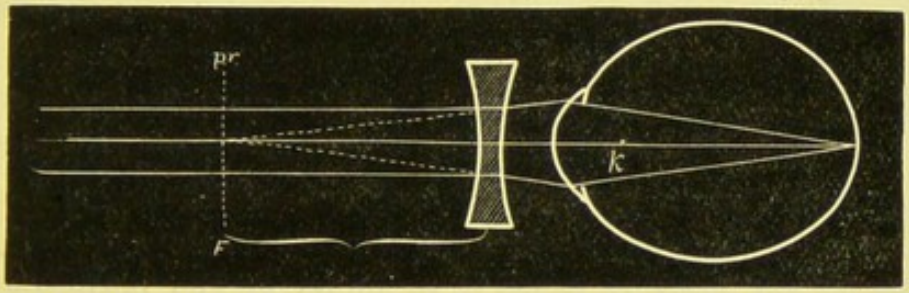


FIG. 150.—Parallel Rays entering a Myopic Eye through a Concave Lens.

We have seen that to the emmetrope distance alone forms no limit to vision; the myope, on the contrary, has clear vision of no objects situated beyond his far-point: hence the popular name for myopia—'short-sightedness'—is a good one.

Rays, coming from a point beyond the far-point of a myopic eye, can be focussed on the retina by rendering them as divergent as they would be if they came from the 'far-point;' for parallel rays this would be accomplished by a concave lens of such a strength, and placed in such a position, that its principal focus would coincide with the 'far-point.' Thus, in fig. 150, the far-point is at *pr*; rays, therefore, which diverged from this point would be focussed on the retina; if, now, a concave lens be placed in front of the eye, its focus being at *pr*, it will render parallel rays as divergent as if they came from that point, and so enable them to be focussed on the retina.

Myopia is, as we have seen, usually the result of an elongation of the antero-posterior diameter. The eye is generally also enlarged in other directions, but to a less extent. Although the tendency to myopia is frequently inherited, that condition is itself seldom present at birth, but comes on during childhood. The essential condition for the production of myopia would seem to be a diminished power of resistance in the ocular tunics; it is, however, a disputed point what the anatomical lesion is which causes the weakening. Whether any such anatomical weakness, congenital or acquired, exists or not, it is certain that myopia is brought about by a pernicious habit of prolonged and excessive convergence, an abuse of one of the most important functions of the eye; and by the association which exists between it and accommodation, this latter and equally valuable function is similarly ill-used. The most potent cause which gives rise to this condition is the employment of the eyes in childhood for near work in a defective light. To compensate for the paucity of light an attempt is made to obtain larger retinal images. The head is held down close to the book; this necessitates a strong effort of convergence in order that binocular vision may be maintained, and a corresponding effort of accommodation is made by each eye. The action of the recti muscles on the globe tends, if its tissues are weak, to cause it to bulge at the posterior pole, where it is unsupported by muscles. The eye has not attained its full growth, and its circulation, like that of all growing organs, is active and easily influenced by causes which would not affect a fully developed organ. The obstruction to the return of blood by the compression of the cervical veins produced by the position of the head, and the action of the recti and ciliary muscles, induces a state of chronic congestion which weakens the investing tunics. There is possibly also combined with this, in some cases, an increased activity in the secretion of the intra-ocular fluid, so that, while on the one hand the power of resistance of the eye is diminished, on the other the forces tending to its distension are increased.

In the worst cases a chronic inflammatory process is set up in the sclerotic and choroid at the posterior pole, and the elongation of the eye rapidly increases (*progressive myopia*), while the choroid becomes thinned and atrophied, the changes usually

commencing in the portion adjacent to, and on the outer side of the optic disc.

Clinically, myopia may be divided into *simple* and *progressive*. Simple myopia is by far the more frequent variety met with, and is characterised by the error being low in amount, by the absence of any marked fundus change, by the visual acuity being normal, and by having no tendency to increase after the proper correction has been prescribed. Simple myopia may increase very gradually, even after the glasses have been ordered; in such cases it will often be found upon inquiry that the glasses have only been used for distance and ignored for near work. Myopia is rarely seen before the age of ten; it occurs equally in the two sexes; is markedly hereditary, though very rarely congenital. Progressive myopia, often called malignant or pernicious myopia, is diagnosed by the necessity of frequent changes in the glasses worn, by the marked fundus changes, and by defective visual acuity. A constant aching pain may be present in both eyes, but is in no way characteristic. Prominence of the globes is sometimes seen, and the elongation of the eyeball may often be made evident by looking at its outer surface when the eye is turned in.

On examining the fundus, the choroidal coat seems the main tunic at fault; the change usually commences as an atrophy of the choroid which exposes the sclerotic to view, and so produces the appearance of a white or yellowish-white area extending to a variable extent from the optic disc. At first it is crescentic in shape, and confined to the outer border of the disc, as in fig. 1, opposite p. 181; generally its border presents several patches of pigment. Later on, this crescent becomes irregular in shape, increases in size, and so extends farther towards the yellow spot, and may surround the disc; very frequently associated with this condition are isolated patches of choroiditis and atrophy (see fig. 2). In its early stage it is called a *myopic crescent*, although a similar appearance is occasionally seen in emmetropic or hypermetropic eyes—*congenital crescent* (see p. 203); in its more fully developed condition it always indicates that a considerable bulging (*posterior staphyloma*) has taken place at the posterior pole of the eye.

Many other pathological changes may be met with in myopic eyes, such as detachment of the retina, retinal hæmorrhages;

general thinning of the choroid, so that a reticulated vascular groundwork is seen beneath the retinal vessels; the lens may become dislocated, an attempt of Nature to rectify the optical defect of the eye, or show irregular opacities. The vitreous is usually more fluid than natural.

A myopic eye presents other peculiarities besides those already mentioned; thus, the anterior chamber is frequently of great depth, the ciliary muscle is elongated, its transverse fibres being defective. The optic nerve enters the sclerotic obliquely, and the white matter of Schwann often extends to the level of the retina over the whole disc, so that the physiological cupping is absent. The nerve-sheath, instead of ceasing at the point where the nerve enters the sclerotic, is prolonged a short distance into its substance, a condition which must still further weaken this part of the eye. The angle made by the visual line and the optic axis is smaller than in emmetropia; indeed, in some cases the visual line lies on the outer side of the optic axis, and the angle γ (see p. 394) is then said to be *negative*.

Progressive myopia is pathological, and dependent on organic changes, whereas simple myopia of low degrees may be taken as a further development of the eyeball, fitting it for some higher and special purpose.

Though these two chief varieties have alone been described, many other intervening grades are met with, which cannot properly be classed under either heading.

When myopia has once become established, some of the conditions which combined to produce it are removed; thus the accommodation is used less, or not at all, and, since accommodation and convergence are associated acts, the myope finds it easier to give up convergence, and to use one eye only at a time for near vision. The elliptical shape assumed by the eyeball is less adapted for rotation within Tenon's capsule than the more spherical form of the emmetropic eye, and this also renders convergence difficult. In a short time the power of convergence becomes so impaired that it can be maintained, even by an effort, only for a few seconds, and before long may be altogether lost, and one eye remain in a state of divergence. See Divergent Strabismus.

The action of the ciliary muscle and internal recti having been in this way annulled, the myopia may in favourable cases remain stationary; such eyes are, however, liable to suffer from

an increase of their myopia if the general health is in any way impaired; and patients—mostly women—are not unfrequently met with who, having had a high degree of myopia since childhood, suffer after middle life without any obvious cause from its rapid increase, with atrophic changes in the choroid, the appearance of opacities in the vitreous, which is unduly fluid, and in the lens.

Apparent myopia.—A person may be emmetropic or hypermetropic, yet by subjective, and even objective, tests appear to be myopic. This is due to tonic spasm of the ciliary muscle, which does not relax in the dark room or under a convex lens. It is very apt to mislead a novice. The near vision is good, distant vision bad; the real nature of the condition is only revealed by thoroughly paralysing the accommodation by the use of atropine. It is seen more often in hypermetropes, occasionally in emmetropes, and rarely in myopes with error of low degree, giving it an appearance of being much greater than it really is.

Treatment of myopia.—This is chiefly prophylactic, and depends upon the removal of all conditions likely to cause it; this cannot be too forcibly impressed on all who have to do with the education of the young. It is most important that the light should be good; it should on no account be facing the pupils, and by preference should come from the left side for writing, while the desks and seats should be so arranged that no stooping is necessary. For reading, the type should be clear, and not too small.

Progressive myopia is treated on hygienic principles: a nourishing diet, tonics, and change of air—a sea voyage if possible—avoidance of all work with the eyes; glasses in the progressive stage are, therefore, not required.

The treatment of myopia by glasses will be considered in a later section.

(ii.) **Hypermetropia** (H, fig. 140, and fig. 151). DEF.—*Hypermetropia is that condition in which parallel rays entering an eye at rest are so refracted that they do not come to a focus on the retina, but, if produced, behind it—i.e.* the retina lies in front of the principal focus of the dioptric system of the eye. It may be due to the antero-posterior axis of the eye being too short—*axial hypermetropia*—and this is the common form; or to the

refractive power of the eye being diminished by flattening of the cornea, diminished refractive power in the lens, or absence of the lens—aphakia.

Since the retina lies in front of the principal focus, rays from any point on it will be divergent on leaving the eye (fig. 151),[1] and the conjugate focus of any such point will therefore be be-

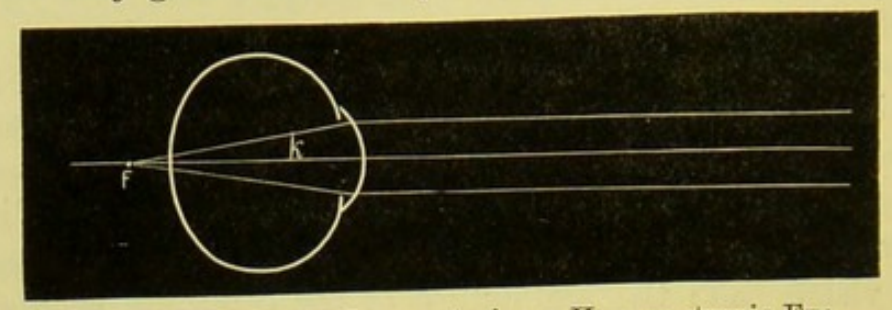


FIG. 151.—Parallel Rays entering a Hypermetropic Eye.

hind the eye, at the point where the diverging rays would meet if prolonged backwards. The *punctum remotum* (fig. 152) is therefore *negative* and *virtual*. As in myopia, an image of the fundus is formed at the far-point, but in this case the image is erect and virtual.

Since the rays from the retina are divergent on leaving the eye, it is evident that only convergent rays can be focussed on the retina; but in nature there are no such rays, hence a hyper-

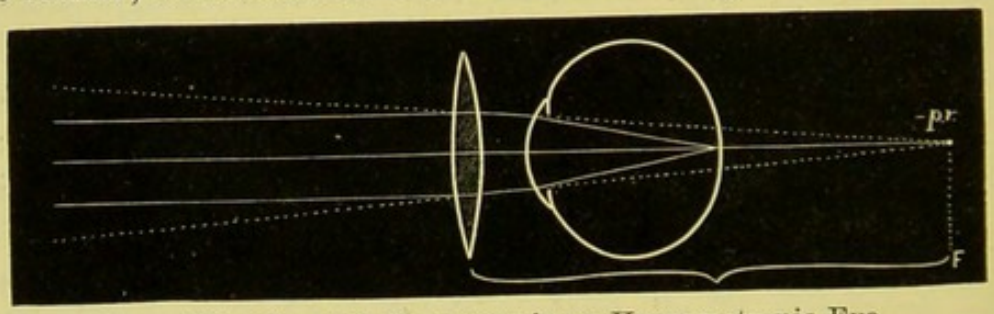


FIG. 152.—Parallel Rays entering a Hypermetropic Eye through a Convex Lens.

metrope, with his accommodation relaxed, has no distinct vision of any objects, but by means of the accommodation the refractive power of the eye can be increased, and parallel, and even divergent rays be brought to a focus on the retina if the ciliary muscle is sufficiently powerful. The muscular effort required will, however, be great in proportion to the nearness of the object, so that such eyes tire comparatively soon, if continuously fixed on near objects, while more distant ones may be viewed

[1] Compare also figs. 127 and 131.

for a considerable time without fatigue; hence the popular term 'long-sightedness.' This condition must not be confounded with that of presbyopia, in which the refraction may be normal, but, the accommodation having become weakened from age, near vision is impaired.

We have seen that converging rays are the only ones which can be focussed by a hypermetropic eye with its accommodation at rest, and that there are in nature no such rays; parallel or divergent rays may, however, be rendered convergent by a convex lens. Thus if an eye were hypermetropic to such an extent that its far-point were 20 cm. behind the cornea, a lens of such a strength, and so placed, that its principal focus coincided with this point would give to parallel rays the required amount of convergence, and cause them to come to a focus on the retina without any accommodation being used, so that such an eye, with its hypermetropia corrected in this way, would see distant objects under the same conditions as the emmetropic eye (fig. 152).

Since the defective vision due to hypermetropia can be obviated by the use of the accommodation, a small amount may exist without causing any symptoms; if, however, a hypermetrope is called upon to use the eyes much for near objects, trouble, varying in degree and kind in different individuals, is experienced. In slight cases the eyes become tired and bloodshot after being used for some hours. In others the work or book has to be laid aside after a few minutes, owing to the sight becoming dim, or the eyes filling with tears—a group of symptoms often classed under the name of asthenopia, or 'weak sight.' In others, again, reading is always followed by headache, which occasionally is so severe that it is attributed to cerebral causes, and the subject of it condemned to spend his or her time in idleness, when the whole trouble might be removed by correcting the hypermetropia with suitable glasses.

Hypermetropia is a congenital defect due to an imperfect development of the eyeball, but it is seldom discovered until the child begins to learn to read. The symptoms in children differ somewhat from those met with in the adult. Often one of the first indications of there being anything wrong is that the child holds the book very close to the face, and is therefore supposed

to be short-sighted. Myopia, however, in young children is rare, and the presence of hypermetropia under these circumstances should always be suspected. The myope obtains clear images of the minutest objects if held within his range of vision, and therefore reads the smallest type with ease; the hypermetrope, on the other hand, can only obtain clear retinal images by using his accommodation, and the nearer the object, the greater is the effort required; but the size of the retinal image increases in proportion as the distance is decreased, and increases at a greater ratio than the circles of diffusion caused by imperfect focussing; hence the child will sometimes prefer to hold the book so near that the ciliary muscle is unequal to the exertion necessary to focus the rays on the retina, because by that means he obtains a large image with less muscular effort than if he held it at a distance for which his accommodation was sufficient.

In other cases the efforts made by the ciliary muscle to respond to the call made upon it result in the production of a tonic contraction by which the eye is maintained in a condition of accommodation for a near point—*apparent myopia* (see p. 421).

In many instances of hypermetropia, generally of moderate degree, the accommodation is only equal to the necessary effort when it has *convergence* associated with it; hence the child (these cases mostly occur in children) suffers from no defect of vision, but develops a *convergent strabismus*. This subject will be considered more fully in a subsequent chapter; it is sufficient here to note the fact that a greater amount of accommodation can be used if convergence is associated with it than if used alone; and that convergent strabismus in a child is an almost certain sign of hypermetropia.

(iii.) *A*. **Regular astigmatism** (fig. 153). DEF.—*Astigmatism is that condition in which rays entering the eye are refracted unequally in different meridians.* In considering optical principles and the laws of refraction, we saw that rays from any point, being refracted at a spherical surface, again came to a focus, and formed an image of the point. If, however, one meridian of the refracting surface had a different curvature to the others, it is evident that their focal distances would also be different, and that the rays would therefore no longer all be focussed at one point. Such a surface is therefore said to be

astigmatic. A familiar example of an astigmatic surface is the bowl of a spoon.

In surfaces which are regularly astigmatic—which the bowl of a spoon is not—the various meridians have the same curve throughout. Those having the longest and shortest radius of curvature are called the principal meridians, and are always at right angles to each other.

It will be necessary to consider in detail the action of an astigmatic surface. In fig. 153 let rays from a point f fall on an astigmatic surface $acbd$, and let the conjugate focus of f be at f'_2 for rays which pass through the vertical meridian ab, and at f'_1 for those which pass through the horizontal meridian cd; it is evident that the section of the cone of rays after refraction

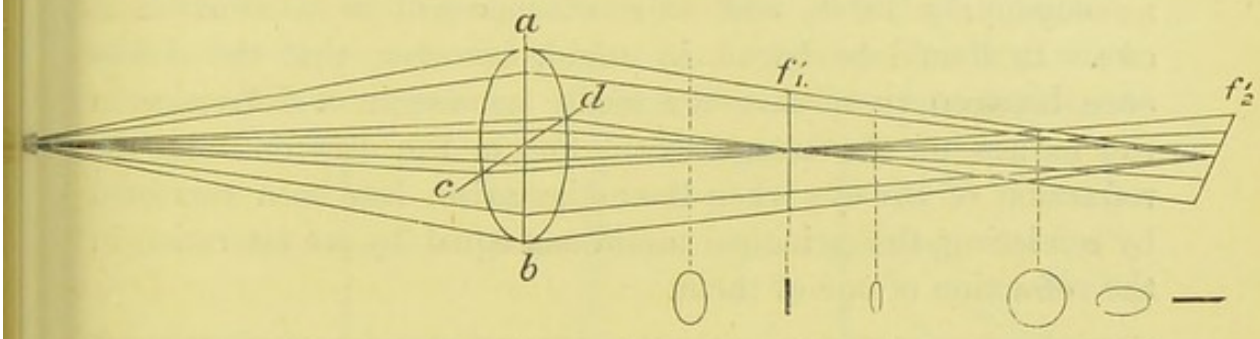


FIG. 153.—The Course of Rays in Astigmatism.

will vary in shape according to the position at which it is made; thus, between the refracting surface and f'_1 it will be an oval diminishing in size towards f'_1, the horizontal meridian shortening more rapidly than the vertical; so that as we approach f'_1 we get an oval gradually becoming narrower, until at f'_1 the section is indistinguishable from a vertical line; between f'_1 and f'_2 the vertical diameter will continue to diminish, while the transverse will increase, so that we obtain successively an oval with a long vertical diameter, a circle, an oval with long transverse diameter, and at f'_2 a transverse line. Hence we get this rule:

If rays from a point are refracted by an astigmatic surface, a linear image of the point is formed at the focus of each principal meridian; and the direction of the line is at right angles to that of the meridian at the focus of which it is formed.

If the above rule be kept in mind, all the phenomena of refraction which occur in an astigmatic eye will be readily understood.

Although we have spoken of the cornea as a spherical surface, it is rarely strictly so; usually its vertical meridian has a somewhat shorter radius of curvature, and therefore a greater power of refraction than the horizontal, so that most eyes are astigmatic in a very slight degree; it is only, however, when the difference between the principal meridians is sufficient to interfere with vision that the defect comes under the notice of the surgeon. Astigmatism of the cornea may be increased, diminished, or neutralised by a similar condition in the crystalline lens.

Astigmatism is, then, the condition in which the eye refracts differently in its different meridians. It is usual to classify it into five varieties, which are enumerated in the accompanying table, and this arrangement is a convenient one. It should be borne in mind, however, that the difference between these does not really consist in a difference in the nature of the astigmatism, but in the difference in the refraction of the eye when the astigmatism has been corrected by rendering the principal meridians equal by an alteration in the refraction of one of them.

Variety of astigmatism	Refraction of the principal meridians	Condition to which the eye may be brought by correcting the astigmatism
1. Simple myopic	Emmetropic / Myopic — MAs	Emmetropia
2. Simple hypermetropic	Emmetropic / Hypermetropic — HAs	Emmetropia
3. Compound myopic	Both myopic — MMAs	Myopia
4. Compound hypermetropic	Both hypermetropic — HHAs	Hypermetropia
5. Mixed	Myopic / Hypermetropic — MHAs	Myopia or hypermetropia according to which meridian is altered

In simple astigmatism the retina lies at the focus of one of the principal meridians, and the retinal image of a point will therefore be a line at right angles to that meridian. This can be impressed on the memory by a simple experiment. Let the reader render his own eye astigmatic by placing a cylindrical lens in front of it; the axis of the cylinder, shown by marks on

the glass, will then be the direction of the unaltered, or emmetropic, meridian; if, now, a point of light be looked at, obtained by looking at a pin-hole aperture in a card held close to a flame, the point will be seen as a line of light; and in whatever position the lens is held, the direction of the line will always be at right angles to the axis of the cylinder—*i.e.* to the emmetropic meridian.

If now, under the same conditions, a straight line be looked at, it will be found that it is only seen clearly when its direction is at right angles to the emmetropic meridian; this is because every point of the line is seen as a minute line, and may be explained as follows: If, instead of a luminous point as is seen by looking at a pin-hole aperture in front of a light in the manner just described, a black point or dot be seen, it will, to an astigmatic person, appear to be elongated into a linear image parallel to the ametropic meridian. A line is merely a succession of



FIG. 154.—Cross-lines as seen by an Emmetropic Eye, and by two Astigmatic Eyes.

points or dots, so close together as to be fused into a linear object; so, if astigmatism exists in the horizontal meridian, each of these dots, the elements of a line, appears linear horizontally, and a horizontal line would appear black and clearly defined, owing to the overlapping of the linear diffusions of its component elements; a vertical line, however, will show these linear diffusions, and will consequently appear blurred and ill-defined (see fig. 154).

Hence the following rule:

An eye with simple astigmatism (one of the principal meridians emmetropic) can only see clearly lines whose direction is at right angles to its emmetropic meridian.

B. **Irregular astigmatism** exists in a very slight degree under normal circumstances in most, if not in all, eyes, from lenticular defect. The lens-fibres are the cause of this slight aberration, and give rise to the apparent existence of radii to

stars. If a star be looked at through a small aperture, not more than half a millimetre in diameter, no radii will be visible. This defect does not cause any inconvenience in ordinary vision. Irregular astigmatism, dependent upon conical cornea or previous corneal ulceration, is a source of great annoyance and visual defect, and cannot be remedied by the use of glasses. External objects form distorted images on the fundus, and are perceived as such. Looking through a badly made pane of glass, distortion of trees and other objects is noticed; this is the condition perceived by an eye with irregular astigmatism, only to a greater degree.

Asthenopia, or subjective signs attending ametropia, &c.—It is advisable to make a few remarks about the symptoms of refractive errors and defective accommodation. The patient nearly always complains of *frontal headache* or pain at the back of the eyes; *inability to read or to do near work* for any length of time without the words running into one another, or the objects becoming blurred; and the eyes are said to water, smart, and become red—*conjunctival congestion*. These three constitute the most marked symptoms, and suggest a prompt attention to the refractive condition of the eye. The cause of asthenopia is due to the associated acts, convergence and accommodation, being in some way interfered with. In myopia, convergence seems the function at fault; in hypermetropia and presbyopia, accommodation appears to produce these symptoms; therefore, the former has been called *muscular asthenopia*, and the latter *accommodative asthenopia*. But the symptoms are not produced in either case by a fatigue of one function, but by *the difficulty of working the two together*, owing to the disturbance wrought by the ametropia upon their association (see p. 411). It is a well-known fact that these symptoms disappear when the error is corrected or when a concomitant squint develops. In the former case, the proper association of these functions is restored; in the latter, it is broken, *i.e.* there is a complete functional disassociation.

If there are different refractions in the two eyes—*anisometropia*—for example, myopia in one, and hypermetropia in the other, or different forms of astigmatism—the ametropic symptoms are usually pronounced.

Section V.—Lenses used in Testing Refraction. The Ophthalmoscope.

(i.) **Trial lenses.**—Before describing the various methods of ascertaining the refraction of an eye, it will be necessary to make a digression in order to explain the principles on which the lenses used for this purpose are numbered, and to explain the nature and use of the ophthalmoscope, which is also used for the same purpose.

In this country there are two modes in use of numbering lenses.

The one is to give to each lens a number expressing its focal length in inches; thus, we speak of a 3-in. or 6-in. lens. There are several objections to this method: in the first place, since the strength of the lens is in inverse proportion to its focal length, it is necessary to invert the numbers in order to make them represent the relative power of the lenses; so that in calculating the power of a lens we should speak of it as a $\frac{1}{3}$rd or $\frac{1}{6}$th; this becomes inconvenient when several have to be added or subtracted. Then, in the higher powers the intervals between the lenses are necessarily unequal. Another great drawback to the system lies in the fact that the inch has a different value in different countries; and as many opticians use foreign glasses, it is not always clear what is meant by a particular number.[1]

The other system of numbering lenses is based on the metrical system of measurement, and is now in very general use. The unit is a glass of a metre focal length, and this is termed a dioptre (1 D); all other lenses are enumerated as fractions or multiples of this; thus, a lens having a focus of two metres would be half this strength, and would therefore be 0·5 D, while one having a focus of half a metre would be 2·0 D, a third of a metre 3·0 D, and so on. The focal length of any lens numbered on this system is found by dividing a metre by the number of the lens; thus, 4·0 D would have a focal length of 25 cm., or 10 English inches.[2]

A case of trial lenses should contain pairs of convex and

[1] 1 English inch = 25·3 mm. 1 Paris inch = 27·07 mm.

[2] The relation of centimetres to inches is approximately as 5 to 2.

concave spherical lenses from 0·25 D to 20·0 D, and cylindrical lenses convex and concave from 0·25 D to 6·0 D.

Spherical lenses have been already sufficiently described, but a few words of explanation are necessary as to the nature of the cylindrical. One surface of such a lens is, as the name implies, a portion of a cylindrical surface; the other is usually plane. If from a portion *cdef* (fig. 155) of a glass cylinder AB, of which *ab* is the axis, a circular piece be cut out, its vertical diameter *hi*, parallel to the axis *ab* of the cylinder, will be equal in thickness throughout its whole length, and cannot, therefore, alter the relationship of parallel rays; it is called the axis of the lens. The horizontal meridian *kl* will be thicker at its centre than at its extremities, being in section plano-convex, and will have the power of bringing parallel rays to a focus. A circle one inch and a half in diameter cut out of such a portion of a glass cylinder would constitute a convex cylindrical lens (+cyl.). Assuming the posterior half of the glass cylinder to be hollow as at H, it is easy to conceive that a plano-concave cylindrical lens (−cyl.) could be obtained in a similar manner; the plane meridian would still coincide with the axis of the cylinder, while the most concave would be at right angles to it. The direction of the axis of the cylinder is marked on the glass either by two lines, one at each side, or by a portion of the lens on each side being ground with the edges of the ground portions parallel to the axis; this meridian, being plane, has no refractive power. The lens is numbered in accordance with the refraction of the meridian of curvature—*i.e.* the one which is at right angles to the axis; thus, a cylindrical lens of 6 dioptres (6 D cyl.) means that the refracting

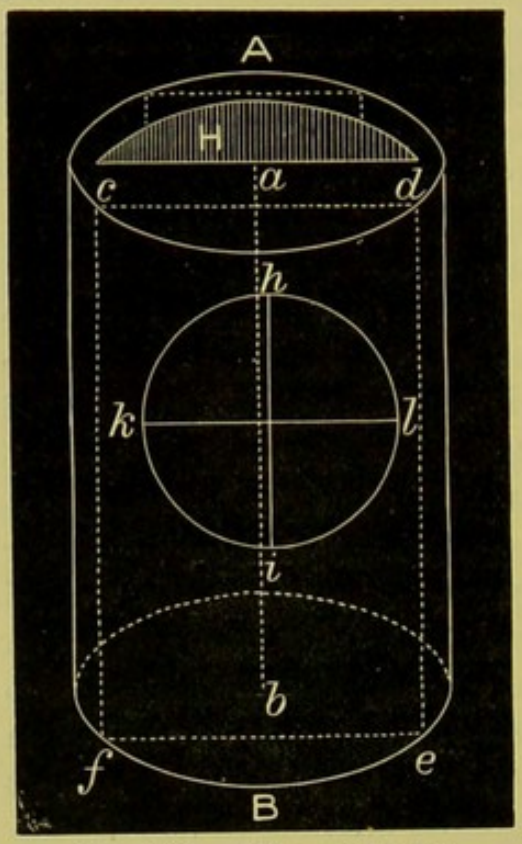


FIG. 155.—A Glass Cylinder.

power of the meridian of curvature is equal to that of a lens of 6 dioptres.

From the nature of a cylindrical lens, it follows that the addition of one to an eye which is not astigmatic would render it so, and that by one of suitable strength the difference between the principal meridians of an astigmatic eye could be neutralised and the astigmatism corrected.

Besides lenses, a trial case should contain a set of prisms, numbered according to their angles from 1° to 12°, an adjustable trial frame (fig. 156), a block of the same size as the lenses

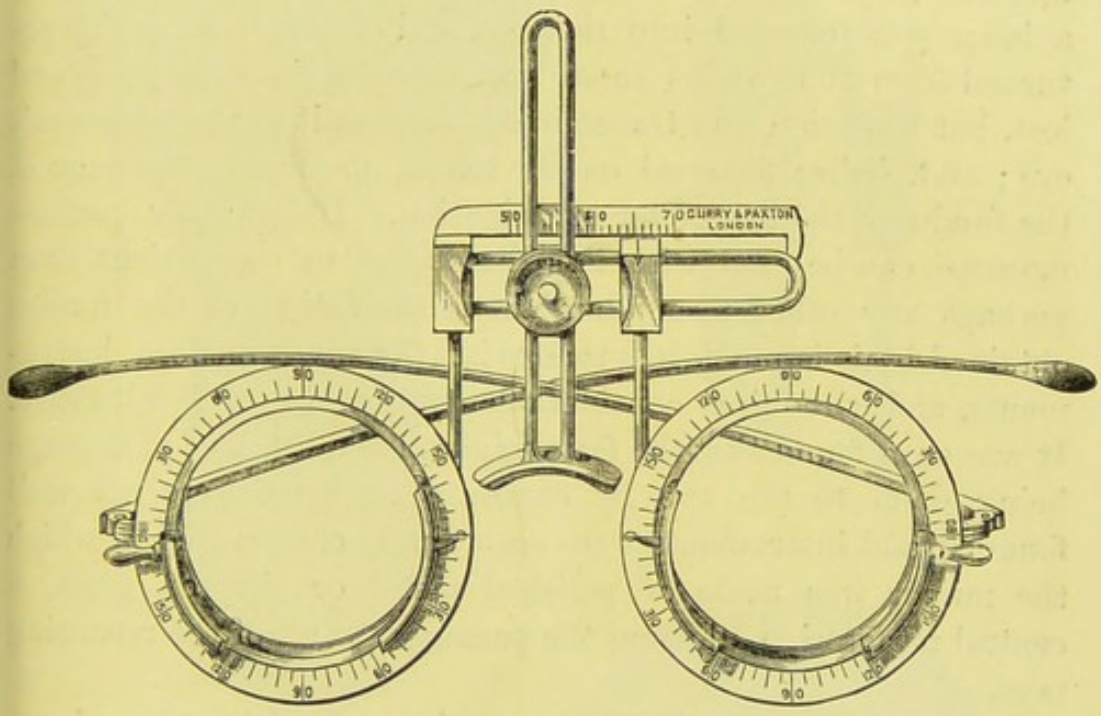


FIG. 156.—Tosswill's adjustable Trial Frame.

to occlude one eye, a slit one millimetre wide, also mounted like a lens, and a few diaphragms and coloured glasses.

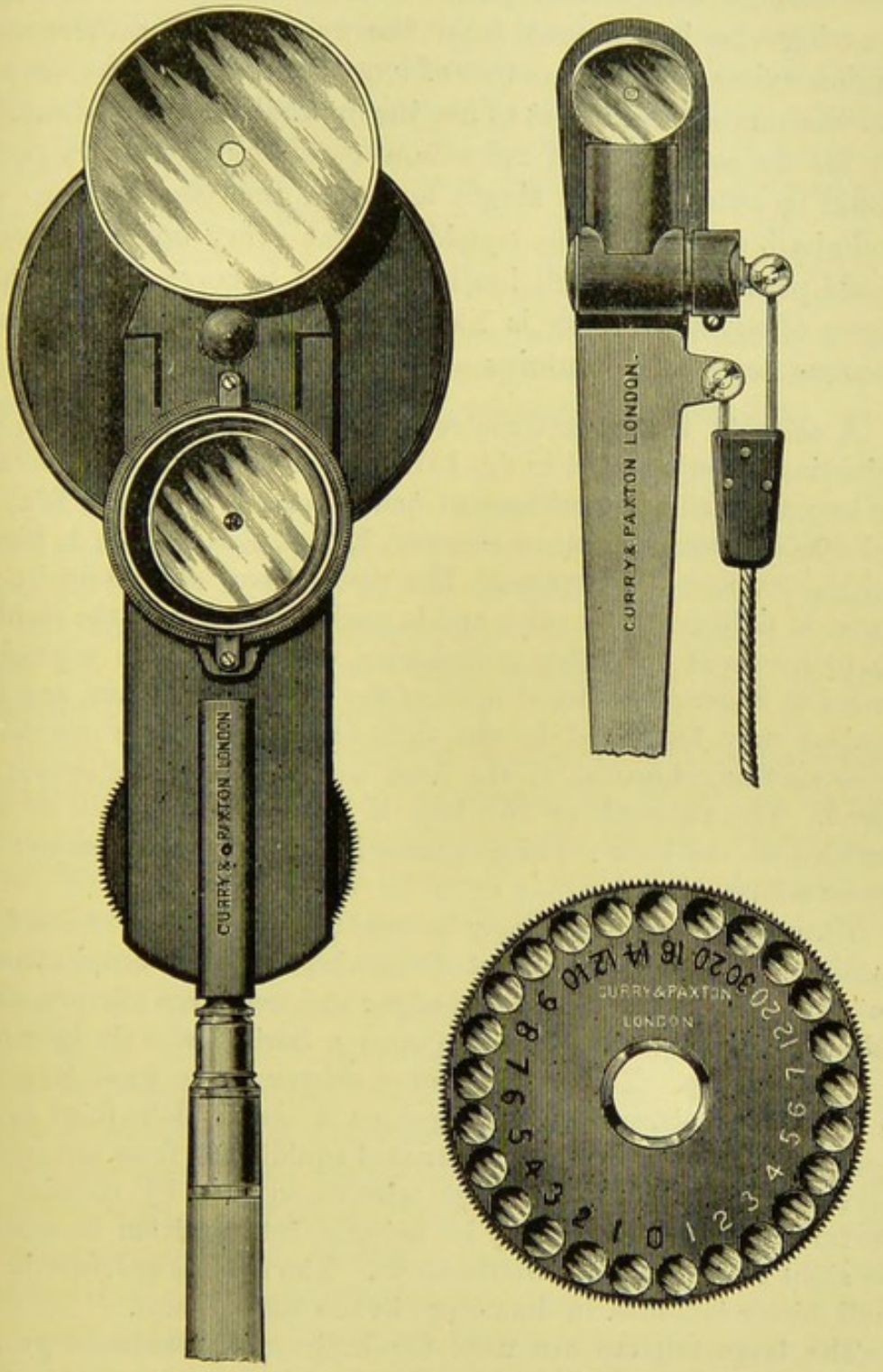
(ii.) **The ophthalmoscope.**—As the ophthalmoscope affords one of the most useful means which we possess of testing refraction, it is necessary to say a few words here concerning its construction and use. The rays which come from any point on the retina of an emmetropic eye leave the eye in a state of parallelism (fig. 137), and could therefore be focussed on the retina of another emmetropic eye. But the only light which comes from an eye is the reflected portion of that which has entered it through the pupil; and, since the emerging

pencil follows the same course as that which entered the eye, it follows that the observer's head cannot be placed in a position to receive the former without at the same time intercepting the latter. The ophthalmoscope is a contrivance for throwing light into the eye, and allowing some of the returning rays to enter the observer's eye. It consists essentially of a mirror, which, while reflecting some rays, transmits others.

The original ophthalmoscope of Helmholtz consisted of three parallel plates of glass, separated from each other by small intervals; by means of this, held at a suitable angle, light from a lamp was reflected into the eye, and of the light which returned from the fundus some was reflected from the glass and lost, but a portion was transmitted through it to the observer's eye; and, being focussed on its retina, produced an image of the fundus of the eye under examination. Helmholtz's ophthalmoscope can be used with less discomfort to the patient than perhaps any other form; but the illumination of the fundus obtained by it is much less than with the more modern instruments, and it requires considerable practice to use it with ease. It was soon found that the fears originally entertained of damage being done to the eye by exposure to light were not well founded, and instruments were accordingly constructed in which the mirror was made of polished metal or silvered glass, a central perforation allowing the passage of some of the returning rays.

The modern ophthalmoscope consists essentially of a mirror, which may be plane or concave, having a small central aperture; and this is all that is necessary for the purpose for which the instrument was originally constructed—namely, that of seeing the fundus of the emmetropic eye. But for estimating refraction, it is necessary to have an arrangement by which different lenses can be placed behind the sight-hole; and it is chiefly in the mode in which this latter requirement has been fulfilled that the various instruments differ from each other. The variety of ophthalmoscopes is so great that a mere enumeration of them would occupy a considerable space, and serve no useful purpose; it will suffice to indicate the conditions which are essential to a good instrument.

The mirror, if there is only one, should be concave, have a focal length of not less than 22 cm. (9 inches), and a diameter



FIGS. 157 and 158.—Juler's Ophthalmoscope and Electric Ophthalmoscope.

of not less than one inch. A second smaller mirror set obliquely with a focal length of about two inches is an advantage, but not

essential, and a plane mirror is often useful. There must be a series of convex and concave lenses, and an arrangement by which these can be successively placed behind the sight-hole without removing the instrument from the eye. Much difference of opinion exists as to the number of lenses necessary. Mr. Couper, who was one of the earliest to use the ophthalmoscope systematically for the estimation of refraction, considers that every power should be obtained by a single lens, and that combinations are inadmissible; as he also considers that every ophthalmoscope should possess a lens sufficiently powerful to correct the highest degree of myopia which is likely to be met with, his ophthalmoscope necessarily contains a very large number of lenses.

A suitable instrument for refraction and ophthalmoscopic examination is represented in fig. 157. It consists of a disc containing two series of spherical lenses: one convex, 1, 2, 3, 4, 5, 6, 7, 12, and 20 dioptres; the other concave, 1, 2, 3, 4, 5, 6, 7, 8, 9, 10, 12, 14, 16, 20, and 30 dioptres. The disc, shown separately in the figure, is milled at the edge, and is made to revolve to the right or left by means of two other milled discs, one of which is worked by the index finger of the hand holding the instrument; thus, any lens required may be placed in the sight-hole of the instrument. A sector may be connected to the back to carry any other lenses required. The strength of the lens is shown in a small circular aperture at the back: white figures indicate concave lenses; red figures convex lenses.

Three different mirrors may be used: a small one of 8 cm. focal length, set at an angle of about 30°, which can be revolved upon its central axis by means of a milled edge; and two large mirrors, plane and concave, which are reversible upon a horizontal axis by means of a spring clip. The large concave mirror has a focal length of 30 cm. The mirrors are arranged on a metal plate fixed to the back-piece by means of a screw situated equidistant from the central apertures of the small and large mirrors, so that by rotation the aperture of either mirror may be brought into position in front of the sight-hole of the ophthalmoscope. The central aperture in the small mirror is 2 mm. in diameter; in the large, 4 mm.

The large mirrors are used for indirect ophthalmoscopy and retinoscopy, the small mirror for direct ophthalmoscopy.

To the right (fig. 158) is a drawing of an electric ophthalmoscope, which is suitable for the direct method only, and is so arranged that by the use of an electric light the fundus of any person may be readily

examined, even in broad daylight. The mirror is concave with a short focal length (5 cm.) ; it is set obliquely, its axis being directed downwards. Immediately below the mirror is fixed a small electric lamp, the rays of which are, by the reflection of the mirror, projected into the eye under examination. It can be adapted to any ordinary ophthalmoscope. It is very convenient when a suitable lamp or dark room is unobtainable. Its principal value, however, is made manifest in the examination of fundi in which the media are cloudy, whether it be lenticular opacity or a vitreous haze. In the latter the real cause may be made out when an ordinary ophthalmoscope cannot furnish any further information beyond the existence of the opacities. The light of this ophthalmoscope causes no greater annoyance to the person under examination than the ordinary instrument, since, by means of a resistance coil, the light can be graduated to any intensity.

There are two methods of using the ophthalmoscope—the *direct* and the *indirect*. Each of these has advantages of its own, and neither of them should be practised to the exclusion of the other. Before passing to a detailed description of these, there are certain practical points common to both of them which must claim our attention.

In the first place, an artificial source of light is necessary ; sunlight, it is true, can be employed, but there are obvious inconveniences which practically preclude its use. Any steady broad flame will answer the purpose, a circular gas-burner, such as an Argand, being the best. It is convenient to have it affixed to a bracket, which allows of free movement both in a vertical and in a horizontal plane ; and a shade by which lateral rays can be arrested is sometimes useful. The examination should be conducted in a dark room. The lamp must be placed on the same horizontal plane as the eye, sufficiently far back to prevent any direct rays falling on the cornea, and only removed laterally a sufficient distance to avoid discomfort from its heat. Before commencing to examine a patient, the knack should have been acquired of so manipulating the mirror as to throw the light on any required spot, and to keep it there during any movements of the head ; this is easily learnt with a little practice, but the want of that practice causes much disappointment at the first trial with the ophthalmoscope, and a considerable amount of discomfort to the patient.

In the *direct method* the surgeon sits facing the patient on the same side as the eye which is to be examined, in such a position that, when his face is brought close to the patient's, his own eye is opposite the same eye of the patient. The mirror, with the observer's eye close behind the sight-hole, is held close to the patient's eye (see fig. 159). If the relative position of surgeon and patient are such as have been described, the former will naturally use the left eye for the patient's left, and *vice versâ*. Holding the mirror as close as he can without losing the illumination, the surgeon looks through the sight-



FIG. 159.—Direct Ophthalmoscopic Examination.

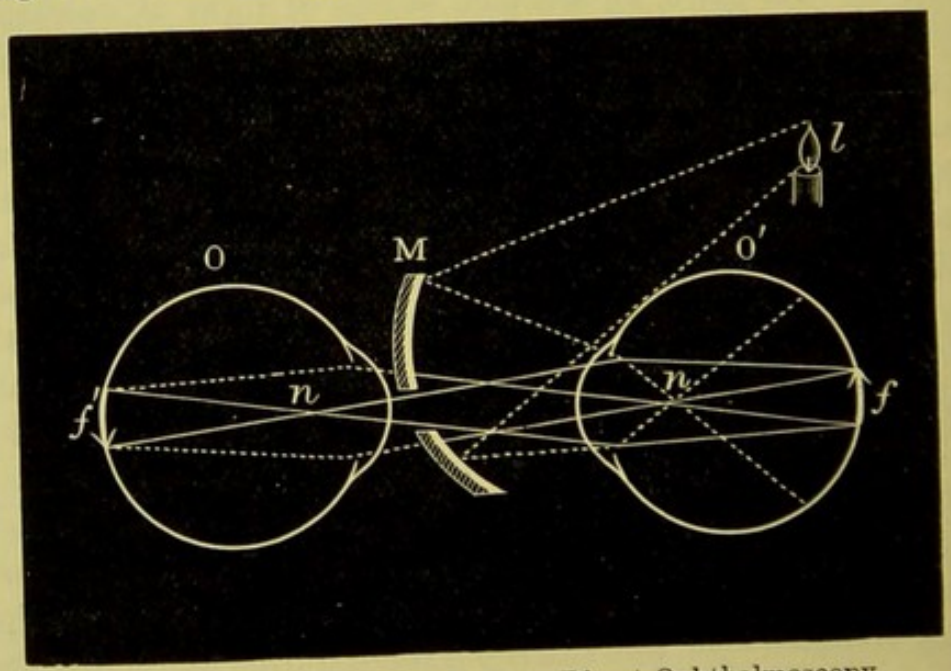


FIG. 160.—The Course of Rays in Direct Ophthalmoscopy.

hole into the patient's eye; if this is emmetropic, the parallel rays from it enter his own eye and are focussed on his retina; he accordingly sees all the details of the patient's fundus. It is

essential that neither patient nor surgeon should use any accommodation, for in the one case the rays would leave the patient's eye convergent instead of parallel, and in the other, although parallel, they would not be focussed on the retina of the surgeon. By this method the details of the fundus are seen in their true position, but highly magnified by the dioptric system of the eye. The image is therefore erect.



FIG. 161.—Indirect Ophthalmoscopic Examination.

In fig. 160, which illustrates the course of the rays in direct ophthalmoscopy, part of the illuminated area of the fundus f of the patient o′ is seen by the observer o. The details of the fundus of o′ are inverted on the fundus of o, and so are perceived erect.

In the *indirect method*, the ophthalmoscope or mirror is held at a distance of little over half a metre from the patient; at the same time a convex lens is held close in front of the eye to convert the emerging rays from the fundus into an inverted aërial image (see fig. 161). If the eye is emmetropic, the rays, being parallel, will come to a focus at the principal focus of the lens. In ametropia, the image will be formed sooner or later according to the nature of the error.

The nearer this inverted aërial image is to the eye of the observer, the larger it appears, because it subtends a greater visual angle; so, by increasing the distance between the lens and the patient's eye, a slight increase in the size of the image is perceived; at the same time, a smaller area of the fundus is visible, owing to the diverging pencil of rays escaping beyond the periphery of the lens. Hence, the weaker the lens used, the larger the image will appear without loss of the surrounding details. This gradual enlargement of the image by the movement of the lens is so slight in emmetropia, that, for all practical purposes, it may be considered *nil*. In myopia, the image appears

to enlarge rapidly; in hypermetropia it diminishes in size. A convenient lens for indirect ophthalmoscopy is one of 13 D (3 in.); those sold with the ophthalmoscope have sometimes a shorter focus than this, and do not magnify sufficiently. The larger its diameter, within convenient limits, the better; a good size for the pocket is 2 in. diameter. The image obtained by this method is *inverted* and *real*, while the direct gives an *erect* and *virtual* image. By the indirect method a large portion of the fundus can be seen at one time, and it is therefore the best for obtaining a general view of the fundus, and should be used first in every case. The direct gives more detailed information concerning a smaller area at one time.

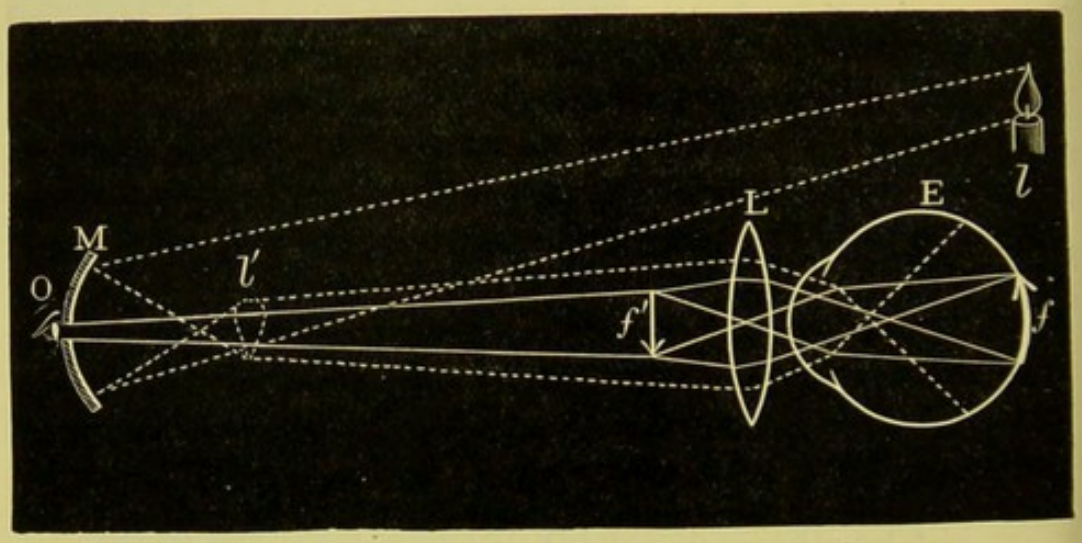


FIG. 162.—The Course of Rays in Indirect Ophthalmoscopy.

In indirect ophthalmoscopy there is no real necessity to use any lens *in* the ophthalmoscope, though many surgeons use + D, + 3 D, or + 4 D for the following reasons: accommodation is necessary if no lens is used, and so a weak convex lens will relieve the accommodation. Those who are presbyopic, and those who are accustomed to relax their accommodation upon *direct* ophthalmoscopic examination, will unconsciously do so upon using the *indirect* method, and so will not see a clear image without a weak convex lens in the ophthalmoscope. Secondly, the aërial image of the fundus will be magnified by the addition of a weak convex lens.

In the direct method lenses must be used to neutralise any ametropia existing, either in the examiner or in the patient,

before a clear view of the fundus can be obtained with both eyes at rest.

The course the rays take in indirect examination of the fundus is seen in fig. 162.[1] The dotted lines illustrate the way in which the fundus is illuminated. The uninterrupted lines show the course of the rays from the details on the fundus of the person under examination to the eye of the observer: *l* is the luminous source, M the concave mirror, and *l'* the inverted aërial image of the flame; E is the eye under examination, *f* is a small portion of the illuminated area of the fundus, which is converted by the lens L into an inverted aërial image *f'*, which is perceived by the observer, O.

There are several difficulties to be overcome in using the direct method: the first is that of getting sufficiently close to the eye without losing the illumination; this is, however, easily accomplished if the manipulation of the mirror has been previously learnt. If the patient's eye be directed straight forward, a difficulty sometimes arises from the reflection of the mirror being seen in the cornea; this is avoided if the eye be directed a little to the nasal side, and this position has the additional advantage that the posterior pole of the eye is rotated outwards, so that the optic disc, which lies slightly to the inner side, comes into view. We have seen that accommodation on the part of either surgeon or patient prevents a clear view being obtained of an emmetropic fundus; on the part of the patient this can generally be obviated by taking care that the other eye has no light falling on it, and that it is directed to a distant object. The surgeon's own accommodation is a more difficult matter to control. Some idea of the difficulty, and of the kind of effort required to overcome it, can be obtained by attempting to read through a convex lens a page of print placed at its focal distance; at first this will be found to be difficult, but the knack can be acquired with a little practice. When using the ophthalmoscope, it is well to try to imagine that one is looking at a distant object, and this is facilitated by the other eye being kept open. The small size of the pupil will not often prove an obstacle to the

[1] The inverted aërial image *f'* of the fundus should be several times the size of the object *f*, but for obvious reasons this is not shown in the figure, which is essentially diagrammatic.

examination of the optic disc if the above precautions be adopted, but it frequently prevents a view being obtained of other parts of the fundus. The pupil contracts less if a plane mirror be used, and still less with an ophthalmoscope on the principle of Helmholtz's. The use of a mydriatic is, however, often necessary or advisable.

The small size of the pupil is a more serious obstacle to the indirect method, owing to the greater concentration of the light; and here the use of a mydriatic is more frequently necessary. The chief difficulty in this method lies in manipulating the lens and mirror at the same time. The best plan is to throw the light on the eye first with the mirror alone, then to interpose the lens, holding it at a little less than its own focal distance from the patient's eye; the head must then be moved backwards and forwards, care being taken not to lose the red reflex, until the details of the fundus are clearly seen. If any trouble arises from an image of the flame or mirror being seen reflected in the lens, a very slight rotation of it on its vertical axis throws the image out of the way.

In order to see any peripheral part of the fundus with the direct method, the patient must be told to look in the corresponding direction—*e.g.* upwards for the upper part of the fundus, downwards for the lower. With the indirect method, it should be borne in mind that the image moves in the same direction as the lens, and in the reverse direction to the surgeon's head; by a combined movement, therefore, in opposite directions, of lens and mirror, the part of the fundus which is visible may be changed at will.

Section VI.—Methods of Estimating Refraction.

We are now in a position to consider the various modes of estimating the exact refraction of the eye. These are very numerous, but they mostly come under one of two heads: either they are *subjective* in character—that is, they depend on the visual sensations of the patient—or they are *objective*, and depend on what the surgeon himself observes. The subjective methods for the most part, though not entirely, are founded on changes made in the patient's vision by glasses. Such a method has the

obvious disadvantage that the results depend on the statements of the patient, who may be stupid or ignorant. On the other hand, with an intelligent subject it is often the quickest; and as the object of the examination is usually to ascertain what is the most suitable glass, its results are more appreciated by the patient. Some methods combine both the subjective and objective principles, and few surgeons care to rely upon either exclusively in a difficult case.

i. **Testing by trial lenses.**—At the outset the reader is again reminded that a perfectly emmetropic eye has clear retinal images of distant objects *without the use of any accommodation*, and a glass does not correct an ametropic eye (*i.e.* neutralise its ametropia) unless it places it in this condition.

If the reader has followed what has already been said concerning myopia and hypermetropia, he will often be able to form a correct opinion in a given case, from the patient's description of the symptoms, as to which of these errors is the more likely to be present; it will be better, however, for the present to disregard the symptoms altogether, and to suppose the diagnosis to be made entirely by means of the test-glasses.

The patient should be placed at a distance of 6 m. (20 ft.) from Snellen's test-types, and it should be ascertained what is the smallest line which can be read by the eye under examination—it is, of course, essential that the other eye should be covered—and the result should be noted in the manner described on p. 402. It is a good plan now to test the near vision with the reading-types, not because it is always, or even generally, essential for ascertaining the refraction, but because it may be required for this or for other purposes, and if not done at this stage is apt to be forgotten. In noting the near vision, the smallest type should be found which the patient can read, choosing his own distance, and then the farthest and the nearest point at which he can see it.

Example.—R[1] $V=\frac{6}{9}$ and 0·5 Sn.[1] 20–50 cm.[2]

[1] The letters R and L are used throughout to indicate the right and left eye respectively. Sn. indicates Snellen's reading-types, and J. those of Jaeger.

[2] It is more consistent with the plan on which these tests are arranged that the metrical notation should be maintained throughout, but the result may be expressed in inches if preferred.

If distant vision is found to be normal, it does not follow that the eye is emmetropic, unless it can be proved that no accommodation was used; *myopia, however, is excluded.*

The distant vision having been noted, a weak convex lens (+0·50 D) is placed before the eye; the subsequent steps of the test will depend on the effect which this has on vision; these will therefore be considered under two separate headings.

A. Vision is not *rendered worse by a weak convex lens.*

B. Vision is *rendered worse by it.*

A. If **distant vision is not impaired by a convex lens,** *hypermetropia* is present; for the effect of the lens is to render the parallel rays convergent, and only a hypermetropic eye can focus converging rays (*vide* p. 422). The strength of the lens should now be gradually increased until the strongest is found which the patient can bear without vision being made any worse; an amount of hypermetropia corresponding at the least to this must be present. The error thus discovered is called the *manifest hypermetropia* (M.H.)

Example.—Supposing that vision of $\frac{6}{9}$ is changed to $\frac{6}{6}$ by the addition of +1·5 D, and that a stronger glass impairs vision, the result is written thus:

$$L\ V=\frac{6}{9}+1{\cdot}50\ \text{D}=\frac{6}{6},$$

therefore 1·50=the manifest hypermetropia. In the same way, if vision remained the same with the addition of a convex glass, the glass would be the measure of the manifest hypermetropia, and the result might be written thus:

$$L\ V=\frac{6}{6}+2\ \text{D}=\text{M.H.}$$

We saw, however, on p. 423 that hypermetropia may be concealed by the action of the accommodation; and having found the *manifest* hypermetropia by the above method, we have no guarantee that a further amount does not still remain concealed by the accommodation. As a matter of fact, in young subjects this is usually the case, for, having constantly to accommodate in order to see, the act is performed instinctively as soon as an effort is made to look attentively at an object;

and although, by a very gradual transition from the weaker to the stronger glasses, the accommodation can be coaxed to relax to a certain extent, some frequently remains in use concealing an unknown quantity of hypermetropia, which is therefore said to be *latent*. It is of course possible that the whole of the hypermetropia may be latent, so that the fact that a weak convex lens renders vision worse does not necessarily exclude the existence of hypermetropia. But it is rare, except in children, for all the hypermetropia to be latent; in patients over thirty, on the other hand, it is unusual for any to be latent. If the patient's 'near-point' is farther away than it should be at his age (see table, p. 407), hypermetropia may be suspected to exist, although none may be manifest.

Not only may the action of the ciliary muscle entirely conceal the existence of hypermetropia, but it sometimes passes into a condition of tonic contraction in excess of that required for distant vision, so that the eye is maintained in a condition of accommodation for a near point. As this spasmodic contraction cannot be voluntarily relaxed, the eye appears to be short-sighted. This *spasm of the accommodation* undergoes a partial, and sometimes a complete, relaxation in the dark, so that by examination with the ophthalmoscope in the dark room the apparent myopia (see p. 421) may be proved to be fictitious, or the existence of hypermetropia be diagnosed.

In order to ascertain with certainty the amount of latent hypermetropia it is necessary to paralyse the accommodation. There are several agents, called mydriatics, by which this can be temporarily accomplished. The commonest of these is *sulphate of atropine*. A solution in water of the strength of 1 per cent. (4 gr. to the oz.) is the best for the purpose, and it should be dropped into the eye, if complete paralysis of the accommodation is required, three times a day for about three days. In young children, owing to the greater strength of the accommodation in them, it is often necessary to use it for a week or more. The final application should always be made about an hour before the examination of the eye. In addition to the paralysis of the accommodation the pupil is widely dilated, and the effect does not fully pass off for a week or ten days after the last application.

Owing to the serious inconvenience that a patient suffers from the slow recovery of the function of accommodation after atropine, other agents have been employed as mydriatics whose action is less lasting. The sulphates of daturin and duboisin act efficiently, but, although the effect lasts only about half as long as that of atropine, it is long enough to cause serious inconvenience. Duboisin, moreover, has the further disadvantage that it occasionally causes vertigo and even delirium ; hence these drugs are seldom used except when atropine, as occasionally happens, causes conjunctival irritation.

A much more useful agent is the hydrobromate of homatropine, as its effect entirely passes off in twenty-four hours, and generally in a much shorter time. Whether it can be relied upon in children, and in cases of spasm of the accommodation, to produce complete paralysis, is a point which more extended experience is needed to determine. It is, however, quite efficient, in ordinary cases, if used of a strength of $1\frac{1}{2}$ per cent. (6 gr. to the oz.) and at short intervals. As the effect is so transient, it is probably useless to prescribe its use for several days ; the best plan is to let the patient use it three times on the morning of his visit, at intervals of half an hour, and every ten minutes during the hour preceding examination. The combination of hydrochlorate of cocaine 2 per cent. with the homatropine appears to increase its effect both in the dilatation of the pupil and in the paralysis of the ciliary muscle. The first application, however, of this mixture causes considerable smarting, and so is likely to be resented by children at the second instillation.

The effect of a mydriatic on a hypermetrope is to render his distant vision worse. The eye being under the influence of atropine, the hypermetropia is again tested by convex lenses until the one is found which gives the best result ; this should be at least as good as that obtained before the use of atropine.

$$\textit{Example: Date } L\ V = \frac{6}{9} + 1{\cdot}50 = \frac{6}{6}$$

$$\textit{Date } (\text{Atrop}^{\text{d}})\ L\ V = \frac{6}{24} + 2{\cdot}50 = \frac{6}{6}.$$

In this case the *manifest* hypermetropia is 1·5 D, and the *total* 2·5 D ; the amount of *latent* H. therefore is 1 D.

If vision is improved by convex lenses up to a certain point, but not to the normal standard, *compound hypermetropic astigmatism* (see p. 426) may be suspected to be present. If

the result obtained by convex lenses is not as good as that which was obtained before atropine was used, astigmatism is almost certainly present.

B. **Convex lenses render vision worse.**—(*a*) *Distant vision is normal.*—The condition cannot be *myopia*, but may be (i.) *emmetropia*; or (ii.) *latent hypermetropia.*—Latent hypermetropia may be suspected if the patient is under thirty, if the symptoms are those of hypermetropia (see p. 423), and if the near-point is farther away than it should be at the patient's age. The diagnosis can generally be established by the ophthalmoscope (see Retinoscopy). If these symptoms are absent, and if the ophthalmoscope fails to discover any hypermetropia, we may assume that the eye is *emmetropic.* If, however, symptoms are present and persist, it is often advisable to paralyse the accommodation; if distant vision is then still normal, the eye is *emmetropic*; if it is impaired, *hypermetropia* is present, and the amount must be ascertained in the manner already described.

(*b*) *Distant vision is subnormal.*—The condition is either (i.) *myopia* (or spasm of the accommodation), or (ii.) *astigmatism.*

(i.) *Distant vision is improved by concave spherical lenses.*—Near vision is good—*i.e.* 0·50 Sn. can be read fluently; the near-point is nearer than corresponds with the patient's age, *myopia* is present.

Spasm of the accommodation may cause an eye to resemble myopia in all respects—indeed, an eye under such circumstances is to all intents and purposes myopic for the time; spasm sufficient to produce this condition rarely occurs, however, except in children, and, if the accommodation be paralysed by the use of atropine—and in children it is always safer to do this—the true refraction of the eye can be ascertained.

If concave lenses bring distance up to the normal standard, the case is one of myopia only. If vision is improved, but not to the normal standard, the case is one of *compound myopic astigmatism*[1]—see below, under (ii.)

[1] Assuming, of course, that the defective vision is due to an error of refraction; it must be remembered, however, that morbid changes in the fundus are very frequently met with in *myopia.*

Before endeavouring to find the lens which corrects the myopia, the *far-point* should be ascertained; this is done by finding the smallest of the reading-types which the patient can read (which in uncomplicated myopia is 0·50 Snellen), and then ascertaining what is the greatest distance at which he can read it. For example:

$$V < \text{(less than)}\ \frac{6}{60},\ \&\ 0{\cdot}50\ \text{Sn. at 20 cm. (p.r.)}$$

If the punctum remotum of a myopic eye can be with accuracy determined, the degree of error is manifest; for the lens, the focal distance of which corresponds to the distance of the punctum remotum, is the measure and, at the same time, the correction of the myopia present.

The focus of this lens must coincide with the far-point of the eye, so that parallel rays will be rendered as divergent as

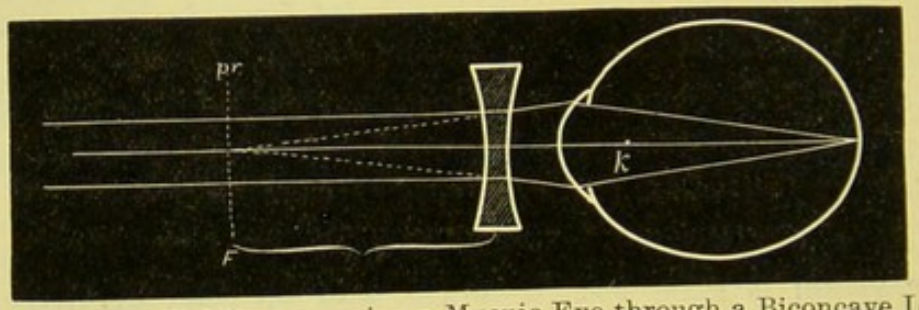


FIG. 163.—Parallel Rays entering a Myopic Eye through a Biconcave Lens.

they would be if they came from the far-point (see fig. 163). They will therefore be focussed on the retina without any accommodation being used, and distant objects will be seen under the same conditions as in emmetropia. A stronger lens will render the rays more divergent; but, as they can still be focussed on the retina if the accommodation is called into play, vision is not necessarily rendered worse. Hence the *weakest* concave lens which gives the best vision is the glass to be chosen.

Example.—

$$L\ V < \frac{6}{60},\ \&\ 0{\cdot}50\ \text{Sn. at 20 cm. (p.r.)}\ \bar{c}-5\ \text{D},\ V=\frac{6}{6}.$$

A lens with a focal length of 20 cm., or one-fifth of a metre, is one of 5 D (see p. 429).

In *high degrees* of myopia, however, the 'far-point' cannot be accurately determined in this manner. For, owing both to the nearness of the type and the length of the eye, the retinal images are so large that their form can be recognised, even when they are not accurately focussed. Hence the letters of 0·50 Sn. can sometimes be read, even when placed *beyond* the patient's far-point. On the other hand, if, as is frequently the case, there are morbid changes in the fundus, which have lowered the visual acuity, the patient may find it necessary to hold the type at a *shorter distance* than the true 'far-point' of the eye.

If a concave lens improves vision, but does not bring it up to normal standard, and there are no other morbid conditions, the case is one of *compound myopic astigmatism.*

(ii.) *Distant vision is not improved by concave spherical lenses.*—The case is probably one of *simple* or *mixed astigmatism.* Astigmatism is also present when the distant vision cannot be brought up to the normal standard by spherical lenses (see above, under i.)

Subjective tests for astigmatism.—(*a*) *If vision is improved by spherical lenses, compound hypermetropic astigmatism* or *compound myopic astigmatism* is present. Place the lowest sphere which gives the best distant vision in front of the eye in an astigmatic trial frame (fig. 156)—(always test one eye at a time, keeping its fellow covered); in front of this place a stenopaïc slit (a black metal disc with a slit running across its centre, 25 mm. long and 1 mm. wide) and rotate it slowly until the best distant vision is obtained. Try now if a lower sphere improves the vision—if so, substitute it. The sphere with which the best vision is obtained is the measure of the refraction in this, the meridian of least error. Now, with this correction, turn the disc round at right angles to its present position so that the slit is parallel to the meridian of greatest error—the test-types become indistinct again. The sphere which now gives the greatest improvement in vision is, in combination with the weaker sphere in the frame, the measure of the error in this, the greater ametropic meridian. Change this last sphere for a cylinder lens of equal strength, fixing it in the trial frame in the place of the stenopaïc slit with its axis at right angles to

the position the slit last occupied. This combination of lenses is the correction of the astigmatic ametropia.

(*b*) *Vision is not improved by spherical lenses.—Simple hypermetropic astigmatism, simple myopic astigmatism* or *mixed astigmatism* is present. Place a stenopaïc slit in front of the eye and rotate it slowly; if in any meridian vision is normal, turn the slit at right angles to it, *i.e.* parallel to the ametropic meridian, and try spherical glasses; the sphere which now gives normal vision is the measure of the ametropia in this meridian. In its stead place a cylinder with its axis at right angles to the direction the slit occupied last—the error will be corrected by this glass.

If vision cannot in any meridian be brought to normal by the use of the stenopaïc slit, *mixed astigmatism* is present. Place a low sphere, convex or concave (+1 D or −1 D) behind the slit and turn the latter slowly round until the best meridian is found. Try if a strong sphere can be borne; if so, substitute the one which gives best distant vision. Now rotate the disc till its slit is at right angles to this meridian, and try spherical glasses of the opposite kind to that first used; the sphere which gives the best distant vision is, with the strength of the first sphere subtracted, the measure of the error in this meridian. It must of necessity be a stronger sphere of the opposite kind to the one first used, in order, first of all, to neutralise it and then to exert its required power. A cylinder of equal strength substituted for the slit with its axis at right angles to the position which the latter occupied will be the required correction.

In testing with the stenopaïc slit, the results are as a rule unsatisfactory unless it is known that the accommodation is in abeyance. Individuals under thirty years of age, therefore, should be atropised, otherwise the above tests are unreliable.

Example 1.—

$ = stenopaïc slit with slit vertically placed. V = vision. < = less than. ⊂ = combined with.

$R\ V < \frac{6}{60}\ \bar{c} + 2{\cdot}5$ D sph. $= \frac{6}{18}$ not further improved by spheres.

$\bar{c} + 2{\cdot}5$ D sph. ⊂ \$ v $= \frac{6}{9}$ (now try a lower sphere).

$\bar{c}$ + 2 D sph. ⊂ $ v = $\frac{6}{6}$.

$\bar{c}$ + 2 D sph. ⊂ S v = $\frac{6}{36}$; *i.e.* worse.

$\bar{c}$ + 2 D sph. ⊂ S and ⊂ + 3 D sph. v = $\frac{6}{6}$;

i.e. *R V* < $\frac{6}{60}$ $\bar{c}$ + 2 D sph. ⊂ + 3 D cyl., axis vertical = $\frac{6}{6}$.

(Compound Hypermetropic Astigmatism.)

Example 2.—

L V < $\frac{6}{60}$ not improved by spheres.

In no meridian can the slit give perfect distant vision.

L V = $\frac{6}{36}$ $\bar{c}$ − 1 D sph. ⊂ $ v = $\frac{6}{12}$ not improved by rotation of slit;

$\bar{c}$ − 2 D sph. ⊂ $ v = $\frac{6}{6}$.

$\bar{c}$ − 2 D sph. ⊂ S v = $\frac{6}{36}$.

$\bar{c}$ − 2 D sph. ⊂ S and ⊂ + 3 D sph. = $\frac{6}{9}$.

" " " + 4 D sph. = $\frac{6}{6}$;

i.e. *L V* = $\frac{6}{36}$ $\bar{c}$ − 2 D sph. ⊂ + 4 D cyl., axis vertical = $\frac{6}{6}$.

(Mixed Astigmatism.)

A better combination would be + 2 D sph. ⊂ − 4 D cyl., axis horizontal; for, wherever it is possible, the axis of the cylinder should be placed horizontally to avoid any prismatic effect that would occur if its refracting meridian be placed in that, the horizontal meridian.

Another subjective test for astigmatism with the stenopaïc slit is by the use of radial lines, and depends upon the recognition of lines instead of letters; the vision, therefore, cannot be estimated without also referring to Snellen's distant test-types.

Lines about a foot in length radiating from a common centre,

with angular separations of 30°, should be placed at a distance of 6 m. in a good light; one line will appear black and distinct if the meridian at right angles to it be emmetropic, or has been rendered so by a correcting sphere; in all the other meridians they will appear blurred and indistinct, especially those in the emmetropic meridian (see p. 427). The meridian with the distinct lines and the meridian at right angles to it are the principal meridians.

Place a stenopaïc slit in front of the eye and rotate it until all the lines are seen with equal clearness and definition: this is the emmetropic (or corrected) meridian. Rotate the slit at right angles to this meridian parallel to the ametropic meridian: only the lines which were seen clearly prior to the use of the slit are now seen distinctly, just as if the slit had been removed. The sphere which now renders the lines in all meridians equally distinct is the correcting lens for this meridian, and a cylinder lens should be substituted with its axis at right angles to this, the ametropic meridian.

ii. **Other subjective tests.**—There are other subjective tests for astigmatism, some of which it will be well to mention briefly. Various instruments, called *optometers*, have been devised for the purpose of facilitating the estimation of the refraction; most of these consist essentially in an arrangement, more or less ingenious, by which lenses of various powers and in different combinations can be rapidly placed in succession in front of the eye which is to be examined, the test-object being Snellen's types; these require no further description here.

An attempt was made a few years ago to utilise the principle of a very old test known as *Scheiner's*. This depends on the fact that an emmetropic eye, looking at a point of light through two minute apertures, placed close together, sees the point singly, because the rays which pass through each aperture meet at the same point on the retina; but an ametropic eye under the same circumstances sees the point *reduplicated*, because the rays coming through the two apertures would meet in a single point in front of the retina in myopia, and behind it in hypermetropia, and would therefore, in either case, cut the retina in two separate places; the test, however, is not sufficiently accurate for practical use.

Thompson's ametrometer is an ingenious instrument, but

labours under the same disadvantage as the preceding test. In it two small flames are looked at from a distance, and the size of the projected images of the circles of diffusion which they form on the retina is measured by finding the extent to which the flames must be separated in order that their images should appear to touch each other, but not to overlap. The two lights can be placed in any meridian, and the calculation made for the meridian of the eye which is at right angles to it.

TESTING CANDIDATES FOR THE SERVICES.—Before the different objective methods for taking refraction are described it will be well to give briefly the visual acuity and the refractive condition which will allow candidates to enter the different Services, since they are examined almost entirely by the subjective tests.

1. *The Royal Navy.*—Both eyes must be emmetropic; visual acuity must be normal $\left(\frac{6}{6}\right)$ in each eye, and near vision must also be good. Any defect in colour-sense will disqualify the candidate.

2. *The Army.*—(*a*) *Commissioned Officers.*—If the candidate cannot read $\frac{6}{36}$ with each eye separately and without glasses, he will not be considered fit for the Service.

If a candidate can read $\frac{6}{36}$ with each eye separately, but his visual acuity, though improved by glasses, is still subnormal in each eye, he will not be considered fit for the Service.

The minimum for each candidate is $\frac{6}{36}$ with each eye without glasses, $\frac{6}{6}$ in one eye and not less than $\frac{6}{12}$ in the other when properly corrected with suitable glasses; at the same time he must be able to read Snellen 0·5 at half a metre.

Good colour-sense and binocular vision are likewise necessary accompaniments.

(*b*) *Recruits.*—Recruits have to recognise the number and position of 'dots' on a card at a given distance.

The directions for using the 'Test Dot Card' (fig. 164) are as follows:

(1) Place the recruit with his back to the light and hold the test-card perfectly upright in front of him, letting the light fall fully on the card.

(2) Measure off with precision ten feet for a line recruit and

five feet for a militia recruit, the range of vision for the latter being only 300 yards.

(3) Examine each eye separately. The eye not under trial should be shaded by the hand of an assistant, who will take care not to press on the eyeball.

(4) Expose some of the 'dots,' not more than seven or eight at a time, and desire the recruit to name their number and positions; vary the group frequently to avoid deception.


FIG. 164.—The 'Dot' Test.

Each 'dot' corresponds at a distance of ten feet with a bull's-eye three feet in diameter at 600 yards.

3. *The Indian Civil Service.*—If, with proper correction, vision is not less than $\frac{6}{9}$ in one eye, and is $\frac{6}{6}$ in the other, the candidate will not be rejected.

4. *The Indian Medical Service.*—If vision, with proper correction, is $\frac{6}{6}$ in one eye, and is not less than $\frac{6}{12}$ in the other, and the ametropia does not exceed 5 D, the candidate will be considered fit to enter the Service.

Among *objective tests*, the use of the ophthalmoscope takes the foremost place, and it may be employed in several ways; but they have this feature in common, that the result depends on the direction given by the refracting media of the eye to the rays which are reflected from the retina, these rays being, as we have seen, *parallel* in emmetropia, *convergent* in myopia, and *divergent* in hypermetropia.

iii. **Testing by direct ophthalmoscopic examination.**—This test was very warmly advocated by Mr. Couper some years ago,

when objective tests were little used, and has been extensively practised by him and others; as an approximate test it is exceedingly useful, and its employment should be cultivated by everyone. To render it an accurate test requires considerable experience, and even with this it is in most hands inferior to some other methods, at any rate in astigmatism.

An ophthalmoscope containing a series of convex and concave lenses is necessary, and the surgeon must be able to relax his own accommodation. We have seen that in emmetropia the rays from the fundus are parallel on leaving the eye, and that therefore they are focussed on the surgeon's retina (if his accommodation is relaxed) when his eye is placed close behind the sight-hole of the mirror, and when the latter is held close to the eye under examination. If the rays coming from the eye are parallel, as in emmetropia, a convex lens will render them convergent, and they can then be no longer focussed by the observer's eye. Hence—

In emmetropia the fundus is clearly seen without any lens behind the mirror, and a convex glass renders the image blurred.

In *myopia* the rays are *convergent* on leaving the eye; hence the fundus cannot be seen by an emmetropic eye until they have been rendered parallel by a concave lens. The weakest concave lens, which makes the details of the fundus clear, is the measure of the myopia—provided of course that neither the patient nor surgeon is using his accommodation; if a stronger lens is used, the rays are rendered divergent, and can then only be focussed by the surgeon using his accommodation; this, however, is done instinctively, and by most people unconsciously, so that the fundus is still clearly seen with a concave lens much stronger than that required to correct the myopia. It follows from what has been said that—

In myopia the fundus can only be seen by using a concave lens; and the weakest concave glass with which it can be seen is the measure of the myopia.

In *hypermetropia*, the patient's accommodation being relaxed, the rays leave the eye *diverging*; a clear view of the fundus can therefore be obtained only by the surgeon using his accommodation. Most people are unconscious of the act of

accommodation, and therefore, seeing the fundus clearly, may think that the eye is emmetropic; but if a convex glass be now placed behind the mirror, the accommodation partially relaxes, and the fundus is still clearly seen. It follows therefore that—

The fundus of a hypermetropic eye can be seen with a convex lens; and the strongest convex lens with which it can be clearly seen is the measure of the hypermetropia.

To recapitulate.—The patient's accommodation, and that of the surgeon, being relaxed.—If the fundus is clearly seen *without any lens* behind the mirror, the case may be one of *emmetropia* or *hypermetropia*, but cannot be myopia. If a convex lens renders the image blurred it is *emmetropia*, if it remains distinct it is *hypermetropia*. If the fundus can *only* be clearly seen *with a concave lens* it is *myopia*.

The weakest concave lens is the measure of the myopia.

The strongest convex lens is the measure of the hypermetropia.

In *astigmatism* the disc appears to be of an oval shape, and the vessels which run in different directions are viewed under different conditions; thus, supposing the eye to be emmetropic in the horizontal meridian, and myopic in the vertical, the vertical vessels will be clearly seen, but the horizontal will require a concave lens to render them distinct. This follows from what was said on p. 427, for since the rays from any point on the retina which come out through the horizontal meridian are parallel, they are focussed on the observer's retina, and by the rule there given a vertical linear image of the point will be formed on the observer's retina; if now a vertical vessel be looked at, it is seen clearly, because all its points form elongated vertical images which overlap one another; the horizontal vessel, on the contrary, looks blurred, because the images of its points are elongated, not in the direction of its length, but across it; but if a concave lens is placed behind the mirror, of such a strength as to bring the rays coming through the vertical (myopic) meridian to a focus on the retina, the horizontal vessels will be clearly seen (see figs. 1 and 2 on opposite page).

Hence we get this rule for the estimation of astigmatism:

The refraction of either principal meridian can be ascertained

Plate XVII.

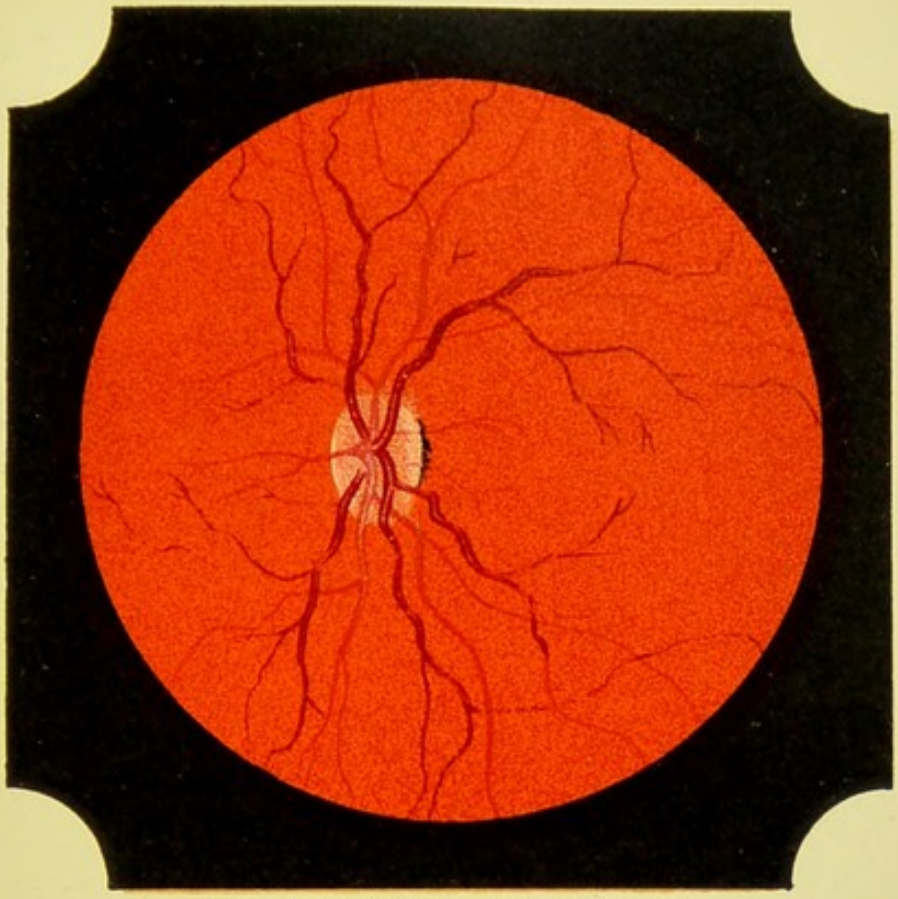


Fig. 1.—**Astigmatism** (*Vertical vessels in focus*).

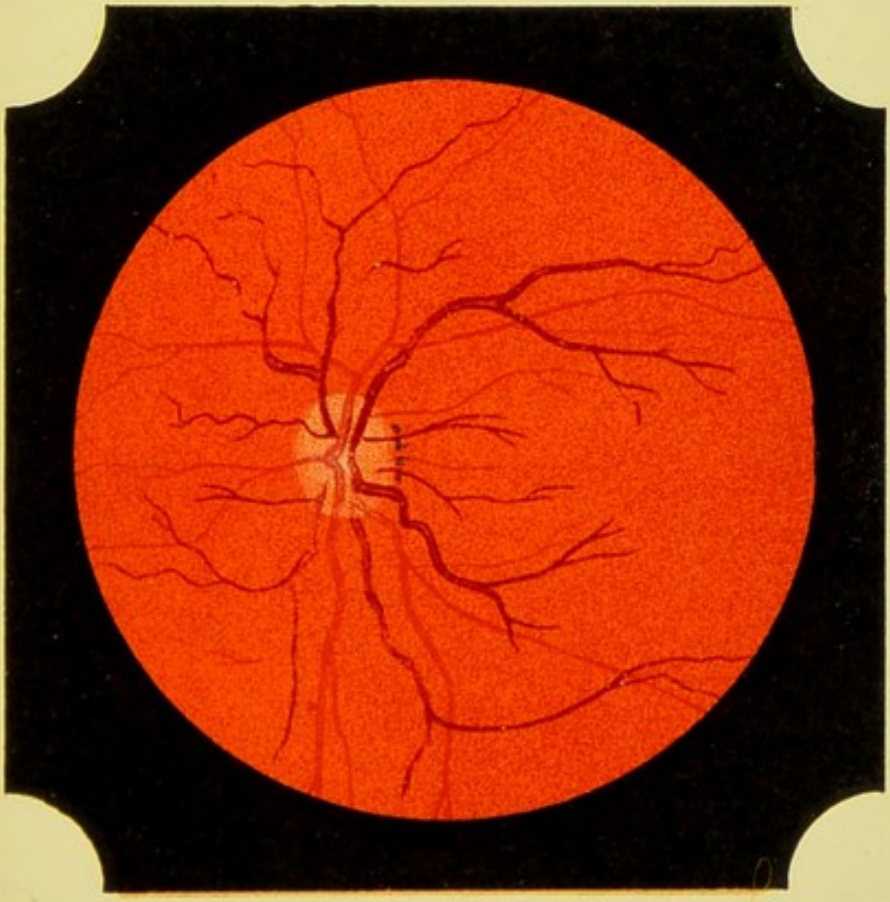


Fig. 2. **The same fundus as above** (*Horizontal vessels in focus*).

Danielsson & Co., Chromolith.

by finding the weakest concave or strongest convex lens with which the vessels whose course is at right angles to that meridian can be seen.

With practice it is possible to estimate astigmatism with great accuracy by this method in most cases, but there are several difficulties. On the disc itself vessels can usually be found running in several directions, but the refraction of the region of the *yellow spot*, and not that of the optic disc, is what is required, and in the region of the macula there are but few vessels to be found, and these frequently do not lie in the principal meridians. Mr. Tempest Anderson has endeavoured to remove this difficulty by an ingenious apparatus by which an image of fine wires radiating from a common centre is thrown on the retina, those of the lines which correspond to the principal meridians of refraction being used as test-objects.

iv. **Testing by the indirect method of ophthalmoscopic examination.**

Upon examining the fundus by the indirect method, if the details appear smaller than natural, myopia may be suspected; if larger, then hypermetropia is present.

In emmetropia the image of the disc remains of the same size, whatever is the distance of the lens from the observed eye.

In myopia the image of the disc enlarges as the lens is withdrawn from the eye.

In hypermetropia it diminishes.

In astigmatism the shape of the disc appears to change as the lens is withdrawn; when the latter is close to the eye, the disc appears oval, the long diameter corresponding to the meridian of least refraction (which is the reverse of what occurs in the direct method); as the lens is withdrawn the relative size of the diameters changes until the long axis corresponds with the meridian of greatest refraction.

v. **Testing with mirror alone, held at a distance.**—(a) *Fundus-image test.* (b) *Retinoscopy.*—In addition to the methods of using the ophthalmoscope already described, the two following are very useful in estimating refraction; in both the ophthalmoscopic mirror alone is employed, and is held at a considerable distance from the eye. The first of these may be called the 'fundus-image' test; the other has been called

'retinoscopy,' but would be more appropriately designated by some such term as 'shadow test.'

(a) **Fundus-image test.**—If the mirror be held at a considerable distance from an *emmetropic* eye, no image of any details of the fundus is seen, but only a red reflex; this is because only the very minute point of the fundus is seen, which lies on the axis along which light is reflected into the eye, for

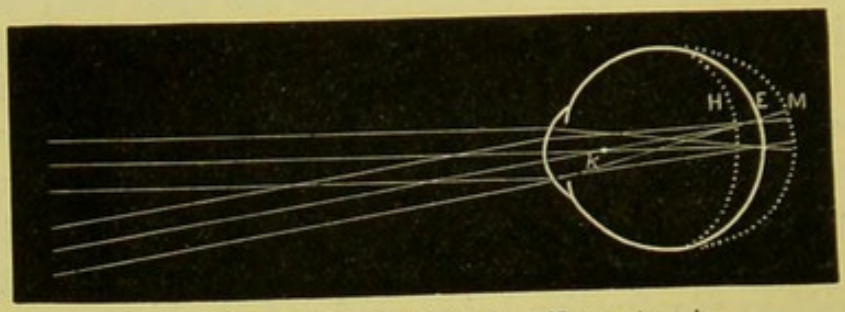


FIG. 165.—Emergent Rays in Emmetropia.

the rays from any other point on the fundus form a pencil of rays parallel to the axis on which the point is situated, so that by the time the rays from any two such points have reached the distance at which the observer's eye is placed the two pencils are widely separated (fig. 165).

In myopia and hypermetropia, however, a portion of the fundus is seen whose extent is in proportion to the degree of

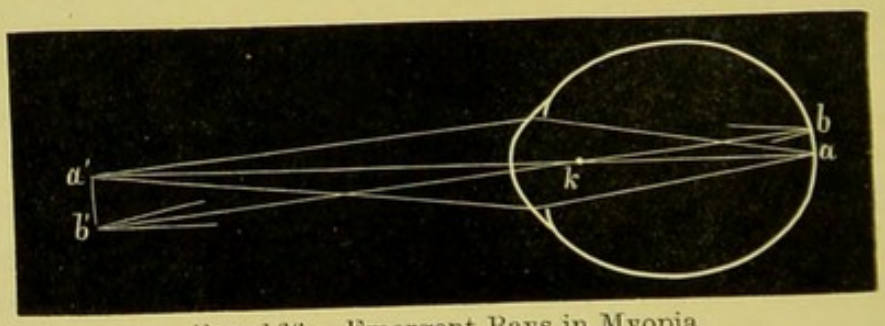


FIG. 166.—Emergent Rays in Myopia.

ametropia. In *myopia*, as we have seen, a real inverted image ($a'\,b'$, fig. 166) of the fundus is formed in the air at the patient's 'far-point,' and, since this is in front of the patient's eye, it appears when the observer's head is carried from side to side to move in the *opposite* direction.

In *hypermetropia* the emerging rays form divergent pencils; hence the image of the fundus is virtual and erect, and is formed behind the patient's eye (see fig. 167); it there-

fore appears to move in the *same* direction as the observer's head.

Hence we get this rule:

If, while the mirror is held two feet or more from the eye, any details of the fundus are seen, the eye is either hypermetropic or myopic. If the vessels move in the same direction as the head, it is hypermetropic; if in the opposite direction, it is myopic.

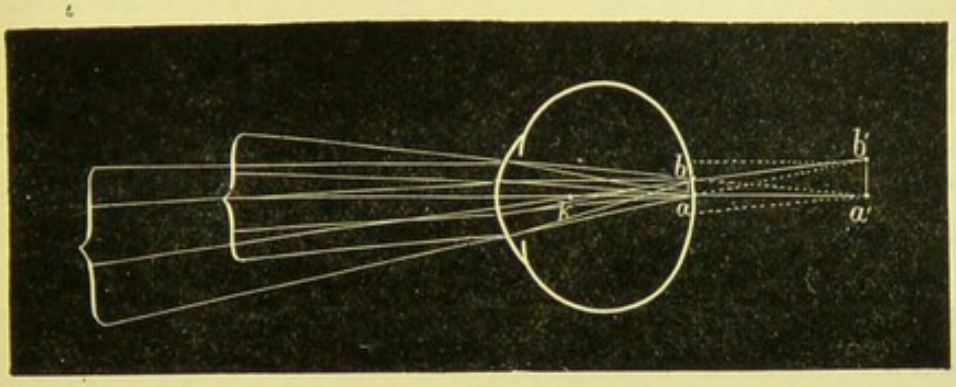


FIG. 167.—Emergent Rays in Hypermetropia.

(b) **Retinoscopy, or the shadow-test.**—When light is reflected into an eye from a mirror held at a distance of a little over a metre, and the mirror rotated to and fro on one of its axes, the appearance seen through the sight-hole of the mirror varies with the refraction of the eye.

Let the person under examination sit in a dark room with the light above and slightly behind the plane of the head. The examiner should sit in front at a distance of one metre, and reflect the light with the larger mirror of the ophthalmoscope into the eye to be tested.

In one position of the mirror the whole pupil is occupied by a red reflex, but if it be rotated slightly this red reflex shifts its position on the fundus, so that a limited area of the pupil becomes darkened, and the appearance presented is that of a shadow creeping a short distance over the pupillary area (fig. 168).



FIG. 168.

This darkened portion of the pupillary reflex is due to the shadow of the iris on the fundus.

If a concave mirror be used the 'shadow' appears to move in the *same* direction as the rotation in myopia, and in the *opposite* direction in hypermetropia.

If a plane mirror be used this phenomenon is reversed: the

'shadow' appears to move in the *opposite* direction in myopia, and in the *same* direction in hypermetropia.

Before considering how these facts may be utilised as an accurate test, not only of the kind of error, but also of its degree, it would be well to explain the *rationale* of the phenomena.

When rays of light from a lamp (L, fig. 169) fall on a concave mirror (M_1) they are rendered convergent, and an *inverted* image of the lamp flame (l_1) is formed in the air just beyond the principal focus of the mirror, which should be about 25 cm. From this aërial image the fundus is illuminated. If the mirror be rotated in any direction—say downwards—as to M_2 the aërial image of the lamp flame will move in the same direction, as to l_2

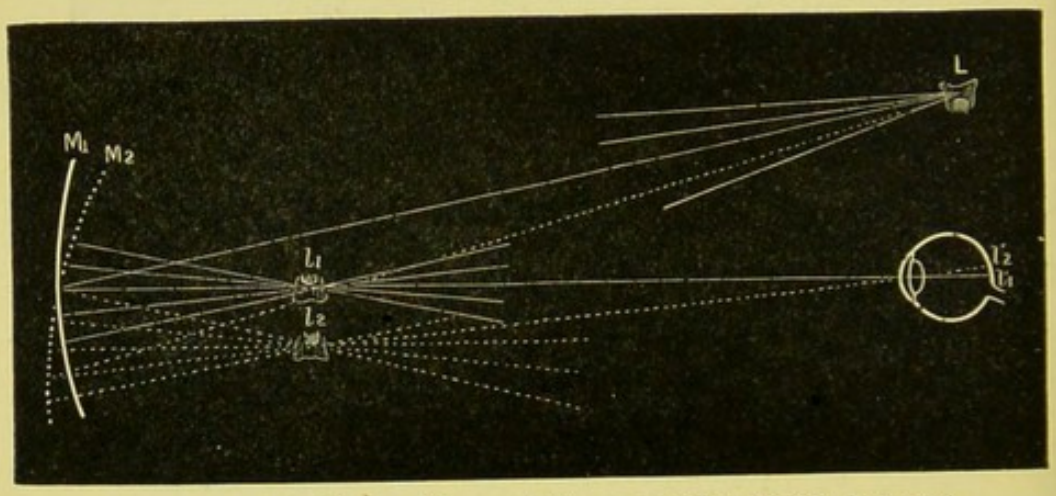


FIG. 169.—Positions of Lamp, Mirror, and Eye in Shadow-test.

(see fig. 169). If the eye is only slightly myopic, so that its 'far-point' coincides with the position of l_1 or l_2, a well-defined *erect* image of one of these will be formed on the retina at l'_1 or l'_2; and since the relative position of external objects is inverted on the retina, the lower the aërial image the higher will be that on the retina.

But since it is exceptional for the far-point of a myopic eye and the aërial image of the lamp to coincide, the usual illumination on the fundus is an *erect diffusion-image* of the *inverted* aërial image of the lamp.

This diffusion-image or *fundus-illumination*, taking the shape of the pupil, is usually circular in outline, but may be oval should astigmatism exist.

Its size may vary in two ways :

(a) *According to the size of the pupil.*

(b) *According to the amount of refractive error.*

The pupil is usually dilated, and may be considered a fixed quantity ; but, with regard to the latter, it may vary considerably, thus :

A. **The greater the error—**

1. *The larger the diffusion-image ;*

therefore : (*a*) the feebler the illumination ;

(*b*) the less definite the shadow (from diminished contrast).

2. *The nearer the image (real or virtual) of the fundus-illumination to the nodal point of the dioptric system ;*

therefore : (*c*) the slower the movement of the shadow ;

(*d*) the shorter the distance it moves over the illuminated pupil.

B. **The less the error—**

(*a*) the brighter the illumination ;

(*b*) the more definite the shadow ;

(*c*) the more rapidly it moves ;

(*d*) the larger the area of the pupillary reflex it travels over.

It is evident that the shadow will move more slowly the nearer the image of the fundus-illumination is to the nodal point of the eye, because it travels through an arc of a smaller circle.

The fundus-illumination always moves in an opposite direction to the movement of the reflected image of the lamp, whatever the error of refraction and whatever kind of mirror (plane or concave) is in use.

This fact is readily understood by referring to figs. 171 and 173. If a concave mirror is used, the fundus-illumination moves upwards upon downward rotation of the mirror, because the inverted aërial image of the lamp in front of the mirror moves downwards. (Sect. I. A. p. 381.)

If a plane mirror is used, the fundus-illumination moves downwards upon downward rotation of the mirror, because the virtual erect image of the lamp behind the mirror moves upwards. (Sect. I. A. p. 377.)

In taking the refractive errors *seriatim*, a concave mirror will be considered in use.

It is well to thoroughly understand that it is the movement of the *image* of the fundus-illumination, not the fundus-illumination itself, which demonstrates the kind of ametropia.

In **Hypermetropia** (fig. 171), a *virtual erect* image $k'\,l'$ of the fundus-illumination $k\,l$ is formed behind the eye. If the mirror is rotated downwards, the inverted aërial image L K of the lamp moves downwards in the direction of the arrow; consequently the virtual erect image $k'\,l'$ moves upwards, the shadow of the iris appearing below and moving in an upward direction, *i.e.* in an opposite direction to the rotation of the mirror (figs. 170, 171).



FIG. 170.

In **Myopia** (fig. 173), on the other hand, a *real inverted* image of the fundus-illumination is formed in front of the eye at its far-point.

If the mirror is rotated downwards, the inverted aërial image of the lamp moves downwards; and, since the fundus-illumination moves upwards, its inverted image, situated at the *p.r.* of the myopic eye, will move downwards; consequently the shadow of the iris will appear to move in the same direction as the rotation of the mirror (see figs. 172, 173).

FIG. 172.

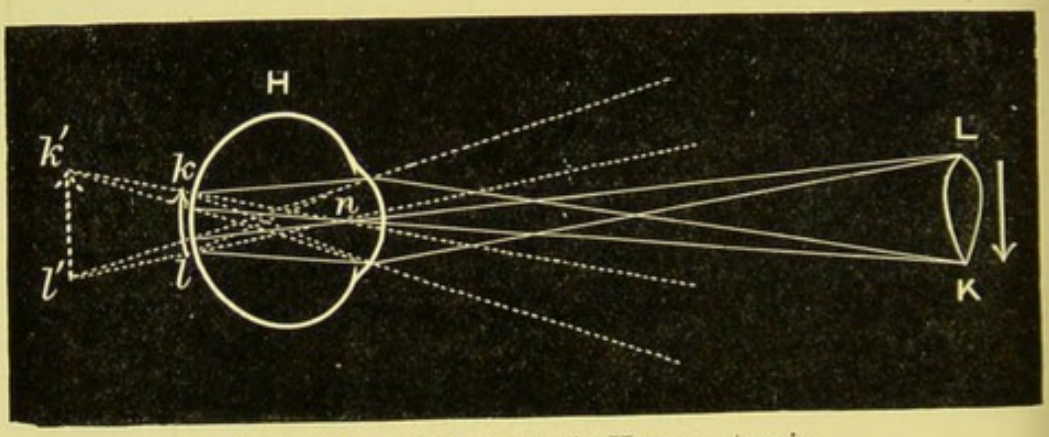


FIG. 171.—Shadow-test in Hypermetropia.

In fig. 173, L K is the inverted aërial image of the lamp, and M a myopic eye. L K forms an erect diffusion-image $k\,l$ on the fundus. Rays coming from any point of this diffusion-image will come to a focus at the *p.r.* of the eye and form an inverted image $l'\,k'$. If L K moves downwards, $k\,l$ will move upwards, therefore its image $l'\,k'$ will move downwards; since $l'\,k'$ is the image beheld by the observer, the shadow will also be seen moving

from above downwards; should, however, the *mirror* be situated at the far-point, *i.e.* at the focus of the emergent rays from the fundus-illumination, no definite shadow will be seen. If, therefore, the observer be seated at the distance of one metre from the patient, and see no shadow upon rotation of the mirror, he may take it for granted that the patient has one dioptre of myopia, since the observer will be situated at his *punctum remotum*.

Again, should the far-point be situated beyond the mirror, behind the head of the observer, the emergent rays would be so slightly convergent that for practical purposes they may be con-

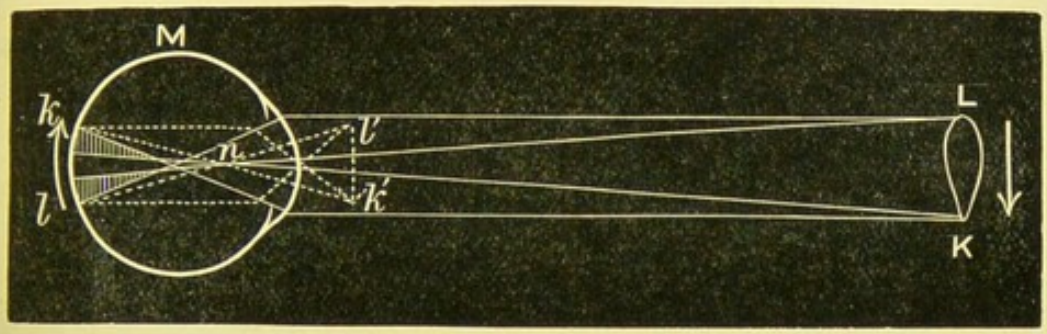


FIG. 173.—Shadow-test in Myopia.

sidered parallel; consequently the shadow will move in an opposite direction to the rotation of the mirror, as about to be explained in emmetropia.

In **Emmetropia** a shadow is seen which moves in an opposite direction to the rotation of the mirror, similar to a hypermetropic shadow. This is due, as in slight myopia, to the fact that the rays emerging are parallel, or practically so, and therefore do not come to a focus anywhere, unless it be on the fundus of the observer; and so he sees, not a virtual erect image behind the eye as in hypermetropia, nor a real inverted image in front of the eye as in myopia, but the fundus-illumination itself. This illumination moves in an opposite direction to the rotation of the mirror; consequently the shadow is seen to do the same.

In **Astigmatism**, in which the amount of refraction varies in different meridians, it is evident that the shadow will not present similar features in those of greatest and least refraction.

The differences will be—

(a) *In rate and extent of movement.*

(b) *In definition.*

(c) *In direction.*

It has already been stated that the fundus-illumination is oval in astigmatism, the long axis being parallel to the meridian of greatest error; the reflex seen, however, appears circular or similar in shape to the pupil.

This oval nature of the fundus-illumination explains the reason why differences in the shadow exist in the two chief meridians:

The larger and more rapid and defined the shadow, the less the error.

The smaller and less rapid and defined the shadow, the greater the error.

The direction of the shadow points out the nature of the error in the meridian examined.

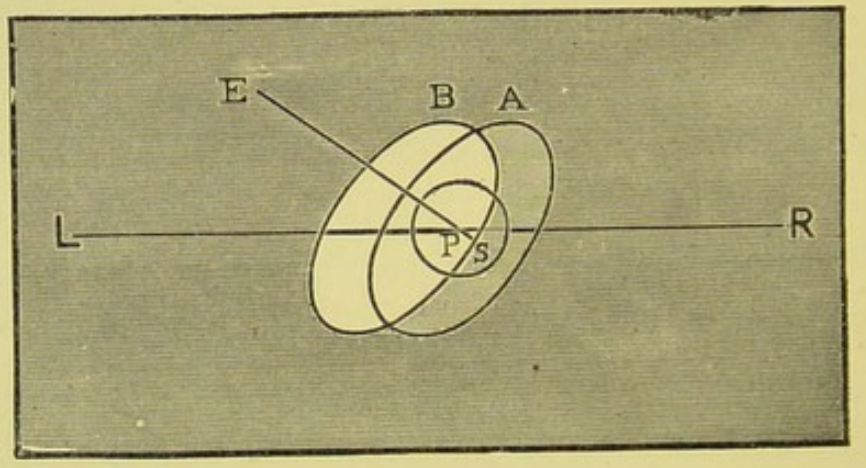


FIG. 174.—The Oblique Shadow in Astigmatism.

If the two chief meridians are obliquely inclined, though the mirror be rotated on its vertical or horizontal axis, the shadows move obliquely.

This phenomenon can be readily appreciated by referring to fig. 174. The circle P is the pupillary reflex, and A represents the fundus-illumination, in an astigmatic eye, in its first position when the whole pupil is illuminated. If the mirror is rotated from left to right on its vertical axis, so that A moves to B, the shadow S will appear to move upwards, and to the left, in the direction of E.

By retinoscopy, therefore, we arrive at the following conclusions:

1. *If the shadow moves against the rotation of the mirror*, the

refraction is either (*a*) *hypermetropia*, (*b*) *emmetropia*, or (*c*) *myopia less than* 1 D.

2. *If the shadow moves with the rotation of the mirror*, the error is *myopia*.

3. *If no definite shadow is seen*, the error is about 1 D *of myopia*.

Again, if the red reflex is dull, the shadow slight, ill-defined, and moves slowly—*the error is great*.

If the red reflex is bright, the shadow marked, well-defined, and moves quickly—*the error is slight or nil*.

The kind and the approximate amount may, thus, be evident upon merely using the mirror.

A plane mirror is equally valuable in retinoscopy, and exactly the same conclusions can be arrived at by using it in a similar manner; the only important difference to be remembered is the reversion of the shadow.

The exact estimate of the degree of error is made by placing lenses of different strengths, convex (+) or concave (−), in front of the eye till the shadow is neutralised, then adding − 1 D to the error discovered.

The practical bearing of what has been said will be made plain by a few examples.

Example 1.—The reflex is dull, the shadow moves in the opposite direction to the mirror, but only a short distance across the pupil; the case is one of high *hypermetropia*.

If convex lenses of increasing strength be now placed before the eye, the reflex becomes brighter, the movement of the shadow greater, but its edge less defined; finally, the shadow becomes indistinct, and then, if still stronger lenses are used, it reappears, moving, however, now in the *same* direction as the mirror, and the eye has been rendered *myopic*.

We have seen that the myopic appearance is produced by the inversion of the fundus-image; and as this occurs at the far-point of the eye, it can only be seen when the latter is between the patient and observer, and not too near the latter; for this reason a myopia of 1 D or less cannot be recognised at the distance at which the mirror is usually held, but if the distance be increased a smaller amount can be recognised.

Let it be assumed that the hypermetropia is eight dioptres in

amount: then, with + 6 D, + 7 D, and + 8 D the shadow is still moving opposite to the rotation of the mirror, but it is more distinct and moves more quickly; with + 10 D the shadow moves with the rotation of the mirror; this lens, therefore, is more than 1 D over the proper correction; with + 9 D no shadow is visible, and, since the correction of any error is found by neutralising the shadow and adding − 1 D, then + 9 D ⊂ − 1 D = + 8 D, the error of refraction.

Example 2.—The reflex is bright, the shadow moves over a large portion of the pupillary area, and in the opposite direction to the rotation of the mirror—*hypermetropia of low degree.* It is to be corrected as in the preceding example.

Example 3.—The reflex very dull, the shadow moving very slightly, and in the same direction as the mirror—*high myopia.* Concave lenses should now be placed in front of the eye, their strength being increased until the shadow is neutralised. A lens a little stronger than this will give the correction. Thus, assuming the myopia to be neutralised by − 12 D; then, − 12 D ⊂ − 1 D = − 13 D, the error of refraction.

Example 4.—The reflex is brighter, the shadow moves in the same direction as the mirror and over a large portion of the pupil—*low myopia.* Correct as in preceding example.

The great advantage of this test, however, consists in the ease with which it can be applied to the estimation of *astigmatism.* The refraction of any one meridian can be ascertained by noting the movement of the shadow in that meridian. This will be made plain by a few examples.

Example 1.—The mirror being rotated on its vertical axis (so that the light moves transversely on the retina), a hypermetropic shadow is seen, neutralised by + 1 D, while on rotating it on its horizontal axis (so that the light moves vertically on the retina) a shadow is seen to move in the *same* direction as the mirror. The case is one of *simple myopic astigmatism,* the horizontal being the emmetropic (an emmetropic eye has a hypermetropic shadow equivalent to 1 D), and the vertical the myopic meridian. In order to correct the error, we use a concave cylindrical lens with its axis horizontal.

Example 2.—We will now suppose that in testing the horizontal meridian (by causing the light to travel transversely)

the shadow moves in the *opposite* direction to that of the mirror, and in the vertical meridian there is a similar shadow, which, however, is neutralised by + 1 D, whereas the former requires a much stronger convex lens to neutralise it. The case is one of *simple hypermetropic astigmatism*, and will be corrected by a convex cylinder with its axis vertical.

Example 3.—If in both meridians, after placing + 1 D sph. in front of the eye, the movement of the shadow indicates the same *kind* of error, a difference in its *degree* may be suspected if a difference in the rate of movement is noticed. Spherical lenses must now be placed in front of the eye until one is found which renders one meridian emmetropic. If the meridian at right angles to this still remains ametropic the case is one of *compound astigmatism* which has been converted by the spherical lens into one of simple astigmatism. Assume that + 2 D sph. neutralises the shadow in the vertical meridian and + 3 D sph. in the horizontal meridian indicated thus, $-\left|\begin{matrix}+2\,\mathrm{D}\\ +3\,\mathrm{D}\end{matrix}\right.$; *i.e.* + 2 D sph. ⌓ + 1 D cyl., axis vertical, neutralises the shadows in the chief meridians;

∴ + 1 D sph. ⌓ + 1 D cyl., axis vertical, is the real error and the required correction.

Example 4.—If, with + 1 D sph. in front of the eye, the shadow moves in the same direction as the mirror in one meridian, and in the opposite direction in the other, the case is one of *mixed astigmatism*. Spherical lenses should now be placed in front of the eye, so as to correct one meridian, thus converting the case into one of simple astigmatism.

For instance—a hypermetropic shadow is seen moving in the horizontal meridian, and a myopic in the vertical; convex lenses are used, and it is found that + 2 D neutralises the shadow in the horizontal meridian. The vertical will, however, have been rendered more myopic, for it was myopic to begin with, and + 2 D has been added. Now neutralise the shadow in the vertical meridian by concave glasses. If − 3 D neutralises the vertical shadow, we write it thus, $-\left|\begin{matrix}-3\mathrm{D}\\ +2\mathrm{D}\end{matrix}\right.$; *i.e.* + 2 D sph. ⌓ − 5 D cyl., axis horizontal, neutralises the shadows in all meridians;

∴ + 1 D sph. ⊂ − 5 D cyl., axis horizontal, is the proper correction and the glass required.

If the principal meridians are not exactly horizontal and vertical, but slightly oblique, and the mirror is rotated on its horizontal or vertical axis, the edge of the shadow will coincide, not with the axis of rotation of the mirror, but with the nearest principal meridian, and will therefore indicate the direction of the latter; sometimes, however, it is easier to judge of the direction of the movement than of the exact amount of obliquity of the shadow edge.

We have seen that the *real* movement of the light (and therefore of the 'shadow') on the fundus is along a line at right angles to the axis on which the mirror is rotated. Whatever may be the *real* movement, however, it always *appears* to take place in a direction at right angles to the edge of the shadow. This can be illustrated by the simple experiment of passing a card with its edge held obliquely in a horizontal direction across an aperture (as suggested by Dr. Charnley [1]); it will then be seen that, although the real movement of the card is horizontal, its apparent direction is along a line at right angles to its edge (see fig. 174).

vi. **Other objective tests.**—Among the objective methods of estimating astigmatism must be mentioned the measurement of the curvature of the refracting surfaces of the eye by special instruments.

The ophthalmometer of Javal and Schiötz is an instrument for testing the curvature of the cornea, and with it the amount of regular astigmatism can be readily measured.

The cornea of the observed eye acts as a convex mirror, and forms an image of an object of known size situated at a known distance. The size of the image being measured, we have all the data necessary for calculating the radius of curvature of the cornea, according to the formula on p. 383.

The instrument consists of a pair of porcelain plates (fig. 175, *k l*), which are movable along an arc of a circle *m*, which is graduated so that the distance between the plates can be read at a glance. These plates, taken together, constitute the object

[1] *Ophth. Hosp. Rep.* X. iii. p. 364.

which is reflected from the cornea of the observed eye at O; and the distance between their outer edges is the size of this object.

The image is observed through an eyepiece $A\,B$ containing a double prism of calc-spar, which, being doubly refracting, forms two images of each of the porcelain plates. The two middle images are alone considered, and the construction of the prisms is such that when these two images just touch by their inner edges the size of the image is 6 mm.

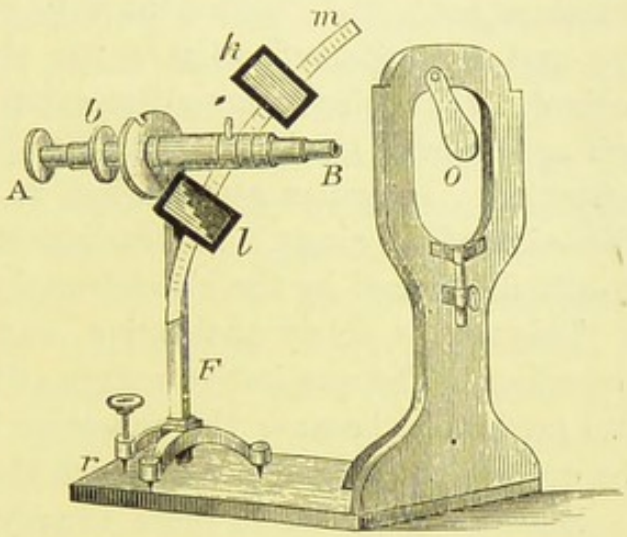


FIG. 175.—Javal's Ophthalmometer.

The semicircle which carries the porcelain plates can be rotated about an antero-posterior axis, so that any meridian of the cornea can be observed.

It will be noticed that one of the plates k is rectangular, while the other l is cut out in six steps. This is for measuring the amount of astigmatism, which is accomplished in this manner: while looking through the eyepiece, turn the semicircle into that meridian in which there is greatest separation of the two central images. This is the meridian of least curvature, since it forms the largest image. Now approximate the plates until the edges of the central images touch each other (fig. 176). Next, turn the semicircle through 90°. If there is any astigmatism, the edges of the central images will overlap, and the number of 'steps' which overlap is the amount of astigmatism in dioptres. Thus fig. 177 shows an astigmatism of two dioptres. Irregularity



FIG. 176.



FIG. 177.

in the shape and sizes of the images points to the existence of irregular astigmatism.

Placido's disc or *keratoscope* is another instrument by which the curvature of the cornea can be examined. It consists of a metal disc about nine or ten inches in diameter, supported upon a handle. Upon the disc are painted a number of alternating black and white rings, concentric with a central aperture. The examiner holds the instrument with the aperture close to his eye, and sees the reflection of the rings in the cornea of his patient. If regular astigmatism exists, the rings in the cornea will appear oval, the long axis indicating the meridian of lowest refraction. Irregular astigmatism is easily recognised by the distortion of the rings. The earliest stages of conical cornea are readily discovered by the characteristic corneal reflection.

This test is solely qualitative, and therefore inferior to the preceding. The qualitative nature of the former instrument is also preferable, because the reflection is magnified by a lens in the eyepiece, and smaller errors can therefore be appreciated.

Since astigmatism is more usually due to the state of the corneal curvature than to any lenticular defect, these keratoscopes can be used with considerable success in ophthalmic practice. It must, however, be borne in mind that the lens, through the unequal action of the ciliary muscle, may neutralise the corneal astigmatism; and unless this be annulled it is obvious that the correction may not produce the expected improvement in vision. The lens, too, may in itself be astigmatic, and may exaggerate corneal astigmatism if it be present.

Section VII.—General Considerations.

The use of mydriatics sometimes entails so much inconvenience on the patient that it is of importance to know in what cases they may be dispensed with.

In myopia the employment of a mydriatic is not as a rule necessary except in the case of young children, or when astigmatism is present.

In patients under twenty, with hypermetropia or astigmatism, the accommodation should as a rule be paralysed.

In those who are slightly older—say, from twenty to thirty—

a mydriatic can often be dispensed with, provided that, in the event of the glasses not relieving the symptoms, an opportunity of re-testing can be procured.

After the age of thirty mydriatics are seldom necessary.

No hard-and-fast line can, however, be laid down, and much will depend on individual circumstances. Thus, if a patient is using the eyes for near vision for many hours daily, as is the case with clerks and needlewomen, a very accurate correction is necessary; if, on the other hand, the eyes are only used for near vision for a short time, an approximate estimation, made without the use of atropine, is sufficient. The fact that a patient has previously worn glasses without relief to the symptoms will also indicate the necessity of a very careful examination.

When the exact refraction of the eyes has been ascertained, the question arises as to whether full correction should be ordered, and whether the glasses should be worn always or only occasionally. In young myopes it is said that the constant wearing of glasses which fully correct the ametropia has a tendency to increase the myopia, and that it is better to give such patients a glass which will enable them to see at their working distance without using any accommodation. That full correction does tend to increase the myopia is a proposition which it is difficult to prove; but the belief is almost universal among German ophthalmic surgeons that such is the case, and their opportunities of forming an opinion are much greater than occur in this country, owing to the greater prevalence of myopia in Germany; hence it is a safe rule in ordering glasses for myopes under fifteen years of age to give two dioptres less than full correction, thus adapting the eye for a distance of twenty inches, and to direct that these should be worn constantly, while the additional two dioptres required for distance may be added in the form of eyeglasses which can be placed in front of the spectacles when accurate distant vision is required.

If, however, the patient has been under observation some months, and there has been no increase in the myopia and no evidence of any thinning of the choroid, full correction may be given.

For low degrees of myopia, less than 3 D, in patients from fifteen to thirty-five, full correction may be ordered for all

purposes; the difficulty in using the glasses for near vision which is felt at first is soon overcome by practice. After thirty-five, the glass which corrects the myopia will not suit for near vision, but since a myope of 3 D can read at 33 cm. (13 in.) he does not require glasses for near objects. If, however, such a patient has for several years constantly worn glasses which correct his myopia, he will generally be able to continue using them for all purposes up to the age of forty-five. After this he will require for near vision the addition to his glasses of the presbyopic correction corresponding to his age (see table on p. 407, and p. 472).

In the higher degrees of myopia, even young myopes find it irksome or impossible, when their myopia is corrected, to use the amount of accommodation necessary for near vision; not that this is greater than in emmetropia, but in myopia the structural peculiarities of the ciliary muscle, and the fact that it is seldom, or never, called into action, render the effort difficult or painful. In such cases full correction may be given for distance,[1] and for near vision a glass weaker in proportion to the distance for which it is desired to adapt the eyes.

For example—A myope of 10 D requires to see at 50 cm. (20 in.); to enable him to do this a convex lens having this focal length, *i.e.* +2 D, must be added to the glass which corrects the myopia; in this instance −10 D adapts the eye for parallel rays, while + 2 D renders the rays which come from a point 50 cm. away parallel. Hence − 8 D will effect the required object.

In ordering glasses for hypermetropia we have to consider whether the patient, having been accustomed to use the accommodation constantly, will be able to completely relax it, as would be necessary for distant vision if full correction were given. A few surgeons do order full correction; but in the case of young subjects it takes a very long time, more patience and perseverance than some possess, for them to get thoroughly accustomed to the glasses; hence it is generally better to deduct something. As to the amount to be subtracted, there is a good deal of difference in opinion and practice; some correct

[1] Assuming that it is considered safe to give full correction (see above, p. 469).

all the manifest hypermetropia. Others subtract a constant fraction—usually half of the latent. Others, again, take off a constant amount, as 0·50 or 1·0 D, from the total hypermetropia. A rule which practically works well is to deduct half a dioptre from the total hypermetropia when the glasses are to be worn constantly, and to give full correction when they are only to be worn for near vision. After the age of thirty full correction may always be given.

As to whether glasses should be worn constantly or only occasionally will depend on the circumstances of each case. Theoretically, no doubt, it is best that the ametropia should be kept constantly corrected, but there are often objections on the part of patients and friends to the constant wearing of glasses. Myopes, when supplied with glasses, should be advised to wear them constantly; the same glasses for distance and reading, if possible. If they neglect to use them for near work the chief value of the correction is lost, viz. the prevention of prolonged and excessive convergence. If the proper correction cannot be borne for reading, &c., a slightly weaker glass should be prescribed rather than that they should refuse to wear them. In prescribing glasses for myopes of high degree, it is a good plan to order the strongest concave lens with which they can read Snellen 0·5 with comfort and at a suitable distance. Myopes, as a rule, use their glasses for distant vision and neglect them for reading; in the former case they are a luxury, in the latter a necessity. In children with hypermetropia, the constant use of glasses should be insisted on; but in adults with hypermetropia of less than 3 D, it is sufficient if the glasses are worn for near vision. In the higher degrees of hypermetropia, and in astigmatism of 1 D or more, they should be worn constantly.

Patients are often very anxious to have eyeglasses prescribed instead of spectacles. When they are only to be used occasionally there is no objection to this, provided that there is no astigmatism; but for the latter spectacles are necessary, as it is otherwise difficult to ensure the axis of the cylinder being always in the correct position. Until the age of forty-five the glass which corrects the eye for distance should theoretically suffice for near vision, and this is actually the case except in myopia of high degree, or myopia which is not corrected until

after the age of thirty. After forty-five, however, the natural decay of the function of accommodation (presbyopia) removes the near-point to an inconvenient distance, and the accommodation has therefore to be supplemented by artificial means. The method of ascertaining the presbyopic correction for the emmetropic eye proper to each age is given on p. 409. In ametropia, as a rule, the glass required for near vision is the presbyopic correction, corresponding to the age of the patient, added to the glass which corrects his ametropia.

Examples.—1. A patient aged fifty is hypermetropic to the extent of 1·5 D. The presbyopic correction for the age of fifty is 2 D; he will therefore require for reading $+1{\cdot}5+2=3{\cdot}5$ D.

2. A patient aged fifty-five is myopic to the extent of 1 D. The presbyopic correction is 3 D; therefore he will require for near vision $-1{\cdot}0+3=2$ D.

So that in testing a patient for presbyopia it should first be ascertained whether there is any ametropia, and its amount, and the presbyopic correction then added to this.

There are a few practical points with reference to spectacles which should be attended to. It is essential that they should not only be of the proper strength, but that they should be so fitted that each eye looks through the centre of the glass. So that in prescribing spectacles, when the patient cannot visit the optician, it is necessary to give the distance from the centre of one pupil to that of the other, and to state whether they are to be worn for distance or for reading, &c. Patients often ask whether they should get 'pebbles' or glass. There is not much practical advantage in the former, and they are much more expensive; they are lighter and cooler, and may therefore be ordered when the glasses would be of inconvenient weight. In all but the most expensive pebbles, however, the crystal is cut in the wrong direction; and although there may be no flaw visible to the naked eye, such lenses are inferior to glass.

CHAPTER XV.

DISEASES OF THE OCULAR MUSCLES.

ANATOMY AND PHYSIOLOGY—DIPLOPIA—APPARENT STRABISMUS—PARALYTIC STRABISMUS—CONCOMITANT STRABISMUS—MUSCULAR INSUFFICIENCY—NYSTAGMUS—THE INTRA-OCULAR MUSCLES—PUPIL.

Anatomy and Physiology.—Each eye is acted upon by three pairs of muscles; the muscles of each pair rotate the globe in opposite directions round the same axis; the three axes cut each other in a single point, which remains immovable in all movements, and is therefore called the centre of rotation.

The centre of rotation is situated 13·5 mm. behind the cornea, and therefore rather behind the geometric centre of the globe.

The visual axis or line is the straight line drawn from the yellow spot through the optical centre of the eye; in order that an image may be formed on the yellow spot the object must lie on the visual axis.

The primary position is that in which there is a minimum innervation of the ocular muscles; the head is held erect, the two visual lines are on the same horizontal plane, and are directed straight in front parallel to each other.

The six muscles referred to above are the four recti and the superior and inferior oblique.

All the recti arise from the apex of the orbit; as they pass forward they diverge from one another, forming a hollow cone which includes the globe, and are inserted into the sclerotic at distances ranging from 6·5 to 8 mm. from the corneal margin. The insertion of the internal rectus is most anterior, and that of the superior rectus most posterior.

The obliquus superior passes from the apex of the orbit to the upper and inner part of the orbital margin, and there passing through a pulley takes a direction backwards and outwards to be inserted into the upper and outer part of the globe behind the equator.

The obliquus inferior arises from the inner and anterior part of the floor of the orbit; it passes backwards and outwards between the external rectus and the globe, to be inserted into the sclerotic at its upper and outer part behind the equator.

Action of the ocular muscles.—The action of any muscle will be best expressed by the direction in which it causes the centre of the cornea to deviate from the primary position.

The following table shows the direction of the axis of rotation and the action of each individual muscle (see figs. 178 and 179):

Muscles.	Action.	Axis of rotation.
Sup. rectus	Directs the eye upwards and inwards. Rotates inwards	Horizontal. Inner extremity inclined forwards. Forms an angle of 67° with visual line (fig. 179).
Inf. rectus	Directs the eye downwards and inwards. Rotates outwards	
Ext. rectus	Directs the eye outwards	Vertical.
Int. rectus	Directs the eye inwards	
Sup. oblique	Directs the eye downwards and outwards. Rotates inwards	Horizontal. Outer extremity inclined forwards. Forms an angle of 38° with visual line (fig. 179).
Inf. oblique	Directs the eye upwards and outwards. Rotates outwards	

In the above table it is shown that each of the ocular muscles has the power of turning the eye in a definite *direction*; and besides, four of the muscles—superior rectus, inferior rectus, superior oblique, and inferior oblique—have the power of *rotating* the globe on its antero-posterior or visual axis. The recti internus and externus are solely muscles of direction, the remaining four are muscles of direction and rotation.

This rotation will alter the position of the vertical diameter of the cornea by turning its upper end inwards and its lower end outwards, or *vice versâ*; and by the change of position of its upper end towards or from the nose, the muscle is said to rotate the eye inwards or outwards.

Associated action of the muscles.—It is evident that if the supe-

rior rectus acts in conjunction with the inferior oblique, the inclination inwards caused by the former muscle will be counteracted by the outward movement of the latter; hence a direct movement *upwards* will result. In the same way, if the inferior rectus and superior oblique act together, a *downward* movement is produced. Although a definite action is assigned to each muscle, it must of course be understood that in all the movements of the eyes, as in those of the limbs, all the muscles are concerned, for they are all in a condition of slight tonic contraction, so that if any one muscle contracts—for example, the external rectus—the other muscles which assist in the outward movement will contract, viz. the obliqui: at the same time a

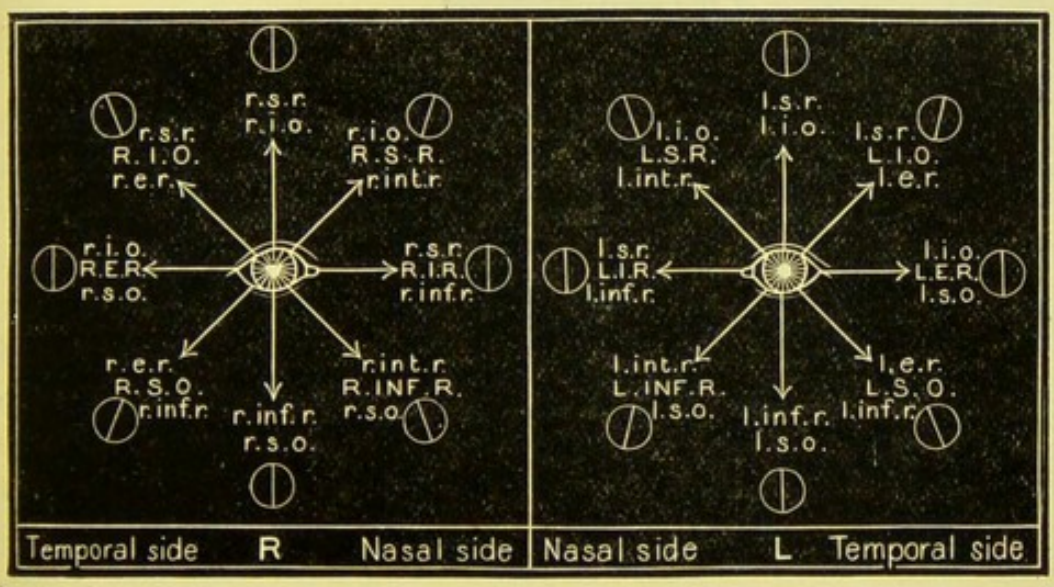


FIG. 178.—Diagram illustrating Ocular Movements.

relaxation of the opposing muscles will take place. On the other hand, if a muscle be divided or paralysed, its opponent will cause the eye to deviate; while if they are all divided the globe is rendered perceptibly more prominent.

In fig. 178 the arrows point in the direction of the chief movements of the globe and the muscles which, by acting together, perform them. Those printed in capital letters have the power of performing such movements unaided. The normal rotatory movements of the globe in the oblique movements are shown by the diagrammatic outline of the cornea with a line marking its vertical meridian. The muscles which can by themselves perform these oblique movements have individually

a greater rotatory power than the combined muscular act; this under normal conditions is in part counteracted by the opposing rotatory action of one of the associated muscles. For example, in looking upwards and outwards three muscles act, the inferior oblique, the superior rectus, and the external rectus: the inferior oblique rotates outwards and the superior rectus rotates inwards; the rotatory action, however, of the inferior oblique is greater in this position of regard than the superior rectus; consequently a slight rotation outwards of the globe. In the upward and inward regard the rotatory force of the superior rectus is greater than that of its opponent.

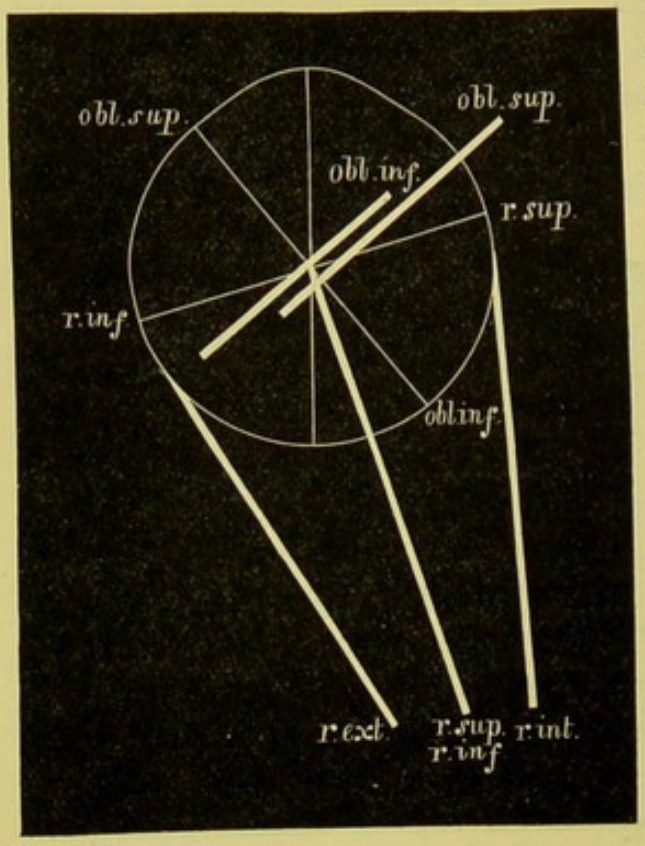


FIG. 179.—Diagram of the Attachments of the Muscles of the Left Eye and of their Axes of Rotation, the former being represented by thick lines, the latter by fine lines. The axis of rotation of the rectus externus and internus, being perpendicular to the plane of the paper, cannot be shown. (After Fick.)

The object is not seen as if it were obliquely placed, as one would expect, owing to the counter-rotation of the head.

Innervation of the muscles.—The nerves supplying the muscles of the eye are the third, fourth, and sixth pairs. *The third nerve* (motor oculi) supplies the superior, inferior, and internal rectus, the inferior oblique, the levator palpebræ, the sphincter pupillæ, and the ciliary muscle. *The fourth* (patheticus) supplies the superior oblique. *The sixth* (abducens) supplies the external rectus.

Associated movements of the eyes.—All movements of the eyes have for their object the direction of the visual lines to the same point in space; the movements of the two eyes are there-

fore necessarily associated. Thus, in looking upwards or downwards both eyes are moved, and the same muscles called into play in each eye. In looking to the right or left both eyes are moved, but the internal rectus of one is associated with the external rectus of the other (*conjugate movements*). Both the internal recti can, however, be called into action and the eyes rotated inwards, so that the visual lines *converge*. It is important to remember that the act of *convergence* is quite independent of the other conjugate movements; thus, while convergent, the eyes may be moved upwards, downwards, to the right or to the left, the amount of convergence remaining the same. On the other hand, there may be excessive or deficient convergence without any impairment of the conjugate movements of the globe. Convergence is always associated with contraction of the pupil and the act of accommodation, and in the normal eye the amount of accommodation used bears a definite relation to the amount of convergence. Thus, looking at a distant object, neither accommodation nor convergence is used, but in proportion as the object is brought nearer, so the greater is the amount both of convergence and accommodation necessary.

When both the visual lines are directed to the same point the image of that point falls upon the yellow spot in each eye, and the two retinal images are combined by the mind to form a single visual impression; this is called *binocular vision*. If, however, while the visual axis of one eye is directed to an object, the other *deviates* from this direction, the condition is spoken of as *strabismus*, or *squint*.

Strabismus may be defined as *that condition of the eyes in which one of the visual axes deviates from the point of fixation.*

It is evident that in the deviating eye the image of the object on which the other eye is fixed will fall, not on the yellow spot, but on some other part. Thus, if the eye deviates inwards it will fall to the inner side of the yellow spot; if outwards, to its outer side. The mind judges of the position of an object (*projects the image*) by the part of the retina on which the image falls: if on the yellow spot the object is known to be on the visual line; if on the outer side of the yellow spot the object is known to lie to the inner side of the visual line, and so on. Now, in strabismus the mind takes no cognisance of the fact

that the eye is deviating, but projects the image as if it were in its true position. Thus, supposing that one eye deviates inwards, the other eye fixes the object; its image, falling on the yellow spot, is projected as lying on the visual axis, and is therefore seen by this eye in its *true* position; but in the squinting eye the image falls to the inner side of the yellow spot, and is there-

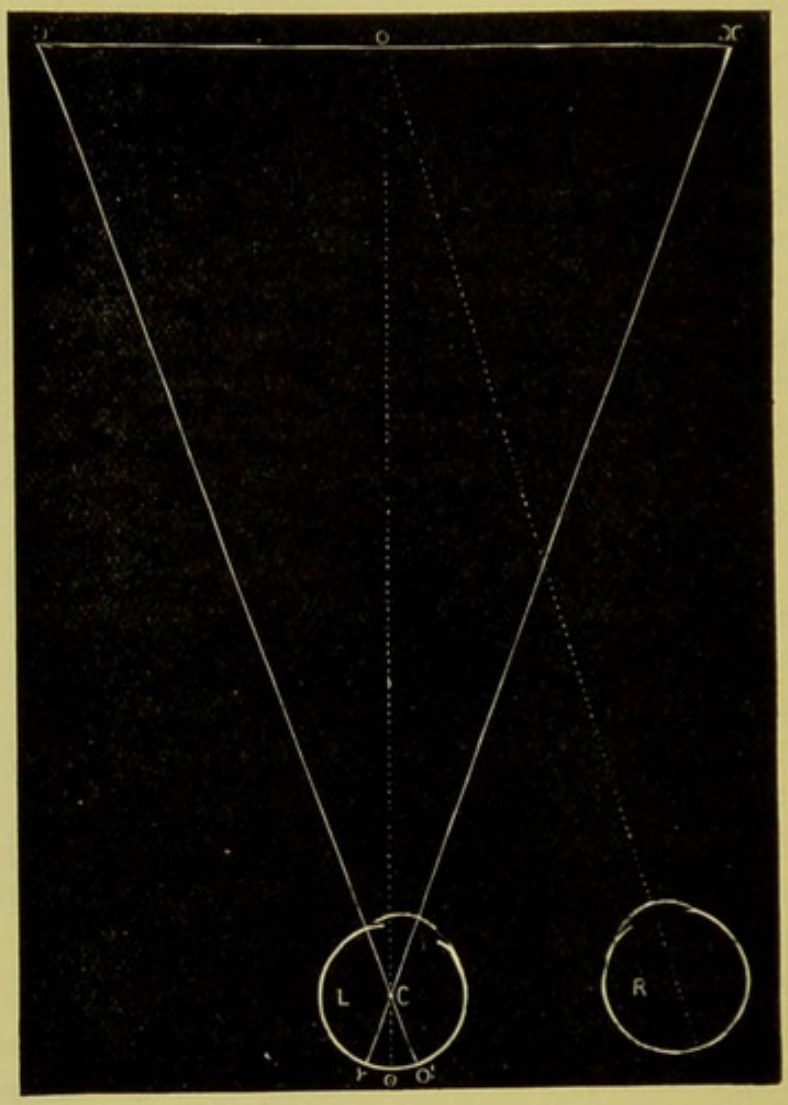


FIG. 180.—The Visual Axes in Convergent Strabismus. (Landolt.)

fore projected to a position on the outer side of that which the visual axis would have if the eye were not deviated. Hence two images are seen, a *true* and a *false*, and the displacement of the false image is in the opposite direction to the deviation of the eye.

Thus, in fig. 180, let R be the right eye, and L the left, which deviates inwards. Let C be the centre of rotation,

Y the yellow spot, and O the object looked at. The yellow spot in the eye R is directed towards the point O; that of the eye L towards *x*. The image of O in the left, or deviating eye, instead of being formed at Y, the yellow spot, is formed at *o*, and the eye L, which judges of the position of exterior objects as if it were in its proper position, projects this image in the direction from which the luminous rays would come, in order that, in a normal position of the eye, the image should be formed at *o*. To find this last direction we have to suppose the eye L returned to its normal direction so that the visual line, Y *x*, would occupy the position now occupied by O *o*. Then, since the yellow spot Y will be at *o*, the retinal image *o* will be displaced inwards at an equal angle and be found at *o'*. Prolong *o'* through the centre of rotation to the same distance from the eye as the object, viz. to o' in the visual field; the false image will appear at o', because this is the direction from which the rays would have come if the eye were in its normal position, and the retinal image were at *o*.

Now, this projection of the object to o' is on the same side as the deviating eye L, and the diplopia is therefore called *homonymous*.

It will be easily seen that, if the eye L had been divergent instead of convergent, the image would have been projected to the opposite side. The anterior part of the eye being thus turned outwards, the posterior part is turned in the opposite direction, and the image of O falls on the outer side of Y. And since, in the natural state, it is the object situated to the inner side which forms its image on the outer part of the retina, the image is projected in the direction of the nose—that is, to the right of O. Under such circumstances the diplopia is said to be *crossed*.

Hence in any case of strabismus where diplopia is present we have the following rule: *The displacement of the false image is always in the direction which is opposite to that of the deviation of the eye.* Thus, when the eye deviates inwards (convergent strabismus), the diplopia is homonymous, not crossed; when outwards (divergent), there is crossed diplopia; when upwards the false image is below; when downwards, it is above.

Tests for diplopia.—A very simple and ready method of

ascertaining the kind of diplopia is to cover the non-deviating eye with a deep red glass by means of a spectacle frame. Then, in a darkened room, we hold a lighted candle about three metres in front of the eyes. The patient will then say that he sees two flames, the one red and the other yellow. The red flame is the projection of the image formed upon the eye which has the glass in front of it, the yellow flame belongs to the uncovered eye.

By now interrogating the patient as to the relative positions of the two images, we can ascertain the exact nature of the diplopia. Thus, if the red flame appears on the *same* side as the red glass, the diplopia is homonymous and the deviation is *inwards*; if the red flame is on the opposite side, the deviation is outwards and the diplopia crossed; if above, the deviation is downwards; if below, the deviation is upwards; if downwards and inwards, the deviation is upwards and outwards; and so on for each of the oblique meridians. By this method we are able to detect all degrees of deviation; but it sometimes happens in slight forms of strabismus that the patient can succeed in uniting the double images for some time, and so sees only one flame. Under such circumstances, we have only to place a prism, base upwards or downwards, in front of one eye. This has the effect of separating the two images vertically, so as to render their fusion impossible; and the patient being unable to correct the vertical diplopia by muscular effort, we can measure the horizontal displacement without difficulty.

Not only the kind but the *degree* of strabismus can be ascertained by this test. *This is directly proportional to the distance between the two images.* It is evident that the distance increases with the degree of the strabismus.

Again, if we direct the patient to follow the light with his eyes, the head being kept at rest, whilst we move the candle in the directions of the various meridians, we find that in paralytic squint the diplopia is increased more in looking in one direction than in another; the distance between the images becomes greater as the eyes are turned in the *direction of the action of the paralysed muscle.*

Again, if we find that during this movement of the eyes in following the flame the distance between the images remains

constant, we know that the strabismus is not due to paralysis of an ocular muscle.

Finally, by measuring the actual distance between the images and the distance of the candle from the eye, it is possible to calculate the angle of the strabismus.

Before entering into a detailed description of the various forms of squints, it will be advisable to discuss the meaning of the so-called *apparent* or *false strabismus* mentioned above (p. 395), in order that it may be recognised and not be a stumbling-block in arriving at a correct diagnosis. It is a term applied to an apparent convergence or divergence of the eyes which is occasionally observed, but upon careful examination is found to be due to the angle gamma (fig. 133). We are accustomed to judge of the direction of the eyes by the direction of the *optic* axes which pass through the centres of the corneæ; if the angle gamma is large, and the lines of fixation directed towards a distant object, so that they are parallel, the optic axes will then be directed outwards, and so give rise to an apparent divergence. This condition is only found in hypermetropia. Again, if the angle gamma is negative, the optic axes would appear to deviate inwards when the visual axis is directed to the object of fixation. Such apparent convergence is only observed in myopia.

To distinguish between apparent and real deviation the patient is directed to look steadily at an object held about a metre from the face. If there is no real strabismus, *each* visual line will be directed towards the object, and if either eye is covered, the uncovered eye will still see the object without shifting its position. If, on the contrary, there is strabismus, only *one* visual axis will be fixed on the object, and the other will deviate. If the fixing eye be now covered, the deviating eye must be moved in order to see the object, and by the movement we can judge of the extent and direction of the previous deviation. A still better test is to prove the presence of binocular vision by the use of Snellen's coloured test-types (p. 280).

Three chief divisions of strabismus will now be described, viz. *Paralytic strabismus*, *Spastic strabismus*, and *Concomitant strabismus*.

Paralytic strabismus is that in which deviation of the visual

axis is caused by the paralysis or paresis of one or more of the ocular muscles.

Symptoms common to ocular paralyses.—1. There is usually an obvious *squint*. The *primary deviation*, however—that is, the deviation of the affected eye when the healthy eye fixes—is always less than the *secondary deviation*—that is, the deviation of the good eye when the affected eye fixes. A greater effort than usual is required in order to fix with the paralysed eye; consequently, a greater impulse is sent simultaneously to the two eyes. This strong current causes the healthy eye, which responds readily, to deviate considerably.

2. *Diminished mobility* of the affected eye in the direction of the action of the paralysed muscle, and the field of fixation, if tested by means of the perimeter, is found to present a definite limitation according to the muscle affected.

The fields of fixation may be considered as composed of nine divisions. A central division would represent the primary position of the eyes, or the eyes at rest; the remaining eight, secondary positions. One or more of these divisions would be lost according to the nature of the paralysis.

Left upper	Upper median	Right upper
Left lateral	Central	Right lateral
Left lower	Lower median	Right lower

3. *Diplopia* is generally present. As the eyes are turned in the direction of action of the affected muscle the distance between the images increases; whereas, if they are moved in the direction of action of the opponent of the affected muscle the images approach and may coalesce. The diplopia may give rise to *giddiness*, and uncertainty in walking.

4. *False projection.*—If the sound eye be covered, and the patient told to touch quickly with the finger an object placed in front of him, he thrusts his finger to one side of it (the side of the paralysed muscle). For instance, supposing the right external rectus be paralysed, the patient aims too far to the right, for, since his eye is turned inwards to the left, the object appears displaced to the right (see p. 477).

5. *Inclination of the head.*—The head is frequently turned in the direction of the action of the paralysed muscle.

The *cause* of ocular paralyses is usually some lesion of one of the third, fourth, or sixth nerves. It may be *central* or *peripheral*. A central lesion may be *nuclear*, involving the nucleus of origin of one or more of the nerves; *cortical*, implicating their psychomotor centre, which has not yet been localised; or it may destroy the path of connection between these two centres. Direct lesions above the nuclei of origin are so rarely attended with any definite ocular paralysis beyond conjugate deviations to the right or left that they may be practically excluded. A peripheral lesion is one that occurs beyond the nucleus of origin, and may be *intra-cranial* or *intra-orbital*.

Paralyses from intra-orbital lesions are rare; cellulitis, injury, syphilitic deposit in nerve-sheath, or new-growth may be mentioned among the most frequent causes, and are recognised by their associated local and general symptoms.

Peripheral intra-cranial lesions are common, and may occur in the substance of the brain between the superficial and deep origins of the nerves, or in its membranes. The intimate connection of the nerves with the meninges in the vicinity of the cavernous sinus and sphenoidal fissure, renders them peculiarly liable to be affected in meningitis, morbid growths, and syphilitic deposits in these regions. Aneurism of the internal carotid artery in the cavernous sinus, or thrombosis of that sinus, is usually attended with paralysis by direct pressure upon, or inflammation of, the nerves within its walls. Fracture of the base of the skull sometimes involves these nerves either by pressure from the bone, extravasated blood, or by inflammatory exudation. An interpeduncular growth may cause paralysis of both third nerves.

The fourth or sixth nerve is frequently paralysed by increased intra-cranial pressure caused by a distant lesion, as a new-growth in one or other hemisphere, which as localising symptoms would obviously be of no value.

Nuclear lesions are hæmorrhagic, neoplastic, inflammatory, or degenerative. Hæmorrhages are uncommon in this situation; but, if occurring, may be so extensive as to destroy all the ocular nuclei on either side of the raphé, producing bilateral and complete ophthalmoplegia. Tubercular and syphilitic neoplasms,

as well as myxoglioma, sarcoma, and other tumours, may, by invading the nuclear region, cause different ocular paralyses. Capillary thrombosis and softening from syphilis, or primary degeneration occurring in locomotor ataxy, do, by involving these centres, give rise to paralysis of the ocular muscles.

Amongst other causes may be mentioned diphtheria, rheumatism, cold, &c.

The muscles most frequently affected separately are the external rectus and the superior oblique. The other recti, and the inferior oblique, being supplied by the same nerve, are


FIG. 181.—Paralysis of Right External Rectus.

frequently paralysed together, although separate affections of these are not uncommon.

Paralysis of the sixth nerve.—The external rectus is the muscle affected. Here we find that the outward movement of the globe is limited. Both primary and secondary deviations are inwards. There is homonymous diplopia: the double images are on the same level in all positions of regard, and in the horizontal plane they are parallel to one another; but upon looking up and out, or down and out, there is an inclination of the false image, in the former movement *away from*, in the latter *towards* the true. The affected eye cannot look outwards, so in endeavouring to perform the above movements it turns directly upwards or downwards without any rotation, whereas

the sound eye, being able to perform these movements, undergoes the natural rotation ; the result is a loss of parallel correspondence of the retinal images, and an inclination of the false image in the visual field (see fig. 181).

The distance between the images increases when the patient looks towards the side of the eye affected.

The line of separation between the portion of the field of fixation in which there is single vision and that in which there is diplopia is situated obliquely, its lower end being inclined to the healthy side.

The patient's face is often turned towards the affected side.

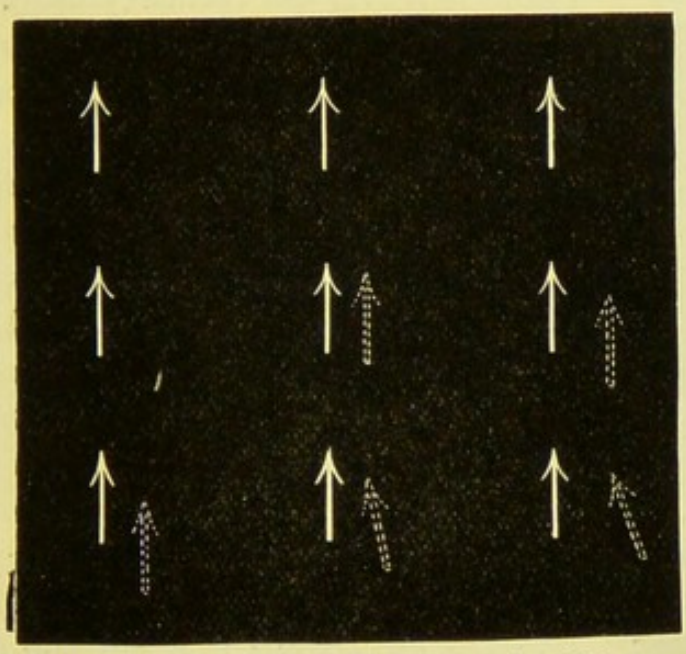


FIG. 182.—Paralysis of Right Superior Oblique.

Paralysis of the fourth nerve.—The superior oblique is the muscle affected. The movement of the eye is limited in the downward and outward direction, and in *complete* paralysis of this muscle the downward movement is limited also. The *primary* deviation is upwards and inwards, whilst the *secondary* deviation is downwards and inwards. There is homonymous diplopia in the lower part of the field of fixation, the images being superposed.

Owing to torsion of the globe outwards, the image of the affected eye is oblique, its upper extremity being inclined inwards ; it is also the lower of the two, and its obliquity is increased on looking towards the affected side (see fig. 182).

The vertical distance between the two images is increased in looking downwards and towards the healthy side. The false image generally appears nearer to the patient than the true image. The line of separation between single and double vision is horizontally oblique, its lower extremity being on the affected side. The patient's face is often inclined downwards and towards the affected side.

Paralysis of the third nerve.—The paralysis of this nerve may be *complete*, or only one or more of its branches may be involved.

Complete paralysis of the third nerve presents a very characteristic appearance. There is slight proptosis, and the upper eyelid falls over the cornea (ptosis). The pupil is moderately dilated, and does not respond to light. There is paralysis of the accommodation of the affected eye. The movements of the eye are limited in the inward, upward, downward, and intermediate directions. Both the primary and the secondary deviations are outwards. There is crossed diplopia. The false image is oblique, and is inclined towards the affected side; it also appears nearer to the patient and higher than the true image (see fig. 133, *paralysis of right third nerve*). The lateral distance between the images is increased in looking towards the healthy side; the vertical distance and the obliquity increase on looking upwards and diminish on looking downwards and towards the sound side. The patient often inclines his face towards the sound side and somewhat upwards.


FIG. 183.—R. 3rd N.

Partial paralysis of the third nerve may affect one or more of the muscles supplied by it.



FIG. 184.—R.I.R.

The internal rectus is the muscle most frequently involved. Its paralysis is accompanied by limited movement of the globe inwards. Both the primary and the secondary deviations are outwards. The diplopia is crossed, the double images being parallel and on the same level (fig. 184). The distance between the images is increased when the patient looks towards the

sound side, and when he looks upwards. The line of separation between the single and double images in the field of fixation is inclined obliquely, its higher extremity corresponding to the sound side. The patient turns his face in the direction of the affected muscle, *i.e.* towards the healthy side.

Paralysis of the superior rectus is characterised by limited movement of the globe in the direction upwards and slightly inwards. The primary deviation is downwards, and when the patient looks upwards the affected eye deviates downwards and outwards. The secondary deviation is upwards. The diplopia is most marked in looking upwards, the images are superposed, slightly crossed; the false image is the higher, and its upper end is inclined towards the healthy side (fig. 185). The patient turns his face upwards.



FIG. 185.—R.S.R.


FIG. 186.—R. Inf. R.


FIG. 187.—R.I.O.

The inferior rectus is but rarely paralysed alone. When such paralysis exists there is restricted movement of the globe in the downward direction. The primary deviation is upwards and outwards. The secondary deviation is downwards and outwards. The diplopia is most marked in looking downwards. The images are superposed, they are slightly crossed; the false image is the lower, and its apex is inclined towards the affected side (fig. 186). The vertical separation of the images is increased by looking downwards and to the affected side. The patient turns his face downwards and slightly towards the affected side.

The inferior oblique, when paralysed, is unable to turn the eye upwards and outwards. The primary deviation is therefore downwards and inwards; whilst the secondary deviation is upwards and inwards. The diplopia is most marked in looking

upwards when the images are superposed and slightly homonymous. The false image is the higher, and its upper end is inclined outwards (fig. 187); this obliquity increases on looking towards the affected side. The patient directs his face upwards and rather towards the side of the healthy eye.

Ophthalmoplegia, or multiple ocular paralyses, may be partial or complete, unilateral or symmetrical. The cause may be nuclear or peripheral. A progressive nuclear degeneration giving rise eventually to complete paralysis of all the extra-ocular muscles, is called by Hutchinson *ophthalmoplegia externa*, contradistinction to paralysis of all the intra-ocular muscles, in *ophthalmoplegia interna*. The latter may follow an attack of diphtheria, but it is more commonly dependent upon progressive central degeneration, and consequently is often associated with the former. Partial ophthalmoplegia may be the result of syphilitic disease of the nerve-centres or of a nuclear hæmorrhage. Again, thrombosis of the cavernous sinus or aneurism of the internal carotid artery while in that sinus, may cause multiple paralyses; the former is often bilateral and attended with symmetrical symptoms (p. 516).

Associated paralyses.—With the exception of *conjugate deviation of the eyes to the right or left*, associated paralyses are so rarely met with that this form only will be here described. It is dependent upon bilateral association of the third and sixth nerve nuclei. The internal rectus of one eye works in harmony with the external rectus of the other eye. The eyes may, from spasm or paralysis, be turned to the right or to the left. These deviations may depend upon an irritative or a destructive lesion which may be nuclear, capsular, or cortical. A *destructive nuclear lesion* causes deviation of the eyes *towards* the paralysed side or *away* from the lesion. Conversely, an *irritative nuclear lesion* would cause the eyes to deviate *away* from the convulsed side, but *towards* the lesion. A capsular or cortical lesion would produce exactly the opposite effect to that of a nuclear. The sixth nerve nucleus of one side being connected with that part of the third nerve nucleus of the opposite side which supplies the internal rectus, a destructive lesion involving the former would cause conjugate deviation of the eyes to the opposite side; and on account of a complete paralysis of the external rectus

the eye on the same side as the lesion will not be able to turn *out* as far as the middle line, whereas the opposite eye will be able to turn *in* as far as, but no farther than, the middle line, for the nucleus of the internal rectus muscle is interfered with only through association; it is not destroyed. Since the nuclei of the sixth nerve (abducens) and the seventh nerve (facial) are so closely situated that a lesion of one invariably involves the other, facial paralysis will be present on the same side as the lesion. The sixth nerve nucleus, however, is not the centre for this associated act; the centre is probably in the superior olivary body, destruction of which causes deviation of the eyes to the opposite side without facial paralysis and without complete paralysis of the sixth nerve, both eyes being able to turn as far as the middle line, but no farther. Hæmorrhage into the internal capsule, the common seat of cerebral apoplexy, is nearly always attended with conjugate deviation of the eyes to the same side as the lesion; the head is also turned in that direction. This symptom is not usually permanent; it disappears in a few days.

The diagnosis of ocular paralyses in some cases is very difficult owing to the implication of two or more muscles; on the other hand, a paresis may be so slight that it is hard to discover the eye at fault; secondary deviations may be mistaken for the primary squint in such cases. The difficulty of obtaining clear and decisive answers (for the diagnosis is chiefly made by subjective tests) is so frequent that several examinations are often necessary before one can arrive at a satisfactory conclusion. *The kind of diplopia* affords the best subjective test.

Figs.[1] 188 and 189 illustrate the relation the false image bears to the true in the visual field. They also demonstrate the fact that the false image is displaced in the direction of the action of the paralysed muscle; and in that position of regard it is well known that there is the greatest vertical separation and the greatest obliquity of the false image.

The true images are represented by thick lines, the false by thin; the dotted line indicates the central line of the figure. The four false images of the right and left superior and inferior recti muscles form, by meeting one another at four points, a

[1] Werner, *Ophth. Review*, vol. v. p. 65.

diamond-shaped space guarded on either side by a true image; the right true image being to the left, and the left to the right, of the diamond. The four false images of the four oblique muscles by meeting at a point form an X, the two true images being represented as a single central image, common to both. In fig. 188 it will be seen that the false images of the right recti muscles are to the left, and the left to the right, of the true, *i.e.* the diplopia is crossed. In fig. 189 the diplopia is seen to be homonymous. Again, the false images are seen to be either above or below the level of the true, and the vertical displacement is greatest in that position of regard indicated by the false image; for example: if, in paralysis of the left inferior oblique, the patient were to try and look upwards and to the left, the

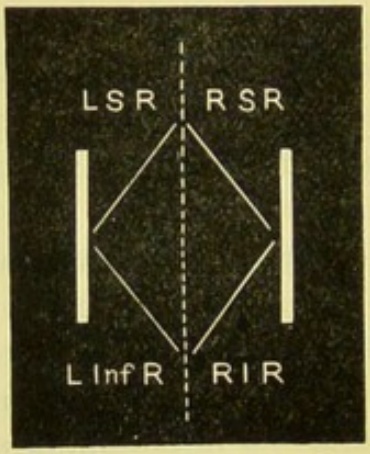


FIG. 188.—Paralysis of the Superior and Inferior Recti Muscles.


FIG. 189.—Paralysis of the Oblique Muscles.

false image would be displaced upwards and to the left—that is to say, in the direction of the action of the inferior oblique, the paralysed muscle. This point holds good with all the ocular muscles, viz. that *the false image is displaced in the direction of the action of the paralysed muscle.*

This statement will appear erroneous upon looking at fig. 188, but it must be remembered that in the paralyses of the recti muscles the diplopia is crossed, and so the upper false images incline away from the true; yet, in a paralysis of a right superior rectus, the false image is above and inclined towards the left—that is to say, directed upwards and inwards. Similarly, the false images of the inferior recti are directed downwards and inwards. The obliquity of the false images in paralysis of the

inferior oblique muscles is away from the central line of the figure and from the true image, *i.e. outwards*; in paralysis of the superior obliques, *inwards*. The same occurs in the rotatory action that those muscles possess upon the vertical meridian of the cornea. This relationship between the obliquity of the false image and the rotatory action of the oblique muscles is the same with regard to the recti muscles. The false images of the superior recti, though above the horizontal plane and inclined from the true images, are, however, inclined towards the middle line, whereas those of the inferior recti are inclined away. The superior recti rotate the globe inwards; the inferior recti, outwards. (Compare figs. 188 and 189 with fig. 178.)

Differential diagnosis.—Ascertain which eye is at fault; then test the diplopia.

A. If **homonymous**, the external rectus or one of the oblique muscles is at fault.

(1) If in all positions of regard the false and true images are *on the same level*, it is the **external rectus.**

(2) If there be a slight vertical displacement *upwards*, increasing in the upward and outward regard with inclination of the false *away* from the true image, it is the **inferior oblique.**

(3) If slight vertical displacement *downwards*, increasing in the downward and outward regard, with the false image inclined *towards* the true, it is the **superior oblique.**

B. If **crossed**, the internal, superior, or inferior rectus is at fault.

(1) If, in all positions of regard, the false and true images are *on the same level*, it is the **internal rectus.**

(2) If there be slight vertical displacement *upwards*, increasing in the upward and inward regard with inclination of the false image *away* from the true, it is the **superior rectus.**

(3) If there be slight vertical displacement *downwards*, increasing in the downward and inward regard with inclination of the false image *towards* the true, it is the **inferior rectus.**

After the discovery of the muscle paralysed, it is necessary to localise the seat of the lesion. If only one of the muscles supplied by the third nerve is paralysed, it is, in all probability, a peripheral lesion; it may be nuclear from progressive central degeneration. Nuclear destruction of the sixth is attended with conjugate deviation to the opposite side and facial paralysis of

the same side. Central can usually be distinguished from peripheral lesions by the presence of severe intra-cranial symptoms, as persistent headache, vomiting, vertigo, epileptiform seizures, loss of consciousness, the presence of optic neuritis; other paralyses, as facial, anæsthesia of face, hemiplegia, &c.

The majority of ocular paralyses are due to a gummatous infiltration of the nerve-sheaths.

The treatment of these paralyses must, as far as possible, be regulated by the cause of the affection. When central disease, of the brain or the medulla, can be traced as the cause of the local affection, the chief malady must be first dealt with. When syphilis is the probable cause, we must have recourse to the iodide of potassium in large doses, with or without the use of mercury. Where the local failure is associated with a rheumatic diathesis, the use of alkalies combined with colchicum, vapour-baths, warm clothing, &c., is advisable. In cases of great debility after acute illness, as diphtheria, typhoid, or other causes, the general health must be improved by the administration of good food, tonics, as ammonia and bark, quinine, iron, and cod-liver oil.

In the use of these therapeutic agents it should be borne in mind that spontaneous recovery from defective muscular action, and even from paralysis, is not unfrequent, also that these cases sometimes fluctuate in their severity from day to day.

Electro-therapeutics are sometimes beneficial here, as in other nerve-lesions. Both the *primary* (galvanic, continuous) and the *secondary* (induced, faradic) currents are employed. The plan I usually adopt is to use both these currents alternately. The application should be made daily for a period not exceeding ten minutes. One pole of the battery, the cathode, is placed behind or in front of the mastoid process, and the other is placed over the closed eyelids of the affected eye, by means of moist small sponges. The strength of the current should be as great as the patient can tolerate without actual pain. Usually about 3 milliampères is as much as the patient can tolerate. If the conjunctiva be cocainised and a metallic conductor used instead of the sponge, the current can be better localised to the affected muscle by applying it within the palpebral sac near the insertion of the muscle: in this case the current must be weaker, about 1 or 1·5 milliampères.

In addition to these medical and electrical remedies, some precautions may at the same time be taken to prevent, or to alleviate, the discomfort produced by the diplopia. Closure of the affected eye by means of a shade or a disc of ground glass mounted in a spectacle-frame is of the greatest service; it of course prevents the double vision—in fact, the patient generally closes the affected eye of his own accord.

If the good eye be closed, the diplopia certainly disappears, but there is always the false projection of the image in the direction of the action of the paralysed muscle, which produces vertigo, difficulty in judging of the position of surrounding objects, and other disagreeable sensations.

Prisms.—In certain cases which have become stationary, and in which the images are not too widely separated, the employment of prisms proves beneficial in reducing the diplopia, and in stimulating the muscle to renewed action. If we look through a prism we find that it produces an effect similar to that of a pathological deviation; it causes diplopia. It follows, therefore, that by the proper employment of a prism we are often able to neutralise the diplopia. In the use of a prism, the rule is to place its apex in the same direction as that in which the eye deviates: thus, if the eye turns outwards, the apex of the prism must be turned outwards; if the eye turns in, the apex must be inwards also (see p. 412). In practice it is well to use a prism slightly below the full correction, so as to give the affected muscle an opportunity of exerting itself; thus, supposing the diplopia to be corrected by a prism of 4°, we should prescribe one of 3° in preference to the former. Another practical point is to divide the prism between the two eyes; thus, supposing No. 6 is found to reduce the diplopia when placed before the affected eye with its apex outwards, we prescribe two No. 3 prisms, one for each eye, and each with its apex outwards. As the impaired muscle regains its strength, the strength of the prism must be diminished.

Operative treatment is never justifiable unless there is evidence of some recuperative power in the paralysed muscle, and all the remedies above mentioned have been duly tried without success. Even after the deviation has become stationary, it is well to wait a few months before resorting to operative measures,

inasmuch as spontaneous recoveries sometimes take place in the most unexpected manner. When, however, a muscle has been partly paralysed for upwards of six months, and has resisted all other treatment, an operation may be of service. This may consist of simple tenotomy of the antagonistic muscle so as to weaken its action, or it may require advancement of the affected muscle. The mode of procedure in these operations is exactly similar to that for concomitant strabismus.

Spastic strabismus.—In paralytic strabismus it was seen that the deviation of the visual axis was due to a defective action of one or more of the ocular muscles; in spasmodic or spastic strabismus excessive action is the cause of the squint. These spasmodic affections are extremely rare, but occur sufficiently often to require mention. They may be clonic or tonic, and are usually the result of an irritative lesion which may be direct or reflex. Clonic spasms are not unfrequently seen in the first or irritative stage of tubercular meningitis; rarely, if ever, seen in basic pachymeningitis. Reflex clonic spasms have been described as occurring in children suffering from worms, teething, &c.; they undoubtedly occur, however, in the epileptiform convulsions which result from digestive derangements. Tonic spasmodic action has been observed in epilepsy.

Hysterical strabismus is by no means unknown, and is probably due to excessive rather than deficient action of an ocular muscle; it is usually convergent.

The treatment consists in removing all possible causes of reflex irritation; and examining the refraction to avoid mistaking a concomitant strabismus for this affection. Moral treatment in hysterical subjects is most essential.

Concomitant strabismus is the name given to a form of squint which is caused by *excessive or defective convergence of the visual axes without any impairment of the conjugate movements of the eyes.*

It differs from paralytic squint in several ways (see p. 482).

1. The mobility of the affected eye is not diminished in any particular direction, but possesses a normal field of fixation.

2. The primary deviation is equal to the secondary.

3. Diplopia is generally absent, but, when present, does not disappear in any particular part of the field of fixation, but the

two images preserve a constant relation to one another in all positions of the eyes.

4. There is no particular inclination of the patient's head.

Concomitant squint may be convergent or divergent.

Convergent strabismus (internal strabismus) is generally associated with *hypermetropia*, although it occasionally occurs in emmetropic and myopic eyes. It generally commences in early life. A patient who is hypermetropic has always to use an excessive amount of accommodation in order to see objects clearly (see Refraction), and we have seen on p. 411 that the act of accommodation is naturally associated with that of *convergence*; hence the hypermetrope finds it easier to use the requisite amount of accommodation if he uses his convergence at the same time. The consequence of this is that the visual lines cross between the patient and the object looked at. If each eye deviated inwards to the same extent, it is evident that the image of an object placed in the middle line would fall in each eye to the inner side of the yellow spot, homonymous diplopia would be the result, and neither eye would see the object in its true position. We have seen, however, that the act of convergence is independent of the other conjugate movements. So that all the patient has to do, in order to see the object clearly, is to move *both* eyes to the right or to the left, so that (the same amount of convergence being maintained) the visual axis of one eye is directed to the object, while the other deviates inwards. Thus, supposing that the strabismus was such that, if it affected the two eyes equally, each eye would deviate inwards five degrees from its normal position, then, the one eye being directed to the object looked at, the visual axis of the other would deviate ten degrees from its normal position. The squinting eye in this case receives the image to the inner side of the yellow spot, and therefore projects it outwards; but as it is formed on a peripheral part of the retina, it produces a less intense visual impression than the image on the yellow spot of the other eye; hence the patient easily learns to disregard it, or, as it is termed, to 'suppress' it.

In the early stages the patient will often fix with either eye indifferently, and the squint is then said to be *alternating*. After a time, however, he acquires the habit of always fixing

with the same eye, and the squint becomes *fixed* in the other. Even when the squint, however, has been fixed for many years, if the fixing eye be covered, the other can be made to fix the object, and the eye which is usually the fixing eye will squint; but, directly the eye is uncovered, it returns to its former position.

As long as the squint is alternating, each eye is used to the

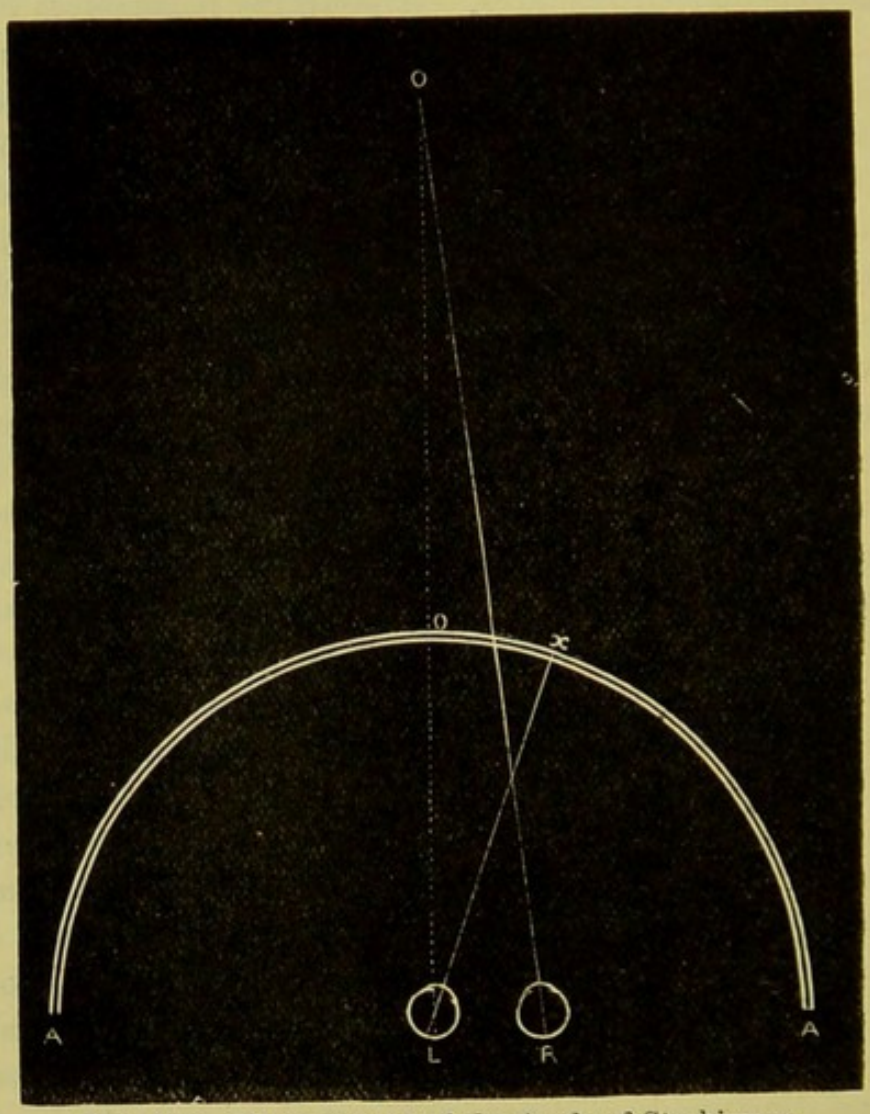


FIG. 190.—Measurement of the Angle of Strabismus.

same extent, but directly it has become fixed, the squinting eye ceases to be used, and its acuity of vision rapidly declines; this is unaccompanied by any ophthalmoscopic change, but when it has existed for any length of time it can only be improved by constant use of the eye, and even with this the visual acuteness can seldom be entirely restored; hence the importance of treating a squint directly it becomes fixed.

To detect which is the squinting eye is usually quite easy. We direct the patient to fix a small object, such as the tip of the index finger, held about half a metre in front of the eyes. One eye is then observed to be directed towards the object, and the other to be more or less deviating: this is called primary deviation. If the eye which the patient thus prefers to use be then covered by a disc of ground glass, the deviating eye will be observed to move before it can fix the object, and the covered eye will now be seen, through the ground glass, to have deviated in a similar way to the first eye: this is called secondary deviation.

To find the amount of deviation.—1. This may be approximately effected by measuring the distance between two vertical lines, one passing through the middle line of the palpebral aperture, and the other through the centre of the pupil. Various instruments are made by which the distance between these two vertical lines can be measured in lines or millimetres.

2. *The angular measurement of strabismus* is more accurate than the above.

The angle of the strabismus is the angle which the visual axis of the deviating eye makes with the direction which it should have in a normal condition (Landolt). The measurement of this may be effected by using the arc of the perimeter. The graduated arc A O A (fig. 190) is placed horizontally. The deviating eye L is placed at the centre of the arc, and the patient is told to fix a distant object situated at O on the central radius. This he does with the normal eye R. Now the point O is that to which the deviating eye L would be directed in a normal condition. For all practical purposes it is sufficient to find the point x, on the *optic axis*, and to consider the angle O L x as the angle of the strabismus.

To find this we pass the flame of a candle along the arc of the perimeter, keeping our own eye close to the candle, until the image of the latter is seen reflected from the centre of the cornea. The point x on the arc, at which this image is seen, is then read off, and we know the angle O L x.

Divergent Strabismus (external strabismus) usually occurs in association with *myopia*, although it is found in emmetropic and occasionally in hypermetropic eyes.

The connection between myopia and divergence is analogous to that between hypermetropia and convergence; in myopia the accommodation is used little, and in high degrees not at all; hence the patient finds it very difficult to use the great amount of convergence which would be required to obtain binocular vision at the close range at which he has to hold all objects. The difficulty of convergence is also increased by the elongated form of the globe, by which it is much less adapted than the more globular emmetropic eye for rotating in Tenon's capsule.

At first the divergence is only *relative*—that is to say, there is no actual divergence of the visual axes, but they are divergent *relative* to the point looked at; in other words, there is inability to converge. Later on the divergence becomes *actual*.

When an eye has ceased to be of use for visual purposes, whether from amblyopia, opacity of the cornea, or other causes, it frequently undergoes deviation, which as a rule takes place outwards.

The treatment of concomitant squint.—1. *By the use of glasses.*—In all cases, whether convergent or divergent, the refraction of each eye should be carefully examined, and correcting glasses prescribed. See Refraction.

Children under five years of age are usually too young to wear glasses. In such cases all exercises requiring accommodation in the use of the eyes, such as reading fine print, should be discouraged. The child can be taught by means of large types, block letters, &c., until it is of sufficient age to wear spectacles.

It is necessary that the patient should, in many cases, be thoroughly atropised, and the total refraction estimated. If the atropine does away with the squint, which sometimes happens, the proper correction with glasses will probably have the same effect. In such cases, the full correction should be ordered for constant use. If, however, the mydriatic does not cure the squint, it is doubtful if glasses will do so, though a few months' trial with a full correction is always advisable.

Intermittent and alternating squints are the kinds usually relieved by these means. Cases of strabismus, in which one eye is amblyopic, are not likely to be cured by the use of glasses.

2. *By operation.*—There are two principal methods in opera-

ting for the cure of a concomitant strabismus. (*a*) By weakening the action of a muscle, or (*b*) by increasing its power. The former is done by simply dividing its tendon—*tenotomy*; the latter, by advancing its tendon—*muscular advancement*.

(*a*) *Tenotomy.*—If the case is one of convergent or internal squint, tenotomy of the *internal* rectus muscle is necessary; if, on the other hand, it is a divergent or external squint, the *external* rectus should be divided.

The operation may be performed in one of two ways—either by exposing the tendon and then dividing it, or by the subconjunctival method of the late G. Critchett. In either case the tendon should be divided close to its attachment to the sclera.

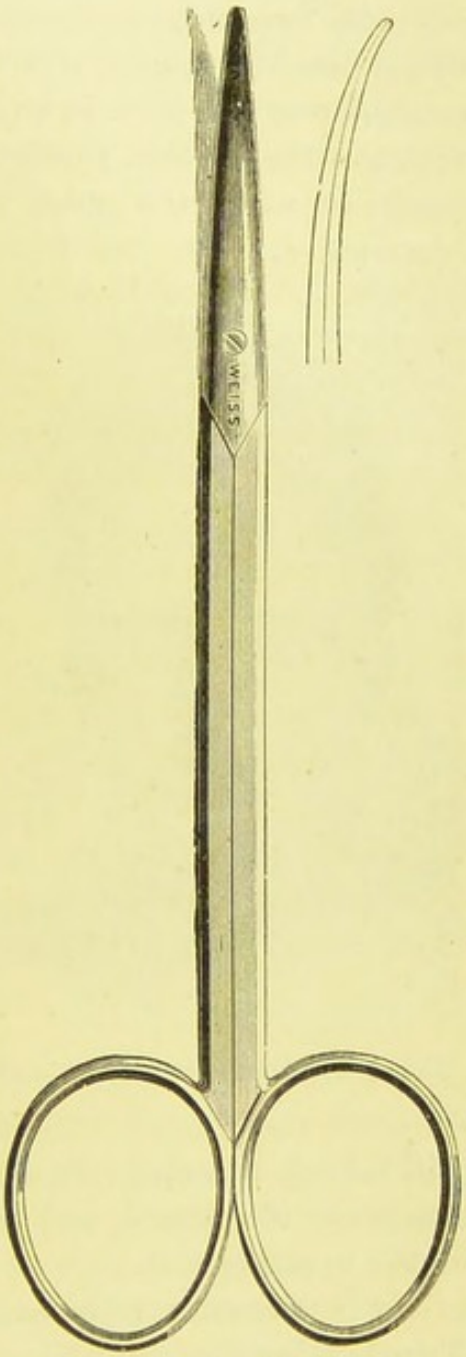


FIG. 191.—Squint Scissors.

Operation.—G. Critchett's method.—The instruments required are: (1) Speculum (fig. 44); (2) Fixation forceps (fig. 45); (3) Squint hook (fig. 46); (4) Blunt-pointed scissors (fig. 191).

The patient lies supine; the surgeon stands on the patient's right, and his assistant opposite him. The speculum is introduced, and the lids widely separated; the surgeon pinches up a fold of conjunctiva and subconjunctival tissue with the fixation forceps on the same side as the muscle he is about to divide: if on the inner side, midway between the cornea and caruncle; if on the outer, between the cornea and outer canthus; always, however, on the level with the lower margin of the cornea. With the scissors in the right

hand held almost perpendicularly, he divides these structures, and the capsule of Tenon. The latter is known to be opened when the point of the scissors suddenly sinks deeper into the wound; if there is any resistance offered, the capsule is probably intact. That membrane being opened, and the white shiny sclerotic exposed, the hook, with its point downwards, is introduced into the wound, and, being turned towards the globe, the concavity of the hook is made to sweep upwards over the convexity of the eyeball, and beneath the rectus tendon, at the upper border of which the point will be seen projecting beneath the conjunctiva. On now drawing the hook forwards, the tendon



FIG. 192.—Convergent Strabismus.



FIG. 193.—After Operation.

will occupy its concavity about 5, 6, or 7 mm. from the lateral margin of the cornea, and the pull upon it will rotate the globe to the opposite side.

It is necessary to be careful to open the fibrous capsule of Tenon, otherwise the hook will not pass beneath the tendon, but between it and the conjunctiva; if this has occurred it will pass right up to the corneal margin instead of being arrested by the muscle. The forceps are now relinquished, and the hook passed to the left hand, by which it is held parallel to the nose, while

some traction is made in a forward direction so as to tighten the tendon and render it accessible to the scissors. The latter are now to be passed into the wound *between the hook and the eye*; in doing this the blades should be slightly open, so that one passes in front and the other behind the tendon, which must be divided *close to the sclerotic* by two or three snips. When this has occurred, the hook can be drawn forwards right up to the margin of the cornea. It should, however, be introduced a second time, to ascertain if any strands of tendon have escaped division.



FIG. 194.—Divergent Strabismus.



FIG. 195.—After Operation.

Where a considerable effect is desired, the scissors should be passed between the conjunctiva and the globe in front of the rectus before the tendon is divided, and during the division of the latter the incision of the surrounding capsule of Tenon should be more extensive than in a simple tenotomy. It must be remembered that the insertion of the external rectus is farther back on the globe (7 mm.), that it is in closer apposition to the latter, and consequently more difficult to hook than the internal rectus.

The main difficulties in the division of either of these tendons

are in opening and introducing the hook into Tenon's capsule, and in cutting through the tendon without pushing it off the end of the hook with the scissors.

(*b*) *Muscular advancement or adjustment* signifies the detachment of a tendon from its insertion in the sclerotic, and bringing it forward in such a manner that it may become adherent at a point in front of its original position. By this means its power in the rotation of the globe is increased. This operation is usually performed in conjunction with tenotomy of its antagonist.

The operation which I have found most successful is a modification of Prince's; it requires—besides the instruments used for tenotomy—Prince's catch-forceps (fig. 196), and three sutures of black silk armed at each end with a curved needle. The relative positions of the surgeon, his patient, and assistant are the same as in the former operation. A vertical incision is



FIG. 196.—Prince's Catch-Forceps.

made in the ocular conjunctiva by means of the scissors; the middle of the incision should be opposite the centre of the cornea and about 2 mm. from its lateral margin. The outer part of the divided membrane is dissected from the underlying structures, and a strip of it, if necessary, is removed. The capsule of Tenon is now seized and opened opposite the lower border of the tendon to be advanced, and the hook introduced, the point of which projects above the tendon under cover of the capsule of Tenon: this must be freed by a snip of the scissors. The female blade of Prince's forceps is now passed under the tendon and the hook removed, the conjunctiva is drawn forward between the two blades of the forceps, which are now closed, including between its blades the tendon, capsule, and conjunctiva. The tendon must be divided close to the sclera if only a slight advancement is required, or 1 or 2 mm. from its insertion if considerable effect is needed. Three sutures are

now passed through the tendon and other structures entrapped in the forceps, one through the centre, one just above, and another below it (see fig. 197).

The tendon being well secured by the sutures, the forceps are removed. The upper suture is passed upwards and inwards

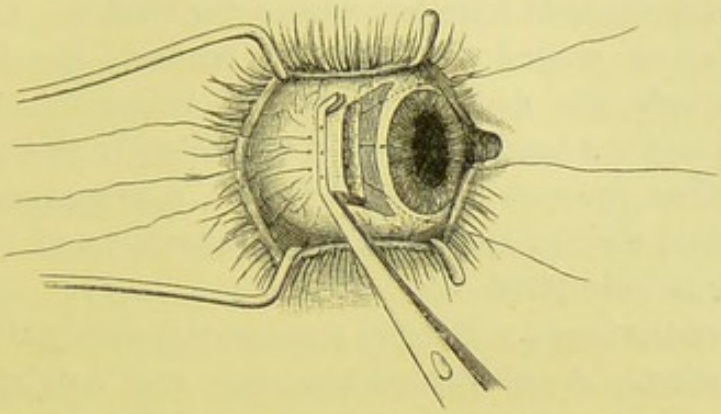


FIG. 197.—Operation for Advancement of the External Rectus Muscle.

beneath the conjunctiva and *through the episcleral tissue* as far as the highest point of the cornea; the lower suture is threaded in a similar way and brought out opposite the lowest point of the cornea; the middle suture is passed through the narrow strip of conjunctiva left opposite the centre of the lateral margin of the cornea; the centre is recognised by finding its relation to the centre of the attached portion of the divided tendon. The lateral sutures I generally tie off first and the middle last. When tied, the sutures are cut short and allowed to remain in till the fourth day (fig. 198).

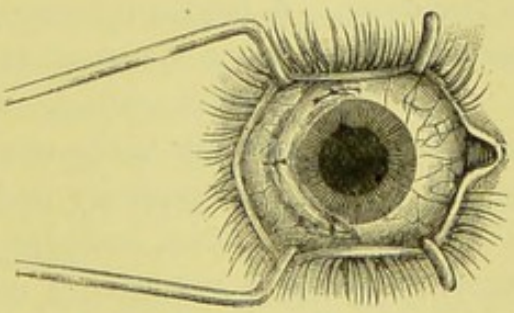


FIG. 198.—After Operation.

The effect of the operation depends, to a great extent, upon whether sufficient episcleral tissue is taken up or not. It is by including this tissue that the purchase is obtained on the globe; the conjunctiva alone is too lax and an insufficient support.

(*c*) *Capsular advancement.*—This is a modified form of the last operation performed by some surgeons, and which I find useful in cases where but little is required to correct an

external deviation or a slight convergence still existing after previous tenotomy of the rectus internus.

The operation is conducted in a similar manner and with the same instruments as in muscular advancement; the chief difference lies in *not dividing the tendon.* It is not necessary to use Prince's forceps, though the sutures are more easily passed when the structures are held together within its blades. The central suture is alone passed through the tendon; the lateral are passed through the capsule above and below it. When the sutures are tied the tendon is folded upon itself; this constitutes the shortening process, and is, therefore, a muscular advancement, and not, strictly speaking, an advancement of the capsule only, as the title implies.

The after-treatment.—Simple tenotomy is rarely attended by serious reaction. A cold-water compress and bandage can be worn for twelve hours and then discarded. The subconjunctival extravasation of blood usually disappears in the course of two weeks; but if severe, as sometimes happens when vomiting takes place immediately after the operation, its absorption may require a longer period than this.

Where ametropia exists, the correcting glasses should in all cases be worn from the time of the operation.

Muscular or capsular advancement is followed by pain and swelling, which may be considerable, and usually extends over a few days. A cold compress should be worn, and the patient kept in bed during the reaction.

The choice of operation.—Of the three operations above mentioned, tenotomy is the one most frequently adopted, chiefly on account of its simplicity and the excellent results obtained. There are many cases, however, which demand further attention, simple tenotomy not giving complete satisfaction. Tenotomy may be performed on one eye only—*single tenotomy*—or on both —*double tenotomy.* The former is sufficient if the deviation does not exceed 25°. If the angle of deviation should be greater, the choice lies in performing double tenotomy or tenotomy with advancement, whether it be capsular or muscular. If the squint does not exceed 45°, one or other of these operations will suffice; if, however, the deviation is greater than that, double tenotomy with advancement of one of the antagonists is required.

If the vision is good in both eyes, double tenotomy is preferable to tenotomy and advancement; the latter is advisable if one eye be amblyopic. Double advancement without tenotomising the antagonists may be performed with success.

Capsular advancement of the rectus internus is very useful in those cases where a blind eye deviates slightly outwards from disease, or where slight divergence follows an operation for a convergent squint.

The choice of an anæsthetic.—The value of the local anæsthetic *cocaine* cannot in my mind be over-estimated in the performance of these operations. Its superiority over a general anæsthetic lies in the fact that the squint can be corrected at one operation; for the patient, being conscious, can sit up immediately after it —for example, a single tenotomy; and if any deviation still exists it is recognised and can be corrected by a further operation, either by a tenotomy in the other eye or advancement of the antagonist on the same eye. Under a general anæsthetic the eyes usually diverge, and a very marked convergent squint will often appear divergent under chloroform. Again, cocaine produces complete local anæsthesia: no pain is, as a rule, felt beyond a slight unpleasant pull on the tendon when the hook is introduced. In children under twelve, or in highly nervous individuals, a general anæsthetic is usually required.

The use of prisms is recommended by some surgeons (Du Bois Reymond, Javal) as a means of cure for concomitant squint. The strength of the prism should be one or two degrees less than the angle of the strabismus, so that the patient can practise fusion of the double image by the use of the two eyes together. This method can only be of service in those very rare cases in which there is still binocular vision.

Nystagmus is an oscillating movement of the globes, produced by the involuntary and jerky contractions of the ocular muscles. It is commonly associated with some serious defect of vision which has existed from very early life, without absolute loss of sight, such as opacities of the cornea after purulent ophthalmia, pyramidal cataract, albinism, choroido-retinitis, and other affections. The cause of nystagmus developed in infancy probably depends upon an imperfect development of the coördinating centres governing the conjugate movements of the eyeball.

The natural power of fixation is an acquired one, and results from the perception of perfect retinal impressions. Defective sight from early childhood is an impediment to this physiological acquirement. The little light that is perceived causes an imperfect attempt to be made to use the eyes; an irregular action of the coördinating centre is the result. Absolute blindness from birth is rarely, if ever, attended with nystagmus.

Nystagmus is often developed in adult life amongst persons who work in coal-pits (*miner's nystagmus*). That this variety is due to a faulty position of the body, head, and eyes is strongly advocated by Snell.[1] Other observers attribute the disease to paucity of light. I am inclined to look upon the former as the exciting and the latter as the predisposing cause of this affection. The eyes turned obliquely upwards soon tire from the insufficient controlling action of the coördinating centre, weakened from want of external stimuli; for the functional activity of that centre is to a great extent maintained by external influences.

In certain diseases of the central nervous system nystagmus is a frequent symptom; as in insular sclerosis, hereditary ataxia, meningitis, intracranial new-growths, especially cerebellar tumours (Gowers). It is a curious fact that it is never seen in paralysis agitans.

The oscillatory movement is almost invariably bilateral, and may take place in any direction; it may be horizontal, vertical, oblique, or rotatory. The horizontal movement is that most frequently met with. The movements vary greatly in rapidity and extent in different cases, and even in the same case. In the miner, for instance, it often only takes place when he is in the stooping posture.

Treatment fails to cure the affection. The vision should when possible be improved by glasses.

Muscular insufficiency consists in the inability to maintain binocular vision beyond a short period of time. With a squint, the patient cannot command binocular vision at all; with insufficiency, he can do so for a short while. The causes are most frequently errors of refraction, though general weakness, brought about by anæmia, nervous exhaustion, and the like, is often attended with this condition along with symptoms allied

[1] *Trans. Ophth. Soc.* iv. 315.

to asthenopia, in which no error is to be found in the patient's refraction, the only possible cause being a muscular weakness.

The muscles usually at fault are those subserving the act of convergence, *i.e.* the internal and external recti; for though the interni govern the immediate act, their action is regulated by the relaxation of their antagonists, the externi; also the return to parallelism is brought about by the contraction of the latter similarly modified by the relaxation of the interni.

A weakness of the externi will allow a deviation inwards of one eye when parallelism can no longer be excited by binocular vision—*insufficiency of the externi.*

Similarly, a weakness of the interni will, after the eyes have been fixing a near object for a short while, be attended with deviation of one eye outwards away from the point of fixation—*insufficiency of the interni.*

The insufficiency attending refractive errors is in many instances due to a disturbance in the balance between accommodation and convergence (see p. 411), but in others there can be no doubt that a muscular weakness, whether congenital or acquired, exists, which gives rise to symptoms allied to asthenopia, and they are expressed by many as 'muscular asthenopia.' Myopia is usually attended with insufficiency of the interni; hypermetropia, on the other hand, with insufficiency of the externi.

In muscular insufficiency due to other causes, weakness of the interni is more often witnessed, the eyes tending to turn outwards into the position of natural rest.

The examination of muscular insufficiency.—(*a*) *Maddox's rod test.*—This is only a qualitative test, though, at the same time, a very delicate one. The patient is seated at a distance of six metres from a candle-flame; in front of one eye is placed a red glass, and in front of the other a stenopaïc slit, the slit being occupied by a cylindrical glass rod. The glass rod acts as a powerful cylindrical lens, converting the flame into a narrow line of light. If the rod is placed horizontally, this linear image is vertical, and *vice versâ*; that is to say, the linear image is at right angles to the axis of the cylinder.

In testing insufficiency, the rod is placed horizontally, and if no muscular weakness exists, the vertical white line will pass

through the centre of the red flame (*orthophoria*).[1] If, however, the line lies to one side of the flame there will be a latent deviation (*heterophoria*), either latent divergence (insufficiency of the internal recti, *exophoria*) or latent convergence (insufficiency of the external recti, *esophoria*); in the former the diplopia will be crossed; in the latter, homonymous.

This test is also of value in discovering the kind of diplopia in cases of strabismus.

(*b*) *Maddox's prism test.*—This is both a qualitative and a quantitative test for estimating muscular insufficiency. There are two ways of measuring it—a distant and a near method. The principle of the test is as follows: vertical diplopia is produced by placing a prism of 12° with its base upwards before one eye, and the person under examination is made to look at a row of figures ranging from a central unit to ten or more on either side; the figures to the left are printed red, those to the right black; a central × or arrow indicates zero. The patient sees two rows of figures, one above the other, the lower being the false or virtual image caused by the prism.

In the *distant test* the patient must be seated at a distance of 5 metres. If the × in the lower row, or false image, falls opposite the × in the row above, after looking at it for five minutes, no insufficiency or latent deviation exists—there is orthophoria. If, however, the lower row is displaced laterally, the × in the lower row will point to the red or black type in the row above according to whether it is displaced to the left or right. The number opposite to which the displaced cross makes a stand is the amount of deviation in degrees. If the prism is in front of the right eye, and the × moves in the direction of the red figures, there is exophoria; if in the direction of the black figures, there is esophoria.

In the *near test*, the card should be held at a distance of 25 cm. The numbers indicate *degrees*, and the letters A B C D

[1] Dr. George Stevens of New York has introduced certain generic terms to explain this defective equilibrium in the ocular muscles. If the muscles maintain the visual axes in a state of parallelism when the eyes are at rest, the condition, which is the normal one, is called *orthophoria*. If there is a tendency of the visual axes to depart from this natural position it is called *heterophoria*. If they tend to deviate inwards, *esophoria*; if outwards, *exophoria*.

metre angles of deviation for an inter-ocular distance of 64 mm. It is required of the patient to accommodate so as to be able to read the small print beneath the line (see fig. 199). An arrow points to the number or letter of deviation. Exact adjustment of the prism is necessary in each test, and so it is very convenient to have it permanently fixed in a spectacle-frame. The distant


FIG. 199.—Maddox Test (reduced).

test necessitates a board nearly seven feet long and six inches wide; consequently the near test, being equally accurate, is more convenient.

(*c*) Another prism test by the same author is in use, and consists of two prisms attached base to base. This, properly adjusted in front of one eye, will produce monocular vertical diplopia. A point of light looked at through this double prism is seen as two, and if the other eye is in use it will see the true light midway between these false images. If the true image appears to be upon an imaginary line drawn between the two false ones, there is orthophoria; if it does not, there is heterophoria or latent deviation.

Treatment.—The first step to be taken in the treatment of muscular insufficiency is the removal of the cause; this in most instances is all that is required. Correct any existing ametropia, and support the general health, by which means the general muscular system is improved. Should it happen that no refractive error is present, and that there is no constitutional depression, the conclusion arrived at is that there exists an inherent weakness of the abducting or adducting muscles of the eyes. In such cases prisms (p. 412) may relieve the symptoms: if there is esophoria, prisms with their bases outwards, if exophoria prisms with their bases inwards, will allay discomfort. If there should be present any insufficiency after the proper correction with accurately centred lenses and after improving the general muscular tone, the correcting prism should be constantly worn—alone if no error of refraction is present; or, if there is an error, in

combination with the proper sphere by the decentration of the latter. In muscular insufficiency due to general muscular weakness, besides constitutional treatment local help may be afforded by the daily use of prisms so as to practise abduction and adduction. Some object is fixed (6 metres distant) and prisms of increasing strengths are used, an endeavour being made to prevent diplopia by maintaining binocular vision (Dyer's treatment); to prescribe prisms for the mere relief of distress in such cases is not justifiable. In the worst cases of insufficiency, in which binocular vision cannot be maintained for a longer period than two or three minutes, it may be necessary to weaken the opposing muscle by tenotomy or to strengthen the defective muscle by the advancement of the capsule near its insertion, or even by advancement of the muscle itself.

The intra-ocular muscles.—The internal muscles of the eye are the *ciliary muscle* and the *sphincter pupillæ*. A *dilatator pupillæ* is sometimes described, but its existence is hypothetical; its presence as an anatomical structure cannot be demonstrated.

The sphincter pupillæ and ciliary muscle are supplied by the third nerve, which has its nucleus of origin in the fore part of the floor of the aqueduct of Sylvius. The anterior part of this nucleus is the centre for accommodation, the middle portion for the contraction of the pupil, the posterior and greater portion for the action of the extra-ocular muscles. The fibres for the intra-ocular muscles leave the lower division of the main trunk by the short root to the lenticular (ophthalmic) ganglion, and enter the globe by means of the short ciliary nerves.

Irritation of the anterior half of the third nerve nucleus or the nerve-trunk prior to the exit of the short root to the lenticular ganglion will cause contraction of the sphincter pupillæ and ciliary muscle. A destructive lesion would produce an opposite effect, viz. iridoplegia and cycloplegia.

The hypothetical dilatator pupillæ muscle is supplied by fibres of the sympathetic nerve, which have a nucleus in the spinal cord about the region of origin of the first and second dorsal nerves, the cilio-spinal centre of Budge and Waller, subordinate to a higher nerve-centre in the medulla. The fibres leave the cord by the lower cervical and upper dorsal anterior nerve-roots, and, passing into the last cervical and first thoracic

ganglia, enter the sympathetic cord and are conducted upwards to the Gasserian ganglion, and through the nasal nerve enter by the long root the lenticular ganglion, from which they proceed to the eyeball.

Irritation of the cervical sympathetic or the lower cervical part of the spinal cord will cause dilatation of the pupil; a destructive lesion, contraction of the pupil.

The pupils are usually circular, central, and equal in size (p. 153). Their size varies considerably under perfectly healthy conditions—(*a*) *according to the intensity of light*, contracting in bright light, dilating in the dark. The method for examining the pupillary light reflexes is as follows: Cover both eyes with the palms of the hands; upon exposing one eye—for example, the right—to the light, its pupil contracts (*direct light reflex*), and the left pupil also contracts, though to a less extent (*indirect* or *consensual light reflex*), being indirectly stimulated through the light entering the right eye; upon exposing the left eye a further slight contraction occurs in the right eye (consensual reflex) in conjunction with the direct reflex in the left. If, after shading the eyes for a few minutes, they are suddenly exposed to a bright light, a slight and temporary rhythmical contraction and dilatation of the pupils will ensue—*hippus*; this is very evident in neurotic individuals. The path taken by the reflex act is the following: The light excites the retina, and the stimulus is conducted by the optic nerve and tracts to the corpora quadrigemina, whence it passes to the nucleus of the third nerve (middle portion) and is conveyed back as a motor impulse through the third nerve, lenticular ganglion, and short ciliary nerves to the eyeball and sphincter pupillæ. (*b*) The pupils *contract to accommodation.* Accommodation, convergence, and contraction of the pupil are associated acts; so this pupillary reaction is dependent upon a spontaneous impulse. (*c*) *Reflex dilatation* of the pupil may be produced by cutaneous irritation such as an electrical stimulus, or a pinch or prick of the skin; this is particularly evident when a patient is under complete anæsthesia from chloroform. The dilatation caused by mental emotion, as fear, anxiety, and the like, comes in this category, the sentient surface being, in these instances, the cerebral cortex. (*d*) Children, dark people, and myopes have usually larger pupils; elderly

people, fair subjects, and hypermetropes smaller than normal. A pupil of average size is one between 3 and 4 mm. in diameter.

Pathological variations in the size of the pupil fall under two chief headings—(i.) *Vascular changes*; and (ii.) *Disturbed innervation.*

(i.) If the iritic vessels are distended with blood, the pupil will be contracted, as in congestion and inflammation of the iris; also in plethoric individuals from general vascular engorgement. If the iritic vessels are contracted and the iris anæmic, the pupil will be dilated, as in chlorotic and anæmic subjects. Mydriatic drugs act partly by constricting the vessels. The pupillary dilatation in diseases attended with increased intra-ocular tension may also in part be due to this vascular change.

(ii.) Mydriasis from disturbance in the nervous mechanism may be caused by an irritative lesion in the cervical sympathetic cord or in the spinal cord involving the cilio-spinal centre. A destructive lesion of the third nerve nucleus, the third nerve trunk, or the lenticular ganglion, will cause dilatation of the pupil on the same side as the lesion. Any loss of continuity or conductivity in the afferent portion of the reflex arc will be attended with pupillary dilatation; a destructive lesion involving both nates will produce bilateral mydriasis; a lesion of one optic tract will be attended with the *hemiopic pupil* (p. 513); destruction of one optic nerve or any marked impairment of retinal activity, as optic atrophy, tumour of optic nerve, retinal atrophy, retinal detachment, and the like, will give rise to loss of direct light-reflex, without interfering with the consensual light-reflex.

Mydriatic drugs (p. 153) act chiefly by paralysing the terminal ends of the third nerve, also, in part, by their direct action on the walls of blood-vessels, and, according to those who uphold the existence of a dilatator pupillæ muscle, by direct stimulus to the 'radiating muscle fibres.' Cocaine acts mainly by stimulating the sympathetic.

Direct paralysis of the sphincter pupillæ may be caused by a blow upon the eyeball.

Myosis may be due to a destructive lesion of the cervical sympathetic cord or the cilio-spinal centre; on the other hand, it may result from an irritative lesion of the centre or trunk of

the third nerve. Myosis is common in pontine lesions, in locomotor ataxy, and other progressive central degenerations. The myotic drugs (p. 153) act by stimulating the peripheral ends of the motor oculi.

An hemiopic pupil is one that, in certain cases of hemianopsia, does not contract to a strong light thrown upon the blind half of the retina, but reacts readily to a light impinged upon the seeing half of that membrane. It is a strong evidence in favour of a destructive lesion involving the afferent portion of the reflex arc, and so indicative of one at or in front of the optic centre. If a light thrown on the functionless half of the retina calls forth a ready pupillary response, the lesion must be beyond the optic centre, *i.e.* in the internal capsule, optic radiation, or cortex cerebri. This symptom is obviously of diagnostic value only in homonymous hemianopsia (p. 275). A practical demonstration of this phenomenon is by no means easy.

Argyll Robertson's pupil is the phenomenon often witnessed in certain progressive degenerative lesions of the spinal cord and brain, as locomotor ataxy, general paralysis of the insane, and, in rare instances, insular sclerosis. The pupil reacts to accommodation, but not to light—*reflex iridoplegia*; both the direct and consensual reflexes are lost, unless, however, the phenomenon is unilateral; in such a case the pupil of the unaffected eye will respond to the indirect stimulus (Jessop).[1]

Cycloplegia, or paralysis of the ciliary muscle, is found in all degrees of severity. It is usually associated with a similar affection of the sphincter pupillæ, although it is occasionally found alone, as after certain cases of diphtheria. It is usually seen in paralysis of the third nerve. There is loss of the power of accommodation (p. 405), the pupil is generally dilated. Functional troubles, similar to those of presbyopia, are experienced, and if the eye happens to be hypermetropic there is deficiency in both near and distant vision. On the other hand, in myopia the troubles in near vision are much less.

Loss of accommodation from senile changes (presbyopia), and paralysis from the use of therapeutic agents such as atropine, homatropine, duboisine, hyoscyamine, &c., will be found treated of in the chapter on Refraction.

[1] *Trans. Ophth. Soc.* xi. 179.

CHAPTER XVI.

THE DISEASES OF THE ORBIT.

CELLULITIS — ABSCESS — PERIOSTITIS — CARIES — ŒDEMA — THROMBOSIS OF CAVERNOUS SINUS — EMPHYSEMA — DISTENSION OF FRONTAL SINUS — MENINGOCELE — EXOPHTHALMIC GOITRE — TUMOURS — LIPOMA — FIBROMA — CYSTS — EXOSTOSES — SARCOMA — SCHIRRHUS AND SOFT CANCER — PULSATING EXOPHTHALMOS — ERECTILE OR CAVERNOUS TUMOUR — INJURIES AND FOREIGN BODIES.

Cellulitis, or inflammation of the loose tissues of the orbit, may arise spontaneously, or may come on in the course of an attack of erysipelas.

In the milder cases the inflammation is localised; there are redness and œdema of the upper lid, and the conjunctiva is generally raised up by fluid either over its whole extent, or over a limited area. If the inflammation extends deeply into the orbit, the globe is rendered prominent, and, in most cases, the movements of the globe are painful.

In the severer forms the symptoms are all more marked. The inflammation may be ushered in with a rigor and a rise of temperature; there may be pain, swelling, and a dusky appearance of the upper lid; the globe is pushed forwards—*proptosis*; the conjunctiva is congested, and there may be considerable chemosis. The movements of the eye are limited, and there is consequent diplopia. From the diffuseness of the inflammation all the extra-ocular muscles, with the exception of the inferior oblique, are pressed upon and their action impaired, the eye is usually turned upwards and outwards in the direction of the action of the inferior oblique muscle, and attended with crossed diplopia, the false image being below the level of the true. Partial ptosis from impaired action of the levator palpebræ muscle is not uncommon. Visual acuteness may

be much interfered with, and the globe may be involved in the inflammatory process. On digital examination between the upper part of the globe and the orbital ridge, the tissues beneath are found to be tense, firm, and painful on pressure; in some cases semifluctuation can be felt. There is intense deep-seated throbbing pain.

The causes of this affection are various, and frequently obscure. It often follows erysipelas of the face; other causes are injury, septicæmia, inflammation of the lachrymal gland, periostitis.

Prognosis and treatment.—The milder forms are not dangerous; they usually subside by the use of hot fomentations every few hours, combined with dry warmth by means of cotton wool in the intervals, and general tonic treatment. The severer forms nearly always lead to suppuration. As soon as this is suspected to have taken place, exploratory incisions should be promptly made; for this purpose a sharp scalpel should be passed either through the upper lid near the edge of the orbit, or through the conjunctiva above and on each side of the globe, and then plunged deeply into the orbit, its point being directed away from the globe. Hot fomentations and poultices should also be employed. Erysipelas should be treated by a mercurial purge at the onset, followed by perchloride of iron, given along with diaphoretics.

Acute abscess of the orbit is a most serious affection, not only because it imperils the eye, but because a fatal termination is by no means rare. It generally commences with the symptoms of acute cellulitis; in a few days these become more pronounced, the pain becomes very severe, the globe more prominent, and fluctuation may be detected. The absence of this latter symptom, however, must not cause any delay in making an incision if the other symptoms are sufficiently urgent; for if suppuration is present, and the pus find no exit, it burrows among the ocular muscles, and may lead to their permanent destruction. The tissue of the optic nerve may also become involved, or the inflammation may spread through the orbital plate of the frontal bone to the meninges of the brain, or by the orbital veins to the cavernous sinus.

Chronic abscess presents less marked symptoms, and is

sometimes difficult to diagnose from a soft orbital tumour, which, owing to its elasticity, may appear to be semifluctuant. Pain may be slight, or altogether absent. There is usually some tenderness on pressure. The subconjunctival tissue is congested and swollen; there may be considerable proptosis and lateral displacement. A history of some injury at a distant period will sometimes help in the diagnosis, and an exploratory incision into the semifluctuant region will often give exit to purulent matter.

Acute periostitis presents the same symptoms as acute abscess of the orbit; indeed, pus very rapidly forms beneath the periosteum, dissecting it from the bone, causing the death of the latter, and not unfrequently leading to the formation of an abscess in the anterior lobe of the brain, or to meningitis.

Treatment consists in making an early and free incision down to the bone. The inflammation is of a low erysipelatous type, and antiphlogistic measures are not well borne. A careful watch must be kept for the onset of cerebral symptoms.

Chronic periostitis is usually the result of syphilis, rheumatism, or scrofula. The pain is of a dull aching character, and is worse at night. When it affects the margin of the orbit there are œdema of the eyelid and tenderness on pressure. When deeply seated there is frequently paralysis of one or more of the ocular muscles, and sometimes prominence of the eyeball.

A gumma of the periosteum is not uncommon at the outer angle of the orbit. Diplopia from pressure on the globe is a frequent symptom. It readily yields under antisyphilitic treatment, a valuable aid in the diagnosis.

The treatment consists in giving full doses of iodide of potassium, and counter-irritation is sometimes useful. In scrofulous cases it is nearly always the margin of the orbit that is affected; the treatment must then of course be directed to the general disease.

Œdema of the orbital cellular tissue with exophthalmos occasionally occurs, and usually indicates deep-seated trouble in the circulation of the ophthalmic vein. This condition may be brought about by any pressure upon the vein in its passage through the sphenoidal fissure, such as often takes place in

the case of periostitis, tumours of the optic nerve, and such like, and is then only a sign of embarrassed circulation; but when, in addition to these signs, we find the pupil widely dilated, the globe quite immovable, and that cerebral symptoms are becoming manifest, the case is much more serious, and is indicative of *thrombosis of the cavernous sinus.*

Thrombosis of the cavernous sinus.—Though not in itself a disease of the orbit, yet so many orbital signs and symptoms occur as to justify its description under the title of this chapter.

It is a rare and most fatal affection, characterised by certain nervous and vascular disturbances within the orbit, which are attended by variable signs, subjective and objective. There is always a certain amount of *proptosis*, varying from slight prominence of the eyeball to a most pronounced exophthalmos; *paralysis* of one or more of the ocular muscles from pressure on their nerves while traversing the wall of the sinus; *frontal neuralgia* or *anæsthesia* along the course of the supra-orbital, supra-trochlear, and nasal nerves; possibly anæsthesia of the cornea, which may suffer from defective nutrition; *œdema* of the cellular tissue of the orbit or upper eyelid with distension of the frontal veins; the latter may not exist. Papillitis is not present in all cases, as one would expect if Von Graefe's theory were true. The thrombosis of one sinus usually spreads by means of the sinus circularis to the cavernous sinus of the opposite side, with the development of similar signs on that side. Complete ophthalmoplegia externa may ultimately ensue. The cause is usually some injury, as fractured base, or meningitis secondary to otitis media, abscess of the orbit, &c. In some cases it is difficult to discover any cause. The prognosis is unfavourable; most cases terminate fatally.

Emphysema, or the infiltration of air into the cellular tissues of the orbit, may be caused by rupture of the ethmoidal cells, or of the lachrymal sac. It may give rise to considerable proptosis, with swelling of the conjunctiva and eyelids. The swelling is increased when the patient makes a forcible expiration with the anterior nares closed, as in blowing the nose. It is characterised by a crackling sensation on digital examination, and can be reduced by firm pressure exercised over several days.

Distension of the frontal sinus—the result of pent-up secretion

or pus—sometimes presents characters similar to those of orbital tumour. It is usually the result of an injury, such as a blow upon the forehead, although a long period usually elapses before the appearance of the swelling; not unfrequently it comes on in children after measles or whooping-cough. The swelling first appears at the upper part of the inner angle of the orbit. At first it is hard, but after a time it may become soft and fluctuating. The skin is freely movable over the tumour. It is usually slow in progress, but is liable at any time to take on acute suppuration. Before the bony wall has become absorbed, it may easily be mistaken for an exostosis, but it rises more gradually from the level of the adjacent bone, and, by firm pressure, some elastic yielding can usually be detected. In severe cases, the swelling is so extensive as to push the eyeball downwards and outwards.

Treatment consists in making an opening into the nose to replace the normal exit afforded by the infundibulum. For this purpose, a free incision is made into the prominent part of the tumour, through which a trocar is made to pass into the nose. A fine drainage-tube is then passed through the hole and out at the nostril, and there retained for some time. The cavity may also be syringed out occasionally with tepid carbolised water. Treated in this way, the swelling generally recedes, and the parts are sometimes restored to their normal dimensions.

Meningocele.—Owing to defective development of the upper and inner angle of the fore part of the bony orbit, the meninges may protrude and give rise to a hemispherical tumour in this region, which might possibly be mistaken for a dermoid growth, sebaceous cyst, or nævus. It is usually a tense elastic swelling which pulsates synchronously with the heart-beat, and exists from birth. It can be reduced almost entirely by firm and steady pressure, and after its reduction the deficiency can be readily made out in the bony angle. There is an absence of half of the nasal process of the frontal bone and the adjacent part of the orbital ridge. A sebaceous cyst can readily be excluded in the diagnosis, for it is not congenital, not pulsatile, and cannot be reduced. Both a nævus and dermoid cyst are congenital, liable to occur in this situation, and may really or apparently be reduced. The absence of any bony defect upon reducing the

former and upon displacing the latter, besides the absence of pulsation, as well as other clinical features, are sufficient points to prevent any diagnostic error.

Exophthalmic goitre (Graves's disease; Basedow's disease) is the term applied to a group of symptoms of which the chief are: (1) Paroxysmal cardial palpitation, with throbbing of the vessels of the neck; (2) enlargement of the thyroid body; and (3) prominence of the eyes. It may, however, exist in the absence of proptosis on the one hand, or an enlarged thyroid on the other. It is usually ushered in by fits of caprice or irritability of temper; then come attacks of palpitation which are often very violent, and are accompanied by a sense of suffocation, throbbing of the cervical vessels, and flushing of the face. By-and-by the throbbing of the neck becomes more or less permanent, and the thyroid gland is enlarged; this is from extreme vascularisation; the arteries carrying blood to the gland become larger, and the gland appears to be lifted *en masse* at each pulsation. The arteries within the gland become increased in size and number, and the veins convey arterial blood, so that the structure resembles a cirsoid aneurism; indeed, the elasticity and pulsation, together with the existence of blowing murmurs, have caused experienced observers to mistake this condition for aneurism.

The enlargement usually begins, and is generally larger, on the right side. Hypertrophy of the connective tissue may or may not follow. Cystic bronchocele is a more rare accompaniment, and is probably a mere coincidence.

The eyes begin to look prominent at the same time, or a little earlier than the thyroid enlargement; they have a shining appearance which, with the prominence, gives a peculiar frightened expression to the face. The proptosis is usually progressive, though stationary periods occur; it is generally equal on both sides, and there is no strabismus. The retina is not appreciably altered. Vision is usually normal.

Besides the proptosis, there are four other eye-signs which occur in this disease, all of which may be attributed to spasm of the muscle of Müller (see p. 4). They are as follows:

(*a*) *Von Graefe's lid-sign.*—The upper eyelid as a rule moves downwards *pari passu* with the eyeball, the relationship between

the lid and cornea remaining unaltered. In this disease, however, the lid does not move down so quickly as the eyeball, and even while moving down will often be suddenly and spasmodically raised, exposing a wide margin of sclera. Fig. 200 represents a photograph of a patient who suffered from this affection, and shows the exposed sclerotic coat in each eye. Fig. 201 is a case of monolateral Graefe's lid-sign occurring in Graves's disease.

(*b*) *Stellwag's sign* is also a peculiar feature in this complaint.



FIG. 200.—Bilateral Graefe's Lid-sign.



FIG. 201.—Monolateral Graefe's Lid-sign.

There is a loss of the natural involuntary closure of the eyes (*blinking*). These blinking movements, if performed, are done consciously by voluntary effort; they are less frequent and may be in abeyance for some time, causing exposure of the cornea with desiccation of its epithelium.

(*c*) *Dalrymple's sign*, or undue widening of the palpebral aperture. This is often very marked, and gives to the eyes an appearance of staring. When one eye only is affected this sign is clearly observed. It may give rise to *apparent proptosis* when no real proptosis exists.

(*d*) Besides these phenomena, there is an increase in depth of the *orbito-palpebral fold* or *sulcus*, due undoubtedly to the same cause.

It must be carefully borne in mind that the eyes themselves are not enlarged, but are simply pushed forwards by the vascular distension of the fatty connective tissue at the back of the orbit. There is a venous stasis of this tissue, causing it to become turgid like erectile tissue—a simile which Graves himself used. The eyeballs usually recede *post mortem*. True hypertrophy of the retrobulbar tissue is, however, sometimes found.

Sleeplessness is a common symptom, especially early in the case. A more or less permanent febrile condition is sometimes observed (Frissier, Basedow). The *appetite* may fail, or may be greater than in health. Vomiting is common, and the patient grows thin even when the appetite is good. Diarrhœa is common, and usually alternates with constipation. In women there is generally *amenorrhœa*, usually accompanied by profuse *leucorrhœa*. Stokes thought the whole disease due to anæmia, but cases have occurred without any anæmia (Frissier).

Etiology and pathology.—The disease is far commoner among women, and Trousseau states that out of fifty cases collected by Withuisen, only eight occurred in men. The age is most commonly from twenty to twenty-five, or a few years earlier, but the disease is rare in advanced life.

The patients are usually nervous subjects. Several cases have been traced to fright or grief, but as a rule no cause can be assigned. Trousseau and many others ascribe the disease to derangement of the cervical sympathetic nerves and ganglia, especially the inferior cervical ganglia; hence paresis of the vaso-motor system, and consequent dilatation of the vessels. In various autopsies the above ganglia have been found diseased, showing hypertrophy of the interstitial connective tissue, and atrophy of the nervous elements. But other most careful observers (Ranvier, Wilks, Déjérine, Cheadle) have failed to find any abnormal appearances in the sympathetic. Four signs have been attributed to a spasmodic action of the muscle of Müller for the following reasons: in paralysis of that muscle there is slight ptosis or narrowing of the palpebral fissure with loss of the natural orbito-palpebral fold, though upon looking upwards

the sulcus appears again from the action of the levator palpebræ muscle, which has a cutaneous attachment. It is, I presume, through the connection that the muscle of Müller has with the tendon of the levator palpebræ that this fold or sulcus exists in health in the primary position without voluntary effort. If *cocaine* be instilled into the palpebral sac all the above signs can be produced. We have sufficient proof that cocaine stimulates unstriped muscular tissue by its hæmostatic action, by its bleaching an injected conjunctiva, and above all by its power of dilating the pupil. This dilatation of the pupil is caused by the contraction of the unstriped muscular fibres in the walls of the iritic vessels; they differ in one respect from those in other vessels, for they mainly run parallel to the long axis of the vessel. These fibres are functionally the hypothetical dilatator pupillæ. From these facts I conclude that cocaine stimulates the muscle of Müller and not the levator palpebræ muscle, for there is no evidence that it stimulates voluntary muscular tissue. I feel equally convinced that this Müllerian muscle is in a state of tonic contraction in Graves's disease, since the signs are identical; though Dr. Sharkey considers that these signs are due to a weakness of the orbicularis palpebrarum muscle, I have not noticed any weakness in this or any of the other facial muscles. It is clear, therefore, that this disease cannot be due to a lesion of the cervical sympathetic cord, for there exist evidences of both irritation and destruction at the same time. If the irritation were premonitory to paralysis, the spasm of Müller's muscle would be a transient sign and associated with temporary contraction of the pupil, but such is not the case. Dr. Cheadle, in an interesting case described in the 'St. George's Hospital Reports,' found considerable capillary dilatation in the medulla oblongata and upper part of the spinal cord, but without atrophy or cellular lesions, showing thus simply *increased vascularisation*. No lesions were found elsewhere, either in the viscera or in the cervical sympathetic. The pneumogastric nerve is certainly implicated, as shown by the disturbances of the digestive tract, and the palpitation of the heart. The singular nervous sensibility, which is so early and constant a symptom, and which in some cases has even gone on to mania after the cure of both the exophthalmos and

the goitre, would seem to point to the brain itself as the initial seat of the disease.

Treatment.—The avoidance of mental emotion is very important. Digitalis is lauded by Trousseau, together with the application of ice to the præcordium and the thyroid body. Bromide of potassium is useful, and so are opium and chloral. Belladonna, which theoretically would be bad, is practically found to be of great benefit. Veratrum viride carefully given is much praised by Aran and Sée, as making the pulse slower without increasing the arterial tension as digitalis does.

Iron has been found harmful. The galvanic and faradic currents have been found to be beneficial in many cases.

Tumours of all kinds are found in the orbit; they may originate within the tissues of the cavity, they may commence within the eye and thence extend to the orbit, or they may invade that cavity from surrounding parts, as the nose, the palate, the antrum, the skull, or the temporal fossa. Orbital tumours may be non-malignant and of slow growth, as the cystic, the fibrous, and the fatty kinds; they may be malignant and more or less rapid in progress, as the sarcomata and carcinomata, or they may be pulsating, as the vascular tumours.

Symptoms.—The presence of a tumour of any notable magnitude always gives rise to protrusion of the globe (proptosis). When the tumour is deeply seated, and at the apex of the orbit, this is usually one of the first signs of its existence; when situated at one side of the orbit it usually causes lateral as well as forward displacement. In proportion to the increase of the tumour, so does the globe become displaced, until in severe cases it is protruded beyond the palpebral aperture. Functional troubles are, also, always present, and will vary according to the position and size of the swelling; when the cranial nerves are pressed upon, pain will be severe, and the movements of the globe impeded; should the optic nerve be involved, its function will be interfered with, and the vision partly or entirely destroyed; with lateral deviation, where vision remains, diplopia is always produced. Pressure upon the ophthalmic vein is likely to set up œdema of the orbital tissues. Proptosis is not always easy to make out; it may be mistaken for enlargement of the globe such as is sometimes

found in progressive myopia and secondary glaucoma. In such cases, if the upper lid is elevated by the surgeon's finger, and the patient told to look downwards, the antero-posterior elongation of the globe will be at once detected.

After a time, the tumour becomes apparent at some part of the margin of the orbit, and can then be examined by palpation, by auscultation, and, if necessary, by exploratory punctures. Whenever an orbital tumour is found to exist, the condition of all surrounding regions, as the mouth, pharynx, and nasal cavities, should be carefully examined.

Neuroma, Lipoma, and **Fibroma** are extremely rare in the orbit; a few cases, however, are recorded.

Cysts occurring in the orbit are not uncommon; they are usually either *dermoid* (see p. 11) or *hydatid*.

Hydatid cysts within the orbit are also very rare, but may be a cause of proptosis; the signs in such a case would simulate retrobulbar new-growths, as a sarcoma of the optic nerve, &c. They can only be correctly diagnosed by finding upon aspiration a clear non-albuminous neutral saline fluid containing the characteristic hooklets. It is most advisable to make an exploratory incision and aspirate a doubtful orbital tumour before removing the orbital contents on the assumption that it is a sarcoma. Suppuration may occur in these orbital cysts as in those in other parts of the body. The *treatment* consists in opening and evacuating the cyst and washing out the cavity with a strong antiseptic solution.

Exostoses of the orbit are similar to those occurring in other parts of the body. They are usually of the ivory variety, and attached by a broad base; in such cases it is impossible to remove them. Occasionally, however, they are pedunculated, and may then be sawn and wrenched off. Such operations are, however, not altogether free from risk when, as is usually the case, the growth is attached to the roof of the orbit; for a portion of the latter may easily be torn away, and a fatal meningitis set up.

More rarely exostoses are met with which contain large cystic cavities communicating with each other; this variety sometimes attains enormous dimensions.

Exostoses of the orbit are slow in development, and painless

in progress, producing in succession all the symptoms that have been above enumerated as characteristic of intra-orbital tumour.

Sarcoma is the most frequent of the new-growths affecting the orbit. It may occur by extension from the choroid (p. 196), or it may first appear in the cellular tissue of the orbit. Its rate of progress is very variable; when it develops rapidly the tumour presents but little pigmentation, whilst the slow-growing sarcomata are usually dark in colour, and are sometimes quite black.

The treatment consists in the early and complete removal of the diseased tissues. When the tumour is small, circumscribed, and near the surface, it can occasionally be removed without molesting the globe of the eye. To facilitate this, the palpebral opening may be enlarged by dividing the lids at the outer canthus, and then dissecting in the direction of the tumour; which, when exposed, may be seized with vulsellum forceps and cleared from its surroundings by means of a steel director, or by strong, curved, blunt-ended scissors, and then cut or torn away.

Sometimes a small orbital tumour can be removed by an incision through the skin at the margin of the orbit without interfering with the conjunctival sac.

When the tumour or new-growth is extensive, and involves the tissues of the orbit, or has recurred after removal, it is necessary to take away the globe and the whole of the orbital contents. To effect this, the external canthus must be divided up to the edge of the orbit, the conjunctiva separated by incision through the whole extent of the upper and lower culs-de-sac. The eyelids are then seized with forceps or retractors, and drawn upwards and downwards by an assistant. The globe can now be enucleated before taking out the tumour, or the whole mass, including the eye, can be seized with vulsellum forceps and pulled forwards, while it is detached from the walls of the orbit with strong blunt-ended, curved scissors. Having thus removed the greater part of the tumour, careful digital examination must be made, and any further portions of tissue which appear to be diseased removed. Hæmorrhage is usually copious, but generally ceases after pressure with sponges

or pledgets of cotton wool. If it cannot be controlled by these means, a button-shaped thermal cautery at a dull-red heat may be used, or the strong perchloride-of-iron solution may be applied.

When the tumour is suspected to be sarcoma or carcinoma, it is well to supplement the extirpation by chloride of zinc paste (F. 6); small strips of lint about half an inch wide and two inches long are covered with this and placed *inside* the orbit over the exposed surface. These are then covered with layers of cotton wool; the eyelids must be protected with vaseline; otherwise, sloughing is sure to take place. The lids are then closed over the wool, and covered with a tight compress to prevent further hæmorrhage. A hypodermic injection of morphia should be given before the patient recovers from the anæsthetic; otherwise, the pain from the chloride of zinc is excruciating.

Scirrhus and **soft cancer** occur in the orbit either primarily or by extension from surrounding parts.

The treatment consists in complete removal of the diseased tissues, and in the application of the caustic paste (F. 6) to the exposed surface.

Pulsating exophthalmos.—Cases are occasionally met with in which the globe becomes protruded at the same time that a soft pulsating swelling, with aneurismal bruit and thrill, appears at the upper and inner angle of the orbit.

The history usually given is either that the patient has suddenly heard a loud snap, and that this has been succeeded by an intermittent buzzing or blowing noise, and soon afterwards by the pulsating swelling; or that the symptoms have come on very shortly after a severe injury to the head. In the majority of these symptoms of fracture of the base have been present.

In a third class of cases, a perforating wound either in the orbit or the roof of the mouth has been the immediate cause.

In the earlier cases the symptoms were supposed to be due to intra-orbital aneurism—an opinion which was strengthened by the discovery of such aneurisms in two cases by Guthrie and Carron du Villards. Later autopsies have proved that, at any rate in the majority of cases, the pulsating swelling in the

orbit is formed, not by the ophthalmic artery, but by the varicose and distended ophthalmic vein, and that this distension can be traced back to the cavernous sinus, between which and the internal carotid artery a communication often exists. This arterio-venous communication may be brought about by the giving way of an atheromatous patch,[1] by the rupture of an aneurism in the sinus,[2] by a fracture of the base passing across the sinus,[3] or by a wound. Thus in one of Nélaton's cases,[4] the rib of an umbrella thrust into the right orbit passed through the body of the sphenoid and wounded the left carotid artery as it lay in the sinus; the injury was shortly followed by pulsating exophthalmos on the left side.

In Schaefke's case the artery was wounded by a pistol-shot fired into the mouth.

In a few cases both orbits have been affected; this occurred in a case published by Mr. W. Adams Frost:[5] the patient at the time of observation was thirty-eight years old. When ten years of age he had been run over by a timber-waggon. He had symptoms of fracture of the base, and the characteristic symptoms of pulsating exophthalmos appeared in the left orbit and had persisted ever since; shortly before he came under observation a small pulsating swelling appeared in the right orbit.

In a few cases the symptoms have been due to a malignant tumour in the orbit.

Treatment and prognosis.—Ligature of the common carotid artery has been extensively employed, and with a fair amount of success; other measures, such as rest, low diet, application of ice, galvano-puncture, and the injection of styptics, have also been successful in some cases. The affection, however, tends, after having reached a certain stage, to become stationary, and not unfrequently undergoes spontaneous cure; so that unless the noise in the head were distressing, or the increase in the size of the swelling rendered its rupture probable, a prudent surgeon

[1] Hirschfeld, *Gaz. des Hôpit.* 1859, p. 57.

[2] Baron, *Med. Chir. Trans.* xlviii.; Nunneley, *Ibid.* xlii.

[3] Nélaton, *Delens de la Communication de la Car. Int. et du Sinus Cav.* Paris, 1870.

[4] *Ibid., Delens, loc. cit.*

[5] *Trans. Ophth. Soc.* vol. iii

would not adopt such of the above modes of treatment as are fraught with danger to life.

Erectile or cavernous tumours.—These growths, whose structure resembles very much that of the corpora cavernosa, seem to be more frequent in the orbit than elsewhere. They are slow-growing, but tend to mould themselves to the parts with which they come in contact, so that their removal *en masse* without injury to the optic nerve and muscles is generally impossible, while their great vascularity renders a partial operation troublesome and dangerous.

Injuries and foreign bodies.—The orbit is not a very uncommon situation for a foreign body to become imbedded in, while owing to the amount of fat which the orbit contains, its presence may be unsuspected for many days—hence the importance of making a very careful examination of a wound in the eyelid or conjunctiva. As an instance of the ease with which a large foreign body may be concealed in the orbit, the case published by Mr. Carter is probably unique. An old man fell, while drunk, down a flight of steps, at the bottom of which was a row of hat-pegs. He received a contusion, and a cut on the eyelid, which, after a few days, induced him to seek advice; a surgeon treated him for several days, and then noticed a black substance lying in the wound; on seizing this with forceps he succeeded in withdrawing the shaft of a hat-peg measuring $3\frac{1}{4}$ inches in length.[1]

[1] The peg is in St. George's Hospital Museum.

APPENDIX.

FORMULÆ.

CAUSTICS.

No.

1. Mitigated nitrate of silver crayon is made by fusing together equal parts of nitrate of silver and nitrate of potash, and running into moulds.

2. The same, consisting of 1 part nitrate of silver, and 2 parts nitrate of potash.

3. The same, consisting of 1 part nitrate of silver, and 3 parts nitrate of potash.

4. The same, consisting of 1 part nitrate of silver, and 4 parts nitrate of potash.

   Used in granular conjunctivitis ; the everted lids being rubbed with the crayon, and the excess of silver nitrate washed away with salt solution (NaCl 6 %).

   Also used along the margins of the lids in blepharitis.

5. Lapis divinus. Made by fusing together equal parts of sulphate of copper, alum, and nitrate of potash, with camphor $\frac{1}{50}$ part of the whole added, and running into moulds.

   Used in chronic granular or catarrhal conjunctivitis.

6. Pasta zinci chloridi. Zinci chloridi ℥ss ; farinæ ʒj ss ; liq. opii sed. ℥ss. Misce.

   Used in rodent ulcer and other malignant growths.

7. Hyd. perchlor. gr. xviij. (dissolve in glycerine, q. s.) ; Aquæ ad ℥j.

   To be brushed on the everted lids in granular conjunctivitis. Cocaine should be used before and after, as the application is otherwise very painful.

No.

8. Argenti nitratis gr. v, vel gr. x, vel gr. xx ; aq. destill. ℥j. Dissolve.

To be brushed on the everted lids in granular or catarrhal conjunctivitis, the excess being washed away with salt solution.

LOTIONS.

9. Hydrarg. perchlor. gr. $\frac{1}{10}$; aq. destill. ℥j (1 in 5000).

Used in purulent ophthalmia; sometimes in granular or catarrhal conjunctivitis; also before and after operations.

10. Acidi borici gr. x ; aq. destill. ℥j. Dissolve.

11. Aluminis gr. ij to gr. v. ; aq. destill. ℥j. Dissolve.

12. Zinci sulphatis gr. ij. ; aq. destill. ℥j. Dissolve.

Used in the milder forms of conjunctivitis.

13. Sodii biboratis gr. x ; aq. destill. ℥j. Dissolve.

Used in blepharitis, to wash away the crusts.

14. Sodii bicarbonatis gr. x ; aq. destill. ℥j. Dissolve.

Used in burns by acids; also in blepharitis.

DROPS.

15. Cupri sulphatis gr. ij ; aquæ destillatæ ℥j. Dissolve.

16. Argenti nitratis gr. ss. to j ; aq. destill. ℥j. Dissolve.

17. Zinci chloridi gr. ij ; aq. destill. ℥j. Dissolve.

Used in many forms of chronic conjunctivitis, where more energetic measures are indicated than the lotions 10, 11, and 12. (To be avoided if there is any affection of the cornea.)

18. Atropinæ sulphatis gr. ij to iv ; aq. destill. ℥j. Dissolve.

The mydriatic *par excellence*. Used in iritis, cyclitis, and choroiditis; in corneal ulcers, keratitis, &c. Also to dilate the pupil and paralyse accommodation in estimating errors of refraction.

19. Homatropinæ hydrobromatis gr vj ; aq. destill. ℥j. Dissolve.

Used where the mydriatic effect is only required for a short time, as in the ophthalmoscopic examination of the fundus, vitreous, or lens.

20. Daturinæ sulphatis gr. ij ; aq. destill. ℥j. Dissolve.

21. Duboisinæ sulphatis gr. j ; aq. destill. ℥j. Dissolve.

No.

22. Hyoscinæ hydrobromatis gr. j ; aq. destill. ℥j. Dissolve.

These are similar in action to, and intermediate in strength between homatropine and atropine, and are useful in the same cases. They may be tried as substitutes for atropine where that drug causes irritation.

23. Cocainæ hydrochloratis gr. x ; aq. destill. ℥j. Dissolve.

Mydriatic and local anæsthetic ; used in most operations, and in painful corneal ulcers or wounds. Its strength may be from 3 to 6 per cent. It may be simply instilled into the palpebral sac, or injected beneath the conjunctiva of the globe or beneath that of the eyelid by means of a hypodermic syringe.

24. Atropinæ sulph. gr. iv. ; cocain. hydrochlor. gr. xx ; aq. destill. ℥j. Dissolve.

Used where a very powerful mydriatic is desired : *e.g.* to break down posterior synechiæ in iritis.

25. Homatr. hydrobrom. gr. vj ; cocain. hydrochlor. gr. x ; aq. destill. ℥j. Dissolve.

Used for estimating refraction where it is desirable that the power of accommodation shall return in a few hours.

26. Eserinæ sulphatis gr. ij ; aq. destill. ℥j. Dissolve.

Myotic. Used in glaucoma ; in peripheral wounds of the cornea ; and in some forms of corneal ulcer.

27. Pilocarpinæ nitratis gr. ij ; aq. destill. ℥j. Dissolve.

Myotic. Used in the same class of cases as eserine, for which it may be substituted if that drug causes irritation.

28. Eserinæ sulph. gr. j ; cocain. hydrochlor. gr. v ; aq. destill. ℥j. Dissolve.

Used where anæsthesia is desired without dilatation of pupil : for example, in operations for cataract.

29. Fluorescin gr. viij ; liquoris potassæ ♏ 130 ; aq. destill. ℥j. Dissolve.

Used as an aid to diagnosis in abrasion of the cornea. May also be used to demonstrate the progress of healing in abrasion or ulcer.

OINTMENTS.

30. 'Unguentum Simplex.' Ceri albi ʒj ; adipis præparati ʒij. Mix.

Rubbed along the edges of the lids at night in conjungtivitis, to prevent the lids sticking together.

No.

31. Hydrargyri oxidi flavi gr. viij or less ; vaselini ℥j. Mix.

32. Ung. hydrarg. oxidi rubri ʒj ; vaselini ad ℥j. Mix.

Used in conjunctivitis and blepharitis ; also in corneal nebulæ.

33. Acidi borici gr. x ; vaselini ℥j. Mix.

Used in conjunctivitis and blepharitis.

34. Ung. hydrargyri nitratis ʒj ; vaselini ad ℥j. Mix.

Used in tinea tarsi ; also in the same cases as No. 32.

35. Atropine (alkaloid) gr. ij to x ; vaselini ℥j. Dissolve by warmth.

36. Atropinæ gr. iv ; cocainæ gr. x ; vaselini ℥j. Dissolve by warmth.

Used similarly to the drops 18 and 24. It is often easier for parents, &c., to put ointment into children's eyes than drops.

FOMENTATIONS.

37. Extracti belladonnæ ʒj ; aquæ Oj. Dissolve.

To be made hot, and used as a fomentation in acute iritis, cyclitis, &c.

38. Acidi borici ʒvj ; aquæ Oj.

Used in orbital cellulitis, styes, and other affections where moist warmth is desired.

HYPODERMIC INJECTION.

39. Pilocarpinæ nitratis gr. iij ; aq. destill. ʒj. Dissolve. Two or three minims to be injected hypodermically daily, the dose being gradually increased up to six minims.

The object is to produce profuse perspiration and slight salivation. Used in detached retina, choroiditis, retinitis, and iritis.

INFUSION.

40. Infusum abri. Take of powdered jequirity seeds ʒj ; water at 120° F., ʒxij ss. Let stand till cool, and decant.

Used in granular ophthalmia with total pannus. (See p. 103.)

D=0,3 metre.

The Gallic tribes fell off and sued for peace. Even the Batavians became weary of the hopeless contest while fortune, after much capricious hovering, settled at last upon the Roman side. Had Civilis been successful, he would have been deified; but his misfortunes, at last made him odious in spite of his heroism. But the Batavian was not a man to be crushed. Nor had he lived so long in the Roman service to be outmatched in politics by the barbarous Germans. He was not to be sacrificed as a peace-offering to revengeful Rome. Watching from beyond the Rhine the progress of defection and the decay of national

D=0,6 metre.

enthusiasm, he determined to be beforehand with those who were now his enemies. He accepted the offer of negotiation from Cerialis. The Roman general was eager to grant a full pardon, and to reenlist so brave a soldier in the service of the empire. A colloquy was agreed upon. The bridge across the Nabalia was broken asunder in the middle, and Cerialis and Civilis met upon the severed sides. The placid stream by which Roman enterprise had connected the waters of the Rhine with the lake of Flevo, flowed between the imperial

D=0,8 metre.

commander and the rebel chieftain. — Here the story abruptly terminates. The remainder of the Roman's narrative is lost, and upon that broken bridge the form of the Batavian hero disappears for ever. His name fades from history: not a syllable is known of his subsequent career; everything is buried in the profound oblivion which now steals over the scene where he was the most imposing actor. The contest of Civilis with Rome contains a

D=1 metre.

remarkable foreshadowing of the future conflict with Spain, through which the Batavian republic, fifteen centuries later, was to be founded. The characters, the events, the amphibious battles, desperate sieges, slippery alliances, the traits of generosity, audacity, and cruelty, the generous confidence, the broken faith, seem so closely to repeat themselves, that history appears to present the

D=1,25 metres.

selfsame drama played over and over again, with but a change of actors and of costume. There is more than a fanciful resemblance between Civilis and William the Silent, two heroes of ancient German stock, who had learned the arts of war and peace in the service of a foreign and haughty world-empire. Determination,

D = 1,5 metres.

concentration of purpose, constancy in calamity, elasticity almost preternatural, self-denial, consummate craft in political combinations, personal fortitude, and passionate patriotism, were the heroic elements in both. The ambition of each was subordinate to the

D = 1,75 metres.

cause which he served. Both refused the crown, although each, perhaps, contemplated, in the sequel, a Batavian realm of which he would have been the inevitable chief. Both offered the throne to a Gallic prince,

D = 2,25 metres.

for Classicus was but the prototype of Anjou, as Brinno of Brederode, and neither was destined, in this world, to see his sacrifices crowned with success.

D = 1,5 metres.

müde, aber ich bekam doch Lust mich noch einmal auf die hölzerne Bank zu setzen, in die ich einst den Namen meines Mädchens eingeschnitten. Ich konnte ihn kaum wiederfinden, es waren so viele neue Namen darüber hingeschnitselt. Während ich aber, auf der

D = 1,75 metres.

alten Bank des Hofgartens sitzend in die Vergangenheit zurückträumte, hörte ich hinter mir verworrene Menschenstimmen, welche das Schicksal der armen Franzosen beklagten, die, im russischen Kriege als Gefangene

D = 2,25 metres.

nach Sibirien geschleppt, dort mehre lange Jahre, obgleich schon Frieden war, zurückgehalten worden und jetzt erst heimkehrten. Als ich nun aufsah, erblickte ich

D = 3 metres.

The characteristics of the two great races of the land portrayed themselves in the Ro-man and the Spanish struggle with much

D = 4 metres.

the same colors: twice a Batavian republic took its rank among the leading powers of the earth, the

MOTLEY.



D=38.

T B

D=24.

D L N

D=18.

P T E R

D=12.

F Z B D E

D=9.

O E L Z T C

D=6.

A P O R Z

D=5.

R T V Z B D F N

D=4.

A C E O L N P R T

D=3.

V Z B D F H K O S A

D=2.

L N P R T V Z B D C E

D=1.

O B C L N P R T V Z B D