

Volume 1

Publication/Creation

1916-17

Persistent URL

<https://wellcomecollection.org/works/vfvsgbn9>

License and attribution

This work has been identified as being free of known restrictions under copyright law, including all related and neighbouring rights and is being made available under the Creative Commons, Public Domain Mark.

You can copy, modify, distribute and perform the work, even for commercial purposes, without asking permission.



Wellcome Collection
183 Euston Road
London NW1 2BE UK
T +44 (0)20 7611 8722
E library@wellcomecollection.org
<https://wellcomecollection.org>





MS. 3710

ACCESSION NUMBER

49894

PRESS MARK

Case Book
13. September 1916
to
23. February 1917
Viller Treuts
Volume I

Op 2/2

Went to Villa Trutta

13.9.1916.

Sergeant Bonicelli Enrico

(17) Above 4. w. pneumonia vast

edema A

Princigalli Giov.

(17) Thorax (D. Brock caused)
 ~~injection into Dorsal~~

Ferrara Ernesto

(124) Self injury to R hand(?)
 X Ray. B. See 6 Massage
 Sister Yvonne

Ruggieri Carlo Major

(9) G.W. L. Thorax, emphysema.
 alleged bullet near heart.

Garibaldi

X Rays. C

Dorsal degeneration. T 101° after
 going down to 100° after

1st and diaphragm X ray. not
 not till T. fallen

C X Ray pleura - poor. no bullet visible. ? moved
 into - no bullet seen from 1st X ray. 1st X ray escaped

B. Fracture of distal ends of 2+3 metacarpals

A. Extensive drainage required. Estimated to
 take 100.000. 10. 10.000.000

14.9.1916. Thursday.

visit to Ruggieri + Bonicelli.

Op I. A Resection of R elbow (Bonicelli)

Castelli (Giac) G.P. Saw thing in
 Dr. Brock, crushed off tip of 1st right
 index, crushing of tip of 2+3 fingers.
 Bone Ointment + conservative treatment.

B. Ferrara - Massage ordered

(21) Princigalli (Castelli) not seen

A. Doing well. Told him he would

(17) have much movement. T. 103°

(25) Mirandola (Eusebio). Sharp fracture by bones
 left. Collapse of chest. in hope of relief.
 injection. granulating. edema. 2 necroses.
 Sister ~~Princigalli~~ ~~Princigalli~~ Power

15.9.1916. Friday.

Programme Power

10. Castelli, Wied. Sister ~~Princigalli~~
 Bonicelli F. 10.4°

Princigalli. Mirandola

11. Garibaldi Wied. Sister Yvonne

Ruggieri. on dressing

visit Mirandola. necrotic scales, 1st
 position. Radio gram shows com-
 minution + many bullet fragments

(21) Princigalli - R elbow only Wied

C. Fract low 1/2 in. Humeral L. splint
 - Bone Oint. Flank W. 1st in thigh

2 3 4

(14) Bondavalli R. blue pants & long 1/2 trousers.
Rads. show. Save elbow more
meat.

(14) Setti R. Coni Hum. mid. No shaker
Cadorina Aug. (to be watched by sister)

" Ferrari doing well.

" Cairo - Throat wound. head
doing well. not improved

(14) Yarabale Bello D. Brodie patient? Band pos
sibly some calculus.

(14) Reagiosi T. falling, washing of pleura
done.

(14) Bondavalli P. milder. Condition fair
no dressing till tomorrow.

afternoon visit to Bondavalli T. 103.

evening (14) Princigalli started rapid respiration
after T. 102. Must drain -
give his previous suggestion of
cautery.

Alan + ----- Granger rad's room of
Princigalli + -----
~~Get them out of the way~~

16. September Saturday

(14) Allegri seen with Dr. Brodie.
Elena left by other car. Recommended
did not uractin & drainage
tomorrow at 10 a.m.

(17) Agenda for today - in Cadorina
see Bondavalli. Cadorina would
arrange Allegri's operation
on Princigalli, aspirations
T. & drainage.

Bondavalli doing well: will need
L. in spirit presently.

Princigalli: Stop drain: note
plan humerus. Long 1/2
splint.

Sunday 17th September

agenda for today
Thoracotomy at 10. Allegri (14) Elena.

(17) Cadorina & Bondavalli Bondavalli
(22) Cadorina & Princigalli
(14) Cadorina & Bondavalli
(22) Cadorina & Princigalli

* Not resorted to. Pus. thick pleura. no pus or
lymph flakes: washing out. drainage. Moss
Op 2. Dressing Thoracotomy

Bondavelli T. falling - appears any better. ⁵
 Principelli arm position good. cont
 Oct 26 Benedetti. Stope with splint - use L
 Bondavelli dressed, swelling falling
 cont. straight splint.

Monday 18th September

Agenda

du Alligrini (Elone): T still queer

24. C. S. m. Benedetti. A L splint comfortable? near

17 - Bondavelli T. 102: 6 P.M.

22 - G Principelli. Rappinon. Fair

14 - F Selli length of humerus = 1 1/2 inches

98 Gambelli Ruggieri Thomas drainage

Sept. 98 Ruggieri T. normal < 98°. P. 72
 cont. 9 am time

Ferris finger self-inflated gauge.
 looks callous. Red lotus

26 Cabo. Wound h. pale etc. Heart & lungs
 act. normally. Lung seems high
 T indicates absorption. pain in L
 groin. ? hematoma near point?
 x Ray



[Interrupted by visit of Italian Red X
 Swells.]

† Cabo The radiogram showed slightly deformed
 26 Cabo m. a. h. bullet in lung between D & E of
 L. P. h. a. h. 6 weeks or more. Puffate
 motion in chest, not normal

Tuesday 19. Sept

Agenda

24 Elone Alligrini T. nearly normal

26 C. S. m. Cabo. R. T. x exam. x

24 - Bondavelli T. doing well

* Mr. Marryage, garage, found Australian bullet
 magnetite, & bullet in his pocket compass
 Puffation behind showed possible inch free. so
 did rectal puffation. Compass gave no
 result. Radiogram showed
 shadow. ? hematoma at A

O.P. Martin Geo. H. (Don Valentino) mechanic
 injured hand March. Hammer blow on h. h.
 1st of R. Tibia, under the patella

Now. Callus patch 2 1/2 over crest of Tib.
 old area. 10 days. Found & cleared in 2 days
 22.11. Principelli making. 1st of metal

O.P. Paoloci Giu. L. groin
 almost like a normal normal. of 10 days
 as with 10 days

F used Selli. Examined. continue.

O.P. Surg. Papa have knife of R. Kuro. no
affection. Best & antiseptic perfect
Gm. of skin & instrument.

Memo Hand daily to Mr. Payton, in Pham
man, note of anything for his
Castelli (Case Record)

Wednesday 20th September

Agenda 100

Cal 27 2h + Bondavalli, daussaz & 1 Tube shortened A
Elev 30 Paoloce. groin C
Cal 26 Cabo. infirm. bladder catarrh: B
Elev 39 Allegriani. see T. 100. D

A. 2T. 103. R. 28. P. 96.

Cal 15 Castelli finger cleaning well. Dressed 29.9.16

B. Explained to him. paper to head
bullet at present. so otherwise

C. No in pulse & haemorrhage. below
Painful in Femoral Canal. Left Side
D. Broke down him. T. 101.4° To
be prepared for operation. No way back
at night into stomach.

Martin 20
East-pipe.

Mr. Alexander, of Martins unit, called.
agreed that him home for treatment. Speed
2 months perhaps required

D. Expectation much less. D. Brock
is to examine his chest. D. Brock
did so & reported consolidation of
left apex, probably tubercular &
was a true T. 100. 100

Scars also

99 Garis

Reflux. Slight tube clippings.
Heart pain, nothing more.
Examine heart another day
T. 99°

Thursday 21st September.

Agenda at visit with Dr. Martin Lewis

Elev 29 Allegriani. T. 100°

30 Paoloce. T. 103° A

Castoria 26 Cabo. T. 101° C

24 Bondavalli T. 102° 2 Tube shortened

22 Prinzigalli T. 102° B

25 Miranolo. seen

Garibaldi 98 Buggini T. 98°

Cal 14 Setti. ? of Pauline paralytic

A Dr. Lewis is to study this case, see
if & when he is fit for operation. He
doubts it being hernial.

B. must consider making incision over
boggy place in this man

C Dr. Lewis suggested a diagonal X-ray
photograph. Adlan is to do it.

Capt Boccia, summoned at 1 AM. & Capt Boccia, just
brought in, wounded last night by a cannon
shell. (4 ad been injected with anti-tetanic
serum & his wounds shaved & well dressed

On removing dressings, found 7 wounds
 1. Left cheek. Laceration wound $3\frac{1}{2}$ " long x $\frac{1}{4}$ " broad. 2. Left knee. $1\frac{1}{2}$ " above patella contused wound $\frac{1}{2}$ " oblique and 2 cm to right of it another rounded contused wound $\frac{1}{2}$ " across. 3. Right knee. Lacerated wound, superficial $\frac{1}{2}$ " 2 cm above & internal to patella. 4. Right hand: 1 cm ulnar knuckle of index lacerated penetrating wound lacerating extensor tendon & fracturing 12 metacarpal. 5. Nail of right middle finger torn off. 6. Lacerated contused wound 6 x 1 cm. Close distal of left olecranon. All 3 elbow bones seem safe, but pressure of condyles of humerus together causes pain. No effusion into elbow joint.
 * Radiogram of L elbow & R hand cleared: note sent to Callan

Cad. 19 Napoleone

Op. 3

2. P.M. Wound of L Radial artery. Open Theatre, deligation of both ends. Catgut suture.

Friday 22. Sept

Agenda

- Cadorn 26 Cabo, Second radiogram C
 - 22 Princigalli, Consider lumpy place on Back F
 - 14 Selli, Has he "wrist drop"? A
 - 19 Napoleone - B
 Elena 29 - Allegri
 - 20 Padovani Padovani

Capt. Borelli officer was E

Cases with Dr. Lario, D. The only one of consequence

- A. yes. Wrist drop & radial anaesthesia from the beginning - analgesia
 B. Well & brisk. Dismissed 25. Sept
 C. Diagonal radiogram negative. Little swelling hand & thumb.

Cad 24 Benedetti Elbow more a little & imagined he had oedema of hand. All seems well enough. Dismissed 25. 9. 1916

Elena Toselli, not examined. New Case G

Aosta D Calamansi, shell fragment left thigh.

E Radiograms not quite ready: 8th lacerated wound of L palm: R. Knee around very red & tender, question of involvement of joint. EE

F. Lung seems only fairly, but lumpy (not in the back x with 3" sinus, a point) $\frac{1}{2}$ "
 Treated with Boric acid. $\frac{1}{2}$ "

G. Examined at 3. P.M. Punctured wound over L humerus. All dimensions full T. 101°. P 120. Head normal; pictures examination to be held later

EE. Radiograms showed long oblique comminution of the L 12th metacarpal, a fragment of metal in the tip of the 1st phalanx & a fracture of the terminal phalanx of the 5th finger, all in the same L hand.

In the L elbow was a chip off the back of the olecranon.

Cannon. A dull in the bombardment today.
 Snow. The Italian after obvious action morning
 with freshly fallen snow.
 Sunshine. Rainfall ceased, warm sunshine T. 18° at 3.

Saturday 23rd September

Agenda

- See chestnut lighting de Op. Theatre
- Foot amputation. Enquire about good

Cadorna 44 v Selli. interrupted current in intestines C
 22 Princigalli. See back
 26 v Cabo. general condition - better T 100°
 Elene 30 v Pavlovi. O: back to enquire
 about faces + flates A
 31 v Toselli. See general condition B
 Cadorna 24 v Bondavalli. changed spleen seen
 Garibaldi 98 v Ruggieri. Enquire + T. subnormal
 124 v Furea. ask about massage

Capt Boccia. See elbow

- mid-phalange. 4th finger left
- fragment at head 3rd left

D

- metacarpal
- Fragment in right thigh

A. D. B. says plates has been passed + 2 stools

AA he somewhat suspects typhoid. seen, grand

BB 100 v Toselli. abdomen complained of

T. 103

C Allen & T. Enquire.

Cad. 20 Jovino

admitted last night. Continued
 wound on L cheek, 1 cm across + 1 cm
 from nose. S. washed left wrist.

had 2 severe Anti-Botanic injections.

Removed to Theatre + under chloro-
 form wound trimmed + dressed.

Lacerated W. 5 cm x 4 cm. of ulna
 side of wrist L. much calcification - Res.

Carp. W. T. Tomacross. fragment of bone
 1 cm large deep in wound. Lower end

of ulna crushed + fragments bone
 removed from it. Irrigation 1/2 pint

2/3 of morphine if required.

D. Full splint of L. finger would only need
 removal under local anaesthesia

Satin Bower pointed out a fragment
 in flesh of R knee.

To be radiographed.

T. 99°.

fragment to be removed

Garib. 92 Garrone Tenda R.

kidney + ureter, left not

Testis retracted R. Bladder

passive after irrigation, + urine

91 gr. T. 99°. Vomiting + other signs

of uratic calculus. Sounding by long tested

Culture negative. BB

AA Is not sent away tomorrow as a suspected
 case of fever (Typhoid?)

BB passed calculus next day. relieved

Sunday 24th September.

Agenda

Capt Boccia. Tube 1st finger B

Caloma 14. Selli. Tarsal Cuneat. to be dismissed A

22. Princielli. see Back. Tomorrow

Elena 31. Toselli. condition of abdomen. improves

Caloma 26. Jovini. improving. B

Report to Dr. Brock as to the muscle patient C. 24.9.16

A. No means of paradesia. Dismissed

B. Radiogram R thigh (pup) wound
nothing of this and
1st finger found
not easy - obtained.

C. Reported fit for dismissal.

* Selli. 14. Caloma (humeral) stretcher

Carlotti 15 " clean fingers

~~Napoleone~~ 14 " ~~sting~~ ~~stretcher~~

* Benedetti 24 " (elbow). stretcher

* Day sister to let me see these 2 men dressed
before they leave tomorrow.

Monday 25 September

Agenda

See to dismissed patients. Sister

Poor Mr. Payton warned. 14

Cal 10 Jovini. see dressing of wrist V

21 Princielli see buggy spot on back B

17 Bonlavelli see dressing. Drains out

26 Cabo (tumor) a little better

Elena 31 Toselli (tumor)

39 Allegri (chest) A. some tomorrow

Garibaldi 98 Ruggieri (chest)

Ferrara (mitral path) d

Caloma 25 Miranda (arm) marked V

* Capt Boccia (elbow) Fibula

A. On x-ray radiographed - radiographed
chest - found no lung consolidation.

B. 1st chest examined. arm
no TB. BB

A.A. Reported no Tubercle Bacilli

B.B. Dr. Brock reported adhesions
and fluid in left pleura, and
advised exploratory puncture
between angles of 9th + 10th ribs

Fioravanti Armando. had 14 phlegmon

1. No presentation. vid. elevation

A.C. To be dismissed tomorrow to have
splint dressing removed
message sent to
nurse in Sanballe

Tuesday 26th September

15

Agenda

- Cad 12 ✓ Aspirate Princigalli A
 " 20 ✓ Cabo (Tum) 110 beta
 Elena 31 ✓ Tosselli (Tum) B
 " 39 ✓ Allegri (chest)
 Cad 22 ✓ Fioravanti. C
 " 18 ✓ Matteni Gorg. D
 " 14 ✓ Polzacco E
 ✓ Capt Boccia. D. Brock also saw him

Aspirator myfod. syringe Drains
 Ethyl Chlor. in Tummy
 Cocaine long pencils

- ops A. aspiration. pus. followed by thoracocentesis by intercostal incision. 490 Maph
 See at 4.30. (see, D. Brock present)
 B. Improving. Wax in left ear. Glycerine syringing
 C. Arm-hand phlegmon improved.
 D. left varicocele. To be prep'd for operation
 E. Recurrence of R inguinal hernia. To be prepared for operation.

Wednesday 27th September

memo. D. Brock brings leg abscess case.
 Ethyl. 20. urine; cocaine: 100. Tummy. (A Capt Saltelli)
 See 30. Sept 16

Agenda

- Sadoma 12 ✓ Princigalli red dressing B
 " 19 ✓ Napoleone red dressing. Bone joint
 " 18 ✓ Matteni. wax B
 " 14 ✓ Polzacco. hernia } Screen. Urine
 " 22 ✓ Fioravanti. red dressing D phlegmon
 Elena 31 ✓ Tosselli Tum - car E
 " 39 ✓ Allegri chest. Discharge
 also Cadoma 15 ✓ Cabo (Tum) enema tomorrow
 " 17 ✓ Bondavalli elbow. to be dressing
 left Capitano Boccia.

- Cadoma 20 ✓ Jovino wrist shell wound first rule
 " 24 ✓ Mangiapinti F sig wound
 Elena 30 ✓ Frazzato S for wound

- A. an abscess. Incised phlegmon of R leg. Cocaine incision. Boric ac. Vas. dressing
 B. 2 years standing. Test Ur.
 C. 7 months. Test Ur
 D. Better. limited formentation now
 E. X-ray reported proof of Druse, to have Boric irrigation + Valclova
 F. 6 wounds + 1 fragment at 7. with bullet. Hemorrhage + hemolysis. Dressed. 11th rib fractured in all probability. Radiogram taken
 G. 1 bullet wound of thigh. flesh wound. Dressed



Thursday 28. September

17

Memo Test Principalli's Urine for Albumin

Agenda

Mollere

✓ Arrange Operations on M. Mollere
Calome 18.11. + M. Polizano for 10 tomorrow A
Diet for Calome

✓ 24. Mangiapinto. 2nd dressing C

✓ Note to Dr. Lavi about operations tomorrow

Cal 11. ✓ Principalli. has no albumin B

A Polizano's operation deferred on his

T. 100°. Cough. Continue

Cough Mixture + Camph Oil.

B. Tube out. not replaceable T 101°

C T. 103°. Suffering chest very sore
had anti tetanus 3 injected 2cc

Elms 30 Frassetto seen T. 99°. Doing well

Elms 31 Toselli. perforation sound. Sister to test
H. record it

Friday 29th September

Agenda.

✓ Test Mangiapinto's Urine. a Trace

Op 6 ✓ Mollere's Operation Various etc. 10. a.m.
Variable Double subcutaneous ligatures
visit.

Elms 30 Frassetto (Throat) T. 97°

31 Toselli (Ear) B

Calome 18.11 Polizano (Chest) T. 98° C

24 Mangiapinto (Throat) T 102° D

12 Principalli (Chest) T 100°

15 Calo (Tum) A

Captain Boccia doing very well

A Tympanic place in the throat
out Dr. Brock's opinion. AA

B. Right ear also deaf. Seems like
full of wax. Hygienic throat.

C. Bronchitic rales. Cough much
+ Camphor liniment

D. Slight albuminuria.

AA. Dr. Brock said him
will see him again

Enlarged spleen on subdiaphragmatic

abscess 2? seen in Elms 30

with Dr. Brock. T. 102°

Sweet. tympanites, apathy

Saturday 30th September

19

Agenda

- Calom 18 molleri . well
- 24 Mangiafanti well
- 12 Princigalli to rise
- 14 Pollizano coughs. A
- 15 Cabo a shade better
- 21 Pieroni (Trauma to Pericardium. (L. chui) ✓
- 20 Giovino . ulnar paralysis of finger

to finish visit, as I had to go to Macie with D. B.

Memo. See Bondavalli dressing tomorrow

A find composition of Stroke Cough Mixture. It is

Vin Sarsaparilla	5 gm
Tr. Cough Co	20 -
Syrup	25 -
Oz -	140 -
	150 -

from Capt. Battelli. Swelling much less. He is the military Prospector of the Province

Sunday 1st October

Agenda

- ✓ Cadorna 24. Bondavalli - dressing T. 100°. ? of brined spirit
- ✓ - 15 Cabo . (autoclave) . improving A
- ✓ - 14 Pollizano (chest wound) T. 99°
- ✓ - 12 Princigalli (chest wound) B - see 9
- ✓ - 20 Giovino (ulnar wrist) . more a little.
- ✓ - 21 Pieroni (shin perforation)
- ✓ - 18 Molleri (varic)
- ✓ - 24. Mangiafanti (scarab) T. 102° D
- ✓ F - 19 Mangiafanti (Radial A). Ang. Borici
- ✓ F - 22 Fioravanti (phlegmon) . Ang Bor
- ✓ 25. Mirandola . Remains splint C

- ✓ Elena 30 Frugello (thighs) . T. 98°
- ✓ 31 Toselli (ear) E

A have passive movement of wrist - fingers
 B - See Rescuerdo, see 9
 C - new support for leg
 D - Slight Gas Jaundice. Erosion irrigation
 T. 102°

F Elena 29. Allegretti

E H. 20. 10/10 - Borici irrigation
 ? Perf: sound.

Do Davis: patient Serotini in Costa ward. Head injury: vomiting: wound deferred a little. 3rd band after wound, deflected in Washington H

Opn 7 Trafford left frontal H

21

area 54 bone for meningitis squamous
subdural haematoma + extensive
fracture of internal table. Escaped gas
frontal. White dot: gas pressure negligible

F.F.F. fit to be dismissed to an Italian
hospital (evacuated) Capt D. Brock

G. Advised can be saved by operation.
Reverendo spoke to him and he
consented. Arrangements for tomorrow.
Dun. fixed for 10. Tomorrow

Monday 2nd October

Agenda

Sharpen Razors: seen to.

Op 8 Thoracostesis at 10 on Princigalli A

d'ant. 54 ✓ Serotini. Motor oculi haemiplegia right.

China 31 Toselli. Retained for T + dist. med. B.

Cad. 35 ✓ Mirandolo.

- 24 Mangiapiedi. Gas.

- 15 Calvo

3 scalpels sent to London to be sharpened

Quinto Car

Lieut Cordileone D

A. Drainage of intermuscular
abscess. Removal of fragment

of skull 2cm. broad. I have
eulosis. See his Elbow. (2)

B. Foment to mastoid bed.
T. 103°. In 50% can lotion.
Continue Valsalva

C. Complained of varicella,
a large one. Advised to
have it treated after his
wrist is well.

D. head wound - skull slight.
(has syphilis mouth
throat + glands). Put
on KJ. Ag nos: See
Dr Brock about evacuating
him. With D. Bi approval
sent to a venereal hospital.

Tuesday 3rd October

Agenda

10. visit new patients with D. Davis

Cad. 25 ✓ Mirandolo. by back splint A

- 12 ✓ Princigalli. dist. front. elbow same time.

China 31 Toselli mastoid B.

Cad. 24 ✓ Mangiapiedi. back.

- 15 ✓ Calvo

- 18 ✓ Molteni bed in a week yet

- 21 ✓ Pirroni slope 80° lotion. Thin Opie bed

Laosta 54 ✓ Serotini (D. Davis reports him better)

Cadone 22 Boaretto. Springfield. R. leg R6+
 C Fib. Co. front, upper $\frac{1}{4}$ plugged.
 Post. Tib. A. no pulse. Deformity leg.
 Left leg Transversing wound of calf.
 Bones entire. X Ray. mattress bed

Cadone 23 Danewari Horse rearing.
 D Pain in back (? bid) $\frac{1}{2}$ " shot
 X Ray - Simple fract L thigh middle
 A Hot bathing and massage
 B. Refrat to D. Brook require about
 treatment in a special hospital
 before meantime. But cannot be
 relied on. Is unfit for service in
 the field
 C Admitted late yesterday
 D Simple fracture of middle or upper
 third

Panetti. extensive wound L elbow around 8.30 P.M.
 9 cream AT had been injected - limb well dressed.
 Bed till tomorrow

Wednesday 4th October

Agenda.

Cadone 257 see Miranda. measure. X Rayogram A
 " 22 v Boaretto. ? of starch bandage X Ray B
 " 11 v Panetti. examine fully E
 " 23 v Danewari. measure X Ray. 96 cm C
 " 12 v Prizzigalli. tube now in place
 " 24 v Mangiafatti. insertion of foreign body D

Scarlioni seen. rather apathetic yet, but sister upsets him with.

Cadone 15 v Cabo. F

A 3 cm shortening $\approx 1\frac{1}{2}$ ". Radiogram of forearm with
 B. Soakage. Starch bandage not yet
 suitable: leave plug. T 103°
 C Both sides seem equal in length
 D - Sister to try to remove the foreign
 body
 E T. 98°, Increased wound of left
 supinator require. Rad. & ulnar
 Arteries pulsate. Radius seems to have
 escaped intact (?) Elbow motions painful
 L splint. Radiogram would
 Transversing wound outside R forearm
 All from a bomb
 F Cabo now says that bullet for operated
 said I will consider.
 See F F next page

E Risk of long ankylosis. Here freely

F. 10. 95° Begin removal of plug. FF

G Orange pus a bit: see 99 on 95 Oct

E H. Extension anasthesia + hypoaesthesia of part of L thigh
from division of cutaneous nerve. Of this wool

Memo See Scrothini in d. Costa ward, at 10 tomorrow
with D. Davis. See

Memo. D. Davis wishes to do anything that is done with
Dance and broken femur, & to be present @ Captain

Boccia Operation. May 50
FF Come from 3" below head of Tibia of Tibia (L. H. H. H.) seems

II. Bony mass displaced
III. Thousands of small fragments & capillary vessel.

Monday 9th October

Agenda

8.10. a.m. Scrothini d. Costa ward. 5th. with D.
Davis

8. Bile from Manciafieri. 24 Cadome

Y. Radiogram of Capt Boccia A

Y. Extension apparatus Dancovari 23 Cadome

A showed 4th finger piece (body in centre of fragments of
phalanx). The minute scale of metal at the 3rd
knuckle was on the palmar aspect of the bone.

8.10.30 a.m. Arranged Operations after 10. a.m. BB

8. Elong 30. Ham Radiogram taken

BB. Fragment from finger removed under

Ops Cocaine.

9.10 Fragment from thigh removed, after
failure of Cocaine, under Chloroform

Both operations were on Capt 28

Boccia

GG gave bile reaction in wound of the
thigh

Tuesday 10th October

Agenda

✓ Captain Boccia Dismiss. Stretcher

✓ Extension Apparatus

✓ Capt. 18. Mollani

✓ Micaudo. Joint fragments

* * * * from 2 pages back. Dr Brock
approved of the dismissal of all these
four patients: three of them being
Stretcher Cases: one (Poliziani) being
a sitting case

†. Being Cavalryman, Picconi was, by the
order of the Military authorities, not
dismissed. see 2 pages back

Wednesday 11th October

29

Agenda

- Cad 18 ✓ Moltani (kites)
- 21 ✓ Pirani (shin) blister.
- 28 ✓ Mirandolo - Count of fragments
- 23 ✓ Danovari Intestine apparent. Preparing
Elena 30 ✓ Fragetto ? Radiogram A
Cad 22 ✓ Boaretto (leg), splint on inner side

A. Feels touch & but not pain, nor heat,
nor cold.

Thursday 12th October

Mr Edney takes all day place

Agenda

- Cad 23 Danovari, intestine apparent (Seabrook) C
- 25 ✓ Mirandolo Count of fragments B. BB
- 21 ✓ Pirani shin. blister. D
- 18 ✓ Moltani knees.
- 24 ✓ Mangin (shin) A
- 12 ✓ Prinzigalli (chest)
- 15 ✓ Calvo (abdomen)
- 17 ✓ Bondavalli
Elena 30 Fragetto (Radiogram) E

Cad. 22 ✓ Boaretto (leg)

30

A Radiogram (?) showed neither foreign body
nor all fracture behind. AA

B 319 fragments counted in radiogram of leg

C Plaster removed. He extended at 2 P.M.
Sent used Dr. Louis. CC

D. No Casts made. Use Indian tin

A.A. Radiogram shows a
curious foreign body.
not a drainage
tube

and 7 big scales
of metal. Expected
fracture.



CC 2 kilograms traction & sand bags.
R=90cm. L=87cm.

Prostatic Retention Dr. Davis' case. Unsuccessful.

Fornication with Con. Inf. Dist. advised.

E Dr. Davis' screened "him" & found no
foreign body in the bullet track. Hence
probably only lacerated. Has operation

BB. Mr. Edney Counted 300 fragments

Gorizia

Friday 13th October

31

Agenda

- Cad. 23 v Danevari L. 85.5 cm : 1-1 lb more
 June 30 v Fragetto . palpate track . no great sensitivity
 Cad 14 v Mangiafuria palpate track A.M.
 - 15 v Cabo . cystitis

A. Says he has missed nothing . that nothing
 like a pencil was in his pocket when
 shots took . the bullet did not go through
 his pocket . Mass . 3 in his line
 tomorrow .

Saturday 14th October

Agenda

- Cad 24 v Mangiafuria exam tumor, consult D. Yaris A
 - 15 v Cabo . offer main operation B
 - 25 Danevari . increase weight 87.5 cm
 - 21 Pieroni shw.

June 30 Fragetto offer operation . improving . West
 Cad 25 Mirandola . Dorsal flexion going on

A. D. Yaris thinks it may be a safety-pin . 4 to
 use the fluorescent screen & see

B. offered + accepted operation . 10 tomorrow .
 Callisto drainage + Spartein Baggio one
 decision in each till

Sunday 15th October

32

Agenda

- Cad 15 v Cabo . 85 cm . formation . ordered
 Operation on Cabo at 10. A

Cad 23 v Danevari . measure weight 88 cm . 6.5 lbs
 - 12 Tosti . Fistula . 40 cm

A Operation

11.0 hrs incision parallel to Poupart's lig. 2 cm
 separating about 1 cm . Peritoneum fixed to Transversals
 Fascia + muscle . Cavity containing Gas
 sloughs + pus in left iliac region . from
 kidney to bladder . Ballot was not felt.
 evacuation of sloughs re. Callisto drainage.
 Shrapnel now seemed to need no explanation
 by aspirator . the patient's weakness
 prebade it.

Monday 16th October

Agenda

- Cad 23 Tosti . Operation at 10. B
 - 25 Danevari . measure A, 86 cm
 - 15 Cabo

June Ruggieri seen with Dr. Leavitt
 - Serotini - - - - - expectant

A 86 cm . add 1/2 child = 7 child = 15 1/2 lbs

19.00 hrs Fistula in ano left side, slit up under
B Chloroform

Tuesday 17th October

33

Agenda

- Full wound visit.
Special Points
- cat 12 Totti see wound
" 19 Danevski ~~measles~~
25 Mirandola don't fit for plaster
18 Molloni ~~in~~ sit up a little
15 Cabo very weak. likely to die
12 Principalli ordering band of foot. Test ~~lesion~~
23 Bondavelli.
24 Mangikint T 103. ~~but~~ in 6 hrs
22 Boaretto. Tibial neck fracture. As
Totti
21 Pavoni may walk
30 Monti R hip fracture. Recd. 8
19 Danevski 85.5 lb : 86.5 lb
Alena 30 Frazzetti open trauma, great pain

A of personal nerve unimpaired

B Prepare for operation

Wednesday (18th October)

34

Agenda

- Operation at 10.2 AM
Test Principalli Urin. No Albumen
- 12 Totti see wound. well
15 Cabo artificial
20 Monti due to
19 Danevski measles 86 : 87.5 R
13th Open Resection of Traumatic Neuroma
Frazzetti. Alena 30. Chloroform. Wound
along wound. at inner end a traumatic neuroma on branch of
Ant. Crural N. nerve stretching,
excision of neuroma, nerve suture.

Thursday 19th October

Agenda

- cat 10 Monti order slightly TC.
" 19 Danevski 88 Kilo = 17.6 lbs
" 12 Totti see wound.
" 15 Cabo very feeble. Stop Calicost tonight
Alena 30 Frazzetti. Pain seems gone
cat 18 Molloni arrange change of hospital
Gambelli Pavoni Reported to Mr. Pugh
with Brooke. I self Rest Alena 11 tomorrow

Friday 20th October

35

agenda

10 a.m. Radical Cure (Hernia) Monti A
11 a.m. Sigmoid rectal Abscess Perini B

visit:

Home 30 Frasetti. 5 ft. bandage. no pain now
Cad 19 C Danavari. measure weight. got 9 Kilo = 19.8 lbs
15 Cabo. good appetite. somewhat improved.

14th Opn A Radical Cure (maecus) of Right
Oblique Inguinal Hernia (radical)
15th Opn B. Sigmoid rectal Abscess & blind Sigmoid
Fistula.

C Left leg till 85 cm. fresh the fracture.

Saturday 21st October

agenda Full ward visit

Cad 15 V new Case, various veins Vignati A
- 19 V Danavari. has 19.8 lbs. to 10 Kilo = 22 lbs
- 11 V Perini. Sigmoid Abscess.
- 20 V Monti. R. Sigmoid Hernia
- 22 V Frasetti. Dress. change Ward for visit
Cad 15 V Cabo Dress. Distal drainage stopped
- 18 V Montini. various veins
- 11 V Lotti fistula. Dress
- 25 V Mirandolo Dress. Plaster tomorrow etc

- 12 V Pinzagalli Dress. Tonic Mist B 36
- 22 V Bandavalli Dress. explain future & pain
- 24 V Mangalardi Dress.
- 22 V Boaratti Dress

A. 3 veins R. need leg brace. Distal drainage. Next symptoms.
Digital pulse 50 or higher. Dr. Brock to heart

B. Fracture left arm now united. Use only sling.

V. Pironi Cadman 21. Sigmoid peritonitis
not improved. Mass radiogram

3 new Cases seen 5 P.M.

Visit. 5 Sciarra. evulsed wound of left knee was fistula
no effusion. fistula intact. Granul.
- 7 Barrauca. Combs Fract right leg. x Ray
continued wound left leg. Trifling
- 1 Cursolo Fract. left of R. foot.

Sunday 22nd October

agenda

Plaster bandage on Mirandolo's leg

Cad 20 Monti. (Hernia) tympanites. Castor Oil

Visit 3 Costa (nose) A

Cad 15 Vignati. Dr. Brock reports nothing serious
about heart, slight hypertrophy of left
ventricle & apex beat two finger left.
possibly from a former pericarditis.
Patient sleeps breathless on reclining &
walking. pain in cardiac region.

Cad 19 Danavari 11 Chilo = 24 lbs

Distal -
A. Fracture of nasal B. bones + nasal Cartilage
Replaced. Vacuumated contained wound of the left
side of the nose.
2 small 1/2 cm contained wounds on occiput
Have antibioticum injection at once. (Mr.
Smith).

Monday 23rd October

Radome 15 Vignati variis, humil, desinere. ^E _{thin few days}
- 19 C. Barnerari ... massae, weight 6600. 12 cells
- 11 Berini. Isid. Rat. E
- 10 Mulle Rad. Can. Hornin. 1st infected E
- 15 Cabo. cranchie. stronger
* - 18 Molleri variis. E
- 12 Totti. foliis, wanted no penicillina E
- 15 Mirandoli leg. F
- 11 Princigalli. chest. F
* - 23 Bonhauelli. elbow A
- 24 Mangiarotti. Thorax F
- 22 Bonelli. Tibia. F
- 11 Puimi. pede. K.D. a Ray. Ag. nos. locally B
* Vitorio 1 Fragelli hum. suture A E
- 1 Cunrolo. post. hie. B
- 5 Sciani. petella x Ray C G
- 7 Banaggi. leg. tract x Ray D G
- 2 Cata. nose E H

A. may be dis. missed on Barrella Class II

B. Rad. signum shows faint thickening?

C. Rad. signum shows no foreign body. Has Ear
D. Rad. signum shows Tibia uloni fractura
first up in back splint with foot
piece.
good off

Vitorio H Muller L hand  granada I
orig. ray

Vitorio S Faragi front. lobe of bottle feet J

Radome 13 Montagnani contract. of wound on
up. tube. 1st from nose. found 1st of 2 high. 1st J

Radome 26 Montagnani front. lobe of bottle feet
congestion, oedema, acid J
vesication. 3 x 100 Bone
dusting.

E. Instructed Mr. Smith to give Anti-
Lithemia P. injection.

F. To have Antibioticum injection on 26th

G. - - - - - 31st

H. - - - - - 29th

I. - - - - - 30th

J. - - - - - 25th

if not already injected.

Mr. Smith was instructed in writing
regarding all the above injections. - to
repeat on 24th Day. on every case when he
injected in last past time.

* Dismissed.

Wednesday 24th October

very brief visit at 6 a.m. chiefly about

Calvo who seems to be developing a faecal fistula.
was about at Caporetto

Wednesday 25th October

Inquire about the Anti-tetanic injections being done and
reported to Mr. Pagani - are being done alright

1. Faragi (prostate)
2. Muller's ulcer of hand x-ray
3. Costa nose
7. Barugga leg fracture
* 5. Sciani genital. Ears. Valsalva.
1. Curcio prostate
Cadorna 26. Montanelli varicella. some left blisters
13. Montagnani sharp point anturion. got photo of it
21. Piccini nose
22. Bonello fibro fracture
24. Mangiapane Thorax skin. mag rim.
12. Principalli chest wound.
25. Minandolo leg. leg up.
12. (Zoli) fistula
15. Calvo abdomen. no sign of faecal fistula: A
20. Monti. Red cross. 15. intension.
* 11. Piccini. Dishes. not rectal
19. Cammeroni. measure leg 13. 15. 17. 19. 21. 23. 25. 27. 29. 31. 33. 35. 37. 39. 41. 43. 45. 47. 49. 51. 53. 55. 57. 59. 61. 63. 65. 67. 69. 71. 73. 75. 77. 79. 81. 83. 85. 87. 89. 91. 93. 95. 97. 99. 101. 103. 105. 107. 109. 111. 113. 115. 117. 119. 121. 123. 125. 127. 129. 131. 133. 135. 137. 139. 141. 143. 145. 147. 149. 151. 153. 155. 157. 159. 161. 163. 165. 167. 169. 171. 173. 175. 177. 179. 181. 183. 185. 187. 189. 191. 193. 195. 197. 199. 201. 203. 205. 207. 209. 211. 213. 215. 217. 219. 221. 223. 225. 227. 229. 231. 233. 235. 237. 239. 241. 243. 245. 247. 249. 251. 253. 255. 257. 259. 261. 263. 265. 267. 269. 271. 273. 275. 277. 279. 281. 283. 285. 287. 289. 291. 293. 295. 297. 299. 301. 303. 305. 307. 309. 311. 313. 315. 317. 319. 321. 323. 325. 327. 329. 331. 333. 335. 337. 339. 341. 343. 345. 347. 349. 351. 353. 355. 357. 359. 361. 363. 365. 367. 369. 371. 373. 375. 377. 379. 381. 383. 385. 387. 389. 391. 393. 395. 397. 399. 401. 403. 405. 407. 409. 411. 413. 415. 417. 419. 421. 423. 425. 427. 429. 431. 433. 435. 437. 439. 441. 443. 445. 447. 449. 451. 453. 455. 457. 459. 461. 463. 465. 467. 469. 471. 473. 475. 477. 479. 481. 483. 485. 487. 489. 491. 493. 495. 497. 499. 501. 503. 505. 507. 509. 511. 513. 515. 517. 519. 521. 523. 525. 527. 529. 531. 533. 535. 537. 539. 541. 543. 545. 547. 549. 551. 553. 555. 557. 559. 561. 563. 565. 567. 569. 571. 573. 575. 577. 579. 581. 583. 585. 587. 589. 591. 593. 595. 597. 599. 601. 603. 605. 607. 609. 611. 613. 615. 617. 619. 621. 623. 625. 627. 629. 631. 633. 635. 637. 639. 641. 643. 645. 647. 649. 651. 653. 655. 657. 659. 661. 663. 665. 667. 669. 671. 673. 675. 677. 679. 681. 683. 685. 687. 689. 691. 693. 695. 697. 699. 701. 703. 705. 707. 709. 711. 713. 715. 717. 719. 721. 723. 725. 727. 729. 731. 733. 735. 737. 739. 741. 743. 745. 747. 749. 751. 753. 755. 757. 759. 761. 763. 765. 767. 769. 771. 773. 775. 777. 779. 781. 783. 785. 787. 789. 791. 793. 795. 797. 799. 801. 803. 805. 807. 809. 811. 813. 815. 817. 819. 821. 823. 825. 827. 829. 831. 833. 835. 837. 839. 841. 843. 845. 847. 849. 851. 853. 855. 857. 859. 861. 863. 865. 867. 869. 871. 873. 875. 877. 879. 881. 883. 885. 887. 889. 891. 893. 895. 897. 899. 901. 903. 905. 907. 909. 911. 913. 915. 917. 919. 921. 923. 925. 927. 929. 931. 933. 935. 937. 939. 941. 943. 945. 947. 949. 951. 953. 955. 957. 959. 961. 963. 965. 967. 969. 971. 973. 975. 977. 979. 981. 983. 985. 987. 989. 991. 993. 995. 997. 999. 1001. 1003. 1005. 1007. 1009. 1011. 1013. 1015. 1017. 1019. 1021. 1023. 1025. 1027. 1029. 1031. 1033. 1035. 1037. 1039. 1041. 1043. 1045. 1047. 1049. 1051. 1053. 1055. 1057. 1059. 1061. 1063. 1065. 1067. 1069. 1071. 1073. 1075. 1077. 1079. 1081. 1083. 1085. 1087. 1089. 1091. 1093. 1095. 1097. 1099. 1101. 1103. 1105. 1107. 1109. 1111. 1113. 1115. 1117. 1119. 1121. 1123. 1125. 1127. 1129. 1131. 1133. 1135. 1137. 1139. 1141. 1143. 1145. 1147. 1149. 1151. 1153. 1155. 1157. 1159. 1161. 1163. 1165. 1167. 1169. 1171. 1173. 1175. 1177. 1179. 1181. 1183. 1185. 1187. 1189. 1191. 1193. 1195. 1197. 1199. 1201. 1203. 1205. 1207. 1209. 1211. 1213. 1215. 1217. 1219. 1221. 1223. 1225. 1227. 1229. 1231. 1233. 1235. 1237. 1239. 1241. 1243. 1245. 1247. 1249. 1251. 1253. 1255. 1257. 1259. 1261. 1263. 1265. 1267. 1269. 1271. 1273. 1275. 1277. 1279. 1281. 1283. 1285. 1287. 1289. 1291. 1293. 1295. 1297. 1299. 1301. 1303. 1305. 1307. 1309. 1311. 1313. 1315. 1317. 1319. 1321. 1323. 1325. 1327. 1329. 1331. 1333. 1335. 1337. 1339. 1341. 1343. 1345. 1347. 1349. 1351. 1353. 1355. 1357. 1359. 1361. 1363. 1365. 1367. 1369. 1371. 1373. 1375. 1377. 1379. 1381. 1383. 1385. 1387. 1389. 1391. 1393. 1395. 1397. 1399. 1401. 1403. 1405. 1407. 1409. 1411. 1413. 1415. 1417. 1419. 1421. 1423. 1425. 1427. 1429. 1431. 1433. 1435. 1437. 1439. 1441. 1443. 1445. 1447. 1449. 1451. 1453. 1455. 1457. 1459. 1461. 1463. 1465. 1467. 1469. 1471. 1473. 1475. 1477. 1479. 1481. 1483. 1485. 1487. 1489. 1491. 1493. 1495. 1497. 1499. 1501. 1503. 1505. 1507. 1509. 1511. 1513. 1515. 1517. 1519. 1521. 1523. 1525. 1527. 1529. 1531. 1533. 1535. 1537. 1539. 1541. 1543. 1545. 1547. 1549. 1551. 1553. 1555. 1557. 1559. 1561. 1563. 1565. 1567. 1569. 1571. 1573. 1575. 1577. 1579. 1581. 1583. 1585. 1587. 1589. 1591. 1593. 1595. 1597. 1599. 1601. 1603. 1605. 1607. 1609. 1611. 1613. 1615. 1617. 1619. 1621. 1623. 1625. 1627. 1629. 1631. 1633. 1635. 1637. 1639. 1641. 1643. 1645. 1647. 1649. 1651. 1653. 1655. 1657. 1659. 1661. 1663. 1665. 1667. 1669. 1671. 1673. 1675. 1677. 1679. 1681. 1683. 1685. 1687. 1689. 1691. 1693. 1695. 1697. 1699. 1701. 1703. 1705. 1707. 1709. 1711. 1713. 1715. 1717. 1719. 1721. 1723. 1725. 1727. 1729. 1731. 1733. 1735. 1737. 1739. 1741. 1743. 1745. 1747. 1749. 1751. 1753. 1755. 1757. 1759. 1761. 1763. 1765. 1767. 1769. 1771. 1773. 1775. 1777. 1779. 1781. 1783. 1785. 1787. 1789. 1791. 1793. 1795. 1797. 1799. 1801. 1803. 1805. 1807. 1809. 1811. 1813. 1815. 1817. 1819. 1821. 1823. 1825. 1827. 1829. 1831. 1833. 1835. 1837. 1839. 1841. 1843. 1845. 1847. 1849. 1851. 1853. 1855. 1857. 1859. 1861. 1863. 1865. 1867. 1869. 1871. 1873. 1875. 1877. 1879. 1881. 1883. 1885. 1887. 1889. 1891. 1893. 1895. 1897. 1899. 1901. 1903. 1905. 1907. 1909. 1911. 1913. 1915. 1917. 1919. 1921. 1923. 1925. 1927. 1929. 1931. 1933. 1935. 1937. 1939. 1941. 1943. 1945. 1947. 1949. 1951. 1953. 1955. 1957. 1959. 1961. 1963. 1965. 1967. 1969. 1971. 1973. 1975. 1977. 1979. 1981. 1983. 1985. 1987. 1989. 1991. 1993. 1995. 1997. 1999. 2001. 2003. 2005. 2007. 2009. 2011. 2013. 2015. 2017. 2019. 2021. 2023. 2025. 2027. 2029. 2031. 2033. 2035. 2037. 2039. 2041. 2043. 2045. 2047. 2049. 2051. 2053. 2055. 2057. 2059. 2061. 2063. 2065. 2067. 2069. 2071. 2073. 2075. 2077. 2079. 2081. 2083. 2085. 2087. 2089. 2091. 2093. 2095. 2097. 2099. 2101. 2103. 2105. 2107. 2109. 2111. 2113. 2115. 2117. 2119. 2121. 2123. 2125. 2127. 2129. 2131. 2133. 2135. 2137. 2139. 2141. 2143. 2145. 2147. 2149. 2151. 2153. 2155. 2157. 2159. 2161. 2163. 2165. 2167. 2169. 2171. 2173. 2175. 2177. 2179. 2181. 2183. 2185. 2187. 2189. 2191. 2193. 2195. 2197. 2199. 2201. 2203. 2205. 2207. 2209. 2211. 2213. 2215. 2217. 2219. 2221. 2223. 2225. 2227. 2229. 2231. 2233. 2235. 2237. 2239. 2241. 2243. 2245. 2247. 2249. 2251. 2253. 2255. 2257. 2259. 2261. 2263. 2265. 2267. 2269. 2271. 2273. 2275. 2277. 2279. 2281. 2283. 2285. 2287. 2289. 2291. 2293. 2295. 2297. 2299. 2301. 2303. 2305. 2307. 2309. 2311. 2313. 2315. 2317. 2319. 2321. 2323. 2325. 2327. 2329. 2331. 2333. 2335. 2337. 2339. 2341. 2343. 2345. 2347. 2349. 2351. 2353. 2355. 2357. 2359. 2361. 2363. 2365. 2367. 2369. 2371. 2373. 2375. 2377. 2379. 2381. 2383. 2385. 2387. 2389. 2391. 2393. 2395. 2397. 2399. 2401. 2403. 2405. 2407. 2409. 2411. 2413. 2415. 2417. 2419. 2421. 2423. 2425. 2427. 2429. 2431. 2433. 2435. 2437. 2439. 2441. 2443. 2445. 2447. 2449. 2451. 2453. 2455. 2457. 2459. 2461. 2463. 2465. 2467. 2469. 2471. 2473. 2475. 2477. 2479. 2481. 2483. 2485. 2487. 2489. 2491. 2493. 2495. 2497. 2499. 2501. 2503. 2505. 2507. 2509. 2511. 2513. 2515. 2517. 2519. 2521. 2523. 2525. 2527. 2529. 2531. 2533. 2535. 2537. 2539. 2541. 2543. 2545. 2547. 2549. 2551. 2553. 2555. 2557. 2559. 2561. 2563. 2565. 2567. 2569. 2571. 2573. 2575. 2577. 2579. 2581. 2583. 2585. 2587. 2589. 2591. 2593. 2595. 2597. 2599. 2601. 2603. 2605. 2607. 2609. 2611. 2613. 2615. 2617. 2619. 2621. 2623. 2625. 2627. 2629. 2631. 2633. 2635. 2637. 2639. 2641. 2643. 2645. 2647. 2649. 2651. 2653. 2655. 2657. 2659. 2661. 2663. 2665. 2667. 2669. 2671. 2673. 2675. 2677. 2679. 2681. 2683. 2685. 2687. 2689. 2691. 2693. 2695. 2697. 2699. 2701. 2703. 2705. 2707. 2709. 2711. 2713. 2715. 2717. 2719. 2721. 2723. 2725. 2727. 2729. 2731. 2733. 2735. 2737. 2739. 2741. 2743. 2745. 2747. 2749. 2751. 2753. 2755. 2757. 2759. 2761. 2763. 2765. 2767. 2769. 2771. 2773. 2775. 2777. 2779. 2781. 2783. 2785. 2787. 2789. 2791. 2793. 2795. 2797. 2799. 2801. 2803. 2805. 2807. 2809. 2811. 2813. 2815. 2817. 2819. 2821. 2823. 2825. 2827. 2829. 2831. 2833. 2835. 2837. 2839. 2841. 2843. 2845. 2847. 2849. 2851. 2853. 2855. 2857. 2859. 2861. 2863. 2865. 2867. 2869. 2871. 2873. 2875. 2877. 2879. 2881. 2883. 2885. 2887. 2889. 2891. 2893. 2895. 2897. 2899. 2901. 2903. 2905. 2907. 2909. 2911. 2913. 2915. 2917. 2919. 2921. 2923. 2925. 2927. 2929. 2931. 2933. 2935. 2937. 2939. 2941. 2943. 2945. 2947. 2949. 2951. 2953. 2955. 2957. 2959. 2961. 2963. 2965. 2967. 2969. 2971. 2973. 2975. 2977. 2979. 2981. 2983. 2985. 2987. 2989. 2991. 2993. 2995. 2997. 2999. 3001. 3003. 3005. 3007. 3009. 3011. 3013. 3015. 3017. 3019. 3021. 3023. 3025. 3027. 3029. 3031. 3033. 3035. 3037. 3039. 3041. 3043. 3045. 3047. 3049. 3051. 3053. 3055. 3057. 3059. 3061. 3063. 3065. 3067. 3069. 3071. 3073. 3075. 3077. 3079. 3081. 3083. 3085. 3087. 3089. 3091. 3093. 3095. 3097. 3099. 3101. 3103. 3105. 3107. 3109. 3111. 3113. 3115. 3117. 3119. 3121. 3123. 3125. 3127. 3129. 3131. 3133. 3135. 3137. 3139. 3141. 3143. 3145. 3147. 3149. 3151. 3153. 3155. 3157. 3159. 3161. 3163. 3165. 3167. 3169. 3171. 3173. 3175. 3177. 3179. 3181. 3183. 3185. 3187. 3189. 3191. 3193. 3195. 3197. 3199. 3201. 3203. 3205. 3207. 3209. 3211. 3213. 3215. 3217. 3219. 3221. 3223. 3225. 3227. 3229. 3231. 3233. 3235. 3237. 3239. 3241. 3243. 3245. 3247. 3249. 3251. 3253. 3255. 3257. 3259. 3261. 3263. 3265. 3267. 3269. 3271. 3273. 3275. 3277. 3279. 3281. 3283. 3285. 3287. 3289. 3291. 3293. 3295. 3297. 3299. 3301. 3303. 3305. 3307. 3309. 3311. 3313. 3315. 3317. 3319. 3321. 3323. 3325. 3327. 3329. 3331. 3333. 3335. 3337. 3339. 3341. 3343. 3345. 3347. 3349. 3351. 3353. 3355. 3357. 3359. 3361. 3363. 3365. 3367. 3369. 3371. 3373. 3375. 3377. 3379. 3381. 3383. 3385. 3387. 3389. 3391. 3393. 3395. 3397. 3399. 3401. 3403. 3405. 3407. 3409. 3411. 3413. 3415. 3417. 3419. 3421. 3423. 3425. 3427. 3429. 3431. 3433. 3435. 3437. 3439. 3441. 3443. 3445. 3447. 3449. 3451. 3453. 3455. 3457. 3459. 3461. 3463. 3465. 3467. 3469. 3471. 3473. 3475. 3477. 3479. 3481. 3483. 3485. 3487. 3489. 3491. 3493. 3495. 3497. 3499. 3501. 3503. 3505. 3507. 3509. 3511. 3513. 3515. 3517. 3519. 3521. 3523. 3525. 3527. 3529. 3531. 3533. 3535. 3537. 3539. 3541. 3543. 3545. 3547. 3549. 3551. 3553. 3555. 3557. 3559. 3561. 3563. 3565. 3567. 3569. 3571. 3573. 3575. 3577. 3579. 3581. 3583. 3585. 3587. 3589. 3591. 3593. 3595. 3597. 3599. 3601. 3603. 3605. 3607. 3609. 3611. 3613. 3615. 3617. 3619. 3621. 3623. 3625. 3627. 3629. 3631. 3633. 3635. 3637. 3639. 3641. 3643. 3645. 3647. 3649. 3651. 3653. 3655. 3657. 3659. 3661. 3663. 3665. 3667. 3669. 3671. 3673. 3675. 3677. 3679. 3681. 3683. 3685. 3687. 3689. 3691. 3693. 3695. 3697. 3699. 3701. 3703. 3705. 3707. 3709. 3711. 3713. 3715. 3717. 3719. 3721. 3723. 3725. 3727. 3729. 3731. 3733. 3735. 3737. 3739. 3741. 3743. 3745. 3747. 3749. 3751. 3753. 3755. 3757. 3759. 3761. 3763. 3765. 3767. 3769. 3771. 3773. 3775. 3777. 3779. 3781. 3783. 3785. 3787. 3789. 3791. 3793. 3795. 3797. 3799. 3801. 3803. 3805. 3807. 3809. 3811. 3813. 3815. 3817. 3819. 3821. 3823. 3825. 3827. 3829. 3831. 3833. 3835. 3837. 3839. 3841. 3843. 3845. 3847. 3849. 3851. 3853. 3855. 3857. 3859. 3861. 3863. 3865. 3867. 3869. 3871. 3873. 3875. 3877. 3879. 3881. 3883. 3885. 3887. 3889. 3891. 3893. 3895. 3897. 3899. 3901. 3903. 3905. 3907. 3909. 3911. 3913. 3915. 3917. 3919. 3921. 3923. 3925. 3927. 3929. 3931. 3933. 3935. 3937. 3939. 3941. 3943. 3945. 3947. 3949. 3951. 3953. 3955. 3957. 3959. 3961. 3963. 3965. 3967. 3969. 3971. 3973. 3975. 3977. 3979. 3981. 3983. 3985. 3987. 3989. 3991. 3993. 3995. 3997. 3999. 4001. 4003. 4005. 4007. 4009. 4011. 4013. 4015. 4017. 4019. 4021. 4023. 4025. 4027. 4029. 4031. 4033. 4035. 4037. 4039. 4041. 4043. 4045. 4047. 4049. 4051. 4053. 4055. 4057. 4059. 4061. 4063. 4065. 4067. 4069. 4071. 4073. 4075. 4077. 4079. 4081. 4083. 4085. 4087. 4089. 4091. 4093. 4095. 4097. 4099. 4101. 4103. 4105. 4107. 4109. 4111. 4113. 4115. 4117. 4119. 4121. 4123. 4125. 4127. 4129. 4131. 4133. 4135. 4137. 4139. 4141. 4143. 4145. 4147. 4149.

Saturday 28th October

Agenda

The new patient B Martin
 Cadone 3. Mantagnani. photograph
 19. Cammerari. measure A. 14 Kilo
 15. Calvo

Dismissals. Came Mr. Paglin the names of the following
 as fit for dismissal.

Scianni. 5 Vittorio

~~Scianni~~ X ~~Scianni~~ Kach Fild Curo

Mangiapinti 24 Cadone. Shilko Curo 11

A. 26 cm h: 87 cm Right. plastic Dressing, remove
 3 Kilostrams, remove plastic Formosa

B. Reported by Santa Povera as having fever and
 diarrhoea: 15 min Dr. Ofici only 2 hours:
 between 1000000: radiograph tonight.

Sunday 29th October

Agenda

Elena 30.

The new patient Martin X aged A

Ad. 13. Mantagnani. photograph breast

19. Cammerari. refit. 11 Kilo 36 x 87

15. Calvo

26. Montandoli. post-bite

21. Pirroni. nose. Kach bid

24. Mangiapinti. Left.

22. Borretto. skin. fit

12. Princiagalli. chest

15. Minicardolo. Kach at outer wound, bed elevation

12. [Totti]. fistula

20. Melli. Red ear Markis. may rise

11. Perrini. back. chest

14. Vignati. vomit. chest

17. Finicato. ray. Sacro-iliac pain

Vittorio 11. Mulleri. hand

6. Faragi. fistula

3. Costa. nose

7. Barozzi. leg fracture

* 5. Scianni. petiole. dismissed with ear bandage

1. Camerolo. fistula

A. 1. wrist. Haversing wound through Slight
 process of Radius. Disinfect & leave. To Operate
 in 4-5 days of thigh, entrance behind knee. May
 exit at T. Vag. fem. or urethra. Bone probably spared. 10
 x Rayed. All four wounds from same rifle bullet.
 The radiograph showed only fracture of distal
 process of left radius. Transfer to Elena 30
 * may be dismissed

Monday 30th October

Agenda

Elena 30. Martin. wrist-thigh. Disinfect & leave A

Vittorio 11. Mulleri. hand

3. Costa. nose

Cadone 19. Cammerari. 87.5: 84.5

15. Calvo

12. Princiagalli

20. Melli. hand

* 17. Finicato. sacro-iliac.

A Dr Brock. Has his typhoid fever? He has
 also had better fit.

* Reported to Mr. Paglin as suit after 6 p.m. 31st

Lombardo Pietri.

Tuesday 31st October

Agenda

Elona 30. Martini. Dr. Brock is having his blood examined for leuc.

See wounds of unit & thigh dressed

Carlone 19 Cannavari, measures & weight 86 lb; series weight

- * - 15 Cabo T. iii
- * - 26 Montanella front bill see iii
- * - 21 Pieroni made, see. & Martin: double double (19 gram)
- * - 22 Bonelli. Tibio Fibula
- * - 12 Prinaigalli.
- * - 25 Mirandol
- * - 12 Chelli fistula
- * - 11 Parini duck. nest.
- * - 20 Monte. R. & G. of Humeri see. Haemodiplo. 3 from vein
- * - 14 Vignati. varic. heart. G. Tormentaria
- * - 17 Fincati. saw. iliac. neck glandage i
- * - 4 Muller. hand. Radial nerve. skin tendon of hand
- * - 6 Farago front bill iii
- * - 3 Casta nose. 4 week & dirty
- * - 7 Burrizzo leg fracture
- * - 1 Cunzio front bill iii

* Could go, reported (with Mado) to Mrs. Puyton
Cadorna Ward is being cleaned today: brief visit.

Wednesday 1st November

Agenda

A

16th Opia varicose veins. Vignati end 14.

Cad 19 Cannavari 89 left !!! 89 Right. R. arm
1. Bilogram

A Vaccara veins of right leg tied in 7 places

Vittorio 3. Giannuzzi. new case, admitted today. T. 104°.

wounded in grenade. 31. Oct:

a. a plugged wound 2 cm. lacerated on inner side of
left leg. Both bones possibly broken
b. 2 punctured wounds on left lower third of left
thigh. Very tender. Put in a back & foot
splint, under H. & G. if necessary.
arteria & arteria in libid. Arteries
cut off. Radiogram ordered.

2 new Cases admitted 2.30 P.M.

a. Bombard wound of leg near Cassuli

b. wound of shoulder.

put to bed & comforted Magaga

[Handwritten signature]
Cassuli

Thursday 20 November

7-30. 9 am

- Vitt 1. Magoga shoulder wound B
- 10 Cassuli leg & ear wound - Ray A
Cad 14 Vignali still high T F
Cannevari 86 & 87.5
Vitt 3 Giassugli broken leg. C left leg

agenda

see to radiograms

V Giassugli thigh
leg

Cabo

Cannevari H

see to cases

Muller's swilled hand D

much hamoflysis E

A order in Ray 4th knee. Swelled knee. scratches
of left ear.

B Tamponchia amble. Scapula: hammer seems
intact. Scapula? wound over Sup. Spine
Fossa. X Rays

C Radiogram shows 3 fragments inside
laminar, also comminuted fracture of
Femur into fragments in canal
below. T. 102

Many face scratches. 3 wounds inside thigh
plus removal

D Tamponchia gone

E hamoflysis gone

F. T. 102. Wound Ding White

G. in X Rays

H. 89 & 90. X Rays

Prunizale. Ask Dr. Brock to
report on his chest. R

Office Mr. de Visé's Case. Left foot

Petraglia sprain of ankle a month ago. Pro-
bably about osteomyelitis. X Rays. (a) both
b) right. (c) left ankle. L

K Report suspicious abscess, & possible focus in pleura
below - Have another operation

Burns 126 Gambaldo suppurating
bubo. left. X Rays

Persiggo 53 Costa. (wound) (femur) (femur) (femur) (femur)
affair with sprain Rad. ulna. X Rays

Perra 55 Costa. Scapula, wound on. R & L

Arzani 60 Costa. femur. both

L. See him 2. O.M. Tomorrow. See also
the November

Friday 3rd November

Agenda

- ✓ See Radiogram ^{Teniente} ~~Petraglia~~ ^{Officer} Urgent E
 ✓ also. if ~~Magogo~~ ^{Magogo} radiogram of
 Vitr. 1 ✓ Magogo. Superficial wound B
~~Giannini~~ ^{Calvo} ~~disfranch~~
 ✓ Calvo ^{disfranch}
 ✓ Cammeari ^{disfranch}
 Vitr. 10. ✓ Cassali. knee. D ✓
 Costa 53 ✓ Perigo ^{fracture} A ✓
 " 55 ✓ ~~Pera~~ ^{Pera} scapula C ✓

Ward work

- ✓ Garibaldi. 126 Buono. fracture of scapula
 ✓ Cadorna 19 Cammeari G
 " 14 Vignati varic

2 P.M. See Officer ~~Petraglia~~ ^{Teniente}. H

- A. F ~~fracture~~ ^{fracture} from inner side of Radius
 B. Humerus & scapula intact? Foreign body
^{Repeat Radiogram}
 C. Bones intact. Roundish foreign body 1"
 below coronoid process
 D. Foreign body 1 1/2" above knee joint at level
 of knee.
 Visit in Costa. no 53. ~~Perigo~~ ^{Perigo} test sensation of
 nerves of forearm F
 no 55. ~~Pera~~ ^{Pera} scapula C
 E Fracture far attachment of tip
 of internal malleolus

F Radius, ulna, & median sacral area perfect

G 89.4 cm both sides

[Vitr. 10] Martini. from wrist distal of Radius.
 Costa 30 } wrist-bite. Thigh wound above knee joint
 as usual:

H advised to get leave (or its nearest equivalent) in 6
 weeks, as bone is still ununited, weak stiffness,
 walk less than usual pace, have not done
 massage.

Saturday 4th November

Agenda

Principalli cas. 32. of A
 Buono 126 Garib of B

Enquire Radiogram. Magogo Vitr. 1 F

" Calvo Cas. 15 C

" Cammeari " 19 D

" Cassali Vitr. 10 E

" Perigo Cas. 53 ^{disfranch}

" Pera Cas. 55 ^{found}

Visit

Martini Vitr. 10 Costa 30. hand. scapula still

Cammeari Cas. 19. 87. 2. both sides

Situation of Cassali's Wound ^{Dayton} Report Vitr. 10

" " Perigo " " Costa 53

" " Pera " " 55

Petraglia Tent. applied for his radiogram. Reported lost - 1st - 1st
 message to make a copy.

2 P.M. Two cases in Costa Ward 5 on exam

17th Operation

- A. Acc. anastomosis. Thoracoplasty
9 cm left 10th rib removed. Pleura cleaned
washed out. Large opening left.
- B. Referred operation. Referred to Dr. Brock, &
advised her dissection, especially in her case
was, & considered a venereal bubo.

Costa Pacini abrasion of Right palm from
O.P. full on earth. Antit. serum injected
trimming, disinfection, dressing wash
sluig. Seen at 1.25 P.M.

Gen. 87. Savini Right leg up to abrasion &
contusion from a big stone from explosion
of shell. Tetanus serum

Gen 86 Balestrini - shell splinter driven in
2nd below balls of toes, Enslaved forearm
lacerated wound

Costa 50 Giavino - lacerated & shell
wound over lower end of left ulna
3 cm. irregular. Ray

Costa 52 Capriotti
Bruise of R. shoulder from falling
in of trench, & trench post for
working & off line.

Gen. 85 Tosini
Trench feet 3rd out

Costa 53 Persico Left forearm
middle 3rd traversing wound?
from shell. Forearm bones detached
x Ray. Seen to. See above
3rd & 4th metacarpals.

C Radiogram showed the bullet low lying &
the level of the lower end of the left
kidney.

D. Radiogram showed longitudinal displacement
most almost gone, but lateral displacement
still existing.

E Cassali. Radiogram showed foreign body, a
fragment of shell 14" above knee joint.
Fracture behind level of left femur. T 105.
Elevation into knee joint. 1240 measure
taken.

F. Haematoma over left scapula, &
scapula bullet (?) in adherent, as
shown by 1st & 2nd radiograms

Heavy fog, working from 9 a.m. to 5 p.m.
Weather fixed, but fit for work a little more

Sunday 5th November

Cagliari. Fall wind blist

Remmit eding about 1/2 Petriagles Rest

9th frame copy

✓ Cadoma signali varis qm K

✓ - 12 Princigalli

✓ - 11 Perini Indico Restum D

✓ - 10 Tutti plate E

✓ - 15 Cabo Long probe A

✓ - 17 Fiduciale Sasso. Sasso

✓ - 19 Carrievani manipulate B

✓ - 20 Monti .kennia M

✓ - 21 Cianini node .K3. C

✓ - 22 Boaretti .Comp. leg

✓ - 25 Mirandolo .probe F

✓ Vittorio 1. Magogo .haematoma . plate

✓ - 3 Gianugli broken leg, thigh wound . plate 2

✓ - 4 Mulleri .v. la d hand

✓ - 7 Barrugga leg fracture . Tibia plate

✓ - 10 Cassuli . knee . myovilli . plate 2

✓ Elena. 50. Martini . wrist . styloid . os densa . Rest
Throchanter wound M

✓ Costa 53. Persico 1. radius . splinted . plate N

✓ - 52 Capeosu . shoulder brace R. feet

✓ - 50 Lipulma . Rad. igrane . no punch indy . No
fracture . Payton . plate

✓ - Parmeroni . lacerated palm

✓ - 55 Perra . scapula . coracoid bullet
plate . feet

✓ - 54. Gerolini . Trophimay

✓ Garibaldi 85. Tosini Trunk feet

✓ - 86 Balesfrani sole laceration

✓ - 87 Savani crushed R. leg . upper 1/3

A Probe failed to find bullet . a little faecal
liquid from wound

B Manipulate fragment . Lower pulley 1 1/2"

C 15 gr. Kt 30 day

D Pain in walking . leg metallicum

E leg metallicum no reaction to pus

F Probe showed nothing . may be on trial

G Thigh wound to be drained . also leg

H . Testis pain . nothing . Del. s. sufficient

K Heart . Resuscitation . have mouth open
to cardiac region .

- L. Fever falling. Less fluid in knee joint.
 M. Wounds doing well. Feet so so. Diet
 rather perished & hunger. Give soup milk
 & pudding food. Massala.
 N. Bogginess on back & forearm.

Massara Costa 59. Trench feet. Leprosy.

Di Paolo Costa 61. Boiled eggs & bread.
 Under femoral gland. Complicated
 of chest. Respiratory to be taken.
 dry tongue. Cough. Dr. Brock.

Pinzano Costa 47. Ear. muffled
 discharges. T. Dr. Brock.

Samsoni Costa 46. Tenatgia cuticular.
 R. knee. Tui Opai.

See tomorrow for Dr. Brock - report on

1. Arnicchiario Costa 19. Pain in mid.
 written.
2. Valli Costa 20. Tremped breast.

Monday 64 November

agenda
 visit to Dr. Brock.

- ✓ Gar. 19 Arnicchiario. Pain on midline at tip B
 ✓ - 20. Valli. Tremped breast

Costa 53. Persico. Bogginess of forearm left A

- ✓ Vittorio 10 Cassali 4 quinine
 ✓ - 1 Magogo haematoma
 ✓ Cadoma 19 Cammaro L 87.8. R 88.2. 5.11 Kilo
 - 12 Prinsigalli Champa Drains

- ✓ A. Operation 19 tomorrow. Affection
 B. Only a nodule in R. prostate. Belladonna

- ✓ Cad. 15 Cabo. Examined 6 R. by Sister Nave
 to feel a body her probe had discovered.
 I also felt (metal apparently) at end
 of left-like crest, by probe in wound
 little finger failed to reach it. Told
 Sister how to manufacture a probe
 from a dry nut dressing.

Tuesday 7th November

C. Perrio. Costa 52. operation at 10 a.m.

Vittorio 10 Cassuli synovitis compare B
" 1 magogo shoulder compare A

Cadoma 15 Calo
" 14 Camerari 87.2

A. Swabs of clothing on bone fragments escaping from wound, & probe reaches fractured spine of scapula. Compound not displaced by fracture

B. Muscle oedema of thigh. knee joint no worse. no oedema of foot, the femoral glands. T 103. Tongue livid. no effort, compound failed

Op 15th

C. Incision & drainage of abscess between superficial & deep layers of the flexor muscles of the forearm

Wednesday 8th November

Fall wind blt.

Cadoma 11. Perini broken wrist, vol. 1/2

12. Prunigalli

Tolli fistula per

13. Calo

14. Camerari. D. Lavis. Duration 39 days A

20. Monti. Lavis

21. Perini. node. up? under walk

22. Boacchi. compound. by union, most what

15. Mirandolo. B.

Vittorio (4) Vignati. Vignati. Nov 15 Cadoma

1. magogo. haematoma. C

3. Giannelli. leg. fract. thigh wound. D

4. Mulleri. vol. of hand

7. Barunga. leg. fract. tibia. not ready

10. Cassuli. knee synovitis E

3. Giannelli

Cadoma 30. Mautini. styloid wrist. Traubant

Costa 53. Perrio. Radius such a abras

52. Cupressu. shoulder brace

50. Giannini. left elbow

55. Perra. Coracoid bullet. put

Garibaldi 85. Tosini. thumb joint

86. Balestini. haematoma vol

87. Savani. crushed R leg

(over

for D. Brock
 Elena. 38. Giovannoni (containing 8) Eids
 pair near anus. Report to D. A.
 (see 13.11.1916) F

A. 39 days. Dr. Lewis to Screen him
 87.2 cm both sides. H

B. Reserve plastic splint

C. Metal ?? at spine of scapula

D. Abscess formation, subcutaneous
 inside leg G

E. Braising sections of left thigh,
 suppurating over cutaneous abs.

F. Reported to D. Brock as sub-
 cutaneous abscess in perineum
 and over left tibia. Leg
 Residual

Lieut Petraglia with his Captain (wounded)
 came today, & received a print of
 the radiogram of his ankle.
 see Dec 20. March 1917

G. Received complaints of his very bad
 lameness. Report to Reverendo.
 Donald Gray is to deal with the matter

H. Dr. Lewis reported bone set.

Thursday 9th November

Agenda.

Vittorio 10 Cassali A
 - 1 Magogio B

Cadome 19 Carmesani C
 - 15 Cabo D

A. T 104° last night. 102° this morning
 have chloroform inhaled at 10

B. The ankylosis felt is bone

C. Explained that we now aim at
 healing at 5.

D. A little facial matter escaping.

Friday 10th November

Agenda

Open at 10

Engine about bone shells, clerals, silica wire, & oss.
 mollets:

19th Open. On Cassali Vittorio 10. Deep abscess
 under extension muscles of l. thigh,
 contains pus, & a large amount
 of drainage. Did not communicate
 with the site of the fragments of shell.
 which was not :: exposed

Cadoma 15. Cabo D. Brock tree hair and
prescribe for his cough

Mr Braithwaite a driver of our Unit
hypermetropia art. malum -
conjugation (2) Come after
breakfast tomorrow.

Saturday 16th November

Agenda.

Braithwaite Mr. Eye. Conjugation. preside. Head
spec. ois: lens: idiosyncrasy: head: A

Full ward visit

- ✓ Cadoma 11. Carrisi Inhibition. Still free
- ✓ - 12. Princigalli
- ✓ - 13. Totti. Petula: free not whole yet
- ✓ - 15. Cabo. cough B
- ✓ - 19. Cammarini. in house 89th lab. 13 Kilo
- ✓ - 20. Monti. home: use again
- ✓ - 21. Pisoni made 59th K. 3rd a Day. with
- ✓ - 22. Bonaretti leg
- ✓ - 25. Mirandolo leg. Radiogram
- ✓ - 28. Signati vario

- ✓ Vittorio 1. Magogo. clock C
- ✓ 3. Giarugli leg. thigh
- ✓ 4. Mulleri. vde
- ✓ 7. Barrezzu. leg. fracture
- ✓ 10. Carruti. thigh abscess

- ✓ Elena 30. Martini { wrist stylus. trochanter,
clavicular joint. Dimin

- ✓ - 38. Gioi aneurysm. aneurysm. oregon boils
- A. hypermetropia art. malum: conjugation. the.
nothing else wrong. 3rd 80th 1.5% solution.

- [*] B. D. Brock. Discharge = angloid. Broad, Broad
- C. Tunic fragment escaped. Flotation
over Scaphula.

- 2 new cases arrived. Sea of the Island viz

- Vittorio 2. Vargigno. Translucent bottle. 14th Dec

- 5. Carrago. skull wound. 1st wound
in upper 3rd of right arm. 1st
wound in upper part of right
claw 2 Rays. See 12-11-11.

- [*] D. Brock aneurysm found in left pleura. possibly
free. Suggest aspiration. also 1/2 of stock
portion of Air milt & Land aneurysm every 4
hours


Sunday 12th November

agenda

Radiograms of Carrara + S. Vitt B
mirandolo 15 cat C

Cadorna 15. Cabo. Eucain. nulle. Thora. drain. A

- 19 Cannecari equal on bottle lids

Vitt. 3 Gersugli  abscon pointers

Open 20th

A. Thracentosa left, below S. r. q. u.
nubs, under Eucain. anasthosa.

B. only screened. Reported only one tiny
fragment of metal under upper wound

C. Radiogram shows tiny wire
almost completed.

Monday 13th November

agenda

V Cadorna 15 Cabo

- 19 Cannecari

Vittorio 1 Magogo

10 Cassuli

5 Carrara arm

V Elena 38 Giovannoni (D. Marks patent 8.11.1916)

A

Open 21st

22nd

A abscon of perineum and
abscon on left leg
opened without Cannecari

Tuesday 14 November

agenda.

Cadorna 12 Princigelli

- 15 Cabo. drainage. T. A

✓ 19 Cannecari. Tape equal

✓ 10 Monte humis. spine of head

✓ 22 Bonelli

✓ 25 Mirandolo abscon least

✓ 18 Vignati. varis. bandage. walk

Vittorio ✓ 1 Magogo. shirt came out

✓ 7 Parrucchi. not quite united

✓ 10 Cassuli nothing new

Elena ✓ 30 Martini

- 38 Giovannoni. engula about. walk

Cadorna 11

A Cannecari removed. flexible catheter inserted

Jan 72 Felaresetti. (D. Marks patent) T. 102
cancer region. tender. appendix

Wednesday 15th November

Cyprus

Gambaldi 72 Falavetti. affinis

Clona do martini de novo desuon

1. Vittoris 1. Magogo ~~shamba~~

3 craspedi trip. leg

4. Mulleri sd

Baranaga Fibra

V ✓ - w Cassuli vine

2 verigino. verigino feet

1 - 5 Carrae. shell unsmooth

Caryophyllaceae 11 Carini Schizocarpum

12 Prince Ali Thorax

11 New patient. West coast } Gmoali
13 Calcs. 2 catheter } Gmoali A

✓ - - 13 Calves / 2 cattlemen

✓ - 19 Cannewari 220 gram B

1 - 20 mini hemis

1 / 8 regali variet

- 21 Pieroni note

27/1 22 Boaratti Tiba

4 L 2.5 micrometers long

Gotth. Pentula

Sec 6 Quem-dashie Catheter 3 each of 23 in

English life (Chambers prepared) besproken met
Dr Brock.

A strain of musculospiral of the
neck - and a scratch / claw lacer
on left wrist.

Cad 17. Mazzorali. mastoid. Bone irreg.
quella Eucloina ptes
trans.

B 1

Thursday 16th November

ayenda

✓ Genio del 12 Falavelli, appendix-A

valois is Cassali knee above middle knee of

Cadomys Carini Ischiopentem 10 Ammon

11 Gnoats neck C Decian

15 Cabo operational

19 Cannevari, Screening 2

✓ 18 Vignale varieg.

Zolle Erstale.

♀ marzoculi marzoculi.

200

Stena 36 Abscess. aur - see on page 4

Cydonia 23. Moddy 6 hours & small ^{pigeons}
C. 100. Complains of chest Test
ABU.

24 Gorbies: (em. shell work) 16 hrs
B. 11/11/11

✓ Glauca 30 Martini. Radial nerve lesions.

A. wrote D. Brock, apparently - operation 10 times

B Counsel his des minal meanwhile

1 Ville 9 Riva crushed left wrist. no fracture

Benedetto I can make right angled of radius

your certificate of incapacity 6-8 months. + 475)

18

Friday 17th November

Agenda.

- ✓ X 10. Falaschetti Gar. 22. Appendix Opn A
- ✓ 11. Cassuli Vitt 10. Knee about Opn B
- ✓ Test urine of Modolo 23 Cad
- ✓ Garbini 24 -
- ✓ visit in ward
- ✓ Marini. Elena 30. Rnd 4 C
- ✓ Mazzanti Cad. 17 Mastoid
- ✓ Enquire about Mastoid Gorge
- ✓ B. Brock reported analysis
- ✓ Calzone 23 Modolo. no albumen in sugar G
- ✓ 24 Garbini no albumen in sugar F

A declined the operation.

Opn 23^d B. Anaesthesia. incision on inner side of l. femur to deep cavity filled with fragments of bone + a 1.5 cm irregular fragment of shell. The femur fragment seemed to have made a canal through the femur which was not revealed by the radiogram. ~~Drainage~~ Cleaning of the cavity & drainage.

C offered opinion of an operation.

- ✓ See Vittoris 9. Riva. Inslep E
- ✓ Elena 39 Buzz. R. E. (Not finished D)

D. Gills meagre. T normal.

E. Improved. no evidence of fracture

F. Radiogram showed no lodgement of foreign body. nor injury of bone. no apparent disease of growth plates & vertebrae

G. no apparent disease of growth, testes, & vertebrae

Saturday 18th November

Agenda

- ✓ Garbini 24 22. Falaschetti. appendix F102
- ✓ Elena 30 Acro. gluteal abscess.
- ✓ - 39 Buzzi. Otitis. Examine Ear. Gills
- ✓ - 30 Marini wrist, thigh, feet & lung area
- ✓ Vittoris 1 Magogo. shoulder.
- ✓ - 2 Vergino. feet.
- ✓ - 3 Giarughi leg & thigh.
- ✓ - 4 Mullari vds
- ✓ - 5 Carasco skull arm
- ✓ - 6 empty
- ✓ - 7 Barozzi tibia
- ✓ - 8 empty
- ✓ - 9 Riva Inslep. hernia seen on 21/11?
- ✓ - 10 Cassuli knee La Motta quail
- ✓ Calzone 11 Baroni testis & rectal, Givoli neck
- ✓ - 12 Princigalli thorax
- ✓ - 13 empty
- ✓ - 14 empty
- ✓ - 15 Cabo
- ✓ - 16 empty

- ✓ Caloma 17 Maggiorelli. Mastoid. Exam in **A**
 ✓ - 18 Vignati. vario
 ✓ - 19 Cannavari femur. ossified. **B**
 ✓ - 20 Monti hernia. still pain on walking
 ✓ - 21 Pisani node.
 ✓ - 22 Bonelli fibra.
 ✓ - 23 Modolo shelly; urine ~~pink~~
 ✓ - In Garbin skull ^{fibula} ~~bone~~, urine ~~pink~~?
 ✓ - 25 Mirandoli leg
 - 26 quelli

A. Oldia media Orecta dactyla. minus 3 in 1

B. weight removed for 2 hours. no shortening followed, so it was reduced to 5 1/2 lbs. = 1 1/2 lbs.

Sunday 19th November

- ✓ Caloma 19 Cannavari. active movements
 ✓ - 17 Maggiorelli ear. Valsalva (succeed)
 ✓ - 18 Calvo. no 6 ray. calcified Nain
 ✓ - 23 Modolo. 1. Ray.
 ✓ Vittorio 1 Magogo.
 10 Cassuli.

Garibaldi 72 Falarutti

Caloma 23 Modolo hernia in leg wound. X-ray

Garibaldi Brescia. contraction of leg. (Dr. Broletti)

Monday 20th November

Caloma 15. Calvo

Elena 26 Anzo gluteal abscess

Garibaldi Soccol 10032 typhoid fever. preparation of intestine at 3 P.M. Operation fixed for 9 A.M. tomorrow, & meantime kept under morphine. Circumstances are most unfavourable for operation, especially after dark.

Tuesday 21st November

9 A.M. operation on Soccol. 8 1/2 typhoid fever. prep. of intestine

✓ Elena 26 Anzo. gluteal abscess **C**

✓ Caloma 15 Calvo

✓ - 23 Modolo 1. Ray plate **A**

✓ - 17 Maggiorelli. Mastoid

✓ - 19 Cannavari thigh **D**

✓ Vittorio 1 Magogo shoulder

✓ - 10 Cassuli femur

Garibaldi 72 Falarutti appendix

✓ Elena 31 Ranetta head cutaneous wound from.

✓ - 38 Guarducci 3. movable genital. **B**

A. 2 in minute 1-2 mm irregular fragments in outside of leg

B. Volkmann's compression.

C. Died on operation table, under chloroform, before operation could be commenced

D. weight removed for 2 hours

Wednesday 22nd November

agenda

Return from plate groups to Dr. Piferio.

- ✓ Cadorna 11 Guasali neck *
- ✓ - 12 Principalli . T. *
- ✓ - 15 Cabo . *
- ✓ - 17 Maggiorelli . Throat, H. & 1" R. & L. *
- ✓ - 18 Vignali varis. subcut. all over *
- ✓ - 19 Canavari . length equal. weight increased *
- ✓ - 20 Monti . Hernia *
- ✓ - 21 Picconeri nose *
- ✓ - 22 Bonacelli Fibria *
- ✓ - 23 Mirale . by skull fracture. Mr. T. Hyman 15.4 *
- ✓ - 24 Gardino . skull fibula. Mr. ? *
- ✓ - 25 Mirandola . *
- ✓ - 13 Faggi Double Trendelenburg 18. 18.4 *
- ✓ Vittorio 1 Maggiore shoulder *
- ✓ - 2 Vergine feet *
- ✓ - 3 Giannuzzi by thigh *
- ✓ - 4 Mulleri volar *
- ✓ - 5 Canavari skull am. * 19
- ✓ - 6 *
- ✓ - 7 Barrucchi Fibria *
- ✓ - 8 *
- ✓ - 9 *
- ✓ - 10 Rossini knee *
- ✓ Elena 36 Anzo gluteal abscess * 18.4
- ✓ - 39 Buzzi Ear. H. R. and L. 4" *
- ✓ - 30 Manfredi . wrist, 11.4, feet *
- ✓ - 31 Raniero . back wound *
- ✓ - 32 Guadagni . by Dofa some left.

✓ Memo 15. Brock Hunt for Stomach Tube + Ancho. Brock Hunt with Dill + Broach. 18" No 15 Silver wire

- ✓ Cadorna 26 Aloisi Crotch: R. ankle. x Rays *
- ✓ Elena 37 Gonnelli Double Trendelenburg T 103 (16.4) *

Operation 12.30 P.M. Negro 91 Gardibaldi

Laparotomy Exploratory for perforation of intestine in right side. 1 1/2 hours after the symptoms began. Patient (18.4) was there outer part of R. Rectum from 5 cm below costal arch part visible. After incision: opened. Gall bladder distended. Intestine full + rounded. Perforated Colon. Jejunum, and sup. stomach + spleen. Caecum appeared sigmoid + small intestine palpated. no evidence of perforation. 3m. Intestine thickened in places, but not detectably thickened any where. Dilated in various directions. + down L. Douglas pouches found no other any evidence of perforation. Wound closed with silk + catgut. 8.40 morphine

Thursday 23rd November

- ✓ Cadorna 26 Aloisi . ankle: plates A *
- ✓ Gardibaldi 91 Negro . abdomen T. 102, P. 123.
- ✓ Elena 32 Guadagni . Knee.

A. Radiogram showed no bone injury.

* may be damaged

Friday 24th November

Garibelli 91 Nesso A
 Cadorna 12 Principalli
 - 15 Cabo
 - 19 Cannavari B
 - 22 Boarelli
 - 25 Mirandolo C
 Vittorio 3 Grasugli
 - 7 Barozza
 - 10 Cassuli
 Elena 36 Amo D
 - 31 Rumico scup E
 - 32 Guarducci
 Cadorna 14 Delmasen F

- A. Wound healing by first intention.
 B. Traction removed. Bony union has occurred. Massage, passive movement, sand-bag support.
 C. Permitted to sit up on a chair.
 D. Abscess behaves like a cold abscess, makes no progress. No sand-bag. Heat from a compressing the leg.
 E. Healed by first intention.
 F. Haematoma in left gluteal region from horse kick. D is mended for a few days rest at home.

Saturday 25th November

Garibelli 91 Nesso
 Cadorna Cerini. 3rd. Riedel
 - Tutti patula
 - 12 Principalli
 - 15 Cabo
 - 19 Cannavari A
 - 22 Boarelli
 - 25 Mirandolo
 Vittorio 3 Grasugli
 - 7 Barozza
 - 10 Cassuli
 - 3 Cannavari still in slings
 Elena 26 Amo, gutted B
 - 31 Rumico scup
 - 32 Guarducci knee

- A put in a Salus Splint - carried into Drushkine
 B The swelling today has more the appearance of a lipoma
 mass base admitted today

Cadorna 17 Pagano 1st Day Double Trench Tent. Ver.
 - 18 Oberli
 Vittorio 1 Patufatti
 - 2 Perruzzi
 - 8 Ferrara
 Elena 37 Passerin
 - 39 Orlando 2d Day
 Cadorna 11 Cicalla 2d

Sunday 26th November

Agenda

Gambaldi 91. Nasso. Abdom. A

- ✓ Cadorna 12 Principelli Throat
- ✓ - 11 Cicalla Feet - Degree 2
- ✓ - 15 Cabo Throat - Abdom. T. 102
- ✓ - 17 Pagono Feet
- ✓ - 18 Oberli Feet
- ✓ - 19 Cammerari Thigh
- ✓ - 22 Borelli Leg
- ✓ - 25 Miranda's Leg

- ✓ Vittorio 1 Palupallo Feet
- ✓ - 2 Peruzzi Feet
- ✓ - 3 Quasugli Leg
- ✓ - 5 Caracci Shoulder
- ✓ - 7 Baruzzi Leg
- ✓ - 8 Ferraro Feet
- ✓ - 10 Corradi Knee

- ✓ Elena 31 Raniero Scalp
- ✓ - 32 Guarducci Knee
- ✓ - 36 Anro Buttock
- ✓ - 37 Passerini Feet
- ✓ - 39 Orlando Feet - Degree 2

✓ Accident to Old Gentleman Torchielli. (70). Wound 8-30 a.m. seen over. Admitted undressed and examined. Wound legs & arms. No bone broken of arms & shoulder back. Scalp wound & contusions.

Cadorna wound 13. Small abrasion contusions over left parietal bone on area of the tip of the palm of the hand. One abrasion & contusion over right malar bone. Shock p. 44.

A. Blood examination proved that Nasso has typhoid.

Monday 27th November

Agenda

✓ Gambaldi 91. Nasso. Abdom. F

- ✓ Cadorna 11 Cicalla Feet 2 deg
- ✓ - 12 Principelli Throat
- ✓ - 15 Cabo Abdom. Throat
- ✓ - 17 Pagono Feet A
- ✓ - 18 Oberli Feet
- ✓ - 19 Cammerari Thigh
- ✓ - 22 Borelli Leg
- ✓ - 25 Miranda's Leg

- ✓ Vittorio 13 Tokelli B
- ✓ - 1 Palupallo Feet
- ✓ - 2 Peruzzi Feet C
- ✓ - 3 Quasugli Leg
- ✓ - 5 Caracci Shoulder
- ✓ - 7 Baruzzi Leg
- ✓ - 8 Ferraro Feet
- ✓ - 10 Corradi Knee

- ✓ Elena 31 Raniero Scalp
- ✓ - 32 Guarducci Knee
- ✓ - 36 Anro Buttock E
- ✓ - 37 Passerini Feet
- ✓ - 39 Orlando Feet deg 2 D

A Superficial Gangrene of little toe R

B Symptoms previous to fracture of 2d
Right rib, subcutaneous emphysema
of front of chest & right axilla. No
cough, no haemoptysis BB

C. Warts below chin. To be frozen and
(by Mr. Edme.) removed by Volkman's spoon

D. Superficial Gangrene of little toe R

E. Supposed Abscess is disappearing. Being
attended here.

F. Frequent & violent cough from the
lower end of the wound. A catgut thread
as a drain was inserted & patient
ordered large quantities of Salutarin in
his food.

* Return to Regiment

BB. Evening Pneumothorax + cutaneous charots. Suspect
for trends.

Tuesday 28th November

✓ Cadorna 13. Torchetti. Improved: less stimulant. W? C

- ✓ 11 Gialla Foot
- ✓ 12 Priungelli Throat
- ✓ 13 Calo Throat
- ✓ 17 Peggio Foot - gangrene R. all toes
- ✓ 18 Oboli Foot
- ✓ 19 Cannarini Thigh. Radiogram A
- ✓ 22 Bonelli Leg
- ✓ 25 Minardi Leg

- ✓ Vittorio 1 Palafatto Foot
- ✓ 2 Peruzzi Foot - warts. Knee shows nothing
- ✓ 3 Girardi Leg - thigh
- ✓ 5 Annuzzi
- ✓ 7 Bonuzzi Leg
- ✓ 8 Fexara Foot
- ✓ 10 Casati Knee

- Elena 31
- ✓ 32 Guaducci Knee
- ✓ 37 Passarini Foot - gangrene of 1st 2nd 3rd 4th 5th toes
- ✓ 39 Olasco Foot - gangrene to 5th toe

✓ Quisoldi 91 Nasso. wound

A. Radiogram showed osseous union
amplified. Traces of plant removed - short thigh
plant substituted

B. Catarrh of left bone relaxed throat. Drainage
come out (B. Brook)

C. albuminuria.

Wednesday 29th November

✓ Cad 13 Torchetti rather improved. hold his own A

✓ Sur. 91 Nasso. wound

✓ Elena 37 Passarini. note to Sister Proa. requesting case sy-
ringes, clean gauze, & Cough mixture.

A. Required Oxygen in the evening. died 7. Co. M. next
morning.

No 32 Hosp. Giallika. Roland Smette. patient burned 12-13
deg. of face hand & hips.

Thursday 30th November

- Cadorna 11 Cicella feet
 - 12 Princigalli
 - 15 Cabo
 - 17 Pagano gangrene
 - 18 Oberti feet Oberti
 - 19 Cannavari
 - 22 Bonelli
 - 25 Micundolo
 Cerini Ischia Port
 Felli Pistula

- Vittorio 1 Palufallo feet
 - 2 Perrucci feet, water, knee
 - 3 Quisquili leg
 - 7 Bassaglia leg
 - 8 Furaro feet
 - 10 Casati knee

- Elena 22 Guarducci knee
 - 27 Parsenio gangrene, knee, throat, nose
 - 29 Orlando gangrene

Mr. Rodney Pain about lower lumbar vertebra. no spinal impairment. no signs of albumin.

* Dismissed.

Roland Smith Gradisca, 1140. T. 97.0, left leg & foot.
 knee weak; no albumin a trace on urine. bad
 night. possibly apathetic? Dots of fever: given
 doubtful prognosis; tongue coated; saw only his
 knee, of the lower part; dressed once a day; &
 opened by enemas; water abundant; thirst;
 no appetite; saw wound nothing; an inguinal
 but with no shade; nose - lips moist; can speak
 and about 3h.

Friday 1st December

Gambelli 21 Nasso

- Cadorna 17 Cabo
 - 12 Princigalli
 - 19 Cannavari
 - 17 Pagano gangrene
 Vittorio
 Elena 22 Guarducci

Stanley
 Ellis House
 London

Breuthold
 Chemist
 Curlew

Gradisca Roland Smith, dying: saw his Captain's
 nursing sister & took some dressings from
 Sister Pearce. Saw Messrs Cookson and
 Alexander (clergyman) Breuthold came in
 there and back.

Vittorio 14 Gabriele R. knee wound outer side
 5cm long lacerated. shell. 1 minute
 pressure above the patella. 1 minute
 wound of corner of R. ear. Cleansing
 with dressing. Slight effusion in
 knee joint. 1st Tetanus serum. Warm
 Radiogram

Saturday 2nd December

2.45 P.M. Breuthold Albany. Wounded Gambelli shell

Operation at 1. A.M. Force bisphatated with abrasions
 no lacerations, only important one being 1.5cm long
 in center of 1. upper eyelid. Eyeballs secured open??
 7.5cm of anterior irregular lacerated 2.5cm across
 at outer side of ear above & internal to patella, bleeding
 profusely arterial blood. Port. T. 1.5cm. Glycerol solution.
 Chloroform anaesthesia: few marks: fluid removed
 urine, opening enlarged. Tetanus commenced 7cm
 above knee, splinters attracted by keratolium. 2nd

Knee joint was found to be freely opened into the
wound, & distended with blood, clotting. There
was no evidence of a longitudinal fissure extending
from the femur into the tibia. Only the upper part
was completely opened. It was shortening, de-
cussing, drainage of knee joint, irrigation by 1:20 Car-
bolic, long back splint with foot piece, & after
splint from calf to trochanter. The piece of shell?
was not detected either in the examination.

Amputation of tibia & 1/2 of fibula.

7:30 a.m. 90. T. 96°. To be radiographed & men

Adoma

Vittorio 19 Pagano gangrene

Vittorio 14 Gabriella knee shell. > Ray B

A Preliminary note prepared to be sent to his relatives.

Has had 2 loose stools: Adoma of eyelids: &

Preliminary radiograph showed no foreign bodies in
vicinity of fracture AA.

B Radiograph showed no foreign body present

AA. Radiograph showed no foreign body near the

oblique comminuted fracture, unless possibly 2 or 3

thin shells of metal between the fragments. Distal

fracture received fragment of three rings of chain of body
from Conquistador's. Cornea clear to focal
illumination.



Sunday 3rd December

Alban. T 99° - 97.9°

Elena 32 Guadalupe

Ad. 19 Cammari

- 12 Principalli

- 15 Calo

Guril 96 Nardo

Vittorio 10 Giordano

Ad. 22 Bonelli

- 25 Miranda

Capt. D'Antonia, Synovitis Trauma of left shoulder joint
luxation of outwards rotation. Swelling of right
tal from a deep in axilla. Salivary, less of
a swelling. Prognosis shows cure.

Monday 4th December

Alban. T. 99° 102°
general good rest.

Elena 32 Guadalupe knee

Vittorio 10 Capruli knee T. 101°. Dr. Brock A

- 7 Baruzzi leg starch bandage *

- 3 Giordano leg *

- 1 Principalli foot *

- 4 Calo knee. Ears and hairy hair. Bone formation *

Adoma 12 Principalli *

- 15 Calo knee *

- 19 Cammari *

- 22 Bonelli *

- 25 Miranda *

- 17 Pagano gangrene *

* may be dismissed.

A. D. B. thinks he has not Typhoid.

Tuesday 5th December

Alban. T. 100°. Tubes removed

Vittorio 7 Baruzzi leg

- 4 Gabriella knee

Elena 32 Guadalupe knee

Adoma 19 Cammari thigh.

Vittorio 10 Capruli knee

Wednesday 6th December

allan T. 99° A. ET. 102°

agonda

Vittorio 14 Gabriele Ear. 100°

- 10 Carulli T. 4

Cadoma 15 Cabo

- 22 Boarelli

A. a. record radiogram from without
inserted, showed no foreign body.



Thursday 7th December

allan T. 100°

~~allan 15 mississippi~~

Vittorio 3 Giannelli Thigh A. 100°

- 10 Carulli


Cadoma 15 Cabo

- 22 Boarelli

- 25 Micaudolo

Vittorio 14 Gabriele Ear. H. 8.5". W. 13". Valsalva.

Thena 32 Guaducci. B

A sinuses over thigh fragment.  by Electric
magnet.

B knee joint free of fluid.

Friday 8th December

allan A

Vittorio 3 Giannelli. Electro magnet

A Joint placed on a special splint adapted
for extension

Cadoma 15 Cabo. pain in right ilium.
formulated with Bouvier's Diathermic fluid.

- 12 Fratipietro 104°. 5 Thigh l. &

3 calf l. & 2 arm l. AB

Vittorio 2 Marchiani. Thigh joint 10° B

AB lacerated wound from lacer to 3 cm in
size. Outer posterior aspect of thigh & calf
from level of trochanter & down to mid-thigh
Calf: posterior aspect of arm. Carbol
lotion. (Acne maculopapular, also a outbreak)

B Treated with NaCO₃ & oil.

Saturday 9th December

allan. Report written for Thursday. 89.5° 94.5°

Cadoma 12 Fratipietro. > Ray: Diathermic fluid A

Vittorio 2 Marchiani joint

- 3 Giannelli Diathermic fluid

A T. 103. Gas. Gal probe 0: p 120. Abrasion of
l. foot

Sunday 10th December

allan

Thena 32 Guaducci

Cadoma 12 Fratipietro. Radiogram showed 5 small
fragments in lower thigh; 5 dots in leg; 1 in
wrist.

Monday 11th December

- Full visit. Electro magnet. & Ambrose.
Ollau. Dress. arrange counter extension.
 Elena 32. Guaducci: knee: knitted bandage A
 Cadorna 12 Fratapiccolo wound. electro magnet B
 - 15 Cabo. Baines
 - 22 Boarelli
 - 25 Mirandola
 Vittorio 2 Marchiani Tr. fat. ambrose applied 6/10
 - 3 Giorgioli. electro magnet not applied
 - 4 Gabriola ear. knee
 - 10 Cassuli knee

A splint removed for 3 days. dressed compresses in bed. 12 drops given. See in 3 days.

B. slight gas compress. Electro magnet 2 1/2 h. applied to the central thigh wound & band of cloth wrapping

- Vittorio 1 Giannini neck fat 1°. Ambrose & soda
 - 9 Leontini. " " 1°. Ambrose & Baines
 out patient Rabotto, cyclist. 12 Ball. Bussagliani. Fract of distal end of 2^d phal. of 4th L. finger.
 Radiography. Skates sent to Teneute Sacchi.

Tuesday 12th December

- Radiography: Rabotto: Cabo.
Ollau. Reported "out of danger" see 3 friends. A
 Cadorna 12 Fratapiccolo magnet for 2 hours T+
 Vittorio 2 Marchiani ambrose & soda
 - 1 Giannini - soda
 - 9 Leontini - Baines

A 90 v. 9 k ctm. weight 13 lbs attached

Cabo cad. 15. Beckett now sits

2" to 4" of 2^d Tumbas Vertebrae

= 2 1/2 up from 12th vert.

T 103°



Wednesday 13th December

2 new cases of Trench foot

Ollau. 88 v 96. or less (5 cm) from Palto 1 A 5: A

Cadorna 12 Fratapiccolo. Gas gangrene: 11 magnet: T in front B

- 15 Cabo T. 99°

- 22 Boarelli

- 25 Mirandola. Trench delayed

Vittorio 1 Giannini. Amb. v. Na.

- 3 Giorgioli

- 4 Gabriola

- 2 Marchiani Ambrose & Soda

- 9 Leontini Amb. & Baines

- 10 Cassuli Tubes removed

Elena 32. Guaducci. Voltamman reappplied

Vittorio 7 Sealeo 2°. Na & Amb.

- 8 Spitelli 2°. Baines & Ambrose

A. 13 lbs. to be continued until leakage from wound stops

B. Electro magnet for 2 1/2 hours. gas ceased.

Thursday 14th December

Ollau

- Cadorna 12 Fratapiccolo. Magnet. Probe 0. still magnet
 Vittorio 2 Marchiani remove Ambrose. Soda bath
 - 9 Leontini Baines & Ambrose equally
 - 8 Spitelli " " Soda bath
 - 4 Gabriola Trench removed left. Baines inig

Friday 15th December

Allen. measurements: + 0.9 Kilo 6.2: h.clin shaker

Cadome 25. mirandolo. Starch Bandage A

- 12 Fratelichio. probe. magnet quin

A. Ready for dissection on 18th and

D. Brock. 95 Gardaldi Brasanti Rechner code
Mujel Presse a Sticcati. Ameslterea organ
at 10 - Imman.

Saturday 16th December

agenda

at 10. Brasanti Gardaldi 32 Reclat examination

Allen. measure. 7. Kilo.

Cad. 25 mirandolo. *

- 12 Fratelichio. probe. no for body. 3rd magnet A

wt 4 Gardaldi Presse a Sticcati Brasanti Right. *

Elma 32 Guaraldi. Rues. 3 days meas. time at 10:00 pm

- 31 Marcofalo 2 1/2 cm laser. run li front.

- 30 Rues Rues. P. 3 days: gone: Rues. Ex. wt
12 cm below acc. shell. x Ray. B

- 39 Sartori l. wound 1/2 cm. calf. 13 cm ab. ankle
x Ray. B shell

- 37 Favaro l. 4-5 mm 100 phd. x Ray B

wt 8 Spillili. Barnis. Blister 10. for

- 9 Leutini do do do

- 6 Garoni l. lac. 1 1/2 in. minute. fragment
removed at Dr 50% x Ray B

- 5 Rovini double Troms Foot. Na.

A. From middle thigh wound, pass clothing sheet, escaping

B. 14 cm Radiogram Taken

* Down on the 18th

Sunday 17th December

agenda

3 Radiogram. of nos. 30, 37, 26.

Allen. measure. 5 cm. 8 chili

Cadome 12 Katelichio. Gale probe

Elma 34 Rues. Ann. A

- 39 Sartori calf B

- 37 Favaro Favaro. x Rays show plealamps intact

Vittorio 8 Spillili Blister Spillili Blister Spillili Blister

- 9 Leutini Blister

- 6 Garoni. great for B

Elma 32 Salandria 1 1/2 0 Barnis r. Ambrone

- 30 Cannone 3 days wound behind E. tooth
pass. x Rays. shell B

A. Radiogram showed no foreign body. Tactile, temperature,
and pain reactions, present. Thyrpelled. in the

Radiat. three median regions of hand

B. Take Radiogram

Monday 18th December

agenda

see Allen. adjust apparatus. measure 2 1/2

get radiograms of 39, 6, 30.

Tuesday 19th December

Allen. measure 5 cm. weight 9 Kilo E

Cadome 12 Katelichio. Gale probe. 23 mm A

- 35 Cabo

- 22 Guaraldi 10 cm. Barnis Blister

A. Galeoni Probe struck fragment 25 mm in. Elch. May
in 2 1/2 hours

- Elena 33 Guaducci knee reinforced
 - 31 Marcofalo knee
 - 34 Nuzzi arm
 - 39 Santori calf A
 - 27 Favorali fingers
 - 32 Salandria feet
 - 30 Cannone trochanter C

- Vittorio 10 Casoli thigh
 - 9 Leutini feet
 - 8 Spitelli feet *
 - 6 Garrone big toe B
 - 5 Rovini feet
 - 34 Quasugli thigh
 - 1 Grainini feet
 - 2 Marchiani feet

A Radiogram negative
 B Radiogram negative
 C Radiogram negative

Outpatient, 10-30.

Vittorio 7 Sealea feet *

Shrewsbury Mr. 3rd Unit. Old Throat of left hand. left forearm

2 cm smaller. radius 10" less in left wrist. Contusion on
 12/13/16 clutched while pro respirator, feet in lower Rad like Calcaneus
 clumping of knuckle of left 4th finger. base radiogram D
 Failure. twisted his right ankle. nothing much wrong.

D. the complaint is pain along 4th metacarpal. he has
 much less power of compression with left hand

E weight increased in afternoon to 10 kilos = 22 lbs $\frac{1}{2}$ g

Wednesday 20th December

Agenda

Mr. Shrewsbury's Radiogram.

Alban. measure. 5cm. A

Cadome 11 Tralipello thigh

15 Cabo.

13 Bonelli.

3 Day warning

Vittorio 10 Casoli.

3 Quasugli.

3 Day warning Dismiss
 tomorrow in 30 split

6 Garrone.

Elena 33 Guaducci

27 Nuzzi *

A Report from Dr. Selye on "doubtful of shortening will
 be materially diminished. any effort to bring back to
 lower the shortening" AA

Vittorio 4 Baccanelli T.F. 2nd Soda Soda *

Cadome 16 Zambich T.F. 1st Soda

17 Rossi T.F. 1st Soda

* May be dismissed

AAA

AA weight increased to 11 kilos = 24 lbs. 3 $\frac{1}{2}$ g.

Therefore my notes on Vittorio & Cadome.

Mr. Shrewsbury Radiogram showed no ab-

normality. same? a doubtful hollow at base

of ulnar styloid (?) 1st cartilage. wrote Alexander
 this, advising split on forearm of arm and shoulder
 - 1st another radiogram is a portrait

AAA increasing weight increased to 12 kilos = 26 lbs.

26 lbs. 7 $\frac{1}{2}$ g

Saturday 23rd December

Allen - measure 3.3cm: weight 15 Kilo

Golieth: Pedicari: Mint: A

Elma 34 Nucci Eye

Costa 55 Caraglia

Allen 3.3cm: T. 103°-105°

A. no fracture; only hip brace: the cast & the
regiment at 1. P.M.

B. afternoon weight increased to 16 Kilo = 35 lb. 3 1/2 g
shortening is now 3 cm.

Sunday 24th December

Agenda:

Allen - 3.3cm: weight increased to 17 Kilo = 37 lb. 7 1/2 g

Costa 50 Sagnamiglio T.F. 40 gangrene No M.D.??

✓ - 51 Traggi T.F. 1°

✓ - 53 Scarpigiacca T.F. 2°

✓ - 54 Serdini Trophic

✓ - 55 Caraglia T.F. 40 gangrene. No Bath.

✓ - 56 Borini forearm & scapula

✓ - 57 Nigi. R. full ribs

✓ - 58 Sacchi T.F. 1°

✓ - 59 ~~Sacchi~~ T.F. 1°
Melchiorre, bruised foot R.

✓ Vittorio 1 Grammi T.F. 1°

✓ - 2 Marchiani T.F. 1°

✓ - 3 Giarugli leg & thigh 2°

✓ - 4 Saccomelli T.F. 2° 2°

✓ - 5 Rovini T.F. 1°

✓ - 6 Gannoni 1st toe. Testis

✓ - 7 Sardo T.F. 2° 2°

✓ - 8 Spittelli T.F. 2° 2°

✓ - 9 Lentini T.F. 1°

✓ - 10 Caroselli Femur

Elma 30 Cannone Forearm 2°

✓ 31 Mancipolo Wrist 2°

✓ 32 Salandieri T.F. 1°

✓ 33 Guaducci Knee

✓ 34 Nucci. arm. Eye

✓ 35 Favorati fingers 2°

✓ 36 Santori calf 2°

Costa 61 Sardo T.F. 1°

D. Thomson Case. Torelli 14 Cadoma. Consultation
gangrene of 2 1/2 x 1/2 from Rt. amputation advised
amputated D. Thomson at this operation.

A. Stereoscopic Radiogram: one of them failed.

Monday 25th December

Agenda

Allen Radiogram: measure 3.3cm. A

Elma 33 Guaducci Knee. 2 1/2 work. Spica

A. no gain: At consultation with Dr. Becker Thomson
it was decided to retain a lessened weight, enough to
maintain present gain in length, & some use passive
movement. Reported accord with Dr. Thomson
and weight reduced to 15 Kilo grams, 33 lbs 1 g

Tuesday 26th December

agenda

Allan A

- d'Aosta 48 Jacinto TFI
 49 Metellus bruce
 50 ~~Sagittaria~~ TFI left
 51 Trozzi TFI
 52 ~~Sagittaria~~ TFI left
 53 Serotini Taphne
 55 Caraglia TFI sanguine
 61 Sardo TFI
 66 Bonni arm. to capulo
 67 Nigi Falso Rich

- Vittorio 1 Gammelli TFI
 2 Maximiani TFI
 3 ~~Sagittaria~~ leg. thyl
 4 ~~Sagittaria~~ TFI
 5 ~~Novi~~ TFI B n 274
 6 Garrae W. to T. 10
 7 ~~Sardo~~ TFI left
 8 ~~Sardo~~ TFI left
 9 Lantini TFI
 10 Cassuli Feras n Rays C n 274
 Elena 30 Camus trochante
 31 ~~Marcos~~ brad
 32 Schandrin TFI
 33 Quaducci knee
 34 ~~Sardo~~ TFI left
 37 Farnelli finger
 38 Sartori calf

A Dacubitus under plaster on finger. Plaster removed.

Wednesday 27th December

Allan. 91:451 cm.

ward (as yesterday) visited.

B. Complained. Asked de Tisi to investigate *

C. Seamus central sternoclavicular region hum. H. to
 & R. to R.

John Alfred Isolation ward depletion

Miss Dalton. 1 sick Room

Greenhill 2 sick Room Ward?

Thursday 28th December

Allan A

Vittorio 10 Cassuli B

Elena 33 Quaducci C

A Stenocardia Radiogram taken

B Simple Radiogram taken

C no hydrops. Go 2 days without bandage

✓ No W. Hospital. Rad. of arm, hum. hila Marcus
 forearm to be O. M. Tommoro?

Friday 29th December

Allan. get radiogram 29.4 x 91.7 cm = 17

Vittorio 10 Cassuli. rad.ogram

Alfred Isolation ward

Dalton Miss 1 Sick Room

Greenhill 2 Sick Room

A. P. M. Marcus.

Ask 35 Caraglia. Sanguine. Red Motion

✓ Anti for 5 weeks from Varicella. Varis. To be
 sent to another hospital

Costa 45 Gione T.F. 1°

2 Radiographs for Dr. Thomson, in charge of a
Dr. from Mangrove cause at 1°

(a) Esophthalmos - child

(b) Knee - man (52) - B

Dr. T. is here to have radiograms ready
tomorrow at 2. for the Doctor

Saturday 30th December

General ward visit

Gunnhill - T. normal. Sea 100000

✓ Min Dalton: no albumin: neck glands: B

✓ Alfred - no. E. Melbourn Pyle: right & neck glands

✓ Allan - 3 cm. bamboo C

Costa 55 Caraglia sanguine

Vittorio 10 Cassali Knee D

A no albumin: with heart:

B no albumin:

C Radiogram showed condition like

* with fragments of pieces remain-
ing with down to the Epiphyseal. Probe felt a bone
portion of bone on inner side at →

D Radiogram showed an aperture in femur →



Sunday 31st December

✓ Min Dalton: heart normal:

✓ Alfred - heart worse: defect 2 days hence?

✓ Gunnhill

Allan - 2 cm shortening:

Elina 35 Guaducci, cured

✓ Vittorio 10 Cassali: otitis media

R. G. B. and 10th 3? Unit. Richard Howard 9 ab-
solute gland on R of Thyroid Cartilage

Album Galle - Aug. 1913.

For Richard 3 Unit. Arteriosclerosis. Cardiac
in duplication of condition as above: at 16:

Monday 1st January 1917

Allan - weight reduced to 15 Kilo = 26 lbs 10 1/2 g 2 cm short A

✓ Min Dalton

✓ Gunnhill

✓ Alfred - weak

General ward visit: nothing special:

A shortening reduced to 2 cm.
high deformity.
splint

Tuesday 2nd January

Allan - shortening = 2.5 cm

Min Dalton

Gunnhill

Alfred

Wards

Costa Serotini 3 mm intercranial suppuration + phos

Wednesday 3rd January

Elina 34 Meoni R foot burn 25°

Costa 60 Guerin 10. left T.F

~ 59 Romo 2° double T.F

Allen
Miss Dalton. ovarian tumour
Alford. 1st dis infection yesterday
Gurnhill. Peter to lunch. Diphtheria

Thursday 4th January

✓ Gurnhill
✓ Miss Dalton A
✓ Alford
✓ Allen
ward visit

Esq. 4/10 / 1/10
26/2/10

A 6. T. 103°: 8°: abd 2/10
Case of T: same night cause of stupor: some left hand work
Post. water closed: 2 Regiments Officers: narrow
Thyroid left meningitis:

Friday 5th January

Gurnhill. birth
Miss Dalton T. 103°
Alford. Cough nasal discharge
Allen. Dr. Thomas visited with me
ward visit. nothing.

Saturday 6th January

General ward visit made

✓ Gurnhill
✓ Allen
✓ Alford
✓ Miss Dalton A

Alford 3rd March 1890

Alford 3rd March 1890. T. 103°: 8°: abd 2/10

x 1. 1. Giannini T.F. 1°
x - 2. Marchiani T.F. 1°
x - 3. Farotti T.F. 1°
x - 6. Garone. Wound L. leg 1st
x - 9. Lantini T.F. 1°
x - 10. Cassali wound L. thigh
x 30. Cannone wound L. buttock * dis. mod
x - 31. Macopito - 4 scabs * dis. mod
x - 32. S. Landale T.F. 1°
x - 34. Meoni Burn. 3°. ambrosia. now
x - 37. Favonati wound 1/2. 5° finger L.
x - 39. Sartori - left leg. * dis. mod
x Alford 6th 1/10 T.F. 1°. 1st. 1st. 1st. 1st
x - 45. Gisina T.F. 1°
x - 48. Jacomo T.F. 1°
x - 50. 5th Serotini Cranial wound
x - 47. 5th Caraglia T.F. 4°
x - 44. 5th Rongo T.F. 1°: 2°
x - 44. 6th Guerini T.F. 1°: 1°: 1°. 1st
x - 42. 5th Sarno T.F. 1°
x - 52. 6th Borini wound left elbow
x - 67. 1st Rigi wound abdomen * dis. mod

A ovaritis left.

* Reported fit in Alford on 7th January

Sunday 7th January

Interviews mother and Sister - history nurses in Alford.
Enquire about Patient's Medical Classes. about 8.30
Mother about dressings being done late

✓ Miss Dalton
✓ Mr. Gurnhill
Allen
Alford

(Sunday, 7 Jan. cont)

Ward visit. patients fit 100

✓ See Dyne about Caparelli. seen

✓ - Berkeley about Purani Boyli, 9 months seen

----- consult by de Lisi. Alcoholism. Mucous
outflow a 30 grains. Cholesterol by nose

Monday 8th January

Agenda

Gurnhill. Miss K. T. Quochin couple A

Miss Dalton B

Allan C

Alfred

Ward visit to special cases.

Consultation about moving Gurnhill.

A commenced local rubbing with Carbol Oil 1:40

B. Blasts over left ovary

C - weight reduced to 7 Kilo

Tuesday 9th January

Gurnhill

Allan

Miss Dalton. 10th Consult D. Johnson A

Ward visit to special cases

A widely test tube applied - test malle
Salicylate.

Wednesday 10th January

Gurnhill

Miss Dalton visit

Allan

Ward visit to special cases

✓ vacant beds

✓ cases dismissed

List of today's patients

Victorio 1. Gianirini T.F. 1°

2 Marchioni T.F. 1°

3 Fanti T.F. 1°

6 Garrone W. 1st L.R.

9 Teulini T.F. 1°

10 Caracci W. 1st L.R.

Elena 32 Salandria T.F. 1°

34 Momi Bure 3°

37 Favaro W. 1st L.R. 1st L.R.

Arto 45. Gibena T.F. 1° shoulder Pigeon's

48 Jacaro T.F. 1°

50 Scavini W. 1st L.R.

47 Caraffa T.F. 3°

46 Ringo T.F. 1° 2°

44 Querrini T.F. 1° L(R 1st L.R.)

42 Sarno T.F. 1° V(R 1st L.R.)

52 Borini W. 1st L.R.

Memo. See Trowley on tomorrow show report on 10
members of Unit who are ill.

Thursday 11th January

Miss Dalton. Pte. pleuritic ofis get away on 11 hours A

Gurnhill. to the hospital & 10 patients ward

Allan. weight reduced. 2.3 cm shortening

Ward visit to special & new cases

Arto 40 Jacarone T.F. 1° L

- 41 Regusci T.F. 3° L 1st L(R 1st L.R.)

Costa 49 Malchione breast Report *

* determine tomorrow

Mr. Smith 30 Unit, brought by Mr. Alexander.
 (See 9.5.47) Observations of culture - lactose - $3 \times 24 + 4 \times 20$
 - 1st 6 8j. 14 days.

A Bacteriologist Report on "paratyphoid A" and a vaccine is to be prepared and sent.

Friday 12th January

Miss Dalton. W. A

Allen. W.

Greenhill. W.

- Vittorio 1 Giannini T F V
 2 Marchiani T F V
 3 Fanti T F V
 6 Garrone w. 1st L. tree
 9 Leutini T. F V
 10 Cassuli w. 1. High
 Elena 32 Salandria T. F. V
 34 Meoni Burn 30
 37 Favorato w. 4-5 term phal L. hand
 Costa 40 Jannarone T F. 1st L
 48 Ragucci T F 3rd L. Infected 2 hand
 49 Sarno T. F. 1st . pain 2 side jacket
 45 Giuse T. F. 1st . shoulder pain -
 46 Ringo T. F. 1st & 2nd
 47 Caraghi T F 3rd
 48 Jaemo T F 1st
 50 Gerolami w. cran L.
 52 Borini w. cran L.

Connell: J. T. Philis? ulcers & wrist. joints.

- Elena 36 Naselli Fever
 - 38 Borromei Bronchitis & whitlow
 Costa 53 Pezani Scabies? Sil. sud.
 - 60 Pezzi lymphatic

C Tent Mastanichi is coming to leave. Kines
 recommended 7th 8th 14 days. friend of Do. Kine.

A Paratyphoid vaccine made & injected at
 6 P.M. by Captain Prj. Pentimille.
 Directly taken to the laboratory
 Bacteriologist del. VI Corps
 & Armato, Cornoni (Pentimille)

Saturday 13th January

Miss Dalton. W. B

Allen

- Vittorio 1 Giannini T F 1st Colonel rep
 2 Marchiani T F 1st
 3 Fanti T F 1st
 6 Garrone w. 1st L. tree
 9 Leutini T F 1st
 10 Cassuli w. 1. High
 Elena 32 Salandria T F 1st
 34 Meoni Burn 30
 37 Favorato w. 4-5 phal L. hand
 36 Naselli Fever
 38 Borromei Bronchitis & whitlow
 Costa 40 Jannarone T. F. 1st L. Sprain of foot
 41 Ragucci T F 3rd L. Infected 2 hand
 42 Sarno T F 1st pain 2 side jacket
 45 Giuse T F 1st - shoulder
 46 Ringo T. F. 1st & 2nd
 47 Caraghi T F 3rd Salicylic

4.6 Dosta 48 Jacino T F 10
 E 35 50 Giustini w Crani L
 E 30 51 Borini w elbow L
 53 Pazzari sciatica - 2nd Sal. Morphine inj
 60 Panzi lymphangitis. Intercus Hydr
 A R
 Gumbell w. Alb o.
 Report to Prof. Pentimella
 Costa 54 Scarsilli Fever
 55 Capellotti Intest. Catarrh Pb & Oph
 56 Mutarilli Bronchitis Dryness full
 57 Dragani Stomatitis. CaSO₄ Dental (top)
 58
 59 Batistoni Catarrh Intest
 61 Benocci Bronchitis. Catarrh Catarrh 1:10
 62 Panzeri Paratyph. 2nd pneumonia. Neuritis
 63 Truzzi T. F. 10. Pleurisy R.
 64 Bigonzi Paratyph A (1.50) & B (1.50) 2nd pneumonia
 65 Goltari neuritis of limbs
 66 Avasto Sciatica 2nd morphine
 67 Paris Intest. Catarrh. 2nd pneumonia
 E 32 Giustini T. F. 10. Catarrh
 slow P. 2 Thiers

A Y. offic

The following is now the correct list of my patients

Villero 1 Giustini T F 10 Catarrh 1:10
 2 Maschioni T. F. 10
 3 Paul T F 10
 4 Amoretti T. F. 10. Impulse R hand
 5 Janarone opening of foot, massage walking
 6 Giarra w. 1 quart for. ? Jacino T F 10 (Both)
 7 Caragli T F 10. Sciatica *
 8 Renzo T F 10. 2nd
 9 Ventini T F 10
 10 Caporali w. 1 thigh

Elena 30 Borini w. 1 elbow.
 32 Salandini T F 10
 33 Savino T F 10 Pain R side Jacket.
 34 Meoni Burns 3rd *
 35 Scarsilli w Crani L.
 36 Nasotti Fever AA
 37 Favaro w. 10 5th part 1 hand *
 39 Guerrini T F 10 5th P. 3rd time. Catarrh
 40 Girona T F 10 Pain in shoulders

Costa 53 Pazzari sciatica. 2nd Sal Morphine inj
 54 Scarsilli Fever
 55 Capellotti Intest Catarrh Pb & Oph
 56 Mutarilli Bronchitis. Dryness full
 57 Dragani Regio D. CaSO₄. Dental (top) *
 58
 59 Batistoni Catarrh Intest.
 60 Benocci Panzi lymphangitis Intercus Hydr of R
 61 Benocci Bronchitis catarrh Catarrh 1:10
 62 Panzeri Paratyph 2nd pneumonia. Neuritis
 63 Truzzi T F 10 Pleurisy R.
 64 Bigonzi Paratyph A & B. 2nd pneumonia
 65 Goltari sciatica 2nd morphine
 66 Avasto Sciatica 2nd morphine
 67 Paris Intest Catarrh 2nd pneumonia of R. 2nd

A A Reported had fever. Bacteria of fecal excremen-
 talis negative. Improved of late but not
 satis relaty. Mentally apathetic.

B. Chart sent after 2 P. M. to Prof. Pentimella.

C Dr Thomson attended him.

* Reported dismissed.

w. Watson of Unit. Larynx disease, split
 & probed. So showing with the case
 w. Smith goes with him to Varese. ruled

Sunday 14th January

Miss Dalton. W = albumin 5 Pus cells

Mr Gurnhill. W = 0 albumin

allan

Vittorio 1 Giannini T.F. 1° Catarrh

Elena 33 Sarno T.F. 1° Pain R. side Jacket 2 Jctures

36 Maselli Fever & apathy

39 Guerrini T.F. 1° 2° 3° 4° 5° 6° 7° 8° 9° 10° 11° 12° 13° 14° 15° 16° 17° 18° 19° 20° 21° 22° 23° 24° 25° 26° 27° 28° 29° 30° 31° 32° 33° 34° 35° 36° 37° 38° 39° 40° 41° 42° 43° 44° 45° 46° 47° 48° 49° 50° 51° 52° 53° 54° 55° 56° 57° 58° 59° 60° 61° 62° 63° 64° 65° 66° 67° 68° 69° 70° 71° 72° 73° 74° 75° 76° 77° 78° 79° 80° 81° 82° 83° 84° 85° 86° 87° 88° 89° 90° 91° 92° 93° 94° 95° 96° 97° 98° 99° 100°

31 38 Gissera T.F. 1° shoulder pain

Aorta 53 Pizzari Sciatica. m. phle. cont

55 Capelletti Intest. Catarrh. P.b. c. opio cont

56 Mutarilli Bronchitis. Begbie's Pill cont

60 Pacci lymphangitis. Jctures, 14g. cl. & Ricin

62 Pazzari Paratyph. 2° Pneumonia. Pleurisy

63 Trezzi T.F. 1° Pleurisy R.

64 Bignoni Paratyph. A+B. pneumonia. m. phle.

66 Avario Sciatica. m. phle. cont

67 Paris m. phle. Catarrh. P.b. c. opio. 14g. cl.

may be dismissed

Caragli (Vit. 7) to Italy

Favanti (Elena 33) to Reginat

Meoni (Elena 34) to Italy

Monday 15th January

Amis occupied with some memoranda & for Dr. Salyer and Geoffrey Young, a full visit was out of question today.

necessary agents

see allan

Miss Dalton. Had 2° injection of serum on 14th

Gurnhill. Weak after dissection on 13th. no more general dissection till 16th

Test urine of Gaffari 0.5 Aorta. for bile & albumin B

Paris 67 - - - - - A

see Maselli 36 Elena

Pizzari 53 Aorta. Sciatica. Blister

Mutarilli 56 - Bronchitis. 3 u. pills -

crushe inhalation

Avario 66 - Sciatica. Blister C

A 0 albumin. Purpura

B 0 - Purpura

C non bleeding Caud. Dorsalis

Tuesday 16th January

allan. W. on Court

Gurnhill. W. on Court. oil. cucurbit.

Miss Dalton.

Vittorio 1 Giannini T.F. 1° Catarrh

2 Maselli T.F. 1°

3 Fanti T.F. 1°

4 Casagrande T.F. 3° Impetigo R. hand. Agor. 105

5 Jannasch Sprain foot

6 Garroci m. phle. Jctures T.F. 1°

8 Rongo T.F. 1° & 2°

9 Gentini T.F. 1°

10 Carosi w. L. thigh

Elena 30 Borini w. elbow

32 Salandrin T.F. 1°

33 Sarno T.F. 1° Pain R. Jacket

35 Sartini w. cranium

36 Maselli Fever

39 Guerrini T.F. 1° ? liver, 14g. cl.

31 Gissera T.F. 1° shoulder pain

Aorta 53 Pizzari Sciatica. Blister

54 Scanzilli Fever

55 Capelletti Intest. Catarrh. P.b. c. opio

56 Mutarilli Bronchitis. Begbie's Tar. Crushe

57

58

59 Balthorini Intest. Catarrh

60 Pacci Sciatica 14g. cl.

- Aorta 61 Bonucci Bronchitis & Thyroid
 62 Panzeri Paratyph. Pleuro pneumonia
 63 Truzzi TFI° Pleuroty & R A
 64 Bignone Paratyph. Pneumonia - neuritis ?
 65 Gulferni Catarrhus Jaundice
 66 Quarto Sciatica non bleeding
 67 Panis Intest. Catarrh. P. & Q.

Elena 38 Bonomeg. Bronchitis & Whittles
 A 8 patients at night.

Vitt. 2 Aliberti 5-30 P.M. Intoxicated. Run over by car.
 Most sample of junction of upper & middle
 ribs & 1 humerus. Splenic. slugs. pills

Wednesday 17th January

Miss Dalton.

Gunnhill.

new patient Vittorio 2 Aliberti hump radiogram A

Vittorio 7 Caragli Retained in a few days longer in
skin grafting. 3 grafts

Elena 36 Masotti less spreading a patchy

allan. set up. Castles.

A Vittorio 2 Aliberti Radiogram necessary deferred from
defect in clarity. limbs put
up in Plaster of Paris, with 3 bands
over incision under chloroform

26th Operation

Thursday 18th January

Miss Dalton

Gunnhill

allan

Vittorio 10 Caragli thigh - rise

4 Assagnacci wrist - T.F.

Elena 35 Garolini cranium

36 Masotti spreading T.V. Ballad m. X 2nd

39 Querrini ? liver - Sod. Salts 10 gr

Castles

Vittorio 2 Aliberti humerus

Aorta 66 Quarto sciatica & nose valentia

64 Bignone Neuritis ?

63 Truzzi Spontaneous

56 Mutacelli Toe Cecum & Begli

61 Bonucci Catarrhus, Catarrhis

Vittorio 7 Caragli skin grafting

Elena 31 Quenna hump Sod. Salts 10 gr

Mr. Garborough 38 West. artery malle: clonus. 20 Dec 1900
 Catarrhis ltr ? : onalut at corners. Catarrhis.
 left eye & again Catarrhis : 5000 effluvia & Catarrhis.
 no driving & wait few days.

Friday 19th January

allan many with

Miss Dalton Pleist. diet

Gunnhill - leave in Capretto tomorrow till 30th

Vittorio 2 Aliberti humerus Radiogram

170°

Saturday 20th January

allan motu rili

Miss Dalton. 3rd injection.

Gunnhill - out to Capretto till 30th

Vittorio 1 Giannini TFI° Cal med. Tonic Mergon

2 Marchiani TFI° Aliberti humerus

3 Fanti TFI°

4 Assagnacci TFI° Impetigo & head

5 Jaumeaux sprain of foot

6 Garrone w. quatuor, Jaume TFI°

7 Caragli skin grafting

8 Rouge TFI° + 2°

9 Lentini TFI°

10 Caragli w. thigh

- Elena 30 Borini. left elbow
 31 Gisena T.F. 10 sh. r. elbow pain
 32 Salandria T.F. 10
 33 Sarno T.F. 10 pain jacket
 35 Scarfoni. cranium *
 36 Naretti fever Tr. Bell. ad. X. vein
 38 Dorronico Bronchitis. whit. no T. vein
 39 Querrini T.F. 10 tachycardia. Catarrh.
 Costa 53 Pizzari sciatica. lister
 54 Scarsilli Fever
 55 Capolletti Int. Catarrh. Pl. & Ophio
 56 Mulasilli Bronchitis. Tur. Catarrh. B. & H.
 59 Battistoni Int. Catarrh. Pl. & Ophio
 60 Pansa Int. Catarrh. Pl. & Ophio
 61 Benocci Bronchitis. E. & H.
 62 Pizzari Paratyph. Pleuro-pneumonia
 63 Trezzi T.F. 10 Pleurisy R. Spontaneous
 64 Bignat Paratyph. Pneumonia. Urin. 12
 65 Gelfari Catarrh. Jaundice. Asplenic 907
 66 Avasio Sciatica. non-bleeding
 67 Paris Int. Catarrh. Pl. & Ophio

* Dismissed to Italy

Sunday 21st January.

Mrs Dalton
 Allen
 Short ward visit.
 Luigia. Sore throat. slight R. glaucoma. Allen
 Jacopa
 Arnold. vaccination for Typhoid 10 mm. scar

Monday 22nd January

See also Costa & Report to Payton. Dr. Thompson
 ✓ Luigia
 ✓ Mrs Dalton
 ✓ Allen

10. Arnold. Typhoid vaccination
 ward visit. particularly
 Vittorio 2 Catarrh. Dismissed

Tuesday 23rd January

✓ Allen
 ✓ Mrs Dalton. Pericarditis. Ven. Fem. deat. Wood
 ✓ Luigia Throat well.
 Arnold
 ✓ ward visit.
 2 confirmed wounds of more out-patients. no more fractures.
 dried, to be out-patients after coming round from the shock.

Wednesday 24th January

10-30. Cons. with Dr. Thompson on Mrs Dalton
 ✓ Allen
 ✓ Mrs Dalton. Quinine 2 gr 3rd daily A
 ward visit.
 Costa 66. Avasio. Frontal Sinus Catarrh
 68
 59 Battistoni. gastric Catarrh. 100 gr Bicarb
 3 times a day
 53 Pizzari 1/2 gr morphine injected into the
 sciatic nerve l.

A Consultation with Dr. Thompson

Thursday 25th January

Mrs Dalton.
 no ward visit today.
 Friday 26th January
 Mrs Dalton
 ward visit

Note Chloride of Ammonium not obtainable

Monday 29th January

Allan

Mr Dalton

Mr Reeves

Vittorio 1. Giannini Tympanites

Elena 39 Guarini

Aosta 59 Battistini

- 60 Pancei

Elena 36 Naselli Albumin

Tuesday 30th January

Mr Dalton A

Mr Reeves

Allan

Quirkhill D

Vittorio 1 Giannini Tympanites B

9 Testini Foreign body Op tomorrow

Elena 39 Guarini Tympanites B

- 36 Naselli Albuminuria D at;

Aosta 59 Battistini Tympanites

- 60 Pancei Tympanites C

A. Thrombus of Int. Saphenous R. kept dissolved 3x a day

D. 30 min Turpentine 3 times a day

Aosta 67 Paris Syphilis; Chloroform.

C 30 min Turpentine 3x a day

D. Has Tomes of Cardiac Aorta: excised 20 mm. to be sent to England indefinitely. Reported to Traveler.

Mr Gibson. Muscular rheumatism of the neck. Abstinence from sugar. Diet: 3 gr Lumin 8x a day. Ice off, woolen case vest. Heart normal

Wednesday 31st January

Mr Dalton. Rice pudding.

Mr Reeves. Egg

Allan

10. Operation on Testini. 9 Vittorio

Open 27. Removal of shell fragments from 1 testis. Asbestos

Vittorio 1 Giannini Tympanites. Abdominal massage

Elena 36 Naselli. Albuminuria

- 39 Guarini Tympanites

Aosta 67 Paris. Syphilis. Epitaxis

- 60 Pancei Tympanites

- 59 Battistini Tympanites. Abdominal massage

Dr. Osby - juvenile cold

Mr. Seabrooke. Dysentery. Asios + opium mixture

Aosta 66 Awaolo. Caustic: sub lig. on Frontal Sinuses

Thursday 1st February

Miss Dalton

Mr Reeves

Allan

Vittorio. 1 Giovanni. Tum. massage

- 9 Testini. lig.

Elena 36 Naselli. Urinalysis: 0 albumin

- 39 Guarini Tum

Aosta 67 Paris syphilis

- 60 Pancei Tum

- 59 Battistini Tum. massage

- 66 Awaolo nose Tr. Hyosc in xv for sleep

- 65 Gullari Tr. Hyosc. Act. as Feb 1st 3; 20.1

- 54 Scavilli furunculosis. Asios

may be disordered: Carboli (or 1000) 1/2; 20.1 31.1
this regimen. Scavilli 31.1

Friday 2nd February

Miss Dalton

Miss Reeves

Allen

Vittorio 1. Giannini Tuss. Massage.

- 9 Vesilini. leg.

Elena 36 Nasetti. Tuss.

- 39 Garasini Tuss.

Aosta 62 Paris Gyesis

- 66 Avasio. H. Gygias. Cerebr.

- 65 Guffari N. A. v. t. phorm. T. A. v. m. v.

- 60 Parisi Tuss.

- 59 Battalini Tuss. Massage.

- 54 Scarsilli Furunculosis

Shewsbury (from 20. Dec) arm repaired worse. (p)
splint from Kunkles tiller, cotton bandage (s)
should come & show it soon

Hinds in M.T. 32. Section. Piles. not seen. sent 10 gr. Hs
Suffolk Army 6 hours. Caster R. 37 duty. 2 long R. Hs
in Vaseline.

10 P.M. McKearney Cut left forearm from clasp & baracca. (p) (b)
no pain in wound. ligature of small cutaneous vein. 3 sutures.

Saturday 3rd February.

Miss Reeves

Miss Dalton 2 gr. Lactin 3 gr. a day

Allen. Massage discontinued

Vittorio 1. Giannini T.F. 1°. Tympanitis. Massage. Tuss. Vidal.

- 2 Marchiani T.F. 1°. may help whitewashing

- 3 Panti T.F. 1°

- 4 Assegucci T.F. 1°. 3°. Impetigo R. hand

- 5 Lannarone Gyras. l. foot.

- 6 Garrone w. 114 toe. Jacopo T.F. 1°. Dr. uches

- 7 Caragli T.F. 2°. skin grafting

- 8 Ranjo T.F. 1°. 2°

- 9 Lenfani T.F. 1°. Shell erythema.

- 10 Carasoli Thgt. wound.

Elena 30 Borini. w. l. elbow. Massage. ? nerve (no neuroma)

- 31 Giesse T.F. 1°. shoulder pain

- 32 Salandria T.F. 1°. Per. Valgus R.

- 33 Sarno T.F. 1°. pain. jacket Tymp. Tuss. 30 Mj

- 34

- 35

- 36 Nasetti. Ewer. cystitis. Belladonna. 3 specimens

- 37 Borromeo

- 38 Borromeo. Bronchitis. Tonic.

- 39 Quarini T.F. 1°. Tympanitis. Massage

Aosta 67 Paris deankora Pl. C. op. Gyesis. Cinghioflavio

- 66 Avasio. Sciatica. Nasal Catarrh. sinus Catarrh.

- 65 Guffari Fabricata. Gout. Gout. 30 Mj

- 64 Digione. Neuritis ?? no worry to Hs. Vom.

- 63 Traggi T.F. 1°. weak pillars. Spontaneous.

- 62 Panzani. Paratyph.

- 61 Borocchi. Bronchitis. may help whitewashing

Widal 60 Panti Tympanitis. Diarrhoea. Pl. C. op. may

- 59 Battistoni. Diarrhoea. Tymp. 30 Mj

- 58 Scarsilli. Furunculosis. Tuss. 30 Mj

- 57

- 56 Monturilli. Bronchitis. may help whitewashing

- 55 Capelletti. Diarrhoea. Pl. C. op. may help whitewashing

- 54 Scarsilli. Fever. Furunculosis. Ecthyma. Spontaneous

- 53 Pazzi. Sciatica. nerve injection.

Morgan P. 84. T. 99°. Throat worms. tracheitis. bed

Kennedy. Reeves Bandage. Carbolic 1:20.

Scarsilli. Wound rectal exam if not better. meantime

Cad. 40 gr. pills.

Sunday 4th February.

Miss Reeves

Miss Dalton. Saphenous pain

Allen.

Morgan. T. 99°. P 100. Cough. mucus. In. Annuaire

Kennedy

Gibson. Pain.

Scarsilli

Monday 5th February

- Miss Dalton
- Miss Reeves
- Allen
- Seabrooke
- Morgan (Elena)
- Kennedy
- Miss Gibson

- Vittorio 1 Giannini T.F. 1st Tympan. massage. Turp. Mid. **B**
 - 7 Caragli T.F. 3rd Grefte dermique
 - 9 Tentini T.F. 1st Tendo Ach. T.F. 1st
 Elena 39 Quarrese T.F. 1st Tympanita Massage
 Anita 62 Pavia drink. No op. S. G. M. chrysophane **A**
 - 65 Gallucci febricit. aspirin
 - 60 Pavesi drink. No op. Tympanitis. Widel. **C**
 - 34 Quarrelli Fever. Paracetamol.

A Dismissed for refusing treatment

B Giannini - Widel test negative.

C Pavesi - Widel test positive for Paratyphoid **B**

8 P.M. Carra abrasion of 2 cheek temple & eyebrow
 hand wound over 2 penitral postlateral, bleeding, grade
 also abrasion on lower, need dressings both.

Tuesday 6th February

- Miss Dalton
- Miss Reeves
- Allen
- Morgan Elena
- Short visit.
- Carra & Elena
- Caragli Vittorio T.T. 103. Check his Ammanet

Medical patients transferred to D. block

Wednesday 7th February.

- Allen
- Kennedy
- Vittorio 1 Giannini T.F. 1st Tympanitis. Turps. Massage
- 2 Marchiani T.F. 1st white washing
- 3 Funli T.F. 1st
- 4 Quarrese ~~with tooth~~ T.F. 1st T.F. 1st hypotrip
- 5 Damarone. Spends 1 hr.
- 6 Carra T.F. 1st D. M. G. Carra W.F. 1 hr
- 7 Caragli T.F. 3rd skin grafting
- 8 Rango T.F. 1st 2nd
- 9 Tentini T.F. 1st Skull infection
- 10 Caragli thigh wound L.
- Elena 30 Borini w. 1 lb. massage
- 31 Geronzi T.F. 1st Shoulder pain
- 32 Seabrooke T.F. 1st Per Vagor R
- 33 Sarno T.F. 1st pain-jacked. Tympan. Turps. massage
- 34 Carra Scalp wound & facial abrasions

Broadbent Mr. (p.m. 31. Dec) 3rd Unit. Short state mind
 relays: hotness: Some ill. gland now very big R:
 Small thyroid about gland size: rather up a
 thyroid gland. Dr. Brock prescribed Boric Gargle: 5
 return & lay up here if not well.

Thursday 8th February. orderly Office of Day

- Allen. dis. min
- Kennedy
- Vit. 1 Giannini T.F. 1st Tympanitis. Turps. massage
- 7 Caragli T.F. 3rd skin grafting: Fever
- 9 Tentini T.F. 1st Skull infection
- Elena 33 Sarno T.F. 1st pain-jacked. Tympan. Turps. massage Widel
- 34 Carra Scalp wound & Facial abrasions
- Vit & Rango T. 101. D. M. P. at night
- Elena & Geronzi Rube.
- Anita Gallucci Onychia L. (to 6)
- Desamie Skull wound of elbow (to 5)
- Marna Dermatitis of face (to 6)

Referred
to
Thompson

A (costa) Guassolo Head W. Band 6 Complo

B (costa) Fontanesi w. R hand: Dyspepsia 3 D

Elia 5. Ghiotti complete gunshot wound, 2 fract?
Fibula? of right leg.

Vittorio 6 Lombardi - Bomb. punct. w. 20m R hand:
punct. w. 20m R hand, tendons & bones
seem injured: Lac. w. 1cm head, also R
patella: Double punctured W - 4x2cm &
2cm, over the Scapulae above humerus
Cauld on R. humerus.

Connection between Trench Foot & Typh anid.

Giannini Jacomo Rango
aragucci Caraglio Zentini

Sunday 11th February Orderly officer 1 Day

Agenda.

- Vittorio 3. Negrini w. l. leg C
- 4 Ghiotti g. s. w. l. leg: "fibre 2x3" D
- 6 Lombardi chest: R hand: R patella: R thigh. E
Elia 34 Priori t. shoulder: fract? A
- 38 Tombassi R. upper: chest 2 B
Gracis 42 Fontanesi w. R. humerus
- 44 Carnelutti w. l. fibia
- 51 Mori w. l. thigh
- A Guassolo w. head
- B Fontanesi w. R hand: dyspepsia: 2x1m.

A Ext. w. on l. coracoid. Entrance 3" below tip of
acromion: Radial pulse felt: much abrasions
& haematomas. X Ray like lacer.

B. Radiograph 5th lacer.

C. Bone remnant: cut & sent to the calf. Radiograph

D G. w. cut & sent to the calf: lacer. space 3" lacer Radiograph

E At hand 10th 5th 5th

Elia 34 Imola painful leg in splint. Rest

Elia 20 Ricci Rotator. Laceration of left mastoid
Region: T. 10 1/2": L. elbow Entrance
Exit: of G. w. at Rad. head & into mid
3" of up arm. Fluct. & Rot. painless.
Radial pulse, Endocarditis, Pillinos
Lac. w. 3" front l. thigh middle:
contused w. 1" over l. trochanter:
minute abrasion over l. patella:
Abrasion 1" inside R. patella.

Vittorio Mergu 1. minute w. on front of up of R. fibia:
Lac w. inside l. calf 3/4" long, haematomas:
Fracture? of leg bones: Lac w. 2"
over R. gluteal region. X Ray *

Joh A Aenes l. frontal Lac w. 4"x1"

- D Bellomo gin. R thigh, mid, out. gray Lac w
1 1/2" x 1/2"

- E Migliaccio bda R. acromion, Ext & 2nd fract
aback: Bruise R. with: Shiny X Ray

- F Zeta Complete wound olea & front of brachial
muscle spl. fract R.

* Requie Rad. w. 1/2" long. D. Thompson asked.

See B for Mr. Payton

Monday 12th February → Bargo

Vittorio 1 Mergu Fracture of leg bones & gluteal wound: X A

- 2 Gherardi temple W.

- 3 Negrini w. l. leg: bones? X B

- 4 Aragucci T. F. 12 1/2" 1st 2nd 3rd fingers

- 5 Ghiotti w. R leg: ? lacer. of l. humerus X GG

- 6 Lombardi w. R chest: R hand: R patella: R thigh X M M M

- 7 Caraglio skin grafting

V. Stovick 8 Range T.F. 11
 9 Leontini T.B.V. Tendo Ach.
 10 Cassuli thigh injuries

Elma 30 Rissi G.W. l. elbow, l. mastoid: l. thigh: l. trochanter:
 l. patella: R. patella: T. 10th: elbow & inguinal
 31 Quino shoulder pain
 32
 33 Sarno T.F. 11. lymphatic
 34 Inda painful leg in splint Breuss Fed.
 35 Priori G.W. l. shoulder & Caput Humeri X HH
 36
 37 Cammerata scalp & shoulder w.
 38 Tombacri bomb. over R. clavicle X

Grancia 68 Foranaro G.W. R. forearm
 69 Tredimucci bomb. w. R. humerus
 73 Camisacelli W. l. Tibia: Eye
 70 Mori W. l. thigh
 71 Guarascio W. Head
 72 Fontanesi R. hand: l. fingers: 2. groin C

St. John W. 48 A. Canea l. front. l. clavicle
 49 Vitoni D
 45 Pellomo W. R. thigh
 44 Migliaccio acromion W. X
 43 Zito W. R. Elbow: mus. spine: hand N

Mea MacGraw, Tumor of l. mamma: axilla: nipple: hand: indurated:
 slight nipple retro action: no axillary glands:
 firm feeling weak: immature removal advised:
 seen with Dr. Brooks:

A Gluteal Region: 2 wounds, probably entrance & exit of G.W.
 Name Bergo AA

B Effusion into knee joint: factor of wounds, drainage
 BBB Carbolic form: wound & spine to knee
 to granulated surface: in Scarpa & loss of tactile

Sensation of l. great toe & part of sole
 C. B. 103 G.W. 3x3x3 day: Rt. leg. Bubonocoele:
 firm pad & groin spine

D. G.W. Complete l. wrist joint: Entrance over
 dorsum: exit over l. wrist: l. olecranon:
 l. ulna: l. radius: l. scapula: l. clavicle:
 shoulder: 11:20 form & splint to wrist:

Elma 33 Cagliani crush of l. hand, probably
 injury of metacarpus - Eusol:
 splint X Radiogram negative

Elma 31 Zampolli R. complete G.W. Ent.
 at head of fibula: exit mid 1/3 of
 calf: knee joint free X.
 Eusol: pillows as splint KKK

Vitboro 4 Copercchi. Bomb. 8 l. w. 1) 3x1"
 over l. scapula: (2,3,4,5) along the
 upper part of l. thigh (6,7) 2x1 1/2" 2cm
 l. w. center of R. Tibia (8) inside arm
 l. head at insertion of T. Ach.

Assisted Dr. Thompson in l. wrist at (bad comp. cont. fract. l. humerus)

AA. S.P.M. Effusion into knee joint. Have mobilis
 of quadr. l. Gypsum Bandage at 10 l. humerus
 AAA

Kennedy cured.
 AAA Comp. Cont. fract. both bones, inferior displaced

99 Ghille. great comminution of 3rd of middle of fibula.

HH. Comminution of surgical neck of humerus

BBB. Radiogram showed bones ununited

KKK. - - - - -

MMH - - - - -

N Elbow Radiogram negative

Elena 31 - 35 Vacant

- 37 Cammarillo

- 38 Tombasi. Clothing fragments acquired

- 39 Vacant

Gastaldi 68 Foranaro G.W. R. forearm

- 70 Raggi. Sup. Fract. mid f. R leg. distal. X

- 71 Agliano. Prost. W. lower f. R thigh behind. bomb. plugging: continue

- 79. Pictori G.W. wrist

- 95 Bellomo W. R. thigh

- 93 Zile m. sp. paral. G.W. R. elbow

- 7. thigh in plaster

Elena 39 ... arm & shoulder + hip 101°

Vittorio 4. leg in plaster.



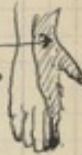

Sunday 18th February

Vittorio 1 Bergo. Crayfish - leg R

3 Negroni 1 leg: knee joint

4 Zamboni leg in plaster 1 Rib. sh. w. calf gr

6 Lombardo. High chest hand patella

7 Cattaro. necrosis in plaster

Elena 36 Mauri superficial olecranon W. L. C

30 Ricci forearm supination L

34 Imola breast of foot

39 Moriconi arm shoulder hip T101° - skull 4/5 gr

37 Cammarillo scalp & shoulder

38 Tombasi supraclavicular W. R.

Gastaldi 68 Foranaro G.W. R. forearm

70 Raggi. Sup. fract. mid R leg D

71 Agliano. Prost. W. R. thigh

98 73 Favaro thigh in plaster, skull w. B. green

97 79 Pictori G.W. wrist A

93 Zile m. sp. paral

95 Bellomo W. R. thigh

A dis- of ant. fem of R leg, fracture Proximal on wrist

B. Comp. Fract. femur. Hcm shortening 5. Kilo Ext.

C Radiogram showed olecranon intact.

D - - - - - commin. fract of fibula

Monday 19th February

Vittorio 1 Bergo R. leg.

3 Negroni 1 leg: knee

4 Zamboni calf skull W. L.

6 Lombardo. High chest hand patella

7 Cattaro. necrosis R leg in plaster

Elena 36 Mauri. olecranon W. L.

30 Ricci for imm. effusion re. re

34 Imola breast

39 Moriconi arm, shoulder, hip. T?

37 Cammarillo scalp & shoulder

38 Tombasi supraclavicular W. R.

Gastaldi 68 Foranaro G.W. R. forearm

70 Raggi. Fract. R fibula. Hcm B

71 Agliano Prost. W. R. thigh

98 73 Favaro thigh, extension A

93 Zile. m. sp. paral. Op?

95 Bellomo. W. R. thigh

97 Pictori G.W. wrist. dis. Extensor tendons Op?

A. 7 Kilo. necr

B. ~~Proximal~~ R. Supracondylar art. fr: loose down the leg

Tuesday 20th February

Office of General Surgery

Vittorio 1. Berge R leg A

Garibaldi 93 Z. 1/2 mus. spir. parol

- 91 Pisoni. tendon suture

- 98 Favaro. thigh: see wound: measure: castilla,

Note: Tetradymet. Cases came from Osp. de Campos 106

A. C. Theraps Drainage

Garibaldi 70 Rigi. - Radiogram. comp. mid 3/4
phide: Spinal Cord pro of Tibia
6" close ankle joint.



Capt Boggio. Ospedale de Campos, no. 106 at Juiz de Fora.

Wednesday 21st February

Vittorio 1. Berge.

Garibaldi 98 Favaro. measure limbs: 1 cm Shortenage



Dr Thompson case of disarticulation of the 2nd, 3rd, and 4th metacarpals for gangrene after wound.

Thursday 22nd February

New Cases for 2 cases

Bastiani Simple leg fract. R. leg 5; 3 1/2" down "grave". Garibaldi

Pavilio Blind Shapin. inlet w. mid 1/2 back R thigh: haversday w.

flask 1 anille. leggers. 2 Vittorio

Cicocelli 1/2 sweep femur fract mid 1/2: 1/2 inch fract 1 elbow. p

shell: 11 Feb: A grave 5 Vittorio

Vittorio 1 Berge R leg

3 Magliani 1 leg. knee

4 Zamboni. cast shell w. l.

6 Zamboni. thigh. chest. hand. paddle. Goma

7 Callaro 2 leg necrosis in plaster

8 Elena 30 Ricci forearm upper. thigh wound

20 Imoto breast part. Goma

36 Mauri 1 forearm w.

37 Cammisa scalp shoulder Goma

38 Zamboni R. hip. clavicle. w. Goma

39 Moriconi arm shoulder hip

Garibaldi 68 Zamboni R forearm. G. w. Goma

70 Rigi R leg fractures T. P. b.

21 Ogliaro trawer w. R thigh

23 Zito mus. sp. hand. Goma

25 Bellomo R thigh w. Goma

27 Pisoni breast. hand. clavicle. Goma

98 Favaro thigh extension 8.5: 8 1/2 cm

A 3 cm short. traction 7 kilo

x may be discharged

Friday 23 February

V. Torio 1 Berge

- 2 Persico sharp point W R thigh: 9 w. 1 ovalle
- x - 3 negriani 1 leg. knee gone
- x - 4 ~~negriani~~ 1 leg. knee gone
- 5 Ciccolli 1 femur fract. 1/2 inch: 1 elbow fract A
- 6
- 7 Cattano 1 leg. knee in plaster gone
- Elena 30 Ricci 1 femur supra: thigh wound
- x - 36 ~~negriani~~ 1 femur supra gone
- 39 ~~negriani~~ 1 arm, shoulder, hip
- Gambelli 13 Barioni 1 femur 2 leg. side burn.
- 70 Rizzi 2 leg. fractures B
- x - 71 ~~negriani~~ 1 femur 2 leg. fractures gone
- 98 Favaro 1 leg. fracture C

A Fract. humeri 3" above elbow l. late shot. have X
ray in ward shortly

B Have plaster bandage soon

C Palfate wound Amicorono

Continued in Volume II











MS. 3710
49894

For Alexander Caplan, Jr. & Co.
259 Main Street
Salem, Mass.

Quincy
Mass.

Case Book

13 September 1916

to
23 February 1917

Ville Thru

Volume I

13 Sept 1916 - 23 Feb 1917

Sir Alexander Ogston, K. C. V. O.

*252 Union Street,
Aberdeen.*

*Glendavan,
Dinnet.*