

A tumour constricting the entrance to the stomach. Oil painting, 18--.

Contributors

Hutchinson, Jonathan, Sir, 1828-1913.

Publication/Creation

[between 1800 and 1899?]

Persistent URL

<https://wellcomecollection.org/works/vqpbqxu9>

License and attribution

This work has been identified as being free of known restrictions under copyright law, including all related and neighbouring rights and is being made available under the Creative Commons, Public Domain Mark.

You can copy, modify, distribute and perform the work, even for commercial purposes, without asking permission.



Wellcome Collection
183 Euston Road
London NW1 2BE UK
T +44 (0)20 7611 8722
E library@wellcomecollection.org
<https://wellcomecollection.org>

Stricture of the Cardiac Extremity of the Stomach.



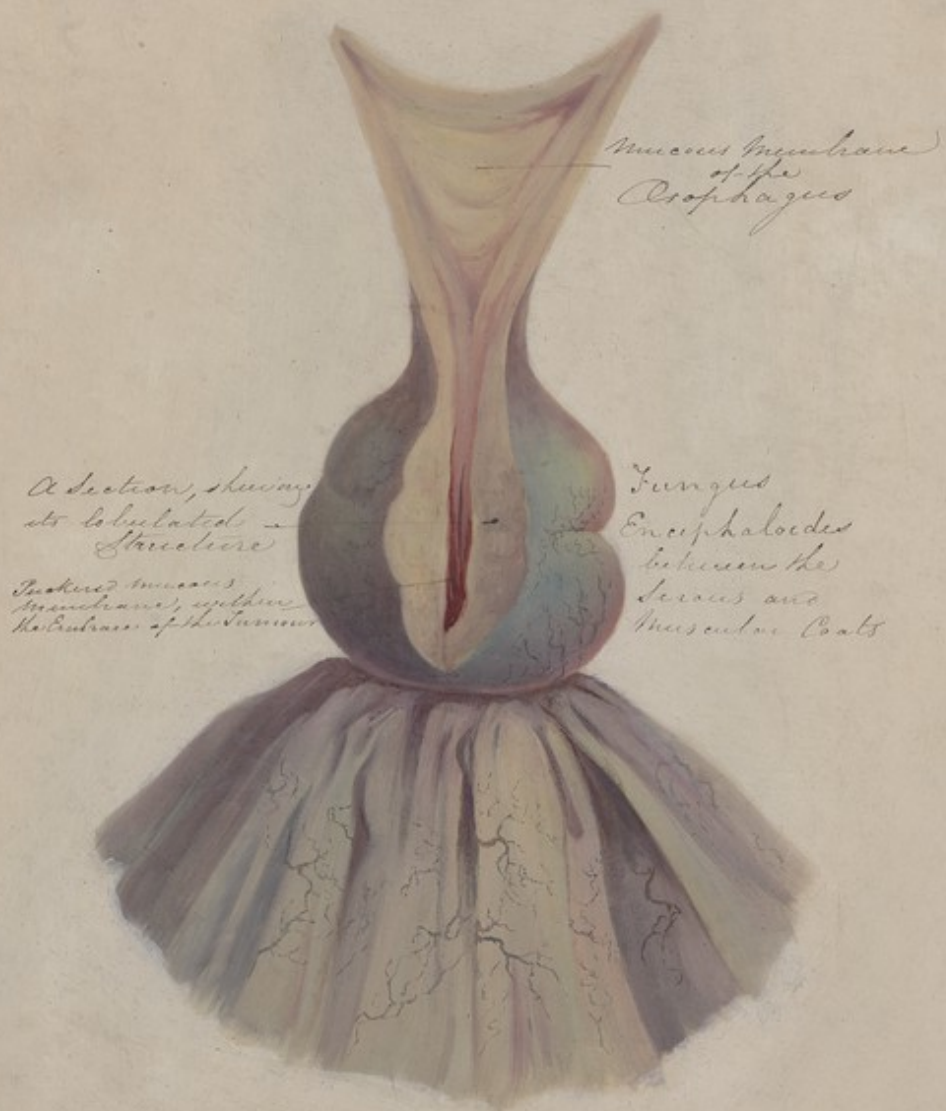

Stomach

672815i