

A diseased heart, showing an aortic aneurysm with an enlarged left ventricle. Chromolithograph by W. Gummelt, ca. 1897.

Contributors

Gummelt, W.

Publication/Creation

Leipzig : Dr. Werner Klinkhardt, [1897?] (Wandsbek : Chromographie der kunstanstalt (vorm. Gustav W. Seitz))

Persistent URL

<https://wellcomecollection.org/works/fd42d3q6>

License and attribution

You have permission to make copies of this work under a Creative Commons, Attribution, Non-commercial license.

Non-commercial use includes private study, academic research, teaching, and other activities that are not primarily intended for, or directed towards, commercial advantage or private monetary compensation. See the Legal Code for further information.

Image source should be attributed as specified in the full catalogue record. If no source is given the image should be attributed to Wellcome Collection.

**wellcome
collection**

Wellcome Collection
183 Euston Road
London NW1 2BE UK
T +44 (0)20 7611 8722
E library@wellcomecollection.org
<https://wellcomecollection.org>



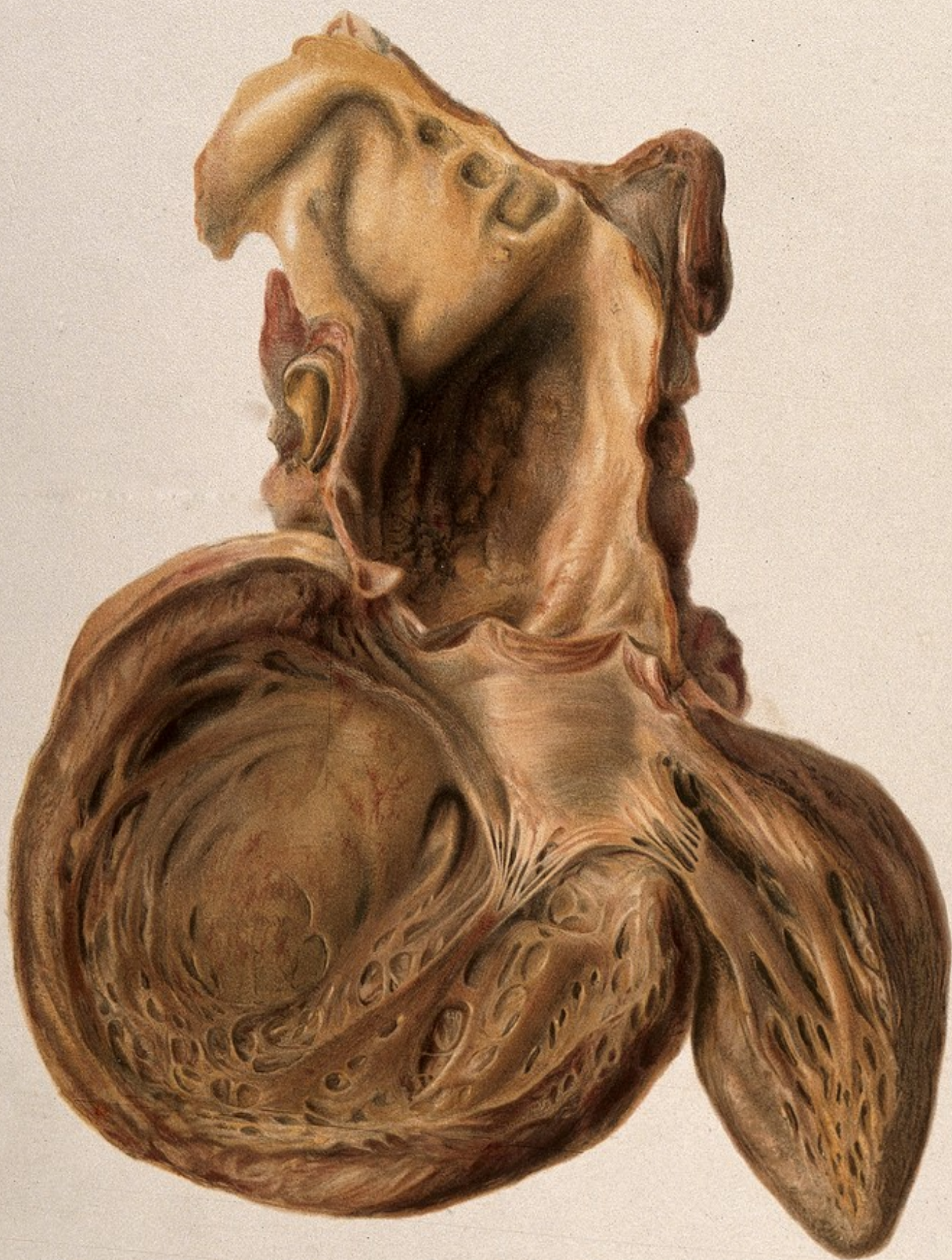

ANEURYSMA AORTAE ASCENDENTIS. INSUFFICIENTIA VALV. AORT. HYPERTROPHIA
ET DILATATIO PERMAGNA VENTRICULI SINISTRI.

Gezeichnet von W. GUMMELT.

VERLAG UND CHROMOGRAPH DER KUNSTANSTALT (FORM. GUSTAV W. SEITZ) A.-G., WANDSBEK.