

Female genitalia showing severely diseased tissue caused by syphilis: extensive sores and abscesses are seen extending up the abdomen and torso. Watercolour by C. D'Alton, 1862.

Contributors

D'Alton, Christopher, active 1847-1871.

Publication/Creation

1862.

Persistent URL

<https://wellcomecollection.org/works/hsxgtdpw>

License and attribution

You have permission to make copies of this work under a Creative Commons, Attribution license.

This licence permits unrestricted use, distribution, and reproduction in any medium, provided the original author and source are credited. See the Legal Code for further information.

Image source should be attributed as specified in the full catalogue record. If no source is given the image should be attributed to Wellcome Collection.

*Spinae
partibus
H. 1848*



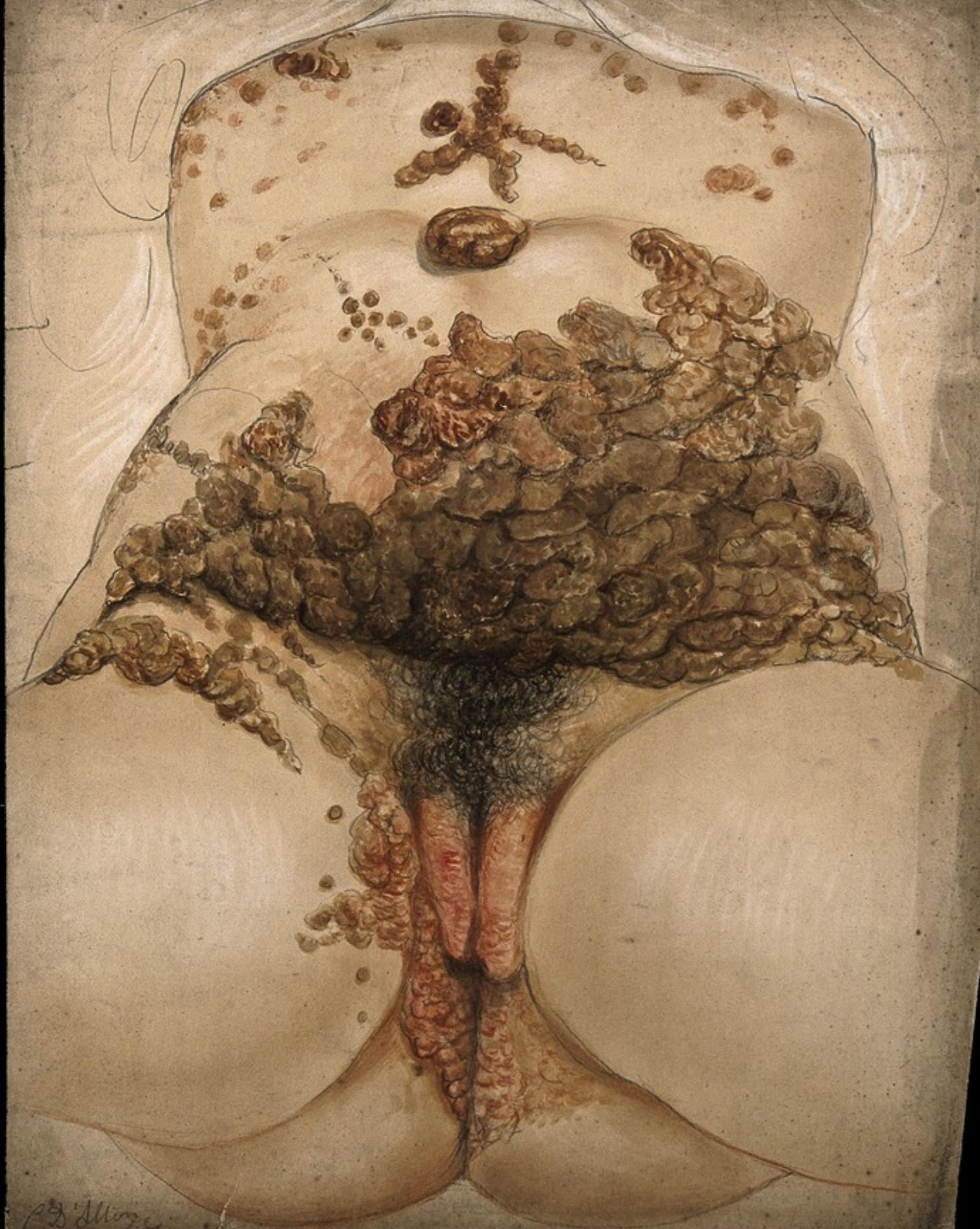

P. B. Allongé