

**A section of leg with a swelling on the shin below the knee; and male genitalia with a lump on the testicles. Chromolithograph, c. 1888.**

**Publication/Creation**

Edinburgh : Young J. Pentland.

**Persistent URL**

<https://wellcomecollection.org/works/c42wpk4k>

**License and attribution**

You have permission to make copies of this work under a Creative Commons, Attribution license.

This licence permits unrestricted use, distribution, and reproduction in any medium, provided the original author and source are credited. See the Legal Code for further information.

Image source should be attributed as specified in the full catalogue record. If no source is given the image should be attributed to Wellcome Collection.



Wellcome Collection  
183 Euston Road  
London NW1 2BE UK  
T +44 (0)20 7611 8722  
E [library@wellcomecollection.org](mailto:library@wellcomecollection.org)  
<https://wellcomecollection.org>



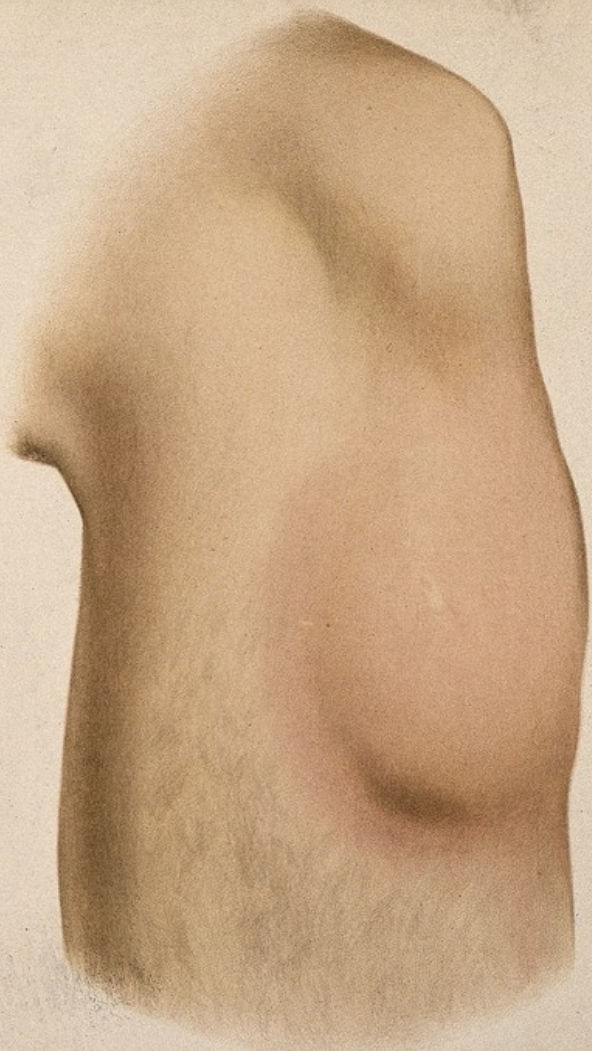

EARLY SYPHILITIC NODE.

REYNOLDS YOUNG, J. PENTLAND



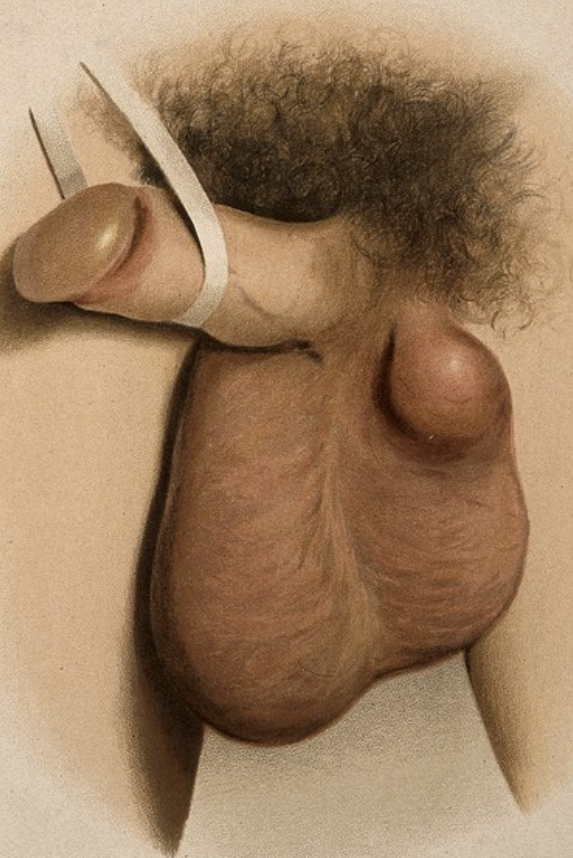

SYPHILITIC TESTICLES.